Lehigh Valley Health Network LVHN Scholarly Works

Department of Medicine

Undifferentiated Carcinoma with Osteoclast-Like Giant Cells of the Pancreatic Tail

Patrick Hickey DO

Lehigh Valley Health Network, Patrick.Hickey@lvhn.org

Ranjit R. Nair MD

Lehigh Valley Health Network, Ranjit R.Nair@lvhn.org

Victoria A. Loven MD

Lehigh Valley Health Network, Victoria_A.Loven@lvh.com

Jeffrey Brodsky MD

Lehigh Valley Health Network, Jeffrey T.Brodsky@lvhn.org

Hiral N. Shah MD

Lehigh Valley Health Network, hiral n.shah@lvhn.org

Follow this and additional works at: http://scholarlyworks.lvhn.org/medicine

Part of the <u>Gastroenterology Commons</u>, <u>Medical Sciences Commons</u>, <u>Oncology Commons</u>, and the <u>Pathology Commons</u>

Published In/Presented At

Hickey, P., Nair, MD, R., Loven, V., Brodsky, J., Shah, H. (2015, May 19). *Undifferentiated Carcinoma with Osteoclast-Like Giant Cells of the Pancreatic Tail.* Poster presented at: Digestive Disease Week, Washington, DC.

This Poster is brought to you for free and open access by LVHN Scholarly Works. It has been accepted for inclusion in LVHN Scholarly Works by an authorized administrator. For more information, please contact Library Services@lvhn.org.

Undifferentiated Carcinoma with Osteoclast-Like Giant Cells of the Pancreatic Tail

Patrick Hickey, DO, Ranjit Nair, MD, Victoria Loven, MD, Jeffrey Brodsky, MD and Hiral Shah, MD

Lehigh Valley Health Network, Allentown, Pennsylvania

Background

- Undifferentiated carcinoma with osteoclast-like giant cells (UC-OGC) is a very rare tumor
- 0.2% of all pancreatic malignancies
- First described by Rosai et al as carcinoma of the pancreas simulating giant cell tumor of bone
- Clinicopatholigical features, treatments, and prognosis are unclear given rarity
- Course usually involves
 - Early recurrence
 - Rapid progression despite surgical resection
 Poor prognosis (death within 1 year)

Case

- 77 year old male with weakness and right-sided abdominal pain with radiation to the left
- CT scan demonstrating a mass of the distal pancreatic tail and body
- MRI of the abdomen showed a pancreatic tail mass and hemorrhage into the gastrosplenic ligament and around the spleen and liver
- CA 19-9 normal
- EGD and EUS revealed a hypoechoic mass near the tail of the pancreas measuring 5.4 x 4.5 cm and a solid, cystic region measuring 11 x 6 cm
- EUS guided FNA with cell block showed a poorly differentiated non-small cell carcinoma and atypical glandular epithelial cells within a background of mucin, cellular necrosis and vacuolated macrophages
- Underwent distal pancreatectomy, splenectomy, and partial removal of the omentum with negative margins and 15 resected lymph nodes
- Surgical pathology: high grade UC-OGC (8 cm in largest dimension)
- Lymphovascular invasion was present but no lymph node or perineural involvement was seen
- Staging: T3 N0 M0
- Adjuvant chemotherapy was initiated with gemcitabine (at least 3-4 cycles) with possible future radiation therapy

Endoscopic Ultrasound

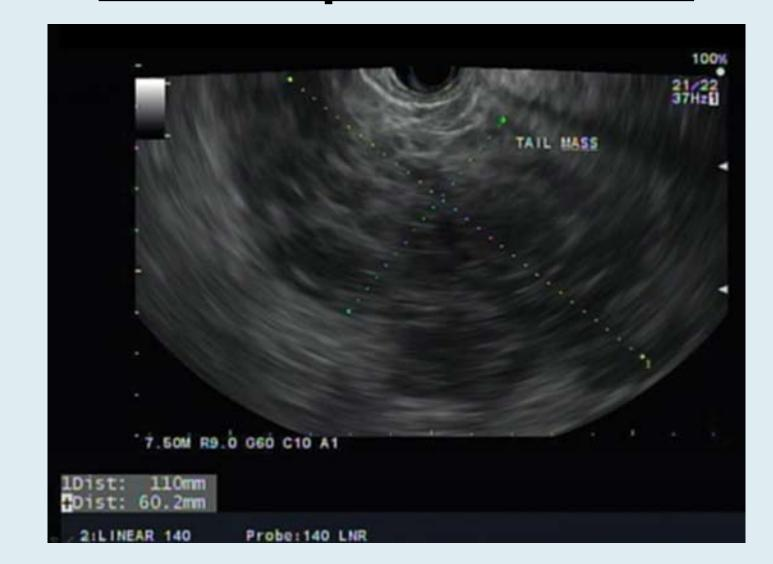

EUS: 11 x 6 cm pancreatic tail mass

<u>CT Abdomen</u>

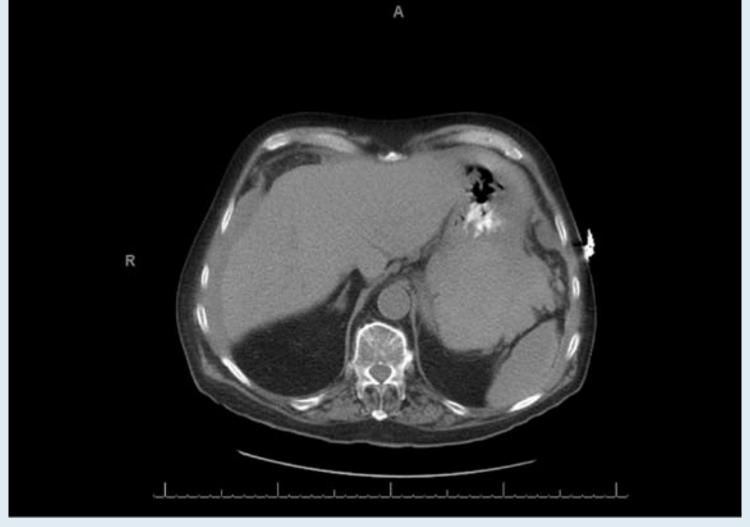

CT of the abdomen showing a large pancreatic tail mass

Histology 1

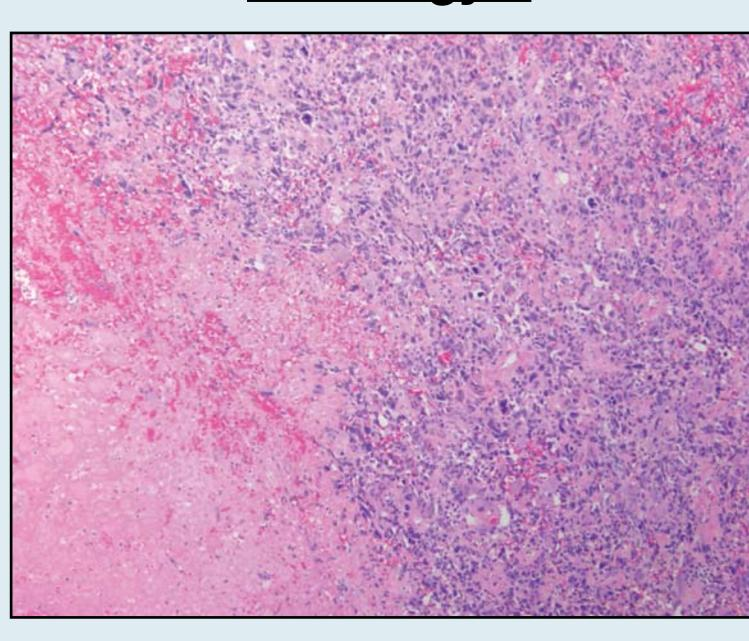

Undifferentiated carcinoma with necrosis (left), epithelioid cells, spindle cells and giant cells. 10X

Histology 2

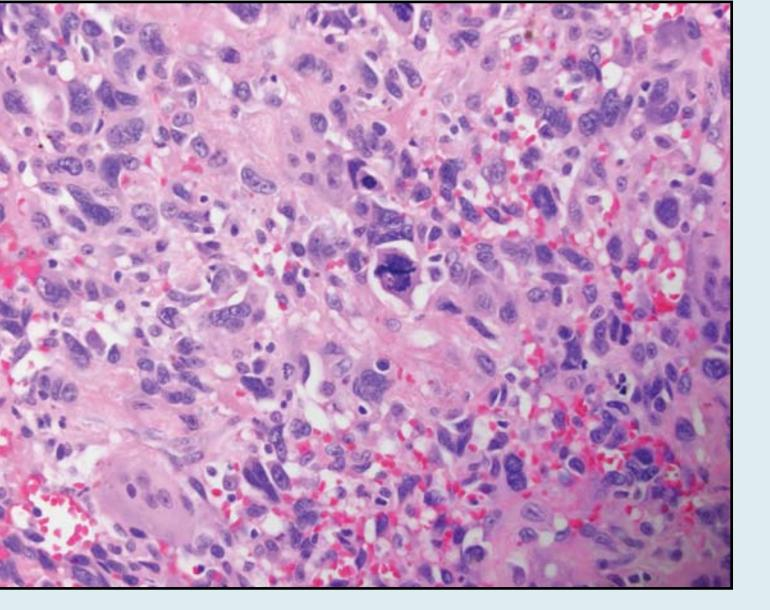

Large pleomorphic epithelioid cells with bizarre nuclear shape, multinucleation, and abnormal mitotic figures. 40X

<u>Histology 3</u>

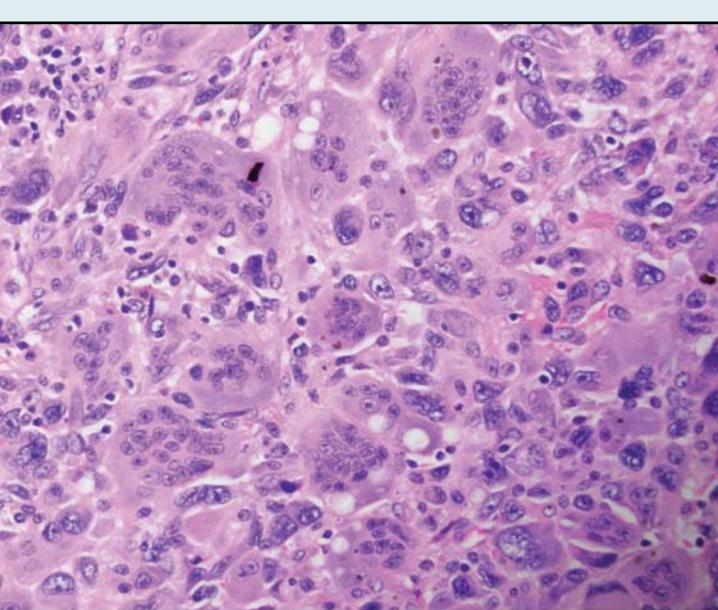

Numerous osteoclast like giant cells admixed with malignant cells. 40X

Discussion

- UC-OGC of the pancreas is a well-delineated tumor containing hemorrhagic components and central necrotic foci
- Histology: undifferentiated carcinoma cells and multinucleated osteoclast-like giant cells (simulating giant cell tumor of bone)
 - Mononuclear cells are primarily neoplastic with the osteoclast-like giant cells developing from infiltrating cells
 - Infiltrating cells may arise from fusion of bone marrow derived histiocytes/macrophages attracted by chemotaxis to the neoplastic site
- Size: UC-0GC tumors are large tumors (50% greater than 10 cm)
- Location: most arise in the head or body of the pancreas
- Prognosis: Variable, one study showing 90% two year mortality, but another showing 80% two year survival with curative surgery
- This patient provides the opportunity to review and add to the current literature available on UC-OGC of the pancreas while describing its diagnosis and treatment

References:

- 1. Bauditz, J., Rudolph, B., and Wermke, W. "Osteoclast-like Giant Cell Tumors of the Pancreas and Liver." World J Gastroenterol. 2006 December 28; 12(48): 7878–7883.
- 2. Jo, S. "Huge undifferentiated carcinoma of the pancreas with osteclast-like giant cells." World J Gastroenterol. 2014; 20(10): 2725-2730.
- 3. Molberg, K. H., Heffess, C., Delgado, R. and Albores-Saavedra, J. "Undifferentiated carcinoma with osteoclast-like giant cells of the pancreas and periampullary region." *Cancer* 82 (1998): 1279–1287.
- 4. Westra, William H., et al. "K-ras Oncogene Mutations in Osteoclast-like Giant Cell Tumors of the Pancreas and Liver: Genetic Evidence to Support Origin from the Duct Epithelium." *American Journal of Surgical Pathology* 22.10 (1998): 1247-254.

© 2015 Lehigh Valley Health Network

A PASSION FOR BETTER MEDICINE.T

610-402-CARE LVHN.org

