

# Introduction to Dermoscopy

Deborah Bren DO

Lehigh Valley Health Network, [deborah.bren@lvhn.org](mailto:deborah.bren@lvhn.org)

Follow this and additional works at: <http://scholarlyworks.lvhn.org/family-medicine>



Part of the [Dermatology Commons](#)

---

## Published In/Presented At

Bren, D. (2015, November 7). *CSI (Clinical Skin Investigation) Introduction to Dermoscopy*. Presentation presented at: Pennsylvania Academy of Family Physicians, Allentown, PA.

This Presentation is brought to you for free and open access by LVHN Scholarly Works. It has been accepted for inclusion in LVHN Scholarly Works by an authorized administrator. For more information, please contact [LibraryServices@lvhn.org](mailto:LibraryServices@lvhn.org).

# Introduction to Dermoscopy

1

---

---

---

---

---

---

---

---

## Disclosure

- Dr. Deborah Bren has no conflict of interest, financial agreement, or working affiliation with any group or organization.

2

---

---

---

---

---

---

---

---

## Introduction

**Deborah A. Bren, DO**  
Family Physician  
Lehigh Valley Physician Group  
USF Assistant Professor FM  
FM Resident Preceptor, LVPG  
Philadelphia College of Osteopathic  
Medicine 1984

3

---

---

---

---

---

---

---

---

It's a very ancient saying,  
But a true and honest thought,  
That if you become a teacher,  
By your pupils you'll be taught

*The King and I, "Getting to Know You"*  
By Rodgers & Hammerstein

4

---

---

---

---

---

---

---



Bar Harbor, Maine

5

---

---

---

---

---

---

---

## American Dermoscopy Meeting

### ■ Faculty

- ◆ Ashfaq A. Marghoob, MD
- ◆ Ralph Braun, MD
- ◆ Natalia Jaimes, MD
- ◆ Michael Marchetti, MD
- ◆ George Martin, MD
- ◆ Steven O'Day, MD
- ◆ Margaret Oliviero, ARNP, MSN
- ◆ Harold Rabinovitz, MD
- ◆ Richard Usatine, MD

### ■ Each summer in a National Park

### ■ Course Content:

- ◆ Fundamentals
- ◆ Pearls
- ◆ Interactive

<http://www.americandermoscopy.com/>

6

---

---

---

---

---

---

---



7

---

---

---

---

---

---

---



8

---

---

---

---

---

---

---



9

---

---

---

---

---

---

---



10

---

---

---

---

---

---

---

---

## Why Should I Learn About Dermoscopy?

- If you like to do procedures!
- If you think about how much and how often we see skin!
- Long wait times for pt's to get into dermatology, shorter if you have a biopsy result
  - ◆ Patients may have complained about dermatologists once or twice?

11

---

---

---

---

---

---

---

---

## Memorial Sloan-Kettering Cancer Center

- Dermoscopy workshop
- Yearly, each fall in NYC

<http://www.mskcc.org/events/>

12

---

---

---

---

---

---

---

---

## American Academy of Family Physicians

- Yearly fall scientific assembly
- Dermoscopy workshops
- <http://www.aafp.org/events/assembly.html>

13

---

---

---

---

---

---

---

## AAFP

- Sponsors a course
- Skin Problems and Diseases
- Includes a Dermoscopy workshop
- <http://www.aafp.org/cme/>

14

---

---

---

---

---

---

---

## American Academy of Dermatology

- Many lectures and workshops at it's national meetings
- [www.aad.org](http://www.aad.org)

15

---

---

---

---

---

---

---

## Dermoscopy On-Line

- <http://www.dermoscopy.org/>
  - ◆ Website from Italy
  - ◆ Includes free dermoscopy tutorial

16

---

---

---

---

---

---

---

---

## International Dermoscopy Society

- <http://www.dermoscopy-ids.org/>

17

---

---

---

---

---

---

---

---

## Atlas of Dermoscopy

Second Edition



Edited by  
Ashfaq A. Marghoob  
Josep Malvehy  
Ralph P. Braun

informa  
healthcare

18

---

---

---

---

---

---

---

---

## Dermoscopy Apps

- Dermoscopy Two Step Algorithm
- Usatine Media
- Richard Usatine, MD
- Co-sponsored by DermLite
- Free on iTunes and Android store

19

---

---

---

---

---

---

---

---

## Let's get started



Photo Credit: Kevin Wynosky

20

---

---

---

---

---

---

---

---

## What is a Dermoscope?

21

---

---

---

---

---

---

---

---





Handheld instrument w/ magnifying lens and a light source that removes surface glare + allows us to see structures that are not visible to the naked eye.

Often has a polarized and nonpolarized option.

22

---

---

---

---

---

---

---

---

dermLite®

3Gen, Inc.  
31521 Rancho Viejo Road  
Suite 104  
San Juan Capistrano, CA 92675  
Phone +1-949-481-6384  
Fax 949-240-7692  
dermlite.com

23

---

---

---

---

---

---

---

---

## Why Use a Dermoscope?

- Stethoscope for the skin
- Like a using a Fundoscope for examining the eye
- Dermatologists say that performing a skin inspection w/o a dermoscope is like listening to someone's lungs w/o a stethoscope.

24

---

---

---

---

---

---

---

---

## Old "ABCD" Method

- Asymmetry
- Borders (irregular)
- Color (variation)
- Diameter ( > 6mm)

25

---

---

---

---

---

---

---

## Using Technology

- Total Body Photography
  - ◆ Comparative + Differential recognition
  - ◆ ABCDE
- Dermoscopy
  - ◆ Analytical recognition
  - ◆ Differential recognition
  - ◆ Comparative recognition
  - ◆ Gives microscopic morphology
- Confocal Microscope
  - ◆ Analytical recognition
  - ◆ Akin to an ultrasound of skin
  - ◆ Gives fuzzy-cellular morphology
- Histopathology
  - ◆ Gives cellular morphology

26

---

---

---

---

---

---

---

## Confocal microscope



27

---

---

---

---

---

---

---

## More of the Why

- Aids in early detection of skin cancers
  - ◆ Melanoma
  - ◆ BCC
  - ◆ SCC
- Early Detection
  - ◆ Decreases
    - Mortality
    - Morbidity
    - Healthcare Costs
- Non-invasive technique based on pattern recognition
- Increases our sensitivity & specificity

28

---

---

---

---

---

---

---

## More of the Why

- Helps to determine where to biopsy
- Helps to discern if Malignant Melanoma is present
- Minimizes the frequency of removing benign lesions
- Maximizes our diagnostic accuracy
- Manages patient's angst

29

---

---

---

---

---

---

---

## Benign to Malignant Ratio

- Improved diagnostic accuracy after a 1-2 year "learning period"
- In one study:
  - ◆ Baseline: 13.75
  - ◆ Dermoscopy Year 1: 22.5
  - ◆ Dermoscopy Year 2: 7.86

Source: Terushkin V, et al. (2011) Arch Dermatol 146(3):343-344

30

---

---

---

---

---

---

---

## Specificity & Sensitivity

- If you only examine lesions that clinically concern you, then dermoscopy only improves your **specificity**.
- If you examine lesions that do not clinically concern you, dermoscopy will improve your **sensitivity**

31

---

---

---

---

---

---

---



32

---

---

---

---

---

---

---

## Dermoscopy in General Dermatology

- Classic: tumors and nevi
- Hair Disorders (Trichoscopy)
- Infections and Infestations (Entomodermoscopy)
- Inflammatory (Inflammoscopy)
- Nail fold capillaries (Capillaroscopy)
- Treatment

33

---

---

---

---

---

---

---

## Infections & Infestations

- Tinea Nigra
- Molluscum contagiosum
- Warts (general and genital)
- Scabies (burrows and mites)
- Lice
- Use a glass slide, baggie, or disposable covers now available to protect device and pts

34

---

---

---

---

---

---

---

## Scabies



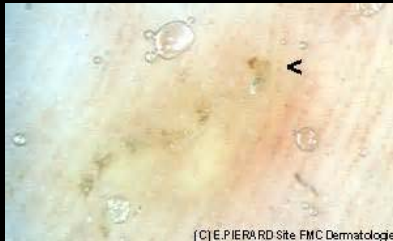

35

---

---

---

---

---

---

---

## Inflammoscopy

- Psoriasis
- Dermatitis
- Lichen Planus
- Pityriasis rosea
- Discoid Lupus Erythematosus

36

---

---

---

---

---

---

---

## Hair Disorders

- Non-Scarring Alopecias
- Scarring Alopecias

37

---

---

---

---

---

---

---

## Types of Dermoscopy

- Non – polarized (Conventional)
- Polarized non contact
- Polarized contact

38

---

---

---

---

---

---

---

## Non-Polarized Dermoscopy

- Contact + Liquid interface
- Superficial layers
- Comedo like openings will be more conspicuous
- Milia - like cysts visible only with NPD
- Superficial blue-White Veils  
(due to orthokeratosis)

39

---

---

---

---

---

---

---

## Polarized Dermoscopy



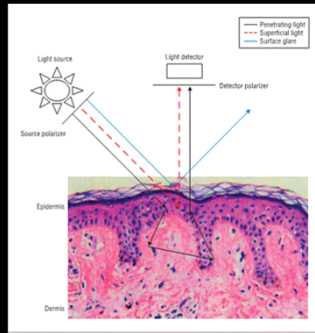

Source: Polarized and Nonpolarized Dermoscopy  
The Explanation for Observed Differences  
Yan Pan, BMedSc, et al  
Arch Dermatol. 2008; 144(8):828-829

40

---

---

---

---

---

---

---

---

## Polarized Dermoscopy

- Contact or non-contact
- Deep layers of epidermis and papillary dermis
  - ◆ White color more conspicuous
  - ◆ Pink and red colors more conspicuous
  - ◆ Blue-gray ovoid nests/globules
  - ◆ Granularity
  - ◆ Crystalline structures

41

---

---

---

---

---

---

---

---

### Non-Polarized Contact

- Superficial structures
- (Like milium-like cysts in SK's)
- Blue-White Veil is more conspicuous
- Steel-blue color in blue nevus will be more homogenous

### Polarized Non-contact

- Deeper layers + vasculature
- More vascular blush
- White shiny areas
- (crystalline lines in melanoma + rosettes in SCC)

42

---

---

---

---

---

---

---

---

## The Blink Sign

- Toggling between Polarized and Non Polarized light source
- Highlights specific structures due to differences in depths imaged
- Unveils crystalline structures

Article by Ralph Braun, MD, et al in Arch Dermatol 2011;147:520

43

---

---

---

---

---

---

---

---

## Contact Dermoscopy

- Alcohol
- Gel
  - ◆ Preferred for nail evaluation
- Water
- Mineral oil
- Hand sanitizer
- Take care not to press too hard!

44

---

---

---

---

---

---

---

---



Segovia, Spain

45

---

---

---

---

---

---

---

---



## Take Pictures of Your Images!

- Connection kits for iPhones, iPads, etc.
- Before biopsy or excision
- Confirm diagnosis after path report received
- Accelerates learning
- Up-load them

46

---

---

---

---

---

---

---

## Take Pictures of Your Images!



47

---

---

---

---

---

---

---

## Usatine's Tips for Storage and Retrieval

- Label photo with name of diagnosis
- Picasa = free program from Google
- Don't use patient names or MRN's on files
- Find photo by date

48

---

---

---

---

---

---

---



---

---

---

---

---

---

---

---

## Pattern Recognition



50

---

---

---

---

---

---

---

---



51

---

---

---

---

---

---

---

---



52

---

---

---

---

---

---

---

---



53

---

---

---

---

---

---

---

---

## Two Step Algorithm:

Differentiating melanocytic from  
nonmelanocytic lesions

54

---

---

---

---

---

---

---

---

## Analytical Analysis

- Presence or absence of specific colors and structures
- Structure morphology
  - ◆ Typical/regular vs atypical/irregular
- Color and structure distribution

55

---

---

---

---

---

---

---

Step sectioning  
< 2% of the lesion is evaluated



Source: imgarcade.com

56

---

---

---

---

---

---

---

## Dermoscopy Colors

- Melanin
  - ◆ Main chromophore in pigmented skin lesions
  - ◆ Depends on anatomic location and concentration in the skin
    - Will range from black to blue, even gray
    - Can be Light brown to dark brown
- Hemoglobin
  - ◆ Red blood cells
  - ◆ Pink to red colors
- Collagen Fibers
  - ◆ Found in dermis
  - ◆ White in color

57

---

---

---

---

---

---

---

## Dermoscopy Structures

- Pigment network
  - ◆ Reticulation
    - ★ Grid-like or honeycomb pattern consisting of intersecting pigmented lines and hypopigmented holes
  - ◆ Typical
    - ★ With few exceptions = Nevi
  - ◆ Atypical
    - ★ Melanoma and dysplastic nevi

58

---

---

---

---

---

---

---

---

### Benign Nevi Patterns



59

---

---

---

---

---

---

---

---

### Melanoma Specific Structures

	OR
Atypical network, including angulated lines	1.1 - 9
Negative pigment network	1.8
Streaks (pseudopods & radial streaming)	1.6 - 5.8
Atypical dots and/or globules	2.9 - 4.8
Off-centered blotch	4.1 - 4.9
Peripheral tan structureless areas	2.8 - 2.9
Blue-white veil overlying raised areas	2.5 - 13
Regression structures • Blue-white veil overlying macular areas, scar-like areas and/or peeping	3.1 - 18.3
Atypical vascular structures • Dotted, serpentine, corkscrew, and polymorphous vessels (>1 morphology), milium-red areas, red globules	1.5 - 7.4
Shiny white lines (Crystalline structures)	9.7

60

---

---

---

---

---

---

---

---

## Evaluating Melanocytic Lesions With Dermoscopy:



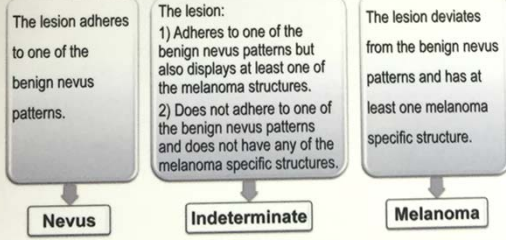

Concept and design by Natalia Jaimes, MD and Ashfaq A. Marghoob, MD  
Step 2: Nevus vs. Melanoma      Card 2-Back

61

---

---

---

---

---

---

---

---

---

---



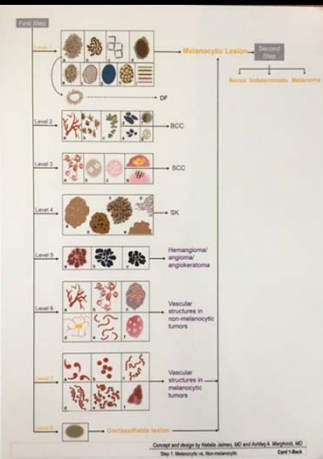

Concept and design by Natalia Jaimes, MD and Ashfaq A. Marghoob, MD  
Step 1: Melanocytic Lesions

62

---

---

---

---

---

---

---

---

---

---

## Pigment network



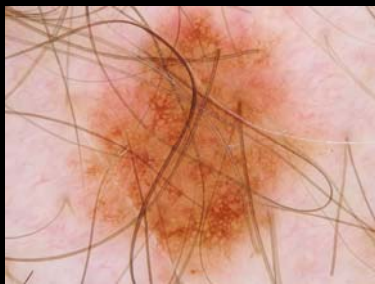

63

---

---

---

---

---

---

---

---

---

---

## Pigment network



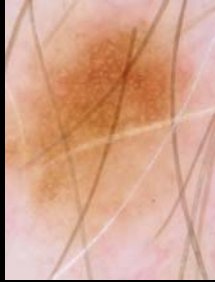

64

---

---

---

---

---

---

---

## Dermoscopy Structures

- Pseudonetwork
  - ◆ Can be found in melanocytic and non-melanocytic pigmented lesions of the face

65

---

---

---

---

---

---

---

## Pseudonetwork



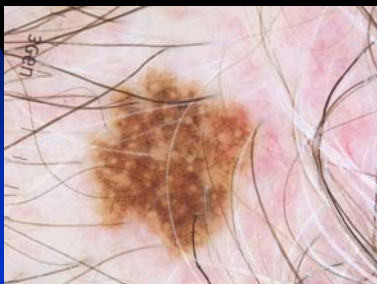

66

---

---

---

---

---

---

---

## Dermoscopy Structures

- Structureless Areas
  - ◆ Usually hypopigmented compared with surrounding lesion but not in comparison to surrounding normal skin
  - ◆ In nevi
    - ✦ found within the nevus
  - ◆ In melanoma,
    - ✦ Usually found at periphery of lesion

67

---

---

---

---

---

---

---

### Tan to brown structureless areas

#### Typical

Brown structureless area towards center of lesion



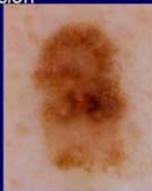

#### Atypical

Brown structureless area(s) at periphery of lesion



Source: [ida.dermoscopy-ida.org](http://ida.dermoscopy-ida.org)

68

---

---

---

---

---

---

---

## Dermoscopy Structures

- Blotches
  - ◆ Dark brown to black
  - ◆ Usually homogenous
  - ◆ Obscures visualization of underlying structures
- Nevi
  - ◆ Homogenous and central
- Melanoma
  - ◆ Heterogenous, multiple hues
  - ◆ Located off center

69

---

---

---

---

---


---

---




### Structureless area vs Blotch

A **BLOTCH** is a hyperpigmented structureless area occupying at least 10% of the surface area



A **STRUCTURELESS AREA** is a hypopigmented area devoid of any dermoscopic structures and occupying at least 10% of the surface area



70

[uda.dermoscopy-ids.org](http://uda.dermoscopy-ids.org)

---

---

---

---

---

---

---

---

### Dermoscopy Structures

- Dots
  - ◆ < 0.1mm in diameter
  - ◆ Black, brown, gray, bluish
  - ◆ Nevi
    - ✦ Located toward center of lesion
    - ✦ Can overlie the network lines
  - ◆ Melanoma
    - ✦ not associated with network
    - ✦ Located in periphery of lesion

71

---

---

---

---

---

---

---

---

### Dermoscopy Structures

- Peppering/Granularity
- Blue-White Veil over flat areas
  - ◆ Tiny blue-gray granules
  - ◆ Can be a sign of regression
  - ◆ Can be seen in melanocytic and non-melanocytic lesions
- ◆ Nevi
  - ✦ Area usually < 10% of whole surface area
- ◆ Melanoma
  - ✦ Area tends to encompass > 50% of the surface area

72

---

---

---

---

---

---

---

---

## Dots and Peppering



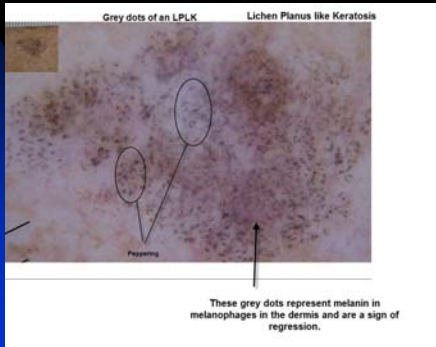

Source: Dermoscopy.madesimple.blogspot.com.au

73

---

---

---

---

---

---

---

---

## Dermoscopy Structures

- Globules
  - ◆ > 0.1mm; round to oval structures
  - ◆ Brown, black, blue-gray or red
- ◆ Nevi
  - ✦ Similar size, shape and color
  - ✦ Symmetric distribution
- ◆ Melanoma
  - ✦ Different shape, size, color
  - ✦ Random distribution

74

---

---

---

---

---

---

---

---

## Globules



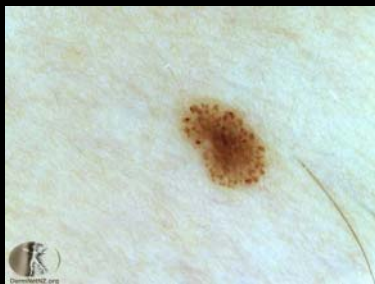

75

---

---

---

---

---

---

---

---

## Dermoscopic Structures

### ■ Streaks

- ◆ Radially arranged, linear projections of dark pigment at periphery of lesion
- ◆ Emanate from tumor and radiate towards normal skin
- ◆ Brown to black
- ◆ Spitz Nevus
  - ◆ Arranged circumferentially around the entire perimeter of the lesion
- ◆ Melanoma
  - ◆ Located focally at the perimeter

76

---

---

---

---

---

---

---

### Pigmented lesion with radial streaming and regression



77

---

---

---

---

---

---

---

## Spitz Nevus



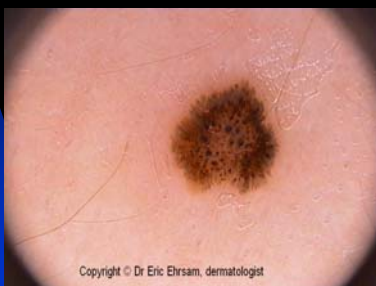

Copyright © Dr Eric Ehrsam, dermatologist

78

---

---

---

---

---

---

---

## Dermoscopic Structures

- Negative pigment network
  - Serpiginous interconnecting hypopigmented lines that surround irregularly shaped brown structures
  - Resemble elongated and curvilinear globular structures
- saudades
- May be seen in congenital nevi
- Most likely associated with Spitz nevi and Melanoma

79

---

---

---

---

---

---

---

## negative pigment network



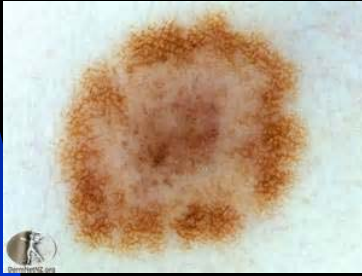

80

---

---

---

---

---

---

---

## Atypical Pigment Network



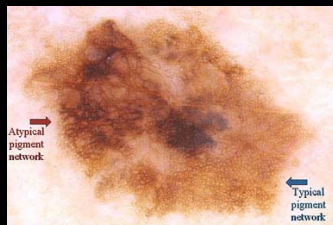

© DS Medica S.r.l.

81

---

---

---

---

---

---

---

## Dermoscopic Structures

- Chrysalis/crystalline
  - ◆ White shiny linear streaks
  - ◆ Seen only with polarized dermoscopy
  - ◆ Oriented parallel and sometimes perpendicular to each other
- Scars
- Dermatofibromas
- BCC
- Lichen-planus like keratosis
- Melanomas
- Spitz nevi

82

---

---

---

---

---

---

---



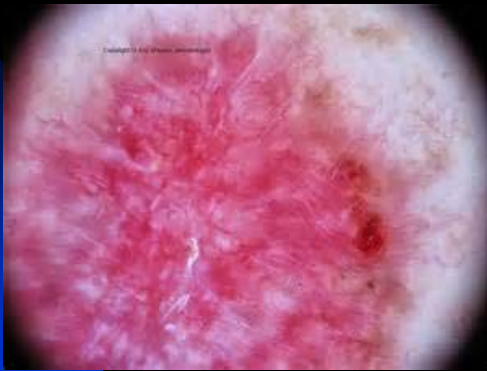

83

---

---

---

---

---

---

---

## Chrysalis/crystalline



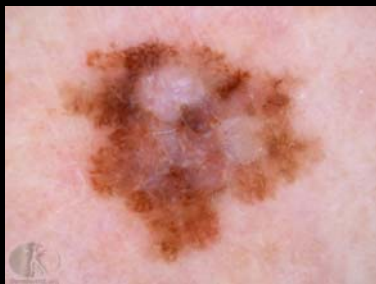

84

---

---

---

---

---

---

---

## Crysalis structures



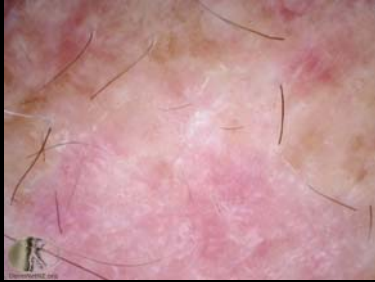

85

---

---

---

---

---

---

---

---

## Dermatofibroma



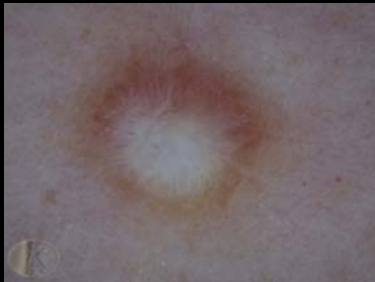

Source: Dermnetnz.org

86

---

---

---

---

---

---

---

---

## Dermoscopic Structures

- Regression structures
  - ◆ Blue-White Veil over **flat/macular** areas
    - ✦ White scar-like depigmentation
    - ✦ Often combined with or adjacent to blue-gray areas or peppering
    - ✦ Lighter than surrounding skin
    - ✦ Appears shiny white w/ polarized dermoscopy
  - ◆ Melanoma
  - ◆ Less commonly, nevi and lichen-planus like keratosis

87

---

---

---

---

---

---

---

---

## Blue Gray Veil Melanoma



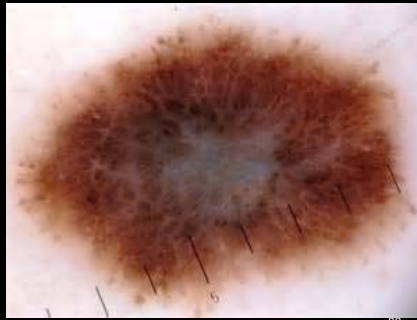

Source: dermoscopy.wordpress.com

88

---

---

---

---

---

---

---

---

## Blue Gray Veil



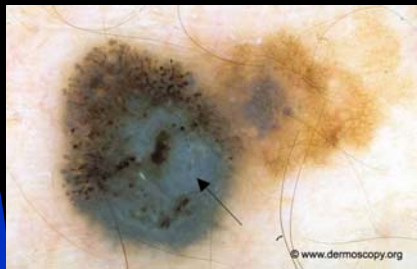

© www.dermoscopy.org

89

---

---

---

---

---

---

---

---

## Dermoscopic Structures

- Regression Structures
  - ◆ Blue-White Veil over palpable/raised areas
  - ◆ Irregular, confluent blue pigmentation
  - ◆ Overlying white "ground glass" haze
- ◆ Nevus
  - ✦ Homogenous
  - ✦ White hue
  - ✦ Located in center of lesion
- ◆ Melanoma
  - ✦ Heterogeneous
  - ✦ Prominent
  - ✦ Asymmetrical

90

---

---

---

---

---

---

---

---

## Blue Gray Veil, Irregular Globules, Pseudolacunae



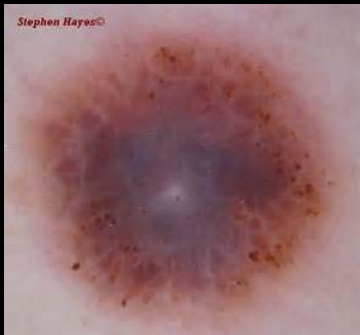

---

---

---

---

---

---

---

---



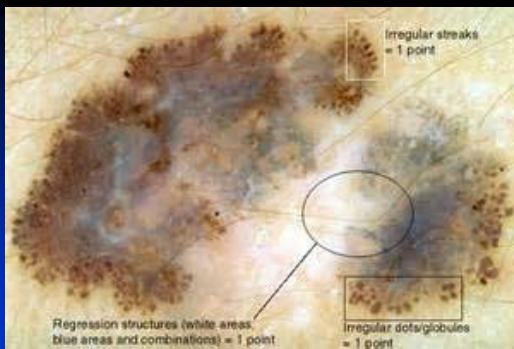

---

---

---

---

---

---

---

---

## Blue Nevus



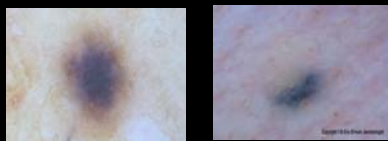

---

---

---

---

---

---

---

---





94

---

---

---

---

---

---

---

## Dermoscopic Structures

- Vascular Structures
  - ◆ Pink hue (milky red areas)
  - ◆ Isolated blood vessels with varying morphologies

95

---

---

---

---

---

---

---

- The vascular pattern may be quite distinctive and allow diagnosis of a pink skin lesion, in the absence of pigmentation or dermoscopic structures.
- If using a contact dermoscope, take care not to press down on pink lesions, which will exsanguinate the vessels and make diagnosis more difficult.

96

---

---

---

---

---

---

---

## Arborizing Vessels



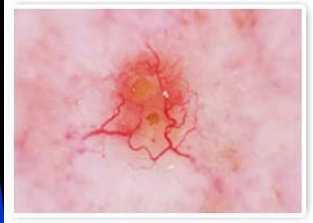

Source: [www.melanomaclinic.com.au](http://www.melanomaclinic.com.au)

97

---

---

---

---

---

---

---

---



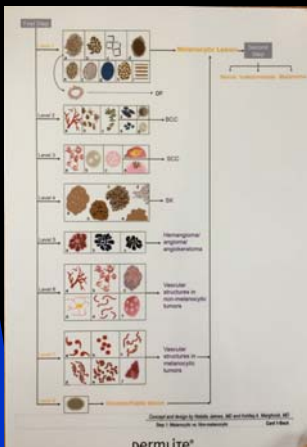

98

---

---

---

---

---

---

---

---

## Vessel Morphology

Amelanocytic Melanoma	Dotted or atypical or corkscrew or pink bluish or polymorphic vessels
Benign Melanocytic Nevus	Comma-shaped vessels
SK	Hairpin vessels, with white halo
BCC	Irreg. arborizing vessels
SCC in situ	Focal grouped glomerular vessels
Hemangiomas	Uniform red, blue or purple vessels
Telangiectasias	Dilated linear & branched vessels
Hemorrhage	Red-blue lacunes w/n tumor
Psoriasis	Uniform globular vessels

Adapted from [dermnetz.org](http://dermnetz.org)

99

---

---

---

---

---

---

---

---

Deb's notes to self:

Polymorphic vessels = BAD

Vessels as dots = SCC

Glomerular vessels and scale = SCC

If you see PINK, stop and think

100

---

---

---

---

---

---

---

Focal Glomerular Vessels  
SCC in situ



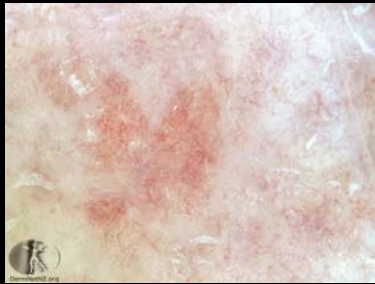

101

---

---

---

---

---

---

---

Pink Blush Amelanocytic Melanoma



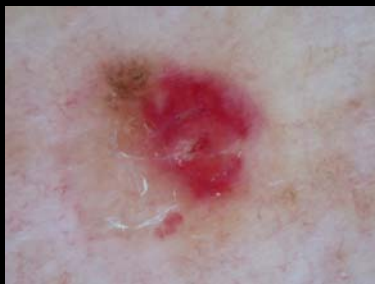

Source: DermnetNZ.org

102

---

---

---

---

---

---

---

## Telangiectasias



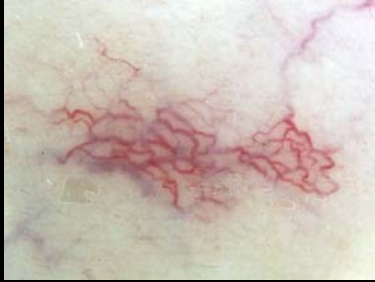

Source: DermnetNZ.org

103

---

---

---

---

---

---

---

## Dermoscopic Structures

- Milia – Like Cysts
  - ◆ Round whitish or yellowish structures
  - ◆ Shine brightly under nonpolarized dermoscopy

104

---

---

---

---

---

---

---

## Seborrheic Keratosis



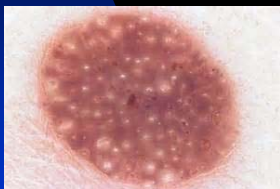

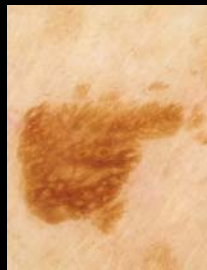

Source: www.dermoscopy.org

105

---

---

---

---

---

---

---

## Dermoscopic Structures

- Comedo-like openings
  - ◆ Blackhead-like plugs on surface of lesion
  - ◆ Usually associated with SK's

106

---

---

---

---

---

---

---



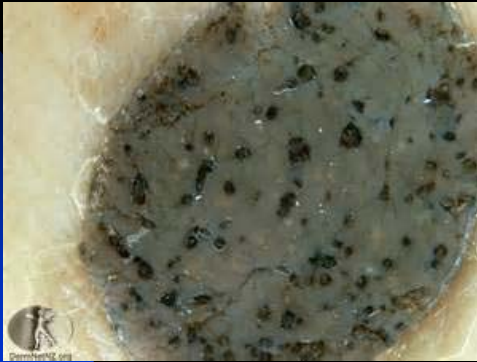

107

---

---

---

---

---

---

---

## Dermoscopic Structures

- Ridges and fissures
  - ◆ Cerebriform surface
    - ★ Gyri (ridges)
    - ★ Sulci (fissures)
  - ◆ Associated with SK's

108

---

---

---

---

---

---

---

## SK fissure-like



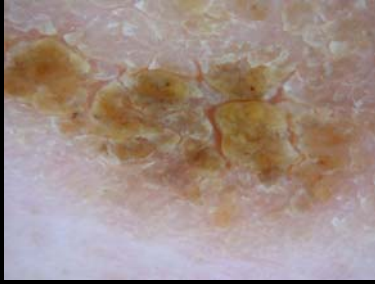

Source: dermatnetnz.org

109

---

---

---

---

---

---

---

---



110

---

---

---

---

---

---

---

---

## Dermoscopic Structures

- Fingerprint – like structures
  - ◆ Thin light brown lines that do not interconnect to form a meshwork pattern
  - ◆ Feature of lentigo or early SK

111

---

---

---

---

---

---

---

---

## SK fingerprints



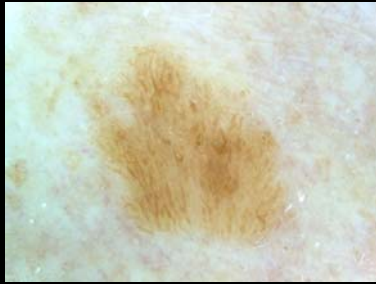

Source: dermnetnz.org

112

---

---

---

---

---

---

---

## SK fat fingers



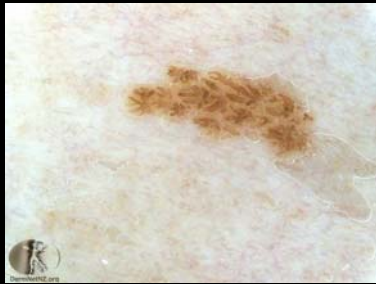

113

---

---

---

---

---

---

---



114

---

---

---

---

---

---

---

## Dermoscopic Structure

- Moth – eaten border
  - ◆ Concave invaginations of lesion border
  - ◆ Associated with solar lentigo

115

---

---

---

---

---

---

---

## Solar Lentigo



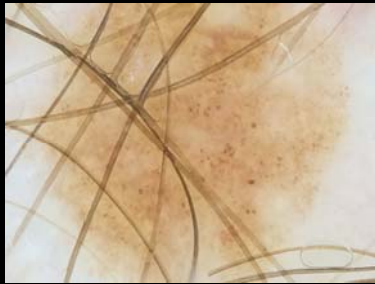

116

---

---

---

---

---

---

---

## Solar Lentigo



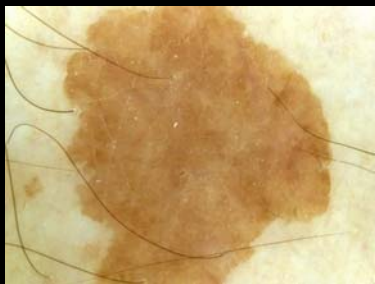

Source: dermnetnz.org

117

---

---

---

---

---

---

---





118

---

---

---

---

---

---

---

---

## Congenital Nevus

119

---

---

---

---

---

---

---

---



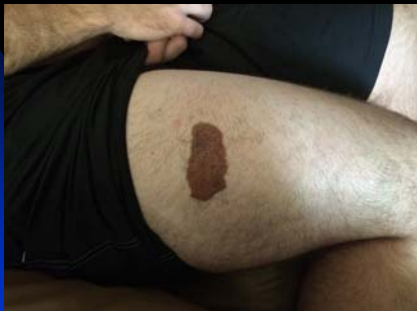

120

---

---

---

---

---

---

---

---



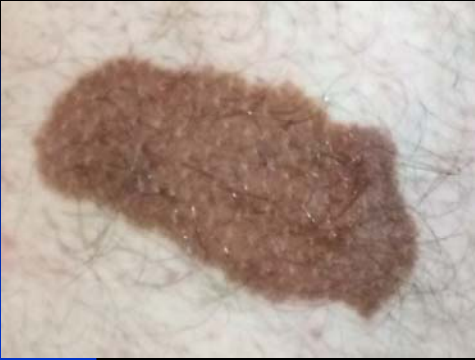

121

---

---

---

---

---

---

---

---



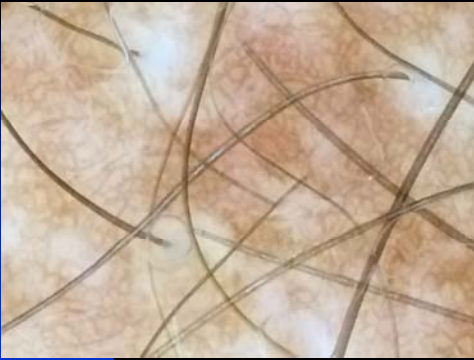

122

---

---

---

---

---

---

---

---



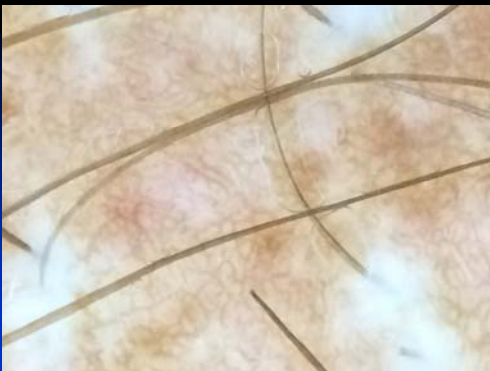

123

---

---

---

---

---

---

---

---



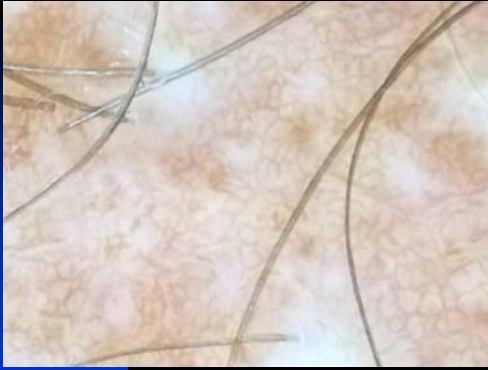

124

---

---

---

---

---

---

---

---

## Dermoscopic Structures

- Leaf – like areas
  - ◆ Brown to gray-blue discrete bulbous structures
  - ◆ Create shapes that resemble leaves
  - ◆ Highly specific for BCC

125

---

---

---

---

---

---

---

---



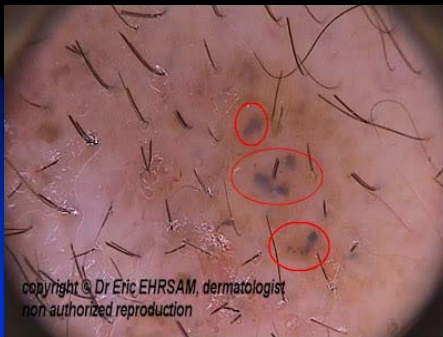

copyright © Dr Eric EHRSAM, dermatologist  
non authorized reproduction

126

---

---

---

---

---

---

---

---

## Dermoscopic Structures

- Spoke – wheel – like structures
  - ◆ Well circumscribed brown to gray-blue-brown radial projections meeting at a darker brown central hub
  - ◆ Highly specific for BCC

127

---

---

---

---

---

---

---



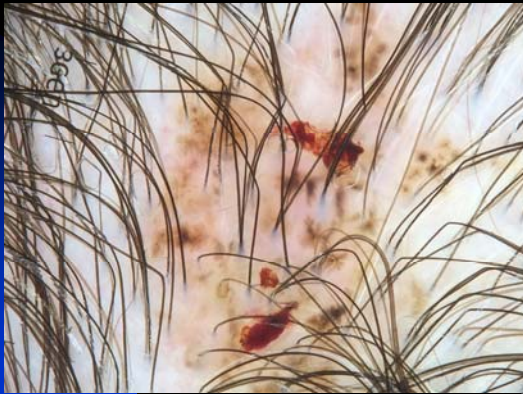

128

---

---

---

---

---

---

---

## BCC look alike



129

---

---

---

---

---

---

---

## Dermoscopic Structures

- Large blue-gray ovoid nests
  - ◆ Large, well circumscribed areas
  - ◆ Larger than globules
  - ◆ In the absence of a network, these structures are highly specific for BCC

130

---

---

---

---

---

---

---

## Large Blue Gray Ovoid Nests



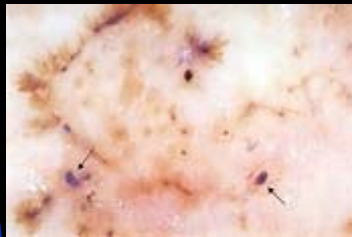

Source: dermnetnz.org

131

---

---

---

---

---

---

---

## Large Blue Gray Ovoid Nests



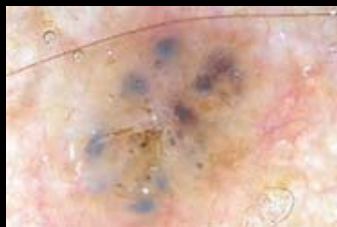

Source: dermnetnz.org

132

---

---

---

---

---

---

---

## Dermoscopic Structures

- Multiple blue-gray non-aggregated globules
  - ◆ Round
  - ◆ Well-circumscribed structures
  - ◆ Resemble small ovoid nests
- In absence of a pigment network, suggests BCC

133

---

---

---

---

---

---

---

## Multiple Blue Gray Non Aggregated Globules



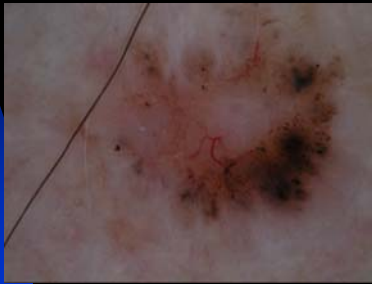

Source: DermNet NZ

134

---

---

---

---

---

---

---

## Dermoscopic Structures

- Lacunae
  - ◆ Red, maroon, or black lagoons
  - ◆ Seen in angiomas and angiokeratomas

135

---

---

---

---

---

---

---

## Hemangioma



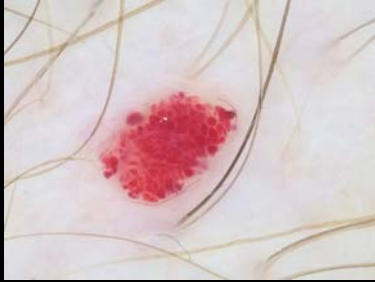

136

---

---

---

---

---

---

---

## Dermoscopy Structures

- Rosettes
  - ◆ White 4 leafed clover-shaped structures
  - ◆ Only w/ polarized light dermoscopy
- Suspect SCC

137

---

---

---

---

---

---

---

## SCC w/ rosettes



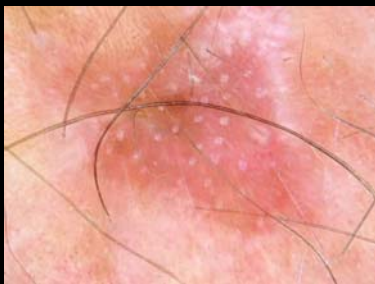

138

---

---

---

---

---

---

---

## SCC in situ Rosettes



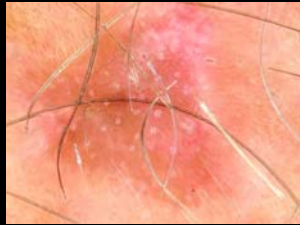

139

---

---

---

---

---

---

---



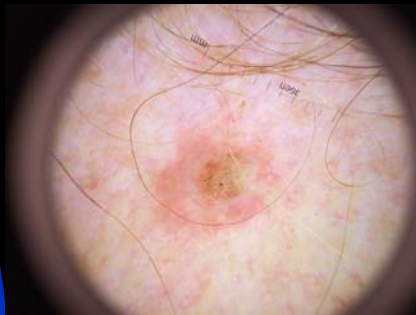

140

---

---

---

---

---

---

---



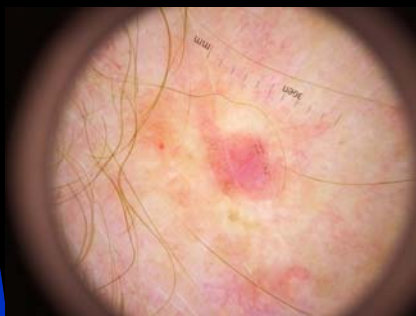

141

---

---

---

---

---

---

---





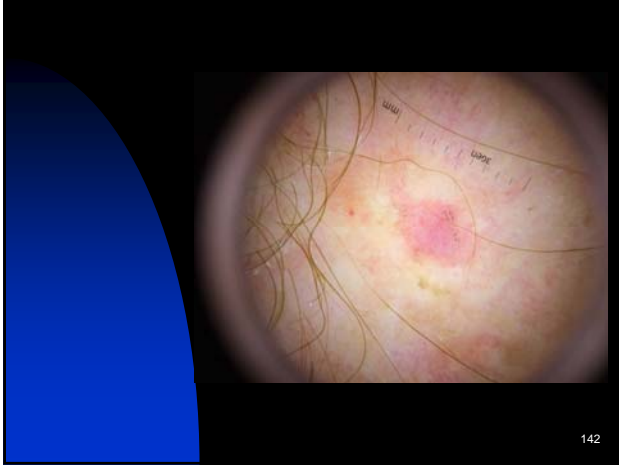

---

---

---

---

---

---

---

---



---

---

---

---

---

---

---

---



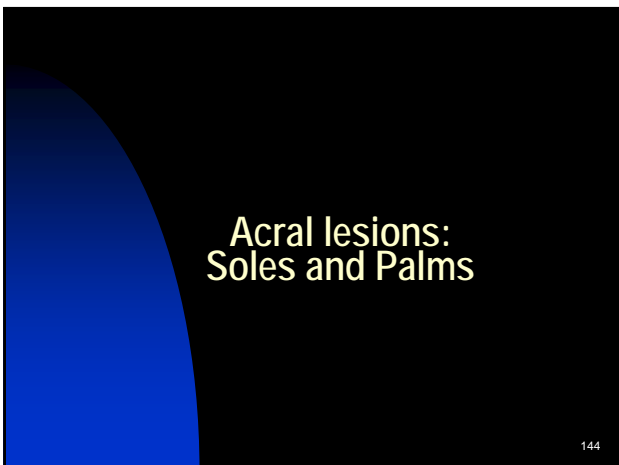

---

---

---

---

---

---

---

---

## Lattice Pattern



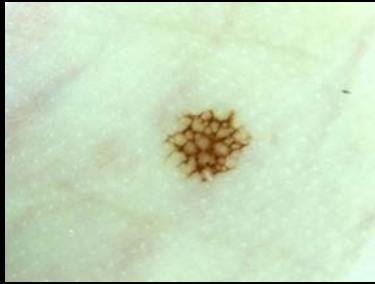

Source: Dermnetnz.org

145

---

---

---

---

---

---

---

---

## Lattice pattern



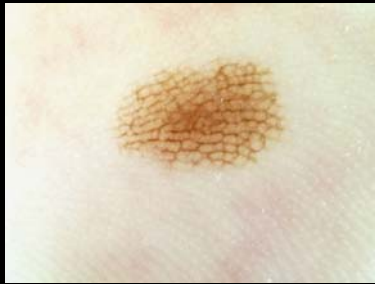

Source: Dermnetnz.org

146

---

---

---

---

---

---

---

---

## Parallel Furrow Pattern



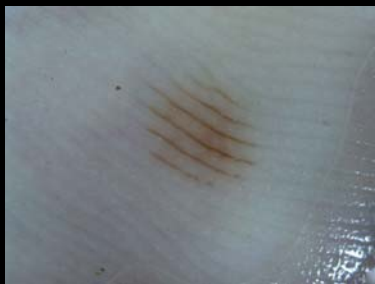

Source: Dermnetnz.org

147

---

---

---

---

---

---

---

---

## Fibrillar Pattern



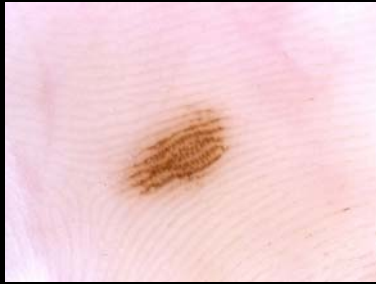

Source: Dermnetnz.org

148

---

---

---

---

---

---

---

---



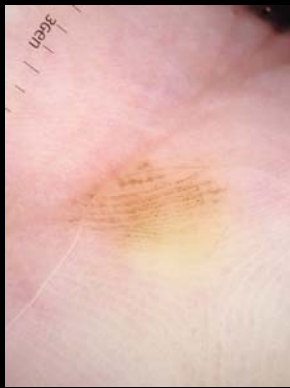

149

---

---

---

---

---

---

---

---



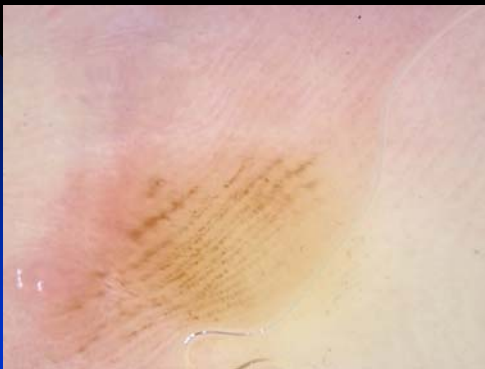

150

---

---

---

---

---

---

---

---

## Fibrillar pattern



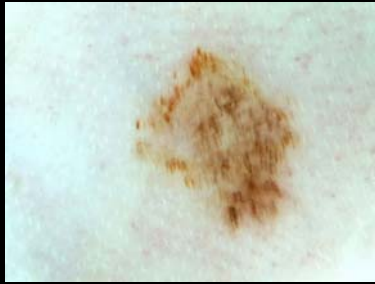

Source: Dermnetnz.org

151

---

---

---

---

---

---

---

## Fibrillar pattern dysplastic nevus sole



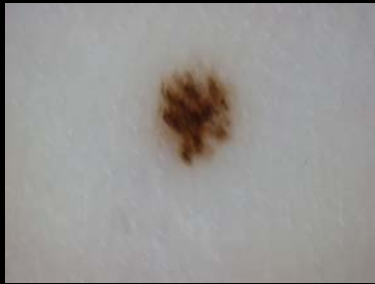

Source: Dermnetnz.org

152

---

---

---

---

---

---

---

## Mixed pattern



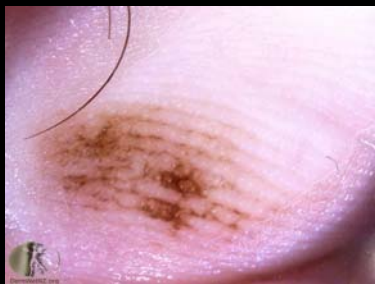

153

---

---

---

---

---

---

---

## Parallel ridge pattern melanoma



Source: Dermnetnz.org

154

---

---

---

---

---

---

---

---



155

---

---

---

---

---

---

---

---



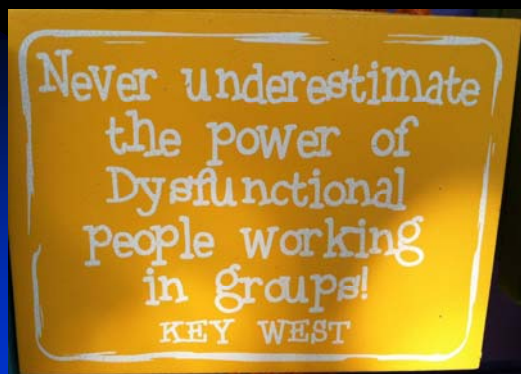

156

---

---

---

---

---

---

---

---