

Left Flank Pain

Thomas M. Nappe DO

Lehigh Valley Health Network, Thomas_M.Nappe@lvhn.org

Shawn M. Quinn DO

Lehigh Valley Health Network, Shawn_M.Quinn@lvhn.org

Follow this and additional works at: <http://scholarlyworks.lvhn.org/emergency-medicine>



Part of the [Emergency Medicine Commons](#)

Published In/Presented At

Nappe, T. M., Quinn, S. M. (2015). Left Flank Pain. *Western Journal of Emergency Medicine: Integrating Emergency Care with Population Health*, 16(2). Retrieved from <http://escholarship.org/uc/item/81j5n7pg>

This Article is brought to you for free and open access by LVHN Scholarly Works. It has been accepted for inclusion in LVHN Scholarly Works by an authorized administrator. For more information, please contact LibraryServices@lvhn.org.



Peer Reviewed

Title:

Left Flank Pain

Journal Issue:

[Western Journal of Emergency Medicine: Integrating Emergency Care with Population Health, 16\(2\)](#)

Author:

[Nappe, Thomas M.](#), Lehigh Valley Hospital, Department of Emergency Medicine, Allentown, Pennsylvania

[Quinn, Shawn M.](#), Lehigh Valley Hospital, Department of Emergency Medicine, Allentown, Pennsylvania

Publication Date:

2015

Permalink:

<http://escholarship.org/uc/item/81j5n7pg>

Author Bio:

Resident Emergency Medicine Physician

Emergency Medicine Physician and Residency Program Co-Director

Keywords:

flank pain, pulmonary, sequestration

Local Identifier:

uciem_westjem_25076

Abstract:

N/A

Supporting material:

Figure 1. CT image of thorax with pulmonary sequestration present at left base.

Figure 2. Angiography showing arterial blood supply to pulmonary sequestration with abrupt lack of flow due to torsion.

Copyright Information:



eScholarship
University of California

eScholarship provides open access, scholarly publishing services to the University of California and delivers a dynamic research platform to scholars worldwide.

Copyright 2015 by the article author(s). This work is made available under the terms of the Creative Commons Attribution 4.0 International license, <http://creativecommons.org/licenses/by/4.0/>



eScholarship
University of California

eScholarship provides open access, scholarly publishing services to the University of California and delivers a dynamic research platform to scholars worldwide.

Left Flank Pain

Thomas M. Nappe, DO
Shawn M. Quinn, DO

Lehigh Valley Hospital, Department of Emergency Medicine, Allentown, Pennsylvania

Section Editor: Sean O. Henderson, MD

Submission history: Submitted December 16, 2014; Accepted January 13, 2015

Electronically published February 26, 2015

Full text available through open access at http://escholarship.org/uc/uciem_westjem

DOI: 10.5811/westjem.2015.1.25076

[West J Emerg Med. 2015;16(2):314–315.]

An 18-year-old female presented to the emergency department with three days of worsening left flank pain. Past medical history included asymptomatic bacteriuria. She denied prior similar episodes or inciting events, and was currently being treated with trimethoprim sulfamethoxazole by an urgent care center for a urinary tract infection, although she denied having any urinary symptoms. Upon evaluation, she was found to be in severe pain, refractory to multiple doses of opioids. Her examination revealed fever, mild tachycardia and tachypnea, and clear lungs, with significant tenderness to palpation on her left flank. Initial laboratory evaluation showed a leukocytosis and bacteriuria.

A computed tomography of the abdomen and pelvis was ordered with intravenous contrast to rule out pyelonephritis and infected renal calculus. It revealed Figure 1, which shows

an inflamed pulmonary sequestration in the posteromedial left lung base, with a surrounding pleural effusion. An independent arterial blood supply branching off of the descending thoracic aorta was later confirmed with angiography, shown in Figure 2, which further revealed infarction secondary to torsion.

A pulmonary sequestration is a congenital malformation of independent, nonfunctioning, pulmonary tissue that does not communicate with the tracheobronchial tree and often has its own independent systemic blood supply.¹⁻⁴ Both the location and associated effusion in this image indicate an extralobular pulmonary sequestration, which is defined by the presence of its own pleura.^{1,2,5} Presentation can occur at various ages and can include recurrent pneumonia, hemoptysis and pain, and persistent or severe symptoms may indicate surgical resection.^{5,6}

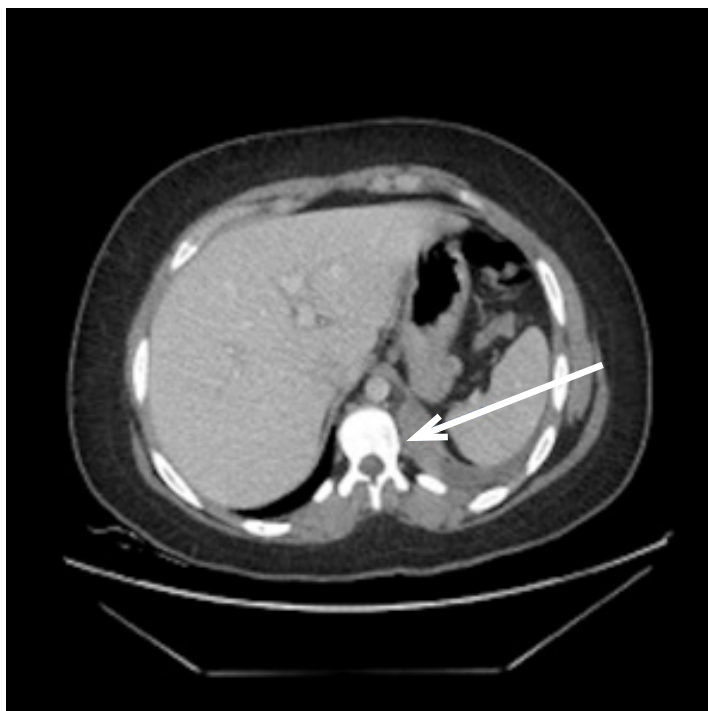

Figure 1. Computed tomography image of thorax with pulmonary sequestration present at left base.



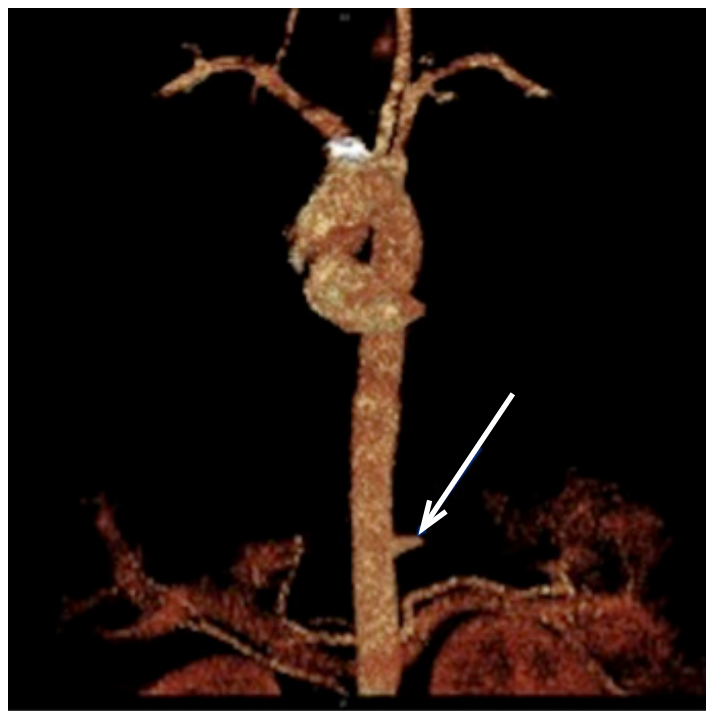

Figure 2. Angiography showing arterial blood supply to pulmonary sequestration with abrupt lack of flow due to torsion.

Address for Correspondence: Lehigh Valley Health Network, LVH-M-5th floor EM Residency Suite, 2545 Schoenersville Rd., Bethlehem, PA 18017. Email: Thoms_M.Nappe@LVHN.org.

Conflicts of Interest: By the *WestJEM* article submission agreement, all authors are required to disclose all affiliations, funding sources and financial or management relationships that could be perceived as potential sources of bias. The authors disclosed none.

REFERENCES

1. Azizkhan RG, Cromblehome TM. Congenital cystic lung disease: contemporary antenatal and postnatal management. *Pediatr Surg Int.* 2008;24:643-57.
2. Nakamura, CT. Pulmonary sequestration. *Radiology Cases in Ped Emerg Med.* Vol 5, Case 14. October, 1996. Available at: <https://www.hawaii.edu/medicine/pediatrics/pemxray/v5c14.html>. Accessed October 27, 2014.
3. Platon A, Poletti PA. Images in clinical medicine. Pulmonary sequestration. *N Eng J Med.* 2005;353:e18.
4. Gupta S, Kim S. Images in clinical medicine. Pulmonary sequestration. *N Eng J Med.* 2013;368:e6.
5. Ruan SY, Yang CY, Yu CJ. Cystic form of pulmonary sequestration. *CMAJ.* 2011;183:1050.
6. Conran RM, Stocker JT. Extralobar sequestration with frequently associated congenital cystic adenomatoid malformation, type 2: report of 50 cases. *Pediatr Dev Pathol.* 1999;(2):454-63.