

Lehigh Valley Health Network LVHN Scholarly Works

Department of Surgery

Successful Long-term Extracorporeal Cardiopulmonary Membrane Oxygenation without Anti-Coagulation

Janissa Nair

Lehigh Valley Health Network, Janissa. Nair@lvhn.org

Dorothea T. Watson DO

Lehigh Valley Health Network, Dorothea_T.Watson@lvhn.org

Rita Pechulis MD, FCCP

Lehigh Valley Health Network, Rita_M.Pechulis@lvhn.org

Nicholas M. Rini PA-C

Lehigh Valley Health Network, Nicholas_M.Rini@lvhn.org

Tim S. Misselbeck MD

Lehigh Valley Health Network, Timothy S.Misselbeck@lvhn.org

See next page for additional authors

Follow this and additional works at: http://scholarlyworks.lvhn.org/surgery

Part of the <u>Cardiology Commons</u>, <u>Circulatory and Respiratory Physiology Commons</u>, <u>Nursing Commons</u>, <u>Other Medical Specialties Commons</u>, and the <u>Surgery Commons</u>

Published In/Presented At

Nair, J., Watson, D., Pechulis, R., Rini, N., Misselbeck, T., Miller, K., & Wu, J. (2013, September 19-22). Successful long-term extracorporeal cardiopulmonary membrane oxygenation without anti-coagulation. Poster presented at: The 24th Annual Extracorporeal Life Support Organization (ELSO) Conference, Philadelphia, PA.

This Poster is brought to you for free and open access by LVHN Scholarly Works. It has been accepted for inclusion in LVHN Scholarly Works by an authorized administrator. For more information, please contact LibraryServices@lvhn.org.

Authors Janissa Nair; Dorothea T. Watson DO; Rita Pechulis MD, FCCP; Nicholas M. Rini PA-C; Tim S. Misselbeck MD; Kenneth Miller RRT; and James K. Wu MD			

Successful Long-term Extracorporeal Cardiopulmonary Membrane Oxygenation without Anti-Coagulation

Janissa Nair¹, Dorothea Watson, DO², Rita Pechulis, MD², Nicholas Rini, PA-C¹, Tim Misselbeck, MD¹, Kenneth Miller, RRT³, James Wu, MD¹ ¹Division of Cardiothoracic Surgery, Department of Surgery, ²Division of Critical Care Medicine, ³Respiratory Care Department, Lehigh Valley Health Network, Allentown, Pennsylvania

Background

Extracorporeal cardiopulmonary membrane oxygenation (ECMO) is a technique becoming more prevalent in critical care situations for refractory Acute Respiratory Distress Syndrome (ARDS). One of the major complications of ECMO is bleeding due to required anticoagulation. We present a case of a 47-year-old male (H1N1) who had significant bleeding complications during ECMO, and anticoagulation was discontinued over a total of 25 days. The patient had a successful recovery.

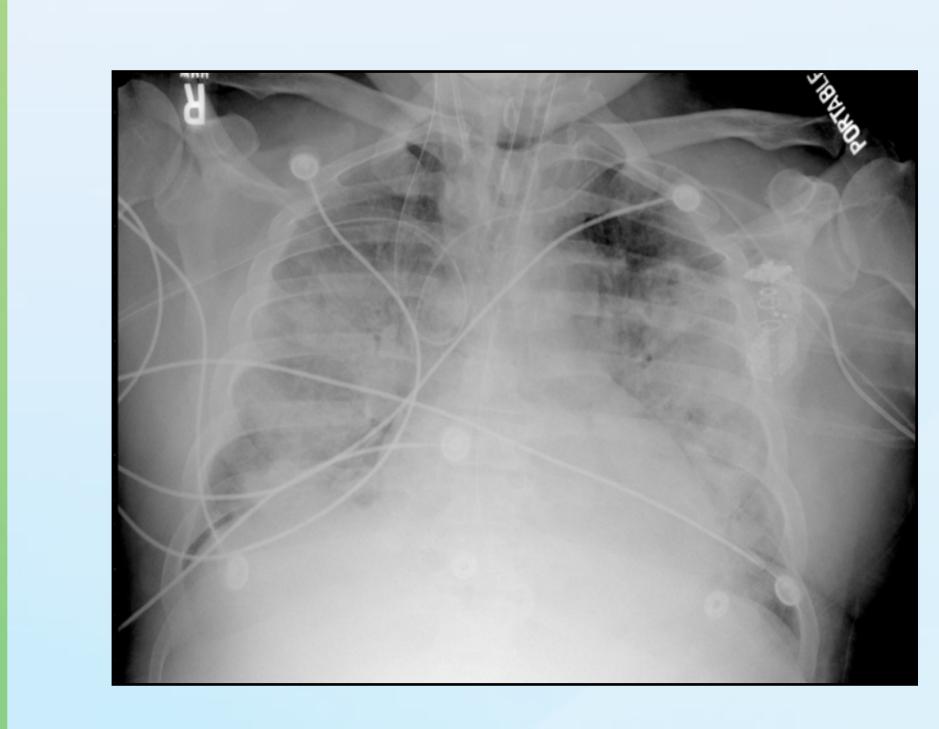

Initial CXR on admission prior to ECMO

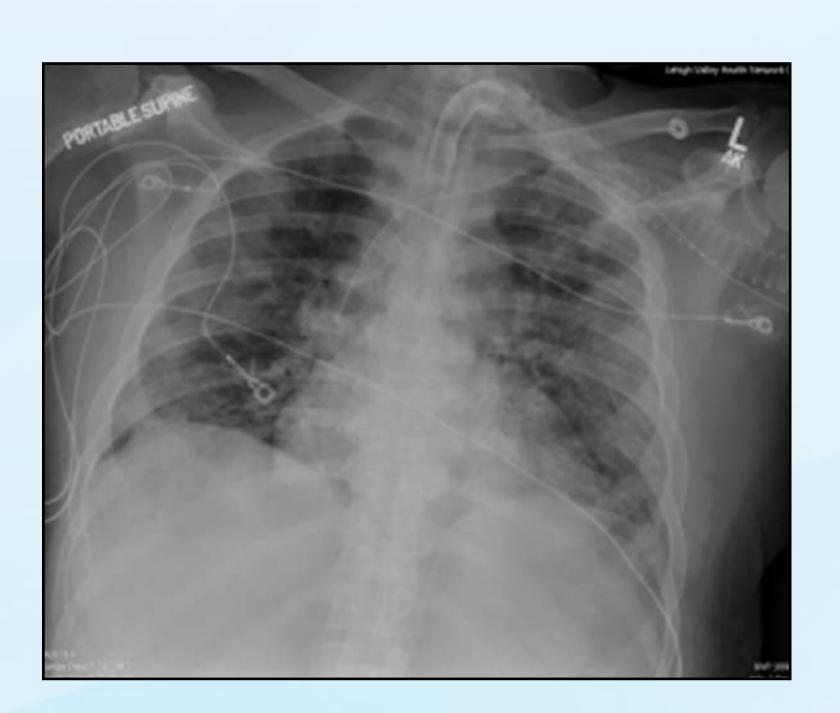

First de-cannulation CXR

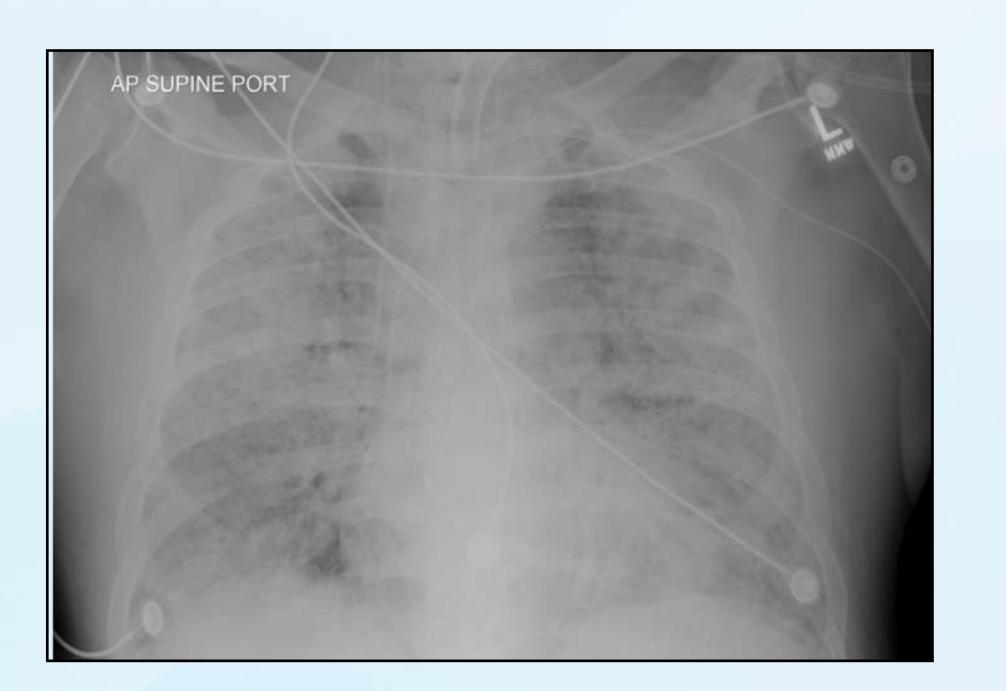

CXR prior to second ECMO

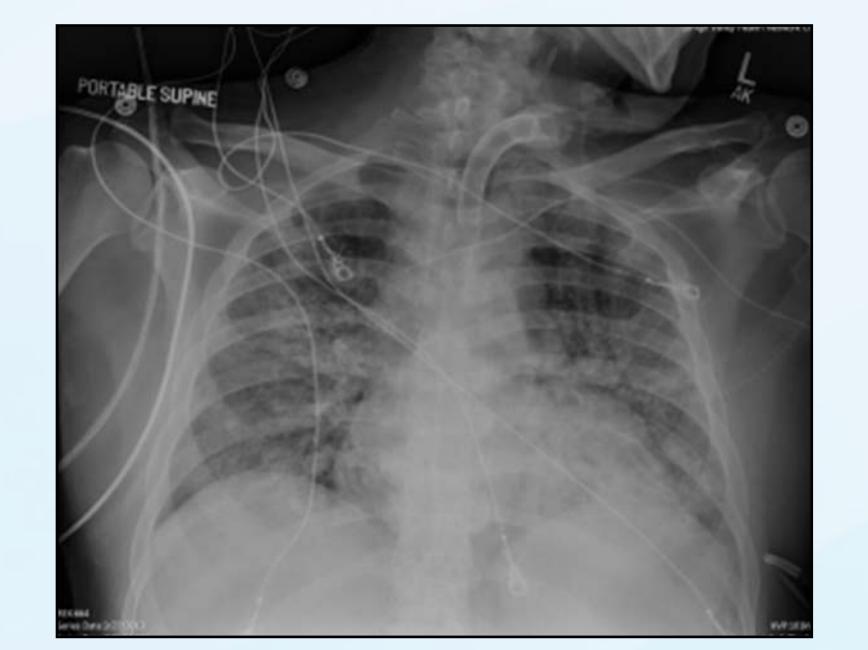

Second de-cannulation CXR

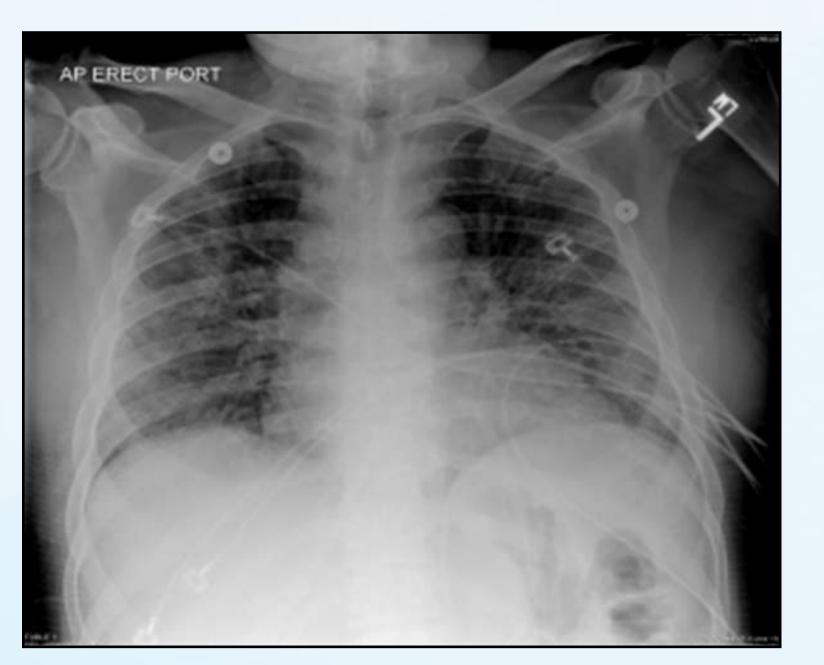

CXR prior to discharge

Pertinent Hospital Events

The patient had severe epistaxis and GI bleeding during the first ECMO run. The heparin was discontinued for 7 days up to the time of decannulation. The patient again developed exacerbation of ARDS requiring ECMO support. This time, anticoagulation was not used for the entire second ECMO run for 18 days. The Avalon dual lumen cannula was free of thrombus upon examination after decannulation each time. The patient did not have any thrombotic or embolic events and has recovered from ARDS.

Timeline of Patient's Hospital Course

Date	Symptoms	Procedure	Heparin/off-Anticoagulation
February 5	H1N1, ARDS, vent-dependent respiratory failure, refractory hypoxemia	Initiate veno-venous RIJ ECMO	Yes
February 12	Severe epistaxis, upper GI bleeds	Bilateral posterior nasal packing, right maxillary artery embolization	Discontinued
February 20	None	De-cannulation of veno-venous ECMO	None/off heparin for 7 days
March 3	Acute decompensation of ARDS	Re-Initiate RIJ veno-venous ECMO	None
March 21	None	De-cannulation of veno-venous ECMO, discharged to rehab	None/off heparin for 18 days

Conclusion

- This case review shows that a moderately long-term veno-venous ECMO can be successful without administering an anti-coagulant.
- In addition, a second ECMO run during the same admission is also feasible.

© 2013 Lehigh Valley Health Network

