

## Case report

# Neurodegeneration with Brain Iron Accumulation: Two Additional Cases with Dystonic Opisthotonus

Sahil Mehta\* &amp; Vivek Lal

Department of Neurology, Post Graduate Institute of Medical Education and Research, Chandigarh, IN

## Abstract

**Background:** Specific phenomenology and pattern of involvement in movement disorders point toward a probable clinical diagnosis. For example, forehead chorea usually suggests Huntington's disease; feeding dystonia suggests neuroacanthocytosis and risus sardonicus is commonly seen in Wilson's disease. Dystonic opisthotonus has been described as a characteristic feature of neurodegeneration with brain iron accumulation (NBIA) related to PANK2 and PLA2G6 mutations.

**Case report:** We describe two additional patients in their 30s with severe extensor truncal dystonia causing opisthotonic posturing in whom evaluation revealed the diagnosis of NBIA confirmed by genetic testing.

**Discussion:** Dystonic opisthotonus may be more common in NBIA than it is reported and its presence especially in a young patient should alert the neurologists to a possibility of probable NBIA.

**Keywords:** Opisthotonus, dystonia, neurodegeneration with brain iron accumulation, secondary, phenomenology, genetics, botulinum toxin

**Citation:** Mehta S, Lal V. Neurodegeneration with brain iron accumulation: Two additional cases with dystonic opisthotonus. Tremor Other Hyperkinet Mov. 2019; 9. doi: 10.7916/tohm.v0.683

\*To whom correspondence should be addressed. E-mail: mehtasahilpgi@gmail.com

**Editor:** Elan D. Louis, Yale University, USA

**Received:** June 14, 2019 **Accepted:** July 24, 2019 **Published:** August 21, 2019

**Copyright** © 2019 Mehta S, Lal V. This is an open-access article distributed under the terms of the Creative Commons Attribution-Noncommercial-No Derivatives License, which permits the user to copy, distribute, and transmit the work provided that the original authors and source are credited; that no commercial use is made of the work; and that the work is not altered or transformed.

**Funding:** None.

**Financial Disclosures:** None.

**Conflicts of Interest:** The authors report no conflicts of interest.

**Ethics Statement:** All patients that appear on video have provided written informed consent; authorization for the videotaping and for publication of the videotape was provided.

## Introduction

Phenomenology or pattern of movement helps in approaching and narrowing the differential diagnosis in a patient with movement disorder. For example, forehead chorea usually suggests Huntington's disease; feeding dystonia is characteristically seen in neuroacanthocytosis.<sup>1,2</sup> Similarly, oromandibular dystonia is usually seen in neuroleptic-induced tardive dystonias, neuroacanthocytosis, Wilson's disease, and Lesch-Nyhan syndrome.<sup>3-6</sup> Neurodegeneration with brain iron accumulation (NBIA) is a group of progressive neurodegenerative disorders characterized by extrapyramidal involvement and evidence of iron accumulation in the brain.<sup>7</sup> Pantothenate kinase-associated neurodegeneration (PANK) accounts for 50% cases of NBIA.<sup>7</sup> Dystonic opisthotonus as a manifestation of NBIA was first described by Ludo Von Bogaert in 1936.<sup>8</sup> Stamelou et al. reported that four of eight patients of theirs with NBIA had opisthotonus and all of these had either

PANK2 or PLA2G6 mutations.<sup>9</sup> We report two additional patients, both in their 30s, who presented with action-induced dystonic opisthotonus and clinical exome sequencing clinched the diagnosis of NBIA.

## Case Reports

### Case I

A 34-year-old male presented with 3-year history of severe arching of the back with involuntary closure of eyes. Examination revealed severe dystonic opisthotonus and blepharospasm (Video: Segment 1). There was no history of exposure to neuroleptic drugs prior to the occurrence of movement disorder. He had a negative family history with normal ceruloplasmin levels. Nerve conduction studies showed sensorimotor neuropathy. Magnetic resonance imaging (MRI) brain revealed iron deposition in bilateral globus pallidus on T2-weighted and Susceptibility-weighted images (SWI) producing



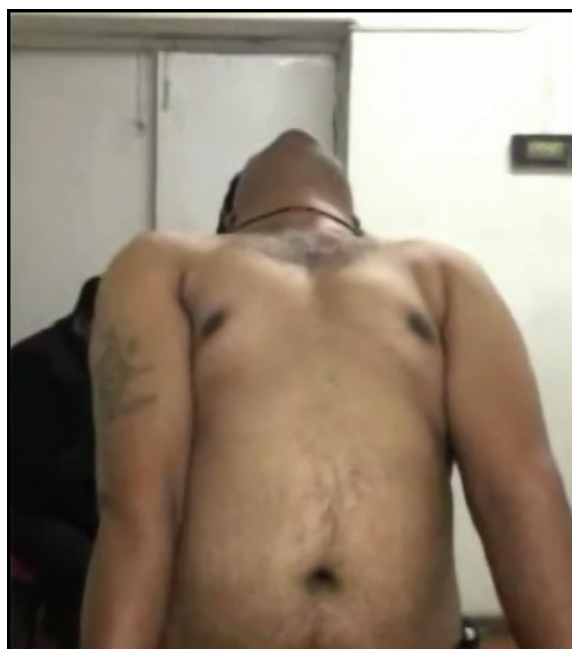

**Segment 1:** Severe Extensor Truncal Dystonia and Blepharospasm.



**Segment 2:** Demonstration of Severe Extensor Truncal Dystonia with Spread to the Upper Limbs and Lower Face with Partial Response to Botulinum Toxin.



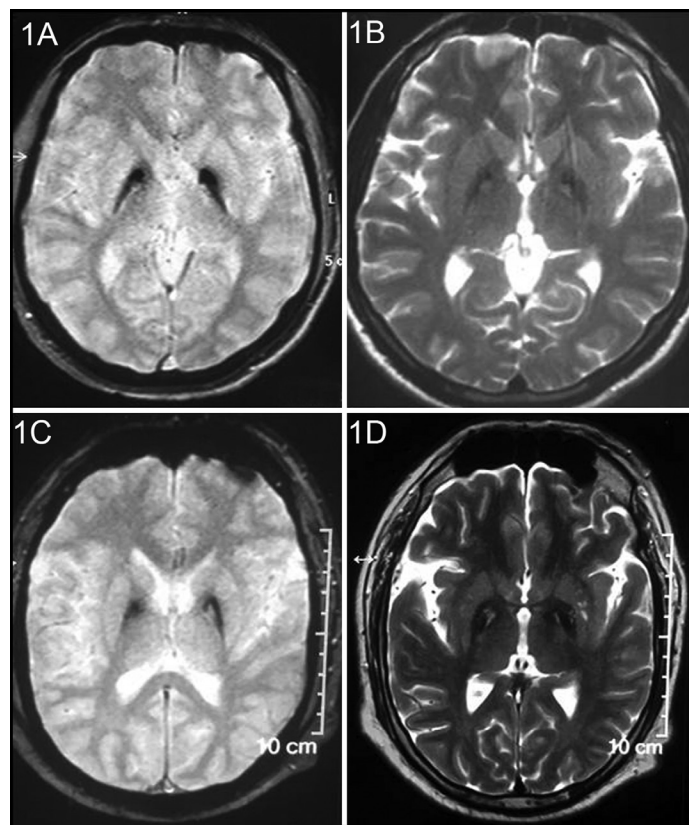

**Figure 1. Magnetic Resonance Imaging of the brain.** (A–D) MRI Brain Showing Iron Deposition in Bilateral Globus Pallidus on SWI and T2W Images Depicting “Eye of the Tiger Sign.”

the classical “eye of the tiger sign” (Figure 1A,B). Genetic analysis revealed a pathogenic variant (c.545\_546 ins A (p. R183fs\*47) in Exon 1 of PANK 2 gene. Another variant of unknown significance (compound heterozygous variant: c.1063 A>G (p.K355E) in Exon 3 of PANK2 gene was also detected. He did not show a good response to a combination of drugs (trihexiphenidyl 12 mg/day, tetrabenazine 75 mg/day, and baclofen 60 mg/day) and botulinum toxin therapy (500 units of abobotulinum toxin injections into the paraspinal muscles and orbicularis oculi).

## Case 2

A 33-year-old male presented with abnormal posturing of left upper limb and arching of the back for the past 5 years. Family history was noncontributory. There was no history of exposure to neuroleptic drugs prior to the occurrence of movement disorder. Examination revealed severe extensor truncal dystonia with spread to upper limbs and face (Video: Segment 2). Examination was negative for any ocular, pyramidal, cranial nerve, or cognitive

involvement. On evaluation, T2 hypointense lesions with central hyperintensity in bilateral globus pallidus (eye of the tiger sign) were found on MRI brain (Figure 1C,D). Genetic analysis revealed a compound heterozygous mutation c.434C>A (p.S145) pathogenic variant and c.1432 A>G (p.K478E) variant of uncertain significance in the PANK 2 gene. He showed a modest subjective response of 30% with a combination of oral drugs (trihexiphenidyl 30 mg/day, levodopa 400 mg/day, and clonazepam 6 mg/day) and periodic botulinum toxin therapy (600 units of abobotulinum toxin into paraspinal muscles per session). He was able to walk erect with this combination of drugs and botulinum toxin injections every 3 months as demonstrated in the video.

### Discussion

We describe two patients who presented with severe extensor truncal dystonia and genetic testing clinched the diagnosis of NBIA. Dystonic opisthotonus commonly occurs in secondary dystonias, while it is highly uncommon in primary dystonias. Differential diagnosis usually includes exposure to antipsychotic drugs, neurometabolic disorders (Wilson's disease, Lesch–Nyhan syndrome, and maple syrup urine disease), and NBIA.<sup>9,10</sup> There are certain clues from history, examination, or MRI brain imaging which can help in narrowing the differential diagnosis in a patient who presents with severe arching of the back and neck. A history of neuroleptic exposure would point towards a tardive etiology. Inborn errors of metabolism like maple syrup urine disease or glutaric aciduria usually have a very early age of onset, delayed motor milestones with presence of fever exacerbating dystonic crisis and encephalopathy. Wilson's disease can be excluded by slit lamp examination for Kayser–Fleischer rings and copper studies. Rarely, dopa-responsive dystonia can also present with dystonic opisthotonus. Genetic testing is not always possible in such a scenario, especially in a low socioeconomic setting. Clinical clues may help in recognizing such intricate and complex movement disorders.

To conclude, dystonic opisthotonus may be more commonly seen in NBIA than it is reported, and its presence should alert the neurologists to a possibility of probable NBIA.

### References

1. Fekete R, Jankovic J. Upper facial chorea in Huntington disease. *J Clin Mov Disord* 2014;1(1):7. doi: 10.1186/2054-7072-1-7
2. Paucar M, Lindestad PA, Walker RH, Svenningsson P. Teaching Video NeuroImages: feeding dystonia in chorea-acanthocytosis. *Neurology* 2015;85(19):e143–4. doi: 10.1212/WNL.0000000000002108
3. Truong DD, Frei K. Setting the record straight: the nosology of tardive syndromes. *Parkinsonism Relat Disord* 2019;59:146–150. doi: 10.1016/j.parkreldis.2018.11.025
4. Dulski J, Soltan W, Schinwelski M, et al. Clinical variability of neuroacanthocytosis syndromes- a series of six patients with long follow-up. *Clin Neurol Neurosurg* 2016;147:78–83. doi: 10.1016/j.clineuro.2016.05.028
5. Kalita J, Ranjan A, Misra UK. Oromandibular dystonia in Wilson's disease. *Mov Disord Clin Pract* 2015;2(3):253–259. doi: 10.1002/mdc3.12171
6. Jinnah HA, Visser JE, Harris JC, et al. Delineation of the motor disorder of Lesch-Nyhan disease. *Brain* 2006;129(Pt 5):1201–1217. doi: 10.1093/brain/awl056
7. Gregory A, Polster BJ, Hayflick SJ. Clinical and genetic delineation of neurodegeneration with brain iron accumulation. *J Med Genet* 2009;46(2):73–80. doi: 10.1136/jmg.2008.061929
8. Van Craenenbroeck A, Gebruers M, Martin JJ, Cras P. Hallervorden-Spatz disease: historical case presentation in the spotlight of nosological evolution. *Mov Disord* 2010;25(15):2486–2492. doi: 10.1002/mds.23217
9. Stamelou M, Lai SC, Aggarwal A, et al. Dystonic opisthotonus: a “red flag” for neurodegeneration with brain iron accumulation syndromes? *Mov Disord* 2013;28(10):1325–9. doi: 10.1002/mds.25490
10. Schneider SA, Bhatia KP. Syndromes of neurodegeneration with brain iron accumulation. *Semin Pediatr Neurol* 2012;19:57–66. doi: 10.1016/j.spen.2012.03.005