

외상 후 후각이상에 대한 방사선학적 진단

안정용 · 주진양* · 정태섭**

= Abstract =

Radiological Diagnosis for Posttraumatic Olfactory Dysfunction

Jung Yong Ahn, M.D., Jin Yang Joo, M.D.,* Tae Sub Chung, M.D.**

Department of Neurosurgery, Pundang CHA Hospital, Pochon CHA University, Sungnam, Korea
Department of Neurosurgery,* Diagnostic Radiology,** Yonsei University College of Medicine, Seoul, Korea

Objective : To evaluate objectively the sites of injury in patients with posttraumatic olfactory deficits and to suggest the diagnostic procedure for evaluation of posttraumatic anosmia.

Methods : Ten patients with posttraumatic olfactory dysfunction were examined by means of olfactory testing, sinuscopy, contrast filled paranasal sinus computed tomography(contrast filled PNS CT) and magnetic resonance imaging(MRI). Five normal persons without olfactory dysfunction were also evaluated. The aerodynamic patency of olfactory cleft was examined by contrast filled PNS CT. The olfactory system(olfactory bulbs, olfactory tracts, inferior frontal region, hippocampi, or temporal lobes) was investigated in detail with MRI. The difference in the size of the olfactory bulb between normal volunteers and anosmic patients was evaluated by Student's t test.

Results : Contrast filled dynamic CT scan was useful method for the evaluation of dynamic patency of the olfactory cleft. Paranasal CT scan of the all anosmic patients showed dynamic reflux of contrast media in olfactory cleft on valsalva maneuver. For the largest cross-sectional area and great height, the difference in olfactory bulb size between normal volunteers and patients was statistically significant ($p < 0.001$) in MRI study.

Conclusion : Posttraumatic anosmia was completely evaluated by olfactory testing, sinoscopy, and contrast filled CT scan for differentiation between conductive type and neurogenic type. Neurogenic anosmia was confirmed by perfect localization with MRI study.

KEY WORDS : Magnetic resonance imaging · Olfactory bulb · Posttraumatic anosmia.

서론

1
3 8%

13)

가 가

10%

16)

가

대상 및 방법

Presicion planimeter (Hope graph Co., Tokyo, Japan) 가

Student T - test

결 과

(Fig. 1).

(Fig. 2).

Phenylethyl alcohol, cyclopentenolone, isovaleric acid, -undecalactone skatole 가

10

가 . 10 가

5.5

(olfactory cleft) (aerodyna - mic patency)

Isovist

GE9800, KV 120, mA 140, scan time 2 , thickness 1.5mm, scan space 1.5mm, bone target

1 : 3 isovist 40ml

vals -

alva maneuver frontonasal recess

1.5mm

Valsalva maneuver

7)8)

1)

12)

5)6)15)17)

1.5 Tesler(Siemens, Erlangen, Germany)

24

31%

13)

T1(TR/TE/Excitations, 500/15/2), T2(TR/TE/Excitations, 4000/90/5)

3mm,

12cm, 3 , 256 × 256

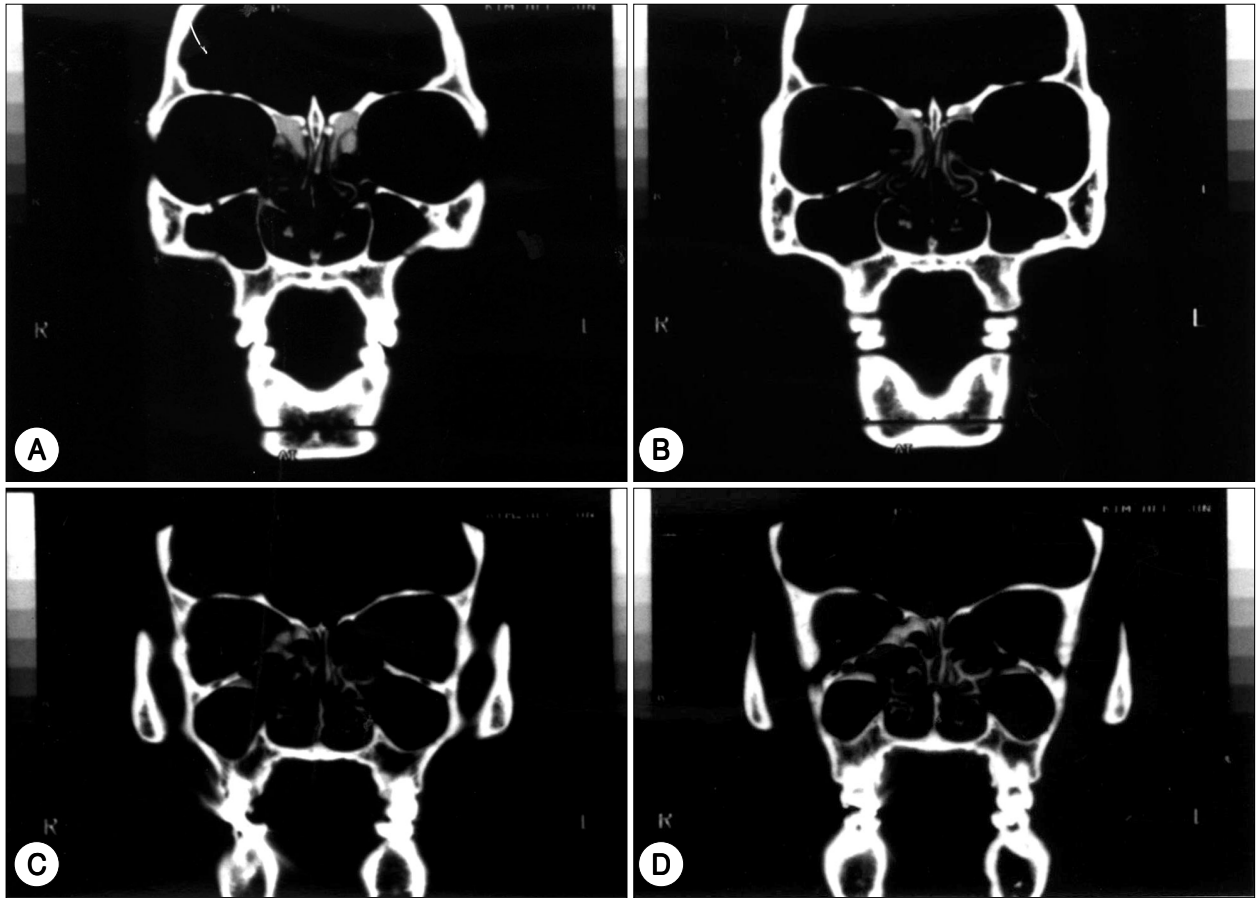

Fig. 1. Contrast filled paranasal computed tomography demonstrating well visualized contrast around the olfactory cleft indicating good aerodynamic patency of nasal cavity.

() (septal nuclei)

2) .

10% 16) .

가 , 가

가

가

Connecticut

Chemosensory Clinical Research Center(CCCRC)

³⁾ , University of Pennsylvania Smell Identifica-

tion test⁴⁾ T & T 가

(cribriform plate) 가

(olfactory fila)가

10)13)18) .

uver

가

가

valsalva mane-

가

가

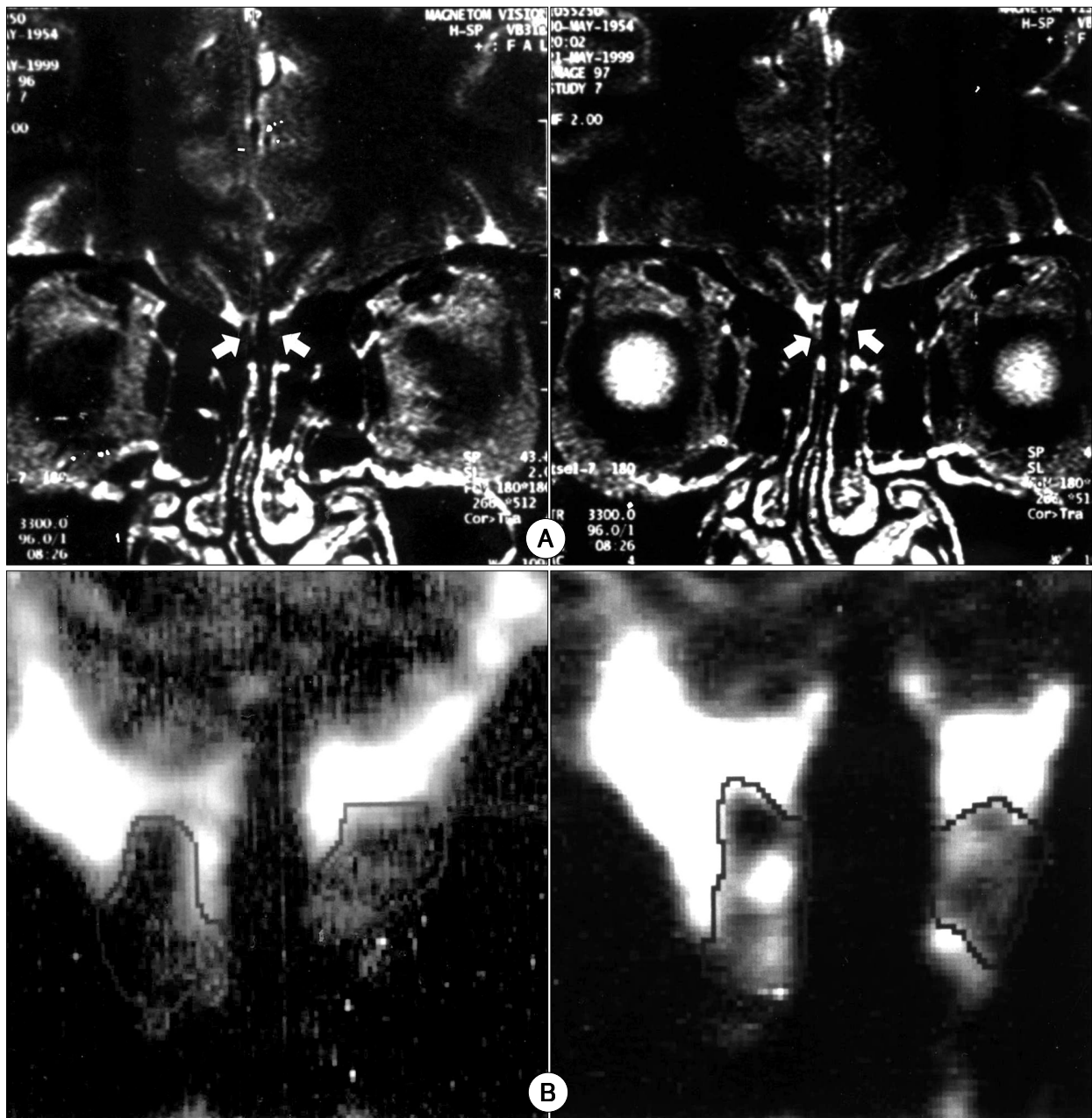

Fig. 2. T2 weighted magnetic resonance imaging in normal group showing well visualized olfactory bulbs (arrow) on both sides (A). Olfactory bulbs are clearly demarcated in its magnified images (B).

Table 1. Size of the largest cross sectional area, height of 5 normal volunteers (mean \pm 2S.D.)

Size	Right olfactory bulb	Left olfactory bulb
Cross sectional area (mm ²)	7.5 \pm 1.2	7.4 \pm 1.8
Height (mm)	2.5 \pm 0.4	2.6 \pm 0.6

S.D. : Standard deviation

(electroolfactogram)가

15)

9)11)14)16)17)

16)

가

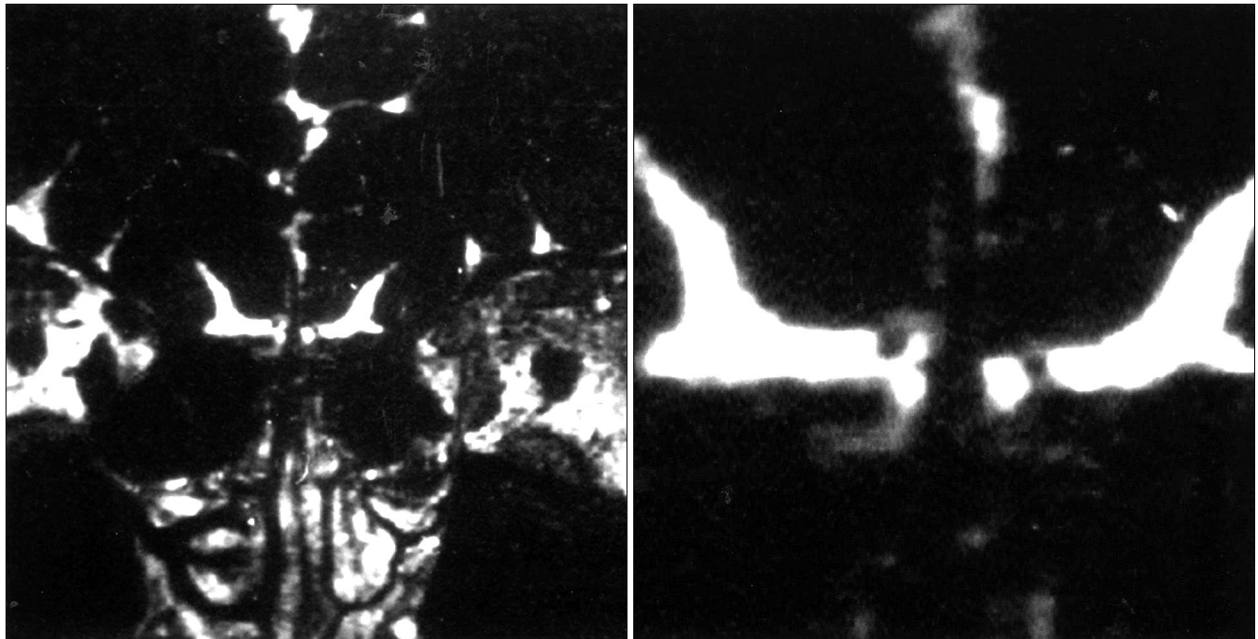

Fig. 3. Magnetic resonance imaging of one anosmic patient demonstrating atrophy of olfactory bulbs on both sides. Its signal intensity is slightly lower than that of cerebral cortex.

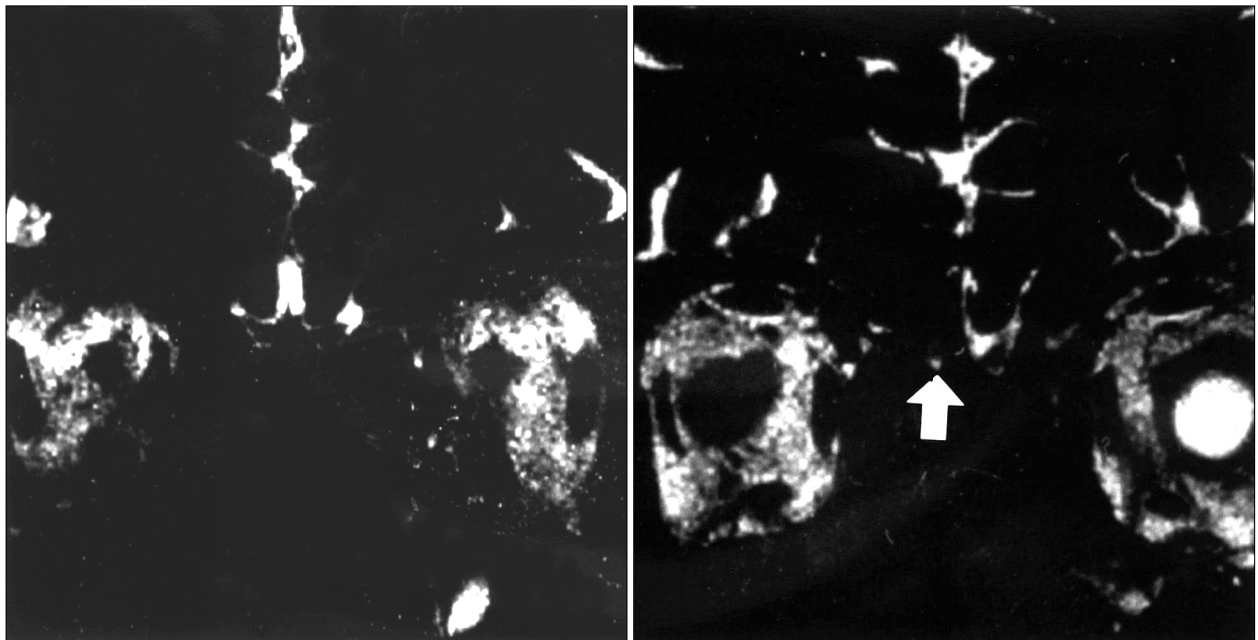

Fig. 4. Magnetic resonance imaging of another one anosmic patient showing absence of right olfactory bulb (arrow) and narrow cisternal space around the olfactory bulbs.

Table 2. Comparison of olfactory bulb size between 5 volunteers and 5 anosmic patients (mean \pm S.D.)

Size	Nomral volunteers	Patients	Significance
Cross section area (mm ²)	7.4 \pm 1.5	6.2 \pm 0.6	p < 0.01
Height (mm)	2.5 \pm 0.5	2.1 \pm 0.6	p, 0.01

S.D. : Standard deviation

가 가 가
가 가 가

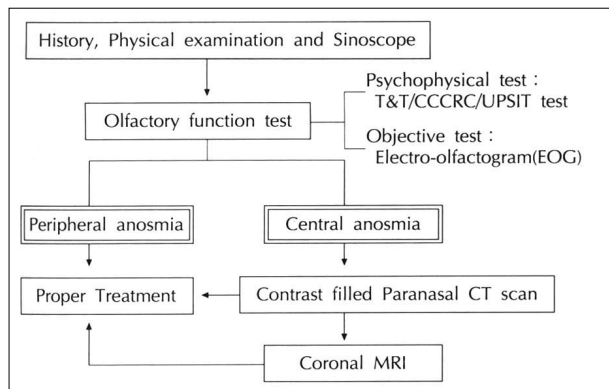

Fig. 5. Algorithm of the evaluation for the postraumatic anosmia.

References

- Andin IH, Onder A, Kadioglu HH, Tahmazoglu I, Kayaoglu GR : Postoperative anosmia after removal of pituitary gland adenomas using the pterional approach. *Acta Neurochir (Wien)* 119 : 101-103, 1992
- Byron J, Bailey JG : *Head and neck surgery-Otolaryngology*. Philadelphia, Lippincott, 1993, pp250-261
- Cain WS, Gent JF, Goodspeed RB, Leonard G : Evaluation of olfactory dysfunction in the Connecticut chemosensory clinical research center. *Laryngoscope* 98 : 83-88, 1988
- Doty RL, Shaman P, Kimmelman CP, Dann MS : University of Pennsylvania smell identification test : A rapid quantitative olfactory function test for the clinic. *Laryngoscope* 94 : 176-178, 1984
- Doty RL, Yousem DM, Pham LT, Kreshak AA, Geckle R, Lee WW : Olfactory dysfunction in patients with head trauma. *Arch Neurol* 54 : 1131-1140, 1997
- Duncan HJ, Seiden AM : Long-term follow-up of olfactory loss secondary to head trauma and upper respiratory tract infection. *Arch Otolaryngol Head Neck Surg* 121 : 1183-1187, 1995
- Eriksen KD, Boge-Rasmussen T, Kruse-Larsen C : Anosmia following operation for cerebral aneurysms in the anterior circulation. *J Neurosurg* 72 : 864-865, 1990
- Fujiwara H, Yasui N, Nathal-Vera E, Suzuki A : Anosmia after anterior communicating artery aneurysm surgery : Comparison between the anterior interhemispheric and basal interhemispheric approaches. *Neurosurgery* 38 : 325-328, 1996
- Iida Y, Naito M, Asahina N, Okuda K, Kato M, Okamoto Y, et al : Magnetic resonance imaging of the olfactory apparatus. *Arch Otolaryngol Head Neck Surg* 120 : 869-872, 1994
- Levin HS, High WM, Eisenberg HM : Impairment of olfactory recognition after closed head injury. *Brain* 198 : 579-591, 1985
- Li C, Yousem DM, Doty RL, Kennedy DW : Neuroimaging in patients with olfactory dysfunction. *AJR* 162 : 411-418, 1994
- Spetzler RF, Herman JM, Beals S, Joganic E, Milligan J : Preservation of olfaction in anterior craniofacial approaches. *J Neurosurg* 79 : 48-52, 1993
- Sumner D : Post-traumatic anosmia. *Brain* 87 : 107-120, 1964
- Suzuki M, Takasima T, Kadoya M : MR imaging of olfactory bulbs and tracts. *AJNR* 10 : 955-957, 1989
- Yamagishi M, Okazoe R, Ishizuka Y : Olfactory mucosa of patients with olfactory disturbance following head trauma. *Ann Otol Rhinol Laryngol* 103 : 279-284, 1994
- Yousem DM, Geckle RJ, Bilker W, McKeown DA, Doty

RL : *MR evaluation of patients with congenital hyposmia or anosmia. AJR 166 : 439-443, 1996*

- 17) Yousem DM, Geckle RJ, Bilker WB, McKeown DA, Doty RL : *Posttraumatic olfactory dysfunction : MR and clinical*

evaluation. AJNR 17 : 1171-1179, 1996

- 18) Zusho H : *Posttraumatic anosmia. Arch Otolaryngol 108 : 90-92, 1982*