

First case of amebic liver abscess 22 years after the first occurrence

Benoît Nespola¹, Valérie Betz², Julie Brunet^{1,3,*}, Jean-Charles Gagnard⁴, Yves Krummel⁵, Yves Hansmann⁴, Thierry Hannedouche², Daniel Christmann⁴, Alexander W. Pfaff^{1,3}, Denis Filisetti^{1,3}, Bernard Pesson¹, Ahmed Abou-Bacar^{1,3}, and Ermanno Candolfi^{1,3}

¹ Laboratoire de Parasitologie et de Mycologie Médicale, Hôpitaux Universitaires de Strasbourg, 67091 Strasbourg, France

² Service de Néphrologie et Hémodialyse, Hôpitaux Universitaires de Strasbourg, 67091 Strasbourg, France

³ Institut de Parasitologie et de Pathologie Tropicale, Université de Strasbourg, 67091 Strasbourg, France

⁴ Service de Maladies Infectieuses et Tropicales, Hôpitaux Universitaires de Strasbourg, 67091 Strasbourg, France

⁵ Service de Médecine A, Centre Hospitalier de Sélestat, 67600 Sélestat, France

Received 17 March 2015, Accepted 4 June 2015, Published online 18 June 2015

Abstract – A 72-year-old man consulted in November 2012 for abdominal pain in the right upper quadrant. The patient had a history of suspected hepatic amebiasis treated in Senegal in 1985 and has not traveled to endemic areas since 1990. Abdominal CT scan revealed a liver abscess. At first, no parasitological tests were performed and the patient was treated with broad-spectrum antibiotics. Only after failure of this therapy, serology and PCR performed after liver abscess puncture established the diagnosis of hepatic amebiasis. The patient was treated with metronidazole and tiliquinol-tilbroquinol. Amebic liver abscess is the most frequent extra-intestinal manifestation. Hepatic amebiasis 22 years after the last visit to an endemic area is exceptional and raises questions on the mechanisms of latency and recurrence of these intestinal protozoan parasites.

Key words: *Entamoeba histolytica*, Liver abscess, Laboratory diagnosis, Serology, PCR.

Résumé – **Premier cas d'abcès amibien du foie 22 ans après la première occurrence.** Un homme de 72 ans consulte en novembre 2012 pour des douleurs abdominales dans le quadrant supérieur droit. Le patient présente un antécédent probable d'abcès amibien du foie traité en 1985 au Sénégal et n'a pas voyagé en région d'endémie depuis 1990. Le scanner abdominal réalisé met en évidence un abcès hépatique. Dans un premier temps, aucun examen parasitologique n'est effectué et le patient est traité par des antibiotiques à large spectre. Suite à l'échec de ce traitement, la sérologie et la PCR réalisées après ponction de l'abcès hépatique, établissent le diagnostic d'amibiase hépatique. Le patient est traité par métronidazole et tiliquinol-tilbroquinol. L'abcès amibien du foie est la manifestation extra-intestinale de l'amibiase la plus fréquente. L'amibiase hépatique 22 ans après le dernier voyage en zone d'endémie est exceptionnelle et soulève des questions concernant les mécanismes de latence et de récurrence des protozoaires intestinaux.

Introduction

Entamoeba histolytica, an amebozoan parasite specific to humans, is the causative agent of human amebiasis, endemic in most tropical and subtropical countries. Amebic colitis and liver abscess (ALA) are the most frequent intestinal and extra-intestinal manifestations [25]. The majority of patients develop ALA within 5 months following travel to endemic areas, but some cases with a prolonged latency period have been described (up to 32 years) [11, 28].

E. histolytica infection occurs when mature cysts are ingested, mainly from fecally contaminated water and/or food, most frequently in the developing world. ALA is caused by hematogenous spread of trophozoites from intestinal mucosa to the liver through the portal vein. Even though various organs, such as the brain, liver, and lungs, can be affected by extra-intestinal amebiasis, liver abscess is the most frequent manifestation. The clinical symptoms of ALA include fever, weight loss, dull and aching abdominal pain in the right upper quadrant and hepatomegaly [2, 29]. Rupture of abscess and dissemination in the pleural, peritoneal, or pericardial cavities

*Corresponding author: jbrunet@unistra.fr

are the major complications [25]. Diagnosis of ALA is typically based on the clinical symptoms, characteristic of radiological imaging and serology. Diagnosis can be confirmed by PCR detection of *E. histolytica* DNA in the abscess fluid [29]. The general recommendation for treating invasive amebiasis is the combination of a tissue amebicide (principally metronidazole) with a luminal amebicide to eliminate any surviving parasites in the colon [9, 27]. Some cases of relapse of ALA have been described even with appropriate treatment [13, 21]. Despite its medical importance, there is a considerable lack of knowledge about the epidemiology of this infection. Forty million people are infected annually, although these estimations are skewed by the inclusion of the morphologically identical but non-pathogenic species *Entamoeba dispar*. *E. histolytica* causes up to 100,000 deaths per year, placing amebiasis second only to malaria in terms of mortality due to protozoan parasites [26]. France is not an endemic region for amebiasis, but sporadic cases of locally acquired infections have been reported [1, 15, 16]. Here, we report a case of amoebic liver abscess relapse 22 years after the first occurrence and without any travel to endemic areas.

Case presentation

A 72-year-old man, residing in Eastern France (Alsace), was admitted to the medical intensive care unit in October 2012 for acute calculous cholecystitis associated with severe sepsis. No liver abscess was diagnosed at that time. He had a history of suspected amoebic liver abscess, operated and treated by metronidazole, after a trip to Senegal in 1985. The last time the patient traveled to endemic areas dates back to 1990, i.e. the West Indies. In November 2012, a few days after his release from the hospital, the patient consulted again for abdominal pain in the right upper quadrant with an inflammatory syndrome (C-reactive protein: 237 mg/L, procalcitonin: 71.2 ng/mL) without fever. Abdominal CT scan revealed a liver abscess. A liver puncture sample sent to the bacteriology laboratory was sterile. No parasitological sampling was conducted. A broad-spectrum antibiotic treatment by vancomycin (2 g/day), Tazocin (piperacillin/tazobactam) (12 g/day), and metronidazole (1500 mg/day) was implemented for a period of 3 weeks. Treatment with metronidazole was not continued by the patient due to poor digestive tolerance.

In December 2012, the patient was again hospitalized in the nephrology department for acute renal failure probably related to drug toxicity due to trimethoprim/sulfamethoxazole (creatinine: 360.4 μ mol/L, urea: 14.3 mmol/L, Glomerular Filtration Rate: 15 ml/min/1.73 m²).

At this time, the patient presented no biological inflammatory syndrome (CRP: 7.6 mg/L) or liver anomalies (ASAT: 19 U/L, ALAT: 13 U/L, gammaGT: 47 U/L, PAL: 154 U/L, total bilirubin: 7.4 μ mol/L, conjugated bilirubin: 3.6 μ mol/L) and was afebrile. MR cholangiopancreatography revealed a partitioned collection fluid (6.6 cm \times 4 cm) in segments I and II, and an abscess in segment VII (5.5 cm \times 5 cm) (Figs. 1–3).

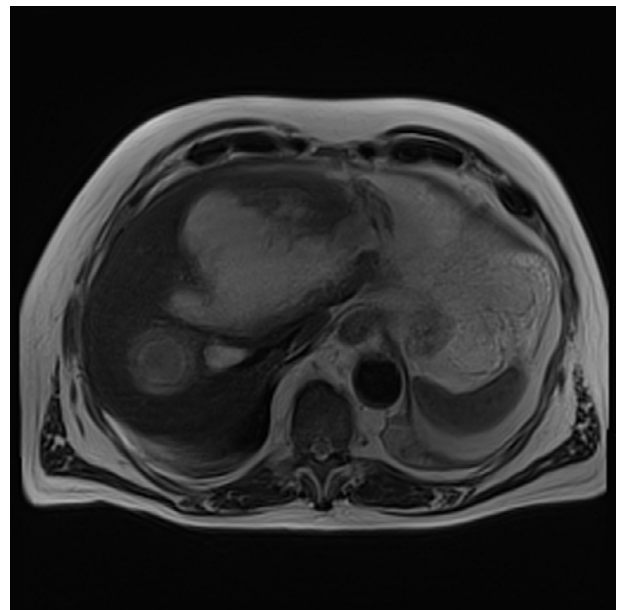

Figure 1. Axial T2 weighted magnetic resonance cholangiopancreatography (MRC) images showing a voluminous and heterogeneous collection in the left liver lobe (amoebic abscess).

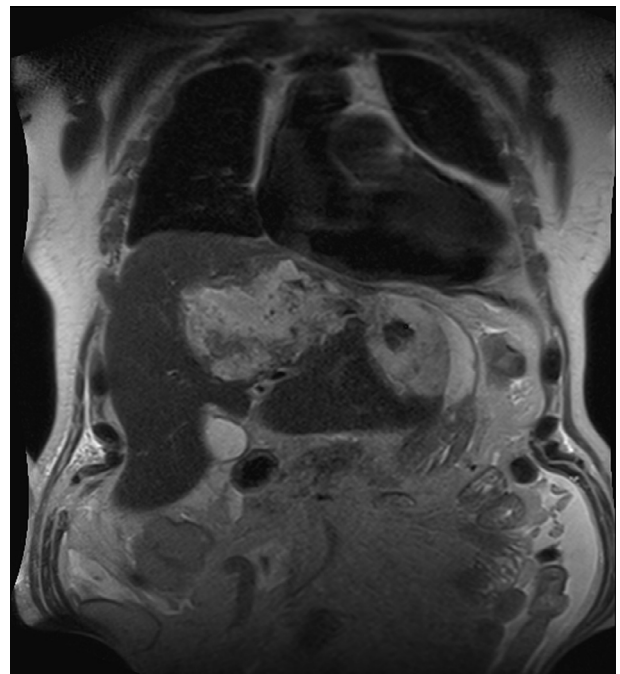

Figure 2. Coronal T2 weighted MRC images showing a voluminous and heterogeneous collection in the left liver lobe (amoebic abscess).

Hydatid disease and alveolar echinococcosis serologies (these larval cestodes being endemic in Eastern France) were negative. However, amebiasis serology by ELISA Ridascreen *E. histolytica* IgG, (R-Biopharm GmbH, Darmstadt, Germany) was positive (IgG: 8.72; threshold: 0.9), as was latex agglutination (Bichro-Latex Amibe Fumouze, Fumouze Diagnostics,

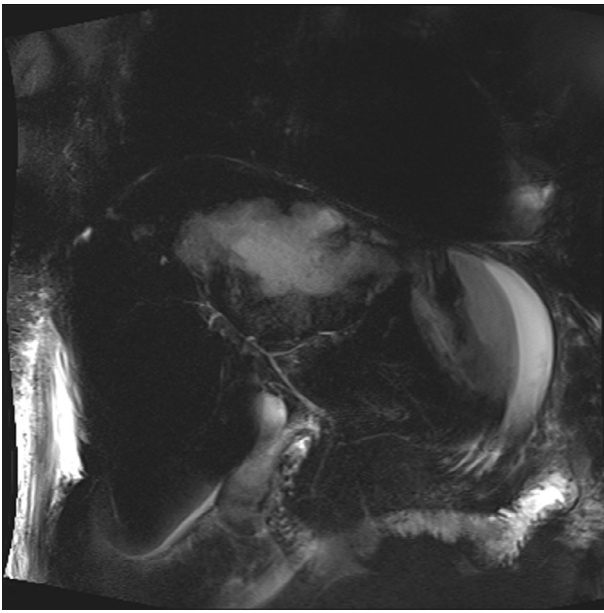

Figure 3. Three-dimensional (3D) MRC of the patient showing no bile duct dilatation.

Levallois-Perret, France). In-house *Entamoeba histolytica* PCR was performed on a puncture of the liver abscess. DNA was extracted from 200 μ L of the sample using the QIAamp DNA Mini Kit (Qiagen, Courtaboeuf, France). PCR amplification was carried out as described by Gonin and Trudel [8] using HotStarTaq DNA Polymerase PCR Buffer 1X (Qiagen), 1 U HotStarTaq DNA Polymerase (Qiagen), 200 μ M dNTPs, 1 mM $MgCl_2$, and 0.5 μ M of each primer ED1 + EDH2 for the detection of *Entamoeba dispar* or EH1 + EDH2 for the detection of *Entamoeba histolytica*. Cycling conditions were as follows: 15 min incubation at 95 °C followed by 40 cycles consisting of 30 s at 95 °C, 60 s at 51 °C, and 40 s at 72 °C, with a final 5 min elongation at 72 °C. The PCR was monitored by positive and negative controls. This in-house PCR test was positive, thus confirming the diagnosis of ALA.

Direct examination by microscopy and culture of the aspirated liver abscess fluid were negative. The stool examination performed in this patient in January 2013 was also negative. The clinical course was favorable after 14 days of metronidazole and 10 days of tiliquinol-tilbroquinol.

Discussion

Amebiasis occurs in 10% of the world's population and is most common in tropical and subtropical regions. ALA is the most common extra-intestinal manifestation of amebiasis. ALA develops in less than 1% of patients infected with *E. histolytica*. The disease should be suspected in anyone with a history of residency in or travel to an endemic area associated with fever, right upper quadrant pain, and significant hepatic tenderness [22]. In Europe, ALA is observed in European-born travelers visiting endemic countries and in foreign-born

patients living in Europe. In France, a retrospective analysis between 2002 and 2006 in the area of Paris reported 331 patients with positive amebiasis serology. Among these patients, 30.8% had amebic liver abscesses; 45.5% were European-born patients [4].

For adequate clinical management, it is important to rapidly diagnose ALA and to distinguish it from other, particularly bacterial, causes of liver abscesses. This can be challenging, as clinical and imaging findings are similar for amebic and pyogenic liver abscesses, necrotic hepatoma or echinococcal cyst, and therefore have poor specificity [5, 18]. Stool microscopy in cases of ALA is generally negative. Moreover, it is impossible to differentiate the pathogenic species (*E. histolytica*) from non-pathogenic species (*E. dispar* or *E. moshkovskii*), except if phagocytized red blood cells are present within the trophozoite, thus confirming the diagnosis of *E. histolytica*. Diagnosis of ALA is usually based on amebiasis serology even though negative serology cases have been described [17, 20]. The combination of serological tests and PCR on a puncture of the liver abscess offers the best diagnostic approach.

Two hypotheses can be advanced in order to explain this liver abscess in our patient: new contamination or persistence of endogenous abscess causing a very late relapse.

The hypothesis of recontamination cannot be excluded although our patient had not traveled to endemic areas since 1990. The current mobility of people around the world favors the spread of many diseases to non-endemic countries. It also promotes the emergence of these diseases around imported cases in persons who have not themselves traveled outside their own country. In an early series of 152 cases of hepatic amebiasis in France, there were eight cases of autochthonous infection [14]. In a more recent retrospective study involving 20 patients, one case was attributed to autochthonous infection [6]. Moreover, the hypothesis of transmission by oral-anal sex cannot be discarded even though the interview was not conducted in this direction [7, 12].

Secondly, the assumption of asymptomatic persistence of *E. histolytica* in the digestive tract for many years is to be considered. Indeed, there is no trace of treatment by tiliquinol-tilbroquinol in the patient's medical record for his first suspected liver abscess in 1985. Two similar cases were recently published. In 2012, Singal et al. described a patient living in India (an endemic area) with multiple relapses despite treatment with metronidazole [24]. In the other article, the authors describe a patient living in France with a recurrent amebic abscess 10 years after the first occurrence [10]. In these two cases, patients had not received tiliquinol-tilbroquinol. This illustrates the importance of combination therapy with tissue and contact amebicides in order to eliminate any intestinal colonization by *E. histolytica*. This second hypothesis seems to be the most likely, due to the absence of travel to an endemic area and the low risk of acquiring the infection in France.

No drug resistance has been described to current amebicidal agents [3]. However, cases of relapse without travel in endemic areas have been described in patients with adequate amebicidal agents. Relapses of ALA are rare and have been estimated at 0.004% of the ALA patients per year. A long latent period may exist between the first episode of ALA and

the relapse (up to 17 years in a case described by Shizuma et al., 2000) [10, 13, 19, 21, 23, 24].

Recurrence of hepatic amebiasis 22 years after the last visit to an endemic area is exceptional, but it should always be kept in mind and confirmed by amebic serology and PCR in a patient with a liver abscess, even in the absence of a recent stay in an endemic area.

References

1. Ambroise-Thomas P, Goullier A, Grillot R, Lascaud D, Rivoire L, Perrin Y. 1975. Epidemic of autochthonous hepatic and intestinal amebiasis in a place near Grenoble. *Acta Tropica*, 32, 365–370.
2. Aucott JN, Ravdin JI. 1993. Amebiasis and “nonpathogenic” intestinal protozoa. *Infectious disease Clinics of North America*, 7, 467–485.
3. Bansal D, Sehgal R, Chawla Y, Malla N, Mahajan RC. 2006. Multidrug resistance in amoebiasis patients. *Indian Journal of Medical Research*, 124, 189–194.
4. Cordel H, Prendki V, Madec Y, Houze S, Paris L, Bouree P, Caumes E, Matheron S, Bouchaud O, the ALA Study Group. 2013. Imported amoebic liver abscess in France. *PLoS Neglected Tropical Diseases*, 7, e2333.
5. Ding J, Zhou L, Feng M, Yang B, Hu X, Wang H, Cheng X. 2010. Case report: huge amoebic liver abscesses in both lobes. *Bioscience Trends*, 4, 201–203.
6. Djossou F, Malvy D, Tamboura M, Beylot J, Lamouliatte H, Longy-Boursier M, Le Bras M. 2003. Amoebic liver abscess. Study of 20 cases with literature review. *Revue de Médecine Interne*, 24, 97–106.
7. Dupont-Gossart AC, Delabrousse E, Bresson-Hadni S. 2004. Amoebic liver abscess. *Gastroentérologie Clinique et Biologique*, 28, 1142–1146.
8. Gonin P, Trudel L. 2003. Detection and differentiation of *Entamoeba histolytica* and *Entamoeba dispar* isolates in clinical samples by PCR and enzyme-linked immunosorbent assay. *Journal of Clinical Microbiology*, 41, 237–241.
9. Gonzales ML, Dans LF, Martinez EG. 2009. Antiamoebic drugs for treating amoebic colitis. *Cochrane Database of Systematic Reviews*, 2, CD006085.
10. Guyon C, Greve E, Hag B, Cuilleron M, Jospe R, Nourrisson C, Raberin H, Tran Manh Sung R, Balique JG, Flori P. 2013. Amebic liver abscess and late recurrence with no travel in an endemic area. *Médecine et Santé Tropicales*, 23, 344–346.
11. Hoffbrand BI. 1975. Amoebic liver abscess presenting thirty-two years after acute amoebic dysentery. *Proceedings of the Royal Society of Medicine*, 68, 593–594.
12. Hung CC, Chang SY, Ji DD. 2012. *Entamoeba histolytica* infection in men who have sex with men. *Lancet Infectious Diseases*, 12, 729–736.
13. Hwang EW, Cheung L, Mojtahed A, Cartwright CA. 2011. Relapse of intestinal and hepatic amebiasis after treatment. *Digestive Diseases and Sciences*, 56, 677–680.
14. Laverdant C, Denée JM, Roue R, Molinie C, Daly JP, Flechaire A, Valmary J, Farret O. 1984. Hepatic amebiasis: study of 152 cases. *Gastroentérologie Clinique et Biologique*, 8, 838–844.
15. Mahe I, Delahaye V, Caulin C, Bergmann JF. 2001. Fatal fulminant acute amebic colitis in metropolitan France. *Presse Médicale*, 30, 1295–1297.
16. Marjolet M, Chiffolleau L, Morin O, Vermeil C. 1979. Autochthonous amebiasis in the region of Nantes. *Bulletin de la Société de Pathologie Exotique et de ses Filiales*, 72, 111–117.
17. Marn H, Ignatius R, Tannich E, Harms G, Schurmann M, Dieckmann S. 2012. Amoebic liver abscess with negative serologic markers for *Entamoeba histolytica*: mind the gap! *Infection*, 40, 87–91.
18. Mohsen AH, Green ST, Read RC, McKendrick MW. 2002. Liver abscess in adults: ten years experience in a UK centre. *QJM: Monthly Journal of the Association of Physicians*, 95, 797–802.
19. Ng CH, Lai L, Ng KS, Li KK. 2011. Relapse of amoebic infection 10 years after the infection. *Hong Kong Medical Journal*, 17, 71–73.
20. Otto MP, Gerome P, Rapp C, Pavic M, Vitry T, Crevon L, Debourdeau P, Simon F. 2013. False-negative serologies in amebic liver abscess: report of two cases. *Journal of Travel Medicine*, 20, 131–133.
21. Ramiro M, Moran P, Olvera H, Curiel O, Gonzalez E, Ramos F, Melendro EI, Ximenez C. 2000. Reincidence of amebic liver abscess: a case report. *Archives of Medical Research*, 31, S1–S3.
22. Ray S, Khanra D, Saha M, Talukdar A. 2012. Amebic liver abscess complicated by inferior vena cava thrombosis: a case report. *Medical Journal of Malaysia*, 67, 524–525.
23. Shizuma T, Obata H, Karasawa E, Hayashi N, Yamaura H. 2000. A recurrent case of amebic liver abscess seventeen years after the first occurrence. *Kansenshogaku Zasshi*, 74, 585–588.
24. Singal DK, Mittal A, Prakash A. 2012. Recurrent amebic liver abscess. *Indian Journal of Gastroenterology*, 31, 271–273.
25. Stanley SL Jr. 2003. Amoebiasis. *Lancet*, 361, 1025–1034.
26. WHO World Health Organization/Pan American Health Organization/UNESCO. 1997. Amoebiasis. *Weekly Epidemiological Record*, 72, 97–99.
27. WHO 2005 World Health Organization. 2005. The treatment of diarrhoea: a manual for physicians and other senior health worker, 4th edn. World Health Organization: Geneva.
28. Wuerz T, Kane JB, Boggild AK, Krajden S, Keystone JS, Fuksa M, Kain KC, Warren R, Kempston J, Anderson J. 2001. A review of amoebic liver abscess for clinicians in a nonendemic setting. *Canadian Journal of Gastroenterology*, 26, 729–733.
29. Zurauskas JP, McBride WJ. 2001. Case of amoebic liver abscess: prolonged latency or acquired in Australia? *Internal Medicine Journal*, 31, 565–566.

Cite this article as: Nespola B, Betz V, Brunet J, Gagnard J-C, Krummel Y, Hansmann Y, Hannedouche T, Christmann D, Pfaff AW, Filisetti D, Pesson B, Abou-Bacar A & Candolfi E: First case of amebic liver abscess 22 years after the first occurrence. Parasite, 2015, **22**, 20.



An international open-access, peer-reviewed, online journal publishing high quality papers
on all aspects of human and animal parasitology

Reviews, articles and short notes may be submitted. Fields include, but are not limited to: general, medical and veterinary parasitology; morphology, including ultrastructure; parasite systematics, including entomology, acarology, helminthology and protistology, and molecular analyses; molecular biology and biochemistry; immunology of parasitic diseases; host-parasite relationships; ecology and life history of parasites; epidemiology; therapeutics; new diagnostic tools.

All papers in Parasite are published in English. Manuscripts should have a broad interest and must not have been published or submitted elsewhere. No limit is imposed on the length of manuscripts.

Parasite (open-access) continues **Parasite** (print and online editions, 1994-2012) and **Annales de Parasitologie Humaine et Comparée** (1923-1993) and is the official journal of the Société Française de Parasitologie.

Editor-in-Chief:
Jean-Lou Justine, Paris

Submit your manuscript at
<http://parasite.edmgr.com/>