

**Research Paper**

*Afr. J. Traditional,  
Complementary and  
Alternative Medicines*  
[www.africanethnomedicines.net](http://www.africanethnomedicines.net)

**ISSN 0189-6016©2009****PROTECTIVE ACTIVITY OF THE STEM BARK AQUEOUS EXTRACT OF *MUSANGA CECROPIOIDES* IN CARBON TETRACHLORIDE- AND ACETAMINOPHEN-INDUCED ACUTE HEPATOTOXICITY IN RATS****Adeneye, Adejuwon Adewale**

Department of Pharmacology, Faculty of Basic Medical Sciences, Lagos State University College of Medicine, PMB 21266, Ikeja, Lagos, Nigeria

**E-mail:** [adeneye2001@yahoo.com](mailto:adeneye2001@yahoo.com)

**Abstract**

The hepatoprotective activities and the mechanisms of actions of *Musanga cecropioides* stem bark aqueous extract (MCW) were investigated on acute hepatocellular injuries induced by intraperitoneal (IP) carbon tetrachloride (CCl<sub>4</sub>) (20% CCl<sub>4</sub>/olive oil, 1.5 mL/kg) and 800 mg/kg/IP of acetaminophen (APAP) in normal saline, in male Wistar rats. Among the Yorubas (South-West Nigeria), cold decoction of MCW is used as a natural antidote for oral gastric poisonings, infective hepatitis and other liver diseases. Its hepatoprotective activities were monitored by assaying for the serum aminotransferases, ornithine carbamoyl transferase and the toxicant-induced histopathological lesions in rat livers 24 hours post-induction. These enzymes are markers of acute hepatic injuries and their elevations are indications of acute liver injuries. Pretreatment of rats with graded doses (125 - 500 mg/kg) of MCW significantly attenuated the acute elevation of the liver enzymes and the hepatotoxin-induced histopathological lesions in the rat livers. The presence of two active natural antioxidants (flavonoids and alkaloids) in high concentrations in MCW may account for the hepatoprotective activities observed in this study. These results, thus, support the folkloric use of MCW for treatment of hepatic injuries resulting from acute gastric poisonings, infective hepatitis or other liver diseases.

**Key words:** *Musanga cecropioides*, Hepatoprotective activities, Carbon tetrachloride, Acetaminophen, Wistar rats

**Introduction**

The use of herbal remedies these days has become more popular partly because of scientific validation of some of their medicinal values (Odetola and Akojenu, 2000). For example, the clinical benefits of St. John's Wort extract (*Hypericum perforatum* L. extract) in the treatment of mild to moderate depression, viral and bacterial infections, leukemia and inflammatory conditions are well established. Oil of St. John's Wort is also used externally for the treatment of sores, burns, myalgia and bruises (Erdelmeier and Koch, 2006); African ginger (*Zingiber officinale*) is used in the treatment of infective hepatitis, asthma, rheumatism and immunosuppression (Gill, 1992).

*Musanga cecropioides* R.Br. Apud Tedlie (family: Cecropiaceae) is an erect, rapidly growing tree of the deciduous tropical West African rainforest. It grows up to 20 m tall with umbrella-shaped crown, straight and cylindrical trunk (up to 2 m in girth) and stilt root of up to 3 m above ground level (Adeneye et al., 2006a). The plant is highly valued by the local herbalists due to its diverse medicinal properties such as oxytotic, contraceptive, galactagogue, antihypertensive, antidiabetic, analgesic and diuretic (Adeneye et

al., 2006a). Recently, the oral hypotensive (Adeneye et al., 2006b), hypoglycemic and antidiabetic activities (Adeneye et al., 2007) of the aqueous stem bark aqueous extract of the plant were investigated and validated. Amongst the Yorubas (South-West, Nigeria), hot infusion of the plant stem bark is also used for treatment of fever, jaundice, acute gastric poisonings and liver diseases. However, despite its extensive use, there are no scientific evidences to justify its use in folk medicines.

Hepatitis and other liver diseases constitute a major cause of mortality and morbidity in Nigeria, and these can be prevented with proper treatments and well taken prophylactic measures (Adesunkanmi et al., 2002). However, treatment and prophylaxis options for these conditions are limited. Therefore, it is important to make continuous effort to develop more effective therapeutic strategies or prophylactic modalities to eradicate or stem the disease. Reasons attributed to liver disease being a leading cause of medical emergency in Nigeria includes poorly treated or untreated infective hepatitis, late presentation at hospitals for treatment, alcoholism and drug misuse (Adesunkanmi et al., 2002).

The aim of the current study is to validate the folkloric claim of the hepatoprotective efficacy of MCW in the treatment of liver diseases resulting from acute gastric poisonings and to elucidate its possible mechanism(s) of actions using carbon tetrachloride and acetaminophen experimental models of acute liver injury in rats. Carbon tetrachloride is known to generate lipid radicals that initiate the chain reactions of lipid peroxidation within and outside the hepatic cells causing liver damage. Acetaminophen, on the other hand, is also known to produce a highly reactive electrophilic metabolite which conjugates with cellular glutathione (GSH), producing marked GSH depletion, lipid peroxidation and hepatocyte injury.

## Materials and Methods

### Plant Materials

One (1) kg of the fresh stem bark sheaths of the *Musanga cecropioides* tree was collected from the deciduous forest within the complex of the Permanent Site of Olabisi Onabanjo University, Ogun State, Nigeria, during the first week of April, 2006. Plant identification, authentication and deposition of the voucher specimen for referencing had been done earlier (Adeneye et al., 2006a).

The sheaths were washed with normal saline, sorted and air-dried at room temperature and protected from direct sunlight and heat for 2 weeks until completely air-dried. These were then pulverized using the laboratory hammer-mill and the powdered samples were stored in air- and water-proof containers until required for extraction.

### Preparation of Aqueous Extract

The powdered plant material (100 g) was extracted for 6-8 hours with 1L of double distilled water using Soxhlet extractor. The filtrate obtained was completely dried using a digital aeration oven (Genlab Ltd., UK) preset at 50 °C. The percent yield was  $12.5 \pm 0.5$  %. The deep-brown crude extract obtained was stored in tight-fitted capped containers and stored at 4 °C. The crude extract was dissolved in double distilled water to make a concentration of 100 mg/ml from which different doses (125, 250 and 500 mg/kg body weight/oral route) was re-constituted.

### Experimental Animals

Animal experiment was conducted after approval was given by the Ad hoc Animal Ethical Committee of the Lagos State University College of Medicine, Ikeja, Lagos State, Nigeria. Experimental procedures involving the animals and their care were conducted in conformity with the institutional guidelines that are in compliance with the national and international laws and the Guidelines for Care and Use of Laboratory Animals in Biomedical Research as adopted and promulgated by the Canadian Council of Animal Care (1984) and United States National Institutes of Health (1985).

Inbred male Wistar rats, 6-8 weeks old and weighing 120 - 150 g, were used for the study. They were fed with a standard laboratory diet and drinking water made readily available. The experimental animals were maintained at standard laboratory conditions (12:12 hour dark/light periodicity,  $23 \pm 2$  °C temperature and  $55 \pm 5$  % humidity). Prior to experimentation, the rats were fasted for 18 - 20 hours.

## Chemicals and reagents

The following reagents were used: carbon tetrachloride (CCl<sub>4</sub>) (Merck, Darmstadt, Germany), olive oil (Roberts Lab. Ltd., Belton, England), normal saline (Unique Pharmaceuticals, Sango- Otta, Nigeria), Paracetamol (Emzor Pharmaceuticals Industries Ltd., Isolo-Lagos, Nigeria), Alanine aminotransferase (ALT) (Boehringer, Germany), Aspartate aminotransferase (AST) (Boehringer, Germany), Ornithine carbamoly transferase (OCT) (Boehringer, Germany). Other reagents were all of analytical grade.

## CCl<sub>4</sub>-induced Hepatotoxicity in rats

The fasted rats were randomly divided into 5 groups of six rats each such that the difference within and between groups does not exceed  $\pm 20\%$  of the average weight. Of the five groups used for this study, Group I was used as the untreated control group, Group II served as the model control and was treated with CCl<sub>4</sub> intraperitoneally, and Groups III-V were pre-treated with different doses of MCW (125, 250 and 500 mg/kg/oral of the extract, respectively) 1 hour before the intraperitoneal injection of CCl<sub>4</sub> (1.5 mL/kg body weight as a 20% olive oil solution). Twenty-four hours post-CCl<sub>4</sub> treatment, the rats were anesthetized with inhalational halothane and blood samples were withdrawn through cardiac puncture.

## APAP-induced hepatotoxicity in rats

The protocol adopted in the case of pretreatment with acetaminophen was similar to that described for CCl<sub>4</sub> except that CCl<sub>4</sub> was replaced with 800 mg/kg body weight of APAP in normal saline, which was injected intraperitoneally.

## Assay of marker enzymes of liver damage

The whole blood collected was centrifuged at 3000 revolutions/minute using a table-top centrifuge (Shanghai Surgical Instrument Factory, Shanghai, China) at 37 °C for 15 min to separate the sera. Serum alanine (ALT) and aspartate (AST) aminotransferases and ornithine carbamoyl transferase were assayed using Boehringer Mannheim diagnostic kits.

## Histopathological studies of the rat liver

The livers of the rats were carefully dissected out and freed from the supporting adipose and ligamental tissues. After rinsing the liver in normal saline, different sections were taken from each lobe of the liver. The tissue was fixed in 10% formo-saline, dehydrated with 100% ethanol solution and embedded in paraffin. It was then processed into 5  $\mu$ m thick sections stained with hematoxylin-eosin and observed under a photomicroscope (Model N - 400ME, CEL-TECH Diagnostics, Hamburg, Germany).

## Statistical analysis

Data were expressed as mean  $\pm$  S.E.M. (standard error of mean) of six observations and statistically assessed by two-way analysis of variance using statistical software program SYSTAT 10.2. Further analysis among the treatment groups, was statistically evaluated by Student-Newman-Keuls test. Statistical significance was considered significant at  $p < 0.05$ ,  $p < 0.01$ ,  $p < 0.001$ .

## Results

### Effect of MCW on CCl<sub>4</sub>-induced hepatocellular injury

In Table 1, it can be seen that IP administration of CCl<sub>4</sub> induced severe hepatocellular damage as evidenced by the significant ( $p < 0.05$ ) elevation of the serum AST, ALT and OCT. However, these elevations were attenuated in MCW-pretreated rats, in dose related fashion as the values of the liver enzymes fall with increasing treatment doses of MCW although the values of OCT at 500 mg/kg body weight of the extract were still statistically higher than that of untreated control values.

**Effect of MCW on APAP-induced hepatocellular injury**

Table 2 shows that high doses of APAP (800 mg/kg) given intraperitoneally also cause severe hepatocellular injury as indicated by the marked elevation of ALT, AST and OCT. However, these increases were significantly ( $p < 0.05$ ) reduced when the rats were pretreated with MCW 1 hour prior to APAP induction. These reductions were in dose-dependent fashion and that striking reduction was at the highest dose.

**Table 1:** Effect of graded oral doses of MCW on liver enzymes of CCl<sub>4</sub> – induced hepatotoxic rats'

Group	ALT (IU/L)	AST (IU/L)	OCT (IU/L)
Control			
DD H <sub>2</sub> O (1.5 mL/kg of olive oil, IP)	20.1 ± 3.0	30.2 ± 5.2	12.6 ± 1.7
CCl <sub>4</sub> intoxication			
DD H <sub>2</sub> O + CCl <sub>4</sub> (20% CCl <sub>4</sub> /olive oil, 1.5 mL/kg, IP)	65.4 ± 5.3**	115.8 ± 13.6***	43.5 ± 5.6**
Treatment			
MCW (125 mg/kg) + CCl <sub>4</sub>	41.5 ± 5.0*	59.4 ± 7.4*	33.7 ± 3.2*
MCW (250 mg/kg) + CCl <sub>4</sub>	32.4 ± 4.3*	46.5 ± 4.9	30.0 ± 2.2*
MCW (500 mg/kg) + CCl <sub>4</sub>	28.1 ± 4.2	40.2 ± 6.0	21.8 ± 1.7*

\*  $p < 0.05$ , \*\* $p < 0.01$  and \*\*\*  $p < 0.001$  when compared to untreated control values

DD H<sub>2</sub>O = double-distilled water; MCW = *Musanga cecropioides* stem bark aqueous extract

CCl<sub>4</sub> = carbon tetrachloride; IP = intraperitoneal injection; ALT = serum alanine aminotransferase

AST = serum aspartate aminotransferase; OCT = serum ornithine carbamoyl transferase

**Table 2:** Effect of graded oral doses of MCW on liver enzymes of APAP – induced hepatotoxic rats'

Group	ALT (IU/L)	AST (IU/L)	OCT (IU/L)
Control			
DD H <sub>2</sub> O	25.1 ± 5.9	31.8 ± 7.3	21.0 ± 3.8
APAP intoxication			
DD H <sub>2</sub> O + APAP (800 mg/kg, IP)	150.9 ± 17.4 **	367.5 ± 17.7 ***	176.5 ± 11.6**
Treatment			
MCW (125 mg/kg) + APAP	76.1 ± 9.1 *	170.8 ± 11.1**	78.0 ± 8.1*
MCW (250 mg/kg) + APAP	67.5 ± 12.0 *	160.8 ± 10.9**	53.5 ± 9.5*
MCW (500 mg/kg) + APAP	38.6 ± 10.0	55.8 ± 8.1	32.3 ± 7.1

\*  $p < 0.05$ , \*\*  $p < 0.01$  and \*\*\*  $p < 0.001$  when compared to untreated control values

DD H<sub>2</sub>O = double-distilled water; MCW = *Musanga cecropioides* stem bark aqueous extract

CCl<sub>4</sub> = carbon tetrachloride; IP = intraperitoneal injection; ALT = serum alanine aminotransferase

AST = serum aspartate aminotransferase; OCT = serum ornithine carbamoyl transferase

**Histopathological changes in MCW-pretreated and CCl<sub>4</sub>- and APAP-induced hepatotoxic rat livers'**

Figures 1 - 5 depict the histopathological changes seen in the normal, CCl<sub>4</sub>-induced, MCW-pretreated-CCl<sub>4</sub>-induced, APAP-induced and MCW-pretreated-APAP-induced rat livers, respectively. As seen in the figures, the histopathological lesions varied from one group to the other. Figures 2 and 4 show the typical CCl<sub>4</sub>- and APAP-induced histopathological lesions which were characterized by diffuse hepatocyte necrosis and lymphocytic infiltration, while figures 3 and 5 show histological improvements in the rat liver protected with MCW before induction of CCl<sub>4</sub>- and APAP hepatotoxicities respectively.

**Discussion**

It is well established that acute hepatocellular injury can be induced by various hepatotoxins, including carbon tetrachloride and high dose acetaminophen. CCl<sub>4</sub> is a highly reactive halogenated aromatic hydrocarbon which has been used in experimental models of drug-induced hepatocellular injury (Shah et al., 1979; Letteron et al., 1990; Tsai et al., 1997). CCl<sub>4</sub> is metabolized by the cytochrome P450 family in the hepatic endoplasmic reticulum to form highly reactive and unstable trichloromethyl radicals (.CCl<sub>3</sub>) (Recknagel and Glende, 1973) which binds to the unsaturated fatty acids of membrane lipids covalently, resulting in the formation of chloroform and lipid radicals (Parker et al., 1978). These lipid radicals initiate the chain reactions of lipid peroxidation within and outside the hepatic cells and cause liver damage. Also, microsomal auto-oxidation of chloroform results in the formation of highly reactive phosgene, a hepatotoxin.

To validate the acute model of CCl<sub>4</sub>-induced hepatotoxicity, 1.5 mL/kg of CCl<sub>4</sub> as 20% olive oil solution was administered to rats intraperitoneally. This dose induced a significant elevation of the liver enzymes (Table 1) when compared to the untreated control values, the normal range being 10 - 35 IU/L for humans (Kee, 2002). These biochemical alterations were corroborated by the histopathological lesions of hepatic necrosis which was characterized by diffuse nuclear fragmentations of hepatocytes with lymphocytic infiltration and some degree of edema, predominantly found around the centrilobular region of the liver. In the present study, pretreatment of rats with graded oral doses of MCW attenuated CCl<sub>4</sub>-induced hepatocellular injury in dose related fashion, as evidenced by the dose related reduction in the CCl<sub>4</sub>-induced hepatic aminotransferases and ornithine carbamoyl transferase (OCT) (Table 1). This observation was further corroborated by attenuation of CCl<sub>4</sub>-hepatocellular distortion on histopathological examination which showed a focal nuclear fragmentation of the hepatocytes with no lymphocytic infiltration (Figure 3).

Serum levels of ornithine carbamoyl transferase and type-I arginase have been documented to be effective and reliable markers of acute and chronic liver injuries as these enzymes are primarily synthesized and confined to hepatocytes. Whenever, the liver is damaged, their serum levels are significantly elevated indicating hepatocellular injury (Murayama et al., 2007). In fact, ornithine carbamoyl transferase is reported to be more sensitive than other liver enzyme markers as its serum level rises first and more significantly than the aminotransferases, although it is less specific than ALT (Tegeris et al., 1969). Thus, the assays of ornithine carbamoyl transferase and type-I arginase are often complementary to that of ALT and AST in evaluating hepatocellular damage.

Acetaminophen-induced hepatotoxicity as an established experimental model of drug-induced hepatotoxicity is well documented in the literature (Mitchell et al., 1973; Comporti et al., 1991). Acetaminophen is known to be metabolized to produce acetaminophen electrophilic metabolite, *N*-acetyl-*para*-benzoquinonimine (NAPQI), which conjugates with cellular glutathione (GSH) to cause marked GSH depletion (Muriel et al., 1992). In the current study, acetaminophen induced a significant elevation of serum aminotransferases and OCT levels. The associated histopathological studies also showed a diffuse vacuolar degeneration of the hepatocyte cytoplasm as well as picnosis of the hepatocytes 24 hours post-induction with APAP (Figure 4), which reflect high level of lipid peroxidation. Both the degeneration of cytoplasm and picnosis of hepatocyte suggest that lipid peroxidation is an important factor in the etio-pathogenesis of acetaminophen-induced liver cell death. As shown in the result, MCW has protective effects in the liver by counteracting the elevation of the liver aminotransferases induced by APAP- (Table 2) and this is evident in the rats pretreated with the high dose (500 mg/kg/oral route) of MCW which were the least affected by the APAP induction (Table 2) and (Figure 5). Inflammatory process has been documented in the literature to contribute to the development of liver injury induced by hepatotoxins such as APAP and CCl<sub>4</sub> (Luster et al., 2001). As inflammatory



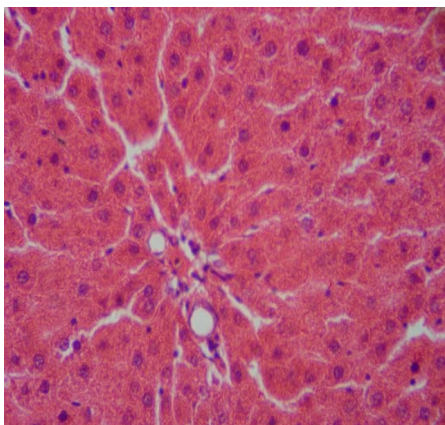

**Figure 1:** The normal rat liver section (x400 final magnification) from rat treated with olive oil and double-distilled water (untreated control group).



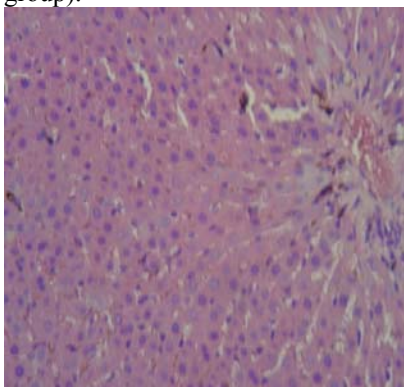

**Figure 2:** The liver section (x400 final magnification) from rat treated with carbon tetrachloride alone (control model) showing fragmentation of the nuclei of hepatocytes, some degree of edema and lymphocytic infiltration around the hepatic central vein 24 hr post-induction with carbon tetrachloride.



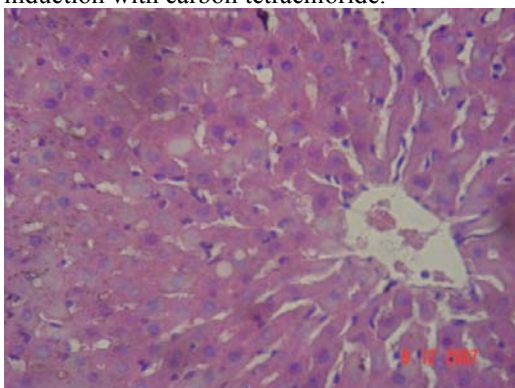

**Figure 3:** The liver section (x400 final magnification) from rat treated with carbon tetrachloride plus 500 mg/kg/oral route of *Musanga* extract showing focal fragmentation of the hepatocytes nuclei with no lymphatic infiltration.



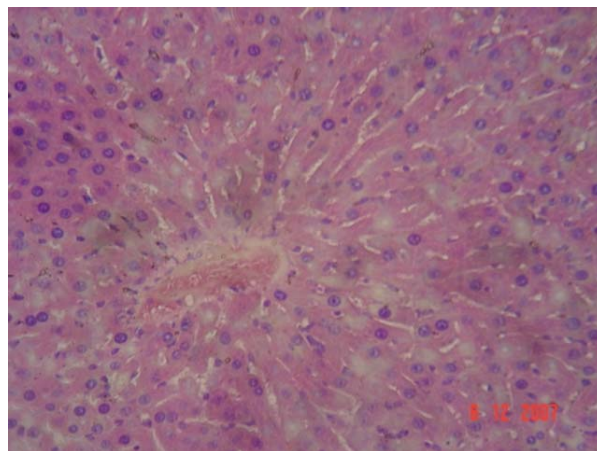

**Figure 4:** The liver section (x400 final magnification) from rat treated with acetaminophen alone showing the porta triads and diffuse vacuolar degeneration and picnotic nuclei of the hepatocytes.'



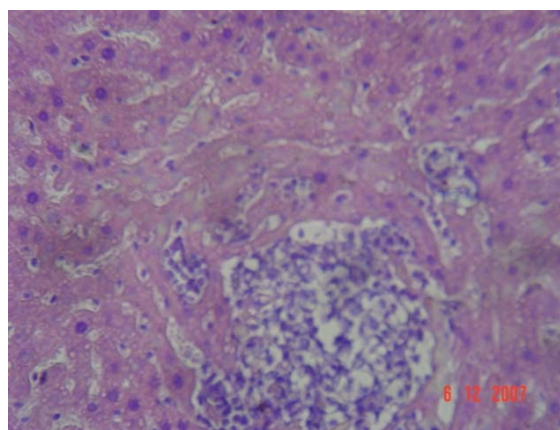

**Figure 5:** The liver section (x400 final magnification) from rat treated with acetaminophen plus 500 mg/kg/oral route of *Musanga* extract showing the porta triads and focal vacuolar degeneration and picnotic nuclei alternating with areas of normal hepatocytes.'

response, chemokine- and cytokine-releasing leukocytes such as neutrophils and macrophages are often mobilized to hepatic injury site (Blazka et al., 1995; Blazka et al., 1996; Ishida et al., 2002). Also administration of anti-neutrophil serum and any other agents that inhibit leukocyte infiltrations has been documented to diminish ALT elevation in the serum and histopathological changes of the liver in hepatotoxin-treated rats (Smith et al., 1998). Thus, reduced leukocyte infiltration in the hepatocytes of MCW-pretreated rats suggests that MCW has an *in vivo* hepatic anti-inflammatory activity.

Previous phytochemical results showed that MCW contain high concentrations of alkaloids, flavonoids and other biological principles (Adeneye et al., 2006). It has been reported that flavonoids are able to inhibit drug-induced hepatotoxicity in experimental models (Carini et al., 1992; Paya et al., 1993) due to their potent anti-oxidant or free radicals scavenging properties (Fraga et al., 1987; Laughton et al., 1989; Sanz et al., 1994). This active principle may account for the extract pharmacological properties. In addition, literatures have shown alkaloids to elicit hepatoprotective activity by strongly inhibiting lipid peroxidation (reduction of malonaldehyde (MAD) production) and cell membrane disruption (reduction of lactate dehydrogenase (LDH) leakage) induced in isolated hepatocytes (Lanhers et al., 1991). Thus, the presence of these two active natural antioxidants in high concentrations in MCW may account for the hepatoprotective activities observed in this study despite the differences in their mechanisms of inducing hepatocellular injury. This appears that the extract elicits its hepatoprotective function through more than one mechanism of action.

## Conclusion

Overall, results of this study support the folkloric use of the decoction of the plant stem bark in the treatment of patients with suspected liver disease and acute gastric poisonings. Isolation and evaluation of the suspected hepatoprotective principle(s) in the extract would constitute a future research interest.

## Acknowledgements

The author wishes to acknowledge the expertise of Dr. A.S. Benebo, a Consultant Pathologist and Lecturer in the Department of Pathology and Forensic Medicine, Lagos State University College of Medicine, Ikeja, Nigeria and the technical assistance of Mr. J.A. Akinmurele, Assistant Chief Technologist, Pharmacology Department, Lagos State University College of Medicine, Ikeja, Nigeria.

## References

1. Adeneye, A.A., Ajagbonna, O.P., Adeleke, T.I. and Bello, S.O. (2006a). Preliminary oral toxicity and phytochemical studies of the stem bark aqueous extract of *Musanga cecropioides* in rats. *J. Ethnopharmacol.* **105**(3): 374-379.
2. Adeneye, A.A., Ajagbonna, O.P., Mojiminiyi, F.B.O., Odigie, I.P., Etarrh, R.R., Ojobor, P.D., Adeneye, A.K. (2006b). The hypotensive mechanisms for the aqueous extract of *Musanga cecropioides* stem bark in rats. *J. Ethnopharmacol.* **106**(2): 203 – 207.
3. Adeneye, A.A., Ajagbonna, O.P., Ayodele O.W. (2007). The hypoglycemic and antidiabetic activities of the stem bark aqueous and alcohol extracts of *Musanga cecropioides* in normal and alloxan-induced diabetic rats. *Fitoterapia* **78**(7-8): 502-505.
4. Adesunkanmi, A.R.K., Akinkuolie, A.A. and Badru, O.S. (2002). A five year analysis of death in accident and emergency room of a semi-urban Hospital. *West Afr. J. Medicine* **21**(2): 99-104.
5. Blazka, M.E., Wilmer, J.L., Holladay, S.D., Wilson, R.E. and Luster, M.I. (1995). Role of proinflammatory cytokines in acetaminophen hepatotoxicity. *Toxicol. Applied Pharmacol.* **133**: 43-52.
6. Blazka, M.E., Wilmer, J.L., Holladay, S.D., Wilson, R.E. and Luster, M.I. (1996). Histopathology of acetaminophen-induced liver changes: role of interleukin 1 $\alpha$  and tumor necrosis factor  $\alpha$ . *Toxicol. Pathol.* **24**: 181-189.
7. Canadian Council of Animal Care (1984). Guide to the handling and use of experimental animals, **vol. 2**, Ottawa: Ontario, Canada.
8. Carini, R., Comoglio, A., Albano, E. and Poli, G. (1992). Lipid peroxidation and irreversible damage in the rat hepatocytes model: Protection by the silybin-phospholipid complex IdB 1016. *Biochem. Pharmacol.* **38**: 2859-2865.



9. Comporti, M., Maellaro, E., De Bello, B. and Casini, A.F. (1991). Glutathione depletion: its effects on other antioxidants systems and hepatocellular damage. *Xenobiotica* **21**: 1067-1076.
10. Erdelmeier, C.A.J. and Koch, E. (2006). Pharmacological Effects of a decolorised St. John's Wort Extract Designed for Topical Application. *Planta Medica* **72**: 1064-1068.
11. Fraga, C., Martino, V., Ferraro, G., Coussio, J. and Boveris, A. (1987). Flavonoids as antioxidants evaluated by *in vitro* and *in situ* liver chemiluminescence. *Biochem Pharmacol.* **36**: 717-720
12. Gill, L.S. (2006). Ethnomedical Uses of Plants in Nigeria. University of Benin Press, Benin City, Nigeria.
13. Ishida, Y., Kondo, T., Ohshima, T., Fujiwara, H., Iwakura, Y. and Mukaida, N. (2002). A pivotal involvement of IFN- $\gamma$  in the pathogenesis of acetaminophen-induced acute liver injury. *FASEB Journal* **16**: 1227-1236.
14. Kee, J.L. (2002). Laboratory tests: Alanine aminotransferase (ALT) (serum). In: Laboratory and diagnostic tests with nursing implications. Prince-Hall Publications, New Jersey, USA. pp. 16.
15. Laughton, M.J., Halliwell, B., Evans, P.J. and Hoult, J.R.S. (1989). Antioxidant and pro-oxidant actions of the plant phenolics quercetin, gossypol and myricetin. Effects on lipid peroxidation, hydroxyl radical generation and bleomycin-dependent damage to DNA. *Biochem. Pharmacol.* **38**: 2859-2865.
16. Lanhers, M.C., Joyeux, M., Soulimani, R., Fleurentin, J., Sayag, M., Mortier, F., Younos, C. and Pelt, J. (1991). Hepatoprotective and anti-inflammatory effects of a traditional medicinal plant of Chile, *Pneumus boldus*. *Planta Medica* **57**: 110-115
17. Letteron, P., Labbe, G., Degott, C., Berson, A., Fromenty, B., Delarforge, M., Larrey, D. and Pessayre, D. (1990). Mechanism for the protective effects of silymarin against carbon tetrachloride-induced lipid peroxidation and hepatotoxicity in mice. Evidence that Silymarin acts both as an inhibitor of metabolic activation and as a chain-breaker anti-oxidants. *Bioch. Pharmacol.* **39** (12): 2027-2934.
18. Luster, M.I., Simeonova, P.P., Galluci, R.M., Bruccoleri, A., Blazka, M.E. and Yucesoy, B. (2001). Role of inflammation in chemical-induced hepatotoxicity. *Toxicol. Lett.* **120**: 317-321
19. Mitchell, J.R., Jollow, D., Potter, W.Z., Gillette, J.R. and Brodie, B.B. (1973). Acetaminophen-induced hepatic necrosis. IV. Protective role of glutathione. *Journal of Pharmacology and Exptl. Therapeutics* **187**: 211-217
20. Murayama, H., Ikemoto, M., Fukuda, Y., Tsunekana, S. and Nagata, A. (2007). Advantage of serum type-1 arginase and ornithine carbamoyltransferase in the evaluation of acute and chronic liver damage induced by thioacetanide in rats. *Clinica Chimica Acta* **375**(1-2): 63-68.
21. Muriel, P., Garciapina, T., Perez-Alvarez, V. and Mourelle, M. (1992). Silymarin protects against paracetamol-induced liver peroxidation and liver damage. *J. Applied Toxicol.* **12**: 439-442
22. Odetola, A.A. and Akojenu, S.M. (2000). Anti-diarrheal and gastrointestinal potentials of the aqueous extract of *Phyllanthus amarus* (Euphorbiaceae). *Afr. J. Med. medical Sci.* **29**: 119-122.
23. Packer, J., Slater, T. and Wilson, R. (1978). Reactions of the carbon tetrachloride-related peroxy free radical with amino acids: Pulse radiolysis evidence. *Life Sci.* **23**: 2617-2620.
24. Paya, M., Ferrandiz, M.L., Sanz, M.J. and Alcaraz, M.J. (1993). Effects of phenolic compounds on bromobenzene-mediated hepatotoxicity in mice. *Xenobiotica* **23**: 327-233.
25. Recknagel, R.O. and Glende, E.A. Jnr. (1973). Carbon tetrachloride hepatotoxicity: an example of lethal cleavage. *CRC Crit. Rev. Toxicol.* **2**: 263-297.
26. Sanz, M.J., Ferrandiz, M.L., Cejudo, M., Terencio, M.C., Gil, B., Bustos, G., Ubeda, A., Gunasegaran, R. and Alcaraz, M.J. (1994). Influence of a series of natural flavonoids on free radical generating systems and oxidative stress. *Xenobiotica* **24**: 689-699.
27. Shah, H., Martman, S.P. and Weinhouse, S. (1979). Formation of carbonyl chloride in carbon tetrachloride metabolism by rat liver *in vitro*. *Cancer Res.* **39**: 3942-3947.
28. Smith, G.S., Nadig, D.E., Kokoska, E.R., Solomon, H., Tiniakos, D.G. and Miller, T.A. (1998). Role of neutrophils in hepatotoxicity induced by oral acetaminophen administration in rats. *J. Surgical Res.* **80**: 252-258.
29. Tegeris, A.S., Smalley Jnr., H.E., Earl, F.L. and Curtis, J.M. (1969). Ornithine carbamoyl transferase as a liver function test comparative studies in the dog, swine and man. *Toxicol. Applied Pharmacol.* **14**(1): 54-66.
30. Tsai, C.C., Kao, C.T., Hsu, C.T., Lin, C.C. and Lin, J.G. (1997). Evaluation of four prescriptions of traditional Chinese medicine: Syh-Mo-Yiin, Guizhi-Fulin-Wan, Shieh Qing Wan and Syh-Nih-San on experimental acute liver damage in rats. *J. Ethnopharmacol.* **55**: 213-222
31. United States NIH publication no. **85 – 23**, revised in 1985.