

Case Report Section

t(4;11)(q23;p15) in paediatric early T cell precursor acute lymphoblastic leukemia

Anurag Gupta, Sirisharani Siddaiahgari, Nagaraju Nalla, Mukkanteswara Rao
Kasaragadda, Manu Goyal

Department of Hematopathology and Genetics, AMPATH, Nallagandla, Serilingampally Hyderabad, Telangana, India 500019 (AG, NN, MRK, MG); Department of Paediatric Oncology, Rainbow Children's Hospital, Karvy Lanes, Banjara Hills, Hyderabad, Telangana, India - 500 034 (SS); dr.anuraggupta30@gmail.com.

Published in Atlas Database: March 2018

Online updated version : <http://AtlasGeneticsOncology.org/Reports/t0411q23p15GuptaID100094.html>

Printable original version : <http://documents.irevues.inist.fr/bitstream/handle/2042/70474/03-2018-t0411q23p15GuptaID100094.pdf>

DOI: 10.4267/2042/70474

This work is licensed under a Creative Commons Attribution-Noncommercial-No Derivative Works 2.0 France Licence.

© 2019 Atlas of Genetics and Cytogenetics in Oncology and Haematology

Abstract

Case report on t(4;11)(q23;p15) in paediatric early T cell precursor acute lymphoblastic leukemia.

Clinics

Age and sex

12 years old female patient.

Previous history

No preleukemia, no previous malignancy, no inborn condition of note

Organomegaly

Hepatomegaly (3 cms below right costal margin), splenomegaly (3 cms below left costal margin), enlarged lymph nodes (Cervical lymphadenopathy), no central nervous system involvement

Blood

WBC: 1.49X 10⁹/l

HB: 6.6g/dl

Platelets: 1.9X 10⁹/l

Blasts: 2%

Bone marrow: 30%; Hypocellular and aparticulate bone marrow aspirate smears and show presence of 30% blasts.

Cyto-Pathology Classification

Phenotype: L1

Immunophenotype

The blast cells were dim CD45 positive and expressed moderate CD34, CD38, CD7, CD33, dim CD2, partially CD117 and dim cytoplasmic CD3. These cells are negative for CD19, CD10, CD20, HLADR, CD4, CD8, surface CD3, CD5 and CD1a.

Rearranged Ig Tcr

Not done

Pathology

Acute lymphoblastic leukemia

Electron microscopy

Not done

Diagnosis

Early T cell precursor Lymphoblastic leukemia.

Survival

Date of diagnosis

12-2015

Treatment

High risk BFM 95

Complete remission

Relapse: no

Status Alive

Last follow up

11-2017

Survival

24+months

Karyotype

Sample Bone marrow aspirate

Culture time 17 overnight with and without colcemid

Banding GTG

Results

46,XX,t(4;11)(q23;p15)[09]/46,XX[11]

Other molecular cytogenetics technics

Fluorescence in situ hybridisation was done on bone marrow culture pellet using NUP98 break apart probe, Zytovysion, Fischai, Bremerhaven, Germany.

Other molecular cytogenetics results

Positive for rearrangement of the NUP98 gene in 34% of the cells.

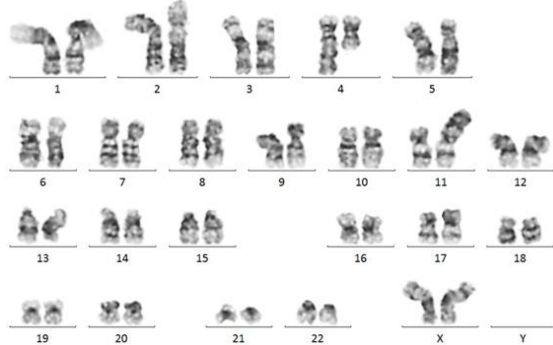

Figure 1: Karyogram showing t(4;11)(q23;p15) GTG staining and banding method $\times 100$ oil immersion, Carl Zeiss Axios cope and processed using IKAROS software)

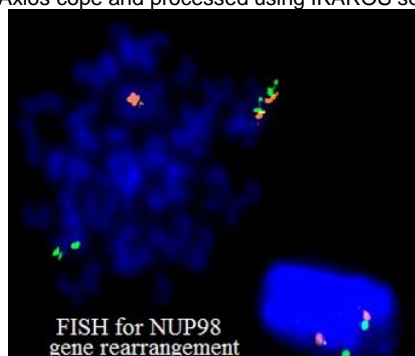

Figure 2: FISH using NUP98 break apart probe, Zytovysion, Fischai, Bremerhaven, Germany.

Other Findings

Negative for BCR/ABL1 fusion, ETV6/RUNX1 fusion, KMT2A gene rearrangement and E2A gene rearrangement by FISH.

Comments

The t(4;11)(q23;p15) is a rare recurrent translocation in T cell acute lymphoblastic leukemia (T cell ALL) that has been described in ten cases till date and leads to the fusion of NUP98 gene and RAP1GDS1 gene (Mohamed AN, In press). The uniqueness of this translocation is it not involving the T cell receptor genes. It has previously been associated with T cell lymphoblastic leukemias arising from progenitor cells aberrantly expressing myeloid molecules (Mecucci, C. et.al., 2000). In the present case this translocation was detected in early precursor T cell lymphoblastic leukemia (EPT-ALL), a recently described sub entity of T cell ALLs associated with inferior outcome that is characterised by CD1a negative, CD8 negative, CD5 weak, aberrant expression of myeloid and or stem cell antigens like CD117 CD13 and CD33 (Coustan S. et.al., 2009). Although the previous published three case reports described aberrant myeloid antigen expression, none were reported with CD117 expression. Nine cases were of adults while a single case was described in 6 years old female. The translocation was detected at diagnosis in eight cases and was associated with additional abnormalities in three cases. In one case it was cytogenetically cryptic and was detected by molecular studies (Cimino G. et.al., 2001). The t(4;11) is associated with unfavourable outcome (Mohamed AN, In press). All the described cases died of the disease except a 6 years old female child who remained alive after 25 months of follow up (Pui CH. et.al., 1991). The present case was of EPTALL with t(4;11) who is alive and remains in remission 24 months post diagnosis. It is postulated that t(4;11) may impart unfavourable prognosis in adults rather than paediatric population; however, further studies are warranted.

ACKNOWLEDGEMENTS: The authors wish to acknowledge Ms. Emily-Jane Rüschenndorf and her scientific team at Zytovysion, Fischai, Bremerhaven, Germany for their support in performing FISH for NUP98 on this case.

References

- Bloomfield CD, Goldman AI, Alimena G, Berger R, Borgström GH, Brandt L, Catovsky D, de la Chapelle A, Dewald GW, Garson OM. Chromosomal abnormalities identify high-risk and low-risk patients with acute lymphoblastic leukemia. *Blood*. 1986 Feb;67(2):415-20
- Cimino G, Sprovieri T, Rapanotti MC, Foà R, Mecucci C, Mandelli F. Molecular evaluation of the NUP98/RAP1GDS1 gene frequency in adults with T-acute lymphoblastic leukemia. *Haematologica*. 2001 Apr;86(4):436-7
- Coustan-Smith E, Mullighan CG, Onciu M, Behm FG, Raimondi SC, Pei D, Cheng C, Su X, Rubnitz JE, Basso G, Biondi A, Pui CH, Downing JR, Campana D. Early T-cell precursor leukaemia: a subtype of very high-risk acute

lymphoblastic leukaemia. *Lancet Oncol.* 2009 Feb;10(2):147-56

Inoue S, Tyrkus M, Ravindranath Y, Gohle N. A variant translocation between chromosomes 4 and 11, t(4q;11p) in a child with acute leukemia. *Am J Pediatr Hematol Oncol.* 1985 Summer;7(2):211-4

Mecucci C, La Starza R, Negrini M, Sabbioni S, Crescenzi B, Leoni P, Di Raimondo F, Krampera M, Cimino G, Tafuri A, Cuneo A, Vitale A, Foà R. t(4;11)(q21;p15) translocation involving NUP98 and RAP1GDS1 genes: characterization of a new subset of T acute lymphoblastic leukaemia *Br J Haematol* 2000 Jun;109(4):788-93

Mohamed AN.. t(4;11)(q23;p15) NUP98/RAP1GDS1 *Atlas Genet Cytogenet Oncol Haematol.* in press

Pui CH, Frankel LS, Carroll AJ, Raimondi SC, Shuster JJ, Head DR, Crist WM, Land VJ, Pullen DJ, Steuber CP, et al. Clinical characteristics and treatment outcome of childhood acute lymphoblastic leukemia with the t(4;11)(q21;q23): a collaborative study of 40 cases *Blood* 1991 Feb 1;77(3):440-7

Stähli BE, Landmesser U. [Optimal Medical Therapy and Secondary Prevention in Patients after an Acute Coronary Syndrome] *Dtsch Med Wochenschr* 2018 May;143(9):672-679

This article should be referenced as such:

Gupta A, Siddaiahgari S, Nalla N, Rao Kasaragadda M, Goyal M. t(4;11)(q23;p15) in paediatric early T cell precursor acute lymphoblastic leukemia. *Atlas Genet Cytogenet Oncol Haematol.* 2019; 23(7):207-209.
