

## Case Report Section

### A new case of adult Acute Myeloid Leukemia with t(3;3)(p24;q26)

Bo Yuan, Janice Smith, April Ewton, Sai Ravi Pingali, Arthur Zieske, Amy Breman

Department of Molecular & Human Genetics, Baylor College of Medicine (BY, JS, AB), Houston, TX 77030, USA. Baylor Genetics (BY, JS, AB), Houston, TX 77030, USA, by2@bcm.edu; breman@bcm.edu. Department of Pathology Genomic Medicine, Houston Methodist Hospital (AE, AZ), Houston, TX 77030, USA. Department of Medicine, Houston Methodist Hospital (SRP), Houston, TX 77030, USA.

Published in Atlas Database: November 2017

Online updated version : <http://AtlasGeneticsOncology.org/Reports/t0303p24q26BremanID100091.html>

Printable original version : <http://documents.irevues.inist.fr/bitstream/handle/2042/70473/11-2017-t0303p24q26BremanID100091.pdf>  
DOI: 10.4267/2042/70473

This work is licensed under a Creative Commons Attribution-Noncommercial-No Derivative Works 2.0 France Licence.

© 2019 Atlas of Genetics and Cytogenetics in Oncology and Haematology

#### Abstract

Case report on a new case of adult Acute Myeloid Leukemia with t(3;3)(p24;q26).

#### Clinics

##### Age and sex

68 years old female patient.

##### Previous history

No preleukemia; no previous malignancy; no inborn condition of note

##### Organomegaly

No hepatomegaly; splenomegaly (acute splenomegaly); no enlarged lymph nodes; no central nervous system involvement

#### Blood

WBC: 9.13; RBC: 2.37X 10<sup>9</sup>/l

HB: 6.7g/dl

Platelets: 11X 10<sup>9</sup>/l

Blasts: 5%

#### Cyto-Pathology Classification

##### Phenotype

AML with a translocation or inversion in chromosome 3; Refractory acute myelogenous leukemia with poor risk cytogenetics, pancytopenia

secondary to refractory AML, acute Splenomegaly, fatigue, petechiae, dyspnea on exertion, neutropenic fever, refractory thrombocytopenia with hematuria and persistence of disease.

##### Immunophenotype

CD34: positive in blasts that account for 45% of cellularity; CD61: positive in megakaryocytes. MPO: Positive in background myeloid cells. Negative in blasts. E-Cadherin and glycophorin: Highlights markedly decreased erythroid precursors

##### Rearranged Ig Tcr Not performed

##### Pathology

The marrow cellularity is approximately 90% (biopsy/clot); Erythroid elements: Markedly decreased number. Normoblastic; Myeloid elements: Left shifted with increased blasts. Blasts account for 18% of cells in the dilute aspirate and about 45 of cells in the CD34 immunostained biopsy. Eosinophilia is seen on biopsy specimen; Megakaryocytes: Markedly increased in number with clustering and markedly dyspoietic morphology (small hypolobulated, dysjoined nuclei, hyperlobed); Reticulin stain shows Grade 1 fibrosis.

##### Electron microscopy Not performed

##### Diagnosis

Acute myelogenous leukemia

#### Survival

Date of diagnosis 02-2017

##### Treatment

Reduced dose of anthracycline therapy due to cardiac function; Cytarabine and idarubicin; Dacogen; Nivolumab; Decitabine; Hydroxyurea

**Complete remission:** no

**Treatment related death:** no

**Relapse:** no

**Status** Alive

**Last follow up** 05-2017

**Survival** 3 months

## Karyotype

**Sample** Bone marrow

**Culture time** 24 and 48 hours unstimulated cultures

**Banding** GTG banding

### Results

45,XX,t(3;3)(p24;q26),-7[20]



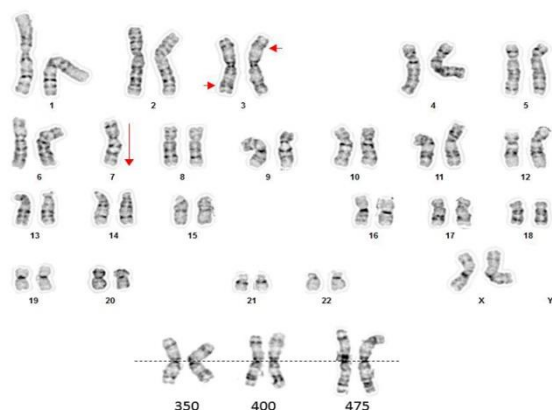

**Figure 1.** Karyotype of the cell line demonstrating the  $t(3;3)(p24;q26)$  and loss of a copy of chromosome 7 (red arrows). The lower panel shows the abnormal chromosomes 3 at increasing band resolution.

### Other molecular cytogenetics techniques

Fluorescence in situ Hybridization (FISH)

### Other molecular cytogenetics results

Confirmatory FISH using the Cytocell EVI1 Breakapart Probe (REF: LPH 036-A / LPH 036-A50) was performed on cells harvested from 24 hour bone marrow culture. The FISH probe mixture consists of a 156 kb probe telomeric to the D3S4415 marker including the LRRC34 gene (red, R), a 179 kb probe including the entire EVI1 (MECOM) gene plus flanking regions (green, G), and a 559 kb probe centromeric to the EVI1 gene including the D3S3364 marker (aqua, A), all within the 3q26.2 region. Interphase cells showed a 1R/1GA/1RGA signal pattern, corresponding to one split red/green signal with the aqua signal remaining with the green signal, confirming the translocation breakpoint between the EVI1 and LRRC34 genes (Figure 2). However, the partner of EVI1 resulting from the translocation remains unknown.



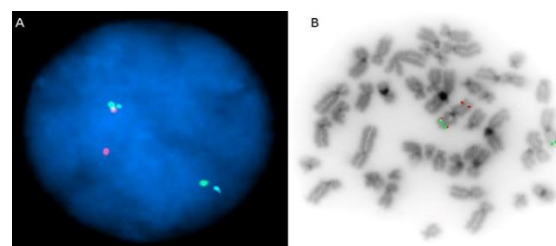

**Figure 2.** FISH using the Cytocell EVI1 Breakapart Probe demonstrating the breakpoint at 3q26.2 between EVI1 and LRRC34, a gene telomeric to EVI1, in both interphase (A) and metaphase cells (B).

## Comments

Rearrangements involving the 3q26 region have been described in up to 10% of acute myeloid leukemias (AML), chronic myeloid leukemias in blast crisis (CML BC), and myelodysplastic syndrome (Poppe 2006). The most common rearrangement is a paracentric inversion of the long arm,  $inv(3)(q21q26)$ , although multiple rearrangements of this region have been described (Huret 2005, Jancuskova 2014, Lawce 2017). While the breakpoints are variable and may include translocations, inversions or other structural complexities, they unanimously result in EVI1 overexpression. Interphase FISH assays have been used to detect rearrangements involving the EVI1 locus at 3q26 (Wieser 2003). Monosomy 7 is also frequently present, and is associated with a poorer prognosis (Haferlach 2012, Huret 2005, Lugthart 2010). While multiple partners have been identified for EVI1, the partner of EVI1 in rearrangements involving 3p24 and 3q26 is unknown. Similar to the current case, a pericentric inversion involving both the short and long arms of chromosome 3,  $inv(3)(p24q26)$ , has been reported in ten cases (Haferlach 2012), with elevated EVI1 expression reported. Therefore, identification of the partner gene warrants further investigation.

## References

- Haferlach C, Bacher U, Grossmann V, Schindela S, Zenger M, Kohlmann A, Kern W, Haferlach T, Schnittger S. Three novel cytogenetically cryptic EVI1 rearrangements associated with increased EVI1 expression and poor prognosis identified in 27 acute myeloid leukemia cases. *Genes Chromosomes Cancer*. 2012 Dec;51(12):1079-85
- Jancuskova T, Plachy R, Zemankova L, Hardekopf DW, Stika J, Zejskova L, Praulich I, Kreuzer KA, Rothe A, Othman MA, Kosyakova N, Pekova S. Molecular characterization of the rare translocation  $t(3;10)(q26;q21)$  in an acute myeloid leukemia patient. *Mol Cytogenet*. 2014;7:47
- Jean-Loup Huret. 3q21q26 rearrangements in treatment related leukemia Atlas Genet Cytogenet Oncol Haematol. 2005;9(3):234-235. 3q21q26 rearrangements in treatment related leukemia

Lawce H, Szabo E, Torimaru Y, Davis C, Osterberg K, Olson S, Moore S. MECOM (EVI1) Rearrangements: A Review and Case Report of Two MDS Patients with Complex 3q Inversion/Deletions J Assoc Genet Technol 2017;43(1):9-14

Lugthart S, Gröschel S, Beverloo HB, Kayser S, Valk PJ, van Zelderen-Bhola SL, Jan Ossenkoppele G, Vellenga E, van den Berg-de Ruiters E, Schanz U, Verhoef G, Vandenberghe P, Ferrant A, Köhne CH, Pfreundschuh M, Horst HA, Koller E, von Lilienfeld-Toal M, Bentz M, Ganser A, Schlegelberger B, Jotterand M, Krauter J, Pabst T, Theobald M, Schlenk RF, Delwel R, Döhner K, Löwenberg B, Döhner H. Clinical, molecular, and prognostic significance of WHO type inv(3)(q21q26 2)/t(3;3)(q21;q26 2) and various other 3q abnormalities in acute myeloid leukemia

Poppe B, Dastugue N, Vandesompele J, Cauwelier B, De Smet B, Yigit N, De Paepe A, Cervera J, Recher C, De Mas V, Hagemeijer A, Speleman F. EVI1 is consistently

expressed as principal transcript in common and rare recurrent 3q26 rearrangements Genes Chromosomes Cancer 2006 Apr;45(4):349-56

Wieser R, Schreiner U, Rieder H, Pirc-Danoewinata H, Grüner H, Loncarevic IF, Fonatsch C. Interphase fluorescence in situ hybridization assay for the detection of rearrangements of the EVI-1 locus in chromosome band 3q26 in myeloid malignancies Haematologica 2003 Jan;88(1):25-30

---

*This article should be referenced as such:*

Yuan B, Smith J, Ewton A, Pingali SR, Zieske A, Breman A. A new case of adult Acute Myeloid Leukemia with t(3;3)(p24;q26). Atlas Genet Cytogenet Oncol Haematol. 2019; 23(7):204-206.

---