

## Zoophilic behavior in a patient with posterior cerebral arterial aneurysm

S. Ene<sup>1</sup>, A. Săsăran<sup>2</sup>

<sup>1</sup>Consultation-Liaison Psychiatry Department, Emergency Clinical Hospital Bagdasar-Arseni, Bucharest

<sup>2</sup>Neurosurgery Department IV, Bagdasar-Arseni Hospital, Bucharest

### Abstract

This paper presents a clinical comorbidity between a cerebral arterial aneurysm and a zoophilic behavior. This association has not been previously described before in the literature cited by PubMed.

A 42-years old patient, without previous medical history, presented at the hospital with quite sudden onset of zoophilic behavior, disorientation and altered consciousness, was investigated and diagnosed with an aneurysm in the posterior cerebral artery.

The case is unique due to the uncommon psychiatric presentation (zoophilic behavior), and its organic substrate: the presence of posterior cerebral arterial aneurysm with interpeduncular location.

**Keywords:** cerebral aneurysm, zoophilic behavior, comorbidities.

### Introduction

Cerebral aneurysms are pathologic focal dilatations of the cerebrovasculature that are prone to rupture. 90% of all cerebral aneurysms are located at the major branch points of large arteries. Cerebral aneurysms frequently break into the subarachnoid space, accounting for 70-80%

of spontaneous subarachnoid hemorrhages (28). Aneurysmal rupture also may result in intraparenchymal, intraventricular, or subdural hemorrhage. Giant saccular aneurysms, defined as greater than 25 mm in diameter, represent 3-5% of all intracranial aneurysms. Although giant aneurysms may cause SAH, these lesions frequently produce mass effects and result in distal thromboembolism (1).

Symptoms associated with cerebral aneurysms producing SAH are related to the location of the aneurysm, most frequent: headache, altered consciousness, seizures, meningeal irritation signs, autonomic disturbances (fever, nausea or vomiting, sweating, chills, and cardiac arrhythmias), focal neurological complaints (weakness, hemisensory loss, language disturbances, neglect, memory loss, or olfactory disturbances), visual symptoms (blurring of vision, diplopia, or visual field defects), respiratory dysfunction or cardiovascular instability, hormonal dysfunctions.

Cerebral aneurysms (either treated or not) account for a wide range of neurological, psychiatric and cognitive disorders: long-term cognitive deficits (31), temporal seizures as memory flashbacks (27), cognitive disturbances and low expectancies regarding the quality of life

(21), sudden headache, vomiting and blackout of consciousness, neck stiffness (11), delusional disorder (5), dysphasia (26), personality changes (33), amnesic syndrome, disorientation, alterations of verbal fluency and abstraction (36), confabulation (13), neuroendocrine disturbances contributing to disturbed quality of life, depression and sleeping disturbances (24), migraine with aura (10), anxiety, depression and lower functional status (20), deficits in decision-making (28), impairment of memory, executive functions, or attention (7). There is also a reported case where the rupture of the aneurysm and the subsequent SAH produced long-term resolution of bipolar II disorder and panic disorder (12).

Zoophilia is a disturbance in the sexual behavior, consisting in sexual interest and sexual arousal related to animals(2). Zoophilic behavior is, sometimes and in certain environments and cultures, quite a socially acceptable behavior. Usually, zoophilia is a pervasive pattern of sexual behavior, with no identifiable external reason or trigger. There are several medical conditions accounting for zoophilic behavior, such as cerebral tumors located in the frontal lobe or in the limbic system or hypothalamus.

### **Case report**

A 42 years-old male was admitted in the neurosurgery department for headache, dizziness and psychiatric symptoms (cognitive impairment, memory loss, irritability alternating with somnolence).

At the admission the patient was aware (Glasgow Coma Scale score of 15), cooperative, but with temporal and spatial disorientation. Neurologic exam revealed a right peripheric facial palsy, with no other

motor deficits, no ataxia, no nistagmus, negative Romberg sign. He had no signs of meningism, no speech disturbances, normal visual field and sharpness.. The blood pressure was 135/85 mm Hg, heart rate was 68/min, regular rhythm. The rest of physical examination revealed no other abnormalities.

Lab results were in normal range, as well as paraclinical investigations (ECG, pulmonar radiography). On the ophthalmologic examination: normal fundus, right eye lagophthalmos, and hypermetropic astigmatism were found. The ear, nose, mouth and throat examination diagnosed, beside the right peripheral facial palsy, deafness of the right ear.

Neuroimaging studies were performed. On cranio-cerebral computer-tomography was described suprachiasmatic expansive process, 35/21 mm, with calcifications, and intense iodophilia on a peripheral zone of 2 cm raising the suspicion of partial thrombosed aneurysm. Further exams (MRI and angio MRI (Figure 1) described a well defined mass, 32/26/21 mm, with heterogeneous signal (degradation products of hemoglobin to hemosiderin stage) and with central enhance contrast, localized interpeduncular (compression on the left peduncle), retroselar, posterior optochiasmatic region, leading to compression on right thalamic and subthalamic region (partial thrombosed aneurysm). Four-vessels angiography (Figure 2) revealed a normal bilateral carotid system and a saccular aneurysm with maximum diameter 22 mm and at the right P1 segment of the posterior cerebral artery located at about 3 mm from the basilar trunk origin, with the highest axis oriented superiorly; the aneurysm compresses both PCA origin (especially the left one).



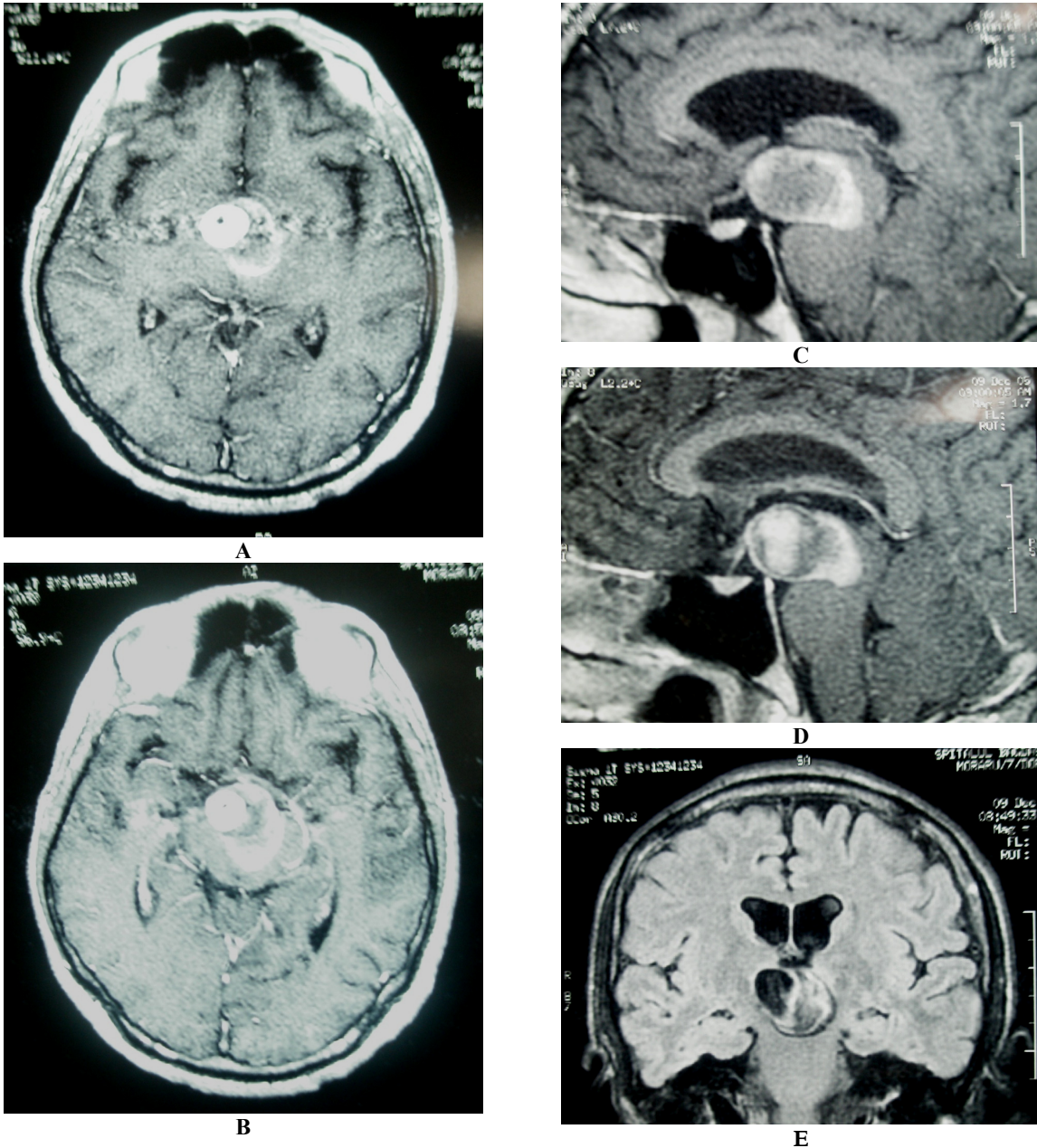

**Figure 1** MRI examination described an partial thrombosed aneurysm: well defined mass of 32/26/21 mm, with heterogeneous signal and with central enhance contrast (**Figure A and B** – axial T1 section). The location is interpeduncular retroselar posterior to optochiasmatic region, and compress the left peduncle, leading to compression on right thalamic and subthalamic region (as shown in figure **C, D** on midline sagittal sections and **E** on pons coronal section)



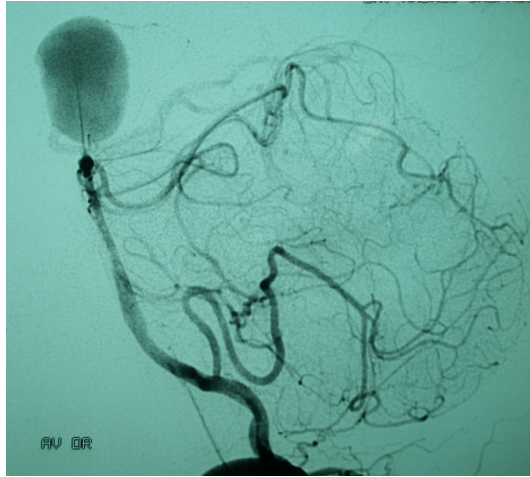

A



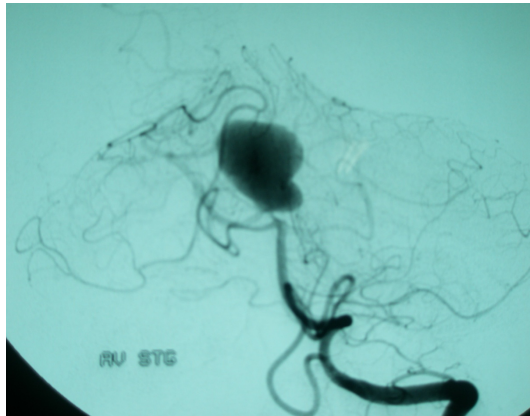

B



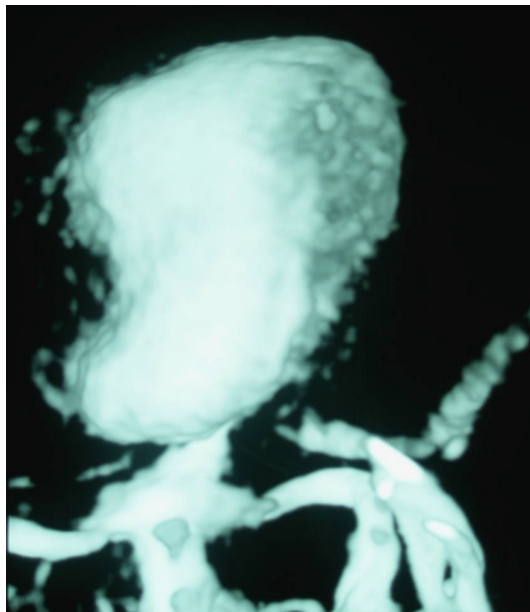

C

**Figure 2** Four-vessel angiography: the saccular aneurysm with maximum diameter 22 mm at the right P1 segment of the posterior cerebral artery located, at approximately 3 mm from the basilar trunk origin, with the highest axis oriented superiorly; the aneurysm compresses both PCA origin especially left (**Figures A and B**). Also the 3D reconstruction (**Figure C**) was available.

On psychiatric exam: the patient had temporal and spatial disorientation, with marked slowed ideative rhythm, marked memory deficits for late and recent events, answers with long latencies, mostly irrelevant, inadequate behavior. The history of the actual episode provided by the family show the actual symptoms (disorientation, confusion, irritability) started suddenly several days ago, with increasing intensity thereafter. An extremely important aspect was the change in patient's sexual behavior, as he started to behave with zoophilic tendencies. Therefore, the patient's wife said the first intriguing sign in patient's behavior (that appeared few weeks ago) was the sexual interest towards the hens in his own yard, as she found him several times in explicit postures. At those moments the patient was not able to coherently explain what he was doing. The family members did nothing but to closely watch the patient and they brought him to the hospital only when his behavior became grossly disorganized.

Considering the major risks of surgical intervention, based on the deep location of the aneurysm, a conservative approach was decided, and the patient was referred to a neurologic department.

Diagnosis at discharge (according to ICD-10):

1. Giant partial thrombosed unruptured aneurysm of right posterior cerebral artery.
2. Right peripheral facial palsy.

### 3. Other sexual preferences.

The patient died several weeks after due to the rupture of the aneurysm.

## Discussion

Data from English-literature available on pub-med do not present any case of a patient with neurosurgical condition in comorbidity, namely the aneurysm, with a paraphilic behavior. The presented case represents, according to the authors knowledge, the only case reported until now presenting a cerebral aneurysm as the cause of a zoophilic behavior. Even more, the psychiatric nosographies (ICD-10, DSM-IV-TR) do not include a valid code for a paraphilic disorder due to a general medical condition. This disorder will probably receive more attention in the DSM-V (16,25)

This cause-effect association is due to the aneurysm's location in a region which accounts for the instinctive life (compression on sub-thalamic region and on limbic system). The rapid development of the symptoms, in several weeks from the onset of the inadequate behavior, might indicate an aneurysm's growing in dimensions, with increasing compression on these cerebral structures. Should the patient's family have brought him earlier at the hospital, the neurosurgical condition would have been totally different. Delaying presentation at the hospital presumably resulted in an enlargement of the aneurysm and in cerebral compression to the point when the operatory risk became unacceptable. Nonetheless, the patient died several weeks after the discharge, the cause of death being the aneurysm's rupture.

Several case reports described various clinical symptoms in patients with interpeduncular aneurysms. Choreic

movements represented the clinical presentation of an giant unruptured aneurysm impinging upon the left thalamus, putamen, globus pallidus, cerebral peduncle, midbrain, and subthalamic nucleus (4). Other movement disorders like hemibalism (34)(30) or paroxysmal dyskinesia (14) were associated with subthalamic lesions. Interpeduncular basilar aneurysm was found as cause of progressive locked-in syndrome (19). Depressive symptoms were the clinical equivalent of the aneurysm due to subthalamic lesions (22).

Zoophylia, as paraphilic behaviour, has different approaches: an ethical/moral and legal approach (15), that led to the need of a clasification and nosological unification as terms of zoophilism, bestiality, zooerasty and zoorasty have been used (2).

Several studies, mentioned that the prevalence of zoophylia seems to be overlooked and therefore stress the need of questions exploring this topic that should be included in the psychiatric interview. (3,6). In a study performed in 1991, psychiatric patients were found to have a statistically significant higher prevalence rate (55%) of bestiality than the control groups (10% medical in-patients and 15% psychiatric staff) (3).

The only link we could found related to the organic pathway of the lesion in subthalamic area with our case, is another case report on a patient with Parkinson disease who developed zoophilia as a possible complication of dopaminergic therapy (17). The 74-year old man started the treatment with controlled-release levodopa and increased dose of bromocriptine for marked disability during the off periods and severe peak-of-dose dyskinesias. He developed hypersexuality

with zoophilia 5 days after the initiation of treatment. This abnormal behavior ceased 2 days after the doses were reduced.

The pedunculo-pontine nucleus was described as playing a role in the pathophysiology of Parkinson's disease (8, 37). There are several case reports where hypersexuality is linked to dopaminergic drug treatment in parkinsonian patients (38) (39) (29, 32) (9, 35). On the other hand, selective serotonin reuptake inhibitors have been used in the treatment of paraphilias (23).

As regard to the neurobiology of paraphilia and the known endocrinological, pathophysiological and genetic aspects of this disorders, in an elegant review, Jordan et al (18), discussed about the role of changes in hypothalamic-pituitary function, prolactin levels, and dopaminergic or serotonergic functions. As the pedunculo-pontine nucleus has a role in the pathophysiology of Parkinson's disease (8, 37) as mentioned above, we can speculate that lesions in this zone can be linked to zoophilia.

## Conclusion

We present a patient with zoophilic behavior as result to an aneurysm of the posterior cerebral artery in the interpeduncular region with compression in subthalamic areas. This peculiar condition was produced probably by organic disruption of serotonergic-dopaminergic pathways. As zoophilia can occur in relation with several psychiatric and neurological conditions like treated Parkinson diseases, investigation of such behavior in the patient's interview should be useful.

## References

1. <http://www.mayoclinic.com/health/brain-aneurysm/DS00582>. Accessed 10-July-2011.
2. Aggrawal A. A new classification of zoophilia. *J Forensic Leg Med* 18(2):73-78, 2011.
3. Alvarez W.A. and Freinhar J.P. A prevalence study of bestiality (zoophilia) in psychiatric in-patients, medical in-patients, and psychiatric staff. *Int J Psychosom* 38(1-4):45-47, 1991.
4. Barreiro de Madariaga L.M., Sian J.E., Parera I.C. and Micheli F. Arm chorea secondary to an unruptured giant aneurysm. *Mov Disord* 18(11):1397-1399, 2003.
5. Begovac B., Begovac I. and Paladino J. [Delusional disorder of the paranoid type and unruptured intracerebral aneurysm--is there an association?]. *Acta Med Croatica* 62(1):61-64, 2008.
6. Bhatia M.S., Srivastava S. and Sharma S. 1. An uncommon case of zoophilia: a case report. *Med Sci Law* 45(2):174-175, 2005.
7. Bottger S., Prosiegel M., Steiger H.J. and Yassouridis A. Neurobehavioural disturbances, rehabilitation outcome, and lesion site in patients after rupture and repair of anterior communicating artery aneurysm. *J Neurol Neurosurg Psychiatry* 65(1):93-102, 1998.
8. Breit S., Lessmann L., Benazzouz A. and Schulz J.B. Unilateral lesion of the pedunculo-pontine nucleus induces hyperactivity in the subthalamic nucleus and substantia nigra in the rat. *Eur J Neurosci* 22(9):2283-2294, 2005.
9. Cannas A., Solla P., Floris G., Tacconi P., Loi D., Marcia E. and Marrosu M.G. Hypersexual behaviour, frotteurism and delusional jealousy in a young parkinsonian patient during dopaminergic therapy with pergolide: A rare case of iatrogenic paraphilia. *Prog Neuropsychopharmacol Biol Psychiatry* 30(8):1539-1541, 2006.
10. de Filippis S., Salvatori E., Bozzao A., Fantozzi L.M. and Martelletti P. Migraine with aura, bipolar depression, ACM aneurysm. A case report. *J Headache Pain* 6(2):93-96, 2005.
11. Demirgil B., Gunaldi O., Tugcu B., Postalci L., Colluoglu B., Tanriverdi O. and Asilturk M. Multiple aneurysms of the distal posterior inferior cerebellar artery: two case reports. *Minim Invasive Neurosurg* 51(5):249-252, 2008.
12. Etches S.M., Schmidt M., Alda M., Hajek T. and Kahn D.A. Resolution of bipolar II and panic disorders following subarachnoid hemorrhage. *J Psychiatr Pract* 15(2):145-149, 2009.
13. Fotopoulou A., Conway M., Griffiths P., Birchall D. and Tyrer S. Self-enhancing confabulation: revisiting the motivational hypothesis. *Neurocase* 13(1):6-15, 2007.
14. Garcia-Ruiz P.J., Villanueva V., Gutierrez-Delgado E., Echeverria A., Perez-Higueras A. and Serratosa J.M.

- Subthalamic lesion and paroxysmal tonic spasms. *Mov Disord* 18(11):1401-1403, 2003.
- 15.Hensley C., Tallichet S.E. and Dutkiewicz E.L. Childhood bestiality: a potential precursor to adult interpersonal violence. *J Interpers Violence* 25(3):557-567, 2010.
- 16.Hinderliter A.C. Defining paraphilia in DSM-5: do not disregard grammar. *J Sex Marital Ther* 37(1):17-31, 2011.
- 17.Jimenez-Jimenez F.J., Sayed Y., Garcia-Soldevilla M.A. and Barcenilla B. Possible zoophilia associated with dopaminergic therapy in Parkinson disease. *Ann Pharmacother* 36(7-8):1178-1179, 2002.
- 18.Jordan K., Fromberger P., Stolpman G. and Muller J.L. The Role of Testosterone in Sexuality and Paraphilia-A Neurobiological Approach. Part II: Testosterone and Paraphilia. *J Sex Med*, 2011.
- 19.Khan S.I., Beaujon W. and Ross E.D. Interpeduncular basilar aneurysm causing progressive locked-in syndrome: to coil or not to coil. *Eur Neurol* 60(3):159-161, 2008.
- 20.King J.T., Jr., Kassam A.B., Yonas H., Horowitz M.B. and Roberts M.S. Mental health, anxiety, and depression in patients with cerebral aneurysms. *J Neurosurg* 103(4):636-641, 2005.
- 21.King J.T., Jr., Tsevat J. and Roberts M.S. Cognitive impairment and preferences for current health. *Health Qual Life Outcomes* 7:1, 2009.
- 22.Klein J., Winter C., Coquery N., Heinz A., Morgenstern R., Kupsch A. and Juckel G. Lesion of the medial prefrontal cortex and the subthalamic nucleus selectively affect depression-like behavior in rats. *Behav Brain Res* 213(1):73-81, 2010.
- 23.Kraus C., Strohm K., Hill A., Habermann N., Berner W. and Briken P. [Selective serotonin reuptake inhibitors (SSRI) in the treatment of paraphilia]. *Fortschr Neurol Psychiatr* 75(6):351-356, 2007.
- 24.Kreitschmann-Andermahr I., Poll E., Hutter B.O., Reineke A., Kristes S., Gilsbach J.M. and Saller B. Quality of life and psychiatric sequelae following aneurysmal subarachnoid haemorrhage: does neuroendocrine dysfunction play a role? *Clin Endocrinol (Oxf)* 66(6):833-837, 2007.
- 25.Krueger R.B. Critical appraisals of the proposed DSM-5 paraphilia diagnoses. *J Am Acad Psychiatry Law* 39(2):237, 2011.
- 26.Liechty J.A. and Heinzekehr J.B. Caring for those without words: a perspective on aphasia. *J Neurosci Nurs* 39(5):316-318, 2007.
- 27.LoCurto M. and Peera M.A. Temporal lobe seizures from a posterior cerebral artery aneurysm presenting as memory flashbacks. *CJEM* 11(4):389-392, 2009.
- 28.Mavaddat N., Kirkpatrick P.J., Rogers R.D. and Sahakian B.J. Deficits in decision-making in patients with aneurysms of the anterior communicating artery. *Brain* 123 ( Pt 10):2109-2117, 2000.
- 29.Nielssen O.B., Cook R.J., Joffe R., Meagher L.J. and Silberstein P. Paraphilia and other disturbed behavior associated with dopaminergic treatment for Parkinson's disease. *Mov Disord* 24(7):1091-1092, 2009.
- 30.Nishioka H., Taguchi T., Nanri K. and Ikeda Y. Transient hemiballism caused by a small lesion of the subthalamic nucleus. *J Clin Neurosci* 15(12):1416-1418, 2008.
- 31.Perea Bartolome M.V., Ladera Fernandez V. and Maillo Sanchez A. [Long-term cognitive deficits in patients operated on for cerebral aneurysm by craniotomy and clipping]. *Neurologia* 24(6):379-385, 2009.
- 32.Pineau F., Schupbach M., Corvol J.C., Flamand-Rouviere C., Vidailhet M. and Roze E. Long-standing paraphilia induced by dopamine agonists in Parkinson's disease. *Mov Disord* 25(7):963-965, 2010.
- 33.Preiss M., Koblihova J., Netuka D., Klose J., Charvat F. and Benes V. Ruptured cerebral aneurysm patients treated by clipping or coiling: comparison of long-term neuropsychological and personality outcomes. *Zentralbl Neurochir* 68(4):169-175, 2007.
- 34.Renard D., Le Floch A., Castelnovo G., Collombier L., Kotzki P.O. and Labauge P. Hemiballism due to an ipsilateral subthalamic nucleus lesion. *J Neurol* 258(3):507-509, 2011.
- 35.Shapiro M.A., Chang Y.L., Munson S.K., Okun M.S. and Fernandez H.H. Hypersexuality and paraphilia induced by selegiline in Parkinson's disease: report of 2 cases. *Parkinsonism Relat Disord* 12(6):392-395, 2006.
- 36.Szakacs R., Kalman J., Barzo P., Sas K. and Janka Z. [Amnesic syndrome following lesion of the fornix or does reversible Korsakow's syndrome exist?]. *Neuropsychopharmacol Hung* 9(1):39-43, 2007.
- 37.Touchon J.C., Moore C., Frederickson J. and Meshul C.K. Lesion of subthalamic or motor thalamic nucleus in 6-hydroxydopamine-treated rats: effects on striatal glutamate and apomorphine-induced contralateral rotations. *Synapse* 51(4):287-298, 2004.
- 38.van Deelen R.A., Rommers M.K., Eerenberg J.G. and Egberts A.C. [Hypersexuality during use of levodopa]. *Ned Tijdschr Geneesk* 146(44):2095-2098, 2002.
- 39.Vogel H.P. and Schiffter R. Hypersexuality--a complication of dopaminergic therapy in Parkinson's disease. *Pharmacopsychiatria* 16(4):107-110, 1983.