Henry Ford Hospital Medical Journal

Volume 26 | Number 1

Article 5

3-1978

Chondrosarcoma: A Report of 65 Cases

Kent K. Wu

Edwin R. Guise

Harold M. Frost

C. Leslie Mitchell

Follow this and additional works at: https://scholarlycommons.henryford.com/hfhmedjournal



Part of the Life Sciences Commons, Medical Specialties Commons, and the Public Health Commons

Recommended Citation

Wu, Kent K.; Guise, Edwin R.; Frost, Harold M.; and Mitchell, C. Leslie (1978) "Chondrosarcoma: A Report of 65 Cases," Henry Ford Hospital Medical Journal: Vol. 26: No. 1, 39-46.

Available at: https://scholarlycommons.henryford.com/hfhmedjournal/vol26/iss1/5

This Article is brought to you for free and open access by Henry Ford Health System Scholarly Commons. It has been accepted for inclusion in Henry Ford Hospital Medical Journal by an authorized editor of Henry Ford Health System Scholarly Commons.

Chondrosarcoma: A Report of 65 Cases

Kent K. Wu, MD,* Edwin R. Guise, MD,** Harold M. Frost, MD,*** and C. Leslie Mitchell, MD****

A statistical analysis is presented of 65 cases of chondrosar-coma treated at Henry Ford Hospital from 1916 to 1976, with adequate follow-up data.

Address reprint requests to Dr. Wu, Department of Orthopaedic Surgery, Henry Ford Hospital, 2799 W Grand Blvd, Detroit, MI 48202

Introduction

CHONDROSARCOMA is a relatively common, malignant, primary bone tumor, surpassed in frequency only by multiple myeloma and osteogenic sarcoma.

Chondrosarcoma usually originates in the large long bones (femur, tibia, humerus, etc.) or in the large flat bones (ilium, scapula, etc.). Orthopaedic surgeons are frequently involved in treating this tumor, since surgical removal is still the treatment of choice.

This paper presents a statistical analysis drawn from 65 cases of chondrosarcoma treated at Henry Ford Hospital from 1916 to 1976, with adequate follow-up data. These include 54 cases of primary chondrosarcoma (a malignant cartilaginous tumor arising *de novo* in a particular site), 9-16 four of secondary chondrosarcoma (a malignant cartilaginous tumor arising in a preexisting bone or soft tissue lesion), 7-21 five of extraskeletal chondrosarcoma, 22-27 one of synovial chondrosarcoma, and one of juxta-cortical (periosteal) chondrosarcoma. (See Table I)

Of the 65, the 54 cases of primary chondrosarcoma and the four cases of secondary chondrosarcoma are discussed in the following analysis. The remaining cases of extraskeletal, synovial, and periosteal chondrosarcoma were excluded because of their rare occurrence and unpredictable clinical behavior.

Clinical Features

Race, sex, and age distribution

There were 51 white and seven black patients, 31 of whom were men and the remaining 27 women. The youngest patient was 8 years old and the oldest 87 (Table I).

^{*} Department of Orthopaedic Surgery, Henry Ford Hospital

^{**} Chairman, Department of Orthopaedic Surgery, Henry Ford Hospital

^{***} Formerly, Chairman, Department of Orthopaedic Surgery, Henry Ford Hospital. Presently with Southern Colorado Clinic, 2002 Lake Avenue, Pueblo, CO 81004

^{****} Formerly, Chairman, Department of Orthopaedic Surgery, Henry Ford Hospital

TABLE I

Type of Chondrosarcoma	Total Cases	Age	Sex	Location	Treatment	Results
Primary	54			See Figures 1 and 2		
		23	F	Left Distal Femur	Hip Disarticulation	Alive and Well 5 Years Later
Secondary	4	47	F	Proximal Phalanx of Right Index Finger	Ray Amputation	Alive and Well 10 Years Later
		46	М	Left Distal Femur	Hip Disarticulation	Died 8 Months Later from Metastases
		23	М	Left Proximal Femur	Hemipelvectomy	Died 6 Months Later from Metastases
Extraskeletal		87	М	Left Hand	Radical Excision Plus Irradiation	Died 17 Months Later from Metastases
	5	55	М	Right Vastus Medialis Muscle	Removal of Vastus Medialis Muscle	Alive and Well a Year Later
		28	F	Mediastinum	Radical Excision	Lost to Follow-up
		20	М	Left Vastus Lateralis Muscle	En-bloc Excision of Vastus Lateralis Muscle	Alive and Well a Year Later
		69	F	Right Thigh	Radical Excision Plus Irradiation	Died 8 Months Later from Metastases
Synovial	1	33	М	Right Knee	Above Knee Amputation	Alive and Well 7 Years Later
Periosteal	1	56	М	Right Thumb	Amputation of Thumb	Died 2 ¾ Years Later from an Automobile Accident

Tumor location

The femur, tibia, ilium, and humerus in descending order account for over 65% of the chondrosarcomas in our series (Table 2).

Signs and symptoms

Pain and swelling were the most common complaints. In addition, chondrosarcoma can cause many other symptoms by simply interfering with the normal functions of adjacent tissues. For example, pathological fractures occurred in two femora, one humerus, and one calcaneus in this series. One distal femoral and two proximal tibial chondrosarcomas were accompanied by significant muscular atrophy, synovial effusion, and loss of range of motion of the knees. By

obstructing the superior vena cava, the mediastinal chondrosarcoma caused dyspnea, cyanosis, and marked swelling of the head, neck, and both upper extremities. One large, recurrent chondrosarcoma of the ilium grew into the abdominal cavity and caused complete bowel obstruction. Another lumbar chondrosarcoma produced pain, paresthesia, and muscular weakness of the leg by impinging on the lumbar nerve roots.

Roentgenographic Manifestations

Most of our chondrosarcomas were metaphyseal tumors, although large chondrosarcomas did also involve the diaphysis.

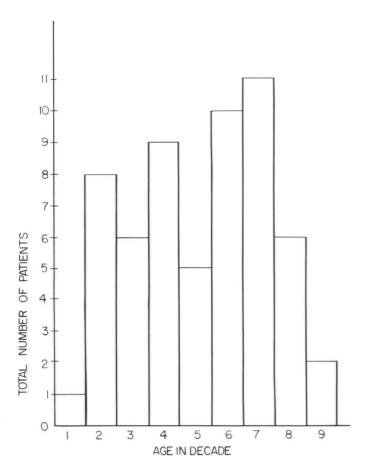

Fig. 1
Age distribution of 58 chondrosarcomas of bone

When a chondrosarcoma is centrally located, trabecular and inner cortical destruction as well as outer cortical expansion, thickening, and sclerosis are the common radiological features (Figure 3). However, when a chondrosarcoma is peripherally located, the irregular calcification in its lobules frequently gives it a "cauliflower" appearance (Figure 4).

Pathology

1. Gross

The glistening, bluish-white appearance, the multi-lobulated configuration and the many foci of yellowish, chalky calcification identify it as a cartilaginous tumor. Foci of hemorrhage and cysts can also be seen (Figure 5).

2. Microscopic

It is our observation that chondrosarcoma can be differentiated from other benign cartilaginous lesions by its increased cellularity and mitotic figures, by the presence of

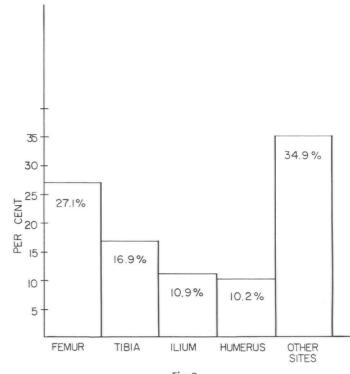

Fig. 2 Location of 58 chondrosarcomas of bone

pleomorphic, plump and hyperchromatic cells, by the frequent appearance of many double-nucleated lacunae, and by the existence of bizarre, giant cartilage cells (Figures 6 and 7).

Treatment

Before the advent of chemotherapeutic agents, inoperable primary and metastatic chondrosarcomas were treated with a tumor dose of irradiation of approximately 5,000 rads each. The same tumors are now treated with both irradiation and chemotherapy. Three patients in our series refused surgery and were treated with combined radiation and systemic chemotherapy. Unfortunately, they all succumbed to their disease within a short time. Of the three patients who underwent pulmonary resection for a well-localized pulmonary metastasis, only one of them is still alive more than two years after his lobectomy.

Over 90% of our patients had amputation or radical resection of one kind or other. The amputation was usually performed through the normal tissues proximal to the joint of the bone containing the chondrosarcoma (e.g., above-knee amputation for tibial or fibular lesion; hip disarticulation for distal femoral lesion; hindquarter amputation for proximal femoral lesion; above-elbow amputation for radial or ulnar lesion; shoulder disarticulation for distal humeral

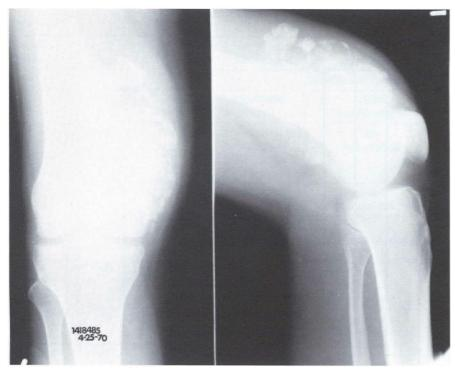

Fig. 4 Typical peripheral chondrosarcoma of the femur demonstrating the so-called "cauliflower" appearance of the tumors.

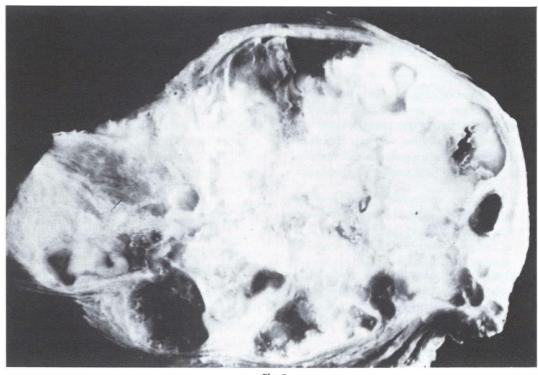

Fig. 5

The cross section of a large pelvic chondrosarcoma showing the glistening appearance, multilobulated configuration, and foci of chalky calcification, hemorrhage, and cysts.

Chondrosarcoma

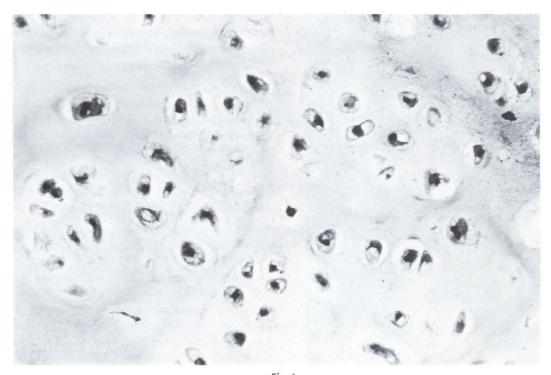

Fig. 6
Photomicrograph (X450, H & E) showing increased cellularity, plump and hyperchromatic nuclei, and several binucleated lacunae.

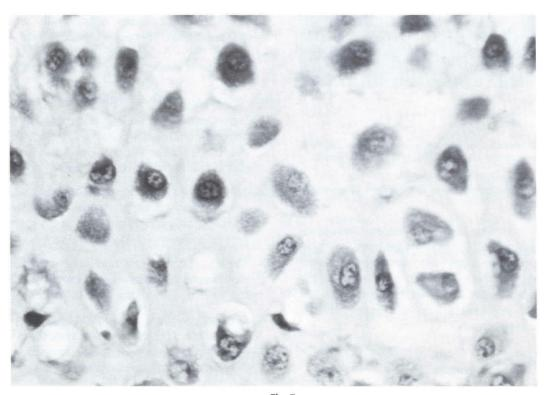

Fig. 7
Photomicrograph (X900, H & E) showing the large malignant cartilage cells with abundant cytoplasm which nearly fills the lacunae. Also note the large nuclei with prominent nucleoli.

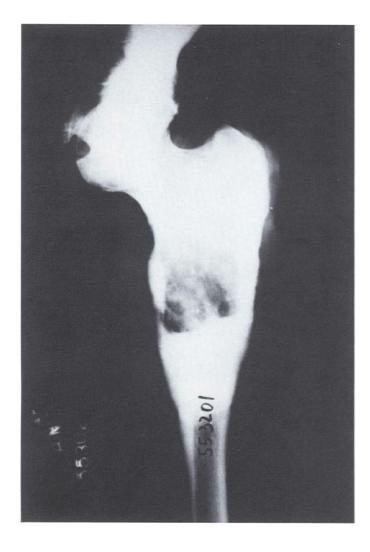

Fig. 3

Typical central chondrosarcoma of the femur showing inner cortical destruction and outer cortical expansion, thickening, and sclerosis.

lesion; and forequarter amputation for proximal humeral lesion).

However, at the present time, we prefer to combine chemotherapy with less radical surgical procedures, such as segmental resection followed by various methods of bone grafting or custom-made endoprostheses to replace the removed tumorous bones, provided that the tumors have not already invaded the adjacent soft tissues, especially the major neurovascular structures.

Prognosis

Follow-up periods of these 58 cases of chondrosarcoma ranged from one to 27 years. Thirty-seven patients (64%) died from their tumors within the first five years. Twenty-one

patients (36%) were free of tumors five to 27 years after surgical treatment. Secondary chondrosarcoma seemed to have a worse prognosis than the primary chondrosarcoma (50% vs 36% five-year survival rate).

For patients who had constitutional symptoms, such as recent weight loss, weakness, malaise, fever, anorexia, night sweats, etc., the prognosis was very poor, because sooner or later detectable metastases would appear and eventually cause the patient's death.

The chondrosarcomas of the hands and feet had a favorable course following appropriate treatments; all patients have survived five to 17 years free of disease.

Two of our five cases of extraosseous chondrosarcoma have already died from their malignant disease, including one case of extraosseous chondrosarcoma of the hand, which usually has a somewhat more favorable long-term prognosis. In another patient, the tumor recurred in her mediastinum and was not completely excised. She was lost to follow-up and is presumed dead. Since two remaining survivors have been followed for only one year post-operatively, their long-term survival cannot be absolutely certain at the present time. These facts indicate that extraosseous chondrosarcoma appears to have a worse prognosis than skeletal chondrosarcoma.

We cannot draw any statistically significant conclusion about the single cases of synovial and periosteal chondrosarcoma.

Summary

- 1. Sixty-five cases of skeletal and extraskeletal chondrosar-comas, including 54 primary, four secondary, five extraskeletal, one synovial, and one periosteal chondrosarcoma, have been presented.
- 2. Fifty-one white and seven black patients (31 men and 27 women) had either primary or secondary chondrosarcoma. A fairly broad and even age distribution from the second to the eighth decade was found in this series.
- 3. The femur, tibia, ilium, and humerus in descending order were found to be the most common locations, accounting for over 65% of the chondrosarcomas in our series.
- Pain and swelling were found to be the most common complaints. The less frequent symptoms include pathological fractures, effusion and impairments of adjacent joints, neurovascular compression, disuse muscular atrophy, etc.
- 5. Radical surgery was employed in most of the cases, but we now prefer segmental resection combined with

Chondrosarcoma

- chemotherapy and bone grafting or endoprostheses. Irradiation and chemotherapy were reserved for inoperable chondrosarcomas or those with widespread metastases. Pulmonary resection for well-localized metastasis met with limited success.
- Chondrosarcoma of the hands and feet had an excellent prognosis.
- 7. Secondary and extraosseous chondrosarcoma, as well as those exhibiting constitutional symptoms, tended to have a poorer prognosis.

References

- 1. Copeland, MM: Tumors of cartilagenous origin. Clin. Orthop 7:9, 1956
- Dahlin DC and Henderson ED: Chondrosarcoma; a surgical and pathological problem. J. Bone & Joint Surg 38A:1025, 1956
- Ghormley RK: Chondromas and chondrosarcomas of the scapula and innominate bone. Arch. Surg 63:48, 1951
- Henderson ED and Dahlin DC: Chondrosarcoma of bone a study of two hundred eighty-eight cases. J. Bone & Joint Surg 45A:1450, 1963
- Lichtenstein L and Jaffe HL: Chondrosarcoma of bone. Am. J. Pathol 19:553, 1943
- Marcove RC, Mike V, Hutter RVP, Huvos AG, Shoji H, Miller TR, and Kisloff R: Chondrosarcoma of the pelvis and upper end of the femur. J. Bone & Joint Surg 54A:461, 1972
- O'Neal LW and Ackerman LV: Chondrosarcoma of bone. Cancer 5:551, 1952
- Phelan JT and Cabrera A: Chondrosarcoma of bone. Surg Gynecol Obst 119:42-46, 1964
- Aegerter E and Kirkpatrick JA: Orthopaedic Diseases. Philadelphia, W. B. Saunders, 1968
- Dahlin DC: Bone Tumors, ed 2. Springfield, Illinois, Charles C. Thomas, 1967
- Geschickter CF and Copeland MM: Tumor of Bone, ed 3. Philadelphia, Lippincott. 1949
- Gilmer WS Jr, Kilgore W, and Smith H: Central cartilage tumors of bone. Clin. Orthop 26:81-103, 1963
- Jaffe HL: Tumors and Tumorous Conditions of the Bones and Joints. Philadelphia, Lea & Febiger, 1958
- 14. Lichtenstein L: Bone Tumors, ed 4. St. Louis, Mosby, 1972
- Lindblom A, Soderberg G, and Spjut HJ: Primary chondrosarcoma of bone. Acta Radiol 55:81, 1961
- Spjut HL, Dorfman HD, Fechner RE, and Ackerman LV: Tumors of Bone and Cartilage. Armed Forces Institute of Pathology, Washington, DC, 1970
- 17. Coley BL and Higinbotham NL: Secondary chondrosarcoma. *Ann. Surg* **139**:547, 1954
- Grabias S and Mankin HJ: Chondrosarcoma arising in histologically proved unicameral bone cyst. A case report. J. Bone & Joint Surg 56A:1501, 1974
- Hatcher CH and Campbell JC: Benign chondroblastoma of bone: Its histologic variations and a report of late sarcoma in site of one. Bull. Hosp. Joint Dis 12:411, 1951

- 20. Huvos AG, Higinbotham NL, and Miller TR: Bone sarcoma arising in fibrous dysplasia. *J. Bone & Joint Surg* **54A**:1047, 1972
- 21. Monro RS and Golding JSR: Chondrosarcoma of the ilium complicating hereditary multiple exostoses. *Brit. J. Surg* **39**:73, 1951
- 22. Ariel IM and Jacobs PA: Extraosseous chondrosarcoma arising from the tendon achilles. *Bull. Hosp. Joint Dis* **22**:129, 1961
- Goldenberg RR, Cohen P, and Steinlauf P: Chondrosarcoma of extraskeletal soft tissues. J. Bone & Joint Surg 49A:1487, 1967
- Kauffman SL and Stout AP: Extraskeletal osteogenic sarcomas and chondrosarcomas in children. Cancer 16:432, 1963
- Stout AP and Verner EW: Chondrosarcoma of extraskeletal soft tissues. Cancer 6:581, 1953
- Uehara H and Becker FP: Extraskeletal cartilagenous tumors. Report of two cases with review of the literature. Arch. Surg 80:319, 1960
- 27. Wirth JE and Shimkin MB: Chondrosarcoma of nasopharynx simulating juvenile angiofibroma. *Arch. Path* **36**:83, 1943
- Dunn EJ, McGavran HH, Nelson P, and Greer RB: Synovial chondrosarcoma. Report of a case. J. Bone & Joint Surg 56A:811, 1974
- Goldman RL and Lichtenstein L: Synovial chondrosarcoma. Cancer 17:1233, 1964
- King JW, Spjut HJ, Fechner RE, and Vanderpool DW: Synovial chondrosarcoma of the knee joint. J. Bone & Joint Surg 49A:1389, 1967
- 31. Mullins F, Berard CW, and Eisenberg SH: Chondrosarcoma following synovial chondromatosis. A case study. Cancer 18:1180, 1965
- 32. Nixon JE, Frank GR, and Chambers G: Synovial osteochondromatosis. With report of four cases, one showing malignant change. *U. S. Armed Forces Med. J* 11:1434, 1960
- Cooper RR: Juxtacortical chondrosarcoma. J. Bone & Joint Surg 47A:524, 1965
- 34. Jokl P, Albright JA, and Goodman AH: Juxtacortical chondrosarcoma of the hand. J. Bone & Joint Surg 53A:1370, 1971
- 35. Wu KK and Kelly AP: Periosteal (juxtacortical) chondrosarcoma: Report of a case occurring in the hand. J. Hand Surg 2:314-315, 1977
- 36. Dahlin DC and Henderson ED: Mesenchymal chondrosarcoma; further observations on a new entity. Cancer 15:410, 1962
- 37. Dowling EA: Mesenchymal chondrosarcoma. J. Bone & Joint Surg 46A:747-754, 1964
- 38. Goldman RL: Mesenchymal chondrosarcoma, a rare malignant chondroid tumor usually primary in bone. Report of a case arising in extraskeletal soft tissue. *Cancer* **20**:1494, 1967
- 39. Lichtenstein L and Bernstein D: Unusual benign and malignant chondroid tumors of bone. *Cancer* **12**:1142-1157, 1959
- Raskind R and Grant S: Primary mesenchymal chondrosarcoma of the cerebrum — Report of a case. J. Neurosurg 24:676, 1966
- 41. Sears WP, Tefft M, and Cohen J: Post-irradiation mesenchymal chondrosarcoma. A case report. *Pediatrics* **40**:254, 1967