

Henry Ford Health System

Henry Ford Health System Scholarly Commons

Diagnostic Radiology Articles

Diagnostic Radiology

1-1-2017

Multimodal Imaging in a Patient with Hemidystonia Responsive to GPi Deep Brain Stimulation.

Christos Sidiropoulos
Henry Ford Health System

Susan Bowyer
Henry Ford Health System, sbowyer1@hfhs.org

Andrew Zillgitt
Henry Ford Health System

Peter A. LeWitt
Henry Ford Health System, PLEWITT1@hfhs.org

Hassan Bagher-Ebadian
Henry Ford Health System, HBAGHER1@hfhs.org

See next page for additional authors

Follow this and additional works at: https://scholarlycommons.henryford.com/radiology_articles

Recommended Citation

Sidiropoulos C, Bowyer SM, Zillgitt A, LeWitt PA, Bagher-Ebadian H, Davoodi-Bojd E, Schwalb JM, Rammo R, Air E, and Soltanian-Zadeh H. Multimodal imaging in a patient with hemidystonia responsive to gpi deep brain stimulation. Case Rep Neurol Med 2017; 2017:9653520.

This Article is brought to you for free and open access by the Diagnostic Radiology at Henry Ford Health System Scholarly Commons. It has been accepted for inclusion in Diagnostic Radiology Articles by an authorized administrator of Henry Ford Health System Scholarly Commons.

Authors

Christos Sidiropoulos, Susan Bowyer, Andrew Zillgitt, Peter A. LeWitt, Hassan Bagher-Ebadian, Esmaeil Davoodi-Bojd, Jason M. Schwalb, Richard Rammo, Ellen L. Air, and Hamid Soltanian-Zadeh

Case Report

Multimodal Imaging in a Patient with Hemidystonia Responsive to GPi Deep Brain Stimulation

Christos Sidiropoulos,^{1,2} Susan M. Bowyer,³ Andrew Zillgitt,³ Peter A. LeWitt,¹ Hassan Bagher-Ebadian,⁴ Esmacil Davoodi-Bojd,⁴ Jason M. Schwalb,⁵ Richard Rammo,⁵ Ellen Air,⁵ and Hamid Soltanian-Zadeh⁶

¹Parkinson's Disease and Movement Disorders Program, Henry Ford Hospital, 6777 West Maple Road, West Bloomfield, MI, USA

²Department of Neurology and Ophthalmology, Michigan State University, 804 Service Road, A 217, East Lansing, MI 48824, USA

³Department of Neurology, Henry Ford Hospital, 2799 West Grand Blvd., Detroit, MI 48202, USA

⁴Image Analysis Laboratory, Departments of Neurology and Research Administration, Henry Ford Health System, Detroit, MI 48202, USA

⁵Department of Neurosurgery, Henry Ford Hospital, 2799 West Grand Blvd., Detroit, MI 48202, USA

⁶Image Analysis Laboratory, Departments of Radiology and Research Administration, Henry Ford Health System, Detroit, MI 48202, USA

Correspondence should be addressed to Christos Sidiropoulos; ccsidirop@gmail.com

Received 12 December 2016; Revised 2 May 2017; Accepted 28 May 2017; Published 4 July 2017

Academic Editor: Pablo Mir

Copyright © 2017 Christos Sidiropoulos et al. This is an open access article distributed under the Creative Commons Attribution License, which permits unrestricted use, distribution, and reproduction in any medium, provided the original work is properly cited.

Background. Dystonia is a syndrome with varied phenomenology but our understanding of its mechanisms is deficient. With neuroimaging techniques, such as fiber tractography (FT) and magnetoencephalography (MEG), pathway connectivity can be studied to that end. We present a hemidystonia patient treated with deep brain stimulation (DBS). **Methods.** After 10 years of left axial hemidystonia, a 45-year-old male underwent unilateral right globus pallidus internus (GPi) DBS. Whole brain MEG before and after anticholinergic medication was performed prior to surgery. 26-direction diffusion tensor imaging (DTI) was obtained in a 3 T MRI machine along with FT. The patient was assessed before and one year after surgery by using the Burke-Fahn-Marsden Dystonia Rating Scale (BFMDRS). **Results.** In the eyes-closed MEG study there was an increase in brain coherence in the gamma band after medication in the middle and inferior frontal region. FT demonstrated over 50% more intense ipsilateral connectivity in the right hemisphere compared to the left. After DBS, BFMDRS motor and disability scores both dropped by 71%. **Conclusion.** Multimodal neuroimaging techniques can offer insights into the pathophysiology of dystonia and can direct choices for developing therapeutics. Unilateral pallidal DBS can provide significant symptom control in axial hemidystonia poorly responsive to medication.

1. Introduction

Since dystonia syndromes arise from multiple etiologies, study of hemi-involvement potentially can offer insights into its pathophysiology. With neuroimaging techniques, such as diffusion tractography (DT) to assess structure and magnetoencephalography (MEG) to describe brain function, pathway connectivity can be studied for a better understanding of dystonia mechanisms. The former utilizes multidirectional gradients of magnetic fields to assess diffusion of water molecules and eventually help define tracts of

white matter, whereas the latter is based on detection of weak brain magnetic fields and offers excellent temporal and very good spatial resolution. We present a DBS-treated hemidystonia patient whose studies provide a multiregional view of dystonia's impact.

2. Materials and Methods

After 10 years of persistent, slowly progressive, isolated, left axial phasic hemidystonia, involving the trunk but not the limbs, a 45-year-old right handed male presented to our

center for consideration of unilateral right globus pallidus internus (GPI) deep brain stimulation (DBS). Previous trials of anticholinergics and benzodiazepines at higher doses were poorly tolerated due to side effects. MRI of the brain was normal, genetic testing was not available due to financial reasons, and family history was negative. Before surgery, MEG Coherence Source Image (CSI) analysis [1] before and after anticholinergic medication (trihexyphenidyl 2 mg) was performed during rest with eyes open and closed, using a 148 channel whole head magnetometer system in a magnetically shielded room. MRI was used to construct the cortical source model (4,000 locations distributed to represent the same amount of gray matter). MEG-CSI analysis was used to localize highly coherent activity in the brain. For each active source, the average coherence across frequencies and sources was calculated. The 10 min rest state MEG recording was divided into 80 data segments of 7.5-second duration. For each segment, neuronal source signals were identified using an independent component analysis (ICA) spatiotemporal decomposition technique developed to extract signals from distinct compact sources that demonstrate burst behavior and minimal temporal overlap with other active sources. The MR-FOCUSS source imaging technique (Moran et al., 2005) was applied to further process the source signals. Apart from the imaging algorithm, the cross-spectrum between ICA signals was calculated and a sequence of Fast Fourier Transform (FFT) spectra was applied using 0.5 s windows and 25% overlap with FFT amplitudes for 24 frequency bins of 2 Hz width between 3 and 50 Hz. The coherence between all pairings of active cortical locations within each of the 24 frequency bins was subsequently calculated along with the average coherence across frequencies and sources for each active source. Based on these calculations brain maps demonstrating areas with strong connectivity were produced.

Moreover, in the context of preoperative workup, T1-weighted and diffusion tensor imaging (DTI) data were obtained in a 3 Tesla MRI machine (GE Medical Systems, Milwaukee, USA). The T1-weighted images were acquired as a 3D volume ($256 \times 256 \times 174$) using a spoiled gradient echo sequence with TR/TI/TE = 10400/4500/300 ms, flip angle = 15° , and voxel size = $0.9375 \times 0.9375 \times 1 \text{ mm}^3$. DTI images were acquired using echo planar imaging (EPI) with TR/TI/TE = 7500/0/76 ms, flip angle = 90° , voxel size = $0.9375 \times 0.9375 \times 2.6 \text{ mm}^3$, 3D reconstructed volume = $256 \times 256 \times 67$, b -value = 1000 s/mm^2 , 25 diffusion gradient directions, and a baseline non-diffusion-weighted image.

The pre-OP T1-weighted images were processed and labeled automatically using FreeSurfer software tool [2]. Three cortical areas (somatosensory, premotor, and motor cortex) were used in our analysis. In addition, the regions of interest (ROI) on the post-OP T1-weighted images were drawn manually by two experts (E.A., R.R.). In the right hemisphere, the ROI was the mean between the two clinically effective contacts (0 and 1 in this case) whereas the left ROI was the mirror image of the right (no DBS performed on the left side). The effective contacts were the two most ventral ones, in a double monopolar mode, with case as the anode. Then, the cortical regions and the ROIs were coregistered to the DTI space for further analysis.

The DTI images were processed using the MRtrix software tool [3]. The fiber maps were generated using probabilistic tractography starting from each dilated ROI, until 10,000 fibers (minimum length of 10 mm) were extracted. The number of fibers connecting each ROI to the three cortical areas and the entire cortex (in each hemisphere) was counted and normalized to the total number of fibers reaching the cortex. This value is defined as the DT connectivity.

3. Results

The patient was assessed before and one year after surgery by a movement disorders neurologist (C. S.) using the Burke-Fahn-Marsden Dystonia Rating Scale (BFMDRS). The active contacts remained at the time of postsurgery evaluation and image analysis. With DBS treatment, BFMDRS motor and disability scores both dropped by 71% (from 28/120 to 8) motor and (from 7/30 to 2) disability at one year.

MEG-CSI imaging (3–50 Hz) showed involvement of the right cerebellar hemisphere, premedication state, and peaks in the whole brain coherence in the beta (12.5–30 Hz) and gamma bands (25–100 Hz) (peaks at 13 Hz (COH .37) and 24 Hz (COH .36)). After medication there was involvement of the right and left cerebellar hemisphere and higher whole brain coherence in the beta and gamma bands at 13 Hz (COH .40) and 28 Hz (COH .40), respectively (Figure 1).

Ipsilateral DTI connectivity was approximately 50% stronger for the right hemisphere compared to the left for each one of the three cortical areas of interest (Figure 2; see also supplementary data for number of fibers reaching the sensory, motor, and premotor cortex, L/R, 62/106, 41/75, 82/121, resp., in Supplementary Material available online at <https://doi.org/10.1155/2017/9653520>).

4. Conclusions

In this case study, microstructural asymmetries as seen on DT correlated well with the clinical phenotype, where there was a left axial tilt, and provide further evidence in support of dystonia as a network disorder [4]. Moreover, the clinically effective contacts (0 and 1 in our patient) did target projections to cortical areas previously identified to be involved in dystonia, like the primary motor and sensory cortex [5–7]. Unilateral pallidal DBS provided considerable clinical improvement, in this patient with asymmetric presentation, as expected and supported by stronger connectivity in the right hemisphere. Furthermore, this is the first study using MEG in hemidystonia. In this study, we have shown (i) asymmetries in functional and structural connectivity, (ii) an increase in whole brain coherence in the beta and gamma bands after medication, and (iii) an involvement of the cerebellum in dystonia as reported before [8, 9]. The increase in gamma band coherence may indicate a partial restoration of intracortical inhibition, typically deficient in patients with dystonia, and local increase in GABA levels, as shown in other studies [10]. Neuronal oscillations during motor movement have been associated with a reduction in alpha (8–12.5 Hz) and beta (12.5–30 Hz) oscillations in EEG

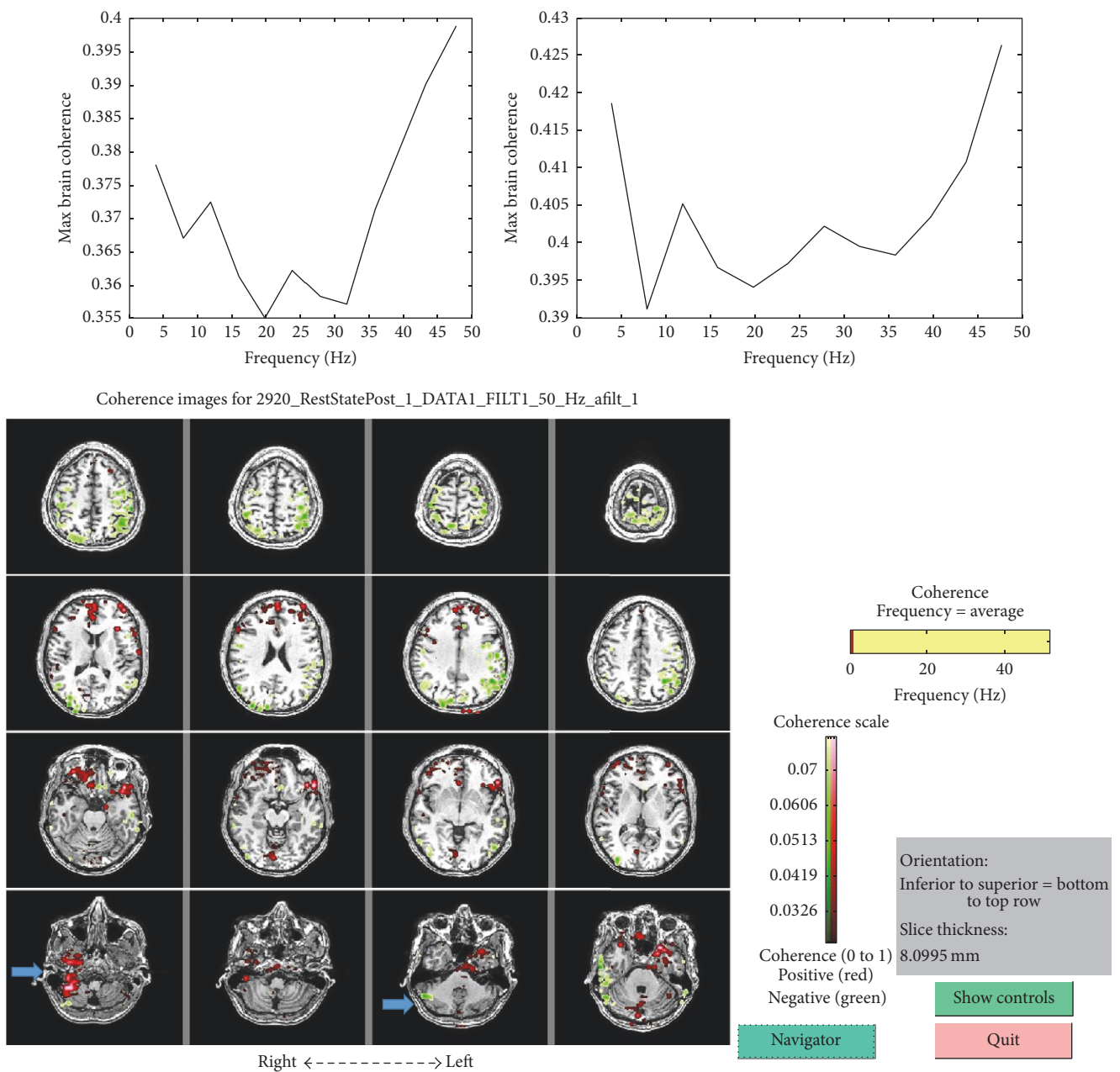

FIGURE 1: MEG-CSI imaging showing coherence level graphs pretreatment peaks at 13 and 24 Hz (left) and posttreatment peaks at 13 and 28 Hz (right). Pretreatment high coherence is shown in green and posttreatment in red. Arrows indicate cerebellar involvement.

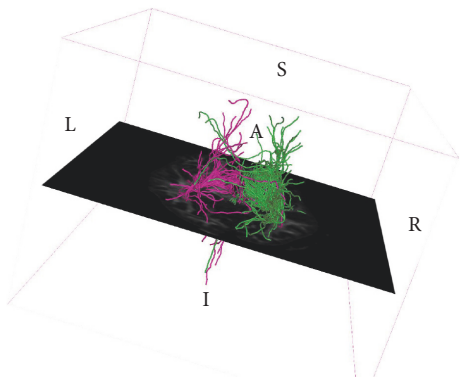

FIGURE 2: DTI fiber tracking imaging showing fiber tracts indicating stronger connectivity of the right ROI compared to the left to the three cortical areas of interest.

activity when subjects made a movement. Brain activity in the 10 Hz rhythms has been recorded with EEG that are linked to cerebellar activation.

Larger case series, in a broader spectrum of clinical phenotypes, utilizing multiparametric imaging could offer further insights into the pathophysiology of dystonia and hence enhance therapeutic approaches.

Disclosure

An earlier version of this work has been presented as a poster at Abstracts of the Twentieth International Congress of Parkinson's Disease and Movement Disorders.

Conflicts of Interest

The authors report no pertinent financial disclosures.

Authors' Contributions

C. Sidiropoulos was responsible for research conception. S. M. Bowyer, C. Sidiropoulos, and H. Soltanian-Zadeh were responsible for research organization. E. Air, S. M. Bowyer, H. Bagher-Ebadian, E. Davoodi-Bojd, R. Rammo, J. M. Schwalb, C. Sidiropoulos, H. Soltanian-Zadeh, and A. Zillgitt were responsible for research execution. S. M. Bowyer, C. Sidiropoulos, and H. Soltanian-Zadeh were responsible for statistical analysis design. S. M. Bowyer, H. Bagher-Ebadian, E. Davoodi-Bojd, J. M. Schwalb, C. Sidiropoulos, H. Soltanian-Zadeh, and A. Zillgitt were responsible for statistical analysis execution. S. M. Bowyer, C. Sidiropoulos, and H. Soltanian-Zadeh were responsible for statistical analysis review and critique. C. Sidiropoulos was responsible for writing of the first draft of the manuscript. E. Air, S. M. Bowyer, P. A. LeWitt, C. Sidiropoulos, and H. Soltanian-Zadeh were responsible for review and critique of the manuscript.

Acknowledgments

The authors would like to thank Dr. Stanton Elias, Department of Neurology Chair, for providing intramural funds and Dr. Suresh Patel, Division of Neuroradiology Chief, at Henry Ford Health System.

References

- [1] K. Elisevich, N. Shukla, J. E. Moran et al., "An assessment of MEG coherence imaging in the study of temporal lobe epilepsy," *Epilepsia*, vol. 52, no. 6, pp. 1110–1119, 2011.
- [2] B. Fischl, D. H. Salat, E. Busa et al., "Whole brain segmentation: automated labeling of neuroanatomical structures in the human brain," *Neuron*, vol. 33, no. 3, pp. 341–355, 2002.
- [3] B. Jeurissen, A. Leemans, J.-D. Tournier, D. K. Jones, and J. Sijbers, "Investigating the prevalence of complex fiber configurations in white matter tissue with diffusion magnetic resonance imaging," *Human Brain Mapping*, vol. 34, no. 11, pp. 2747–2766, 2013.
- [4] M. Niethammer, M. Carbon, M. Argyelan, and D. Eidelberg, "Hereditary dystonia as a neurodevelopmental circuit disorder: evidence from neuroimaging," *Neurobiology of Disease*, vol. 42, no. 2, pp. 202–209, 2011.
- [5] W. Bara-Jimenez, M. J. Catalan, M. Hallett, and C. Gerloff, "Abnormal somatosensory homunculus in dystonia of the hand," *Annals of Neurology*, vol. 44, no. 5, pp. 828–831, 1998.
- [6] C. Delmaire, M. Vidailhet, D. Wassermann et al., "Diffusion abnormalities in the primary sensorimotor pathways in writer's cramp," *Archives of Neurology*, vol. 66, no. 4, pp. 502–508, 2009.
- [7] V. E. Rozanski, C. Vollmar, J. P. Cunha et al., "Connectivity patterns of pallidal DBS electrodes in focal dystonia: A diffusion tensor tractography study," *NeuroImage*, vol. 84, pp. 435–442, 2014.
- [8] V. G. Shakkottai, "Physiologic changes associated with cerebellar dystonia," *Cerebellum*, vol. 13, no. 5, pp. 637–644, 2014.
- [9] G. Koch, P. Porcacchia, V. Ponzo et al., "Effects of two weeks of cerebellar theta burst stimulation in cervical dystonia patients," *Brain Stimulation*, vol. 7, no. 4, pp. 564–572, 2014.
- [10] S. D. Muthukumaraswamy, R. A. E. Edden, D. K. Jones, J. B. Swettenham, and K. D. Singh, "Resting GABA concentration predicts peak gamma frequency and fMRI amplitude in response to visual stimulation in humans," *Proceedings of the National Academy of Sciences of the United States of America*, vol. 106, no. 20, pp. 8356–8361, 2009.

