

ACCURACY OF TRANSVAGINAL ULTRASONOGRAPHY IN PREDICTION OF ENDOMETRIAL PATHOLOGY IN POST MENOPAUSAL WOMEN

**DISSERTATION SUBMITTED FOR
M.D. DEGREE (OBSTETRICS AND GYNAECOLOGY)**

BRANCH II

MARCH 2010



THE TAMILNADU Dr. M.G.R. MEDICAL UNIVERSITY

CHENNAI

CERTIFICATE

*This is to certify that the dissertation titled “Accuracy of transvaginal ultrasonography in prediction of endometrial pathology in post menopausal women” submitted by **Dr. Ramya Ponnuswamy** to the Faculty of Obstetrics and Gynaecology, The Tamilnadu Dr. M.G.R. Medical University, Chennai in partial fulfillment of the requirement for the award of M.D. Degree (Obstetrics and Gynaecology) is a bonafide research work carried out by her under my direct supervision and guidance.*

Dr. Revathy Janakiram M.D., D.G.O., M.N.A.M.S.
Director
Institute of Obstetrics and Gynaecology
Madras Medical College
Chennai - 600 007

DECLARATION

I, Dr. Ramya Ponnuswamy, solemnly declare that the dissertation titled “Accuracy of transvaginal ultrasonography in the prediction of endometrial pathology in postmenopausal women” has been prepared by me.

This is submitted to the Tamilnadu Dr. M.G.R. Medical University, Chennai in partial fulfilment of the rules and regulations for the M.D. Degree Examination in Obstetrics and Gynaecology.

Place : Chennai

Date :

Dr.Ramya Ponnuswamy

ACKNOWLEDGEMENT

I express my heartfelt gratitude to **Dr. Revathy Janakiram, M.D., D.G.O., MNAMS**, Director, Institute of Obstetrics and Gynaecology, Madras Medical College, Chennai for permitting me to conduct this study and for the constant support extended throughout the study.

I extend my thanks to **Dr. Shanti Dinakaran, M.D., D.G.O.**, Deputy Director, Institute of Obstetrics and Gynaecology for her guidance and support.

I am extremely thankful to my guide **Dr. K. Jayashree Srinivasan, M.D., D.G.O.**, Additional Professor, IOG for her valuable guidance and encouragement. The constant support of her made easy for me to bring out this study.

My profound thanks to **Dr. Mohana Sundaram, M.D., DNB., Ph.D.**, Dean, Madras Medical College, Chennai for providing me the opportunity and the materials needed for the study.

My grateful thanks to **Dr. K. Saraswathy, M.D., D.G.O.**, Former Director, IOG for her support and help provided to conduct this study.

My special thanks to **Dr. Mohan Ram, DMRT** and **Dr. Vijayalaksmi, M.D.(RT)**, of the Radiology Department and **Dr. Kanchana, M.D.(Path)**, Department of Pathology for their co-operation and help for conducting this study.

I thank all my Professors and Assistant Professors for the help extended during this study.

This study could not have been brought to paper if not for the co-operation of the patients and they are gratefully acknowledged.

Last but not the least, I must thank my family members for their untiring support and patience.

CONTENTS

| | |
|-----------------------|----|
| INTRODUCTION | 1 |
| REVIEW OF LITERATURE | 4 |
| AIM OF THE STUDY | 24 |
| MATERIALS AND METHODS | 25 |
| RESULTS | 28 |
| DISCUSSION | 48 |
| SUMMARY | 55 |
| CONCLUSIONS | 57 |
| BIBLIOGRAPHY | |
| PROFORMA | |
| ABBREVIATIONS | |
| MASTER CHART | |

Introduction

INTRODUCTION

Health aspects in postmenopausal women have gained importance in recent years owing to the increased life expectancy. According to WHO, the disability adjusted life expectancy (DALE) exceeds 70 yrs in about 24 countries, with women living longer than men by an average of 7 to 8 years (1). The average age at menopause ranges from 45 yrs in the Indian woman to 51 years in the Western population depending on the hereditary, life style and nutritional factors (2, 3, 4). Thus a woman spends more than two to three decades of life in her menopause.

The principal gynecological cancers (breast, ovary, uterus, and cervix) account for over 40% of cancers found in women worldwide. However, large differences exist, in both their incidence and geographical distribution. Endometrial cancer is currently the most common gynecological malignancy in developed countries (5). A number of reports have suggested that the incidence of carcinoma of the endometrium is increasing in the United States and other industrialised countries (6, 7). The incidence of endometrial cancer is 3.7% to 17.9% in postmenopausal women with abnormal uterine bleeding (8, 9). The incidence of endometrial cancer in asymptomatic women was 0.13% and atypia was seen in 0.63% (10).

Endometrial carcinoma fortunately when detected early can be cured with less morbidity and mortality. It has much higher cure rates if diagnosed early.

Localised disease(stage I and II) has a 5 year survival of 87% and 76% respectively, but much poorer for stage III with 5 yr survival rate of <60% (11).Endometrial polyps often have hyperplastic changes and the risk of premalignant to malignant polyp increases with age, menopausal status and hypertension (12). In contrast to cervical cancer, there are no routine mass screening programmes for the early detection of endometrial abnormalities.

Traditionally dilatation and curettage has been used for endometrial sampling. Dilation and curettage is invasive, and is associated with a 1–2% complication rate, thus less invasive endometrial biopsy techniques are increasingly favoured for evaluating these women (13). Although many safe techniques are now available for detecting and diagnosing neoplastic lesions of the endometrium, these methods are invasive (14, 15). It might be preferable to first use some noninvasive method, such as ultrasound, to identify women at risk who should undergo endometrial biopsy.

Transabdominal sonography can be used to detect many forms of endometrial pathology including cancer. Transvaginal sonography yields even more detailed images of the uterus (16, 17). It facilitates the measurement of endometrial thickness and morphology with good patient acceptance. Transvaginal sonography measurement of endometrial thickness and morphology has been demonstrated to have high accuracy in excluding endometrial polyps, hyperplasia and cancer in women with post menopausal bleeding (18).It is minimally invasive and has high cancer detection rates (19,20). In populations with 31% or less

combined prevalence of endometrial carcinoma or atypical adenomatous hyperplasia, algorithms utilizing transvaginal sonography as the initial test are most cost effective when compared to biopsy-based algorithms in evaluating perimenopausal and postmenopausal women with abnormal vaginal bleeding (21). The society of Radiologists in Ultrasound sponsored Consensus Conference statement state that in the evaluation of women with PMB either transvaginal sonography or endometrial biopsy could be used safely and effectively as the first diagnostic step (23).

Review of literature

REVIEW OF LITERATURE

Menopause is the permanent cessation of menstruation. It is defined retrospectively as the time of the final menstrual period followed by 12 months of amenorrhea. Post menopause describes the period following the final menses (3). Postmenopausal bleeding describes the occurrence of vaginal bleeding following a woman's last menstrual cycle irrespective of the quantity of bleeding. Vaginal bleeding that occurs after 6 months of amenorrhea from presumed menopause should be considered abnormal (24).

Post menopausal bleeding is a serious complaint. It is the most common clinical symptom of endometrial carcinoma. About 10 to 20% of all women with postmenopausal bleeding are diagnosed with endometrial carcinoma and hence all women require investigation to exclude malignancy (26).

Causes of postmenopausal bleeding

[Weiderpass et al (25)]

| | |
|-------------------------------------------------------------------------|-------|
| Normal or atrophic | 58.8% |
| Endometrial carcinoma | 9.4% |
| Endometrial polyp | 9.4% |
| Carcinoma of cervix | 6% |
| Submucous fibroid | 4% |
| Endometrial hyperplasia, pyometra, ovarian cancer, urethral caruncle | 12.4% |

Endometrial Carcinoma

Endometrial carcinoma is primarily a disease of postmenopausal women with the peak incidence at the age of 55-65 years. Adenocarcinoma accounts for > 80% of endometrial cancers. Other types include papillary serous, clear cell, squamous, mucinous carcinoma, and sarcomas. Staging is based on histologic differentiation -grade 1 (least aggressive) to grade 3 (most aggressive) and extent of spread, including invasion depth, cervical involvement -glandular involvement versus stromal invasion, and extrauterine metastases. Endometrial carcinoma has been classified into 2 groups on the basis of pathogenetic factors.

Type 1 carcinoma

It accounts for about 75% to 85% of the carcinoma and arises from often with a history of unopposed estrogen exposure or hyperplastic endometrium. Type I is so called estrogen-dependent, which appears mostly in pre- and perimenopausal women. It is usually of the low-grade endometrioid type, and carries a good prognosis.

Type 2 carcinoma

It occurs in the background of atrophic endometrium (3). Type 2 carcinoma is estrogen independent, diagnosed mostly in postmenopausal women. It is often high grade tumor with poor prognosis.

There are several risk factors associated with endometrial hyperplasia and carcinoma.

Risk factors for endometrial carcinoma :(3, 27)

- Early menarche <10 yrs
- Late menopause >55 yrs
- Nulliparity
- Unopposed estrogen therapy
- Obesity
- Diabetes
- Liver disease
- Persistent / Recurrent bleeding
- Hypertension
- Atypical hyperplasia
- Tamoxifen therapy
- HNPCC syndrome

Endometrial hyperplasia

Endometrial hyperplasia is defined as an increase in the glandular to stromal tissue ratio to more than one (3). Endometrial hyperplasia which increases the risk of endometrial carcinoma, comprises a wide spectrum of histological changes from simple aggregation of the normal-looking proliferate glands at one extreme to the changes that are difficult to distinguish from carcinoma at the other end of the spectrum. Endometrial hyperplasia is clinically important because they may cause abnormal bleeding, result from hormonal therapy or precede or occur simultaneously with endometrial cancer. Most cases of endometrial hyperplasia result from high levels of estrogens, combined with insufficient levels of the progesterone hormones which counteract estrogen's proliferative effects on the endometrium.

Not only does the concern exist for atypical hyperplasia progressing to invasive cancer, but numerous studies found concurrent carcinoma at rates ranging from 17-52%. Part of the difficulty in diagnosing concurrent carcinoma is due to lack of reproducibility in diagnosing hyperplasia, especially atypical hyperplasia versus carcinoma.

Type of hyperplasia and progression to carcinoma

[Kurman et al (28)]

| Type of hyperplasia | Progression to cancer (%) |
|--------------------------------------|---------------------------|
| Simple(cystic without atypia) | 1 |
| Complex (adenomatous without atypia) | 3 |
| Simple(cystic with atypia) | 8 |
| Complex(adenomatous with atypia) | 29 |

Endometrial polyp

Endometrial polyps are localized hyperplastic overgrowths of endometrial glands and stroma around a vascular core that form a sessile or pedunculated projection from the surface of the endometrium. Single or multiple polyps can occur that range from a few millimeters to several centimeters in size. Endometrial polyps are rare among women younger than 20 years of age. The incidence rises steadily with increasing age, peaks in the fifth decade of life, and gradually declines after menopause. Women with Hereditary Nonpolyposis Colon Cancer syndromes may have an increased incidence of endometrial polyps with malignant changes compared to the general population. Large endometrial polyps can also be associated with tamoxifen use. These polyps are associated with a higher risk of neoplasia.

Endometrial intraepithelial neoplasia (EIN) is a precursor to endometrioid endometrial adenocarcinoma characterized by monoclonal growth of mutated cells, a distinctive histopathologic appearance, and 45-fold elevated cancer risk (29). EIN within polyps are best recognized as geographic regions of contiguous glands with an architecture and cytology readily distinguished from that of the background polyp. EIN features are more commonly seen in endometrial polyps with metaplastic changes (30).

Endometrial atrophy

Endometrial atrophy describes the loss of glandular and stromal elements of the endometrium and arises following the withdrawal of endogenous ovarian steroids. Endometrial atrophy is the most common cause of abnormal postmenopausal bleeding. It usually occurs after a considerable number of years after menopause. The thin atrophic endometrium in postmenopausal women is prone to superficial ulceration that can lead to bleeding. The functional layer of endometrium is difficult or impossible to separate from the basalis. Tissue biopsy from atrophic endometrium is sparsely cellular and is often inadequate.

Investigation modalities

Imaging techniques of the endometrium

- Transabdominal ultrasonography(TAS)
- Transvaginal ultrasonography(TVS)
- Ultrasound with Colour Doppler imaging
- Saline infusion sonohysterography(SIS)
- Computed Tomography(CT)
- Magnetic Resonance Imaging(MRI)

Transabdominal ultrasonography

TAS is performed through subcutaneous fat and abdominal wall muscles and uses the full urinary bladder as an acoustic window. In gynaecology the frequency of probes range from 3 to 5 MHz. It is used as the first line investigation in most of the gynaecological work up of the disease and for follow up.

Advantages

- Non invasive
- Wide field of view

- Suitable for all ages
- Suitable for large masses
- Chaperone not required
- Easy availability

Disadvantages

- Poor resolution due to low probe frequency
- Requires full bladder
- Bowel gases may obscure the view
- Observer dependent
- Images affected by maternal habitus

Transvaginal ultrasound

TVS is now being extensively used in the Obstetrics and Gynaecology for imaging of pelvic pathology. Gynecologic transvaginal ultrasound uses a transducer placed in the vaginal part of a woman. This transducer is made up of special shape that can fit into vagina. It uses a probe frequency of 5 to 8 MHz. Transvaginal ultrasound technique allows placement of high frequency probe close to target pelvic organs to demonstrate anatomic detail not duplicated by transabdominal approach. Pelvic ultrasound evaluates the bladder, ovaries, uterus, cervix, fallopian tubes.



TRANSVAGINAL ULTRASOUND

Uses in Gynaecology

- To assess pelvic organs.
- To diagnose and manage gynecologic problems including endometriosis, leiomyoma, adenomyosis, ovarian cysts.
- In perimenopausal and postmenopausal bleeding.
- To identify ovarian growth and other adnexal masses.
- In the screening and diagnosis of gynaecological cancer.
- In infertility treatments.
- Detect the cause of pelvic pain.
- Observe for the pelvic inflammatory disease.
- Check for intrauterine device (IUD).

Advantages

- Increased resolution in imaging the pelvic organs due to high probe frequency and proximity to the organs.
- Empty bladder.
- Not dependent on maternal habitus.
- Superior to CT and equivalent to MRI regarding myometrial, cervical and parametrial involvement in carcinoma endometrium.

Disadvantages

- Internal examination
- Cannot be used in all ages
- Operator dependent
- Chaperone required
- Possible discomfort

Normal findings of the endometrium (31)

- Paediatric endometrium: thin, echogenic line
- During menstruation: thin, echogenic line 1–4 mm in thickness
- Proliferative phase: 5-7 mm, echogenic
- Ovulatory endometrium: upto 11 mm thick, trilaminar appearance
- Secretory phase: 7-16 mm, echogenic
- Postmenopausal endometrium: Thin, homogenous, echogenic line less than 5 mm

Abnormal findings of the endometrium (31, 32)

- Endometrial polyp: Focal homogenous endometrial thickening.
- Endometrial hyperplasia: Uniform, diffuse thickening, echogenic.

- Endometrial carcinoma: Thick, echogenic, heterogenous, endometrial myometrial interface irregular, loss of endometrial halo.
- Submucosal fibroid- hypoechoic, solid mass with distortion of uterine cavity
- Tamoxifen induced changes: Thickening associated with sub endometrial cysts

Doppler imaging

The value of Doppler and color Doppler US in distinguishing benign from malignant endometrial disease is controversial. Significant overlap in Doppler indices (ie, peak systolic velocity, resistive index, pulsatility index) in benign and malignant endometrial processes reduces the value of Doppler US in characterizing endometrial masses. Color and power Doppler US may occasionally aid in determining the presence and extent of tumor invasion and ensuring that biopsies are directed toward regions with increased blood flow (33).

Saline infusion sonohysterography

Trans vaginal ultrasonography immediately following instillation of 10 ml saline in the uterine cavity provides excellent visualization of the endometrium. Polyps are best seen at sonohysterography and appear as echogenic, smooth, intracavitary masses outlined by fluid (34). Sonohysterography with 93% sensitivity, 56%



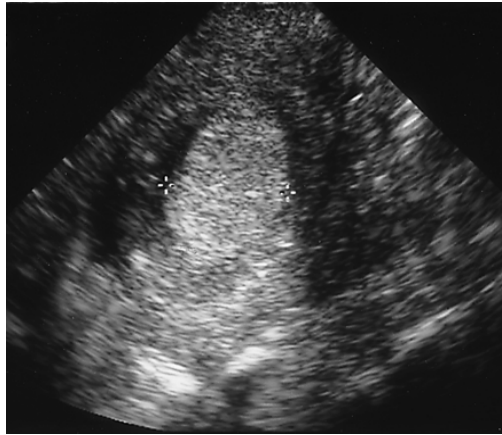

ENDOMETRIAL CARCINOMA



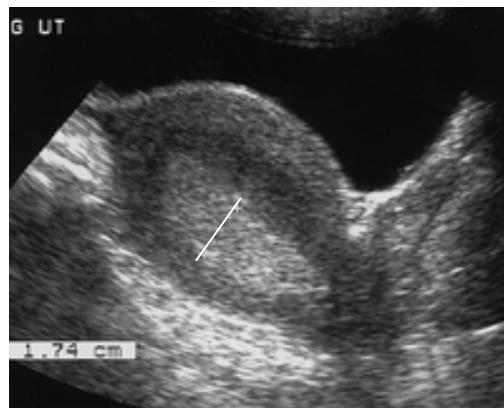

ENDOMETRIAL HYPERPLASIA



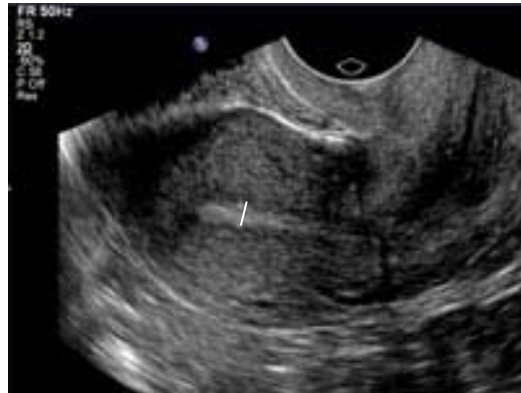

THICKENED ENDOMETRIUM



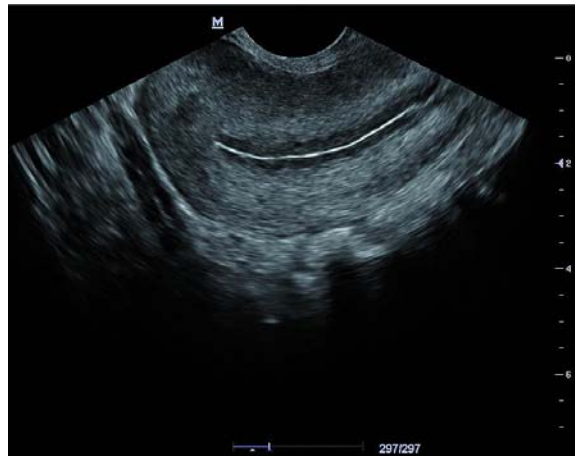

ATROPIC ENDOMETRIUM



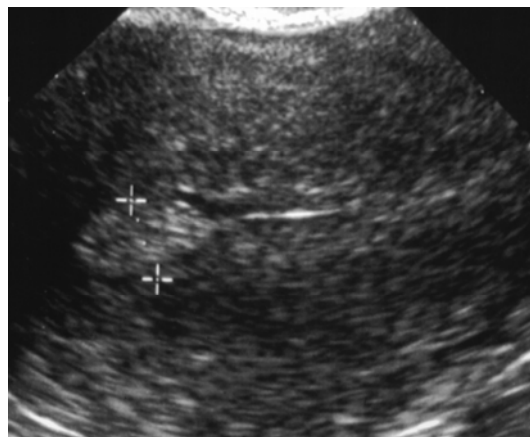

ENDOMETRIAL POLYP

specificity, 86% PPV, and 71% NPV is considered better for diagnosing focal intrauterine lesion (53).

CT/MRI

CT and MRI are more accurate staging modalities than ultrasound. Both techniques allow survey of the entire pelvis, abdomen, thorax, and brain. They are more superior in detecting enlarged abdominal or pelvic lymph nodes and in depicting intraperitoneal, omental, or mesenteric metastases. MRI has 76% sensitivity and 92% specificity (52). In addition, USG is inferior to CT in assessing pelvic sidewall extension and adjacent organ invasion but USG is cost effective with easy availability.

Endometrial sampling techniques

- Pap smear
- Aspiration cytology
- Dilatation and curettage
- Hysteroscopy guided biopsy

Pap smear

- It is primarily used as a screening test for preinvasive and early invasive cervical carcinoma.
- It is a noninvasive and cost-effective test but it is inadequate and insensitive to be used as a screening test or diagnostic test for endometrial diseases (35).
- Only 50% of the endometrial cancer is present are positive for (glandular) cancer cells. This is not a high enough percentage to be used as the primary diagnostic test.

Aspiration cytology

- It is used as one of the first line investigations of postmenopausal bleeding.
- Various models are available like the Vabra aspirator, Pipelle aspiration etc.
- Advantages are that they out patient procedure and cost effective.
- The sensitivity of the procedure is 81.63% and the specificity is 83.33%.(54)
- Major limitations are they are invasive, small focus are missed, a risk of uterine perforation and inability to sample in cervical stenosis.

Dilatation & curettage

- Introduced in 1943 and been used since for endometrial sampling.
- Only less than half of the uterine surface is sampled and the probability of missing the diagnosis is 10-25% and fails to diagnose 70% of all focal intracavitary lesions.
- The sensitivity, specificity, PPV, and NPV of dilation and curettage were 47, 68, 57 and 59%, respectively. (53)
- It is being replaced by other modalities due to the blind nature of the procedure, invasive, risk of uterine perforation and infection, need for anesthesia, and inadequate sampling (36).

Hysteroscopy

- Hysteroscopy is considered the gold standard investigation in abnormal uterine bleeding.
- Hysteroscopy has sensitivity and specificity of 84% and 88% respectively (52).
- It is the inspection of the uterine cavity by endoscope. It allows for the diagnosis of intrauterine pathology and serves as a method for surgical intervention.
- It allows direct visualisation of the uterine cavity enabling guided biopsy, without cervical dilatation and could be done as a office procedure
- Disadvantages are the cost of instruments, operator expertise and risk of uterine perforation.

Contemporary studies

1. Transvaginal ultrasonography of the endometrium in postmenopausal Japanese women (37).

The aim of the study was to determine the cut-off level of endometrial thickness for detecting endometrial disease on a large scale of screening and to examine the usefulness of TVS for screening endometrial disease in postmenopausal Japanese women. The study involved a total of 1,400 women in whom TVS was performed and then compared with histopathological specimen. The prevalence of endometrial disease was seen in 2.3% of asymptomatic and 21% of symptomatic women. A 3 mm cut off has 94% sensitivity, 70 specificity and 46% PPV in detecting endometrial disease in symptomatic cases. In asymptomatic cases for a similar cut off the values were 90%, 84%, 12% respectively. They concluded that TVS did not appear to be an effective screening method in asymptomatic postmenopausal women. They recommend a 4 mm cut off level in symptomatic Japanese women as normal.

2. Transvaginal sonography of the endometrium in a representative sample of postmenopausal women (38).

The aim of the study of the study was to assess the endometrial thickness using TVS in a representative sample of postmenopausal women

and to evaluate whether the technique can be used for screening of endometrial carcinoma. A random sample of total population was invited for the study of which 827 women in the age 45-80 years were screened. The only exclusion criterion was hysterectomy. Endometrial thickness of less than 4 mm was not investigated further. Women with endometrial thickness of 5-7 mm and non measurable cases were reassessed 1 year later and if ≥ 8 mm were investigated directly. 33% of the women were on some form of hormone substitution. The endometrial thickness was grouped into ≤ 4 mm, 5-7 mm and ≥ 8 mm. In postmenopausal women not on estrogens the thickness seen were 90%, 7% and 3%; on medium potency estrogens 49%, 40% and 11%; on low potency estrogens 85%, 6%, and 9% respectively. The prevalence of endometrial carcinoma was 0.2% and for benign polyps 3.2% and no cases of endometrial hyperplasia were reported. The authors concluded that the results do not support TVS for generalised screening for endometrium.

3. Transvaginal sonography of the endometrium in south Indian postmenopausal women (39).

The aim of the study was to compare the transvaginal sonographically-measured endometrial thickness with the histopathological diagnosis in postmenopausal women. Eighty postmenopausal women were studied prospectively. All of them underwent transvaginal sonography followed by

either an office dilatation and curettage or a hysterectomy. Eight women had endometrial carcinoma and their mean endometrial thickness was 12.6 ± 5 mm. Taking 4 mm endometrial thickness as cut off the sensitivity of transvaginal scan to detect endometrial pathology was 97%, specificity 98%, positive predictive value 97% and negative predictive value 94%. They concluded that measurement of endometrial thickness by transvaginal scan is a good screening test in postmenopausal women for differentiating endometrial pathology from those who do not have an endometrial lesion

4. Transvaginal ultrasonography of the endometrium in women with postmenopausal bleeding: is it always necessary to perform an endometrial biopsy? (40)

This study was undertaken to evaluate whether it was possible to abstain from performing an endometrial biopsy when endometrial thickness according to transvaginal ultrasonography was ≤ 4 mm in women with postmenopausal bleeding or irregular bleeding during hormone replacement therapy. A total of 361 women were involved in the study. They were reexamined at 4 and 12 months if endometrium was ≤ 4 mm or endometrial biopsy was performed if ≥ 5 mm. They were also instructed to return if they had recurrent bleeding, in which case transvaginal ultrasonography was performed and an endometrial biopsy specimen was obtained. Endometrial malignancy was diagnosed in 0.6% of the women with an endometrial

thickness ≤ 4 mm. Endometrial biopsy was performed because of recurrent bleeding in 6.1% of cases and because of endometrial thickening in 8.1%. No cancer or hyperplasia was subsequently diagnosed among the women with an endometrial thickness ≤ 4 mm. Endometrial cancer was diagnosed in 18.7% of the women with an endometrial thickness ≥ 5 mm. They concluded that a transvaginal ultrasonography and or a cervical cytologic examination is an adequate form of management for women with postmenopausal bleeding or irregular bleeding during hormone replacement therapy as long as endometrial thickness is ≤ 4 mm

5. Can ultrasound replace dilatation and curettage? A longitudinal evaluation of postmenopausal bleeding and transvaginal sonographic measurement of the endometrium as predictors of endometrial cancer (41).

The study purpose was to evaluate postmenopausal bleeding and TVS measurements of endometrial thickness as predictors of endometrial cancer and atypical hyperplasia in women whose cases were followed up for ≥ 10 years after referral for postmenopausal bleeding. Of the 394 patients, it was possible to obtain records of 339 women. Thirty-nine of 339 women (11.5%) had endometrial cancer, and 5 women (1.5%) had atypical hyperplasia. The relative risk of endometrial cancer in women who were

referred for postmenopausal bleeding was 63.9; the corresponding relative risk for endometrial cancer and atypical hyperplasia together was 72.1 compared with women of the same age from the general population. No woman with an endometrial thickness of ≤ 4 mm was diagnosed as having endometrial cancer. The relative risk of the development of endometrial cancer in women with an endometrial thickness of > 4 mm was 44.5 compared with women with an endometrial thickness of ≤ 4 mm. The reliability of endometrial thickness (cutoff value, ≤ 4 mm) as a diagnostic test for endometrial cancer was assessed: Sensitivity, 100%; specificity, 60%; positive predictive value, 25%; and negative predictive value, 100%. No endometrial cancer was diagnosed in women with a recurrent postmenopausal bleeding who had an endometrial thickness of ≤ 4 mm at the initial scan. The authors conclude that postmenopausal bleeding incurs a 64-fold increase risk for endometrial cancer. There was no increased risk of endometrial cancer or atypia in women who did not have recurrent bleeding, whereas women with recurrent bleeding were a high-risk group. No endometrial cancer was missed when endometrial thickness measurement (cutoff value, ≤ 4 mm) was used, even if the women were followed up for ≤ 10 years. We conclude that transvaginal sonographic scanning is an excellent tool for the determination of whether further investigation with curettage or some form of endometrial biopsy is necessary.

6. Gray-scale ultrasound morphology in the presence or absence of intrauterine fluid and vascularity as assessed by color Doppler for discrimination between benign and malignant endometrium in women with postmenopausal bleeding (42).

The objective was to determine if gray-scale ultrasound morphology in the presence or absence of intrauterine fluid and endometrial vascular morphology by colour Doppler USG can discriminate between benign and malignant endometrium in women with postmenopausal bleeding. 95 women with postmenopausal bleeding and endometrial thickness ≥ 4.5 mm were included. There were no statistically significant differences in ultrasound findings between benign and malignant endometria of uterine cavities without fluid. The sensitivity, false positive rate, positive and negative likelihood ratios of the morphological findings were as follows: heterogeneous echogenicity, 80%, 29%, 2.74, 0.28; irregular surface, 89%, 33%, 2.70, 0.17; and both, 78%, 12%, 6.59, 0.25. There was no significance associated with fluid in the endometrial cavity. The authors concluded that heterogeneous echogenicity and an irregular surface of a focal lesion or of the endometrium are useful ultrasound criteria for predicting endometrial malignancy. Assessment of vascular morphology using color Doppler ultrasound is of limited value for discrimination between benign and malignant endometrium.

Aim of the study

AIM OF THE STUDY

- 1) To evaluate the role of transvaginal ultrasonography in evaluating endometrial pathology in postmenopausal women using endometrial thickness measurements and morphological changes within the endometrium to define abnormality and able to choose the technique of biopsy if needed.
- 2) To assess the utility of TVS as a routine screening tool in detecting endometrial disease in all postmenopausal women.

Materials and methods

MATERIALS AND METHODS

A total of 105 postmenopausal women who attended the Gynaecology outpatient department at the Institute of Obstetrics and Gynecology from April 2008 to September 2009 were screened for this study.

The women were selected based on the inclusion and exclusion criteria.

Inclusion criteria

- Last menstrual cycle at least one year back (Menopausal women).
- All patients with complaints of post menopausal bleeding.
- Endometrial thickness more than 5 mm in asymptomatic women.
- Age 40 years and above.
- Not on any hormonal treatment.
- Absence of other pelvic diseases and blood dyscrasis.

Exclusion criteria

- Carcinoma cervix.
- Other pelvic pathologies or blood dyscrasis.
- Hormonal treatment.
- Endometrial thickness less than 5 mm in asymptomatic women.

The subject is asked to empty the bladder before the examination. A small amount of gel is applied over the transducer tip and the probe is covered by a condom. A small amount of lubricant gel is applied over the probe to allow easy insertion.

Transvaginal transducer of 5.5 to 8.5 MHz was used.

- The endometrium was imaged in the sagittal plane.
- Both layers of the endometrium were measured that is the anterior and the posterior layers.
- The thickest point of the endometrium was measured from the anterior to posterior myometrial-endometrial junction.
- If there was fluid in the cavity each layer was measured separately and summed up.
- Morphological changes were determined by irregular endometrium, heterogeneous echo texture, focal thickening and indistinct endometrial borders.
- The presence of endometrial halo (hypoechoic area between the endometrium and inner myometrium) was noted.

Transvaginal ultrasonography diagnosis was given as

- Atrophic: Thin line, homogenous, endometrial thickness <5mm.
- Thickened: homogenous, regular margins, endometrial thickness <10mm with no features suggestive of any abnormality.
- Endometrial polyp: Focal homogenous endometrial thickening, regular margins.
- Endometrial hyperplasia: Uniform, diffuse thickening, echogenic, endometrial thickness >10 mm or <10 mm thickness when features suggestive of hyperplasia present
- Endometrial carcinoma: Thick, echogenic, heterogenous, irregular endometrial myometrial interface, loss of endometrial halo.

Histopathological diagnosis of the endometrium was obtained from specimens obtained by dilatation and curettage or operative hysteroscopy guided biopsy or by hysterectomy. The histopathology of the endometrium was considered gold standard.

Results

RESULTS

In this prospective descriptive study,

105 postmenopausal women were involved in the study and outcome analysed using various parameters. The results were statistically analyzed using Chi-square test and frequency and percentage analysis

Sample size- 105

TVS performed in 105

Histopathological diagnosis obtained in 105

DISTRIBUTION PARAMETERS:

Table 1: Age distribution

| Age (yrs) | No. | % |
|-----------|-----|------|
| 41-45 | 14 | 13.3 |
| 46-50 | 34 | 32.4 |
| 51-55 | 29 | 27.6 |
| 56-60 | 19 | 18.1 |
| >60 | 9 | 8.6 |
| Total | 105 | 100 |

Majority of the women belong to the age group 46-50 yrs (32.4%).

The mean age of distribution: 52.9 yrs.

Age Distribution (%)



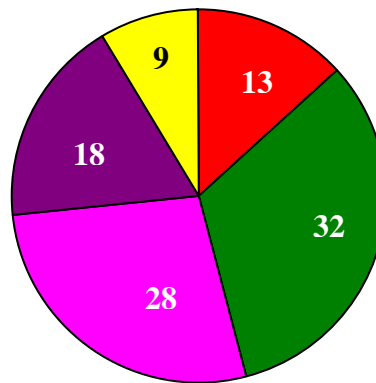

| | |
|-------------|-----------|
| <div></div> | 41-45 yrs |
| <div></div> | 46-50 yrs |
| <div></div> | 51-55 yrs |
| <div></div> | 56-60 yrs |
| <div></div> | >60 yrs |

Table 2: Parity distribution

| Parity | No. | % |
|---------------|------------|----------|
| 0 | 4 | 3.8 |
| I | 6 | 5.7 |
| II | 17 | 16.2 |
| III | 33 | 31.4 |
| IV | 25 | 23.8 |
| V and above | 20 | 19 |
| Total | 105 | 100 |

Women of all parity were included.

Majority of the women were had 3 or more parous pregnancies (74.28%).

Table 3: Distribution of years of menopause

| Yrs of menopause | No. | % |
|-------------------------|------------|----------|
| 1-5 | 62 | 59 |
| 6-10 | 24 | 22.9 |
| 11-15 | 10 | 9.5 |
| >15 | 9 | 8.6 |
| Total | 105 | 100 |

Most of the women had attained menopause within 1 to 5 years.

The mean number of years in menopause was 6.2 years.

Table 4: Distribution of associated diseases

| Associated diseases | No. | % |
|----------------------------------|------------|----------|
| Obesity | 25 | 23.8 |
| Diabetes mellitus | 6 | 5.7 |
| Hypertension | 5 | 4.76 |
| Hypertension & Diabetes mellitus | 2 | 1.9 |
| Obesity& HT | 10 | 9.52 |
| Obesity & DM | 4 | 3.8 |
| HT &DM &Obesity | 2 | 1.9 |
| Carcinoma caecum | 1 | 0.95 |
| Carcinoma breast | 1 | 0.95 |
| Anaemia | 1 | 0.95 |

Of the 105 women screened, 32 women (30.5%) had co morbid diseases.

37.1% (39/105) were obese (obesity was determined as BMI >30).

Hypertension was the most common co morbid condition seen in 19 women .Of these 10 of them were obese, 2 had associated diabetes mellitus and 2 were diabetic and obese.

There were 2 women with prior carcinoma, treated and on follow up.

Distribution of Associated disease

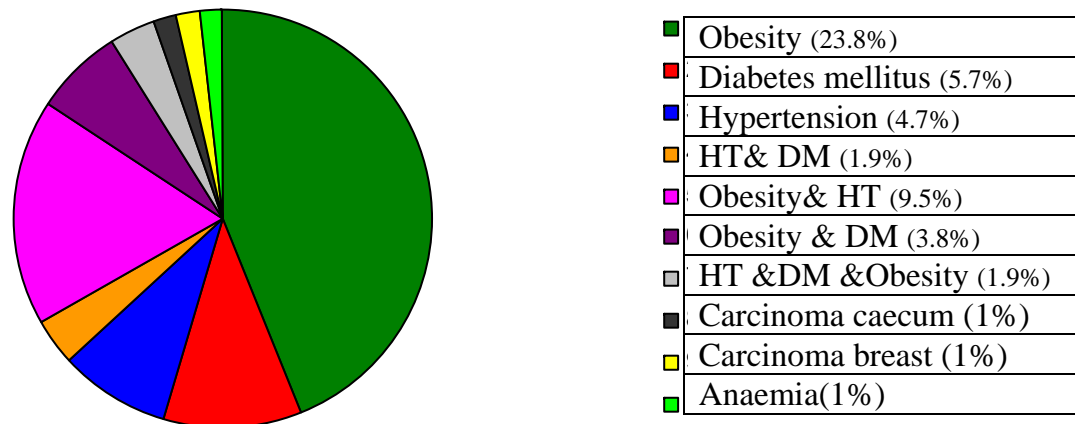

Table 5: Distribution of complaints (post menopausal bleeding)

| PMB | No. | % |
|------------|------------|----------|
| Yes | 70 | 66.67 |
| No | 35 | 33.33 |
| Total | 105 | 100 |

70 women had postmenopausal bleeding and 35 women were asymptomatic of the 105 women screened representing 66.6% and 33.3% of the study group respectively.

Table 6: Distribution of findings in TVS of endometrium

| TVS findings | No. | % |
|---------------------|------------|----------|
| Atrophic | 31 | 29.6 |
| Thickened | 50 | 47.62 |
| Hyperplasia | 13 | 12.38 |
| Carcinoma | 8 | 7.6 |
| Polyp | 3 | 2.8 |
| Total | 105 | 100 |

Distribution of PMB



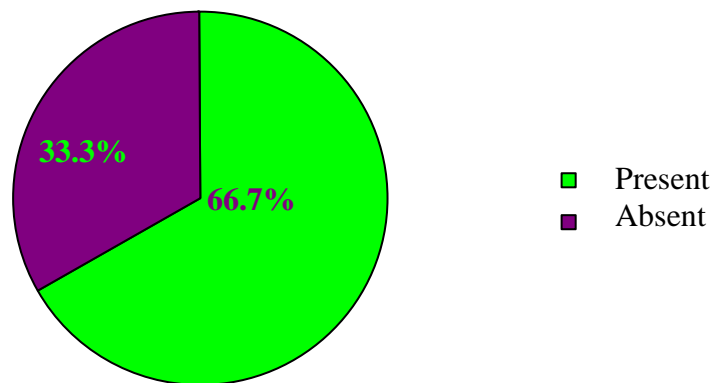

Distribution of findings in TVS



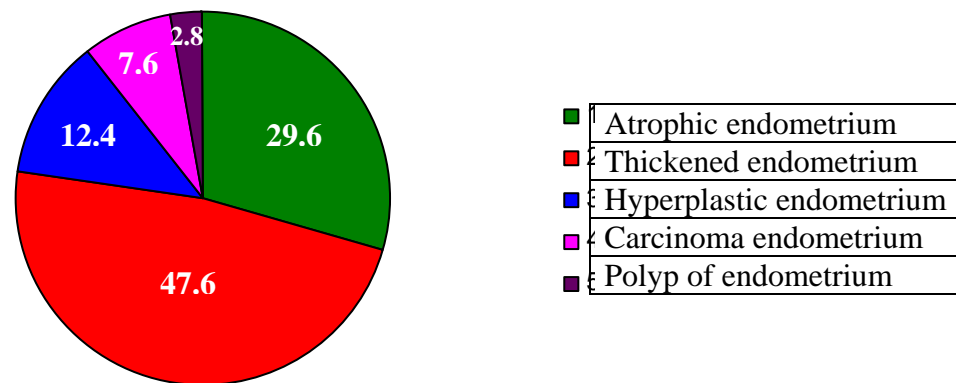

Of the subjects screened the TVS findings determined were:

Atrophic and thickened endometria were considered normal findings which was 81 of 105 (77.1%).

The following were considered abnormal seen in 22.9% (24/105)

Endometrial hyperplasia was seen in 13 of 105 women (12.3%), endometrial carcinoma in 8 women (7.62%) and endometrial polyp in 3 women (2.8%).

Table 7: Distribution of findings in histopathology of endometrium

| Histopathology | No. | % |
|---------------------------|------------|----------|
| Atrophic | 50 | 47.62 |
| Proliferative / Secretory | 35 | 33.33 |
| Hyperplasia | 9 | 8.57 |
| Carcinoma | 7 | 6.66 |
| Polyp | 4 | 3.8 |
| Total | 105 | 100 |

The histopathological diagnosis was considered gold standard.

The following were considered normal finding seen in 85/105(81%) of all women.

Atrophy of endometrium seen in 47.6%, secretory and proliferative endometrium seen in 33.3%.

Abnormal findings were Endometrial Hyperplasia in diagnosed in 9 women, endometrial carcinoma in 7 women and endometrial polyp in 4 women.

Abnormal findings constituted 20/105 (19%) of the study population.

GENERAL PARAMETERS

Table 8: Comparison of age with histopathology

| HPE AGE (yrs) | Normal | Abnormal | Total |
|--------------------------------|--------|----------|-------|
| ≤50 | 43 | 5 | 48 |
| 51-55 | 23 | 6 | 29 |
| 56-60 | 12 | 7 | 19 |
| >60 | 7 | 2 | 9 |
| Total | 85 | 20 | 105 |

P value-0.097 – not significant

There was no statistically significant difference in the age of the patient and the presence of endometrial disease.

Table 9: Comparison of years of menopause with histopathology

| HPE Yrs of menopause | Normal | Abnormal | Total |
|---------------------------------------|--------|----------|-------|
| 1- 5 | 53 | 9 | 62 |
| 6- 10 | 21 | 3 | 24 |
| 11-15 | 5 | 5 | 10 |
| >15 | 6 | 3 | 9 |
| Total | 85 | 20 | 105 |

P value-0.031, significant

There was statistically significant difference between the total number of years after menopause and endometrial disease.

Table 10: Comparison of co-morbid disease with histopathology

| HPE Disease distribution | Normal | Abnormal | Total |
|-------------------------------------------|--------|----------|-------|
| Diabetes | 7 | 3 | 10 |
| Hypertension | 9 | 6 | 15 |
| Diabetes & Hypertension | 1 | 3 | 4 |
| Other carcinoma | 0 | 2 | 2 |
| Nil | 68 | 6 | 74 |
| Total | 85 | 20 | 105 |

P value- 0.0, significant

There is significant difference in the 'P' value between hypertension, diabetes, and carcinoma of breast and caecum with endometrial disease.

Table11: Comparison of BMI with histopathology

| BMI \ HPE | Normal | Abnormal | Total |
|------------------|--------|----------|-------|
| <30 | 57 | 9 | 66 |
| ≥30 | 28 | 11 | 39 |
| Total | 85 | 20 | 105 |

P value-0.066, not significant

There is no statistically significant difference in women who are obese and endometrial disease.

Table 12: Comparison of post menopausal bleeding with histopathology

| PMB \ HPE | Normal | Abnormal | Total |
|------------------|--------|----------|-------|
| Present | 52 | 18 | 70 |
| Absent | 33 | 2 | 35 |
| Total | 85 | 20 | 105 |

P value-0.14, significant

There is significant association between PMB and endometrial disease.

Endometrial disease is present more in women with postmenopausal bleeding than those without bleeding.

TVS PARAMETERS

Table 13: Comparison of appearance of endometrium with histopathology

| HPE Appearance | Normal | Abnormal | Total |
|---------------------------------|--------|----------|-------|
| Homogenous | 84 | 12 | 96 |
| Heterogeneous | 1 | 8 | 9 |
| Total | 85 | 20 | 105 |

Pearson Chi square value- 0.0, significant

Appearance of the endometrium is statistically significant in detecting endometrial abnormality

Accuracy of heterogeneous appearance in endometrial abnormality

| HPE Appearance | Endometrial disease | No endometrial disease | Total |
|---------------------------------|---------------------|------------------------|-------|
| Present | 8 | 1 | 9 |
| Absent | 12 | 84 | 96 |
| Total | 20 | 85 | 105 |

Sensitivity: 40% PPV: 88.9%

Specificity: 98.8% NPV: 87.5 %

Comparison of appearance of endometrium with histopathology



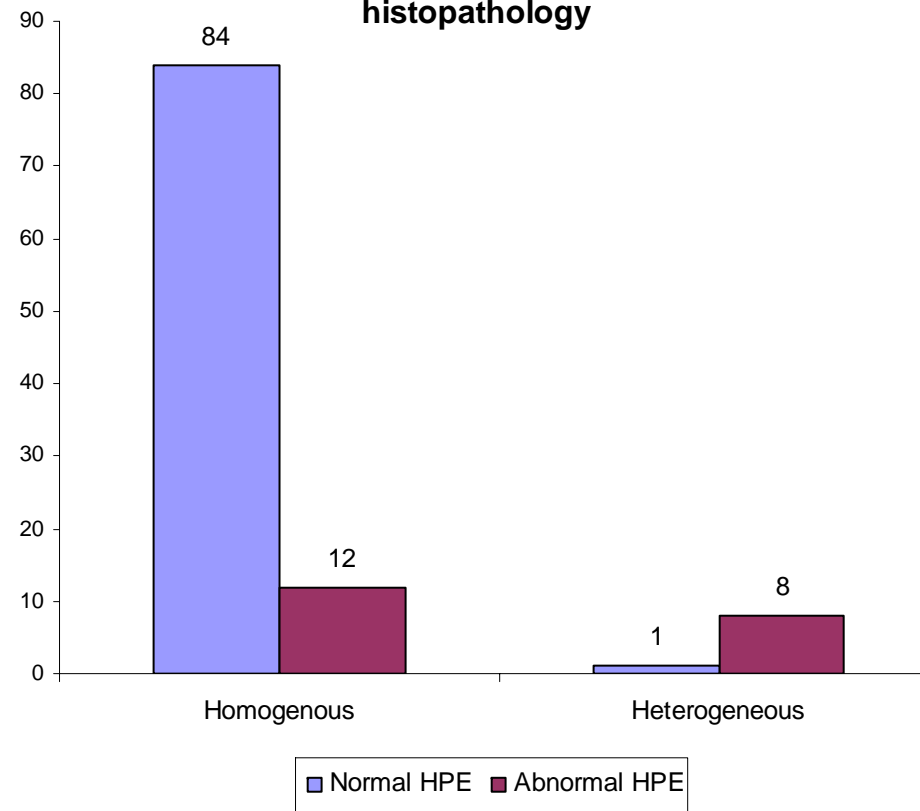

**Table 14: Comparison of characteristic feature & margin of endometrium
with histopathology**

| HPE Characteristics & margin | Normal | Abnormal | Total |
|---------------------------------------------------|--------|----------|-------|
| Thin line | 31 | - | 31 |
| Diffuse/regular margin | 52 | 11 | 63 |
| Diffuse/irregular margin | 1 | 7 | 8 |
| Focal/regular margin | 1 | 2 | 3 |
| Focal/irregular margin | - | - | - |
| Total | 85 | 20 | 105 |

Pearson Chi square value- 0.0, significant

Thin line, diffuse with regular margin – normal

Diffuse with irregular margin, Focal with regular margin, Focal with irregular margin were abnormal

**Accuracy of characteristic feature & margin in detecting endometrial
abnormality**

| HPE Characteristics | Endometrial disease | No endometrial disease | Total |
|--------------------------------------|------------------------|---------------------------|-------|
| Present | 9 | 2 | 11 |
| Absent | 11 | 83 | 94 |
| Total | 20 | 85 | 105 |

Sensitivity: 45%, PPV: 81.8%, Specificity: 97.6%, NPV: 88.3%

Comparison of characteristic feature & margin of endometrium with histopathology

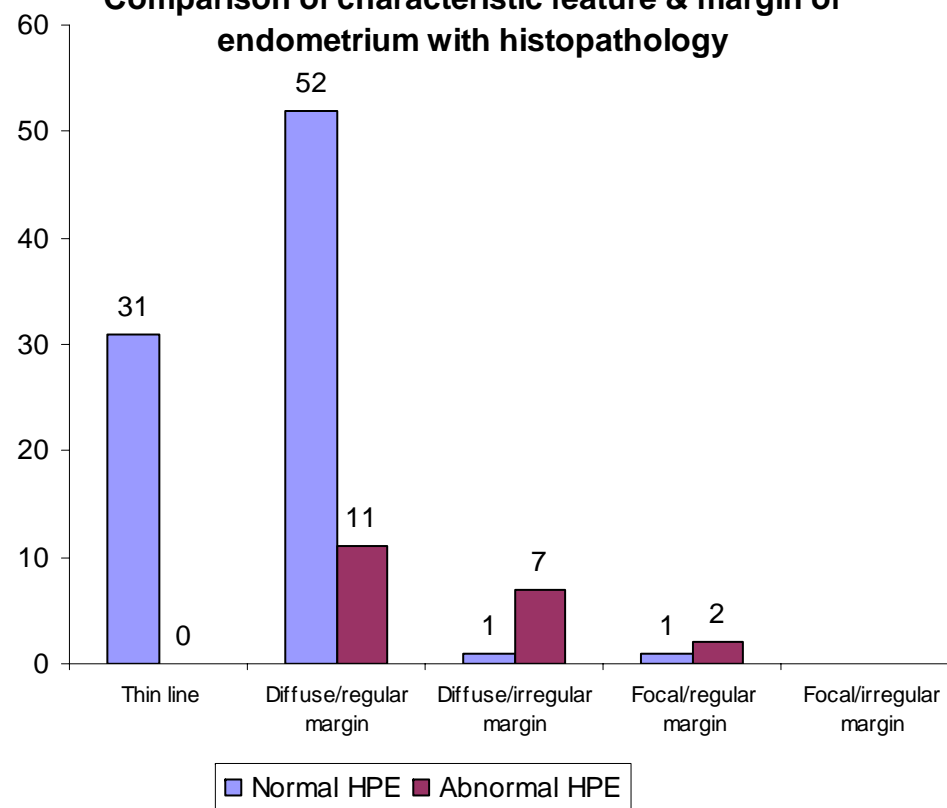

Table 15: Comparison of endometrial halo with histopathology

| HPE Endometrial halo | Normal | Abnormal | Total |
|---------------------------------------|--------|----------|-------|
| Present | 84 | 13 | 97 |
| Absent | 1 | 7 | 8 |
| Total | 85 | 20 | 105 |

Pearson Chi square value- 0.0, significant

Endometrial halo was significantly associated with endometrial abnormality

Accuracy of endometrial halo in detecting endometrial abnormality

| HPE Endometrial halo | Endometrial disease | No endometrial disease | Total |
|---------------------------------------|---------------------|------------------------|-------|
| Absent | 7 | 1 | 8 |
| Present | 13 | 84 | 97 |
| Total | 20 | 85 | 105 |

Sensitivity: 53.8%, PPV: 87.5%

Specificity: 98.8%, NPV: 86.6%

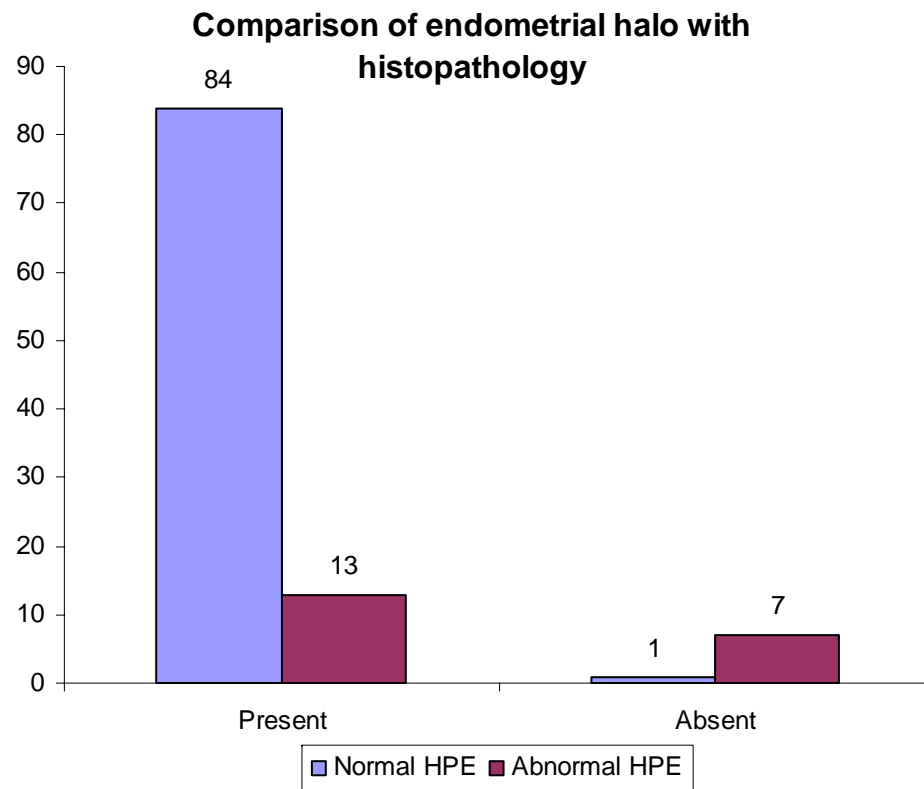

Table 16: Comparison of endometrial thickness with histopathology in patients with symptom (post menopausal bleeding)

| HPE Endometrial thickness | Normal | Abnormal | Total |
|--------------------------------------------|--------|----------|-------|
| <5 mm | 30 | - | 30 |
| <10mm | 17 | 5 | 22 |
| >10mm | 5 | 13 | 18 |
| Total | 52 | 18 | 70 |

P value- 0.0, significant

There is significant association between endometrial disease and endometrial thickness in women with post menopausal bleeding.

Endometrial thickness > 5 mm to define abnormality in PMB

| HPE Endometrial thickness | Endometrial disease | No endometrial disease | Total |
|--------------------------------------------|---------------------|------------------------|-------|
| Positive TVS | 18 | 22 | 40 |
| Negative TVS | 0 | 30 | 30 |
| Total | 18 | 52 | 70 |

Sensitivity: 100%, PPV: 45%

Specificity: 57.7%, NPV: 100%

Comparison of endometrial thickness with histopathology in patients with symptom (post menopausal bleeding)



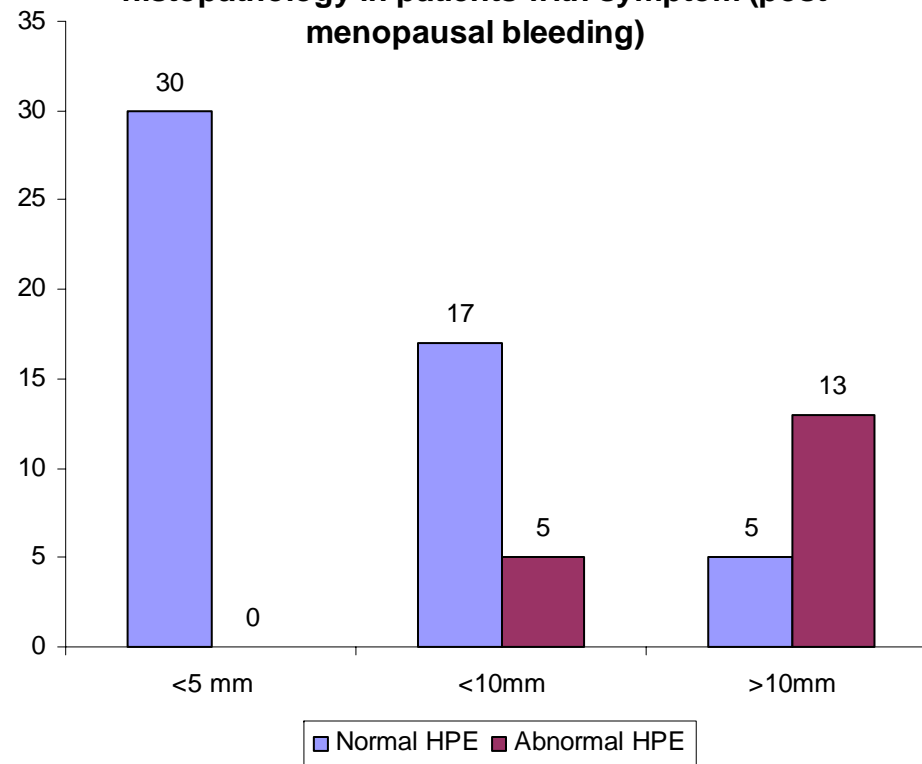

Endometrial thickness > 10 mm cut off in women with PMB to define abnormality

| Endometrial thickness \ HPE | Endometrial disease | No endometrial disease | total |
|-------------------------------------------|---------------------|------------------------|-------|
| Positive TVS | 13 | 5 | 18 |
| Negative TVS | 5 | 47 | 52 |
| Total | 18 | 52 | 70 |

Sensitivity: 72.2%, PPV: 72.2%

Specificity: 90.4%, NPV: 90.4%

Table 17: Comparison of endometrial thickness with histopathology in patients without symptoms

| HPE Endometrial thickness | Normal | Abnormal | Total |
|--------------------------------------------|--------|----------|-------|
| <10mm | 30 | 1 | 31 |
| >10mm | 3 | 1 | 4 |
| Total | 33 | 2 | 35 |

P value- 0.077, not significant

The endometrial thickness is not statistically associated with endometrial thickness in postmenopausal women without bleeding.

Endometrial thickness > 10 mm cut off in women without PMB to define abnormality

| HPE Endometrial thickness | Endometrial disease | No endometrial disease | Total |
|--------------------------------------------|---------------------|------------------------|-------|
| Positive TVS | 1 | 3 | 4 |
| Negative TVS | 1 | 30 | 31 |
| Total | 2 | 33 | 35 |

Sensitivity: 50%, PPV: 25%

Specificity: 90.9%, NPV: 96.8%

Comparison of endometrial thickness with histopathology in patients without symptoms

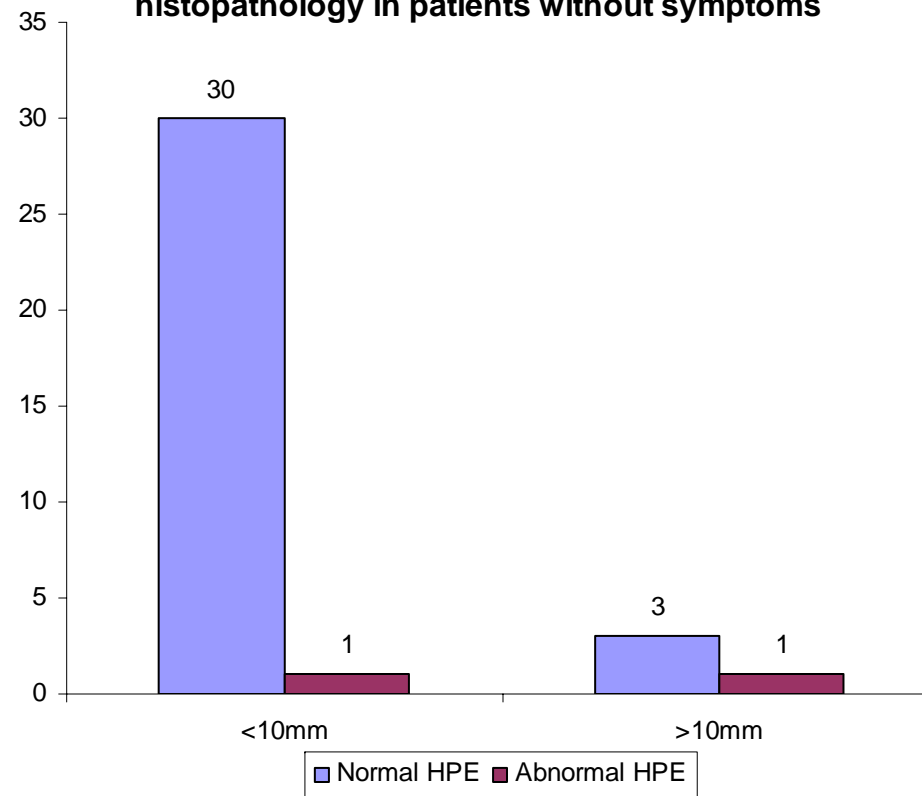

Table 18: Comparison of TVS with histopathology

| HPE diagnosis TVS diagnosis | Atropic endometrium | Carcinoma endometrium | Proliferative/ secretory endometrium | Endometrial polyp | Endometrial hyperplasia | Total |
|----------------------------------------------|------------------------|--------------------------|--------------------------------------------|----------------------|----------------------------|-------|
| Atropic endometrium | 26 | - | 5 | - | - | 31 |
| Carcinoma endometrium | - | 6 | 1 | - | 1 | 8 |
| Endometrial Hyperplasia | 1 | - | 7 | 3 | 4 | 15 |
| Thickened endometrium | 23 | 1 | 21 | 1 | 2 | 48 |
| Endometrial polyp | - | - | 1 | - | 2 | 3 |
| Total | 50 | 7 | 35 | 4 | 9 | 105 |

TVS detected 6 cases of endometrial carcinoma correctly, one was a complex hyperplasia and only 1 case was over diagnosed as it turned out to benign non pathological finding.

One case of endometrial carcinoma was missed and was diagnosed thickened endometrium.

4 cases of endometrial hyperplasia were detected co relating with HPE but over diagnosed 7 cases of normal endometrium.

2 cases of hyperplasia were missed and were detected as thickened endometrium.

None of the endometrial polyps were identified correctly on TVS.

3 cases of endometrial polyp were detected as hyperplasia and one as thickened endometrium.

2 cases detected as polyp were in fact hyperplasia of endometrium.

Of the 50 cases of endometrial atrophy 26 cases of atrophic endometrium were diagnosed by TVS.

In a total of 48 cases with thickened endometrium 23 cases designated as thickened in TVS were atrophic on HPE.

21 cases of thickened endometrium had benign normal histopathological finding.

Accuracy of diagnosis of endometrial abnormality in TVS

| HPE TVS diagnosis | Endometrial disease | No endometrial disease | Total |
|------------------------------------|------------------------|---------------------------|-------|
| Positive TVS | 16 | 10 | 26 |
| Negative TVS | 4 | 75 | 79 |
| Total | 20 | 85 | 105 |

Sensitivity 80% , Positive Predictive Value 61.54%

Specificity 88.24%, Negative Predictive Value 94.94%

Diagnostic Accuracy 86.67%

Table 19: Accuracy of diagnosis in women with PMB by TVS

| HPE TVS diagnosis | Endometrial disease | No endometrial disease | Total |
|------------------------------------|------------------------|---------------------------|-------|
| Positive TVS | 15 | 6 | 21 |
| Negative TVS | 3 | 46 | 49 |
| Total | 18 | 52 | 70 |

Sensitivity: 83.3%, PPV: 71.4%

Specificity: 88.5%, NPV: 93.9%

Table 20: Accuracy of diagnosis in women without PMB

| HPE TVS diagnosis | Endometrial disease | No endometrial disease | Total |
|------------------------------------|------------------------|---------------------------|-------|
| Positive TVS | 1 | 4 | 5 |
| Negative TVS | 1 | 29 | 30 |
| Total | 2 | 33 | 35 |

Sensitivity: 50%, PPV: 20%

Specificity: 87.9%, NPV: 96.7%

Table 21: Binary logistic regression

| Variables | df | Significance |
|-----------------------------------|-----------|---------------------|
| Years of menopause | 1 | 0.017 |
| Associated diseases | 4 | 0.221 |
| Postmenopausal bleeding | 1 | 0.012 |
| Appearance | 1 | 0.217 |
| Characteristic feature and margin | 3 | 0.781 |
| Endometrial halo | 1 | 0.997 |
| Endometrial thickness | 2 | 0.84 |

There was strong association between postmenopausal bleeding significance-0.012

Years of menopause significance-0.017.

Discussion

DISCUSSION

The study was a prospective descriptive study.

- Most of the women belonged to 46 to 50 yrs of age with the range of age distribution between 42 to 73 yrs.
- Women of all parity were represented in the study.
- Majority of the patients had attained menopause within 1 to 5 years at the time of the study. The distribution range was between 1 to 26 years.
- 32.5% had associated co-morbid disease. 39 women were obese.
- 66.7% of the study group had postmenopausal bleeding and the rest were asymptomatic.
- Abnormal findings like endometrial carcinoma, polyp, and hyperplasia were detected in 22.9% of the women by TVS and in 19 % of women by histopathology.
- Factors like age, years of menopause, co- morbid diseases, obesity and postmenopausal bleeding were analysed with the histopathology of the endometrium. There was statistically significant association between postmenopausal bleeding ($p < 0.05$), years of menopause ($p < 0.05$) and the presence of co morbid diseases ($p < 0.01$) using the chi-square test.
- The study by Gull B et al (2001) reported that several risk factors including hypertension and diabetes was associated with increased endometrial thickness and abnormality (44).

- BMI and endometrial disease had no correlation in this study. Studies by Guven MA et al in 2004 (48) and van den Bosch T et al (45) have shown no association between endometrial abnormality and BMI.
- Binary logistic regression was used to identify the association of risk factors and endometrial abnormality. It had strong association in the presence of post menopausal bleeding and with advancing years of menopause.
- In the study done by Thomas Gredmark et al (43) the occurrence of PMB decreased with increasing age but the probability of cancer as the underlying cause increased with age. The peak incidence of endometrial carcinoma was found in women between 65 and 69 years of age. Also a histopathological finding of endometrial adenomatous hyperplasia or cancer was seen in about 15% of the postmenopausal women with bleeding, which justifies a thorough examination in these women.
- Trans vaginal ultrasound parameters taken into consideration were appearance of the endometrial stripe (homogenous /heterogeneous), characteristic feature (diffuse/focal), margin (regular/irregular), endometrial halo (present/absent). All of them were found to be statistically significant ($p < 0.01$)

The following observations were made:

| TVS parameters | Sensitivity | Specificity | PPV | NPV |
|-----------------------------------|--------------------|--------------------|------------|------------|
| Heterogeneous appearance | 40% | 98.8% | 87.5% | 87.5% |
| Characteristic feature and margin | 45% | 97.6% | 81.8% | 88.3% |
| Endometrial halo | 53.8% | 98.8% | 87.5% | 86.6% |

- The morphological features on TVS had a high specificity, positive predictive value and negative predictive value but an overall low sensitivity.
- Texture analysis of endometrium by G Michail et al (2007) (49) by gray scale ultrasound was to investigate the feasibility of texture analysis in characterising endometrial tissue as depicted in two-dimensional (2D) grayscale transvaginal ultrasonography in peri and postmenopausal women. The study analysed endometrium, endometrium plus adjacent myometrium, layer containing endometrial–myometrial interface using logistic regression model. Their results showed that TVS images can effectively differentiate malignant from benign endometrial tissue providing 86.0% specificity at 93.3% sensitivity using the cut-off level of 0.5 for probability of malignancy.

- Morphological changes in the endometrium have a high specificity and can be used reliably in the exclusion of abnormal endometrial findings but further investigation is needed in diagnosis of the disease.

| Endometrial thickness | Sensitivity | Specificity | PPV | NPV |
|-----------------------|-------------|-------------|------|------|
| With PMB | | | | |
| > 5 mm | 100 | 57.7 | 45 | 100 |
| > 10 mm | 72.2 | 90.4 | 72.2 | 90.4 |
| Without PMB | | | | |
| > 10 mm | 50 | 90.9 | 25 | 96.8 |

- In women with PMB there was significant association ($p < 0.01$) with endometrial thickness but there was no significant association in women without symptoms.
- In patients with PMB a 5 mm cut off had 100% sensitivity but low specificity whereas when the cut off was increased to 10 mm sensitivity was reduced to 72.2% but increases specificity to 90.4%.
- This shows that a 5 mm cut off is highly accurate in excluding endometrial disease in PMB. As per the Compendium of Selected Publications by ACOG it recommends that if the endometrium is thin by TVS, most commonly defined as a thickness of ≤ 5 mm, the risk of cancer is sufficiently low that a biopsy may be deferred (22).

- In women with PMB when endometrium at 10 mm is considered normal the sensitivity and PPV is decreased to 72.2%. PMB is a strong risk factor for carcinoma and there is an increased probability of missing the diagnosis.
- A 10 mm cut off is acceptable in women without any symptoms with a high NPV of 96.8%. R. Smith Bindman et al (2004) undertook a study to determine an endometrial thickness threshold that should prompt biopsy in a postmenopausal woman without vaginal bleeding. An 11 mm threshold yields a separation between those who are at high risk and those who are at low risk for endometrial cancer. In postmenopausal women without vaginal bleeding, the risk of cancer is approximately 6.7% if the endometrium is thick (> 11 mm) and 0.002% if the endometrium is thin suggesting that only at an 11 mm cut off in postmenopausal women without bleeding warrants the need for biopsy (46).
- Of note is the high proportion of patients falling in the 5–10 mm "grey zone" group. In the results the greater the endometrial thickness, the higher the incidence of endometrial cancer is present.
- The diagnosis by TVS in the study had 80% sensitivity, 88.2% specificity, 61.5% PPV, 94.4% NPV. The overall diagnostic accuracy in the study was 86.67%. Diaa El Mowafi et al (50) in the study of TVS

and hysteroscopy versus histopathology in postmenopausal women have shown sensitivity 73.9%, specificity 73.7%, PPV 77.3% and NPV 70%. The diagnostic accuracy was 73.4%

- TVS was able to detect 6 cases of carcinoma accurately and the diagnosis was missed in one case only.
- The diagnosis of polyp was missed by TVS and it might be increased by Saline Infusion Sonohysterography (SIS). Erdem M et al (51) in the study of TVS with SIS have demonstrated that the sensitivity and specificity of SIS in the diagnosis of endometrial polyps were 100% and 91.8%, respectively.
- There were differences in the identification of benign conditions. All types of endometrial hyperplasia (cystic, adenomatous, atypical) can cause diffusely smooth or, less commonly, focal hyperechoic endometrial thickening. (30)
- The study showed 83.3% sensitivity, 88.5% specificity, 71.1% PPV and 93.9% NPV in the diagnosis in women with PMB. When thickness alone was taken at a 5 mm cut off the values were 100%, 57.7%, 45% and 100%. B. Randelzhofer et al (55) in a study analyzed various sonomorphological criteria prospectively in 321 women. Using the cut-off point of 0.1 for the probability of endometrial malignancy, the sensitivity and specificity were 96.8% and 61.9%, respectively, with an

accuracy of 72.3%. In contrast, the differentiation by endometrial thickness as the sole criterion (cut-off point ≥ 5 mm) achieved a sensitivity of 97.9% and a specificity of 33.2%, with an accuracy of 52.3%. The combination of thickness with morphological features can be used in the diagnosis of benign and malignant endometrial disease with considerable accuracy in women with postmenopausal bleeding

- The use of TVS in the routine screening of postmenopausal women for endometrial disease is questionable when asymptomatic with a very low sensitivity (50%) and PPV (20%) though there was a high NPV (96.7%). B Greber et al (2001) in their study (56) aimed to investigate whether endometrial carcinoma screening by transvaginal sonography has a prognostic advantage over symptomatic women. They established that endometrial screening often results in unnecessary operations, which are associated with increased morbidity and costs. PMB was significantly associated with carcinoma. The bleeding time of symptomatic patients strongly correlated with the tumour stage. There is no prognostic advantage for screened compared with symptomatic patients.

Summary

SUMMARY

- A total of 105 postmenopausal women were involved in the study carried out from April 2008 to September 2009 at the Institute of Obstetrics and Gynaecology, MMC.
- TVS was done followed by histopathological diagnosis was made which was considered the gold standard.
- Age of women ranged from 42 to 73 years with 45% between 50 to 60 years.
- Most of the women were within 10 years of attaining menopause.
- A total of 30.5% had associated diseases such as hypertension, diabetes and other carcinomas which were significantly associated with endometrial disease.
- BMI had no relation with endometrial disease.
- Of all women 66.7% had postmenopausal bleeding and the rest were asymptomatic.
- Postmenopausal bleeding and years of menopause had strong association with endometrial disease.
- Morphological features including the appearance, characteristics, margins, endometrial halo and endometrial thickness produced significant association with endometrial disease.
- The overall diagnostic accuracy of TVS was 86.7%.

- The overall sensitivity, specificity, positive predictive value and negative predictive values were 80.0%, 88.2%, 61.5% and 94.9%.
- The accuracy of diagnosis was better in women with postmenopausal bleeding than those without bleeding.

Conclusions

CONCLUSIONS

- ✓ Transvaginal sonography is safe, simple, non invasive and cost effective in the diagnosis of endometrial disease.
- ✓ It can be used as the first line investigation in women with postmenopausal bleeding.
- ✓ A lesion if considered abnormal or suspicious can be further investigated and the mode of investigation can be decided based on findings.
- ✓ Use of saline infusion sonohysterography along with TVS can increase the accuracy of findings especially in diagnosing endometrial polyps.
- ✓ The combination of morphological features with endometrial thickness on gray scale ultrasound increases the diagnostic accuracy than with endometrial thickness alone.
- ✓ The routine use of TVS for screening of endometrial disease is not useful in postmenopausal women.

Bibliography

BIBLIOGRAPHY

- 1) **Press Release WHO**, Released in Washington, D.C. and Geneva, Switzerland, 4 June 2000.
- 2) Bharadwaj JA, Kendurkar SM, Vaidya PR. **Age and symptomatology of menopause in Indian women**. J Postgrad Med 1983; 29:218.
- 3) **Bereck & Novak's Gynecology**: 14 th edition; 2007 by Lippincott Williams & Wilkins.
- 4) Biela U. Zakład Epidemiologii Badań Populacyjnych, Instytutu Zdrowia Publicznego, Wydziału Ochrony Zdrowia. Przegl Lek. **Determinants of age at natural menopause**. 2002; 59(3):165-9.
- 5) Ferlay J, Globocan 2002. **Cancer Incidence, Mortality and Prevalence Worldwide**. IARC CancerBase No.5, Version 2.0. IARC Press, Lyon. 2004.
- 6) Jemal A, Siegel R, Ward E et al. **Cancer statistics**, 2006, CA cancer J Clin 2006; 56, 106-130.
- 7) Bray, F., **Endometrial cancer incidence trends in Europe: underlying determinants and prospects for prevention**. Cancer Epidemiol Biomarkers Prev, 2005. 14(5): p. 1132-42.
- 8) Ghirardini G, Montanari R, Gualerzi C. **Vaginosonography in primary prevention of endometrial oncological pathology**. Clin Exp Obstet Gynecol 1991; 18:149-151.
- 9) Zacchi V, Zini R, Canino A. **Transvaginal sonography as a screening method for the identification of patients at risk of postmenopausal endometrial pathology**. Minerva Ginecol 1993; 45:339-342.
- 10) Archer D. F, McIntyre-Seltman, K., Wilborn, W.W. Jr, Dowling, E. A., Cone, F., Creasy, G. W. and Kafriessen, M.E. **Endometrial morphology in asymptomatic postmenopausal women**. Am. J. Obstet. Gynecol., 1991; 165, 317-22.
- 11) **TeLinde's Operative Gynaecology**: 10 th edition; 2009 by John A. Rock.
- 12) Luca Savelli, Pierandrea De Iaco, Donatella Santini, Federica Rosati, Tullio Ghi, Elettra Pignotti, Luciano Bovicelli. **Histopathologic features and risk factors for benignity, hyperplasia, and cancer in endometrial polyps** American Journal of Obstetrics and Gynecology, Volume 188, Issue 4, April 2003, Pages 927-931.

- 13) Disaia P, Creasman W. **Clinical Gynecologic Oncology** (6th edn). Mosby-Year Book: St Louis, MO: 2002.
- 14) Lipscomb GH, Lopatine SM, Stovall TG, Ling FW. **A randomised comparison of the pipelle, accurette, and explora endometrial sampling devices.** Am J Obstet Gynecol 1994; 170: 591–594.
- 15) Ong S, Duffy T, Lenehan P, Murphy J. Endometrial pipelle biopsy compared to conventional dilatation and curettage. **Endometrial pipelle biopsy compared to conventional dilatation and curettage.** Irish Journal of Medical Science 1997; 166(1): 47-49
- 16) Fleischer AC, Mendelson EB, Bohm-Velez M, Entman SS. **Transvaginal and transabdominal sonography of the endometrium.** Semin Ultrasound 1988; 9: 81–101
- 17) Mendelson EB, Bohm-Velez M, Joseph N, Neiman HL. **Endometrial abnormalities: Evaluation with transvaginal sonography.** Am J Radiol 1988; 150: 139–142
- 18) Hulka CA, Hall DA, McCarthy K and Simeone JF. **Endometrial polyps, hyperplasia, and carcinoma in postmenopausal women: differentiation with endovaginal sonography.** June 1994 Radiology, 191,755-758.
- 19) Tabor A, Watt H, Wald N. **Endometrial thickness as a test for endometrial cancer in women with postmenopausal vaginal bleeding.** Obstet Gynecol 2002; 99: 663–670.
- 20) Smith-Bindman R, Kerlikowske K, Feldstein VA, Subak L, Scheidler J, Segal M, Brand R, Grady D. **Endovaginal ultrasound to exclude endometrial cancer and other endometrial abnormalities.** JAMA 1998; 280: 1510–1517
- 21) Jonathan R. Medverd, MD and Theodore J. Dubinsky, MD. **Cost Analysis Model: US versus Endometrial Biopsy in Evaluation of Peri- and Postmenopausal abnormal vaginal bleeding.** March 2002 Radiology, 222,619-627.
- 22) American College of Obstetricians and Gynecologists (ACOG). **Gynecologic Ultrasonography, 2000 Compendium of Selected Publications.** ACOG: Washington, DC, 2000.
- 23) Goldstein RB, Bree RL, Benson CB, Benacerraf BR, Bloss JD, Carlos R, Fleischer AC, Goldstein SR, Hunt RB, Kurman RJ, Kurtz AB, Laing FC, Parsons AK, Smith-Bindman R, Walker J. **Evaluation of the woman with postmenopausal bleeding:** Society of Radiologists in Ultrasound-Sponsored Consensus Conference Statement. J Ultrasound Med 2001; 20: 1025–1036.

- 24) William Dunlop (Editor), William L Ledger (Editor). **Recent Advances in Obstetrics and Gynaecology**, Volume 24; Postmenopausal bleeding: 245-258.
- 25) Elisabete Weiderpass, Hans-Olov Adami, John A. Baron, Cecilia Magnusson, Reinhold Bergström, Anders Lindgren, Nestor Correia, Ingemar Persson **Risk of Endometrial Cancer Following Estrogen Replacement With and Without Progestins** Journal of the National Cancer Institute, Vol. 91, No. 13, 1131-1137, July 7, 1999.
- 26) Fiorica JV, Hoffman MS, Roberts WS, LaPolla JP, Cavanagh D. **Detection of endometrial carcinoma: clinical judgement versus histologic examination.** South Med J 1990;83:759-760.
- 27) **Ind T. Management of post menopausal bleeding.** Prog Obstet Gynaecol 1998;10:361-377.
- 28) Kurman RJ, Kaminski PF, Norris HJ. **The behaviour of endometrial hyperplasia.** A long term study of “untreated” hyperplasia in 170 patients. Cancer. 1985 Jul 15;56(2):403-12.
- 29) Jonathan L Hecht, Tan A Ince, Jan P A Baak, Heather E Baker, Maryann W Ogden and George L Mutter. **Prediction of endometrial carcinoma by subjective endometrial intraepithelial neoplasia diagnosis.** Modern Pathology (2005) 18, 324–330.
- 30) Carlson JW, Mutter GL. **Endometrial intraepithelial neoplasia is associated with polyps and frequently has metaplastic change.** Histopathology. 2008 Sep; 53(3):325-32. Epub 2008 Jul 15.
- 31) Kenneth M. Nalaboff MD, John S, Pellerito MD and Eran Ben-Levi MD. **Imaging the Endometrium: Disease and Normal Variants.** November 2001 RadioGraphics, 21, 1409-1424.
- 32) **Dewhurst's textbook of obstetrics and gynaecology** By D. Keith Edmonds, Sir John Dewhurst. Edition: 7 – 2007.
- 33) Fleischer AC. **Sonographic assessment of endometrial disorders.** Semin Ultrasound CT MR 1999; 20:259-266.
- 34) Davis PC, O'Neill MJ, Yoder IC and Lee SI. **Sonohysterographic Findings of Endometrial and Subendometrial Conditions.** Radiographics 2002; 22:803.

- 35) Caramen.R Gomez Fernandes. **Reporting Normal Endometrial Cells in Pap Smears: An Outcome Appraisal.** Gynecologic Oncology Volume 74, Issue 3, September 1999, Pages 381-384.
- 36) Polson DW, Morse A and Beard RW. **An alternative to the diagnostic dilatation and curettage--endometrial cytology.** British Med J (Clin Res Ed). 1984 March 31; 288(6422): 981–983.
- 37) Tsuda H, Nakamura H, Inoue T, Kawamura N, Adachi K, Bandera CA. **Transvaginal ultrasonography of the endometrium in postmenopausal Japanese women.** Gynaecol Obstet Invest. 2005; 60(4):218-23.
- 38).Gull B, Karlsson B, Milsom I, Wikland M and Granberg S. **Transvaginal sonography of the endometrium in a representative sample of postmenopausal women.** Ultrasound Obstet Gynecol. 1996 May; 7 (5):322-7.
- 39) Aruna N Kekre, Ruby Jose and Lakshmi Seshadri. **Transvaginal Sonography of the Endometrium in South Indian Postmenopausal Women.** Aus NZ J Obstet Gynaecol 1997: 34: 4: 449.
- 40) Gull B, Carlsson S, Karlsson B, Ylöstalo P, Milsom I, Granberg S. **Transvaginal ultrasonography of the endometrium in women with postmenopausal bleeding: is it always necessary to perform an endometrial biopsy?** Am J Obstet Gynecol. 2000 Mar; 182 (3):509-15.
- 41) Gull B, Karlsson B, Milsom I and Granberg S. **Can ultrasound replace dilatation and curettage? A longitudinal evaluation of postmenopausal bleeding and transvaginal sonographic measurement of the endometrium as predictors of endometrial cancer.** Am J Obstet Gynecol 2003;Feb:188(2): 401-8.
- 42) Epstein E, Valentin L. **Gray-scale ultrasound morphology in the presence or absence of intrauterine fluid and vascularity as assessed by color Doppler for discrimination between benign and malignant endometrium in women with postmenopausal bleeding.** Ultrasound Obstet Gynecol. 2006 Jul; 28(1):89-95.
- 43) **Histopathological findings in women with postmenopausal bleeding.** Thomas Gredmark, Sonja Kvint, Guillaume Havel, Lars- Akemattson Volume 102 Issue 2, Pages 133-136(February 1995).
- 44) Gull B, Karlsson B, Milsom I, Granberg S. **Factors associated with endometrial thickness and uterine size in a random sample of postmenopausal women.** Am J Obstet Gynecol 2001; 185:386-91.

- 45) Van den Bosch T, Vandendael A, van Schoubroeck D, Lombard C, Wranz P. **Age, weight, BMI and endometrial thickness in postmenopausal women.** Acta obstet Gynecol scand 1996; 75: 181-2.
- 46). Smith-Bindman R, Weiss E. and Feldstein V. **How thick is too thick? When endometrial thickness should prompt biopsy in postmenopausal women without vaginal bleeding.** Ultrasound Obstet Gynecol 2004; 24: 558–565.
- 47) Dubinsky TJ, Parvey HR, Gormaz G, et al. **Transvaginal hysterosonography in the evaluation of small endoluminal masses.** J Ultrasound Med 1995; 14:1-6.
- 48) Güven MA, Pata O, Bakaris S, Kafkasli A, Mgoyi L. **Postmenopausal endometrial cancer screening: is there a correlation between transvaginal sonographic measurement of endometrial thickness and body mass index?** Eur J Gynaecol Oncol. 2004; 25(3):373-5.
- 49) Michail G, Karahaliou A, Skiadopoulous S, Terzis G, Boniatis I, Costaridou L, Kourounis G. and Panayiotakis G. **Texture analysis of perimenopausal and post-menopausal endometrial tissue in grayscale transvaginal ultrasonography..** British Journal of Radiology (2007) 80, 609-616.
- 50) Daa El Mowafi , Ahmed Farid and Ahmed El-Badawi . **Transvaginal ultrasonography and Hysteroscopy versus Histopathology in Postmenopausal bleeding.** Geneva foundation.
- 51) Erdem M, Bilgin U, Bozkurt N, Erdem A. **Comparison of transvaginal ultrasonography and saline infusion sonohysterography in evaluating the endometrial cavity in pre- and postmenopausal women with abnormal uterine bleeding..** Menopause. 2007 Sep-Oct; 14(5):846-52.
- 52) Dueholm M, Lundorf E, Hansen ES, Ledertoug S, Olesen F. **Evaluation of the uterine cavity with magnetic resonance imaging, transvaginal sonography, hysterosonographic examination, and diagnostic hysteroscopy.** Fertil Steril. 2001 Aug; 76(2):350-7.
- 53) A Yasemin Karageyim Karsidag, Esra Esim Buyukbayrak, Bulent Kars, Orhan Unal and M. Cem Turan. **Transvaginal sonography, sonohysterography, and hysteroscopy for investigation of focal intrauterine lesions in women with recurrent postmenopausal bleeding after dilatation & curettage.** Archives of Gynecology and Obstetrics 2009, 1150-9.

- 54) Liza Sister, Rameshkumar K, Lillian Sister. **Value of endometrial aspiration cytology in assessing endometrial status in symptomatic peri and postmenopausal women.** Indian J Cancer. 1999 Mar; 36(1):57-61.
- 55) Randelzhofer B, Prömpeler HJ, Sauerbrei W, Madjar H, and Emons G. **Value of sonomorphological criteria of the endometrium in women with postmenopausal bleeding: a multivariate analysis.** Ultrasound in Obstetrics and Gynecology. Volume 19(1), 62-68.
- 56) Gerber B, Krause A, Müller H, Reimer T, Külz T, Kundt G, Friese K. **Ultrasonographic detection of asymptomatic endometrial cancer in postmenopausal patients offers no prognostic advantage over symptomatic disease discovered by uterine bleeding.** Eur J Cancer. 2001 Jan;37(1):64-71.

Proforma

PROFORMA

Name:

Age:

IP number:

Occupation:

Socioeconomic status:

Residential Address:

Age at menopause:

Do you have postmenopausal bleeding? Yes/No

If Yes

Time of onset

Duration of bleeding

Pattern of bleeding

Amount of bleeding

Any history of recurrent episodes

History of White discharge P/V Yes/ No

History of abdominal pain Yes/ No

History of any post coital bleeding Yes/ No

History of any urinary disturbance Yes/ No

Marital history:

Number of years since marriage:

Parity:

Total number of live children:

Age at first child birth:

Last child birth:

Abortions if any: Spontaneous /induced

History of any contraceptive use: Yes/No

If Yes- OCP/Intra uterine device/ barrier Methods/ Injectable or implant
hormones/ tubectomy

Menstrual History:

Age at menarche:

Total number of years after menopause:

Nature of menopause- Gradual/ Stormy

History of any hormone replacement therapy: Yes/ No

If yes – number of years used/ using

Type of HRT

Indication

History of previous cycles: Regular/irregular

Length of cycles

Past History:

History of Any medical illness:

Essential Hypertension/ Diabetes mellitus/ Bronchial asthma/ Thyroid disorders/

Epilepsy/ Heart disease/ Tuberculosis/ bleeding disorders

If others specify:

Duration of disease:

Treatment taken:

History of carcinoma: Yes/No

If yes- Site

Type

Mode of treatment

History of surgeries in the past: Yes/ No

If yes- Type of surgery and indication

Family history:

History of Ovarian/ endometrial/ cervical/ Breast/ Gastrointestinal malignancies

If any others, specify

General examination:

Build:

Nourishment:

Height:

Weight:

BMI:

Pulse rate:

Blood Pressure:

Pallor/ Pedal edema/ Lymphadenopathy/ Clubbing

Thyroid and Breast examination:

Cardiovascular System:

Respiratory System:

Per abdomen examination:

Local examination:

Per speculum examination:

Per vaginal examination:

Investigations:

- Urine routine
- Complete Haemogram
- Blood sugar
- Blood Urea
- Serum Creatinine
- Electrocardiogram(ECG)
- Chest X-ray PA view
- Trans vaginal Ultrasonography
- Trans abdominal ultrasound
- Endometrial histopathology

Abberviations

ABBREVIATIONS

PMB- Postmenopausal bleeding

TVS- Transvaginal sonography

USG- Ultrasonography

TAS- Transabdominal sonography

MRI- Magnetic resonance imaging

PPV- Positive predictive value

NPV- Negative predictive value

SIS- Saline infusion sonohysterography

BMI- Basal metabolic index

HPE- Histopathological examination

HRT- Hormone replacement therapy

CT- Computed Tomography

Master chart

| | A | B | C | D | E | F | G | H | I | J | K | L | M | N | O |
|----|------|------------------|-----|-------|-----------|--------------|--------|----------|-----|--------------|--------------|---------------------------|------------------|-------------|-------------------------|
| 1 | S.no | NAME | AGE | IP no | MENOPAUSE | DISEASE | PARITY | BLEEDING | BMI | EM THICKNESS | APPERANCE | CHARECTERISTIC | Endometrial Halo | DIAGNOSIS | HPE |
| 2 | 1 | Elizabeth | 48 | 16816 | 1 | nil | 2 | yes | >25 | 5 | homogenous | diffuse, regular | yes | thick | proliferative |
| 3 | 2 | Datchayini | 49 | 6506 | 3 | nil | 2 | no | <25 | 28 | homogenous | focal, regular | yes | polyp | proliferative |
| 4 | 3 | Chandra | 60 | 16533 | 15 | nil | 7 | yes | <25 | 1 | homogenous | thin line | yes | atrophic | atrophic |
| 5 | 4 | Subulakshmi | 48 | 16791 | 3 | nil | 5 | yes | <25 | 2 | homogenous | thin line | yes | atrophic | proliferative |
| 6 | 5 | Kausalya | 70 | 6521 | 20 | HT | 5 | yes | >25 | 10 | homogenous | diffuse, regular | yes | hyperplasia | simple hyperplasia |
| 7 | 6 | Lakshmi | 60 | 3023 | 20 | HT | 7 | no | <25 | 5 | homogenous | diffuse, regular | yes | thick | atrophic |
| 8 | 7 | Esther | 65 | 4863 | 17 | nil | 6 | yes | <25 | 1 | homogenous | thin line | yes | atrophic | atrophic |
| 9 | 8 | Thangama | 70 | 4292 | 20 | nil | 0 | yes | >25 | 3 | homogenous | thin line | yes | atrophic | atrophic |
| 10 | 9 | Vennila | 50 | 1291 | 1 | nil | 2 | yes | <25 | 5 | homogenous | diffuse, regular | yes | thick | atrophic |
| 11 | 10 | Gowri | 48 | 7863 | 2 | nil | 3 | yes | <25 | 5 | homogenous | thin line | yes | atrophic | atrophic |
| 12 | 11 | Vasantha | 45 | 7846 | 2 | nil | 2 | yes | >25 | 7 | homogenous | diffuse, regular | yes | thick | proliferative |
| 13 | 12 | Vasantha | 58 | 7999 | 16 | HT | 3 | yes | <25 | 18 | homogenous | focal, regular | yes | polyp | simple hyperplasia |
| 14 | 13 | Saratha | 51 | 5567 | 5 | nil | 2 | no | <25 | 5 | homogenous | diffuse, regular | yes | thick | atrophic |
| 15 | 14 | Padmavathy | 49 | 5184 | 1 | nil | 4 | yes | <25 | 3 | homogenous | thin line | yes | atrophic | proliferative |
| 16 | 15 | Kuppama | 53 | 5561 | 4.5 | HT & DM | 3 | yes | >25 | 11 | heterogenous | diffuse, irregular margin | no | endometriu | Ca endometrium lc |
| 17 | 16 | Devakirbamani | 52 | 9168 | 2 | nil | 3 | yes | <25 | 4 | homogenous | thin line | yes | atrophic | atrophic |
| 18 | 17 | Apoornvam | 52 | 15525 | 4 | nil | 4 | no | <25 | 5 | homogenous | diffuse, regular | yes | thick | atrophic |
| 19 | 18 | Lakshmi | 45 | 14813 | 8 | nil | 3 | yes | >25 | 6 | homogenous | diffuse, irregular | no | endometriu | Ca endometrium lc |
| 20 | 19 | Prema | 44 | 16724 | 1 | DM & anaemia | 4 | yes | <25 | 5 | homogenous | diffuse, regular | yes | thick | proliferative |
| 21 | 20 | Kasthuri | 55 | 16316 | 15 | DM | 4 | yes | <25 | 9 | homogenous | diffuse, regular | yes | thick | polyp |
| 22 | 21 | Kumari | 45 | 17155 | 1 | DM | 4 | yes | >25 | 8 | homogenous | diffuse, regular | yes | thick | complex hyperplasia |
| 23 | 22 | Noor Bee | 59 | 14109 | 12 | HT & DM | 6 | yes | >25 | 9.5 | heterogenous | diffuse, irregular | yes | endometriu | comp hyperplasia atypia |
| 24 | 23 | Rangamma | 53 | 14075 | 7 | nil | 3 | yes | <25 | 1 | homogenous | thin line | yes | atrophic | atrophic |
| 25 | 24 | Saraswathy | 55 | 13069 | 10 | nil | 5 | no | >25 | 5 | homogenous | diffuse, regular | yes | thick | senile cystic atrophy |
| 26 | 25 | Saratha | 50 | 8069 | 1 | DM | 5 | yes | >25 | 10 | homogenous | diffuse, regular | yes | hyperplasia | simple hyperplasia |
| 27 | 26 | Vasanthi | 50 | 9379 | 1.5 | nil | 2 | yes | <25 | 3 | homogenous | thin line | yes | atrophic | atrophic |
| 28 | 27 | Vasantha | 46 | 19338 | 1 | nil | 3 | yes | <25 | 9 | homogenous | diffuse, regular | yes | thick | secretory |
| 29 | 28 | Senthamariamamma | 70 | 19306 | 26 | nil | 1 | yes | <25 | 3 | homogenous | thin line | yes | atrophic | atrophic |
| 30 | 29 | Ammariamammal | 55 | 16774 | 10 | nil | 5 | no | <25 | 6 | homogenous | diffuse, regular | yes | thick | atrophic |
| 31 | 30 | Lakshmi | 57 | 19354 | 11 | Ca caecum | 2 | yes | <25 | 15 | heterogenous | diffuse, irregular margin | no | endometriu | Ca endometrium II b |
| 32 | 31 | Kumari | 45 | 19682 | 1 | nil | 3 | yes | <25 | 3 | homogenous | thin line | yes | atrophic | proliferative |
| 33 | 32 | Varalakshmi | 55 | 17777 | 2 | HT & DM | 3 | yes | >25 | 3 | homogenous | thin line | yes | atrophic | atrophic |
| 34 | 33 | Chellamma | 46 | 6814 | 5 | nil | 1 | no | <25 | 5 | homogenous | diffuse, regular | yes | thick | atrophic |
| 35 | 34 | sulochana | 50 | 1598 | 9 | nil | 3 | no | <25 | 7 | homogenous | diffuse, regular | yes | thick | proliferative |
| 36 | 35 | Akilandam | 50 | 15224 | 1 | nil | 3 | yes | <25 | 2 | homogenous | thin line | yes | atrophic | proliferative |
| 37 | 36 | Saroja | 50 | 12954 | 3 | nil | 4 | no | <25 | 6 | homogenous | diffuse, regular | yes | thick | atrophic |
| 38 | 37 | Nagammmal | 50 | 13575 | 5 | nil | 2 | no | >25 | 7 | homogenous | diffuse, regular | yes | thick | atrophic |
| 39 | 38 | Suriyagandhi | 55 | 10524 | 15 | HT | 2 | yes | >25 | 6 | homogenous | diffuse, regular | yes | thick | senile cystic atrophy |
| 40 | 39 | Rani | 51 | 11111 | 1 | nil | 3 | no | <25 | 7 | homogenous | diffuse, regular | yes | thick | simple hyperplasia |
| 41 | 40 | Chandra | 55 | 12637 | 10 | nil | 4 | yes | <25 | 2 | homogenous | thin line | yes | atrophic | atrophic |
| 42 | 41 | Subheda bee | 58 | 10203 | 6 | HT | 7 | yes | >25 | 3 | homogenous | thin line | yes | atrophic | atrophic |
| 43 | 42 | Manimegalai | 45 | 12023 | 1 | nil | 2 | no | <25 | 7 | homogenous | diffuse, regular | yes | thick | proliferative |
| 44 | 43 | Rajalakshmi | 57 | 6924 | 5 | HT | 3 | yes | >25 | 15 | heterogenous | diffuse, irregular margin | no | endometriu | Ca endometrium IIa |
| 45 | 44 | Nirmala | 63 | 27889 | 16 | nil | 4 | no | <25 | 5 | homogenous | diffuse, regular | yes | thick | atrophic |
| 46 | 45 | Krishnaveni | 60 | 29475 | 10 | nil | 2 | no | >25 | 6 | homogenous | diffuse, regular | yes | thick | atrophic |
| 47 | 46 | Bagyalakshmi | 58 | 28461 | 1 | nil | 2 | yes | >25 | 8 | homogenous | diffuse, regular | yes | thick | proliferative |
| 48 | 47 | Pachiammal | 45 | 30671 | 1 | nil | 4 | yes | <25 | 10 | homogenous | diffuse, regular | yes | hyperplasia | proliferative |
| 49 | 48 | Govindamma | 45 | 30672 | 1 | nil | 3 | yes | <25 | 4 | homogenous | thin line | yes | atrophic | proliferative |
| 50 | 49 | Jakubai | 50 | 6712 | 1.5 | nil | 4 | yes | <25 | 4 | homogenous | thin line | yes | atrophic | atrophic |
| 51 | 50 | Ammni | 48 | 21164 | 7 | nil | 3 | no | <25 | 5 | homogenous | diffuse, regular | yes | thick | proliferative |
| 52 | 51 | Thenjaiamma | 55 | 20594 | 4 | nil | 4 | no | <25 | 6 | homogenous | diffuse, regular | yes | thick | senile cystic atrophy |
| 53 | 52 | Prema | 48 | 30922 | 1 | nil | 4 | yes | <25 | 10 | homogenous | diffuse, regular | yes | hyperplasia | proliferative |
| 54 | 53 | Kasiammal | 51 | 30321 | 3 | HT | 3 | yes | >25 | 8 | homogenous | diffuse, regular | yes | thick | proliferative |

| | A | B | C | D | E | F | G | H | I | J | K | L | M | N | O |
|-----|-----|---------------|----|-------|-----|-----------|---|-----|-----|----|--------------|---------------------------|-----|-------------|-------------------------|
| 55 | 54 | Maragatham | 50 | 30321 | 2 | nil | 0 | yes | >25 | 17 | homogenous | diffuse, regular | no | hyperplasia | polyp |
| 56 | 55 | Mariamamma | 60 | 25168 | 5 | nil | 1 | no | <25 | 8 | homogenous | diffuse, regular | yes | thick | senile cystic atrophy |
| 57 | 56 | Karpagam | 55 | 23430 | 10 | DM | 3 | yes | <25 | 2 | homogenous | thin line | yes | atrophic | atrophic |
| 58 | 57 | Aryammal | 50 | 17385 | 4 | nil | 3 | no | <25 | 11 | heterogenous | diffuse, irregular margin | no | endometriu | proliferative |
| 59 | 58 | Pushpa | 56 | 17747 | 12 | nil | 3 | no | >25 | 5 | homogenous | diffuse, regular | yes | thick | senile cystic atrophy |
| 60 | 59 | Bhaskaravalli | 49 | 17446 | 1 | nil | 3 | yes | >25 | 8 | homogenous | diffuse, regular | yes | thick | proliferative |
| 61 | 60 | Valliammal | 55 | 17732 | 10 | nil | 4 | no | <25 | 5 | homogenous | diffuse, regular | yes | thick | atrophic |
| 62 | 61 | Sowbhagyam | 42 | 16432 | 1 | nil | 1 | yes | >25 | 7 | heterogenous | focal, regular | yes | polyp | comp hyperplasia atypia |
| 63 | 62 | Devi | 50 | 23562 | 1 | DM | 4 | no | <25 | 8 | homogenous | diffuse, regular | yes | thick | proliferative |
| 64 | 63 | Rajeshwari | 55 | 23811 | 10 | nil | 4 | yes | <25 | 4 | homogenous | thin line | yes | atrophic | atrophic |
| 65 | 64 | Nageshwari | 53 | 16154 | 1 | HT | 1 | yes | >25 | 20 | heterogenous | diffuse, irregular margin | no | endometriu | Ca endometrium IIa |
| 66 | 65 | Shanti | 58 | 16814 | 10 | nil | 3 | yes | >25 | 16 | homogenous | diffuse, regular | yes | hyperplasia | proliferative |
| 67 | 66 | Grace | 55 | 16623 | 3 | HT | 4 | yes | >25 | 7 | homogenous | diffuse, regular | yes | thick | atrophic |
| 68 | 67 | Munniamma | 60 | 18368 | 8 | HT | 3 | yes | >25 | 12 | heterogenous | diffuse, irregular margin | no | endometriu | Ca endometrium IIb |
| 69 | 68 | Chinathai | 55 | 14179 | 1 | nil | 3 | yes | <25 | 7 | homogenous | diffuse, regular | yes | thick | proliferative |
| 70 | 69 | Selvi | 47 | 18374 | 2 | nil | 5 | no | <25 | 7 | homogenous | diffuse, regular | yes | thick | secretory |
| 71 | 70 | Shahida | 48 | 18595 | 1 | nil | 4 | no | >25 | 5 | homogenous | diffuse, regular | yes | thick | proliferative |
| 72 | 71 | Kalaivani | 52 | 17733 | 9 | HT | 3 | yes | >25 | 10 | homogenous | diffuse, regular | yes | hyperplasia | proliferative |
| 73 | 72 | Chaitini | 58 | 17581 | 15 | nil | 3 | yes | <25 | 6 | homogenous | diffuse, regular | yes | thick | Ca endometrium Ic |
| 74 | 73 | Mala | 43 | 17819 | 1 | DM | 3 | yes | <25 | 4 | homogenous | thin line | yes | atrophic | atrophic |
| 75 | 74 | Stella | 52 | 17829 | 10 | HT | 5 | yes | >25 | 4 | homogenous | thin line | yes | atrophic | atrophic |
| 76 | 75 | Unnamalai | 45 | 17909 | 6 | nil | 3 | no | <25 | 6 | homogenous | diffuse, regular | yes | thick | atrophic |
| 77 | 76 | Asmath | 55 | 11997 | 10 | DM | 4 | no | >25 | 5 | homogenous | diffuse, regular | yes | thick | proliferative |
| 78 | 77 | Anjammal | 50 | 19953 | 1.5 | nil | 3 | yes | <25 | 5 | homogenous | diffuse, regular | yes | thick | proliferative |
| 79 | 78 | Devakirba | 53 | 11254 | 2 | nil | 2 | yes | <25 | 7 | homogenous | diffuse, regular | yes | thick | proliferative |
| 80 | 79 | Valarmathy | 48 | 8623 | 1 | nil | 3 | yes | <25 | 6 | homogenous | diffuse, regular | yes | thick | proliferative |
| 81 | 80 | Kamala | 55 | 11566 | 4 | nil | 3 | no | <25 | 5 | homogenous | diffuse, regular | yes | thick | atrophic |
| 82 | 81 | Padmalayam | 73 | 12158 | 20 | Breast ca | 4 | no | <25 | 14 | homogenous | diffuse, regular | yes | hyperplasia | simple hyperplasia |
| 83 | 82 | Achikannu | 50 | 14351 | 3 | nil | 4 | yes | >25 | 8 | homogenous | diffuse, regular | yes | thick | proliferative |
| 84 | 83 | Mariamammal | 55 | 8654 | 8 | nil | 0 | yes | <25 | 12 | heterogenous | diffuse, regular | yes | hyperplasia | polyp |
| 85 | 84 | Pavalakodi | 60 | 16211 | 5 | nil | 4 | yes | <25 | 4 | homogenous | thin line | yes | atrophic | atrophic |
| 86 | 85 | Amul | 45 | 8690 | 2 | nil | 2 | yes | <25 | 4 | homogenous | thin line | yes | atrophic | atrophic |
| 87 | 86 | Saroja | 50 | 8867 | 10 | nil | 5 | yes | >25 | 4 | homogenous | thin line | yes | atrophic | atrophic |
| 88 | 87 | Meena | 60 | 13456 | 6 | nil | 2 | no | >25 | 6 | homogenous | diffuse, regular | yes | thick | atrophic |
| 89 | 88 | Elakkal | 70 | 4536 | 18 | nil | 4 | yes | >25 | 2 | homogenous | thin line | yes | atrophic | atrophic |
| 90 | 89 | Munniammal | 49 | 3245 | 3 | HT | 5 | no | <25 | 9 | homogenous | diffuse, regular | yes | thick | proliferative |
| 91 | 90 | Santha | 45 | 1785 | 2 | DM | 3 | no | <25 | 6 | homogenous | diffuse, regular | yes | thick | proliferative |
| 92 | 91 | Sivapoosam | 53 | 1876 | 1 | HT & DM | 4 | yes | <25 | 14 | homogenous | diffuse, regular | yes | hyperplasia | complex hyperplasia |
| 93 | 92 | Radha | 48 | 2345 | 3 | nil | 3 | no | >25 | 7 | homogenous | diffuse, regular | yes | thick | proliferative |
| 94 | 93 | Visalakshi | 50 | 7654 | 7 | nil | 2 | yes | >25 | 3 | homogenous | thin line | yes | atrophic | atrophic |
| 95 | 94 | Anthoniammal | 46 | 8765 | 2 | nil | 5 | no | <25 | 5 | homogenous | diffuse, regular | yes | thick | atrophic |
| 96 | 95 | Fariza Banu | 56 | 5674 | 12 | DM | 7 | yes | >25 | 2 | homogenous | thin line | yes | atrophic | atrophic |
| 97 | 96 | Kuppu | 45 | 14321 | 2 | nil | 5 | yes | <25 | 10 | homogenous | diffuse, regular | yes | hyperplasia | proliferative |
| 98 | 97 | Rajathi | 60 | 12365 | 15 | HT | 4 | yes | <25 | 13 | homogenous | diffuse, regular | yes | hyperplasia | polyp |
| 99 | 98 | Ganga | 53 | 5643 | 1.5 | nil | 1 | no | <25 | 5 | homogenous | diffuse, regular | yes | thick | senile cystic atrophy |
| 100 | 99 | Thanalakshmi | 48 | 7654 | 4 | nil | 3 | yes | <25 | 3 | homogenous | thin line | yes | atrophic | atrophic |
| 101 | 100 | Jayamma | 65 | 8452 | 12 | HT | 6 | yes | <25 | 4 | homogenous | thin line | yes | atrophic | senile cystic atrophy |
| 102 | 101 | Rani | 62 | 6719 | 10 | nil | 0 | yes | <25 | 7 | homogenous | diffuse, regular | yes | thick | atrophic |
| 103 | 102 | Barani | 46 | 12867 | 2 | nil | 2 | no | >25 | 11 | homogenous | diffuse, regular | yes | hyperplasia | proliferative |
| 104 | 103 | Sarasu | 51 | 8790 | 2 | nil | 4 | yes | >25 | 3 | homogenous | thin line | yes | atrophic | atrophic |
| 105 | 104 | Kaveri | 47 | 9231 | 3 | nil | 5 | no | <25 | 6 | homogenous | diffuse, regular | yes | thick | atrophic |
| 106 | 105 | Janakiammal | 59 | 15321 | 9 | nil | 6 | yes | <25 | 4 | homogenous | thin line | yes | atrophic | atrophic |