1963

A histological and histochemical study of transplanted pituitary glands in mice

Thomas Warner Tillack
Yale University

Follow this and additional works at: http://elischolar.library.yale.edu/ymtdl

A HISTOLOGICAL AND HISTOCHEMICAL STUDY OF TRANSPLANTED PITUITARY GLANDS IN MICE

THOMAS W. TILLACK

1963

A HISTOLOGICAL AND HISTOCHEMICAL STUDY OF

TRANSPLANTED PITUITARY GLANDS IN MICE

Thomas W. Tillack, A.B.
The University of Rochester, 1959

A Thesis Presented to the Faculty
of the Yale University School of Medicine
In Partial Fulfillment of the Requirements for the
Degree of Doctor of Medicine

The Department of Anatomy
Yale University School of Medicine
April 1963

ACKNOWLEDGEMENTS

I wish to sincerely thank Dr. W. U. Gardner
for his thoughtful advice and assistance in
every phase of this project. Working with
Dr. Gardner has been a stimulating experience,
and his dedication to research, integrity,
and interest in students will always be a
source of inspiration. Thanks go also to
Mrs. Mary Ann Pawlikowski for help of every
sort during the four years in the laboratory,
to Mr. Ling Chen for instruction in the
techniques of histology, and to Dr. E. S.
Crelin for instruction in the techniques of
photomicrography.

TABLE OF CONTENTS

INTRODUCTION

The role of the anterior lobe of the pituitary gland
in the control of the other endocrine glands and the repro-
ductive system has come under intensive investigation in
recent years. Especially since the function of the posterior
lobe of the pituitary and its direct connection to the hypothal-
amus has been elucidated, the relation of the anterior lobe
to the hypothalamus and the complex control system which
exists between hypothalamus and anterior lobe and their response
to feedback hormones from other endocrine glands has been of
increasing interest. The function of the hypothalamic-
pituitary portal system in the transport of blood and hormonal
messages from the hypothalamus to the anterior lobe of the
pituitary has also been under investigation.

Several methods have been used to investigate the basic
function of the anterior pituitary gland. Anterior pituitary
hormones obtained from chemical separations of active
principles in the whole gland and similar substances derived
from blood and urine have been employed to study their actions
on gonads and other accessory organs of reproduction. The
techniques of hypophysectomy and transplantation of the
pituitary gland have been used to study function of the gland.
However, basic to all these methods is an elucidation of the
cytology of the pituitary gland and an histochemical identi-
fication of the actual hormones in the gland. Also, the

effects of gonadal hormones and of different endocrine states in the animal and their effects on pituitary cytology and histochemistry have been studied.

Much of the classical work on the cytology of the anterior pituitary gland was done during the 1930's. Severinghaus (53) has reviewed anterior pituitary cytologic knowledge prior to 1939. He described three types of pituitary cells: chromophobes, cells with a cytoplasm that was devoid of granules that could be specifically stained; acidophiles, those cells that contained granules stained with plasma dyes; and basophiles, those cells whose cytoplasmic granules stained with basic dyes. These three cell types were present in pituitary glands of all species examined and were considered to be the only established cell types of the normal anterior hypophysis. Three specialized cells are found after castration, after thyroidectomy, and during pregnancy. Castration frequently results in a marked increase of basophiles. Certain of the enlarged basophiles become vacuolated with a colloid-like substance that crowded the nucleus and Golgi apparatus to the cell periphery. This is the "castration cell" or "signet ring cell." A similar cell, called a "thyroidectomy cell," is produced after removal of the thyroid gland. These cellular changes were thought to represent increased hormone storage. Pregnancy changes in the anterior lobe indicate excess activity, both of production and release of hormone, with a depletion of stored product. Many cells are depleted of both their acidophilic and basophilic granules and have a hyper-

trophied Golgi apparatus and abundant mitochondria. About
the time of parturition, at least in the guinea pig, the number
of acidophiles increases and persists after the birth of young.

The injection of estrogens prevented the changes incident
to castration. In addition, estrogens depleted the staining
reaction of the granular cells if given in larger than
physiologic doses. The marked degranulation of the basophiles
and acidophiles in the hypophyses of estrogen-treated animals
is considered to be cytological confirmation of secretion
release, as is also the hypertrophy of the mitochondria.

It soon became apparent that two different types of
basophiles existed in the anterior lobe of the pituitary gland.
Purves and Griesbach (47, 48) were among the first to elaborate
clearly these two cell types using the Periodic Acid Schiff
reagent (PAS) to stain for glycoprotein, as recommended by
Catchpole (9). PAS had been shown to stain glycoprotein,
and basophiles which contain glycoprotein stain blue with the
aniline blue in the Mallory technique. Purves and Griesbach
distinguished two types of glycoprotein-containing cells:
One type was an oval or rounded cell that stained intensely
by PAS and that was localized to the lower surface of the
anterior pituitary and to the upper surface adjacent to the
pars intermedia. Cells of this type became degranulated in
animals given estrogen and became the castration cells in
gonadal deficiency. The PAS reaction in these cells was
correlated with the known content of gonadotrophic hormone
of the gland under experimental conditions. Purves and
Griesbach therefore concluded that cells of this type are
the site of production of gonadotrophic hormone and the name

"gonadotroph" was suggested for them. The second type of cell that contained glycoprotein was polyhedral and these cells occupied the central region of the anterior lobe. Cells of this type were degranulated in animals given thyroxine, and in thyroxine deficient animals they became thyroidectomy cells. The intensity of the PAS reaction in these cells was correlated with the content of thyrotrophic hormone in the gland. These cells, for which the name "thyrotrophs" was suggested, were assumed to be responsible for the production of the thyrotrophic hormone.

Other investigators have reported similar observations. Halmi (19, 20, 21, 22) noted two different types of basophiles in pituitary glands stained with aldehyde fuchsin combined with a modified azan method. One cell type, designated beta cells, stained with the aldehyde fuchsin, whereas another type, delta cells, stained green in this method. Later, the "beta" cells were equated with the "thyrotrophic" cells of Purves and Griesbach and the "delta" cells with the "gonadotrophs." The aldehyde fuchsin material of the beta cells was identical with the PAS staining granules of the thyrotrophs. Aldehyde fuchsin, therefore, was concluded to be a specific stain for thyroid stimulating hormone (TSH). Granules of the delta cells also gave a strong reaction with PAS and were therefore concluded to contain follicle stimulating hormone (FSH) and luteinizing hormone (LH).

Pearse (41, 42, 43, 44) used a trichrome PAS stain (containing Orange G as an acidophilic stain) to investigate

the localigation of anterior pituitary hormones. He states
that this stain distinguished between mucoid cells containing
"beta" granules and those containing "gamma" granules, which
he later equated with the "beta" cells and "thyrotrophs" of
Halmi and Purves and Griesbach, and with the "delta" cells and
"gonadotrophs", respectively. Paget and Eccleston (39, 40)
describe an aldehyde thionine stain which has properties
similar to aldehyde fuchsin and which selectively stains
thyrotrophs, but which is more stable and consistant than
aldehyde fuchsin. Adams and Swettenham (1) have identified
these two types of basophile cells histochemically in the
normal human anterior pituitary gland.

Several authors have distinguished two types of gonado-
trophs. Purves and Griesbach (49) claimed it was possible
to divide the gonadotrophic basophiles on morphological
grounds into two subtypes, one secreting FSH and the other
LH. The FSH-secreting cells are oval, PAS-positive, aldehyde-
fuchsin negative peripheral gonadotrophs that are concentrated
in two lateral ridges on the superoanterior surface of the
anterior lobe of the pituitary ("sex zone"); the LH secreting
cells are PAS positive, aldehyde-fuchsin negative central
gonadotrophs which are widely dispersed. A comparable
distribution of the gonadotrophs is also reported by several
other investigators (5, 24, 27, 50, 55, 60).

Barrnett, Ladman, AcAllaster and Siperstein (4, 5) also
distinguished between FSH and LH secreting gonadotrophs.
Glycoprotein hormones (FSH, LH, TSH) were localized in the

cells of the anterior pituitary gland of the rat by combined
use of differential protein solubilities, staining procedures,
and bio-assays. Rats' pituitary glands immersed in 2.5%
trichloracetic acid (TCA) had their FSH and TSH extracted
completely, but retained LH as determined by bio-assays.
Those cells that contained PAS-positive material were stained
less intensely, and aldehyde-fuchsin staining was lacking.
The FSH and TSH were dissolved and the residual PAS reaction
was attributable to LH. All three glycoprotein hormones
were localized in PAS-positive cells, and TSH was contained
in aldehyde-fuchsin positive cells. LH was found in PAS-
positive cells scattered throughout the gland and was not
regionally confined to the "basophiles" of the "central
zone." Furthermore, LH was frequently associated with FSH,
especially in PAS-positive cells of the "sex zone" of normal
rats, whereas this association was less apparent in the
"central zone" cells.

THE MORPHOLOGY, HORMONE CONTENT AND FUNCTION OF ACIDOPHILES

The acidophiles of the anterior pituitary gland are
presumed to be the sources of somatotrophic hormone (STH),
luteotrophic hormone (LTH), and possibly adrenocorticotrophic
hormone (ACTH). At least two types of acidophiles are
distinguishable on morphological grounds by using staining
techniques in some species, but this distinction is unclear
and is the source of confusion in attempting to equate cell
types with specific hormone production. In 1938 Dawson

and Friedgood (11, 14) described the differentiation of two
types of pituitary acidophiles in the cat and rabbit using
a modification of Heidenhain's "azan" stain. The typical
acidophile stained with Orange G, and a special type of
acidophile stained with azocarmine. Later Dawson (12)
found that the number of azocarmine-staining (carminophile)
cells increased greatly shortly after coitus and during the
latter part of pregnancy in the pituitary of the cat. These
cells degranulated during lactation, and it was suggested
that the carminophile cells were associated with LTH production.
Dawson (13) also demonstrated these two types of acidophiles
in the pituitary gland of rats. Orange G-azocarmine
discerned between cells in only certain species (not including
the mouse), and in those species in which two types of acido-
phile can be distinguished, one type may be expected to
secrete STH and the other LTH (46). One of the two specific
cell types is reactive in relation to the reproductive cycle
and shows marked fluctuations in activity which can be
correlated with the secretion of LTH at times of expected
high LTH secretion; the other type is relatively stable in
relation to the reproductive cycle, and is assumed to secrete
STH. Mammals in which the carminophile cells are active during
pregnancy and lactation are the cat, rabbit, monkey and bat.
Mammals in which the Orange G cells are active and in which
the carminophile cells are stable are the human and rat.
Sanders and Rennels (52) found that LTH-secreting pituitary

autografts placed under the renal capsule contained
predominently cells that stained with Orange G and there-
fore concluded that the Orange G-staining cell of the
pituitary gland produces LTH.

Barrnett and Ladman (31) described the staining of
acidophiles of the anterior pituitary of the rat with the
Barrnett-Seligman (2, 3) method for histochemical demonstra-
tion of sulfhydryl (SH) and disulfide (S-S) groups of protein.
The histochemical method for these groups was specific and the
sites of the histochemical reaction were at the same loci as
the reactive groups in the protein. Basophiles and chromo-
phobes contained little or no SH or S-S groups. Since most
of the protein hormones of the adenohypophysis contain di-
sulfides and the acidophiles stain strongly for these groups,
the investigation was undertaken to determine histochemically
under what experimental conditions alteration of the amount
of protein-bound SH and S-S groups occur. The authors concluded
that the alterations in the staining of the acidophiles fol-
lowing acute and chronic stress or adrenalectomy indicated that
the production of ACTH is connected with this cell type.

The localization of LTH in the acidophiles of the rat
pituitary gland and the suggestion that LTH may be produced
by only certain of the acidophiles was reported by Barrnett,
Roth and Salzer (6, 8). When rat pituitary glands, taken
from normal animals, were immersed in 0.5% trichloracetic
acid (TCA), only LTH was precipitated; the remainder of the
anterior pituitary hormones were dissolved and extracted

as proven by bio-assays and *in vitro* tests. When such extracted glands, containing a normal amount of only LTH, are fixed in histological fixatives, sectioned and stained by histochemical methods that specifically reveal the sites of either sulfhydryls (31) and disulfides or carboxyl groups (7), only the granular cytoplasm of *some* of the acidophiles were reactive. Basophiles, chromophobes and the remainder of the acidophiles were unreactive. In addition, the number of cells in glands of pregnant and lactating rats that reacted histochemically after extraction in 0.5% TCA varied directly with the amount of hormone present; thus in 3 day post-partum rats where LTH activity and secretion is considered to be maximal, almost all of the acidophiles extracted in 0.5% TCA reacted, substantially more than in the control rat pituitary. Thus Barrnett et al. conclude that a specific class of acidophiles is probably responsible for LTH production.

Further proof that the acidophiles are the source of LTH was offered by Hymer, McShan, and Christiansen (28). Electron microscopic study of the anterior pituitary glands from lactating and estrogen-treated rats revealed that the acidophiles developed an extensive reticulum indicating that they probably elaborate LTH. Rennels (51) studied pituitary transplants in the rat with the electron microscope and concluded that a specific type of acidophile in the pituitary graft produces LTH.

Evidence that the acidophiles are associated with the production of STH is derived from several sources. Cushing and Davidoff (10) in 1927 first deduced that acidophiles produce growth hormone from observations of acidophile cell adenomas in the pituitaries of patients showing the symptoms of acromegaly or gigantism. Smith and MacDowell (58) in 1930 demonstrated the absence of acidophiles in the anterior lobe of the pituitary of the dwarf mouse, indicating that a growth-regulating hormone is produced in these cells. Elftman and Wegelius (15) confirmed a deficiency in typical acidophiles in the dwarf mouse and also noted the almost complete absence of thyrotrophs. Leznoff, Fishman, et al. (32) used the fluorescent antibody technique and demonstrated that labelled rabbit antibodies to Raben human growth hormone localized specifically in acidophilic cells of the human anterior pituitary gland and in acidophile adenomata from pituitaries of patients with acromegaly.

One additional stain for the acidophiles of the anterior pituitary gland was proposed by Shanklin, Nassar and Issidorides (54) in 1959. Luxol fast blue was demonstrated to stain acidophiles of the anterior pituitary selectively. Luxol fast blue had the advantage of retaining its intensity when combined with the periodic acid-Schiff procedure, and it imparted an intense blue color to the acidophiles which contrasted with the red or magenta staining of the PAS-positive cells.

TRANSPLANTATION OF THE PITUITARY GLAND:

Transplantation of the intact pituitary gland has provided a method of investigating the interaction between pituitary and hypothalamus. In 1935 Haterius, Schweizer, and Charipper (23) reported that rabbit and guinea pig pituitary glands transplanted to the anterior eye chamber persisted for at least 4 months. The grafts retained their histologic identity and underwent some degree of hyperplasia, but no evidence of established vascular connections to the eye was found. In 1939 Loeb and Kirtz (33) demonstrated that multiple transplants of the anterior lobe of the pituitary from mice of a closely inbred strain into the subcutaneous tissue of their brothers and sisters survived for 7 to 10 months, induced intensified growth and secretion processes in the mammary gland tissue of the host, and accelerated the carcinomatous transformation of the stimulated mammary gland tissue in many cases. They associated the appearance of the increased number of mammary tumors at an earlier age and the increased activity of the mammary glands with a direct action of the pituitary graft in addition to an indirect action through the ovary, many of which contained abundant luteal tissue. These mice, it has been subsequently shown, had the mammary tumor agent.

Everett in 1954 (16) reported that functional corpora lutea were consistently obtained in rats bearing hypophyseal autografts without any stimulus other than transplantation itself. In 1956 (17) he transplanted the anterior pituitary

gland of female rats autologously into the renal capsule
on the day after ovulation and tested for corpus luteum
function, and indirectly for LTH secretion, by measuring
vaginal mucification following administration of an excess of
estrogen. He thus demonstrated that removal of the anterior
pituitary from its normal site favors LTH secretion and allows
corpora lutea to remain functional at least 4 or 5 times the
duration of pregnancy, indicating that the functional life of
rat corpora lutea is not self-limiting, as often is postulated.
Transplantation of the pituitary gland removed the luteolytic
mechanisms which operate in the intact rat. Nikitovitch-
Winer and Everett (35, 36, 37) have proved functional restitu-
tion of pituitary grafts in rats retransplanted from the
kidney capsule to the median eminence. In 14 rats the auto-
graft on the kidney capsule was re-transplanted after 3 to 4
weeks close to the median eminence. Estrous cycles returned
spontaneously in 13 animals and 7 became pregnant. Ovaries,
follicles, and corpora lutea were histologically normal.
In control rats in which the graft was re-transplanted from
kidney to a site under the temporal lobe and in the rats in
which the graft remained on the kidney there was no sign of
return of FSH or LH secretion. Studies on TSH and ACTH
secretion indicate that a residual secretion of these hormones
can proceed without a close linkage to the hypothalamus, ie.,
even when the pituitary is transplanted under the kidney
capsule, but these authors found that even greater secretion
of TSH and ACTH was evident in animals with pituitaries

re-transplanted under the median eminence. From these studies
they conclude that extreme deficiencies in pituitary trophic
hormones, except for LTH, result when the anterior lobe is
removed to sites distant from the hypothalamus, and that
these deficiencies are caused by the loss of hypothalamic
influences, which are probably mediated by the hypophysial
portal vessels which constitute the principal link between
median eminence and the anterior lobe of the pituitary. The
secretion of LTH, on the other hand, appears to be enhanced
by removal of the anterior lobe from the hypothalamus; thus in
the normal state, the secretion of LTH must be held in check
by the hypothalamus.

Smith (57) extended and confirmed these observations
in an experiment in which he homotransplanted pituitaries in
male rats which had been hypophysectomized for 60 to 150 days
into the region of the median eminence. After $2\frac{1}{2}$ months of
transplantation, he noted that all transplants had become
functional, as indicated by gains in body weights, activation
of the thyroids, structural repair of the adrenals and the
reproductive organs, and fertility.

Growth hormone is apparently produced to some degree in
transplanted pituitary glands. Hertz (25) reported that
somatic growth at 2/3 of the normal rate was maintained in
the hypophysectomized rat bearing four pituitary transplants.

The stimulation of mammary gland growth and lactation
in mice bearing transplanted pituitary glands provided
evidence of their production of greatly increased amounts of
LTH. Muhlbock and Boot (34) showed that the subcutaneous

transplantation of anterior pituitary glands in mice was associated with a continuous LTH release by the grafts and that mammary tumors were induced in female animals of six inbred strains, all without the mammary tumor agent, by subcutaneous isografts of 20 to 200 hypophyses. The luteo-trophic effect of the grafts was confirmed by checking daily vaginal smears and observing the function of corpora lutea indicated by repeated pseudopregnancies. Thus they conclude that the mammary glands were under continuous stimulation by large amounts of LTH and progesterone, and normal or decreased amounts of estrogen, resulting in proliferation and tumor development. In addition, they found that the grafted pitui-taries in one hybrid strain of mice developed into tumors.

Gardner (18) found that pituitary tumors developed in pituitary glands transplanted subcutaneously into female mice of two hybrid groups and of two inbred strains. The incidence of mice with tumors ranged up to 100 per cent, but the tumors appeared only in mice that survived 500 days or more. Mice bearing the pituitary grafts or tumors showed well-developed mammary glands and lactation, but usually the uteri or vaginal mucosae were atrophic unless the ovaries were functioning. Vaginal smears taken in younger mice bearing three or four pituitary transplants had prolonged anestrous periods and only brief periods of vaginal cornification, and when one or two pituitary grafts were implanted, the mice tended to have pseudopregnancy-like cycles. The pituitary transplant tumors were composed of nongranular cells, referred to as chromophobic

cells. Most of the tumor cells were larger than those of
the usual transplant and somewhat larger than those in the
normal pituitary, although some tumors were composed of small
cells, similar to those found in nontumorous pituitary grafts.
Gardner thus showed that tumors arising in the pituitary
grafts continued to produce LTH effects as judged by the
mammary and ovarian responses, and postulated that long-
sustained exposure of the graft to the LTH might provoke
pituitary as well as mammary tumorigenesis.

Several investigators have studied the histological and
histochemical characteristics of transplanted pituitary glands
in an effort to ascertain which of the pituitary cells persist
and to determine hormone content of the graft cells. Wolfe,
Kirtz, and Loeb in 1940 (62), using a hematoxylin and eosin
and a Mallory triple stain, studied the histology of subcutaneous
pituitary transplants in mice. Transplants were found alive
after periods of from 7 to 10 months after transplantation.
The persisting transplants were surrounded by a fibrous
capsule from which strands of connective tissue grew into the
graft. The surviving anterior lobe tissue was made up
chiefly of chromophobes, but in a majority of the transplants
a few eosinophiles were seen. Basophiles were not observed.
In some grafts intermediate lobe tissue was identified. These
authors made cell counts in a few of the anterior pituitary
glands of the host mice which suggested that basophiles were
more abundant in the glands of ovariectomized host mice than
in glands of non-ovariectomized animals, and these were

generally degranulated. Castration cells were not observed.

Nikitovitch-Winer and Everett (38) studied the histologic changes of rats' pituitary grafts on the kidney and upon re-transplantation under the diencephalon, using the PAS and aldehyde-fuchsin (AF) techniques. Time intervals from transplantation to autopsy ranged from 1 day to 6 months. They found that transplants to the kidney are severely damaged by the transfer, the functional parenchyma of the graft being derived from a thin shell of healthy tissue surrounding the massive central infarct. Reorganization of the graft was essentially complete after one week. Normal cytologic differen-tiation was promptly lost, with large gonadotrophs (PAS$\neq$, AF-) being absent, but smaller ones being found in significant numbers for 2 to 3 weeks, after which they were rarely recog-nized. Thyrotrophs (PAS$\neq$, AF$\neq$) were prominent during the first week, but older grafts contained a few angular basophiles, sometimes vacuolated. Small chromophobes were abundant. The changes of the acidophile population were not evaluated. Grafts re-transplanted under the median eminence and examined at autopsy several months later had recovered much of their normal cytologic characteristics. The return of large gonado-trophs was the main feature, with "castration cells" dominating in animals whose ovaries remained inactive. Large thyrotrophs were common.

Siperstein and Greer (56) used the PAS and Mallory triple stain to study the histocytology of the mouse pituitary transplanted to the anterior eye chamber. Pituitaries of

newborn mice were implanted in the anterior eye chambers of
normal female mice of the same strain and the resulting viable
transplants were taken for cytologic study at intervals of
from 1 day to 14 months. They found that during the first
8 days of transplantation, the pituitaries were in stages of
degeneration or necrosis. Anterior-lobe tissue grew well
subsequent to the first week after transplantation. The
intensity of staining of anterior-lobe cells was much less
than that of the normal gland; acidophiles appeared less
frequently with time until they were very rare by the 51st
day, while just a few basophiles were discernible in a few
specimens in the 15 to 36 day groups. The chromophobes were
larger than those in normal pituitaries and had cytologic
manifestations of activity. The intermediate lobe, after the
first week, exhibited considerable capacity for growth, with
numerous mitoses, PAS staining, and negative Golgi images.
The neural lobe could be seen in implants up to 8 days, but
its presence after this could not be ascertained.

A similar study of histological alterations in the rat
pituitary transplanted to the eye was reported by Kovacs (30).
He found that the center of the grafts became necrotic and
was surrounded by a peripheral zone of live cells. He did not
find evidence of regeneration or atrophy of this live peripheral
zone and no mitoses were observed there. After 6 weeks only
very rare shrunken basophile cells remained, but a few
acidophile cells could be identified. The chromophobes became
completely degranulated during the first week or two.

Knigge (29) transplanted neonatal rat pituitary glands
to the anterior eye chamber of hypophysectomized and intact
male hosts, and studied the transplants histologically after
from 2 to 45 days using an aldehyde fuchsin-Masson stain.
He noted the usual central necrosis with a hyperplasia of the
surviving pituitary tissue at 13 days. At 30-45 days after
transplantation, the majority of graft cells were small
chromophobes, and significant amounts of acidophilic granulation
were not seen in any cells, regardless of age of the graft.
Basophiles ranging in size from 9-15 micra in diameter were
recognized, but no AF positive basophiles were observed. Cells
of the intermediate lobe exhibited extensive mitotic activity
and hyperplasia when transplanted, and neural elements were
replaced by dense connective tissue.

MATERIALS AND METHODS

ANIMALS:

Mice from a hybrid group developed by Dr. W. U. Gardner and designated PC (C_3H X BC) were used in this study. All mice were raised in Dr. Gardner's laboratory and maintained by brother-to-sister mating. Only adult male and female mice were used, ranging in age from 108 to 234 days, and in weight from 19 grams to 33 grams, the majority weighing from 22 to 28 grams.

DIET AND HOUSING:

Mice were housed in steel cages on sawdust, five to six animals per cage. Constant temperature and humidity conditions were maintained. Mice were fed a diet of Purina Laboratory chow and water ad libitum. Following hypophysectomy mice were, in addition, offered 1% saline and 2% glucose solution.

HORMONES:

Estradiol Benzoate: Estradiol benzoate was dissolved in sesame oil, so that 25 ug. would be contained in 0.05 ml. of sesame oil. After diluting the hormone solution, the mixture was allowed to sit for 24 hours to allow thorough diffusion of the hormone in the oil. Mice receiving estrogen were injected twice weekly with 25 ug. portions of estradiol benzoate into the subcutaneous tissue of the back. (See Footnote 1)

OPERATIVE PROCEDURES:

Hypophysectomy: (Gardner modification of the Thomas Method (59))

The mouse received subcutaneously 0.1 gm/Kg. of body

(1: Estradiol Benzoate, No. 14855. Organon, Inc., Orange, N.J.)

with a forceps. The testicular artery, epidydimus, etc., were clamped proximal to the testis, and the testis was freed by cauterizing along the border of the clamp. The remaining tissue was replaced into the peritoneal cavity, and the wound was closed with silk sutures.

Female mice: Following induction of ether anesthesia the back was shaved and a longitudinal medial incision was made into the retroperitoneal space. The ovary, oviduct, and upper part of the uterine cornu were exteriorized into the wound with a forceps. The ovary and oviduct were freed from the uterus by cauterizing along the border of a clamp placed proximal to the ovary and oviduct. The remaining tissue was replaced, and the wound closed with silk sutures.

METHOD OF PITUITARY GLAND TRANSPLANTATION:

Host male and female adult mice that were to receive one, two, or rarely three, whole pituitary glands subcutaneously were divided into six groups:

Group 1: Normal male and female adult mice.

Group 2: Castrate male and female adult mice.

Group 3: Hypophysectomized male and female adult mice.

Group 4: Hypophysectomized and castrated male and female adult mice.

Group 5: Male and female adult mice receiving twice weekly injections of estrogen.

Group 6: Normal male and female adult mice that received no pituitary transplant and that served as control animals.

Castrations of all mice were performed on the day prior to transplantation. Hypophysectomy was done two or three days prior to transplantation. Estrogen injections were begun on the day of transplantation.

The pituitary glands used for transplantation were obtained from donor mice of the same hybrid group as the host mice. In all cases female donor pituitaries were placed in female host mice, and male donor pituitaries were placed in male host mice. One, two, or rarely three whole pituitary glands, both anterior and posterior lobes, were transplanted subcutaneously along the lateral body walls of host animals. When one pituitary gland was transplanted, it was placed on the right side; when two were transplanted, one was placed on the right side and one on the left.

The donor mice were killed with gas, and the pituitary glands were removed and transplanted usually within two minutes or less after death of the donor. After removal from the donor, the pituitary glands were placed on a sterile saline-dampened filter paper in a Petri dish and then taken up in a 13- or 16-guage hypodermic needle fitted with a plunger. The glands were then implanted in the subcutaneous space of the lateral body wall. An attempt was made to keep the pituitary glands as intact as possible during removal and implantation.

VAGINAL SMEARS:

Smears of the exfoliated vaginal cells of all of the female control and host mice were made for periods of from 3 to 8 days before sacrifice of the animals. These smears

were stained in hematoxylin and eosin, and served to indicate
the functional activity of the ovaries and indirectly of the
pituitary grafts.

METHOD OF AUTOPSY:

At autopsy, the mice were anesthetized deeply with ether
and the pituitary gland was exposed by removing the calvarium
and reflecting the brain. A wedge of bone from the sella was
removed with attached pituitary and dura, and this was immediately
placed in fixative. After fixing for 15 to 30 minutes, the
pituitary was dissected from the bone and dura with minimal
trauma to the pituitary gland. This method of killing the mice
was adopted to avoid exciting the animal and thereby possibly
depleting the pituitary of hormones, particularly ACTH.

In hypophysectomized mice, the sella turcica was inspected
for any evidence of pituitary tissue.

Next the skin was removed by making a dorsal incision
from the vertex of the skull to the root of the tail. The
skin, containing the subcutaneous tela and mammary glands,
was pulled free from the carcass and in the ventral areas
around the limbs blunt dissection was used to bring away the
fatty tissue and mammary glands with the skin. The pituitary
grafts were immediately dissected free from the subcutaneous
tissue and placed in fixative. The skin containing the
subcutaneous tela and mammary glands was fixed in Bouin's
fluid, and after 24 hours, the mammary glands were dissected
free, stained with hemalum, and mounted using Damar in xylol.

In female mice, the ovaries, uterus, adrenals, vagina,

submandibular glands, and sometimes the kidneys were dissected free of adjacent tissue and weighed. In male mice, the adrenals, submandibular glands, testes, seminal vesicles and prostate, and sometimes the kidneys were dissected and weighed. The interpubic ligament was measured in all animals with a Vernier caliper.

METHODS OF FIXATION, SECTIONING, AND STAINING OF PITUITARY GLANDS AND GRAFTS:

Three male and three female mice in each of the six groups of host animals (see page 21) were autopsied at varying intervals of time after a pituitary graft was transplanted subcutaneously: at 4 days, 7 days, 14 days, 1 month, and 2 months after transplantation. A few animals receiving transplants were autopsied at 12 hours, 1 day, and 2 days, and the grafts recovered from the subcutaneous space.

The pituitary gland and subcutaneous pituitary grafts of one male and one female mouse in each of the six groups were placed in sublimate formol fixative for four hours (45). This fixative consists of 9 parts saturated aqueous solution of mercuric chloride and 1 part formaldehyde. The glands and grafts were then washed, dehydrated, and embedded in paraffin in the usual manner. All six anterior pituitary hormones are precipitated by this method (8).

The pituitary gland and grafts of one male and one female mouse in each of the six groups were immersed in 0.5% trichloracetic acid (TCA) for 24 hours and then were fixed in sublimate-formol for four hours, dehydrated, and embedded. According

to Barrnett, Roth, and Salzer (8), rat pituitary glands immersed in 0.5% TCA retain only luteotrophic hormone in the acidophiles, the remainder of the anterior pituitary hormones being dissolved and extracted. This is thus a specific histochemical method for the demonstration of the sites of luteotrophic hormone in the rat pituitary.

The pituitary gland and grafts of one male and one female mouse in each of the six groups were immersed in 2.5% TCA for 24 hours and then were fixed in sublimate-formol for four hours, dehydrated, and embedded. Barrnett, Ladman, McAllaster and Siperstein (5) showed that this concentration of TCA extracted FSH and TSH completely from the basophiles of the rat pituitary, but did not remove luteinizing hormone. Thus, this method provides a histochemical method for the identification of LH.

Strips of adjacent sections of embedded pituitary were cut in the frontal plane at several different levels throughout the gland. Sections were cut at 4 micra in thickness. Representative sections at the different levels were then placed on glass slides. The pituitary grafts were cut at several different levels throughout the transplant, and representative sections at different levels were placed on slides.

One set of sections from each pituitary gland and graft was stained with a routine hematoxylin and eosin stain. The other set of sections from each pituitary gland and graft was stained in the author's modification of the Periodic Acid

Schiff, Luxol Fast Blue, Harris' Hematoxylin stain proposed
by Shanklin et al. (54). This method was found to give the
most satisfactory staining of the acidophiles in both the
pituitary glands and the transplants, the Luxol Fast Blue
staining acidophiles intense blue and remaining stable through-
out the staining procedure.

TERMINOLOGY:

Throughout this paper, the term "basophile" will refer
to a cell which is PAS positive because it contains glyco-
protein. Purves and Griesbach (47) divided the basophiles,
which they considered to have gonadotrophic function, into
two types on the basis of their regional localization in the
anterior lobe of the pituitary. One type occurred in the
"sex zone," an area found in the anteromedial portion of the
anterior lobe adjacent to the intermediate lobe. These baso-
philes were oval or rounded cells which were PAS positive, and
were also called the "peripheral" cells or "gonadotrophs."
The second type of PAS positive cell was found in the "central
zone" of the anterior lobe, the mid-region of the lateral parts
of the anterior lobe. These cells are polyhedral in shape and
were referred to as "central cells" or "thyrotrophs."

The term "acidophile" refers to a cell that is Luxol
Fast Blue positive, and which gives a strong histochemical
reaction for protein-bound SH and S-S groups (31).

The term "chromophobe" refers to a cell that is not
stained by either PAS or Luxol Fast Blue.

METHOD OF EVALUATION OF DATA:

Evaluation of pituitary transplants: At autopsy, the pituitary grafts were observed grossly, noting the presence or absence of the graft, state of intactness of the graft, blood supply of the graft, and the effect of the graft on the surrounding mammary tissue. Enlargement or tumors of the graft were searched for. Microscopically, the pituitary grafts were examined carefully, and the following items were noted: (1) The general cell population of the grafts was quantitated, noting presence of basophiles, acidophiles, and chromophobes and the relative staining intensity of these cell types as an indication of amount of hormone content. This was done for grafts that had been in place subcutaneously for from 12 hours to 2 months; (2) The inflammatory response, amount of necrosis and vascular response within the transplanted gland at varying intervals of time were quantitated; (3) Presence of mitotic figures in anterior lobe cells was noted; (4) The presence, size, and cell types and staining intensity of intermediate lobe tissue were recorded; (5) Other general cellular charac- teristics of the transplant were noted; (6) The sizes of representative basophiles and acidophiles were measured in the pituitary transplants at the intervals from 4 days to 2 months. This was accomplished by measuring the widest diameter of these cells with an ocular micrometer. The measurements of the cells of transplanted glands were compared with those of acidophiles and basophiles of the normal pituitary gland; (7) The microscopic characteristics of the grafts were

compared with respect to the 5 groups of animals which bore
transplants (see page 21). Thus grafts in normal animals
were compared to grafts that had been placed in castrated
mice, hypophysectomized mice, and estrogen-injected mice;
(8) The microscopic characteristics of the pituitary grafts
were compared with respect to the three different methods of
fixation used in this experiment (see page 24). Thus grafts
that were fixed in sublimate-formol were compared with grafts
extracted in 0.5% TCA and in 2.5% TCA prior to fixation with
sublimate-formol.

Evaluation of pituitary glands of host animals: The
pituitary glands of control mice and mice bearing pituitary
transplants were examined microscopically, and the following
items were recorded: (1) The percent of basophilic, acidophilic,
and chromophobic cells were determined by cell count. Counts
were done by inserting a mold counting lens in one eyepiece of
a binocular microscope. This lens has three parallel lines
running vertically and three parallel lines running horizon-
tally, and the intersections of these lines form nine points.
Each of these points rested on a different pituitary cell. One
hundred pituitary cells were counted in each pituitary gland,
and the differential count was recorded on a counter. The
cells were counted under oil immersion to be certain of the
identity of the pituitary cells. Thus 11 different fields were
counted across the inferior border of each frontal section of
pituitary giving a total of 100 cells counted for each pituitary
gland; (2) The relative intensity of the basophiles and

acidophiles of the pituitary glands were noted as an indication
of amount of hormone present; (3) The microscopic characteristics
of the pituitary glands were compared with respect to the 6
groups of animals which bore pituitary transplants (see page 21).
Thus pituitary glands in normal mice without transplants were
compared with glands in mice bearing transplants, and with
glands in castrate and estrogen-injected mice bearing trans-
plants; (4) The microscopic characteristics of the pituitary
glands were compared with respect to the three different
methods of fixation used in this experiment (see page 24).
In particular, the percentage and intensity of acidophiles of
normal pituitaries fixed in sublimate-formol were compared
with the acidophiles of pituitaries which were stained
expressly for LTH, ie., were extracted in 0.5% TCA.

Evaluation of the effects of pituitary transplants on
genital organs and other endocrine glands: The endocrine
glands and genital organs of host mice were weighed at
autopsy, and these weights were averaged for each group of
mice and were plotted against the time in days for which the
transplants were present. This provided information on the
"trophic" effects of the pituitary graft, and provided a means
of evaluating the function of the graft in castrate and
hypophysectomized mice. Microscopic sections of representative
ovaries were prepared to evaluate the state of follicular
development and corpora lutea formation.

Evaluation of the effects of pituitary transplants on
mammary glands: The second and third pairs of mammary glands

from host female mice and some male mice were mounted in
Damar on glass slides. The development of the mammary glands
was evaluated by microscopically evaluating the proliferation
of the alveoli. The scale used for rating assigns the gland
a value from 0 to 4; 0 indicates extreme atrophy and 4
indicates extreme alveolar proliferation with full lactation.
If local proliferation around the site of implant of the graft
was in excess of the development of the mammary glands at a
distance from the graft, this was noted. Photographs of the
mammary glands were obtained by placing the slide on the
Omega Enlarger and making prints directly--thus a negative
image of the mammary gland was obtained.

RESULTS

PERSISTENCE OF PITUITARY GRAFTS:

Most of the pituitary grafts to the subcutaneous tissues
of male and female mice were found at autopsy (see Table 1).
A total of 129 pituitary glands were transplanted subcutaneously
into 87 male and female mice, and 109 of these grafts were
located at autopsy, giving an 84% recovery rate. Most host
animals received one pituitary transplant in the right lateral
body wall, some received one in the right and one in the left
body wall, and rarely, three pituitary glands were transplanted
into one animal, two on the right and one on the left. Since
pituitary glands of male donors were implanted in male hosts
and of female donors in female hosts, no sex differences
existed in histocompatability. All mice were of the PC hybrid
group, and the members of this group showed a high degree of
histocompatability. All mice were from 108 to 234 days old,
that is, young adult mice, so no differences in the incidence
of successful transplants as related to the age of the host
or donor mice were observed.

Most of the recovered pituitary transplants were intact,
that is, showed a shape and organization of the tissues similar
to the intact gland. Some had become fragmented into two or
three pieces during the transplantation procedure, but the
fragments were usually in close proximity to each other. The
grafts usually adhered to the subcutaneous tissue at the
lateral body wall in the region of the second and third mammary

TABLE 1

NUMBER OF PITUITARY GRAFTS RECOVERED FROM INTACT HOSTS

No. Days Grafts In Place	Number Animals	Total No. Grafts Implanted	Total No. Grafts Recovered
4 days	3 male	3	3
	3 female	6	4
7 days	3 male	6	6
	3 female	6	6
14 days	3 male	6	5
	3 female	6	5
30 days	3 male	6	5
	3 female	6	6
60 days	3 male	6	3
	3 female	3	2
		54	45

83% Recovery of Grafts

glands, and were often found within the substance of the
mammary gland itself. Grafts were found in castrate,
hypophysectomized, and estrogen-injected mice bearing trans-
plants in as high a percentage as in normal mice bearing
transplants. Grafts usually had a good blood supply and
appeared as small fleshy, pink masses within a capsule of
connective tissue. This was true in grafts removed at 4 days
and in grafts remaining in place for 2 months.

Enlargements or tumors were not observed grossly in the
transplants at autopsy. The grafts usually ranged in size
from approximately half the normal pituitary size to the
size of the intact pituitary gland. Often the general topography
of the pituitary gland was retained grossly in the graft, the
pink lateral lobes of the anterior lobe surrounding the pale
area of pars intermedia and degenerated neural lobe. Castration,
hypophysectomy, and estrogen injection for periods up to 2
months had no effect on the size of the pituitary graft.

EVALUATION OF THE INFLUENCE OF PITUITARY GRAFTS ON HOSTS:

The functional activity of the ovaries and indirectly
of the transplanted pituitary glands was evaluated by ob-
taining stained preparations of exfoliated vaginal cells from
control mice and from mice bearing one or two pituitary
grafts. In the normal mouse estrus occurs every $4\frac{1}{2}$ days.
Vaginal smears were obtained from 3 to 7 days preceding
autopsy. Mice bearing one or two pituitary grafts usually
displayed pseudopregnancy-like cycles. Mice without pituitary
grafts showed cornified cells in the vaginal smears 45% of

the total number of days that they were smeared (see Table 2).
The number of days during which a mouse showed cornified cells
included the period of estrus as well as the days of late
proestrus and early postestrus. Mice that had a pituitary
transplant in place for 4 days showed cornified cells for
22% of the days during which smears were obtained. The percent
of estrous type smears decreased to 15% at 14 days and 11% at
30 days after transplantation of the pituitary gland. Hypoph-
ysectomized, castrate, and hypophysectomized-castrate mice with
pituitary grafts showed essentially no cornified vaginal cells.
Estrogen-treated mice bearing pituitary transplants showed
56% days of cornified smears after 7 days of transplantation
and 100% days of cornification after 30 days of transplantation.
The pituitary transplant in hypophysectomized mice did not
produce gonadotrophic hormones sufficient to maintain the
normal reproductive cycle.

The ovaries were inspected and weighed at autopsy. The
ovaries of mice bearing a pituitary transplant were slightly
larger than those of intact controls and showed large corpora
lutea. The ovaries of intact mice bearing one or two pituitary
transplants were slightly heavier at 7 days and 2 months than
the average weight of control ovaries, indicating some increased
growth of corpora lutea, but this difference was not noted at
14 days and 1 month (see Chart 1). Ovaries of hypophysectomized
mice quickly decreased in weight; after bearing a pituitary
graft for one month, hypophysectomized mice had ovaries that
weighed less than one-fourth that of intact ovaries from control

TABLE 2

PER CENT DAYS IN WHICH VAGINAL SMEARS SHOWED CORNIFIED CELLS
FOR MICE WITH PITUITARY GRAFTS IN THE VARIOUS CATEGORIES

No.Days Grafts In Place	No. Mice	Days Smeared	Control Mice	Intact With Graft	Cast. With Graft	Hypoph. With Graft	Estrogen With Graft
0 days (control)	3	7	45%				
4 days	3	3		22%			
7 days	3	3		0%			56%
14 days	3	4		15%	0%	0%	
30 days	3	6		11%	0%	0%	100%
60 days	2	2		25%			

INTACT MICE WITH TRANSPLANT

ESTROGEN-TREATED

HYPOPH.

30

25

20

15

10

5

Wt. in Mgms.

0
(Control)

7

14

21

28

35

42

49

56

Days After Transplantation
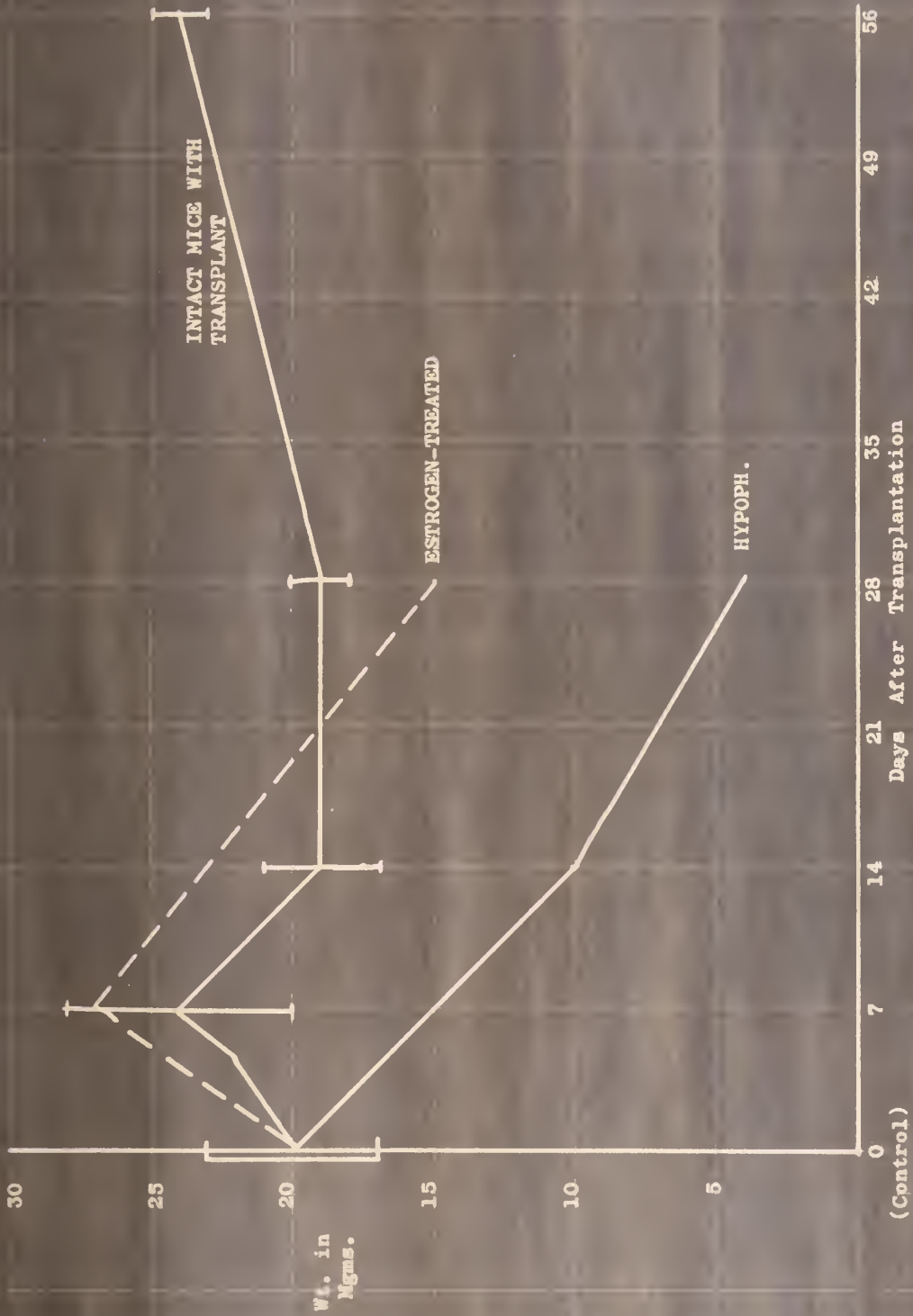

CHART 1   OVARIAN WEIGHTS OF INTACT, HYPOPHYSECTOMIZED, AND ESTROGEN-TREATED MICE WITH PITUITARY GRAFTS COMPARED TO CONTROL OVARIES AT VARYING INTERVALS AFTER TRANSPLANTATION
(Vertical Heavy Lines Indicate Range of Variation in Weights)

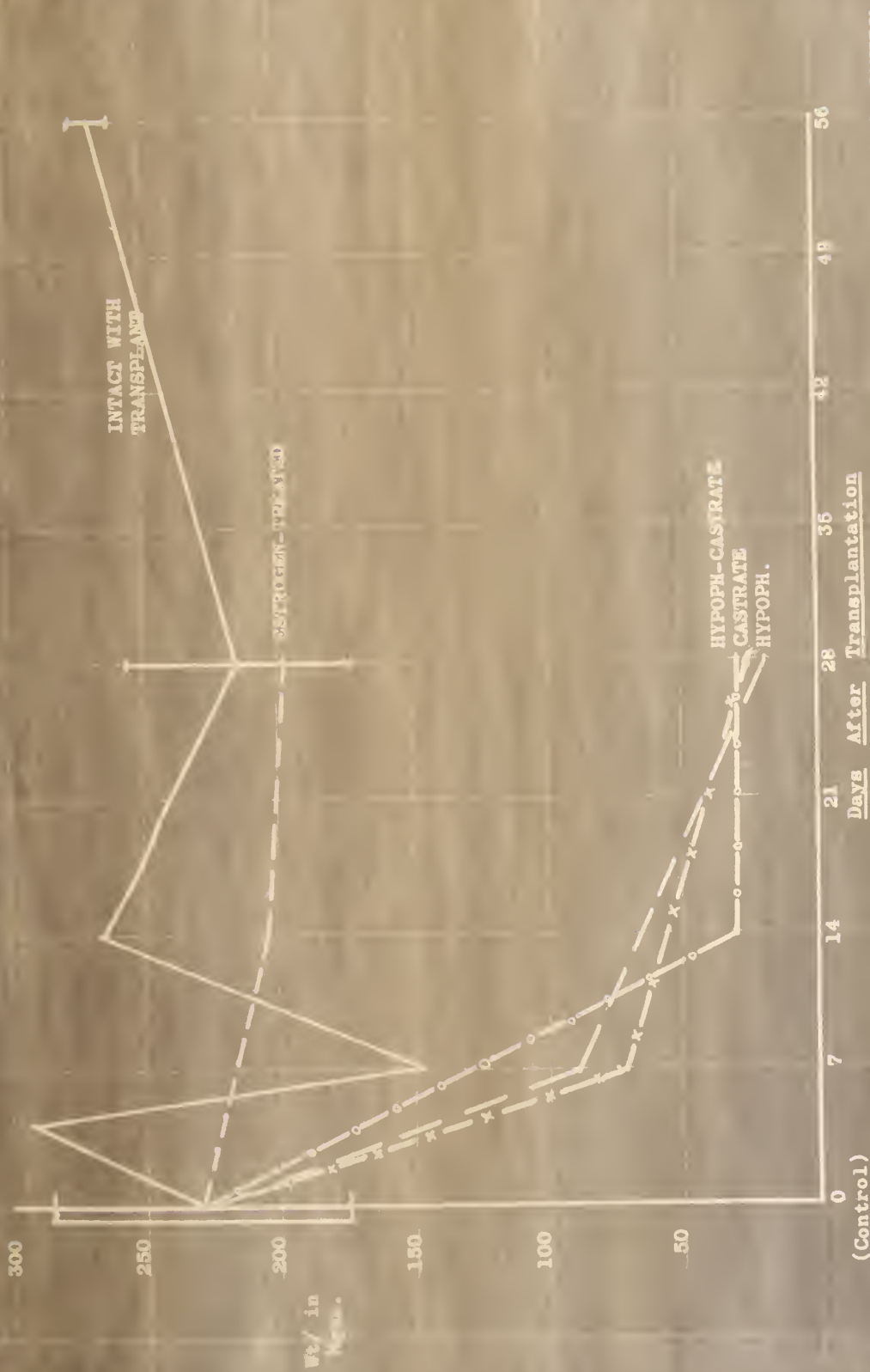

animals. The pituitary transplant in hypophysectomized mice did not maintain gonadotrophic function. Ovarian weights in mice bearing transplants and injected with estrogen for one month did not differ significantly from intact controls.

Microscopic examination of representative ovaries in normal control and in transplant-bearing mice was undertaken to evaluate the evidences of LTH secretion by the pituitary graft (see Figs. 1, 2). The ovaries of mice with pituitary grafts had larger corpora lutea and had more active corpora lutea than those of normal mice. Ovaries of graft-bearing mice had very few small antral follicles when compared with normal ovaries. Mice with grafts had fewer generations of corpora lutea and more active and large corpora luteal cells than mice without grafts. All of the ovarian reactions point to increased amounts of LTH stimulation in mice bearing pituitary transplants.

The uterus and cervix of each control and graft-bearing female mouse was weighed at autopsy (see Chart 2). The weights of uteri of mice with pituitary transplants did not differ significantly from the weights of control uteri. The uteri of castrate and hypophysectomized mice became atrophic very quickly and by 14 days they weighed one-third that of control uteri. Thus the pituitary graft in hypophysectomized mice failed to maintain uterine weight, even when ovaries were left in place. The uteri of estrogen-injected mice with transplants had weights several times that of animals that did not receive estrogen.

ESTROGEN-TREATED

INTACT WITH TRANSPLANT

CASTRATE

HYPOPH-CASTRATE

HYPOPH.

300

250

200

150

100

50

Wt. in
Mgms.

0
(Control)

7

14

21

28

35

42

49

56

Days After Transplantation
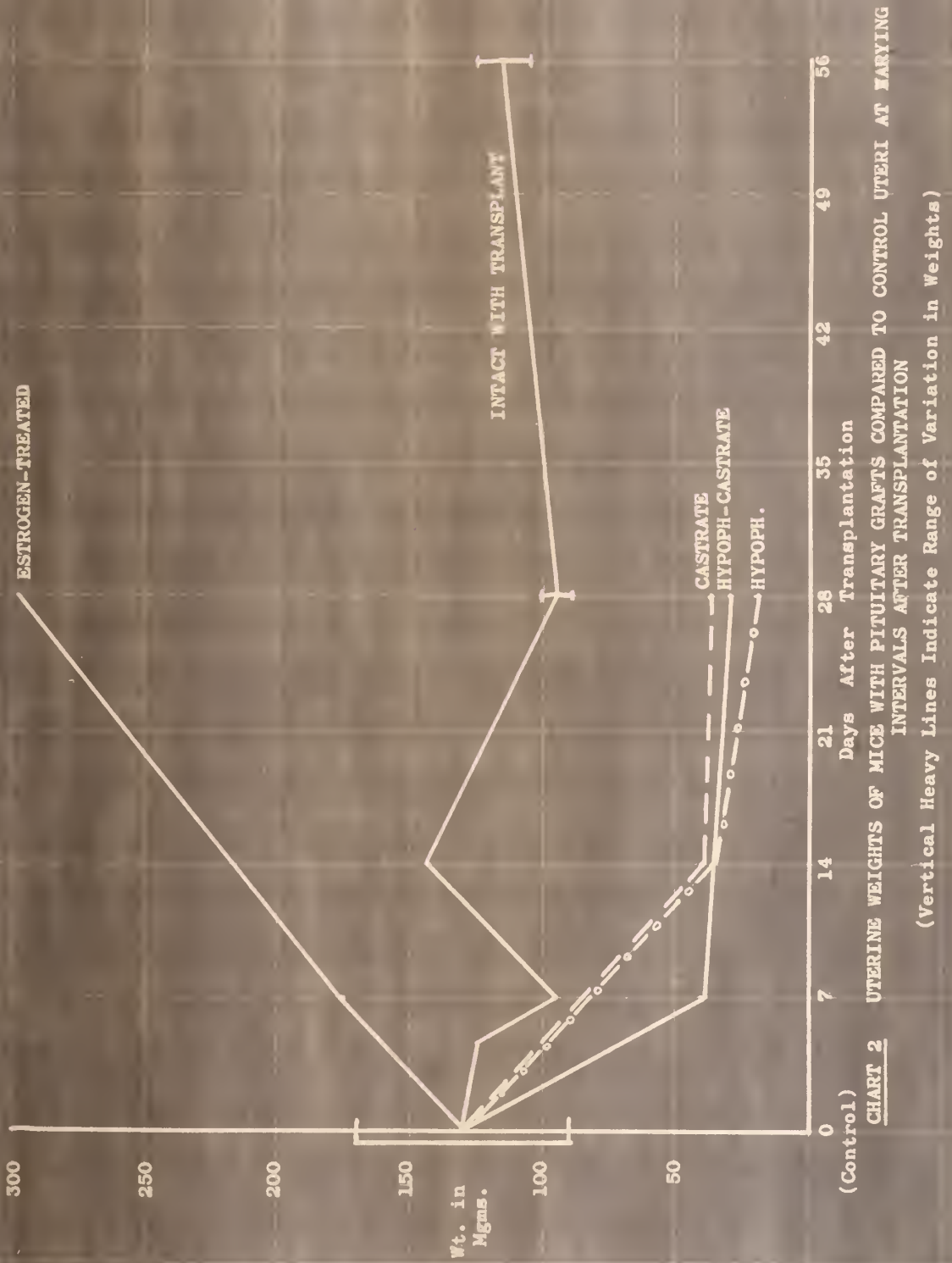

CHART 2   UTERINE WEIGHTS OF MICE WITH PITUITARY GRAFTS COMPARED TO CONTROL UTERI AT VARYING
INTERVALS AFTER TRANSPLANTATION

(Vertical Heavy Lines Indicate Range of Variation in Weights)

The testes of untreated control mice, mice with pituitary transplants, and of hypophysectomized and estrogen-treated mice bearing pituitary transplants were weighed. The testes of mice bearing transplants weighed the same as those of the untreated mice (see Chart 3). Estrogen injection had no significant effect on the testicular weight of mice with transplants in place up to one month. The testes of hypophysectomized mice with transplants decreased markedly in weight; at one month the testes were less than one-fourth as heavy as those of control mice. Thus the pituitary graft did not maintain gonadotrophic function in hypophysectomized mice.

Seminal vesicles and prostate gland were weighed in all male mice at autopsy (see Chart 4). The range of weights was great because of the variable amount of secretion retained in the seminal vesicles. The intact mice with transplants and the estrogen-injected mice with transplants had seminal vesicle and prostate weights similar to those of control mice. The seminal vesicles of castrate and hypophysectomized mice were much smaller than those of normal animals, again indicating that the pituitary transplant was insufficient to maintain them.

The submaxillary glands were weighed from control mice, from male and female mice with transplants, and from castrate and hypophysectomized mice with transplants (see Charts 5,6). Weights of glands from control and transplant-bearing mice were similar, but hypophysectomized male and female mice with transplants had smaller submaxillary glands.

The possibility of somatotrophic function of the transplanted pituitary gland was evaluated in the hypophysectomized

INTACT WITH TRANSPLANT

ESTROGEN-TREATED

HYPOPHYSECTOMIZED

Wt. in
Hgms.

250

200

150

100

50

0
(Control)

7   14   21   28   35   42   49   56

Days After Transplantation

CHART 3   TESTICULAR WEIGHTS OF INTACT, HYPOPHYSECTOMIZED, AND ESTROGEN-TREATED MICE WITH PITUITARY
GRAFTS COMPARED TO CONTROL TESTES AT VARYING INTERVALS AFTER TRANSPLANTATION
(Vertical Heavy Lines Indicate Range of Variation in Weight)
CHART 4   SEMINAL VESICLE AND PROSTATE WEIGHTS OF MICE WITH PITUITARY GRAFTS COMPARED TO CONTROL.
SEMINAL VESICLE AND PROSTATES AT VARYING INTERVALS AFTER TRANSPLANTATION
(Vertical Heavy Lines Indicate Range of Variation in Weight)

(Control)

INTACT WITH TRANSPLANT

ESTROGEN-TREATED

CASTRATE

HYPOP.-CASTRATE

HYPOPH.

Days After Transplantation

0   7   14   21   28   35   42   49   56

CHART 5   SUBMAXILLARY GLAND WEIGHTS OF MALE MICE WITH PITUITARY GRAFTS COMPARED TO CONTROL
MALE SUBMAXILLARY GLANDS AT VARYING INTERVALS AFTER TRANSPLANTATION

(Vertical Heavy Lines Indicate Range of Variation in Weight)

43.

CHART 6   SUBMAXILLARY GLAND WEIGHTS OF FEMALE MICE WITH PITUITARY GRAFTS COMPARED TO CONTROL
FEMALE SUBMAXILLARY GLANDS AT VARYING INTERVALS AFTER TRANSPLANTATION

(Vertical Heavy Lines Indicate Range of Variation in Weight)

male and female mice with pituitary transplants. Male and
female mice were weighed and hypophysectomized on one day,
received a pituitary transplant on the following day, and
were weighed daily until the time of autopsy. Hypophysectomy
resulted in the loss of one to two grams of body weight one
day after the operation. Transplantation of one or two
pituitary glands subcutaneously one day after hypophysectomy
resulted in an average increase of one to three grams of
body weight in the few days after transplantation, possibly
as a result of the release of hormones from the grafted gland.
At autopsy, however, all male and female hypophysectomized
mice with transplants had lost weight (see Table 3). Weights
of male mice that had been hypophysectomized or hypophysectomized
and castrated decreased 15 percent by 30 days after hypophy-
sectomy and after the pituitary had been in place for 30 days.
Females showed a 5 to 9% loss of body weight under similar
conditions.

The kidneys of hypophysectomized male and female mice
were weighed at autopsy. The kidneys decreased in size markedly
after hypophysectomy (see Chart 7), in spite of the presence
of the pituitary grafts. This indicates that the pituitary
graft did not maintain the kidneys as the intact pituitary
gland does.

EVALUATION OF THE EFFECTS OF PITUITARY TRANSPLANTS ON THE
MAMMARY GLANDS:

Subcutaneous pituitary grafts in intact female mice
quickly and profoundly stimulated the adjacent and peripheral

TABLE 3

PERCENT WEIGHT LOSS OF HYPOPHYSECTOMIZED MICE WITH GRAFTS AT
AUTOPSY COMPARED TO PRE-HYPOPHYSECTOMIZED WEIGHT

CATEGORIES OF HYPOPH. MICE WITH PIT. GRAFTS	% Weight Loss After Graft In Place For		
	7 days	14 days	30 days
Male Hypoph. with graft	6.9%		14.8%
Male Hypoph-Cast. w. gr.		3.6%	15.4%
Female Hypoph. w. graft		9.1%	9.1%
Female Hypoph-Cast. w. gr.	6.5%		4.5%

46.
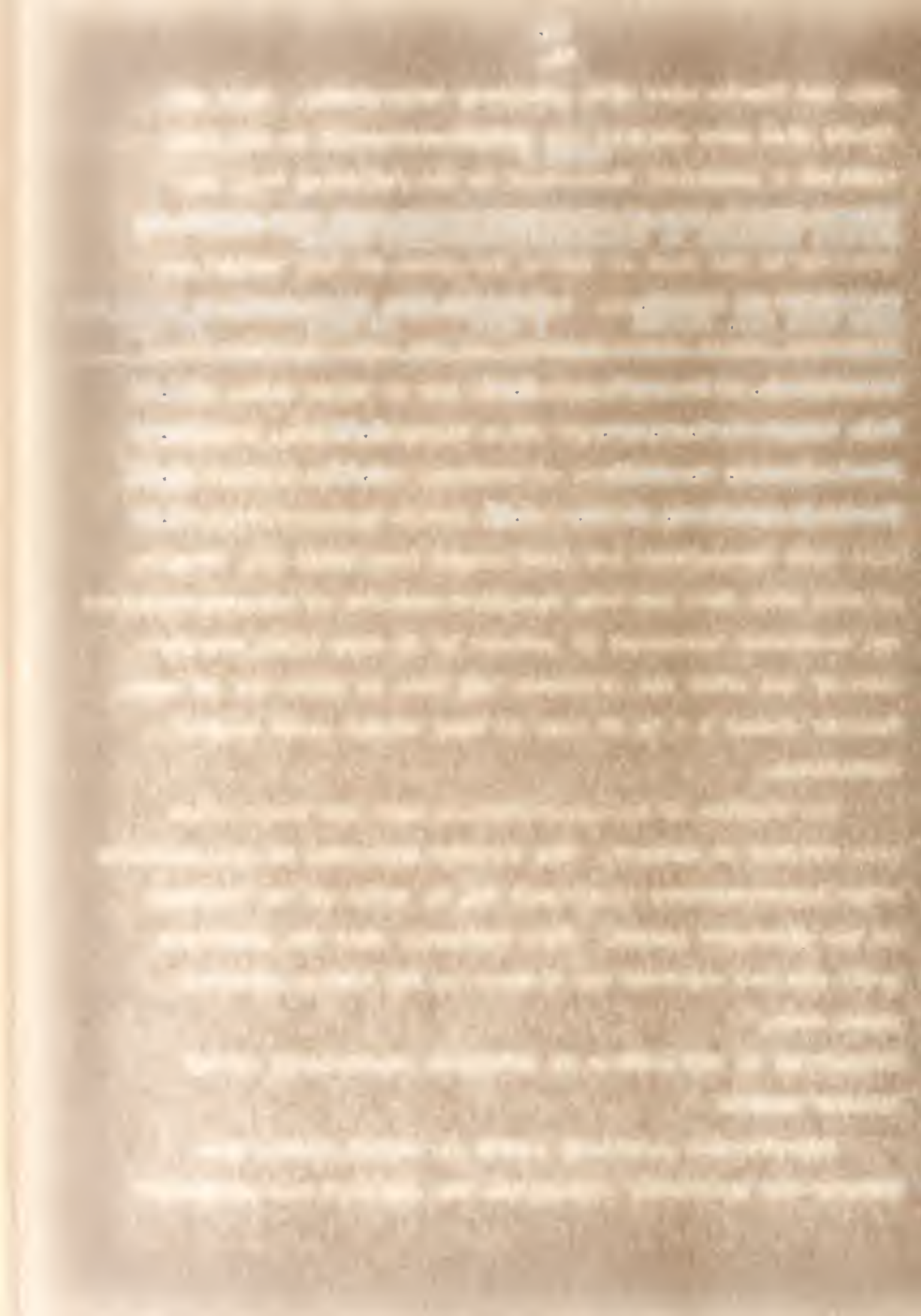

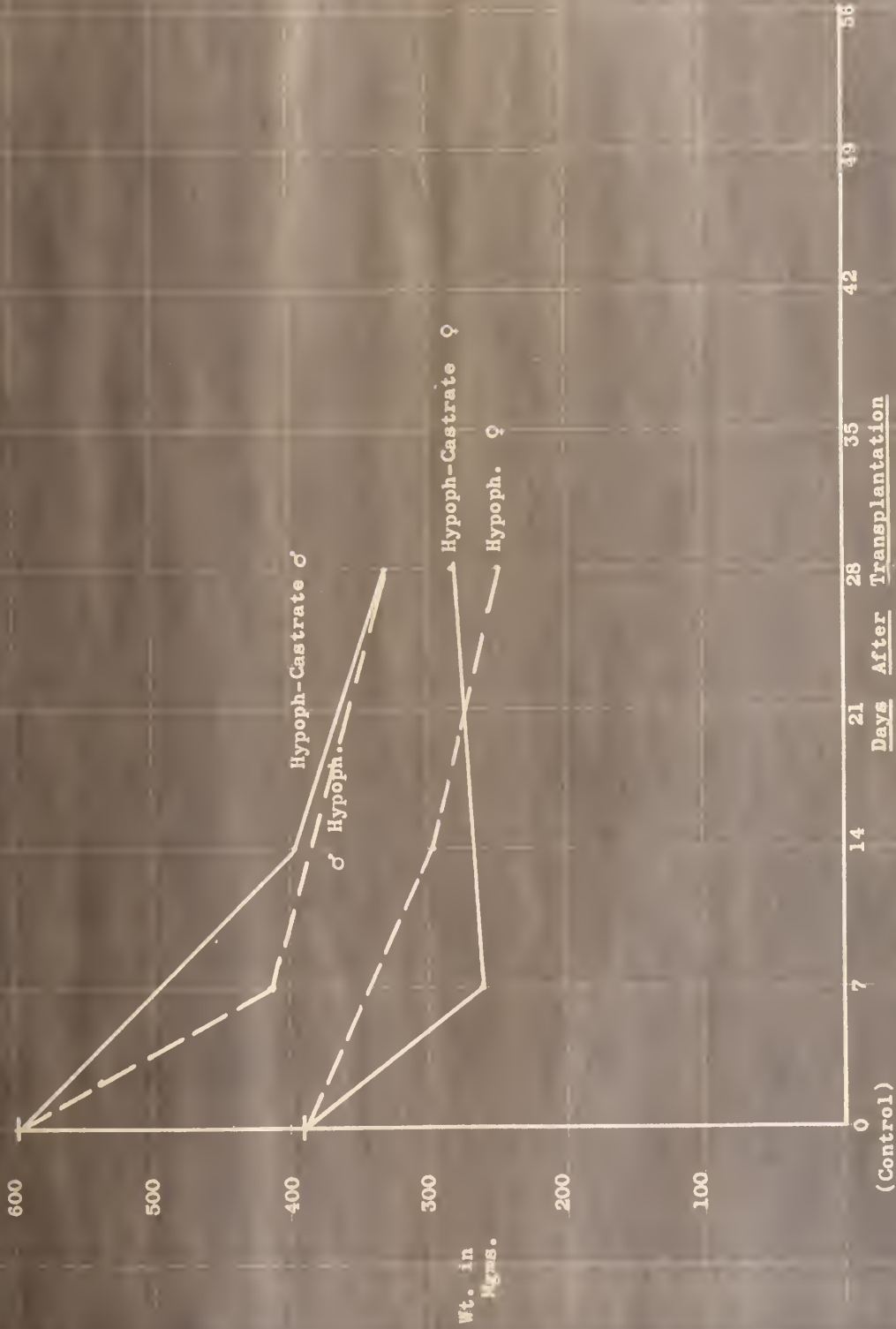

CHART 7   KIDNEY WEIGHTS OF MALE AND FEMALE HYPOPHYSECTOMIZED AND HYPOPHYSECTOMIZED-CASTRATED
MICE WITH PITUITARY GRAFTS COMPARED TO CONTROL KIDNEY WEIGHTS AFTER TRANSPLANTATION

mammary glands. In male mice, pituitary grafts had no gross
or microscopic effect on the development of the mammary glands,
even after the graft had been in place for 2 months. In
female mice, the pituitary graft produced local alveolar and
ductal stimulation in the immediate area of the graft, as well
as stimulation of the mammary glands at a distance or on the
opposite side from the pituitary transplant (see Table 4).
Mammary glands from adult, non-pregnant, non-lactating female
mice without transplants showed minimal alveolar and ductal
development, rating 1 on a scale from 0 to 4 (see page 29)
(see Fig. 3).

Four Days After Transplant: Mammary glands of intact
female mice with one pituitary graft placed subcutaneously
on the right side showed a marked alveolar stimulation (see
Fig. 4). Mammary glands 2 and 3 on the right side were rated
2, while those on the left side where there was no graft
rated 1⁄. No milk or milk-like substance was noted in the
ducts.

Seven Days After Transplant: Intact female mice with
one graft on the right side and one on the left showed even
more marked stimulation. Glands in the immediate area of the
graft showed an intense local stimulation and in addition the
more peripheral mammary glands were also stimulated (see Fig.5).
The localization of the mammotrophic effectis exemplified
by the detailed observation on this mouse. The pituitary
graft was recovered from the substance of the right third
mammary gland. Immediately around the graft the gland shows

TABLE 4

DEVELOPMENT OF MAMMARY GLANDS OF FEMALE MICE WITH PITUITARY GRAFTS

No. Days Grafts in Place	Mouse #	No. of Pituitary Grafts	Development of Glands*		Ducts Contain Milk
			Right	Left	
0 days (control)	#1	0	1	1	No
4 days	#6	1 right 0 left	2	1/	No
7 days	#21	1 R 1 L	2 (areas of 1/ & 3)	2	No
14 days	#76	1 R 1 L	3 (areas of 2/)	3	No
30 days	#46	1 R 1 L	3 (areas of 2/)	2/	Yes
60 days	#57	1 R 0 L	2/ (areas of 3)	2	Yes
Pregnant	#50	1 R 0 L	2/ (areas of 3)	--	Yes
3 Day Post-Partum	#49	1 R 0 L	4/	--	Yes

* 0 = extreme atrophy; 1 = only main and interlobar ducts;...;
4 = full lactation.

a stage of development rated at 3, particularly around the
main duct of the gland. At the periphery the stage of gland
development was rated at 1⁄; thus, an overall rating of 2
was assigned to the glands of the right side. The second
mammary gland was at some distance from the graft and showed a
uniform rating of 2.

Fourteen Days After Transplant: Intact female mice with
one pituitary graft on each side showed marked mammary stimu-
lation on both sides, rating 3 (see Fig. 6). There was still
no milk or milk-like substance observed in the ducts grossly.
There was still minor non-uniformity noted in the development
of the glands in direct approximation to the graft, but
mammary stimulation was so extensive that these local dif-
ferences were less marked.

One Month After Transplant: Intact female mice with one
pituitary graft on each side showed intense mammary stimulation
with milk or milk-like substance in all ducts of the mammary
glands (see Fig. 7). Female mice that had been castrated
and received a pituitary transplant one month previously
showed atrophy of the mammary glands, rated at 1-, and thus
essentially no local or peripheral effects of the pituitary
graft (see Fig. 8). Female mice that had been hypophysectomized
and received a pituitary transplant one month previously
showed extreme atrophy of the mammary glands, rated at 0, and
thus the graft had no mammotrophic effect on the animal (see
Fig. 9). Female mice that had a transplant for one month
and received estrogen for that period showed considerable

mammary development, rated at 2/ (see Fig. 10).

Two Months After Transplant: Intact female mice with
one pituitary graft on the right side and no pituitary graft
on the left showed extensive mammary development, rated at
2 to 3, and all ducts were filled with milk or milk-like
substance (see Fig. 11). Glands of the right side showed
more development than those of the left because the pituitary
graft was present on the right only. All glands, however,
had milk-filled ducts.

Pregnant mice bearing a pituitary transplant on the
right side only during pregnancy showed 2/ to 3 mammary
development in all glands with milk-filled ducts. Mice that
were autopsied 3 days post-partum and that bore a pituitary
transplant on the right during pregnancy showed profuse
mammary development and milk-production, rated at 4/.

MICROSCOPIC EVALUATION OF PITUITARY GLAND TRANSPLANTS:
General Characteristics of Transplanted Pituitary Glands:

Pituitary glands transplanted subcutaneously in mice
showed a massive central infarct the first day after trans-
plantation. Histologically normal pituitary cells were
confined to the outer margin of the graft (see Figs. 12, 13).
Twenty-four hours after transplantation a layer of 3-4 normal
appearing pituitary cells surrounded a large area of necrotic
and degenerating cells. The degenerating area contained
many polymorphonuclear leucocytes and mononuclear cells,
and cell borders were indistinct and nuclei were pyknotic.
No mitoses were seen at 24 hours. Many acidophilic and

basophilic cells were identified in the outer layer of cells. No vascular proliferation could be identified at this early time, but sinusoids appeared engorged with erythrocytes.

After four days of transplantation the pituitary grafts still showed the extensive central necrosis (see Fig. 14). In the necrotic area of the graft, cell boundaries were indistinct, nuclei were pyknotic, and many inflammatory cells were present. Several mast cells were noted in the grafts. A layer of normal-appearing cells remained at the periphery of the graft and several mitotic figures were identified among the pituitary cells. Fibroblastic proliferation was evident at the borders of the graft and fibroblasts extended into the cords of pituitary cells. A vascular response was evident; capillary growth extended from the edges to the more central areas of the graft. A few areas of pars intermedia cells were seen, but no remnant of the neural lobe could be identified.

After seven days of transplantation the grafts showed beginning fibrosis and resolution of the necrotic center (see Fig. 17). The inflammatory response was diminished and fibroblastic proliferation was invading the necrotic portions of the graft. Several mast cells were again identified. The intraglandular cleft between anterior lobe and pars intermedia was still evident in many grafts. A few mitotic figures were seen in pituitary cells. Capillaries had infiltrated most areas of the graft and they contained many erythrocytes. The pars intermedia appeared increased

in size in many of the grafts of this age. Pars intermedia
cells were arranged in clusters in many of the grafts and the
cells were large and distinct (see Figs. 20, 21). No neural
lobe tissue could be identified.

After fourteen days of transplantation the pituitary
grafts showed almost complete resolution of the necrotic areas
with no inflammatory response and considerable central scarring
with apparent contracture and decrease of the size of the
graft. (see Fig. 22). No mitoses were seen in the pituitary
cells. The intraglandular cleft was apparent in many sections.
The pars intermedia was large and the cells were arranged in
clusters or whorls. Vascularization was extensive and extended
throughout the graft.

By the end of one month the transplants showed central
scarring and essentially complete organization of the graft
(see Figs. 26, 28). The pars intermedia was large and cells
were arranged as previously described. At the end of two
months the graft appeared identical to that at one month.

CYTOLOGICAL AND HISTOCHEMICAL CHARACTERISTICS OF TRANSPLANTED
PITUITARY GLANDS:

After the pituitary transplant had been in place sub-
cutaneously in intact mice for 4 days, basophilic and acido-
philic cells were frequent and readily recognized (see Figs.
14, 15, 16). Periodic acid Schiff (PAS) positive cells were
numerous and stained intensely; they were not as numerous as
in the normal pituitary gland. The PAS staining was present
predominently in clumped granules within the cytoplasm of the

basophiles. No distinction between gonadotrophs and thyro-
trophs could be made. The identifiable basophiles and acido-
philes were present in only that part of the graft that was
not undergoing necrosis. Numerous acidophiles were present in
the graft and stained intensely with Luxol Fast Blue (LFB).
Nuclei of the acidophiles were distinct and were identical to
those of the normal pituitary gland. The basophiles and
acidophiles were as large as those in the normal pituitary
gland (see Chart 8). Chromophobes were abundant and were
similar to those of the normal pituitary. Pars intermedia
cells were relatively few in number and took very little PAS
stain.

Grafts that had been extracted in 2.5% TCA contained
well-stained LFB positive cells and weakly stained PAS positive
cells (see Page 25). This technique did not reveal any
valuable findings so it will not be commented on in further
descriptions.

Grafts that had been extracted in 0.5% TCA contained
many LFB-positive cells and no PAS-positive cells (see Page 24).
This finding was in general true for all grafts that were
extracted in 0.5% TCA; when the sublimate-formol fixed graft
showed acidophiles, the TCA-extracted graft also showed acido-
philes in equal numbers and staining intensity. Also, as
will be shown later, 0.5% TCA does not appear to differentiate
reliably between acidophiles containing LTH and those containing
other acidophilic hormones. This concentration of TCA does,
however, extract all PAS-positive material from the pituitary

CHART 8   AVERAGE DIAMETERS OF BASOPHILES AND ACIDOPHILES IN PITUITARY GLANDS TRANSPLANTED
SUBCUTANEOUSLY INTO INTACT MICE AT VARYING INTERVALS AFTER TRANSPLANTATION

glands and pituitary transplants. Therefore, this technique will not be described for each category and time of transplantation.

In intact male and female mice with a pituitary graft in place for 7 days the transplant again showed numerous acidophiles and basophiles (see Figs. 17, 18, 19). Basophiles showed a moderately intense reaction with PAS, but they had decreased in size (see Chart 12). The average basophiles in the normal pituitary measured 10.8 micra in the widest diameter, but in the 7-day grafts they measured approximately 8 micra in diameter. Acidophiles were also numerous and stained intensely with LFB. The acidophiles were also smaller than those of normal pituitary glands (see Chart 12), measuring 7.5 micra in the normal pituitary and 6.8 micra in the grafts. Chromophobes were abundant and were identical to those of the normal pituitary gland. No distinction between gonadotrophs and thyrotrophs could be made in the PAS-positive cells on the basis of cellular morphology. The transplanted gland generally lost its differentiation into sex zone, central zone, etc., that is present in the normal pituitary.

The pars intermedia was larger in the 7-day grafts (see Figs. 20, 21). The cells of the pars intermedia were large and were arranged in whorls and clusters in different portions of the graft. Many of the cells stained lightly with PAS as do cells of the pars intermedia in the intact gland. The negative image of the Golgi apparatus was evident in some cells of the pars intermedia.

Pituitary grafts from male hosts that had been castrated and transplanted 7 days previously showed numerous and intensely stained PAS-positive and LFB-positive cells. No castration cells could be identified in these grafts.

Pituitary grafts from male hosts that were hypophysectomized and grafted for 7 days contained intensely stained PAS cells. Although most of the acidophiles stained lightly with LFB, a few darkly staining acidophiles were seen.

Pituitary grafts from estrogen-treated female mice bearing transplants for 7 days had lightly stained PAS basophiles that were fewer in number than basophiles in untreated hosts. Numerous acidophiles present in the graft stained lightly with LFB.

Pituitary transplants that had been in place for 14 days in intact male and female mice showed moderate numbers of basophiles and numerous acidophiles (see Figs. 22, 23). The PAS-positive cells were small, averaging 7.6 micra in the widest diameter whereas basophiles in intact glands averaged 10.8 micra. The PAS material was present in sparse, coarse granules staining rather lightly, but many cells of this type were seen. Acidophiles were numerous, although they measured 5.3 micra in diameter in comparison to 7.5 micra for acidophiles in intact glands. LFB stained the acidophiles with moderate intensity. Chromophobes were unremarkable.

The pars intermedia was large in these grafts and many of the cells stained intensely with PAS while others remained relatively unstained (see Figs. 24, 25). In general, the darkly stained PAS cells were smaller than the larger, more

lightly stained intermedia cells. Golgi images were more frequent, particularly in the large, lightly stained cells.

The cellular characteristics of transplants in castrated, hypophysectomized, and estrogen-treated mice did not differ significantly from the grafts in the intact mice bearing grafts for 7 days.

Pituitary transplants that had been in place for 1 month in intact male and female mice showed few basophiles and more numerous acidophiles (see Figs. 26, 27). PAS-positive cells, when present, stained lightly and had few cytoplasmic granules. The numbers of acidophiles ranged from moderate to numerous. They were about 5.0 micra in diameter, approximately as small as those at 14 days. Some acidophiles stained as intensely and uniformly with LFB as those of the normal pituitary, but others had foamy-appearing cytoplasmic LFB-positive material. Chromophobes were numerous and were unremarkable.

The pars intermedia was similar to that at 14 days following transplantation (see Fig. 28). Cells of the pars intermedia stained with PAS, some intensely and some much more lightly. The darker cells were smaller than the light-staining cells, and also more frequently contained Golgi images.

Pituitary grafts were examined from male and female mice that had been castrated and transplanted 1 month previously. A few sparsely granulated cells stained lightly with PAS, and numerous acidophiles stained with moderate to intense LFB (see Fig. 29). These grafts did not differ from those in intact hosts 1 month after transplantation.

Pituitary grafts from hypophysectomized male and female mice were examined after 1 month (see Fig. 30). PAS-positive cells were rare, and when present had few lightly stained granules. The small acidophiles were moderately numerous and moderately to intensely stained with LFB. These grafts did not differ from those in intact hosts 1 month after transplantation.

Pituitary grafts in estrogen-treated male and female mice for 1 month contained very few lightly-stained basophiles (see Fig. 31). Acidophiles were numerous and somewhat larger than the acidophiles in grafts of intact animals. The LFB stained the smaller acidophiles intensely, but other acidophiles had foamy-appearing cytoplasmic LFB-positive material.

Pituitary glands transplanted for 2 months in intact male and female mice were similar to the grafts described after transplantation for 1 month. (Fig. 32, 33). PAS-positive cells were rare, and when present, had few very lightly stained granules. LFB-positive acidophiles were moderate in number and were small, measuring about 5 micra. They stained with moderate intensity and some of the larger cells had foamy-appearing cytoplasmic LFB-positive material.

The pars intermedia in the grafts was similar to that at 1 month following transplantation and was composed of cells staining darkly with PAS and larger, more lightly staining cells (see Fig. 34).
HISTOLOGIC EVALUATION OF PITUITARY GLANDS OF MICE BEARING PITUITARY TRANSPLANTS:

The pituitary glands of host animals were examined with
the PAS-LFB stains and were compared with the glands of mice
without transplanted pituitary glands. Cell counts of the
pituitary glands were done to enable comparison of the relative
numbers of cells in the glands of mice of the different
groups (see Charts 9, 10).

Pituitary glands of normal adult female mice showed
39% acidophiles, 13% basophiles, and 48% chromophobes.
Pituitary glands of normal adult male mice had 59.5% acido-
philes, 22.5% basophiles, and 18% chromophobes. The baso-
philes of the intact female pituitary gland were stained less
intensely with PAS than were those of the male. Acidophiles
stained equally in intensity. The distribution of the cell
types (see Figs. 35, 36, 37) corresponded to the usual pattern
(see Pages 3, 6).

The pituitary glands in female mice bearing a pituitary
transplant for from four to 56 days showed approximately
equal numbers of basophiles and acidophiles as those of the
control pituitary glands (see Chart 9). The numbers of
basophiles and acidophiles in the host animals were seemingly
not affected by the presence of the pituitary graft. The
relative intensities of staining with PAS and LFB were the
same in host and control pituitaries.

Male mice bearing a pituitary transplant for from 4 to
56 days showed equal numbers of basophiles in host and
control animals, both having approximately 23-24% basophiles
(see Chart 10). Pituitary glands of host mice had fewer
acidophiles 2 months after transplantation, however, than did

ACIDOPHILES

(58%)
CASTRATE

(52%) x

INTACT WITH TRANSPLANT

(45%)

(42%)
ESTROGEN-TREATED

(39%) x

BASOPHILES

CASTRATE (17)

INTACT WITH TRANSPLANT

(12%)

ESTROGEN-
TREATED

(7%)

x (6)

x (7)

% of Total
Pituitary
Cells

60%

50%

40%

30%

20%

10%

0
(Control)

7   14   21   28   35   42   49   56   PREGNANT   POST-PARTUM

Days After Transplantation

CHART 9   PERCENTAGE OF ACIDOPHILES AND BASOPHILES IN PITUITARY GLANDS OF FEMALE MICE
BEARING PITUITARY TRANSPLANTS COMPARED TO PERCENTAGES IN CONTROL FEMALE
PITUITARY GLANDS

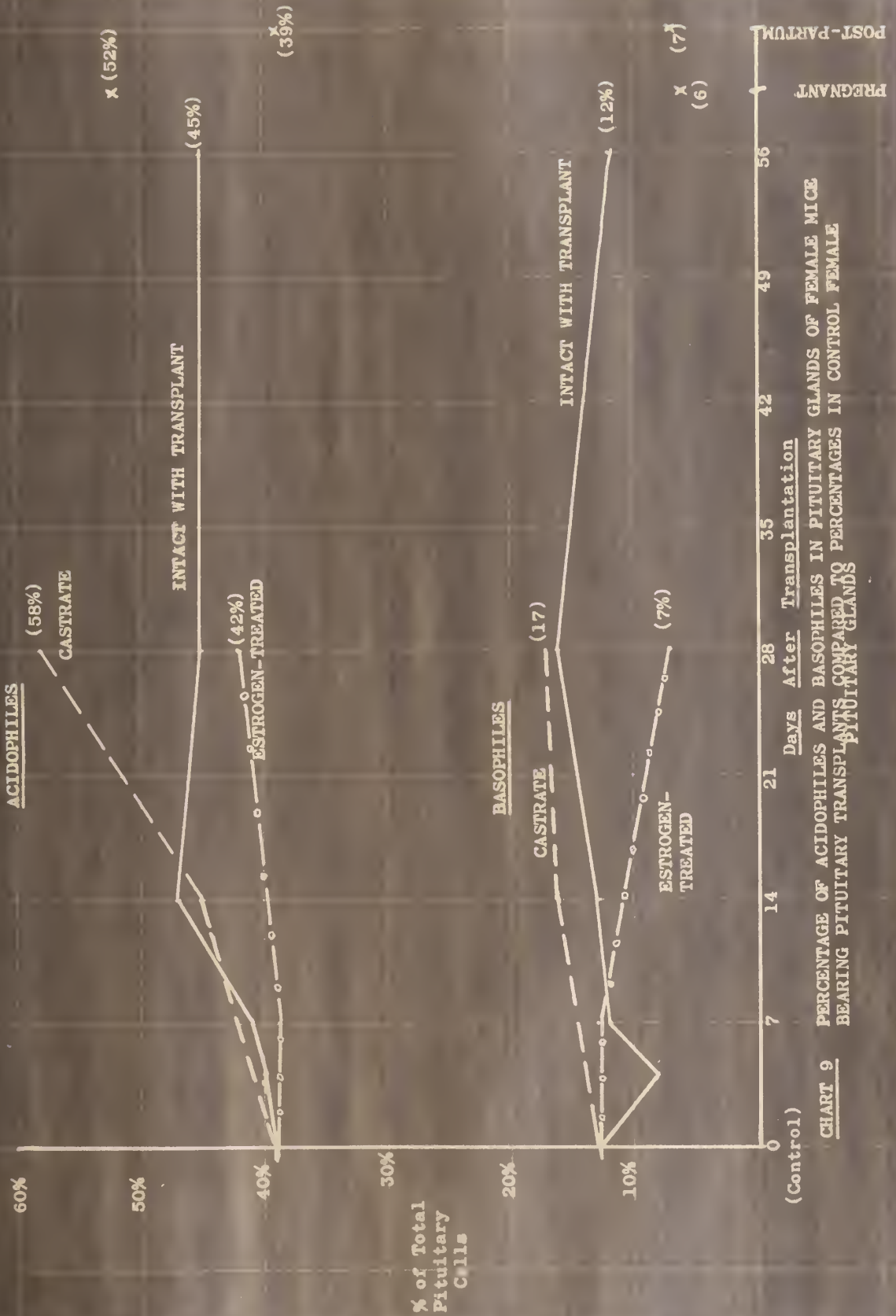

CHART 10   PERCENTAGE OF ACIDOPHILES AND BASOPHILES IN THE PITUITARY GLANDS OF MALE MICE
            BEARING PITUITARY TRANSPLANTS COMPARED TO PERCENTAGES IN CONTROL MALE PITUITARY GLANDS

those of control animals. Glands of host mice had 62% acido-
philes at 1 month and 43% at 2 months as compared to 60% in
pituitary glands of control male mice, but this may have been
artifactual since the 2 month count was based on only one
pituitary gland. Both PAS and LFB chromophilic cells stained
with equal intensity in transplant-bearing and control mice.

The pituitary glands of castrated hosts bearing a transplant
for 1 month contained castration cells. The castration cells
stained lightly with PAS and a clear vacuole filled many of
these cells. Castration did not significantly change the number
of basophiles in male and female mice bearing grafts for one
month, the number of basophiles being equal to the number in
control animals if castration cells were included (see Charts
9, 10).

Estrogen-treated male and female mice bearing pituitary
transplants for 1 month had many fewer basophiles than control
pituitary glands (see Charts 9, 10). PAS stained the basophiles
very lightly; otherwise, no other cellular characteristics
were noted that differed from those of basophiles in untreated
mice. The number of acidophiles was not changed in estrogen-
treated host mice.

The percentage and intensity of staining of acidophiles
of intact pituitary glands that were fixed in sublimate-formol
were compared with similar qualities of the acidophiles of
glands that were extracted in 0.5% TCA in an attempt to
determine if differences in the counts existed that could
support the hypothesis that 0.5% TCA allows only those

acidophiles that contain LTH to be stained (see Page 8).
The percentage of acidophiles in the pituitary glands of
female mice that stained with LFB after extraction with 0.5%
TCA was relatively the same as the non-extracted glands
(see Chart 11). The percentage of acidophiles in pregnant
and 3-day post-partum mice was approximately equal in 0.5%
TCA extracted and non-extracted pituitary glands, where LTH
content should be greatest. In male mice bearing pituitary
transplants for 2 months the number of acidophiles in 0.5%
TCA extracted and non-extracted pituitaries were approximately
equal (see Chart 12). These observations tend to discount
the hypothesis (see Page 8) that LTH is contained in only a
few acidophiles, if one assumes, of course, that LTH of the
mouse is similar to that of the rat.

% of Total Pituitary Cells

60%
50%
40%
30%
20%
10%
(Control)

0   7   14   21   28   35   42   49   56   PREGNANT   POST-PARTUM

Days After Transplantation

% Acidophiles - 0.5% TCA Extracted

% Acidophiles - Sublimate Formol Fixed

x (50)   Δ (52)
x (46)
Δ (45)   (42)   (39)

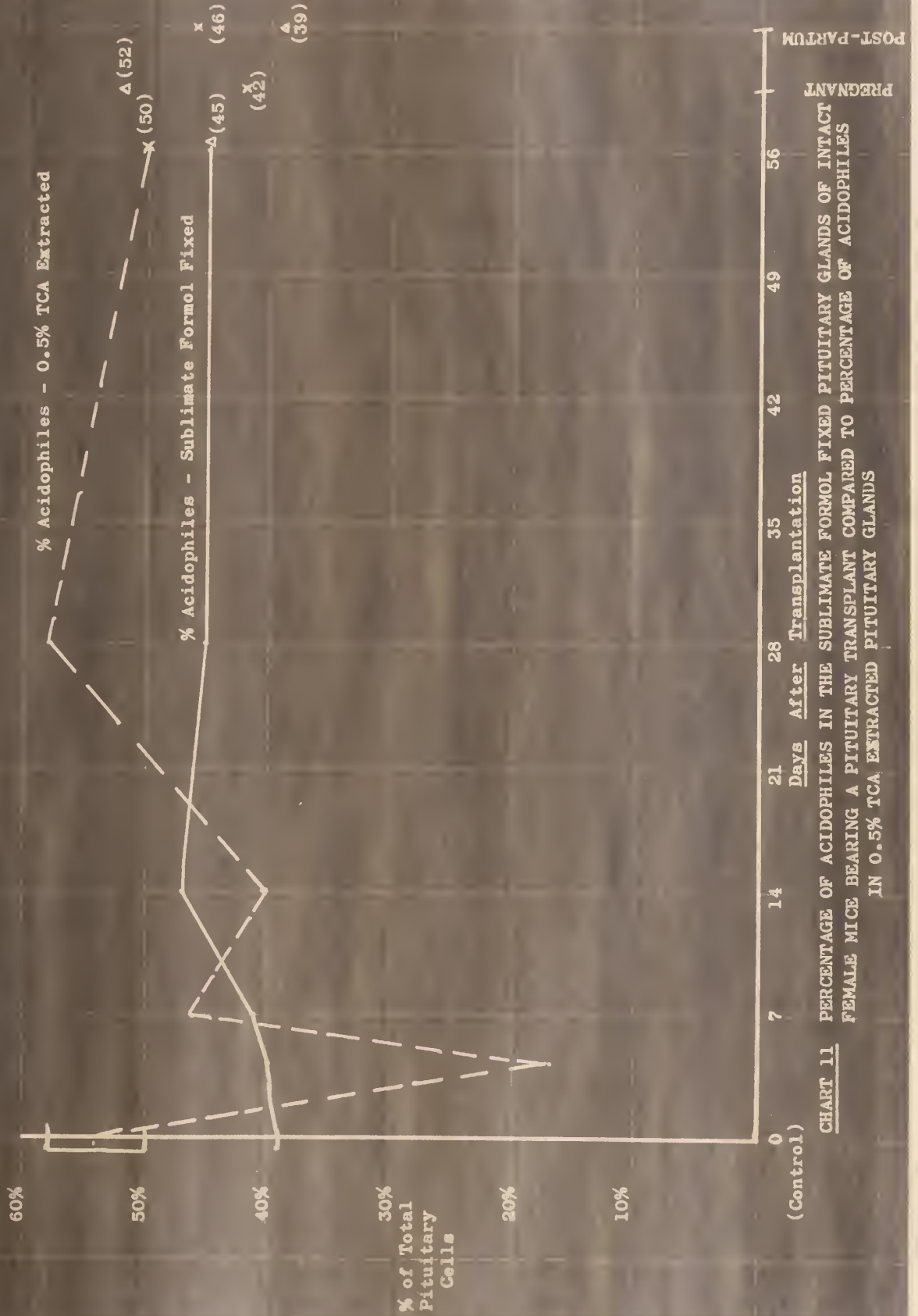

CHART 11   PERCENTAGE OF ACIDOPHILES IN THE SUBLIMATE FORMOL FIXED PITUITARY GLANDS OF INTACT FEMALE MICE BEARING A PITUITARY TRANSPLANT COMPARED TO PERCENTAGE OF ACIDOPHILES IN 0.5% TCA EXTRACTED PITUITARY GLANDS

CHART 12 PERCENTAGE OF ACIDOPHILES IN THE SUBLIMATE FORMOL FIXED PITUITARY GLANDS OF MALE MICE
BEARING A PITUITARY TRANSPLANT COMPARED TO PERCENTAGE OF ACIDOPHILES IN 0.5% TCA
EXTRACTED PITUITARY GLANDS

DISCUSSION

Transplantation of the entire pituitary gland to sites
remote from the hypothalamus has proved to be a valuable
means for studying its function when removed from the humoral
or neurogenic influence of the hypothalamus. Loeb and Kirtz
(33) first reported that isologous transplants of pituitary
glands in mice would not only persist, but induced intensified
mammary growth and secretion in the host, and in some cases
accelerated the carcinomatous transformation of the stimulated
mammary glands. In spite of the fact that later work showed
that the mammary tumor agent was responsible for most of
these mammary tumors, their report that the transplants stimu-
lated the glands and hastened the carcinomatous transformation
implied that the graft was producing large quantities of a
mammotrophic factor, ie., LTH. Everett (16, 17) extended this
observation by showing that transplanted pituitary glands
maintained the function of corpora lutea in rats to 4 or 5
times the duration of normal pregnancy and postulated that
the transplantation removed the luteolytic mechanisms which
operate in the intact rat and thus greatly prolonged corpora
luteal life. This could only be explained on the basis of an
excess production by the transplanted pituitary of LTH.
Nikitovitch-Winer and Everett (35, 36, 37) also demonstrated
that the transplanted pituitary graft, when re-transplanted
under the median eminence of the hypothalamus, regained its
normal gonadotrophic function and that estrous cycles returned

and some rats subsequently became pregnant. This furnished
further evidence that the hypothalamic influence, presumably
through the hypophyseal portal vessels, was necessary for
production and secretion of the gonadotrophic hormones, except
for LTH, which was apparently inhibited by the hypothalamus.
Transplantation under the temporal lobe of the brain did not
result in resumption of normal gonadotrophic function of the
graft, showing the specificity of the hypothalamus.

Several reports of TSH, ACTH, and STH secretion in small
amounts by the transplanted pituitary gland (25, 26, 29, 37)
are not clear-cut, and emphasize that secretion is below levels
normal for the intact pituitary. Muhlbock and Boot (34) showed
that subcutaneous pituitary grafts in mice were associated with
the production of LTH and induced mammary tumors in mice that
were free ffom the mammary tumor agent. Gardner (18) has
reported that pituitary tumors developed in pituitary glands
transplanted subcutaneously into mice of several strains,
and that the tumors or grafts were associated with well-
developed mammary glands and lactation. He further demonstrated
that when only one pituitary graft was present, the adjacent
mammary glands usually showed more extensive lactation or
more development and remote glands were not lactating.
Abundant secretions accumulated in the mammary glands of mice
bearing multiple pituitary grafts, even when the glands
consisted almost entirely of ducts and were without appreciable
alveoli.

The experiments reported here are largely in accord with
the preceding series of observations on the function of the

transplanted pituitary grafts. These experiments were more concerned with the early changes induced by the transplanted pituitary grafts. Gardner's (18) observation that pituitary tumors appeared in the transplants which had been in place 500 days or more account for the absence of any tumorous development noted in these experiments. The other manifestations of function of the grafts, however, are seen at a much earlier date, but no investigators have quantitated these functions during the periods shortly after transplantation.

Vaginal smears taken in mice bearing pituitary transplants for periods from 4 days to 2 months support the finding that the graft produces LTH which influences the ovary to maintain the life of corpora lutea and extend the diestrous portion of the reproductive cycle to several times its usual length. Pseudopregnancy cycles were observed in the mice bearing pituitary transplants for short periods of time. Even at 4 days after transplantation, female mice with one or two transplants showed only 22% of days in which cornified cells could be identified in the vaginal smears compared with 45% in intact control females. At 30 days, cornified cells appeared on 11 percent of the days smeared. Histologic examination of ovaries also confirmed the presence of excess LTH in the animals bearing pituitary grafts. In female mice that had been hypophysectomized one day previous to the implantation of the pituitary graft, no ovarian function could be demonstrated. Vaginal smears showed no evidence of cornified cells and the weights of ovaries of hypophysectomized females dropped to less than one-fourth that of normal controls. This indicates

that the pituitary transplant in these mice was not producing gonadotrophic hormones sufficient to maintain the normal reproductive cycle. Similarly, hypophysectomized female mice bearing pituitary grafts failed to maintain uterine weight, even when the ovaries were left in situ. Male mice that had been hypophysectomized and had received one or two pituitary grafts showed a marked fall in testicular weight and in the weights of seminal vesicles and prostate glands, again indicating that the transplanted pituitary gland was not producing gonadotrophic hormones in sufficient quantities to maintain normal function.

Experiments in which hypophysectomized male and female mice received pituitary transplants and were weighed daily until autopsy indicated a subnormal production of STH by the transplanted pituitary gland. Hypophysectomy usually results in a small loss of body weight that is never regained, or at least body weight never increases beyond the weight at operation. The mice in this experiment lost one or two grams of body weight and after receiving a pituitary transplant one or two days later showed slight gains (one to three grams) of body weight for several days after transplant. However, by the end of 7, 14, or 30 days after transplantation, all mice had body weights that were less than the weight of the mice at the time of operation. This indicates that immediately after transplantation, the pituitary graft probably releases its supply of STH, that, once depleted, is not regained in appreciable amounts. If STH is produced by the pituitary

grafts, it is at a subnormal rate.

A careful study was made in these experiments of the
early effects of the pituitary transplant on the mammary
glands. Gardner (18) and Muhlbock (34) reported that the
mammary glands showed evidence of excessive stimulation after
the grafts had been in place for many months, but no investigator
has examined mammary glands at varying intervals of time
immediately after transplantation, or has reported the effect
of castration or hypophysectomy on mammary gland development
in mice with transplants. In the experiments reported here,
the presence of even one pituitary graft quickly and profoundly
affected the mammary glands. Four days after transplantation,
intact female mice bearing one pituitary graft on the right
side showed a marked alveolar stimulation of those mammary
glands immediately around the graft, while those at a distance
from the graft were much less developad. If a pituitary graft
resided in or very near a mammary gland, local proliferation
of the alveoli was noted, and mammary glands at a distance
from the graft or on the side oppostie the graft showed less
stimulation. After 1 month, intact female mice bearing one or
two grafts showed intense mammary stimulation with milk or
milk-like substance in the ducts. In some instances milk
was seen in the ducts of the mammary gland that was nearest to
the graft, while more distant glands did not have milk-filled
ducts. By 2 months after transplantation, all ducts were milk-
filled, regardless of the placement or number of grafts.

Male mice bearing pituitary transplants never showed
mammary development, indicating the need for ovarian hormones

for the development of the mammary glands. Castrate and
hypophysectomized mice with pituitary grafts showed no
development of the mammary glands. In hypophysectomized
mice, extreme atrophy of the mammary glands resulted, despite
the pituitary transplants.

In summary then, the pituitary grafts in the subcutaneous
tissues of the mouse elaborated excessive quantities of LTH
and diminished quantities of other pituitary hormones. Removal
of the pituitary gland from the proximity of the hypothalamus
resulted in inhibition of the secretion of other pituitary
hormones and an increased secretion of LTH. The excessive
LTH produced by the graft acted on the ovary to maintain
prolonged function of the corpora lutea. The dual action of
LTH on the corpora lutea and on the mammary glands induced
mammary development similar to that seen in pregnancy. The
influence of FSH and LH on the ovary was partially blocked and
the estrous cycle was prolonged in the diestrous phase.

Several investigators have studied the histological and
histochemical characteristics of transplanted pituitary
glands in an effort to identify the pituitary cells that persist
and to determine hormone content and function of the graft
cells. Nikitovitch-Winer and Everett (38) studied the
histologic changes of rats' pituitary glands grafted on the
kidney and upon re-transplantation under the median eminence
using the PAS and aldehyde-fuchsin techniques. Their
observations were confined principally to the gonadotrophs
and thyrotrophs; no attempt was made to evaluate acidophiles.

Gonadotrophs persisted in the kidney graft for 2 to 3 weeks and thyrotrophs for one week, after which these cells were rarely recognized.

Siperstain and Greer (56) used the PAS and Mallory stain to study the histocytology of the mouse's pituitary gland after transplantation to the anterior eye chamber. They used pituitary glands of new-born mice as donors and studied the appearance of these grafts from 1 day to 14 months. Acidophiles decreased in number by the 15th day and were very rare by the 51st day. No definite basophiles were identified after 11 days. The chromophobes were larger in the transplants than those in intact pituitary glands and had cytologic manifestations of activity, principally increased cytoplasmic basophilia. The size of the intermediate lobe in the transplanted pituitaries increased.

No investigators have studied the transplanted pituitary gland placed in the subcutaneous space of the mouse in reference to its histochemical appearance at varying short intervals of time or its effect on the pituitary gland of the host. Siperstein and Greer (56) used the anterior chamber of the mouse's eye as the site of transplantation, but did not correlate the microscopic appearance of the graft with the hormonal effects of the graft on the other endocrine glands and reproductive organs of the animals or did not investigate the graft's influence on the host's pituitary gland. Nor did they investigate the histologic characteristics of the transplant in castrate, hypophysectomized, or estrogen-injected mice,

except to state that "a preliminary experiment revealed no apparent morphologic differences between implants in animals which were untreated, hypophysectomized, hypophysectomized and castrated, and hypophysectomized and fed propylthiouracil." They present no data from this experiment. Other investigators (29, 30, 38, 62) who have studied the cytology of anterior lobe transplants in animals of different strains have confined their principal observations to the fate of the basophiles, while largely ignoring the acidophiles, presumably because they did not have an effective stain for them. This is surprising considering the evidence which has accumulated that the cells which produce LTH in the pituitary gland are the acidophiles (8, 12, 28, 52). And since the transplanted pituitary gland produces such excessive quantities of LTH, the investigation of the acidophiles in the transplants seems of great importance.

In the experiments reported here, the general characteristics of transplanted pituitary glands are similar to those that others have observed (29, 30, 38, 56, 62). Transplantation resulted in a massive central infarct of the pituitary graft that was surrounded by a 3-4 cell leyer of normal-appearing pituitary cells. A very early vascular response was elicited in the subcutaneous space, so that by even 4 days, capillaries invaded the graft on both a gross and microscopic level. Mitoses appeared in the anterior lobe cells during the first week, but were not seen thereafter. At the end of one month, resolution and scarring of the central necrotic area were complete, inflammatory response had subsided and vascularization

was extensive and complete. No remnant of the neural lobe could be identified in the grafts. Intermediate lobe tissue, as reported also by Siperstein and Greer (56) and by Knigge (29), underwent hyperplasia when transplanted, so that in some instances, the volume of intermediate lobe tissue in the graft exceeded the volume of anterior lobe tissue. Thus it appears that interference with the normal hypothalamic-pituitary relationship also results in hypertrophy of intermediate lobe tissue. Whether increased function and secretion of intermediate lobe tissue resulted from transplantation was not evaluated.

Luxol Fast Blue was an excellent stain for acidophiles in the mouse's pituitary gland and in the pituitary transplants. The intense blue color of the acidophiles contrasted sharply with the red of the basophiles (PAS reaction), and the color of the acidophiles retained the intensity of the stain through-out the staining procedure, once the initial differentiation had been made. Orange G, the other frequently used acidophilic stain, was much more unreliable in staining properties, tending to wash out easily when the tissue was dehydrated in alcohols and giving a very light stain to the cells. Aldehyde-fuchsin was a very difficult and unreliable stain for thyrotrophs,so it was not used in an attempt to differentiate thyrotrophs from gonadotrophs in the pituitary transplants. This dif-ferentiation was made on morphologic grounds and on the location of the cells in "zones" in the intact pituitary gland.

Extraction of pituitary glands and grafts in 2.5% TCA

as described by Barrnett et al. (5) to localize the cells that
produce LH did not prove to be a valuable technique. Since
this technique was described for use with rat pituitary glands,
no assumption that it localized LH in the mouse could be
validly made. Because the primary object of the study was not
in LH, and because in most cases 2.5% TCA allowed the same
staining of basophiles with PAS as did sublimate-formol
fixation alone, results with the technique were not described.

Extraction of pituitary glands and grafts in 0.5% TCA
as described by Barrnett et al. (8) to localize the cells that
produce LTH also proved to be non-rewarding. This technique
was also described for use in rats' pituitary glands, and
therefore one cannot apply it with complete validity to the
mouse, because mouse LTH may differ chemically from rat LTH.
In spite of this, however, comparisons of pituitary glands and
grafts extracted in 0.5% TCA with those fixed directly in
sublimate-formol were made. These indicated that there was no
demonstrable difference between the numbers of acidophiles
that stained with LFB in 0.5% TCA extracted pituitaries and
grafts and in routinely fixed specimens. Thus 0.5% TCA did
not differentiate reliably between acidophiles containing LTH
and those containing other acidophilic hormones, either in the
intact pituitary gland or the pituitary graft. Even in the
pregnant and post-partum pituitary gland of the female mouse,
no increased numbers of acidophiles from 0.5% TCA extracted
pituitaries could be demonstrated.

Siperstein and Greer (56) reported observing PAS-positive

basophiles in pituitary grafts up to the 11th day of transplantation, after which only rare, questionable, PAS cells were identified. Everett (38) reported the absence of basophiles after 2 to 3 weeks. In the experiments reported here PAS-positive basophiles were identified in moderate numbers at 14 days after transplant, and only a few basophiles persisted after this time. The basophiles were much smaller by 7 days after transplantation and had sparse, coarsely clumped PAS cytoplasmic granules after 14 days.

Siperstein and Greer (56) reported that acidophiles were less frequent in pituitary transplants than in the pituitary gland, and appeared less frequently with time until they were very rare by the 51st day. This investigation found that acidophiles at 14 days were numerous and stained with a moderate intensity in intact mice with transplants, although the size of the acidophiles had decreased to about 2/3 of their former size. Moderate to numerous numbers of acidophiles were seen in the grafts at the end of one month and also at two months after transplantation. Some stained intensely and uniformly with LFB but others had a foamy-appearing LFB material in the cytoplasm, and the cells were slightly larger in many cases than the more intensely staining acidophiles. The acidophiles remained about 2/3 normal size, even at 2 months.

Siperstein and Greer (56) reported that chromophobes increased in size in their transplants, associated with increasing numbers of Golgi images and increased size of

nucleoli. Cytoplasmic basophilia increased in these chromophobes, resulting from increased accumulation of RNA, and they speculated that these chromophobes may be the active secretory elements of the transplants. The chromophobes in the present study had not increased in size appreciably and an increased number of Golgi images were not observed. Cytoplasmic basophilia was not evaluated because the appropriate stains were not used. These "chromophobes" reported by Siperstein need not be the site of production of LTH, however, because they were not observed in that investigator's transplants until approximately the 20th day, which as has been shown, is much later than the excessive production of LTH by the graft, observed as early as four days after transplantation. Also, acidophiles persist in the grafts to at least 2 months after transplantation in good numbers.

The present study confirmed the observation by Siperstein (56) and Knigge (29) that the pars intermedia increases in size in the pituitary transplants, and that by the 14th day after transplantation, many of the intermedia cells stain intensely with PAS while other, somewhat larger intermedia cells stain lightly with PAS.

Pituitary grafts from male and female mice that had been castrated and transplanted 1 month previously showed very few, sparsely granulated basophiles and numerous, intensely stained acidophiles. They resembled the grafts in normal animals at the same time after transplantation. Similarly, grafts from animals that had been hypophysectomized and

transplanted up to one month previously did not differ from the grafts of normal animals. Thus these two procedures did not seem to influence the cytology of the graft.

Acidophiles in transplants in estrogen-treated mice were numerous and appeared somewhat larger than the acidophiles of intact untreated mouses' pituitary transplants. Grafts in estrogen-treated mice had small acidophiles with intensely stained LFB material, and large cells with a foamy LFB material in the cytoplasm. No particular significance could be attached to this finding.

Only one investigation of the histologic evaluation of the pituitary glands of host mice bearing pituitary transplants has been made. Wolfe, Kirtz, and Loeb (62) made cell counts in some of the anterior pituitary glands of the host mice bearing pituitary transplants and suggested that basophiles were more abundant in the glands of ovariectomized host mice than in glands of non-ovariectomized animals, and these were generally degranulated. Castration cells were not observed. Pituitary glands from male and female control mice stained with PAS and LFB had fewer acidophiles and basophiles in the female pituitary glands than did the pituitary glands of male mice. The decreased number of basophiles in pituitary glands of female mice after 40 to 50 days of age has been reported by Yamada (63) and by Siperstein et al. (55) in the rat, and has been considered as due to the release of gonadotrophic hormones coinciding with the first estrus. The lower number of acidophiles in pituitary glands of females

has not been reported.

The intact pituitary glands of both male and female mice bearing pituitary grafts and of mice without pituitary grafts showed no differences in the numbers of basophiles and acidophiles. Thus the pituitary graft did not modify the cytology of the host's pituitary gland. In estrogen-treated mice bearing pituitary grafts, however, the number of basophiles in the pituitary gland of the host was markedly reduced. The basophiles appeared degranulated and stained very lightly with PAS. This effect of estrogen treatment has been reported before (61). Injections of estrogen into the rat induced degranulation of the basophiles, accompanied by increased prominence of the mitochondria and hypertrophy of the Golgi apparatus. Thus the reduction in number of basophiles in this experiment was due to degranulation of the basophiles, making them difficult to identify with the PAS reaction, and was probably not due to the effect of the pituitary graft.

SUMMARY

Intact pituitary glands were transplanted into the sub-
cutaneous space of isologous hosts of the PC hybrid group of
mice. The mice were autopsied from 12 hours to 2 months
after transplantation, and the effects of the grafts on the
hosts were noted. The grafts were studied histochemically,
by means of a Periodic Acid Schiff--Luxol Fast Blue stain,
and the general microscopic characteristics and relative
numbers of pituitary cells were noted.

Most of the pituitary grafts to the subcutaneous tissues
of male and female mice were found at autopsy. No enlargements
or tumors were found in any of the transplanted glands.
Vaginal smears taken in mice bearing pituitary transplants
showed pseudopregnancy cycles, indicating that the graft
produced LTH that maintained the function of corpora lutea
for prolonged periods. Histologic examination of the ovaries
showed increased size and activity of the corpora lutea. The
weights of the uteri, testes, seminal vesicles and prostate,
and submaxillary glands of intact mice bearing pituitary grafts
were not different from those of intact mice without grafts,
but these organs were not maintained by the pituitary graft
in hypophysectomized mice.

The presence of one or two pituitary grafts quickly and
profoundly affected the mammary glands. As early as four days
after transplantation, proliferation of the alveoli and ducts
was observed, more marked in the areas of mammary gland
directly adjacent to the graft. By two months after trans-

plantation, all mammary glands were well-developed and lactating. These findings also indicate that the pituitary grafts elaborated excessive quantities of LTH when removed from the inhibiting influence of the hypothalamus.

Microscopically, transplantation of the pituitary gland resulted in a massive central infarct of the gland surrounded by a 3-4 cell layer of normal-appearing pituitary cells. By 14 days after transplantation, this area had resolved and scarred and the anterior lobe tissue had proliferated. Intermediate lobe tissue proliferated extensively, but no remnant of the neural lobe was identified.

PAS-positive basophiles decreased in the transplanted gland, until only a few lightly stained basophiles could be identified 1 month after transplantation. LFB-positive acidophiles were numerous and intensely stained, even after two months of transplantation. The sizes of both basophiles and acidophiles decreased markedly after transplantation. Pituitary grafts in hosts that had been castrated, hypophysectomized, or estrogen-treated did not differ markedly from those in intact hosts.

Histologic evaluation and cell counts were performed on the pituitary glands of mice bearing pituitary grafts subcutaneously to evaluate the effect of the graft on the cytology of the pituitary gland. The intact pituitary glands of both male and female mice bearing pituitary grafts and of mice without pituitary grafts showed no significant differences in the cytology or in the numbers of basophiles and acidophiles.

REFERENCES

1. Adams, C.W. M. and Swettenham, K.V.   1958
   The Histochemical Identification of Two Types of Basophil
   Cell in the Normal Human Adenohypophysis.
   J. Path. and Bact. 75: 95.

2. Barrnett, R. and Seligman, A.M.   1952
   Histochemical Demonstration of Protein-Bound Sulfhydryl
   Groups.
   Science 116: 323.

3. Barrnett, R. and Seligman, A.M.   1954
   Histochemical Demonstration of Sulfhydryl and Disulfide
   Groups of Protein.
   J. Nat. Cancer Inst. 14: 769.

4. Barrnett, R., Ladman, A.J., and McAllaster, N.J.   1955
   An Abstract on Localization of Glycoprotein Hormones
   In the Adenohypophysis.
   J. Histochem. and Cytochem. 3: 391.

5. Barrnett, R., Ladman, A.J., McAllaster, N.J., and
   Siperstein, E.R.   1956
   The Localization of Glycoprotein Hormones in the Anterior
   Pituitary Glands of Rats Investigated by Differential
   Protein Solubilities, Histological Stains and Bio-assays.
   Endocrinology 59: 398.

6. Barrnett, R., Siperstein, E.R., and Josimovich.   1956
   The Localization of Simple Protein Hormones in the
   Adenohypophysis.
   Anat. Rec. 124: 388.

7. Barrnett, R.J. and Seligman, A.M.   1958
   Histochemical Demonstration of Protein-Bound Alpha-
   Acylamido Carboxyl Groups.
   J. Biophysical and Biochemical Cytology 4: 169.

8. Barrnett, R.J., Roth, W.D., and Salzer, J. 1961
   The Histochemical Demonstration of the Sites of Luteo-
   tropic Hormone in the Rat Pituitary Gland.
   Endocrin. 69: 1047.

9. Catchpole, H.R.   1949
   Distribution of Glycoprotein Hormones in the Anterior
   Pituitary Gland of the Rat.
   J. Endocrinology 6: 218.

10. Cushing, H., and Davidoff, L.M.   1927
    The Pathological Findings in Four Autopsied Cases of
    Acromegaly With a Discussion of Their Significance.
    Rockefeller Inst. Med. Res. Monogr. 22: 1.

11. Dawson, A.B.   1939
    Differential Staining of the Anterior Pituitary Gland
    of the Cat.
    Stain Tech. 14: 133.

12. Dawson, A.B.   1946
    Some Evidences of Specific Secretory Activity of the
    Anterior Pituitary Gland of the Cat.
    Amer. J. Anatomy 78: 347.

13. Dawson, A.B.   1954
    The Demonstration By Differential Staining of Two
    Types of Acidophils in the Anterior Pituitary Gland
    of the Rat.
    Anat. Record 120: 810.

14. Dawson, A.B. and Friedgood, H.B.   1938
    Differentiation of Two Classes of Acidophils in the
    Anterior Pituitary of the Female Rabbit and Cat.
    Stain Tech. 13: 17.

15. Elftman, H. and Wegelius, O.   1959
    Anterior Pituitary Cytology of the Dwarf Mouse.
    Anat. Rec. 135: 43.

16. Everett, J.W.   1954
    Luteotrophic Function of Autografts of the Rat Hypophysis.
    Endocrin. 54: 685.

17. Everett, J.W.   1956
    Functional Corpora Lutea Maintained for Months by
    Autografts of Rat Hypophyses.
    Endocrin. 58: 786.

18. Gardner, W.U.   1962
    Some Studies on Experimental Tumorigenesis: Tumors in
    Transplanted Pituitary Glands.
    From On Cancer and Hormones, Univ. Chicago, p. 89.

19. Halmi, N.S.   1950
    Two Types of Basophils in the Anterior Pituitary of the
    Rat and Their Respective Cytophysiological Significance.
    Endocrin. 47: 289.

20. Halmi, N.S.   1952
    Differentiation of Two Types of Basophiles in the
    Adenohypophysis of Rat and Mouse.
    Stain. Tech. 27: 61.

21. Halmi, N.S.   1952
    Two Types of Basophils in the Rat Pituitary: "Thyro-
    trophs" and "Gonadotrophs" vs. Beta and Delta Cells.
    Endocrin. 50: 140.

22. Halmi, N.S. and DeGroote.   1961
    Remarks Concerning Two Types of Basophil Cells in the
    Human Adenohypophysis.
    J. Clin. Endocrin. 21: 732.

23. Haterius, H.O., Schweizer, M., and Charipper, H.   1935
    Experimental Studies of the Anterior Pituitary. III.
    Observations on the Persistence of Hypophyseal Transplants
    in the Anterior Eye Chamber.
    Endocrin. 19: 673.

24. Hellbaum, A.A., McArthur, L.G., Campbell, P.J. and
    Finerty, J.C.   1961
    The Physiological Fractionation of Pituitary Gonadotropic
    Factors Correlated With Cytological Changes.
    Endocrin. 68: 144.

25. Hertz, R.   1959
    Growth in the Hypophysectomized Rat Sustained by
    Pituitary Grafts.
    Endocrin. 65: 926.

26. Hertz, R.   1960
    Gonadotropin and Adrenocorticotropin From Rat Pituitary
    Homografts As Manifested by Host Response to Chorionic
    Gonadotropin and Amphenone.
    Endocrin. 66: 842.

27. Hildebrand, LE, Rennels, E.G., and Finerty, J.C.   1957
    Gonadotrophic Cells of the Rat Hypophysis and Their
    Relation to Hormone Production.
    Ztschr. Zellforsch. 46: 400.

28. Hymer, W.C., McShan, W.H., and Christiansen, R.G.   1961
    Electron Microscopic Studies of Anterior Pituitary
    Glands from Lactating and Estrogen-Treated Rats.
    Endocrin. 69: 81.

29. Knigge, K.M.   1961
    Pituitary Ocular Graft Function in the Rat, With a
    Comparison of the Qualitative Nature of TSH From Normal
    Pituitaries and Ocular Grafts.
    Endocrin. 68: 101.

30. Kovacs, K.   1961
    Histological Alterations in the Rat Pituitary Transplanted
    to the Eye.
    J. Endocrin. 23: 109.

31. Ladman, A.J. and Barrnett, R.J.   1956
    Variations of the Histochemically Demonstrable Protein-
    Bound Sulfhydryl and Disulfide Groups in Cells of the
    Anterior Pituitary Gland under Various Endocrine Conditions.
    J. Morph. 98: 305.

32. Leznoff, A., Fishman, J., Goodfriend, L., McGarry, El,
     Beck, J., Rose, B.   1960
     Localization of Fluorescent Antibodies to Human Growth
     Hormone in Human Anterior Pituitary Glands.
     Proc. Soc. Exp. Biol. (N.Y.) 104: 232.

33. Loeb, L. and Kirtz, M.M.   1939
     The Effects of Transplants of Anterior Lobes of the
     Hypophysis on the Growth of the Mammary Gland and on
     the Development of Mammary Gland Carcinoma in Various
     Strains of Mice.
     Amer. J. Cancer 36: 56.

34. Muhlbock, O., and Boot, LM.   1959
     Induction of Mammary Cancer in Mice Without the Mammary
     Tumor Agent by Isografts of Hypophyses.
     Cancer Research 19: 402.

35. Nikitovitch-Winer, M.B. and Everett, J.W. 1957
     Resumption of Gonadotrophic Function in Pituitary
     Grafts Following Retransplantation From Kidney to
     Median Eminence.
     Nature 180: 1434.

36. Nikitovitch-Winer, M.B. and Everett, J.W. 1958
     Comparative Study of Luteotrophin Secretion By
     Hypophyseal Autotransplants in the Rat.
     Endocrin. 62: 522.

37. Nikitovitch-Winer, M.B. and Everett, J.W. 1958
     Functional Restitution of Pituitary Grafts Re-transplanted
     From Kidney to Median Eminence.
     Endocrin. 63: 916.

38. Nikitovitch-Winer, M.B. and Everett, J.W. 1959
     Histocytologic Changes in Grafts of Rat Pituitary in
     the Kidney and Upon Retransplantation Under the
     Diencephalon.
     Endocrin. 65: 357.

39. Paget, G.E. and Eccleston, E.   1959
     Aldehyde Thionine--A Stain Having Similar Properties
     to Aldehyde Fuchsin.
     Stain. Tech. 34: 223.

40. Paget, G.E. and Eccleston, E.   1960
     Simultaneous Specific Demonstration of Thyrotroph,
     Gonadotroph and Acidophil Cells in the Anterior
     Hypophysis.
     Stain. Tech. 35: 119.

41. Pearse, A.G.E.   1949
     The Cytochemical Demonstration of Gonadotropic Hormone
     in the Human Anterior Hypophysis.
     J. Path. and Bact. 61: 195.

42. Pearse, A.G.E.   1950
    Differential Stain for Human and Animal Anterior
    Hypophysis.
    Stain. Tech. 25: 95.

43. Pearse, A.G.E.   1952
    Observations on the Localization, Nature, and Chemical
    Constitution of Some Components of the Anterior Hypophysis.
    J. Path. and Bact. 64: 791.

44. Pearse, A.G.E.   1952
    The Cytochemistry and Cytology of the Normal Anterior
    Hypophysis Investigated by the Trichrome-Periodic Acid
    Schiff Methods.
    J. Path. and Bact. 64: 811.

45. Perry and Lochhead   1939
    Histological Technique for Pituitary Gland of the Mouse.
    Bull: Int. Assn. of Med. Museums. 19: 101.

46. Purves, H.D.   1961
    Hypophyseal Morphology.
    In Sex and Internal Secretions, 3rd. ed., Young, W.C., Ed.
    p. 161, Williams and Wilkins Co., Baltimore.

47. Purves, H.D. and Griesbach, W.E.   1951
    The Site of Thyrotropin and Gonadotropin Production in
    the Rat Pituitary Studied by McManus-Hotchkiss Staining
    For Glycogen.
    Endocrin. 49: 244.

48. Purves, H.D. and Griesbach, W.E.   1951
    Specific Staining of the Thyrotrophic Cells of the
    Rat Pituitary by the Gomori Stain.
    Endocrin. 49: 427.

49. Purves, H.D. and Griesbach, W.E.   1954
    The Site of Follicle Stimulating and Luteinizing
    Hormone Production in the Rat Pituitary.
    Endocrin. 55: 785.

50. Rennels, E.G.   1957
    Two Tinctorial Types of Gonadotrophic Cells in the
    Rat Hypophysis.
    Ztschr. Zellforsch. 45: 464.

51. Rennels, E.G.   1962
    An Electron Microscope Study of Pituitary Autograft
    Cells in the Rat.
    Endocrin. 71: 713.

52. Sanders, A.E. and Rennels, E.G.   1959
    Evidence on the Cellular Source of Luteotropin Derived
    From a Study of Rat Pituitary Autografts.
    Ztschr. Zellforsch. 49: 263.

53. Severinghaus, A.E.   1939
    Anterior Hypophyseal Cytology in Relation to the
    Reproductive Hormones.
    In Sex and Internal Secretions, 2nd. ed., Allen,
    Danforth and Doisey, Eds., p. 1045. Williams and Wilkins
    Company, Baltimore.

54. Shanklin, W.M., Nassar, T.K., and Issidorides, M.   1959
    Luxol Fast Blue as a Selective Stain for Alpha Cells
    in the Human Pituitary.
    Stain. Tech. 34: 55.

55. Siperstein, E., Nichols, G., Griesbach, W. and
    Charkoff, I.   1954
    Cytological Changes in the Rat Anterior Pituitary
    Gland from Birth to Maturity.
    Anat. Rec. 118: 593.

56. Siperstein, E.R. and Greer, M.A.   1956
    Observations on the Morphology and Histochemistry
    of the Mouse Pituitary Implanted in the Anterior Eye
    Chamber.
    J. Nat. Canc. Inst. 17: 569.

57. Smith, P.   1961
    Postponed Homotransplants of the Hypophysis into the
    Region of the Median Eminence in Hypophysectomized
    Male Rats.
    Endocrin. 68: 130.

58. Smith, P.E. and Mac Dowell, E.C.   1930
    An hereditary Anterior Pituitary Deficiency in the Mouse.
    Anat. Rec. 46: 249.

59. Thomas, F.   1938
    Technic for Hypophysectomy of the Mouse.
    Endocrin. 23: 99.

60. Wilson, W.D. and Ezrin, C.   1954
    Three Types of Chromophil Cells of the Adenohypophysis.
    Amer. J. Path. 30: 891.

61. Wolfe, J.M.   1949
    Cytochemical Studies of the Anterior Hypophyses of
    Rats receiving Estrogen.
    Amer. J. Anat. 85: 309.

62. Wolfe, J.M., Kirtz, M.M., and Loeb, L.   1940
    The Cellular Constitution of Transplants of the Anterior
    Hypophysis of Inbred Strains of Mice.
    Amer. J. Cancer 38: 239.

63. Yamada, K., Sano, M., and Ito, T.   1957
    A Postnatal Histogenetic Study of the Anterior Pituitary
    of the Mouse.
    Folia. Anat. Jap. 30: 177.

PHOTOMICROGRAPHS

FIGURE 1. Section of an ovary from a normal control mouse with no pituitary transplant. Approximately three generations of corpora lutea (L) are seen. Follicles (F) in different stages of development are present. H. & E. Stain. 93x.

FIGURE 2. Section of an ovary from a mouse that bore a pituitary transplant in the subcutaneous space for 1 month. The corpora lutea (L) are increased in size over those of the control ovary and corpora lutea cells are larger than control luteal cells. Approximately two generations of corpora lutea are recognized and their total number is increased over that of the control overy. A few small antral follicles (F) are seen in the ovary of the transplant-bearing mouse. H. & E. Stain. 93x.
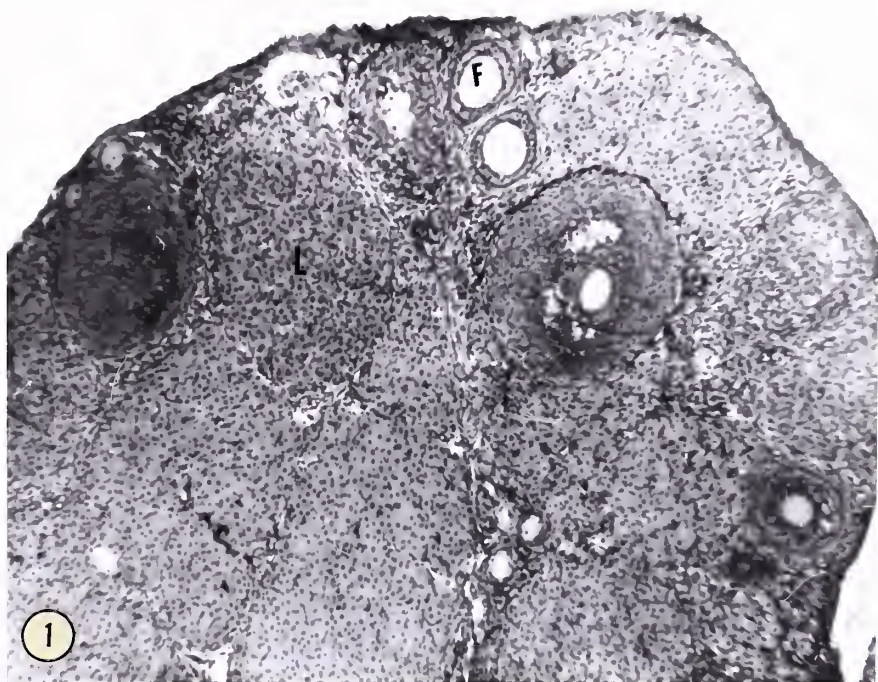


FIGURE 3. Mammary gland (3rd. gland on left side) from
female mouse with no pituitary transplant. This gland
shows minimal alveolar and ductal development and the
stage of development rates 1 on a scale from 0 to 4.
4.6x.

FIGURE 4. Mammary gland (2nd. gland on right side) from
female mouse with a pituitary gland transplanted sub-
cutaneously for 4 days on the right side. This gland
shows a marked increase in alveolar and ductal development.
The stage of development was rated at 2. 4.6x.

FIGURE 5. Mammary gland (3rd. gland on right) from female
mouse with pituitary glands transplanted subcutaneously for
7 days on both the right and left sides. Alveolar and ductal
development are pronounced. The pituitary graft was removed
from the oval area at the right of the mammary gland, and
a local intense stimulation of the gland is seen in the
area where the graft resided. Immediately around the graft
the mammary gland shows a stage of development rated at 3,
while at the periphery of the gland, the stage of development
is rated at 1✗.   4.6x.

FIGURE 6. Mammary gland (3rd. gland on right) from a
female mouse with one pituitary gland transplanted for
14 days on each side. The marked alveolar and ductal
development is rated at 3 with areas of 2✗.   4.6x.

5

6

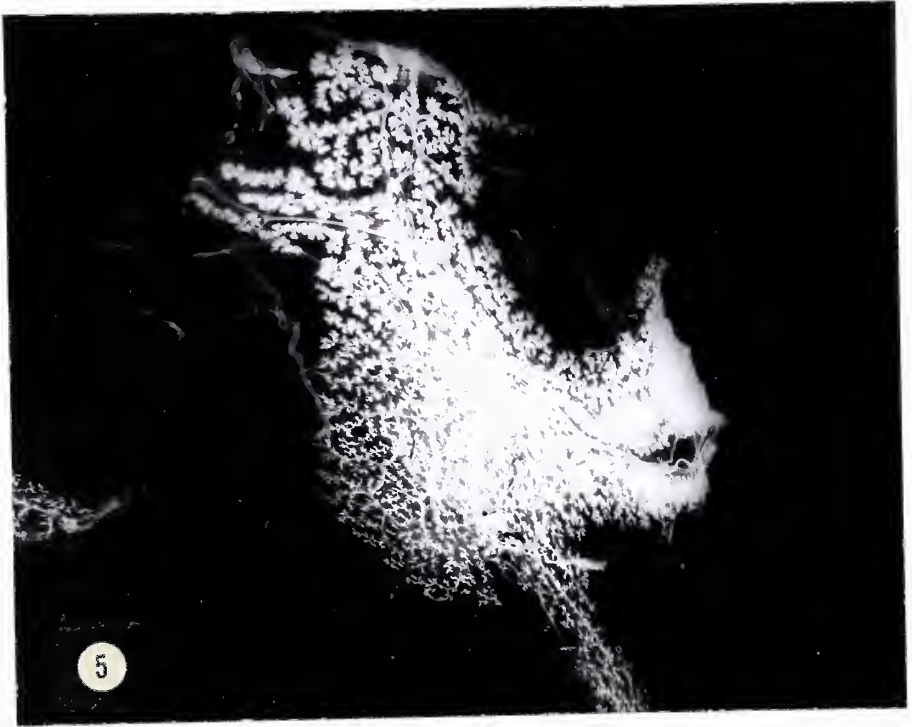

FIGURE 7. Mammary gland (3rd. gland on right) from female
mouse with one pituitary gland transplanted for 30 days on
each side. Intense alveolar and ductal development, rated
at 3 with areas of 2$\neq$, are noted. Milk or milk-like substance
was seen in the ducts at autopsy.   4.6x.

FIGURE 8. Mammary gland (2nd. gland on right) from an
ovariectomized mouse with a pituitary transplant for 30
days on the right side. The mammary gland is atrophic
with little or no alveolar development. This gland
rated 1-.   4.6x

7

8
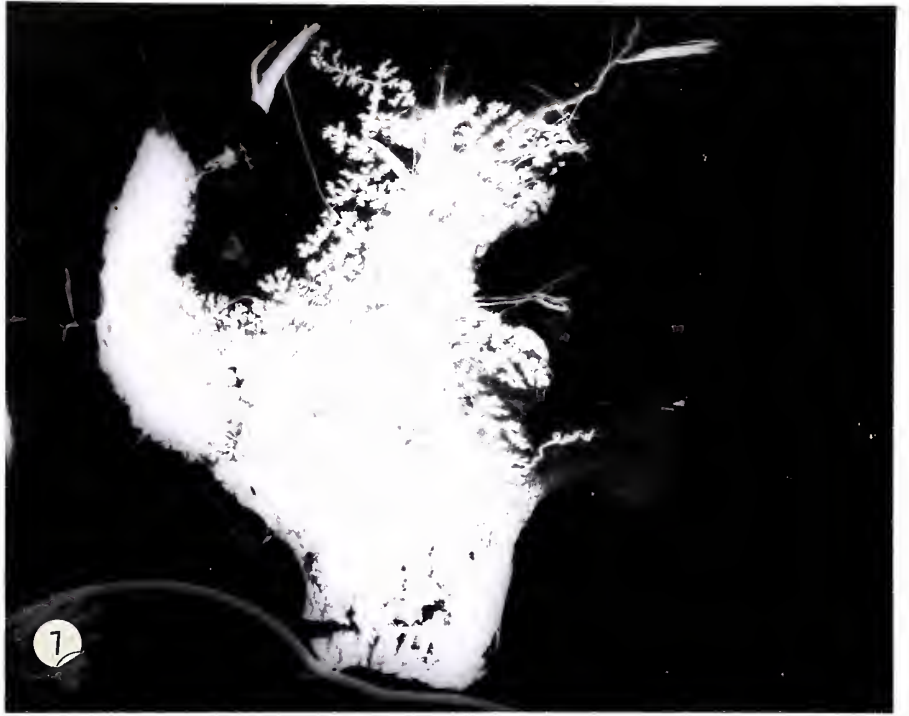

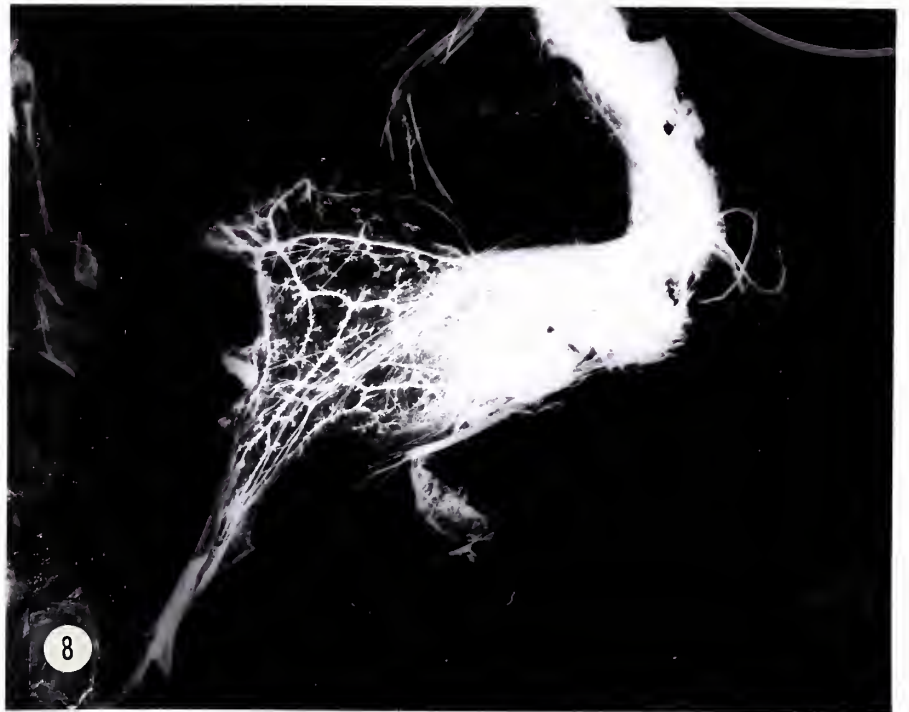

FIGURE 9. Mammary gland (3rd. gland on right) from a
hypophysectomized female mouse with a pituitary gland
transplanted for 30 days on the right side. Extreme
atrophy of the mammary gland, rated at 0, indicates that
the graft had no mammatrophic effect.   4.6x

FIGURE 10. Mammary gland (3rd. gland on right) from a
female mouse that had a pituitary gland transplanted for
30 days and that received estrogen injections for the same
period. Intense stimulation of the gland is noted,
rated at 2/.   4.6x

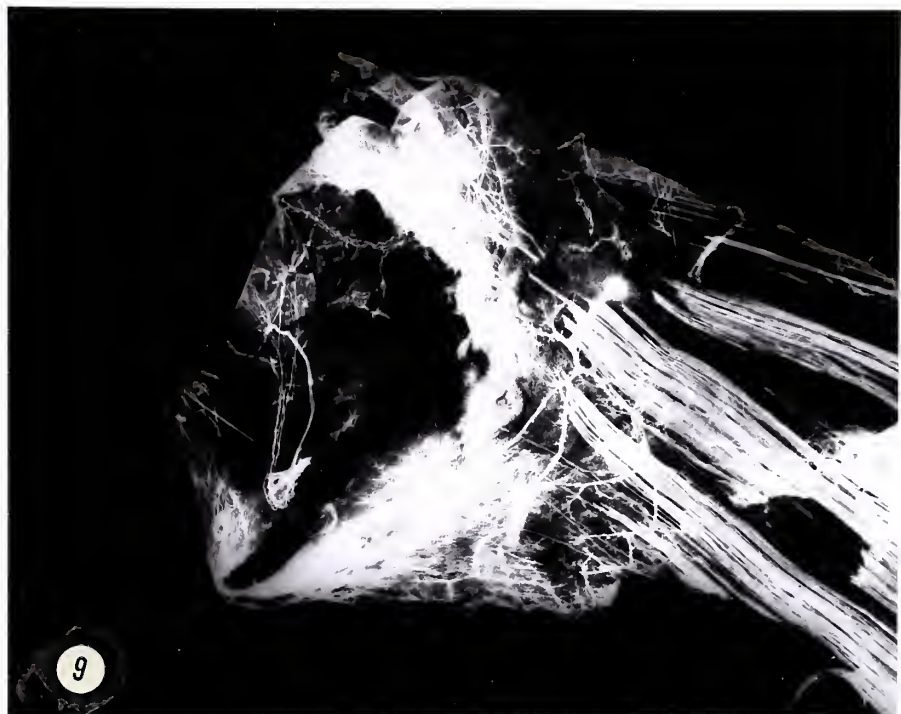

FIGURE 11. Mammary gland (2nd. gland on right) from a
female mouse with a pituitary gland transplanted for
60 days on the right side. Extensive mammary development,
rated at 2≠ with areas of 3, and milk-filled ducts are
noted. 4.6x

FIGURE 12. Section from subcutaneous pituitary graft 24
hours after transplantation. A massive central infarct (I)
occupies the central portion of the graft with degenerating
cells and a heavy inflammatory response. H. & E. Stain.
93x
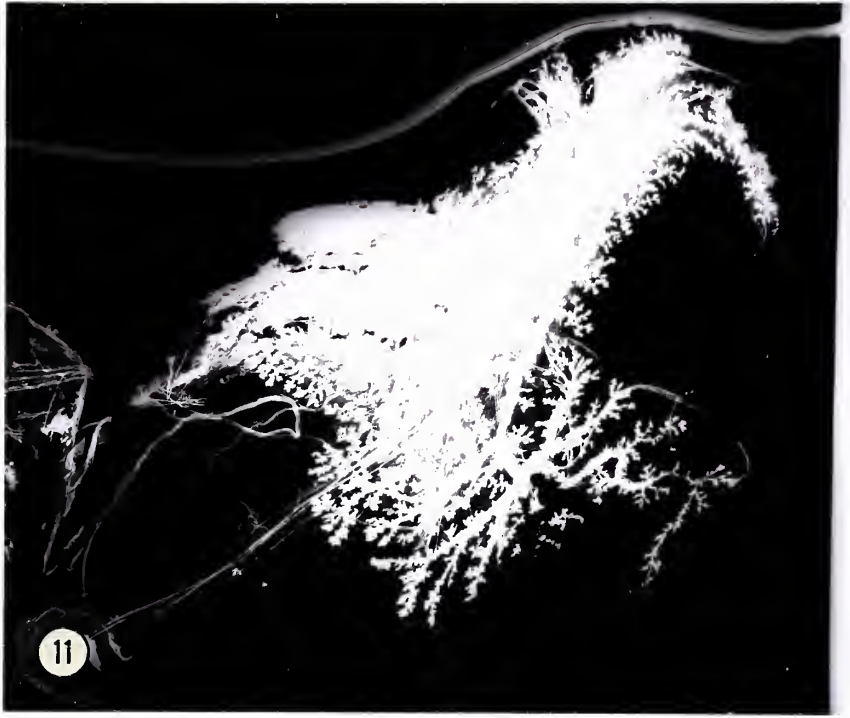

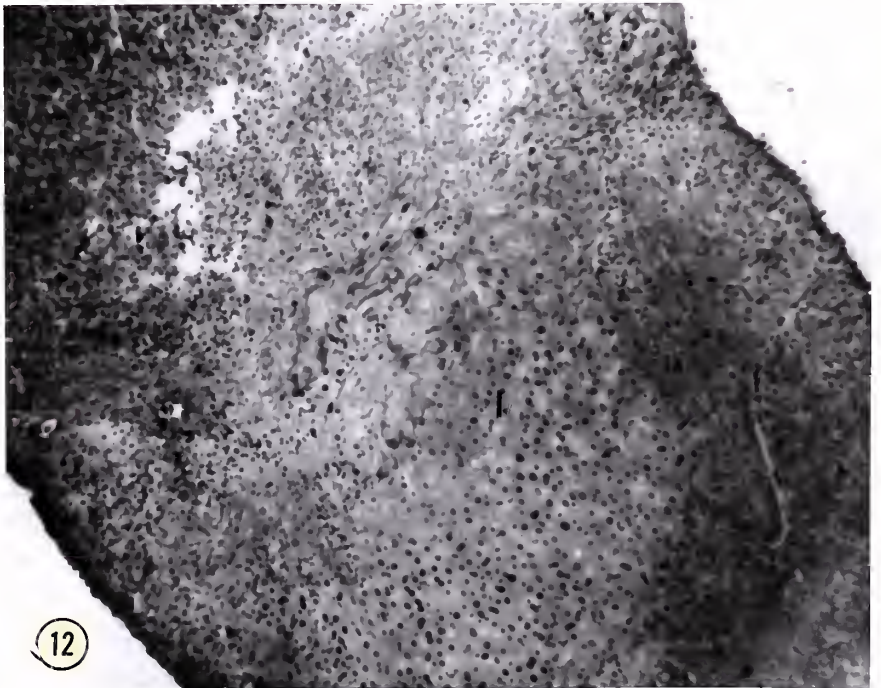

FIGURE 13. Higher power view of Figure 12 showing the layer of 3-4 normal-appearing pituitary cells at the outer margin of the graft. This layer of intact cells (I) contains acidophiles (A) that are normal in appearance. Toward the central regions of the graft, nuclei (N) are pyknotic and cell borders are indistinct. H. & E. Stain.   880x

FIGURE 14. Section from subcutaneous pituitary graft 4 days after transplantation. A layer of normal-appearing pituitary cells (P) surround an area of necrosis (N) and engorgement with erythrocytes (E). PAS-Luxol Fast Blue Stain.   235x
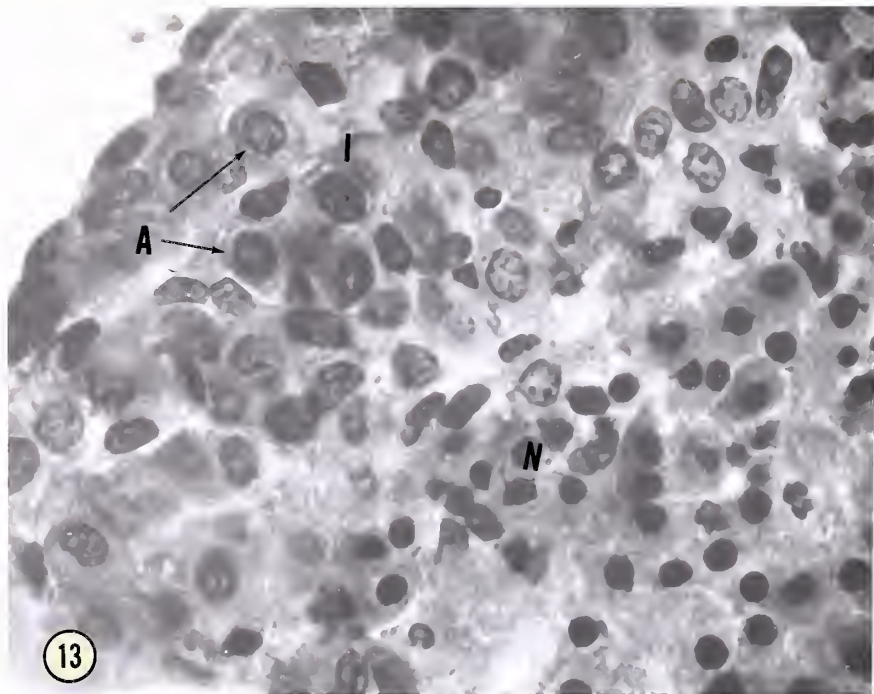

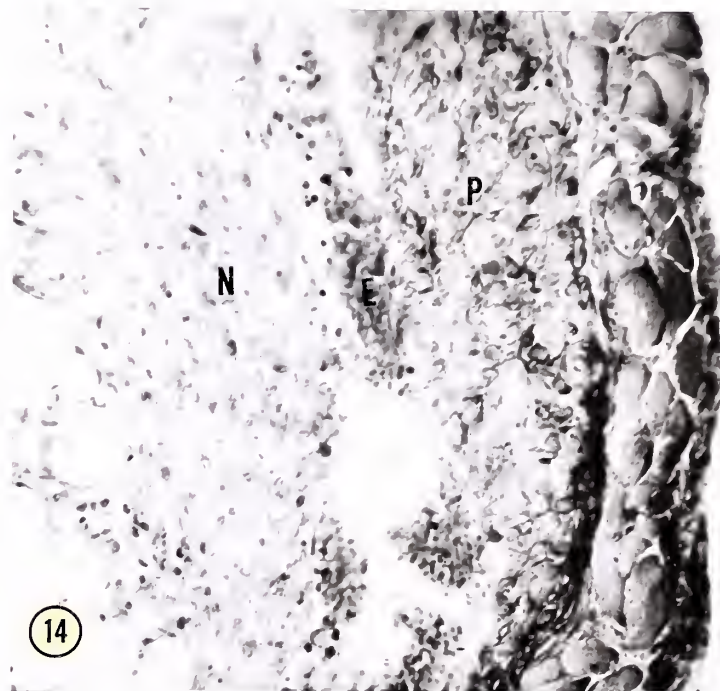

FIGURE 15. Same graft as Figure 14 showing numerous
basophiles (B) staining with PAS and numerous Acido-
philes (A) staining with LFB. Vascular spaces are
evident in the section.   880x

FIGURE 16. Same graft as Figure 14. Round cells with
clear cytoplasm are acidophiles (A) and the angular cells
with coarse clumped PAS material are basophiles (B).
2275x
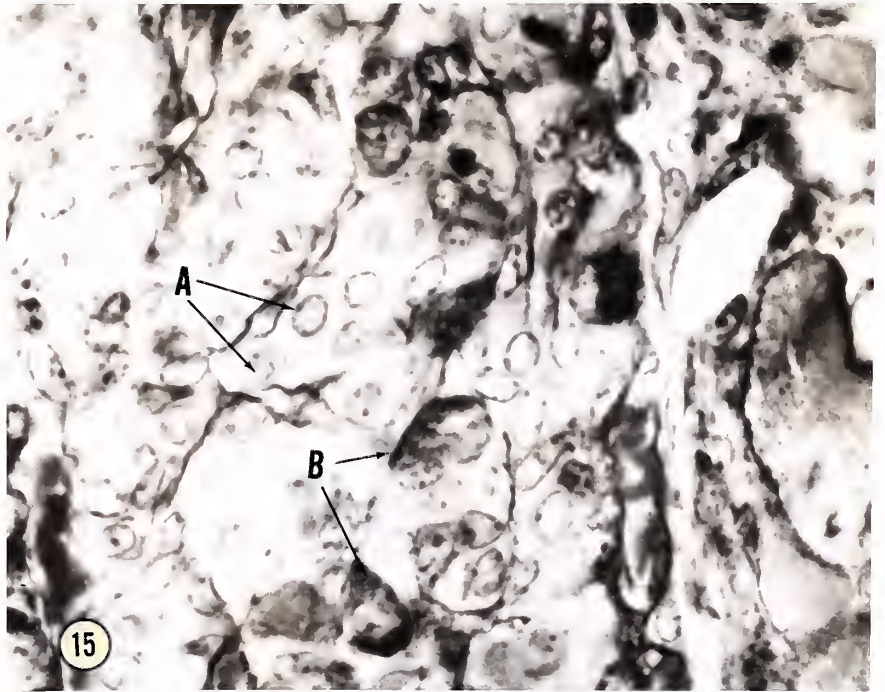

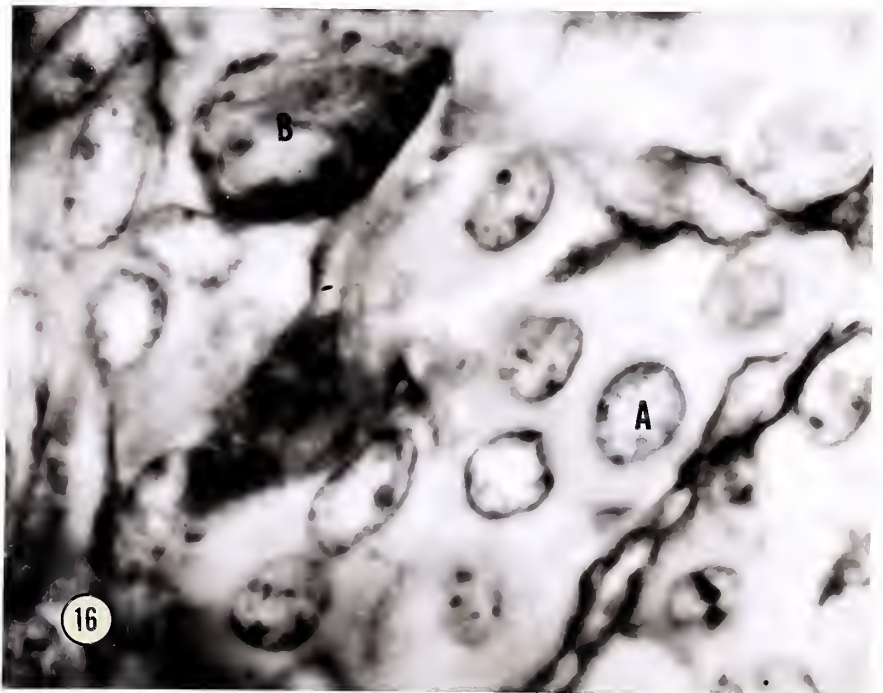


FIGURE 17. Section from subcutaneous graft of a pituitary
gland 7 days after transplantation. An intraglandular
cleft (C) is evident. The layer of normal pituitary
cells occupies the area to the right of the cleft and
contains many basophiles and acidophiles. The inflammatory
response is diminished and fibroblastic proliferation
invades the necrotic portions of the graft. PAS-LFB
Stain. 235x

FIGURE 18. Same graft as Figure 17 showing intraglandular
cleft (C) and many moderately stained basophiles (B) and
numerous intensely stained acidophiles (A). 880x

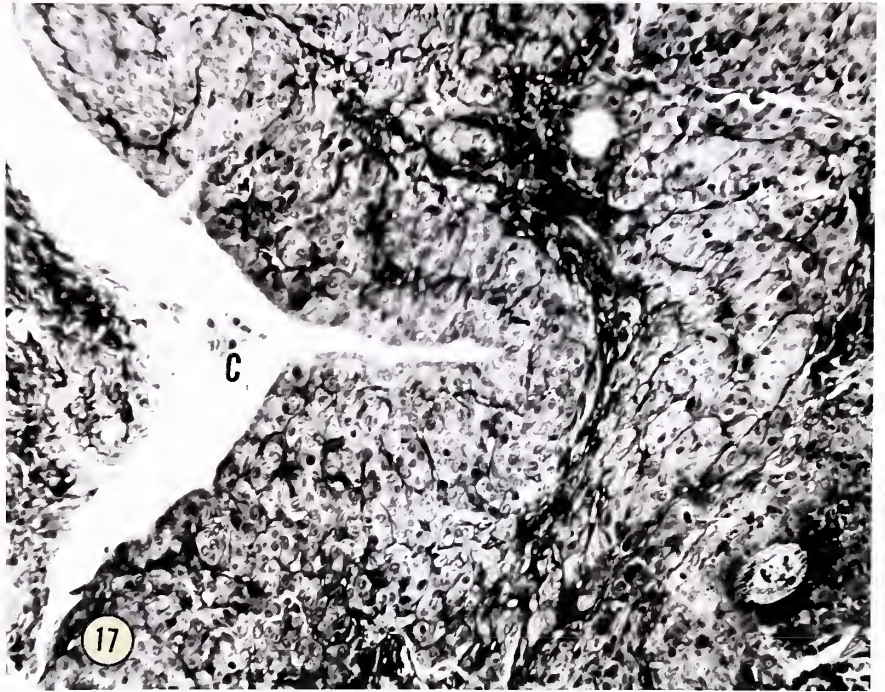

FIGURE 19. Same graft as Figure 17 showing acidophiles (A) and a basophile (B). The basophiles have a moderate amount of PAS positive material clumped in the cytoplasm. 2275x

FIGURE 20. Same graft as Figure 17 showing large size of pars intermedia (I) in transplanted pituitary graft. The intermedia cells are arranged in clusters and stain with varying intensity with PAS. PAS-LFB Stain. 235x
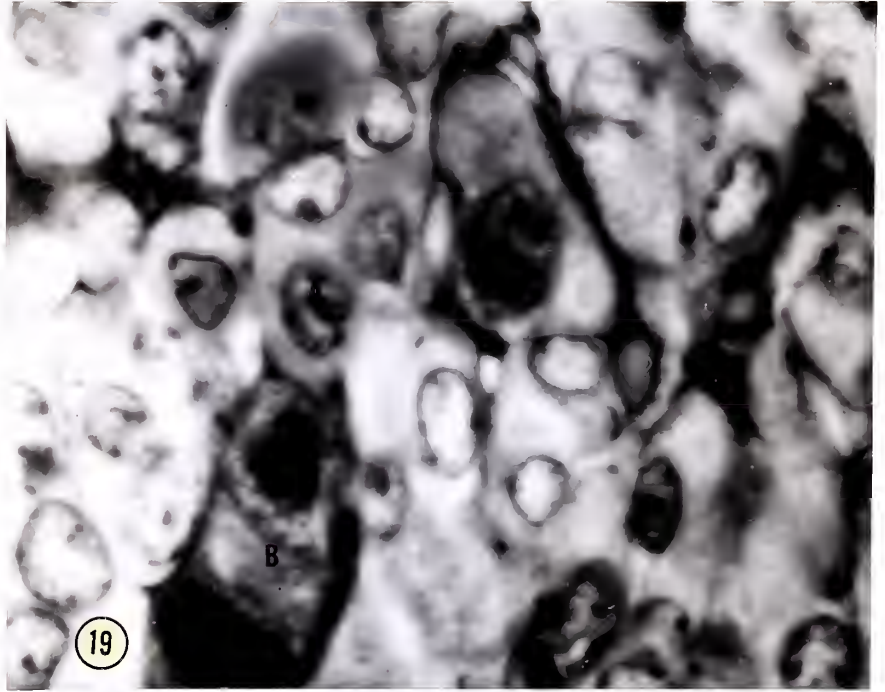

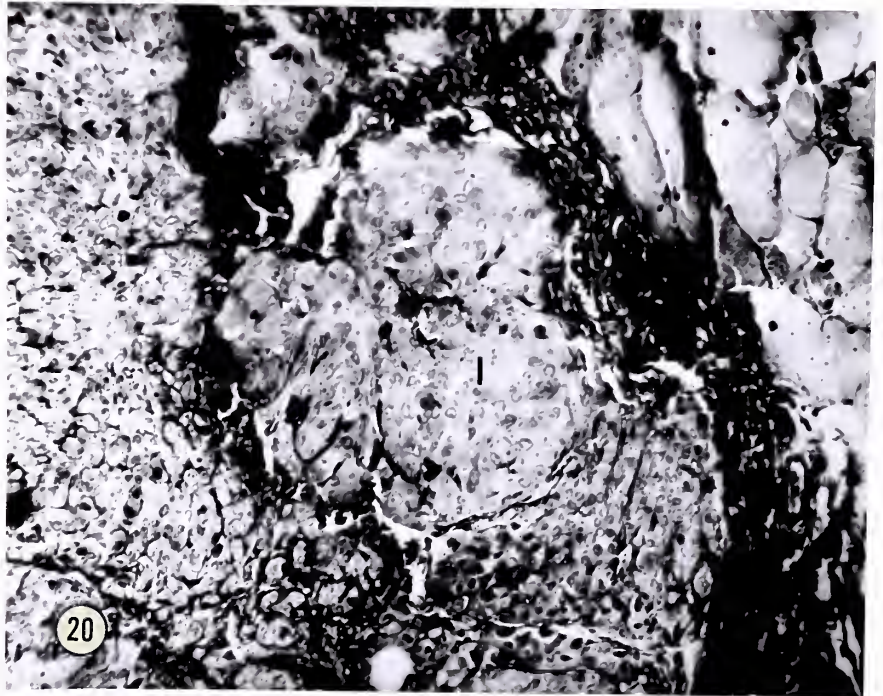


FIGURE 21. Higher power view of pars intermedia cells
from same graft as Figure 17. The cells stain lightly
and moderately darkly with PAS and the negative image
of the Golgi apparatus (G) is evident in many of these
cells.   2275x

FIGURE 22. Section from subcutaneous pituitary graft
14 days after transplantation. Resolution of the
necrotic central mass is essentially complete. Pituitary
graft cells are arranged in cords along sinusoids. Numerous
acidophiles (A) are seen. Moderate numbers of basophiles
are identified, but the PAS material is present in sparse
coarse granules that stain lightly. PAS-LFB Stain.
880x

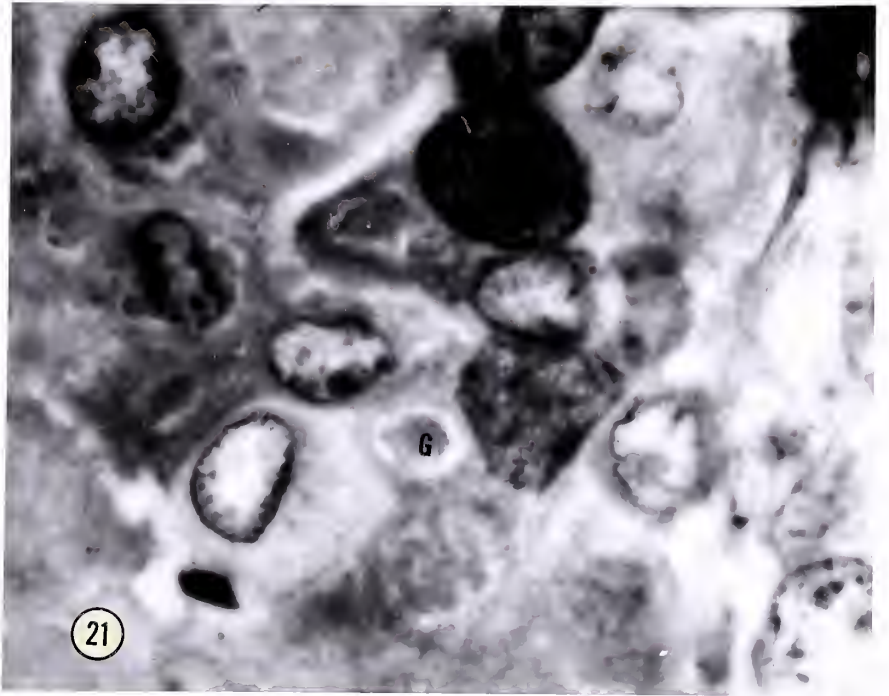

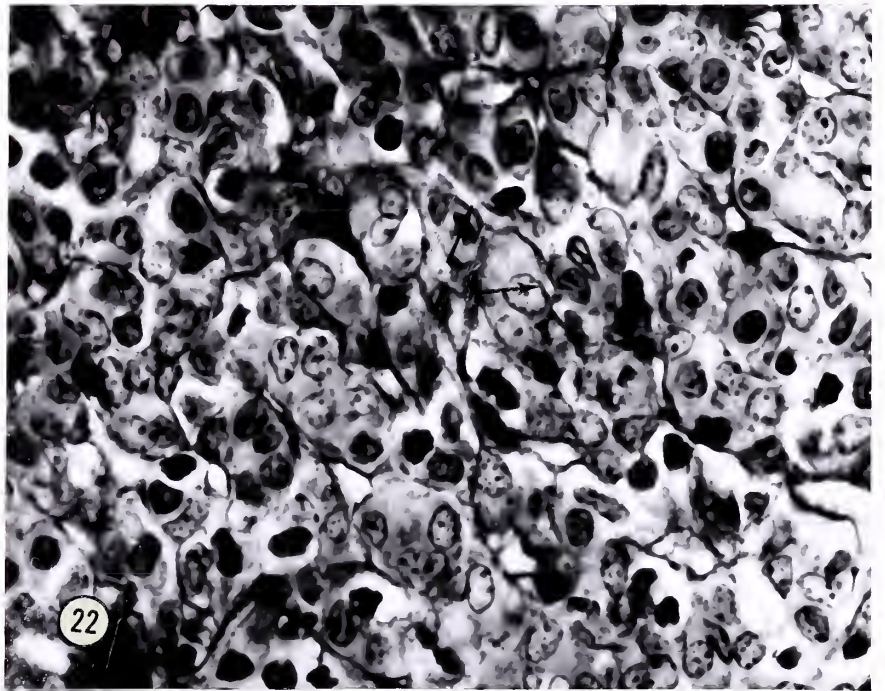

FIGURE 23. Same graft as Figure 22 showing the small, intensely stained acidophiles (A) and a lightly stained basophile (B). 2275x

FIGURE 24. Section from same pituitary graft as Figure 22 showing a greatly enlarged pars intermedia with cells arranged in whorls and clusters. 235x

23

24

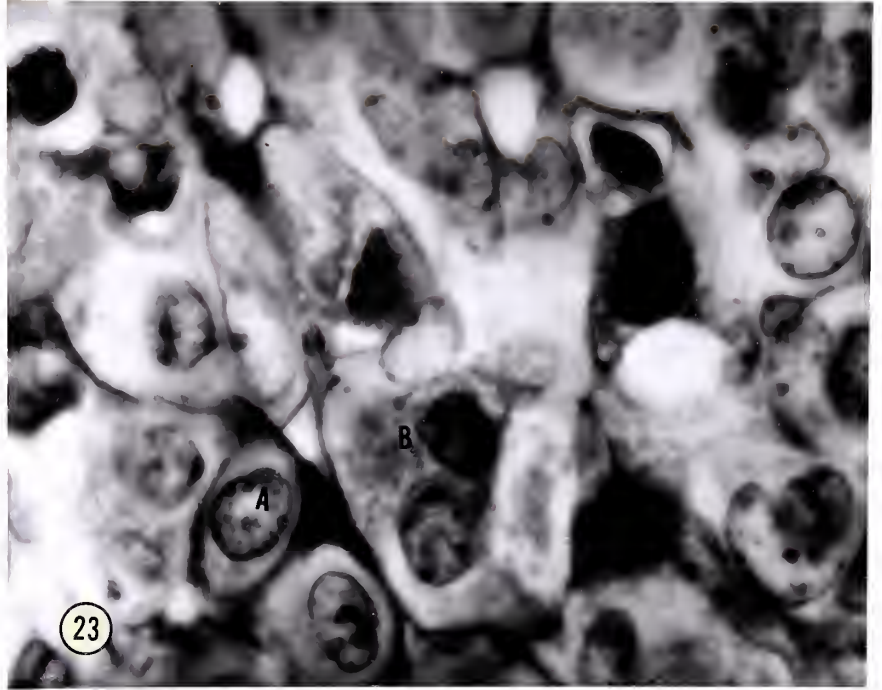

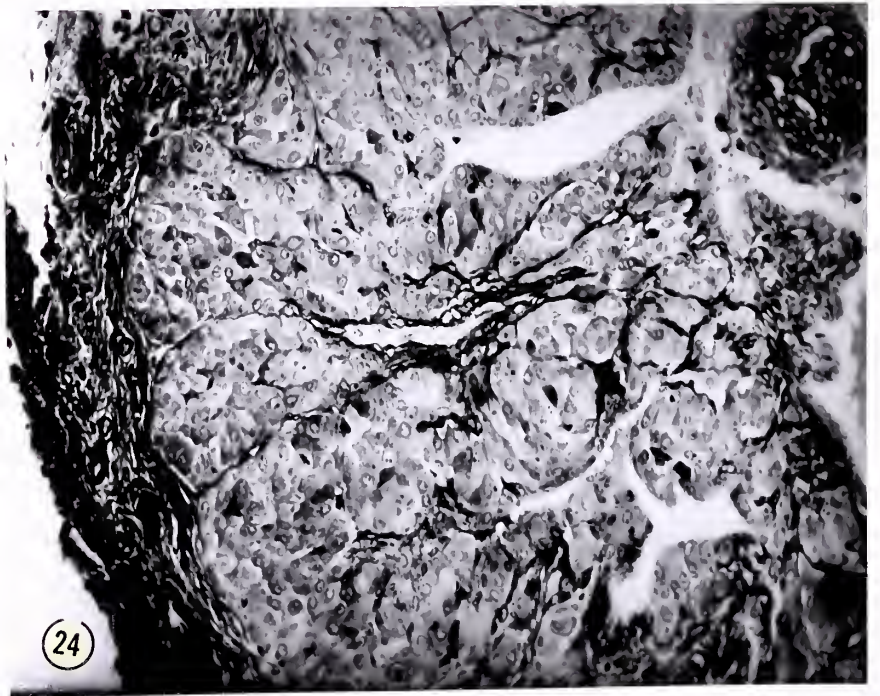

FIGURE 25. Enlarged view of Figure 24 showing light
and darkly PAS-stained pars intermedia cells.
2275x

FIGURE 26. Section from subcutaneous pituitary
graft 30 days after transplantation. The appearance
of the graft is similar to that at 14 days after trans-
plantation, except that basophiles are rare and stain
lightly with PAS. Acidophiles (A) are small, oval cells
that stain intensely and uniformly with LFB. PAS-LFB
Stain. 880x

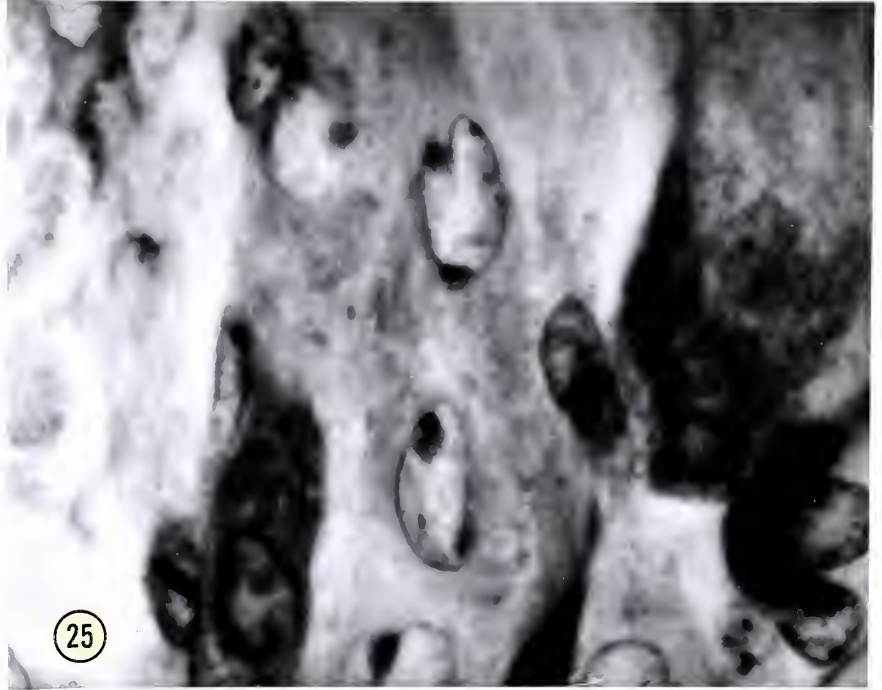

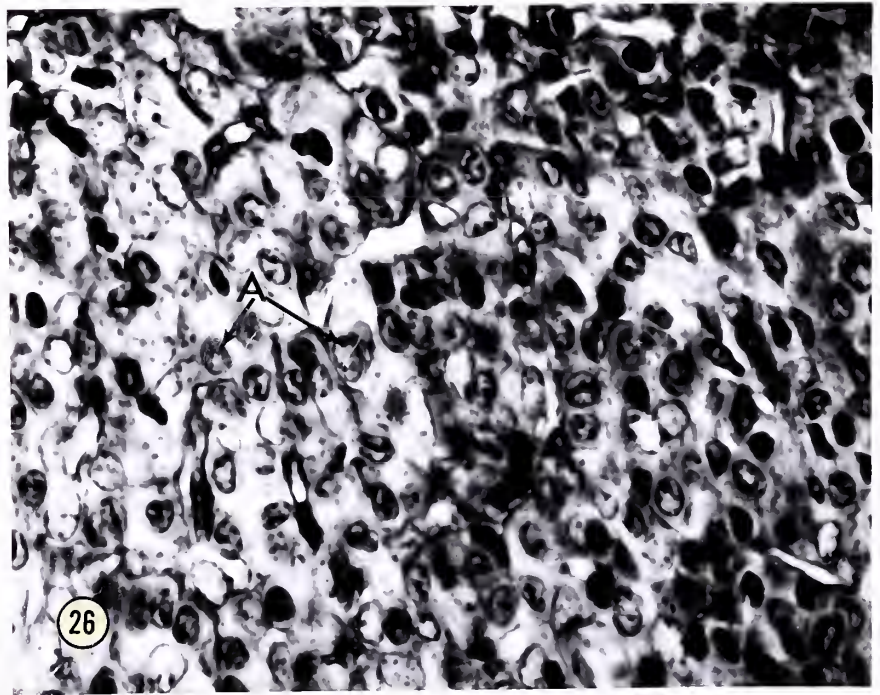

FIGURE 27. Enlarged view of graft in Figure 26 showing acidophiles (A). 2275x

FIGURE 28. Section from same pituitary graft as Figure 26 showing a greatly enlarged pars intermedia with cells arranged in clusters. Some stain lightly with PAS and others stain more intensely. 235x

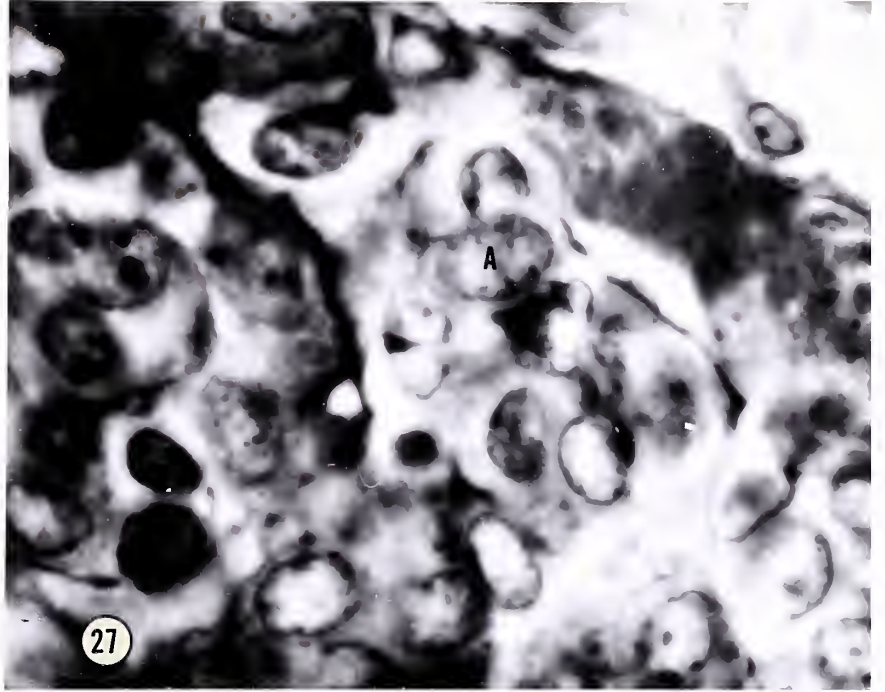

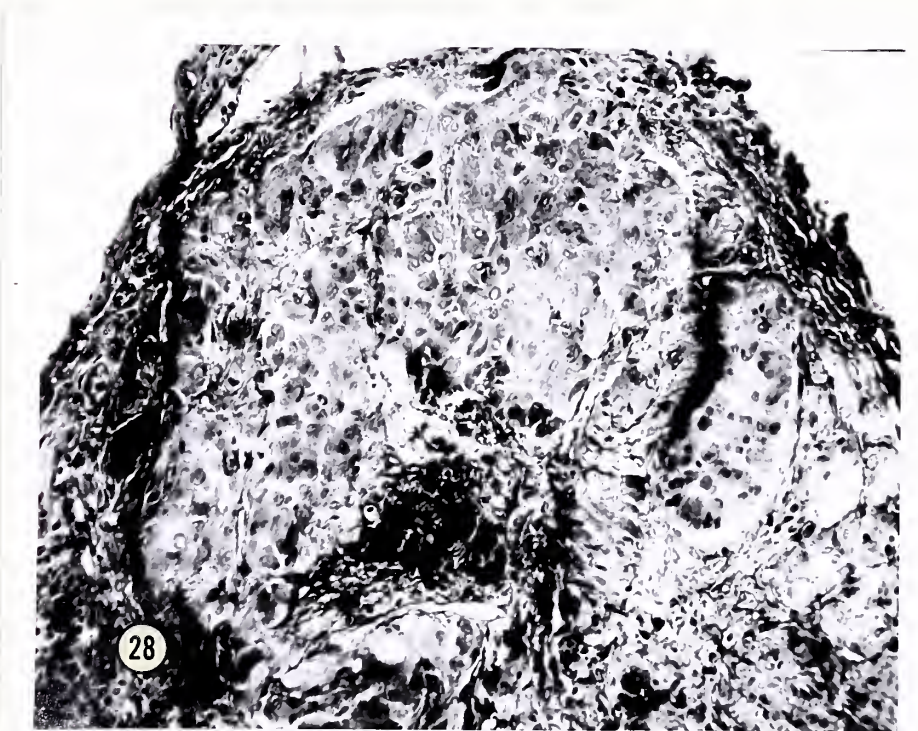

FIGURE 29. Section from subcutaneous pituitary graft in
a mouse that had been castrated and had received the graft
1 month previously. Numerous acidophiles (arrows) stain
intensely with LFB. Basophiles are too lightly stained
with PAS to be seen in this photograph. PAS-LFB Stain.
880x

FIGURE 30. Section from subcutaneous pituitary graft in
a mouse that had been hypophysectomized and had received
the graft 1 month previously. Moderate numbers of
acidophiles (arrows) stain with LFB, but basophiles
cannot be identified in this photograph. 880x

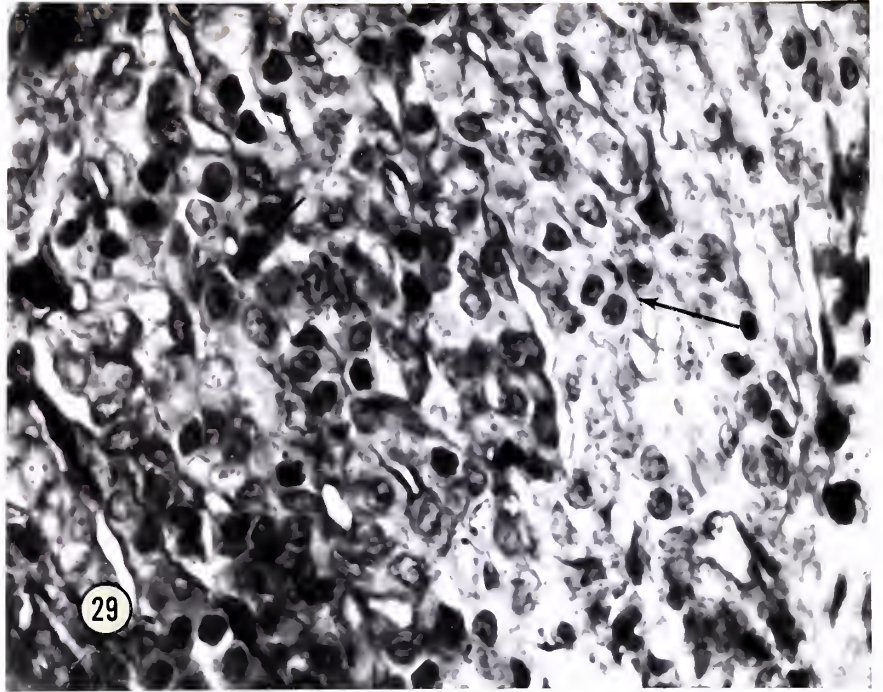

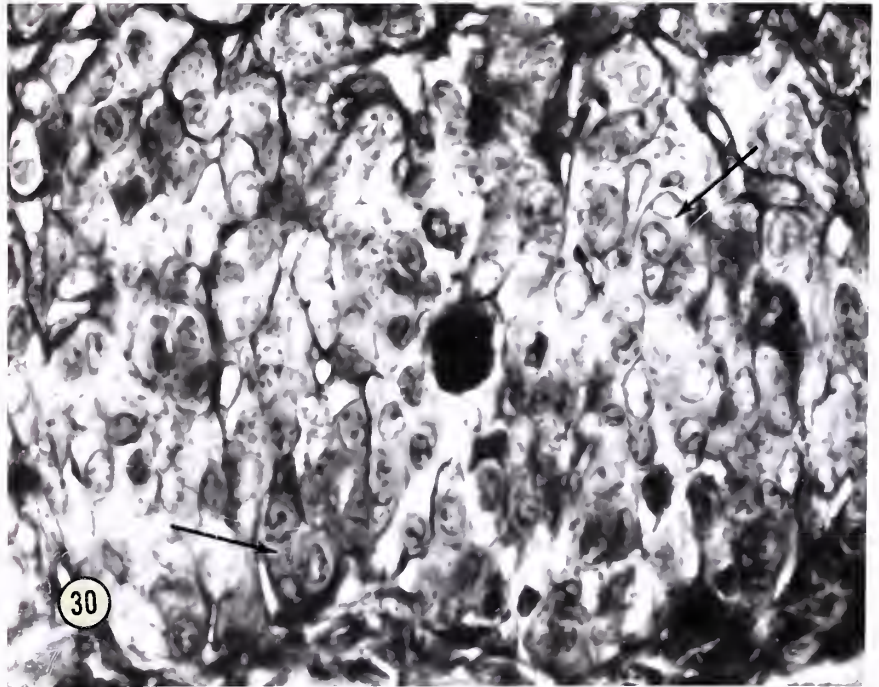

FIGURE 31. Section from subcutaneous pituitary graft in a
mouse which had been treated with estrogen for 1 month.
Acidophiles (arrows) are numerous and somewhat larger
than the acidophiles in grafts of intact host animals.
Basophiles cannot be identified. PAS-LFB Stain.
880x

FIGURE 32. Section from subcutaneous pituitary graft 60
days after transplantation. The appearance of the graft is
similar to that at 30 days after transplantation. Acido-
philes (arrows) are small and are moderate in number and
staining intensity. Basophiles are not identified.
PAS-LFB Stain.   880x

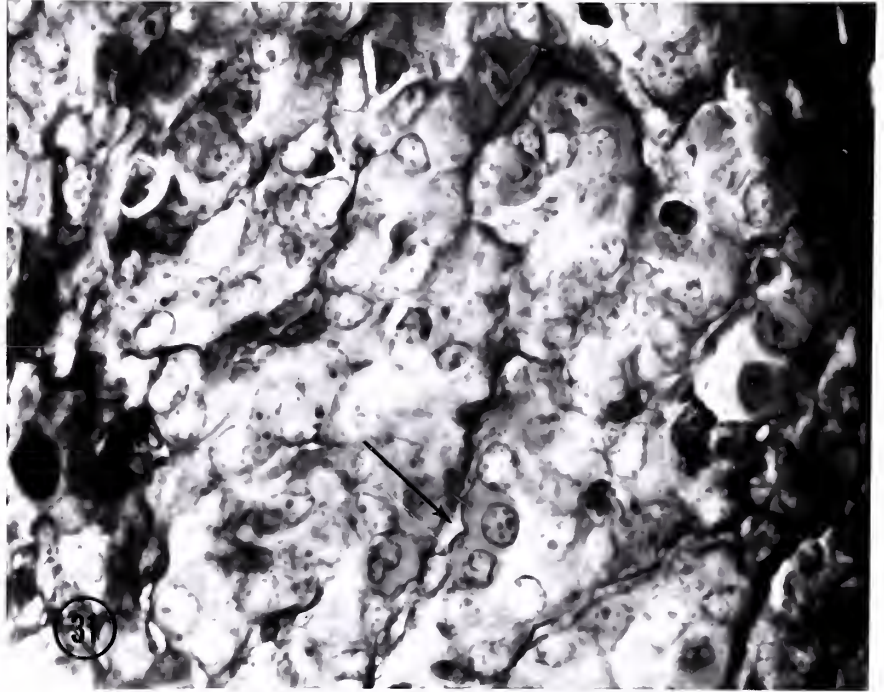

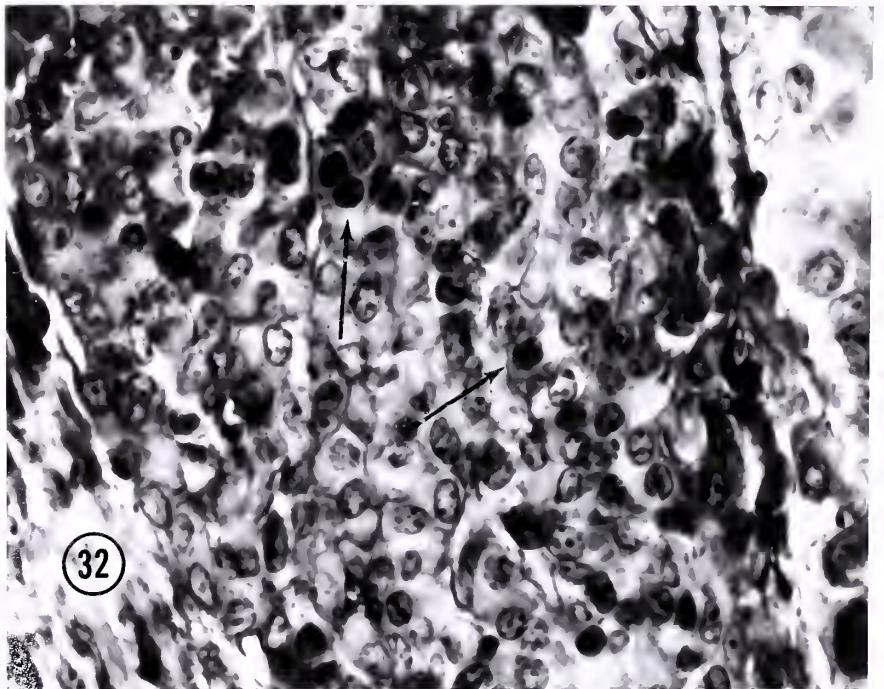

FIGURE 33. Enlarged view of graft in Figure 32 showing
acidophiles (arrows).   2275x

FIGURE 34. Section from same pituitary graft as Figure
32 showing pars intermedia cells. These cells stain in
varying intensity with PAS.   2275x

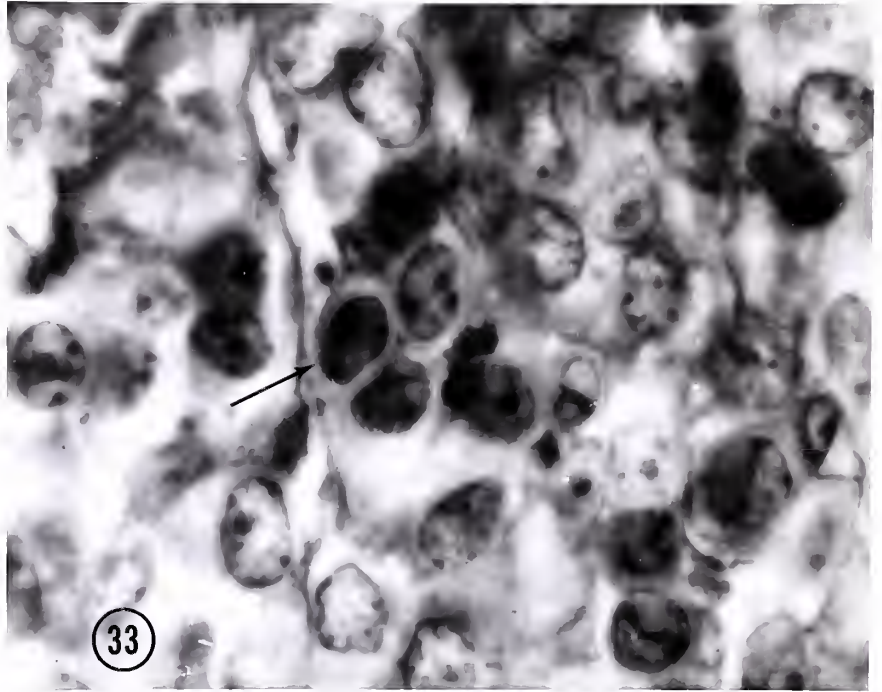

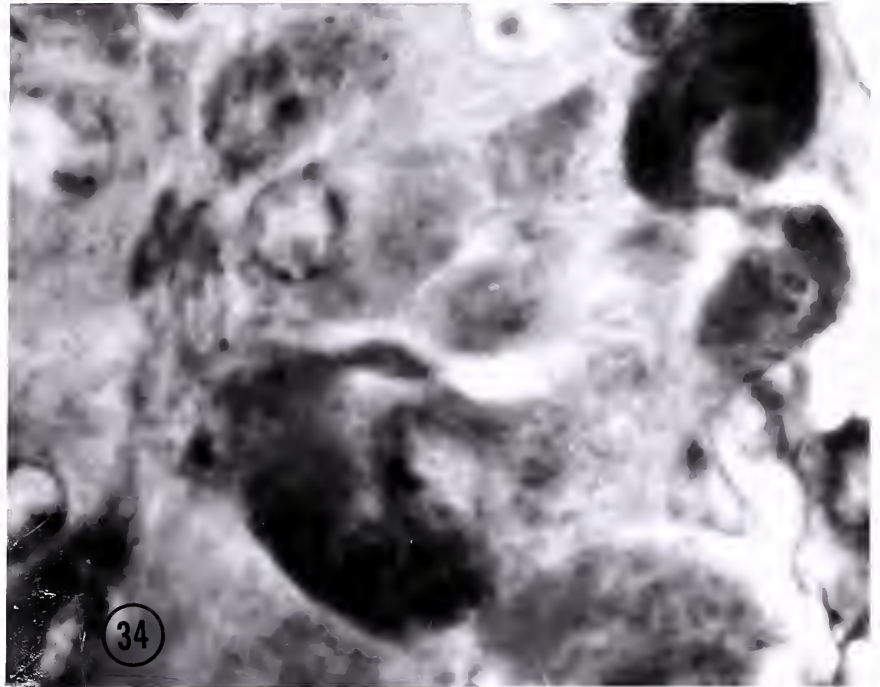

FIGURE 35. Frontal section through a normal male pituitary gland stained with PAS-LFB. The neural lobe (N), pars intermedia (I), and pars distalis (D) are indicated. The "sex zone" is the area of the pars distalis immediately below the intraglandular cleft (C) along the narrow isthmus connecting the two lateral lobes. PAS-LFB Stain.   93x

FIGURE 36. Section through the pituitary gland in Figure 35 showing the region of the "sex zone" with many basophiles (B) with intensely-stained PAS material in the cytoplasm. Acidophiles (A) are also numerous and intensely stained with LFB.   880x
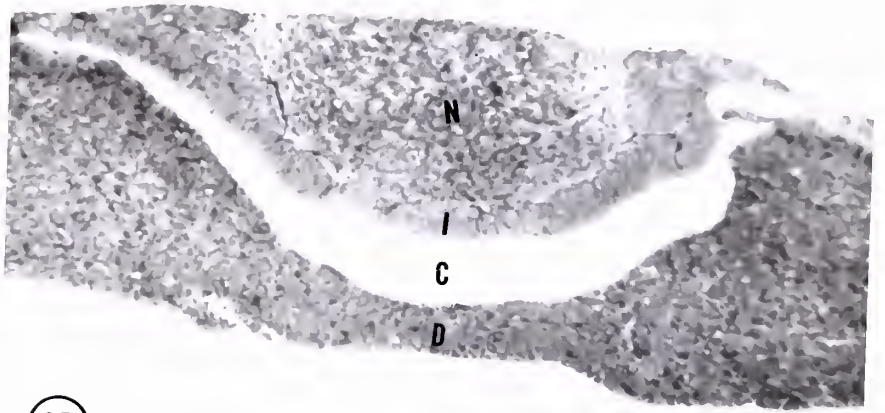


FIGURE 37. Section through the pituitary gland in Figure 35 seen in higher magnification showing the intensely stained acidophiles (A) and PAS-positive basophiles (B) in the region of the "sex zone."   2275x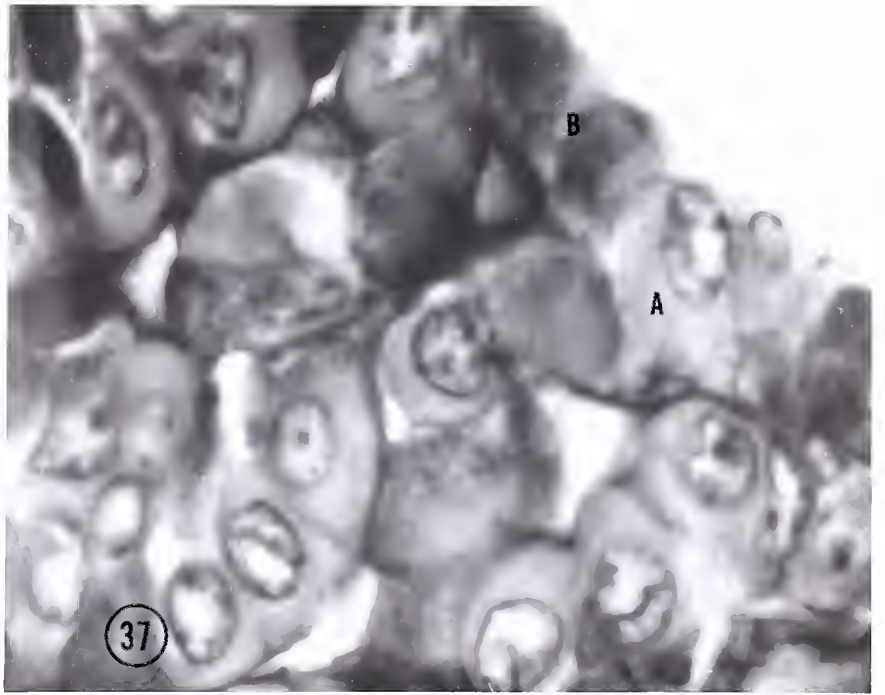 