



---

Volume 4 | Issue 1

Manuscript 1156

---

2018

## Hemimegalencephaly with prominent ipsilateral facial hypertrophy

Seraj SALEH Ajaj, Faisal Bentaleb, Jamal Elasfer, and Khawla Shlaibek

Follow this and additional works at: <https://mds.marshall.edu/mjm>

---

### Recommended Citation

Ajaj, Seraj SALEH; Bentaleb, Faisal; Elasfer, Jamal; and Shlaibek, Khawla (2018) "Hemimegalencephaly with prominent ipsilateral facial hypertrophy," *Marshall Journal of Medicine*: Vol. 4: Iss. 1, Article 6.

DOI: <http://dx.doi.org/10.18590/mjm.2018.vol4.iss1.6>

Available at: <https://mds.marshall.edu/mjm/vol4/iss1/6>

DOI: <http://dx.doi.org/10.18590/mjm.2018.vol4.iss1.6>

Author Footnote: Acknowledgments: The authors wish to thank the cooperating family members for the necessary medical data and photographs for publication.

Open Access | 

## References with DOI

1. Abdel Razek AA, Kandell AY, Elsorogy LG et al. Disorders of cortical formation: MR imaging features. *AJNR Am J Neuroradiol.* 2009;30(1):4-11. <https://doi.org/10.3174/ajnr.a1223>
2. Shorvon SD, Andermann F, Guerrini R. The causes of epilepsy, common and uncommon causes in adults and children. Cambridge Univ Press. 2011 ISBN:0521114470.
3. Kalifa GL, Chiron C, Sellier N et al. Hemimegalencephaly: MR imaging in five children. *Radiology.* 1987;165:29–33. <https://doi.org/10.1148/radiology.165.1.3628788>
4. Yagishita A, Arai N, Tamagawa K et al. Hemimegalencephaly: signal changes suggesting abnormal myelination on MRI. *Neuroradiology.* 1998;40:734–38. <https://doi.org/10.1007/s002340050674>
5. Flores-Sarnat L. Hemimegalencephaly. Part 1. Genetic, clinical, and imaging aspects. *J Child Neurol.* 2002;17:373–84. <https://doi.org/10.1177/088307380201700512>
6. Woo CL, Chuang SH, Becker LE et al. Radiologic-pathologic correlation in focal cortical dysplasia and hemimegalencephaly in 18 children. *Pediatr Neurol.* 2001;25:295–303. [https://doi.org/10.1016/s0887-8994\(01\)00318-6](https://doi.org/10.1016/s0887-8994(01)00318-6)
7. Takashima S, Chan F, Becker LE et al. Aberrant neuronal development in hemimegalencephaly: immunohistochemical and golgi studies. *Pediatr Neurol.* 1991;7:275–80. [https://doi.org/10.1016/0887-8994\(91\)90045-m](https://doi.org/10.1016/0887-8994(91)90045-m)
8. D'Agostino MD, Bastos A, Piras C et al. Posterior quadrantic dysplasia or hemi-hemimegalencephaly: a characteristic brain malformation. *Neurology.* 2004;62:2214–20. <https://doi.org/10.1212/01.wnl.0000130459.91445.91>
9. Barkovich AJ, Chuang SH. Unilateral megalencephaly: correlation of MR imaging and pathologic characteristics. *AJNR Am J Neuroradiol.* 1990;11:523–31.
10. Barkovich AJ, Kuzniecky RI. Neuroimaging of focal malformations of cortical development. *J Clin Neurophysiol.* 1996;13:481–94. <https://doi.org/10.1097/00004691-199611000-00003>
11. Dyke CG, Davidoff LM, Masson CB. Cerebral hemiatrophy with homolateral hypertrophy of the skull and sinuses. *Surg Gynecol Obstet.* 1933;57:588-600. <https://doi.org/10.1097/00005053-193406000-00037>
12. Connor B, Dragunow M. The role of neuronal growth factors in neurodegenerative disorders of the human brain. *Brain Res Brain Res Rev* 1998;27:1–39. [https://doi.org/10.1016/s0165-0173\(98\)00004-6](https://doi.org/10.1016/s0165-0173(98)00004-6)
13. Levi-Montalcini R. The nerve growth factor 35 years later. *Science.* 1987;237:1154–62. <https://doi.org/10.1126/science.3306916>
14. Antonelli A, Chiaretti A, Amendola T et al. Nerve growth factor and brain-derived neurotrophic factor in human paediatric hemimegalencephaly. *Neuropediatrics.* 2004;35:39–44. <https://doi.org/10.1055/s-2004-815790>
15. Aydingoz U, Emir S, Karh OK. Congenital infiltrating lipomatosis of the face with ipsilateral hemimegalencephaly. *Pediatr Radiol.* 2002;32:106– 109. <https://doi.org/10.1007/s00247-001-0614-2>
16. Macmillan AR, Oliver AJ, Reade PC. Regional Macrodontia and regional bony enlargement associated with congenital infiltrating lipomatosis of the face presenting as unilateral facial hyperplastic brief review

---

and case report. *Int J Oral Maxillofac Surg.* 1990;19(5):283– 286. [https://doi.org/10.1016/s0901-5027\(05\)80421-7](https://doi.org/10.1016/s0901-5027(05)80421-7)

17. Bataineh AB, Mansour MJ, Abalkhail A. Oral infiltrating lipomas. *Br J Oral Maxillofac Surg.* 1996;34:520–3. [https://doi.org/10.1016/s0266-4356\(96\)90249-1](https://doi.org/10.1016/s0266-4356(96)90249-1)

This case report is available in *Marshall Journal of Medicine*: <https://mds.marshall.edu/mjm/vol4/iss1/6>

## **Hemimegalencephaly with prominent ipsilateral facial hypertrophy**

Seraj Saleh Ajaj MBBCH<sup>1</sup>, Faisal Bentaleb MD<sup>2</sup>, Jamal Elasfer MD<sup>1</sup>, Khawla Shlaibek MBBCH<sup>1</sup>

### **Author Affiliations:**

1. Ali Omar Askar Hospital, Tripoli, Libya
2. Tripoli Medical Center, Tripoli, Libya

The authors have no financial disclosures to declare and no conflicts of interest to report.

### **Corresponding Author:**

Seraj Saleh Ajaj MBBCH  
Ali Omar Askar Hospital  
Tripoli, Libya  
Email: seraj.ajaj@yahoo.com

## **Abstract**

Hemimegalencephaly is an uncommon congenital malformation with unilateral enlargement of the hemicerebrum. Here we report a 1 month old male child who presented at our neurosurgery outpatient clinic with recurrent seizures and facial asymmetry. CT and MRI of the brain revealed diagnostic characteristic features of hemimegalencephaly associated with ipsilateral facial congenital infiltrating lipomatosis.

## **Keywords**

Hemimegalencephaly, Dyke-Davidoff-Masson syndrome, Nerve growth factor, Ventriculo-peritoneal shunt, intracranial pressure. Congenital-infiltrating lipomatosis

## **Introduction**

Hemimegalencephaly [HME] is a congenital disorder characterized by abnormal cortical formation with hamartomatous overgrowth in all or a part of a cerebral hemisphere. HME results from either increased proliferation or decreased apoptosis of developing neurons.<sup>1</sup> This disorder is a cryptogenic congenital disorder, does not have a recognized racial or gender predilection and accounts for only 0.2% of cases of childhood epilepsy.<sup>2</sup> Here we describe a 1 month old boy with features of HME and unilateral soft and bony facial hypertrophy due to congenital infiltrative lipomatosis.

## **Case report**

A 1 month old male child was born at 35 weeks of gestation by caesarian section. Birth weight was 3.300 kg and head circumference was 37 cm. He stayed in the neonatal intensive care unit (NICU) for 5 days and received anti-epileptic drugs due to neonatal convulsions. The anterior fontanel was soft upon physical examination and he was able to move all his limbs equally. Left side facial asymmetry was noticed (Figure 1 A, B, C, D, E). A computerized tomography (CT scan) and MRI of the brain were obtained which revealed left cerebral hemimegalencephaly, lateral ventricular dilatation (LVD) and contralateral displacement of the falx cerebri attachment (Figure 2 A, B, C).

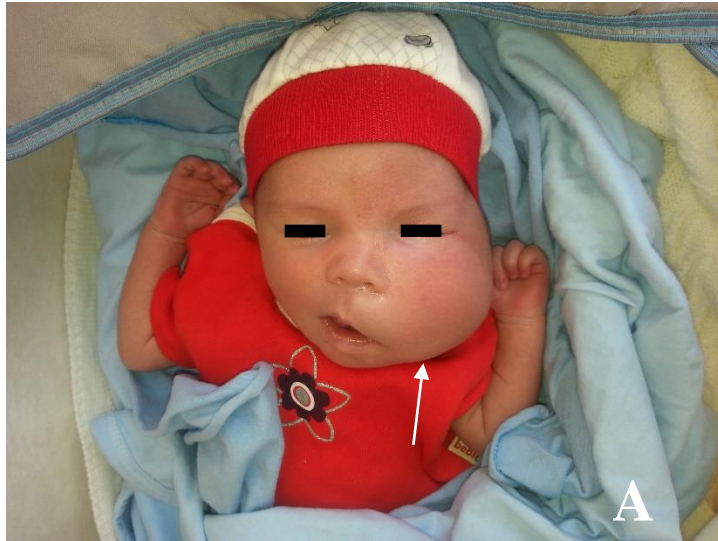

**Figure 1 A, B**  
asymmetrical  
enlargement of the left  
cheek of the patient  
causing gross facial  
deformity with significant  
disfigurement of the face

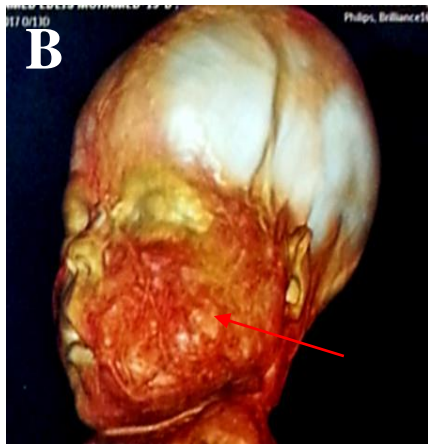

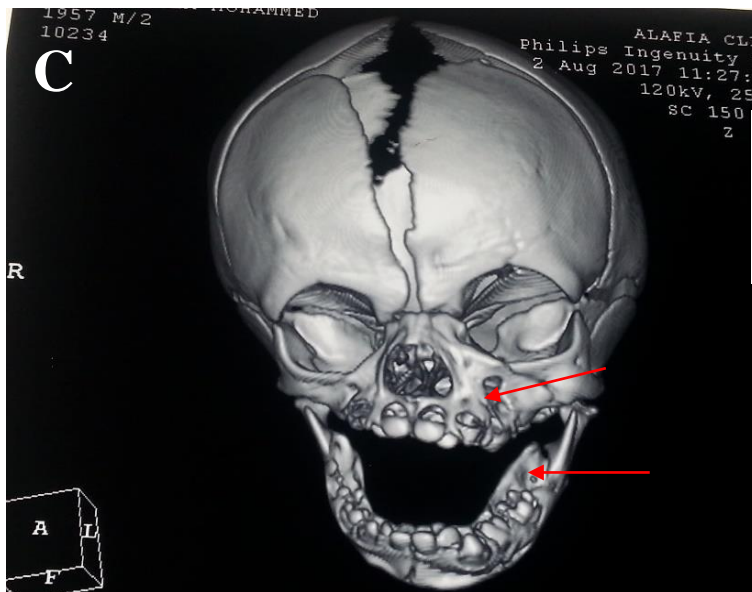

**Figure 1 C** 3D CT skull and soft tissue shows enlargement of the **left** mandible and maxilla [Red arrows]



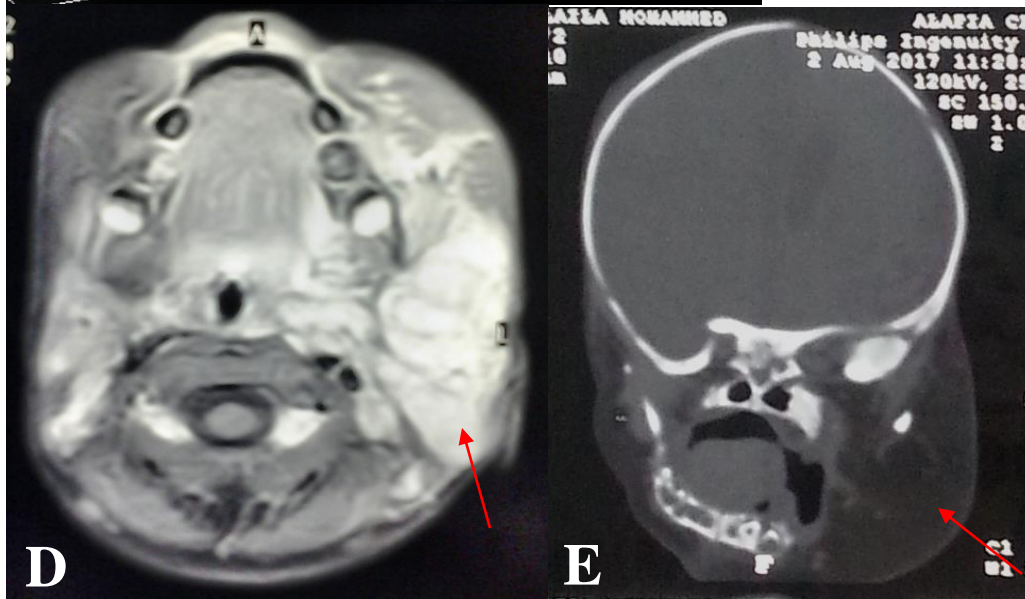

**Figure 1 D, E** (D) axial contrast MRI demonstrates an extensive, non-encapsulated left facial mass with fat signal located in the cheek (E) facial CT showing lipomatous infiltration of left side [Red arrows]



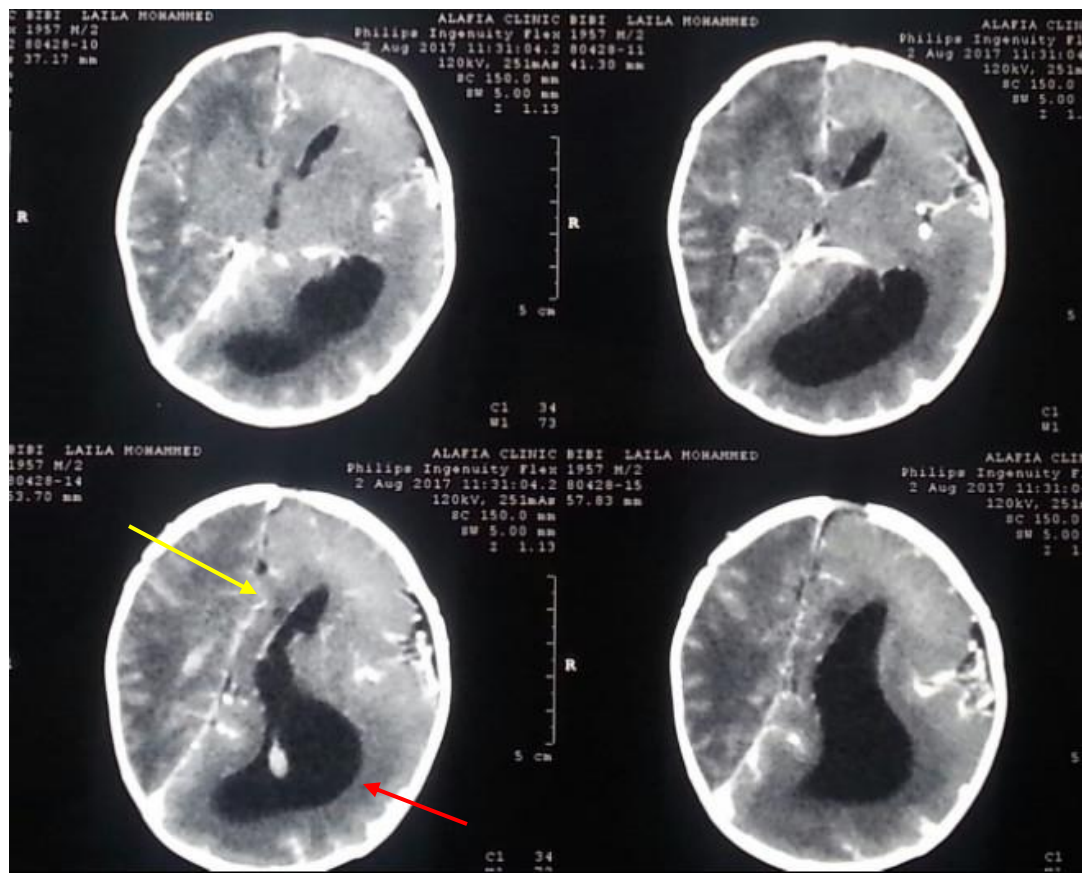

**Figure 2 [A]....**

Contrast CT scan of the brain showing left cerebral megalencephaly with lateral ventricular dilatation (LVD) [red arrow] and contralateral falx displacement (FD) [yellow arrow]





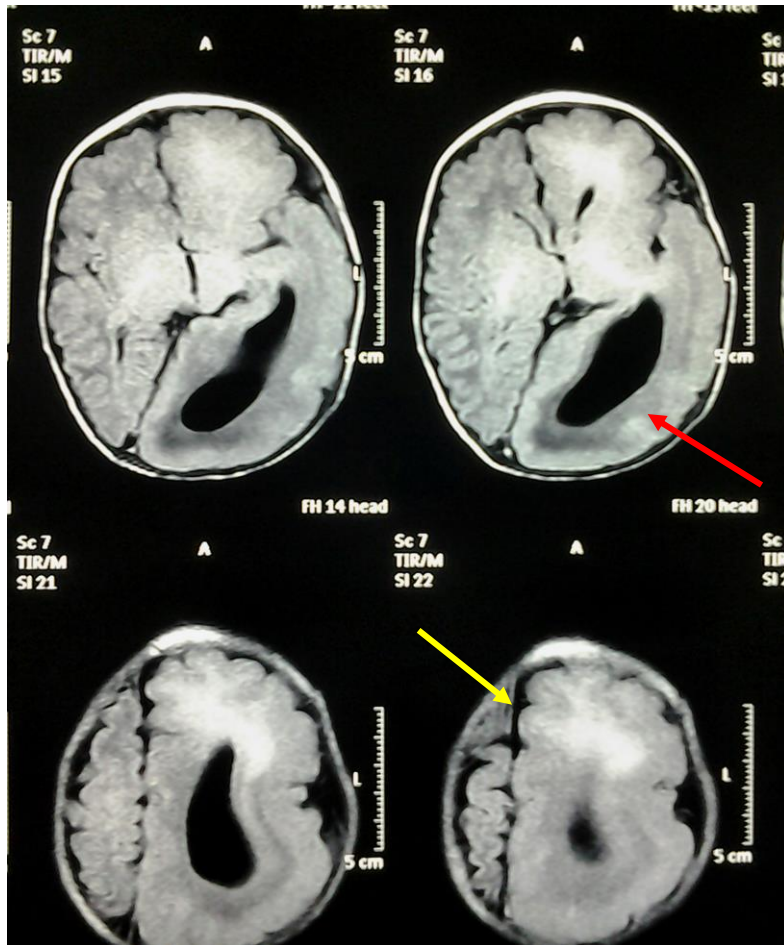

**Figure 2 B**

MRI T1-weighted axial and coronal view of the brain showing left cerebral megalencephaly with lateral ventricular dilatation [Red arrow] and contralateral falx displacement [yellow arrow]

## Discussion

Hemimegalencephaly is a rare condition characterized by enlargement of all or parts of a cerebral hemisphere. The affected side of the hemisphere may have localized or diffuse neuronal migration defects, with areas of polymicrogyria, pachygyria, and heterotopia.<sup>5-10</sup> The etiology of this condition is unknown, but it could be due to abnormalities of neuronal differentiation and cell migration in a single cerebrum hemisphere. Nerve growth factor (NGF), which is produced and released by brain cells, is involved in the regulation of choline acetyltransferase activity, which is highly expressed in regions of the central nervous system innervated by the magnocellular cholinergic neurons of the basal forebrain including the hippocampus, olfactory bulb, and neocortex.<sup>12-13</sup> Antonelli et al demonstrated increased tissue levels of NGF and numerous high-affinity NGF-receptor-positive cells in hemimegalencephaly tissues compared with control brain tissues and these changes appear to be also associated with abnormal NGF-receptor expression in subcortical blood vessels. In addition, the low level of cortical choline acetyltransferase immunoreactivity is strongly suggestive of a dysregulation in the NGF differentiative activity in this site that could lead to the pathogenesis of HME.<sup>14</sup>

Facial asymmetry associated with HME has been described in few cases in literature. Aydingoz et al reported a case of hemimegalencephaly and ipsilateral congenital-infiltrating lipomatosis of the face (CILF) in a three month old infant who had ipsilateral scalp lipoma.<sup>15</sup> CILF includes soft-tissue and skeletal hypertrophy, premature dental eruption, and regional macrodontia.<sup>16</sup> The exact mechanism of the association between ipsilateral congenital-infiltrating lipomatosis of the face and HME is still unclear. Despite the fact that CILF is a benign condition, radical excision is very difficult due to high recurrence rate of regrowth.<sup>17</sup> The combination of HME and ipsilateral facial bony enlargement of the maxilla and the mandible due to CILF as in our case has not been illustrated before and this observation will expand the spectrum of this rare condition.

The imaging study of choice for diagnosis of this condition is magnetic resonance imaging (MRI). The radiographic features of the affected cerebrum include increased lateral ventricle size (may sometimes be small), shallow sulci enlarged gyri, enlarged thickened calvaria, contralateral displacement of the posterior falx or white matter calcification.<sup>1</sup> Other abnormalities found on MRI which can accompany this condition include abnormal gyral pattern with a thick cortex, gliosis in the white matter on the affected side, and abnormal myelination.<sup>3,4</sup> Dyke-Davidoff-Masson syndrome (DDMS) is an uncommon condition, which was reported first by CG Dyke, LM Davidoff and CB Masson in 1933.<sup>11</sup> This rare disorder must be in the differential diagnosis because the majority of patients with DDMS usually present with refractory seizures and facial asymmetry.

The treatment of HME is targeted to the control of epilepsy, which can be challenging to manage medically. In refractory cases, hemispherectomy is the treatment of choice and results in seizure control in at least 60% of cases, when carefully selected. Patients with contralateral malformations have a poorer surgical outcome.<sup>2</sup> In our case the plan of management is to follow up the patient closely in our neurosurgery clinic as the patient may need ventriculo-peritoneal shunt (V-P SHUNT) in the future if signs of high intracranial pressure are noticed. Regular follow up in neurology department and checking the anti-epileptic drugs level for optimal seizure control are essential.

## **Conclusion**

We have described a rare case of hemimegacephaly, presented with infantile convulsions and unusual bony facial asymmetry due to congenital infiltrative lipomatosis. The main treatment in these cases is seizure control, either by anticonvulsant medications or hemispherectomy as last resort.

## **Acknowledgments**

The parents have provided consent for the case report and use of photographs. The authors wish to thank the cooperating family members for the necessary medical data and photographs for publication.

## References

1. Abdel Razek AA, Kandell AY, Elsorogy LG et al. Disorders of cortical formation: MR imaging features. *AJNR Am J Neuroradiol.* 2009;30(1):4-11.
2. Shorvon SD, Andermann F, Guerrini R. The causes of epilepsy, common and uncommon causes in adults and children. Cambridge Univ Press. 2011 ISBN:0521114470.
3. Kalifa GL, Chiron C, Sellier N et al. Hemimegalencephaly: MR imaging in five children. *Radiology.* 1987;165:29–33.
4. Yagishita A, Arai N, Tamagawa K et al. Hemimegalencephaly: signal changes suggesting abnormal myelination on MRI. *Neuroradiology.* 1998;40:734–38.
5. Flores-Sarnat L. Hemimegalencephaly. Part 1. Genetic, clinical, and imaging aspects. *J Child Neurol.* 2002;17:373–84.
6. Woo CL, Chuang SH, Becker LE et al. Radiologic-pathologic correlation in focal cortical dysplasia and hemimegalencephaly in 18 children. *Pediatr Neurol.* 2001;25:295–303.
7. Takashima S, Chan F, Becker LE et al. Aberrant neuronal development in hemimegalencephaly: immunohistochemical and golgi studies. *Pediatr Neurol.* 1991;7:275–80.
8. D'Agostino MD, Bastos A, Piras C et al. Posterior quadrant dysplasia or hemi-hemimegalencephaly: a characteristic brain malformation. *Neurology.* 2004;62:2214–20.
9. Barkovich AJ, Chuang SH. Unilateral megalencephaly: correlation of MR imaging and pathologic characteristics. *AJNR Am J Neuroradiol.* 1990;11:523–31.
10. Barkovich AJ, Kuzniecky RI. Neuroimaging of focal malformations of cortical development. *J Clin Neurophysiol.* 1996;13:481–94.
11. Dyke CG, Davidoff LM, Masson CB. Cerebral hemiatrophy with homolateral hypertrophy of the skull and sinuses. *Surg Gynecol Obstet.* 1933;57:588-600.
12. Connor B, Dragunow M. The role of neuronal growth factors in neurodegenerative disorders of the human brain. *Brain Res Brain Res Rev* 1998;27:1–39.
13. Levi-Montalcini R. The nerve growth factor 35 years later. *Science.* 1987;237:1154–62.
14. Antonelli A, Chiaretti A, Amendola T et al. Nerve growth factor and brain-derived neurotrophic factor in human paediatric hemimegalencephaly. *Neuropediatrics.* 2004;35:39–44.
15. Aydingoz U, Emir S, Karh OK. Congenital infiltrating lipomatosis of the face with ipsilateral hemimegalencephaly. *Pediatr Radiol.* 2002;32:106– 109.
16. Macmillan AR, Oliver AJ, Reade PC. Regional Macrodonia and regional bony enlargement associated with congenital infiltrating lipomatosis of the face presenting as unilateral facial hyperplastic brief review and case report. *Int J Oral Maxillofac Surg.* 1990;19(5):283– 286.
17. Bataineh AB, Mansour MJ, Abalkhail A. Oral infiltrating lipomas. *Br J Oral Maxillofac Surg.* 1996;34:520–3.

