



University of Groningen

Fetal megacystis

Fontanella, F; Maggio, L; Verheij, J B G M; Duin, L K; Adama van Scheltema, P N; Cohen-Overbeek, T E; Pajkrt, E; Bekker, M; Willekes, C; Bax, C J

Published in:
Ultrasound in Obstetrics and Gynaecology

DOI:
[10.1002/uog.19182](https://doi.org/10.1002/uog.19182)

IMPORTANT NOTE: You are advised to consult the publisher's version (publisher's PDF) if you wish to cite from it. Please check the document version below.

Document Version
Publisher's PDF, also known as Version of record

Publication date:
2019

[Link to publication in University of Groningen/UMCG research database](#)

Citation for published version (APA):

Fontanella, F., Maggio, L., Verheij, J. B. G. M., Duin, L. K., Adama van Scheltema, P. N., Cohen-Overbeek, T. E., ... Bilardo, C. M. (2019). Fetal megacystis: a lot more than LUTO. *Ultrasound in Obstetrics and Gynaecology*, 53(6), 779-787. <https://doi.org/10.1002/uog.19182>

Copyright

Other than for strictly personal use, it is not permitted to download or to forward/distribute the text or part of it without the consent of the author(s) and/or copyright holder(s), unless the work is under an open content license (like Creative Commons).

Take-down policy

If you believe that this document breaches copyright please contact us providing details, and we will remove access to the work immediately and investigate your claim.

Downloaded from the University of Groningen/UMCG research database (Pure): <http://www.rug.nl/research/portal>. For technical reasons the number of authors shown on this cover page is limited to 10 maximum.

Fetal megacystis: a lot more than LUTO

F. Fontanella¹, L. Maggio¹, J. B. G. M. Verheij², L. K. Duin¹, P. N. Adama van Scheltema³, T. E. Cohen – Overbeek⁴, E. Pajkrt⁵, M. Bekker⁶⁻⁷, C. Willekes⁸, C. J. Bax⁹, V. Gracchi¹⁰, D. Oepkes³ and C.M. Bilardo¹

¹Department of Obstetrics, Gynaecology and Prenatal Diagnosis, University Medical Center Groningen, University of Groningen, The Netherlands;

² Department of Genetics, University Medical Center Groningen, University of Groningen, The Netherlands

³Department of Obstetrics, Gynaecology and Prenatal Diagnosis, Leiden University Medical Center, Leiden, The Netherlands;

⁴Department of Obstetrics and Gynecology, Division of Obstetrics and Prenatal Medicine, Rotterdam, Erasmus MC, University Medical Center Rotterdam, The Netherlands;

⁵Department of Obstetrics, Academic Medical Center Amsterdam, Amsterdam, The Netherlands;

⁶Department of Obstetrics, Gynaecology and Prenatal Diagnosis, Radboud University Medical Center, Nijmegen, The Netherlands;

⁷Department of Obstetrics, Gynaecology and Prenatal Diagnosis, University Medical Center Utrecht, Utrecht, The Netherlands;

⁸Department of Obstetrics, Gynaecology and Prenatal Diagnosis, Maastricht University Medical Center, Grow School for Oncology and Medical Biology, Maastricht, The Netherlands.

⁹Department of Obstetrics, Gynaecology and Prenatal Diagnosis, VU University Medical Center, Amsterdam, The Netherlands.

¹⁰Department of Pediatrics, University Medical Center Groningen, University of Groningen, The Netherlands;

Corresponding author: F.Fontanella, Hanzeplein 1, Groningen (e-mail: federica.fontanella@gmail.com; f.fontanella@umcg.nl)

Running head: Practical guide for excluding congenital syndromes

Keywords: fetal megacystis, LUTO, anorectal malformations

This article has been accepted for publication and undergone full peer review but has not been through the copyediting, typesetting, pagination and proofreading process, which may lead to differences between this version and the Version of Record. Please cite this article as doi: 10.1002/uog.19182

This is an open access article under the terms of the Creative Commons Attribution NonCommercial License, which permits use, distribution and reproduction in any medium, provided the original work is properly cited and is not used for commercial purposes.

Abstract

Objective: Megacystis represents a challenge in terms of counseling and management due to its various etiology and evolution. The aim of this study is to present a comprehensive overview of the underlying etiologies and structural anomalies associated with fetal megacystis.

Methods: This was a retrospective multicenter study carried out at the Fetal Medicine Units (FMUs) of the eight Academic Hospitals in the Netherlands. For each case referred to one of these centers due to fetal megacystis, data and measurements of fetal urinary tract and associated structural anomalies were collected. All available postmortem examinations and postnatal investigations were reviewed in order to establish the final diagnosis. In the first trimester, fetal megacystis was defined as a bladder with a longitudinal diameter (LBD) ≥ 7 mm, and in the 2nd and 3rd trimester as an enlarged bladder failing to empty during an extended US examination lasting at least 40 minutes.

Results: Out of 541 megacystis, megacystis was isolated (or merely accompanied by other signs of LUTO) in 360 cases (66%); and associated with other abnormal ultrasound findings in 181 cases (34%). The most common associated anomaly was an increased nuchal translucency (NT22%), followed by SUA and cardiac defects (10%). A final diagnosis was established in 418 cases, including 222 cases with isolated LUTO (53%) and 60 infants (14%) with normal micturition or isolated urological anomalies. In the remaining 136 cases (33%), a genetic syndrome, developmental or chromosomal abnormality was diagnosed.

In total, 40 chromosomal abnormalities were diagnosed, including: Trisomy 18 (n = 24), Trisomy 21 (n = 5), Turner syndrome (n = 5), Trisomy 13 (n = 3) and deletion 22q11 (n = 3). Thirty-two cases presented with Ano-Rectal Malformations involving anus, rectum and urogenital tract. In cases with confirmed urethral and anal atresia, megacystis occurred early in pregnancy and the bladder appeared severely distended (the longitudinal diameter was equal or greater than twice the gestational age). Fetal macrosomia was detected in 6 cases and an overgrowth syndrome was detected in other 4 cases: 2 infants with Beckwith–Wiedemann and 2 infants with Sotos syndrome. Megacystis-microcolon-intestinal hypoperistalsis syndrome was diagnosed in five cases (1%) and prenatally suspected only in one case.

Conclusions: Although the main cause of megacystis is LUTO, an enlarged fetal bladder can also be present as corollary finding of miscellaneous genetic syndromes, developmental disturbances and chromosomal abnormalities. This study provides an overview of the structural anomalies and congenital

disorders associated with megacystis and proposes a flowchart for the differential diagnosis of genetic syndromes, chromosomal and developmental abnormalities, focusing on the morphological examination of the fetus.

Introduction

Fetal urine production begins at about 10 weeks' gestation, when the urinary bladder can be identified as an anechoic structure within the fetal pelvis, surrounded by the two umbilical arteries¹. The evidence of a distended urinary bladder, also known as megacystis, is an ultrasound finding as easily identifiable as hardly manageable, due to its various etiology and uncertain evolution. In the first-trimester, fetal megacystis is defined by a longitudinal bladder diameter (LBD) greater than 7 mm and is reported in 0.06% of pregnancies². Beyond the first trimester, prevalence of megacystis remains unclear and its definition is still ambiguous³.

The main cause of fetal megacystis, diagnosed at any trimester in pregnancy, is bladder outlet obstruction, also known as Lower Urinary Tract Obstructions (LUTO)^{4,5,6}. In cases with severe early megacystis, parents often choose for termination of pregnancy. In less severe cases with early megacystis (with LBD ≤ 12 mm) and negative work-up, a spontaneous resolution often occurs^{4,6,7}. In fetuses surviving the second half of pregnancy LUTO commonly leads to hydronephrosis, renal dysplasia and severe oligohydramnios with a known poor prognosis. However, besides isolated LUTO, the differential diagnosis of fetal megacystis should also include chromosomal abnormalities, genetic syndromes and developmental anomalies. The wide spectrum of etiologies and prognoses makes the counseling and management of this condition particularly challenging⁸. Given the low prevalence of megacystis^{9,10} and the main focus on LUTO as etiology, the other causes of enlarged bladder have been thus far poorly investigated.

The main aim of this study is to present a comprehensive overview of the underlying etiologies and structural anomalies associated with fetal megacystis and to identify patterns of anomalies and US features related to specific complex anomalies and syndromes, beyond LUTO.

Methods

This study is part of a large retrospective multicenter study carried out at the Fetal Medicine Units (FMUs) of all eight Academic Hospitals in the Netherlands, acting as referral centers for fetal anomalies detected at ultrasound examination. Cases with fetal megacystis were retrieved from local databases according to when registration in the databases had started (from year 2000 to 2014 at Erasmus Medical Center, Academic Medical Center, Amsterdam and at the University Medical Center, Maastricht; between 2004 and 2015 at the University Medical Center Groningen and at the Radboud University Medical Center, Nijmegen; between 2007 and 2014 in the remaining centers). In the first trimester fetal megacystis was defined as a bladder with longitudinal diameter (LBD) ≥ 7 mm (2), and in the 2nd and 3rd trimester as an enlarged bladder failing to empty during an extended US examination lasting at least 40 minutes¹¹.

In the Netherlands, all cases suspected for megacystis are referred to one of the eight FMUs for confirmation of diagnosis and further investigations. Cases were referred after either a dating scan, first-trimester scan, 20-week anomaly scan or after a scan performed on other indications later in pregnancy. All cases had undergone a detailed anomaly scan, except for those pregnancies that had not reached the 18th week of gestation (n = 142, including 115 pregnancies terminated and 27 miscarriages). Parents were counseled about the prognosis and informed about the possibility of in-utero treatment. The vesico-amniotic shunt placement was only offered to chromosomally normal male fetuses with isolated signs of LUTO and with concomitant oligohydramnios.

For each case, the following prenatal data were collected: gestational age at diagnosis (GA), longitudinal bladder diameter (LBD) and associated US findings. The LBD was obtained from a mid-sagittal view of the fetus, by measuring the distance from fetal bladder dome to bladder neck. The US findings typically associated with LUTO, such as hydronephrosis, abnormal renal cortical appearance, keyhole sign and oligohydramnios (with eventual compression deformities), were not regarded as associated US anomalies. The nuchal translucency was considered increased if greater than the 95th percentile according to the GA¹². We considered the NT measured at referral for cases referred in the first trimester of pregnancy while, in fetuses referred later in pregnancy, we retrospectively collected the NT measurement.

All available postmortem examinations and postnatal investigations were reviewed in order to establish a final diagnosis. LUTO was defined as a bladder outlet obstruction caused by urethral valves, urethral stenosis or urethral atresia. With the term Ano-Rectal Malformation (ARM) reference is made to a group of complex congenital anomalies characterized by an abnormal development of the urorectal septum,

therefore resulting in congenital abnormalities of the distal anus, rectum and genitourinary tract¹³. Among this group, cloacal dysgenesis or cloacal malformations were characterized by the absence of anal, genital and urinary orifices¹⁴. VACTERL association was diagnosed if three of the following criteria were met: Vertebral defects, Anal atresia/imperforate anus, Cardiovascular anomalies, Tracheo-esophageal fistula or Esophageal atresia, Renal anomalies and Limb defects (including radial anomalies) in at least two of the three regions involved (thorax, pelvis/lower abdomen and limb)¹⁵. Caudal regression spectrum (CRS) was defined by the occurrence of abnormalities at the level of caudal spinal segments, ranging from minor sacrococcygeal malformations to complete absence of sacrum and lumbar spine¹⁶. OEIS complex was diagnosed in case of Omphalocele associated with bladder Exstrophy, Imperforate anus and Spinal defect¹⁷. Infants without LUTO or other severe congenital abnormalities or congenital syndromes were included in the group with normal urinary tract or isolated urological anomaly, such as vesico-ureteral reflux (VUR) or duplex collecting system. In case of isolated LUTO, the postnatal renal function was evaluated by considering the estimated glomerular filtration rate (eGFR): this was calculated using the Schwartz formula and by taking into account the infant's length and the creatinine *nadir* in the first year of diagnosis¹⁸.

Results

During the study period, 541 pregnancies (25 twin and 516 singleton pregnancies) were referred to one of the eight Fetal Medicine Unit in the Netherlands owing to the finding of fetal megacystis. Out of 541 cases, 233 pregnancies (43%) were referred before the 18th week of gestation (early megacystis), and 308 cases (57%) at or after the 18th week of gestation (late megacystis; figure 1). This study has dealt with structural anomalies, genetic syndromes, and developmental or chromosomal abnormalities associated with megacystis. Other outcome measures relative to this cohort have been reported on different studies^{4,5,6}.

Fetal megacystis was isolated (or merely associated with other signs of LUTO) in 360 cases (66%), and associated with other abnormal US findings in 181 cases (34%). In 70 cases, more than a single associated anomaly was found and in a total of 293 associated US findings were observed (Table 1). Overall, the most common associated US anomaly was an increased NT (22%), followed by a SUA and cardiac defects (10%).

Overall 88 pregnancies (35%) were terminated, 50 (9%) resulted in intra-uterine deaths (9%), 68 (13%) in neonatal deaths, and 235 (43%) children were live-born. Of the terminated pregnancies, parents did not consent to postmortem examination in 117 (62,2%) cases. Six cases were lost to follow-up (Figure 1). A final causal diagnosis was thus possible in 418 cases (77%), including 222 cases (53%) with isolated LUTO, 60 infants (14%) with another minor isolated urological anomaly or normal urinary tract anomaly at birth and 136 (33%) 'syndromic' cases with miscellaneous chromosomal abnormalities, genetic syndromes or developmental anomalies (Table 2). This last group consisted of four categories: 1) major chromosomal abnormalities (n = 40), 2) ARM (n = 32), 3) fetuses with macrosomia or overgrowth genetic syndromes (n = 10) and 4) other cases with multiple congenital abnormalities (MCA) or other miscellaneous genetic syndromes (n = 54). Table 3 summarizes GA at referral, LBD, fetal gender, amniotic fluid (AF) volume, pregnancy outcome and findings at postnatal or postmortem investigations in the syndromic cases. In table 4, we report outcome and postnatal renal function of cases with isolated LUTO.

In total, 40 chromosomal abnormalities were diagnosed (table 2 and 3), with a predominance of trisomy 18 (24 cases, including 22 with trisomy 18, and 2 with trisomy 18 mosaicisms), followed by trisomy 21 (5 cases), Turner syndrome (5 cases: 1 with Turner syndrome and 4 with Turner mosaicisms), trisomy 13 (3 cases) and deletion 22q11 (3 cases). In the chromosomally abnormal fetuses megacystis was diagnosed at a mean GA of 17 weeks and was associated with increased NT or other severe structural anomalies. AF

volume was normal in 30% of cases. In addition, 5 fetuses presented with miscellaneous chromosomal abnormalities of unclear clinical significance and likely unrelated to the observed phenotypes.

Thirty-two cases presented with a wide spectrum of developmental abnormalities involving anus, rectum and urogenital tract, and classified as ARM. This group included: 13 VACTERL associations, 6 cloacal malformations, 7 OEIS complex, 2 Fraser syndrome and 4 CRS. In fetuses with ARM, megacystis was detected already early in pregnancy (mean GA at referral: 16 weeks). In all cases with urethral and anal atresia, fetal bladder was severely distended with LBD equal or greater than twice the GA, while in case of moderate bladder distension, with LBD lower than GA x 2 mm, a spinal or vertebral anomaly was found either at the antenatal scan or at the postmortem examination. In this group, the AF volume was reduced in 66% of cases.

Fetal macrosomia was detected in 6 cases and an overgrowth syndrome in other 4 cases: 2 infants with Beckwith–Wiedemann (BWS) and 2 infants with Sotos syndrome.

Megacystis-microcolon-intestinal hypoperistalsis syndrome (MMIHS) was diagnosed in 5 fetuses, 4 of which had normal AF volume during pregnancy. Moreover, a similar phenotype with intestinal hypoperistalsis and detrusor hypotonia was observed in one infant with Ochoa syndrome. Other miscellaneous genetic and structural anomalies observed are reported in Table 3.

Based on the antenatal findings and final diagnosis, a flowchart was designed to guide the differential diagnosis of fetal megacystis and rule out major genetic syndromes and developmental abnormalities (Figure 2).

In our study population, 360 fetuses had isolated megacystis (megacystis without other associated US abnormality or merely with associated signs of LUTO). This subgroup of fetuses showed a better outcome as reported on Figure 3. Their GA at onset of oligo or anhydramnios was related to fetal outcome. This was 17 weeks in the pregnancies that were terminated ($n = 116$), 20 weeks in pregnancies that ended in a IUFD ($n = 19$), 24 weeks in those that resulted in a neonatal death ($n = 28$) and 30 weeks in children that survived ($n = 197$). Among the 197 alive children, LUTO was confirmed in 129 cases, while in the remaining 70 a normal micturition or an isolated urological anomaly (including vesicoureteral reflux or duplex collecting system) was diagnosed. A severely impaired renal function within the first year of life ($< 30 \text{ mL/min/1.73m}^2$) was observed in sixteen children with confirmed LUTO and in only one child without LUTO, but with severe vesico-ureteral reflux.

Discussion

This study shows that, although the main cause of megacystis is LUTO, an enlarged fetal bladder can also be present as corollary finding of miscellaneous genetic syndromes, developmental anomalies and chromosomal abnormalities. The main problem in the work-up of megacystis remains its definition and definition of a standardized antenatal approach³. With this study we provide an overview of the underlying etiologies and propose a flowchart to guide the differential diagnosis of cases with isolated or associated bladder enlargement.

Megacystis was associated in 1:3 cases. After exclusion of chromosomal anomalies, the most frequently complex anomaly was an ano-rectal-malformation (ARM), diagnosed in 8% of cases. Among this group, fetuses with a cloacal malformation typically presented with a severe and early megacystis with a LBD larger than twice the GA. This anomaly is typically suspected in female fetuses with distended bladder and, behind it, a single or septate anechoic area corresponding to the vagina¹⁹⁻²². In spite of a predominance in female, we confirm, similarly to other studies^{19,14}, that a cloacal malformation can also occur in male fetuses.

In 81% of cases (16:32), ARM was part of multisystem anomalies, such as VACTERL association, CRS, OEIS complex and Fraser syndrome. Similarly to Bornes et al., we diagnosed VACTERL association and OIES complex in 20/418 (5%) of fetuses with megacystis. VACTERL association is rarely diagnosed prenatally as the key features, such as anorectal and esophageal atresia (absence of gastric bubble) are not easily detected prenatally^{20,21}. In fact, absent or small stomach bubble is only present in less than 10% of esophageal atresia, due to the presence of a trachea-esophageal fistula in the majority of cases²². Similarly, absence of the perianal muscular complex in anorectal atresia is more commonly observed from 23 weeks gestation onwards^{23,24} and is not part of the routine 20-week scan. In light of this study, we advise to consider this condition in the differential diagnosis of megacystis, in particular if this occurs early in pregnancy with associated spinal, renal, limbs or cardiac defects, single umbilical artery (SUA) and umbilical cord cysts (UCC).

A second striking result of this study was the association of megacystis with overgrowth syndromes (4 cases) and fetal macrosomia. Megacystis was in fact reported in 2 cases of BWS and Sotos syndrome, respectively. In this group, megacystis may be due to a multiplicity of causes: such as obstructive polyps or

posterior urethral valves in BWS^{25,26,27} and urethral stenosis in Sotos syndrome²⁸, or simply be due to polyuria. Typical antenatal US features of overgrowth syndromes have been described in detail²⁹, and Vora et al. proposed an algorithm to assist in the differential diagnosis of these syndromes³⁰. However, it must be remembered that overgrowth/ macrosomia is rarely detected at the 20-week scan and in the majority of cases the diagnosis only occurs after birth³⁰.

MMIHS was only observed in 1% of cases in our cohort. This is a rare syndrome with poor prognosis characterized by a distended non-obstructed bladder and intestinal hypoperistalsis³¹. MMIHS is considered the most severe form of a spectrum of chronic intestinal pseudo-obstructive disorders, such as to the more common Hirschsprung's disease³². The genetic basis of MMIHS has been ascribed to a number of different autosomal dominant and recessive mutations (ACTG2, MYH11 and LMOD1 gene)^{33,34,35}.

In our study, this syndrome was suspected only in one affected fetus, while in the remaining cases a LUTO was suspected. Prenatal diagnosis of MMIHS is indeed challenging and successful in less than one third of the cases³⁶. However, discriminating MMIHS from LUTO remains crucial because MMIHS, although usually lethal, is rarely associated with significant renal impairment and thus any form of prenatal bladder drainage would be inappropriate³⁶.

The majority of MMIHS cases in our cohort presented with typical LUTO signs, such as megacystis and bilateral hydronephrosis. This further highlights the importance of considering MMIHS in the differential diagnosis of megacystis with LUTO. To date, this syndrome is typically suspected in female fetuses with coexisting megacystis and normal to increased amniotic fluid. However, in our cohort, fetal gender was not so relevant in predicting MMIHS as three out of five cases were male fetuses. This is in keeping with a systematic review showing that 32% of MMHIS cases occur in boys and polyhydramnios is reported in only 27% of cases³⁶. For this purpose, we suggest a new clinical score to discriminate LUTO from cases with non-obstructive megacystis (such as MMIHS), and Tuzovic et al. suggested a set of typical US signs of MMIHS, such as dilated fetal stomach, large atonic bladder with a thin wall and dilated bowel loops in the third trimester³⁶. As the gastrointestinal anomalies of MMIHS are scarcely amenable to US diagnosis, fetal MRI can be of help in showing microcolon and dilated esophagus³⁷. Although the genetic base of MMHIS is heterogeneous and most cases are sporadic, we would recommend that in the presence of the above-mentioned criteria genetic testing for MMHIS should be carried out, especially before prenatal bladder drainage is considered.

In the subgroup of fetuses with isolated megacystis, our outcome data confirm the report by Bornes et al.: with about half (55%) live born and about 1:6 (15%) diagnosed with vesico-ureteral reflux after birth⁹.

However, the most important message of this study is that megacystis can be the common denominator of many more conditions than LUTO only, including complex conditions with poor prognosis such as chromosomal abnormalities or anorectal malformations, as well as merely a sign of isolated urological anomalies with an overall good prognosis.

A limitation of this study is its retrospective nature. In fact, we describe a set of fetal abnormalities and syndromes diagnosed without following a systematic protocol for invasive testing or genetic analyses, but based on local protocols. This implies that other syndromic cases may have been overlooked resulting in an underestimation of the real prevalence of syndromal associations.

To conclude, this study provides an overview of the disorders associated with megacystis and proposes a flowchart (Fig. 2) for the prenatal differential diagnosis of genetic syndromes, chromosomal and developmental abnormalities, focusing on the morphological examination of the fetus. This may be of help in the antenatal work-up and counseling of fetal megacystis.

References

1. McHugo J, Whittle M. Enlarged fetal bladders: Aetiology, management and outcome. *Prenat Diagn.* 2001 Nov;21(11):958-63
2. Sebire NJ, Von Kaisenberg C, Rubio C, Snijders RJM, Nicolaides KH. Fetal megacystis at 10–14 weeks of gestation. *Ultrasound Obstet Gynecol.* 1996;8(6):387–90.
3. Taghavi K, Sharpe C, Stringer MD. Fetal megacystis: A systematic review. *J Pediatr Urol.* 2017;13(1):7–15.
4. Fontanella F, Duin L, Adama van Scheltema PN, Cohen-Overbeek TE, Pajkrt E, Bekker M, Willekes C, Bax CJ, Oepkes D, Bilardo CM. Antenatal Workup of Early Megacystis and Selection of Candidates for Fetal Therapy. *Fetal Diagn Ther.* 2018.
5. Fontanella F, Duin LK, Adama van Scheltema PN, Cohen-Overbeek TE, Pajkrt E, Bekker M, Willekes C, Bax CJ, Gracchi V, Oepkes D, Bilardo CM. Prenatal diagnosis of LUTO: how to improve diagnostic accuracy. *Ultrasound Obstet Gynecol.* 2017.
6. Fontanella F, Duin L, Adama van Scheltema PN, Cohen - Overbeek TE, Pajkrt E, Bekker M, Willekes C, Bax CJ CMB. Fetal Megacystis: prediction of spontaneous resolution and outcome. (*Ultrasound Obstet Gynecol.* 2017 Oct;50(4):458-463
7. Liao AW, Sebire NJ, Geerts L, Cicero S, Nicolaides KH. Megacystis at 10-14 weeks of gestation: Chromosomal defects and outcome according to bladder length. *Ultrasound Obstet Gynecol.* 2003;21(4):338–41.
8. Montemarano H, Bulas DI, Rushton HG, Selby D. Bladder distention and pyelectasis in the male fetus: causes, comparisons, and contrasts. *J Ultrasound Med.* 1998;17(12):743–9.
9. Malin G, Tonks AM, Morris RK, Gardosi J, Kilby MD. Congenital lower urinary tract obstruction: A population-based epidemiological study. *BJOG An Int J Obstet Gynaecol.* 2012;119(12):1455–64.
10. Al-Hazmi H, Dreux S, Delezoide AL, Dommergues M, Lortat-Jacob S, Oury JF, El-Ghoneimi A, Muller F. Outcome of prenatally detected bilateral higher urinary tract obstruction or megacystis: Sex-related study on a series of 709 cases. *Prenat Diagn.* 2012;32(7):649–54.

11. Bornes M, Spaggiari E, Schmitz T, Dreux S, Czerkiewicz I, Delezoide AL, El-Ghoneimi A, Oury JF, Muller F. Outcome and etiologies of fetal megacystis according to the gestational age at diagnosis. *Prenat Diagn.* 2013;33(12):1162–6.
12. Sharifzadeh M, Adibi A, Kazemi K, Hovsepian S. Normal reference range of fetal nuchal translucency thickness in pregnant women in the first trimester, one center study. *J Res Med Sci.* 2015 Oct;20(10):969–73.
13. Alamo L, Meyrat BJ, Meuwly JY, Meuli RA, Gudinchet F. Anorectal Malformations : Finding the Pathway out of the Labyrinth. *Radiographics.* 2013;491–513.
14. Qureshi F, Jacques SM, Yaron Y, Kramer RL, Evans MI, Johnson MP. Prenatal Diagnosis of Cloacal Dysgenesis Sequence: Differential Diagnosis from Other Forms of Fetal Obstructive Uropathy. 1998 Mar-Apr;13(2):69-74.
15. Carli D, Garagnani L, Lando M, Fairplay T, Bernasconi S, Landi A, Presecepe A. VACTERL (vertebral defects, anal atresia, tracheoesophageal fistula with esophageal atresia, cardiac defects, renal and limb anomalies) association: Disease spectrum in 25 patients ascertained for their upper limb involvement. *J Pediatr.* 2014;164(3):458–462.e2.
16. Boulas MM. Recognition of Caudal Regression Syndrome. *Adv Neonatal Care* [Internet]. 2009 Apr;9(2):61–9.
17. Carey JC, Greenbaum B, Hall BD. The OEIS complex (omphalocele, exstrophy, imperforate anus, spinal defects). *Birth Defects Orig Artic Ser.* 1978;14(6B):253–63.
18. Schwartz GJ, Muñoz A, Schneider MF, Mak RH, Kaskel F, Warady BA FS. New Equations to Estimate GFR in Children with CKD. *J Am Soc Nephrol.* 2009;20:629–37.
19. Banu T, Chowdhury TK, Hoque M, Rahman MAM. Cloacal malformation variants in male. *Pediatr Surg Int.* 2013 Jul 12;29(7):677–82.
20. Solomon BD. VACTERL/VATER Association. *Orphanet J Rare Dis.* 2011 Aug 16;6(1):56.
21. Solomon BD, Raam MS, Pineda-Alvarez DE. Analysis of genitourinary anomalies in patients with VACTERL (Vertebral anomalies, Anal atresia, Cardiac malformations, Tracheo-Esophageal fistula, Renal anomalies, Limb abnormalities) association. *Congenit Anom (Kyoto).* 2011 Jun;51(2):87–91.

22. De Jong EM, De Haan MAM, Gischler SJ, Hop W, Cohen-Overbeek TE, Bax NM, de Klein A, Tibboel D, Grijseels EW. Pre- and postnatal diagnosis and outcome of fetuses and neonates with esophageal atresia and tracheoesophageal fistula. *Prenat Diagn.* 2010;30(3):274–9.
23. Ochoa JH, Chiesa M, Vildoza RP, Wong AE, Sepulveda W. Evaluation of the perianal muscular complex in the prenatal diagnosis of anorectal atresia in a high-risk population. *Ultrasound Obstet Gynecol.* 2012;39(5):521–7.
24. Moon MH, Cho JY, Kim JH, Min JY, Yang JH, Kim MY. In-utero development of the fetal anal sphincter. *Ultrasound Obstet Gynecol.* 2010;35(5):556–9.
25. Buyukcelik M, Satar N, Dursun H, Bayazit Y, Bayazit AK, Soran M, Noyan A, Anarat A. A child with Beckwith-Wiedemann syndrome and posterior urethral valves. *Genet Couns.* 2005 [cited 2017 Jun 16];16(1):41–4.
26. Anzai Y, Koshida S, Yanagi T, Johnin K, Takeuchi Y. Neonatal urethral polyps associated with Beckwith-Wiedemann syndrome. *Pediatr Int.* 2013 Oct;55(5):658–61.
27. Bockrath JM, Maizels M, Firlit CF. Benign bladder neck polyp causing tandem obstruction of the urinary tract in a patient with Beckwith-Wiedemann syndrome. *J Urol.* 1982 Dec;128(6):1309–12.
28. Tatton-Brown K, Rahman N. Sotos syndrome. *Eur J Hum Genet.* 2007;15(3):264–71.
29. Chen CP. Prenatal findings and the genetic diagnosis of fetal overgrowth disorders: Simpson-Golabi-Behmel syndrome, Sotos syndrome, and Beckwith-Wiedemann syndrome. *Taiwan J Obstet Gynecol.* 2012;51(2):186–91.
30. Vora N, Bianchi DW. Genetic considerations in the prenatal diagnosis of overgrowth syndromes. *Prenat Diagn.* 2009;29(10):923–9.
31. Wymer KM, Anderson BB, Wilkens AA, Gundeti MS. Megacystis microcolon intestinal hypoperistalsis syndrome: Case series and updated review of the literature with an emphasis on urologic management. *J Pediatr Surg.* 2016;51(9):1565–73.
32. Wymer KM, Anderson BB, Wilkens AA, Gundeti MS. Megacystis microcolon intestinal hypoperistalsis syndrome: Case series and updated review of the literature with an emphasis on urologic management. *J Pediatr Surg.* 2016;51(9):1565–73.

33. Tuzovic L, Tang S, Miller RS, Rohena L, Shahmirzadi L, Gonzalez K, Li X, LeDuc CA, Guo J, Wilson A, Mills A, Glassberg K, Rotterdam H, Sepulveda AR, Zeng W, Chung WK, Anyane-Yebo K. New Insights into the Genetics of Fetal Megacystis: ACTG2 Mutations, Encoding γ -2 Smooth Muscle Actin in Megacystis Microcolon Intestinal Hypoperistalsis Syndrome (Berdon Syndrome). *Fetal Diagn Ther*. 2015;38:296–306.
34. Gauthier J, Ouled Amar Bencheikh B, Hamdan FF, Harrison SM, Baker LA, Couture F, Thiffault I, Ouazzani R, Samuels ME, Mitchell GA, Rouleau GA, Michaud JL, Soucy JF. A homozygous loss-of-function variant in MYH11 in a case with megacystis-microcolon-intestinal hypoperistalsis syndrome. *Eur J Hum Genet*. 2015 Sep 19
35. Halim D, Wilson MP, Oliver D, Brosens E, Verheij JBG, Han Y, Nanda V, Lyu Q, Doukas M, Stoop H, Brouwer RW, van IJcken WF, Slivano OJ, Burns AJ, Christie CK, de Mesy Bentley KL, Brooks AS, Tibboel D, Xu S, Jin ZG, Djuwantono T, Yan W, Alves MM, Hofstra RM, Miano JM. Loss of LMOD1 impairs smooth muscle cytocontractility and causes megacystis microcolon intestinal hypoperistalsis syndrome in humans and mice. *Proc Natl Acad Sci U S A*. 2017 Mar 28;114(13):E2739-E2747
36. Tuzovic L, Anyane-Yebo K, Mills A, Glassberg K, Miller R. Megacystis-Microcolon-Intestinal Hypoperistalsis Syndrome: Case Report and Review of Prenatal Ultrasonographic Findings. *Fetal Diagn Ther*. 2014;36:74–80.
37. Munch EMS, Cisek LJ, Roth DR. Magnetic Resonance Imaging for Prenatal Diagnosis of Multisystem Disease: Megacystis Microcolon Intestinal Hypoperistalsis Syndrome. *Urology*. 2009 Sep;74(3):592–4.

Figure Legends

Figure 1. Study population (TOP: 188, IUFD: 50, neonatal death: 68).

Figure 2. Flowchart for the differential diagnosis of fetal megacystis (genetic syndromes, developmental disorders and chromosomal abnormalities).

Figure 3. Outcome of fetuses with isolated megacystis.

Table 1. Severe anomalies and ultrasound markers associated with fetal megacystis.

Abnormal ultrasound findings (n = 293)	n (%)
NT \geq 95 centille	64 (22%)
Single umbilical artery	30 (10%)
Cardiac defects	30 (10%)
Ventricular Septal Defect	3 (1%)
Umbilical cord cyst	27 (9%)
Spine or skeletal anomalies	19 (6%)
Sacroccygealteratoma	1 (0.3%)
Abdominal wall defects	18 (6%)
Urogenital anomalies	15 (5%)
Intrauterine growth restriction	7 (2%)
Macrosomia	6 (2%)
Macroglossia	1 (0.3%)
Central Nervous System	5 (2%)
Cleft lip/palate	3 (1%)
Fetal Hydrops	8 (3%)
Diaphragmatic hernia	3 (1%)
Plexus choroideus cyst	15 (5%)
Echogenic bowel	11 (4%)
Short long bones	6 (2%)
Ventriculomegaly	2 (0.7%)
Echogenic intracardiac focus	2 (0.7%)
Miscellaneous syndromal markers	16 (5%)

*Miscellaneous syndromal marker included: hypertelorism, strawberry skull, micrognathia, club foot.

Table 2. Final diagnosis and GA at diagnosis of 418 fetal megacystis(TOP: 188, IUFD: 50, neonatal death: 68).

Final diagnosis	n (%)	GA at diagnosis (wks) mean (SD)
LUTO	222 (53%)	22.6 (± 7)
Normal micturition at birth or other isolated urological anomaly	60 (14%)	21.7 (± 10)
Miscellaneous congenital syndromes	136 (33%)	18.8 (± 7)
- Chromosomal abnormalities	40 (10%)	15.3 (± 4)
- Anorectal Malformations	32 (8%)	15.9 (± 5)
- Fetal Macrosomia or Overgrowth syndrome	10 (2%)	22.7 (± 8)
- MCA and other syndromes	54 (13%)	20 (± 7)

TOP, termination of pregnancy; IUFD intrauterine fetal death; MCA, multiple congenital anomalies.

Table 3. Antenatal details and postnatal or postmortem findings in megacystys cases with genetic syndromes, developmental or chromosomal abnormalities.

	Mean GA referral (95%CI) (weeks)	Mean LBD (mm)	Cases with LUTO signs n (%)	Oligo- or anhydramnios n (%)	Sex (male%)	Outcome (TOP; IUFD or neonatal deaths; alive)	Associated Anomalies at antenatal US scan	Findings at postmortem/postnatal examination
Chromosomal Abnormalities								
Trisomy 18 or mosaicism (24)	17 (15-20)	25	21 (88%)	7 (29%)	88%	15;9;0	Increased NT; CHD; UCC; omphalocele; skeletal/spine defects	CHD, agenesis of the cerebellar vermis, omphalocele, clubfoot
Trisomy 21 (5)	16 (12-21)	26	3 (60%)	3 (60%)	100%	4;1;0	Increased NT; skeletal anomalies	NA
Turner syndrome or mosaicism (5)	15 (10-21)	15	2 (40%)	1 (20%)	40%	3;1;1	UCC, increased NT	Imperforate anus, facial dysmorphisms, CHD
Trisomy 13 (3)	12 (10-15)	9	3 (100%)	0	100%	3;0;0	CHD, labiopalatoschisis, SUA, polydactyly	NA
Deletion 22q11 syndrome (3)	25	31	3 (100%)	1 (33%)	100%	1;0;2	CHD	Unilateral renal agenesis, CHD, VUR

Total (40)	17 (15-18)	23	32 (80%)	12 (30%)	82%	26;11;3	Common features: increasedNT	Common features: CHD
Additional chromosomal abnormalities with doubtful clinical significance (n = 5)								
	Sex	GA referral (weeks)	LBD (mm)	Oligo- or anhydramnios n (%)	LUTO signs	Outcome	Associated anomalies at antenatal US scan	Findings at postmortem/postnatal examination
46,XY, 1.9 Mb duplication, 19q13.33 de novo (1)	M	NA	NA	N	N	Alive	UCC	Delayed motor development; muscular hypotonia; gastroesophageal reflux; ectopic testis; epiphyseal dysplasia, short stature
46,XY, 22q11.2 microduplication + 14q31 duplication (1)	M	37	NA	Y	Y (K; H; O)	Alive	N	PUV + severe VUR (III-IV grade)
46,XX, deletion 5q.35.2 (1)	F	19	NA	Y	Y (ARC; O)	Alive	N	Thethered cord + neurogenic bladder + VUR + multidysplastic kidneys + psychomotorial disabilities
46,X, der (X) t (X; Y) (p22.33;p11.31) (1)	M	21	13	Y	Y (K; H; O)	Alive	N	VUR + bilateral renal displasia and renal insufficiency 46, XX, male
46, XY, t (14;16) (q24.3; q24.1) pat (1)	NA	22	NA	Y	Y (K; ARC; H; O)	TOP	Unilateral renal agenesis (left) + renal dyplasia (right)	Unilateral renal agenesis (left + renal dyplasia (right)
AnorectalMalformations								
	Mean GA referral (95%CI) (weeks)	Mean LBD (mm)	Cases with LUTO signs n (%)	Oligo- or anhydramnios n (%)	Sex (male%)	Outcome (TOP; IUFD or neonatal deaths; alive)	Associated Anomalies at antenatal US scan	Findings at postmortem/postnatal examination

VACTERL (13)	17 (13-20)	24	10 (83%)	10 (77%)	88%	10;3;0	CHD, unilateral renal agenesis, increased NT, SUA, UCC, FEB	Anal atresia, cloacal anomaly, unilateral renal agenesis, CHD, colon-vesical fistula, limbs anomalies, esophageal atresia, tethered chord, spina bifida, vertebral defect.
CloacalMalformation (6)	17 (13-21)	48	4(67%)	3(50%)	13%	5;1;0	VSD, cystic hygroma, UCC	Cloacalanomaly
OEIS (7)	12 (10-13)	19	2 (29%)	2 (21%)	75%	6;1;0	Omphalocele, SUA, NT	Cloacal anomaly, cloacal exstrophy, limbs anomalies, spina bifida, renal agenesis
CRS (4)	14 (12-16)	25	1(25%)	4 (100%)	50%	3;1;0	Unilateralrenalagenesis, sirenomyelia, spina bifida, SUA	Agenesis of sacrum and hypoplasia of the lower extremities
Fraser (2)	21 (20-21)	68	2(100%)	2(100%)	50%	2;0;0	Overgrowth, hypertelorism, club foot, increased NT, renal agenesis	Renal agenesis, syndactyly, imperforate anus, facial dysmorphisms
Total (32)	15 (13-17)	29	23 (82%)	21 (66%)	55%	26;6;0	Common features: SUA, increased NT, UCC, renal agenesis.	Common features: Imperforate anus/anal agenesis, cloacal anomaly, spinal defects, limbs anomalies.

Overgrowth Syndromes or Fetal Macrosomia (10)								
BWS (2)	22	35	2 (100%)	1 (50%)	100%	1;0;1	Fetal overgrowth; macroglossia, hepatomegaly; skeletal dysplasia	PUV; skeletal dysplasia
Sotos (2)	25 (17-30)	NA	0 (0%)	1 (50%) *1 polyhydramnios	100%	1;0;1	Polyhydramnios	NA
Unknown cause (5)	17 (13-27)	20	2 (40%)	1 (20%) *2 polyhydramnios	100%	2; 0; 3	EFW> 90 th centile	VUR, congenital megaureter
Cantu (1)	21	15	1 (100%)	0 *1 polyhydramnios	100%	Alive	Polyhydramnios; EFW> 90 th centile	VUR, facial dysmorphisms, pulmonary artery stenosis
Total (10)	22 (15-29)	27	5 (50%)	6 (60%)	100%	4;0;6	Common features: fetal overgrowth and polyhydramnios	Common features: VUR or PUV
MMIHS (5)	16 (13-21)	42	5 (100%)	1 (20%)	60%	0;5;0	Increased NT, club foot	NA
Smith-Lemli-Opitz (2)	16 (11-27)	NA	2 (100%)	2 (100%)	100%	1;0;1	Shortened long bones; increased NT	Urethral atresia, hypospadias, ureteropelvic stenosis, Polydactyly, CHD, cleft palate, micrognathism
Other miscellaneous syndromes (n = 4)								
	Sex	GA at referral (weeks)	LBD (mm)	Oligo- or anhydramnios n (%)	LUTO signs	Outcome	Associated anomalies at antenatal US scan	Findings at postmortem/postnatal examination

Morrissyndrome (1)	M	35	57	0	N	Alive	N	
Ochoasyndrome (1)	M	33	54	0	N	Alive	N	
SpinalMuscularAtrophy (1)	M	16	35	0	Y (K; ARC)	Alive	NT; UCC; Absent DV; Hydrops	Arthrogryposis + neurogenicbladder
Marcus Gunn Jaw Winking syndrome (1)	M	21	NA	0	N	Alive	N	PUV + VUR + Duplex Collecting system

GA, gestational age; BLD, bladder longitudinal diameter; AF amount, amniotic fluid throughout pregnancy; Oligo, oligohydramnios; Ani, anhydramnios; Poli, polyhydramnios; CRS, caudal regression syndrome; BWS, Beckwith-Wiedemann syndrome; MMIHS, megacystis-microcolon-intestinal hypoperistalsis; UCC, umbilical cord cyst; NT, nuchal translucency ; CHD, congenital heart defect; SUA, single umbilical artery; FEB, fetal echogenic bowel; VSD, ventricular septal defect; N, no; NA, not available; M, male; F, female; VUR, vesico-ureteral reflux; EFW, estimated fetal weight; ARC, Abnormal renal cortical appearance; O, oligohydramnios ; K, keyhole sign ; H, hydronephrosis; A, anhydramnios; PUV, posterior urethral valves; VUR, vesico-ureteral reflux; EFW, estimated fetal weight.

Table 4. Outcome and postnatal renal function of cases with isolated LUTO.

Outcome (n = 222)	
Termination of pregnancy	54 (24.3%)
Perinatal death	39 (17.6%)
Alive	129 (58.1%)
Cause of obstruction (n = 181)	
Posterior urethral valves (PUV)	83 (46%)
Urethral atresia	5 (3%)
Urethral stenosis and others	93 (51%)
Postnatal renal function (n = 80)	
eGFR (mL/min/1.73m ²)	63 (3 - 162)
Severely impaired renal function (eGFR< 30 mL/min/1.73m ²)	16 (20%)

Categorical variable are expressed as number and percentage (n, %) Numerical variable are expressed as mean (95%CI) or median. (range)

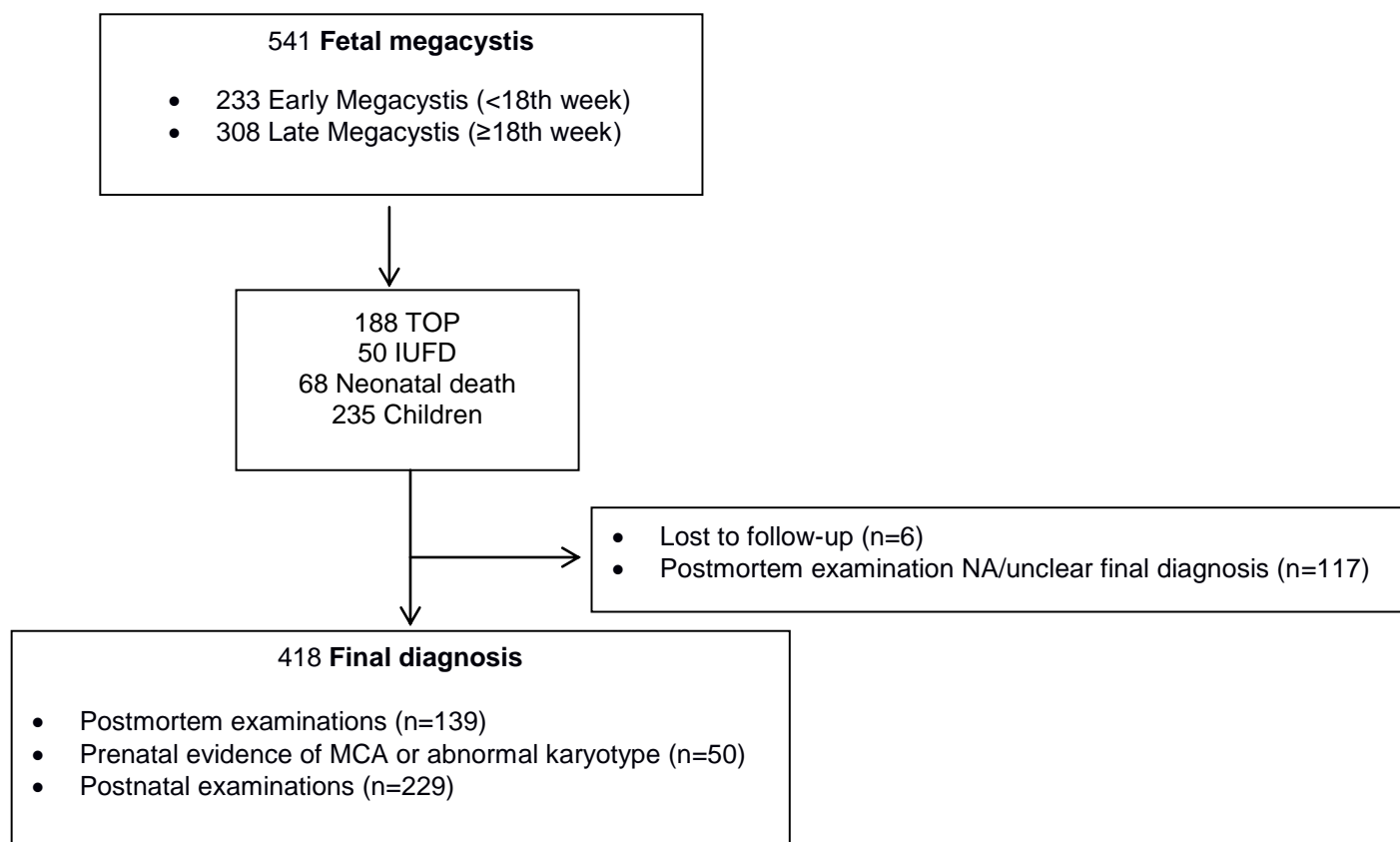

Figure 2.

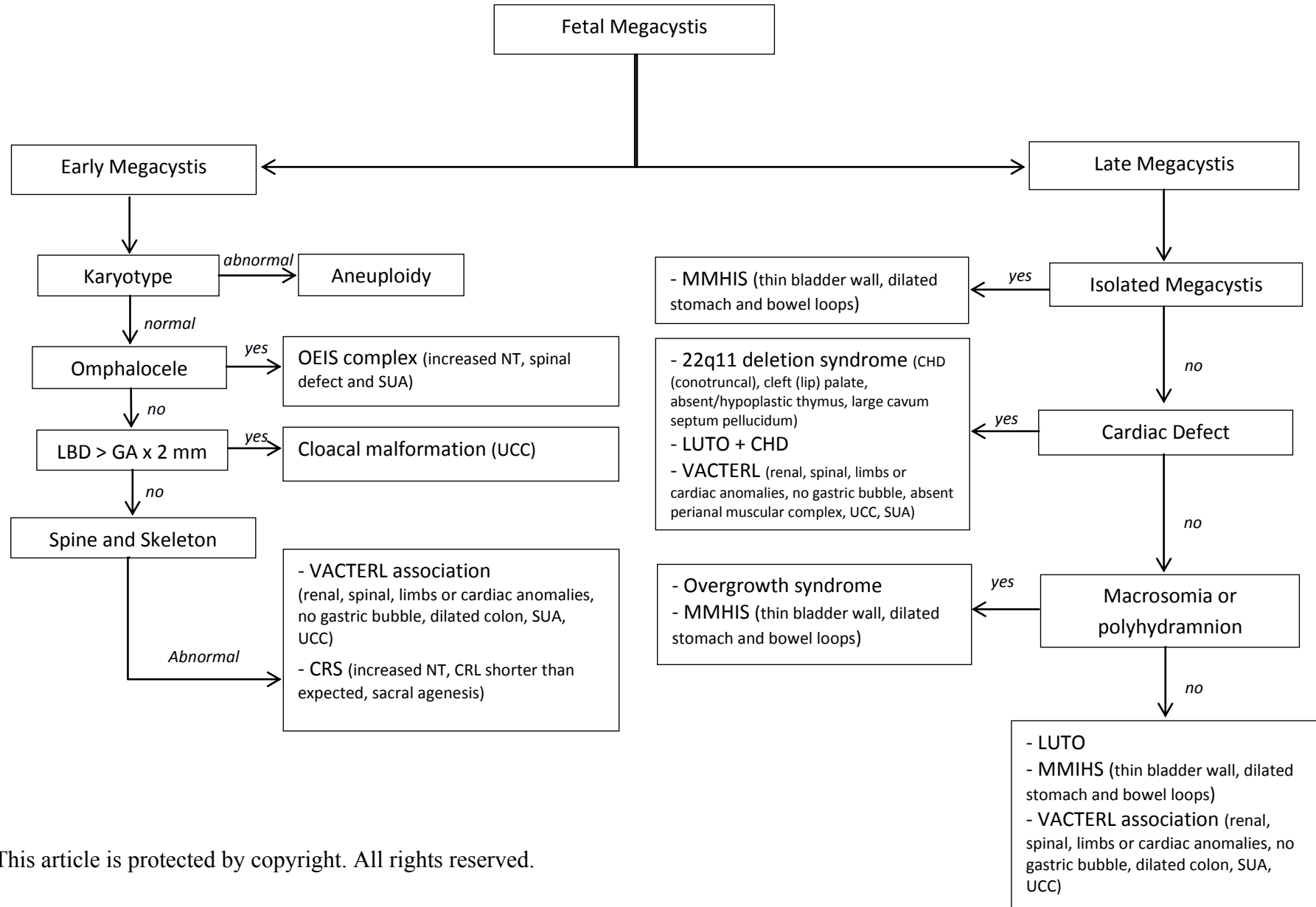

Figure 3.

