Himmelfarb Health Sciences Library, The George Washington University Health Sciences Research Commons

Urology Faculty Publications

Urology

2-1-2017

Metastatic Melanoma to the Bladder: Case Report and Review of the Literature.

Rohit V. Patil George Washington University

Solomon L Woldu

Elena Lucas

Andrew M Quinn

Franto Francis

See next page for additional authors

Follow this and additional works at: http://hsrc.himmelfarb.gwu.edu/smhs_uro_facpubs

Part of the Male Urogenital Diseases Commons, Neoplasms Commons, and the Urology
Commons

APA Citation

Patil, R. V., Woldu, S., Lucas, E., Quinn, A., Francis, F., & Margulis, V. (2017). Metastatic Melanoma to the Bladder: Case Report and Review of the Literature.. *Urology Case Reports*, 11 (). http://dx.doi.org/10.1016/j.eucr.2016.10.017

This Journal Article is brought to you for free and open access by the Urology at Health Sciences Research Commons. It has been accepted for inclusion in Urology Faculty Publications by an authorized administrator of Health Sciences Research Commons. For more information, please contact hsrc@gwu.edu.

Authors Rohit V. Patil, Solomon L Woldu, Elena Lucas, Andrew M Quinn, Franto Francis, and Vitaly Margulis					

EI SEVIER

Contents lists available at ScienceDirect

Urology Case Reports

journal homepage: www.elsevier.com/locate/eucr



Oncology

Metastatic Melanoma to the Bladder: Case Report and Review of the Literature



Rohit V. Patil^a, Solomon L. Woldu^b, Elena Lucas^c, Andrew M. Quinn^c, Franto Francis^c, Vitaly Margulis^{b,*}

- ^a George Washington University, Department of Urology, Washington DC, USA
- ^b University of Texas Southwestern Medical Center, Department of Urology, Dallas, TX, USA
- ^c University of Texas Southwestern Medical Center, Department of Pathology, Dallas, TX, USA

ARTICLE INFO

Article history:
Received 14 September 2016
Received in revised form
20 October 2016
Accepted 28 October 2016

Keywords: Bladder Melanoma Cystectomy Metastatic

ABSTRACT

A 49-year-old Caucasian woman presented to the dermatology clinic for follow-up of malignant melanoma with a complaint of painless gross hematuria. Two years prior she was diagnosed with malignant melanoma from a skin lesion on her left flank treated with wide excision, negative axillary sentinel lymph node biopsy, and adjuvant radiotherapy. Subsequently, she had no evidence of disease until urologic evaluation of her hematuria revealed two lesions in her bladder and cytopathology demonstrated findings consistent with malignant melanoma. We review literature on melanoma metastatic to the bladder and discuss the potential role of metastasectomy and other treatment strategies in such rare cases.

© 2016 The Authors. Published by Elsevier Inc. This is an open access article under the CC BY-NC-ND license (http://creativecommons.org/licenses/by-nc-nd/4.0/).

Introduction

While melanoma represents the deadliest form of skin cancer, reported cases of metastasis to the bladder are rare, with just 29 confirmed cases reported in English-language literature. This number is likely an underestimation of the true burden of disease, as autopsy series of patients with metastatic melanoma have found an 18%–37% rate of metastatic disease to the bladder. Nonetheless, metastatic disease that presents in the bladder is rare and poses a significant challenge in diagnosis and management. We report a case that highlights such challenges and review literature on metastatic melanoma with a focus on bladder metastases.

Case presentation

A 49-year-old Caucasian woman presented to the dermatology clinic for follow-up of her malignant melanoma with a complaint

E-mail address: vitaly.margulis@utsouthwestern.edu (V. Margulis).

of painless gross hematuria. Two years prior she was diagnosed with malignant melanoma from a skin lesion on her left flank. She had a wide excision with negative margins and a negative axillary sentinel lymph node biopsy. The pathology confirmed stage IIC (7 mm thickness, Clark level IV) malignant melanoma and she received 3000 cGy of adjuvant radiotherapy to the left flank. The patient had no evidence of disease until her presentation with hematuria. A computed tomography (CT) scan demonstrated two enhancing lesions in the bladder, with the largest one measuring 33 mm in largest diameter along the left posterolateral bladder wall (Fig. 1A). Voided urine cytology identified cells that expressed S-100, HMB-45, and Melan-A, consistent with malignant melanoma (Fig. 2). Cystoscopy demonstrated a large nodular mass with brown pigmentation on the left trigone as well as multiple discontinuous nodular lesions on the left lateral wall (Fig. 1B). Although the remainder of her abdominal/pelvic CT was free of visible disease, a more thorough metastatic survey was completed, and brain magnetic resonance imaging demonstrated frontal and occipital lobe lesions consistent with metastatic disease. Given the multiple sites of metastatic disease, we felt the patient was not likely to derive a survival benefit from metastasectomy, which for complete resection in the location of her trigone would likely require cystectomy. She was treated conservatively with stereotactic body radiation therapy (SBRT) of the brain metastases, systemic therapy with checkpoint inhibitor

Abbreviations: CT, computed tomography; MRI, magnetic resonance imaging; TURBT, transurethral resection of bladder tumor; TUR, transurethral resection; SBRT, stereotactic body radiation therapy.

Funding: This research did not receive any specific grant from funding agencies in the public, commercial, or not-for-profit sectors.

 $^{^{}st}$ Corresponding author. Fax: +1~888~224~9048.

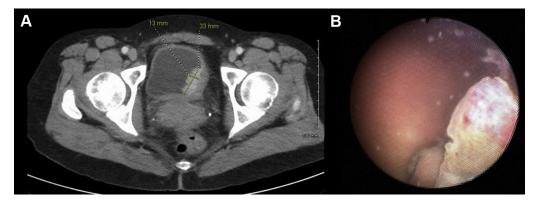

Figure 1. Panel A. Axial section CT abdomen/pelvis with IV and oral contrast demonstrating a left posterolateral bladder wall-enhancing lesion measuring 33 mm in largest diameter. Panel B. Cystoscopy reveals large nodular mass (~3 cm) with brown pigmentation at left posterolateral wall of bladder as well as satellite lesions.

combination therapy of nivolumab and ipilimumab, and cystoscopic intervention planned for episodes of intractable hematuria.

Discussion

Malignant melanoma is the deadliest skin cancer in the United States with over 67,000 new cases per year and an estimated 30% will eventually develop metastases.³ While the majority of metastatic spread occurs to skin, lungs, liver, and brain, metastasis to the bladder in clinical series appear to be rare with only 29 reported cases in the literature (Table 1). This in contrast to autopsy series which indicate an 18%–37% incidence of metastatic disease in the bladder.^{1,2} The most common presenting symptom is hematuria, and isolated metastatic disease to the bladder is relatively rare. The confirmation of metastatic melanoma is made possible through immunohistochemical analysis demonstrating characteristic expression of S-100, HMB-45, MART-1/Melan-A, tyrosinase, and MITF.

Once metastatic, treatment options are limited and survival is generally poor, reflecting a lack of effective systemic therapies. Chemotherapeutics have limited effect on survival, however the introduction of immunotherapy has been promising in select cases. Interleukin-2 therapy was introduced in the late 1990s but with a low response rate and significant side effects including an inflammatory response syndrome that often limits treatment. Targeted therapies in the form of BRAF, MEK, KIT, VEGF pathway inhibitors have improved response rates, but not durably. More recent use of checkpoint inhibitors including antibodies targeting PD-1 or PD-L1 and CTLA4 are promising due to higher response rates and a chance of durable response.⁴

Location of the initial metastatic site appears to be a significant predictor of survival with improved survival for skin metastases, and progressively lower survival associated with distant nodal involvement, gastrointestinal, lung, bone, liver, and brain metastasis. Given the few cases of bladder metastases reported in the literature, it is not clear if this location portends a worse outcome.

The question for urologists dealing with metastatic melanoma to the bladder is: does surgery play a role in the management, and if so, should management be transurethral resection (TUR) or cystectomy? Similar to genitourinary malignancies, metastasectomy for malignant melanoma is controversial, but retrospective data suggests metastasectomy may be associated with improved overall survival compared to systemic therapy alone.⁵ The role of metastasectomy in the era of newer effective systemic agents is likely to be answered in future studies, but at present, a multidisciplinary team of surgeons, radiation oncologists, and medical oncologists should jointly devise a treatment strategy. In the other reported cases of metastatic melanoma to the bladder, treatment varied from observation, transurethral resection, and even cystectomy. The choice of surgical strategy should be based on overall prognosis, the patient's health status, presence of local symptoms attributable to bladder metastases, invasiveness of approach, and quality of life factors. Bladder metastases resulting in hematuria and voiding symptoms that can sometimes be managed by TUR, however TUR may not be sufficient to remove the entire tumor in many cases. Obviously, radical cystectomy or partial cystectomy for metastatic disease represents a markedly aggressive step compared to TUR, and such cases should probably be limited to those with solitary or limited metastatic disease and favorable prognostic factors. Unfortunately, our patient had concomitant brain metastasis and we felt

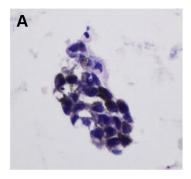

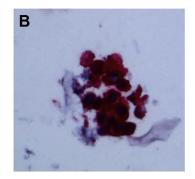

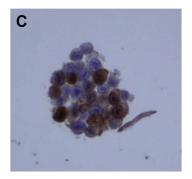

Figure 2. Cytologic assessment of voided urine demonstrating malignant melanoma diagnosis. Panel A. Malignant cells with fine, brown melanin pigment (H&E stain, ×400). Panel B. Immunohistochemical stain positive for HMB-45 (red chromogen, ×400). Panel C. Immunohistochemical stain positive for S-100 (brown chromogen, ×400).

 Table 1

 Review of English-language literature of metastatic melanoma to the bladder.

Authors, Journal (year), Pubmed ID	Age and gender	Presenting symptom	Synchronous metastasis	Treatment	Survival
Amar, Journal of Urology (1964), 14213534	33yo Male	Hematuria	Maxillary lesions	Partial cystectomy	NR
Bartone, Journal of Urology, (1964), 14118110	70yo Female	Hematuria	Lymph nodes	Partial cystectomy	Died within 2 months
Weston and Smith, British Journal of Surgery, (1964), 14103391	69yo Male	Urinary retention	Widespread	None	Died 5 days after diagnosis
Dasgupta and Grabstald, Journal of Urology (1965), 14290417	2 patients A. 35yo Male B. 35yo Female	A. Hematuria B. Hematuria	A. Axillary lesion B. Inguinal nodes	A. Transurethral fulguration B. Tumor cryotherapy and partial cystectomy	A. Died within 4 months B. NR
Meyer, Cancer (1974), 4426038	3 patients A. 69yo Male B. 60yo Female C. 42yo Male	A. Incidental B. Hematuria C. Incidental	A. Widespread B. Unknown C. Lungs	A. Chemotherapy B. Partial cystectomy C. TUR	A. NR B. Died 16 months after resection C. Died 2 months after resection
Silverstein et al, JAMA (1974), 4408302	56yo Male	Hematuria	Lymph nodes	Intratumor injection of BCG vaccine followed by partial cystectomy	Alive at 8 month follow-up
Tolley et al, British Journal of Clinical Practice (1975), 1191491	48yo Female	Hematuria	Absent	Radical cystectomy	NR
Chin et al, Journal of Urology (1982), 7062434	70yo Female	Hematuria, voiding, symptoms, suprapubic pain, fatigue	Bowel	Partial cystectomy Colectomy	NR
Stein and Kendall, Journal of Urology (1984), 6387180	50yo Male	Hematuria	Absent	TUR chemotherapy	Alive at 2 year follow-up
Arapantoni-Dadioti et al, European Journal of Surgical Oncology (1995), 7851567	28yo Female	Dysuria	Brain Lungs Lymph nodes	Incomplete TUR	2 months after resection
Ergen at al, International Journal of Urology & Nephrology (1995), 8775037	65yo Male	Hematuria Flank pain	Renal pelvis Stomach	Biopsy	Died within 1 week
Demiksesen et al, Urologia Internationalis (2000), 10810279	45yo Female	Hematuria, urinary frequency	Widespread	TUR chemotherapy	NR
Lee et al, Urology (2003), 12893353	46yo Male	Hematuria	Widespread	TUR and high-dose IL-2 immunotherapy	NR
Martinez-Giron, Cytopathology (2008), 18713248	49yo Male	Hematuria	NR	NR	NR
Efesoy and Cayan, Medical Oncology (2011), 21042956	60yo Female	Hematuria weight loss	Lungs	TUR	Died 7 months after resection
Nair et al, Journal of Clinical Oncology (2011), 21189399	54yo Male	Hematuria	Widespread including ureteral and renal pelvic tumors	TUR and laser ablation of ureteral and renal pelvic tumors Chemotherapy	Died within 3 months of TURBT
Charfi et al, Case Reports Pathology (2012), 23133774	54yo Male	Unknown	Lymph nodes	TUR	Died within 1 month
Paterson et al, Central European Journal of Urology (2012), 24578971	84yo Male	Incidental	No other metastatic lesions	None	NR
Wisenbaugh et al, Current Urology (2012), 24917713	4 patients A. 81yo Male B. 84yo Male C. 85yo Male	A. Hematuria and voiding symptoms B. Incidental C. Hematuria	A. Solidary B. Small bowel C. Widespread D. Lymph node small	A. TUR B. TUR C. TUR D. TUR	A. Alive at 10 months B. Died at 4 months C. Died within 4 months D. Died within 5 months
Rishi et al, International Journal of Surgical Pathology (2014), 23794493	D. 62yo Female 61yo Female	D. Incidental Hematuria dysuria	bowel widespread Brain Lung Skin	TUR Brain radiotherapy High-dose interferon Temozolomide	Died with 2 months
Meunier et al, Case Reports Pathology (2015), 26106499	55yo Female	Hematuria	Liver Spleen Lung	Checkpoint inhibitor	NR
Shukla et al, Journal Endourology Case Reports (2016), 27579421	60yo Male	Hematuria	Widespread	TUR	Alive at 1 year follow-up
Current report	49yo Female	Hematuria	Brain	Brain SBRT, checkpoint inhibitors	-

TUR-transurethral resection; SBRT-stereotactic body radiotherapy; NR-not reported.

there was limited evidence she would benefit from more invasive surgery. We elected to administer SBRT for her brain lesions, offer systemic therapy with combined checkpoint inhibitor immunotherapy, and manage her bladder metastasis conservatively. Growing evidence suggests the efficacy of SBRT in melanoma, despite previous consideration that this tumor was 'radioresistant,' and possible synergistic effects of radiation with immunotherapy, the so-called 'abscopal effect.'

Conclusion

Reported cases of metastatic melanoma to the bladder are rare. While long-term survival of patients with metastatic melanoma is rare, evolving treatment strategies and increasing acceptance of a survival benefit to metastasectomy in certain settings poses significant challenges to management. Integrating urologic treatments into a multidisciplinary strategy is important in managing these patients.

Conflict of interest statement

None to declare.

References

- Dasgupta T, Brasfield R. Metastatic melanoma. A clinicopathological study. Cancer. 1964;17:1323–1339.
- Stein BS, Kendall AR. Malignant melanoma of the genitourinary tract. J Urol. 1984;132:859–868.
- Watson M, Geller AC, Tucker MA, et al. Melanoma burden and recent trends among non-Hispanic whites aged 15-49 years, United States. Prev Med. 2016.
- 4. Maverakis E, Cornelius LA, Bowen GM, et al. Metastatic melanoma A review of current and future treatment options. *Acta Derm Venereol*. 2015;95:516—524.
- Howard JH, Thompson JF, Mozzillo N, et al. Metastasectomy for distant metastatic melanoma: Analysis of data from the first multicenter selective lymphadenectomy trial (MSLT-I). Ann Surg Oncol. 2012;19:2547–2555.