

Available online on 15.07.2014 at <http://jddtonline.info>**Journal of Drug Delivery and Therapeutics**

Open access to Pharmaceutical and Medical research

© 2014, publisher and licensee JDDT, This is an Open Access article which permits unrestricted noncommercial use, provided the original work is properly cited

RESEARCH ARTICLE

THE HEPATOPROTECTIVE AND ANTIFIBROTIC POTENTIAL OF ROOT EXTRACT OF *ALOCASIA INDICA* LINN. AGAINST CCL₄ INDUCED HEPATIC INJURY AND FIBROSIS IN WISTAR RATSAvijit Choudhury^{*a}, Dr. K. Vasantkumar Pai^a, S. H. Patil^b^a Dept of PG Studies & Research in Industrial Chemistry, Kuvempu University, Shankaraghatta, Karnataka, India.^b Dept of Quality Assurance, Pretox Research Centre, Sachin, Surat, Gujarat, India.**ABSTRACT:**

The hepatoprotective activity of hydro-alcohol extract of roots of *Alocasia indica* Linn. (AI-E) was evaluated against carbon tetrachloride (CCl₄) induced hepatic damage in rats. The AI-E at dose of 400 mg/kg is administered orally once daily for fourteen days. The substantially elevated serum enzymatic levels of serum glutamate oxaloacetate transaminase (AST), glutamate pyruvate transaminase (ALT), alkaline phosphatase (ALP), total lipoprotein (TP), total cholesterol (TC), triglyceride (TG), albumin (ALB), hepatic malondialdehyde (MDA) content, superoxide dismutase (SOD), hyaluronic acid (HA) and liver index were restored towards normalization significantly by the AI-E at dose of 400 mg/kg. AI-E 400mg/kg dose exhibited significant hepatoprotective activity against carbon tetrachloride induced hepatotoxicity in rats. The biochemical observations were supplemented with histopathological examination of rat liver sections. The results of this study strongly indicate that roots of *Alocasia indica* have potent hepatoprotective activity against carbon tetrachloride induced hepatic damage in experimental animals. This study suggests that possible mechanism of this activity may be due to the presence of flavonoids and phenolics compound in the AI-E which may be responsible to hepatoprotective activity.

Keyword: Hepatoprotective, *Alocasia indica*, Carbon tetrachloride, Roots.**INTRODUCTION**

The medicinal plants were a common link between modern and traditional medical sciences as they were the main source of drugs and medicaments¹. The liver is a vital organ of paramount importance involved in the maintenance of metabolic functions and detoxification from the exogenous and endogenous challenges, like xenobiotics, drugs, viral infections and chronic alcoholism. If during all such exposures to the above mentioned challenges the natural protective mechanisms of the liver are overpowered, the result is hepatic injury². Liver diseases remain one of the serious health problems³. In spite of tremendous strides in the modern medicine, there are not much drugs available for the treatment of liver diseases. There are a number of medicinal preparations recommended in the Indian traditional system of medicine "Ayurveda" for the treatment of liver diseases. There are scientific claims to offer significant relief as hepatoprotective⁴.

The *Alocasia indica* Linn. (Family- Araceae) commonly known as Giant Taro is a perennial herb found throughout greater part of India. According to ayurvedic literature survey, different parts of this plant are traditionally used in jaundice, antioxidant, analgesic, antiarthritic, disease of abdomen, spleen inflammation⁵. It has also reported to use in the treatment of piles⁶. The leaves juice is used as digestive, astringent, laxative, diuretic and rheumatic arthritis and antifungal properties^{7,8}. This plant contains flavonoids, cynogenetic

glycosides, ascorbic acid, gallic acid, mallic acid, oxalic acid, alocasin, amino acids, succinic acid, and β-lectines.

Silymarin, one of these compounds, was used as a standard reference and exhibited significant hepatoprotective and antioxidant activity against CCl₄-induced hepatotoxicity in rat models^{9,10}. Carbon tetrachloride accumulates in hepatic parenchyma cells and is metabolised to C-Cl₃ by liver cytochrome P450-dependent monooxygenases¹¹. One of the principal causes of CCl₄- induced liver injury is lipid peroxidation induced and accelerated by free radical derivatives of CCl₄¹².

The roots of *Alocasia indica* are used for the treatment of jaundice in traditional system of medicine. However, there is lack of scientific report regarding the hepatoprotective activity of *Alocasia indica*. The present investigation is an endeavor to validate the scientific use of hydro-ethanolic extract of the *Alocasia indica* (AI-E) against carbon tetrachloride induced hepatic damage in experimental animals.

For correspondence:*Mr. Avijit Choudhury**

Dept. of PG Studies and Research

In Industrial Chemistry, Kuvempu University

Shankaraghatta – 571451, Karnataka, India

E-mail: avijitcology@rediffmail.com, Mob. No:

+918866825880

Tel. No: +91 261-2911477, Fax. No: +91 261-2911478

MATERIALS AND METHODS

Plant material

The fresh roots of *Alocasia indica* Linn. used in the present study were collected from local areas of Ibrahimpatnam, Hyderabad, India in the month of February (winter) 2013. The plant species was authenticated by Prof. B. Amarendhar Reddy, M.sc (Botany), Sai Gouthami College, Ibrahimpatnam, R.R. District, India and the voucher herbarium specimen was deposited in the institute's herbarium. The fresh roots of *Alocasia indica* Linn. were separated from plant, washed under running tap water and then with isopropyl alcohol (5%) followed by distilled water. Roots were cut into small pieces and allowed it to shed dry (temperature 30°C, relative humidity 45 -55%) for 15 days and then homogenized to get a coarse powder. This powder was stored in an air tight container and used for further successive extraction.

Preparation of Extract: Hydro-alcoholic extract (by cold maceration method)

About 250 g of the powder was extracted with hydro-alcohol (ethanol- 95% and water in 1:1 proportion) at room temperature by cold maceration method¹³. The filtrate was collected and concentrated on heating mantle at 45°C till a syrupy mass was obtained. Then the extract was again dried by using rotary evaporator under controlled condition of temperature and pressure. The extract thus obtained was preserved at - 4°C. The percentage yield was found to be 6.14 g.

Chemicals

Silymarin was used as the reference drug (positive control); carbon tetrachloride (CCl₄), purchased from Merck Specialities Pvt. Ltd. Mumbai, (India); total cholesterol (TC), triglyceride (TG), total lipoprotein (TP), serum albumin (SA), alanine aminotransferase (ALT), aspartate aminotransferase (AST), alkaline phosphatase (ALP), hepatic malondialdehyde (MDA), and superoxide dismutase (SOD) commercial assay kits were purchased from Erba Diagnostics Mannheim GmbH, Mumbai, (India); total hyaluronic acid (HA), obtained from Span Diagnostics Ltd. Mumbai (India), all kits were for animals; all chemicals and reagents, unless specified otherwise, were of analytical grade and were not purified, dried or pretreated, and purchased from commercial sources.

Animals and Experimental procedure:

Male Wistar rats (10 weeks old, 250-300g) were obtained from animal centre of Pretox Research Centre, Sachin, Surat, Gujarat, India. The rats were housed in plastic cages under identical conditions (12/ 12 h light /dark cycle), in environmentally controlled rooms (22±3°C temperature, 50±20% relative humidity), including free access to both food (standard rat chow) and tap water. Animal care and treatment were conducted in compliance with Committee for the Purpose of Control and Supervision on Experiments on Animals (CPCSEA) guidelines. The experimental protocol was approved by the institutional animal ethics committee (IAEC protocol no.PRC/AFC/2012/26) of Pretox Research Centre, Sachin, Surat, Gujarat, India

They were allowed for acclimation under climate-controlled conditions for a week before use. We compared survival in all groups throughout the treatment. All animals were carefully monitored, and the number of dead rats was recorded every day.

Acute toxicity study:

Acute toxicity study was carried out according to the Organization of Economic Co-operation and Development (OECD) guideline for testing of chemicals, TG425¹⁴, 10 female Wistar rats were randomly divided into two groups of five animals. The AI-E at a single dose of 2000mg/kg body weight was given orally to one at a time, at a minimum of 48-hour intervals in test group, if the animal dies; conduct the main test to determine the LD₅₀. If the animal survives, dose four additional animals sequentially so that a total of five animals are tested. However, if three animals die, the limit test is terminated and the main test is performed. The LD₅₀ is greater than 2000mg/kg if three or more animals survive. The control group received vehicle. Body weight, signs of toxicity and mortality were observed after the administration at the first, second, fourth and sixth hour and once daily for 14 days. On the day 15, all rats were fasted for 12-16h, and then sacrificed by an intraperitoneal injection (Overdose 60mg/kg) Ketamine hydrochloride for necropsy examination. The internal organs were excised and weighed. The gross pathological observations of the tissues were performed.

Animal model and drug treatment:

The rats were treated by subcutaneous injection of CCl₄ (with an initial dose of 4 ml/kg followed by 30 ml/kg doses) twice a week (40%, diluted in olive oil) for 14 weeks (from the end of tenth-week, 2 rats were selected every week for pathological observation, until model control rats were established) with the exception of normal control group which were treated with olive oil only¹⁵. Rats were randomly divided into four groups (n = 10): (a) normal control rats receiving distilled water, (b) CCl₄ rats receiving distilled water, (c) CCl₄ rats receiving Silymarin (100 mg/kg, mixed with distilled water),² and (d) CCl₄ rats receiving AI-E (400mg/kg), each given by gavages once daily for 8 weeks starting from the 14 week onset of CCl₄ treatment rats. The model control group and the normal control group were given equal volume of distilled water. The rats were killed; liver in fasted status (12-16h) after 22 weeks. The liver was immediately removed and weighed after blood was collected from the abdominal aorta. Liver samples were fixed in neutralized formalin for pathological examination. Blood samples were centrifuged at 3000 rpm for 10 min at 4°C to obtain blood serum.

Measurement of liver and biochemical assay:

Liver index were calculated as liver weight divided by body weight. The activities of AST, ALT, and ALP the contents of HA, TC, TG, TP, ALB the levels of MDA and SOD, were determined using analysis kits.

Histopathological observations:

The liver specimens were fixed with 10% neutral formalin and embedded in paraffin. The paraffin

embedded liver tissues were sliced into 4 μm pieces and stained with Hematoxylin–Eosin (H-E) and Masson–Trichrome (M-T), respectively, for photomicroscopic assessment. A numerical scoring system for histologically assessing the extent of fibrosis was adapted from the formula of Scheuer¹⁶, with minor modification⁸.

Briefly, fibrosis was staged as:

Stage 0: no fibrosis; Stage 1: enlarged, fibrous portal tracts; Stage 2: periportal or portal-portal septa, but intact architecture; Stage 3: fibrosis with architectural distortion; stage 4: probable or definite cirrhosis.

Additionally, hepatocyte necrosis or degeneration severity was also graded as:

Grade 0: no hepatocyte necrosis or degeneration; Grade 1: focal necrosis or degeneration of hepatocytes (mild, lesion <3); Grade 2: multifocal necrosis or degeneration of hepatocytes (moderate, lesion >3); Grade 3, locally extensive or diffuse necrosis or degeneration of hepatocytes (severe). The liver scoring examination was performed by a pathologist who was blinded to rats' treatment assignment. Fibrosis and hepatocyte scores were given after the pathologist had examined throughout three different areas in the tissue slide for each rat.

STATISTICAL ANALYSIS

All values were expressed as the means \pm S.E.M. (standard error of means). Significant differences

between the groups were statistically analyzed using an one-way analysis of variance (ANOVA), followed by Tukey's Multiple Comparison Test, while liver histopathologic examination data was evaluated using SPSS 17.0 package, $P < 0.01$ and < 0.001 considered statistically significant.

RESULTS

Acute toxicity study of AI-E:

In the acute toxicity study, the behavioural signs of toxicity observed in the rats at 2000 mg extract/kg body weight were rubbing of nose and mouth on the floor of the cage and restlessness. Gross pathological study showed no abnormality in all the organs examined. Absence of death in test dose group showed that the LD₅₀ of the AI-roots extract is greater than 2000 mg extract/kg body weight.

Protective effects of AI-E on serum index of CCl₄-injured liver fibrotic rats:

The activities of AST, ALT and ALP in serum were significantly reduced by AI-E, the contents of MDA and HA in serum were significantly reduced by AI-E, and meanwhile the levels of TP and ALB in serum were also increased by AI-E. The activities of ALT, the contents of HA and TC in serum were significantly reduced by Silymarin, and meanwhile the levels of TP and SOD in serum were also increased by Silymarin (Table 1).

Table 1: Effects of AI-E on serum index in CCl₄ injured liver fibrotic rats.

	Normal	CCl ₄	Silymarin	AI-E
AST	144.73 \pm 7.86	394.92 \pm 16.40 ^{###}	186.87 \pm 9.27 ^{#####}	197.43 \pm 11.52 ^{#####}
ALT	56.33 \pm 2.09	282.85 \pm 6.04 ^{###}	67.26 \pm 7.99 ^{#####}	59.64 \pm 5.19 ^{***}
ALP	147.66 \pm 9.57	268 \pm 17.23 ^{###}	164 \pm 13.75 ^{***}	159 \pm 14.86 ^{***}
TP	6.59 \pm 0.19	3.27 \pm 0.21 ^{###}	5.49 \pm 0.14 ^{#####}	5.26 \pm 0.22 ^{#####}
TC	85.73 \pm 1.71	159.36 \pm 3.91 ^{###}	90.66 \pm 2.80 ^{#####}	105.28 \pm 2.80 ^{#####}
ALB	3.58 \pm 0.10	2.65 \pm 0.11 ^{###}	3.41 \pm 0.08 ^{#####}	3.33 \pm 0.09 ^{#####}
MDA	1.69 \pm 0.03	2.97 \pm 0.13 ^{###}	2.18 \pm 0.09 ^{#####}	1.57 \pm 0.07 ^{***}
SOD	93.60 \pm 0.45	92.70 \pm 0.37	93.1 \pm 1.39	95.30 \pm 1.54 ^{###}
HA	54.30 \pm 2.51	87.20 \pm 1.83 ^{###}	63.30 \pm 2.51 ^{#####}	51.40 \pm 2.79 ^{**}
LI	3.35 \pm 0.08	3.88 \pm 0.05 ^{###}	3.52 \pm 0.06 ^{#####}	3.39 \pm 0.05 ^{***}
LV	3.56 \pm 0.08	4.02 \pm 0.08 ^{###}	3.74 \pm 0.04 ^{#####}	3.43 \pm 0.05 ^{#####}

Represents statistical significance vs. Normal control.

* Represents statistical significance vs. CCl₄.

P < 0.01, *P < 0.001

#P < 0.05, ## P < 0.01, ### P < 0.001.

Effect of AI-E on liver homogenate index:

Results showed that liver AST activities and MDA production were obviously decreased by AI-E (400 mg/kg) treatment ($P < 0.01$), liver ALT production and

the content of TC ($P < 0.001$) were markedly decreased by AI-E (400 mg/kg) treatment as compared with model control group. Whereas liver SOD, TG activity and LI were no significant difference when compared with model control group (Table 2).

Table 2: Effects of AI-E on liver indicators in CCl₄ injured liver fibrotic rats.

	Normal	CCl ₄	Silymarin	AI-E
AST	44.07 ± 5.67	78.01 ± 6.19 ^{###}	55.11 ± 4.68 ^{####}	58.38 ± 6.81 ^{**}
ALT	32.10 ± 7.34	44.83 ± 5.46 ^{###}	25.18 ± 5.87 ^{***}	20.39 ± 5.15 ^{####}
TC	85.73 ± 1.71	159.36 ± 3.91 ^{###}	90.66 ± 2.80 ^{####}	105.28 ± 2.80 ^{####}
TG	0.12 ± 0.03	0.27 ± 0.07 ^{###}	0.26 ± 0.07 ^{###}	0.24 ± 0.07 ^{###}
MDA	8.77 ± 1.45	10.28 ± 2.82	8.88 ± 1.34	6.96 ± 1.13 ^{**}
SOD	11.49 ± 0.87	11.16 ± 0.79	11.19 ± 0.64	12.16 ± 1.54
LI	2.14 ± 0.06	3.21 ± 0.07 ^{###}	2.86 ± 0.06 ^{####}	3.26 ± 0.06 ^{###}

Represents statistical significance vs. Normal control.

P < 0.01, *P < 0.001 ## P < 0.01, ###P < 0.001.

* Represents statistical significance vs. CCl₄.**Effects of AI-E on pathological examination**

Liver histopathological examination showed no histological abnormalities in normal control liver, portal areas were clear, the hepatic lobular architecture was normal, did not see connective tissue proliferation (Fig. 1A and B); liver tissue in untreated CCl₄ injured rats had more steatosis, cell necrosis and inflammatory infiltration than those in normal control rats. Histological abnormalities in model rat livers also showed apparent

formation of fibrotic septa, encompassing regenerated hepatocytes into pseudolobules, the surface of liver was unsmooth, lobular structure was damaged, and accompanied by higher collagen content in the liver, which fulfilled the diagnostic standard for chronic hepatitis (Fig. 1C and D); AI-E (400 mg/kg) treatment markedly alleviated the degree of liver fibrosis and significantly lowered collagen deposited (Table 3 and Fig. 1E and F).

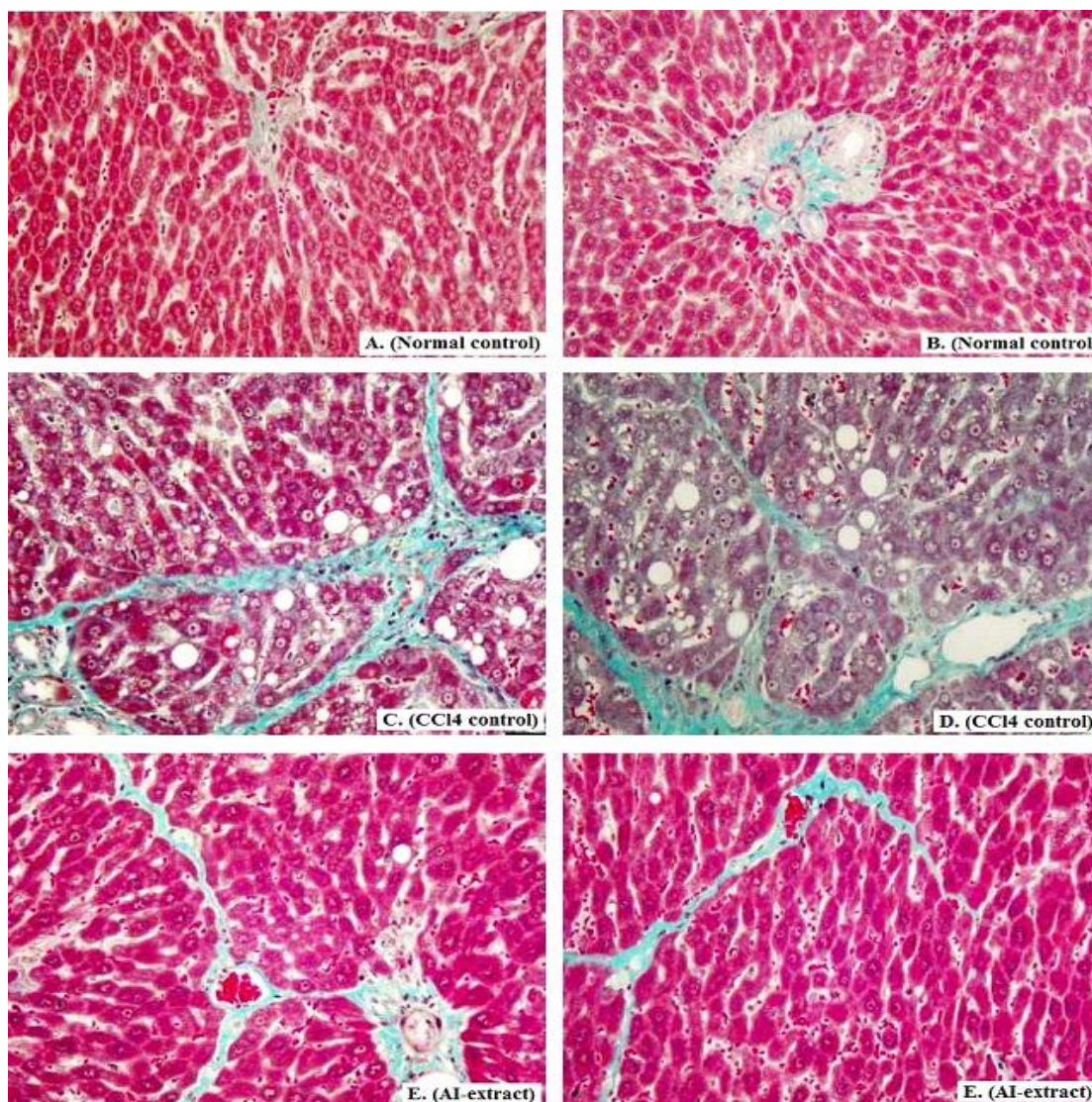

Figure 1: Histological image of liver tissues. The normal lobular architecture with central veins and radiating hepatic cords in normal control rat (A and B). Fatty degeneration, necrosis, infiltration of inflammatory cells and apparent formation of fibrotic septa in the CCl₄ model rat (C and D). The degree of liver damage and fibrosis were significantly reduced in the AI-E (400 mg/kg) treatment rat (E and F). Magnification of microscope is 200X.

Table 3: Effects of AI-E on the pathological grading of CCl₄ injured liver fibrotic rats.

Group	Animal number	Normal	Mild	Moderate	Severe	P
Normal	10	10	0	0	0	
CCL ₄	10	0	0	5	6	
Silymarin	10	0	4	4	0	0.002
AI-E	10	0	4	4	0	0.002

The P values were compared with CCL₄ treatment group.

DISCUSSION AND CONCLUSION

In this present study, AI-E was evaluated for the hepatoprotective activity using CCl₄ induced hepatotoxicity in rat. CCl₄ is being used extensively to investigate hepatoprotective activity on various experimental animals^{17,18}. The changes associated with CCl₄ induced liver damage are similar to that of acute viral hepatitis, due to preferred as the experimental model^{19,20}. The ability of a hepatoprotective drug to reduce the injurious effects or to preserve the normal hepatic physiological mechanisms that have been disturbed by a hepatotoxin is the index of its protective effects²¹. The hepatotoxicity induced by CCl₄ is due to its metabolite CCl₃, a free radical that alkylates cellular proteins and other macromolecules with a simultaneous attack on polyunsaturated fatty acids, in the presence of oxygen, to produce lipid peroxides, leading to liver damage²². Hepatocellular necrosis leads to elevation of the serum marker enzymes, which are released from the liver into blood²³. The increased levels of AST, ALT, ALP and serum bilirubin are conventional indicators of liver injury^{24,25}.

Many cases it was found that oxidative damage is a substrate for hepatic fibrogenesis. Oxidative stress has been considered as a major molecular mechanism involved in CCl₄ toxicity²⁶. Previous reports have shown that oxidative stresses play an important role for the inactivation of Kupffer cells in the initial CCl₄-induced rat liver fibrosis^{27,28}.

Hepatic fibrosis is usually initiated by hepatocyte damage. Biologic factors (such as hepatitis virus, bile duct obstruction, cholesterol overload, schistosomiasis, etc.) or chemical factors (such as CCl₄ administration, alcohol intake, etc.) were known to contribute to liver

fibrosis. The incidence of chronic fibrosis is high, but there have been no satisfactory agents with ascertained effectiveness and few side effects. So, finding effective ways to inhibit liver fibrosis and prevent the development of cirrhosis are of great significance.

In this study, CCl₄-induced liver fibrosis model was established to investigate the anti-fibrotic effects of AI-E in vivo. The results have shown that the rats receiving CCl₄ caused a significant elevation of liver index, serum ALT, AST, and HA, while after treatment with AI-E these indexes were markedly reduced. Moreover, the degrees of pathological changes followed chronic intoxication with CCl₄ which were also ameliorated remarkably by AI-E treatment, indicating AI-E have positive antifibrotic effects.

In this present study, CCl₄-induced increased serum AST and ALT were significantly suppressed by treating with AI-E. In chronic liver diseases such as alcoholic hepatitis, hepatic fibrosis, hepatic cirrhosis, the serum ALB and TP levels were reduced due to protein synthesis disorder in hepatocytes²⁹. As Table 1 showed, treatment with AI-E elevated the ALB and TP levels revealed the ability of enhancement of liver cells regeneration.

In conclusions, the hydro-alcoholic extracts of root of *Alocasia indica* Linn. exhibited protective effect against CCl₄-induced hepatotoxicity and possess antifibrotic activities. The result supports the use of the plant as described in folk medicine, that the root of plant can be used to treat liver and gastric disorders. Further studies are required to isolate the active constituents involved in the antifibrotic and hepatoprotective activity of the plant.

CONFLICT OF INTEREST:

The author declare that there is no conflict of interest

REFERENCES

- Lalitha KG, Sethuraman MG. Anti-inflammatory activity of roots of *Ecbolium viride* (Forsk). Merrill. Journal of Ethnopharmacology, 2010, 128, 248-250.
- Ramachandra SS, Quereshi, A.A., Swamy AHM, Patil T, Prakash T, Prabhu K, et al. Hepatoprotective activity of *Calotropis procera* flowers against paracetamol-induced hepatic injury in rats. Fitoterapia, 2007, 78, 451-454.
- Baranisrinivasan P, Elumalai EK, Sivakumar C, Viviyan TS, David E. Hepatoprotective effect of *Enicostemma littorale* blume and *Eclipta alba* during ethanol induced oxidative stress in albino rats. International Journal of Pharmacology, 2009, 5, 268-272.
- Rao GMM, Rao CV, Pushpangadan P, Shirwaikar A. Hepatoprotective effects of rubiadin, a major constituent of *Rubia cordifolia* Linn. Journal of Ethnopharmacology, 2006, 103, 484-490.
- Kirtikar KR, Basu BD. Indian medicinal plant. Vol. 4, second ed. Dehradun: M/S Bisen Singh Mahendrapal Sing, 1975, pp. 2617-2618.
- Kirtikar KR, Basu, BD. Indian Medicinal Plants Text, Vol. 2, fourth ed. International Distributors, Dehradun, 1995, pp. 278-279.
- Nadkarni KM. Indian Materia Medica. Quality control methods for medicinal plants materials, Popular prakashan Ltd, Mumbai. World Health Organization, Geneva, 1998, pp. 64-72.
- Chong LW, Hsu YC, Chiu YT, Yang KC, Huang T. Anti-fibrotic effects of thalidomide on hepatic stellate cells and dimethylnitrosamine-intoxicated rats. Journal of Biomedical Science, 2006, 13, 403-418.
- Letteron P, Labbe G, Degott C, Berson A, Fromenty B, Delaforge M, et al. Mechanism for the protective effects of silymarin against carbon tetrachloride-induced lipid

- peroxidation and hepatotoxicity in mice. Evidence that silymarin acts both as an inhibitor of metabolic activation and as a chain breaking antioxidant. *Biochemical Pharmacology*, 1990, 39, 2027-2034.
10. Matkowski A. Plant in vitro culture for the production of antioxidants – A review. *Biotechnology Advances*, 2008, 26, 548-560.
 11. Recknagel RO. A new direction in the study of carbon tetrachloride hepatotoxicity. *Life Science*, 1983, 33, 401-408.
 12. Maling HM, Eichelbaum FM, Saul W, Spies IG, Brown GAB, Gillette JR. Nature of protection against carbon tetrachloride induced hepatotoxicity produced by pretreatment with dibenamine N-chloro ethyldipenzylamine. *Biochemical Pharmacology*, 1974, 23, 1479-1491.
 13. Didry N, Duberwil L, Tratin F, Pinkas M. Antimicrobial activity of aerial parts of *Drosera peltata* Smith. on oral bacteria. *Journal of Ethnopharmacology*, 1998, 60, 215-228.
 14. The Organisation of Economic Co-operation and Development (OECD). The OECD Guideline for Testing of Chemical: 425 Acute Oral Toxicity, OECD, Paris, 2006, pp. 1-27.
 15. Zou WQ, Gambetti P, Dong Z, Yuan J, Xiao X, Zheng M, et al. A novel human disease with abnormal prion protein sensitive to protease. *Ann. Neurol*, 2008, 63, 697-708.
 16. Scheuer, PJ. Classification of chronic viral-hepatitis—a need for reassessment. *Journal of Hepatology*, 1991, 13, 372-374.
 17. Rao GMM, Vijayakumar M, Rao CV, Rawat AKS, Mehrotra S. Hepatoprotective effect of *Coccinia indica* against carbon tetrachloride induced hepatotoxicity. *Natural Product Sciences*, 2003, 9, 13-17.
 18. Bhathal PS, Rose NR, Mackay IR, Whittingham S. Strain differences in mice in carbon tetrachloride induced liver injury. *British Journal of Experimental Pathology*, 1983, 64, 524-533.
 19. James GWL, Pickering RW. The protective effect of a novel compound RU- 18492 on galactosamine induced hepatotoxicity in rats. *Drug Research*, 1976, 26, 2197–2199.
 20. Suja, SR, Latha PG, Pushpangadan P, Rajasekharan S. Evaluation of hepatoprotective effects of *Helminthostachys Zeylanica* (L.) Hook against carbon tetrachloride induced liver damage in wistar rats. *Journal of Ethnopharmacology*, 2004, 92, 61–66.
 21. Yadav NP, Dixit VK. Hepatoprotective activity of leaves of *Kalanchoe pinnata* Pers. *Journal of Ethnopharmacology*, 2003, 86, 197-202.
 22. Bishayee A, Sarkar A, Chatterjee M. The hepatoprotective activity of carrot (*Daucus carota* L.) against carbon tetrachloride intoxication in mouse liver. *Journal of Ethnopharmacology*, 1995, 47, 69-74.
 23. Ashok SK, Somayaji SN, Bairy KL. Hepatoprotective effects of *Ginkgo biloba* against carbon tetrachloride induced hepatic injury in rats. *Indian Journal of Pharmacology*, 2001, 33, 260–266.
 24. Achliya GS, Wadodkar SG, Dorle AK. Evaluation of hepatoprotective effect of *Amalkadi Ghrita* against carbon tetrachloride induced hepatic damage in rats. *Journal of Ethnopharmacology*, 2004, 90, 229-232.
 25. Thabrew MI, Joice PDTM., Rajatissa WA. Comparative study of efficacy of *Paetta indica* and *Osbeckia octandra* in the treatment of liver dysfunction. *Planta Medica*, 1987, 53, 239-241.
 26. Hernandez-Munoz R, Diaz-Munoz M, Lopez V, Lopez-Barrera F, Yanez L, Vidrio S, et al. Balance between oxidative damage and proliferative potential in an experimental rat model of CCl₄-induced cirrhosis: Protective role of adenosine administration. *Hepatology*, 1997, 26, 1100-1110.
 27. Luckey SW, and Petersen DR. Activation of Kupffer Cells During the Course of Carbon Tetrachloride-Induced Liver Injury and Fibrosis in Rats. *Experimental and Molecular Pathology*, 2010, 71, 226-240.
 28. Muriel P, Escobar Y. Kupffer cells are responsible for liver cirrhosis induced by carbon tetrachloride. *Journal of Applied Toxicology*, 2003, 23, 103-108.
 29. Yen MH, Weng TC, Liu SY, Chai CY, Lin CC. The hepatoprotective effect of *Bupleurum kaoi*, an endemic plant to Taiwan, against dimethylnitrosamine induced hepatic fibrosis in rats. *Biological & Pharmaceutical Bulletin*, 2005, 28(3), 442-448.