

The University of Notre Dame Australia ResearchOnline@ND

Medical Papers and Journal Articles

School of Medicine

2019

Cyanoacrylate closure for peripheral veins: Consensus document of the **Australasian College of Phlebology**

Kurosh Parsi

Stefania Roberts

Mina Kang

Stephen Benson

Luke Baker

See next page for additional authors

Follow this and additional works at: https://researchonline.nd.edu.au/med_article



Part of the Medicine and Health Sciences Commons

This article was originally published as:

Parsi, K., Roberts, S., Kang, M., Benson, S., Baker, L., Berman, I., Bester, L. J., Connor, D. E., Dinnen, P., Grace, J., Stirling, A., Ibrahim, N., Lekich, C., Lim, A., Matar, L., Nadkarni, S., Paraskevas, P., Rogan, C., Thibault, P. K., Thibault, S., van Rij, A., & Yang, A. (2019). Cyanoacrylate closure for peripheral veins: Consensus document of the Australasian College of Phlebology. Phlebology: The Journal of Venous Disease, Early View (Online First).

Original article available here:

https://doi.org/10.1177/0268355519864755



Authors Kurosh Parsi, Stefania Roberts, Mina Kang, Stephen Benson, Luke Baker, Ivor Berman, Lourens J. Bester, David E. Connor, Paul Dinnen, Joseph Grace, Andrew Stirling, Nabeel Ibrahim, Christopher Lekich, Adrian Lim, Luke Matar, Sanjay Nadkarni, Peter Paraskevas, Christopher Rogan, Paul K. Thibault, Simon Thibault, Andre van Rij, and Anes Yang

This is the author's version of an article published in *Phlebology: The Journal of Venous Disease*, 1 August, 2019 available online at https://journals.sagepub.com/doi/10.1177/0268355519864755

Parsi, K., Roberts, S., Kang, M., Benson, S., Baker, L., Berman, I., Bester, L.J., Connor, D.E., Dinnen, P., Grace, J., Stirling, A., Ibrahim, N., Lekisch, C., Lim, A., Matar, L., Nadkarni, S., Paraskevas, P., Rogan, C., Thibault, P.K., Thibault, S., van Rij, A., and Yang, A. (2019) Cyanoacrylate closure for peripheral veins: Consensus document of the Australasian College of Phlebology. *Phlebology: The Journal of Venous Disease, Online First*. doi: 10.1177/0268355519864755

Consensus Document

Cyanoacrylate Closure for Peripheral Veins: Consensus Document of the Australasian College of Phlebology (ACP)

Kurosh Parsi^{1,2,3}, Stefania Roberts⁴, Mina Kang^{1,2,3}, Stephen Benson⁵, Luke Baker⁶, Ivor Berman⁷, Lourens J. Bester⁸, David E. Connor^{1,2,3}, Paul Dinnen⁹, Joseph Grace¹⁰, Andrew Stirling¹¹, Nabeel Ibrahim^{12,13}, Christopher Lekich¹⁴, Adrian Lim^{15,16}, Luke Matar¹⁷, Sanjay Nadkarni¹⁸, Peter Paraskevas¹⁹, Christopher Rogan^{13,20,21}, Paul K. Thibault²², Simon Thibault²², Andre van Rij²³, Anes Yang^{1,2,3}

- Department of Dermatology, St Vincent's Hospital, Sydney, Australia
- ² Faculty of Medicine, University of New South Wales
- Dermatology, Phlebology and Fluid Mechanics Laboratory, St Vincent's Centre for Applied Medical Research, Sydney, Australia
- ⁴Victoria Vein Clinic, Melbourne, Australia
- 5 Benson Skin Institute, Auckland, New Zealand
- Department of Medical Imaging, Westmead Hospital, Sydney, Australia
- ⁷Specialist Vein Care, Victoria, Australia
- University of Notre Dame, Sydney, Australia
- 9 Gold Coast Vascular Centre, Gold Coast, Australia
- North Shore Medical Group, Sydney, Australia
- ¹¹ Vein Remedies Clinic, Launceston, Australia
- ¹² Sydney Centre for Venous Disease, Sydney, Australia

- ¹³ Macquarie University Hospital, Sydney, Australia
- ¹⁴ Vein Doctors Group, Queensland, Australia
- ¹⁵ Department of Dermatology, The Royal North Shore Hospital, Sydney, Australia
- ¹⁶ Faculty of Medicine, University of Sydney, Sydney, Australia
- ¹⁷ The Vein Clinic, Perth, Australia
- ¹⁸ Endovascular WA, Perth, Australia
- ¹⁹ Paras Clinic, Melbourne, Australia
- ²⁰ Department of Medical Imaging, Sydney Adventist Hospital, Sydney, Australia
- ²¹ Department of Medical Imaging, Royal Prince Alfred Hospital, Sydney, Australia
- ²²Central Vein and Cosmetic Medical Centre, Newcastle, Australia
- ²³ Department of Surgical Sciences, Dunedin School of Medicine, University of Otago, New Zealand

Corresponding Author:

A/Professor Kurosh Parsi, MBBS, MSc (Med), PhD, FACP, FACD Dermatology, Phlebology and Fluid Mechanics Research Laboratory St. Vincent's Centre for Applied Medical Research Level 8, Lowy-Packer Building, 405 Liverpool Street, Darlinghurst NSW 2010, AUSTRALIA

Phone: + 61 2 8382 4935, Fax: + 61 2 8382 4971

kurosh.parsi@svha.org.au

Total Word Count:

Key Words: n-BCA, Glue, Cyanoacrylate, Saphenous vein, Endovascular

ABSTRACT

Background

Cyanoacrylates (CA) are fast-acting strong adhesives used in a variety of applications in procedural medicine including closure of superficial wounds, embolisation of truncal vessels pre-operatively, vascular anomalies, visceral false aneurysms, endoleaks, gastrointestinal varices and gastrointestinal bleeding. More recently, catheter-directed Cyanoacrylate Adhesive Closure (CAC) was introduced as an alternative to endovenous thermal ablation (ETA) to occlude superficial veins of the lower limbs.

Objectives

To formulate policies for the safe and effective delivery of CAC procedures in Australasia, based on current experience and evidence.

Methods

A panel of phlebologists including vascular surgeons, interventional radiologists, dermatologists and research scientists systematically reviewed the available data on CA products used in medicine and shared personal experience with the procedure. The reviewed material included bibliographic and biomedical data, material safety data sheets and data requested and received from manufacturers.

Results and Recommendations

CAC appears to be an effective treatment for saphenous reflux with occlusion rates at 36 months of 90-95%. We recommend a maximum dose of 10mL of CA per treatment session. Serious complications are rare, but significant. Hypersensitivity to acrylates is reported in 2.4% of the population and is an important absolute contraindication to CAC.¹

Post procedural inflammatory reactions, including hypersensitivity-type phlebitis (HTP), occur in 10-20% of patients. In the long-term, CAC results in foreign-body granuloma formation within 2-12 months of the procedure. We recommend against the use of CAC in patients with uncontrolled inflammatory, autoimmune or granulomatous disorders (e.g. sarcoidosis). Caution should be exercised in patients with significant active systemic disease or infection and in these patients alternative therapies such as thermal ablation and foam sclerotherapy should be considered.

Conclusions

CAC appears to be an effective endovenous procedure, with short term closure rates comparable to ETA and therefore greater efficacy than traditional surgery for treating superficial veins of the lower limbs. Ongoing data collection is required to establish the long-term safety and in particular, the risks associated with immune-mediated or foreign body type reactions.

INTRODUCTION

Cyanoacrylate (CA) adhesives were first patented in 1949 and are well-known fast-acting strong adhesives commonly used for domestic and industrial purposes under brand names such as "Super Glue". These adhesives are administered as liquid monomers that polymerise on contact with free radicals and anions such as those found in water with variable flexibility depending on constituents.

CA differ depending on the length of the carbonyl group of the molecule. N-butyl cyanoacrylate (n-BCA) is the most common adhesive used in medicine and was introduced in the late 1960s for closure of minimum tension wounds and as a substitute for suturing². Since then, the regulatory authorities including the United States (USA) Food and Drug Administration (FDA) have granted approval for a range of products and several medical indications.3, 4 Histoacryl® was the first medical grade adhesive introduced in 1968. The Trufill® preparation was approved by the FDA for treating cerebral arteriovenous malformations (AVMs) in 2000.⁵ In 2012, VenaSeal[™] was registered in Australia as the first n-BCA designed for peripheral venous interventions providing a nonthermal alternative to endovenous thermal ablation (ETA) of the great (GSV) and small saphenous veins (SSV). Since then, other similar products such as VenaBlockTM have gained registration in Australia. In all cases the CA products have been approved by the Australian Therapeutic Goods Administration (TGA) as medical devices and not as drugs for use in humans. This means there is no safety data, phase 1 safety trials or TGA approved Prescriber Information (PI) for their use in a clinical setting. In addition, clinicians have used the drug without full disclosure of its constituent ingredients and in particular the additives and solvents used, which may be associated with immunemediated reactions.

Given the popularity of endovenous procedures, standardisation of techniques and cross specialty procedural training have become necessary. The Australasian College of Phlebology (ACP) has previously released training and procedural standards for other endovenous procedures including endovenous laser ablation (EVLA) and ultrasound-guided sclerotherapy (UGS).⁶ The current document reviews the clinical applications of cyanoacrylate closure (CAC) for lower limb veins in Australasia. We outline the relevant protocols for the assessment, treatment and post-treatment follow-up of superficial venous disease management using CAC.

METHODS

Literature Search and Data Collection

The published scientific, biomedical and regulatory literature was reviewed including MEDLINE and EMBASE, journal articles, product information sheets, material safety data sheets, Australian TGA, Australian Register of Therapeutic Goods (ARTG), National Institute for Health and Excellence (NICE) interventional procedural guidelines and National Industrial Chemical Notification and Assessment Organization [16 December 2018]. Manufacturers of VenaBlockTM and VenaSealTM, Invamed and Medtronic respectively, were contacted to provide information on the physiochemical, safety and regulatory data of each product through a standard set of questions (Appendix 1).

Panel Members

The document was written by the primary authors (KP, SR, MK). A panel from Australia and New Zealand was invited to review the paper and make evidence-based recommendations. This occurred via an initial face-to-face meeting followed by digital communication. The panel had 22 members which included phlebologists, endovascular surgeons, interventional radiologists, dermatologists, research scientists and independent research fellows. The clinician members of the panel all had experience in using CA and significant personal experience in endovenous thermal and non-thermal ablation. None of the panel members had a current conflict of interest to declare. One panel member had served as consultant for Medtronic previously.

Terminology and Abbreviations

Abbreviations used in the current document are summarised in Table 1.

1. PRODUCT REVIEW

Preparations containing medical grade CA have been used as venous occlusive agents, embolic agents and for closure of minimum tension superficial wounds. In this paper, we focus on the use of medical grade CA as occlusive agents to treat peripheral veins and review their established use as embolic and adhesive agents. All products discussed here are n-BCA with the exception of Dermabond® which is an octyl-CA and Onyx® which is not a CA. We also briefly review the use of other acrylates as adhesives in wound dressings. Technical considerations are discussed under Section 5.

- 1.1 Occlusive agents to treat peripheral veins
- 1.2 Embolic agents to treat vascular anomalies
- 1.3 Adhesive agents for closure of superficial wounds
- 1.4 Adhesive agents in dressing and bandages

1.1 Cyanoacrylates as Venous Occlusive Agents

Several CAC systems for treatment of peripheral veins are available but only three products, VenaSealTM, VenaBlockTM and VeinoffTM are registered in Australia on the ARTG⁷ (Fig. 1, Table 2).

1.1.1 VenaSeal™

VenaSeal[™] was initially developed by Dr Rodney Raabe, the original founder of *Sapheon Inc.* along with several co-founders Don Crawford, Monte Madsen, Bruce Choi and Nate Raabe. *Sapheon Inc.* was later acquired by *Covidien* in 2014, itself subsequently acquired by Medtronic (Minnesota, USA). This product obtained CE (Conformité Européene)

marking in 2011 and then received registration with the TGA in 2012 as a medical device (Table 3). The FDA approved the VenaSeal[™] system in 2015 and approval was granted in the Russian Federation in 2017 ⁸. The product is currently in clinical use across most continents.⁹

The VenaSealTM system is a catheter-assisted endovenous method to deliver n-BCA. The n-BCA is delivered via a dispensing gun that is attached to the delivery catheter. The sheath and dilator are high density polyethylene (HDPE) and the delivery catheter is a polytetrafluroethylene (PTFE) product.

Compared to other products in this category, VenaSealTM has the highest viscosity and longest polymerisation time and hence is the slowest to act. Polymerisation begins approximately five seconds after contact with a liquid containing water (such as blood) and extends to three minutes for nearly complete polymerisation (Table 2). The high viscosity of the agent works to prevent extension of the adhesive process to adjoining non-target vessels.

1.1.2 VenaBlock™

This product was developed by Invamed (Ankara, Turkey) and obtained registration with the TGA in 2016 as a medical device (Table 4). VenaBlock[™] is available for both catheter-directed administration as well as direct percutaneous injections. This product is at least 60 times less viscous than VenaSeal[™] but 20 times more viscous than water. It has a very short polymerisation time and is the fastest to act, therefore reducing the possibility of migration and extension (Table 2).

1.1.3 Veinoff™

This product was developed by Invamed for percutaneous injections and was registered with the TGA in 2017. VeinoffTM is the least viscous and comparatively most flexible material after polymerisation with a slightly longer polymerisation time and hence slower action than VenaBlockTM but still faster than VenaSealTM. (Table 2)

1.1.4 Other products

There are new products entering the international market currently not available in Australasia, and therefore not specifically reviewed in this document. VariCloseTM was developed by Biolas Health Inc. (Ankara, Turkey) and is currently not registered in Australasia. Another Turkish product, VenexTM has been developed by Vesta Medical (Ankara, Turkey) is yet to be available in Australia.

1.2 Cyanoacrylates as Embolic Agents

n-BCA products have been used as embolic agents in interventional radiology (IR), interventional neuro-radiology (INR) and endovascular surgery in the treatment of AVMs, portal vein system disease e.g. gastric varices and aneurysms amongst others. Several products are available internationally but only two, Glubran 2® and Histoacryl® are registered with the TGA. Onyx® is also registered with TGA for some of the above applications but is not a CA.

1.2.1 Glubran 2[®]

This product was developed by GEM (Viareggio, Italy) in 1998 and was registered with the TGA in 2009 for internal use in open and laparoscopic surgery and in digestive tract endoscopy, IR and INR.¹⁰

Glubran 2® is composed of n-BCA in addition with the metacryloxysulpholane monomer, which makes its polymer more pliable and stable. The polymerisation reaction is a milder exothermic reaction at 45°C which results in decreased inflammation and histotoxicity compared to Histoacryl® or Trufill®.11

1.2.2 Histoacryl®

Histoacryl[®] was developed in 1968 and is distributed by B-Braun Surgical (Ruby, Barcelona). It obtained re-registration with the TGA in 2013 for embolization of large oesophageal or fundal varices and fixation of reinforcement material on soft tissue¹². Histoacryl[®] is available in both blue and clear colours. Clear colour should be used for embolisation of superficial lesions.

1.2.3 Trufill®

This product was developed by Cordis (Miami Lakes, USA) and was approved by FDA in 2000⁵. It is indicated for the embolization of cerebral AVMs when presurgical devascularization is desired. Trufill® is not registered with the TGA.

1.2.4 Onyx®

Onyx® is not a CA but a non-adhesive liquid embolic agent comprised of ethylene vinyl alcohol (EVOH) copolymer dissolved in DMSO (dimethyl sulfoxide) and suspended micronized tantalum powder to provide contrast for visualization under fluoroscopy. It was developed by ev3 Endovascular, Inc. (Plymouth, USA) and is used to treat AVMs and to occlude vessels where other mechanical agents such as coils and plugs may not be suitable or available. Onyx® is registered with the TGA.

1.2.5 Co-administration of Contrast Agents

Contrast agents are used when the embolization is performed under fluoroscopic guidance. Contrast agents are mixed with adhesives at the time of the procedure to achieve radio-opacity and to alter polymerisation time. Iodised oil (Lipiodol; Villepinte, France) is a popular contrast agent mixed in various ratios with n-BCA before delivery. Warming Histoacryl® and lipiodol mixtures to temperatures close to 40°C decreases the viscosity and makes the injection easier to manage¹³.

1.3 Cyanoacrylates as Skin Adhesive Agents

n-BCA has been used as a wound adhesive agent for the closure of surgical wounds as well as trauma-induced lacerations in areas of low skin tension that are simple, thoroughly-cleansed and have easily approximated skin edges. *Histoacryl® and Indermil®* are registered with the TGA in Australia for this purpose.

1.3.1 Histoacryl®

Histoacryl® was registered as a wound adhesive by the FDA in 2007¹⁴ It is indicated for closure of minimum tension wounds from clean surgical incisions and simple, traumainduced lacerations.

1.3.2 Indermil®

This product was developed by Henkel (Dublin, Ireland) and is registered with the TGA¹⁵

1.3.3 LiquiBand®

This product was developed by Medlogic (Plymouth, UK) and was approved by the Medicines and Healthcare Products Regulatory Agency (MHRA) of the United Kingdom (UK) in 2005. It is indicated for the use in laparoscopic surgical repair of inguinal hernia.

1.3.4 PeriAcryl®

PeriAcryl®was developed by GluStitch *Inc.* (Delta, Canada) and was approved by FDA in 2007 to assist in securing periodontal dressings.

1.3.5 GluStitch®

This product was also developed by GluStitch *Inc.* (Delta, Canada) and was approved by the FDA in 2015 for closure of skin incisions and trauma-induced lacerations.

1.3.6 Dermabond®

This is not an n-BCA, rather, an octyl-CA manufactured by Ethicon (Somerville, USA) registered on ARTG as a Medical Device Class IIa, 171563, adhesive for soft tissue approximation. The rate of contact dermatitis has been suggested to be the highest of all CAs used in medicine reaching up to 2%.¹⁶

1.4 Acrylates as Adhesives in Tapes and Dressings

Two groups of compounds are used as adhesives in dressings and bandages including acrylates and epoxies. CA in general are not used in dressings but other acrylates such as methacrylates are. The potential for cross-reactivity between CA and other acrylates is discussed under 1.7.5.

2. BASIC SCIENCES

2.1 Basic Physiochemistry

Acrylates are plastic compounds commonly found in artificial nail products, paints, varnishes and adhesives. They have numerous applications in medicine, dentistry and in the printing industry.

2.1.1 Molecular structure

Acrylic acid contains the vinyl group CH₂=CH- connected to a carboxylic acid -COOH terminus forming the molecule CH₂=CH-COOH. Acrylates are salts, esters or base conjugates of acrylic acid. CA is an ester -COO- derivative of acrylic acid. The ester group is called carbonyl. The carbonyl group -COO- connects to an alkyl group -R that can be of various lengths (-COOR). One carbon atom would create a methyl-CA -COO-CH₂ derivative. Increasing the length of the carbonyl produces ethyl (-COO-CH₂-CH₂) and butyl -COO-(CH₂)₄ derivatives. The molecule also contains a cyano-group (nitrile; -C=N) (Fig. 2A). Hence, the general formula of CA is CH₂=C(CN)-COOR.

The non-medical adhesive, 'Super Glue' is ethyl 2-CA. All commercial systems currently used in Australasia for venous closure are n-BCA containing the butyl group ($-C_4H_9$) (Fig. 2B). n-butyl stands for normal butyl or $-CH_2-CH_2-CH_2-CH_3$ and implies the butyl group is organised in a linear hydrocarbon chain of four carbon atoms.

2.1.2 Antigenicity and the Molecular structure

The antigenic component of acrylates is thought to be the carboxyl ethyl (-COOH-CH₂-CH₂) functional group. The molecule is less likely to be allergenic if the

hydrocarbon chain is longer than an ethyl group. The extra length results in the masking of the antigenic group. Hence, an acrylate containing a carboxyl butyl group such as n-BCA has less potential for allergenicity than one containing an ethyl group.

2.1.3 Polymerisation of Cyanoacrylates

CA are produced as liquid monomers that when exposed to ionic surfaces readily join to polymerize and form long chain polymers. Exposure of CA monomers to an anion, such as the hydroxyl (-OH) group in water, initiates the polymerisation process with bonding of the ethylene units (Fig. 2C). The polymers form strong resins and effectively adhere closely spaced surfaces¹⁴. CA polymers bond almost instantly to a variety of surfaces including plastic, metal, glass and biological materials.

The polymerisation process is an exothermic reaction releasing heat during the process. Temperatures can reach 40-45°C in the peri-venous space causing mild discomfort, but the heat is not sufficient to damage any adjacent structures. A longer hydrocarbon length results in a slower rate of polymerisation and less exothermic reaction.¹⁷

2.1.4 Production

There are several known methods of synthesizing CA monomers. The following sequence is usually followed in the industrial production of CA:

- 1. Reaction of formaldehyde with a cyanoacetate ester to produce the 2-cyanoacrylate ester, which spontaneously polymerizes.
- 2. Thermal depolymerisation into a liquid monomer. This is typically done under acidic conditions and in the presence of an inhibitor such as sulfur dioxide, phosphorous pentoxide, or nitric oxide to generate the monomer.

- 3. Modification of the monomer by altering the carbonyl (-COOR) group to obtain compounds with different chain lengths.
- 4. Addition of additives, stabilizers and thickeners to modify viscosity, polymerisation time and performance properties such as the bond strength. The additives play a major role in determining the final physiochemical properties of these products.

2.1.5 Proprietary Information

Commercially available medical-grade CA are defined by their composition, viscosity, polymerisation, pliability, tensile strength and adhesion strength. Much of this information is classified as confidential and is not available to the public or the practicing physicians. This information was requested by the panel to both of the manufacturers of endovenous glues registered with the TGA (Appendix 1) but the data was considered proprietary information and withheld.

2.2 Mechanism of Action

n-BCA are delivered intravascularly to induce a mechanical occlusion of the target vessel or lesion, resulting in obstruction to flow. Following entry into the target vessel, the delivered product forms a cast which may adjust to the shape of the vessel lumen. With direct percutaneous injections into smaller calibre vessels using faster polymerising agents, adjusting to the shape of vessel may not happen unless significant compression is applied at time of injection. Under low shear conditions, such as that found in veins, the formation of the cast is sufficient to induce obstruction, resulting in vessel closure and interruption of flow. It has been argued that in high shear conditions such as in an AVM or arterial aneurysm, the introduction of the n-BCA is insufficient to cause permanent occlusion unless additional products such as metal coils or detergent sclerosants are co-

administered¹⁸. The n-BCA is then thought to induce necrosis of the intimal layer, resulting in an inflammatory process that ultimately leads to vascular fibrosis. Vascular endothelial damage is caused by chemical and/or heat-based reactions resulting in acute necrotizing vasculitis.¹⁹ In low shear conditions as in veins or venous malformations, intravascular thrombus formation may also contribute to endothelial damage.

2.3 Tissue Response to Cyanoacrylate

The histopathological response that follows the introduction of n-BCA in blood vessels has been investigated in multiple studies, mostly involving AV malformations and oesophageal varices. Currently, there are only two studies describing the histology of a truncal vein following its treatment with n-BCA. The first is a Russian study where the vein was dissected after 10 minutes of exposure to VenasealTM.²⁰ The second is an Australian study where serial biopsies were taken at 1 week, 6 weeks and one year after VenablockTM treatment of peripheral veins ²¹.

The Russian study reported mast cell degranulation in the peri-vascular space within 10 minutes of exposure to glue ²⁰. In AVM studies, acute inflammation consisting mainly of polymorphonuclear (PMN) cells was observed with foci of intramural haemorrhage within 24-48 hours of n-BCA injection ^{22, 23}. In the Australian study using VenablockTM, the first week biopsy revealed the injected n-BCA in the vein lumen to be coated with erythrocytes. No histiocytes or granulomas were present at this stage.²¹ The AVM studies showed that by weeks 2-3, there was a granulocytic infiltration of vessel walls and the peri-vascular tissue. The vessel wall showed patchy loss of intima, medial necrosis, as well as early foreign body giant cell formation and round-cell infiltration ²²⁻²⁴. In the Australian study, by 6 weeks, the n-BCA was still present in the vein lumen, adherent to fibrinous material and

erythrocytes. No granulomatous reaction was seen at this stage but small luminal foci of isolated foreign body histiocytes were present ²¹. The AVM studies showed that by week 8, mural angionecrosis was completely replaced by fibrosis with segmental wall thickening, achieving venous closure. Foreign body giant cells were present.^{25, 26} The one-year biopsy in the Australian study revealed a lack of endothelial lining in the treated vessels, but there was lymphoid hyperplasia and fibrosis of the surrounding tissue. Significantly, there was extrusion of n-BCA to the peri-vascular space and extra-vascular cavitated foreign body granulomas with foreign body-type giant cells. These features were not present in the one week and six-week biopsies from the same patient implying that the glue extrusion is a long term finding. In the Australian study, all granulomas were found to be extra-vascular and not observed in the vessel walls or within the lumen of the treated vessels and hence there was no evidence of a granulomatous phlebitis ²¹. The foreign body granulomas were observed for as long as 52-60 months.

2.4 Hypersensitivity and Immune Response to Cyanoacrylate

2.4.1 Type I Hypersensitivity

Type I Hypersensitivity, also known as immediate-type hypersensitivity is an IgE-mediated immune response typically occurring within minutes after the antigen interacts with the IgE molecule attached to the mast cell surface. There is an immediate release of vasoactive amines such as histamine, and other mediators such as heparin and tryptase followed by a later recruitment of inflammatory cells. Prototypical disorders include anaphylaxis, urticaria and bronchial asthma. Type I reaction can be clinically detected by skin prick testing and measurement of serum IgE and serum and urinary tryptase. ²⁷

Histopathologically, Shaidakov *et al.* demonstrated active mast cell degranulation in the removed extra-fascial segment of the GSV within 10 minutes of VenaSeal[™] n-BCA injection.²⁰ Additionally, Korkmaz *et al.* ²⁸. found eosinophilia two hours after the CAC procedure.

To date, there have been no clinical reports of anaphylaxis to n-BCA, and only a few documented allergic reactions exist in the English literature of transient total body urticaria ^{29, 30} and asthma³¹.

2.4.2 Type IV Hypersensitivity

Type IV hypersensitivity, also known as delayed-type hypersensitivity is a T-cell mediated immune response occurring within 24-48 hours. Allergic contact dermatitis (ACD) is a prime example of a type IV hypersensitivity reaction. ²⁷

Acrylates were named "Contact Allergen of the Year" in 2012 by the American Contact Dermatitis Society due to their ubiquity in the modern-day environment ³². ACD to CA-based medical adhesives has been frequently described in the literature, with Dermabond (2-octyl CA) being commonly implicated in numerous cases of tissue adhesive contact hypersensitivity ³³. In addition to CA, extensive reports of occupational and non-occupational ACD to acrylates including methacrylates, ethyl acrylates, ethylene glycol dimethacrylate, have been published in dentists, dental technicians, printers, fibreglass workers, beauticians and women who are in contact with manicured/sculptured artificial nails.³⁴ ACD caused by acrylates is common in dental personnel and may present with respiratory or conjunctival symptoms.³⁵

It is strongly recommended that professionals using acrylates avoid touching the product to prevent sensitisation.

2.4.3 Irritant Contact Dermatitis (ICD)

Other than ACD, acrylates can cause irritant contact dermatitis (ICD). The skin reaction to most medical adhesive tapes, dressings and bandages is primarily an ICD³⁶. The adhesive used in medical tapes is in general either an acrylate or an epoxy. ICD is more frequent with the use of reactive-type acrylates containing methacrylate monomers and oligomers and polymerisation initiators and additives. Acrylate monomers are strong irritants and are responsible for most of the documented cutaneous reactions. ³⁴ In general, monomers with polarity and lower molecular weights tend to present a greater potential for skin irritation. By contrast, completely cured acrylic polymers are relatively inert.

ICD from medical personnel manipulating n-BCA is rare, however it is quite likely that some of the reported cases of 'phlebitis' following the use of n-BCA in peripheral veins may be due to ICD. In such cases, the presenting sign of 'phlebitis' has been erythema in the absence of venous inflammation. Further studies are required to investigate this finding.

2.4.4 Prick and Patch Testing

Although rare, acrylates may trigger an immediate hypersensitivity reaction but acrylates are not part of the standard skin prick test panels. If performed using the n-BCA product itself, a negative prick test would not exclude a delayed type hypersensitivity, which is the more common reaction to acrylates.

Commercially available patch test series for acrylates include multiple compounds including methyl methacrylates (MMA), ethyl methacrylate (EMA) and ethyl CA but currently do not include n-BCA.³⁷. When patch tested, acrylate-allergic patients often

display multiple positive tests. These reactions may represent cross-reactivity, or a reaction to a concomitant product or impurity that is not disclosed in the material safety data sheet. ³⁸.

Acrylate monomers should not be deliberately applied to the skin for patch testing as this may sensitise the individual, causing a new allergy. All those handling acrylate monomers should avoid direct skin contact with them.

2.4.5 Cross-reactivity of Acrylates and Cyanoacrylates

Acrylate cross-reactivity is thought to be due to the carboxyl ethyl -COOH-CH2-CH2 functional group (Fig. 2B). The carboxyl ethyl group is the requisite for antigenicity as it reacts with receptors on antigen presenting cells (APC) ³⁹. Further, this functional group needs to be exposed on the end of the molecule for it to be detectable by APCs. Molecules with a carboxyl group where the alkyl component is longer than ethyl (two carbon atoms) will not cross-react. For example, if the side group is carboxyl butyl (-COOH-CH₂-CH₂-CH₂-CH₂), despite it containing the antigenic carboxyl ethyl group (-COOH-CH₂-CH₂) within it, the additional ethyl group at the end makes the functional group too large and hydrophobic, concealing it from the APCs. In other words, ethyl-CA is much more likely to be antigenic and cross-react with other acrylates compared with butyl-CA. Nonetheless, n-BCA may cross-react with other acrylates as it contains the antigenic carboxyl ethyl group. The cross-reactivity potential should not be underestimated in the clinical setting as the n-BCA is intravenously injected as a "permanent implant" with a potential life-time of exposure and risk of sensitisation is directly related to duration of exposure. Manufacturers of medical-grade n-BCA, in particular VenaSeal[™] and VenaBlock[™] recommend against the use of this product if the patient has a known allergy to an acrylate.

2.5 Toxicology and Antimicrobial Properties

2.5.1 Toxicology

All occlusive agents licensed for peripheral venous applications are registered with regulatory bodies as *devices* and not as drugs and hence have undergone a different pathway of registration compared with that required for new drug licensing. Changes to the preparations made by the companies to make them commercially acceptable remain confidential and hence the additives and excipients that define the viscosity and the physiochemical properties of each product are not disclosed. Given the reports of n-BCA migration and pulmonary embolism (PE) following their use in gastric varices, the modifications of CA products have mostly been aimed at viscosity and polymerisation time and have mostly focused on modifications in the composition of the additives ⁴⁰.

Toxicology of all registered endovenous glues was established on unpublished in-house studies, required as a part of the submission to notified bodies and regulatory agencies. The US National Toxicology program has extensively studied ethyl-cyanoacrylate and methyl 2-cyanoacrylate, particularly for potential mutagenic and carcinogenic effects ⁴¹ and these compounds are not considered to be a problem for use in humans.

2.5.2 Antimicrobial Properties

The bacteriostatic and bactericidal properties of n-BCA have been documented extensively in the ophthalmic literature in the context of sealing corneal incisions, both *in vivo* and *in vitro*.⁴²⁻⁴⁶ The n-BCA inhibited the growth of gram-positive organisms including

staphylococcus aureus, streptococcus pyogenes and streptococcus pneumoniae⁴³ but had less effect on gram-negative organisms including pseudomonas aeruginosa and escherichia coli. ⁴²

3. CLINICAL STUDIES

3.1 Observational Studies

Several studies have shown that CAC is clinically safe and effective with cumulative occlusion rates comparable to those for ETA. The initial study by Almeida *et al.*^{47, 48} reported a 36-month cumulative occlusion rate of 94.7% in 29 of 38 patients with GSV reflux treated by CAC. This study showed no more than mild to moderate adverse effects. No peri-venous tumescent anaesthesia (TA) or graduated compression stockings (GCS) were used. A multicentre European trial presented by Proebstle *et al.*⁴⁹ reported a cumulative 12-month occlusion rate of 92.9% in 70 GSVs. No GCS or TA was used and a phlebitic reaction occurred in 11.4% with a median duration of 6.5 days. Two independent Turkish studies showed similar results with different techniques. One study with 62 patients with GSV reflux showed a six-month total occlusion in 90.3% and subtotal occlusion (flow in a 5-10 cm segment of treated vein) in 6.5%.⁵⁰ Another study of 180 patients with GSV reflux treated by VariCloseTM showed a 30 months cumulative occlusion rate of 94.1%.⁵¹

An American study reported early outcome for 70 veins treated including GSV, SSV and anterior accessory tributary of GSV (AAGSV) measuring up to 20mm diameter.²⁹ GCS were not used and phlebitis in the treatment area or tributaries occurred in 20% but completely resolved in all but one patient by one month. All veins were occluded at one month and adjunctive procedures for tributaries decreased from a predicted 96% to an actual 74%. Mean time to return to work and normal activities was less than three days.

A single-centre study of 57 legs treated for GSV reflux in Hong Kong showed a 78.5% closure rate at one year.⁵² Mean vein diameter ≥8mm was a significant predictor for

recanalization. A study from the Netherlands showed that it is feasible to use CAC to treat incompetent perforators.⁵³

3.2 Randomised Trials

A collaborative trial involving 10 centres in the USA treated 222 patients with GSV reflux in veins up to 12mm diameter randomised to CAC or radiofrequency ablation (RFA).⁵⁴ There were identical occlusion rates at 12 months (CAC 97.2%: RF 97.0%). There was comparable improvement of symptoms and quality-of-life in both groups and adverse effects for CAC were mild to moderate.

A Turkish trial studied 310 patients with GSV reflux treated with CAC or EVLA. The one-year closure rate for CAC was 95.8%. Operative time was shorter (15±2.5 vs 33.2±5.7 minutes respectively) and periprocedural pain was less (3.1±1.6 vs 6.5±2.3 respectively) for CAC.⁵⁵ Another larger Turkish trial with 456 patients, with a two year follow up compared CAC with RFA and EVLA with treatment of superficial venous incompetence reported No differences were observed in occlusion rates between the three modalities, but CAC appeared superior with respect to peri-procedural pain, return to work and decreased VCSS.⁵⁶

4. **COMPLICATIONS**

Medical uses of CA have been associated with a wide range of complications when used in different settings and for various applications. Some of the reported complications are due to mixing the agent with contrast agents such as lipiodol and not due to the CA itself. Some of the complications may also be due to the additives but there is insufficient data to discern the effect of the additive as against the compound itself. Here we focus on complications of CAC for treatment of peripheral veins and briefly review complications associated with their use as embolic and adhesive agents.

4.1 Complications of CAC

The most common complication of CAC is phlebitis, reported at a rate of 11.4% in the study by Almeida *et al.* ⁵⁷ and 20% in a study by Morrison *et al.* ⁵⁴. CAC is heavily marketed with a claim that it does not require the concomitant use of GCS or TA⁵⁸. The nature of phlebitis following CAC may be related to a hypersensitivity reaction described below and not necessarily a superficial thrombophlebitis (STP) due to thrombus formation. In comparison, phlebitis following EVLA is reported at 7.7%^{55, 59}-7.9%⁶⁰ and following RFA at 14%⁵⁴. The treatment protocols of both EVLA and RFA require the use of GCS and TA. Whether the relatively high incidence of phlebitis post-CAC is due to lack of compression or a hypersensitivity-type reaction is yet to be determined. Immediate and delayed hypersensitivity reaction with granuloma formation in particular have been the most significant concern of clinicians. Other than hypersensitivity and phlebitis, CAC is associated with other complications, summarized in Table 5.

4.1.1 Hypersensitivity reaction

Anaphylactic reactions to CA and death from anaphylaxis have not been reported. Allergic reactions to CA are rare and although true incidence is not known, there has only been few documented cases in the English literature of transient total body urticaria ^{29, 30}, contact dermatitis ^{33, 61, 62} and asthma³¹. The authors of the current consensus have reported incidences of pruritus without a rash following VenaSealTM and VenablockTM treatment. Sensitisation to other acrylates has been extensively reported in beauticians and dental workers and even recreational users with frequent exposure to false acrylic nail or eyelash glues, gel nail polishes or dental fillings ^{35, 63-65}.

Contact dermatitis is the most common manifestation (80-93%) ⁶⁴, followed by dyshidrotic eczema (pompholyx) (9.1%)⁶⁴ and very rarely asthma and rhinoconjunctivitis^{35, 66}. A UK and Irish audit of 4931 patients found a patch test positive rate of 2.4% to at least one type of (meth)acrylate. In the audit, 60% of people developed their allergy through recreational exposure, 33% through occupational and 7% through medical adhesives. A history of hypersensitivity reaction to acrylic nails and the glue used for eyelash extensions is an absolute contraindication to CAC. However, there is a paucity of information on possible cross-reactivity between medical adhesives used in dressings and cyanoacrylate products.

4.1.2 Hypersensitivity-type phlebitis (HTP)

Phlebitis is consistently the most common adverse event following CAC, reported in 1-20% of cases^{29, 47, 48, 50, 52, 54, 55, 57, 59, 60, 67-69} (Table 5). The literature is not very specific on whether the reported complications are true phlebitis (inflammation of the vein) or an immune skin reaction resembling phlebitis. This is highlighted by the fact that "phlebitis" may be noticed at the site of the treated vein or at distant untreated sites. When the

phlebitis has involved treated veins, it has been responsive to NSAIDs whereas some of the phlebitis-like-reactions clinically presenting with erythema, oedema, pruritus and tenderness have been unresponsive to NSAIDS. In a study by Morrison et al. the phlebitis post VenaSealTM CAC was classified as phlebitis occurring in the treated site as against those occurring over untreated sites. One third of all phlebitis reactions occurred in untreated sites. In a study by Gibson et al., phlebitis was classified as those occurring at the treated vein, those occurring at adjoining tributaries and a non-specific erythematous skin reaction occurring at other sites. Similarly, one third of the reported phlebitis reactions had the non-specific erythematous reaction. ^{29, 57, 68}. In a report by Zierau et al., unspecified, inflammatory reddening of the skin was observed approximately five to eight days post-surgery in 11.7% of cases⁷⁰. Park et al. ³⁰ recently identified such reaction as a separate entity from true phlebitis. He postulated that it is a type IV delayed hypersensitivity reaction due to a foreign material, rather than localised inflammation and named it phlebitis-like abnormal reaction (PLAR). The reaction he described was bilateral, pruritic and was alleviated by antihistamines and steroids in over 85% of patients. It occurred more commonly following CAC treatment of extra-fascial veins than sub-fascial veins. The fact that this reaction responded to antihistamines suggests a more immediatetype hypersensitivity response rather than a delayed type. Consistent with this finding, Shaidakov et al.²⁰ found active degranulation of mast cells in the removed extra-fascial segment of the n-BCA-treated vein. Further, Korkmaz et al. 28, found eosinophilia two hours after the CAC procedure.

In summary, it is likely that hypersensitivity-type phlebitis (HTP) is a separate entity to conventional phlebitis, as it is driven by cell-mediated reaction to foreign body material. Given the timing of pruritus and its responsiveness to anti-histamines, it is possible that

the hypersensitivity reaction is a combined type I and type IV response which would explain the constellation of erythema, oedema, urticaria, pruritus and histological finding of mast cell degranulation and systemic eosinophilia. This combined pattern of immune reaction is not uncommon and is seen in atopic dermatitis where the patient can exhibit both an immediate type hypersensitivity manifested by an urticarial reaction driven by mast-cell degranulation combined with a dermatitis which is a T-cell driven hypersensitivity. Therefore, the treatment of such hypersensitivity type reaction should include the combined use of NSAIDs and oral antihistamines, as well as systemic immunosuppressant such as oral or IV steroids in severe cases. Procedures must be performed in controlled environments where resuscitation equipment is readily available, and the staff are trained and well equipped in dealing with anaphylaxis and hypersensitivity reactions.

4.1.3 Granulomatous phlebitis

Histological studies have consistently demonstrated a granulomatous phlebitic reaction developing within two months and evident at 12 months after injection of n-BCA. This reaction commonly remains asymptomatic but may progress to suppuration, necrosis and ulceration. Extrusion of the glue from the vein lumen is another important consideration. A case report by Zernovicky described a 54-year old female treated with VenaSealTM who developed spontaneous skin perforations with spontaneous evacuation of fragments of n-BCA from the treated sites on both legs 4 months post-operation ⁷¹. Ultrasound demonstrated movement of the glue in the terminal part of both GSVs. The progression continued despite the use of steroids and excision of the initial granuloma and the patient eventually required bilateral saphenectomy. After dissection of the vein, glue was

observed to be mobile within the treated vein. 10 days after saphenectomy the pain and erythema were reduced, but there was long-term residual lymphoedema.

4.1.4 Superficial Thrombophlebitis (STP)

Despite 'phlebitis' being the most commonly reported complication of CAC, a range of skin complications such as ICD as well as true phlebitis appear to have been grouped together and labelled as "phlebitis" in the published literature. These include HTP, granulomatous-type phlebitis (GTP) as well as STP. Three of the eleven studies identified STP as a complication distinct from the non-specific 'phlebitis', occurring at a rate of 3-4%^{50, 54, 57, 72}. Future studies need to clearly differentiate between ICD, ACD, HTP, STP and GTP.

4.1.5 Deep vein occlusion, thrombosis and embolism

Earlier studies report high rates^{49, 57} (21%) of n-BCA extension from the saphenofemoral junction (SFJ) to the common femoral vein (CFV) observed at the 48-hour follow-up on duplex ultrasound that resolved at 3-month follow-up with anticoagulation.⁵⁷ This was likely due to the catheter being positioned 3cm from the SFJ, thereby not providing adequate room for glue propagation along the GSV. With recent technique modifications of increasing the distance to 5cm, thread-like thrombus/CAC extension is less likely.⁵⁰ However, extension of n-BCA from the target saphenous vein into the adjoining deep veins, ie the CFV or the popliteal vein remains a concern. This is probably more likely with less viscous products although randomised studies comparing less viscous with more viscous products are not available. Particular caution with perforator treatment is required due to the potential risk of deep venous extension but slow careful injection under real time guidance may reduce the risk.

PE following CAC has not been reported. ⁷² but PE following n-BCA embolization of gastric varices has been reported⁴⁰.

4.1.6 Injection site complications

Injection site infections are rare (~1%). Other reported injection site complications include localised bruising, pruritus, inflammation, vesicles, ischemic ulcer, skin irritation, and swelling⁴⁸. Extrusion of a small plug of glue with both VenaSealTM and VenaBlockTM have been reported by two doctors on the consensus leading to delayed healing of the access point.

4.1.7 Hyperpigmentation

Hyperpigmentation has a reported incidence of 1.3⁵⁵-11.8%.⁶⁸, resulting from treatment of a vein coursing close to the skin surface such as the epifascial GSV.⁵⁷ Some hyperpigmentation has been transient⁵⁵, while others were still visible one year post-treatment⁵⁷.

4.1.8 Paraesthesia

Two studies have reported paraesthesia with rates of 0-3%^{54, 69}. In both studies, the paraesthesia was mild and transient.

4.1.9 Oedema and lymphedema

Members of the panel have reported incidences of oedema following VenaSeal[™] treatment in the absence of deep vein occlusion or HTP. This may be due to an exaggerated inflammatory response to CA. Lymphedema was reported following the case of suppurative granulomas by Zernovicky ⁷¹.

4.1.10 Palpable nodules

Members of the panel have reported palpable nodules along the length of the treated vein following VenaSealTM, VenaBlockTM and VeinoffTM treatments with some nodules requiring excision or phlebectomy. This could be due to the proximity of the vein to the skin surface. Palpable nodules have also been reported due to extension of the glue into superficial tributaries when injecting perforators and truncal Veins.

4.1.11 Skin discolouration

There are no reports of skin "tattooing" from the use of n-BCA in the setting of endovenous injection. However, there have been reports of tattooing of the skin from when Histoacryl Blue was used as an embolic agent close to the skin⁷³. A theoretical advantage of VenaSealTM over VenaBlockTM or VeinOffTM is its clear colour, whereas the other two products are blue (Fig. 1). It is worth noting that Histoacryl clear is available.

4.2 Complications in Embolic Use

Reported complications of CAC in its use as an embolic agent have included tissue ischemia, end-organ infarction¹⁹, PE ⁴⁰, cerebral infarction⁷⁴, haemorrhage⁷, and rupture of AVMs due to increased intranidal pressure. Systemic reactions have included nausea, vomiting¹⁹ and fever, while other local complications include regional pain, catheter retention⁷⁵, reflux, blockage or adhesion to vascular walls.¹⁹ When used to treat superficial vascular malformations, n-BCA have been associated with suppuration, palpable cast formation and tattooing of the skin with blue histoacryl[®]. It should be noted that when used with fluoroscopic guidance, n-BCA are mixed with lipiodol and some of the above reactions may be due to the contrast agent.

4.3 Complications in Adhesive Use

Reported complication of CAC in its use as an adhesive for wound closure has been limited to contact dermatitis and allergic reactions.^{14, 76}

5. TREATMENT PROTOCOLS

5.1 Preoperative Assessment

5.1.1 Initial Consultation

- A complete medical history and physical examination (with specific reference to Section 5.2: procedural indications and contraindications) should be performed before treatment is offered.
- CEAP classification should be recorded.
- Photographs of lower limbs and other relevant photographs should be obtained.

5.1.2 Preoperative Duplex Mapping

- Comprehensive duplex ultrasound (DUS) venous incompetence studies should be undertaken to map out the pathway of venous incompetence, exclude venous thrombosis and confirm suitability for intervention.
- DUS should be performed within one year of proposed treatment and repeated if the lapsed period is longer than 12 months.
- Copies of the diagnostic findings and proposed treatment plan should be sent to the referring practitioner.

5.1.3 Patch testing

- Patch testing to acrylates can be organized at the discretion of the clinician following open disclosure of the incidence of hypersensitivity reactions with the individual patient.
- A negative patch test does not eliminate the possibility of granuloma formation or glue extrusion or perforation.

 Referral to immunologists or contact dermatologists should be considered in high risk patients.

5.1.4 Post-Investigations Consultation

- This consultation should include a discussion of the clinical, ultrasound findings and patch-test findings, if performed.
- Open and unbiased discussion of alternative treatment options including conservative measures to manage chronic venous insufficiency (CVI). At this stage, it would be inappropriate to strongly recommend CAC over ETA although other treatment options such as open surgery are considered to be less favourable.⁷⁷⁻⁸²
- Discussion of the risks and complications of each treatment option and possible remedial actions in the event of adverse outcomes.
- Discussion and documentation of patient's expectations with advice as to whether they are realistic and achievable.
- Discussion of life-style modifications during the treatment period, travel, pregnancy and other factors that might influence or interrupt the treatment.

5.1.5 Financial Consent and Cool Off Period

- A written estimate of cost for the anticipated course of treatments should be provided.
- The patient must be given adequate time to understand the information provided,
 ask questions and seek a second opinion if required.

- Treatments should ideally not be performed on the same day as the consultation,
 unless there are compelling reasons to do so.
- If performed for cosmetic reasons, the Medical Board of Australia stipulates there should be a cooling off period of at least seven days between an adult patient giving informed consent and a major procedure. For minors under the age of 18, there must be a cooling off period of at least three months before a major procedure, and evaluation by a general practitioner, psychologist or psychiatrist is mandatory.

5.1.6 Informed Consent

- Informed consent should be obtained prior to every procedure.
- The discussion should include an explanation of the treatment technique provided in lay language, discussion of adverse events, alternative treatment options and the option of conservative measures such as GCS or no treatment if appropriate. Financial consent should be obtained prior to every procedure.
- It should be explained that long-term data regarding the fate of the treated veins
 is unavailable, and the possibility of severe and cosmetically disfiguring
 complications must be discussed especially for asymptomatic C1-C2 patients who
 may be presenting for cosmetic reasons.

5.2 Indications and Contraindications

5.2.1 Indications

- 5.2.1.1 Saphenous Reflux- All TGA recognised glue products in Australia are registered for the treatment of saphenous reflux.
- 5.2.1.2 Venous Tributaries- VenaBlock[™] and Veinoff[™] can be directly injected and hence are registered with TGA for the treatment of tributary veins and perforators. Off label use of Venaseal([™]) via direct injection has been reported.

5.2.2 Contraindications

The list of contraindications provided here needs to be revised on a regular basis to reflect clinical and scientific evidence for precautions as further knowledge is obtained. Individual practitioners should exercise care using CAC, bearing in mind that n-BCA are implantable foreign bodies that trigger an immune or hypersensitivity reaction. This reaction may remain clinically silent or may become clinically detectable. Caution should be exercised when using n-BCA in higher risk patients and n-BCA should only be used when there are no reasonable alternatives to treatment and a full disclosure of risks is discussed.

5.2.2.1 Hypersensitivity

History of immediate (urticarial) or delayed hypersensitivity reactions to acrylates and commercial or medical grade CA preparations. This includes, but is not limited to, a previous reaction to household 'Super Glue' preparations, glue used for eyelash extensions or glue used in acrylic, signature nail systems (SNS) and shellac nail preparations.

5.2.2.2 Previous significant adverse reactions to CAC

This includes adverse events such as extensive 'phlebitis', necrosis, suppuration, oedema and other such reactions.

5.2.2.3 Acute venous thromboembolism (VTE)

This includes deep vein thrombosis (DVT), pulmonary embolism (PE) and superficial thrombophlebitis (STP)

5.2.2.4 Active or uncontrolled systemic disease

This includes systemic inflammatory disorders, un-controlled systemic autoimmune, granulomatous, hypersensitivity or mast cell disorder including vasculitis, mastocytosis, sarcoidosis, systemic lupus erythematosus (SLE), atopy and granulomatous disease or infections. In particular we advise against the use of CAC in patients with a history of sarcoidosis where the antigen remains unknown or various antigens are implicated. We also recommend granulomatous vasculitic disorders such as Wegener's granulomatosis or Churg-Strauss disease should be considered an absolute contraindication.

5.2.2.5 Acute or un-controlled localised or systemic infections.

This includes cellulitis in the affected leg, widespread folliculitis and organ-specific infections.

5.2.3 Warnings and Precautions

5.2.3.1 Pregnancy

Treatment in the first trimester is a contraindication. Treatment in the third trimester should only be delivered for medical indications where there is no other treatment option available.

5.2.3.2 Breastfeeding within 48 hours of the procedure

There is no data on the excretion of the n-BCA or the product additives in breast milk.

Venous interventions in the first three months postpartum should be avoided due to the

increased risk of VTE. Afterwards venous interventions should only be performed for significant medical reasons while the patient is breast-feeding. In such situations, a pump and store strategy would provide the mother's milk to be used via bottle feeding. For 48 hours following intervention, breast milk should be pumped and disposed of.

5.2.3.3 Low body fat percentage

Patients with reduced subcutaneous fat or thin legs can frequently feel the firm cord of the treated vein along the thigh and ask whether this will disappear. Accordingly, patients with low body fat percentage (<10%) or thin legs may constitute a relative contraindication to CAC.

5.2.3.4 Systemic autoimmune disorders

Care should be taken in treating such patients with n-BCA and consideration to pre and post treatment steroid administration should be given. Until further data on the safety of n-BCA in patients with autoimmune disease is available, ETA should be offered as the first option and CAC should be offered when there are no other safe treatment options available.

5.2.3.5 Thrombophilia and hypercoagulable state

In patients predisposed to VTE, prophylactic anticoagulation for seven days postoperatively should be offered. This includes documented known significant thrombophilias, immobility including long-haul travel of more than five hours continuous travel, not including travel on ships or trains, within a two-week period. Treatment in patients with active malignancy or those on tamoxifen should be performed with care and prophylactic treatment with low molecular weight heparin (LMWH) should be provided for seven postoperative days.

5.3 Techniques: General Considerations

The following summary of techniques are those recommended by the manufacturers. It does not provide sufficient information to perform the procedures, and this must be gained by hands-on supervised training. Variation of techniques can be considered based on the practitioner's experience.

5.3.1 Technique Overview

CA are liquid polymers that polymerise on exposure to free radical and anions. Care should be taken not to draw up the product in a catheter or syringe flushed with saline, water or containing blood. When used for vascular embolization, n-BCA is delivered via selective catheterisation where the catheter is flushed with 5% dextrose prior to delivery of the combination of n-BCA and lipiodol. However, when used for peripheral venous interventions, n-BCA is delivered via non-stick special purpose made catheters to avoid catheter retention and adhesion to vessel wall. The technique is promoted as a 'non-thermal non-tumescent (NTNT) procedure not requiring post-operative compression. Practitioners should exercise caution, common sense and good medical practice when customising the treatment to individual patients' needs, anatomy and pathology.

5.3.2 Dose

There is no scientific data regarding the maximum dose of n-BCA per treatment session. The consensus group has stipulated an arbitrary upper limit of 10 mL of adhesive per CAC treatment session based on practical considerations and vein length. The safe life-time upper limit of n-BCA is not known.

5.3.3 Peri-venous Tumescent Anaesthesia

TA has been routinely used in conjunction with ETA to provide anaesthesia, target vein compression and heat dissipation reduction. Polymerisation of n-BCA is exothermic at temperatures of 40-45 C in the peri-venous space. Given that CAC does not generate significantly high temperatures and is not a painful procedure, TA has not been routinely used in conjunction with CAC. Peri-venous TA should be considered when treating large diameter veins, particularly for limited use at sites of vein dilatation and at the saphenous junctions, to ensure vein closure, reduce the risk of embolization and to reduce the volume of n-BCA required.

5.3.4 Graduated Compression Stockings

Reported incidence of phlebitis post CAC is up to 20% whereas by comparison the incidence of phlebitis in EVLA is up to 7.9%⁶⁰ and for RFA is up to 14%⁵⁴. While phlebitis post CAC may be due to HTP, it is unknown whether the lack of compression contributes to this high incidence of phlebitis. GCS are not recommended by the manufacturers but should be prescribed if there is an increased risk of phlebitis, inflammation, pigmentation or DVT, if there are other endovenous procedures performed concurrently or if the patient prefers to wear compression for comfort reasons.

5.3.5 Documentation

Make a written record of the following:

- The date and time of the procedure
- The treated leg(s)
- The treated vein(s)
- The length and diameter of veins treated
- The type and the brand name of the n-BCA used

- Retain the product label and stick it on the operation report to document the batch number which will be required in the case of an adverse reaction.
- Dosage of n-BCA used
- Details of any other concurrent or adjunctive procedures performed
- Whether or not compression was applied
- Any immediate adverse reactions
- Post-treatment management.

5.4 Catheter-Directed Treatment of Saphenous Reflux

Catheter directed n-BCA (VenaSealTM and VenaBlockTM) can be used to treat saphenous reflux as an alternative to ETA or surgical stripping. Catheter-directed CAC should be performed in operating theatres, hybrid theatres or appropriately equipped and staffed outpatient procedure rooms with access to appropriate resuscitation equipment. We consider that it is a requirement to use full sterile surgical technique of gowning and gloves for all operating members including assisting sonographers and scrub nurses. Ultrasound equipment used must include a high-frequency linear array probe with colour flow and Doppler capabilities, and the probe must be in a sterile sheath.

5.4.1 VenaSealTM Procedure

The procedure involves an introducer sheath, a dispensing catheter, and a 3mL syringe to be attached to a dispenser gun. The total amount of adhesive to be delivered in one treatment session needs to be calculated as a function of the vein length and diameter. A total of 5mL of glue is provided in one package, 1.4mL of which is wasted in the dead space of the catheter. The remaining 3.6mL can be used to treat up to 90cm of vein length

if the vein diameter is less than 6mm. When treating two legs, 10mL of glue will be required, 8.6mL of which can be used considering 1.4mL is wasted in the catheter dead-space. This allows for treating larger lengths of target veins and vein of larger diameter (discussed below where 0.1mL of n-BCA is injected at 2cm intervals)

- Select the access point based on the clinical indications and the treatment plan.
- Inject local anaesthetic to access the target saphenous vein. The local anaesthetic should be lignocaine only, as adrenaline would vasoconstrict the target vessel.
- Access the vein using a Seldinger technique.
- Insert the introducer sheath and advance to 5cm distal to the saphenous junction and flush with normal saline.
- Prime the syringe with n-BCA then connect to the dispenser gun and the dispensing catheter.
- Prime the catheter with n-BCA to 3cm short of the tip.
- Insert the dispensing catheter into the introducer sheath and pull back the sheath so that the tip of the dispensing catheter is 5cm distal to the junction.
- Guide and follow the procedure on ultrasound and use the ultrasound probe to compress the saphenous junction.
- Inject a 0.1mL aliquot of adhesive into the vein by pulling the trigger of the dispenser gun and hold for three seconds, then pull back 1cm and deliver another 0.1mL of adhesive for three seconds.
- Pull the catheter and sheath back by 3cm, maintain proximal compression with the ultrasound probe and light digital compression for three full minutes before the next trigger pull.

- Maintain proximal compression with the probe and deliver 0.1mL aliquots of adhesive at 3cm intervals down the vein waiting each time for 30 seconds after each subsequent trigger pull.
- Confirm vein closure with ultrasound, then withdraw the delivery systems. For veins larger than 6mm diameter, consider 0.1mL aliquots at 2cm intervals.
- Stop 5cm proximal to the access site, withdraw the dispenser catheter into the introducer sheath and remove the system, then apply pressure until haemostasis occurs.

5.4.2 VenaBlock™ Procedure

The system uses a 6F PTFE catheter with an atraumatic tip with a laser guiding light that shines through the skin to allow precise placement of the tip in relation to the saphenous junction. It also has high echogenicity for ultrasound guidance.

- Select the access point based on the clinical indications and the treatment plan.
- Inject local anaesthetic to access the target saphenous vein. The local anaesthetic should be lignocaine only, as adrenaline would vasoconstrict the target vessel.
- Gain access using an 18G angio-needle.
- Insert the short introducer (11cm) into the target vessel and flush with saline then remove the guidewire.
- Draw up VenaBlockTM into the provided syringe to a volume of 2mL.
- Attach the syringe to the dispensing gun, check the catheter laser tip by turning the switch on.
- Attach the catheter to the syringe which is already connected to the dispensing qun then prime the catheter to 3cm short of the tip.

- Insert the catheter via the introducer into the target vessel and follow the tip of the catheter as it approaches the saphenous junction on ultrasound.
- Place the tip of the catheter at approximately 2.5cm distal to the saphenous junction.
- Apply pressure over the saphenous junction cephalad to the catheter with the help of an assistant and maintain for 10 seconds after the first injection.
- Use continuous infusion of n-BCA from the 3mL syringe with a slow steady rate of catheter withdrawal to produce a continuous column of glue. Aim for delivery of 0.06mL/sec with a pull-back rate of 2cm/sec. This equates to 0.3mL of polymer delivered to a 10cm length of vein.
- Maintain proximal pressure following the laser beam as the catheter is withdrawn.
- Confirm venous closure by ultrasound, remove the catheter and apply compression to the catheter entry site until haemostasis is achieved.

5.5 Technique: Percutaneous Treatment of Tributaries

5.5.1 VenaBlockTM and VeinoffTM

Direct percutaneous administration can be used to treat tributary veins. Venous tributaries can be dealt with at the same time as treatment of saphenous trunks or at a later date. Only VenaBlockTM and VeinoffTM are registered by TGA for direct percutaneous injection. VenaBlockTM has been used to treat saphenous veins less than 3mm diameter, tributaries located at least 5mm deep to the skin, neovascularization and perforators. Similarly, VeinoffTM should only be used to treat superficial tributaries at least 5mm deep to the skin. Care should be taken with the injection of these substances superficially and monitoring is required to report glue extrusion as observed in gastric cases.

Veinoff[™] can be mixed with 5% dextrose in a ratio of 2:1 (dextrose : Veinoff[™]) but the syringe needs to be shaken to ensure that the mixture is homogenous. The volume injected at each site is determined by the vein diameter. This technique has been used in other countries, and to our knowledge it has not been refined or used in Australia or New Zealand. Withdraw the adhesive into a 1mL syringe and inject with a 22-25-gauge needle. The adhesive must be injected as expeditiously as possible to avoid hardening within the syringe.

- Inject approximately 0.1-0.2mL of adhesive into the target vein at 2-3cm intervals.
- Apply firm compression after each injection for 60 seconds to prevent palpable lumps forming in the vein.
- It is highly recommended not to draw blood back into the hub of the needle as this
 will result in casting of the CAC in the syringe and needle, making it virtually
 impossible to inject the medical adhesive
- If injection is performed close to the deep system, ideally it is advisable to deliver adhesive at least 2cm away from the deep veins where possible.
- Confirm venous closure by ultrasound after each injection.

5.5.2 Venaseal™

Although designed and approved for use as a catheter-directed procedure only, clinicians have used VenasealTM by direct percutaneous injection.⁸³ In view of the increased viscosity of this product compared with other glues, direct percutaneous injection of VenasealTM is best achieved with a 22-25 gauge needle and a 1-3mL luer lock syringe.

When used via direct percutaneous injection, small aliquots of 0.1-0.2mL per injection site are recommended and precise dosing is facilitated via the use of a 1mL syringe. Be wary

that these aliquots may cause palpable lumps if injected in sub-dermal veins close to skin surface. It is difficult to compress the small occlusive blocks of n-BCA after polymerisation in the target veins. One way of countering this is to inject a little harder and faster through a 21 g needle and compress the vein as the injection is performed

5.6 Post-operative Management

5.6.1 Postoperative Course

The postoperative course is usually benign. Most patients experience mild tightness and discomfort for up to two weeks but not sufficient to limit normal activities. Some patients develop a moderate to severe inflammatory reaction. Apart from CAC-induced phlebitis and DTP, inflammation may occur in target veins close to the cutaneous surface where mast cell degranulation and the inflammatory process may trigger a cutaneous inflammatory response. It may also be due to phlebitis in untreated tributaries communicating with the CAC treated veins. Treatment usually requires applying compression and oral non-steroidal anti-inflammatory drugs (NSAIDS).

5.6.2 Postoperative Instructions

The patient should be mobilised immediately after treatment and should walk regularly each day for the next week or two. Normal activities can be resumed immediately but heavy physical activities should be avoided for at least 7-14 days.

An inflammatory reaction over the treated vein may occur comparable to that frequently seen after ETA. Many patients find comfort from support stockings for a few days after treatment. Therefore, elastic compression stockings can be worn at the patients' discretion and based on medical advice to prevent phlebitis especially when large

adjoining tributaries are present. In addition, Morrison *et al.* recommend routine use of NSAIDS to commence a day before the procedure and continued for 5 days.⁵⁴

Continuous air or vehicle travel of more than five hours duration is not advised within two weeks before or after the procedure. If such travel is necessary, then consider the need for prophylactic anticoagulation to commence immediately prior to travel and continue for two days after arrival at the destination. ⁸⁴

5.6.3 Postoperative Ultrasound Examinations

We currently recommend that the treated legs be examined with an ultrasound scan within 7 days of treatment to exclude VTE.

Early and long-term follow-up to assess ultrasonic success should be arranged at 6-12 weeks and annually afterwards. At each examination, the treated vein should be assessed for residual patency at any site, the appearance and diameter of the occluded vein, the upper level of occlusion in relation to the saphenous junction, residual varices and tributaries, and DVT or deep vein occlusion from the injected glue. Ultrasound examination should then be followed by a clinical review to assess resolution of symptoms, control of varices, any complications and patient satisfaction.

Post-operative ultrasound surveillance shows an echogenic material with a strong shadow artefact in the vein, corresponding with the injected glue with a similar appearance with serial scans going out to three years. Morrison *et al.*⁵⁴ have reported some of the treated veins to have completely disappeared after five years.

5.6.4 Follow-up Clinical Examination

- A complete medical history and physical examination should be performed.
- CEAP classification should be recorded.

 Follow-up photographs of lower limbs and other relevant photographs should be obtained.

5.7 Reporting of Complications

Any complications arising from the use of all CA products should be reported to the ARTG. The registered title for these products is "Venous Adhesive Occlusion System" and the ARTG entry number needs to be used in the search engine (Table 4 and 5). In addition, the ACP has provided a method of reporting of the safety data following endovenous procedures and including CAC, available from its website.

5.8 Advertising and Business Considerations

While it may be tempting to advertise this new and seemingly attractive treatment option, be aware that section 133 of the Australian National Law prohibits advertising that:

- is false, misleading or deceptive or is likely to be so,
- offers a gift or discount or other inducement to attract a user of the health service without stating the terms and conditions of the offer,
- provides a service without stating the terms and conditions of the offer,
- uses testimonials or purported testimonials,
- creates an unreasonable expectation of beneficial treatment and/or encourages
 the incrimination or unnecessary use of health services.

In New Zealand, Section 58 of the Medicines Act 1981 states that:

- advertising direct to the consumer for treatment of varicose veins must not mislead the public, and
- practitioners must not frontspeak or appear in advertisements for medical clinics.

These guidelines cover all types of advertising including social media, blogs and websites. Practitioners should adhere to the published advertising guidelines and ensure the public is not misled in believing CAC is a 'miracle' treatment with no adverse reactions.

SUMMARY

Scientific literature dealing with CAC is sparse and only limited long term studies on the biologic effects and the tissue response to n-BCA when used to occlude superficial veins is available. Current studies lack accurate description of complications and long-term data on complications is not available. Future studies need to clearly differentiate between the reported complications of CAC and in particular should differentiate between ICD, ACD, HTP, STP and GTP.

Technically, CAC provides a simple alternative to surgical stripping and ETA of the saphenous veins. This treatment should not be offered to patients with a documented allergy to CA products, acrylates, and in particular commercial preparations of 'Superglue', eyelash extension glues and acrylic nails. Other contraindications include concurrent acute uncontrolled inflammatory, granulomatous or autoimmune disorders. Care should be exercised in using these products in patients with a history of inflammatory granulomatous or autoimmune disorders. It is also recommended that phlebologists using n-BCA keep a record of adverse outcomes and communicate these regularly to colleagues until a formal reporting register is established.

It is strongly recommended that medical and allied health professionals using CA avoid direct skin contact with the product to prevent sensitisation.

Finally, this is best practice advice based on relatively sparse current information, to provide some early structure and safety for the use of this new technology. Future advice and recommendations will supercede this document when further information becomes available.

ACKNOWLEDGEMENTS

The panel would like to thank Prof. Ken Myers for significant contribution to the initial drafts of this document. We would like to thank our international colleagues Dr Nick Morrison (USA) and Prof. Evgeny Shaidakov (Russian Federation) for sharing slides, papers and personal experience.

We also thank Yunus Cakiroglu from Invamed and Monte Madsen from Medtronics for providing information regarding their respective products. The ACP would like to thank Invamed for sponsoring the face-to-face meeting of the panel members.

CONFLICTS OF INTEREST

No relevant conflicts of interests were declared. One author (Stefania Roberts) had served as a consultant for Medtronic from 2014-2016.

REFERENCES

LEGENDS

Table 1

List of abbreviations used in this manuscript.

Table 2

Comparison of physiochemical properties of cyanoacrylate adhesive agents used in the treatment of peripheral veins. Data obtained from manufacturers (Medtronic and Invamed). Viscosity values are expressed in cP (centipoise). The viscosity of water is 1 cP at 20°C. The VenaSealTM preparation has the highest while VeinoffTM has the lowest viscosity. VenaSealTM has the slowest while VenaBlockTM has the fastest polymerisation time.

Table 3

Registration details of VenaSeal[™] with Australian Therapeutic Goods Administration (TGA).

Table 4

Registration details of VenaBlock[™] with Australian Therapeutic Goods Administration (TGA).

Table 5

Summary of CAC procedure for peripheral veins complications reported in the literature. Adapted from Lam *et al.*⁷², with recent updates.

Figure 1

Product appearance in its packaging. Note the colourlessness of VenaSeal[™], while VenaBlock[™] and Histoacryl Blue[®] have a clear blue colour.

Figure 1A: VenaSealTM

Figure 1B: Left, VenaBlockTM; Right, VenaBlockTM drawn up in syringe

Figure 1C: Left, Histoacryl Blue® drawn up in syringe; Right, Histoacryl Blue® in tube.

Figure 2

Molecular structure of cyanoacrylate and the polymerisation process. Adapted from Pollak and White ¹⁷

Figure 2A: Monomeric cyanoacrylate CH₂=C(CN)-COOR. The R represents an alkyl group.

Figure 2B: n-butyl-2-cyanoacrylate (n-BCA). The carboxyl ethyl (¬COOH¬CH₂¬CH₂) group is the antigenic component of the molecule.

Figure 2C: Polymerisation process of cyanoacrylate (CA). Exposure of CA monomers to an anion, such as the hydroxyl (-OH) group in water initiates the polymerisation process with bonding of the ethylene units.

Figure 3

Initiation of the polymerisation process of cyanoacrylate molecule with bonding of the ethylene units.

Appendix 1

Standard questions submitted to Invamed and Medtronic regarding VenaBlock $^{\text{TM}}$ and $^{\text{VenaSeal}^{\text{TM}}}$

Table 1

ABBREVIATIONS	FULL DESCRIPTION
ACD	Allergic Contact Dermatitis
ACP	Australasian College of Phlebology
APC	Antigen presenting cells
ARTG	Australian Register of Therapeutic Goods
AVM	arteriovenous malformation
CA	cyanoacrylates
CAC	cyanoacrylate adhesive closure
CE	Conformité Européene
DMSO	dimethyl sulfoxide
ETA	endothermal ablation
EVLA	endovenous laser ablation
EVOH	ethylene vinyl alcohol
FDA	Food and Drug Administration
GCS	graduated compression stockings
GSV	great saphenous vein
GTP	granulomatous-type phlebitis
HDPE	high density polyethylene
HTP	hypersensitivity-type phlebitis
ICD	Irritant contact dermatitis
INR	interventional neuro-radiology
IR	interventional radiology
LMWH	low molecular weight heparin
MHRA	Medicines and Healthcare Products Regulatory Agency
N-BCA	n-butyl cyanoacrylate
NSAIDS	non-steroidal anti-inflammatory drugs
NTNT	non-thermal non-tumescent
PMN	polymorphonuclear
PTFE	polytetrafluroethylene
PE	pulmonary embolism
RFA	radiofrequency ablation
SFJ	saphenofemoral junction
SNS	signature nail systems
SSV	small saphenous vein
STP	superficial thrombophlebitis
SLE	systemic lupus erythematosus
TA	tumescent anaesthesia
TGA	Therapeutic Goods and Administrations
UGS	ultrasound guided sclerotherapy
UK	United Kingdom
USA	United States of America
VTE	venous thromboembolism

Table 2

	VenaBlock™	Veinoff™	VenaSeal™	
Polymer length (alkyl group)	Short chain	Medium chain _¹	Long chain	
Polymerisation time	Fastest 5 (s)	Medium 15 (s) ⁺	Slowest 30-180 (s)	
Action	Fastest	Slower	Slowest	
Viscosity	20 cP	18 cP	>1200 cP:	
Rigidity	Relatively firm	Soft and malleable	Soft and flexible	
Biodegradability			Permanent implants.	

¹ 20-30% larger than Venoblock

[→] VeinoffTM with 5% dextrose has a longer polymerisation time of 60 seconds

[‡]At 370C

Table 3

Product VenaSeal[™]

Registered Title Venous adhesive occlusion system

ARTG Entry 194201

ARTG entry for Medical Device Included Class IIb

Sponsor Medtronic Australasia Pty Ltd

ARTG Start Date 30/01/2012

Product Medical Device Class IIb

category

Approval area Medical Devices

Manufacturer Sapheon Inc

Manufacturer 951 Aviation Parkway Suite 900, Morrisville, NC, 27560, USA

Address

Intended Intended for the permanent, complete, endovascular adhesive closure of

purpose the great saphenous vein (GSV) and associated varicosities in the

treatment of venous reflux disease

Product VenaBlockTM

Registered Title Venous adhesive occlusion system

ARTG Entry 283020

ARTG entry for Medical Device Included Class IIb

Sponsor Diverse Devices Pty Ltd

ARTG Start Date 29/11/2016

Product Medical Device Class IIb

category

Approval area Medical Devices

Manufacturer Invamed Saglik Ilac San ve Tic AS

Manufacturer Anadolu OSB 30 Agustos Cad No 13 Malikoy

Address

Ankara, Turkey

Intended Intended for the permanent, complete, endovascular adhesive closure of

purpose the great saphenous vein (GSV) and associated varicosities in the

treatment of venous reflux disease

Table 5

	Ma	ior	Minor							
1st Author, Year (no. of subjects)	DVT	PE	Phlebitis	SV T	Minor allergic reaction	Injection site complication s	Other	Pigme ntation	Paraes thesia	Glue migrati on
Almeida, 2015/2017 (38)	0	0	16%^	3 %	NR	28.3%⁴	NR	2.6%*	NR	21.1%
Proebstle, 2015 (70)	0	0	11.4%	NR	NR	1% infection	NR	NR	0	21%
Morrison 2015 (108)	0	0	20%	4%	NR	1% Infection	3%¹	NR	3%	0
Tekin, 2016 (62)	0	0	3.2% thrombo phlebitis	NR	NR	NR	1.6% h aemato ma	NR	NR	0
Bozkurt, 2016 (310)	0	0	4.5%	NR	NR	14.3% ecchymosis	NR	1.3%	0	0
Gibson, 2016 (61)	0	0	16.4%	NR	1.6%։	1.6% Local site reaction	1.6%⁺	NR	NR	1.6%
Kullori, 2016, (108)	5% unspe		Unspecif			fied. 20.4% mild, 5.6% moderate				
Chan, 2017 (108)	0	0	4%	4%	NR	1% infection	NR	NR	1% ±	3.5%
Koramaz, 2017 (150)	0	0	2.1% ‡	NR	NR	NR	NR	0	0	NR
Park, 2017 (34)	0	0	NR	NR	8% Y	NR	NR	11.8%	0	0
Yasim, 2017 (180)	0	0	NR	NR	NR	0 haematoma /ecchymosi s	NR	NR	NR	NR
Yavuz, 2018 (538)	0	0	1.1%	NR	NR	5% ecchymosis	70% Burning sensati on	0	0	0

DVT, deep vein thrombosis; NR, not reported; PE, pulmonary embolism; SVT, superficial vein thrombosis. ^ Resolved with non-steroidal anti-inflammatory drugs. ±10.5% inflammation, 2.6% vesicles, 2.6% ulcer, 2.6% swelling, 2.6% skin irritation, 1% infection. * persistent after one-year follow-up. 1% Light-headedness post procedure 2% stocking irritation. Total body hives for 1 week resolved with antihistamines and short oral steroids. † intraoperative Nausea/light

headedness.‡ resolved. v abnormal skin reaction: erythema, itching, pain, oedema and tenderness

Figures

Figure 1

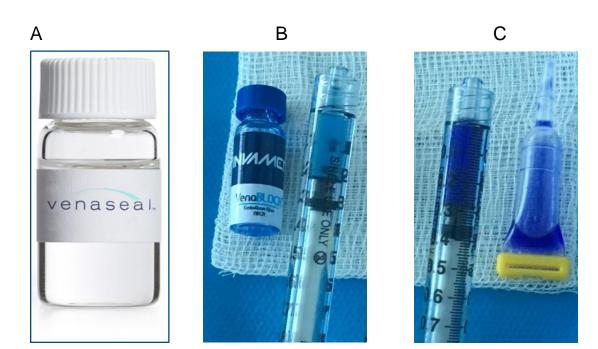

Figure 2

Figure 2A

$$\begin{array}{c} H \\ C = C \\ C - O - R \end{array}$$

Figure 2B

Figure 2C

Appendix 1

- 1. The manufacture and approval timeline of the product around the world.
- 2. The official registration document summary as well for each of the approvals e.g. the TGA/FDA/CE product summary
- 3. Toxicology information on the product
- 4. Information on all the studies done on the product- observational or randomised trials (human/animal/in vitro)
- 5. Information on the histopathology of the healing process of the injected vein. Is there a granuloma formation with a foreign body reaction? Please also provide the histology slides if available.
- 6. Composition, viscosity, polymerisation, pliability, tensile strength and adhesion strength of the glue
- 7. Biodegradability of the glue
- 8. Why is the glue blue?
- 9. Does it use a PTFE catheter? If not, what catheter does it use?
- 10. Information on Dr Raabe, Sapheon doctor who invented the glue.
- 11. Relationship between temperature and viscosity of the glue and the mechanism behind it.
- 12. Is there any cross reactivity with the adhesive used in dressings?

References

- 1. Kmietowicz Z. Patch tests should include chemicals used in false nail products, say dermatologists. *BMJ* 2018; 362: k3481. 2018/08/12. DOI: 10.1136/bmj.k3481.
- TissueSeal. History- 40 Years of Histoacryl,
 http://www.tissueseal.com/history.html (accessed 11 December 2018).
- 3. Rosen RJ and Contractor S. The use of cyanoacrylate adhesives in the management of congenital vascular malformations. *Semin Intervent Radiol* 2004; 21: 59-66. DOI: 10.1055/s-2004-831406.
- 4. Mattamal GJ. US FDA perspective on the regulations of medical-grade polymers: cyanoacrylate polymer medical device tissue adhesives. *Expert Rev Med Devices* 2008; 5: 41-49. 2007/12/22. DOI: 10.1586/17434440.5.1.41.
- TRUFILL® n-Butyl cyanoacrylate (n-BCA) liquid embolic system P990040 U.S.
 Food and Drug Administration Center for Devices and Radiologic Health
 https://www.accessdata.fda.gov/cdrh_docs/pdf6/H060003C.pdf (25 September 2000, accessed 10 December 2018).
- The Australasian College of Phlebology Standards,
 http://www.phlebology.com.au/standards (2016, accessed 4 Jan 2019).
- 7. Yata S, Ohuchi Y, Adachi A, et al. *Is glue embolization safe and effective for gastrointestinal bleeding?* 2018, p.158-161.
- 8. VenaSeal closure system P140018, U.S. Food and Drug Administration Center for Devices and Radiologic Health

https://www.fda.gov/MedicalDevices/ProductsandMedicalProcedures/DeviceApprovalsa

- ndClearances/Recently-ApprovedDevices/ucm435879.htm (20 February 2015, accessed 10 December 2018).
- 9. Tang T. Endovenous Cyanoacrylate Super-Glue to Treat Varicose Veins: How I perform VenaSealTM Ablation- Tips & Tricks Gained From Ablating Over 300 Truncal Saphenous Veins. *Ann Vasc Med Surg* 2018; 1.
- 10. 158438 Matrix Surgical Pty Ltd GLUBRAN 2 Multi-purpose surgical adhesive, Australian Government Department of Health Therapeutic Goods Administration https://www.ebs.tga.gov.au/servlet/xmlmillr6?dbid=ebs/PublicHTML/pdfStore.nsf&docid=158438&agid=(PrintDetailsPublic)&actionid=1">https://www.ebs.tga.gov.au/servlet/xmlmillr6?dbid=ebs/PublicHTML/pdfStore.nsf&docid=158438&agid=(PrintDetailsPublic)&actionid=1">https://www.ebs.tga.gov.au/servlet/xmlmillr6?dbid=ebs/PublicHTML/pdfStore.nsf&docid=158438&agid=(PrintDetailsPublic)&actionid=1">https://www.ebs.tga.gov.au/servlet/xmlmillr6?dbid=ebs/PublicHTML/pdfStore.nsf&docid=158438&agid=(PrintDetailsPublic)&actionid=1">https://www.ebs.tga.gov.au/servlet/xmlmillr6?dbid=ebs/PublicHTML/pdfStore.nsf&docid=158438&agid=(PrintDetailsPublic)&actionid=1">https://www.ebs.tga.gov.au/servlet/xmlmillr6?dbid=ebs/PublicHTML/pdfStore.nsf&docid=158438&agid=(PrintDetailsPublic)&actionid=1">https://www.ebs.tga.gov.au/servlet/xmlmillr6?dbid=ebs/PublicHTML/pdfStore.nsf&docid=158438&agid=(PrintDetailsPublic)&actionid=1">https://www.ebs.tga.gov.au/servlet/xmlmillr6?dbid=ebs/PublicHTML/pdfStore.nsf&docid=158438&agid=(PrintDetailsPublic)&actionid=1">https://www.ebs.tga.gov.au/servlet/xmlmillr6?dbid=ebs/PublicHTML/pdfStore.nsf&docid=158438&agid=(PrintDetailsPublic)&actionid=1">https://www.ebs.tga.gov.au/servlet/xmlmillr6?dbid=ebs/PublicHTML/pdfStore.nsf&docid=158438&agid=1
- 11. Loffroy R. Glubran2®, Histoacryl® or Trufill®: Which cyanoacrylate glue for endovascular use? *Diagn Interv Imaging* 2016; 97: 119. DOI: https://doi.org/10.1016/j.diii.2015.04.011.
- 12. 206441 B Braun Australia Pty Ltd Histoacryl Adhesive, soft tissue approximation, Australian Government Department of Health Therapeutic Goods Administration

https://www.ebs.tga.gov.au/servlet/xmlmillr6?dbid=ebs/PublicHTML/pdfStore.nsf&docid=206441&agid=(PrintDetailsPublic)&actionid=1 (2013, accessed 10 December 2018).

- 13. Bracard S, MacHo-Fernández JM, Wang X, et al. Influence of Temperature on Embolisation with Cyanoacrylate. *Interv Neuroradiol* 1998; 4: 301-305. DOI: 10.1177/159101999800400406.
- 14. Lake NH, Barlow BT, Toledano JE, et al. Contact Dermatitis Reaction to 2-Octyl Cyanoacrylate Following 3 Orthopedic Procedures. *Orthopedics* 2018; 41: e289-e291. DOI: 10.3928/01477447-20170918-08.

- 15. 283083 Surgical Specialties Pty Ltd Adhesive, soft tissue approximation,
 Australian Government Department of Health Therapeutic Goods Administration (30
 November 2016, accessed 12 December 2018).
- 16. Chalmers BP, Melugin HP, Sculco PK, et al. Characterizing the Diagnosis and Treatment of Allergic Contact Dermatitis to 2-Octyl Cyanoacrylate Used for Skin Closure in Elective Orthopedic Surgery. *J Arthroplasty* 2017; 32: 3742-3747. 2017/08/16. DOI: 10.1016/j.arth.2017.07.012.
- 17. Pollak JS and White RI, Jr. The use of cyanoacrylate adhesives in peripheral embolization. *J Vasc Interv Radiol* 2001; 12: 907-913. 2001/08/07.
- 18. Kitagawa A, Yamamoto T, Matsunaga N, et al. Polidocanol Sclerotherapy
 Combined with Transarterial Embolization Using n-Butyl Cyanoacrylate for Extracranial
 Arteriovenous Malformations. *Cardiovascular and interventional radiology* 2018; 41:
 856-866. 2018/02/09. DOI: 10.1007/s00270-017-1855-2.
- 19. Takeuchi Y, Morishita H, Sato Y, et al. Guidelines for the use of NBCA in vascular embolization devised by the Committee of Practice Guidelines of the Japanese Society of Interventional Radiology (CGJSIR), 2012 edition. *Japanese journal of radiology* 2014; 32: 500-517. 2014/06/04. DOI: 10.1007/s11604-014-0328-7.
- 20. Shaidakov EV, Mel'tsova AZ, Porembskaia OI, et al. [Experience with using cyanoacrylate glue in endovascular treatment of varicose veins]. *Angiol Sosud Khir* 2017; 23: 62-67. 2017/12/15.
- 21. Kang M, Kossard S and Parsi K. Granuloma Formation following Cyanoacrylate Glue Injection in Peripheral Veins and Arteriovenous Malformation. *Phlebology* 2019.

- 22. Gruber A, R Mazal P, Bavinzski G, et al. *Repermeation of partially embolized* cerebral arteriovenous malformations: A clinical, radiologic, and histologic study. 1996, p.1323-1331.
- 23. Brothers MF, Kaufmann JC, Fox AJ, et al. n-Butyl 2-cyanoacrylate--substitute for IBCA in interventional neuroradiology: histopathologic and polymerization time studies. *AJNR Am J Neuroradiol* 1989; 10: 777-786. 1989/07/01.
- 24. Mazal PR, Stichenwirth M, Gruber A, et al. Tissue reactions induced by different embolising agents in cerebral arteriovenous malformations: a histopathological follow-up. *Pathology* 2006; 38: 28-32. 2006/02/18. DOI: 10.1080/00313020500455795.
- 25. Min RJ, Almeida JI, McLean DJ, et al. Novel vein closure procedure using a proprietary cyanoacrylate adhesive: 30-day swine model results. *Phlebology* 2012; 27: 398-403. 2012/01/21. DOI: 10.1258/phleb.2011.011084.
- 26. Almeida JI, Min RJ, Raabe R, et al. Cyanoacrylate adhesive for the closure of truncal veins: 60-day swine model results. *Vasc Endovascular Surg* 2011; 45: 631-635. 2011/07/16. DOI: 10.1177/1538574411413938.
- 27. Kumar V, Abbas AK, Aster JC, et al. *Robbins basic pathology*. Tenth edition. ed.: Philadelphia, Pa.: Elsevier, 2018.
- 28. Korkmaz Ö, Göksel S, Gül M, et al. Does the use of N-butyl-2 cyanoacrylate in the treatment of lower extremity superficial varicose veins cause acute systemic inflammation and allergic reactions? *Cardiovasc J Afr* 2018; 29: 213. DOI: 10.5830/CVJA-2018-012.
- 29. Gibson K and Ferris B. Cyanoacrylate closure of incompetent great, small and accessory saphenous veins without the use of post-procedure compression: Initial

- outcomes of a post-market evaluation of the VenaSeal System (the WAVES Study). *Vascular* 2017; 25: 149-156. DOI: 10.1177/1708538116651014.
- 30. Park I, Jeong MH, Park CJ, et al. Clinical Features and Management of "Phlebitis-like Abnormal Reaction" After Cyanoacrylate Closure for the Treatment of Incompetent Saphenous Veins. *Ann Vasc Med* 2018. DOI: 10.1016/j.avsg.2018.07.040.
- 31. Yacoub M-R, Lemière C and Malo J-L. Asthma caused by cyanoacrylate used in a leisure activity. *J Allergy Clin Immunol* 2005; 116: 462. DOI: 10.1016/j.jaci.2005.04.015.
- 32. Jacob SE and Vazirnia A. Review ACDS' Allergen of the Year 2000-2015. The Dermatologist

2014.

- 33. Watts TJ, Thursfield D and Haque R. Allergic Contact Dermatitis due to VenaSeal Tissue Adhesive. *Contact Dermatitis* 2018 2018/12/26. DOI: 10.1111/cod.13206.
- 34. Sasseville D. Acrylates in Contact Dermatitis. 2012, p.6-16.
- 35. Piirilä, Kanerva, Keskinen, et al. Occupational respiratory hypersensitivity caused by preparations containing acrylates in dental personnel. *Clin Exp Allergy* 1998; 28: 1404-1411. DOI: 10.1046/j.1365-2222.1998.00400.x.
- 36. Mestach L, Huygens S, Goossens A, et al. Allergic contact dermatitis caused by acrylic-based medical dressings and adhesives. *Dermatitis* 2018; 79: 81-84. DOI: 10.1111/cod.13044.
- 37. (Meth) Acrylate Series Adhesives, Dental & Other MA-1000, https://www.chemotechnique.se/products/series/meth-acrylate-series-adhesives-dental-amp-other/ (2017, accessed 4 January 2019).

- 38. Mose KF, Andersen KE and Christensen LP. Stability of selected volatile contact allergens in different patch test chambers under different storage conditions. *Contact Dermatitis* 2012; 66: 172-179. 2012/03/13. DOI: 10.1111/j.1600-0536.2011.02035.x.
- 39. Koppula SV, Fellman JH and Storrs FJ. Screening allergens for acrylate dermatitis associated with artificial nails. *American Journal of Contact Dermatitis* 1995; 6: 78-85. DOI: 10.1016/1046-199X(95)90104-3.
- 40. Tseng Y, Ma L, Luo T, et al. Thromboembolic Events Secondary to Endoscopic Cyanoacrylate Injection: Can We Foresee Any Red Flags? *Can J Gastroenterol Hepatol* 2018; 2018: 1940592. 2018/06/01. DOI: 10.1155/2018/1940592.
- 41. United States National Toxicology Program, https://ntp.niehs.nih.gov/ (2017, accessed 10 December 2018).
- 42. Chen WL, Lin CT, Hsieh CY, et al. Comparison of the bacteriostatic effects, corneal cytotoxicity, and the ability to seal corneal incisions among three different tissue adhesives. *Cornea* 2007; 26: 1228-1234. 2007/11/29. DOI: 10.1097/ICO.0b013e3181506129.
- 43. de Almeida Manzano RP, Naufal SC, Hida RY, et al. Antibacterial analysis in vitro of ethyl-cyanoacrylate against ocular pathogens. *Cornea* 2006; 25: 350-351. 2006/04/25. DOI: 10.1097/01.ico.0000183490.16131.e3.
- 44. Eiferman RA and Snyder JW. Antibacterial effect of cyanoacrylate glue. *Arch Ophthalmol* 1983; 101: 958-960. 1983/06/01.
- 45. Romero IL, Malta JBNS, Silva CB, et al. Antibacterial properties of cyanoacrylate tissue adhesive: Does the polymerization reaction play a role? *Indian J Ophthalmol* 2009; 57: 341-344. DOI: 10.4103/0301-4738.55065.

- 46. Eiferman RA and Snyder JW. Antibacterial effect of cyanoacrylate glue. *Archives of Ophthalmology* 1983; 101: 958-960. DOI: 10.1001/archopht.1983.01040010958022.
- 47. Almeida JI, Javier JJ, Mackay EG, et al. Three-Year Follow-Up of First Human Use of Cyanoacrylate Adhesive for Treatment of Saphenous Vein Incompetence. *J Vasc Surg Venous Lymphat Disord* 2015; 3: 125. DOI: 10.1016/j.jvsv.2014.10.025.
- 48. Almeida JI, Javier JJ, Mackay EG, et al. Thirty-sixth-month follow-up of first-in-human use of cyanoacrylate adhesive for treatment of saphenous vein incompetence. *J Vasc Surg Venous Lymphat Disord* 2017; 5: 658. DOI: 10.1016/j.jvsv.2017.03.016.
- 49. Proebstle TM, Alm J, Dimitri S, et al. Twelve-Month Follow-up of the European Multicenter Study on Cyanoacrylate Embolization of Incompetent Great Saphenous Veins. *J Vasc Surg Venous Lymphat Disord* 2014; 2: 105. DOI: 10.1016/j.jvsv.2013.10.009.
- 50. Tekin Aİ, Tuncer ON, Memetoğlu ME, et al. Nonthermal, Nontumescent Endovenous Treatment of Varicose Veins. *Ann Vasc Med* 2016; 36: 231. DOI: 10.1016/j.avsg.2016.03.005.
- 51. Yasim A, Eroglu E, Bozoglan O, et al. A new non-tumescent endovenous ablation method for varicose vein treatment: Early results of N-butyl cyanoacrylate (VariClose®). *Phlebology* 2016; 32: 194-199. DOI: 10.1177/0268355516638577.
- 52. Chan YC, Law Y, Cheung GC, et al. Cyanoacrylate glue used to treat great saphenous reflux: Measures of outcome. *Phlebology* 2017; 32: 99-106. DOI: 10.1177/0268355516638200.
- 53. Toonder IM, Lam YL, Lawson J, et al. Cyanoacrylate adhesive perforator embolization (CAPE) of incompetent perforating veins of the leg, a feasibility study. *Phlebology* 2014; 29: 49-54. 2014/05/21. DOI: 10.1177/0268355514529696.

- 54. Morrison N, Gibson K, McEnroe S, et al. Randomized trial comparing cyanoacrylate embolization and radiofrequency ablation for incompetent great saphenous veins (VeClose). 2015, p. 985-994.
- 55. Bozkurt AK and Yilmaz MF. A prospective comparison of a new cyanoacrylate glue and laser ablation for the treatment of venous insufficiency. *Phlebology* 2016; 31: 106-113. 2016/02/27. DOI: 10.1177/0268355516632652.
- 56. Eroglu E and Yasim A. A Randomised Clinical Trial Comparing N-Butyl Cyanoacrylate, Radiofrequency Ablation and Endovenous Laser Ablation for the Treatment of Superficial Venous Incompetence: Two Year Follow up Results. *Eur J Vasc Endovasc Surg* 2018; 56: 553-560. 2018/07/26. DOI: 10.1016/j.ejvs.2018.05.028.
- 57. Almeida JI, Javier JJ, Mackay EG, et al. Two-year follow-up of first human use of cyanoacrylate adhesive for treatment of saphenous vein incompetence. *Phlebology* 2015; 30: 397-404. DOI: 10.1177/0268355514532455.
- 58. Lawson J, Gauw S, van Vlijmen C, et al. Sapheon: the solution? *Phlebology* 2013; 28 Suppl 1: 2-9. 2013/03/27. DOI: 10.1177/0268355513475970.
- 59. Yavuz T, Acar AN, Aydın H, et al. A retrospective study of a new n-butyl-2-cyanoacrylate glue ablation catheter incorporated with application guiding light for the treatment of venous insufficiency: Twelve-month results. *Vascular* 2018; 26: 547-555. DOI: 10.1177/1708538118770548.
- 60. Koramaz İ, El Kılıç H, Gökalp F, et al. Ablation of the great saphenous vein with nontumescent n-butyl cyanoacrylate versus endovenous laser therapy. *J Vasc Surg Venous Lymphat Disord* 2017; 5: 210. DOI: 10.1016/j.jvsv.2016.09.007.

- 61. Montgomery R, Stocks SJ and Wilkinson SM. Contact allergy resulting from the use of acrylate nails is increasing in both users and those who are occupationally exposed. *Dermatitis* 2016; 74: 120-122. DOI: 10.1111/cod.12497.
- 62. Andujar R, Cruz MJ, Villar A, et al. High eosinophil levels and poor evolution in occupational asthma due to cyanoacrylate exposure. *Am J Ind Med* 2011; 54: 714-718. 2011/04/08. DOI: 10.1002/ajim.20953.
- 63. Gatica-Ortega ME, Pastor-Nieto MA and Silvestre-Salvador JF. Allergic Contact Dermatitis Caused by Acrylates in Long-Lasting Nail Polish. *Actas Dermosifiliogr* 2018; 109: 508. DOI: 10.1016/j.ad.2017.08.010.
- 64. Lazarov A. Sensitization to acrylates is a common adverse reaction to artificial fingernails. *J Eur Acad Dermatol* 2007; 21: 169-174. DOI: 10.1111/j.1468-3083.2006.01883.x.
- 65. Raposo I, Lobo I, Amaro C, et al. Allergic contact dermatitis caused by (meth)acrylates in nail cosmetic products in users and nail technicians a 5-year study. *Contact dermatitis* 2017; 77: 356. DOI: 10.1111/cod.12817.
- 66. Lindström M, Alanko K, Keskinen H, et al. Dentist's occupational asthma, rhinoconjunctivitis, and allergic contact dermatitis from methacrylates. *Allergy* 2002; 57: 543. DOI: 10.1034/j.1398-9995.2002.03199.x.
- 67. Kolluri R, Gibson K, Cher D, et al. Roll-in phase analysis of clinical study of cyanoacrylate closure for incompetent great saphenous veins. *J Vasc Surg Venous Lymphat Disord* 2016; 4: 407. DOI: 10.1016/j.jvsv.2016.06.017.
- 68. Park I. Initial Outcomes of Cyanoacrylate Closure, VenaSeal System, for the Treatment of the Incompetent Great and Small Saphenous Veins. *Vascular and Endovascular Surgery* 2017; 51: 545-549. DOI: 10.1177/1538574417729272.

- 69. Proebstle TM, Alm J, Dimitri S, et al. The European multicenter cohort study on cyanoacrylate embolization of refluxing great saphenous veins. *J Vasc Surg Venous Lymphat Disord* 2015; 3: 2-7. 2015/01/01. DOI: 10.1016/j.jvsv.2014.09.001.
- 70. Zierau U-T. Results for 795 Treated Truncal Veins after 1000 Days. *Vasomed* 2015; 3: 124-128.
- 71. Zernovicky F. Fast progressive devastating granulomatic reaction after VenaSeal procedure. *Int Angiol* 2018; 37: 168-169.
- 72. Lam YL, De Maeseneer M, Lawson J, et al. Expert review on the VenaSeal(R) system for endovenous cyano-acrylate adhesive ablation of incompetent saphenous trunks in patients with varicose veins. *Expert Rev Med Devices* 2017; 14: 755-762. 2017/09/12. DOI: 10.1080/17434440.2017.1378093.
- 73. TissueSeal. HISTOACRYL® and HISTOACRYL® BLUE TOPICAL SKIN ADHESIVE Foil Pouch Packaging (package insert). USA: TissueSeal, 2008.
- 74. Abbar B, Vimpere D, Khater S, et al. Cerebral infarction following cyanoacrylate endoscopic therapy of duodenal varices in a patient with a patent foramen ovale. *Intern Emerg Med* 2018; 13: 817-819. DOI: 10.1007/s11739-018-1892-0.
- 75. Hill H, Chick JFB, Hage A, et al. N-butyl cyanoacrylate embolotherapy: Techniques, complications, and management. *Diagn Interv Radiol* 2018; 24: 98-103. DOI: http://dx.doi.org/10.5152/dir.2018.17432.
- 76. Chalmers BP, Melugin HP, Sculco PK, et al. Characterizing the Diagnosis and Treatment of Allergic Contact Dermatitis to 2-Octyl Cyanoacrylate Used for Skin Closure in Elective Orthopedic Surgery. *J Arthroplasty* 2017; 32: 3742-3747. DOI: https://doi.org/10.1016/j.arth.2017.07.012.

- 77. Arnoldussen CW, de Graaf R, Wittens CH, et al. Value of magnetic resonance venography and computed tomographic venography in lower extremity chronic venous disease. *Phlebology* 2013; 28 Suppl 1: 169-175. 2013/03/27. DOI: 10.1177/0268355513477785.
- 78. Nesbitt C, Bedenis R, Bhattacharya V, et al. Endovenous ablation (radiofrequency and laser) and foam sclerotherapy versus open surgery for great saphenous vein varices. *Cochrane Database Syst Rev* 2014: Cd005624. 2014/07/31. DOI: 10.1002/14651858.CD005624.pub3.
- 79. Varicose veins: diagnosis and management, https://www.nice.org.uk/quidance/cg168 (July 2013, accessed 22 November 2018).
- 80. Marsden G, Perry M, Kelley K, et al. Diagnosis and management of varicose veins in the legs: summary of NICE guidance. *BMJ* 2013; 347. 10.1136/bmj.f4279.
- 81. Gloviczki P, Comerota AJ, Dalsing MC, et al. The care of patients with varicose veins and associated chronic venous diseases: clinical practice guidelines of the Society for Vascular Surgery and the American Venous Forum. *J Vasc Surg* 2011; 53: 2s-48s. 2011/05/06. DOI: 10.1016/j.jvs.2011.01.079.
- 82. Cyanoacrylate glue occlusion for varicose veins, https://www.nice.org.uk/guidance/ipg526 (June 2015, accessed 11 March, 2019).
- 83. Matar L. Direct injection of cyanoacrylate into perforators (DICAP). *International Angiology* 2018; 37 S1: 76.
- 84. Parsi KA, McGrath MA and Lord RS. Traveller's venous thromboembolism. *Cardiovasc Surg* 2001; 9: 157-158. 2001/03/16.