Hindawi Case Reports in Dermatological Medicine Volume 2019, Article ID 6830862, 4 pages https://doi.org/10.1155/2019/6830862

Case Report

Cytophagic Histiocytic Panniculitis (CHP) in a Patient with SLE Found after Autopsy: When a Rash Is "Complicated!"

Hafsa Abbas , Ahsan Aslam, Muhammad Saad, Masooma Niazi, and Sridhar Chilimuri

Correspondence should be addressed to Hafsa Abbas; hafsaabbas20@gmail.com

Received 4 February 2019; Accepted 16 May 2019; Published 3 July 2019

Academic Editor: Kowichi Jimbow

Copyright © 2019 Hafsa Abbas et al. This is an open access article distributed under the Creative Commons Attribution License, which permits unrestricted use, distribution, and reproduction in any medium, provided the original work is properly cited.

Introduction. Cytophagic histolytic panniculitis (CHP) is a clinical disorder characterized by nodular panniculitis of the subcutaneous adipose tissue. It was first described in 1980 by Winkelmann. Histologically it is described as an infiltration of the adipose tissue by T-lymphocytes and phagocytic macrophages (also known as "bean bag cells"). Most of the cases are reported under the age of 50 and is a rare cause of panniculitis. We report a case of CHP in a young patient who presented to our emergency room (ER). Case Summary. A 39-year-old African American woman who presented to our hospital with lethargy, progressive confusion, and generalized rash involving both lower extremities of 1 week duration. She had a history of pancytopenia and focal proliferative and membranous lupus nephritis classes 3 and 5. Her physical examination was remarkable for bilateral lower extremity pitting edema and a desquamating rash on both of her legs. The Nicolsky sign was positive. She was noted to be hypotensive and was started on intravenous fluids and broad spectrum antibiotics. Routine laboratory tests revealed severe pancytopenia, with a hemoglobin of 3.9 g/dl, white blood cell count 600/ul, and platelet count of 11000/ul. Within an hour of arrival to the ER she developed acute respiratory failure. She was intubated and placed on mechanical ventilation. She developed shock requiring vasopressors. No imaging could be done due to her unstable condition. Four hours after her initial presentation she developed asystole and expired. Postmortem histopathology of the adipose tissue revealed CHP. Conclusion. CHP can be rapidly fatal. The treatment involves high dose of intravenous steroids and immunosuppressants such as cyclosporine.

1. Introduction

Cytophagic histiocytic panniculitis (CHP) is a rare clinical disorder, characterized by nodular panniculitis of the subcutaneous adipose tissue [1]. It was first described in 1980 by Winkelmann, as an infiltration of the subcutaneous adipose tissue by T lymphocytes and phagocytic histiocytes (also known as the "bean bag cells") [2]. It is a rare cause of aseptic panniculitis [2–4] that is seen in association with viral infections (HSV, EBV) [5], hematopoietic disorders (malignant lymphoma), hemophagocytic lymphohistiocytosis (HLH), acute leukemias (acute lymphoid leukemia, acute myeloid leukemia), Hodgkin's and non-Hodgkin's lymphoma, rhabdomyosarcoma, neuroblastoma, and Langerhans cell histiocytosis [6, 7]. Reports of CHP after H1N1 vaccination are

available in the literature [8]. Its association with autoimmune diseases like systemic lupus erythematosus (SLE) is also reported and has a high mortality rate [9–12]. However, only a few such cases confirming the association between SLE and CHP are available. We report one such case of CHP in a patient with SLE that ultimately resulted in the demise of the patient.

2. Case Report

A 39-year-old African American woman was brought to our emergency room (ER) with lethargy, progressive confusion, and generalized rash involving both lower extremities of 1-week duration. Two months ago, the patient had presented

¹Department of Medicine, Division of Gastroenterology, Bronxcare Hospital Center, Bronx, NY 10457, USA

²Department of Medicine, IU Health University Hospital, Indianapolis, IN 46202, USA

³Department of Medicine, Bronxcare Hospital Center, Bronx, NY 10457, USA

⁴Department of Pathology, Bronxcare Hospital Center, Bronx, NY 10457, USA

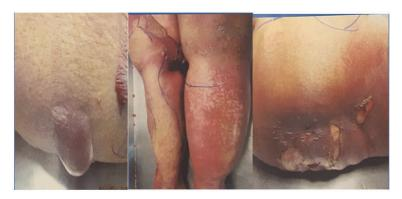

FIGURE 1: Rash on the back with bullae, rash on the posterior aspect of legs, and desquamating rash on the back.

to our hospital with left lower quadrant pain and nonbloody diarrhea and dizziness. A Computed Tomography (CT) of the abdomen and pelvis had revealed pancolitis and she was treated with antibiotics. At that time she was also found to have proteinuria, pedal edema and photosensitive rash on her face. The proteinuria was attributed to glomerular disease of unclear etiology. Autoimmune work-up revealed positive ANA, anti-Smith Ab, and anti-RNP. Parvovirus IgG was also positive. She was found to have pancytopenia and the diagnosis of aplastic anemia was considered and she was transferred to another tertiary care hospital. There, she underwent a renal biopsy that revealed focal proliferative and membranous lupus nephritis classes 3 and 5. She was discharged on prednisone, mycophenolate, and hydroxychloroquine. Now she had presented with the current complains.

In the ER she was found to be lethargic. On physical examination, her temperature was 97.5°F, pulse was 102 beats per minute, the initial blood pressure was 136/79 mm of Hg, and respiratory rate was 22 breaths per minute. There was no scleral icterus. Oral mucosa was dry without visible lesions. The neck was supple. Skin was warm and had desquamating rash on both lower extremities from hip down (Figure 1). The rash was nonblanching and erythematous, and Nicolsky sign was positive. The abdomen was soft but mild tenderness was noted in the epigastric region without any guarding or rebound tenderness. There was no organomegaly and the bowel sounds were sluggish. There was bilateral pitting pedal edema. The patient was arousable with verbal and tactile stimulation and was moving all extremities spontaneously. Rest of the physical examination was unremarkable.

Later she developed hypotension and was given on intravenous fluids. Sepsis was suspected and broad spectrum antibiotics were initiated. The early differential diagnosis included Steven Johnson syndrome vs. necrotizing fasciitis causing sepsis. Her labs revealed severe pancytopenia and severe metabolic acidosis. Detailed results of the laboratory parameters are given in Table 1.

She was transfused 2 units of packed red blood cells and 6 units of platelets. Within an hour of arrival to the ER she developed acute respiratory failure and was intubated and placed on mechanical ventilation. She developed septic shock requiring vasopressors. She was deemed

Table 1: Initial laboratory workup.

7		
Parameter	Initial laboratory results	Reference range
Hemoglobin (g/dl)	3.9	12-16
White blood cell count (per mm ³)	0.6	4.8-10.8
Platelet count (k/ul)	11	150-400
Sodium (mEq/L)	129	135-145
Potassium (mEq/L)	7.1	3.5-5.0
HCO3 (mEq/L)	11	24-30
Ph	6.9	7.35-7.45
BUN (mg/dl)	52	6- 20
Creatinine (mg/dl)	3	0.5 -1.5
Glucose (mg/dl)	376	70-120
Lactic acid (mmoles/L)	6.7	0.5-1.6
AST (mg/dl)	50	9-48
ALT (mg/dl)	20	5 -40
Total bilirubin/direct (mg/dl)	0.2	0.2-1.2
Alkaline phosphatase U/L	20	53-141
Albumin (g/dl)	0.4	3.2-4.8
Urine toxicology screen	negative	negative
Blood culture	Serratia marcescens positive	negative

too unstable for imaging studies but a portable chest X-ray revealed right basilar atelectasis and portable X-ray of the lower extremities showed soft tissue edema. Four

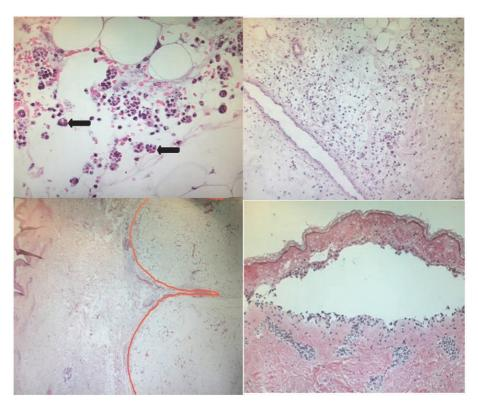

FIGURE 2: (a) The arrows indicate macrophages engulfing mostly the red blood cells (bean bag cells), (b) this is lobular panniculitis comprised of cellular infiltrate of lymphocytes, macrophages, and plasma cells, (c) septal panniculitis (highlighted), and (d) subepidermal bullous lesion.

hours after the initial presentation she developed asystole and expired after failed resuscitative measures. An autopsy was done that revealed CHP (Figure 2), Libman Sacks endocarditis, bilateral pleural effusion, proliferative and membranous lupus glomerular nephropathy, and bilateral adrenal hemorrhage. Blood culture postmortem grew serratia marcescens.

3. Discussion

CHP has an elaborate spectrum of clinical presentations. It can present with a wide array of symptoms ranging from local skin lesions to a life threatening systemic illness as associated with hemophagocytic syndrome (HLH) [12]. It can present with recurrent fever, subcutaneous nodules, hepatosplenomegaly, abnormal liver function tests, pancytopenia, polyserositis, and hemorrhagic diathesis [2, 13].

Its clinical course is variable depends on degree of severity. Some patients developed chronicity having recurring bouts over the course of their illness and surviving for years [14–16]. In others, it can rapidly progress resulting in the demise of the patients from sepsis and multiorgan failure [2, 13, 17]. Diagnosis is particularly challenging as it is a rare disorder and limited literature is available for guiding the management of this disease. The differential diagnosis is wide, including tuberculosis and histiocytosis. The diagnosis requires a skin biopsy, which shows characteristic histologic findings; "bean bag cells" are pathognomonic.

The current treatment options include high dose of steroids and immunosuppressants such as cyclosporine A as the first line agents [9, 18]. Recently other treatment modalities like chemotherapy have also been used successfully, CHOP (cyclophosphamide, doxorubicin, vincristine, and prednisolone) being the most commonly used chemotherapy regimen. In treatment refractory cases the use of azathioprine, cyclophosphamide, tacrolimus, plasmapheresis, and autologous peripheral blood stem cell transplantation has also been reported [19].

CHP has a poor prognosis and a high mortality up to 70% in severe cases, while other cases are successfully treated with immunosuppressive agents like cyclosporine [9, 15, 18, 19]. CHP in patients with SLE is a rare combination and to date only a handful such cases have been reported in medical literature. Fever, lymphadenopathy, and pancytopenia are some of the clinical features that indicate poor prognosis in such patients [9]. Our patient had pancytopenia and had a rapidly progressive decline in clinical picture that is characteristic of this disorder in severe cases as mentioned earlier. Unfortunately our patient expired in a very short period of presentation to the ER and diagnosis was made postmortem with autopsy. Clinicians should be aware of this uncommon disorder as the delay in treatment can be rapidly fatal.

Conflicts of Interest

The authors declare that they have no conflicts of interest.

References

- [1] W. Liao, S. Xiao, J. Yong et al., "Bilateral ptosis as first presentation of cytophagic histiocytic panniculitis: A case report," *BMC Ophthalmology*, vol. 17, no. 1, 2017.
- [2] R. K. Winkelmann and E. J. Bowie, "Hemorrhagic diathesis associated with benign histiocytic, cytophagic panniculitis and systemic histiocytosis," *Archives of Internal Medicine*, vol. 140, no. 11, pp. 1460–1463, 1980.
- [3] V. A. Alegre and R. K. Winkelmann, "Histiocytic cytophagic panniculitis," *Journal of the American Academy of Dermatology*, vol. 20, no. 2, pp. 177–185, 1989.
- [4] A. J. Craig, H. Cualing, G. Thomas, C. Lamerson, and R. Smith, "Cytophagic histiocytic panniculitis—a syndrome associated with benign and malignant panniculitis: Case comparison and review of the literature," *Journal of the American Academy of Dermatology*, vol. 39, no. 5, pp. 721–736, 1998.
- [5] N. R. Maakaroun, A. Moanna, J. T. Jacob, and H. Albrecht, "Viral infections associated with haemophagocytic syndrome," *Reviews in Medical Virology*, vol. 20, no. 2, pp. 93–105, 2010.
- [6] A. H. Filipovich, "Hemophagocytic lymphohisticocytosis and other hemophagocytic disorders," *Immunology and Allergy Clinics of North America*, vol. 28, no. 2, pp. 293–313, 2008.
- [7] T. Celkan, S. Berrak, E. Kazanci et al., "Malignancy-associated hemophagocytic lymphohistiocytosis in pediatric cases: a multicenter study from Turkey," *The Turkish Journal of Pediatrics*, vol. 51, no. 3, pp. 207–213, 2009.
- [8] C. Pauwels, C. Bulai Livideanu, A. Maza, L. Lamant, and C. Paul, "Cytophagic histiocytic panniculitis after H1N1 vaccination: a case report and review of the cutaneous side effects of influenza vaccines," *Dermatology*, vol. 222, no. 3, pp. 217–220, 2011.
- [9] H. Hasegawa, F. Mizoguchi, H. Kohsaka, and N. Miyasaka, "Systemic lupus erythematosus with cytophagic histiocytic panniculitis successfully treated with high-dose glucocorticoids and cyclosporine A," *Lupus*, vol. 22, no. 3, pp. 316–319, 2013.
- [10] T. Tsukahara, A. Fujioka, Y. Horiuchi et al., "A case of cytophagic histiocytic panniculitis with sicca symptoms and lupus nephritis," *The Journal of Dermatology*, vol. 19, no. 9, pp. 563–569, 1992.
- [11] T. Tsukahara, Y. Horiuchi, and K. Iidaka, "Cytophagic histiocytic panniculitis in systemic lupus erythematosus.," *Hiroshima Journal of Medical Sciences*, vol. 44, no. 1, pp. 13–16, 1995.
- [12] Y. Mori, T. Sugiyama, R. Chiba et al., "A case of systemic lupus erythematosus with hemophagocytic syndrome with cytophagic histiocytic panniculitis," *Ryūmachi*, vol. 41, no. 1, pp. 31–36, 2001.
- [13] R. K. Winkelmann, "Panniculitis with cellular phagocytosis. Chronic form of histiocytic panniculitis with fever, pancytopenia, polyserositis and lethal hemorrhagic diathesis," *Hautarzt*, vol. 31, no. 11, pp. 588–594, 1980.
- [14] C. Pasqualini, M. Jorini, I. Carloni et al., "Cytophagic histiocytic panniculitis, hemophagocytic lymphohistiocytosis and undetermined autoimmune disorder: Reconciling the puzzle," *Italian Journal of Pediatrics*, vol. 40, no. 1, 2014.
- [15] J. W. White and R. K. Winkelmann, "Cytophagic histiocytic panniculitis is not always fatal," *Journal of Cutaneous Pathology*, vol. 16, no. 3, pp. 137–144, 1989.
- [16] D. R. Barron, B. R. Davis, J. R. Pomeranz, J. D. Hines, and C. H. Park, "Cytophagic histiocytic panniculitis. A variant of malignant histiocytosis," *Cancer*, vol. 55, no. 11, pp. 2538–2542, 1985.

- [17] G. Secmeer, H. Sakalli, F. Gok, S. Ozen, A. Kara, A. B. Cengiz et al., "Fatal cytophagic histiocytic panniculitis," *Pediatric Dermatology*, vol. 21, no. 3, pp. 246–249, 2004.
- [18] B. E. Ostrov, B. H. Athreya, A. H. Eichenfield, and D. P. Goldsmith, "Successful treatment of severe cytophagic histiocytic panniculitis with cyclosporine A," *Seminars in Arthritis and Rheumatism*, vol. 25, no. 6, pp. 404–413, 1996.
- [19] M. Ito, H. Ohira, M. Miyata, T. Suzuki, Y. Sato, S. Kaise et al., "Cytophagic histiocytic panniculitis improved by combined chop and cyclosporin a treatment," *Internal Medicine*, vol. 38, no. 3, pp. 296–301, 1999.