QUIZ SECTION

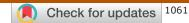

A Cystic-like Lesion on an Eyelash: A Quiz

Stefano VERALDI and Gianluca NAZZARO

Department of Pathophysiology and Transplantation, Università degli Studi di Milano, Foundation IRCCS, Cà Granda Ospedale Maggiore Policlinico, Milan, Italy. E-mail: stefano.veraldi@unimi.it

A 68-year-old Caucasian woman was admitted to our department with widespread severe itching. She reported that she was in good general health and that the itching had started approximately 4 months earlier. The patient had been treated unsuccessfully by her general practitioner with diflucortolone valerate cream and oral hydroxyzine.

Dermatological examination revealed several lice and nits located on the pubis. Microscopy revealed Pthirus pubis. Furthermore, a cystic-like lesion was observed on the left upper eyelid, with irregular shape, whitish colour, and soft consistency (Fig. 1). The lesion was incised with a scalpel.

What is your diagnosis? See next page for answer.

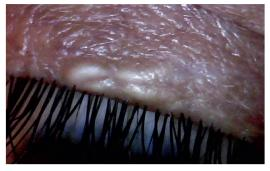

Fig. 1. A cystic-like lesion, with irregular shape, whitish in colour, located on the left upper eyelid.

ANSWERS TO QUIZ

A Cystic-like Lesion on an Eyelash: A Commentary

Acta Derm Venereol 2019: 99: 1061-1062.

Diagnosis: Pthiriasis of the eyelashes

Microscopy revealed several nits on the eyelashes of the left eye (Fig. 2). No lice and/or nits were observed in the eyelashes of the other eye, although the patient had previously reported itching on all eyelids. It is therefore possible that the infestation had occurred earlier, and not only on the left upper eyelid. Ophthalmological examination was negative. The patient was treated successfully with a foam containing pyrethrins and piperonyl butoxide (1 application/day for 2 consecutive days) on the skin surface, and with petrolatum (3 applications/day for 7 days) on the left eyelid. Follow-up (at 9 months) was negative.

Pthirus pubis Linnaeus, 1758 (Diptera: Anoplura), widely known as crab louse, usually infests the pubis, groin, buttocks, intergluteal fold and perianal region. However, it can also infest, in particular, hairy males or, when the infestation is longstanding, the thighs, abdomen, chest, axillae and beard. Involvement of the scalp is very rare (1).

Pthiriasis of the eyelashes is more common in children, although it is sometimes also observed in adults (2). This pthiriasis is acquired by close contact with infested individuals or contaminated clothing, towels and bedding. It is also considered as a sexually transmitted disease (3). In some cases, pthiriasis of the eyelashes is a manifestation of child abuse (4).

Pthiriasis of the eyelashes usually occurs in both eyelids, although cases with involvement of 1 eye have been reported (5). The eyebrows are rarely involved. This pthiriasis is

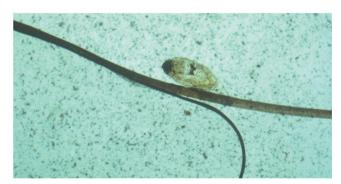

Fig. 2. A nit on an eyelash.

characterized by erythema, scaling, crusts and lachrymation. Pruritus is the most frequent symptom. Rare symptoms are burning, pain and fever. A common complication is blepharoconjunctivitis (6). Some cases of keratitis have also been reported (7). Bacterial superinfections, with preauricular lymphadenopathy, are very rare.

Numerous therapies have been proposed. Gentle mechanical removal of lice and nits, in spite of the firm adhesion of the nits to eyelashes (8), the application of petrolatum (9) or the application of 0.1–1% yellow oxide of mercury (9), can be considered the most effective and safest treatments. Trimming of the lashes at the base may also be considered (8). Ivermectin is the only oral drug used so far (10). In addition, pillows, bed linen, towels and hats must be washed thoroughly with hot water.

No similar cases of pthiriasis of the eyelashes were found in the literature. It is not known why this cystic-like lesion developed. The patient reported that she repeatedly applied eyeliner, eye shadow and kajal to the eyelids, and this may have been a factor. It is also possible that the lice had infested a tiny infundibular cyst of the eyelashes.

REFERENCES

- Veraldi S, Pontini P, Nazzaro G. Phthirus pubis infestation of the scalp: a case report and review of the literature. Korean J Parasitol 2018; 56: 487–489.
- Rundle PA, Hughes DS. Phthirus pubis infestation of the eyelids. Br J Ophthalmol 1993; 77: 815–816.
- Skinner CJ, Viswalingam ND, Goh BT. Phthirus pubis infestation of the eyelids: a marker for sexually transmitted diseases. Int J STD AIDS 1995; 6: 451–452.
- Scott MJ, Esterly NB. Eyelash infestation by Phthirus pubis as a manifestation of child abuse. Pediatr Dermatol 1983; 1: 179.
- Ashraf M, Waris A, Kumar A, Akhtar N. A case of unilateral pthiriasis palpebrarum infestation involving the left eye. BMJ Case Rep 2014; 2014, pii: bcr2013203307.
- 6. Oguz H, Kilic A. Eyelid infection. Ophthalmology 2006; 113: 1891, e1-e3.
- 7. Manjunatha NP, Jayamanne GR, Desai SP, Moss TR, Lalik J, Woodland A. Pediculosis pubis: presentation to ophthal-mologist as pthriasis palpebrarum associated with corneal epithelial keratitis. Int J STD AIDS 2006; 17: 424–426.
- Ikeda N, Nomoto H, Hayasaka S, Nagaki Y. Phthirus pubis infestation of the eyelashes and scalp hairs in a girl. Pediatr Dermatol 2003; 20: 356–357.
- Rasmussen JE. Pediculosis and the pediatrician. Pediatr Dermatol 1984; 2: 74–79.
- de Pinho Paes Barreto R, Biancardi AL, Salgueiro MJ. Chronic conjunctivitis related to pthiriasis palpebrarum. Int Ophthalmol 2012; 32: 467–469.