



Provided by the author(s) and NUI Galway in accordance with publisher policies. Please cite the published version when available.

Title	Antimicrobial dressings for treating local infection in patients with diabetic foot ulcers
Author(s)	Ivory, John D.; Gethin, Georgina; McIntosh, Caroline
Publication Date	2018-09
Publication Information	Ivory, J., Gethin, G., Macintosh, C. (2018) 'Antimicrobial dressings for treating local infection in patients with diabetic foot ulcers'. <i>The Diabetic Foot Journal</i> , 21 (3):155-159.
Publisher	Omnia-Med
Link to publisher's version	https://www.diabetesonthenet.com/journal/the-diabetic-foot-journal/
Item record	http://hdl.handle.net/10379/14627

Downloaded 2020-10-17T05:06:33Z

Some rights reserved. For more information, please see the item record link above.



Antimicrobial dressings for treating local infection in patients with diabetic foot ulcers

John D. Ivory, Georgina Gethin and Caroline McIntosh

Infection in diabetic foot ulcers puts patients at risk of hospitalisation and amputation. Microorganisms populate chronic wounds on a continuum from non-pathological surface contamination to local infection and/or deep compartment infection. Early diagnosis of infection based on relevant clinical signs and symptoms is critical, and treatment reflects the degree of infection. Treatment of superficial infection can involve dressings impregnated with antimicrobial agents. Dressing choice recommendations in clinical practice guidelines, however, are primarily used to ensure optimal moisture balance is achieved and facilitate autolytic debridement. Current evidence, although weak, favours antimicrobial dressings. Future research should be more robust and adequately powered.

Infection is a frequent complication of diabetic foot ulcers (DFUs) (Hobizal and Wukich, 2012). It is linked with poor clinical outcomes and high costs to both patient and healthcare systems. Patients with an infected DFU have a 50-fold increased risk of hospitalisation and a 150-fold increased risk of lower-extremity amputation compared to non-infected DFUs. Five percent of patients with infected ulcers will undergo a major amputation and 20–30% will likely suffer minor amputations (Pickwell et al, 2015).

Chronic wound infections can be superficial and/or deep compartment with each type exhibiting defined clinical signs and symptoms, and requiring topical and/or systemic treatment (Sibbald et al, 2006).

This article describes the range of antimicrobial dressings and translates the most current information from the literature on antimicrobial dressings for treating superficial infection in DFU into a quick reference guide for clinical practice.

From contamination to infection

All chronic wounds are populated with

microorganisms and these are thought to interact with the wound in four (not necessarily distinct) stages (Landis et al, 2007; Sibbald et al, 2007):

■ Contaminated wounds contain non-replicating microorganisms, but at this stage no clinical response is evoked in the host (Landis et al, 2007)

■ Colonised wounds have replicating microorganisms attached superficially to the surface, but are typically not harmful to the host. Typical examples of colonising flora are *Corynebacteria sp*, coagulase negative *staphylococci* and *viridans streptococci*. It is important to stress here that colonisers are not necessarily pathogenic and, in fact, may accelerate wound healing (Landis et al, 2007)

■ Critical colonisation/local infection. Although the concept of critical colonisation/local infection has been somewhat controversial (White and Cutting, 2006; Siddiqui and Bernstein, 2010), it can be characterised by presence of a replicating microbial burden in the wound surface compartment. At this stage, wound healing is delayed or stalled and there may also be subtle clinical signs of injury to the host (Landis et al,

Citation: Ivory JD, Gethin G, McIntosh C (2018) Antimicrobial dressings for treating local infection in patients with diabetic foot ulcers. *The Diabetic Foot Journal* 21(3): 155–9

Article points

1. Patients with an infected diabetic foot ulcer (DFU) have a 50-fold increased risk of hospitalisation and a 150-fold increased risk of lower-extremity amputation compared to non-infected DFUs.
2. Recognising infection in patients with DFU is a critical step in the overall wound assessment.
3. Five clinical practice guidelines or best practice recommendations either make relatively minor or no reference at all to antimicrobial dressings, the emphasis being on selecting dressings that optimise moisture balance.

Key words

- Antimicrobials
- Diabetic foot ulcer
- Honey
- Infection
- Iodine
- PHMB
- Silver

Authors

John D. Ivory is Research Assistant in Wound Care, School of Nursing and Midwifery, Georgina Gethin is Head of School, School of Nursing and Midwifery, Caroline McIntosh is Head of School/Established Professor and Head of Podiatric Medicine, School of Health Sciences; all at National University of Ireland, Galway, Ireland; Alliance for Research in Wounds

Page points

1. Development of a wound infection depends on interplay of factors, such as virulence of the colonising organism, synergistic action of multiple bacterial species, the bioburden, and the ability of the host to mount an adequate immunological response.
2. Infections in DFU may be superficial and/or deep compartment, each with defined clinical signs and symptoms.
3. Diagnosis of infection is primarily based on the observation of those relevant clinical signs and symptoms.

2007). Quantitatively speaking, a wound is said to be critically colonised when bioburden levels reach 10^5 colony forming units (CFU) per gram of tissue (Woo et al, 2014).

- Wound infection has occurred when multiplying microorganisms infiltrate the deep compartment of a wound and the host begins to display explicit clinical signs of injury (Landis et al, 2007).

Development of wound infection is contingent on factors such as the virulence of the colonising organisms, the synergistic action of different bacterial species, the bioburden and, most importantly, the ability of the host to initiate an appropriate immunological response. The efficiency of the latter is influenced by both local conditions, for example, poor perfusion, necrosis, foreign bodies, wound size and location, undermining and tunnelling, and systemic/personal conditions including associated comorbidities, e.g. renal/liver impairment, poorly controlled diabetes; behavioural determinants, e.g. smoking, poor adherence to treatment plans, poor nutrition; and social determinants, e.g. education and socioeconomic background (Landis et al, 2007; Gethin, 2009; Siddiqui and Bernstein, 2010).

Identification of infection

Recognising infection in patients with a DFU is challenging, but it is a critical step in the overall wound assessment as clinicians have the potential to halt progression from a mild infection to a more severe problem.

Clinicians should firstly be aware of factors that increase the likelihood of infection in patients with a DFU (Wounds International, 2013):

- A positive probe-to-bone test
- DFU duration >30 days
- A history of recurrent DFUs
- A traumatic foot wound
- Presence of peripheral arterial disease (PAD) in the affected limb
- A previous lower-extremity amputation
- Loss of protective sensation
- Presence of renal insufficiency
- A history of walking barefoot.

Secondly, it should be remembered that aside from cases of osteomyelitis, laboratory testing has

limited effectiveness in the detection of infection. That said, a semi-quantitative bacterial swab or a tissue biopsy will aid with identification of flora and organism sensitivity prior to starting antibiotic therapy (Alavi et al, 2014).

Thirdly, because of the limits associated with microbiological results, diagnosis of infection in a patient with a DFU largely comes down to observing relevant clinical signs and symptoms.

According to the Registered Nurses' Association of Ontario (RNAO, 2013) guidelines for management of foot ulcers in persons with diabetes, any two signs and symptoms of inflammation or purulence indicate presence of infection. These include:

- Erythema
- Warmth
- Tenderness
- Pain
- Induration
- Purulent exudates).

The compartment model of wound infection separates wound infections into local or superficial wound surface infection typically caused by aerobic Gram-positive cocci (*S. aureus*) and beta-hemolytic streptococci, and deep/periwound (spreading infection) compartments (Sibbald et al, 2006; Botros et al, 2018). It outlines NERDS as:

- Non-healing wounds
- Exudative wounds
- Red and bleeding wound surface granulation tissue
- Debris (yellow or black necrotic tissue on the wound surface)
- Smell or unpleasant odour from the wound.

All of the above are signs and symptoms of local or superficial infection. Meanwhile, STONEES is an acronym of:

- Increased Size
- Increased Temperature
- Os (probe to exposed bone)
- Satellite or New areas of breakdown
- Exudate, erythema, oedema
- Smell.

All of the above are indicators of deep compartment infection (Sibbald et al, 2006). These

correspond closely with the Infectious Diseases Society of America (IDSA)'s mild and moderate category infections (Lipsky et al, 2012). In a cross-sectional validation study, "any three criteria were found to provide sensitive and specific information about the amount of bacteria present in the wound when used by expert clinicians familiar with the mnemonic" (Woo and Sibbald, 2009).

It should be remembered at this point, however, that clinical signs of infection can be muted or absent because of diabetic complications, such as PAD, neuropathy and diminished leucocyte function. According to Alavi (2014): "Approximately 50% of diabetic patients with deep compartment infection in a foot ulcer lack systemic inflammatory response indicators of infection (i.e. diminished or lack of elevation of ESR or CRP, with a normal white blood cell count and body temperature), leading to a delayed diagnosis."

Treatment

The compartment model of wound infection advocates treating deep compartment/periwound infection systemically, while superficially infected wounds tend to respond well to a topical antimicrobial regimen with the added benefit of averting potential side effects of systemic antibiotics (Young, 2012).

An antimicrobial regimen for treating superficial wound infection may involve direct application of a topical antimicrobial such as metronidazole gel, acetic acid or mupuricin ointment or, dressings impregnated with antimicrobial agents (RNAO, 2013).

Dressings can be impregnated with agents having diverse mechanisms of microbiocidal action, for example, antibiotics (Beta-lactams, sulphonamides, quinolones, tetracyclines); nanoparticles (ionic silver, zinc oxide, iron oxide); honey (Manuka); essential oils (peppermint, cinnamon, carvacrol, geraniol) chitosan



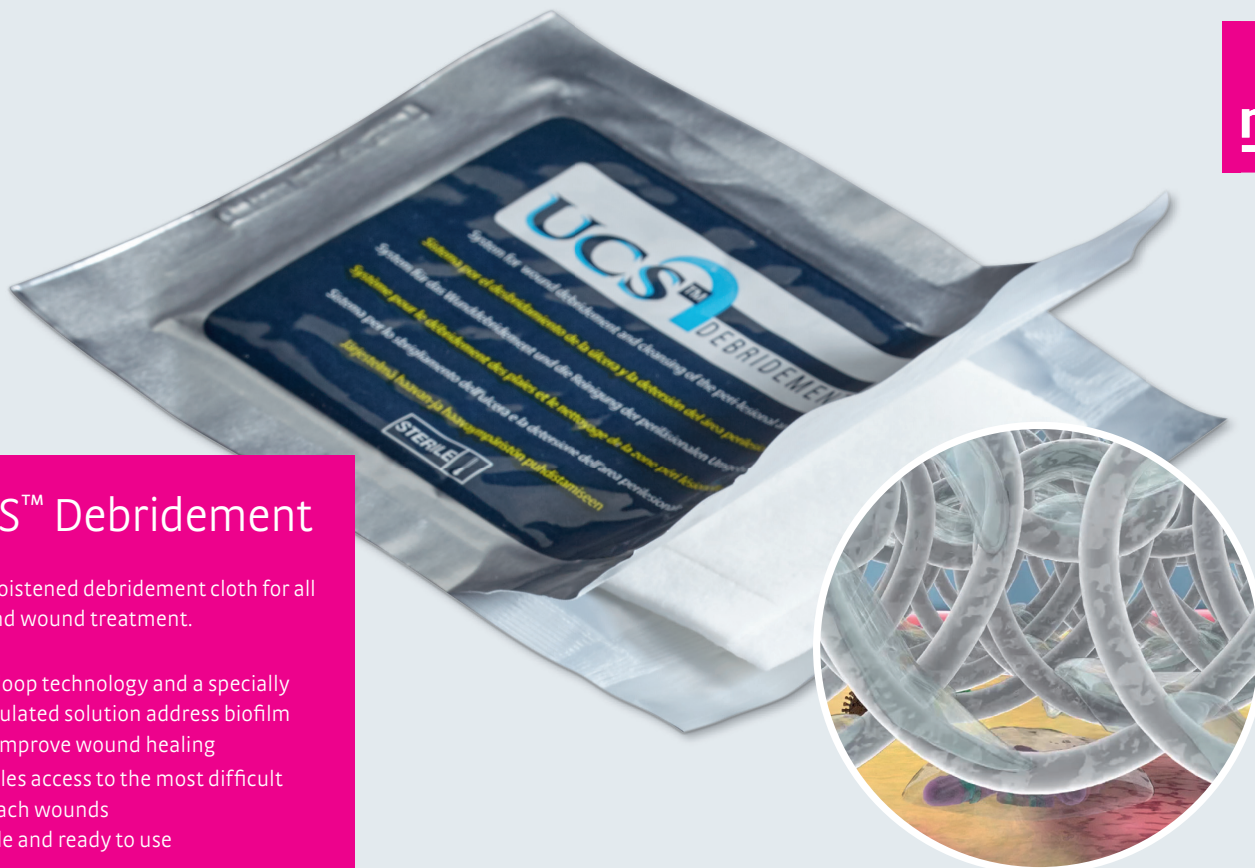

UCS™ Debridement

Pre-moistened debridement cloth for all skin and wound treatment.

- Soft loop technology and a specially formulated solution address biofilm and improve wound healing
- Enables access to the most difficult to reach wounds
- Sterile and ready to use



Table 1. Antimicrobial dressings reported in CPGs and BPRs for management of the diabetic foot.

Guideline	Antimicrobial dressing	Summary of comments/recommendations
Wounds International. International Best Practice Guidelines (Wounds International, 2013)	Silver	If after 2 weeks there is improvement in the wound, but persistent signs of infection, the chosen treatment may be continued with regular reviews. If the wound has improved and there are no signs of wound infection the antimicrobial should be discontinued and a non-antimicrobial dressing applied to cover the open wound. If there is no improvement, consider discontinuing, re-culturing the wound and reassessing the need for surgical therapy or revascularisation.
	Iodine	Do not use on dry necrotic tissue or where there is known sensitivity.
	PHMB	May require secondary dressing. Do not use on dry/necrotic wounds or where there is known sensitivity
	Honey	Sloughy, low to moderate exuding wounds. May cause 'drawing' pain (osmotic sensitivity)
Royal Nurses Association of Ontario (RNAO) (RNAO 2013)	Ionized silver	Effective against <i>S. aureus</i> , MRSA, Streptococcus, Pseudomonas, Fungi (Aspergillus, Mucor, <i>C. albicans</i> , tropicalis, glabrata & Saccharomyces) & Vanomycin resistant Enterococci. Broad spectrum, lower cytotoxicity, widely available & requires wound contact. There is insufficient evidence to establish whether silver-containing dressings or topical agents promoted wound healing or prevented infections. More research required, specifically related to DFU.
	Iodine	Povidone iodine can be applied in the presence of ischemia and/or dry gangrene. In a polyethylene glycol base – tulle effective against <i>S. aureus</i> , MRSA, Streptococcus, Pseudomonas, Fungi (Aspergillus, Mucor, <i>C. albicans</i> , tropicalis, glabrata & Saccharomyces) & Vanomycin resistant Enterococci. Broad spectrum, lower cytotoxicity, widely available & requires wound contact.
	PHMB	foam, gauze or ribbon. Effective against effective against <i>S. aureus</i> , MRSA, Streptococcus, Pseudomonas, Fungi (Aspergillus, Mucor, <i>C. albicans</i> , tropicalis, glabrata & Saccharomyces) & Vanomycin resistant Enterococci. Safer than chlorhexidine.
Society for Vascular Surgery, American Podiatric Medical Association, Society for Vascular Medicine (Hingorani et al, 2016)	Honey	There is minimal evidence for increased rate of healing with other popular wound dressings including honey.
	Silver	There is minimal evidence for increased rate of healing with other popular wound dressings including topical silver.

(a polysaccharide derived from shrimp shells); iodine (povidone, cadexomer); and chlorhexidine or polyhexamethylene-biguanide (PHMB) (Fletcher, 2006; Vowden et al, 2011; Simões et al, 2018).

In relation to dressings and DFUs, however, most of the emphasis in clinical practice guidelines (CPG) and best practice recommendations (BPR) appears to be on ensuring that dressings that provide optimal moisture balance or aid with debridement for local wound care are selected (RNAO, 2013; Wounds International, 2013; Hingorani et al, 2016; International Diabetes Federation, 2017; Botros et al, 2018). Of those CPGs and BPRs that do refer to antimicrobial dressings (RNAO, 2013; Wounds, 2013; Hingorani et al, 2016), silver-, iodine-,

PHMB- and honey-impregnated dressings would appear to be the most commonly accepted, but they are not discussed in any great detail and there is some inconsistency with respect to aspects of the dressings that are discussed, for example, Wounds International best practice guidelines report contraindications in terms of the nature of the wound for iodine- and PHMB-impregnated dressings, but RNAO and SVS guidelines do not (*Table 1*).

A Cochrane systematic review of topical antimicrobial agents for treating foot ulcers in people with diabetes (Dumville et al, 2017) reports that pooled data from five trials, one with short-term follow up (4 weeks) and 4 with medium-term follow up (8–24 weeks), three evaluating silver

containing dressings, one a honey-containing dressing, and one an iodine containing dressing with a total of 945 participants indicates that “more wounds may heal when treated with an antimicrobial dressing than with a non-antimicrobial dressing (relative risk [RR]: 1.28, 95% confidence interval [CI] 1.12–1.45).”

However, the authors “consider this low-certainty evidence (downgraded twice due to risk of bias)”. The evidence on adverse events or other outcomes was “uncertain (very low-certainty evidence, frequently downgraded due to risk of bias and imprecision).”

A second systematic review from 2006 (Nelson et al, 2006) concluded that “there is no strong evidence for any particular antimicrobial agent for the prevention of amputation, resolution of infection, or ulcer healing.” However, they did conclude that “cadexomer iodine dressings may cost less than daily dressings”. Again, the overall quality of trials was deemed to be poor and inadequately powered to detect important clinically, statistically significant differences in effectiveness. The authors also thought that there was heterogeneity of outcomes reported and a risk of selective outcome reporting bias as trials tended not to specify primary outcomes a priori.

Conclusion

Patients with diabetes and foot ulcers are complex cases. It can be challenging to diagnose infection when it occurs and the consequences of an unchecked infection can be serious and far-reaching, in many cases leading to major amputation or even death. It is greatly preferable that infection be detected and treated in the early (local or superficial) stages, rather than later when infection has spread to deep compartment or periwound area. While treatment choices for the latter are well established, options for the former are less clear cut with minimal or no coverage in practice guidelines and a weak evidence base. Future initiatives should look at larger, more robust clinical trials of antimicrobial dressings, putting clinicians in a stronger position to make choices that best benefit their patients. ■

- Alavi A, Sibbald RG, Mayer D et al (2014) Diabetic foot ulcers: part II. management. *J Am Acad Dermatol* 70(1): 21, e1–24; quiz 45–6
- Botros M, Kuhnke JL, Embil J et al (2018) *Best Practice Recommendations for the Prevention and Management of Diabetic Foot Ulcers*. Wound Care Canada [Online]. Available at: <https://bit.ly/2ibODYm> (accessed 13.08.2018)
- Dumville JC, Lipsky BA, Hoey C et al (2017) Topical antimicrobial agents for treating foot ulcers in people with diabetes. *Cochrane Database Syst Rev* CD011038
- Fletcher J (2006) Best Practice — Choosing an appropriate antibacterial dressing. *Nurs Times* 102(44): 46, 48–9
- Gethin G (2009) Role of topical antimicrobials in wound management. *J Wound Care* 4-8. Available at: <https://bit.ly/2MEyVzz> (accessed 13.08.2018)
- Hingorani A, LaMuraglia GM, Henke P et al (2016) The management of diabetic foot: A clinical practice guideline by the Society for Vascular Surgery in collaboration with the American Podiatric Medical Association and the Society for Vascular Medicine. *J Vasc Surg* 63(2 Suppl): 3S–21S
- Hobizal K, Wukich DK (2012) Diabetic foot infections: current concept review. *Diabet Foot Ankle* 3. doi: 10.3402/dfa.v3i0.18409.
- International Diabetes Federation (2017) *IDF Clinical Practice Recommendations on the Diabetic Foot: A Guide for Healthcare Professionals*. Available at: <https://bit.ly/2MmskWR> (accessed 13.08.2018)
- Landis S, Ryan S, Woo K, Sibbald R (2007) Infections in chronic wounds. In: Krasner D, Rodeheave G, Sibbald R (eds.) *Chronic Wound Care: A Clinical Source Book for Healthcare Professionals* (4th ed.) HMP Communications, Malvern PA:
- Lipsky BA, Berendt AR, Cornia PB et al (2012) 2012 Infectious Diseases Society of America Clinical Practice Guideline for the Diagnosis and Treatment of Diabetic Foot Infections. *Clin Infect Dis* 54(12): e132–e73
- Nelson EA, O'Meara S, Golder S et al (2006) Systematic review of antimicrobial treatments for diabetic foot ulcers. *Diabet Med* 23(4): 348–59
- Pickwell K, Siersma V, Kars M et al (2015) Predictors of lower-extremity amputation in patients with an infected diabetic foot ulcer. *Diabetes Care* 38(5): 852–7
- Registered Nurses' Association of Ontario (2013) *Clinical Best Practice Guidelines: Assessment and Management of Foot Ulcers for People with Diabetes* (2nd ed.) Registered Nurses' Association of Ontario; Toronto, ON
- Sibbald RG, Orsted HL, Coutts PM, Keast DH (2007) Best practice recommendations for preparing the wound bed: update 2006. *Adv Skin Wound Care* 20(7): 390–405; quiz 406–7
- Sibbald RG, Woo K, Ayello EA (2006) Increased bacterial burden and infection: the story of NERDS and STONES. *Adv Skin Wound Care* 19(8): 447–61; quiz 461–3
- Siddiqui AR, Bernstein JM (2010) Chronic wound infection: Facts and controversies. *Clin Dermatol* 28(5): 519–26
- Simões D, Miguel SP, Ribeiro MP et al (2018) Recent advances on antimicrobial wound dressing: a review. *Eur J Pharm Biopharm* 127: 130–41
- Vowden P, Vowden K, Carville K (2011) *Antimicrobial Dressings Made Easy*. Wounds International 2: 1–6. Available at: <https://bit.ly/2w4EUGU> (accessed 13.08.2018)
- White RJ, Cutting KF (2006) Critical colonization—the concept under scrutiny. *Ostomy Wound Manage* 52(11): 50–6
- Woo K, Alam T, Marin J (2014) Topical antimicrobial toolkit for wound infection. *Surg Technol Int* 25: 45–52
- Woo KY, Sibbald RG (2009) A cross-sectional validation study of using NERDS and STONES to assess bacterial burden. *Ostomy Wound Manage* 55(8): 40–8
- Wounds International (2013) *Best Practice Guidelines: Wound Management in Diabetic Foot Ulcers*. Wounds International [Online]. Available at: <https://bit.ly/2fV6oGT> (accessed 13.08.2018)
- Young L (2012) Identifying infection in chronic wounds. *Wound Practice and Research* 20(1): 38–44