



City Research Online

City, University of London Institutional Repository

Citation: Coric, D., Ometto, G., Montesano, G., Keane, P. A., Balk, L. J., Uitdehaag, B. M. J., Petzold, A., Crabb, D. P. ORCID: 0000-0001-8754-3902 and Denniston, A. K. (2019). Objective quantification of vitreous haze on optical coherence tomography scans: no evidence for relationship between uveitis and inflammation in multiple sclerosis.. *European Journal of Neurology*, doi: 10.1111/ene.14048

This is the published version of the paper.

This version of the publication may differ from the final published version.

Permanent repository link: <http://openaccess.city.ac.uk/id/eprint/22742/>

Link to published version: <http://dx.doi.org/10.1111/ene.14048>



Copyright and reuse: City Research Online aims to make research outputs of City, University of London available to a wider audience. Copyright and Moral Rights remain with the author(s) and/or copyright holders. URLs from City Research Online may be freely distributed and linked to.

City Research Online:

<http://openaccess.city.ac.uk/>

publications@city.ac.uk

Objective quantification of vitreous haze on optical coherence tomography scans: no evidence for relationship between uveitis and inflammation in multiple sclerosis

D. Coric^{a,b} , G. Ometto^c, G. Montesano^{c,d}, P. A. Keane^d, L. J. Balk^{a,b} , B. M. J. Uitdehaag^a, A. Petzold^{a,b,e,f}, D. P. Crabb^c and A. K. Denniston^{d,g,h}

^aDepartment of Neurology, MS Center Amsterdam, Amsterdam UMC, Amsterdam; ^bDutch Expertise Center for Neuro-ophthalmology, Amsterdam UMC, Amsterdam, The Netherlands; ^cOptometry and Visual Sciences, City, University of London, London; ^dNIHR Biomedical Research Centre at Moorfields Eye Hospital and UCL Institute of Ophthalmology, London; ^eMoorfields Eye Hospital, London; ^fNational Hospital for Neurology and Neurosurgery, London; ^gDepartment of Ophthalmology, University Hospitals Birmingham NHS Foundation Trust, Birmingham; and ^hAcademic Unit of Ophthalmology, Institute of Inflammation and Ageing, University of Birmingham, Birmingham, UK

Keywords:

multiple sclerosis, neuro-ophthalmology, optical coherence tomography, uveitis, vitreous haze

Received 13 March 2019
Accepted 22 July 2019

European Journal of Neurology 2019, **0**: 1–9

doi:10.1111/ene.14048

Background and purpose: The occurrence of intermediate uveitis, which is characterized by the presence of vitreous haze (VH), in patients with multiple sclerosis (MS) may be a sign of coexistent inflammatory central nervous system (CNS) disease activity. Using an automated algorithm to quantify VH on optical coherence tomography (OCT) scans, the aim was to investigate whether VH in MS patients is associated with signs of inflammatory CNS disease activity.

Methods: Vitreous haze was quantified on OCT macular volume scans of 290 MS patients and 85 healthy controls (HCs). The relationship between VH and clinical, retinal OCT and magnetic resonance imaging parameters of inflammatory disease activity was investigated using generalized estimating equations.

Results: Mean VH scores did not differ between patients and HCs ($P = 0.629$). Six patients (2.1%) showed values higher than the highest of the controls by HCs. VH scores did not differ between the different disease types or between eyes with and without a history of optic neuritis ($P = 0.132$). VH was not associated with inner nuclear layer volume on OCT ($P = 0.233$), cerebral T2 lesion load on magnetic resonance imaging ($P = 0.416$) or the development of new relapses ($P = 0.205$).

Conclusion: In this study, OCT-based automated VH estimation did not detect increased vitreous inflammation in MS patients compared to HCs and did not find an association with CNS inflammatory burden.

Introduction

A link between uveitis and multiple sclerosis (MS) exists [1]. Compared to the general population, patients with uveitis are more likely to develop MS [1–3]. Likewise, uveitis is more common in patients with MS. Nevertheless, the reported prevalence of

uveitis in MS patients varies greatly, with numbers ranging from 0.65% to 36.7% [4]. Some authors have suggested that the occurrence of uveitis in a patient with MS indicates inflammatory central nervous system (CNS) disease activity [5,6].

Intermediate uveitis, in particular, which is characterized by inflammation of the vitreous, is thought to be associated with MS [2,7]. In intermediate uveitis, blood–ocular barrier breakdown results in the accumulation of protein-rich fluid and inflammatory cells in the vitreous which is seen clinically as vitreous haze

Correspondence: D. Coric, Amsterdam UMC, Location VUmc, Department of Neurology, PO Box 7057, 1007 MB Amsterdam, The Netherlands (tel.: 0031 20 4440717; fax: 0031 20 4440715; e-mail: d.coric@amsterdamumc.nl).

(VH) [8]. VH is graded by indirect ophthalmoscopy [9]. This method, however, has several limitations, which in turn may contribute to the aforementioned variability in reported prevalence data. Grading is subjective and data are noncontinuous with a poor sensitivity for detecting faint VH [10]. Recently, a new algorithm has been developed for the objective quantification of VH on optical coherence tomography (OCT) scans [11].

It was hypothesized that this algorithm could potentially detect (subclinical) ocular inflammation reflected in increased VH in active MS patients. Therefore, our aim was to investigate whether patients with MS show higher levels of VH compared to healthy controls (HCs) and whether this VH is associated with signs of inflammatory CNS disease activity.

Methods

Study population and clinical evaluation

Subjects were recruited from the Amsterdam MS Cohort [12]. All patients and HCs who had received an OCT scan at baseline assessment were eligible for inclusion (a total of 316 MS patients and 87 HCs). For the purpose of this study, subjects with ocular pathology were excluded except for patients with uveitis. However, none of the subjects had symptoms indicative of uveitis at the moment of assessment.

After excluding patients due to ocular pathology (all non-uveitic) or poor scan quality, 290 MS patients and 85 HCs in whom at least one eye was available were included in this study. A subset of subjects underwent additional OCT after 2 years of follow-up. Clinical follow-up of at least 1 year (including the occurrence of new relapses after baseline) was available for the majority of the cohort. The inclusion and exclusion process is shown in Fig. 1.

Clinical assessment was performed by a trained physician and included, amongst other things, history taking on the use of disease modifying therapy (DMT) and the occurrence of clinical relapses. Disease duration was defined as the time from first symptoms until assessment. The history of MS associated optic neuritis (MSON) was established according to a consensus protocol [13]. The level of disability was assessed by certified physicians by means of the Extended Disability Status Scale [14].

Baseline magnetic resonance imaging (MRI) data were available for the majority of subjects (230 patients and 63 HCs). MRI was performed on a 3 T whole body scanner (GE Signa HDxt, Milwaukee, WI, USA) using an eight-channel phased array head coil. The MRI protocol, acquisition settings and white matter lesion segmentation have been described previously [12].

This study was approved by the medical ethics committee (protocol number 2010/336) and the scientific research committee (protocol number CWO/10-25D)

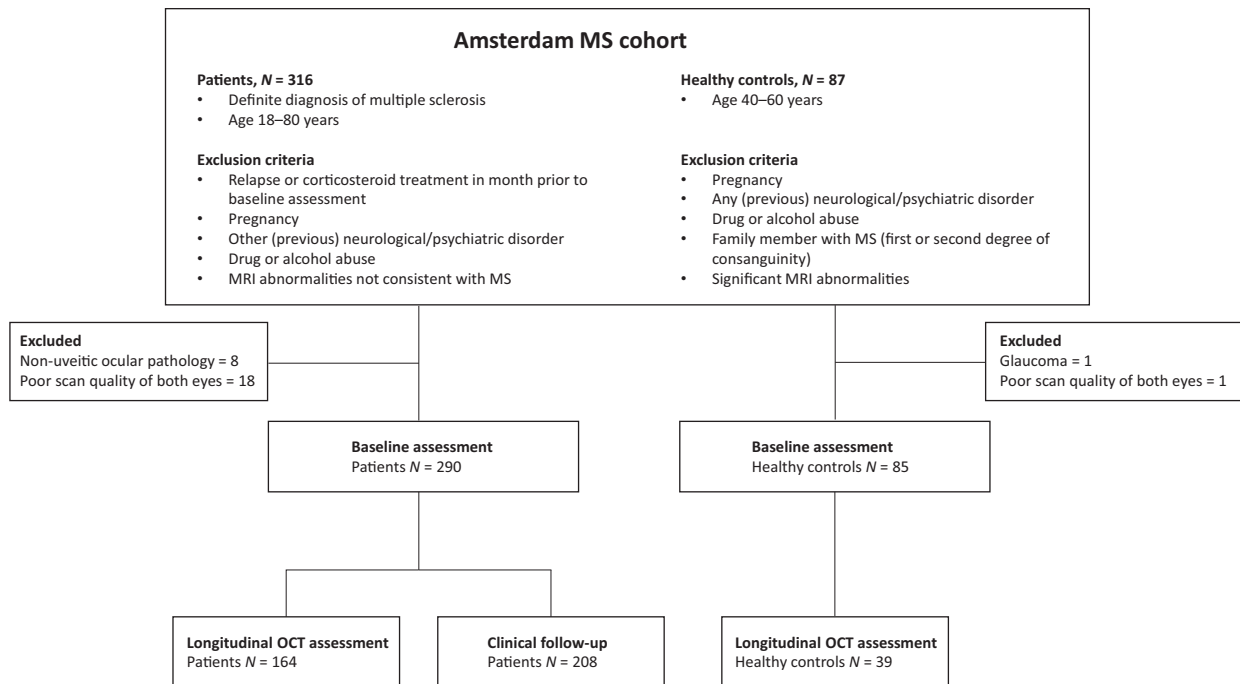

Figure 1 Flowchart illustrating the inclusion and exclusion of study subjects.

of the VU University Medical Center. Written informed consent was obtained from all participants.

Optical coherence tomography and VH measurement

Optical coherence tomography scans were performed with a spectral domain OCT device (Spectralis, Heidelberg Engineering, Heidelberg, Germany; acquisition software version 1.7.1.0) with acquisition settings and segmentation as previously described (see Data S1 for more details) [15]. Follow-up scans were acquired with the automatic follow-up function making sure the placement of the follow-up scans was identical to the first scan.

Vitreous haze measurements were calculated from the raw images recorded by the Spectralis rather than from the contrast-corrected, standard OCT images as described by Keane *et al.* [11]. Raw images were exported from the Heyex software (Heidelberg Engineering) as VOL files. The measurement used in this work was obtained as the ratio of the mean intensity of all pixels of the vitreous (i.e. pixels above the segmented

inner limiting membrane) and the mean values below the vitreous (Fig. 2). This ratio was calculated separately for each A-scan in the B-scans and then averaged. The reliability of this algorithm has recently been validated [16].

Statistical analysis

Normality of data distribution was assessed graphically by means of histograms. Because the distribution of VH scores was skewed to the right, all VH scores were log-transformed, which led to a normal distribution. All VH scores are reported as log VH scores. Differences in continuous variables between patients and HCs were tested using a two-tailed *t* test (parametric) or Mann–Whitney *U* test (non-parametric). Categorical variables were compared using a chi-squared test. For the longitudinal analyses, annualized VH change scores were calculated. For all analyses performed on eye level (VH and retinal layer thickness), generalized estimating equations with an exchangeable correlation matrix were used to correct for intra-subject inter-eye dependence. Logistic regression analysis was used to test the predictive value of baseline VH scores (mean value of both eyes) on future relapses. All analyses were performed using SPSS version 22.0 (IBM Corporation, Armonk, NY, USA). Statistical significance was set at $P < 0.05$.

Results

Vitreous haze scores and clinical measures

The baseline characteristics of the cohort are shown in Table 1. Patients were slightly older compared to HCs. As expected, the eyes of MS patients (eyes with and without a history of MSON combined) showed more atrophy of the macular ganglion cell–inner plexiform layer and peripapillary retinal nerve fiber layer but a thickening of the inner nuclear layer (INL) compared to HC eyes.

Vitreous haze scores were negatively associated with age ($\beta = -0.007$, $P = 0.001$) and disease duration ($\beta = -0.009$, $P = 0.004$) in MS patients, meaning a higher age or longer disease duration was associated with lower VH scores. VH scores in HCs were not associated with age ($\beta = 0.005$, $P = 0.129$). In order to account for the effect of age, all subsequent analyses were corrected for age and sex, unless otherwise stated.

Overall, VH scores (reported as log VH scores) in MS patients ranged from -2.17 to 0.30 with a mean VH score of -0.96 (± 0.41). HCs had a mean VH score of -0.93 (± 0.33 , range -1.76 to -0.06), which did not differ significantly from that of the MS patients (mean difference -0.03 , $P = 0.629$) (Fig. 3a).

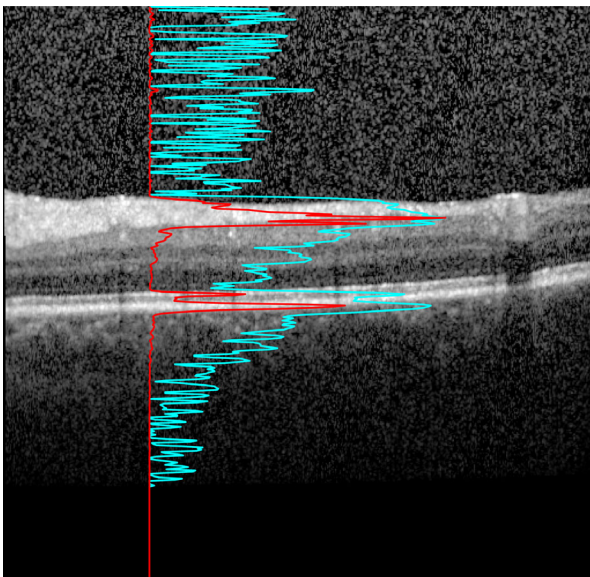

Figure 2 Algorithm used for measuring vitreous haze on OCT scans. An optical coherence tomography B-scan of the macula is shown. This image is optimized for viewing on the screen, clearly rendering the retinal layers visible. The red line shows the A-scan intensity profile in RAW format of the underlying vertical column in the image. Notice how the sharp peaks correspond to the inner segment/outer segment junction and retinal pigment epithelium – Bruch's membrane complex. This signal was used to calculate the ratio used in our measurement. The light blue line with sharper peaks in the vitreous and below the retina represents the same profile after contrast adjustment for visualization. Notice how the vitreous signal is artificially increased compared to the retinal signal.

Table 1 Baseline characteristics of the cohort

	MS patients <i>N</i> = 290	HCS <i>N</i> = 85	<i>P</i> value
Age (years), mean (±SD)	51.5 (±10.1)	49.3 (±8.2)	0.039
Sex (female:male)	195:95	53:32	0.402
Disease duration (years), mean (±SD)	17.9 (±7.0)	N/a	
Type of MS			
RRMS	200 (69.0%)	N/a	
SPMS	59 (20.3%)		
PPMS	31 (10.7%)		
EDSS, median [range]	3.5 [0–8.0]	N/a	
History of MSON			
No MSON	157 (54.1%)	N/a	
Unilateral MSON	81 (27.9%)		
Bilateral MSON	39 (13.4%)		
Unknown	13 (4.5%)		
Use of disease modifying therapy			
Current	93 (32.1%)	N/a	
Past	58 (20.0%)		
Never	139 (47.9%)		
Relapses in year prior to assessment			
Yes	34 (11.7%)	N/a	
No	256 (88.3%)		
mGCIPL thickness (µm), mean (±SD)	77.5 (±14.3)	92.2 (±6.0)	<0.001 ^a
pRNFL thickness (µm), mean (±SD)	84.6 (±14.4)	95.1 (±7.9)	<0.001 ^a
INL thickness (µm), mean (±SD)	40.4 (±3.3)	39.4 (±2.9)	0.003 ^a
Vitreous haze score, mean (±SD)	−0.96 (±0.41)	−0.93 (±0.33)	0.629 ^a

EDSS, Expanded Disability Status Scale; HCS, healthy controls; INL, inner nuclear layer; mGCIPL, macular ganglion cell–inner plexiform layer; MS, multiple sclerosis; MSON, no history of MS associated optic neuritis; MSON, MS associated optic neuritis; PPMS, primary progressive MS; pRNFL, peripapillary retinal nerve fiber layer; RRMS, relapsing–remitting MS; SPMS, secondary progressive MS. ^aAdjusted for age and sex.

Relapsing–remitting MS patients showed significantly higher VH scores compared to primary progressive MS patients (mean difference 0.14, $P = 0.043$) and secondary progressive MS patients (mean difference 0.13, $P = 0.032$) when age was not taken into account. However, after adjusting for age, these differences in VH score between relapsing–remitting MS patients and primary progressive MS ($P = 0.201$) and secondary progressive MS ($P = 0.113$) patients were no longer significant (Fig. 3b). Eyes with a history of MSON showed the same amount of VH compared to patient eyes without a history of optic neuritis (mean difference -0.04 , $P = 0.132$) (Fig. 3c).

Disease modifying therapy

Out of the 290 patients, 93 were using some form of DMT at the time of assessment. Beta interferons

were used most often ($N = 51$), followed by glatiramer acetate ($N = 12$), natalizumab ($N = 12$), fingolimod ($N = 11$), dimethyl fumarate ($N = 5$), teriflunomide ($N = 1$) and azathioprine ($N = 1$). 20.0% of the patients had used one or more DMTs in the past but were not on any therapy at the moment of assessment whilst 47.9% had never used any form of DMT. After correcting for type of MS in addition to age and sex, patients who were on DMT showed significantly less VH compared to patients who had never been on DMT (mean difference 0.11, $P = 0.032$) (Fig. 3d).

Clinical relapses

Only a small proportion of MS patients had experienced a relapse in the year prior to baseline assessment (11.7%, Table 1). There was no significant difference in the VH score of patients who did and patients who did not experience a relapse in the year prior to baseline (mean difference 0.00, $P = 0.867$) (Fig. 3e). Clinical follow-up was available in 208 patients. Of these patients, 14 (6.7%) had experienced a new relapse in the year following baseline assessment. Although these 14 patients did show a higher VH score compared to those patients who remained stable (-0.80 ± 0.43 and -0.95 ± 0.41 respectively), this was statistically not significant ($P = 0.159$) (Fig. 3f). VH score at baseline was not predictive of an MS relapse in the year following baseline assessment (odds ratio per 0.1 increase in VH score 1.11, $P = 0.205$).

Imaging parameters

Magnetic resonance imaging of the brain was available in a subset of MS patients ($N = 230$). In these patients, VH scores were not associated with cerebral T2 weighted lesion load ($\beta = -0.086$, $P = 0.416$) (Fig. 4a). Baseline macular INL thickness was available for the total cohort. Cross-sectionally, VH was not related to macular INL thickness measured on OCT in MS patients ($\beta = 0.003$, $P = 0.855$, Fig. 3b) (Fig. 4b).

Longitudinal changes in VH score

Longitudinal OCT data were available for 164 patients and 39 HCs. On average, these subjects had been followed up for a period of 2.19 years. During this follow-up period, three patients experienced a clinical episode of MSON in an eye that had not been previously affected. The affected eyes of these patients were excluded from the longitudinal analyses.

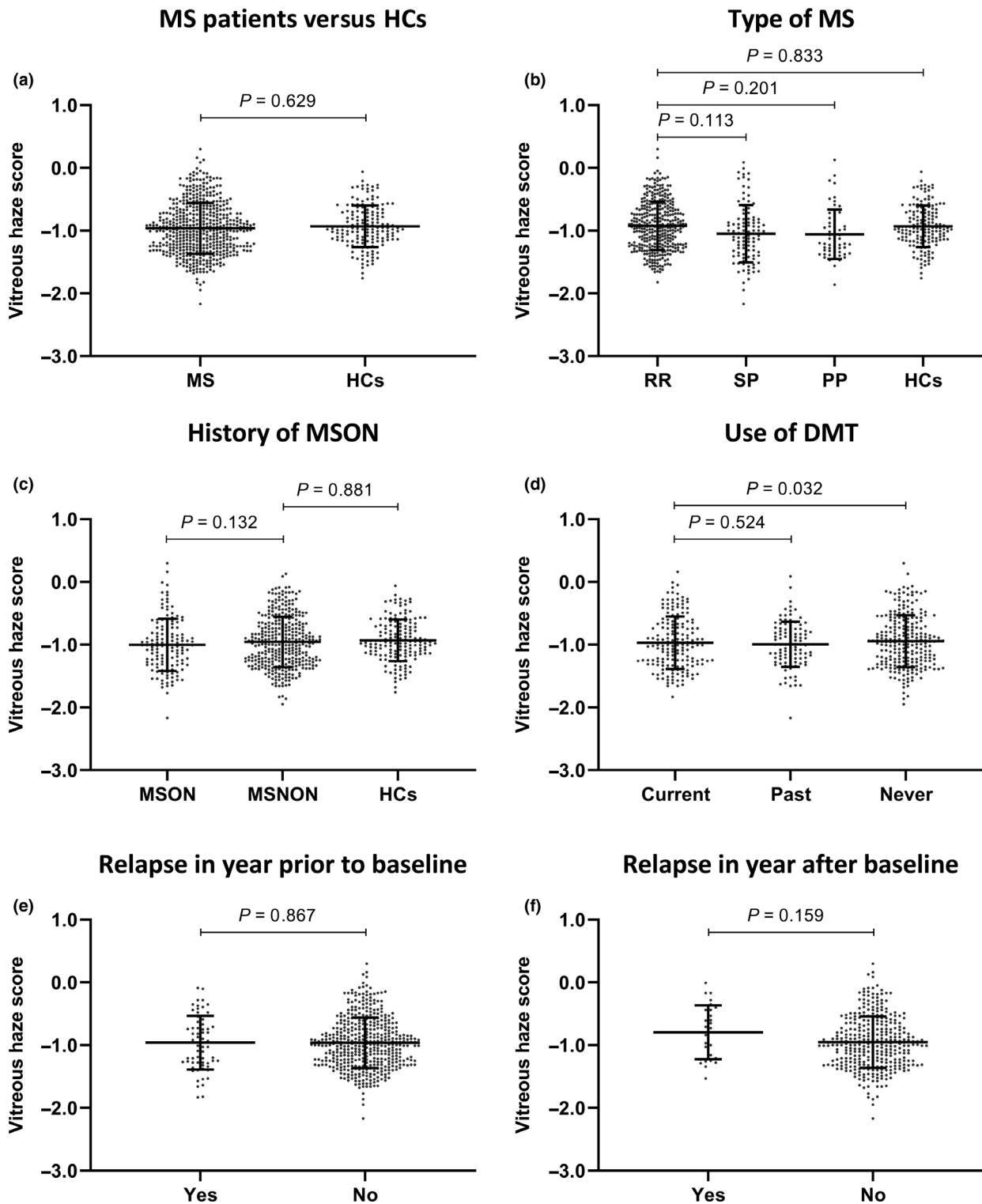

Figure 3 Mean vitreous haze scores (\pm SD) in all patients combined and HCs (a) and in the different patient subgroups (b–f). All analyses were adjusted for age and sex. The relationship between vitreous haze and use of DMT was additionally adjusted for type of MS (disease course). DMT, disease modifying therapy; HCs, healthy controls; MS, multiple sclerosis; MSNON, no history of MS associated optic neuritis; MSON, MS associated optic neuritis; PP, primary progressive; RR, relapsing–remitting; SP, secondary progressive.

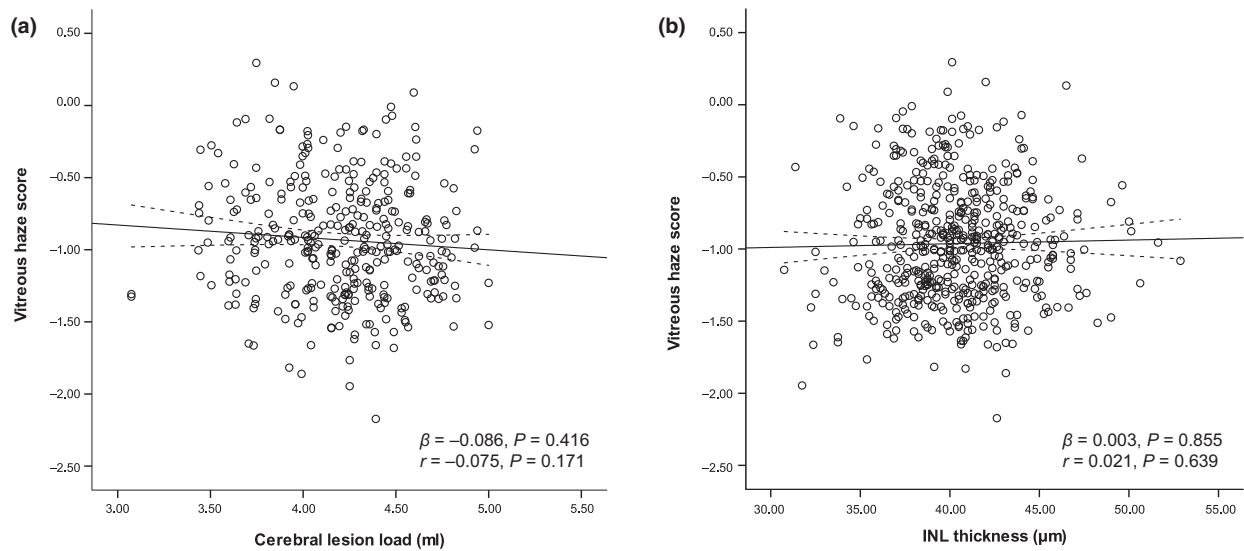

Figure 4 Scatter plot and fitted linear regression line (with 95% confidence interval) demonstrating the association between vitreous haze and cerebral lesion load (a) and inner nuclear layer (INL) thickness (b) in MS patients. r , Pearson correlation coefficient; β , regression coefficient.

Table 2 shows the annualized VH changes in MS patients and HCs. MS patients showed a small but statistically significant decline in VH score of $-0.019/\text{year}$ ($P = 0.006$) whilst HCs showed no significant changes over time ($-0.0026/\text{year}$, $P = 0.852$). No difference in longitudinal VH changes was found amongst the different subgroups. Annualized changes in INL thickness were not related to annualized changes in VH scores in patients ($\beta = 0.16$, $P = 0.083$).

Discussion

In this study, it was postulated that MS patients might show signs of increased ocular inflammation, reflected in increased VH, as a sign of inflammatory CNS disease activity. However, using an objective measure to quantify VH on OCT scans, no evidence of increased levels of VH in MS patients could be found compared to HCs. In addition, no association between VH and measures of CNS inflammation was found.

Table 2 Annualized vitreous haze changes

	Mean annualized vitreous haze change score (95% confidence interval)	P value for subgroup analysis
MS patients, overall	$-0.019/\text{year}$ (-0.031 to -0.007)	Reference
Healthy controls	$-0.0026/\text{year}$ (-0.028 to 0.023)	0.256
Type of MS		
Relapsing–remitting MS	$-0.014/\text{year}$ (-0.028 to -0.0002)	Reference
Secondary progressive MS	$-0.021/\text{year}$ (-0.053 to -0.011)	0.626
Primary progressive MS	$-0.044/\text{year}$ (-0.081 to -0.007)	0.076
History of MSON		
MSON eyes	$-0.016/\text{year}$ (-0.037 to 0.005)	Reference
MSNON eyes	$-0.021/\text{year}$ (-0.036 to -0.006)	0.850
Use of disease modifying therapy		
Current use	$-0.007/\text{year}$ (-0.026 to 0.012)	Reference
Past	$-0.027/\text{year}$ (-0.053 to -0.0003)	0.208
Never	$-0.023/\text{year}$ (-0.042 to -0.005)	0.198
Relapses in the year following baseline assessment		
Yes	$-0.035/\text{year}$ (-0.079 to 0.009)	Reference
No	$-0.018/\text{year}$ (-0.030 to -0.005)	0.604

MS, multiple sclerosis; MSNON, no history of MS associated optic neuritis; MSON, MS associated optic neuritis.

The absence of higher VH in the MS population might suggest that uveitis in MS might not be as common as previously thought. Studies investigating the prevalence of uveitis in MS patients have yielded a wide range of results [4,17]. Many of the smaller studies were performed in centers specialized in uveitis possibly leading to selection bias and probably an overestimation of the actual prevalence. It is noteworthy that the large, population based studies show the lowest prevalence figures of ~1% [3,18–20]. In our study, six out of 520 eyes, all in different patients, showed VH values that were higher than the highest value of the HCs (prevalence 2.1%). This percentage corresponds to the low prevalences found in the large, population based studies. It is also possible that the relatively long disease duration in our cohort of MS patients contributed to the low VH values due to a burnt-out stage of the disease. The finding of an inverse association between disease duration and VH score further strengthens this argument. Therefore, there is a need for future studies with patients who present early with a clinically isolated syndrome, including MSON.

One difference between our study and most studies that investigate the prevalence of uveitis is that our OCT-based approach only considers vitreous inflammation. It is therefore focused on detecting intermediate uveitis but may not detect other anatomically isolated cases of uveitis, notably anterior or posterior uveitis. However, almost all studies report intermediate uveitis to be the most common form in MS patients [18,21,22]. One study reported posterior uveitis to be the most common anatomical subtype, although they do not provide further details and that study was conducted prior to the release of the Standardization of Uveitis Nomenclature Working Group guidelines for anatomical classification [20].

Whilst this study is the first to investigate the direct relationship between VH and signs of inflammatory CNS disease activity in MS, it expands on the association between other aspects of uveitis and increased CNS inflammatory activity is expanded. Retinal vascular abnormalities have been shown to be associated with increased MS activity. Lightman *et al.* reported that optic neuritis patients with retinal vasculitis (and vitreous cells) were more likely to subsequently develop MS compared to optic neuritis patients without [1]. Two other studies have shown a significant association between retinal periphlebitis and inflammatory CNS disease activity [5,6]. The evidence for the association, however, is conflicting with some studies showing no differences in MS course or prognosis between patients with and without uveitis (all types of uveitis) [20,23], and one study even finding a

favorable MS prognosis in patients with uveitis [18]. Since the patients in our cohort did not undergo a specialist ophthalmological examination as part of their routine assessment, it cannot be ruled out whether some patients in our cohort may have had another form of uveitis in which VH might be normal (e.g. anterior or posterior uveitis). This lack of an accompanying ophthalmological examination is an important limitation of the study and such an examination should be included in similar studies in the future. Yet it is argued that, since most of these assessments are subjective, it would be better to extend the imaging protocol to provide a more comprehensive objective assessment of ocular inflammatory status. For example, the protocol could use automated image-based measures of anterior chamber cell count and chorioretinal lesions. The development of such markers is a major focus of our group's work. Additionally, it would be beneficial to have longitudinal MRI data, to provide a better estimation of inflammatory disease activity. Conversely, longitudinal data on INL thickness are available. INL volume changes are thought to reflect inflammatory disease activity [24]. In our study, no association was found between INL thickness and VH changes.

The ability of the algorithm to objectively quantify the amount of VH on OCT scans is a strength of this study. The resulting value is continuous and allows for detection of small differences between subjects. Patients with intermediate uveitis can sometimes present with minimal complaints and establishing the presence clinically can be challenging. Another strength of this study is the large and heterogeneous cohort of MS patients.

The occurrence of uveitis in a patient with MS might cause the clinician to doubt whether the patient's current treatment is appropriate. The fact that no relationship between VH and measures of CNS inflammation (most importantly relapses) was found might provide support and reassurance for continuation of the already implemented treatment in an MS patient suffering from intermediate uveitis, who otherwise does not have any other clinical or radiological sign of disease activity. This in turn might help to avoid unnecessary switch to another form of DMT. The present study found lower VH scores in patients who were on DMT compared to those who had never been on DMT, possibly suggesting VH might serve as a biomarker for therapy efficacy. Nevertheless, further studies need to be conducted to support this claim.

In conclusion, this study found no evidence of increased ocular inflammation in MS patients compared to HCs when applying an automated algorithm to objectively measure VH on OCT scans. Moreover, there was no evidence for any association between

VH and signs of inflammatory CNS disease activity. Although the clinical correlate of the OCT-based VH measurement is limited to intermediate uveitis, the findings of the present study suggest that the link between (subclinical) uveitis and MS is less evident than previously assumed.

Acknowledgements

The authors would like to thank Stichting Het Remmert Adriaan Laan Fonds and the Dutch MS Research Foundation for granting D. Coric a personal travel grant. This research received no specific grant from any funding agency in the public, commercial or not-for-profit sectors. AP was supported by the National Institute for Health Research (NIHR) Biomedical Research Centre based at Moorfields Eye Hospital NHS Foundation Trust and UCL Institute of Ophthalmology. The views expressed are those of the authors and not necessarily those of the NHS, the NIHR or the Department of Health.

Disclosure of conflicts of interest

DC, GO, GM, AKD: nothing to disclose. PAK: reports speaker fees from Zeiss, Topcon, Heidelberg-Engineering, Haag-Streit, Novartis, Bayer and Allergan; is on the advisory board of Novartis and Bayer; has received consultancy fees from DeepMind and Optos. LJB: reports institutional support for OCT projects from TEVA. BMJU: has received personal compensation for consulting from Biogen Idec, Genzyme, Merck Serono, Novartis, Roche and TEVA. AP: reports personal fees from Novartis, grants from Novartis, outside the submitted work; and is part of the steering committee of the OCTiMS study which is sponsored by Novartis and the VUmc received research support. DPC: has received speaker fees from Allergan and Santen.

Supporting Information

Additional Supporting Information may be found in the online version of this article:

Data S1. Retinal OCT protocol.

References

- Lightman S, McDonald WI, Bird AC, *et al.* Retinal venous sheathing in optic neuritis. Its significance for the pathogenesis of multiple sclerosis. *Brain* 1987; **110**: 405–414.
- Gordon LK, Goldstein DA. Gender and uveitis in patients with multiple sclerosis. *J Ophthalmol* 2014; **2014**: 565262.
- Biousse V, Trichet C, Bloch-Michel E, Rouillet E. Multiple sclerosis associated with uveitis in two large clinic-based series. *Neurology* 1999; **52**: 179–181.
- Olsen TG, Frederiksen J. The association between multiple sclerosis and uveitis. *Surv Ophthalmol* 2017; **62**: 89–95.
- Sepulcre J, Murie-Fernandez M, Salinas-Alaman A, Garcia-Layana A, Bejarano B, Villoslada P. Diagnostic accuracy of retinal abnormalities in predicting disease activity in MS. *Neurology* 2007; **68**: 1488–1494.
- Tola MR, Granieri E, Casetta I, *et al.* Retinal periphlebitis in multiple sclerosis: a marker of disease activity? *Eur Neurol* 1993; **33**: 93–96.
- Jabs DA, Nussenblatt RB, Rosenbaum JT. Standardization of uveitis nomenclature for reporting clinical data. Results of the First International Workshop. *Am J Ophthalmol* 2005; **140**: 509–516.
- Kimura SJ, Thygeson P, Hogan MJ. Signs and symptoms of uveitis. II. Classification of the posterior manifestations of uveitis. *Am J Ophthalmol* 1959; **47**: 171–176.
- Nussenblatt RB, Palestine AG, Chan CC, Roberge F. Standardization of vitreal inflammatory activity in intermediate and posterior uveitis. *Ophthalmology* 1985; **92**: 467–471.
- Keane PA, Karampelas M, Sim DA, *et al.* Objective measurement of vitreous inflammation using optical coherence tomography. *Ophthalmology* 2014; **121**: 1706–1714.
- Keane PA, Balaskas K, Sim DA, *et al.* Automated analysis of vitreous inflammation using spectral-domain optical coherence tomography. *Transl Vis Sci Technol* 2015; **4**: 4.
- Balk LJ, Twisk JW, Steenwijk MD, *et al.* A dam for retrograde axonal degeneration in multiple sclerosis? *J Neurol Neurosurg Psychiatry* 2014; **85**: 782–789.
- Petzold A, Wattjes MP, Costello F, *et al.* The investigation of acute optic neuritis: a review and proposed protocol. *Nat Rev Neurol* 2014; **10**: 447–458.
- Kurtzke JF. Rating neurologic impairment in multiple sclerosis: an expanded disability status scale (EDSS). *Neurology* 1983; **33**: 1444–1452.
- Coric D, Balk LJ, Verrijp M, *et al.* Cognitive impairment in patients with multiple sclerosis is associated with atrophy of the inner retinal layers. *Mult Scler* 2018; **24**: 158–166.
- Montesano G, Way CM, Ometto G, *et al.* Optimizing OCT acquisition parameters for assessments of vitreous haze for application in uveitis. *Sci Rep* 2018; **8**: 1648.
- Marrie RA, Reider N, Cohen J, *et al.* A systematic review of the incidence and prevalence of autoimmune disease in multiple sclerosis. *Mult Scler* 2015; **21**: 282–293.
- Shugaiv E, Tuzun E, Kurtuncu M, *et al.* Uveitis as a prognostic factor in multiple sclerosis. *Mult Scler* 2015; **21**: 105–107.
- Langer-Gould A, Albers KB, Van Den Eeden SK, Nelson LM. Autoimmune diseases prior to the diagnosis of multiple sclerosis: a population-based case-control study. *Mult Scler* 2010; **16**: 855–861.
- Le Scanneff J, Seve P, Renoux C, Broussolle C, Confavreux C, Vukusic S. Uveitis associated with multiple sclerosis. *Mult Scler* 2008; **14**: 415–417.
- Jakob E, Reuland MS, Mackensen F, *et al.* Uveitis subtypes in a German interdisciplinary uveitis center – analysis of 1916 patients. *J Rheumatol* 2009; **36**: 127–136.

22. Messenger W, Hildebrandt L, Mackensen F, Suhler E, Becker M, Rosenbaum JT. Characterisation of uveitis in association with multiple sclerosis. *Br J Ophthalmol* 2015; **99**: 205–209.
23. Schmidt S, Wessels L, Augustin A, Klockgether T. Patients with multiple sclerosis and concomitant uveitis/periphlebitis retinae are not distinct from those without intraocular inflammation. *J Neurol Sci* 2001; **187**: 49–53.
24. Knier B, Schmidt P, Aly L, *et al.* Retinal inner nuclear layer volume reflects response to immunotherapy in multiple sclerosis. *Brain* 2016; **139**: 2855–2863.