

GERM CELL TUMOURS OF THE OVARY IN CHILDREN AND ADOLESCENTS: A CLINICAL STUDY OF 109 PATIENTS IN A SPECIALIZED CANCER CENTRE

Irfan Ul Islam Nasir, Muhammad I. Ashraf, Muhammad F. Shah, Awais A. Malik, Muhammad T. Pirzada, Abdul W. Anwer, Aamir A. Syed, Abid Q. Qazi

Department of Surgical Oncology, Shaukat Khanum Memorial Cancer Hospital and Research Centre, Lahore, Pakistan

Received: 26 January 2017 / Accepted: 25 December 2017

Abstract

Objective: Paediatric ovarian germ cell tumours (GCTs) are rare tumours with malignant tumours extremely rare.

Methods: All the paediatric patients who received treatment for histology proven ovarian GCT at Shaukat Khanum Memorial Cancer Hospital from January 2006 to December 2014 were retrospectively reviewed. Patients over the age of 18 years were excluded from the study. A total of 109 patients were included in the study. A set of parameters were identified to record initial clinical presentation and examination, imaging and laboratory investigations including tumour marker levels. Decisions of multidisciplinary team meetings, surgical treatment, neo-adjuvant, adjuvant chemotherapy and radiation data retrieved. Data analysis carried out using SPSS 20.

Results: In total 109 girls presented to our hospital during the study period, most of them above the age of 5 years, with dysgerminoma being the most common followed by yolk sac tumour. Most of the patients received treatment outside our hospital and were referred here for chemoradiotherapy. Fertility-preserving surgery was the most commonly performed surgical procedure with a mean follow-up of 50.4 months and >75% overall 5-year survival.

Conclusion: Regardless of histologic types, the outcomes of GCT can be improved with a multidisciplinary approach.

Key words: Dysgerminomas, germ cell tumours, ovarian tumours

Introduction

Germ cell tumours (GCTs) are rare tumours based on population analysis. In general, 80% of the GCTs are benign compared to 20% malignant GCT (constituting 2–3% of heterogeneous rare malignant paediatric tumours).^[1] GCTs have a bimodal age distribution with the first peak in infant age group and the second peak starts in adolescence.^[2,3] There is an increase in the incidence rate of GCTs in paediatric age group in Australia, Europe, and the United States.^[4] During the teen years, girls are slightly more frequently affected as compared to boys with a ratio of 1:0.8.^[5]

The ovarian GCT may present clinically with an ovarian mass. Signs and symptoms of precocious puberty or virilisation as a result of excessive hormone production may be present.^[6] Common sites of ovarian GCT are gonadal, presacral and retroperitoneal. Prognosis is mainly dependent on the site and age at diagnosis.^[6] The ovarian GCTs are mostly diagnosed in the fifth decade of life with 12% of patients below the age of 30 years,^[7] the most common are the juvenile granulosa cell tumours, which are mostly localized at presentation with an excellent prognosis,^[8,9] in contrast to that in adults, the adult-type granulosa cell tumours are often diagnosed at an advanced stage with an increased risk of endometrial cancer due to prolonged oestrogen exposure secondary to excessive tumour secretion.^[10]

In the past, limited focus was given to chemotherapy for ovarian GCT, which has got a very clear role now. As there

Correspondence: Dr. Irfan Ul Islam Nasir,
Department of Surgical Oncology, Shaukat Khanum Memorial
Cancer Hospital and Research Centre, Lahore, Pakistan.
Email: irfanulislam@skm.org.pk

is gradual increase in the incidence of ovarian GCT, data from Pakistan regarding the profile of ovarian GCT at presentation and management are limited. We conducted this study to evaluate the role of chemotherapy in ovarian GCT as our current knowledge regarding incidence of ovarian GCT in Pakistan is incomplete. We have compiled data from our hospital which is a charity cancer hospital and referral centre. It is a retrospective study with design to gather demographic information, clinical presentation, management and survival outcome of ovarian GCT from a tertiary care cancer hospital in Pakistan.

Methods

Data of patients who received treatment for histology proven ovarian GCT at Shaukat Khanum Cancer Hospital from January 2006 to December 2014 were retrospectively reviewed. Patients over the age of 18 years and males were excluded from the study. Hospital records of all the patients with a diagnosis of ovarian GCT were included in the study. A set of parameters were identified to record initial clinical presentation and examination, imaging and laboratory investigations including tumour marker levels. Decisions of multidisciplinary team meetings, surgical treatment, neoadjuvant, post-operative chemotherapy and radiation data retrieved. Patients were stratified on the basis of age, clinical stage and type of tumour. Each individual ovarian GCT was categorized in terms of diagnosis, surgery, chemotherapy and outcome. Overall survival was calculated by subtracting date of last follow-up from date of the first presentation to hospital. Kaplan–Meier curves were used to determine estimated overall survival. All analyses were performed on SPSS version 20.

Results

A total of 109 girls presented to our hospital during the study period. Majority of the patients were from Punjab (70%) followed by Khyber Pakhtunkhwa (25%). Most of the patients (72.4%) were above the age of 5 years. Gonads (78%) are the most frequently involved site with dysgerminoma (41%) being the most common tumour followed by yolk sac tumour (38.6%) as shown in Table 1. Most of the surgeries were performed outside our hospital and were referred to our hospital for chemotherapy and completion surgery. However, the scope of this paper is to study the surgical treatment in our cohort and does not cover the details of chemotherapy regimens.

Table 1: Demographics

Demographics	Patients (n=109) (%)
Area	
Punjab	76 (70.4)
Khyber Pakhtunkhwa	27 (25.0)
Afghanistan	1 (0.9)
Islamabad	3 (2.8)
FATA	2 (2)
Tumour location	
Gonadal	85 (78.0)
Extragenital	24 (22)
Age	
<1 year	5 (4.6)
1–5 years	25 (23)
>5 years	79 (72.4)
Histopathology	
Dysgerminoma	44 (41.0)
Yolk sac tumour	42 (38.6)
Teratoma	20 (18.1)
Embryonal carcinoma	3 (2.4)

Table 2: Management

Primary surgery	Patients (n=109) (%)
Fertility-preserving surgery	74 (68)
Exploratory laparotomy	13 (12)
TAH+BSO	4 (4)
Cystectomy	4 (3)
Biopsy	3 (3)
No surgery	11 (10)
Total	109 (100)
Mets at presentation recurrence	
Yes	8 (7.3)
No	101 (92.7)
Recurrence	
Yes	15 (13.8)
No	94 (86.2)
Completion surgery	
Debulking	4 (3.7)
Laparotomy	11 (10.1)
Irresectable	2 (1.8)

Seventy-four (68%) patients underwent fertility-preserving surgery, 13 (12%) patients underwent exploratory laparotomy and no surgery was offered to 11 (10%) patients as shown in Table 2. Completion surgery

was performed in 11 (10.1%) patients and debulking was performed in 4 (3.7%) patients while two were found irresectable.

Metastasis was present in 8 (7.3%) patients and recurrence was found in 15 (13.8%) patients on long-term follow-up as shown in Table 2. Patients had a mean follow-up of 50.4 months and >75% overall 5-year survival as shown in Graph 1.

Discussion

Ovarian GCTs account for 20–25% of all ovarian neoplasms and only about 3% of these are malignant. GCTs are broadly classified as dysgerminomas and non-dysgerminomas. This is important because their natural history and response to treatment, prognosis and survival times are very different. The main finding of our study was that the paediatric ovarian GCTs are although rare, and very few patients reach specialized centres; the incidence increases with increasing age.

In our study, dysgerminomas were the most common tumour followed by yolk sac tumour, whereas in a study conducted by Billmire *et al.*^[11] primarily carried out on children with ovarian GCT, teratoma was the most prevalent histology, while other studies also showed teratoma being the most common type of paediatric ovarian GCT.^[12,13] Most of the paediatric ovarian GCTs are gonadal (85) in our study as compare to extragonadal which was present in 24 patients which is similar to a study conducted by Marina *et al.*, showing more gonadal involvement than extragonadal.^[14]

The overall outcome for our patients was fairly good, as almost 75% of the patients were alive at 5-year follow-up [Graph 1]. A report by the Children's Oncology Group from the USA showed that almost half of the patients diagnosed with Stage I malignant ovarian GCT had recurrent or persistent disease without the chemotherapy, but with chemotherapy, the overall survival was found to be around 95%.^[15]

There are few limitations to our study. First, it was a retrospective study. Second, most of the patients were operated outside our hospital and were referred here for further treatment. Data on chemotherapy were difficult to



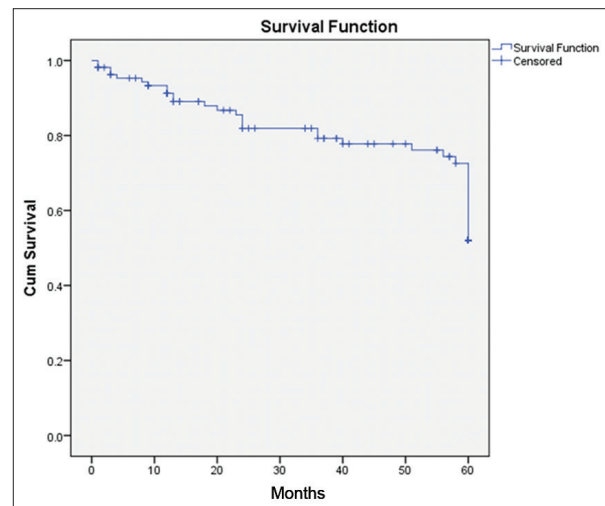

Graph 1: 5 Year Survival Plot

get with the lack of infrastructure. Third, chemotherapy regimen data are inadequate to comment on survival of this study population. Finally, there was little pre-operative information available, including clinical and tumour marker levels posing diagnostic and management challenges in few cases. Here, we present gathered data from all patients who presented to our hospital during the study period and were analysed to give our local data. Further prospective studies with detailed information about pre-operative staging workup, chemotherapy regimen and post-surgical course should be undertaken.

Conclusion

Paediatric ovarian GCTs are curable tumours with good prognosis, survival can be improved by early diagnosis of proper treatment and follow-up. Awareness regarding general management principals of GCT in Pakistan needs to be much improved.

Conflict of Interest

The authors declare that they have no conflict of interest.

References

1. Poynter JN, Amatruda JF, Ross JA. Trends in incidence and survival of pediatric and adolescent patients with germ cell tumors in the United States, 1975 to 2006. *Cancer* 2010;116:4882-91.
2. Rescorla F. Paediatric germ cell tumours. *Semin Surg Oncol* 1999;16:144-58.

3. Baade PD, Youlten DR, Valery PC, *et al.* Trends in incidence of childhood cancer in Australia, 1983-2006. *Br J Cancer* 2010;102:620-6.
4. Schneider DT, Calaminus G, Koch S, *et al.* Epidemiologic analysis of 1,442 children and adolescents registered in the German germ cell tumor protocols. *Pediatr Blood Cancer* 2004;42:169-75.
5. Kaatsch P. Epidemiology of childhood cancer. *Cancer Treat Rev* 2010;36:277-85.
6. Fresneau B, Orbach D, Faure-Contier C, *et al.* Sex-cord stromal tumors in children and teenagers: Results of the TGM-95 study. *Pediatr Blood Cancer* 2015;62:2114-9.
7. Quirk JT, Natarajan N. Ovarian cancer incidence in the United States, 1992-1999. *Gynecol Oncol* 2005;97:519-23.
8. Cecchetto G, Ferrari A, Bernini G, *et al.* Sex cord stromal tumors of the ovary in children: A clinicopathological report from the Italian TREP project. *Pediatr Blood Cancer* 2011;56:1062-7.
9. Schneider DT, Calaminus G, Wessalowski R, *et al.* Ovarian sex cord-stromal tumours in children and adolescents. *J Clin Oncol* 2003;21:2357-63.
10. Lee IH, Choi CH, Hong DG, *et al.* Clinicopathologic characteristics of granulosa cell tumors of the ovary: A multicenter retrospective study. *J Gynecol Oncol* 2011;22:188-95.
11. Billmire D, Vinocur C, Rescorla F, *et al.* Outcome and staging evaluation in malignant germ cell tumors of the ovary in children and adolescents: An intergroup study. *J Pediatr Surg* 2004;39:424-9.
12. Al Jama FE, Al Ghamdi AA, Gasim T, *et al.* Ovarian tumors in children and adolescents a clinical study of 52 patients in a university hospital. *J Pediatr Adolesc Gynecol* 2011;24:25-8.
13. Pauniah SL, Salonen J, Helminen M, *et al.* Germ cell tumors in children and adolescents in Finland: Trends over 1969-2008. *Cancer Causes Control* 2014;25:1337-41.
14. Marina NM, Cushing B, Giller R, *et al.* Complete surgical excision is effective treatment for children with immature teratomas with or without malignant elements: A pediatric oncology group/Children's cancer group intergroup study. *J Clin Oncol* 1999;17:2137-43.
15. Billmire DF, Cullen JW, Rescorla FJ, *et al.* Surveillance after initial surgery for pediatric and adolescent girls with stage I ovarian germ cell tumors: Report from the children's oncology group. *J Clin Oncol* 2014;32:465-70.