

Cite this article as:

Agladioglu K, Pekel G, Altintas Kasikci S, Yagci R, Kiroglu Y. An evaluation of ocular elasticity using real-time ultrasound elastography in primary open-angle glaucoma. *Br J Radiol* 2016; **89**: 20150429.

## FULL PAPER

## An evaluation of ocular elasticity using real-time ultrasound elastography in primary open-angle glaucoma

<sup>1</sup>KADIR AGLADIOGLU, <sup>2</sup>GÖKHAN PEKEL, <sup>2</sup>SEHER ALTINTAS KASIKCI, <sup>2</sup>RAMAZAN YAGCI and <sup>1</sup>YILMAZ KIROGLU<sup>1</sup>Pamukkale University, Medical School, Department of Radiology, Denizli, Turkey<sup>2</sup>Pamukkale University, Medical School, Department of Ophthalmology, Denizli, Turkey

Address correspondence to: Dr Kadir Agladioglu

E-mail: [kadiragladji@yahoo.com](mailto:kadiragladji@yahoo.com)

**Objective:** The aim of this study was to compare sonoelastographic findings in the retina-choroid-sclera (RCS) complex and vitreous in glaucomatous and healthy eyes.

**Methods:** For this cross-sectional comparative study, 20 patients with primary open-angle glaucoma and 20 healthy volunteers were recruited. Ultrasound elastography measurements were taken with a sonographic scanner of the RCS complex, anterior vitreous (AV), posterior vitreous (PV), retrobulbar fat tissue (RFT), optic disc (OD) and optic nerve (ON) in each eye.

**Results:** The elasticity index of the RCS complex, RFT, OD, ON, AV and PV was similar in both groups ( $p > 0.05$ ), although the AV/PV strain ratio in the group of patients with glaucoma was significantly higher ( $p = 0.04$ ).

**Conclusion:** Glaucoma increases the AV/PV strain ratio. In providing reproducible and consistent values, the real-time elastography (RTE) technique may be helpful in elucidating the mechanisms of glaucoma in some aspects.

**Advances in knowledge:** This study can help to evaluate the elasticity of the RCS complex and vitreous in glaucomatous eyes with RTE.

## INTRODUCTION

Glaucoma is one of the most common causes of blindness worldwide.<sup>1,2</sup> Although glaucoma's pathogenesis remains poorly understood, it is known to inflict damage upon the optic nerve head (ONH), the severity of which increases with increase in intraocular pressure (IOP).<sup>3,4</sup> Playing a central role in ONH biomechanics, the sclera—the eye's stiffest tissue—constitutes >70% of the outer envelope of the bulbus oculi.<sup>5</sup> Scleral stiffness<sup>6</sup> and scleral collagen fibre organization<sup>7</sup> correlate with IOP-induced deformation of the ONH. Scleral stiffness in particular also changes with age<sup>8</sup> and chronic IOP elevation.<sup>9</sup>

Real-time elastography (RTE) is a new technique for evaluating tissue elasticity—that is, the hardness or softness of the tissue based on tissue compression.<sup>10</sup> Since RTE objectively measures tissue stiffness, it can be used as a diagnostic marker in clinical practice for diverse types of tissue. The RTE technique allows absolute (quantitative) measurement (elasticity index, E)<sup>11,12</sup> and relative strain ratio (E1/E2) assessment of the two neighbouring tissues. Vural et al<sup>13</sup> reported that the strain value of the optic nerve (ON) and retrobulbar fat tissue (RFT) was calculated with RTE. Also, they calculated the strain ratio of the RFT and ON of patients with glaucoma. RTE is based on the calculation of Young's elastic modulus, a physical quantity measuring stiffness.<sup>14</sup> There is also a strain ratio measurement, which

represents the ratio of strains of the area of interest (ROI) to an equally measuring area in the neighbouring tissue.<sup>15–17</sup> The elasticity index and strain ratio were used for comparison of the tissue in different patients.<sup>13,18</sup> A previous pilot study found that real-time ultrasound elastography imaging was effective in assessing the elasticity of the ocular tissue.<sup>19</sup>

Several post-mortem studies have examined human scleral stiffness with inflation tests.<sup>20</sup> An inflation test is performed by giving 5–45-mmHg pressure to the intact posterior scleral shells, while the full-field three-dimensional displacements of the scleral surface are measured using laser speckle interferometry.<sup>20</sup> Primary open-angle glaucoma (POAG) is often associated with several changes in the vitreous.<sup>21,22</sup> To the best of our knowledge, however, no research has shown the elasticity of the sclera and vitreous in patients with POAG by using real-time ultrasound elastography. We thus hypothesized that the real-time ultrasound elastography technique can show changes in the elasticity of the sclera and vitreous in glaucomatous eyes, thereby illuminating the pathogenesis of POAG to some extent.

## METHODS AND MATERIALS

## Ethics

The study was conducted in accordance with the ethical standards of the Declaration of Helsinki and approved by

an institutional ethics committee. Informed written consent was obtained from all of the reviewed subjects.

### Study sample

The sample of this cross-sectional comparative study consisted of 40 participants. The study group consisted of 20 participants with POAG, while the control group consisted of 20 participants with healthy eyes. One eye of each participant was selected randomly and recorded for analysis. The exclusion criteria were any history of ocular surgery, any ocular disorder other than mild cataract or any systemic disorders.

In the study group, no participant with POAG had any history of glaucoma-oriented operations, including trabeculectomy, tube-shunt surgery, canaloplasty and laser trabeculoplasty. All of these participants were currently being administered topical anti-glaucoma drugs, yet were not using any systemic medications that could affect ocular measurements. All participants received an ophthalmic examination involving visual acuity assessment (Snellen chart), autorefractometry, biomicroscopy, air-puff tonometry, Goldmann applanation tonometry, indirect retinoscopy and pachymetry, as well as ultrasound elastography measurement.

### Ultrasound elastography technique

Ultrasound elastography measurements were taken using a sonographic scanner (Logiq E9, GE Healthcare, Milwaukee, WI) and an 11–15-MHz linear probe, on which RTE software was installed. The linear probe which was employed in the B-scan ultrasonography is not a dedicated ocular probe. The probe is a broad-spectrum linear matrix array transducer. The frequency range is 11–15 MHz. The length of the field of view is 50 mm.

Examinations of participants were performed during a single visit and involved using RTE to measure ocular structures, including the retina–choroid–sclera (RCS) complex, RFT, optic disc (OD), ON, and anterior vitreous (AV) and posterior vitreous (PV).

Sonoelastographic examinations were independently performed by a radiologist (KA) who had 7 years' experience and an ophthalmologist (GP) who had 3 years' experience in RTE. KA initially examined the patient with RTE. After 10 min, GP examined the same patient. Participants were examined in the supine position. After application of the ultrasound gel, an elastography probe was placed in contact with the closed eyelid and rhythmic, small compressions were applied manually by the operator.

Figure 1 shows the B-mode ultrasonography image and the related elastography image of the AV vs PV. The green bars at the top centre of the elastography screen reflect the quality of measurements, as well as the effectiveness of the manually applied compressions. 5–7 green bars mean that enough compression has been applied to produce the highest quality measurements, while the colours on the RTE screen indicate the relative stiffness of the tissues. In this sense, decreased elasticity means increased stiffness. At least 10 attempted elastography examinations were made for each eye, after which, one high-quality image was selected for analysis. The high-quality image was accepted as the image that included all ocular structures and did not have any artefact. Then, three successive elastographic measurements were performed using the high-quality image, and the average results were recorded.

To ensure standardization, the nasal part of the eye was used to evaluate the RCS complex and RFT measurements in all participants. The circumference of the RCS complex was drawn 5 mm from the nasal to the OD margin. Equal diameters of the measurement areas were selected, although some adjustments were needed for diameters owing to variability in individual tissue dimensions. It was measured between the distance from the skin surface of the eyelid and the central ROI in AV and the central ROI in PV. The Logiq E9 system automatically calculated the elasticity index values and strain ratio of both selected circular areas. The elasticity index (E), which can differ from 0 to 6, is an absolute scale for Logiq E9.

Figure 1. B-mode ultrasonography image (left) and the related elastography image (right) of the anterior vitreous vs posterior vitreous are demonstrated. AV, anterior vitreous; OD, optic disc; ON, optic nerve; PV, posterior vitreous; RCS, retina–choroid–sclera; RFT, retrobulbar fat tissue.



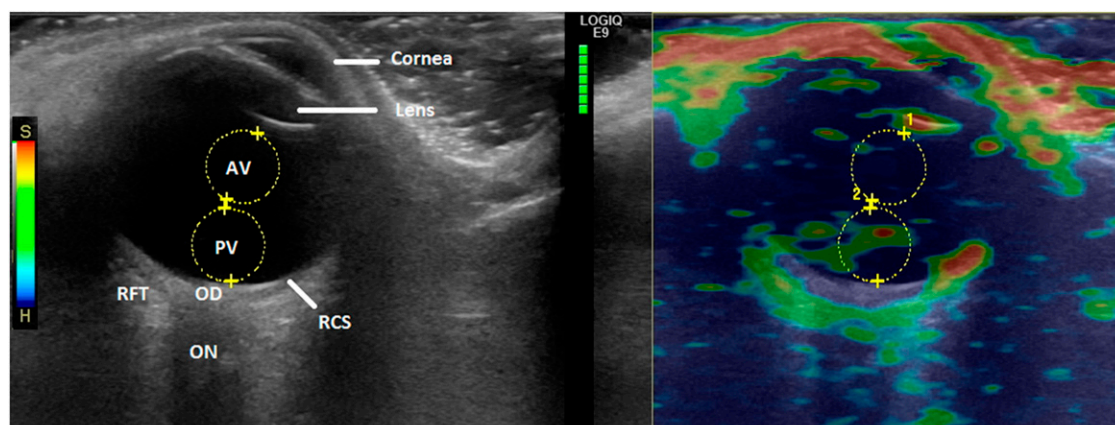

## Statistical analysis

The Statistical Package for the Social Sciences v. 17.0 for Windows® (IBM Corp., New York, NY; formerly SPSS Inc., Chicago, IL) was used to analyse the outcomes. Any  $p$ -value  $<0.05$  were considered to be statistically significant, and all data are expressed as the mean  $\pm$  standard deviation (SD). The Mann–Whitney  $U$  test was used to compare the ultrasound elastography measurements between the study and control groups, while the Pearson correlation test was used to demonstrate an interobserver correlation and the correlation of the AV/PV strain ratio with IOP.

## RESULTS

The mean age of the participants in the glaucoma group was  $55.9 \pm 8.2$  years (range 40–69 years) and  $55.3 \pm 10.4$  years (range 38–74 years) in the control group ( $p = 0.79$ ). In both groups, there were eight (40%) male and 12 (60%) female participants ( $p = 1.00$ ). The mean IOP values of the glaucoma and control groups were  $16.1 \pm 2.1$  mmHg (range 12–20 mmHg) and  $14.8 \pm 1.2$  mmHg (range 13–17 mmHg), respectively ( $p = 0.02$ ).

The mean distance [ $\pm$ SD] between the central ROI in the AV and skin surface of the eyelid was  $13.27 (\pm 1.2)$  mm in glaucomatous eyes. This value was  $13.12 (\pm 1.1)$  mm in healthy eyes. The mean distance [ $\pm$ SD] between the central ROI in the PV and skin surface of the eyelid was  $19.62 (\pm 1.3)$  mm in glaucomatous eyes and this value was  $19.90 (\pm 1.3)$  mm in healthy eyes. There was no statistically significant difference between the study and control groups in the aspect of the distances between the centre of the ROI in AV and the skin surface of the eyelid ( $p = 0.693$ ). Also, there was no statistically significant difference between the groups in terms of the distances between the centre of the ROI in PV and the skin surface of the eyelid ( $p = 0.489$ ).

Interobserver correlation values of elastography measurements appear in Table 1. Interobserver correlation was the lowest among the AV/PV strain ratio, while it was the highest among the elasticity index of the RCS complex. Table 2 shows the AV and PV elasticity index of participants; although these values were similar in both groups, the AV/PV strain ratio was significantly higher in the glaucoma group. Figure 2 shows a scatter plot of the correlation of AV/PV strain ratio with IOP. When

Table 1. Interobserver correlation values of elastography measurements are presented

Elastographic measurements	$r$	$p$ -value
Anterior vitreous EI	0.70	$<0.001$
Posterior vitreous EI	0.71	$<0.001$
Retina–choroid–sclera EI	0.89	$<0.001$
Retrobular fat EI	0.86	$<0.001$
Anterior optic disc EI	0.81	$<0.001$
Posterior optic disc EI	0.80	$<0.001$
AV/PV strain ratio	0.60	$<0.001$

AV, anterior vitreous; EI, elasticity index; PV, posterior vitreous.

Table 2. Vitreous ultrasound elastography values of the participants are shown

Elastographic measurements	Glaucoma group	Control group	$p$ -value
Anterior vitreous EI	$5.19 \pm 0.24$	$5.10 \pm 0.30$	0.33
Posterior vitreous EI	$3.32 \pm 0.63$	$3.58 \pm 0.46$	0.13
AV/PV strain ratio	$1.62 \pm 0.34$	$1.45 \pm 0.21$	0.04

AV, anterior vitreous; EI, elasticity index; PV, posterior vitreous.

IOP increased in the glaucoma group, the AV/PV strain ratio increased, as seen in Figure 2. But, there was no significant correlation between the AV/PV strain ratio and IOP in both the glaucoma and control groups.

RCS complex and RFT elastography values of the participants appear in Table 3. There were no significant differences between glaucomatous and healthy eyes regarding RCS complex and RFT elastography values. Table 4 shows the OD and ON elastography values of participants, for which there were no significant differences between the groups.

## DISCUSSION

This study chiefly showed that the elasticity of the RCS complex and vitreous may be non-invasively and safely determined using the RTE technique. Among the study's principal findings, there were, first, no differences between the elasticity of the RCS complex of glaucomatous and healthy eyes in the posterior pole. Second, OD elasticity in glaucomatous eyes was similar to that in healthy eyes. Third, the AV/PV ratio was significantly higher in participants with POAG.

Both the scleral structure and its dynamic response to increased IOP may be important in the pathogenesis of glaucomatous damage.<sup>23,24</sup> Using the inflation method, Zeimer and Ogura<sup>25</sup> found that the ONH was stiffer in post-mortem glaucomatous eyes. Tests of living human eyes by indirectly measuring the change in the IOP and ocular volume suggest that ocular rigidity might be greater in eyes with POAG.<sup>26,27</sup> For example, Girard et al<sup>9</sup> reported a positive correlation between increased chronic IOP and scleral stiffness in an animal model. Furthermore, Coudrillier et al<sup>28</sup> showed by using the biomechanical inflation test that meridional strains were significantly lower in normal eyes in the peripapillary sclera. However, there was no significant difference between normal and glaucomatous eyes regarding circumferential strain. These authors also determined that glaucoma eyes were not significantly different from healthy eyes in terms of the stress–strain response in the mid-posterior sclera, which may support our findings to some extent.

A reason for the similar scleral elasticity between normal and glaucomatous eyes may be that patients were in the early stages of the disease and were receiving medical treatment. Another possible explanation for unchanged elasticity in the RCS complex in glaucomatous eyes may be the incapacity of the RTE to measure fine ocular structures. In order to minimize this effect,

Figure 2. Scatter plot graphics of the correlation of AV (anterior vitreous)/PV (posterior vitreous) strain ratio with intraocular pressure are shown.



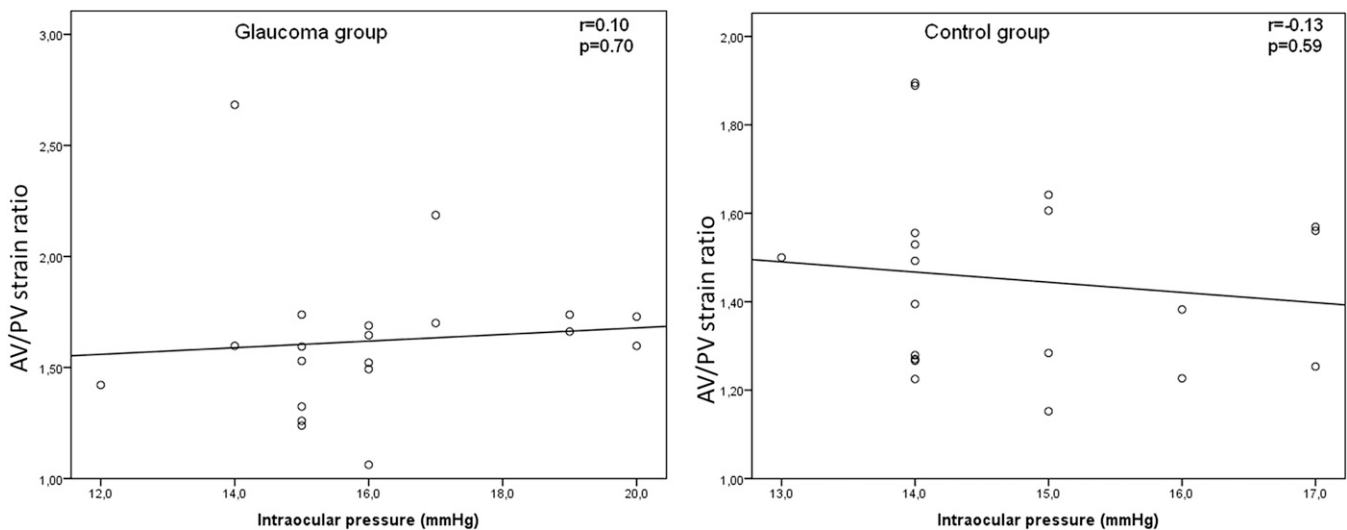

very good cooperation on the part of the volunteers in their eye movements was achieved. The patients were asked to look straight ahead so that the eye was held in the primary gaze position. Secondly, optimal compression to the orbit was applied. Also, at least 10 elastographic images for each eye were taken, after which one high-quality image was selected for analysis. Three successive elastographic measurements were then performed of the high-quality image, and average results were recorded. Furthermore, posterior scleral elasticity may not play an important role in the pathogenesis of POAG compared with trabecular network dysfunction.

Burgoyne et al<sup>29</sup> found that acute elevations of IOP in a normal monkey eye led to small and reversible (elastic) posterior deformations of the OD surface. Our study showed no significant differences between healthy and glaucomatous eyes in the elastography of OD and ON. As such, further studies are needed to assess OD and ON elasticity in several diseases, including optic atrophy and papilloedema.

Other techniques for assessing vitreous elasticity include nuclear MRI for the liquefaction of the vitreous,<sup>30</sup> radiation force,<sup>31</sup> ultrasound image velocimetry,<sup>32</sup> and microbubble-based

acoustic radiation force technique.<sup>33</sup> By using this last technique, Yoon et al<sup>33</sup> reported that the AV has a higher share of viscosity than the PV and central vitreous. Changes in the vitreous may be observed in glaucoma. In another study, the proteolytic activity of the vitreous was found to be greater in glaucomatous eyes.<sup>34</sup> Measurements of AV/PV strain ratio have been used previously in the literature.<sup>19</sup> They reported that the PV was more elastic than the AV in patients with panretinal photocoagulation and control groups. In our study, the elastographic measurements were shown to have relatively lower elasticity values in PV in both the glaucomatous and healthy eyes (Figure 1). Yoon et al<sup>33</sup> found that the viscosity of AV and PV are different. This supports our results. However, it has been reported that the depth of the tissue affected the strain ratio measurements when using an elastography phantom imitating the liver tissue.<sup>35</sup> In our study, there were no significant differences between the depths of AV and PV glaucomatous eyes and healthy eyes. Finally, the diversity of viscosity can affect the elastography measurement.

In the present study, although glaucomatous eyes were not significantly different from healthy eyes regarding the elasticity of the AV and PV, the AV/PV strain ratio was significantly higher

Table 3. Retina-choroid-sclera complex and retrobulbar fat tissue ultrasound elastography values of the participants are demonstrated

Elastographic measurements	Glaucoma group	Control group	<i>p</i> -value
Retina-choroid-sclera EI	5.75 ± 0.18	5.84 ± 0.10	0.11
Retrobulbar fat tissue EI	1.17 ± 0.26	1.27 ± 0.31	0.32
RCS/RFT	5.18 ± 1.20	4.87 ± 1.29	0.40

EI, elasticity index; RCS/RFT, strain ratio of the retina-choroid-sclera complex and retrobulbar fat tissue.

Table 4. Optic disc and nerve ultrasound elastography values of the participants are shown

Elastographic measurements	Glaucoma group	Control group	<i>p</i> -value
Optic disc EI	5.72 ± 0.21	5.79 ± 0.20	0.24
Optic nerve EI	2.33 ± 0.53	2.31 ± 0.47	0.98
OD/ON	2.58 ± 0.59	2.64 ± 0.72	0.94

EI, elasticity index; OD/ON, strain ratio of the optic disc and optic nerve.



in glaucomatous eyes. Both AV and PV elasticity may be minimally decreased owing to glaucoma. After the use of antiglaucomatous drugs, the AV elasticity index may be minimally increased. Finally, AV/PV strain ratio may be increased. This outcome may stem from the use of anti-glaucomatous drugs that mainly affect the anterior eye and thus the AV.

However, the present research should be assessed in light of several weaknesses. The RCS complex may not be affected in patients with early glaucoma, suggesting that patients at different stages of glaucoma should be examined in further studies. These studies should also include in their samples glaucomatous eyes not receiving medical treatment.

The ultrasound elastography technique also poses certain limitations, including the fact that the compression applied with the

probe has a relatively high operator dependency. Because the probe is not a dedicated probe for ocular imaging, the spatial resolution of the elastogram appears low. This factor may affect the elastographic measurements. In this sense, the ultrasound elastography technique needs to be improved, specifically for ocular use. Finally, real-time ultrasound elastography may not have the ability to measure absolute stiffness *via* shear wave imaging.

## CONCLUSION

The real-time ultrasound elastography technique is a safe, non-invasive procedure that can be used to analyse the mechanical properties of the RCS complex and vitreous in patients with glaucoma. The elasticity index of the RCS complex, RFT, OD and ON was similar in both normal and glaucomatous eyes, while the AV/PV strain ratio was higher in glaucomatous eyes.

## REFERENCES

- Chan EW, Li X, Tham YC, Liao J, Wong TY, Aung T, et al. Glaucoma in Asia: regional prevalence variations and future projections. *Br J Ophthalmol* 2016; **100**: 78–85. doi: <http://dx.doi.org/10.1136/bjophthalmol-2014-306102>
- Zetterberg M. Age-related eye disease and gender. *Maturitas* 2016; **83**: 19–26. doi: <http://dx.doi.org/10.1016/j.maturitas.2015.10.005>
- Mastropasqua R, Fasanella V, Agnifili L, Fresina M, Di Staso S, Di Gregorio A, et al. Advance in the pathogenesis and treatment of normal-tension glaucoma. *Prog Brain Res* 2015; **221**: 213–32. doi: <http://dx.doi.org/10.1016/bs.pbr.2015.05.007>
- Pinazo-Durán MD, Zanon-Moreno V, Gallego-Pinazo R, García-Medina JJ. Oxidative stress and mitochondrial failure in the pathogenesis of glaucoma neurodegeneration. *Prog Brain Res* 2015; **220**: 127–53. doi: <http://dx.doi.org/10.1016/bs.pbr.2015.06.001>
- Norman RE, Flanagan JG, Sigal IA, Rausch SM, Tertinegg I, Ethier CR. Finite element modeling of the human sclera: influence on optic nerve head biomechanics and connections with glaucoma. *Exp Eye Res* 2011; **93**: 4–12. doi: <http://dx.doi.org/10.1016/j.exer.2010.09.014>
- Sigal IA, Yang H, Roberts MD, Burgoyne CF, Downs JC. IOP-induced lamina cribrosa displacement and scleral canal expansion: an analysis of factor interactions using parameterized eye-specific models. *Invest Ophthalmol Vis Sci* 2011; **52**: 1896–907. doi: <http://dx.doi.org/10.1167/iovs.10-5500>
- Grytz R, Meschke G, Jonas JB. The collagen fibril architecture in the lamina cribrosa and peripapillary sclera predicted by a computational remodeling approach. *Biomech Model Mechanobiol* 2011; **10**: 371–82. doi: <http://dx.doi.org/10.1007/s10237-010-0240-8>
- Girard MJ, Suh JK, Bottlang M, Burgoyne CF, Downs JC. Scleral biomechanics in the aging monkey eye. *Invest Ophthalmol Vis Sci* 2009; **50**: 5226–37. doi: <http://dx.doi.org/10.1167/iovs.08-3363>
- Girard MJ, Suh JK, Bottlang M, Burgoyne CF, Downs JC. Biomechanical changes in the sclera of monkey eyes exposed to chronic IOP elevations. *Invest Ophthalmol Vis Sci* 2011; **52**: 5656–69. doi: <http://dx.doi.org/10.1167/iovs.10-6927>
- Satake H, Nishio A, Ikeda M, Ishigaki S, Shimamoto K, Hirano M, et al. Predictive value for malignancy of suspicious breast masses of BI-RADS categories 4 and 5 using ultrasound elastography and MR diffusion-weighted imaging. *AJR Am J Roentgenol* 2011; **196**: 202–9. doi: <http://dx.doi.org/10.2214/AJR.09.4108>
- Ding J, Cheng HD, Huang J, Zhang Y, Liu J. An improved quantitative measurement for thyroid cancer detection based on elastography. *Eur J Radiol* 2012; **81**: 800–5. doi: <http://dx.doi.org/10.1016/j.ejrad.2011.01.110>
- Ophir J, Céspedes I, Ponnekanti H, Yazdi Y, Li X. Elastography: a quantitative method for imaging the elasticity of biological tissues. *Ultrason Imaging* 1991; **13**: 111–34.
- Vural M, Acar D, Toprak U, Alp MN, Köz ÖG, Sayin B, et al. The evaluation of the retrobulbar orbital fat tissue and optic nerve with strain ratio elastography. *Med Ultrason* 2015; **17**: 45–8. doi: <http://dx.doi.org/10.11152/mu.2013.2066.171.muv>
- Hall TJ. AAPM/RSNA physics tutorial for residents: topics in US: beyond the basics: elasticity imaging with US. *Radiographics* 2003; **23**: 1657–71. doi: <http://dx.doi.org/10.1148/rg.236035163>
- Lim DJ, Luo S, Kim MH, Ko SH, Kim Y. Interobserver agreement and intraobserver reproducibility in thyroid ultrasound elastography. *AJR Am J Roentgenol* 2012; **198**: 896–901. doi: <http://dx.doi.org/10.2214/AJR.11.7009>
- Menzilcioglu MS, Duymus M, Gungor G, Citil S, Sahin T, Boysan SN, et al. The value of real-time ultrasound elastography in chronic autoimmune thyroiditis. *Br J Radiol* 2014; **87**: 20140604. doi: <http://dx.doi.org/10.1259/bjr.20140604>
- Park HJ, Lee SY, Lee SM, Kim WT, Lee S, Ahn KS. Strain elastography features of epidermoid tumours in superficial soft tissue: differences from other benign soft-tissue tumours and malignant tumours. *Br J Radiol* 2015; **88**: 20140797. doi: <http://dx.doi.org/10.1259/bjr.20140797>
- Kesikburun S, Yaşar E, Adıgüzel E, Güzelkürk Ü, Alaca R, Tan AK. Assessment of spasticity with sonoelastography following stroke: a feasibility study. *PM R* 2015; **7**: 1254–60. doi: <http://dx.doi.org/10.1016/j.pmrj.2015.05.019>
- Pekel G, Ağladioğlu K, Acer S, Yağcı R, Kaşıkçı A. Evaluation of ocular and periocular elasticity after panretinal photocoagulation: an ultrasonic elastography study. *Curr Eye Res* 2015; **40**: 332–7. doi: <http://dx.doi.org/10.3109/02713683.2014.918151>
- Fazio MA, Grytz R, Morris JS, Bruno L, Girkin CA, Downs JC. Human scleral

- structural stiffness increases more rapidly with age in donors of African descent compared to donors of European descent. *Invest Ophthalmol Vis Sci* 2014; **55**: 7189–98. doi: <http://dx.doi.org/10.1167/iovs.14-14894>
21. Doganay S, Cankaya C, Alkan A. Evaluation of corpus geniculatum laterale and vitreous fluid by magnetic resonance spectroscopy in patients with glaucoma; a preliminary study. *Eye* 2012; **26**: 1044–51. doi: <http://dx.doi.org/10.1038/eye.2012.84>
  22. Lu DW, Chang CJ, Wu JN. The changes of vitreous pH values in an acute glaucoma rabbit model. *J Ocul Pharmacol Ther* 2001; **17**: 343–50. doi: <http://dx.doi.org/10.1089/108076801753162753>
  23. Burgoyne CF, Downs JC, Bellezza AJ, Suh JK, Hart RT. The optic nerve head as a biomechanical structure: a new paradigm for understanding the role of IOP-related stress and strain in the pathophysiology of glaucomatous optic nerve head damage. *Prog Retin Eye Res* 2005; **24**: 39–73. doi: <http://dx.doi.org/10.1016/j.preteyeres.2004.06.001>
  24. Cone FE, Gelman SE, Son JL, Pease ME, Quigley HA. Differential susceptibility to experimental glaucoma among 3 mouse strains using bead and viscoelastic injection. *Exp Eye Res* 2010; **91**: 415–24. doi: <http://dx.doi.org/10.1016/j.exer.2010.06.018>
  25. Zeimer RC, Ogura Y. The relation between glaucomatous damage and optic nerve head mechanical compliance. *Arch Ophthalmol* 1989; **107**: 1232–4. doi: <http://dx.doi.org/10.1001/archophth.1989.01070020298042>
  26. Ebner A, Wagels B, Zinkernagel MS. Non-invasive biometric assessment of ocular rigidity in glaucoma patients and controls. *Eye*. 2009; **23**: 606–11. doi: <http://dx.doi.org/10.1038/eye.2008.47>
  27. Hommer A, Fuchsjaeger-Mayrl G, Resch H, Vass C, Garhofer G, Schmetterer L. Estimation of ocular rigidity based on measurement of pulse amplitude using pneumotonometer and fundus pulse using laser interferometry in glaucoma. *Invest Ophthalmol Vis Sci* 2008; **49**: 4046–50. doi: <http://dx.doi.org/10.1167/iovs.07-1342>
  28. Coudrillier B, Tian J, Alexander S, Myers KM, Quigley HA, Nguyen TD. Biomechanics of the human posterior sclera: age- and glaucoma-related changes measured using inflation testing. *Invest Ophthalmol Vis Sci* 2012; **53**: 1714–28. doi: <http://dx.doi.org/10.1167/iovs.11-8009>
  29. Burgoyne CF, Quigley HA, Thompson HW, Vitale S, Varma R. Measurement of optic disc compliance by digitized image analysis in the normal monkey eye. *Ophthalmology* 1995; **102**: 1790–9. doi: [http://dx.doi.org/10.1016/S0161-6420\(95\)30792-0](http://dx.doi.org/10.1016/S0161-6420(95)30792-0)
  30. Aguayo J, Glaser B, Mildvan A, Cheng HM, Gonzalez RG, Brady T. Study of vitreous liquifaction by NMR spectroscopy and imaging. *Invest Ophthalmol Vis Sci* 1985; **26**: 692–7.
  31. Walker WF, Fernandez FJ, Negron LA. A method of imaging viscoelastic parameters with acoustic radiation force. *Phys Med Biol* 2000; **45**: 1437–47. doi: <http://dx.doi.org/10.1088/0031-9155/45/6/303>
  32. Rossi T, Querzoli G, Pasqualitto G, Iossa M, Placentino L, Repetto R, et al. Ultrasound imaging velocimetry of the human vitreous. *Exp Eye Res* 2012; **99**: 98–104. doi: <http://dx.doi.org/10.1016/j.exer.2012.03.014>
  33. Yoon S, Aglyamov S, Karpouk A, Emelianov S. Correspondence: spatial variations of viscoelastic properties of porcine vitreous humors. *IEEE Trans Ultrason Ferroelectr Freq Control* 2013; **60**: 2453–60. doi: <http://dx.doi.org/10.1109/TUFFC.2013.6644747>
  34. Wolanska M, Bakunowicz-Lazarczyk A, Bańkowski E. Proteolytic activity of vitreous-humour. *Acta Biochim Pol*. 1991; **38**: 119–22.
  35. Havre RF, Waage JR, Gilja OH, Odegaard S, Nesje LB. Real-time elastography: strain ratio measurements are influenced by the position of the reference area. *Ultraschall Med* 2012; **33**: 559–68. doi: <http://dx.doi.org/10.1055/s-0031-1273247>