

RESEARCH ARTICLE

Open Access



Clinical significance and predictors of oncologic outcome after radical prostatectomy for invisible prostate cancer on multiparametric MRI

Doo Yong Chung, Dong Hoon Koh, Hyeok Jun Goh, Min Seok Kim, Jong Soo Lee, Won Sik Jang and Young Deuk Choi* 

Abstract

Background: The objective of our study was to evaluate the clinical significance of invisible prostate cancer (iPCa) on multiparametric magnetic resonance imaging (mpMRI) by analyzing clinical parameters and oncologic outcomes.

Methods: We retrospectively reviewed the records of patients treated with radical prostatectomy (RP) from 2010 to 2015 at our institution. Before RP, all patients were confirmed to have prostate cancer based on prostate biopsy. We excluded patients who underwent neoadjuvant therapy. Additionally, we excluded patients who had incomplete mpMRI based on PI-RADS (Prostate Imaging Reporting and Data System). iPCa was defined as having no grade 3 or higher region of interests using a scoring system established by PI-RADS without limitations on interpretation from mpMRI by radiologists. We selected patients with iPCa using this protocol. We analyzed data using univariate and multivariate cox regression analysis, logistic analysis, Kaplan-Meier curves, and receiver operator characteristic curves to predict biochemical recurrence (BCR).

Results: A total of 213 patients with iPCa were selected according to the patient selection protocol. Among them, pathological findings showed that Gleason score (GS) G6, G7 and \geq G8 were present in 115 cases (54.0%), 78 cases (36.6%), and 20 cases (9.4%), respectively. Further, extracapsular extension (ECE), positive surgical margins (PSM), and lymphovascular invasion (LVI) were present in 28 (13.1%), 18 (8.5%), and 3 cases (1.4%), respectively. Seminal vesicle invasion (SVI) was observed in one case (0.5%). During a median follow-up time of 51 months, BCR was observed 29 cases. Adverse pathology (AP) was defined as GS \geq 8, ECE, SVI and LVI. AP and prostate specific antigen (PSA) were significantly associated with BCR. Moreover, PSA $>$ 6.2 ng/ml was suggested as a cut-off value for predicting BCR.

Conclusions: In our results, cases of iPCa had clinically significant PCa, and AP and poor prognosis were also observed in some. Additionally, we found that PSA is the most clinically reliable predictor of oncologic outcome. We suggest that active treatment and diagnosis should be considered for patients with iPCa with PSA $>$ 6.2 ng/ml.

Keywords: Prostatic neoplasms, Magnetic resonance imaging, Prostatectomy, Prognosis

* Correspondence: youngd74@yuhs.ac

Department of Urology, Urological Science Institute, Yonsei University
College of Medicine, 50-1, Yonsei-ro, Seodaemun-gu, Seoul 120-752, Korea



© The Author(s). 2018 **Open Access** This article is distributed under the terms of the Creative Commons Attribution 4.0 International License (<http://creativecommons.org/licenses/by/4.0/>), which permits unrestricted use, distribution, and reproduction in any medium, provided you give appropriate credit to the original author(s) and the source, provide a link to the Creative Commons license, and indicate if changes were made. The Creative Commons Public Domain Dedication waiver (<http://creativecommons.org/publicdomain/zero/1.0/>) applies to the data made available in this article, unless otherwise stated.

Background

Prostate cancer (PCa) is the most common type of newly diagnosed malignancy in males [1], and it accounts for nearly 30% of all diagnosed male cancers [2]. In 2012, around 1,111,700 new cases and 307,500 deaths were recorded worldwide [3]. As PCa screening by measuring prostate-specific antigen (PSA) levels has become more widespread, the proportion of PCa presenting with low-risk factors has also increased. [4] According to the European Association of Urology guidelines, an extended 12-core systematic transrectal ultrasound (TRUS)-guided biopsy should be performed for patients with an elevated prostate specific antigen (PSA) level, which is endorsed as the optimal biopsy method [5]. However, this diagnostic strategy has disadvantages based on random sampling and is largely operator dependent. [6]

Accordingly, several complementary measures are being developed. Since its first usage in 1983, magnetic resonance imaging (MRI) has increasingly been used for PCa diagnosis because of its growing availability, multiparametric imaging, and the combination of anatomic and functional data [7]. The accuracy of multiparametric magnetic resonance imaging (mpMRI) has not only been established for biopsy specimens, but also for histopathologic correlations using prostatectomy specimens. Recent publications have demonstrated detection rates of significant PCa between 80 and 96% for MRI compared to whole-mount sections [8–10]. Therefore, imaging techniques have played an increasingly important role in the management of localized PCa. Moreover, mpMRI-TRUS fusion-targeted biopsy represents a substantial step forward in the detection of PCa. [11] Therefore, the clinical significance of invisible PCa on mpMRI tends to be overlooked.

However, despite advances in imaging and target biopsy, mpMRI still produces some false negatives and false positives [12–14], and not all PCa is detected by mpMRI. Therefore, the aim of our study was to evaluate the clinical significance of invisible prostate cancer (iPCa) on mpMRI. We examined clinical and pathological characteristics to evaluate oncology outcomes following radical prostatectomy (RP) in patients with iPCa.

Methods

Study design and patients

We retrospectively retrieved the clinical and pathological data of 3057 individuals with PCa who underwent mpMRI before RP at our institution between January 2010 and December 2015. Among them, patients who had undergone androgen deprivation therapy (ADT), or radiation therapy (RT) before the RP were excluded from the study. Before RP, all patients were diagnosed with PCa through a TRUS-guided 12-core systematic needle biopsy.

Additionally, we reviewed only patients with mpMRI based on the Prostate Imaging Reporting and Data System (PI-RADS) [15, 16], including standardized criteria for Likert scoring of multiparametric sequences (T1-weighted [T1W] and T2-weighted [T2W] imaging, diffusion-weighted imaging [DWI], apparent-diffusion coefficient [ADC] and dynamic contrast enhanced imaging [DCE]) using a 3.0 T MRI system (Intera Achieva 3.0 T, Phillips Medical System, Best, The Netherlands). All images were retrospectively reviewed by three experienced urologists who were blinded to biopsy results and who conducted a consensus review of the mpMRI images of all patients. In mpMRI, suspicious lesions were graded 1–5 using a scoring system established by PI-RADS. Negative MRI findings were defined as having no grade 3 or higher region of interests without limitations on interpretation from mpMRI by radiologists. We defined this as an iPCa [8, 12].

Of 3057 patients, 642 (640 ADT, 2 RT) (642/3057, 21.0%) had neoadjuvant therapy. Of the remaining 2415 patients, 520 (520/2415, 21.53%) underwent incomplete mpMRI based on PI-RADS. The remaining 1895 patients underwent image review by radiologists, of whom 242 patients (242/1895, 12.8%) had negative findings on mpMRI. Of these, 29 patients who had limited image interpretation due to hemorrhage were excluded. As a result, a total of 213 patients who had an invisible tumor on mpMRI of clinical stage T1c were enrolled in our study. (Fig. 1).

Clinical characteristics of these patients including age, body mass index (BMI), accompanying medical history (hypertension, diabetes mellitus), preoperative PSA, prostate volume measured by TRUS, Gleason score (GS) following prostate biopsy, and pathologic characteristics of specimens following RP were obtained through a review of medical records at our institution. All pathologic diagnosis was performed by expert pathologists. Biopsy specimens obtained from outside of our hospital were reviewed by our pathologists. Moreover, the pathologists reviewed the deficiencies of the pathological report of 213 patients included in our study and confirmed that there was no problem. Adverse pathology (AP) was defined as GS \geq 8, extracapsular extension (ECE), seminal vesicle invasion (SVI), and lymphovascular invasion (LVI) [17–19].

Finally, the TNM stage was determined according to the 8th edition of the American Joint Committee on Cancer TNM staging system.

Follow-up

Postoperative PSA follow-up was performed monthly for the first 6 months, every 3 months for the second year, and every 6 months thereafter. Biochemical recurrence (BCR) was defined as any two consecutive increases in serum PSA \geq 0.2 ng/ml following RP [20]. BCR-free survival was defined as the time from RP to BCR. The follow-up period



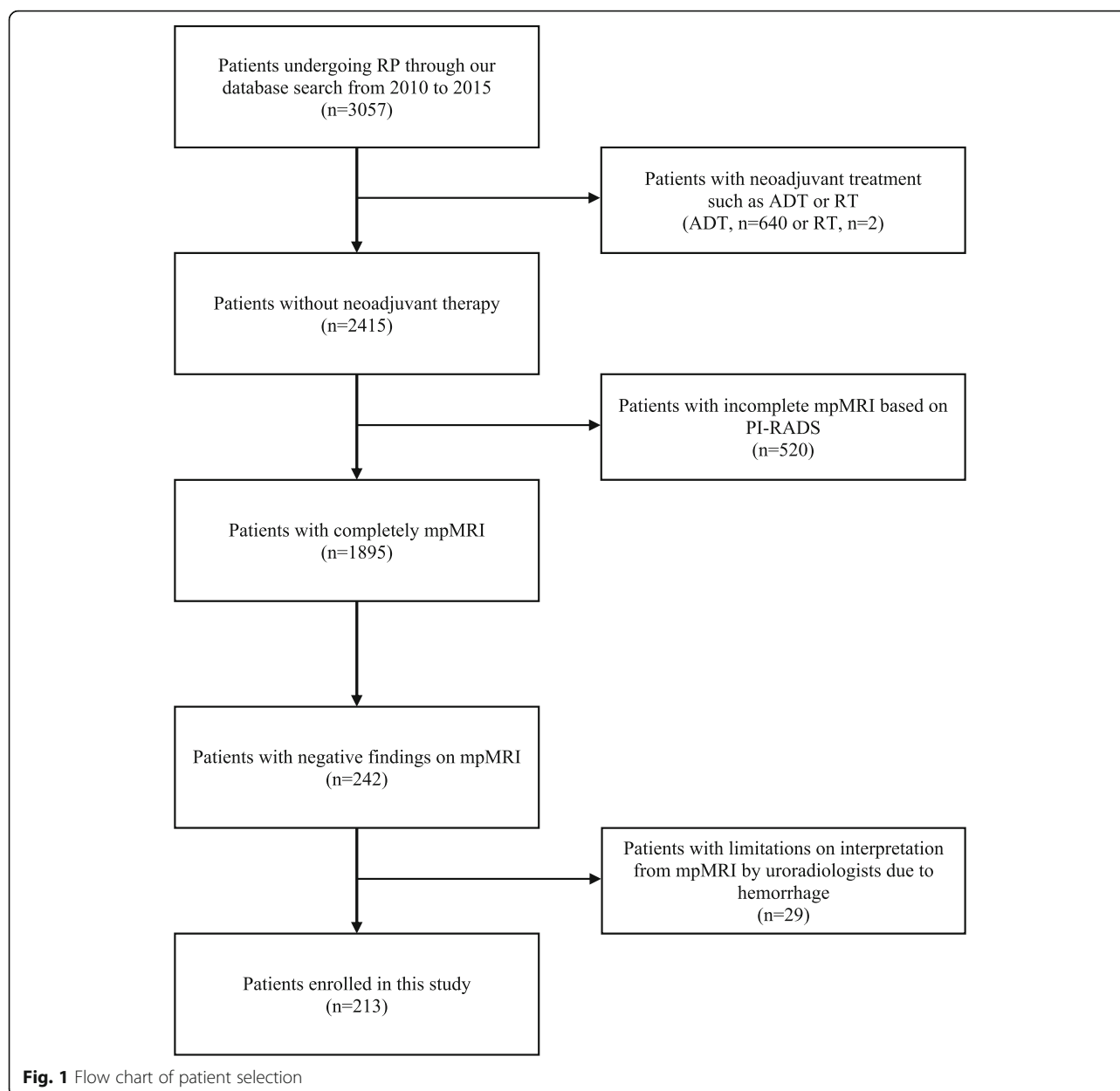

was calculated from the time of RP to the date of the last known contact with the patient.

Statistical analysis

Univariate and multivariate Cox proportional hazards regression analyses were performed to assess the association between baseline parameters and BCR-free survival. In addition, univariate and multivariate logistic regression were carried out for the significant factors of AP, and the Kaplan-Meier method with log-rank tests were performed to estimate and compare oncologic outcomes according to AP and PSA.

Receiver operator characteristic (ROC) curve analysis was performed to determine optimal cut-off value via

the area under the curve (AUC). A total AUC score of 0.8–0.9 was interpreted as an excellent level and 0.7–0.8 as a good level.

Significant variables from univariate analysis were included in the multivariate analysis. Comparisons with $p < 0.05$ were considered statistically significant. All statistical analyses were performed using SPSS Statistics software, version 23.0 (IBM, Armonk, NY, USA).

Results

Patient and disease characteristics

A total of 213 patients with iPCa were included, and their baseline clinical and pathological features are shown in Table 1.

Table 1 Baseline patient characteristics

| | Median | IQR |
|-----------------------------------|--------|-----------|
| Age, year | 64 | 59–69 |
| BMI, kg/m ² | 24.5 | 22.4–26.1 |
| Comorbidity | N | % |
| Hypertension | 92 | 43.2 |
| DM | 27 | 12.7 |
| PSA level, ng/ml | 5.35 | 4.0–7.5 |
| Prostate volume, ml | 31.2 | 23.2–41.2 |
| Follow up period after RP, months | 51 | 32–70 |
| Tumor volume at specimen, cc | 0.6 | 0.2–1.4 |
| Biopsy Gleason score | N | % |
| 6 | 162 | 76.1 |
| 7 | 37 | 17.4 |
| ≥ 8 | 14 | 6.6 |
| Pathologic Gleason score | N | % |
| 6 | 115 | 54 |
| 7 | 78 | 36.6 |
| ≥ 8 | 20 | 9.4 |
| Pathologic T stage | N | % |
| ≤ T2 | 185 | 86.9 |
| ≥ T3 | 28 | 13.1 |
| ECE | N | % |
| 28 | 13.1 | |
| SVI | N | % |
| 1 | 0.5 | |
| PSM(R1) | N | % |
| 18 | 8.5 | |
| LVI | N | % |
| 3 | 1.4 | |
| PNi | N | % |
| 63 | 29.6 | |
| BCR | N | % |
| 29 | 13.6 | |

IQR Interquartile range, BMI Body mass index, DM Diabetes mellitus, PSA Prostate-specific antigen, RP Radical prostatectomy, ECE Extracapsular extension, SVI Seminal vesicle invasion, PSM Positive surgical margins, LVI Lymphovascular invasion, PNi Perineural invasion, BCR Biochemical recurrence

The median age of patients was 64 years (interquartile range [IQR] 59–69). The median prostate volume, as measured by TRUS, was 31.2 ml (IQR 23.2–41.2), and the median PSA level was 5.35 ng/ml (IQR 4.0–7.5). The median follow-up from RP was 51 months (IQR 32–70). Among the patients, 92 had hypertension (43.2%) and 27 had diabetes mellitus (12.7%). Among the biopsy specimens, 162 had GS 6 (76.1%), 37 had GS 7 (17.4%), and 14 had GS ≥ 8 (6.6%).

In specimens following RP, 115 cases were GS 6 (54.0%) and 78 were GS 7 (36.6%). Furthermore, GS above 8 was reported in 20 cases (9.4%). Pathologic ≤ T2 and ≥ T3 were reported 185 cases (86.9%) and 28 cases (13.1%), respectively. The median tumor volume of specimens following RP was 0.6 ml (IQR 0.2–1.4). ECE was present in 28 cases (13.1%), and surgical margins were involved in 18 cases (8.5%). SVI was observed in one case (0.5%). Perineural invasion was reported in 63 cases (29.6%) and LVI was present in 3 cases (1.4%). Lymph node metastasis was not reported. Furthermore, there were no cancer-specific deaths during the observation period.

Oncologic outcomes and prognostic factors

During the follow up period, we observed 29 cases (13.6%) with BCR in this study. Univariate and multivariate Cox regression analyses were performed with each clinical parameter for BCR. In these analyses, preoperative PSA (hazard ratio [HR] 1.164, $p < 0.001$), GS ≥ 8 (HR 5.009, $p = 0.004$), pathologic T stage (HR 3.621, $p = 0.003$), and LVI (HR 5.129, $p = 0.039$) were all independent prognostic factors for BCR. (Table 2).

AP (GS ≥ 8, LVI, ECE and SVI) and PSA were related to oncologic outcomes. In addition, 43 cases (20.2%) had statistically significant AP. We analyzed preoperative clinical parameters to predict AP associated with oncologic prognosis using univariate and multivariate logistic regression analyses, and found that preoperative PSA (odds ratio [OR] 1.270, $p < 0.001$), biopsy GS (GS 7 vs. GS 6: OR 4.353, $p = 0.001$; and GS ≥ 8 vs. GS 6: OR 28.076, $p < 0.001$) were independent prognostic factors for AP (Table 3). Additionally, Kaplan-Meier curves showed that BCR-free survival was significantly decreased in the AP group (log-rank test, $p < 0.001$). (Fig. 2).

ROC curve and cut-off value of PSA in relation to BCR

Preoperative PSA showed a significant correlation with the presence of BCR and AP. ROC curve analysis was used to determine optimal cut-off value by the Youden Index, as shown in Fig. 2. The optimal cut-off value for PSA level that can predict BCR was determined to be 6.2 ng/ml, with an AUC of 0.799 (95% confidence interval, 0.721–0.877). This was statistically close to an excellent level. (Fig. 3) We then divided patients into two groups using the PSA cut-off value. Kaplan-Meier curves showed a significant difference between the two groups with respect to BCR (log-rank test, $p < 0.001$). (Fig. 4).

Discussion

The widespread use of PSA testing has dramatically increased the number of low-risk PCa cases identified. Consequently, the proportion of low-risk PCa cases has increased, and treatment options for PCa are known to differ by risk classification [4]. However, several published

Table 2 Univariate and multivariate analyses of factors associated with biochemical recurrence

| Variable | Univariate | | Multivariate | |
|------------------------------|-----------------------|----------------|----------------------|----------------|
| | HR (95% CI) | <i>p</i> value | HR (95% CI) | <i>p</i> value |
| Age, year | 1.012 (0.960–1.067) | 0.656 | | |
| PSA, ng/ml | 1.198 (1.129–1.272) | < 0.001 | 1.164 (1.069–1.268) | < 0.001 |
| BMI, kg/m ² | 0.943 (0.813–1.093) | 0.433 | | |
| Prostate volume, ml | 1.001 (0.981–1.023) | 0.892 | | |
| Hypertension | | | | |
| No | 1 (Ref) | | | |
| Yes | 1.548 (0.747–3.210) | 0.240 | | |
| DM | | | | |
| No | 1 (Ref) | | | |
| Yes | 0.849 (0.257–2.808) | 0.789 | | |
| Biopsy Gleason score | | | | |
| 6 | 1 (Ref) | | 1 (Ref) | |
| 7 | 1.952 (0.783–4.866) | 0.151 | 0.957 (0.315–2.913) | 0.939 |
| ≥ 8 | 7.052 (2.956–16.828) | < 0.001 | 0.985 (0.179–5.434) | 0.986 |
| Pathologic Gleason score | | | | |
| 6 | 1 (Ref) | | 1 (Ref) | |
| 7 | 2.619 (0.982–6.989) | 0.054 | 1.905 (0.653–5.560) | 0.238 |
| ≥ 8 | 13.213 (4.879–35.778) | < 0.001 | 5.009 (1.664–15.076) | 0.004 |
| Tumor volume at specimen, cc | 1.745 (1.263–2.411) | 0.001 | 0.780 (0.499–1.218) | 0.275 |
| Pathologic T stage | | | | |
| ≤ T2 | 1 (Ref) | | 1 (Ref) | |
| ≥ T3 | 9.721 (4.630–20.411) | < 0.001 | 3.621 (1.535–8.540) | 0.003 |
| PSM(R1) | | | | |
| No | 1 (Ref) | | 1 (Ref) | |
| Yes | 3.935 (1.778–8.706) | 0.001 | 0.800 (0.271–2.363) | 0.686 |
| LVI | | | | |
| No | 1 (Ref) | | 1 (Ref) | |
| Yes | 8.455 (1.978–36.133) | 0.004 | 5.129 (1.087–24.187) | 0.039 |
| PNI | | | | |
| No | 1 (Ref) | | | |
| Yes | 1.677 (0.800–3.514) | 0.171 | | |

HR Hazard ratio, PSA Prostate-specific antigen, BMI Body mass index, DM Diabetes mellitus, PSM Positive surgical margins, LVI Lymphovascular invasion, PNI Perineural invasion

studies have reported that the efficacy of contemporary PCa screening and diagnosis practices have limited sensitivity and specificity. The main disadvantages are failure to detect clinically significant cancer, imprecise PCa risk stratification (undersampling), and detection of small, low-risk, clinically insignificant cancers (overdetection) [21, 22]. Thus, the development of mpMRI has played a role in complementing these deficiencies.

In the past, widespread acceptance of mpMRI suffered from a lack of standardized diagnostic criteria for reporting results, leading to a substantial variability in interpretation [23]. To standardize the evaluation and reporting of

prostate MRI, the European Society of Urogenital Radiology published guidelines based on an expert consensus in 2012, termed the Prostate Imaging Reporting and Data System (PI-RADS). This system was then upgraded to PI-RADS version 2 in 2015. As such, the role of mpMRI in diagnosing PCa is growing [15, 16].

The standardization of prostate mpMRI and the subsequent development of platforms for MRI-targeted biopsy represent a potential tool to overcome limitations of conventional TRUS-biopsy. In addition, this has had a significant impact on the treatment direction. Notably, iPCa on mpMRI has been observed in several published

Table 3 Univariate and multivariate analyses of factors associated with adverse pathology

| Variable | Univariate | | Multivariate | |
|------------------------|------------------------|---------|------------------------|---------|
| | OR (95% CI) | p value | OR (95% CI) | p value |
| Age, year | 1.032(0.982–1.083) | 0.214 | | |
| PSA, ng/ml | 1.291 (1.164–1.430) | < 0.001 | 1.270 (1.141–1.421) | < 0.001 |
| BMI, kg/m ² | 0.972 (0.857–1.103) | 0.660 | | |
| Prostate volume, ml | 0.990 (0.965–1.015) | 0.418 | | |
| Hypertension | | | | |
| No | 1 (Ref) | | | |
| Yes | 1.683 (0.859–3.299) | 0.129 | | |
| DM | | | | |
| No | 1 (Ref) | | | |
| Yes | 1.151 (0.434–3.054) | 0.778 | | |
| Biopsy Gleason score | | | | |
| 6 | 1 (Ref) | | 1 (Ref) | |
| 7 | 4.870 (2.133–11.118) | < 0.001 | 4.353 (1.770–10.704) | 0.001 |
| ≥ 8 | 29.333 (7.473–115.138) | < 0.001 | 28.076 (6.720–117.296) | < 0.001 |

OR Odds ratio, CI Confidence interval, PSA Prostate-specific antigen, BMI Body mass index, DM Diabetes mellitus

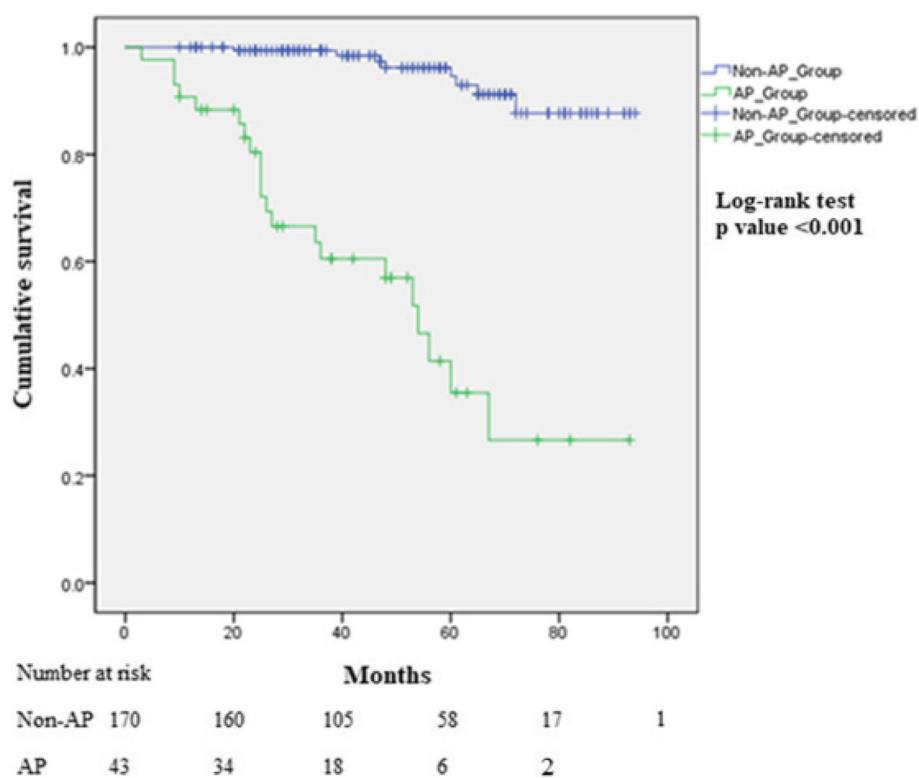

**Fig. 2** Kaplan-Meier curves for biochemical recurrence (BCR)-free survival in patients according to adverse pathology (GS ≥ 8, LVI, ECE and SVI)

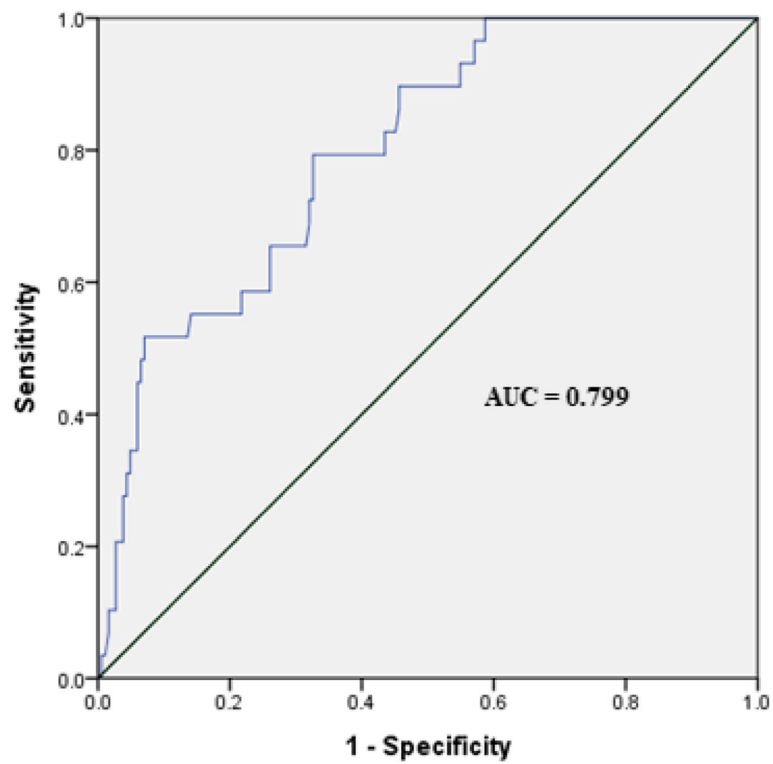

Fig. 3 Receiver operator characteristic curve of PSA levels for predicting the presence of biochemical recurrence

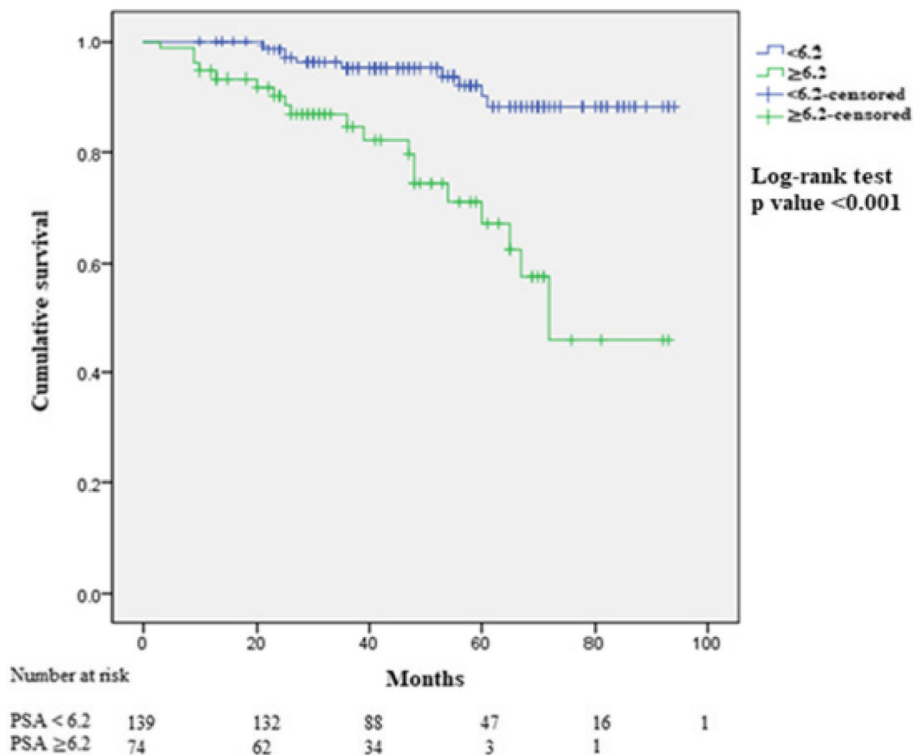

Fig. 4 Kaplan-Meier curves for biochemical recurrence (BCR)-free survival in patients according to prostate-specific antigen levels (PSA, cut-off value 6.2)

studies, which is considered to be one standard of active surveillance [24–26].

In addition, some studies have identified mpMRI as an important prerequisite for prostate biopsy. Wysock et al. [27] reported that 75 patients had a pre-biopsy MRI showing no suggestion of cancer. In 74 of those patients, no cancer with GS ≥ 7 was found by biopsy, which translates into a remarkable 98.7% negative predictive value for potentially aggressive disease. Thus, they suggested that a negative MRI result obviates the need for a biopsy.

However, negative findings on MRI have already been reported in several studies, and MRI-iPCa is also not uncommon in the PI-RADS era. Filson et al. reported that in a consecutive series of 1042 men undergoing template biopsy, regardless of MRI findings, the incidence of clinically significant PCa in men with no MRI-suspicious lesions was 16%. [12].

Further, in a study by Le et al., when looking carefully at whole-mount prostatectomy specimens, the incidence of clinically significant PCa not seen on expert-read MRI was 28%. [8], which was the same as in our study. A significant PCa was observed in some of the pathologic specimens of 213 patients with iPCa, and then we investigated their long-term oncologic outcomes. Most cases of iPCa showed low risk for G6 (76.1%), but PCa of G8 or higher was observed in 20 cases (6.6%), and T3 pathology was observed in 24 cases (13.1%). BCR was observed in 29 cases (13.6%) during the follow-up period. This showed that there may be AP and oncologic outcomes among invisible cancers.

In addition, 55 patients with iPCa who had a low risk of G6 in biopsy showed an upgraded feature of G7 or above in the final pathology. The possibility of upgrading to G6 has already been reported in many articles [19, 28]. We agree that some GS 6 cases thought to be insignificant may have the biological potential for de-differentiation. This suggests that in patients with a low risk of G6, iPCa on mpMRI finding is not a prerequisite for AS. Our findings will be able to complement this. We found that PSA is closely related to oncologic outcome and AP. Through this, we determined the optimal PSA cut-off value to predict BCR during the follow-up period. PSA > 6.2 ng/ml could be considered as a basis for determining the active treatment of iPCa. PSA is still the most reliable marker of PCa in the era of mpMRI and PI-RADS.

However, our study had several limitations. First, this was a retrospective review of data from patients treated at a single institution; therefore, multi-center, prospective studies are still needed. Second, as we previously mentioned, mpMRI scans were obtained after prostate biopsy. There may be some limitations on image interpretation, such as hemorrhages, compared to pre-biopsy images [29]. However, Park et al. reported that no consensus has yet been reached regarding the optimal timing of MRI for

acute staging [30], although pre-contrast T1W images were always included in MRI protocols to improve image quality. This was because areas of hemorrhage appeared characteristically hyper-intense on T1W, which reduced the impact of hemorrhage in the interpretation of these images. Additionally, only patients with MRI images where there was no image interpretation restriction, based on PI-RADS grade determined by the experienced urologist, were selected. Patients with any limitations of interpretation owing to pre-biopsy images were excluded. Despite these limitations, our study remains informative for clinicians who treat patients with iPCa on mpMRI.

As for the strengths of our study, to the best of our knowledge, this is the first investigation of long-term oncologic outcomes and prognostic factors in patients with iPCa based on PI-RADS who underwent RP. Furthermore, we investigated the long-term follow up oncologic outcomes of iPCa with an established protocol. No patients were treated with adjuvant androgen deprivation therapy or radiotherapy until BCR. This allowed us to observe the natural history of BCR after RP. Based on this, our study provides criteria for predicting adverse oncologic outcomes of patients with iPCa without further preoperative examination. Clinical information, especially increased PSA, may help to determine the direction of treatment for patients with iPCa beyond the use of MRI data alone. This may be a criterion for clinicians to consider a systematic prostate biopsy for iPCa or to administer aggressive treatment in patients with PCa that has already been diagnosed.

Our study used mpMRI as a preoperative image modality. Recently, modalities, such as prostate-specific membrane antigen ligand positron emission tomography, have been used for the diagnosis and treatment of prostate cancer, recently. We believe that the development of these modalities may be a way to overcome mpMRI limitations observed in our study [31, 32].

Conclusions

Our results demonstrate that iPCa on mpMRI can have AP, and its oncologic prognosis is not always good. Therefore, invisible tumors on mpMRI do not appear to predict insignificant clinical implications. Among such tumors, there is a clinically significant cancer incidence. In addition, our results showed that PSA is the most clinically reliable predictor of pathologic outcome and prognosis of iPCa. Specifically, PSA above 6.2 ng/ml was significant in iPCa in relation to its oncologic prognosis. In the present results, we suggest that aggressive treatment such as RP should be performed in patients with invisible cancer on mpMRI if it is clinically necessary, such as in patients with elevated PSA > 6.2 ng/ml. Finally, when prostate biopsy is clinically needed, such as in cases with PSA elevation, a negative mpMRI finding should not be a prerequisite for excluding systematic biopsy.

Abbreviations

ADC: Apparent-diffusion coefficient; ADT: Androgen deprivation therapy; AP: Adverse pathology; AUC: Area under the curve; BCR: Biochemical recurrence; BMI: Body mass index; CI: Confidence interval; DCE: Dynamic contrast enhanced imaging; DM: Diabetes mellitus; DWI: Diffusion-weighted imaging; ECE: Extracapsular extension; GS: Gleason score; HR: Hazard ratio; iPCa: Invisible prostate cancer; IQR: Interquartile range; LVI: Lymphovascular invasion; mpMRI: Multiparametric magnetic resonance imaging; MRI: Magnetic resonance imaging; OR: Odds ratio; PCa: Prostate cancer; PI-RADS: Prostate Imaging Reporting and Data System; PNI: Perineural invasion; PSA: Prostate-specific antigen; PSM: Positive surgical margins; ROC: Receiver operator characteristic; RP: Radical prostatectomy; RT: Radiation therapy; SVI: Seminal vesicle invasion; T1W: T1-weighted; T2W: T2-weighted; TRUS: Transrectal ultrasound

Acknowledgements

Not applicable.

Funding

There was no funding provided in the current research.

Availability of data and materials

The datasets used or analyzed during the current study are available from the corresponding author on reasonable request.

Authors' contributions

DYC made substantial contributions to study conception and design, data analysis and interpretation, and was involved in drafting the manuscript. DHK and HJG made substantial contributions to data analysis and interpretation, and was involved in revising the manuscript critically for important intellectual content. MSK, JSL and WSJ made substantial contributions to data acquisition. YDC supervised the study, helped to draft the manuscript and was involved in revising it critically for important intellectual content. All authors read and approved the final manuscript.

Ethics approval and consent to participate

The current research was approved from the Severance hospital institutional review board (protocol number 4–2018-0507).

Informed consent from the participants was waived by the institutional review board as the current study satisfied all of the following requirements for the waiver of informed consent:

The research involved no more than minimal risk to the participants (retrospective data analysis of previously collected medical records).

Consent for publication

Not applicable.

Competing interests

The authors declare that they have no competing interests.

Publisher's Note

Springer Nature remains neutral with regard to jurisdictional claims in published maps and institutional affiliations.

Received: 19 July 2018 Accepted: 15 October 2018

Published online: 01 November 2018

References

1. Siegel RL, Miller KD, Jemal A. Cancer statistics, 2017. *CA Cancer J Clin*. 2017; 67(1):7–30.
2. Cooperberg MR, Broering JM, Kantoff PW, Carroll PR. Contemporary trends in low risk prostate cancer: risk assessment and treatment. *J Urol*. 2007; 178(3):S14–9.
3. Torre LA, Bray F, Siegel RL, Ferlay J, Lortet-Tieulent J, Jemal A. Global cancer statistics, 2012. *CA Cancer J Clin*. 2015;65(2):87–108.
4. Cooperberg MR, Lubeck DP, Meng MV, Mehta SS, Carroll PR. The changing face of low-risk prostate cancer: trends in clinical presentation and primary management. *J Clin Oncol*. 2004;22(11):2141–9.
5. Heidenreich A, Bastian PJ, Bellmunt J, Bolla M, Joniau S, van der Kwast T, Mason M, Matveev V, Wiegel T, Zattoni F, et al. EAU guidelines on prostate cancer. Part 1: screening, diagnosis, and local treatment with curative intent-update 2013. *Eur Urol*. 2014;65(1):124–37.
6. Bjurlin MA, Meng X, Le Nobin J, Wysock JS, Lepor H, Rosenkrantz AB, Taneja SS. Optimization of prostate biopsy: the role of magnetic resonance imaging targeted biopsy in detection, localization and risk assessment. *J Urol*. 2014;192(3):648–58.
7. Hamoen EHJ, de Rooij M, Witjes JA, Barentsz JO, Rovers MM. Use of the prostate imaging reporting and data system (PI-RADS) for prostate Cancer detection with multiparametric magnetic resonance imaging: a diagnostic meta-analysis. *Eur Urol*. 2015;67(6):1112–21.
8. Le JD, Tan N, Shkolyar E, Lu DY, Kwan L, Marks LS, Huang J, Margolis DJ, Raman SS, Reiter RE. Multifocality and prostate cancer detection by multiparametric magnetic resonance imaging: correlation with whole-mount histopathology. *Eur Urol*. 2015;67(3):569–76.
9. Delongchamps NB, Lefevre A, Bouazza N, Beuvon F, Legman P, Cornud F. Detection of significant prostate cancer with magnetic resonance targeted biopsies—should transrectal ultrasound-magnetic resonance imaging fusion guided biopsies alone be a standard of care? *J Urol*. 2015;193(4):1198–204.
10. Baco E, Ukimura O, Rud E, Vlatkovic L, Svindland A, Aron M, Palmer S, Matsugasumi T, Marien A, Bernhard JC, et al. Magnetic resonance imaging-transectal ultrasound image-fusion biopsies accurately characterize the index tumor: correlation with step-sectioned radical prostatectomy specimens in 135 patients. *Eur Urol*. 2015;67(4):787–94.
11. Valerio M, Donaldson I, Emberton M, Ehdiaie B, Hadaschik BA, Marks LS, Mozer P, Rastinehad AR, Ahmed HU. Detection of clinically significant prostate Cancer using magnetic resonance imaging-ultrasound fusion targeted biopsy: a systematic review. *Eur Urol*. 2015;68(1):8–19.
12. Filson CP, Natarajan S, Margolis DJ, Huang J, Lieu P, Dorey FJ, Reiter RE, Marks LS. Prostate cancer detection with magnetic resonance-ultrasound fusion biopsy: the role of systematic and targeted biopsies. *Cancer*. 2016; 122(6):884–92.
13. Kitzing YX, Prando A, Varol C, Karczmar GS, Maclean F, Oto A. Benign conditions that mimic prostate carcinoma: MR imaging features with histopathologic correlation. *Radiographics*. 2016;36(1):162–75.
14. Roethke MC, Lichy MP, Jurgschat L, Hennenlotter J, Vogel U, Schilling D, Stenzl A, Claussen CD, Schlemmer HP. Tumorsize dependent detection rate of endorectal MRI of prostate cancer—a histopathologic correlation with whole-mount sections in 70 patients with prostate cancer. *Eur J Radiol*. 2011;79(2):189–95.
15. Weinreb JC, Barentsz JO, Choyke PL, Cornud F, Haider MA, Macura KJ, Margolis D, Schnall MD, Shtern F, Tempny CM, et al. PI-RADS prostate imaging - reporting and data system: 2015, version 2. *Eur Urol*. 2016; 69(1):16–40.
16. Barentsz JO, Richenberg J, Clements R, Choyke P, Verma S, Villeirs G, Rouviere O, Logager V, Futterer JJ. European Society of Urogenital R: ESUR prostate MR guidelines 2012. *Eur Radiol*. 2012;22(4):746–57.
17. Imnadze M, Sjoberg DD, Vickers AJ. Adverse pathologic features at radical prostatectomy: effect of preoperative risk on oncologic outcomes. *Eur Urol*. 2016;69(1):143–8.
18. Dean LW, Assel M, Sjoberg DD, Vickers AJ, Al-Ahmadie HA, Chen YB, Gopalan A, Sirintrapun SJ, Tickoo SK, Eastham JA, et al. Clinical utility of total length Gleason pattern 4 on biopsy in men with grade group 2 prostate cancer. *J Urol*. 2018. <https://doi.org/10.1016/j.juro.2018.07.062>.
19. Park JW, Koh DH, Jang WS, Cho KS, Ham WS, Rha KH, Hong SJ, Choi YD. Predictors of adverse pathologic features after radical prostatectomy in low-risk prostate cancer. *BMC Cancer*. 2018;18(1):545.
20. Cronin AM, Godoy G, Vickers AJ. Definition of biochemical recurrence after radical prostatectomy does not substantially impact prognostic factor estimates. *J Urol*. 2010;183(3):984–9.
21. Delongchamps NB, Peyromaure M, Schull A, Beuvon F, Bouazza N, Flam T, Zerbib M, Muradyan N, Legman P, Cornud F. Prebiopsy magnetic resonance imaging and prostate cancer detection: comparison of random and targeted biopsies. *J Urol*. 2013;189(2):493–9.
22. Siddiqui MM, Rais-Bahrami S, Truong H, Stamatakis L, Vourganti S, Nix J, Hoang AN, Walton-Diaz A, Shuch B, Weintraub M, et al. Magnetic resonance imaging/ultrasound-fusion biopsy significantly upgrades prostate cancer versus systematic 12-core transrectal ultrasound biopsy. *Eur Urol*. 2013;64(5):713–9.
23. Dickinson L, Ahmed HU, Allen C, Barentsz JO, Carey B, Futterer JJ, Heijmink SW, Hoskin P, Kirkham AP, Padhani AR, et al. Scoring systems used for the interpretation and reporting of multiparametric MRI for prostate cancer

- detection, localization, and characterization: could standardization lead to improved utilization of imaging within the diagnostic pathway? *J Magn Reson Imaging*. 2013;37(1):48–58.
24. Guzzo TJ, Resnick MJ, Canter DJ, Bivalacqua TJ, Rosen MA, Bergey MR, Magerfleisch L, Tomazewski JE, Wein AJ, Malkowicz SB. Endorectal T2-weighted MRI does not differentiate between favorable and adverse pathologic features in men with prostate cancer who would qualify for active surveillance. *Urol Oncol*. 2012;30(3):301–5.
 25. Margel D, Yap SA, Lawrentschuk N, Klotz L, Haider M, Hersey K, Finelli A, Zlotta A, Trachtenberg J, Fleshner N. Impact of multiparametric endorectal coil prostate magnetic resonance imaging on disease reclassification among active surveillance candidates: a prospective cohort study. *J Urol*. 2012;187(4):1247–52.
 26. Dianat SS, Carter HB, Pienta KJ, Schaeffer EM, Landis PK, Epstein JI, Trock BJ, Macura KJ. Magnetic resonance-invisible versus magnetic resonance-visible prostate cancer in active surveillance: a preliminary report on disease outcomes. *Urology*. 2015;85(1):147–53.
 27. Wysocki JS, Mendhiratta N, Zattoni F, Meng X, Bjurlin M, Huang WC, Lepor H, Rosenkrantz AB, Taneja SS. Predictive value of negative 3T multiparametric magnetic resonance imaging of the prostate on 12-core biopsy results. *BJU Int*. 2016;118(4):515–20.
 28. Wu CJ, Zhang YD, Bao ML, Li H, Wang XN, Liu XS, Shi HB. Diffusion kurtosis imaging helps to predict upgrading in biopsy-proven prostate Cancer with a Gleason score of 6. *AJR Am J Roentgenol*. 2017;209(5):1081–7.
 29. Qayyum A, Coakley FV, Lu Y, Olpin JD, Wu L, Yeh BM, Carroll PR, Kurhanewicz J. Organ-confined prostate cancer: effect of prior transrectal biopsy on endorectal MRI and MR spectroscopic imaging. *AJR Am J Roentgenol*. 2004;183(4):1079–83.
 30. Park KK, Lee SH, Lim BJ, Kim JH, Chung BH. The effects of the period between biopsy and diffusion-weighted magnetic resonance imaging on cancer staging in localized prostate cancer. *BJU Int*. 2010;106(8):1148–51.
 31. Calais J, Fendler WP, Eiber M, Gartmann J, Chu FI, Nickols NG, Reiter RE, Rettig MB, Marks LS, Ahlering TE, et al. Impact of (68)Ga-PSMA-11 PET/CT on the Management of Prostate Cancer Patients with biochemical recurrence. *J Nucl Med*. 2018;59(3):434–41.
 32. Grubmüller B, Baltzer PA, Hartenbach S, D'Andrea D, Helbich TH, Haug A, Goldner G, Wadsak W, Pfaff S, Mitterhauser M, et al. PSMA ligand PET/MRI for primary prostate cancer: staging performance and clinical impact. *Clin Cancer Res*. 2018. <https://doi.org/10.1158/1078-0432.CCR-18-0768>.

Ready to submit your research? Choose BMC and benefit from:

- fast, convenient online submission
- thorough peer review by experienced researchers in your field
- rapid publication on acceptance
- support for research data, including large and complex data types
- gold Open Access which fosters wider collaboration and increased citations
- maximum visibility for your research: over 100M website views per year

At BMC, research is always in progress.

Learn more biomedcentral.com/submissions

