



Clinical Practice Guidelines for the Management of Atypical Hemolytic Uremic Syndrome in Korea

Hae Il Cheong,^{1,2*} Sang Kyung Jo,^{3*}
Sung-Soo Yoon,^{4*} Heeyeon Cho,⁵
Jin Seok Kim,⁶ Young Ok Kim,⁷
Ja-Ryong Koo,⁸ Yong Park,⁹
Young Seo Park,¹⁰ Jae Il Shin,¹¹
Kee Hwan Yoo,¹² and Doyeun Oh¹³

¹Department of Pediatrics, Seoul National University Children's Hospital, Seoul, Korea; ²Research Coordination Center for Rare Diseases, Seoul National University Hospital, Seoul, Korea; ³Division of Nephrology, Department of Internal Medicine, Korea University School of Medicine, Seoul, Korea; ⁴Department of Internal Medicine, Seoul National University, Seoul, Korea; ⁵Department of Pediatrics, Samsung Medical Center, Sungkyunkwan University School of Medicine, Seoul, Korea; ⁶Division of Hematology, Department of Internal Medicine, Yonsei University College of Medicine, Severance Hospital, Seoul, Korea; ⁷Department of Internal Medicine, College of Medicine, The Catholic University of Korea, Uijeongbu, Korea; ⁸Division of Nephrology, Dongtan Sacred Heart Hospital, Hallym University Medical Center, Hwaseong, Korea; ⁹Division of Hematology, Department of Internal Medicine, Korea University School of Medicine, Seoul, Korea; ¹⁰Department of Pediatrics, Asan Medical Center Children's Hospital, University of Ulsan College of Medicine, Seoul, Korea; ¹¹Department of Pediatrics, Severance Children's Hospital, Yonsei University College of Medicine, Seoul, Korea; ¹²Department of Pediatrics, Korea University Guro Hospital, Seoul, Korea; ¹³Department of Internal Medicine, School of Medicine, CHA University, Seongnam, Korea

*Hae Il Cheong, Sang Kyung Jo, and Sung-Soo Yoon contributed equally to this work.

Received: 17 March 2016

Accepted: 10 July 2016

Address for Correspondence:

Doyeun Oh, MD

Department of Internal Medicine, School of Medicine, CHA University, 59 Yatap-ro, Bundang-gu, Seongnam 13496, Korea
E-mail: doh@cha.ac.kr

Funding: This work was supported by Alexion Pharmaceuticals, grants from Korean Ministry of Education (2013-RIA1-A2060778) and Korean Ministry of Health and Welfare (HI12C0014).

Atypical hemolytic uremic syndrome (aHUS) is a rare syndrome characterized by microangiopathic hemolytic anemia, thrombocytopenia, and acute kidney injury. The major pathogenesis of aHUS involves dysregulation of the complement system. Eculizumab, which blocks complement C5 activation, has recently been proven as an effective agent. Delayed diagnosis and treatment of aHUS can cause death or end-stage renal disease. Therefore, a diagnosis that differentiates aHUS from other forms of thrombotic microangiopathy is very important for appropriate management. These guidelines aim to offer recommendations for the diagnosis and treatment of patients with aHUS in Korea. The guidelines have largely been adopted from the current guidelines due to the lack of evidence concerning the Korean population.

Keywords: Guidelines; Diagnosis; Treatment; Atypical Hemolytic Uremic Syndrome

INTRODUCTION

Hemolytic uremic syndrome (HUS) is a syndrome characterized by microangiopathic hemolytic anemia, thrombocytopenia, and acute kidney injury (AKI) (1). HUS typically develops in children, is preceded by bloody diarrhea, and responds well to supportive care. Typical HUS is caused by bacterial infection associated with Shiga toxin-producing *Escherichia coli* (STEC) or other bacteria and is called STEC-HUS (2). However, atypical HUS (aHUS) can develop at any age; 5%-10% of cases do not have prodromal diarrhea and have a poor prognosis (3).

The major pathogenesis of aHUS involves dysregulation of the complement system, such as genetic abnormalities or autoantibodies, which are responsible for 60%-70% of cases (4). Mutation in the complement factor H (CFH) gene is the most frequent cause of aHUS, followed by membrane cofactor protein (MCP), complement factor I (CFI), C3, complement factor B (CFB), thrombomodulin (THBD), and others (3,5-7). Autoantibodies against CFH are detected in 6%-10% of cases of aHUS (8). Recently, complement-independent forms of aHUS, such as mutations in diacylglycerol kinase ϵ (DGKE) and plasminogen (PLG), are reported (9).

Eculizumab, a humanized monoclonal antibody that blocks complement C5 activation and terminal complement component formation, has recently been proven effective against aHUS (10-12). It can rescue native kidney function or allow successful kidney transplantation, and may dramatically change the prognosis of this potentially fatal syndrome (11).

aHUS is often misdiagnosed as thrombotic thrombocytopenic purpura (TTP) or STEC-HUS, all of which show common clinical features of microangiopathic hemolytic anemia and thrombocytopenia. However, the pathogenesis and response rate to plasma exchange (PEX) treatment differ between syndromes (13-15). Delayed treatment of aHUS can cause death or end-stage renal disease (ESRD) (15). Therefore, a differential diagnosis of aHUS from other forms of thrombotic microangiopathy (TMA) such as TTP and STEC-HUS is very important for its appropriate management.

Since clinical trials of eculizumab with regard to aHUS began (11,12), guidelines for

Table 1. Strength of recommendations and quality of evidence

Definition
Level of recommendation
1 Strong recommendation: Medical and economic benefits are definite
2 Weak recommendation: Medical and economic benefits are suggestive of some benefit; the evidence is not sufficient to make a strong recommendation
Quality of evidence
A High-quality evidence: Evidence from a meta-analysis of randomized controlled trials or at least one or more randomized controlled trial(s)
B Moderate-quality evidence: Evidence from a randomized controlled study with a serious limitation or large-scale observational studies
C Low-quality or very-low-quality evidence: Evidence from small-scale observational studies or nonexperimental descriptive studies such as comparative studies, correlation studies, case-control studies, or expert opinions

aHUS have been developed in Europe for the standardization of management of aHUS (16,17). The guidelines accelerated the detection and clinical trials of patients with aHUS (16,18). However, in Korea, the diagnosis and management of aHUS have not been studied sufficiently due to the lack of physicians' awareness and the shortage of referral diagnostic laboratories. Hitherto, only 26 patients with genetically confirmed aHUS are reported in Korea (19-21). Furthermore, aHUS management in Korea is in the pre-eculizumab era and needs to be improved.

The guidelines offer recommendations for the management of aHUS in Korea. The guidelines' scope includes the diagnosis and treatment of aHUS, with information on investigator networks in Korea. The guidelines were developed by the Korean aHUS Working Group (KHWG), which was organized to study aHUS in October 2015 and is composed of physicians representing the Korean Society of Pediatric Nephrology, the Korean Society of Nephrology, the Korean Society of Hematology, and the Korean Society on Thrombosis and Hemostasis as experts. The guidelines have largely been adopted from the current guidelines due to the lack of evidence concerning the Korean population. The GRADE system (<http://www.gradeworkinggroup.org>) is used to classify the strength of the recommendations and the quality of the evidence (Table 1).

DISEASE OVERVIEW

Definition

HUS was earlier divided into diarrhea-positive and diarrhea-negative HUS. The former, also referred to as typical HUS, primarily results from STEC infections, and less frequently from other infections, including *Shigella dysenteriae* type 1 infection. All other causes of HUS are referred to as aHUS or diarrhea-negative HUS, even though some patients with non-STEC-HUS also present with diarrhea (22).

Currently, the term aHUS applies to a heterogeneous group of diseases that have TMA associated with some degree of AKI (23). TMA syndromes are united by common clinical and pathological features, including microangiopathic hemolytic ane-

mia, thrombocytopenia, organ injury, and vascular damage manifested by microvascular thrombosis (24). Three typical phenotypes of TMAs are STEC-HUS, aHUS, and TTP, another form of TMA caused by a severe deficiency of ADAMTS13 activity.

For aHUS, multiple underlying disease mechanisms are likely involved, including increased complement activation, drugs, non-Shiga toxin infectious agents, cobalamin deficiency, malignancy, transplant, and autoimmune disease (23). On the basis of current diagnostic criteria, aHUS is usually defined to include all types of HUS that are unrelated to Shiga toxins. However, only HUS associated with complement dysregulation may be defined as aHUS as in these guidelines, because complement dysregulation accounts for most non-STEC cases of HUS and complement blockade using eculizumab should be considered in this group of patients (25).

Ongoing research provides improved understanding of the underlying causes and new therapeutic target of HUS. The definition and nomenclature of aHUS need to be redefined based on the underlying pathophysiology and possible treatment options.

Incidence

The incidence of aHUS in the Korean population is not available due to a lack of data. The prevalence of aHUS in Western populations is thought to be approximately 2 per million in adults and 3.3 per million in children younger than 18 years, whereas the prevalence of aHUS in Japan was much lower than that of Western populations and was estimated as approximately 0.84 per million population according to the Nara Medical University Registry (26-28). Since April 2012, when aHUS emerged at the global level, 681 patients have been enrolled worldwide by January 30, 2015 (29), and over 1,000 patients with aHUS caused by genetic abnormalities of the complement system are reported (15,30-36).

Pathogenesis of thrombotic microangiopathy

Complement-mediated aHUS

aHUS is caused by complement dysregulation. An alternative complement pathway is constitutively activated and tightly regulated in normal conditions by multiple regulators to prevent damage to the endothelium and platelets. However, uncontrolled and excessive activation of this pathway, mostly due to genetic mutations or autoantibodies against numerous regulator proteins in the complement system, occurs in patients with aHUS and causes various clinical manifestations (24,37). The complement cascade can cause lysis of target cells by forming a pore in the cell membrane. Failure of normal control mechanisms to downregulate the alternative pathway may cause endothelial damage. Complement activation triggers several inflammatory responses. Endothelial cells express complement receptors;

they are also susceptible to complement attack. Renal cells are especially sensitive to complement activation, which may explain the predominance of AKI in aHUS. Von Willebrand factor (VWF) may activate the complement (38). Hemostatic factors involved in the clotting cascade, especially those with regulatory roles, interact with complement proteins, but their specific mechanisms and roles are less well understood.

ADAMTS13-mediated TTP

TTP is caused by the severely deficient activity of the ADAMTS13 protease, clinically defined as an activity level < 10% (39). ADAMTS13 cleaves VWF multimers attached to the endothelial surface and prevents the formation of platelet microthrombi. ADAMTS13 deficiency is caused by acquired autoantibodies to ADAMTS13 or hereditary *ADAMTS13* gene mutations. The histopathology of TTP and other primary TMAs is characterized by small vessel changes, including swelling of endothelial cells and the subendothelial space, along with vessel wall thickening and platelet microthrombi, typically in small arterioles and capillaries (40). Renal and central nervous system involvement is common.

Other types of TMA

Recently, complement-independent forms of aHUS, such as mutations in *DGKE* and *PLG*, have also been reported (9,24). The implicated factors are generally negative regulators of coagulation or fibrinolysis that also cross-talk with complement factors. Affected individuals generally present during infancy or early childhood. Recessive mutations in the gene encoding *DGKE* or intronic *DGKE* mutation (c.888+40A>G) have been reported in familial TMA. Homozygous or compound heterozygous mutations may be seen. *DGKE* is expressed in endothelium, platelets, and podocytes. Because *DGKE* is a control enzyme that inactivates the diacylglycerol (DAG) signaling pathway, which promotes thrombosis, loss of *DGKE* function results in endothelial injury, podocyte dysfunction, thrombosis, AKI, and aHUS (9,41). Four variants in *PLG* (c.112 A>G, p.Lys38Glu; c.2134 G>A, p.Gly712Arg; c.758 G>A, p.Arg253His; c.505 C>T, p.Pro169Ser) are associated with aHUS (42). Because plasmin is able to disintegrate formed platelet aggregates, reduced proteolytic activity of plasmin may result in a prethrombotic state of aHUS development (43).

TMA has been reported in individuals with mutations in the gene encoding methylmalonic aciduria and homocystinuria type C (MMACHC) (44). Homozygosity or compound heterozygosity appears to be required for clinical disease. MMACHC is involved in cobalamin (vitamin B₁₂) metabolism. Infants with cobalamin C disease, a type of methylmalonic acidemia, present with various neurologic and developmental findings. The patients show markedly elevated plasma homocysteine levels, but plasma cobalamin levels are normal. Hyperhomocystein-

emia-induced damage to glomerular endothelium has been suggested as the putative mechanism for aHUS (45). Complete responses of this TMA to the accessible and inexpensive therapy with high-dose cobalamin and folinic acid have been reported. Evaluation of these abnormalities in cobalamin metabolism is available by measuring serum homocysteine and methylmalonic acid levels.

Drug-induced TMA (DITMA) has been reported following exposure to several types of drugs, especially those containing quinine. Drug-induced antibodies reactive with endothelial cells and possibly margination of granulocytes in renal glomeruli may be responsible for aHUS (46).

Etiology

Defective complement regulation by mutations or autoantibodies is responsible for 60%-70% of cases of aHUS (Fig. 1) (19,24, 37). aHUS can occur due to a mutation in one of the several genes encoding complement factors. *CFH*, *CFI*, *CFB*, *C3*, *THBD*, and *MCP* have been implicated.

CFH mutations are the most common abnormality according to registry data from the United States and Europe and account for approximately 23%-27% of the mutations (31,47). Along with genetic mutations causing decreased *CFH* activity, 6%-10% of patients develop anti-*CFH* antibodies (48). *CFH* autoantibodies impair the regulatory function of the complement system by inhibiting the binding of *CFH* to C3b. Some cases have a coexisting complement gene mutation, and large deletion of the *CFHR1* and *CFHR3* genes are associated with the development of auto anti-*CFH*-associated aHUS.

MCP gene mutations are responsible for 5%-7% of aHUS cases, whereas the *CFI* and *C3* gene have also been reported to occur at frequencies of 4%-8% and 2%-7%, respectively (31,47). Up to 12% of patients with aHUS have combined mutations, usually *CFH* with *CFI* or *MCP* (15). Interestingly, the incidence of anti-*CFH* antibody is demonstrated to be higher (29.7%) in a recent multicenter cohort study of 51 Korean children with aHUS (Fig. 1) (19).

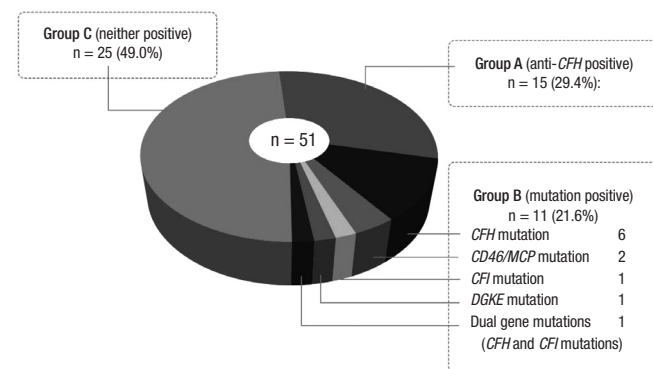

Fig. 1. Etiology of atypical hemolytic uremic syndrome (aHUS) in a Korean pediatric cohort.

Heterozygous mutations may be sufficient to cause clinical manifestations. As most genes associated with aHUS showed incomplete penetrance, an additional trigger such as infection, drugs, autoimmune disease, vaccination, pregnancy, cancer, or transplantation is necessary to develop full clinical manifestations of aHUS in a patient with a mutation of these genes (31,49-53). Therefore, even in patients with combined genetic mutations, the clinical syndrome may not develop until middle age (53).

Several other disorders such as autoimmune diseases, malignancies, drugs, eclampsia or pregnancy associated HELLP syndrome can also cause clinical and pathological features of HUS and should be considered as possible alternative causes or triggering factors of aHUS. However, some of these disorders are likely to provoke TMA directly in which effective treatment of disorders often leads to complete resolution of TMA (24).

Despite substantial advances in identifying defects in the complement regulation, 35% to 40% of cases of aHUS are still classified as “idiopathic” because no demonstrable genetic mutations have been found (4). Whether these patients have no complement abnormalities or unknown genetic mutations of the complement system remains unknown at present.

Clinical presentations and prognosis

Common symptoms of aHUS include gastrointestinal phenomena such as abdominal pains or diarrhea, although it should be noted that such symptoms may be insufficient to differentiate aHUS from typical HUS. Nonimmunologic microangiopathic hemolytic anemia and thrombocytopenia are the most common clinical manifestations, which ultimately affect the kidneys and brain, leading to acute renal failure and neurologic abnormalities such as confusion or convulsion. The disease may also invade the cardiovascular system, resulting in cardiac failure, myocarditis, and distal gangrene. The most common sequelae resulting from aHUS are chronic renal failure and hypertension (54). Upper respiratory tract symptoms are also commonly observed. aHUS may occur secondarily in patients with malignant hypertension, during pregnancy, after transplantation, with malignant diseases, or while using drugs such as anti-cancer chemotherapy or immunosuppressants (31).

aHUS recurs frequently and its prognosis is poor, with death rates as high as 25% and progression to end-stage renal disease in 50% (3). Its rate of recurrence and prognosis vary depending on which particular complement mutation or environmental factors are present.

DIAGNOSIS

Clinical diagnosis

The diagnosis of complement-mediated aHUS is made by excluding other forms of TMA. Therefore, aHUS is suspected in patients with TMA without a secondary cause and ADAMTS13 activity > 10%, without evidence of STEC-HUS (grade 1B).

aHUS is clinically defined by the triad of microangiopathic hemolytic anemia, thrombocytopenia, and AKI, which should not be related to coexisting diseases (12,17,25,55). However, STEC infection can trigger an aHUS episode in approximately 1% of patients with a complement mutation (mostly *MCP* mutation in children) (56), and the alternative complement pathway can be transiently activated during the acute phase of STEC-HUS (57,58).

The definitions of microangiopathic hemolytic anemia, thrombocytopenia, and AKI are summarized in Table 2 (25,31,59,60). However, regarding the urgency of the diagnosis and management of aHUS, a probable diagnosis of aHUS can be made with two essential criteria of microangiopathic hemolytic anemia and thrombocytopenia, without AKI, in which case the disease should not be related to Shiga toxins or TTP. The diagnostic sensitivity of aHUS would be increased if the data from multiple time points were evaluated, which would help in the early diagnosis and appropriate treatment of aHUS (25).

Additionally, aHUS should also be strongly suspected if the following conditions are present in patients with HUS: very young age at onset (< 6 months); time point of HUS onset is not definite; recurrent HUS; recurrent HUS after renal transplantation; familial HUS; no history of diarrhea or bloody stools; and low C3 levels (25).

Recommendations

aHUS is suspected in patients with TMA without a secondary

Table 2. Definitions of micro-angiopathic hemolytic anemia, thrombocytopenia, and AKI

Diagnosis	Definition
Micro-angiopathic hemolytic anemia	Definition of anemia: hemoglobin level < 10 g/dL Definition of micro-angiopathic hemolysis: 1. Increased serum LDH levels 2. Decreases in serum haptoglobin levels 3. Presence of red blood cell fragments in a peripheral blood smear
Thrombocytopenia	Platelet count < 150 × 10 ⁹ /L
AKI	Definition is suggested by international guidelines (KDIGO, RIFLE, and AKIN classifications) Definition of AKI in children: Serum creatinine should be increased to a level that is 1.5-fold higher than reference values, according to age and sex

LDH, lactate dehydrogenase; AKI, acute kidney injury; KDIGO, kidney disease improving global outcomes classification; RIFLE, risk, injury, failure, loss, end-stage kidney disease classification; AKIN, acute kidney injury network classification.

cause and ADAMTS13 activity over 10%, without evidence of STEC-HUS (grade 1B).

Distinguishing aHUS from STEC-HUS: Shiga toxin test

STEC-HUS is accompanied by bloody diarrhea due to STEC infection. However, a diagnosis of STEC-HUS should not be made by the diarrhea symptom alone, because diarrhea can also be found in some patients with aHUS and asymptomatic shedding of STEC infection is possible (25). Therefore, tests for Shiga toxin/enterohemorrhagic *Escherichia coli* (EHEC) to exclude STEC-HUS should be performed for all patients suspected of having aHUS (grade 1B).

Various methods can be used to confirm the presence of Shiga toxins in stool specimens. A stool or rectal swab should be performed at admission, and the specimens should be sent to the laboratory as soon as possible for STEC culture and Shiga toxin testing. If the stool specimens cannot be processed immediately, they should be refrigerated until they can be tested. A stool culture for STEC can be performed using sorbitol MacConkey agar for O157:H7 and selective media for non-O157 STEC (12).

Nonculture assays can be performed to detect Shiga toxins such as STEC immunoassays using commercial kits, whereas real-time polymerase chain reaction (PCR) assays can be used to detect the *stx1* and *stx2* genes (61-63) and serum anti-lipopolysaccharides antibodies against common STEC serogroups (12).

Although sensitivity and specificity of immunoassays approved by the Food and Drug Administration (FDA) for the diagnosis of Shiga toxin producing STEC infection are 92%-100% and 98%-100%, respectively (64-67), one report demonstrated the superiority of PCR over EIA for the detection of STEC (68). It suggested that the level of detection for the EHEC enzyme immunoassays was 10^6 - 10^7 CFU/mL of O157 STEC, but that PCR was able to detect STEC in a suspension of 10^2 CFU/mL (68).

Recommendations

Tests for Shiga toxin/EHEC to exclude STEC-HUS should be performed for all patients suspected of having aHUS (grade 1B).

Distinguishing aHUS from TTP: the ADAMTS13 test

Because the central role of ADAMTS13 protease was discovered in the pathophysiology of acquired TTP (69,70), several studies have assessed the clinical applicability of ADAMTS13 activity assay to attempt distinguishing aHUS from TTP (70,71). The results of these studies support the hypothesis that a severe deficiency of ADAMTS13 activity is more consistent with a diagnosis of acquired TTP than one of aHUS. Currently, in patients without a secondary cause of TMA, ADAMTS13 activity of < 10% is considered to be suggestive of TTP; otherwise, a diagnosis of aHUS is suggested (12,17,72-74). Therefore, tests for

ADAMTS13 activity should be performed to exclude TTP in all patients suspected of having aHUS (grade 1B). However, because deficiency of ADAMTS13 activity could also be observed in a small number of patients with aHUS, if clinical findings are highly suggestive of aHUS, the diagnosis of aHUS should not be excluded only based on the result of ADAMTS13 activity test, especially in the patients who do not respond to the plasma exchange (75,76).

Currently, three kinds of assays are most widely used for evaluation of ADAMTS13 activity: immunoblotting-based assays, fluorescence resonance energy transfer (FRET)-based assays, and collagen-binding assays (CBA). To avoid erroneous results, the specimen for assaying ADAMTS13 activity should be collected before PEX or plasma infusion using sodium citrate as the anti-coagulant, not EDTA. The specimen should be packaged and shipped to the reference laboratory after freezing to preserve the enzyme activity (73).

Biopsies may be helpful for difficult diagnostic situations. Regardless of whether they are clinically involved, gingiva, skin, and bone marrow are suggested sites for this purpose (77). The thrombi of TTP are typically composed of platelets and VWF with minimal fibrin components. Vascular or perivascular infiltration of inflammatory cells is rare (78,79). In contrast, the micro-thrombi of aHUS are dominantly composed of fibrin, and infiltration of inflammatory cells in the perivascular area is usually observed (79,80). A recent study suggested that extensive microvascular deposition of C5b-9 supports the diagnosis of aHUS or TTP with concomitant complement dysregulation (81). Therefore, the use of tissue biopsies could be considered on a case-by-case basis along with the ADAMTS13 assay.

Recommendations

Tests for ADAMTS13 activity should be performed to exclude TTP in all patients suspected of having aHUS (grade 1B).

Distinguishing aHUS from cobalamin defect HUS

Because HUS can develop in hereditary defects in cobalamin metabolism, tests for plasma homocysteine, methionine, and methyl-malonic acid to exclude cobalamin defect HUS are recommended for all patients suspected of having aHUS (grade 2B).

Recommendations

Tests for plasma homocysteine, methionine, and methyl-malonic acid to exclude cobalamin defect HUS are recommended for all patients suspected of having aHUS (grade 2B).

Proposed diagram to differentiate aHUS among TMAs

In patients with thrombocytopenia and MAHA, TMA could be suspected clinically. MAHA could be identified by hemolytic anemia and the presence of schistocytes on the peripheral blood smear. In these patients, a thorough medical history investiga-

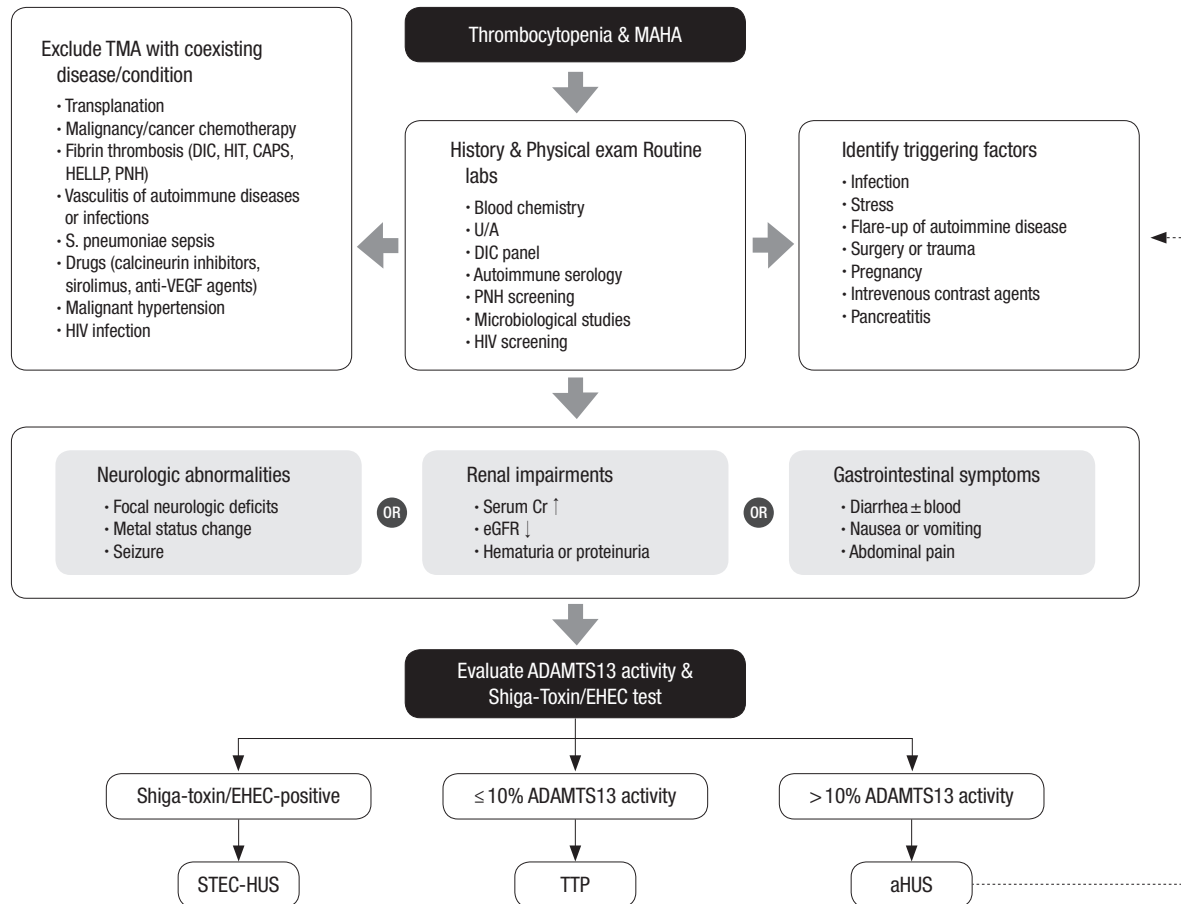

Fig. 2. Proposed diagram to differentiate atypical hemolytic uremic syndrome (aHUS) among thrombotic micro-angiopathies.

MAHA, microangiopathic haemolytic anaemia; TMA, thrombotic microangiopathy; DIC, disseminated intravascular coagulation; HIT, heparin-induced thrombocytopenia; CAPS, Catastrophic antiphospholipid syndrome; HELLP, hemolysis, elevated liver enzymes, and low platelet count syndrome; PNH, paroxysmal nocturnal hemoglobinuria; VEGF, vascular endothelium growth factor; U/A, urine analysis; HIV, human immunodeficiency virus; ADAMTS, A Disintegrin And Metalloproteinase with a Thrombospondin type 1 motif, member 13; EHEC, enterohemorrhagic *Escherichia coli*; STEC, Shiga toxin-producing *Escherichia coli*; HUS, hemolytic uremic syndrome; TTP, thrombotic thrombocytopenic purpura; aHUS, atypical hemolytic uremic syndrome.

tion and physical examination should be conducted for a differential diagnosis of TMAs. The first step is to exclude other causative clinical situations of TMA. Examples of TMA with a coexisting disease or condition are summarized in Fig. 2.

Because TMA is a multisystem disease, the presence of any organ injury should be identified by physical examination and laboratory studies. The nervous, renal, and gastrointestinal systems are most frequently involved in patients with TMAs. First, the physical examination should be focused on neurological or gastrointestinal abnormalities. Previously, neurological abnormalities have been used to differentiate TTP from other TMAs, because the involvement of the nervous system was reported in up to 79% of patients with TTP (82-86). However, various degrees of neurological injury have also been observed in ADAMTS13 nondeficient aHUS patients (3,87-89). Therefore, the clinical utility of neurological symptoms is somewhat limited. Similarly, unexplained accompanying gastrointestinal symptoms are commonly observed in patients with TMAs (3,90). Nevertheless, it is noteworthy that patients with bloody diarrhea should be exam-

ined for Shiga toxin-producing bacteria. Although renal injury requiring dialysis is the more frequent manifestation among aHUS patients, various degrees of renal impairment are also observed in patients with TTP (82,84,91). Other laboratory tests for rare conditions associated with TMAs may be helpful in differentiating the causes of TMAs. These include disseminated intravascular coagulation (DIC) panel (PT, aPTT, fibrinogen, FDP, d-dimer, and others), autoimmune serology (FANA, ANCA), paroxysmal nocturnal hemoglobinuria (PNH) screening by flow cytometry, and human immunodeficiency virus (HIV) screening. Therefore, the following laboratory tests for rare conditions associated with TMAs may be helpful in differentiating the causes of TMAs: DIC panel, autoimmune serology, PNH screening by flow cytometry, and HIV screening (grade 1B).

In patients with TMA and any organ injury of the nervous, renal, or gastrointestinal system, an assay for ADAMTS13 activity and Shiga toxin/EHEC should be performed (grade 1B). Patients positive for Shiga toxin or EHEC have STEC-HUS diagnosed. Patients with severely deficient ADAMTS13 activity of

≤ 10% have TTP diagnosed; otherwise, (> 10% of ADAMTS13 activity) aHUS is diagnosed. Consequently, genetic screening for complementary abnormalities should be performed for aHUS patients (grade 1B).

In patients diagnosed with aHUS, the possibility of triggering factors should be investigated. Even in patients with a dysregulated complement system, the clinical syndrome may not develop until middle age (3). Certain clinical situations may promote the activation of the complement system and, consequently, the clinical manifestation of aHUS may develop in unaffected healthy carriers. Typical examples include infection, stress, active inflammation, surgery, pregnancy, and intravenous contrast agents (74). Any identified triggering factor should be eradicated as soon as possible. To prevent recurrent episodes, patients with aHUS should be educated to avoid the identified triggering factors as much as possible after achieving clinical remission (grade 1C).

Recommendations

Genetic screening for complementary abnormalities is recommended for aHUS patients (grade 1B). To prevent recurrent episodes, patients with aHUS should be educated to avoid the identified triggering factors as much as possible after achieving clinical remission (grade 1C).

Further investigation: genetic screening

Abnormalities of the complement regulation system are the main causes of aHUS and include various kinds of mutations and copy number variations in the genes encoding C3, CFH, CFI, CD46 (MCP), CFB, THBD, and complement factor H-related proteins 1 through 5 (*CFHR1-5*) or anti-CFH antibodies (12,92). Currently, 60%-70% of patients with aHUS have identifiable mutations in complement genes or anti-CFH antibodies (4,93).

First, serum C3 and C4 levels should be measured for all patients presenting with clinical features of HUS. If those levels have decreased, then aHUS should be suspected, although the C3 and C4 levels may be normal in aHUS. If possible, one should measure factor H and factor I levels in serum and CD46 expression in PBMCs using FACS, if possible, for all patients presenting clinical features compatible with a diagnosis of aHUS, because the results guide the prognosis and transplantation options (12,17,92). Similarly, however, normal levels or expression of factor H, factor I, and MCP do not rule out the possibility of a normally expressed but functionally impaired mutant. Therefore, screening for complementary abnormalities by measuring serum levels (C3, C4, CFH, CFI, CFB, anti-CFH antibody) and expression of MCP in peripheral blood mononuclear cells using flow cytometry should be performed for aHUS patients (grade 2B).

Eventually, the full genetic analysis is recommended for all

patients with aHUS who show no causative disease, STEC infection, severe ADAMTS 13 deficiency, or hyperhomocysteinemia/methyl-malonic aciduria (grade 1B) (12). Additionally, genetic screening should be performed without delay if the patients have an HUS relapse, a familial history of nonsynchronous HUS, pregnancy/postpartum HUS, or de novo post-transplant HUS (12). Genetic screening is especially essential before renal transplantation for aHUS. However, genetic screening is not justified before transplantation for STEC-HUS, unless this diagnosis is uncertain or unproven (12).

There are several reasons for performing a genetic analysis when the first episode of aHUS occurs. First, through genetic analysis, we can confirm whether aHUS is complement-dependent, which might predict prognosis, the risk of relapses, and progression to ESRD according to the results of genetic abnormalities and might guide the complement blockade treatment. Second, we can provide genetic counseling to parents and family. Third, we can make decisions for various renal transplantation situations, such as the choice of donor, treatment guidance for the prevention or treatment of post-transplant recurrence, and whether to opt for combined kidney and liver transplantation (12).

For genetic analysis, screening for mutations in *CFH*, *CFI*, *MCP*, *C3*, *CFB*, *THBD*, and *DGKE* should be performed by direct Sanger sequencing analysis or next-generation sequencing (NGS), and screening for the *CFH* hybrid gene and copy number variation in *CFH* and *CFHRs* should be performed by multiplex ligation-dependent probe amplification (MLPA) (17). Additionally, because 6%-10% of aHUS patients have antibodies that bind to the C terminal region of factor H, and because the prevalence of anti-CFH in Korean children is higher than in other countries (8,19), autoantibodies against factor H should be performed in an appropriately accredited laboratory (94).

Recommendations

Screening for complementary abnormalities measuring serum levels (C3, C4, CFH, CFI, CFB, anti-CFH antibody) and expression of MCP in peripheral blood mononuclear cells using flow cytometry should be performed for aHUS patients (grade 2B).

MANAGEMENT

Supportive treatment

Any patient suspected of having aHUS should be transferred to a specialized center where dialysis and PEX facilities are available. Platelet transfusion is contraindicated unless the patient is bleeding or when a surgical procedure carrying a risk of bleeding is necessary. The protection of peripheral and central veins is important in patients with aHUS who need long-term vascular access for hemodialysis or PEX. Infections can trigger the relapse of aHUS, and appropriate treatment is necessary (92).

Plasma therapy

All patients who are clinically suspected of having aHUS should be offered a trial of PEX and/or plasma infusion (PI) as early as possible (17,31,92). Since the laboratory findings including complement and ADAMTS13 are usually not available when the patient presents with clinical symptoms of aHUS, the guidelines recommend plasma therapy to be started within 24 hours of presentations including renal insufficiency, unexplained thrombocytopenia and a microangiopathic hemolytic anemia with a normal international normalized ratio and partial thromboplastin time. PEX is an alternative option if eculizumab is not available, with an exchange of 1.5 plasma volumes (60-75 mL/kg) per session and with fresh-frozen plasma (FFP) for compensation. When PEX cannot be performed, PI (10-20 mL/kg) should be administered. Patients receive PEX or PI daily from 5 days up to 2 weeks during the acute phase until the platelet count, lactate dehydrogenase (LDH), and hemoglobin levels have normalized and the renal function shows signs of improvement. When disease activity is controlled by daily PEX, the subsequent frequency is 5 times per week for 2 weeks, and then 3 times per week for the subsequent 2 weeks (92). The frequency may be reduced from weekly to every 2 to 4 weeks as a long-term maintenance therapy. A Recent study suggested that the risk of ESRD after the first episode of aHUS was similar in the group with low-intensity plasma therapy and those with the high-intensity plasma therapy. Although the intensity of plasma therapy remains questioned, there is a clinical need for a more efficient treatment in patients with aHUS because of severe renal outcomes (56). The further frequency of plasma therapy has to be decided according to the genetic information and clinical response to plasma therapy. In patients with an *MCP/CD46* mutation, the withdrawal of plasma therapy is possible because MCP is not a circulating protein. An attempt to withdraw plasma therapy can be considered in patients without a relapse of HUS, despite tapering of PEX/PI to monthly administration (92). Although PEX/PI induced remission in 55%-80% of episodes in patients with aHUS in the Italian cohort, 48% of children and 67% of adults died or progressed to ESRD during the 3-year follow-up period (31).

Recommendations

All patients who are clinically suspected of having aHUS should be offered a trial of PEX and/or PI if eculizumab is not available (grade 1C).

Kidney transplantation

The risk of HUS recurrence after kidney transplantation varies according to the underlying genetic abnormality. Renal transplantation alone is not recommended for patients with a *CFH* or *CFI* mutation because of the poor outcome, with 80% of patients losing their graft due to a recurrence of the disease within

2 years. In patients with an *MCP/CD46* mutation alone, the risk of recurrence post-transplantation is low. Patients with a *C3* or *CFB* mutation show a significant risk of disease recurrence post-transplantation. No post-transplantation recurrence has been observed to date in patients with a *DGKE* mutation. Patients with an anti-factor H autoantibody should be treated with a PEX combination with Rituximab to minimize the antibody titer before proceeding to renal transplantation (17). Living-related renal transplantation alone should be avoided in cases of aHUS (12,17,92). PEX/PI for post-transplant recurrence usually failed to prevent graft loss, and prophylactic PEX/PI was recommended. According to the Consensus Study Group, one PEX with FFP (60-75 mL/kg) should be performed within 4-6 hours before graft reperfusion, FFP (10-20 mL/kg) should be infused during surgery, and PEX with FFP (60-75 mL/kg) should be continued daily for at least 5 days, followed by 5 sessions per week for 2 weeks, and then 3 sessions per week for 2 weeks, after which it should be tapered on a case-by-case basis. Recently, prophylactic eculizumab treatment for patients at high risk for post-transplant recurrence has been considered (95).

Recommendations

Patients should be informed that the risk of disease recurrence after renal transplantation varies according to the causative mutations. Patients with an anti-factor H autoantibody should be treated with a PEX combination with Rituximab to minimize the antibody titer before proceeding to renal transplantation. Living-related renal transplantation alone should be avoided in cases of aHUS (grade 1C).

Liver transplantation

Because *CFH*, *CFI*, *CFB*, and *C3* are synthesized in the liver, an isolated liver transplantation or a combined liver and kidney transplantation may be an option for patients with preserved eGFR, despite a severe and/or relapsing course, and for patients with a *CFH*, *CFI*, *CFB*, or *C3* mutation, complications, or no benefit from PEX/PI and no access to eculizumab treatment (12,17,92,95).

Recommendations

Isolated liver or combined liver-kidney transplantation may be performed for patients with a *CFH*, *CFI*, *CFB*, or *C3* mutation (grade 2C).

Terminal complement blockade (eculizumab)

Eculizumab has been used successfully in patients with aHUS since 2009 (96), and it received approval for the treatment of aHUS in the United States and Europe in late 2011. Eculizumab reduces terminal complement activation (C5b-9, membrane attack complex). Eculizumab therapy for patients with aHUS also reduces inflammation, endothelial damage, thrombosis,

and renal injury. Therefore, eculizumab therapy reduces the ongoing risk of systemic TMA and progression to organ damage in patients with aHUS (97).

Eculizumab therapy for aHUS is usually delayed for several days because it takes several days to obtain baseline ADAMTS13 activity results, which are necessary for the differential diagnosis between aHUS and TTP. However, eculizumab therapy should be considered as a first-line therapy for patients who already have had aHUS diagnosed or who have had mutation results for aHUS (72). Because TTP is less common in children, and because plasma exchange therapy is ineffective in patients with aHUS, it is also important to start eculizumab therapy as soon as possible in pediatric patients who are suspected of having aHUS (12).

Because eculizumab therapy increases the risk of meningococcal infections, patients should receive a meningococcal vaccination at least 2 weeks prior to receiving the first dose of eculizumab. However, eculizumab therapy usually cannot be delayed in patients with aHUS. Therefore, additional prophylactic antibiotics for 2 weeks (ciprofloxacin 500 mg twice daily, rifampin 600 mg twice daily, or penicillin VK 250 mg four times daily) should be considered for patients with aHUS who are beginning eculizumab therapy (72). Eculizumab therapy is usually initiated intravenously at a dose of 900 mg weekly for the first 4 weeks, followed by 1,200 mg for the fifth dose 1 week later, and then 1,200 mg every other week thereafter. Dose adjustments should be considered for pediatric patients with body weight

< 40 kg (12,72). The recommended dosage and schedule are summarized in Table 3 (12).

Whereas improvement of thrombocytopenia and elevated LDH occur more quickly after eculizumab therapy, recovery of renal function and other end-organ injuries present may take longer. Therefore, recovery from thrombocytopenia is used as a surrogate marker for activity of complement-mediated TMA (10). With continuous therapy, a time-dependent improvement of the estimated GFR is usually observed. Some patients eventually discontinued their previous dialysis. Patients with aHUS who undergo eculizumab therapy have an approximately 50% lower risk of reaching ESRD within 3 months of an aHUS episode compared with historical controls (98). Life-long eculizumab maintenance therapy is usually required for aHUS (10). If aHUS patients discontinue eculizumab treatment, then they

Table 3. Recommended dosage and schedule of eculizumab in patients with aHUS

Body weight	Induction period	Maintenance period
≥ 40 kg	900 mg/wk × 4 doses	1,200 mg during week 5, then 1,200 mg every 2 wk
From 30 kg to < 40 kg	600 mg/wk × 2 doses	900 mg during week 3, then 900 mg every 2 wk
From 20 kg to < 30 kg	600 mg/wk × 2 doses	600 mg during week 3, then 600 mg every 2 wk
From 10 kg to < 20 kg	600 mg/wk × 1 dose	300 mg during week 2, then 300 mg every 2 wk
From 5 kg to < 10 kg	300 mg/wk × 1 dose	300 mg during week 2, then 300 mg every 3 wk

aHUS, atypical hemolytic uremic syndrome.

Table 4. Recommendations for the diagnosis and management of atypical hemolytic uremic syndrome

Category	Contents	Strength of recommendations and quality of evidence
Diagnosis	aHUS is suspected in patients with TMA without a secondary cause, ADAMTS13 activity > 10%, without evidence of STEC-HUS	1B
	Tests for ADAMTS13 activity should be performed for all patients with suspected aHUS	1B
	The specimen for testing ADAMTS13 activity should be packaged and shipped to the reference laboratory after freezing to preserve the enzyme activity	1B
	Tests for Shiga toxin/EHEC to exclude STEC-HUS should be performed for all patients suspected aHUS	1B
	Tests for plasma homocysteine, methionine, and methyl-malonic acid to exclude cobalamin defect HUS are recommended for all patients with suspected aHUS	2B
	Screening for complementary abnormalities measuring serum levels (C3, C4, CFH, CFI, CFB, anti-CFH antibody) and expression of MCP in peripheral blood mononuclear cells using flow cytometry abnormalities is recommended for aHUS patients	2B
	Genetic screening for complementary abnormalities is recommended for aHUS patients	2B
	Tissue biopsies could be considered on a case-by-case basis for patients with suspected aHUS	2C
	Other laboratory tests for rare conditions associated with TMAs may be helpful in differentiating the causes of TMAs: DIC panel, autoimmune serology, PNH screening by flow cytometry, and HIV screening	1B
Management	All patients who are clinically suspected of having aHUS should be offered a trial of PEX and/or plasma infusions if eculizumab is not available	1C
	Liver-related renal transplantation alone should be avoided in cases of aHUS	1C
	An isolated liver transplantation or a combined liver and kidney transplantation may be an option for patients with a <i>CFH</i> , <i>CFI</i> , <i>CFB</i> , or <i>C3</i> mutation	2C
	Eculizumab is recommended as a first-line treatment for patients with symptomatic aHUS	1C
	All patients receiving eculizumab should receive a meningococcal vaccination prior to receiving the first dose of eculizumab	1A
	To prevent recurrent episodes, patients with aHUS should be educated to avoid the identified trigger factors as much as possible after achieving clinical remission	1C

aHUS, atypical hemolytic uremic syndrome; CFB, complement factor B; CFH, complement factor H; CFI, complement factor I; DIC, disseminated intravascular coagulation; EHEC, enterohemorrhagic *Escherichia coli*; HIV, human immunodeficiency virus; MCP, membrane cofactor protein; PEX, plasma exchange; PNH, paroxysmal nocturnal hemoglobinuria; STEC-HUS, Shiga toxin-producing *Escherichia coli* hemolytic uremic syndrome; TMA, thrombotic micro-angiopathy.

should be monitored closely for signs and symptoms of severe complications (99). Monitoring of the complement function test may allow a safe reduction of eculizumab therapy when patients remain in sustained remission (100). However, a continuation of eculizumab therapy is recommended for kidney transplant recipients with *CFH* mutations, for anti-*CFH* antibody-positive patients with an antibody titer < 2.5-times the upper limit of normal, and for patients with GFR < 20 mL/min/1.73 m² (101). Because of another acute episode of aHUS after any complement-activating clinical event (infection, surgery, or pregnancy), careful monitoring and education should be emphasized for patients who have discontinued eculizumab.

Recommendations

Eculizumab is recommended for patients with symptomatic aHUS (grade 1C). All patients receiving eculizumab should receive a meningococcal vaccination prior to receiving the first dose of eculizumab (grade 1A).

Recommendations for the diagnosis and management of aHUS

The Korean aHUS Working Group suggested the recommendations for the diagnosis and management of aHUS (Table 4). Although the guidelines are developed based on the current evidence, there are still many limitations to apply each recommendation in real clinical practice because of limited resources in Korea. The guidelines are not intended to limit, but improve current practice on the management of aHUS. Therefore, these guidelines intend to provide Korean physicians on the general information only and do not replace professional medical practice.

DISCLOSURE

The authors have no potential conflicts of interest to disclose.

AUTHOR CONTRIBUTION

Conception and design of the study: Oh D, Cheong HI, Kim JS. Writing and critical revision of the manuscript: Cheong HI, Jo SK, Yoon SS, Cho H, Kim JS, Kim YO, Koo JR, Park Y, Park YS, Shin JI, Yoo KH, Oh D. Obtaining funding: Oh D, Cheong HI.

ORCID

Hae Il Cheong <http://orcid.org/0000-0001-7556-1265>
Sang Kyung Jo <http://orcid.org/0000-0002-0496-0258>
Sung-Soo Yoon <http://orcid.org/0000-0003-2591-7459>
Heeyeon Cho <http://orcid.org/0000-0003-3137-6054>
Jin Seok Kim <http://orcid.org/0000-0001-8986-8436>
Young Ok Kim <http://orcid.org/0000-0001-8131-7998>

Ja-Ryong Koo <http://orcid.org/0000-0003-4245-2569>
Yong Park <http://orcid.org/0000-0001-7909-6639>
Young Seo Park <http://orcid.org/0000-0001-7653-2036>
Jae Il Shin <http://orcid.org/0000-0003-2326-1820>
Kee Hwan Yoo <http://orcid.org/0000-0001-6490-4293>
Doyeun Oh <http://orcid.org/0000-0002-6981-3144>

REFERENCES

- Gasser C, Gautier E, Steck A, Siebenmann RE, Oechslin R. Hemolytic-uremic syndrome: bilateral necrosis of the renal cortex in acute acquired hemolytic anemia. *Schweiz Med Wochenschr* 1955; 85: 905-9.
- Gordjani N, Sutor AH, Zimmerhackl LB, Brandis M. Hemolytic uremic syndromes in childhood. *Semin Thromb Hemost* 1997; 23: 281-93.
- Noris M, Remuzzi G. Atypical hemolytic-uremic syndrome. *N Engl J Med* 2009; 361: 1676-87.
- Kavanagh D, Goodship TH, Richards A. Atypical hemolytic uremic syndrome. *Semin Nephrol* 2013; 33: 508-30.
- Warwicker P, Goodship TH, Donne RL, Pirson Y, Nicholls A, Ward RM, Turnpenny P, Goodship JA. Genetic studies into inherited and sporadic hemolytic uremic syndrome. *Kidney Int* 1998; 53: 836-44.
- Goicoechea de Jorge E, Harris CL, Esparza-Gordillo J, Carreras L, Arranz EA, Garrido CA, López-Trascasa M, Sánchez-Corral P, Morgan BP, Rodríguez de Córdoba S. Gain-of-function mutations in complement factor B are associated with atypical hemolytic uremic syndrome. *Proc Natl Acad Sci U S A* 2007; 104: 240-5.
- Noris M, Brioschi S, Caprioli J, Todeschini M, Bresin E, Porrati F, Gamba S, Remuzzi G; International Registry of Recurrent and Familial HUS/TTP. Familial haemolytic uraemic syndrome and an MCP mutation. *Lancet* 2003; 362: 1542-7.
- Dragon-Durey MA, Loirat C, Cloarec S, Macher MA, Blouin J, Nivet H, Weiss L, Fridman WH, Frémeaux-Bacchi V. Anti-Factor H autoantibodies associated with atypical hemolytic uremic syndrome. *J Am Soc Nephrol* 2005; 16: 555-63.
- Lemaire M, Frémeaux-Bacchi V, Schaefer F, Choi M, Tang WH, Le Quintrec M, Fakhouri F, Taque S, Nobili F, Martinez F, et al. Recessive mutations in DGKE cause atypical hemolytic-uremic syndrome. *Nat Genet* 2013; 45: 531-6.
- Legendre CM, Licht C, Muus P, Greenbaum LA, Babu S, Bedrosian C, Bingham C, Cohen DJ, Delmas Y, Douglas K, et al. Terminal complement inhibitor eculizumab in atypical hemolytic-uremic syndrome. *N Engl J Med* 2013; 368: 2169-81.
- Zuber J, Le Quintrec M, Krid S, Bertoye C, Gueutin V, Lahoche A, Heyne N, Ardissino G, Chatelet V, Noël LH, et al. Eculizumab for atypical hemolytic uremic syndrome recurrence in renal transplantation. *Am J Transplant* 2012; 12: 3337-54.
- Loirat C, Fakhouri F, Ariceta G, Besbas N, Bitzan M, Bjerre A, Coppo R, Emma F, Johnson S, Karpman D, et al. An international consensus approach to the management of atypical hemolytic uremic syndrome in children. *Pediatr Nephrol* 2016; 31: 15-39.
- Menne J, Nitschke M, Stingle R, Abu-Tair M, Beneke J, Bramstedt J, Bremer JP, Brunkhorst R, Busch V, Dengler R, et al. Validation of treatment strategies for enterohaemorrhagic *Escherichia coli* O104:H4 induced haemolytic uraemic syndrome: case-control study. *BMJ* 2012; 345: e4565.

14. Rock GA, Shumak KH, Buskard NA, Blanchette VS, Kelton JG, Nair RC, Spasoff RA; Canadian Apheresis Study Group. Comparison of plasma exchange with plasma infusion in the treatment of thrombotic thrombocytopenic purpura. *N Engl J Med* 1991; 325: 393-7.
15. Caprioli J, Noris M, Brioschi S, Pianetti G, Castelletti F, Bettinaglio P, Mele C, Bresin E, Cassis L, Gamba S, et al. Genetics of HUS: the impact of MCP, CFH, and IF mutations on clinical presentation, response to treatment, and outcome. *Blood* 2006; 108: 1267-79.
16. Ariceta G, Besbas N, Johnson S, Karpman D, Landau D, Licht C, Loirat C, Pecoraro C, Taylor CM, Van de Kar N, et al. Guideline for the investigation and initial therapy of diarrhea-negative hemolytic uremic syndrome. *Pediatr Nephrol* 2009; 24: 687-96.
17. Taylor CM, Machin S, Wigmore SJ, Goodship TH; working party from the Renal Association, the British Committee for Standards in Haematology and the British Transplantation Society. Clinical practice guidelines for the management of atypical haemolytic uraemic syndrome in the United Kingdom. *Br J Haematol* 2010; 148: 37-47.
18. Johnson S, Stojanovic J, Ariceta G, Bitzan M, Besbas N, Frieling M, Karpman D, Landau D, Langman C, Licht C, et al. An audit analysis of a guideline for the investigation and initial therapy of diarrhea negative (atypical) hemolytic uremic syndrome. *Pediatr Nephrol* 2014; 29: 1967-78.
19. Lee JM, Park YS, Lee JH, Park SJ, Shin JI, Park YH, Yoo KH, Cho MH, Kim SY, Kim SH, et al. Atypical hemolytic uremic syndrome: Korean pediatric series. *Pediatr Int* 2015; 57: 431-8.
20. Cho HY, Lee BS, Moon KC, Ha IS, Cheong HI, Choi Y. Complete factor H deficiency-associated atypical hemolytic uremic syndrome in a neonate. *Pediatr Nephrol* 2007; 22: 874-80.
21. Kim JO, Lee SJ, Kim ES, Ko KH, Kim NK, Oh D. Analysis of genetic factors in 9 Korean adult patients with atypical hemolytic uremic syndrome. Proceedings of Korean Society on Thrombosis and Hemostasis 2015: 187.
22. Naudet P. Complement-mediated hemolytic uremic syndrome [Internet]. Available at http://www.uptodate.com/contents/complement-mediated-hemolytic-uremic-syndrome?source=search_result&search=Complement-mediated+hemolytic+uremic+syndrome&selectedTitle=1%7E36 [accessed on 15 November 2015].
23. Nester CM, Barbour T, de Cordoba SR, Dragon-Durey MA, Fremeaux-Bacchi V, Goodship TH, Kavanagh D, Noris M, Pickering M, Sanchez-Corral P, et al. Atypical aHUS: State of the art. *Mol Immunol* 2015; 67: 31-42.
24. George JN, Nester CM. Syndromes of thrombotic microangiopathy. *N Engl J Med* 2014; 371: 1847-8.
25. Sawai T, Nangaku M, Ashida A, Fujimaru R, Hataya H, Hidaka Y, Kaname S, Okada H, Sato W, Yasuda T, et al. Diagnostic criteria for atypical hemolytic uremic syndrome proposed by the Joint Committee of the Japanese Society of Nephrology and the Japan Pediatric Society. *Pediatr Int* 2014; 56: 1-5.
26. Ohanian M, Cable C, Halka K. Eculizumab safely reverses neurologic impairment and eliminates need for dialysis in severe atypical hemolytic uremic syndrome. *Clin Pharmacol* 2011; 3: 5-12.
27. Zimmerhackl LB, Besbas N, Jungraithmayr T, van de Kar N, Karch H, Karpman D, Landau D, Loirat C, Proesmans W, Prüfer F, et al. Epidemiology, clinical presentation, and pathophysiology of atypical and recurrent hemolytic uremic syndrome. *Semin Thromb Hemost* 2006; 32: 113-20.
28. Fujimura Y, Matsumoto M. Registry of 919 patients with thrombotic microangiopathies across Japan: database of Nara Medical University during 1998-2008. *Intern Med* 2010; 49: 7-15.
29. Licht C, Ardisino G, Ariceta G, Cohen DJ, Gasteyger C, Greenbaum LA, Johnson SA, Ogawa M, Schaefer FS, Walle JV, et al. Characteristics of 681 patients with atypical hemolytic uremic syndrome in the global aHUS registry. Proceedings of 2015 American Society of Nephrology (ASN) Annual Meeting; 2015 Nov 3-8; San Diego, CA.
30. Sellier-Leclerc AL, Fremeaux-Bacchi V, Dragon-Durey MA, Macher MA, Naudet P, Guest G, Boudailliez B, Bouissou F, Deschenes G, Gie S, et al. Differential impact of complement mutations on clinical characteristics in atypical hemolytic uremic syndrome. *J Am Soc Nephrol* 2007; 18: 2392-400.
31. Noris M, Caprioli J, Bresin E, Mossali C, Pianetti G, Gamba S, Daina E, Fenili C, Castelletti F, Sorosina A, et al. Relative role of genetic complement abnormalities in sporadic and familial aHUS and their impact on clinical phenotype. *Clin J Am Soc Nephrol* 2010; 5: 1844-59.
32. Sullivan M, Erlic Z, Hoffmann MM, Arbeiter K, Patzer L, Budde K, Hoppe B, Zeier M, Lhotka K, Rybicki LA, et al. Epidemiological approach to identifying genetic predispositions for atypical hemolytic uremic syndrome. *Ann Hum Genet* 2010; 74: 17-26.
33. Westra D, Volokhina E, van der Heijden E, Vos A, Huigen M, Jansen J, van Kaauwen E, van der Velden T, van de Kar N, van den Heuvel L. Genetic disorders in complement (regulating) genes in patients with atypical haemolytic uraemic syndrome (aHUS). *Nephrol Dial Transplant* 2010; 25: 2195-202.
34. Esparza-Gordillo J, Goicoechea de Jorge E, Buil A, Carreras Berges L, López-Trascasa M, Sánchez-Corral P, Rodríguez de Córdoba S. Predisposition to atypical hemolytic uremic syndrome involves the concurrence of different susceptibility alleles in the regulators of complement activation gene cluster in 1q32. *Hum Mol Genet* 2005; 14: 703-12.
35. Dragon-Durey MA, Blanc C, Marliot F, Loirat C, Blouin J, Sautes-Fridman C, Fridman WH, Frémeaux-Bacchi V. The high frequency of complement factor H related CFHR1 gene deletion is restricted to specific subgroups of patients with atypical haemolytic uraemic syndrome. *J Med Genet* 2009; 46: 447-50.
36. Bienaimé F, Dragon-Durey MA, Regnier CH, Nilsson SC, Kwan WH, Blouin J, Jablonski M, Renault N, Rameix-Welti MA, Loirat C, et al. Mutations in components of complement influence the outcome of Factor I-associated atypical hemolytic uremic syndrome. *Kidney Int* 2010; 77: 339-49.
37. Noris M, Mescia F, Remuzzi G. STEC-HUS, atypical HUS and TTP are all diseases of complement activation. *Nat Rev Nephrol* 2012; 8: 622-33.
38. Rayes J, Roumenina LT, Dimitrov JD, Repessé Y, Ing M, Christophe O, Jokiranta TS, Halbwachs-Mecarelli L, Borel-Derlon A, Kaveri SV, et al. The interaction between factor H and VWF increases factor H cofactor activity and regulates VWF prothrombotic status. *Blood* 2014; 123: 121-5.
39. Sadler JE. What's new in the diagnosis and pathophysiology of thrombotic thrombocytopenic purpura. *Hematology Am Soc Hematol Educ Program* 2015; 2015: 631-6.
40. Tsai HM. Untying the knot of thrombotic thrombocytopenic purpura and atypical hemolytic uremic syndrome. *Am J Med* 2013; 126: 200-9.
41. Mele C, Lemaire M, Iatropoulos P, Piras R, Bresin E, Bettoni S, Bick D, Helbling D, Veith R, Valoti E, et al. Characterization of a new DGKE intronic mutation in genetically unsolved cases of familial atypical hemolytic uremic syndrome. *Clin J Am Soc Nephrol* 2015; 10: 1011-9.
42. Bu F, Maga T, Meyer NC, Wang K, Thomas CP, Nester CM, Smith RJ. Comprehensive genetic analysis of complement and coagulation genes in

- atypical hemolytic uremic syndrome. *J Am Soc Nephrol* 2014; 25: 55-64.
43. Hyvärinen S, Jokiranta TS. Minor role of plasminogen in complement activation on cell surfaces. *PLoS One* 2015; 10: e0143707.
 44. Sharma AP, Greenberg CR, Prasad AN, Prasad C. Hemolytic uremic syndrome (HUS) secondary to cobalamin C (cblC) disorder. *Pediatr Nephrol* 2007; 22: 2097-103.
 45. Labrune P, Zittoun J, Duvaltier I, Trioche P, Marquet J, Niaudet P, Odièvre M. Haemolytic uraemic syndrome and pulmonary hypertension in a patient with methionine synthase deficiency. *Eur J Pediatr* 1999; 158: 734-9.
 46. Gottschall JL, Neahring B, McFarland JG, Wu GG, Weitekamp LA, Aster RH. Quinine-induced immune thrombocytopenia with hemolytic uremic syndrome: clinical and serological findings in nine patients and review of literature. *Am J Hematol* 1994; 47: 283-9.
 47. Maga TK, Nishimura CJ, Weaver AE, Frees KL, Smith RJ. Mutations in alternative pathway complement proteins in American patients with atypical hemolytic uremic syndrome. *Hum Mutat* 2010; 31: E1445-60.
 48. Lee BH, Kwak SH, Shin JI, Lee SH, Choi HJ, Kang HG, Ha IS, Lee JS, Dragon-Durey MA, Choi Y, et al. Atypical hemolytic uremic syndrome associated with complement factor H autoantibodies and CFHR1/CFHR3 deficiency. *Pediatr Res* 2009; 66: 336-40.
 49. Webb RF, Ramirez AM, Hocken AG, Pettit JE. Acute intravascular haemolysis due to quinine. *N Z Med J* 1980; 91: 14-6.
 50. Fakhouri F, Roumenina L, Provot F, Sallée M, Caillard S, Couzi L, Essig M, Ribes D, Dragon-Durey MA, Bridoux F, et al. Pregnancy-associated hemolytic uremic syndrome revisited in the era of complement gene mutations. *J Am Soc Nephrol* 2010; 21: 859-67.
 51. Lechner K, Obermeier HL. Cancer-related microangiopathic hemolytic anemia: clinical and laboratory features in 168 reported cases. *Medicine (Baltimore)* 2012; 91: 195-205.
 52. Ho VT, Cutler C, Carter S, Martin P, Adams R, Horowitz M, Ferrara J, Soiffer R, Giralt S. Blood and marrow transplant clinical trials network toxicity committee consensus summary: thrombotic microangiopathy after hematopoietic stem cell transplantation. *Biol Blood Marrow Transplant* 2005; 11: 571-5.
 53. Kavanagh D, Goodship T. Genetics and complement in atypical HUS. *Pediatr Nephrol* 2010; 25: 2431-42.
 54. Hofer J, Giner T, Józsi M. Complement factor H-antibody-associated hemolytic uremic syndrome: pathogenesis, clinical presentation, and treatment. *Semin Thromb Hemost* 2014; 40: 431-43.
 55. Laurence J. Atypical hemolytic uremic syndrome (aHUS): making the diagnosis. *Clin Adv Hematol Oncol* 2012; 10: 1-12.
 56. Fremeaux-Bacchi V, Fakhouri F, Garnier A, Bienaimé F, Dragon-Durey MA, Ngo S, Moulin B, Servais A, Provot F, Rostaing L, et al. Genetics and outcome of atypical hemolytic uremic syndrome: a nationwide French series comparing children and adults. *Clin J Am Soc Nephrol* 2013; 8: 554-62.
 57. Keir LS, Saleem MA. Current evidence for the role of complement in the pathogenesis of Shiga toxin haemolytic uraemic syndrome. *Pediatr Nephrol* 2014; 29: 1895-902.
 58. Poolpol K, Orth-Höller D, Speth C, Zipfel PF, Skerka C, de Córdoba SR, Brockmeyer J, Bielaszewska M, Würzner R. Interaction of Shiga toxin 2 with complement regulators of the factor H protein family. *Mol Immunol* 2014; 58: 77-84.
 59. Mehta RL, Kellum JA, Shah SV, Molitoris BA, Ronco C, Warnock DG, Levin A; Acute Kidney Injury Network. Acute Kidney Injury Network: report of an initiative to improve outcomes in acute kidney injury. *Crit Care* 2007; 11: R31.
 60. Thomas ME, Blaine C, Dawnay A, Devonald MA, Ftouh S, Laing C, Latchem S, Lewington A, Milford DV, Ostermann M. The definition of acute kidney injury and its use in practice. *Kidney Int* 2015; 87: 62-73.
 61. Reischl U, Youssef MT, Kilwinski J, Lehn N, Zhang WL, Karch H, Strockbine NA. Real-time fluorescence PCR assays for detection and characterization of Shiga toxin, intimin, and enterohemolysin genes from Shiga toxin-producing *Escherichia coli*. *J Clin Microbiol* 2002; 40: 2555-65.
 62. El Sayed Zaki M, El-Adrosy H. Diagnosis of Shiga toxin producing *Escherichia coli* infection, contribution of genetic amplification technique. *Microbes Infect* 2007; 9: 200-3.
 63. Pulz M, Matussek A, Monazahian M, Tittel A, Nikolic E, Hartmann M, Bellin T, Buer J, Gunzer F. Comparison of a shiga toxin enzyme-linked immunosorbent assay and two types of PCR for detection of shiga toxin-producing *Escherichia coli* in human stool specimens. *J Clin Microbiol* 2003; 41: 4671-5.
 64. Teel LD, Daly JA, Jerris RC, Maul D, Svanas G, O'Brien AD, Park CH. Rapid detection of Shiga toxin-producing *Escherichia coli* by optical immunoassay. *J Clin Microbiol* 2007; 45: 3377-80.
 65. Park CH, Kim HJ, Hixon DL, Bubert A. Evaluation of the duopath verotoxin test for detection of shiga toxins in cultures of human stools. *J Clin Microbiol* 2003; 41: 2650-3.
 66. Kehl KS, Havens P, Behnke CE, Acheson DW. Evaluation of the premier EHEC assay for detection of Shiga toxin-producing *Escherichia coli*. *J Clin Microbiol* 1997; 35: 2051-4.
 67. Gavin PJ, Peterson LR, Pasquariello AC, Blackburn J, Hamming MG, Kuo KJ, Thomson RB Jr. Evaluation of performance and potential clinical impact of ProSpecT Shiga toxin *Escherichia coli* microplate assay for detection of Shiga Toxin-producing *E. coli* in stool samples. *J Clin Microbiol* 2004; 42: 1652-6.
 68. Vallières E, Saint-Jean M, Rallu F. Comparison of three different methods for detection of Shiga toxin-producing *Escherichia coli* in a tertiary pediatric care center. *J Clin Microbiol* 2013; 51: 481-6.
 69. Furlan M, Robles R, Galbusera M, Remuzzi G, Kyrle PA, Brenner B, Krause M, Scharer I, Aumann V, Mittler U, et al. von Willebrand factor-cleaving protease in thrombotic thrombocytopenic purpura and the hemolytic-uremic syndrome. *N Engl J Med* 1998; 339: 1578-84.
 70. Tsai HM, Lian EC. Antibodies to von Willebrand factor-cleaving protease in acute thrombotic thrombocytopenic purpura. *N Engl J Med* 1998; 339: 1585-94.
 71. Veyradier A, Obert B, Houllier A, Meyer D, Girma JP. Specific von Willebrand factor-cleaving protease in thrombotic microangiopathies: a study of 111 cases. *Blood* 2001; 98: 1765-72.
 72. Cataland SR, Wu HM. How I treat: the clinical differentiation and initial treatment of adult patients with atypical hemolytic uremic syndrome. *Blood* 2014; 123: 2478-84.
 73. Sarode R, Bandarenko N, Brecher ME, Kiss JE, Marques MB, Szczepiorkowski ZM, Winters JL. Thrombotic thrombocytopenic purpura: 2012 American Society for Apheresis (ASFA) consensus conference on classification, diagnosis, management, and future research. *J Clin Apher* 2014; 29: 148-67.
 74. Tsai HM. Thrombotic thrombocytopenic purpura and the atypical hemolytic uremic syndrome: an update. *Hematol Oncol Clin North Am* 2013; 27: 565-84.

75. Remuzzi G, Galbusera M, Noris M, Canciani MT, Daina E, Bresin E, Contaretti S, Caprioli J, Gamba S, Ruggenenti P, et al. Thrombotic thrombocytopenic purpura/hemolytic uremic syndrome. von Willebrand factor cleaving protease (ADAMTS13) is deficient in recurrent and familial thrombotic thrombocytopenic purpura and hemolytic uremic syndrome. *Blood* 2002; 100: 778-85.
76. Cataland SR, Wu HM. Atypical hemolytic uremic syndrome and thrombotic thrombocytopenic purpura: clinically differentiating the thrombotic microangiopathies. *Eur J Intern Med* 2013; 24: 486-91.
77. Bell WR, Braine HG, Ness PM, Kickler TS. Improved survival in thrombotic thrombocytopenic purpura-hemolytic uremic syndrome. Clinical experience in 108 patients. *N Engl J Med* 1991; 325: 398-403.
78. Mitra D, Jaffe EA, Weksler B, Hajjar KA, Soderland C, Laurence J. Thrombotic thrombocytopenic purpura and sporadic hemolytic-uremic syndrome plasmas induce apoptosis in restricted lineages of human microvascular endothelial cells. *Blood* 1997; 89: 1224-34.
79. Tsai HM. Pathophysiology of thrombotic thrombocytopenic purpura. *Int J Hematol* 2010; 91: 1-19.
80. Hosler GA, Cusumano AM, Hutchins GM. Thrombotic thrombocytopenic purpura and hemolytic uremic syndrome are distinct pathologic entities. A review of 56 autopsy cases. *Arch Pathol Lab Med* 2003; 127: 834-9.
81. Magro CM, Momtahn S, Mulvey JJ, Yassin AH, Kaplan RB, Laurence JC. Role of the skin biopsy in the diagnosis of atypical hemolytic uremic syndrome. *Am J Dermatopathol* 2015; 37: 349-56.
82. Coppo P, Bengoufa D, Veyradier A, Wolf M, Bussel A, Millot GA, Malot S, Heshmati F, Mira JP, Boulanger E, et al. Severe ADAMTS13 deficiency in adult idiopathic thrombotic microangiopathies defines a subset of patients characterized by various autoimmune manifestations, lower platelet count, and mild renal involvement. *Medicine (Baltimore)* 2004; 83: 233-44.
83. Jang MJ, Chong SY, Kim IH, Kim JH, Jung CW, Kim JY, Park JC, Lee SM, Kim YK, Lee JE, et al. Clinical features of severe acquired ADAMTS13 deficiency in thrombotic thrombocytopenic purpura: the Korean TTP registry experience. *Int J Hematol* 2011; 93: 163-9.
84. Kremer Hovinga JA, Vesely SK, Terrell DR, Lämmle B, George JN. Survival and relapse in patients with thrombotic thrombocytopenic purpura. *Blood* 2010; 115: 1500-11.
85. Matsumoto M, Bennett CL, Isonishi A, Qureshi Z, Hori Y, Hayakawa M, Yoshida Y, Yagi H, Fujimura Y. Acquired idiopathic ADAMTS13 activity deficient thrombotic thrombocytopenic purpura in a population from Japan. *PLoS One* 2012; 7: e33029.
86. Zheng XL, Kaufman RM, Goodnough LT, Sadler JE. Effect of plasma exchange on plasma ADAMTS13 metalloprotease activity, inhibitor level, and clinical outcome in patients with idiopathic and nonidiopathic thrombotic thrombocytopenic purpura. *Blood* 2004; 103: 4043-9.
87. Gülleroglu K, Fidan K, Hançer VS, Bayrakci U, Baskin E, Soylemezoglu O. Neurologic involvement in atypical hemolytic uremic syndrome and successful treatment with eculizumab. *Pediatr Nephrol* 2013; 28: 827-30.
88. Ohanian M, Cable C, Halka K. Reduced dose maintenance eculizumab in atypical hemolytic uremic syndrome (aHUS): an update on a previous case report. *Clin Pharmacol* 2011; 3: 45-50.
89. Salem G, Flynn JM, Cataland SR. Profound neurological injury in a patient with atypical hemolytic uremic syndrome. *Ann Hematol* 2013; 92: 557-8.
90. George JN. How I treat patients with thrombotic thrombocytopenic purpura: 2010. *Blood* 2010; 116: 4060-9.
91. Coppo P, Schwarzing M, Buffet M, Wyncel A, Clabault K, Presne C, Poullin P, Malot S, Vanhille P, Azoulay E, et al. Predictive features of severe acquired ADAMTS13 deficiency in idiopathic thrombotic microangiopathies: the French TMA reference center experience. *PLoS One* 2010; 5: e10208.
92. Loirat C, Frémeaux-Bacchi V. Atypical hemolytic uremic syndrome. *Orphanet J Rare Dis* 2011; 6: 60.
93. Ståhl AL, Vaziri-Sani F, Heinen S, Kristofferson AC, Gydell KH, Raafat R, Gutierrez A, Beringer O, Zipfel PF, Karpman D. Factor H dysfunction in patients with atypical hemolytic uremic syndrome contributes to complement deposition on platelets and their activation. *Blood* 2008; 111: 5307-15.
94. Dragon-Durey MA, Blanc C, Roumenina LT, Poulain N, Ngo S, Bordereau P, Frémeaux-Bacchi V. Anti-factor H autoantibodies assay. *Methods Mol Biol* 2014; 1100: 249-56.
95. Saland JM, Ruggenenti P, Remuzzi G; Consensus Study Group. Liver-kidney transplantation to cure atypical hemolytic uremic syndrome. *J Am Soc Nephrol* 2009; 20: 940-9.
96. Nürnberger J, Philipp T, Witzke O, Opazo Saez A, Vester U, Baba HA, Kribben A, Zimmerhackl LB, Janecke AR, Nagel M, et al. Eculizumab for atypical hemolytic-uremic syndrome. *N Engl J Med* 2009; 360: 542-4.
97. Cofield R, Kukreja A, Bedard K, Yan Y, Mickle AP, Ogawa M, Bedrosian CL, Faas SJ. Eculizumab reduces complement activation, inflammation, endothelial damage, thrombosis, and renal injury markers in aHUS. *Blood* 2015; 125: 3253-62.
98. Fakhouri F, Delmas Y, Provot F, Barbet C, Karras A, Makdassi R, Courivaud C, Rifard K, Servais A, Allard C, et al. Insights from the use in clinical practice of eculizumab in adult patients with atypical hemolytic uremic syndrome affecting the native kidneys: an analysis of 19 cases. *Am J Kidney Dis* 2014; 63: 40-8.
99. Ardisino G, Testa S, Possenti I, Tel F, Paglialonga F, Salardi S, Tedeschi S, Belingheri M, Cugno M. Discontinuation of eculizumab maintenance treatment for atypical hemolytic uremic syndrome: a report of 10 cases. *Am J Kidney Dis* 2014; 64: 633-7.
100. Cugno M, Gualtierotti R, Possenti I, Testa S, Tel F, Griffini S, Grovetti E, Tedeschi S, Salardi S, Cresseri D, et al. Complement functional tests for monitoring eculizumab treatment in patients with atypical hemolytic uremic syndrome. *J Thromb Haemost* 2014; 12: 1440-8.
101. Ardisino G, Possenti I, Tel F, Testa S, Salardi S, Ladisa V. Discontinuation of eculizumab treatment in atypical hemolytic uremic syndrome: an update. *Am J Kidney Dis* 2015; 66: 172-3.