

Yonsei Med J 49(2):272 - 278, 2008
DOI 10.3349/ymj.2008.49.2.272

Clinical Significance of Microsatellite Instability in Sporadic Epithelial Ovarian Tumors

Bo-Sung Yoon,¹ Young-Tae Kim,² Jae-Hoon Kim,² Sang-Wun Kim,² Eun-Ji Nam,² Nam-Hoon Cho,³ Jae-Wook Kim,⁴ and Sunghoon Kim²

¹Department of Obstetrics and Gynecology, College of Medicine, Pochon CHA University, Seoul; ²Department of Obstetrics and Gynecology, Women's Cancer Clinic, Yonsei University College of Medicine, Seoul; ³Department of Pathology, Yonsei University College of Medicine, Seoul; ⁴Department of Obstetrics and Gynecology, Kwandong University, Myongii Hospital, Seoul, Korea.

Purpose: We evaluated the expression of microsatellite instability (MSI) in sporadic ovarian tumors using 5 standard and 9 new MSI markers to determine the clinical significance of MSI in sporadic epithelial ovarian tumors. **Materials and Methods:** MSI was examined in 21 borderline and 25 malignant ovarian tumors. Polymerase chain reaction (PCR) was performed using the 5 markers recommended by the National Cancer Institute (NCI) for colon cancer and 9 additional markers. MSI was determined using fractional analysis by mixing the PCR products and size markers. **Results:** Using the 5 conventional MSI markers, MSI was found in 4 of 46 (8.6%) ovarian tumors, including 2 of 21 (9.5%) borderline ovarian tumors and 2 of 25 (8%) malignant ovarian tumors. Using the 9 additional MSI markers, MSI was observed in 7 of 46 (15.2%) ovarian tumors, including 3 of 21 (14.3%) borderline ovarian tumors and 4 of 25 (16%) malignant ovarian tumors. There was no statistically significant difference between MSI and clinicopathological factors, including histology and stage, although there was a trend toward an increased incidence of MSI in the serous type. **Conclusion:** MSI was infrequent in ovarian tumors, including both borderline and malignant tumors. MSI was found to be uncommon in sporadic ovarian tumors, even by using additional MSI markers. The clinical significance of MSI is not strong in patients with sporadic ovarian tumors.

Key Words: Microsatellite instability, polymerase chain reaction, ovarian neoplasms

INTRODUCTION

Microsatellites are short tandem repeats of DNA bases scattered throughout the genome, and vary in size from tens to hundreds of bases. Microsatellite regions are at particular risk of mutation such as the insertion or deletion of repeating units during DNA replication; this change in length is called MSI.¹ In normal tissues, the mismatch repair (MMR) system identifies and excises these abnormalities that occur during DNA replication. Therefore, a defect in the MMR system, including the proteins hMLH1, hMLH3, hMSH2, hMSH3, hMSH6, hPMS1, and hPMS2, results in MSI.²

Because defects in DNA mismatch repair are related mainly to inherited mutations, MSI occurs in about 90% of hereditary non-polyposis colorectal cancer (HNPCC).³ However, MSI has also been observed in a variety of sporadic cancers, including those of the colon, endometrium, pancreas, and bladder.⁴⁻⁷ The potential significance of MSI in some tumors has been emphasized, and MSI has been reported to play roles in tumor diagnosis, prognosis, response to treatment, and tumor biology.⁸

The incidence of MSI depends on which loci are investigated, because of many microsatellite regions within the human genome. To overcome this confusion, the National Cancer Institute (NCI) introduced guidelines defining MSI in colorectal cancer.⁸ A panel of five microsatellite loci consisting of two mononucleotide repeats (Bat25 and Bat26) and three dinucleotide repeats (D2S123, D5S346, and D17S250) was established. When

Received June 5, 2007

Accepted October 1, 2007

This study was supported by Yonsei University Research Fund 6-2004-1035.

Reprint address: requests to Dr. Sunghoon Kim, Department of Obstetrics and Gynecology, Yonsei University College of Medicine, 250 Seongsanno, Seodaemun-gu, Seoul 120-752, Korea. Tel: 82-2-2228-2230, Fax: 82-2-313-8357, E-mail: shkim70@yuhs.ac

these criteria were applied to ovarian carcinoma, the reported frequency of high MSI was 11–14%.^{9,10} Using additional MSI markers, the frequency of MSI in ovarian carcinoma varies from 6 to 37%.^{10–15} Given these variable results, the prevalence of MSI in ovarian tumors is not yet clear. Therefore, we evaluated the occurrence of MSI in 21 borderline and 25 malignant ovarian tumors using both the five standard MSI markers and nine new MSI markers and determined clinical significance of MSI in sporadic epithelial ovarian tumors.

MATERIALS AND METHODS

Patients and tissue samples

Paired tumor and normal samples were retrieved from 46 patients with ovarian tumors who had been treated surgically at the Department of Obstetrics and Gynecology, Yonsei University Medical Center in Korea. The tumor samples included 21 borderline and 25 malignant ovarian tumors. None of the patients had a personal or family history of ovarian cancer or HNPCC syndrome. The tumors were classified according to the World Health Organization criteria and staged using the International Federation of Gynecology and Obstetrics (FIGO) staging system. Of the 46 ovarian tumors, 10 were serous, 26 mucinous, and 10 endometrioid. Of the 25 malignant ovarian tumors, 9, 3, and 13 were stages I, II, and III, respectively.

DNA isolation and polymerase chain reaction (PCR)

The tumor tissues were snap-frozen in liquid nitrogen and stored at -70°C. Genomic DNA was extracted from the frozen tumor tissues using a DNA extraction kit according to the manufacturer's guidelines. To isolate normal DNA, paraffin-embedded and formalin-fixed blocks were used. Microdissection was performed on some sections of the surgically resected gynecologic organs to confirm the normal tissues. Normal DNA was extracted from normal tissues using a kit according to the manufacturer's guidelines.

Tumor and normal DNA at 14 microsatellite markers were amplified by PCR. The markers used for the investigation included the National Cancer Institute Consensus Panel (BAT25, BAT26, D17S250, D2S123, and D5S346) and 9 other markers: the dinucleotides NME1, D3S1611, D10S197, and D11S904; the trinucleotide androgen receptor (AR); and the tetranucleotides D13S175, DxS981, DXS6800, and DXS6807. PCR was performed in a total volume of 5 µL, containing 0.5 µL of DNA template, 0.475 µL of each primer, and 2.5 µL of PCR MasterMix solution. PCR was carried out in a thermal cycler, beginning with a 15-min denaturing step at 95°C, followed by 30 cycles of 94°C for 45 s, 55°C for 45 s, and 72°C for 45 s, with a final 10-min extension at 72°C.

Microsatellite analysis

After PCR, 0.5 µL of each product was added to 0.5 µL of GS500 size marker and 10 µL of Hi-Di formamide. After 2 min at 95°C, the mixture was immediately immersed in an ice bath. The amplified fragments were separated by denaturing gel electrophoresis using an ABI PRISM 310 Genetic Analyzer (Applied Biosystems, Foster City, CA). The data were analyzed using GeneScan software (Applied Biosystems).

Microsatellite instability was defined as the presence of extra or shifted bands in comparison to the normal control. The tissues were classified as high MSI (MSI-H) if instability was noted in ≥ 30% of the loci investigated, low MSI (MSI-L) if instability was observed in <30% of the loci investigated, and stable tumors (MSS) if there was no instability.

Statistical analysis

Chi-square test or Fisher's exact test was used to analyze the differences between parameters using the program SPSS (version 12.0, Chicago, IL, USA). A difference was considered significant at $p < 0.05$.

RESULTS

DNA samples from 46 tumors and matched

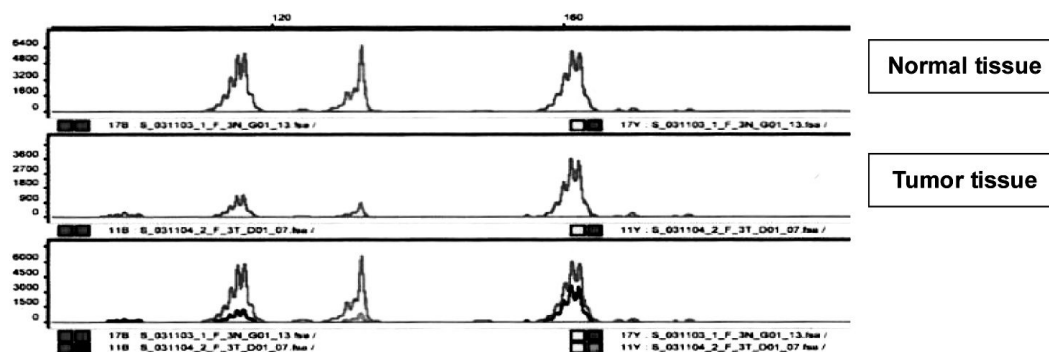

Fig. 1. Example of microsatellite analysis comparing normal DNA and tumor DNA. A case shows microsatellite instability (MSI) at BAT26.

normal samples were analyzed for MSI (Fig. 1). MSI was detected at the BAT25, BAT26, D2S123, NME1, D13S175, and DXS981 loci.

Applying the NCI consensus definition of MSI to the sporadic ovarian tumors, MSI was found in 4 of 46 (8.6%) ovarian tumors, including 2 of 21 (9.5%) borderline ovarian tumors (Table 1) and 2 of 25 (8%) malignant ovarian tumors (Table 2). The MSI loci were BAT25 and BAT26. Whereas all the borderline tumors with MSI were MSI-L tumors, one of the two malignant ovarian tumors with MSI was MSI-H.

When 9 more MSI markers were used to detect MSI in sporadic ovarian tumors, MSI was seen in 7 of 46 (15.2%) ovarian tumors, including 3 of 21 (14.3%) borderline ovarian tumors (Table 1) and 4 of 25 (16%) malignant ovarian tumors (Table 2). However, there was no MSI-H in any of these 7 cases.

To determine clinical significance of MSI in sporadic ovarian tumors, we evaluated the difference in MSI expression according to the histological type and stage. MSI was found in 3 of 10 (30%) serous tumors, 3 of 26 (11%) mucinous tumors, and 1 of 10 (10%) endometrioid tumors. The incidence of MSI was higher in the serous type, although the difference was not statistically significant. According to the stage of malignant ovarian tumors, MSI was observed in 1 of 9 (11%) cases of stage I disease, none of 3 cases of stage II, and 3 of 13 (23%) cases of stage III disease. There was no significant difference in MSI according to the stage of the malignant ovarian tumor.

DISCUSSION

MSI is caused by mutations in the mismatch repair genes. MSI has been implicated in the pathogenesis of colon, endometrial, and gastric carcinomas that occur in the setting of HNPCC syndrome, and also in a subset of sporadic cancers such as upper urinary tract, stomach, colon, and endometrial carcinomas.^{16,17}

In ovarian cancers, the reported incidence of MSI ranges from 0 to 37%, depending on the number and type of markers. Sood et al. first reported the incidence of MSI in ovarian cancer using the NCI criteria.⁹ Based on the NCI markers, 18% of tumors demonstrated MSI, of which 11% were MSI-H and the remaining 7% were MSI-L. By contrast, we found that only 4 of 46 (8.6%) ovarian tumors had MSI. Similar to our results, Alvi et al. observed MSI in 6.9% of sporadic ovarian cancer by applying the NCI criteria,¹⁸ whereas Gras et al. observed MSI in 3.8%,¹⁹ suggesting that the NCI standard-based MSI is infrequent in ovarian cancer.

When additional MSI markers such as mono-, di-, and tetranucleotides were added to the standard NCI markers, we found a slight increase in the rate of MSI. Sood et al. also reported an increase in the rate of MSI from 18% to 36% when additional MSI markers were added.⁹ In other cancer types, increased microsatellite changes at selected tetranucleotides have been reported to be important and are especially frequent in skin (75%), head and neck (56%), lung (51%), and bladder (21 - 40%) cancers.²⁰⁻²³ However, the observed increase of MSI with the additional MSI markers

Table 1. Patterns of MSI in Borderline Ovarian Tumors

Patient No.	Diagnosis	Histology	BAT26	D5S346	BAT25	D17S250	D2S123	NME1	D10S197	DXS981	AR	D3S1611	D13S175	D11S904	DXS6807	DXS6800	MSI status
																	5 markers 14 markers
1	Borderline	Endometrioid	○	○	○	○	○	○	○	○	○	○	○	○	NS	○	Stable
2	Borderline	Endometrioid	○	○	○	○	○	○	○	○	○	○	○	NS	○	NS	Stable
3	Borderline	Mucinous	○	○	○	○	○	○	○	○	○	○	○	○	○	○	Stable
4	Borderline	Mucinous	○	○	○	○	○	○	○	○	○	○	○	○	○	○	Stable
5	Borderline	Mucinous	○	○	NS	○	○	○	○	○	○	○	○	○	○	○	Stable
6	Borderline	Mucinous	○	○	○	○	○	○	○	○	○	○	○	○	○	○	Stable
7	Borderline	Mucinous	○	○	○	○	○	○	○	○	○	○	○	○	○	○	Stable
8	Borderline	Mucinous	○	○	○	○	○	○	○	○	○	○	○	○	NS	○	Stable
9	Borderline	Mucinous	○	○	○	○	○	○	○	○	○	○	○	○	○	○	Stable
10	Borderline	Mucinous	○	○	○	○	○	○	○	○	○	○	○	○	○	○	Stable
11	Borderline	Mucinous	○	○	○	○	○	○	○	●	○	○	●	○	○	○	Low
12	Borderline	Mucinous	○	○	●	○	○	○	○	○	○	○	○	○	○	○	Low
13	Borderline	Mucinous	○	○	○	○	○	○	○	○	○	○	○	○	○	○	Stable
14	Borderline	Mucinous	NS	○	○	○	○	○	○	○	○	○	○	○	○	○	Stable
15	Borderline	Mucinous	○	○	○	NS	○	○	○	○	○	○	○	○	○	○	Stable
16	Borderline	Mucinous	○	○	○	○	○	○	○	○	○	○	○	○	○	○	Stable
17	Borderline	Mucinous	○	○	○	○	○	○	○	○	○	○	○	○	○	○	Stable
18	Borderline	Mucinous	○	○	○	○	○	○	○	○	○	○	○	○	○	○	Stable
19	Borderline	Mucinous	○	○	○	○	○	○	○	○	○	○	○	○	○	○	Stable
20	Borderline	Serous	●	○	○	○	○	○	○	○	○	○	○	○	○	○	Low
21	Borderline	Serous	NS	NS	○	○	○	○	○	○	○	○	○	○	○	○	Stable

○, microsatellite stable; ●, microsatellite instability; NS, no result.

Table 2.

Patient No.	Diagnosis	Histology	BAT26 D5S346 BAT25 D17S250 D2S123														NME1 D10S197 DXS981 AR D3S1611 D13S175 D11S904 DXS6807 DXS6800														MSI status																																																																																																																																																																																																																																																																																																																																																																																																																																																																																																																																																																																																																																																																																																																																																																																																																																																																																																																																																																																																																																																																																																																																																																																																																																																																																
																															5 markers	14 markers																																																																																																																																																																																																																																																																																																																																																																																																																																																																																																																																																																																																																																																																																																																																																																																																																																																																																																																																																																																																																																																																																																																																																																																																																																																																															
1	Malignant	Endometrioid	○	○	○	○	○	○	○	○	○	○	○	○	○	○	○	○	○	○	○	○	○	○	○	○	○	○	○	○	○	○	○	○	○	○	○	○	○	○	○	○	○	○	○	○	○	○	○	○	○	○	○	○	○	○	○	○	○	○	○	○	○	○	○	○	○	○	○	○	○	○	○	○	○	○	○	○	○	○	○	○	○	○	○	○	○	○	○	○	○	○	○	○	○	○	○	○	○	○	○	○	○	○	○	○	○	○	○	○	○	○	○	○	○	○	○	○	○	○	○	○	○	○	○	○	○	○	○	○	○	○	○	○	○	○	○	○	○	○	○	○	○	○	○	○	○	○	○	○	○	○	○	○	○	○	○	○	○	○	○	○	○	○	○	○	○	○	○	○	○	○	○	○	○	○	○	○	○	○	○	○	○	○	○	○	○	○	○	○	○	○	○	○	○	○	○	○	○	○	○	○	○	○	○	○	○	○	○	○	○	○	○	○	○	○	○	○	○	○	○	○	○	○	○	○	○	○	○	○	○	○	○	○	○	○	○	○	○	○	○	○	○	○	○	○	○	○	○	○	○	○	○	○	○	○	○	○	○	○	○	○	○	○	○	○	○	○	○	○	○	○	○	○	○	○	○	○	○	○	○	○	○	○	○	○	○	○	○	○	○	○	○	○	○	○	○	○	○	○	○	○	○	○	○	○	○	○	○	○	○	○	○	○	○	○	○	○	○	○	○	○	○	○	○	○	○	○	○	○	○	○	○	○	○	○	○	○	○	○	○	○	○	○	○	○	○	○	○	○	○	○	○	○	○	○	○	○	○	○	○	○	○	○	○	○	○	○	○	○	○	○	○	○	○	○	○	○	○	○	○	○	○	○	○	○	○	○	○	○	○	○	○	○	○	○	○	○	○	○	○	○	○	○	○	○	○	○	○	○	○	○	○	○	○	○	○	○	○	○	○	○	○	○	○	○	○	○	○	○	○	○	○	○	○	○	○	○	○	○	○	○	○	○	○	○	○	○	○	○	○	○	○	○	○	○	○	○	○	○	○	○	○	○	○	○	○	○	○	○	○	○	○	○	○	○	○	○	○	○	○	○	○	○	○	○	○	○	○	○	○	○	○	○	○	○	○	○	○	○	○	○	○	○	○	○	○	○	○	○	○	○	○	○	○	○	○	○	○	○	○	○	○	○	○	○	○	○	○	○	○	○	○	○	○	○	○	○	○	○	○	○	○	○	○	○	○	○	○	○	○	○	○	○	○	○	○	○	○	○	○	○	○	○	○	○	○	○	○	○	○	○	○	○	○	○	○	○	○	○	○	○	○	○	○	○	○	○	○	○	○	○	○	○	○	○	○	○	○	○	○	○	○	○	○	○	○	○	○	○	○	○	○	○	○	○	○	○	○	○	○	○	○	○	○	○	○	○	○	○	○	○	○	○	○	○	○	○	○	○	○	○	○	○	○	○	○	○	○	○	○	○	○	○	○	○	○	○	○	○	○	○	○	○	○	○	○	○	○	○	○	○	○	○	○	○	○	○	○	○	○	○	○	○	○	○	○	○	○	○	○	○	○	○	○	○	○	○	○	○	○	○	○	○	○	○	○	○	○	○	○	○	○	○	○	○	○	○	○	○	○	○	○	○	○	○	○	○	○	○	○	○	○	○	○	○	○	○	○	○	○	○	○	○	○	○	○	○	○	○	○	○	○	○	○	○	○	○	○	○	○	○	○	○	○	○	○	○	○	○	○	○	○	○	○	○	○	○	○	○	○	○	○	○	○	○	○	○	○	○	○	○	○	○	○	○	○	○	○	○	○	○	○	○	○	○	○	○	○	○	○	○	○	○	○	○	○	○	○	○	○	○	○	○	○	○	○	○	○	○	○	○	○	○	○	○	○	○	○	○	○	○	○	○	○	○	○	○	○	○	○	○	○	○	○	○	○	○	○	○	○	○	○	○	○	○	○	○	○	○	○	○	○	○	○	○	○	○	○	○	○	○	○	○	○	○	○	○	○	○	○	○	○	○	○	○	○	○	○	○	○	○	○	○	○	○	○	○	○	○	○	○	○	○	○	○	○	○	○	○	○	○	○	○	○	○	○	○	○	○	○	○	○	○	○	○	○	○	○	○	○	○	○	○	○	○	○	○	○	○	○	○	○	○	○	○	○	○	○	○	○	○	○	○	○	○	○	○	○	○	○	○	○	○	○	○	○	○	○	○	○	○	○	○	○	○	○	○	○	○	○	○	○	○	○	○	○	○	○	○	○	○	○	○	○	○	○	○	○	○	○	○	○	○	○	○	○	○	○	○	○	○	○	○	○	○	○	○	○	○	○	○	○	○	○	○	○	○	○	○	○	○	○	○	○	○	○	○	○	○	○	○	○	○	○	○	○	○	○	○	○	○	○	○	○	○	○	○	○	○	○	○	○	○	○	○	○	○	○	○	○	○	○	○	○	○	○	○	○	○	○	○	○	○	○	○	○	○	○	○	○	○	○	○	○	○	○	○	○	○	○	○	○	○	○	○	○	○	○	○	○	○	○	○	○	○	○	○	○	○	○	○	○	○	○	○	○	○	○	○	○	○	○	○	○	○	○	○	○	○	○	○	○	○	○	○	○	○	○	○	○	○	○	○	○	○	○	○	○	○	○	○	○	○	○	○	○	○	○	○	○	○	○	○	○	○	○	○	○	○	○	○	○	○	○	○	○	○	○	○	○	○	○	○	○	○	○	○	○	○	○	○	○	○	○	○	○	○	○	○	○	○	○	○	○	○	○	○	○	○	○	○	○	○	○	○	○	○	○	○	○	○	○	○	○	○	○	○	○	○	○	○	○	○	○	○	○	○	○	○	○	○	○

○, microsatellite stable; ●, microsatellite instability; NS, no result.

that we used was too weak to decide the usefulness of the additional MSI markers. In addition, the MSI-H observed by using the 5 standard MSI markers was downgraded to MSI-L when all 14 MSI markers were used, suggesting that additional MSI markers might not help detect MSI in sporadic ovarian tumors.

To determine the clinical significance of MSI in ovarian tumors, we evaluated the correlation between MSI-positive tumors and some clinicopathological factors. There was no statistically significant difference in the MSI rates according to histological type or stage. The MSI rate was higher in serous tumors than in endometrioid or mucinous tumors, although it was not statistically significant. Sood et al. also failed to find clinical significance of MSI in ovarian cancers.⁹ On the other hand, some investigators insist that MSI is more prevalent in the endometrioid type because ovarian endometrioid carcinoma is morphologically and biologically similar to the endometrial endometrioid carcinoma and is the most prevalent type of ovarian carcinoma in patients with HNPCC.¹⁹ Nevertheless, Singer et al. suggested that serous ovarian carcinoma had an intermediate frequency of MSI,²⁴ and Tangir et al. postulated that MSI is an important pathogenic mechanism in the development of serous tumors with low malignant potential.¹³

The lack of MSI in this study could possibly be due to the small number of samples. In addition, the variation in the apparent MSI frequency might have been due to the choice of microsatellites analyzed, analytical methodology, tissue preservation technique, and variable histology of ovarian cancer.

In conclusion, microsatellite instability was infrequent in both borderline and malignant ovarian tumors. Despite increasing the number of MSI markers, MSI was found to be not common in sporadic ovarian tumors. The clinical significance of MSI appears to be weak in patients with sporadic ovarian tumors. Therefore, further study of molecular events that are correlated with ovarian tumors is needed.

REFERENCES

1. Lawes DA, SenGupta SB, Boulos PB. The clinical importance and prognostic implications of microsatellite instability in sporadic cancer. *Eur J Surg Oncol* 2003;29:201-12.
2. Eshleman JR, Markowitz SD. Microsatellite instability in inherited and sporadic neoplasms. *Curr Opin Oncol* 1995;7:83-9.
3. Loeb LA. A mutator phenotype in cancer. *Cancer Res* 2001;61:3230-9.
4. Gryfe R, Kim H, Hsieh ET, Aronson MD, Holowaty EJ, Bull SB, et al. Tumor microsatellite instability and clinical outcome in young patients with colorectal cancer. *N Engl J Med* 2000;342:69-77.
5. Basil JB, Goodfellow PJ, Rader JS, Mutch DG, Herzog TJ. Clinical significance of microsatellite instability in endometrial carcinoma. *Cancer* 2000;89:1758-64.
6. Nakata B, Wang YQ, Yashiro M, Nishioka N, Tanaka H, Ohira M, et al. Prognostic value of microsatellite instability in resectable pancreatic cancer. *Clin Cancer Res* 2002;8:2536-40.
7. Catto JW, Meuth M, Hamdy FC. Genetic instability and transitional cell carcinoma of the bladder. *BJU Int* 2004;93:19-24.
8. Boland RC, Thibodeau SN, Hamilton SR, Sidransky D, Eshleman JR, Burt RW, et al. A National Cancer Institute Workshop on Microsatellite instability for cancer detection and familial predisposition: development of international criteria for the determination of microsatellite instability in colorectal cancer. *Cancer Res* 1998;58:5248-57.
9. Sood AK, Holmes R, Hendrix MJ, Buller RE. Application of the National Cancer Institute international criteria for determination of microsatellite instability in ovarian cancer. *Cancer Res* 2001;61:4371-4.
10. Sood AK, Buller RE. Genomic instability in ovarian cancer: a reassessment using an arbitrarily primed polymerase chain reaction. *Oncogene* 1996;13:2499-504.
11. King BL, Carcangiu ML, Carter D, Kiechle M, Pfisterer J, Pfleiderer A, et al. Microsatellite instability in ovarian neoplasms. *Br J Cancer* 1995;72:376-82.
12. Fujita M, Enomoto T, Yoshino K, Nomura T, Buzard GS, Inoue M, et al. Microsatellite instability and alterations in the hMSH2 gene in human ovarian cancer. *Int J Cancer* 1995;64:361-6.
13. Tangir J, Loughridge NS, Berkowitz RS, Muto MG, Bell DA, Welch WR, et al. Frequent microsatellite instability in epithelial borderline ovarian tumors. *Cancer Res* 1996;56:2501-5.
14. Arzimanoglou II, Lallas T, Osborne M, Barber HR, Gilbert F. Microsatellite instability differences between familial and sporadic ovarian cancers. *Carcinogenesis* 1996;17:1799-804.
15. Shih YC, Kerr J, Hurst TG, Khoo SK, Ward BG, Chenevix-Trench G. No evidence for microsatellite instability from allelotyping analysis of benign and low malignant potential ovarian neoplasms. *Gynecol Oncol* 1998;69:210-3.
16. Bacani J, Zwingerman R, Di Nicola N, Spencer S, Wegrynowski T, Mitchell K, et al. Tumor microsatellite

- instability in early onset gastric cancer. *J Mol Diagn* 2005;7:465-77.
17. Hartmann A, Zanardo L, Bocker-Edmonston T, Blaszyk H, Dietmaier W, Stoehr R, et al. Frequent microsatellite instability in sporadic tumors of the upper urinary tract. *Cancer Res* 2002;62:6796-802.
 18. Alvi AJ, Rader JS, Broggini M, Latif F, Maher ER. Microsatellite instability and mutational analysis of transforming growth factor beta receptor type II gene (TGFBR2) in sporadic ovarian cancer. *Mol Pathol* 2001; 54:240-3.
 19. Gras E, Catusus L, Argüelles R, Moreno-Bueno G, Palacios J, Gamallo C, et al. Microsatellite instability, MLH-1 promoter hypermethylation, and frameshift mutations at coding mononucleotide repeat microsatellites in ovarian tumors. *Cancer* 2001;92:2829-36.
 20. Ahrendt SA, Decker PA, Doffek K, Wang B, Xu L, Demeure MJ, et al. Microsatellite instability at selected tetranucleotide repeats is associated with p53 mutations in non-small cell lung cancer. *Cancer Res* 2000;60: 2488-91.
 21. Xu L, Chow J, Bonacum J, Eisenberger C, Ahrendt SA, Spafford M, et al. Microsatellite instability at AAAG repeat sequences in respiratory tract cancers. *Int J Cancer* 2001;91:200-4.
 22. Danaee H, Nelson HH, Karagas MR, Schned AR, Ashok TD, Hirao T, et al. Microsatellite instability at tetranucleotide repeats in skin and bladder cancer. *Oncogene* 2002;21:4894-9.
 23. Catto JW, Azzouzi AR, Amira N, Rehman I, Feeley KM, Cross SS, et al. Distinct patterns of microsatellite instability are seen in tumors of the urinary tract. *Oncogene* 2003;22:8699-706.
 24. Singer G, Kallinowski T, Hartmann A, Dietmaier W, Wild PJ, Schraml P, et al. Different types of microsatellite instability in ovarian carcinoma. *Int J Cancer* 2004;112:643-6.