

ORIGINAL ARTICLE

DOI: 10.3904/kjim.2009.24.3.238

Pretreatment with Darbepoetin Attenuates Renal Injury in a Rat Model of Cisplatin-Induced Nephrotoxicity

Dae Eun Choi¹, Jin Young Jeong¹, Beom Jin Lim², Kang Wook Lee¹, Young-Tai Shin¹, and Ki-Ryang Na¹Departments of ¹Internal Medicine and ²Pathology, Chungnam National University Hospital, Daejeon, Korea

Background/Aims: Darbepoetin alfa (DPO) exhibits comparable renoprotective effects to erythropoietin (EPO) in several animal models of acute renal injury. We examined whether DPO also attenuated renal injury in a rat model of cisplatin nephrotoxicity.

Methods: Male Spague-Dawley rats were divided into four groups: untreated, DPO-treated, cisplatin-injected, and DPO-treated cisplatin-injected. DPO pretreatment was conducted 24 hours after and just before cisplatin administration. Ninety-six hours after cisplatin administration, animals in all experimental groups were sacrificed. We examined serology; real-time reverse transcription polymerase chain reaction (RT-PCR) for TNF- α , Bcl-2, and MCP-1 gene expression; and Western blots for caspase-3. We also conducted terminal deoxynucleotidyl transferase dUTP nick end labeling (TUNEL) and light microscopy.

Results: Pretreatment with DPO significantly reduced the levels of blood urea nitrogen and serum creatinine, the magnitude of renal tubular epithelial damage, and renal gene expression of TNF- α , Fas, and MCP-1 in kidneys injured by cisplatin. Pretreatment with DPO significantly increased Bcl-2 mRNA levels in kidneys injured by cisplatin, and significantly reduced activated caspase-3 and TUNEL-positive cells.

Conclusions: DPO exhibits a renoprotective effect in experimental cisplatin-induced renal injury, the mechanism of which may involve DPO antiinflammatory and antiapoptotic effects. (**Korean J Intern Med 2009;24:238-246**)

Keywords: Darbepoetin alfa; Cisplatin; Apoptosis; Inflammation

INTRODUCTION

Cisplatin is one of the most effective anti-neoplastic agents used for treatment of various malignancies. However, 25-35% of patients who receive cisplatin experience nephrotoxicity to a varying degree [1]. Cisplatin causes tubular injury through multiple mechanisms, including hypoxia, oxidative stress, inflammation, and apoptosis. Furthermore, significant interactions among these various pathways may occur in cisplatin injury [2-6].

Recently, erythropoietin (EPO) was found to reduce injury caused by ischemiareperfusion in the brain, liver, heart, and kidney [7-10], and injury caused by cisplatin

and cyclosporine [11,12]. EPO has anti-apoptotic and anti-inflammatory properties that protect tissues and enhance the regeneration of tubular epithelial.

Darbepoetin alfa (DPO), an erythropoietic agent with a serum half-life three times as long as EPO, exhibits similar protective effects [13] as well as hematopoietic effects, and attenuates renal ischemia-reperfusion injury in rats [14].

However, this compound has not yet been studied in cisplatin nephrotoxicity models in vivo. Thus, we examined whether DPO could attenuate cisplatin nephrotoxicity. We also examined the role of anti-apoptotic and antiinflammatory mechanisms in attenuating renal injury by DPO.

Received: November 12, 2008

Accepted: February 16, 2009

Correspondence to Ki-Ryang Na, M.D.

Department of Internal Medicine, Chungnam National University Hospital, 640 Daesa-dong, Chung-gu, Daejeon 301-723, Korea
Tel: 82-42-280-8106, Fax: 82-42-257-5753, E-mail: drngr@cnuh.co.kr

*This work was supported by a grant from the research funds of Chungnam National University Hospital (2007) (to K.R.Na). A preliminary report of this work was presented at the Korean Association of Internal Medicine, Seoul, 2007.

METHODS

Animals and drug treatment

All experiments were performed on 8-week-old male Sprague-Dawley (SD) rats (weighing 250-260 g; Korea Research Institute of Bioscience and Biotechnology, Daejeon, Korea). The rats were given a standard laboratory diet and water. Rats were cared for under a protocol approved by the Institutional Animal Care and Use Committee of the Chungnam National University Medical School.

We divided the rats into four groups: untreated (n=7), DPO-treated (n=7), cisplatin- injected (n=12), and DPO-treated cisplatin-injected (n=12) groups. The four groups were administered a single intraperitoneal injection of vehicle or cisplatin (5 mg/kg, Choongwae Pharma Co, Seoul, Korea). For the vehicle, 0.9% NaCl was administered in the same manner and volume. DPO treatment was performed with Darbepoetin (25 µg/kg once; Aranesp®, Amgen, Thousand Oaks, CA, USA), administered intraperitoneally 24 hours before cisplatin injection and just before cisplatin injection. The animals were sacrificed under anesthesia, by intraperitoneal administration of a mixture of ketamine (50 mg/mL, 10 mg/kg, Ketalar; Bayer, Leverkusen, Germany) and xylazine (2%, 0.1 mL/kg, Rompun; Bayer) in solution (2 mL/kg).

Tissue preparation

At the end of the study (96 hours after cisplatin injection), rats were anesthetized as described above. Both kidneys were excised immediately, and cut into three coronal sections. Two pieces of kidney were snap-frozen in liquid nitrogen, and stored at -70 °C for subsequent RNA extraction and protein analysis; the other piece was fixed in 10% buffered formaldehyde at room temperature, and then embedded in Paraplast (Sherwood Medical, St. Louis, MO, USA) for light microscopy and terminal deoxynucleotidyl transferase dUTP nick end labeling (TUNEL).

Light microscopy examination

Pieces of kidney embedded in Paraplast were cut into 4-µm sections and mounted on glass slides. The sections were then deparaffinized with xylene, counterstained with hematoxylin and eosin (H&E), and examined under a light microscope (200× magnification, Dialux 22; Leitz, Milan, Italy). We evaluated necrosis, vacuolation, and desquamation of epithelial cells in renal tubules 96 h after

cisplatin treatment. Five different fields of the renal outer-medullary area of every slide were examined by a renal pathologist blind to the study groups. The magnitude of damage of tubular epithelial cells was examined in periodic acid Schiff (PAS)-stained sections, counting the numbers of tubules that were injured greater than 50% in the outer medulla.

RNA extraction, semi-quantitative RT-PCR and real-time PCR

Kidney sections stored at -70 °C were used for RNA extraction. Total RNA was extracted using the RNeasy Mini Kit (QIAGEN, Hilden, Germany). cDNA was synthesized from 1 µg total RNA, using an oligo dT primer (Amersham Pharmacia, Piscataway, NJ, USA), dNTPs (Amersham Pharmacia), M-MLV reverse transcriptase (Gibco-BRL, Grand Island, NY, USA), 0.1 M DTT, and buffers, in a volume of 20 µL. The 20-µL cDNA reaction mix was diluted to a total volume of 100 µL. Polymerase chain reaction (PCR) was then used to amplify the following specific cDNAs: GAPDH (primers: sense 5'TCC CAG ACC CCA TAA CAA CAG-3' and antisense 5'-TGA GGG TGC AGC GAA CTT TA3'), TNF-α (primers: sense 5' GTT GCC TCC CCC TTT TCT TT-3' and antisense 5'-CCT GGT CAC CAA ATC AGC ATT-3'), Fas (primers: sense 5'-CTG TCC TGC CTC TGG TGC TTG3' and antisense 5'-ACG AAC GCT CCT CTT CAA CTC C-3'), Bcl-2 (primers: sense 5'ACG GTG GTG GAG GAA CTC TTC-3' and antisense 5'ACA CAT GAC CCC ACC GAA CT3'), and MCP1 (primers: sense 5'-ATG CAG GTC TCT GTC ACG-3' and antisense 5'-ATG GTT CTC TGT CAT ACT-3'). PCR was performed using SYBR Green PCR mastermix (Applied by Qiagen). The amplification reaction volume was 20 µL, consisting of 10 µL iQ SYBR Green PCR mastermix, 1 µL primers, 1 µL cDNA, and 8 µL water. Amplification and detection were performed using a thermal cycler (Rotor-Gene 6000, Corbett Research, Mortlake, Australia). PCR conditions were as follows: denaturation at 95 °C for 10 minutes, followed by 40 cycles of 10 seconds at 95 °C, 15 seconds at annealing temperature (60 °C for GAPDH, TNF-α, Fas, Bcl-2, MCP-1), and 20 seconds at 72 °C. SYBR green fluorescence was measured at the end of each cycle using the comparative threshold cycle (Ct) method. The cDNA was quantified using the following formula for each group of data:

$$2^{-\Delta\Delta Ct} = 2^{-[(Ct \text{ of target gene} - Ct \text{ of GAPDH in DPO only-treated rat, IR rat, and DPO-treated cisplatin rat}) - (Ct \text{ of target gene} - Ct \text{ of GAPDH in untreated rat})]}$$

Western blotting

Kidney sections stored at 70°C were homogenized in Protein Extraction solution (PRO-PREP, iNtRON, Sungnam-si, Korea). Homogenates were centrifuged (12,000×g, 15 minutes, 4°C) and protein concentrations were determined in supernatants using the Bradford method protein microassay (BioRad, Hercules, CA, USA). The cleared supernatants were mixed with the same volume of 2× SDS sample buffer (62.5 mM, Tris-HCl (pH 6.8), 6% (w/v) SDS, 30% glycerol, 125 mM DTT, 0.3% (w/v) bromophenol blue), so that the final concentration of the mixture was 1× (500 µg/100 µL). The homogenates were boiled at 94°C for 5 minutes in Laemmli sample buffer. Then, 40 µg total protein was loaded in a stacking polyacrylamide gel and resolved on an 8%+15% polyacrylamide gel with biotinylated molecular weight standard markers. The samples were then wet-transferred to a 0.2-micron nitrocellulose membrane (Amersham Pharmacia). The nitrocellulose membrane was stained with Coomassie blue to assess the equal loading of protein. Subsequently, the blots were blocked for 1 hour with 5% non-fat dry milk in TBST buffer (20 mM TrisHCl (pH 7.6), 0.8% NaCl, 0.05% Tween 20) and incubated overnight at 4°C with a cleaved-caspase 3 antibody (1:1000 dilution; Cell Signaling Technology, Beverly, MA, USA), and a β-actin antibody (1:1000 dilution; Santa Cruz Biotechnology, Santa Cruz, CA, USA). After washing in TBST, the blots were incubated with secondary anti-rabbit IgG-HRP-linked antibody (1:1000 dilution; Cell Signaling Technology) for 1 hour. The blots were washed again in TBST and the bands were detected using enhanced chemiluminescence (Millipore, Billerica, MA, USA), and

exposed to films. The optical density for quantification was determined using Gel-Pro Analyzer version 3.1 (Media Cybernetics, Silver Spring, MD, USA).

TUNEL

TUNEL was performed using the in situ Apoptosis Detection Kit (S7100-KIT; Chemicon). The procedure was modified from the manufacturer's protocol. Briefly, 4-µm-thick paraffin-embedded sections were dewaxed in three changes of xylene for 10 minutes each. Rehydration was achieved through a graded series of alcohols, from absolute to 95%, 80%, and 70% alcohol to water. After rinsing in PBS for 5 minutes, the sections were incubated in 0.3% H₂O₂ at room temperature to eliminate endogenous peroxidase activity. The sections were then washed in two changes of distilled water for 5 minutes each, followed by PBS for another 5 minutes. Proteinase K (10 µg/mL in 0.1 M Tris, 50 mM EDTA, pH 8) was applied to the sections, and incubated for 15 minutes at room temperature. After washing in four changes of distilled water for 2 minutes each, and one change of PBS for 5 minutes, two drops of equilibration buffer were applied to the sections for 0.5 to 1 minutes to facilitate penetration of terminal dUTP transferase, the TdT enzyme. A reaction mixture was prepared by mixing the reaction buffer and TdT enzyme at 5:1. Then this reaction mixture was applied to the sections, which were incubated in a humidified chamber for 1 hour at 37°C to allow extension of the nick ends of the DNA fragments with digoxigenin-dUTP. During the incubation process, coverslips were put on the sections to prevent them from drying out. After the incubation, the coverslips were removed carefully without disturbing the tissues,

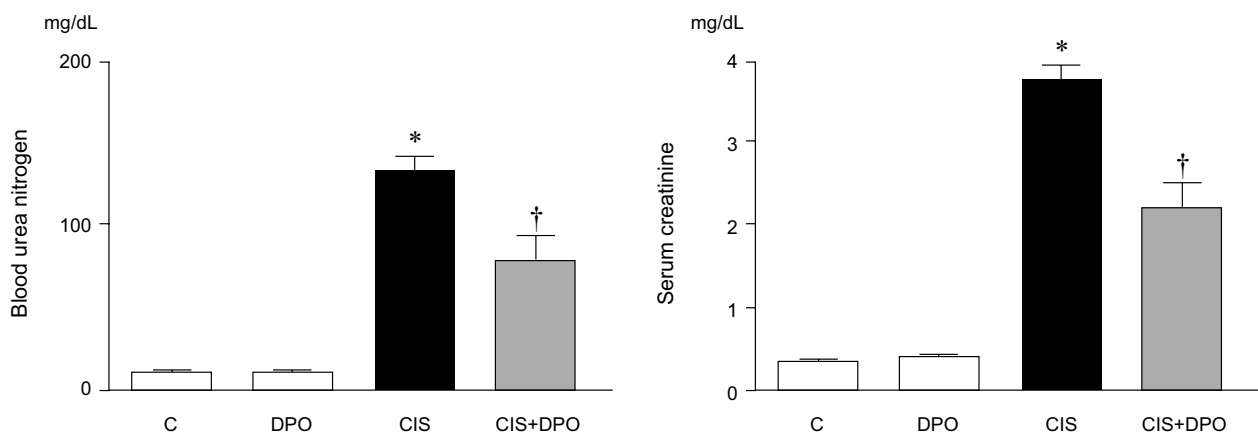

Figure 1. Effect of DPO on renal function in cisplatin-injected rats. Values are expressed as mean±standard deviation (SD). C, saline control; DPO, erythropoietin only; CIS, cisplatin; CIS+DPO, DPO-treated cisplatin-injected group. * $p < 0.01$ vs. saline, † $p < 0.01$ vs. cisplatin.

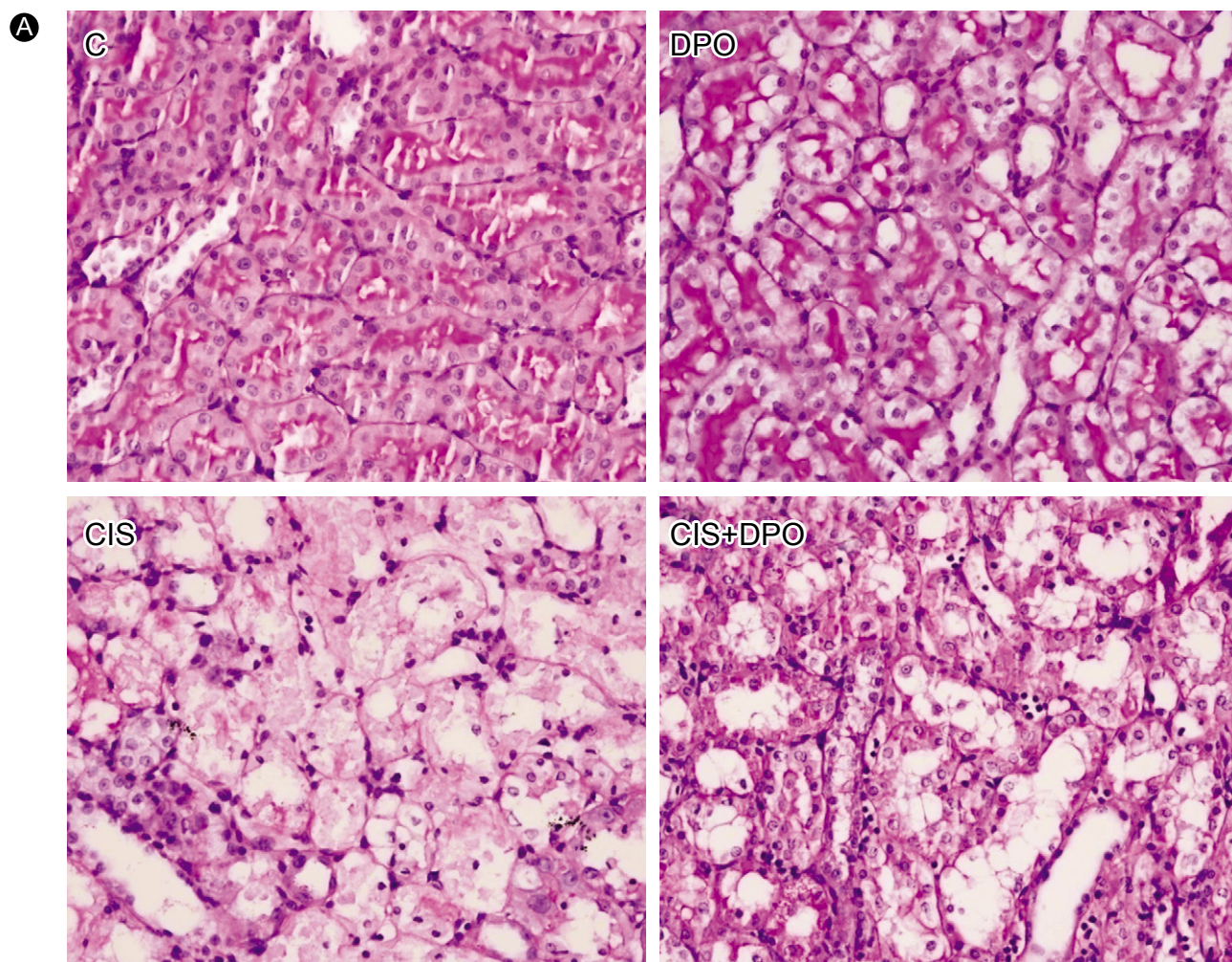

Figure 2. Effect of DPO on renal histology in cisplatin-injected rats. (A) Renal histological changes 96 h after cisplatin administration (C, saline control; DPO, erythropoietin only; CIS, cisplatin; CIS+DPO, DPO-treated cisplatin-injected group). The cisplatin-injected kidneys showed marked injury with sloughing of tubular epithelial cells, loss of brush border, and dilation of tubules. These changes were significantly reduced by DPO treatment. Magnification, 200 \times . (B) Percentage of damaged tubules. * $p < 0.01$ vs. saline; † $p < 0.01$ vs. cisplatin.

and the sections were washed in stop buffer (1 mL stock in the kit + 34 mL distilled water) for 30 minutes at 37°C. After washing in PBS for 5 minutes, two drops of peroxidase-conjugated anti-DIG antibody were applied to the sections for 30 minutes at room temperature. After rinsing in three changes of PBS, followed by one change in

Tris buffer, color was developed using 0.05% DAB with 0.006% H₂O₂ as a substrate. The sections were then washed in water, counterstained with methyl green, dehydrated through a graded alcohol series, cleared in xylene, and finally mounted with Permount for observation under a light microscope. For negative controls, distilled

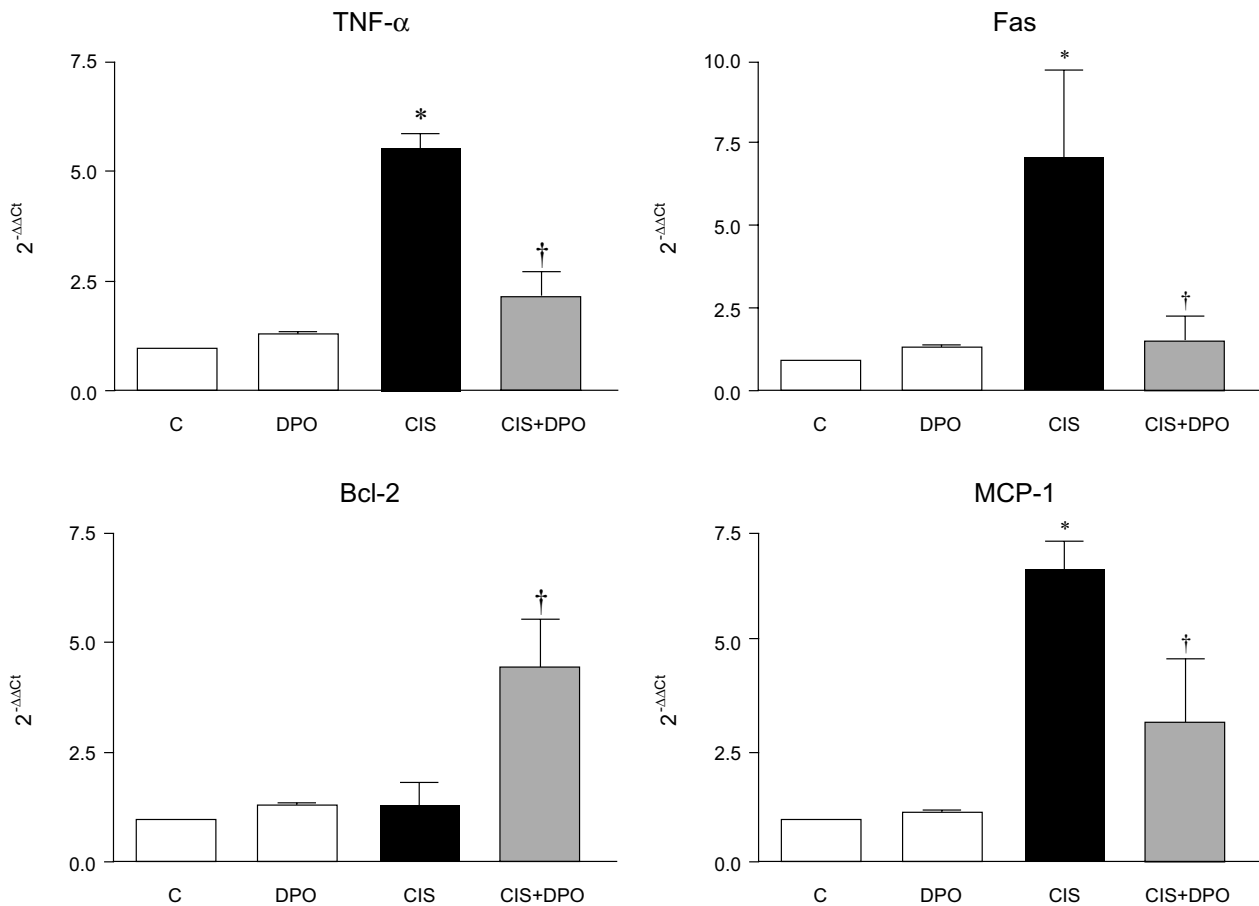

Figure 3. Semiquantitative analysis real-time PCR of TNF- α , Fas, Bcl-2, and MCP-1. TNF- α , Fas, and MCP-1 mRNA were over-expressed in kidneys of cisplatin-injected rats, which was down-regulated by DPO treatment. Bcl-2 mRNA expression in kidneys of cisplatin-injected rats significantly increased with DPO treatment. C, saline control; DPO, erythropoietin only; CIS, cisplatin; CIS+DPO, DPO-treated cisplatin-injected group. * $p < 0.01$ vs. saline, † $p < 0.05$ vs. cisplatin.

water was used instead of the TdT enzyme.

Statistical analyses

Data are reported as means \pm standard deviations (SD). Multiple comparisons between groups were performed using one-way analysis of variance with a *post-hoc* Bonferroni test correction (SPSS 11.0 for Windows; SPSS Inc., Chicago, IL, USA). Differences between groups were deemed to be statistically significant at $p < 0.05$.

RESULTS

Effect of DPO on renal function in cisplatin nephrotoxicity

Cisplatin injection significantly increased blood urea nitrogen (BUN) and serum creatinine levels 96 h after injection. In contrast, intraperitoneal injection of DPO in cisplatin-injected rats significantly reduced BUN and

serum creatinine levels, compared to rats treated with cisplatin alone (BUN, 143 ± 25 mg/dL and creatinine, 3.9 ± 0.2 mg/dL vs. BUN, 87.5 ± 22.7 mg/dL and creatinine, 2.2 ± 0.3 mg/dL, $p < 0.01$, Fig. 1).

Effect of DPO on renal histology in cisplatin nephrotoxicity

Histological examination revealed loss of brush border, vacuolation, and desquamation of epithelial cells in renal tubular epithelium 96 h after injection in cisplatin-only treated rats. In contrast, treatment with DPO significantly improved cisplatin nephrotoxicity histologically (Fig. 2).

Anti-inflammatory and anti-apoptotic effects of DPO in cisplatin nephrotoxicity

In the reverse transcription RT-PCR analysis of inflammation- and apoptosis-related genes, expression of TNF- α increased significantly in kidneys of cisplatin-

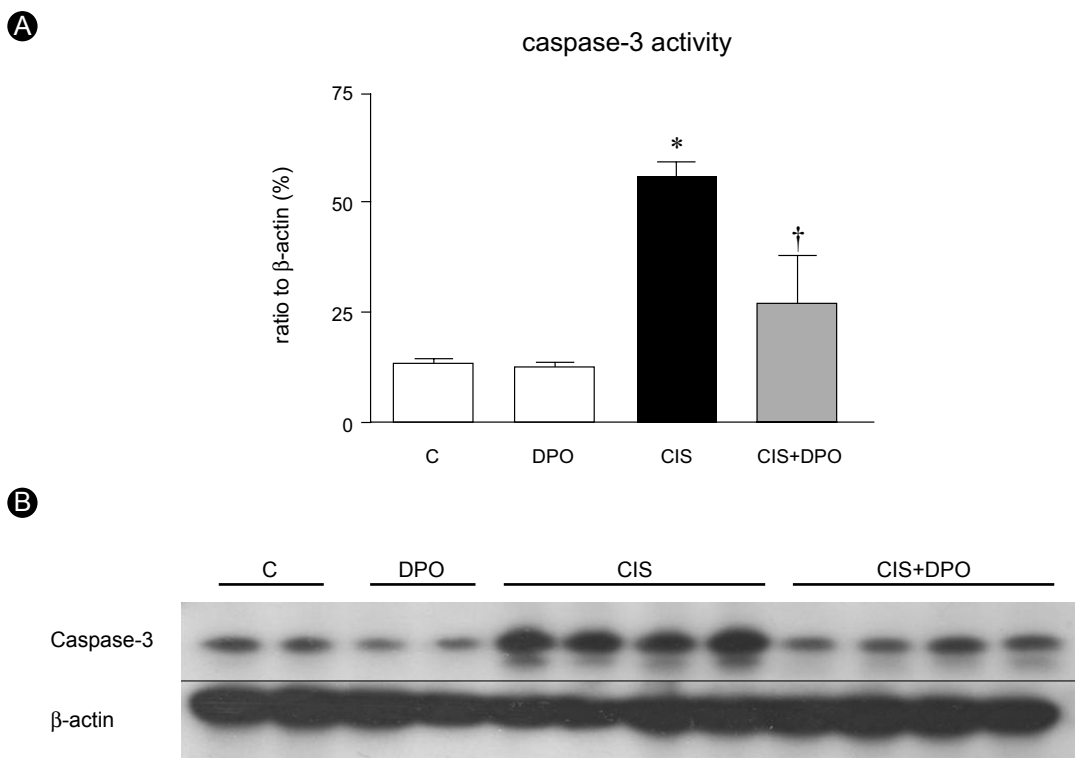

Figure 4. (A) Densitometric analysis of immunoblotting of active caspase-3. DPO treatment resulted in suppression of active caspase-3. (B) Representative photomicrographs of immunostaining of active caspase-3. DPO significantly decreased immunoreactivity of active caspase-3. C, saline control; DPO, erythropoietin only; CIS, cisplatin; CIS+DPO, DPO-treated cisplatin-injected group. * $p < 0.001$ vs. saline, † $p < 0.01$ vs. cisplatin.

injected rats, compared to those of untreated and DPO-only treated rats (5.1 ± 0.9 vs. 1.2 ± 0.1 , $p < 0.01$). There were no differences in TNF- α mRNA expression between untreated and DPO-only treated rats. Treatment with DPO reversed the increased TNF- α mRNA expression in kidneys of cisplatin-injected rats (5.1 ± 0.9 vs. 2.4 ± 1.1 , $p < 0.05$). The expression of Fas increased significantly in kidneys of cisplatin-injected rats, compared to those of untreated and DPO-only treated rats (7.0 ± 2.3 vs. 1.2 ± 0.2 , $p < 0.01$). Treatment with DPO reversed the increased Fas mRNA expression in kidneys of cisplatin-injected rats (7.0 ± 2.3 vs. 1.4 ± 0.6 , $p < 0.05$). DPO treatment significantly increased Bcl-2 mRNA expression in kidneys of cisplatin-injected rats (1.3 ± 0.4 vs. 4.3 ± 1.6 OD, $p < 0.05$). MCP-1 mRNA expression was significantly higher in the cisplatin-injected rats than in untreated and DPO-only treated rats (6.6 ± 1.2 vs. 1.2 ± 0.1 , $p < 0.01$), but was significantly down-regulated in DPO-treated cisplatin-injected rats (6.6 ± 1.2 vs. 2.7 ± 1.5 , $p < 0.05$). No difference in MCP-1 mRNA expression was detected in the kidneys of untreated and DPO-only treated rats (Fig. 3).

Immunoblotting showed that caspase-3 activity increase

significantly in cisplatin-injected kidneys compared to untreated and DPO only treated kidneys ($53.2 \pm 8.2\%$ vs. $14.6 \pm 1.9\%$, OD, $p < 0.01$). DPO administration significantly lowered the elevated caspase-3 activity in cisplatin-injected rats ($53.2 \pm 8.2\%$ vs. $27.0 \pm 8.8\%$, OD, $p < 0.01$), while no difference in caspase-3 activity was detected between untreated and DPO-only treated rats (Fig. 4). DPO treatment significantly decreased the number of TUNEL positive cells in cisplatin-treated rats (70.8 ± 30.8 vs. 21.5 ± 8.3 , $p < 0.01$, Fig. 5).

Effect of DPO on hematocrit

The hemoglobin of DPO-treated group and DPO and cisplatin-treated group increased significantly compared with untreated rats. However, there was no significant difference in hemoglobin among the three groups (data not shown).

DISCUSSION

We demonstrated that DPO has a renoprotective effect



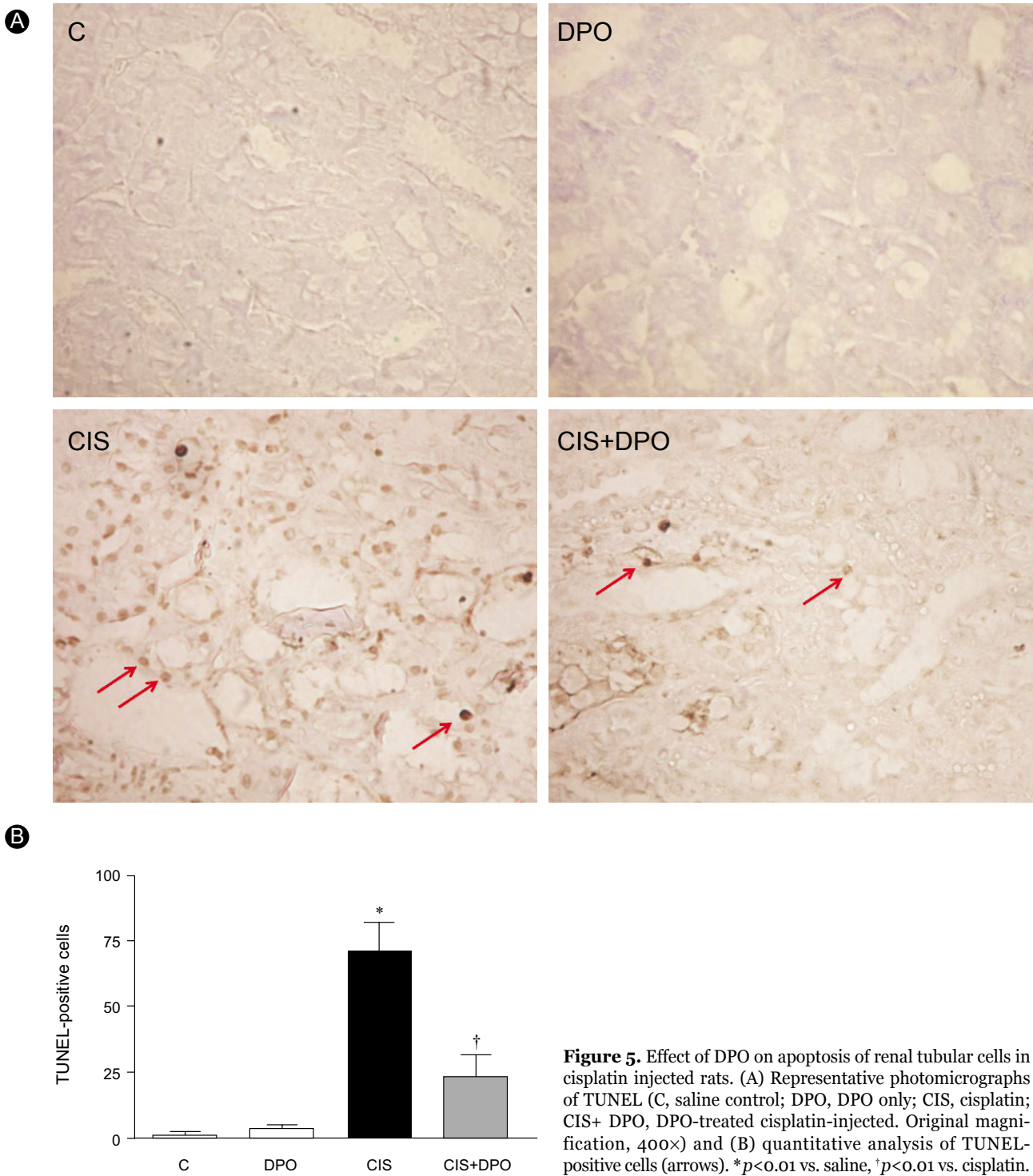

on cisplatin nephrotoxicity in rat kidneys, by attenuating inflammation and apoptosis of renal tubular epithelial cells. The pathogenesis of renal injury by cisplatin is associated with oxidative stress, inflammation, and apoptosis [2]. Apoptosis is an important mode of cell death in cisplatin nephrotoxicity. Engagement of a cell surface receptor with extracellular TNF- α activates

caspase 8 [15]. Activated caspases 1, 8, and 9 are initiator caspases that activate caspase 3, the principal executioner caspase in renal tubule apoptosis. Additionally, while cisplatin can induce Fas clustering into the membrane lipid rafts and induce an apoptosis cascade in the absence of Fas ligand in cancer cells, whether it is involved in nephrotoxicity is unknown [16]. Inflammation also helps

mediate cisplatin-induced renal injury. Ramesh and Reeves [17] showed that TNF- α may play an important role in inflammation and apoptosis in renal tubular epithelial cells in cisplatin nephrotoxicity models. They also demonstrated that a TNF- α -neutralizing antibody had protective effects on a cisplatin nephrotoxicity model [18]. As potent inflammatory markers, MCP-1 and TGF- β are also increased in the kidney by cisplatin [19].

DPO is a hyperglycosylated analog of recombinant human erythropoietin that exhibits the same mechanism of action as erythropoietin but a three-fold longer terminal half-life after intravenous administration in both animal models and humans [20]. It is as effective as EPO, with a similar safety profile and less frequent dosing, in anemia associated with chronic renal failure [21]. If it were demonstrated to exhibit similar effects as those observed with EPO, this would suggest that it has a pharmacokinetic profile that would be clinically advantageous in ARF, acute renal failure.

EPO has protective effects on acute kidney injury. Both low-dose (300 U/kg) and high-dose EPO (5000 U/kg) have renal protective effects in ischemiareperfusion injury [14,22,23]. DPO has a tissue-protective effect at low (2 μ g/kg) and high (30 μ g/kg) doses in cardiac ischemia-reperfusion models [24]. Both delayed treatment and pretreatment of DPO (25 μ g/kg) have renoprotective effects on renal ischemia-reperfusion injury [14].

EPO's anti-apoptotic effects are mediated via activation of JAK-2 and subsequent nuclear translocation of NF- κ B and transcription of anti-apoptotic genes, including expression of Bcl-XL and X-linked inhibitor of apoptosis. An additional protective mechanism is an anti-apoptotic effect via activation of PI3K/Akt and of STAT-family transcriptional factor. The anti-inflammatory action of EPO leads to the suppression of TNF- α and MCP-1 in cerebral ischemia and autoimmune encephalomyelitis models [25,26].

Although DPO has effects that are similar to EPO, the renal protective mechanism(s) of DPO remain unclear. DPO ameliorates apoptosis in porcine tubular and murine mesangial cells induced by toxic and hypoxic stimuli [27]. The anti-apoptotic effect of DPO may be associated with Bax protein suppression and prolonged Akt activation [14]. In a cisplatin nephrotoxicity model, Vaziri et al. [28] reported that EPO may act directly by stimulating tubular cell regeneration.

In the present study, DPO treatment suppressed caspase-3 protein levels and TUNEL-positive cells in the

kidneys of cisplatin nephrotoxicity rats. This may suggest that DPO exerts anti-apoptotic effects. The potential protective mechanisms of DPO include decreased expression of pro-apoptotic TNF- α , and increased expression of anti-apoptotic Bcl-2, as assessed using real-time RT-PCR. These results suggest that the renoprotective effect of DPO in cisplatin nephrotoxicity occurs at least partly by reducing apoptosis. These results are consistent with previous observations of anti-apoptotic effects of DPO in ischemic ARF *in vivo* [14] and in mouse mesangial cells subjected to toxic stimuli [27]. DPO suppressed the expression of MCP-1 in kidneys of rats with cisplatin nephrotoxicity. This suggests that DPO treatment also suppressed the inflammatory process caused by cisplatin.

We found significant increases in hematocrit over the 5day study period in animals receiving DPO. Although a hemopoietic response may have a potentially beneficial effect by increasing oxygen-carrying capacity, it may also harm kidneys by enhancing thrombotic potential [29]. However, previous *in vitro* studies are consistent with the beneficial effects of EPO in acute kidney injury being independent of its hemopoietic actions [10,27]. Additionally, asialoerythropoietin, which is generated by the enzymatic desialylation of EPO, provides neuroprotection without changing the hematocrit. Thus, there is evidence for tissue-protective effects of EPO independent of hematocrit.

In conclusion, our study demonstrates that inflammation and apoptosis may be involved in the mechanism of kidney injury in cisplatin nephrotoxicity. We showed that DPO has a renoprotective effect against inflammation and apoptosis in the kidneys of cisplatin-treated rats.

REFERENCES

1. Ries F, Klastersky J. Nephrotoxicity induced by cancer chemotherapy with special emphasis on cisplatin toxicity. *Am J Kidney Dis* 1986; 8:368-379.
2. Yao X, Panichpisal K, Kurtzman N, Nugent K. Cisplatin nephrotoxicity: a review. *Am J Med Sci* 2007;334:115-124.
3. Francescato HD, Costa RS, Scavone C, Coimbra TM. Parthenolide reduces cisplatin-induced renal damage. *Toxicology* 2007;230: 64-75.
4. Iseri S, Ercan F, Gedik N, Yuksel M, Alican I. Simvastatin attenuates cisplatin-induced kidney and liver damage in rats. *Toxicology* 2007;230:256-264.
5. Engineer MS, Brown NS, Ho DH, Newman RA, Bulger RE. A comparison of the effects of tetraplatin and cisplatin on renal

- function and gentamicin pharmacology in rats. *Toxicology* 1989;59:151-162.
6. Atessahin A, Yilmaz S, Karahan I, Ceribasi AO, Karaoglu A. Effects of lycopene against cisplatin-induced nephrotoxicity and oxidative stress in rats. *Toxicology* 2005;212:116-123.
 7. Bernaudin M, Marti HH, Roussel S, et al. A potential role for erythropoietin in focal permanent cerebral ischemia in mice. *J Cereb Blood Flow Metab* 1999;19:643-651.
 8. Abdelrahman M, Sharples EJ, McDonald MC, et al. Erythropoietin attenuates the tissue injury associated with hemorrhagic shock and myocardial ischemia. *Shock* 2004;22:63-69.
 9. Bogoyevitch MA. An update on the cardiac effects of erythropoietin cardioprotection by erythropoietin and the lessons learnt from studies in neuroprotection. *Cardiovasc Res* 2004;63:208-216.
 10. Vesey DA, Cheung C, Pat B, Endre Z, Gobe G, Johnson DW. Erythropoietin protects against ischaemic acute renal injury. *Nephrol Dial Transplant* 2004;19:348-355.
 11. Bagnis C, Beauvils H, Jacquiaud C, et al. Erythropoietin enhances recovery after cisplatin-induced acute renal failure in the rat. *Nephrol Dial Transplant* 2001;16:932-938.
 12. Lee SH, Li C, Lim SW, et al. Attenuation of interstitial inflammation and fibrosis by recombinant human erythropoietin in chronic cyclosporine nephropathy. *Am J Nephrol* 2005;25:64-76.
 13. Macdougall IC. Novel erythropoiesis stimulating protein. *Semin Nephrol* 2000;20:375-381.
 14. Johnson DW, Pat B, Vesey DA, Guan Z, Endre Z, Gobe GC. Delayed administration of darbepoetin or erythropoietin protects against ischemic acute renal injury and failure. *Kidney Int* 2006;69:1806-1813.
 15. Tsuruya K, Ninomiya T, Tokumoto M, et al. Direct involvement of the receptor-mediated apoptotic pathways in cisplatin-induced renal tubular cell death. *Kidney Int* 2003;63:72-82.
 16. Dimanche-Boitrel MT, Meurette O, Rebillard A, Lacour S. Role of early plasma membrane events in chemotherapy-induced cell death. *Drug Resist Updat* 2005;8:5-14.
 17. Zhang B, Ramesh G, Norbury CC, Reeves WB. Cisplatin-induced nephrotoxicity is mediated by tumor necrosis factor-alpha produced by renal parenchymal cells. *Kidney Int* 2007;72:37-44.
 18. Premkumar K, Abraham SK, Santhiya ST, Ramesh A. Inhibitory effects of aqueous crude extract of Saffron (*Crocus sativus* L.) on chemical-induced genotoxicity in mice. *Asia Pac J Clin Nutr* 2003;12:474-476.
 19. Ramesh G, Reeves WB. TNF-alpha mediates chemokine and cytokine expression and renal injury in cisplatin nephrotoxicity. *J Clin Invest* 2002;110:835-842.
 20. Locatelli F, Vecchio LD. Darbepoetin alfa: amgen. *Curr Opin Investig Drugs* 2001;2:1097-1104.
 21. Smith RE Jr, Jaiyesimi IA, Meza LA, et al. Novel erythropoiesis stimulating protein (NESP) for the treatment of anaemia of chronic disease associated with cancer. *Br J Cancer* 2001;84(Suppl 1):24-30.
 22. Yang CW, Li C, Jung JY, et al. Preconditioning with erythropoietin protects against subsequent ischemia-reperfusion injury in rat kidney. *FASEB J* 2003;17:1754-1755.
 23. Sharples EJ, Patel N, Brown P, et al. Erythropoietin protects the kidney against the injury and dysfunction caused by ischemia-reperfusion. *J Am Soc Nephrol* 2004;15:2115-2124.
 24. Gao E, Boucher M, Chuprun JK, Zhou RH, Eckhart AD, Koch WJ. Darbepoetin alfa, a long-acting erythropoietin analog, offers novel and delayed cardioprotection for the ischemic heart. *Am J Physiol Heart Circ Physiol* 2007;293:H60-H68.
 25. Villa P, Bigini P, Mennini T, et al. Erythropoietin selectively attenuates cytokine production and inflammation in cerebral ischemia by targeting neuronal apoptosis. *J Exp Med* 2003;198:971-975.
 26. Agnello D, Bigini P, Villa P, et al. Erythropoietin exerts an anti-inflammatory effect on the CNS in a model of experimental autoimmune encephalomyelitis. *Brain Res* 2002;952:128-134.
 27. Fishbane S, Ragolia L, Palaia T, Johnson B, Elzein H, Maesaka JK. Cytoprotection by darbepoetin/epoetin alfa in pig tubular and mouse mesangial cells. *Kidney Int* 2004;65:452-458.
 28. Vaziri ND, Zhou XJ, Liao SY. Erythropoietin enhances recovery from cisplatin-induced acute renal failure. *Am J Physiol* 1994;266:F360-F366.
 29. Casserly LF, Dember LM. Thrombosis in end-stage renal disease. *Semin Dial* 2003;16:245-256.