

NEUROIMAGING

Korean Journal of Stroke 2007;9:94-94

저혈당성 양측 마비 환자에 있어 확산강조영상, 현성확산계수지도의 가역적 변화

이승엽 · 김도현 · 이기욱 · 이경열 · 김원주 · 최영철

Reversible Signal Intensity on Diffusion Weighted and Apparent Diffusion Coefficient Magnetic Resonance Images in a Bilateral Hypoglycemic Limb Paralysis Patient

Seung-Yeob Lee, MD, Do-Hyun Kim, MD, Kee Ook Lee, MD,
Kyung-Yul Lee, MD, PhD, Won-Joo Kim, MD, PhD and Young-Chul Choi, MD, PhD

Department of Neurology, Yongdong Severance Hospital, Yonsei University College of Medicine, Seoul, Korea

A 70-year-old woman with a history of hypertension, type 2 diabetes mellitus, and coronary artery occlusive disease was admitted for weakness of all extremities and dysarthria beginning 3 hours prior. Upon arrival, she had a regular heart rate of 84 beats per minute, respiration of 15 rates per minute, blood pressure of 187/77 mmHg, and body temperature of 36.7 °C. The patient was alert, and mental function was preserved. Cranial nerve examination was normal with the exception of left-side, central-type facial palsy. Motor examination revealed a bilateral asymmetric upper and lower extremities weakness (about grade IV), which was more severe on the left side. All sensory modalities appeared to be operating normally. Deep tendon reflex was normoactive, and there was no Babinski sign or ankle clonus. Brain magnetic resonance images (MRI) showed focal, nodular, bright signal intensities in the bilateral posterior limb of the internal capsule on diffusion weighted images (DWI), and decreased signal intensities at the corresponding areas on apparent diffusion coefficient (ADC) images. Laboratory studies were normal, except for a glucose level of 40 mg/dL (normal 65 - 110 mg/dL) upon arrival. Fifty mL of 50% dextrose water was administered intravenously initially, followed by infusion of 5% dextrose water. All symptoms and focal neurologic abnormalities disappeared about 30 minutes later, first on left side and subsequently on the right side. Follow-up MRI performed about 24 hours after symptom recovery showed that DWI and ADC maps had returned to normal. In hypogly-

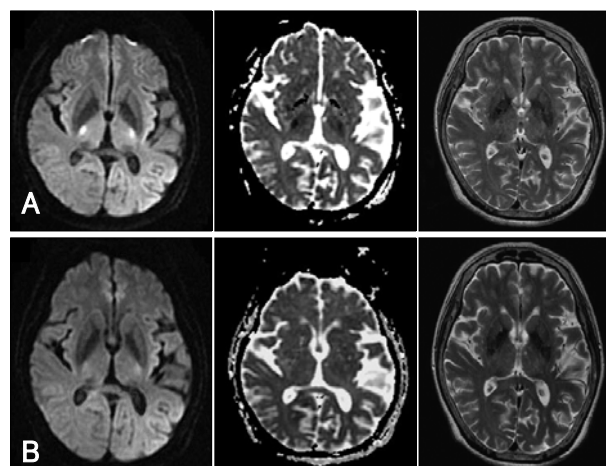

FIGURE 1. DWI, ADC, and T2 weighted MRI. A: On admission, focal nodular bright signal intensities in bilateral posterior limb of the internal capsule on DWI, and corresponding decreased signal intensities on ADC image. B: 24 hours after admission, DWI and ADC changes returned to normal. DWI: diffusion weighted images, ADC: apparent diffusion coefficient.

cemic patients, cytotoxic edema, shrinkage of the extracellular space as a result of brain energy failure, and a reduction of cell membrane ionic pump activity can be observed on DWI and ADC changes similar to those observed as a result of ischemic stroke (Figure 1).^{1,2}

REFERENCES

1. Aoki T, Sato T, Hasegawa K, Ishizaki R, Saiki M. Reversible hyperintensity lesion on diffusion-weighted MRI in hypoglycemic coma. *Neurology* 2004;63:392-393.
2. Cordonnier C, Oppenheim C, Lamy C, Meder JF, Mas JL. Serial diffusion and perfusion-weighted MR in transient hypoglycemia. *Neurology* 2005;65:175.

Address for correspondence: Young-Chul Choi, MD, PhD
Department of Neurology, Yongdong Severance Hospital, Yonsei University College of Medicine, 146-92 Dogok-dong, Gangnam-gu, Seoul 135-720, Korea
Tel: +82-2-2019-3323, Fax: +82-2-3462-5904
E-mail: ycchoi@yumc.yonsei.ac.kr