

Case Report

Allergy Asthma Immunol Res. 2012 January;4(1):55-57.

<http://dx.doi.org/10.4168/aa.2012.4.1.55>

pISSN 2092-7355 • eISSN 2092-7363

Fulminant and Fatal Multiple Organ Failure in a 12-Year-Old Boy With *Mycoplasma pneumoniae* Infection

Se Jin Park,¹ Ki Soo Pai,¹ Ah Reum Kim,¹ Jang Hoon Lee,¹ Jae Il Shin,² Soo Young Lee^{1*}¹Department of Pediatrics, Ajou University School of Medicine, Ajou University Hospital, Suwon, Korea²Department of Pediatrics, Yonsei University College of Medicine, Severance Children's Hospital, Seoul, Korea

This is an Open Access article distributed under the terms of the Creative Commons Attribution Non-Commercial License (<http://creativecommons.org/licenses/by-nc/3.0/>) which permits unrestricted non-commercial use, distribution, and reproduction in any medium, provided the original work is properly cited.

Mycoplasma pneumoniae (Mp) is a unique pathogen that causes not only pulmonary but also extrapulmonary manifestations that must be rapidly diagnosed. A 12-year-old boy, with no relevant medical history, presented with fever, severe epigastric pain, and vomiting. Laboratory findings showed fulminant and cholestatic hepatitis, hemolytic anemia, thrombocytopenia, acute kidney injury, disseminated intravascular coagulopathy, acute myocardial infarction, and rhabdomyolysis. His clinical condition rapidly deteriorated during intubation and continuous renal replacement therapy. Despite intensive treatment, he did not recover. We report a case of fulminant and fatal multiple organ failure in a previously healthy boy with Mp infection, describing the possible pathomechanisms of multiple organ failure involved in the disease.

Key Words: *Mycoplasma pneumoniae*; multiple organ failure; rhabdomyolysis

INTRODUCTION

Mycoplasma pneumoniae (Mp) is the second most common cause of community-acquired pneumonia (CAP) in Korea,¹ but is the most common pathogen in school-age children and adolescents ($\geq 40\%$ of CAP in this age group).² It also affects children below five years of age and typically causes Mp pneumonia, that is usually benign and self-limited. However, Mp infection is accompanied by extrapulmonary manifestations in about 20-25% of infected children.³ Infection may present with a multitude of symptoms and signs, such as hepatic, hematological, musculoskeletal, cardiac, dermatological, gastrointestinal, neurological, and renal symptoms before, during, after or even in the absence of respiratory symptoms. Life-threatening conditions occur very rarely in previously healthy children. Here, we report a case of multiple organ failure with an unfavorable outcome associated with Mp infection, despite intensive treatment.

CASE REPORT

A 12-year-old boy who looked severely ill was transferred to our hospital due to a fever lasting for three days and intolerable epigastric pain. He had been diagnosed with unspecified pneumonia without any distinctive respiratory symptoms and treated with cefotaxime and amikacin for 14 days. On physical ex-

amination, scattered petechiae and purpura were observed on various regions of his body. Additionally, there was hepatomegaly and severe tenderness in the right upper quadrant.

Initial laboratory findings revealed leukocytosis (21,100/mm³, range 4,000-10,000) and thrombocytopenia (98,000/mm³, range 150,000-450,000). The C-reactive protein level was high at 17.50 mg/dL (range 0.0-0.8). Elevated serum creatinine (Cr, 1.7 mg/dL), oliguria (240 mL) for more than 24 hours, and urine spot analysis with low sodium excretion fraction (0.62) revealed acute kidney injury. There was also acute hepatic failure, as indicated by markedly high aspartate aminotransferase (AST, 2,023 U/L; range 5-40), alanine aminotransferase (ALT, 482 U/L; range 8-40), and γ -glutamyl transferase (106 IU/L; range 10-75 IU/L). Prothrombin time (PT) was 24.9 seconds (INR 2.12) and activated partial thromboplastin time (aPTT) 123 seconds. Serum creatinine kinase (CK) was 5,248 mg/dL (range 30-180), lactate dehydrogenase 8,740 U/L (range 100-200), serum myoglobin 273.6 ng/mL (range 0.0-72.0), and urine myoglobin 2,927 ng/

Correspondence to: Soo Young Lee, MD, Department of Pediatrics, Ajou University School of Medicine, San 5, Woncheon-dong, Yeongtong-gu, Suwon 443-721, Korea.

Tel: +82-31-219-5163; Fax: +82-31-219-5169; E-mail: jsjs87@ajou.ac.kr

Received: June 8, 2011; Accepted: August 10, 2011

• There are no financial or other issues that might lead to conflict of interest.

mL (range 0.0-30), suggesting severe rhabdomyolysis.

Twelve hours after admission, serial laboratory testing indicated rapidly deteriorating multiple organ failure (Table). Liver function results were serum AST, 33,221 U/L; ALT, 11,096 U/L; total bilirubin, 9.9 mg/dL (range 0.2-1.2); direct bilirubin, 4.0 mg/dL (range 0.0-0.4); and ammonia (NH₃) 117 µmol/L (range 0.0-54). PT and aPTT were markedly prolonged over 200 seconds. Serum Cr and uric acid concentrations had also increased to 2.9 mg/dL and 10.3 mg/dL, respectively. Serum electrolyte levels showed hyponatremia (Na⁺ 129 mMol/L), hyperkalemia (K⁺ 7.1 mMol/L) and severe metabolic acidosis (tCO₂ 8 mMol/L). D-dimer, fibrinogen degradation product and antithrombin III were 37,492 ng/mL (range 0.0-200), above 20 ng/mL (range 0.0-4.0), and 48% (range 65-125), respectively. The patient was stuporous, and we decided to intubate and to apply continuous renal replacement therapy (CRRT) using veno-venous hemodiafiltration to remove all toxins such as myoglobin and proinflammatory cytokines, and to restore the functions of failed organs.

On hospital day 3, pleural effusion was found on a chest radiogram, and thoracostomy was performed (Figure). Viral markers for hepatitis, blood cultures, sputum cultures, and autoantibodies were all negative. However, over two weeks, the titer of anti-*Mycoplasma* IgM and IgG antibodies increased from below 1:40 to more than 1:1,280 IU/mL. Intravenous clarithromycin had been administered from admission day due to suspicion of Mp. An electroencephalogram showed the severe isoelectric pattern of diffuse encephalopathy, suggesting a critical

prognosis. The electrocardiography recorded ventricular tachycardia and precordial ST segment elevation, both signs of acute myocardial infarction, with elevated CK-MB enzymes of 278.2 µg/L (range 0.0-5.0). The patient went into cardiac arrest and did not recover.

DISCUSSION

Over the last 20 years, unusual and extrapulmonary manifestations of the Mp infection have been reported only infrequently.^{3,4} Most reported cases showed favorable outcomes, and fulminant and fatal multiple organ involvement, with more than nine extrapulmonary manifestations simultaneously (fulminant and cholestatic hepatitis, hemolytic anemia, thrombocytopenic purpura, rhabdomyolysis, pleural effusion, acute kidney injury, disseminated intravascular coagulopathy, myocarditis, and

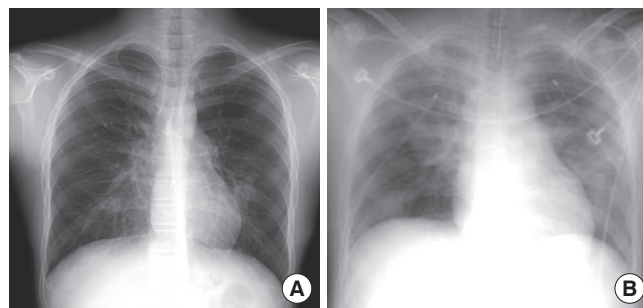

Figure. Chest radiograms showing (A) initial status on admission (B) pleural effusion followed by thoracostomy.

Table. Laboratory findings during hospitalization

Findings	Admission	8 hr	16 hr	24 hr	48 hr	72 hr
White blood cell (/mm ³)	21,100	25,400	35,200	26,600	12,100	9,700
Hemoglobin (g/dL)	14.0	14.3	15.1	8.0	7.2	10.6
Platelet (10 ³ /µ)	98	60	66	90	88	86
Blood urea nitrogen (mg/dL)	18.5	24.5	20.5	20.3	7.3	4.8
Creatinine (mg/dL)	1.7	2.7	2.7	2.9	1.7	2.0
Albumin (g/dL)	3.6	3.5	3.1	2.3	3.4	3.5
Total bilirubin (mg/dL)	4.0	2.7	2.3		4.6	9.9
Direct bilirubin (mg/dL)	0.9	1.2	1.5		2.1	4.0
Aspartate aminotransferase (U/L)	2,023	3,291	7,681	12,143	33,321	15,100
Alanine aminotransferase (U/L)	482	1,563	4,039	4,983	11,096	4,703
C-reactive protein (mg/dL)	17.59	15.79			7.7	5.69
Creatine kinase (IU/L)	5,248			12,047	17,326	28,310
Creatine kinase-MB (ng/dL)		15.0				278.2
Lactate dehydrogenase (IU/L)	8,740			28,802	22,751	18,567
Prothrombin time (sec)	24.9	28.0	31.1	150.0	46.8	35.7
Activated partial thromboplastin time (sec)	123	127	200	200	113	62
Fibrinogen (mg/dL)	173				60	120
Mycoplasma antibody titer	≤ 1:40*				≥ 1:1,280	

*Performed at a local clinic.

acute myocardial infarction), as seen in our patient, was extremely rare.

The exact pathomechanism of the Mp infection-induced multiple organ failure remains unclear. It has been postulated that the cytoadherence of Mp, cell invasion, cytotoxicity, immune response, and cytokine production might be involved in its pathogenicity.^{5,6} Recently, Narita⁷ suggested a plausible pathogenesis of the extrapulmonary manifestations of Mp infection, classifying them into three categories: Firstly, a direct-type, associated with inflammatory cytokines induced locally by lipoproteins contained in the bacterial cell membrane. Secondly, an indirect-type, associated with immune modulation, such as autoimmunity, allergy, or immune complexes. Thirdly, a vascular occlusion-type, associated with vasculitis and/or thrombosis, with or without a systemic hypercoagulable state induced by the bacterium. The production of various pro-inflammatory cytokines, such as tumor necrosis factor- α , interferon- γ , and interleukin-8, may occur in all three types. Gehrs et al.⁸ reported that hemolytic anemia in Mp infection was mediated by the Mp-associated cold antibody (IgM), and that cold agglutinins developed during the second and third week of illness. The toxicity of Mp infection is prominent in the late stages of the illness.⁹

In the majority of children, Mp-associated hepatitis is usually self-limited, but fulminant hepatitis with unfavorable outcome can develop, as seen in the case presented here. Berg et al.¹⁰ found that *Mycoplasma* antigens can trigger the induction of anti-mitochondrial antibodies, especially through MpPDC-E2-related antibodies and immune reactivity. Carrascosa et al.¹¹ also reported a case of lethal hepatitis associated with hepatotoxic drug treatment in a patient with acute Mp infection.

In this case, CRRT was started early, but was not successful. However, CRRT is recommended as the treatment of choice when rhabdomyolysis coexists with acute kidney injury. Serial serologic testing of Mp infection is necessary for early diagnosis and appropriate macrolide treatment, which is mandatory in order to rescue patients with extrapulmonary manifestations. Corticosteroids can also be used in combination with macrolide antibiotics, for supplementary anti-inflammatory effects.¹² However, our patient did not recover, despite CRRT and corticosteroid treatment.

In conclusion, fulminant and fatal multiple organ failure might be associated with Mp infection in children through various pro-inflammatory cytokines. Even in cases with no respiratory

symptoms, we emphasize the necessity of awareness of the variety and severity of Mp infection in children presenting with extrapulmonary manifestations. Additionally, an accumulation of clinical reports is important for distinguishing what Mp can and cannot cause, on the basis of biological ability, because *Mycoplasma* infections are strictly species-specific.⁷

REFERENCES

1. Chong YP, Jung KS, Lee KH, Kim MN, Moon SM, Park S, Hur J, Kim DM, Jeon MH, Woo JH. The bacterial etiology of community-acquired pneumonia in Korea: A nationwide prospective multicenter study. *Infect Chemother* 2010;42:397-403.
2. Eun BW, Kim NH, Choi EH, Lee HJ. *Mycoplasma pneumoniae* in Korean children: the epidemiology of pneumonia over an 18-year period. *J Infect* 2008;56:326-31.
3. Kottayam R, Rozenberg G, Cohn RJ. Unusual haematologic manifestations of *Mycoplasma pneumoniae* infection. *J Paediatr Child Health* 2007;43:80-2.
4. Timitilli A, Di Rocco M, Nattero G, Tacchella A, Giacchino R. Unusual manifestations of infections due to *Mycoplasma pneumoniae* in children. *Infez Med* 2004;12:113-7.
5. Atkinson TP, Balish ME, Waites KB. Epidemiology, clinical manifestations, pathogenesis and laboratory detection of *Mycoplasma pneumoniae* infections. *FEMS Microbiol Rev* 2008;32:956-73.
6. Waites KB, Talkington DF. *Mycoplasma pneumoniae* and its role as a human pathogen. *Clin Microbiol Rev* 2004;17:697-728.
7. Narita M. Pathogenesis of extrapulmonary manifestations of *Mycoplasma pneumoniae* infection with special reference to pneumonia. *J Infect Chemother* 2010;16:162-9.
8. Gehrs BC, Friedberg RC. Autoimmune hemolytic anemia. *Am J Hematol* 2002;69:258-71.
9. Smith LG. *Mycoplasma pneumoniae* and its complications. *Infect Dis Clin North Am* 2010;24:57-60.
10. Berg CP, Kannan TR, Klein R, Gregor M, Baseman JB, Wesselborg S, Lauber K, Stein GM. *Mycoplasma* antigens as a possible trigger for the induction of antimicrobial antibodies in primary biliary cirrhosis. *Liver Int* 2009;29:797-809.
11. Carrascosa ME, Lucena MI, Andrade RJ, Caviades JR, Lavín AC, Mones JC, Rivero AP, Serrano VB. Fatal acute hepatitis after sequential treatment with levofloxacin, doxycycline, and naproxen in a patient presenting with acute *Mycoplasma pneumoniae* infection. *Clin Ther* 2009;31:1014-9.
12. Tagliabue C, Salvatore CM, Techasaensiri C, Mejias A, Torres JP, Katz K, Gomez AM, Esposito S, Principi N, Hardy RD. The impact of steroids given with macrolide therapy on experimental *Mycoplasma pneumoniae* respiratory infection. *J Infect Dis* 2008;198:1180-8.