

A Case of Long QT Syndrome Type 3 Aggravated by Beta-Blockers and Alleviated by Mexiletine: The Role of Epinephrine Provocation Test

Junbeom Park, Sook Kyoung Kim, and Hui-Nam Pak

Department of Cardiology, Yonsei University Health System, Seoul, Korea.

Received: June 13, 2011

Revised: December 3, 2011

Accepted: December 5, 2011

Corresponding author: Dr. Hui-Nam Pak,
Department of Cardiology,
Yonsei University Health System,
50 Yonsei-ro, Seodaemun-gu,
Seoul 120-752, Korea.
Tel: 82-2-2228-8459, Fax: 82-2-393-2041
E-mail: hnpak@yuhs.ac

The authors have no financial conflicts of interest.

Long QT syndrome (LQTS) is an uncommon genetic disease causing sudden cardiac death with Torsade de Pointes (TdP). The first line drug treatment has been known to be β -blocker. We encountered a 15-year-old female student with LQTS who had prolonged QTc and multiple episodes of syncope or agonal respiration during sleep. Although her T wave morphology in surface electrocardiography resembled LQTS type 1, her clinical presentation was unusual. During the epinephrine test, TdP was aggravated during β -blocker medication, but alleviated by sodium channel blocker (mexiletine). Therefore, she underwent implantable cardioverter defibrillator implantation.

Key Words: Long QT syndrome type 3, torsade de pointes, β -blocker, mexiletine, SCN5A

INTRODUCTION

Long QT syndrome (LQTS) is an uncommon disease causing sudden cardiac death,¹ and its first line treatment has been known to be β -blocker. But we experienced a patient with atypical clinical presentation, which was aggravated by β -blocker and alleviated by mexiletine. We also report that epinephrine provocation test can play an important role in diagnosis and monitoring of drug efficiency in LQTS.

CASE REPORT

A 15-year-old female middle school student was referred to our hospital because of multiple syncopal episodes. She had experienced four syncopal episodes at school during the last three years. All of these episodes occurred while resting or in class. Her mother noticed the patient's very unusual snoring sound with transient loss of consciousness twice at night, and what seemed like agonal respiration. After that, she had palpitations with presyncope while writing in class. She had a past history of patch repair surgery for ventricular septal defect (VSD) at the age of 5

© Copyright:

Yonsei University College of Medicine 2013

This is an Open Access article distributed under the terms of the Creative Commons Attribution Non-Commercial License (<http://creativecommons.org/licenses/by-nc/3.0>) which permits unrestricted non-commercial use, distribution, and reproduction in any medium, provided the original work is properly cited.

months old, however, there was no abnormality in the physical examination or laboratory findings, and echocardiography showed her heart to be completely normal morphologically and functionally. The only abnormal finding was prolonged QTc (629 ms) in surface 12 lead electrocardiography (ECG) (Fig. 1A). She had no family history of sudden death or other genetic heart disease (Fig. 2). At the time when she was referred to our hospital, she was taking low dose of propranolol. Because ECG at the time of pre-syncope or syncope had not been documented and her clin-

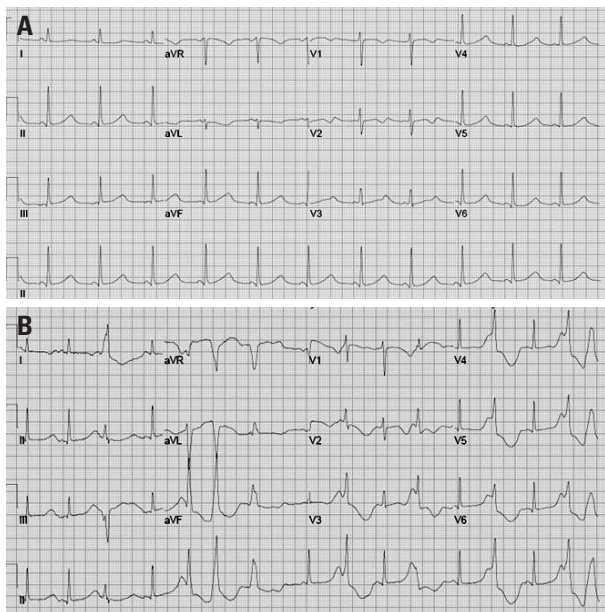

Fig. 1. (A) Baseline standard 12 lead ECG shows prolonged QTc interval (629 ms). (B) 12 ECG shows premature ventricular contraction which was originated from left ventricular basal posteroseptum, related to earlier VSD repair. ECG, electrocardiography; VSD, ventricular septal defect.

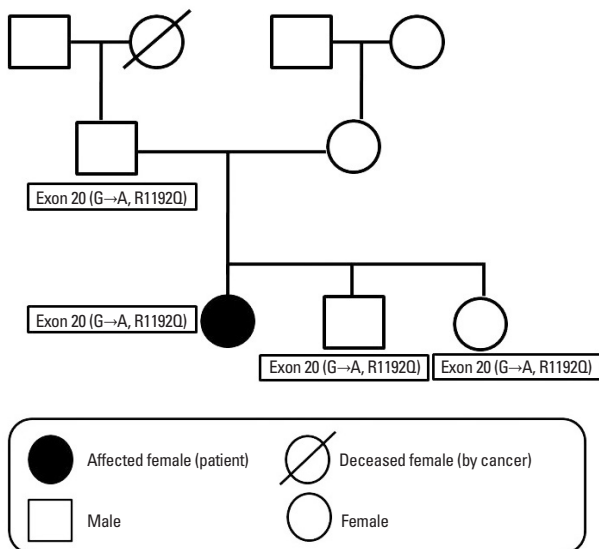

Fig. 2. The genetic pedigree of the patient shows that her grandmother died from pancreatic cancer, and there was no family history of sudden death.

ical presentation was unusual, we stopped propranolol and performed an epinephrine test.

Epinephrine provocation test

After skipping propranolol for 5 times its half life, an epinephrine provocation test was performed and mean QTc was measured after epinephrine test.^{2,3} Mean QTc was significantly prolonged (637.0±48.6 ms; between 585 and 646 ms), and frequent single or couplets of ventricular premature beats appeared (Fig. 3A). We then repeated the epinephrine test with β -blocker medication. With propranolol 120 mg per day, mean QTc was prolonged as 628.5±62.7 ms (between 618 and 634 ms), and non-sustained polymorphic ventricular tachycardia (VT; 200 bpm) appeared following R-on-T phenomenon and spontaneously ended within 8 sec without syncopal event (Fig. 3B). There were two different premature ventricular contraction (PVC) morphologies, and non-sustained VT initiating PVC was localized by 12 lead ECG (Fig. 1B). The origin of PVC seems to be left ventricular (LV) high septum just below the (left) distal HIS bundle. QRS duration is relatively narrow and purely negative in lead aVR and aVF, but initially positive in all other leads, suggesting LV peri-Hisian PVC related to membranous VSD repair. After increasing the dosage of propranolol to 160 mg per day for 3 days, sustained polymorphic VT was induced spontaneously, requiring external defibrillation, and syncope and tonic clonic seizure were documented during the epinephrine provocation test (Fig. 3C). Mean QTc was prolonged as 644.0±33.7 ms (between 619 and 668 ms). However, after stopping propranolol for 4 days, no arrhythmic event was reproducible during the epinephrine provocation test (Fig. 3D).

Implantable cardioverter defibrillator (ICD)

Because the patient's arrhythmia could not be controlled by β -blocker, she underwent ICD implantation. She returned to the emergency room due to ICD shock in the 3rd month after ICD implantation. ICD EGM documented sustained polymorphic VT with cycle length 220 ms and successful ICD therapy. Therefore, we repeated the epinephrine provocation test while medicating with mexiletine 600 mg per day, and there was no event except for QTc lengthening >30 ms (Fig. 3E). She was discharged with mexiletine 600 mg per day and an increase in atrial pacing rate to higher than 70 bpm. During mexiletine medication, there was no VT episode in ICD interrogation for 3 months. However, she arbitrarily stopped the anti-arrhythmic drug due to weakness,

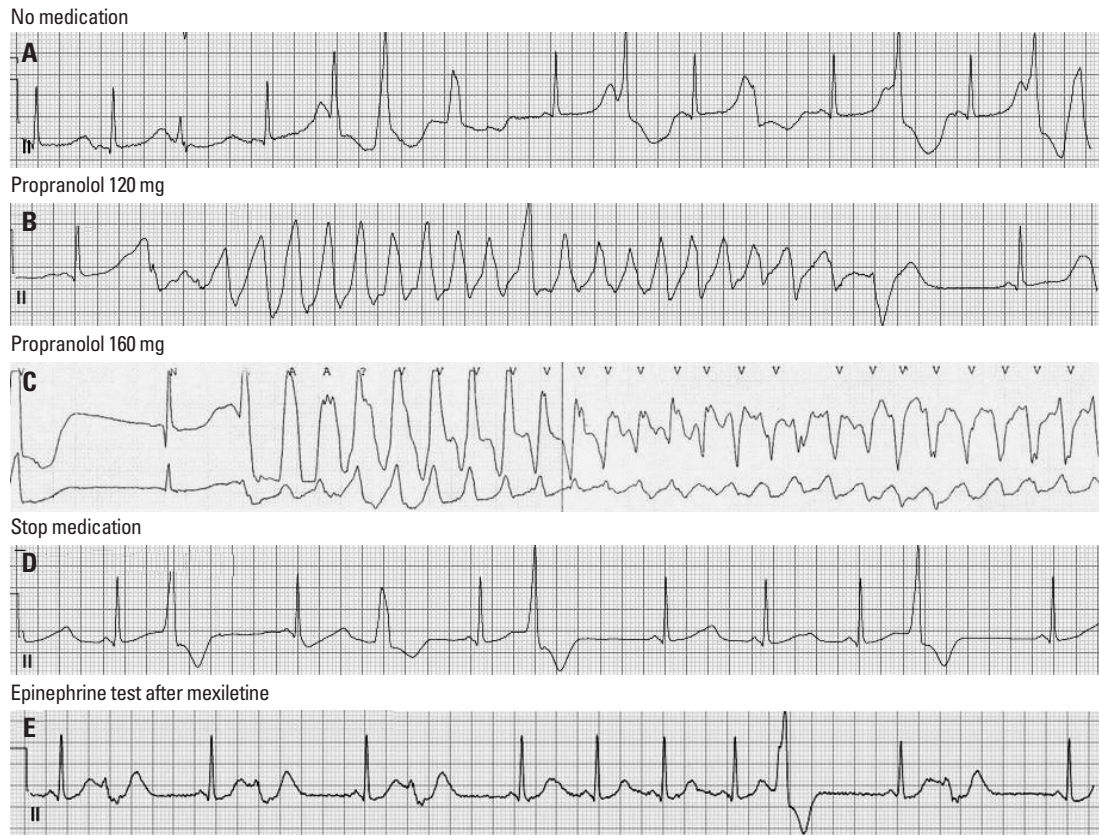

Fig. 3. The ECG documented events during epinephrine provocation test. (A) Baseline epinephrine provocation test showing non-sustained VT with maximal 3 beats of extra-systole. (B) While taking propranolol 120 mg, non-sustained polymorphic VT was repeatedly documented during epinephrine infusion. (C) While taking propranolol 160 mg, torsade de pointes requiring cardioversion was spontaneously induced during epinephrine infusion. (D) After stopping propranolol, only isolated ventricular premature beats were induced by epinephrine infusion. (E) During medication with mexiletine 600 mg per day, the epinephrine provocation test showed no event except for QTc lengthening >30 ms. ECG, electrocardiography; VT, ventricular tachycardia.

and received appropriate ICD shock 8 months after stopping the medication. Therefore, she is presently taking mexiletine 600 mg a day.

DNA isolation and genetic analysis

We genotyped 155 loci from exon 2 to 28 of the SCN5A gene,⁴ and G>A, R1192Q (rs41261344; reference sequence: NM000335) was identified at the exon 20 sequence. However, same base pair change was found in SCN5A genetic analyses in her father and siblings who did not show the phenotypes of LQTs (ECG or symptom) (Fig. 2). Therefore, it seems to be genetic polymorphism in SCN5A, but not a mutation.

DISCUSSION

Over the past few decades, β -blocker has remained as the most effective medication for LQTs, functioning by shortening the repolarization period and reducing the duration of

ventricular tachyarrhythmia episodes.^{5,6} However, the drug failure rate of β -blocker is significantly higher in patients with LQTs type 3,⁷ and mortality and morbidity are also higher in LQTs type 3 than those with types 1 or 2. LQTs type 3 accounts for about 5-10% of LQTs.⁸ Nevertheless, β -blocker has never been reported to aggravate Torsades de Point (TdP) in patients with LQTs type 3. Genetically, LQTs type 3 has been known to be due to the mutation of SCN5A domain which results in a “gain of function in sodium channel” and prolongs action potential duration and QTc. Consequently, the pharmacological blocker of sodium current, mexiletine, shortens the QTc interval and rescues the defect of the SCN5A mutation.^{9,10-12} However, it is not clear whether gene-specific medication, such as mexiletine, is able to prevent sudden cardiac death in patients with LQTs type 3. The SCN5A gene, consisting of 28 exons and 2016 amino acids, is highly expressed in the human myocardium.¹³ The missense, a splice-donor, or frame-shift mutations in SCN5A coding regions have been known to be associated with Brugada syndrome, sudden infant death

syndrome, and Lev-Lenegre disease.¹⁴

In our patient, the clinical presentation of LQTs was unusual (agonal respiration and syncope at rest) and the epinephrine test played a remarkably important role in identifying genetic subtype of LQTs and determining an appropriate treatment. First line drug treatment with β -blocker aggravated TdP, and mexiletine suppressed arrhythmic event in this patient. Without the epinephrine provocation test, β -blocker might have been prescribed and harmed this patient with life-threatening channelopathy. Although Vyas, et al.¹⁵ reported low predictive value of epinephrine test in LQTs type 3, Shimizu, et al.³ described that it still has an important diagnostic value in LQTs type 3. Ethnic difference or undiscovered genetic polymorphism of SCN5A may play some roles in this difference. Therefore, the epinephrine test can be an important diagnostic and drug monitoring test, and complementary to genetic diagnosis.

R1193Q has been implicated in both LQTs type 3, a gain of function disease,¹⁶ and in sudden unexplained nocturnal death syndrome, a loss of function disease.¹⁷ At the same time, R1193Q is considered as a polymorphism in Asians with an allele frequency of 8%.^{4,18} R1192Q in the present case is not distinct from R1193Q in the original hH1 sequence. Therefore, additional polymorphisms in SCN5A may contribute to R1193Q-related QTc prolongation, and we cannot exclude overlap phenotype of LQTs type 3 with Brugada syndrome.¹⁹

In conclusion, we experienced a patient with clinically type 3 LQTs who was aggravated by β -blocker and alleviated by mexiletine. The epinephrine provocation test played a remarkably important role in the diagnosis and monitoring of drug efficiency in this patient.

ACKNOWLEDGEMENTS

This work was supported by a grant from the Korea Health 21 R&D Project (A085136), Ministry of Health and Welfare, and Basic Science Research Program under the National Research Foundation of Korea (NRF), funded by the Ministry of Education, Science and Technology (2010-0010537), Republic of Korea.

REFERENCES

1. Lim SM, Pak HN, Lee MH, Kim SS, Joung B. Fever-induced QTc prolongation and ventricular fibrillation in a healthy young man. *Yonsei Med J* 2011;52:1025-7.
2. Shimizu W, Noda T, Takaki H, Kurita T, Nagaya N, Satomi K, et al. Epinephrine unmasks latent mutation carriers with LQT1 form of congenital long-QT syndrome. *J Am Coll Cardiol* 2003;41:633-42.
3. Shimizu W, Noda T, Takaki H, Nagaya N, Satomi K, Kurita T, et al. Diagnostic value of epinephrine test for genotyping LQT1, LQT2, and LQT3 forms of congenital long QT syndrome. *Heart Rhythm* 2004;1:276-83.
4. Kapa S, Tester DJ, Salisbury BA, Harris-Kerr C, Punliya MS, Alders M, et al. Genetic testing for long-QT syndrome: distinguishing pathogenic mutations from benign variants. *Circulation* 2009;120:1752-60.
5. Schwartz PJ, Priori SG, Spazzolini C, Moss AJ, Vincent GM, Napolitano C, et al. Genotype-phenotype correlation in the long-QT syndrome: gene-specific triggers for life-threatening arrhythmias. *Circulation* 2001;103:89-95.
6. Priori SG, Napolitano C, Paganini V, Cantù F, Schwartz PJ. Molecular biology of the long QT syndrome: impact on management. *Pacing Clin Electrophysiol* 1997;20(8 Pt 2):2052-7.
7. Priori SG, Napolitano C, Schwartz PJ, Grillo M, Bloise R, Ronchetti E, et al. Association of long QT syndrome loci and cardiac events among patients treated with beta-blockers. *JAMA* 2004;292:1341-4.
8. Splawski I, Shen J, Timothy KW, Lehmann MH, Priori S, Robinson JL, et al. Spectrum of mutations in long-QT syndrome genes. KVLQT1, HERG, SCN5A, KCNE1, and KCNE2. *Circulation* 2000;102:1178-85.
9. Bennett PB, Yazawa K, Makita N, George AL Jr. Molecular mechanism for an inherited cardiac arrhythmia. *Nature* 1995;376:683-5.
10. Wang DW, Yazawa K, Makita N, George AL Jr, Bennett PB. Pharmacological targeting of long QT mutant sodium channels. *J Clin Invest* 1997;99:1714-20.
11. Fabritz L, Kirchhof P, Franz MR, Nuyens D, Rossenbacker T, Ottenhof A, et al. Effect of pacing and mexiletine on dispersion of repolarisation and arrhythmias in DeltaKPQ SCN5A (long QT3) mice. *Cardiovasc Res* 2003;57:1085-93.
12. Benhorin J, Taub R, Goldmit M, Kerem B, Kass RS, Windman I, et al. Effects of flecainide in patients with new SCN5A mutation: mutation-specific therapy for long-QT syndrome? *Circulation* 2000;101:1698-706.
13. Gellens ME, George AL Jr, Chen LQ, Chahine M, Horn R, Barchi RL, et al. Primary structure and functional expression of the human cardiac tetrodotoxin-insensitive voltage-dependent sodium channel. *Proc Natl Acad Sci U S A* 1992;89:554-8.
14. Chen Q, Kirsch GE, Zhang D, Brugada R, Brugada J, Brugada P, et al. Genetic basis and molecular mechanism for idiopathic ventricular fibrillation. *Nature* 1998;392:293-6.
15. Vyas H, Hejlik J, Ackerman MJ. Epinephrine QT stress testing in the evaluation of congenital long-QT syndrome: diagnostic accuracy of the paradoxical QT response. *Circulation* 2006;113:1385-92.
16. Wang Q, Chen S, Chen Q, Wan X, Shen J, Hoeltge GA, et al. The common SCN5A mutation R1193Q causes LQTS-type electrophysiological alterations of the cardiac sodium channel. *J Med Genet* 2004;41:e66.
17. Vatta M, Dumaine R, Varghese G, Richard TA, Shimizu W, Aihara N, et al. Genetic and biophysical basis of sudden unexplained nocturnal death syndrome (SUNDS), a disease allelic to Brugada syndrome. *Hum Mol Genet* 2002;11:337-45.

1. Lim SM, Pak HN, Lee MH, Kim SS, Joung B. Fever-induced

18. Ackerman MJ, Splawski I, Makielski JC, Tester DJ, Will ML, Timothy KW, et al. Spectrum and prevalence of cardiac sodium channel variants among black, white, Asian, and Hispanic individuals: implications for arrhythmogenic susceptibility and Brugada/long QT syndrome genetic testing. *Heart Rhythm* 2004;1:600-7.
19. Makita N, Behr E, Shimizu W, Horie M, Sunami A, Crotti L, et al. The E1784K mutation in SCN5A is associated with mixed clinical phenotype of type 3 long QT syndrome. *J Clin Invest* 2008;118:2219-29.