Accepted Manuscript

Janus kinase 1/2 inhibition for the treatment of autoinflammation associated with heterozygous *TNFAIP3* mutation

Ciara M. Mulhern, Msc, Ying Hong, PhD, Ebun Omoyinmi, PhD, Thomas Jacques, PhD, Felice D'Arco, MD, Cheryl Hemingway, PhD, Paul A. Brogan, PhD, Despina Eleftheriou, PhD

PII: S0091-6749(19)30745-6

DOI: https://doi.org/10.1016/j.jaci.2019.05.026

Reference: YMAI 14024

To appear in: Journal of Allergy and Clinical Immunology

Received Date: 29 January 2019

Revised Date: 22 May 2019

Accepted Date: 27 May 2019

Please cite this article as: Mulhern CM, Hong Y, Omoyinmi E, Jacques T, D'Arco F, Hemingway C, Brogan PA, Eleftheriou D, Janus kinase 1/2 inhibition for the treatment of autoinflammation associated with heterozygous *TNFAIP3* mutation, *Journal of Allergy and Clinical Immunology* (2019), doi: https://doi.org/10.1016/j.jaci.2019.05.026.

This is a PDF file of an unedited manuscript that has been accepted for publication. As a service to our customers we are providing this early version of the manuscript. The manuscript will undergo copyediting, typesetting, and review of the resulting proof before it is published in its final form. Please note that during the production process errors may be discovered which could affect the content, and all legal disclaimers that apply to the journal pertain.



Title: Janus kinase 1/2 inhibition for the treatment of autoinflammation associated with heterozygous *TNFAIP3* mutation.

Authors: ¹Ciara M. Mulhern Msc, ¹Ying Hong PhD, ¹Ebun Omoyinmi PhD, ²Thomas Jacques PhD, ³Felice D'Arco MD, ⁴Cheryl Hemingway PhD, ¹Paul A. Brogan PhD, ^{1,5}Despina Eleftheriou PhD.

Affiliations: 1. UCL Great Ormond Street Institute of Child Health, London, United Kingdom; 2. Histopathology Department, Great Ormond Street Hospital for Children NHS Foundation Trust, London, UK; 3. Neuroradiology Department, Great Ormond Street Hospital for Children NHS Foundation Trust, London, UK; 4. Paediatric neurology department, Great Ormond Street Hospital for Children NHS Foundation Trust, London, UK; 5. ARUK centre for adolescent rheumatology, UCL Great Ormond Street Institute of Child Health, London, UK.

Corresponding Author: Despina Eleftheriou, UCL GOS Institute of Child Health, 30 Guilford Street, London WC1N 1EH, UK. Email: d.eleftheriou@ucl.ac.uk. Tel: 00442079052182

Capsule summary: We report a case of autoinflammation caused by a heterozygous variant in *TNFAIP3* manifesting as progressive neuroinflammation. Mutant A20 protein failed to control interferon-dependent transcription. We demonstrate excellent therapeutic response to Janus kinase inhibition.

Keywords: TNFAIP3, interferon, janus kinase inhibition

Disclosures: P. Brogan acknowledge support from Great Ormond Street Hospital Children's Charity and received institutional grants from SOBI, Novartis, Roche, Novimmune, Chemocentryx; and consultancy fees from Roche, Novartis, UCB, and SOBI. C. Mulhern acknowledge support from Great Ormond Street Hospital Children's Charity. D. Eleftheriou was supported by Arthritis Research UK (grant 20164) and has received institutional grants from Roche, Pfizer and Lilly and SOBI. Y. Hong is funded by an Arthritis Research UK project grant (21791). E. Omoyinmi received support from Rosetrees Trust and SOBI. The

remaining authors have nothing to disclose. All research at Great Ormond Street Hospital NHS Foundation Trust and UCL Great Ormond Street Institute of Child Health is made possible by the NIHR Great Ormond Street Hospital Biomedical Research Centre. The views expressed are those of the author(s) and not necessarily those of the NHS, the NIHR or the Department of Health.

To the editor,

Heterozygous loss-of-function pathogenic variants in Tumour-Necrosis-Factor-Alpha-Induced-Protein-3 gene (TNFAIP3) cause autoinflammation due to haploinsufficiency of A20 protein (HA20). HA20 commonly manifests as severe orogenital ulceration and uveitis (1). Central nervous system (CNS) inflammation is rare, but is reported in HA20; and animal studies have illustrated that mice with mutant TNFAIP3 are prone to severe neuroinflammation (2, 3). Loss of A20 function causes spontaneous cerebral inflammation, as demonstrated by robust microglial activation, reactive astrogliosis, endothelial activation, increased oxidative/nitrosative stress and expression of NFkB regulated pro-inflammatory soluble mediators such as IL-1 β , TNF, IL-6 and MCP-1 in the brain (3). CNS involvement as the sole clinical manifestation of heterozygous TNFAIP3 variants in humans has never been described. We report a case of TNFAIP3 mediated autoinflammation manifesting as progressive neuroinflammation. We show that mutated A20 protein failed to control interferon (IFN)-dependent transcription, highlighting an entirely novel mechanism of autoinflammation in HA20. Targeted treatment with the Janus kinase inhibitor (JAKI) baricitinib led to marked clinical, radiological and immunological improvement. Methods are provided online.

The proband (III.1) was an 8 year-old female of non-consanguineous Pakistani-Indian descent (**Fig1A**) who presented with left-sided focal seizures and hemiparesis, uveitis and congitive decline. She had choreoretinitis from the age of 6-months, considered secondary to congenital infection; no pathogen had been identified, however. There was no history of systemic symptoms; she had occasional mouth ulcers, but no genital ulcers. Magnetic resonance imaging (MRI) of her brain revealed contrast-enhancing T2-hypointense intracranial mass lesions, affecting predominantly the grey matter of the paracentral lobule and of the thalamus on the left, with surrounding oedema (**Fig1B-E**). Laboratory tests

included: negative autoantibody screen; and negative/normal: complement function studies; targeted NOD2 genetic testing; nitroblue tetrazolium test; immunoglobulin levels, lymphocyte subsets and CSF analysis (supplemental table 1). She had modestly elevated erythrocyte sedimentation rate (ESR) of 25 mm/h (normal range< 5mm/h); and normal Creactive-protein (CRP, 5 mg/L, normal range< 5mg/L). Brain histology revealed granulomatous inflammation, focal necrosis, and calcification (Fig1F). Tuberculosis (TB) was still considered a possible differential diagnosis, and empirical anti-TB treatment was started (isoniazid/rifampicin/pyrazinamide/moxifloxacin). Brain tissue culture, PCR-testing for mycobacteria, and Quantiferon test were all negative, however. There was progression of the mass lesion, worsening of left-sided hemiplegia, and new onset ataxia. At that point, she was considered to have an unclassified granulomatous neuroinflammatory disorder, reminiscent of neurosarcoid. Based on that, she received treatment with prednisolone 2 mg/kg/day, weaning to 0.5 mg/kg/day over 6 months; and mycophenolate mofetil (1200 $mg/m^2/day$). There was no response to this treatment, with further increase in size of the brain lesion. Intravenous cyclophosphamide (6 doses, 500-750 mg/m^2) was then given, and prednisolone continued at a higher dose (2 mg/kg/day). There was poor response to these treatments and significant steroid related side effects noted (weight gain, Cushingoid appearance, and arterial hypertension). A second brain biopsy again revealed necrotising granulomatous inflammation, and no evidence of infection. Whole-body PET-CT revealed no evidence of malignancy; brain-CT revealed intracerebral calcification (Fig1G). In view of the significant development of intracerebral calcification, she was considered to have an unclassified interferonopathy and was started on baricitinib (6 mg/day), an oral JAK1/JAK2 inhibitor that blocks IFN signalling (via a programme sponsored by Eli Lilly and Company). This resulted in rapid clinical and radiological improvement: 24 months later she remains stable with no further seizures and marked resolution of the intracerebral inflammatory lesion (Fig1H-J). Prednisolone was weaned off for the first time in 2 years. Her younger sister (III.2) suffered from arthritis, and a facial malar type rash from the age of 6 months old. II.4 had died at the age of 17 years, from early-onset systemic lupus erythematosus. II-2 had mild oral ulceration.

Whole exome sequencing (WES) revealed a heterozygous c.A1939C (NM_001270508) p.T647P variant in *TNFAIP3*, confirmed with Sanger sequencing in III-1, also present in the symptomatic sibling (III-2), and mildly symptomatic mother (II-2; **Fig1A and K**). This variant resides in the fourth zinc finger (Znf4) domain of A20, an area that has E3 ubiquitin

ligase activity and is involved in recruiting adaptor proteins, such as Tax-1-binding-protein-1 (TAX1BP1) and the A20-binding-inhibitor of NF- κ B (ABIN-1), to enable A20 to exert its inhibitory function (4).

PBMCs derived from heterozygotes for the p.T647P *TNFAIP3* showed increased expression of NF- κ B phosphorylated p65 transcription factor compared to control cells, p=0.0124 (**Fig1L**). Similar differences were also observed in Human dermal fibroblast cells (HDFC) from III-1 compared to control HDFC, p=0.0001 (**Fig1M**), suggesting that the heterozygous p.T647P *TNFAIP3* variant impaired the ability of the A20 to regulate the canonical NF- κ B pathway. TNF-stimulated HDFC from III-1 also showed increased molecular weight of Lys63-ubiquitinated NF-kappa-B essential modulator (NEMO) as a result of insufficient A20 deubiquitinase activity. (Fig1N).

Activated NF- κ B subunits are known to promote the transcription of genes encoding proinflammatory cytokines (5). Levels of several proinflammatory cytokines were substantially higher in heterozygotes for p.T647P *TNFAIP3* compared to healthy controls: IL-1 β (p=0.02), IL-6 (p=0.02), IL-8 (p=0.02) and TNF- α (p=0.02).

Recent studies suggest that A20 functions as a negative regulator of the NLRP3 inflammasome independently of its role in NF- κ B regulation (1). Consistent with these data, PBMC from III-1 showed constitutive activation of the NLRP3 inflammasome, which resulted in activation of caspase-1 (p=0.009) and increased secretion of active IL-1 β (p=0.007) and IL-18 (p=0.01); supplemental figure 1.

Activation of the interferon regulatory factor-3 (IRF-3), a critical transcription factor that regulates Interferon (IFN) immune responses, is negatively regulated by A20 through interaction with the NF- κ B-activating kinase/Traf family member-associated NF- κ B activator-binding kinase 1 (TBK1) (6). We thus next examined if IFN immune responses were impaired. Type-1 IFN stimulated gene expression levels were upregulated in whole blood from III-1 (**Fig2A**); serum IFN- α and IFN- β were also elevated compared to controls (p=0.04 and p=0.049 respectively). We also observed enhanced expression of phosphorylated IRF-3 in lymphocytes from all heterozygotes for p.T647P *TNFAIP3* variants (p=0.0007, **Fig2B**), and in HDFC from III-1 compared to control, p=0.009 (**Fig2C**). Lymphocytes from III-1 also demonstrated increased phosphorylation of STAT-1 and STAT-3 compared to control, p=0.0001 and p=0.0001 respectively; similar differences in STAT-1 and STAT-3 were observed in HDFC (**Fig2D-E and supplemental figure 2 A-B**).

siRNA mediated silencing of *TNFAIP3* in HDFC resulted in upregulation of phosphorylated p65 (p=0.04), phosphorylated IRF-3 (p=0.0043), phosphorylated STAT-1 (p=0.037), and phosphorylated STAT-3 (p=0.03) expression compared to scrambled siRNA control cells (**supplemental Fig2C-G**).

We documented almost complete clinical and radiological resolution of neuroinflammation in III-1 (**Fig1H-J**), and normalisation of IFN-induced gene expression in whole blood (**Fig2F**) following treatment with baricitinib.

To establish whether the loss of A20 negative regulatory control over IRF-3 activation was secondary to the reduced binding capacity of the A20 protein to TBK1, we next employed a co-immunoprecipitation assay. In HDFC from III-1, there was no significant upregulation in binding of TBK1 to the A20 protein in response to TNF α , in contrast to significantly increased binding of A20/TBK1 observed in control cells (**Fig2G-H**).

We next examined whether IFN-mediated immune responses might be generally dysregulated in HA20, irrespective of neurological involvement, in a 4 year-old non-consanguineous Caucasian male with HA20, without any neurological involvement (**Fig2I**). He presented with recurrent oral inflammation and penile ulceration, and was heterozygous for the p.N98Tfs25 *TNFAIP3* variant, as was his symptomatic father who suffered similar clinical features from early childhood. We confirmed significant upregulation of p65 (p=0.11), phosphorylated IRF-3 (p=0.0001; **Fig2J**) and STAT-1 (p=0.0013) and STAT-3 expression (p=0.009; **Fig2K/L**) in lymphocytes from this boy compared to healthy controls.

We expand the spectrum of clinical presentation associated with HA20 caused by variants in *TNFAIP3*, which now includes progressive neuroinflammation. We provide insights into the mechanism for the observed immunophenotype through loss of A20-mediated negative regulatory control of IRF3 activation, and subsequent dysregulated IFN pathway signalling. *TNFAIP3* mediated autoinflammation should now be considered in the differential diagnosis of neuroinflammation, particularly in the presence of intracerebral calcification and uveitis. JAK inhibition may represent a novel therapeutic approach for autoinflammation and neuroinflammation associated with heterozygous *TNFAIP3* variants.

Neuroinflammation is rare, but has been previously reported in HA20. In a recent case series, CNS vasculitis was reported in 2/16 (13%) HA20 patients. The true frequency of CNS involvement in HA20 may be underappreciated, however, as not all patients were

systematically assessed for presence of neurological involvement (2). We therefore suggest that clinicians should consider screening for neuroinflammation in all patients with suspected HA20. Future collaborative studies may facilitate more detailed phenotype-genotype correlation and could help identify which HA20 patients might be more at risk of neuroinflammation, but currently these data do not exist. Notably, animal studies have TNFAIP3 previously suggested that heterozygous variants in cause milder neuroinflammatory changes compared to the severe neuroinflammation observed in complete A20 KO mice (3). The heterozygous state in our patients, therefore, may contribute to the less severe phenotype observed in some of our patients. Of note, immune cells from II-2 and III-2, also heterozygotes for the p.T647P TNFAIP3 variant, exhibited enhanced NF-κB activity and IRF-3 activation, but these individuals currently have a much milder phenotype, further emphasising the previously described clinical heterogeneity of HA20 even within the same kindred (1,2). Additional modifying alleles, genetic and/or environmental risk factors (such as intercurrent infection or other triggers) may play a role in modifying the phenotype and influence susceptibility to, or disease severity of HA20.

Ciara M. Mulhern Msc, Ying Hong PhD, Ebun Omoyinmi PhD, Thomas Jacques PhD, Felice D'Arco MD, Cheryl Hemingway PhD, Paul A. Brogan PhD, Despina Eleftheriou PhD. UCL Great Ormond Street Hospital

References:

1. Zhou Q, Wang HY, Schwartz DM, Stoffels M, Park YH, Zhang Y, et al. Loss-offunction mutations in TNFAIP3 leading to A20 haploinsufficiency cause an early-onset autoinflammatory disease. Nat Genet. 2016 Jan;48(1):67-+.

2. Aeschlimann FA, Batu ED, Canna SW, Go E, Gul A, Hoffmann P, et al. A20 haploinsufficiency (HA20): clinical phenotypes and disease course of patients with a newly recognised NF-kB-mediated autoinflammatory disease. Ann Rheum Dis. 2018 May;77(5):728-35.

3. Guedes RP, Csizmadia E, Moll HP, Ma A, Ferran C, da Silva CG. A20 deficiency causes spontaneous neuroinflammation in mice. J Neuroinflamm. 2014 Jul 16;11.

4. Gao LL, Coope H, Grant S, Ma A, Ley SC, Harhaj EW. ABIN1 Protein Cooperates with TAX1BP1 and A20 Proteins to Inhibit Antiviral Signaling. J Biol Chem. 2011 Oct 21;286(42):36592-602.

5. Lee Y, Lee E, Zilbernnan-Rudenko J, Chen Y, Gucek M, Siegel RM, et al. A20 regulates NF-kappa B activation through K48 linked polyubiquitination of NEMO. J Immunol. 2017 May 1;198(1).

6. Saitoh T, Yamamoto M, Miyagishi M, Taira K, Nakanishi M, Fujita T, et al. A20 is a negative regulator of IFN regulatory factor 3 signaling. J Immunol. 2005 Feb 1;174(3):1507-12.

7. Omoyinmi E, Standing A, Keylock A, Price-Kuehne F, Gomes SM, Rowczenio D, et al. Clinical impact of a targeted next-generation sequencing gene panel for autoinflammation and vasculitis. Plos One. 2017 Jul 27;12(7).

Figure legends:

Figure 1. Pedigree, magnetic resonance imaging (MRI) imaging features and genetic sequencing results. (A) Pedigree shows segregation of the p.T647P heterozygous TNF alpha induced protein 3 (TNFAIP3) variant. (B-C) Axial T2 weighted images at the level of the peri-rolandic cortex and basal ganglia shows hypointense solid areas (arrows) surrounded by vasogenic oedema in the right paracentral lobule (B) and thalamus (C). (D-E) Axial T1 WI post contrast at the same levels shows intense enhancement of the solid lesions (arrows). (F) Brain biopsy showed necrotising granulomatous inflammation with positive p65 nuclear stain. (G) Computed tomography (CT) brain scan demonstrated foci of calcifications (arrow) in the thalamic lesion and in the periventricular white matter within the area of vasogenic oedema. (H-J) Axial T2 and T1 WI post-contrast showed almost complete resolution of the previously noted lesions. (K) Sanger sequencing chromatogram of TNFAIP3 gene aligned to reference sequence exon 8. Line indicates a heterozygous TNFAIP3 p.T647P variant in III.1, III.2 and II-2. (L-M) There was increased expression of phosphorylated p65 in patient lymphocytes (p=0.0124) and patient human dermal fibroblast cells (HDFC, p=0.0001) compared to control cells. (N) TNF-stimulated dermal fibroblasts from III.1 showed increased abundance and molecular weight of Lys63- ubiquitinated NF-kappa-B essential modulator (NEMO).

Figure 2. Enhanced type 1 IFN (interferon) signalling in immune cells derived from patients with heterozygous p.T647P variant in *TNFAIP3*. (A) Type 1 IFN stimulated gene expression levels were upregulated in whole blood from III-1 at comparable levels to that seen in a patient with STING vasculopathy with onset in infancy (SAVI). Control data were derived from n=13 individuals. (B-C) There was increased expression of phosphorylated IRF-3 in lymphocytes from all heterozygotes for p.T647P *TNFAIP3* (p=0.0007) and in human dermal fibroblast cells (HDFC) from III-1 (p=0.009) compared to control cells. (D-E). Lymphocytes from p.T647P *TNFAIP3* heterozygotes demonstrated increased STAT-1 and STAT-3 expression, p=0.0001. (F) Treatment with an oral JAK 1/2 inhibitor resulted in a significant decrease in type I IFN gene expression. (G-H) In fibroblasts derived from III-1 there was impaired ability of the p.T647P A20 protein to bind to TBK1 in response to TNF- α . (I) Pedigree for family of patient with heterozygous p.N98Tfs25 *TNFAIP3* associated autoinflammation. (J-L) There was also increased expression of phosphorylated IRF-3 (p=0.0001), STAT-1 (p=0.0013) and STAT-3 (p=0.009) in lymphocytes derived from the p.N98Tfs25 *TNFAIP3* heterozygote compared to control cells (p=0.0001). IRF3=interferon-

regulatory-factor-3; STAT1 and STAT3=signal transducer and activator of transcription-1 and 3; STING=stimulator of interferon genes; *TNFAIP3*= TNF alpha induced protein 3.

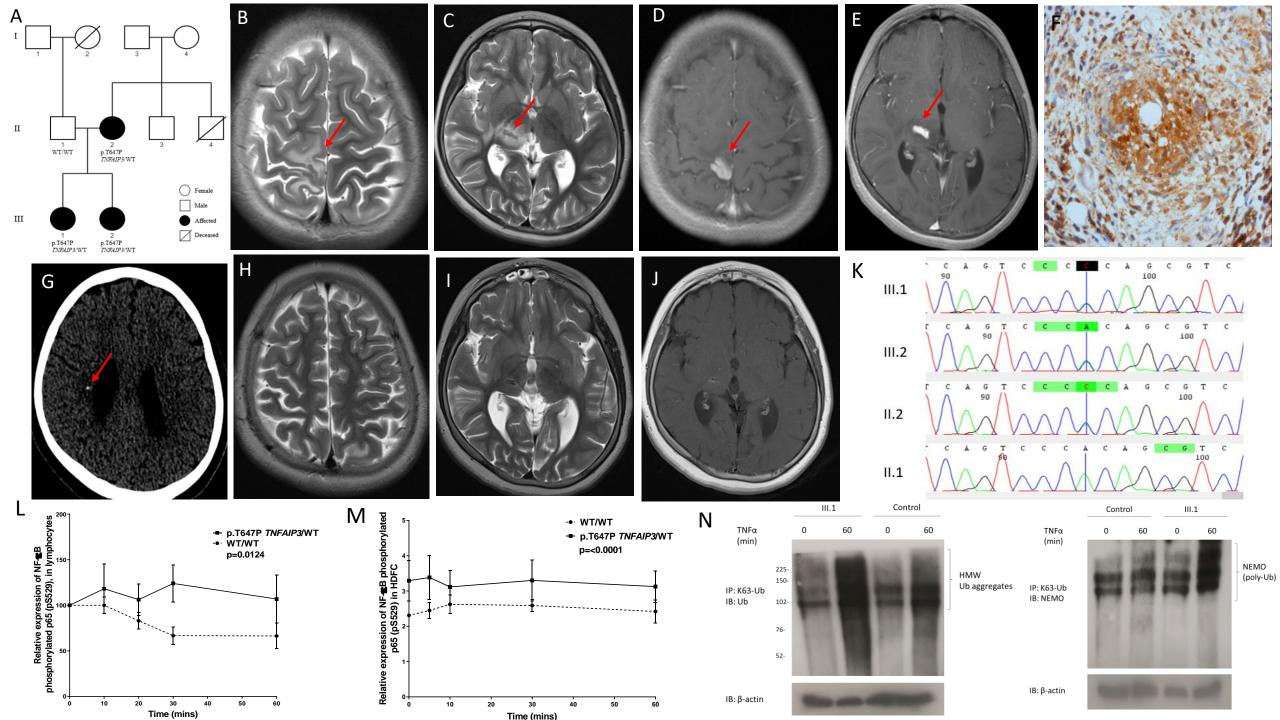

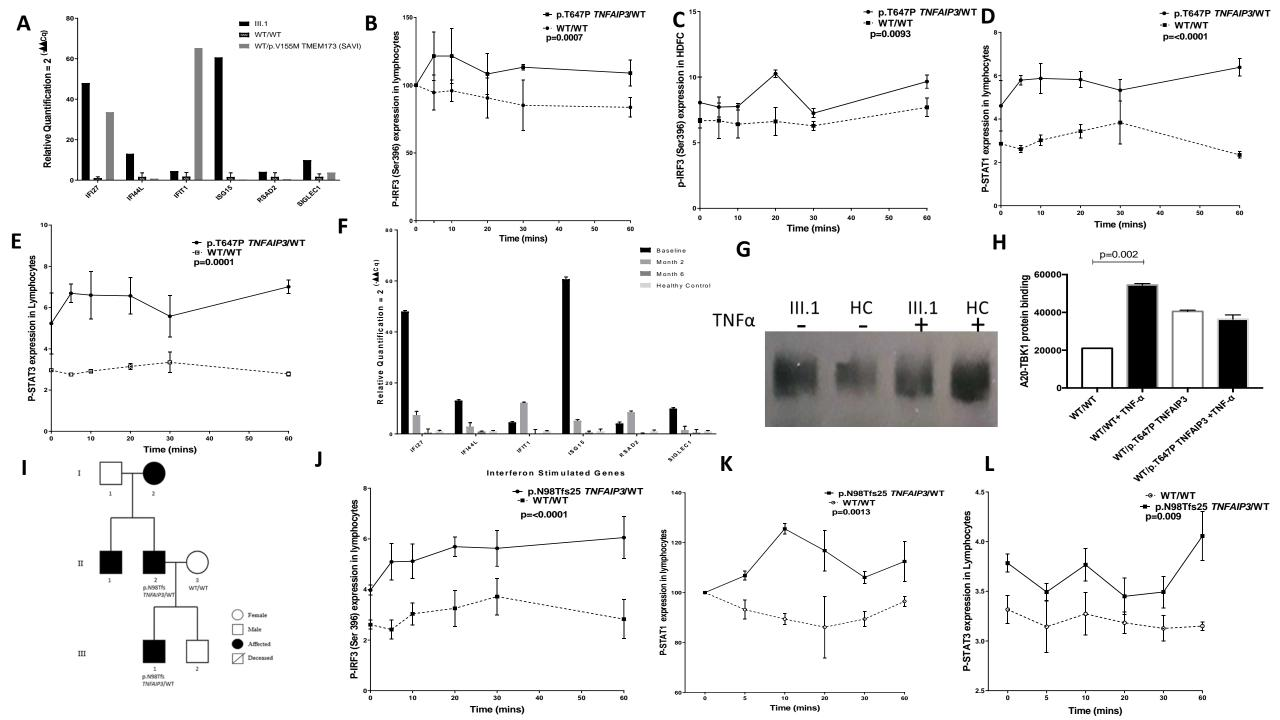

Supplemental online methods

Patients

This study was approved by the Bloomsbury ethics committee (ethics number 08H071382). We obtained written informed consent from all the patients, family members and healthy controls (ethics number 11/LO/0330) who participated in the study. Baricitinib was made available through the following program sponsored by Eli Lilly and Company: Compassionate Use Treatment Protocol I4V-MC-JAGA: Treatment of Conditions Expected to Benefit From JAK 1/2 Inhibition: CANDLE, CANDLE-Related Conditions, SAVI and Severe Juvenile Dermatomyositis (NCT01724580).

Genetic sequencing

Whole exome sequencing (WES) was performed using the Illumina HiSeq 300 platform. Data were analysed in Galaxy platform (usegalaxy.org) and SNPs annotated using wANNOVAR. The additional case of HA20 studied as disease control, was sequenced on the Vasculitis and Inflammation Panel (VIP)(7).

The *TNFAIP3* variant was confirmed and familial segregation ascertained by PCR and Sanger sequencing using BigDye v3.1 kit (Applied Biosystems) and primers to amplify and sequence exon 8 forward: ATCTCTGTATCGGTGGGGTG and reverse: TTGTCACTGTCGGTAGAAAACG.

Peripheral blood mononuclear cell (PBMC) isolation and stimulation

Peripheral Blood Mononuclear cells (PBMC) were isolated from freshly drawn heparinized blood by gradient density centrifugation using LymphoprepTM (StemcellTM Technology, Vancouver, Canada). Blood was diluted with the equal volume of RPM1640 medium and overlaid on an equal volume of Ficoll-Paque reagent, and then centrifuged 800 g for 10 min. The PBMC layer was taken, washed and resuspended in warm RPMI with 10% FCS. Cells were seeded at 2×10^6 cells per well in a 6-well plate and were processed for protein extraction or stimulated with 100ng/ml TNFα for up to 60 minutes to induce NF-κB activation.

Immunoprecipitation and immunoblotting

Whole cell lysates were prepared using RIPA buffer (Thermo Fisher Scientific) and 1% proteinase inhibitor from isolated PBMC or dermal fibroblasts. For immunoprecipitation, lysates were mixed with antibodies (1:100) and incubated with 50 µl of protein A Dynabeads (Thermo Fisher Scientific) overnight at 4 °C. Immunoprecipitates were boiled in 30 µl of $2\times$ Laemmli's buffer with 10% β Mercaptoethanol, washing with PBS. For Immunoblotting, samples were subjected to SDS-polyacrylamide gel electrophoresis analysis, and electro transferred onto polyvinylidene difluoride membranes (Millipore). Membranes were blocked with milk and probed with primary and secondary antibodies and visualized with enhanced chemiluminescence detection system (ECL, Amersham Pharmacia Biotech). The following antibodies were used: A20/TNFAIP3 (#5630 CST), TBK1 (D1B4, CST), ACTN (MAB 1501R, MERCK Millipore), RIP1 (#3493, CST), K65-Ub antibody (Merck, 05-1308), Ub (sc-271289) and NEMO (sc-56919).

Caspase-1 activity

PBMC were seeded in a 96-well plate at a density of 1.6×10^5 cells/well (8.0×10^5 cells/ml). Relevant wells were primed with 100 ng/ml LPS for 4 h, and, if required, then stimulated with 10 mM ATP for 30 min. Caspase-1 activity was measured using FLICA (ImmunoChemistry Technologies), a cell-permeable fluorescent probe (FAM-YVAD-FMK) that binds active caspase-1. Cells were incubated for 1 h with FLICA at 37°C and stained with PE-conjugated anti-CD14 (BD) to identify monocytes. Cells were subsequently analyzed for the frequency of CD14+ FLICA+ cells.

Interferon (IFN) stimulated gene RNA expression from whole blood

Whole blood was collected into PAXgene tubes and RNA extracted using the PreAnalytix RNA isolation. RNA concentration was assessed with a Nanodrop (FLUOstar Omega, Labtech). We performed quantitative reverse transcription polymerase chain reaction (qPCR) analysis using the iTaq Universal SYBR Green Supermix (172-5121, Bio-Rad), and cDNA derived from 400 ng total RNA. Using Qiagen Quantitect primers for IFI27(NM_001130080), IFI44L(NM_006820), IFIT1 (NM_001001887), ISG15(NM_005101), RSAD2(NM_080657), SIGLEC1(NM_023068), the relative abundance

of each of these target transcripts were normalized to the expression level of HPRT1(NM_000194) (HS_HPRT1_1_SG), assessed using the CFX Maestro software.

Interferon regulatory factor (IRF-3), Signal transducer and activator of transcription 1 and 3 (STAT-1, STAT-3) and p65 phosphorylation assays

PBMC were treated with 100 ng/ml TNF- α for up to 60 min. Cells were fixed using BD Cell Fix Buffer (10 min at 37oC) and then permeabilized using BD PermIII Buffer (30min at 4°C) prior to staining with PE-anti-NF- κ B p65 pS529 (BD Bioscience, cat: 565447), PE-anti-IRF3 (BD Bioscience, cat: 612564) PE-anti-STAT1(BD Bioscience, cat: 61256) or Alexa-fluor-488-STAT3 (BD Bioscience, cat 557814) anrtibodies. Flow cytometry analysis was performed on a BD Calibre flow cytometer. Results were analysed using FlowJo v10.4.2.

Dermal fibroblasts and siRNA silencing of TNFAIP3 experiments

Dermal fibroblasts were explanted from III-1 and from controls without any identifiable inflammatory condition and maintained in DMEM/F12 (Dulbecco's Modified Eagle medium: Nutrient Mixture F-12) supplemented with 10% FBS and 100U/ml Penicillin and 100µg/ml Streptomycin (LifeTechnologies) at 37°C in 5% CO2 in a humidified incubator. siRNA knockdown was performed in these fibroblast via transient transfection using with 100 nM of siRNA targeting TNFAIP3 (Santa Cruz, SC-37007) or a negative control. siRNAs were transfected via complexation with Lipofectamine RNAiMAX (Thermofisher scientific) according to the manufacturer's instructions. At 48 h post transfection knockdown efficiency was evaluated by quantitative real-time PCR. The Quantitic TNFAIP3 primers were used (Qiagen, QT00070301).

Measurement of cytokines

Multiple cytokines were quantified at different time points in the serum of affected patients (III-1, III-2 and II-2), family members (II-1), and healthy controls by electrochemiluminescence immunoassay using Meso Scale Discovery plates according to the manufacturer's instructions. Data were analysed with Discovery Workbench 4.0. Control sera was obtained from healthy paediatric controls (n=15, 9 female median age 14, range 12-18 years old) with local ethics approval (REC 11/LO/0330).

Statistical analyses

All experiments were complicated in triplicates unless otherwise specified. Results are expressed as mean and standard error of the mean or median and range where appropriate. All statistics (ANOVA, unpaired Student's t test, or Mann Whitney U test) and graphs were produced using Prism version 7 (GraphPad). P < 0.05 was considered significant.

Supplemental figure 1. NLRP3 inflammasome activation associated with p.T647P heterozygous variant in *TNFAIP3*. A Peripheral blood mononuclear cells (PBMC) from III.1 constitutively expressed higher levels of FLICA (caspase-1) in response to lipopolysaccharide (LPS) (mean 16.57, SEM 2.533) compared with controls (mean 4.667, SEM 0.01, p=0.009). (**B and C**). There was increased release of IL-1 β and II-18 in supernatants from PBMC derived from III.1 following LPS stimulation compared with healthy controls (p=0.007 and p=0.01 respectively). Differences in IL-1 β , IL-18 secretion and caspase 1 activation were also observed between PBMC derived from III.1 and healthy control cells after ATP addition. Results are expressed as mean and standard error of the mean. P< 0.05 by unpaired t test were considered significant. NLRP3= NLR Family Pyrin Domain Containing 3; *TNFAIP3*= TNF alpha induced protein 3.

Supplementary figure 2. siRNA mediated silencing of *TNFAIP3* enhances type I interferon (IFN) signalling. (A-B). Human dermal fibroblasts (HDFC) from III-1 also demonstrated increased phosphorylation of STAT1 and STAT3 compared to healthy control cells (p=<0.0001 and p=<0.0001 respectively) (C-G) siRNA mediated silencing of *TNFAIP3* in human dermal fibroblast cells (HDFC) resulted in enhanced expression of phosphorylated p65((0.04), IRF-3 (p=0.004), STAT-1 (p=0.03), and STAT-3 (p=0.03) compared to scrambled siRNA control cells. (G-H) There was increased expression of phosphorylated p65 in lymphocytes from a patient with p.N98Tfs25 *TNFAIP3* variant in comparison to healthy control cells (p=0.011). Experiments were performed in triplicate, and results expressed as mean and standard error of the mean. P< 0.05 by unpaired t test were considered significant. IRF3=interferon regulatory factor3; STAT1 and STAT3=signal transducer and activator of transcription-1 and 3; siRNA= small inhibitory ribonucleic acid; *TNFAIP3*= TNF alpha induced protein 3.

Laboratory investigations	Patient III.1 (Reference range)
Autoantibodies persistent >3 months	Absent ¹
Haemoglobin	10g/L ² (120-160)
Platelet count	182x10 ⁹ /L ³ (150-450)
White blood cell count	$6.25 \text{ x}10^9/\text{L}^4$ (4.0-11)
Lymphocyte subsets	Normal
Immunoglobulin G	19.9 g/L (3.1-13.8)
Immunoglobulin A	1.94 g/L (0.4-0.7)
Immunoglobulin M	2.29 g/L (0.5-2.2)
Immunoglobulin D	7 kU/L (2-100)
Adenovirus, CMV, EBV, HSV, VZV,	Negative
Parechovirus PCR	
Toxoplasma PCR	Negative
Mycoplasma antibodies	Negative
Quantiferon	Negative
Nitroblue tetrazolium test	Normal
Brucella serology	Negative
Toxocara srology	Normal
16sPCR and 18s PCR CSF	Negative
JC and BK virus	Negative
Complement C3	1.77 g/L (0.75-1.65)
Complement C4	0.24 g/L (0.14-0.54)
Liver enzymes	ALT 15 U/L (10 – 25)
	ALP 96 U/L (150-380)
CSF white cell count	$< 1x \ 10^{6}$
CSF cytospin	Negative
CSF oligoclonal bands	Negative

Supplementary Table 1: Patient III-1 routine clinical laboratory investigations.

^{1.} Autoantibodies tested: antinuclear antibodies, anti-neutrophil cytoplasm antibodies, rheumatoid factor, anti-tissue transglutaminase antibodies, anti-thyroid peroxidase antibodies, anti myelin oligodendrocyte antibodies, anti-yo, anti-hu, anti ri antibodies, NMDAR antibodies, rheumatoid factor antibodies, coeliac screen antibodies, b2 glycoprotein and anticardiolipin antibodies.

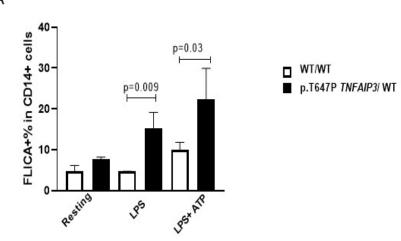

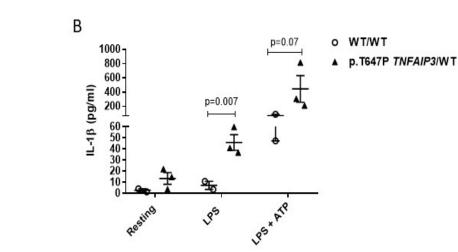

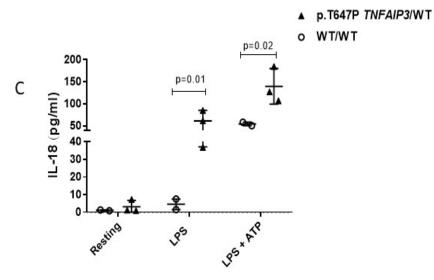

А

