

Chapman University
Chapman University Digital Commons

Communication Sciences and Disorders Faculty
Articles and Research

Communication Sciences and Disorders

1-23-2019

A Child With Congenital Aglossia: A Narrative Review and Descriptive Case Study

Betty McMicken

Follow this and additional works at: https://digitalcommons.chapman.edu/comm_science_articles



Part of the [Speech Pathology and Audiology Commons](#)

A Child With Congenital Aglossia: A Narrative Review and Descriptive Case Study

Comments

This article was originally published in *SAGE Open* in 2019. DOI: [10.1177/2158244018824515](https://doi.org/10.1177/2158244018824515)

Creative Commons License




This work is licensed under a [Creative Commons Attribution 4.0 License](https://creativecommons.org/licenses/by/4.0/).

Copyright

The authors

A Child With Congenital Aglossia: A Narrative Review and Descriptive Case Study

SAGE Open
January-March 2019: 1–11
© The Author(s) 2019
DOI: 10.1177/2158244018824515
journals.sagepub.com/home/sgo


Betty McMicken¹, Margaret Vento-Wilson², Mary Warden³,
Melissa Hall⁴, and Kelly Rogers⁵

Abstract

This article details an account of a young female with congenital aglossia. Because of the low incidence of this anatomical and physiological presentation, this narrative review includes a brief historical review of the disorder and a detailed description of: (1) reports in the literature of congenital hypoglossia and aglossia, (2) characteristics of speech in children with congenital aglossia below the age of 18 years, and (3) the medical history, speech acquisition, and course of intervention of a 5-year-old girl with congenital aglossia currently in speech treatment.

Keywords

communication, communication studies, non-verbal, rehabilitation, speech communication

Introduction

This article introduces the reader to the condition of congenital aglossia (CA), in which individuals are born without a tongue. There are few documented cases of CA from the literature because the majority of infants born with aglossia do not survive without medical intervention, due primarily to complications with the airway and/or feeding. The authors will detail a narrative review and case description of KG, a now 5-year-old female born with the condition of CA. Complicating factors in KG's history include an inability to feed orally at birth with a resultant gastrostomy tube, and a tracheostomy due to the presence of excessive pharyngeal tissue causing airway insufficiency. This CA case study is unique as the information was gathered through record review, parental interview, and 30 days of direct intervention with KG from two speech-language pathologists (SLPs) with expertise in this syndrome. The client's medical history and current path toward speech sound acquisition will be discussed in hopes of assisting other professionals and families working with a child or client with CA.

Background Literature on CA and Hypoglossia

CA is a rare syndrome in which an individual is born without a tongue. It was first documented in 1718 by de Jussieu. According to Salles et al. (2008), the condition of CA is caused by a failed embryogenesis of the lateral lingual

swellings and tuberculum impar that occurs during the fourth to eighth gestational weeks. The term *aglossia* refers to the congenital absence of the entire tongue. The related terms, *microglossia* and *hypoglossia*, refer to an abnormally small tongue and an incompletely developed tongue, respectively (Salles et al., 2008). A review of the literature reveals reports of aglossia and hypoglossia associated with limb deformities (Alexander, Friedman, Eichen, & Buchbinder, 1992; Christian, Goldberg, Sturman, & Ingersoll, 1984; Coşkunfirat, Velidedeoğlu, Demir, & Kurtay, 1999; Grippaudo & Kennedy, 1998; Gupta, 2012; Hall, 1971; Howard & Hurt, 1976; Johnson & Robinow, 1978; Kettner, 1907; Knoll, Karas, Persing, & Shin, 2000; Lustmann, Lurie, Struthers, & Garwood, 1981; Mishima, Sugihara, Mori, & Sakuda, 1996; Nevin, Burrows, Allen, & Kernohan, 1975; Rosenthal, 1932; Simpson & Meinhold, 2007; Tüysüz, Erginel, Unutmaz, & Cenani, 1994; Wada et al., 1980; Wadhwani, Mohammed, &

¹Chapman University, Irvine, CA, USA

²California State University, Long Beach, USA

³Speech Pathology Associates, Inc, Irvine, CA, USA

⁴The University of Queensland, Gatton, Australia

⁵Saddleback College, Mission Viejo, CA, USA

Corresponding Author:

Margaret Vento-Wilson, Speech Language Pathology, California State University, Long Beach, 1250 Bellflower Blvd., Long Beach, CA 90840, USA.

Email: Margaret.Vento-Wilson@csulb.edu



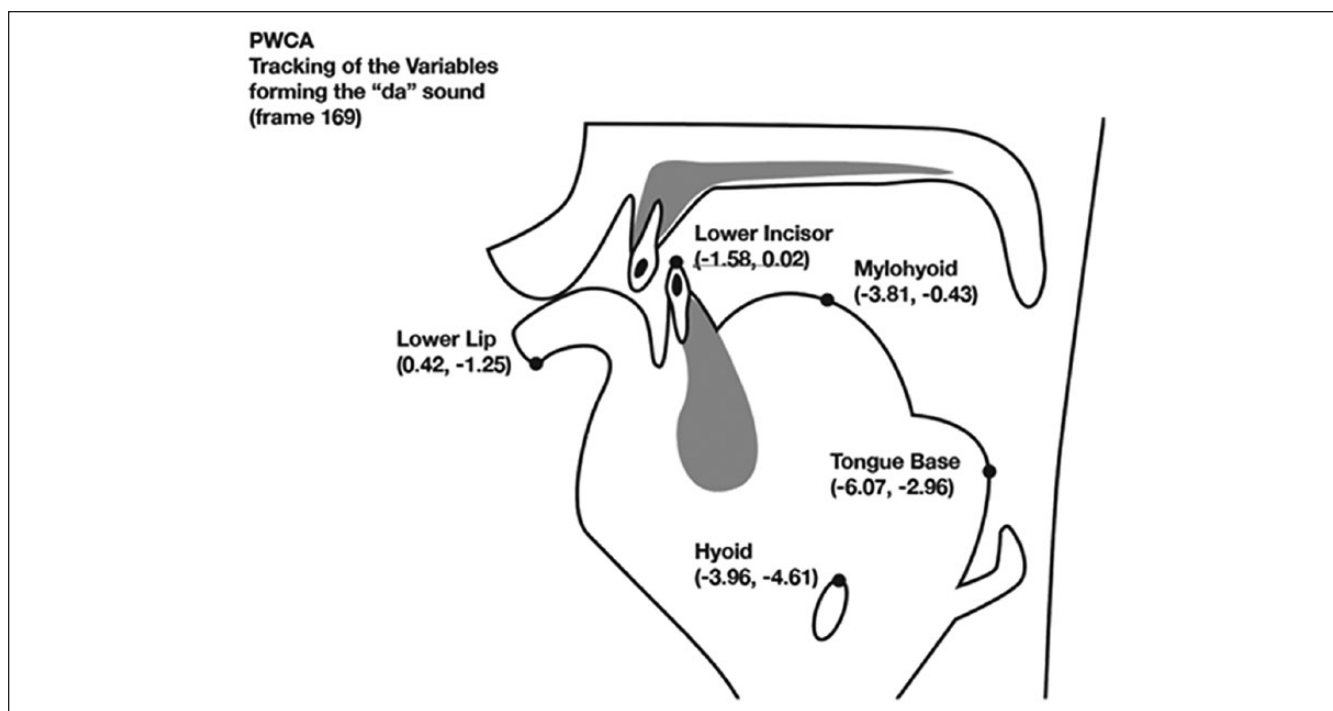

Figure 1. An image of the PwCA from cineradiographic data collected by Allison et al. (1987).

Note. PwCA = person with congenital aglossia.

Salm, 2007; Yamada, Konno, Yoshimichi, Saitou, & Kochi, 2000), deafness (Higashi & Edo, 1996), situs inversus (Amor & Craig, 2001; Dunham & Austin, 1989; Jang, Lee, Choung, Son, & Tockgo, 1997), thyroid dysfunction (Kantaputra & Tanpaiboon, 2003), and several associated craniofacial syndromes (Kuroda & Ohyama, 1981; Neidlich et al., 1988). Another common condition accompanying both CA and hypoglossia is micrognathia (Roth, Sommer, & Strafford, 1972). See Figure 1 for images on CA (Allison et al., 1987).

The above syndromes are collectively referred to as oromandibular-limb hypogenesis syndromes (OLHS) (Grippaudo & Kennedy, 1998) and occur only rarely across populations. In 1971, Hall conducted an overall classification of OLHS, as seen in Table 1.

The terms microglossia and hypoglossia are often used interchangeably in the literature to describe aglossia. However, true isolated CA, in absence of other syndromes or symptoms, has been described in only 13 reports (Allison et al., 1987; de Jussieu, 1718; Eskew & Shepard, 1949; Farrington, 1947; Goto, Tanaka, & Iizuka, 1991; Higashi & Edo, 1996; Khalil, Dayal, Gopakumar, & Prashanth, 1995; Kumar & Chaubey, 2007; Kuroda & Ohyama, 1981; Pettersson, 1961; Rasool et al., 2009; Salles et al., 2008; Watkin, 1925). Cineradiographic and audio-visual materials from the 16-year-old female cited in Allison et al. (1987) have been studied extensively (McMicken et al., 2014; McMicken, Vento-Wilson, Von Berg, & Rogers, 2015; McMicken, Von Berg, & Iskarous, 2012). Additional studies

have been conducted using electropalatography, videofluorography, and real-time magnetic resonance imaging (MRI) with the person with CA (PwCA) in her 40s (McMicken, Von Berg, Wang, Kunihiro, Vento-Wilson, & Rogers, 2015; McMicken, Kunihiro, Wang, Von Berg, & Rogers, 2014; McMicken et al., 2017; McMicken, Vento-Wilson, Wang, & Rogers, 2015). In addition, taste testing was conducted with the female as an adult (Mahood, Wang, McMicken, & Rock, 2017; McMicken, Wang, & Vento-Wilson, 2014).

Description of Speech in Pediatric Cases of CA

There are only six accounts in the literature of speech in a child with CA (CwCA). The earliest account in the literature is found in de Jussieu (1718), which was translated by Twisleton (1873) when he described the speech of a 16-year-old Portuguese girl as

...speaking is performed by her so distinctly and so easily that one could not believe that the organ of speech is wanting to her, if one were not told of it beforehand; for she pronounced in my hearing not only all the letters of the alphabet, and several syllables separately, but even a series of words forming complete sentences. I remarked, nonetheless, that among the consonants there are some in particular which she pronounces with greater difficulty than others, such as C, F, G, L, N, R, S, T, X, and Z; and when she is obliged to pronounce them slowly or separately, the trouble which she takes to sound them is manifested by a stoop of the head, in which she draws in her chin towards the

Table 1. Syndromes Associated With Oromandibular and Limb Hypogenesis.

| Name | Definition | | | | | | | |
|---|--|--------------------------|------------|------------------|---|-------------------------------|----------------------------|-----------------------------------|
| Type I | | | | | | | | |
| Hypoglossia | Characterized by an underdeveloped tongue | | | | | | | |
| Aglossia | Characterized by the absence of a tongue | | | | | | | |
| Type II | | | | | | | | |
| Hypoglossia-Hypodactylia | Characterized by a small tongue associated with deficiencies in the fingers and/or toes | | | | | | | |
| Hypoglossia-Hypomelia (Peromelia) | Characterized by a small tongue associated with shortened arm and leg bones | | | | | | | |
| Hypoglossia-Hypodactylomelia | Characterized by a small tongue and varying presentations of the above described features | | | | | | | |
| Type III | | | | | | | | |
| Glossopalatine Ankylosis (Ankyloglossum Superius Syndrome) | Characterized by an intraoral band of varying thickness that attaches to the tongue via the alveolar ridge or the hard palate | | | | | | | |
| <table> <tr> <th>Subordinate Presentation</th><th>Definition</th></tr> <tr> <td>With Hypoglossia</td><td rowspan="4">Characterized by a small tongue and varying presentations of the above described features</td></tr> <tr> <td>With Hypoglossia-Hypodactylia</td></tr> <tr> <td>With Hypoglossia-Hypomelia</td></tr> <tr> <td>With Hypoglossia-Hypodactylomelia</td></tr> </table> | | Subordinate Presentation | Definition | With Hypoglossia | Characterized by a small tongue and varying presentations of the above described features | With Hypoglossia-Hypodactylia | With Hypoglossia-Hypomelia | With Hypoglossia-Hypodactylomelia |
| Subordinate Presentation | Definition | | | | | | | |
| With Hypoglossia | Characterized by a small tongue and varying presentations of the above described features | | | | | | | |
| With Hypoglossia-Hypodactylia | | | | | | | | |
| With Hypoglossia-Hypomelia | | | | | | | | |
| With Hypoglossia-Hypodactylomelia | | | | | | | | |
| Type IV | | | | | | | | |
| Intraoral bands and fusion | Characterized by abnormal tissue bands with full or partial fusion within the oral cavity, such as the upper and lower gums | | | | | | | |
| <table> <tr> <th>Subordinate Presentation</th><th>Definition</th></tr> <tr> <td>With Hypoglossia</td><td rowspan="4">Characterized by a small tongue and varying presentations of the above described features</td></tr> <tr> <td>With Hypoglossia-Hypodactylia</td></tr> <tr> <td>With Hypoglossia-Hypomelia</td></tr> <tr> <td>With Hypoglossia-Hypodactylomelia</td></tr> </table> | | Subordinate Presentation | Definition | With Hypoglossia | Characterized by a small tongue and varying presentations of the above described features | With Hypoglossia-Hypodactylia | With Hypoglossia-Hypomelia | With Hypoglossia-Hypodactylomelia |
| Subordinate Presentation | Definition | | | | | | | |
| With Hypoglossia | Characterized by a small tongue and varying presentations of the above described features | | | | | | | |
| With Hypoglossia-Hypodactylia | | | | | | | | |
| With Hypoglossia-Hypomelia | | | | | | | | |
| With Hypoglossia-Hypodactylomelia | | | | | | | | |
| Type V | | | | | | | | |
| The Hanhart Syndrome | Characterized by hypoglossia in conjunction with hypodactylia, hypomelia, and micrognathia | | | | | | | |
| Charlie M. Syndrome | Characterized by hypoplasia of the mandible, ectrodactyly, syndactyly, small mouth, hypodontia, facial paralysis, and cleft palate | | | | | | | |
| Pierre Robin Syndrome | Characterized by micrognathia, glossoptosis, and often cleft palate | | | | | | | |
| Moebius Syndrome | Characterized by weakness or paralysis of multiple cranial nerves with a resulting effect on muscles of the face and eyes | | | | | | | |
| Amniotic Band Syndrome | This syndrome is highly variable, with presentation often seen in the arms and legs, head and face, and internal organs | | | | | | | |

throat or larynx, as if to raise the latter, and pressing it, to make it come near the teeth, and to bring it to their level. (pp. 62-63)

In 1907, Kettner cited a case of a 4-year-old male CwCA, and concomitant syndromes (i.e., cleft and limb deformities), that was later described by Rosenthal (1932), Fulford, Ardran, and Kemp (1956), and Ardran, Beckett, and Kemp (1964). This case and others are described in Table 2.

In 2008, Salles et al. described the speech of a female CwCA who had undergone mandibular surgery and speech therapy:

Our patient had a neutral voice quality and moderate impairment of nasal resonance. She also had severe articulation problems, with more marked distortions in the articulation of the phonemes /t/, /d/, /n/, /s/, /z/, /l/, /f/ and omission of the phonemes /l/ and /r/. She tried to make the lower lip touch the maxillary incisors to articulate linguodental phonemes, but had marked difficulties because of lack of muscle tone, which made her speech sound imprecise and

slurred. Speech and hearing therapy improved this pattern, and after 10 months of exercises, the plosive phonemes /t/ and /d/ and the nasal phoneme /n/ became clearer and better articulated. The fricative phonemes /s/ and /z/ also became clearer, but distortions in the articulation of the phonemes /f/ remained. (p. 46)

The next example of a CwCA is found in Rasool et al. (2009) with a brief description of the speech of a 6-year-old male who, according to the article, demonstrated difficulty pronouncing lingual consonants.

Medical History of 5-Year-Old KG

The present article focuses on the case history of KG, a female CwCA, which was obtained through record review and parent interview. KG was born at 37 weeks gestation to a healthy 26-year-old primigravida woman. Antenatal testing and morphology scans conducted throughout the pregnancy were reported as normal. KG had a birth weight of 2.29 kg

Table 2. Characteristics of CA Speech With Comorbidities.

| Study | Client description | Description |
|---|--|---|
| Rosenthal (1932) | 4-year-old male CwCA with cleft and limb deformities | ... This child was able to talk, and he could pronounce all the vowels and most of the consonants, especially the ones that do not depend on the tongue for pronunciation. (p. 385) |
| Fulford, Ardran, and Kemp (1956) | | ... The boy pronounced his letters well except for d and t. (pp. 400-401) |
| Fulford, Ardran, and Kemp ^a (1956) | | ... a girl had a narrow face and small lower jaw. The anterior two thirds of the tongue was missing but there was a hypertrophied sublingual gland. The posterior one third was rudimentary. ... The viscera, including dextrocardia, were transposed. Speech was good, the t and th sounds were normal, but she could not 'hiss' as in c, s and x. (pp. 400-401) |
| Pettersson (1961) | 2½-year-old male CwCA | [The child]. ... had difficulty in learning to talk ... but could say single words. (p. 95) |
| Allison et al. (1987) | 16-year-old female CwCA | ... the subject's speech was more rapid than normal, clipped and staccato with use of excessive jaw movements, lack of solid closure and premature release of consonants. However listener perception was of normal production. ... (p. 420) |

Note. CA = congenital aglossia; CwCA = child with CA.

^aThis case was originally documented in 1925 by Watkin; however, that manuscript was not available to the authors at this time.

and was delivered vaginally with forceps assistance secondary to prolonged fetal tachycardia. KG was hypoxic at birth, requiring continuous positive airway pressure and suction for resuscitation. KG was diagnosed with CA, and an ultrasound of the neck at 6 months showed incomplete thyroid gland formation with an absent left lobe and isthmus. These results were supported by a thyroid scan conducted at a nuclear medicine facility. Magnetic resonance imaging conducted in the same time period showed a large anterior pituitary gland. See Appendices A and B for detailed speech-language therapy notes, and goals and objectives.

Clinically, KG presents with severe micro- and retrognathia and congenital atrophy of the anterior tongue. KG has an abnormally v-shaped lower alveolar margin and a high arched palate; however, there is no evidence of cleft palate. KG was determined to have a normal karyotype. The presenting factors of (a) micrognathia and (b) upper airway and oropharyngeal obstruction, secondary to hypertrophic wall-of-mouth, with ptosis of rudimentary posterior tongue intruding into the pharynx, contributed to an obstructive respiratory deterioration. Because KG was not intubatable, an emergency tracheostomy was performed at 3 weeks of age. Under general anesthetic, KG appeared to have grossly normal laryngeal anatomy and epiglottis. KG spent her first 2 months and 2 days in a tertiary hospital before being discharged to the family.

A key challenge in this case was KG's severe vomiting (on average 16 times per day) up until the age of 2;5, which required admission to a hospital on at least two occasions for dehydration. Different diets, including prescription elemental diets and medications (i.e., domperidone, omeprazole), were trialed throughout this period without clear effect. Although an investigation under general anesthetic appeared normal, pathology showed evidence of intestinal inflammation. Issues with constipation were managed via daily doses

of macrogol. KG also had difficulty managing her oral secretions up until the age of 3;9. This manifestation was controlled to a degree using the medication glycopyrrolate, which was gradually decreased by age 4;5. Other challenges included management of the tracheostomy and percutaneous endoscopic gastrostomy (PEG) in terms of risk aversion, suctioning, tube changes, and assistance with dressing, bathing, and stoma care.

The complex medical needs of KG required a 24-hr commitment for her care by the family, and sometimes up to a dozen appointments per month with multiple disciplinary teams at a tertiary hospital. Initially, the required commitments presented significant financial and social burdens upon the family. KG was otherwise developing cognitively and physically fairly typically. Audiology assessments were conducted intermittently, and at age 3;6 KG was discharged from a healthy hearing program after both ears showed normal middle ear pressure and mobility, and hearing within normal limits. Earlier, tympanometry showed eustachian tube dysfunction bilaterally and partial transient evoked otoacoustic emissions bilaterally.

In addition to the emergency tracheostomy performed at 3 weeks of age, at 8 months of age, KG underwent an advanced glossopexy to pull the hypotrophic tongue anteriorly. Until 8 months of age, KG received nutrition and fluids via a nasogastric tube until a PEG was placed. While reducing the frequency of vomiting, this resulted in the deciduous teeth becoming retroclined. As such, at age 4;3, a partial release of the glossopexy was performed, and uvulectomy of the bifid uvula with scarification of the palate was performed. KG's first teeth emerged at 9 months of age, and she lost her first tooth at age 4;10. In the same year, a sleep study was performed with the tracheostomy tube capped, and normal sleep architecture was recorded. Oxygen saturations were well

maintained with baseline saturations in the high 90s and carbon dioxide did not increase above 45 mmHg. An investigation under anesthetic by multiple teams determined unfortunately that KG remained unable to be intubated at this stage and so a decision was made to leave the tracheostomy in situ. The tongue-base remnant was visible at the oropharynx level and only the floor of the mouth was visible in the oral cavity. The oropharyngeal isthmus was described as extremely narrow.

Socialization, Language, and Swallowing

The parents have attempted to provide KG with as typical an upbringing as possible, despite the significant challenges associated with the tracheostomy in unfamiliar settings. Toward this end, KG attended an early childhood development program 1 day a week from age 3;0 and a day care facility for 10 hr per week. KG attended kindergarten from age 4;0, initially for 3 days a week, and progressing to 5 days a week for the second half of the school year.

In an effort to support the linguistic development of their child, KG's parents attended classes in Auslan, the signed language of the Australian Deaf community, and taught this language to their daughter. This early reliance on signed language resulted in KG signing the single word "hello" at 8½ months of age, and combining signs at around 16 months of age. A series of signed words were used by 18 months and complete sentences by 20 months. By age 3;0, KG's signed language vocabulary was approximately 200 words. By age 4;0, KG could write and type her name and other basic words, and recognize approximately a dozen sight words. Per parent report and observation by the primary investigator, KG demonstrates complex and extensive signed language. KG has also experimented with augmentative and alternative communication (AAC) in the form of a graphic symbol-based AAC system, Pragmatic Organization Dynamic Display (PODD) books, from age 1;9. However, KG was reported to preferentially opt for signed language. High-tech AAC systems such as computer applications on an iPad (i.e., Proloquo2go, Words for Life-LAMP) have been used as well. KG demonstrated some interest in the Word for Life application for several years. KG always has and continues to demonstrate age-appropriate receptive language abilities.

The road to oral language has been long and challenging for KG. At 6 months of age, she produced only very soft squeaky sounds. It was not until age 2;8 that KG was able to tolerate the Passy Muir Valve (PMV) for any length of time. Despite struggling to manage oral secretions in the early years of life, KG began to swallow small volumes of water at age 4;0. At age 4;2, KG produced her first oral word, "mum" /mʌm/. This production correlated with her ability to swallow larger volumes of water and being able to coordinate blowing some air out of her mouth. At age 4;5, KG could approximate a short basic phrase, although it was

normally produced in imitation. Examples of attempts at early spoken phrases include "Mum no" /mʌm no/, "More mum" /mo mʌm/, and "I want more" /ʌ wa mo/.

Speech-Language Intervention Program

The development of the intervention program for KG involved careful analysis of the anatomical and physiological characteristics of KG's oral structures within the following hierarchy: (a) establishing a longer duration in her use of the PMV, (b) establishing the air flow required for phonation (see Appendix B for the full description), (c) establishing oral structure movement that had never been used for speech or swallowing, and (d) establishing coordination between lip and jaw movement. Once these motoric patterns were stable, the focus of intervention shifted to a phonetic approach and the production of vowels and consonants in isolation and in combination. The initial vowels selected were based on vocal tract shapes and involved the neutral vowel (e.g., /ʌ/ as in "hum"), which is considered lax versus tense, and normally require a reduced amount of movement of the tongue (or pseudo tongue structures in the CwCA) when compared with other vowels (Edwards, 2003).

Subsequent targets were identified and introduced in the following hierarchy:

1. /a/ as in "ha ha"
2. /e/ as in "hay"
3. /æ/ as in "ham"
4. /ɛ/ as in "head" (KG uses this vowel as an approximation for /i/)
5. /o/ as in "home"
6. /u/ as in "who"

After the establishment of the various vowels, consonants were targeted in the following hierarchy, as seen in Table 3 (Edwards, 2003). It should be noted that KG would need to use other structures as substitutions for tongue placement.

With consistent production of these phonemes, the intervention shifted to a phonological focus and the sounds were combined initially into simple contrasting vowel pairs with the syllable shapes of (a) Consonant-Vowel/Consonant-Vowel ($C_1 V_1 - C_1 V_1$), as in the production of "ha ha" /ha ha/ and (b) Consonant-Vowel/Consonant-Vowel ($C_1 V_1 - C_1 V_2$), as in the production of "puppy" /pʌpi/. At this point in the intervention, the consonant was being targeted in the initial position only. Because the goals of this intervention program included the spontaneous generation of novel utterances and the development of oral language, a focus was maintained on the progression from imitative tasks to independent production.

As KG moved through the hierarchy from a phonetic approach by producing sounds in isolation to a phonological approach by combining sounds into words, it was a logical step to shift to a semantic focus and superimpose her newly

Table 3. Hierarchy of Targeted Consonants.

| Consonant | Sound class | Distinctive feature(s) related to the tongue in typical anatomical presentation |
|-----------|---------------------------------|---|
| /h/ | Velar/Alveolar-Voiced-Fricative | – Coronal No involvement of the tongue |
| /m/ | Bilabial-Voiced-Nasal | – Coronal No involvement of the tongue |
| /p/ | Bilabial-Voiceless-Stop | – Coronal No involvement of the tongue |
| /b/ | Bilabial-Voiced-Stop | – Coronal No involvement of the tongue |
| /f/ | Labiodental-Voiceless-Fricative | – Coronal No involvement of the tongue |
| /n/ | Alveolar-Voiced-Nasal | + Coronal + Anterior Forward placement of tongue tip |
| /l/ | Alveolar-Voiced-Lateral | + Coronal + Anterior Forward placement of tongue tip |
| /t/ | Alveolar-Voiceless-Stop | + Coronal Placement of tongue tip |
| /w/ | Bilabial-Voiced-Glide | – Coronal Slight dorsal elevation of the tongue |
| /v/ | Labiodental-Voiced-Fricative | + Anterior No involvement of the tongue |
| /y/ | Palatal-Voiced-Glide | + High High placement of the tongue |
| /l/ | Alveolar-Voiced-Liquid | + Lateral + Coronal + Anterior Forward placement of the tongue |

acquired speech sound production abilities onto functional and meaningful vocabulary.

Summary

KG is a bright 5;4 girl who demonstrated strong motivation in this phase of direct therapy. KG was faced with not only the deficits that CA itself presented, but also the inherent challenges due the Class II severe dental malocclusion, atypical excess tissue in the oral pharynx, and the presence of the tracheostomy, which, when not occluded, significantly impaired her ability to achieve adequate intraoral air pressure needed for most speech sound productions. In the beginning, an additional problem encountered with establishing oral airflow was KG's lack of tolerance of the PMV, related to her inability to coordinate respiration and oral airflow. Despite these obstacles, KG achieved sufficient oral airflow and accurate production of the phonemes /m, w, h, p, b/ and a emergence of /f/. KG has selected words with /y/, such as "yeah" /jæ/, and /n/, such as "no" /no/ and "now" /nau/. KG demonstrated a few episodes of the coloring of /l/, but replication of the production remained challenging. Future online and direct therapy will focus on increasing KG's functional vocabulary within her existing phonemic inventory, while probing strategies for compensatory placements for other phonemes in initial, medial, and final positions, such as /n, l, t, d, s, z/. Once she demonstrates a more consistent production of /f/, the phoneme /v/ will be targeted as well.

Currently, KG tolerates the PMV for extended periods and demonstrates adequate vocal intensity and vocal quality. KG continues to practice the motor planning and sequencing required for respiration, phonation, and articulation. Because of KG's reduced range of motion in the mandible and the severe Class II dental occlusion, she had previously struggled in earlier phases of direct therapy to exhibit little, if any, oral excursions or labial movements. In recent therapy, KG demonstrated significant improvements in the range of motion of the lips and mandible. She continues to exhibit difficulty in coordinating movements for retracted vowels in the presence of the small mandible and severe Class II dental occlusion. KG continues to exhibit difficulty controlling oral secretions and still needs to periodically pause and tilt her head back to swallow secretions more completely.

McMicken et al. (2017, 2015) discussed the compensatory articulations evident on real-time MRI studies of speech in a highly intelligible PwCA and the importance of bilabial substitutions for normally produced lingual sounds such as /t,d/. While this was a successful compensatory articulatory pattern for the adult, KG has not yet demonstrated the ability to attempt to coordinate movement similar to the PwCA.

Based on her progress to date, there is potential for KG to continue to progress in oral speech production and increase her communicative competence as a speaker. The use of Auslan and AAC devices support further language development and communication, but continue to limit the number of communicative partners. KG's parents are an

integral part of their child's success and actively work with her, as well as her schoolteachers, to support a multimodal system of communication across partners and contexts. An ongoing therapy program is highly recommended to support KG's continued success. In addition, KG is scheduled for a mandibular distraction, which has the potential to improve her communication abilities and create the potential of decanualization. This surgery would widen the pharyngeal area and therefore increase oral airflow. It may also assist her ability to swallow, and therefore the potential of eating orally.

Appendix A

Speech Language Therapy Consultation Note History

KG, age 5;4, presents with diagnoses that include congenital aglossia (CA) and micrognathia, with a tracheostomy and gastrostomy. KG also presents with some excess tissue in the oropharynx, which significantly narrows the oropharyngeal opening necessary for breathing. KG was referred to this therapist by a speech-language pathologist (SLP) with expertise in motor speech disorders and CA to participate in some online FaceTime consultation in October 2016 due to the family's inability to find a SLP in their area who had experience in children with aglossia or microglossia and tracheostomy. As a direct result of the success that KG was experiencing from the online consultation being provided to the family, they came to the United States for some direct therapy sessions in June/July 2017.

Online therapy sessions/consultations resumed upon their return to home and continued through late summer and fall of 2017. The family returned to the United States in December 2017 for two additional weeks of direct therapy. During this trip, KG was seen for a total of eight 60-min individual therapy sessions in this office by an SLP in addition to daily carryover and drills by an SLP with expertise in motor speech disorders and CA.

Appendix B

Goals and Progress

In this phase of therapy, KG's goals focused heavily on the following issues, with the overall goal of developing functional verbal communication to use at home and school with family, teachers, and peers.

Objective 1: KG will demonstrate consistent differentiation of vowels in isolation and a variety of consonant–vowel combinations with 80% accuracy.

Progress: *Met for all targeted vowels with the exception of /i/ as in “bee” and /oi/ as in “boy.”* KG is now able to imitate and spontaneously produce the following vowels in CV, VC, CVC, VCV, CVCV combinations:

- /a/ as in “ha ha”
- /e/ as in “hay”
- /æ/ as in “ham”
- /ɛ/ as in “head” (KG also uses this vowel as an approximation for /i/)
- /o/ as in “home”
- /ʌ/ as in “hum”
- /u/ as in “who”
- /ai/ as in “hi”

The use of multi-modality prompts and cues, such as mirrors with tactile and physical prompts, assisted KG in shaping her lips for better approximation of the vowels. KG is now able to demonstrate consistent vowel productions in both imitative and spontaneous speech tasks that began with simple contrasting vowel pairs and quickly moved to various CV-CV targets (e.g., hi-ho, puppy). Even in less structured parts of the therapy session, KG was able to maintain the integrity of vowel production in spontaneous speech or in imitation when being silly. The /i/ and /oi/ vowels are challenging because when KG attempts to retract the lips, the Class II occlusion is so significant that KG cannot maintain any open mouth posture to approximate the vowel. At this time, the /ɛ/ vowel has been the best approximation for KG.

Objective 2: KG will demonstrate adequate oral airflow in the production of /h/ in a variety of consonant–vowel combinations with 80% accuracy.

Progress: *Objective met.* Prior to the initiation of this objective, KG had to learn oral-nasal discrimination. Games that taught her to identify the SLPs' productions as oral (mouth sounds), nasal (nose sounds), or glottal (throat sounds) productions then transitioned into KG being able to duplicate this skill in her own productions (e.g., “Make a nose sound”). Visual and tactile prompts such as blowing tissue, cotton bits, or strands of hair; feeling oral airflow on the hand or cheek; and blowing bubbles were then used to assist KG in: (a) understanding and recognizing the presence or absence of oral airflow, (b) learning how to redirect the airflow, and (c) increasing the intensity of the airflow. KG is demonstrating good oral airflow for all targets of CV and CVCV as well as some single word and two-word combinations. For example, KG is able to demonstrate successive productions of CV-CV combinations with contrasting vowels such as /he-ho/ in sets of three to five repetitions.

KG demonstrated correct production in single words, such as “hi” /hai/, “home” /hom/, and “happy” /hæpi/. KG is also able to put selected words into two-word combinations such as “Hi Mama” /hai mama/, “Hi Papa” /hai papa/, “He here” /hi hɛə/, and “I'm home” /aim hom/. This phoneme was only directly targeted in the first two sessions and then KG was able to incorporate and maintain productions as other phonemes were addressed.

Objective 3: KG will demonstrate consistent lip rounding for /w/ in a variety of consonant–vowel combinations with 80% accuracy.

Progress: Objective met. Physical and tactile prompts were utilized to assist in improved lip rounding. KG demonstrated good productions for all CV combinations that were targeted. The only difficult combination was “we,” but that was related to the vowel production and not to the lip rounding for the /w/. By the end of the 2-week therapy program, KG was demonstrating very rapid C₁V₁-C₁V₂ combinations with contrasting vowel pairs (e.g., /we-wo/, /wai-we/, /wo-wu/) while maintaining the integrity of the lip rounding for /w/ in coordination with lip retraction for a vowel.

KG was even able to begin to target /w/ in words such as “way” /we/, “away” /awe/, “whoa” /wo/, or “wow” /wau/ and demonstrated a w/r substitution for words such as “around” /awau/. KG’s next phase of therapy will incorporate productions into more functional vocabulary.

Objective 4: KG will demonstrate correct production of the bilabial phonemes /m, p, b/ in a variety of consonant–vowel combinations with 80% accuracy.

Progress: Objective met. For this objective, tactile cues were utilized for increased awareness of bilabial lip closure. A light touch for /m/ and a firmer touch for /p, b/ facilitated KG’s awareness and understanding of when airflow was needed for the phoneme. KG demonstrated significant growth in the accuracy of productions as compared to the skills seen in therapy sessions in June/July 2017, when they were first introduced. When last here, KG was unable to demonstrate a final /p/ and could only produce /m, p, b/ in simple CV, CVC, or CVCV targets.

Although in the last phase of therapy in summer 2017, KG was able to demonstrate a few combinations (e.g., “more Papa” /mo papa/, or “I play Mama” /ai pe mama/), in this phase, KG was able to greatly increase the accuracy of productions and transition between the phonemes with fairly good consistency. Currently, KG is able to demonstrate the following word approximation with better than 80% accuracy to produce /m, p, b/ in the following targeted words/phrases:

/m/: VC—arm /am/

CV—me /mi/, my /mai/, moo /mu/, more /mo/, move, /mu/

CVC—Mum /mʌm/, Mom /mam/, man /mæn/, moon /mun/, map /mæp/, mop /map/, pom /pam/, home /hom/

VCV—Oma /oma/

CVCV—moo moo /mu mu/, Mama /mama/

CVCV—Mommy /mamε/

Sample Phrases—no more _____ /no mo _____/, more _____ /mo _____/, I want more _____ /ai wa mo _____/, my _____ /mai _____/, no my _____ /no mai _____/.

/p/: VC—up /ʌp/

CV—pee /pi/, poo /pu/, pie /pai/, pay /pe/

CVC—pop /pap/, mop /map/, map /mæp/, peep /pip/, poop /pup/

VCV—open /oʊp/, apple /æpo/

CVCV—pee pee /pi pi/, poo poo /pu pu/, Papa /papa/

CVCV—Pappy /pæpi/, puppy /pʌpi/, people /pipo/, purple /pʊpo/

CVCV + CVC—Peppa Pig /pɛpə pi/

Sample Phrases—I want apple /ai wa æpo/, I want open /ai wa oʊp/, I want more open /ai wa mo oʊp/, Hi Papa /hai papa/, Hi Pappy /hai pæpi/, more paper /mo pɛpɹ/, here puppy /hiə pʌpi/, open up /oʊp ʌp/, people on paper /pipo a pɛpɹ/

/b/: CV—boo /bu/, bye /bai/, bee /bi/, bay /be/, baa /ba/, bow /bo/

CVC—boom /bum/, bear /bɛə/, boat /boʊ/

VCV—oboe /obo/, oh boy /o boi/

CVCV—boo boo /bu bu/, bye bye /bai bai/

CVCV—bubble /bʌbo/, baby /bebe/

CVCV—barrel /bewo/

Sample Phrases—purple bow /pʊpo bo/, my bear /mai bɛ/, no my bear /no mai bɛ/, big bubble /bi bʌbo/, boo Papa /bu papa/ bye baby /bai bebe/, Mum boo boo /mʌm bu bu/, no more boo boo /no mo bu bu/, nine bubble /nai bʌbo/, bye boy baby /bai boi bebe/

In the next phase of therapy, focus will continue to target increasing KG’s functional vocabulary base in an oral modality and to strengthen the accuracy of productions in initial, medial, and final word positions in one and two syllable words.

Objective 5: KG will demonstrate appropriate labiodental placement and oral airflow in the production of /f/ in consonant–vowel combination with 60% accuracy.

Progress: Objective progressing. This phoneme was more difficult for KG to produce because if trying too hard to demonstrate labiodental placement, KG tended to tighten up, completely closing the mouth, and no oral airflow could be elicited. Focus for this objective targeted recognizing oral versus nasal airflow through the use of visual and tactile prompts (as described in Objective 2) and the use of nose plugs to help KG understand how to redirect the airflow as well as trying to elicit a more relaxed labiodental posture. KG’s best success in achieving CV combinations was when they were presented in succession (e.g., fa fa fa). KG would typically demonstrate good production of /f/ on the second and third production in the sequence, but frequently had difficulty eliciting an appropriate production in the first attempt. These productions, although improved, remain inconsistent. Only CV combinations have been attempted to date.

Objective 6: Probe different compensatory strategies for the approximation of the phonemes /n, l, t/ using mandibular and labial movements.

Progress: Objective in progress. At this time, several strategies have been probed to elicit approximations of lingual-alveolar phonemes by KG using only the lips and mandible. KG does not yet have the mylohyoid muscle built up enough in size to support attempts at these phoneme productions. Currently, KG is demonstrating the following:

/n/: KG is now able to demonstrate a recognizable approximation for /n/ for “no” /no/ and “now” /nau/. It appears that KG is achieving this by primarily humming just before producing the

vowel while raising the mandible close to the maxillary central incisors. No other words with /n/ in the initial or final word position could be elicited.

/l/: During this two-week period, KG accidentally produced the words “barrel” and “twelve,” which had a distinctive /l/ coloring to the productions.

Further probes found that words with a retracted vowel /e/ or /ɛ/ before the /l/ and a constrictive consonant approximation after the /l/ seemed to elicit the best production. Words such as “twelve,” “elf,” “elves,” “melt,” “help,” and “barrel” were targeted with some occasional success. Another strategy was to slide KG’s jaw to the left to approximate an /r/ and this also occasionally had a coloring of /l/. However, the concern with this second strategy is that the excessive movements did not seem to lend itself to a natural movement for co-articulation with other phonemes. Strategies are still being explored.

/t/: This phoneme was only touched on very briefly. The idea was to try and elicit a plosive by having KG touch the upper incisors to the inside of the lower lip. Because KG is doing so well in the production of /p/, the plosive can be achieved. A different placement to approximate a /t/ by inverting the lower lip was attempted, but KG had not been able to master this placement before the end of this therapy period. Strategies for this phoneme are also ongoing.

Declaration of Conflicting Interests

The author(s) declared no potential conflicts of interest with respect to the research, authorship, and/or publication of this article.

Funding

The author(s) received no financial support for the research, authorship, and/or publication of this article.

Note

1. KG uses this vowel as an approximation for /i/.

References

- Alexander, R., Friedman, J. S., Eichen, M. M., & Buchbinder, D. (1992). Oromandibular-limb hypogenesis syndrome: Type II A, hypoglossiahypodactylia—Report of a case. *British Journal of Oral and Maxillofacial Surgery*, 30, 404-406. doi:10.1016/0266-4356(92)90212-2
- Allison, G. R., Rappaport, I., Salibian, A. H., McMicken, B., Shoup, J. E., Etchepare, T. L., & Krugman, M. E. (1987). Adaptive mechanisms of speech and swallowing after combined jaw and tongue reconstruction in long-term survivors. *The American Journal of Surgery*, 154, 419-422. doi:10.1016/0002-9610(89)90016-0
- Amor, D. J., & Craig, J. E. (2001). Situs inversus totalis and congenital hypoglossia. *Clinical Dysmorphology*, 10, 47-50.
- Ardran, G. M., Beckett, J. M., & Kemp, F. H. (1964). Aglossia congenita. *Archives of Disease in Childhood*, 39, 389-392.
- Christian, J. M., Goldberg, M. H., Sturman, G., & Ingersoll, S. J. (1984). Orthodontic-surgical treatment of micrognathia associated with hypoglossia-hypodactylomelia syndrome. *The Journal—Connecticut State Dental Association*, 58, 156-159.
- Coşkunfirat, O. K., Velidedeoğlu, H. V., Demir, Z., & Kurtay, A. (1999). An unusual case of hypoglossia-hypodactyl syndrome. *Annals of Plastic Surgery*, 42, 333-336. doi:10.1097/00000637-199903000-00018
- de Jussieu, A. (1718). Observation sur la manière dont une fille née sans langue s’acquitte des fonctions qui dependent de cet organe [Observations of the manner in which a woman with no tongue accomplishes the function that depend on that organ]. In *Imprimerie Royale* (pp. 10-22). Paris, France: Histoire de l’Académie Royale des Sciences de Paris.
- Dunham, M. E., & Austin, T. L. (1989). Congenital aglossia and situs inversus. *International Journal of Pediatric Otorhinolaryngology*, 19, 163-168. doi:10.1016/0165-5876(90)90222-D
- Edwards, H. T. (2003). *Applied phonetics: The sounds of American English*. Boston, MA: Cengage.
- Eskew, H. A., & Shepard, E. E. (1949). Congenital aglossia; a case report. *American Journal of Orthodontics and Dentofacial Orthopedics*, 35, 116-119. doi:10.1016/0002-9416(49)90112-8
- Farrington, R. K. (1947). Aglossia congenita: Report of a case without other congenital malformations. *North Carolina Medical Journal*, 8, 24-26.
- Fulford, G. E., Ardran, C. M., & Kemp, G. M. A. (1956). Aglossia congenita. *Archives of Disease in Childhood*, 31, 400-407.
- Goto, S., Tanaka, S., & Iizuka, T. (1991). A case report of congenital aglossia. *Aichi-Gakuin Dental Science*, 4, 7-14.
- Grippaudo, F. R., & Kennedy, D. C. (1998). Oromandibular-limb hypogenesis syndromes: A case of aglossia with an intraoral band. *British Journal of Plastic Surgery*, 51, 480-483.
- Gupta, S. R. (2012). Isolated aglossia congenita: A rare case of oromandibular limb hypogenesis syndrome type I B. *Journal of Oral and Maxillofacial Pathology*, 16, 414-419. doi:10.4103/0973-029X.102504
- Hall, B. D. (1971). Aglossia-adactylia. *Birth Defects: Original Article Series*, 7, 233-236.
- Higashi, K., & Edo, M. (1996). Conductive deafness in aglossia. *The Journal of Laryngology & Otology*, 110, 1057-1059. doi:10.1017/S0022215100135741
- Howard, R. G., & Hurt, O. J. (1976). Aglossia-adactylia. *The Association of Children’s Prosthetic-Orthotic Clinics*, 15(5), 17-20.
- Jang, G.-Y., Lee, K.-C., Choung, J.-T., Son, C.-S., & Tockgo, Y.-C. (1997). Congenital aglossia with situs inversus totalis. *Journal of Korean Medical Science*, 12, 55-57. doi:10.3346/jkms.1997.12.1.55
- Johnson, G. J., & Robinow, M. (1978). Aglossia-adactylia. *Radiology*, 128, 127-132.
- Kantaputra, P., & Tanpaiboon, P. (2003). Thyroid dysfunction in a patient with aglossia. *American Journal of Medical Genetics Part A*, 122, 274-277. doi:10.1002/ajmg.a.20269
- Kettner, M. R. (1907). Kongenitaler Zungendefekt. *Deutsche Medizinische Wochenschrift*, 33, 532.
- Khalil, K. C., Dayal, P. K., Gopakumar, R., & Prashanth, S. (1995). Aglossia: A case report. *Quintessence International*, 26, 359-360.
- Knoll, B., Karas, D., Persing, J. A., & Shin, J. (2000). Complete congenital bony syngnathia in a case of oromandibular limb

- hypogenesis syndrome. *The Journal of Craniofacial Surgery*, 11, 398-404.
- Kumar, P., & Chaubey, K. K. (2007). Aglossia: A case report. *Journal of Indian Society of Pedodontics and Preventive Dentistry*, 25, 46-48.
- Kuroda, T., & Ohyama, K. (1981). Hypoglossia: Case report and discussion. *American Journal of Orthodontics and Dentofacial Orthopedics*, 79, 86-94. doi:10.1016/0002-9416(81)90104-4
- Lustmann, J., Lurie, R., Struthers, P., & Garwood, A. (1981). The hypoglossia—Hypodactylia syndrome: Report of 2 cases. *Oral Surgery, Oral Medicine, Oral Pathology and Oral Radiology*, 51, 403-408. doi:10.1016/0030-4220(81)90150-X
- Mahood, K., Wang, L., McMicken, B., & Rock, C. (2017). Wine flavor perception in a person with isolated congenital aglossia, naïve wine taster, and sommelier. *Journal of Communication Disorders, Deaf Studies & Hearing Aids*, 5, 174. doi:10.4172/2375-4427.1000174
- McMicken, B., Kunihiro, A., Wang, L., Salles, F., Costa Bezerra, P., & Rogers, K. (2014). Randomized testing of taste discrimination in a case of congenital aglossia. *Journal of Oral Biology and Craniofacial Research*, 4, 120-126. doi:10.1016/j.jobcr.2014.08.001
- McMicken, B., Kunihiro, A., Wang, L., Von Berg, S., & Rogers, K. (2014). Electropalatography in a case of congenital aglossia. *Journal of Communication Disorders, Deaf Studies & Hearing Aids*, 2, 113.
- McMicken, B., Salles, F., Von Berg, S., Vento-Wilson, M., Rogers, K., Toutios, A., & Narayanan, S. S. (2017). Bilabial substitution patterns during consonant production in a case of congenital aglossia. *Journal of Communication Disorders, Deaf Studies & Hearing Aids*, 5, 175. doi:10.4172/2375-4427.1000175
- McMicken, B., Vento-Wilson, M., Von Berg, S., Iskarous, K., Kim, N., Rogers, K., & Young, S. (2014). Semantic and phonemic listener confusions in a case of isolated congenital aglossia. *Communication Disorders Quarterly*, 35, 74-83. doi:10.1177/1525740113504383
- McMicken, B., Vento-Wilson, M., Von Berg, S., & Rogers, K. (2014). Cineradiographic examination of articulatory movement of pseudo-tongue, hyoid, and mandible in congenital aglossia. *Communication Disorders Quarterly*, 36, 3-11. doi:10.1177/1525740114523310
- McMicken, B., Vento-Wilson, M., Wang, L., & Rogers, K. (2015). Articulatory movement during production of lingua-alveolar stop consonants in a case of congenital aglossia. *Journal of Communication Disorders, Deaf Studies & Hearing Aids*, 3, 142. doi:10.4172/2375-4427.1000142
- McMicken, B., Von Berg, S., & Iskarous, K. (2012). Acoustic and perceptual description of vowels in a speaker with congenital aglossia. *Communication Disorders Quarterly*, 34, 38-46. doi:10.1177/1525740111435114
- McMicken, B., Von Berg, S., Wang, L., Kunihiro, A., Vento-Wilson, M., & Rogers, K. (2015). Speech and swallow kinematics of a person with congenital aglossia. *Anatomy and Physiology: Current Research*, 5, 174. doi:10.4172/2161-0940.1000174
- Mishima, K., Sugihara, T., Mori, Y., & Sakuda, M. (1996). Case report: Hypoglossia-hypodactylia syndrome. *Journal of Cranio-Maxillofacial Surgery*, 24, 36-39. doi:10.1016/S1010-5182(96)80075-8
- Neidlich, J. A., Whitaker, L. A., Natowicz, M., McDonald, D. M., Schnur, R., & Zackal, E. H. (1988). Aglossia with congenital absence of the mandibular rami and other craniofacial abnormalities. *American Journal of Medical Genetics. Supplement*, 4, 161-166. doi:10.1002/ajmg.1320310516
- Nevin, N. C., Burrows, D., Allen, G., & Kernohan, D. C. (1975). Aglossia-adactylia syndrome. *Journal of Medical Genetics*, 12, 89-93.
- Pettersson, G. (1961). Aglossia congenita with bony fusion of the jaws. *Acta Chirurgica Scandinavica*, 122, 93-95.
- Rasool, A., Zaroo, M. I., Wani, A. H., Darzi, M. A., Bashir, S. A., Biji, A. H., & Rashid, S. (2009). Isolated aglossia in a six year old child presenting with impaired speech: A case report. *Cases Journal*, 2, 7926. doi:10.4076/1757-1626-2-7926
- Rosenthal, R. (1932). Aglossia congenita: Report of a case of the condition combined with other congenital malformations. *American Journal of Diseases of Children*, 44, 383-389. doi:10.1001/archpedi.1932.01950090121013
- Roth, J. B., Sommer, A., & Strafford, B. S. (1972). Microglossia—Micrognathia: A case report and a survey of 30 others on record. *Clinical Pediatrics*, 11, 357-359. doi:10.1177/000992287201100611
- Salles, F., Anchieta, M., Costa Bezerra, P., Torres, M. L., Queiroz, E., & Faber, J. (2008). Complete and isolated congenital aglossia: Case report and treatment of sequelae using rapid prototyping models. *Oral Surgery, Oral Medicine, Oral Pathology and Oral Radiology*, 105, e41-e47. doi:10.1016/j.tripleo.2007.09.028
- Simpson, A. P., & Meinhold, G. (2007). Compensatory articulations in a case of congenital aglossia. *Clinical Linguistics & Phonetics*, 21, 543-556. doi:10.1080/02699200701368787
- Tüysüz, B., Erginel, A., Unutmaz, T., & Cenani, A. (1994). Hypoglossia-hypodactylia (Hanhart's) syndrome with sensorineural hearing loss. *The Turkish Journal of Pediatrics*, 36, 347-352.
- Twisleton, E. T. (1873). *The tongue not essential to speech; with illustrations of the power of speech in the African confessors*. London, England: J. Murray.
- Wada, T., Inoue, K., Fukuda, T., Mizokawa, N., Tanaka, T., Sugai, T., . . . Miyazaki, T. (1980). Hypoglossia-hypodactylia syndrome: Report of a case. *The Journal of Osaka University Dental School*, 20, 297-304.
- Wadhwani, P., Mohammed, S., & Salm, R. (2007). Oromandibular limb hypogenesis syndrome, type IIA, hypoglossia-hypodactylia: A case report. *Journal of Oral Pathology & Medicine*, 36, 555-557. doi:10.1111/j.1600-0714.2007.00570.x
- Watkin, H. G. (1925). Congenital absence of the tongue. *Journal of Orthodontics*, 11, 941-943.
- Yamada, A., Konno, N., Yoshimichi, I., Saitou, C., & Kochi, S. (2000). Treatment of hypoglossia-hypodactylia syndrome without extremity anomalies. *Plastic and Reconstructive Surgery*, 106, 274-279.

Author Biographies

Betty L. McMicken received her doctoral education as a speech-language pathologist at the University of Southern California. She is currently employed by California State University Long Beach where she holds emeriti status. She is also an assistant clinical professor at University of California Medical Center Irvine.

Margaret Vento-Wilson received her MA in Communicative Disorders at California State University, Long Beach in 2012. She is currently a practicing SLP in southern California working with children with moderate-to-severe ASD. In addition to her full-time work as an SLP, she is a doctoral student at Chapman University in the Donna Attallah School of Educational Studies, with an emphasis in Disability Studies. Her dissertation topic involves the language acquisition process for young children who use augmentative and alternative communication. In addition to her published work in congenital aglossia, Margaret has published and presented on the topics of AAC and motor speech disorders.

Mary Warden received her BA in Communicative Disorders in 1981 and completed her MA in Communicative Disorders in 1984

at California State University, Long Beach. She has worked as a pediatric speech pathologist in private practice settings, with a specialization in cleft palate/craniofacial speech and resonance disorders. She has been a member of the Cleft Palate/Craniofacial Team at Children's Hospital of Orange County since 1984 and has been the attending speech pathologist on their Nasoendoscopy Team since 1991. Mary has guest lectured at several local universities in Southern California regarding cleft palate/craniofacial speech and resonance disorders.

Melissa Hall received a bachelor of Biotechnology with First Class Honours in Drug Design and Development from the University of Queensland. She also holds a graduate diploma in Education. Melissa currently teaches high school mathematics and science. Additionally, she is a casual academic in science education at the University of Southern Queensland.

Kelly Rogers is a person with congenital aglossia and has participated in research on this topic. She is currently a student at Saddleback College, studying toward becoming a speech-language pathologist.