University of Massachusetts Medical School

eScholarship@UMMS

Orthopedics and Physical Rehabilitation Publications and Presentations

Orthopedics and Physical Rehabilitation

2019-02-22

No Woman is an Island – Access to Care and Extreme Measures for Cancer Pain and Lymphedema: A Case Report

Lauren M. Hall University of Massachusetts Medical School

Ft al.

Let us know how access to this document benefits you.

Follow this and additional works at: https://escholarship.umassmed.edu/ortho_pp

Part of the Female Urogenital Diseases and Pregnancy Complications Commons, Health Services
Administration Commons, Neoplasms Commons, Orthopedics Commons, Pain Management Commons,
Palliative Care Commons, Pathological Conditions, Signs and Symptoms Commons, Psychological
Phenomena and Processes Commons, Rehabilitation and Therapy Commons, Surgical Procedures,
Operative Commons, and the Women's Health Commons

Repository Citation

Hall LM, Reilly J, Most MJ, Baima J. (2019). No Woman is an Island – Access to Care and Extreme Measures for Cancer Pain and Lymphedema: A Case Report. Orthopedics and Physical Rehabilitation Publications and Presentations. https://doi.org/10.13028/1e4h-zp92. Retrieved from https://escholarship.umassmed.edu/ortho_pp/189

This material is brought to you by eScholarship@UMMS. It has been accepted for inclusion in Orthopedics and Physical Rehabilitation Publications and Presentations by an authorized administrator of eScholarship@UMMS. For more information, please contact Lisa.Palmer@umassmed.edu.



No Woman is an Island—Access to Care and Extreme Measures for Cancer Pain and lymphedema: A Case Report

Hall L¹, Reilly J², Most M¹, Baima J¹

¹Department of Orthopedics and Physical Rehabilitation, University of Massachusetts Medical School ²Spaulding Rehabilitation Hospital, Harvard Medical School



BACKGROUND

Cancer rehabilitation is a rapidly growing diverse field in physiatry. This case provides an example where rehabilitation physiatrists played a crucial role in the pain management, education, and rehabilitation before and after a palliative amputation. Due to her limited resources, both in her home country and in her local community, she could not access appropriate care that may have prevented the need for amputation.

Though amputation is not generally accepted as the first line of treatment for pain, there have been several reports of palliative amputation in metastatic cancer patients. In particular, fore quarter amputations have been reported in metastatic breast cancer patients to manage pain and recurrent fractures.

CASE DESCRIPTION

STAGE 1A MUCINOUS OVARIAN CANCER

- 28 yo F p/w abdominal pain, distension, irregular menses, and weight gain
- Abdominal CT revealed a multi-loculated cystic mass with multiple areas of solidly enhancing tissue
- diagnosed with Stage 1A mucinous ovarian cancer and returned to her island home for surveillance.

About 5 months later...

- She developed acute arm pain.
- Imaging from her home hospital revealed a classic minimally displaced pathologic fracture.
- When she presented to us, repeat imaging revealed a large calcified tumor with a severe malunion, which surgery could not fix.
- Biopsy was consistent with a metastatic lesion from her initial ovarian adenocarcinoma with no other metastatic disease.

The Aftermath...

- She was left with severe lymphedema and unrelenting pain for almost two years.
- Difficulty accessing manual decongestive therapy.
- By the time she did, her pain and lymphedema had progressed markedly.
- Despite the use of multiple narcotics and gabapentin, her pain was unbearable.

MUCINOUS OVARIAN CANCER

Abdominal CT:

- 35x23x37cm multiloculated cystic mass with multiple areas of solidly enhancing tissue originating from the pelvis
- Likely ovarian origin.
- Likely etiologies includes ovarian mucinous or serous cystadenoma

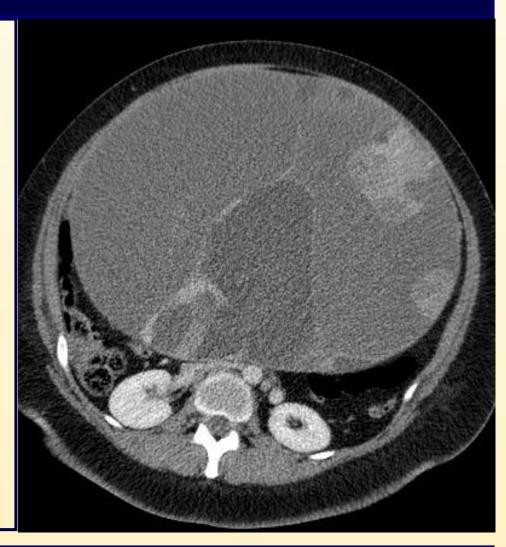

METASTATIC BONE DISEASE

Humerus X-Ray:

- Large expansile lytic lesion
- Pathologic fractures in the proximal humeral shaft with slightly laterally displaced distal fracture fragments.
- Inferior subluxation of the humeral head
- Widening of the glenohumeral joint space could be related to a large effusion.

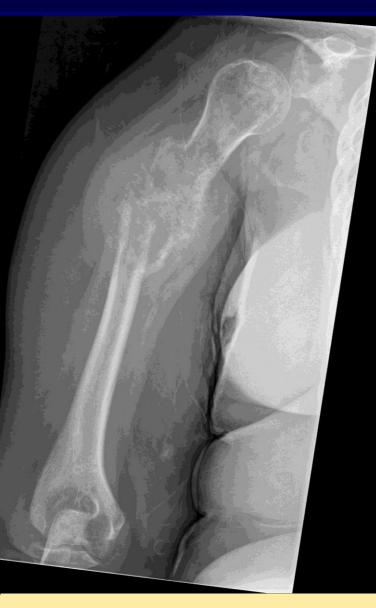

ROLE OF PALLIATIVE AMPUTATION

When to amputate?

- Uncontrollable pain
- Failure or resistance to chemotherapy and radiation

Palliative Amputation:

- Following several months of education, prehabilitation, and weighing of risks and benefits she decided to undergo a complete shoulder disarticulation.
- As of several months after her surgery, her pain is significantly decreased and she was able to return once again to her island home.

Risks of Amputation

Inability to guarantee the reduction of pain or prevention of recurrence of malignancy

DISCUSSION

ACCESS TO CANCER REHABILITATION SERVICES:

- Access to cancer rehabilitation services are limited across the country
- If offered, many patients still do not receive adequate information about the resources
- Cheville et. al. reported that only 1-2% of cancer patients with functional deficits receive adequate rehabilitative services
- Recent article by Silver et. al. reported that 70% of Cancer Centers do not have a definition of cancer rehabilitation services on their website

WHEN TO REFER TO REHABILITATION **SERVICES:**

- Referral to services is often one of the biggest barriers that patients face
- Physicians often hesitate to refer to rehabilitation evaluation due to prognosis
- All patients should be referred despite their prognosis or life expectancy

EDUCATION ON FUNCTIONAL IMPACT OF AMPUTATION:

- No guarantee for complete or even partial pain reduction
- Phantom limb sensation and phantom limb pain are possible and can be difficult to treat
- Continued risk of recurrence of cancer

REFERENCES

- Cheville, A.L. et al. Cancer Rehabilitatio—An overview of Current Need, Delivery and Models of Levels of Care. Phys Med Rehabil Clin N Am 28 (2017) 1–17
- http://dx.doi.org/10.1016/j.pmr.2016.08.001 Silver, J.K., et. al. Most National Cancer Institute-Designated Cancer Center Websites Do Not Provide Survivors with Information About Cancer Rehabilitation Services. J Canc Educ (2018)
- Behnke, N.K. et. al. Periscapular amputation as treatment for brachial plexopathy secondary to recurrent breast carcinoma: A case series and review of the literature. EJSO 39 (2013) 1325e1331.
- Elsner, U. et. al. Forequarter amputation: a safe rescue procedure in a curative and palliative setting in high-grade malignoma of the shoulder girdle. World Journal of Surgical Oncology (2016)
- Merimsky, O. et. al. Amputation of the lower limb as palliative treatment for debilitating
- musculoskeletal cancer. ONCOLOGY REPORTS 4: 1059-1062, 1997 Gunaratne, D.A. et. al. Merkel cell carcinoma: A case of palliative upper limb amputation in a patient with refractoryin-transit metastases. Australasian Journal of Dermatology (2016) 57, e53-
- Pundi, K.N. et. al. Forequarter amputation for recurrent breast cancer. International Journal o Surgery Case Reports 11 (2015) 24–28.
- Clara-Altamirano, M.A. et. al. Surgical treatment in bone metastases in the appendicular skeleton

33:947-953. DOI 10.1007/s13187-016-1157-4

- Rev Esp Cir Ortop Traumatol. 2018;62(3):185---189
- Tsai, C. Et. Al. Curative use of forequarter amputation for recurrent breast cancer over an axillary area: a case report and literature review. World Journal of Surgical Oncology 2014, 12:346