

Marquette University
e-Publications@Marquette

School of Dentistry Faculty Research and
Publications

Dentistry, School of

12-1-2018

Early Condylectomy: Biological Considerations

Diego Fernando López
Universidad del Valle, Cali, Colombia

Juliana Ruiz Botero
Universidad del Valle, Cali, Colombia

Luis Eduardo Almeida
Marquette University, luis.almeida@marquette.edu

Published version. *Acta Scientific Dental Sciences*, Vol. 2, No. 12 (December 2018). [Publisher link](#).
Open Access by Acta Scientific is licensed under a Creative Commons Attribution 4.0 International
License.



Early Condylectomy: Biological Considerations

Diego Fernando López^{1*}, Juliana Ruiz Botero² and Luis Eduardo Almeida³

¹Assistant Professor, Department of orthodontics, Universidad del Valle, Cali, Colombia

²Graduated, Universidad del Valle, Cali, Colombia

³Oral and Maxillofacial Surgeon, Clinical Assistant Professor, Director, Pre-doctoral Program in Oral and Maxillofacial Surgery, Surgical Clinical Sciences, School of Dentistry, Marquette University, Milwaukee, USA.

*Corresponding Author: Diego Fernando López, Assistant Professor, Department of orthodontics, Universidad del Valle, Cali, Colombia.

Received: November 16, 2018; Published: December 05, 2018

Abstract

Objective: To describe the early treatment of two patients with unilateral condylar hyperplasia (UCH) diagnosis and therapeutic surgical protocol (early condylectomy) supported by the current biological knowledge about the development and repair of mandibular condyle cartilage (MCC).

Methods: Review of the literature and two case description of the treatment. The two patients were girls, 12 and 13 year old. The follow up period was of 3 years. SPECT diagnostic, radiographic, photographic and tomographic images are presented.

Results: The literature summarized provides biological basis favoring the early treatment of UCH. The two cases were treated with the same surgical protocol obtaining good esthetic and functional stable results.

Discussion: The present literature review and clinical results provide biological basis to justify the practice of early condylectomy. Early intervention appears to be able to produce a successful outcome in terms of esthetic facial symmetry, avoiding dentoalveolar orthodontic compensations or additional orthognathic surgeries.

Keywords: Condylectomy; Facial Asymmetry; Orthodontics; Unilateral Condylar Hyperplasia

Introduction

Condylectomy is a surgical procedure performed either by pre-auricular or endo-aural access, exposing the lower components of the temporomandibular joint [1]. The condylar head ostectomy is carried out using a rotatory instrument according to the surgical and therapeutic protocol selected [1,2].

The surgical and therapeutic protocol selection depends of the size of the segment to be eliminated. Therefore, the protocols are classified as: 1) Condylar shaved: about 3 mm removed; 2) high condylectomy: about 5 mm of the condylar head removed from medial to lateral pole; 3) low condylectomy: more than 5 mm removed, and 4) proportional low condylectomy: the length of segment removed is proportional to the extent of the facial asymmetry [1,3]. The protocol selection is also dependent of the pathology, grade of severity and patient's age.

The etiology of the pathology, time of appearance and kind of abnormal growth of the condylar cartilage are aspects considered for the following classification:

- A. Congenital malformation with abnormal growth associated, including hemifacial microsomia compromising condyle and ramus during its development; Goldenhar syndrome, chromosome anomalies such as 5p, 6q, 18q and 22q deletions, 22q chromosome duplication and 22 trisomy associated to the oculo-auriculo-vertebral syndrome [4].
- B. Primary growth disorder affecting metabolic cellular activity, as UCH or bilateral condylar hyperplasia (BCH).
- C. Growth disorders associated to trauma or acquired disease causing chronic inflammatory processes, such as idiopathic juvenile arthritis, ankylosing spondylitis, polyarthritis, idiopathic condylar resorption, articular disk displacement, among others [4-7].

Among the known complications of this kind of pathologies, involving facial asymmetry, are included the abnormal function of respiratory and masticatory system, TMJ pain, skeletal muscle imbalance and psychological effects on adaptation and social relations. These consequences represents the main motives of consult demanding early surgical interventions to reduce the sequelae and reestablish esthetics and function [8,9].

The cartilage of mandibular condyle (CMC), contrary to other cartilages of the cranial base and extremities, is originated from periosteal cells [10-12] and develops adjacent to intramembranous mandibular bone, different to Meckel cartilage [13]. Its morphogenesis occurs in an advanced stage of prenatal development, during the ninth week of intrauterine life, the CMC is considered secondary cartilage, and it is structurally different to other cartilages. It is present in different regions of the craniofacial complex during developmental stages, persisting in the postnatal stage in regions such as the mandibular condyle, the angular process of the mandible and the intermaxillary suture [14,15].

Histologically, the secondary cartilage differs to the primary cartilage in its surface layer, that is, the perichondrium undifferentiated pre-chondroblastic cells that secrete a collagen I rich matrix, different to the collagen II matrix secreted by chondrocytes [16,17]. This is the kind of undifferentiated cells that proliferate and mature to produce CMC growth, instead of the deep layer chondrocytes in the primary cartilage, derived from the embryonal cartilaginous primordium, more genetically determined [16,18,19].

Therefore, the secondary cartilage is able to suffer phenotypic modifications responding to mechanic or functional loads that causes remodeling by an increment in the number of mesenchymal cells or, on the other hand, in absence of function causing a progressive reduction in the hypertrophic layer, reduction of the proteoglycan contents in the matrix, reduction of cartilage thickness and eventually, transformation of the CMC into bone tissue [20,21].

Summarizing the process, condylar neoformation may be dependent on age, articular load, mandibular function and the kind of therapeutic protocol used for treatment [8,21].

The objective of this literature review and cases report is to describe in detail the early treatment of two patients with UCH diagnostic that were treated following a therapeutic surgical protocol (early condylectomy) supported by the current biological knowledge about CMC development and repair.

Clinical Cases

Case 1

Female patient 13 year old, consulting for progressive mandibular deviation. Clinically it was observed levognathism, lower dental midline left deviation of 3mm. The patient had bilateral molar dental malocclusion Class I, right canine Class I and left canine Class II (Figure 1).

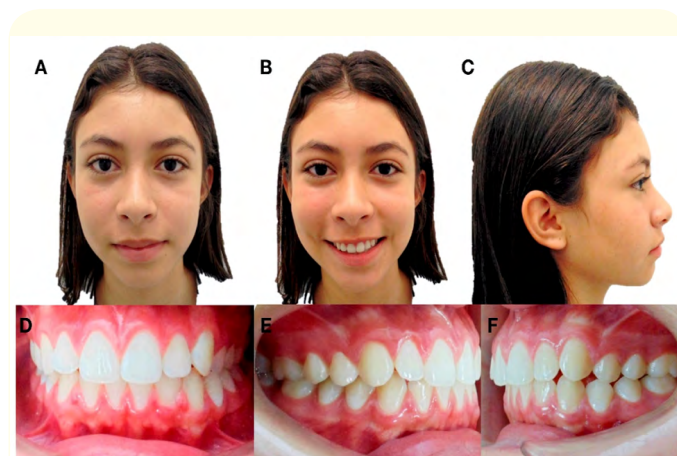

Figure 1: Initial extraoral and intraoral photographs.

A) Frontal resting. B) Frontal smiling. C) Profile.
D) Frontal intraoral. E) Right Lateral. F) Left Lateral.

Diagnostic images

In the panoramic radiograph was observed the condylar asymmetry. Bone gammagraphy by Single photon emission computer tomography (SPECT) indicated an increased focal uptake of the radionuclide, of moderate intensity, in the right mandibular condyle, suggestive of osteoblastic hyperactivity. The total counts difference in the uptake index was 12%.

Additionally, in the CT scan it was observed in coronal, sagittal and axial slides and in the 3D bone tissue reconstruction as well, morphologic changes in the right condyle that had higher size and volume than the left condyle (Figures 2,3).

Diagnostic

The diagnosis was based on the correlation between clinical intraoral and extraoral findings and radiographic signs. Condylar hyperactivity was confirmed by SPECT results indicating a 12% difference in the uptake of Tc-99m between condyles. This result is indicative of right UCH



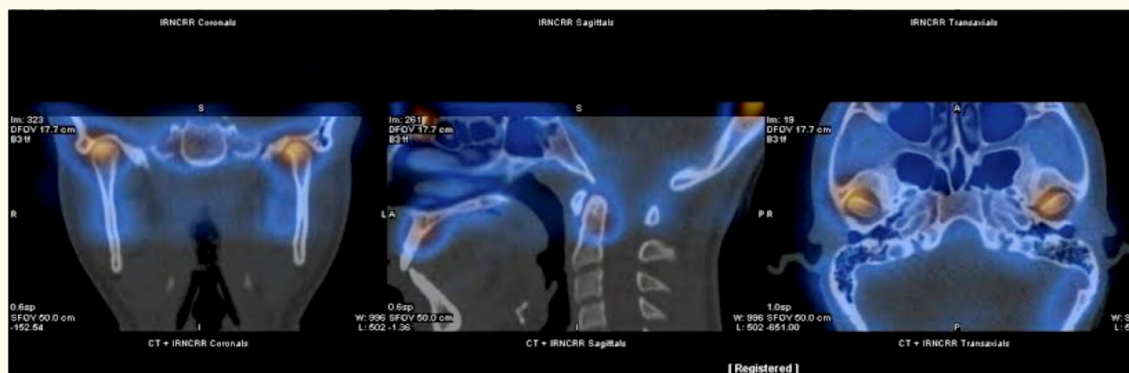

Figure 2: Single photon emission computer tomography (SPECT).

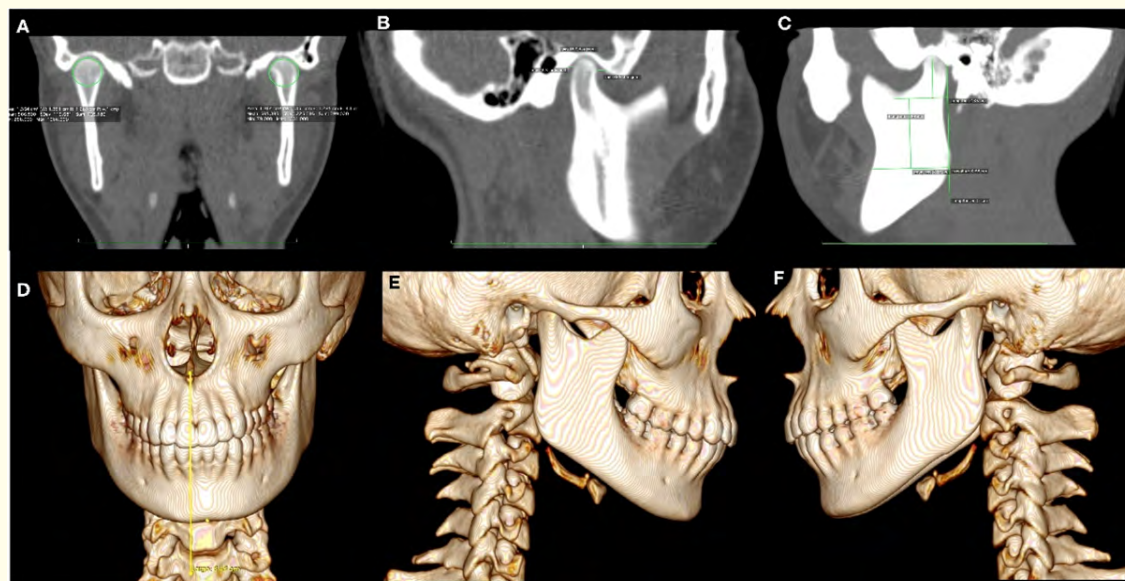

Figure 3: CT. A) Coronal slice showing higher volume in the right condyle. B) Sagittal right slice showing higher length of this condyle. C) Sagittal left slice. 3D Reconstruction of bone tissues. D) Frontal view showing the magnitude of mandibular lateral deviation. E) Right sagittal slice presenting only one mandibular body. F) Left sagittal slice presenting two mandibular bodies.

Treatment

Using upper and lower self-ligation brackets Empower clear AO (American Orthodontics) MBT prescription and Tanzo™ CuNiTi .014" archwires, it was initiated the alignment and leveling phase. Then, the patient was treated by early condylectomy. The surgical protocol was by pre-auricular access and the condylar head osteotomy was of 3 mm (conservative condylar shaved).

The specimen of tissue removed was immediately fixed with formaldehyde buffer solution, embedded in paraffin and sectioned

to slides of 3 μm, stained with hematoxylin-eosin and Alcian Blue (Figure 4).

The histopathology report showed chondrocyte islands, width of the proliferative layer plus cartilage layer, 0.4 mm and total thickness of 0.6 mm in the soft condyle. This size is indicative of a significant increase compared to the normal reference values (respectively 0.29 ± 0.064 and 0.46 ± 0.104), a result considered as positive for UCH of the right condyle.

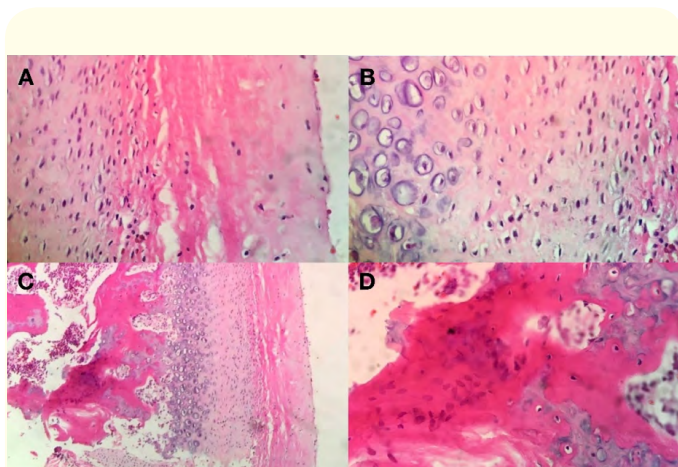

Figure 4: A) Fibrous articular layer, B) Proliferative layer, C) Hyperplastic cartilage layer, D) Islands of cartilage.

After the surgical procedure, the orthodontic treatment was continued by using intermaxillary elastics of ¼ and 2.5 ounces in the first appointment and 4.5 ounces afterwards. The elastics used are asymmetric with a class III right vector and class II left vector, in order to improve the seating of the right condyle treated, into a position up and backwards within the articular fossa to correct the open bite that is frequently present following a condylectomy (Figure 5).



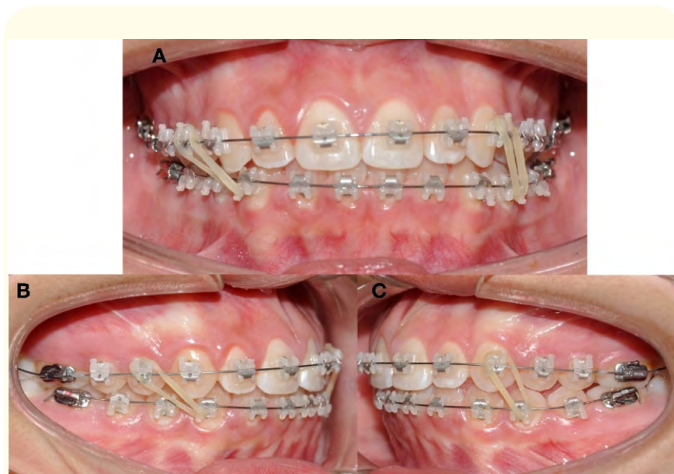

Figure 5: Elastic mechanics. A) Intraoral frontal view. Brackets Empower clear AO (American Orthodontics) MBT prescription. B) Lateral right intermaxillary elastic ¼ 2.5 ounces Class III vector. C) Lateral left intermaxillary elastic ¼ 2.5 ounces Class II vector.

After the use of elastics was suspended it was followed with thermoactivated archwires Tanzo™ CuNiTi 0.018" and Tanzo™ CuNiTi 019" x .025". The orthodontic treatment was finished with stainless steel upper and lower archwires AO .019" x .025" (Figure 6).

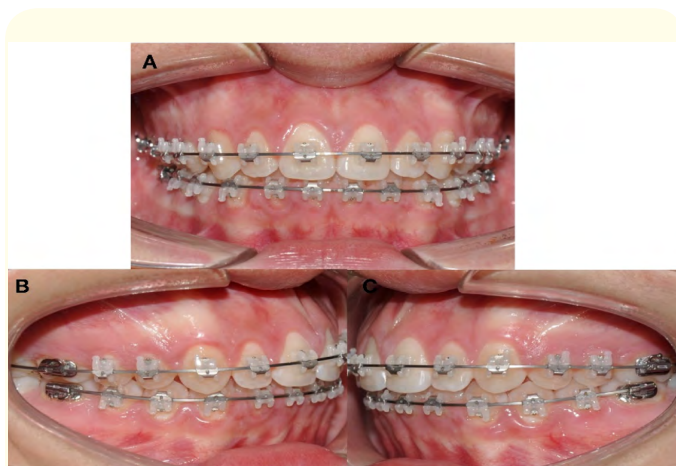

Figure 6: Stainless steel upper and lower archwires AO .019x .025". A) Frontal view. B) Right view. C) Left view.

The orthodontic treatment was finalized in 12 months. The mid sagittal plane deviation was corrected and molar and canine class I, anterior teeth coupling, and adequate overjet and overbite were obtained. After the appliance removal, the tomographic control showed correct healing and CMN neo-formation in the right condyle. The open mouth final tomography did not show midline deviation (Figures 7,8).

Case 2

Female patient 12 year old, consulting for progressive mandibular deviation, with no TMJ symptoms. Clinically, it was observed dextrognathism with deviation of the inferior dental midline 3 mm to the right, molar and right canine class I and left molar and left canine class III (Figure 9).

Radiographic analysis

In the panoramic radiography it was observed the left condyle slightly increased in size. The SPECT gammagraphy shows an increment in the uptake of the radionuclide, focal and of moderate intensity (difference of 12% positive for the left mandibular condyle), indicative of increased osteoblastic activity for this condyle (Figure 10).

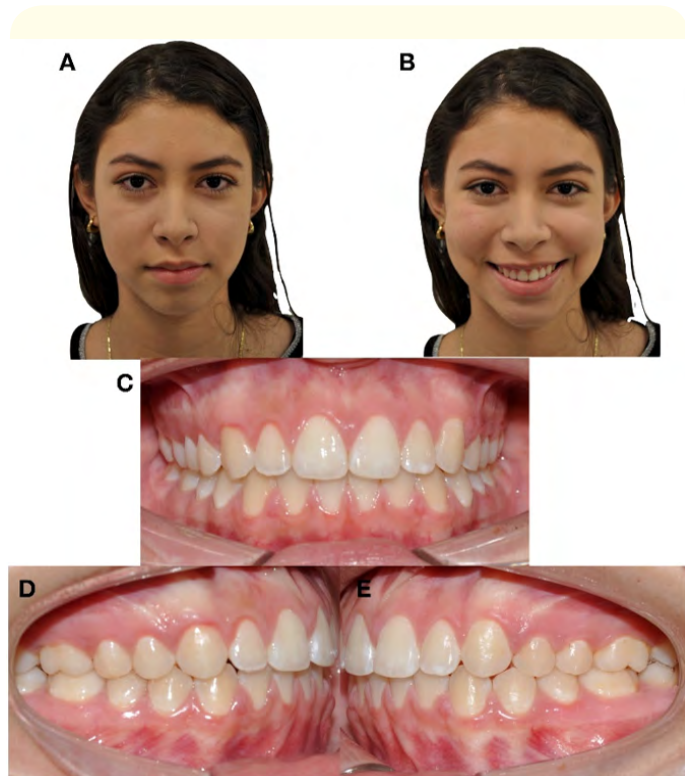

Figure 7: Extraoral and intraoral final photographs. A) Frontal resting. B) Frontal smiling. C) Frontal intraoral. D) Right Lateral. E) Left Lateral.

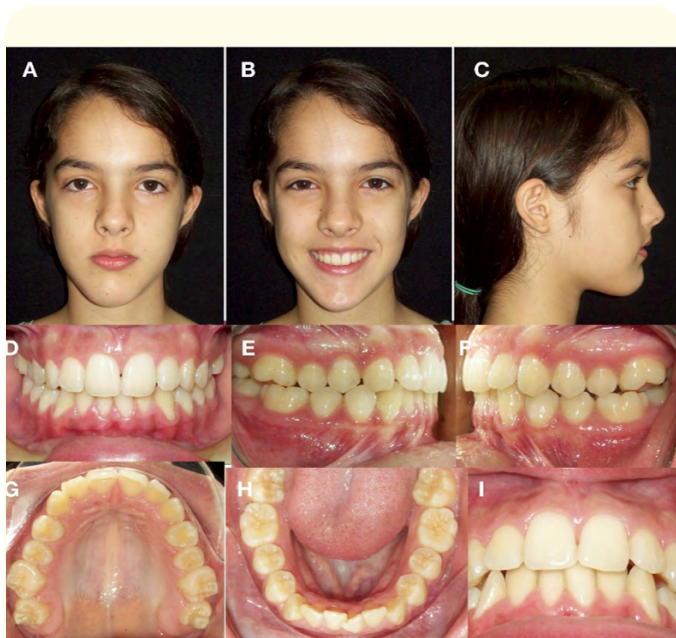

Figure 9: Initial extraoral and intraoral photographs. A) Frontal resting. B) Frontal smiling. C) Profile. D) Frontal intraoral. E) Right Lateral. F) Left Lateral. G) Upper Occlusal. H) Lower Occlusal. I) Overjet.

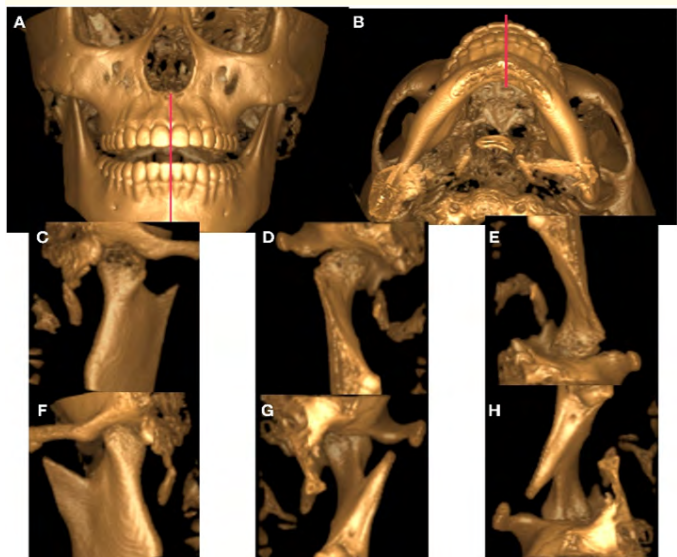

Figure 8: Control CT. 3D reconstruction of bone tissues taken at the end of treatment with open mouth. A) Frontal View. B) Axial View. 3D reconstruction of bone tissue from different angles to show the condyle after 12 months of condylectomy. C) Posterior View. D) Frontal View. E) Axial View. Contralateral condyle F) Posterior View. G) Frontal view. H) Axial View.

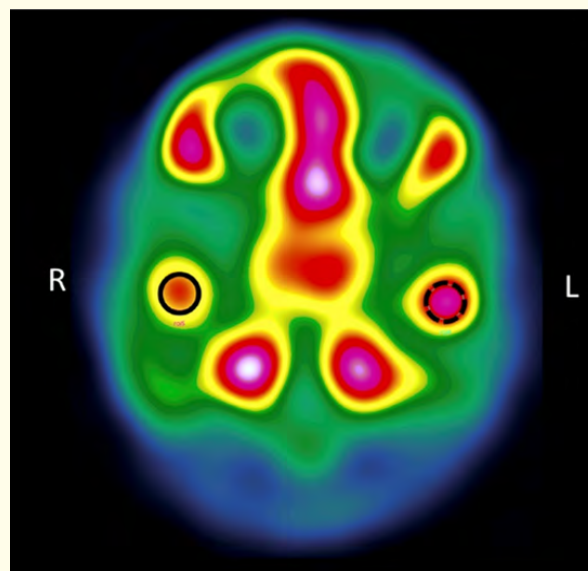

Figure 10: Single photon emission computer tomography (SPECT).

Diagnostic

The diagnosis was based on the correlation between clinical intraoral and extraoral findings and the radiographic signs. Condylar hyperactivity was confirmed by SPECT results indicating a 12%

difference in the uptake of Tc-99m between condyles. This result is indicative of left UCH.

Treatment

Upper and lower Mini twin - Ortho Organizer™ brackets with archwires Super Elastic Nitanium® .014” were cemented and then the maxillofacial surgery was performed. Then, the patient was treated by early condylectomy. The surgical protocol was by pre-auricular access and the condylar head ostectomy was of 3 mm (conservative condylar shaved).

The histopathology treatment and interpretation were the same described in Case 1 (Figure 11).

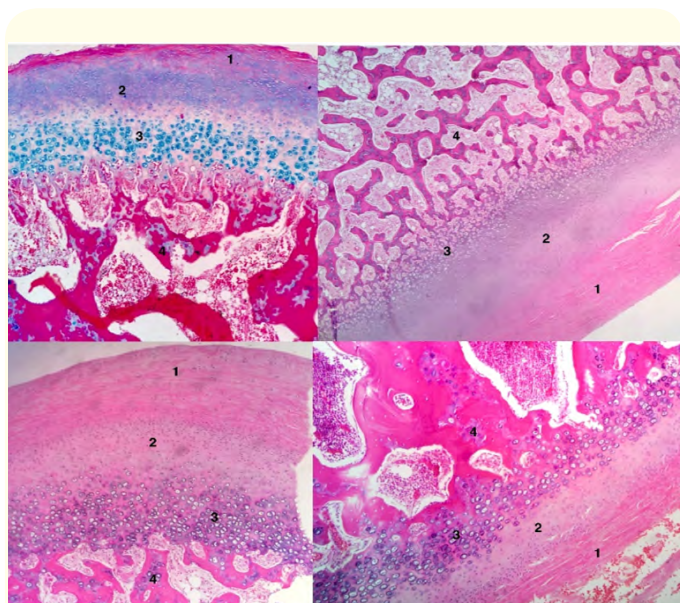

Figure 11: Fibrous articular layer (1). Proliferative layer (2). Hyperplastic cartilage layer (3). Islands of cartilage (4).

Following the surgical procedure, the orthodontic treatment was continued using intermaxillary elastics of ¼, 2.5 ounces in the first appointment and 4.5 ounces afterwards. The elastics were asymmetric with a class III left vector and class II right vector, in order to improve the seating of the left condyle treated, into a position up and backwards within the articular fossa to correct the open bite that is frequently present following a condylectomy (Figure 12).

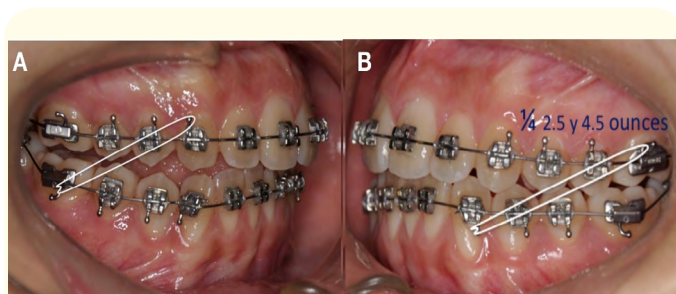

Figure 12: Elastic mechanics.

A) Lateral right intermaxillary elastic ¼ 2.5 ounces Class II vector.
 B) Lateral left intermaxillary elastic ¼ 2.5 ounces Class III vector.

The orthodontic treatment was continued with Super Elastic Nitanium® .018” archwires and as it was observed the coincidence of the dental midlines it was changed to Super Elastic Nitanium® .019” × .025”. The arch sequence was continued with MASEL® .019” × .025” stainless steel upper and lower archwires. The final upper and lower arch was .019” × .025” stainless steel multifilament threaded.

After 12 months of orthodontic treatment it was corrected the mid sagittal plane deviation and it was obtained a bilateral molar and canine class I, anterior teeth coupling with adequate overjet and overbite. After removing the appliances, the tomographic control showed adequate healing and CMC neo-formation in the left condyle (Figures 13,14). The open-mouth tomography showed adequate range of mouth opening without deviation in the maximum range of opening.

The occlusion was stabilized in both cases using retainers. Three years after the end of orthodontic treatment the control shows stable occlusion and symmetry (Figure 15).

Discussion

UCH diagnosis must be made correlating the facial and occlusal clinical parameters with tomographic/radiographic findings [22,23]. Once established the clinical diagnostic and suspecting that the overgrowth process is active, the nuclear medicine test is the recommended confirmatory procedure. SPECT is the test that has more ability to detect hyperactivity of the condylar tissue compared to the contralateral condyle [24]. A difference in uptake between condyles higher than 10% is the accepted cut off indicative of UCH [25].

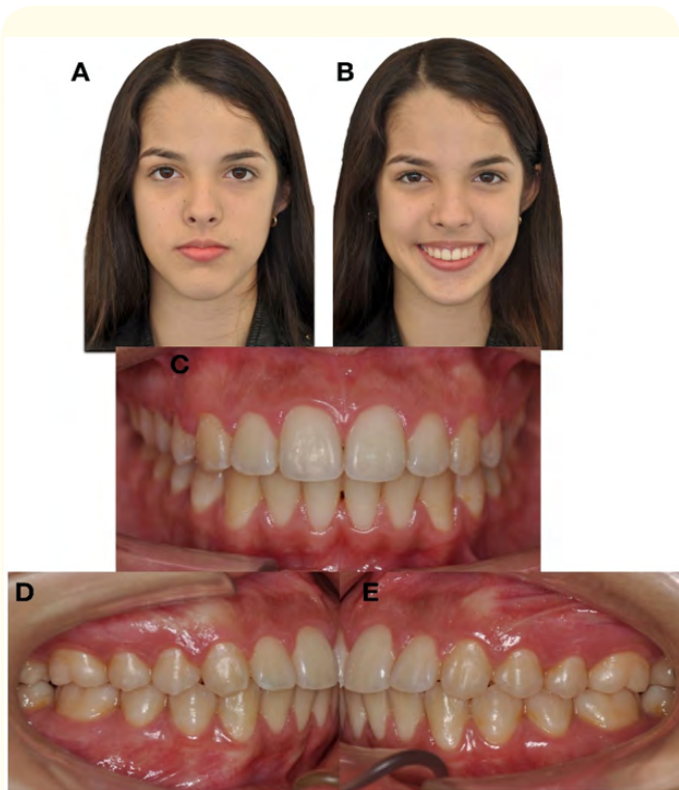

Figure 13: Final extraoral and intraoral photographs. A) Frontal resting. B) Frontal smiling. C) Frontal intraoral. D) Right Lateral. E) Left Lateral.

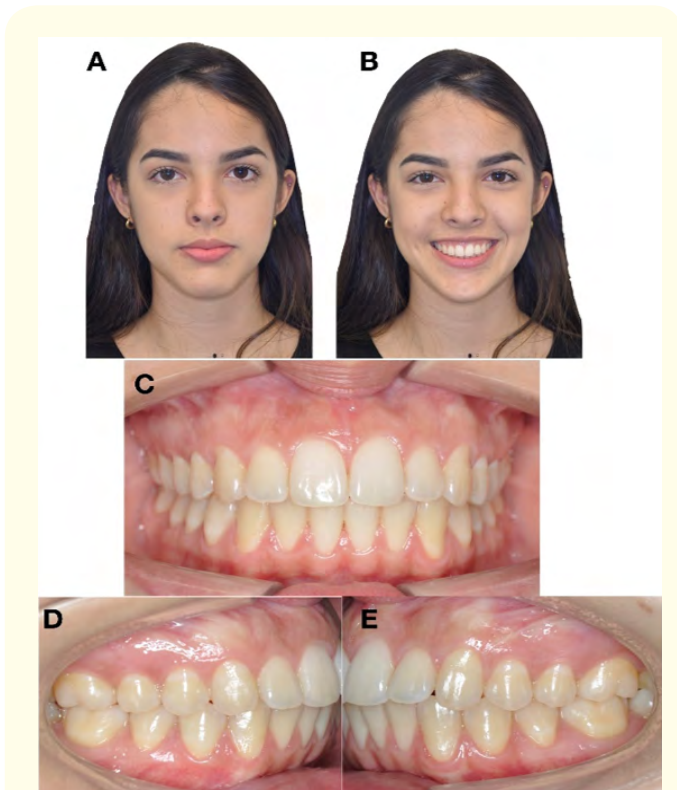

Figure 15: Extraoral and intraoral photographs. Control of retention 3 years after treatment A) Frontal resting. B) Frontal smiling. C) Frontal intraoral. D) Right Lateral. E) left Lateral.

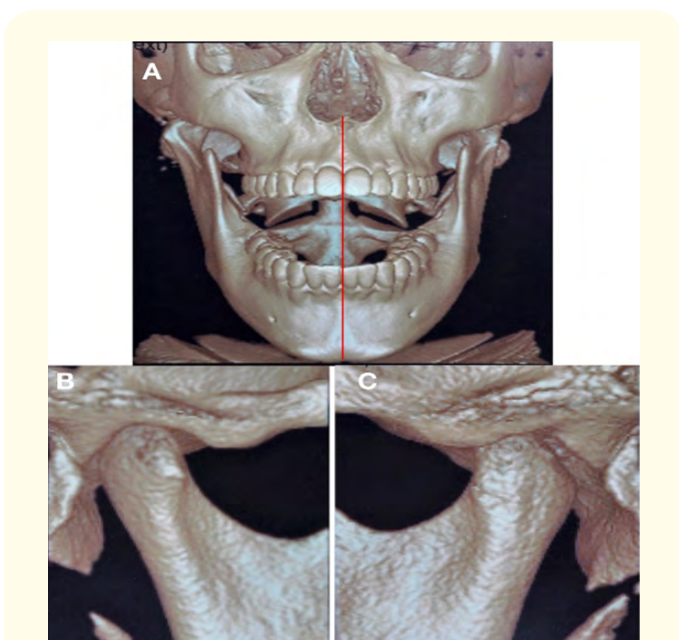

Figure 14: Control CT. 3D reconstruction of bone tissues at the end of treatment. with open mouth. A) Frontal view. B) Contralateral condyle - sagittal view. C) Condyle after 12 months of condylectomy sagittal view.

In general, when the active state of UCH is detected, it is recommended to perform a condylectomy in order to avoid the advance of the disorder and the development of facial, occlusal and functional sequelae. The condylectomy protocol to follow is part of the therapeutic decision. The specimen removed is sent to pathology to evaluate cellular characteristics and confirm the diagnosis. In hyperplastic condyles there is an increased width in the soft condyle layers due to the chondrogenic and osteogenic hyperactivity.

During and after the surgical procedure some complications are expected, including: bleeding due to injury of the superficial temporal artery or the internal maxillary artery, edema, facial nerve injury (cut or compression) and displacement of the segment removed to the medial region [26]. Post-surgical complications are related to infection, cheloid healing, difficult lift of the eyelid and the superciliary zone if the frontal nerve is injured and reduced sensibility in the same zone. Additionally, cases of Frey syndrome (hyperhidrosis when eating, due to injury to the auricular temporal nerve) are reported [27,28].

Occlusal complications are consistently reported in connection to condylectomy. They include open mouth due to anterior-inferior rotation of the condyle induced by hemarthrosis, release of the stabilizing retrodiscal tissue and stretching of the upper external pterygoid bundle [29].

The decision to practice early condylectomy is controversial, basically due to the unknown possibility of amputation of the condylar growth center, reducing the post-surgical growth of the operated condyle while the other condyle grows more, producing a secondary asymmetry. However, Brusati, *et al.* [30], and Di Blassio, *et al.* [31] provide evidence of postsurgical condylar growth that may be even higher than the healthy condyle growth.

The biological basis supporting the decision in favor of early condylectomy are hereby summarized

Embryonic origin of the mandibular condyle

The mandibular condyle cartilage is lately developed, during the 8th to 12th week of intrauterine life because it is a secondary cartilage. During the 8th week a mesenchymal condensation forms the condylar blastema that is the anatomic structure for insertion of the lateral pterygoid muscle [19].

Later on, during the 9th week endochondral ossification takes place, involving the condylar blastema by cartilaginous tissue (soft condyle), due to migration and differentiation of mesenchymal cells to chondrocytes that secrete the extracellular matrix of cartilage rich in collagen type II [18].

Thus, the condyle as secondary cartilage grows and ossifies quickly stimulated by the activity of the lateral pterygoid muscle [32]. During the 12th week the head of the condyle develops a conical – elongated shape that by epigenetic ways stimulates the development of the glenoid cavity and other TMJ components [19].

The CMC secondary cartilage, contrary to the primary cartilage, is not strictly genetically controlled. Therefore, the total mandibular length is not genetically determined, and epigenetic stimuli may determine its future development [19].

The CMC is not determined by primary influences and is not covered by a cartilaginous matrix that isolates or protects it from

local or external factors [18,19]. Therefore, its phenotype is able to change by mechanic or functional factors. This explains the effect on the condyle of local factors such as occlusion, masticatory function, orthopedic and orthodontic appliances, orthognatic surgery as well as parafunctional activities and trauma.

External local factors may modify the rate and amount of growth of the CMC through the action of signals such as the Indian Hedgehog (IHH) reported by Tang, *et al.* [21] as mechanotransductor stimulating the proliferation of chondrocytes.

CMC cells are highly dependent of the mandibular movement and as the TMJ is an articulation constantly active its growth is granted, but if it is reduced or eliminated, may be able to change from cartilage to osteogenic phenotype.

Surgical protocol

Histologically, the condyle is formed by a Surface layer of fibrous connective tissue, a proliferative layer of mesenchymal cells, a layer of hypertrophic cartilage (soft condyle), and finally by an ossification layer. Eslami, *et al.* [33], reported an average width of the soft condyle of 0.46 mm in healthy condyles.

Gray, *et al.* [34] and López, *et al.* [35] described the histologic characteristics of hyperplastic condyles and the width of soft condyle layers, finding maximum values of 1.12 mm and 0.9 mm respectively.

Fariña, *et al.* [36] reported the depth of cartilage islands in trabecular bone, with a maximum extension of 1.7 mm. These islands are a consistent representative characteristic found in growing condyles.

The proliferative activity due to increased chondrogenesis and increased condylar osteogenesis, and consequently condylar osteogenesis is developed up to a maximum depth of 3 mm in hyperplastic condyles. Therefore, the surgical procedure in teenage patients, with a potential growth and development, when the pathology is detected in its initial stage and in cases of mild asymmetry and esthetic sequelae, should be limited to the elimination of 3 mm of condylar surface (soft condyle) as it was performed in the 2 cases described [37].

Angiogenesis

The blood vessels neof ormation after the surgical procedure is a natural process during injury healing and provides oxygen, nutrients and undifferentiated mesenchymal cells to prevascular tissues able to differentiate to chondrocyte and osteoblast precursors that will develop bone in growing condyles and during the repair stages [38].

The vascular endothelial growth factor (VEGF) is known as a potent mitogen factor in endothelial cells and angiogenesis promoter during skeletal development, post-natal growth and tissue homeostasis [39, 40]. Additionally, it participates in the healing process, after condylar surgery [41].

Osteogenesis

The functional demands increase the population of mesenchymal undifferentiated cells of the proliferative layer and the increment in the population of chondrocytes and its development in the hypertrophic zone induces the recruiting of osteoblasts and chondroblasts in the eroded (operated) zone. This process is stimulated by the Fibroblast growth factor (FGF) that promotes mitosis and differentiation to chondroblasts [42]. In turn, chondroblasts are stimulated by the transcription factor SOX 9 that controls chondrocyte differentiation and regulates the synthesis of collagen II, X and XI to form cartilage [43,44].

Following the production of cartilage matrix, the chondrocytes initiate the hypertrophic process mediated by the protein RUNX2 that activates the synthesis and secretion of collagen X. This kind of collagen is ideal to form hypertrophic matrix in the cartilage that if it is eroded will be replaced by bone tissue [45,46].

Neovascularization of hypertrophic cartilage is also mediated by VEGF that in turn activates the endochondral ossification process permitting condylar growth [47].

During the processes of endochondral ossification and bone tissue healing, it is also occurring the process of trans-differentiation, defined as a process of differentiation changing the phenotype and function in mature cells. In the classic model of endochondral ossification and during the repair of fractures and injuries, it is ob-

served that hypertrophic chondrocytes are able to change their morphology by fragmentation of the DNA pattern. This is one of the mechanics for differentiation to osteoblasts and to osteocytes during post-natal bone formation, mediated by the protein Osterix that also regulates the formation of subchondral bone during CMC growth [48].

Adaptation of the glenoid fossa and articular tissues

The condylar cartilage is essential in the hierarchy of TMJ development because the disk and fossa is not formed if CMC is absent. It has been suggested that space correlation between anatomic structures is able to determinate the craniofacial conformation [49]. It is also hypothesized that the kind of articulation existing between temporal, occipital and parietal bones, reflex the forces generated during mastication that are distributed along the cranium. This indicates that the mandible and temporal bones reciprocally modify their position and movement, acting as a unit [49-51].

Changes in the position of the glenoid fossa during growth may be able to have an influence in the development of malocclusions and facial asymmetries. On the other hand, the position of the glenoid fossa may be determined by the anatomy and function of the mandibular condyle, as well as by the occlusion and dental position [51]. Compensatory and adaptive processes according to function (Mastication, swallowing, occlusion, orthopedic and muscular forces, are able to modify the articular anatomy).

Conclusions

The present literature review and clinical results provide biological basis to justify the practice of early condylectomy.

The embrionic origin of the mandibular condyle, the adequate selection of the surgical approach, the biology of healing processes mediated by angiogenesis, endochondral ossification and the ability of articular tissues to adapt and being remodeled, justify the surgical method of condylar shaved on the condition that this therapeutic decision is based on a rigorous diagnostic. Early intervention appears to be able to produce a successful outcome in terms of esthetic facial symmetry, avoiding dentoalveolar orthodontic compensations or additional orthognathic surgeries.

Longitudinal studies with extensive follow up are necessary to evaluate all the variables involved in craniofacial growth and provide further evidence supporting these conclusions.

Disclosure Statement

The authors report no conflicts of interest

Funding Statement

This research did not receive any specific grant from funding agencies in the public, commercial, or non-profit sectors.

Bibliography

1. Fariña R, et al. "High condylectomy versus proportional condylectomy: is secondary orthognathic surgery necessary?" *International Journal of Oral and Maxillofacial Surgery* 45 (2016): 72-77.
2. Olate S, et al. "Mandibular condyle repair after condylectomy in patients with condylar hyperplasia. Case series report". *International Journal of Morphology* 33 (2015): 759-763.
3. Ghawsi S, et al. "High condylectomy for the treatment of mandibular condylar hyperplasia: a systematic review of the literature". *International Journal of Oral and Maxillofacial Surgery* 45 (2016): 61-70.
4. Pirttiniemi P, et al. "Abnormal mandibular growth and the condylar cartilage". *European Journal of Orthodontics* 31 (2009): 1-11.
5. Helenius LM, et al. "Clinical, radiographic and MRI findings of the temporomandibular joint in patients with different rheumatic diseases". *International Journal of Oral and Maxillofacial Surgery* 35 (2006): 983-989.
6. Baumann A, et al. "Facial trauma II: dentoalveolar injuries and mandibular fractures". *Pediatric oral and maxillofacial surgery Saunders*, Philadelphia 441-462.
7. Troulis MJ, et al. "Condylectomy and costochondral graft reconstruction for treatment of active idiopathic condylar resorption". *Journal of Oral and Maxillofacial Surgery* 66 (2008): 65-72.
8. Olate S, et al. "Is there new condylar formation after unilateral partial mandibular condylectomy?" *International Journal of Medical and Surgical Sciences* 2 (2015): 401-407.
9. de Almeida MD and Bittencourt MA. "Anteroposterior position of mandible and perceived need for orthognathic surgery". *Journal of Oral and Maxillofacial Surgery* 67 (2009): 73-82.
10. Wright DM and Moffett B. "The postnatal development of the human temporomandibular joint". *American Journal of Anatomy* 141 (1974): 235-249.
11. Carlson DS, et al. "Histological analysis of the growth of the mandibular condyle in the rhesus monkey (*Macaca mulatta*)". *American Journal of Anatomy* 151 (1978): 103-118.
12. Shibata S, et al. "Immunohistochemistry of collagen types II and X, and enzyme-histochemistry of alkaline phosphatase in the developing condylar cartilage of the fetal mouse mandible". *Journal of Anatomy* 191 (1997): 561-570.
13. Vinkka. "Secondary cartilages in the facial skeleton of the rat". *Proceedings of the Finnish Dental Society* 78 (1982): 1-137.
14. Hinton RJ. "Response of the intermaxillary suture cartilage to alterations in masticatory function". *Anatomy Record* 220 (1988): 376-387.
15. Petrovic A. "Mechanisms and regulation of mandibular condylar growth". *Acta morphologica Neerlando-Scandinavica* 10 (1972): 25-34.
16. Petrovic AG, et al. "Control processes in the postnatal growth of the condylar cartilage of the mandible, in McNamara JA Jr (ed): *Determinants of Mandibular Form and Growth*. Ann Arbor, MI, Center for Human Growth and Development, University of Michigan (1975): 101-154.
17. Carlson DS, McNamara JA Jr, Graber LW, et al: *Experimental studies of growth and adaptation of TMJ*, in Irby WB (ed): *Current Advances in Oral Surgery*. St Louis, Mosby (1980): 28-77.
18. Javaheri B, et al. "The Chondro- Osseous Continuum: Is It Possible to Unlock the Potential Assigned Within?" *Frontiers in Bioengineering and Biotechnology* 6 (2018): 28.
19. Lee SK, et al. "Prenatal Development of the Human Mandible". *Anatomy Record* 263 (2001): 314-325.
20. Hinton RJ and Carlson DS. "Regulation of growth in mandibular condylar cartilage". *Seminars in Orthodontics* 11 (2005): 209-218.
21. Tang GH, et al. "Indian Hedgehog: A Mechanotransduction Mediator in Condylar Cartilage". *Journal of Dental Research* 83 (2004): 434-438.
22. Ghawsi S, et al. "High condylectomy for the treatment of mandibular condylar hyperplasia: a systematic review of the literature". *International Journal of Oral and Maxillofacial Surgery* 45 (2016): 60-71.

23. Rodrigues DB and Castro V. "Condylar Hyperplasia of the Temporomandibular Joint Types, Treatment, and Surgical Implications". *Oral and Maxillofacial Surgery Clinics of North America* 27 (2015): 155-167.
24. López DF, et al. "Comparison of 99mTcMDP SPECT qualitative vs quantitative results in patients with suspected condylar hyperplasia". *Revista Española de Medicina Nuclear e Imagen Molecular* 36 (2017): 207-211
25. Saridin CP, et al. "one scintigraphy as a diagnostic method in unilateral hyperactivity of the mandibular condyles: a review and meta-analysis of the literature". *International Journal of Oral and Maxillofacial Surgery* 40 (2011): 11-17.
26. Olate S, et al. "TMJ function after partial condylectomy in active mandibular condylar hyperplasia". *International Journal of Clinical and Experimental Medicine* 7 (2014): 775-779.
27. Schoen R, et al. "Endoscopic approach to removal of an osteochondroma of the mandibular condyle". *Journal of Oral and Maxillofacial Surgery* 69 (2011): 1657-1660.
28. Deng M, et al. "Modified trans-oral approach for mandibular condylectomy". *International Journal of Oral and Maxillofacial Surgery* 38 (2009): 374-377.
29. El Mozen LA, et al. "Condylar and occlusal changes after high condylectomy and orthodontic treatment for condylar hyperplasia". *Journal of Huazhong University of Science and Technology* 35 (2015): 265-270.
30. Brusati R, et al. "Functional results after condylectomy in active laterognathia". *Journal of Cranio-Maxillo-Facial Surgery* 38 (2010): 179-184.
31. Di Blasio C, et al. "How Does the Mandible Grow After Early High Condylectomy?" *Journal of Craniofacial Surgery* 26 (2015): 764-771.
32. Whette L and Johnston L. "The control of condylar growth: An experimental evaluation of the role of the lateral pterygoid muscle". *American Journal of Orthodontics and Dentofacial Orthopedics* 88 (1985): 181-190.
33. Eslami B, et al. "Histopathologic comparison of normal and hyperplastic condyles". *Oral Surgery, Oral Medicine, Oral Pathology and Oral Radiology* 96 (2003): 711.
34. Gray RJ, et al. "Histopathological and scintigraphic features of condylar hyperplasia". *International Journal of Oral and Maxillofacial Surgery* 19 (1990): 65.
35. Lopez DF, et al. "Post-Condylectomy Histopathologic Findings in Patients with a Positive 99mTc Methylene Diphosphonate Single-Photon Emission Computed Tomographic Diagnosis for Condylar Hyperplasia". *Journal of Oral and Maxillofacial Surgery* 76 (2018): 1005-1012.
36. Fariña R, et al. "Correlation between single photon emission computed tomography, AgNOR count, and histomorphologic features in patients with active mandibular condylar hyperplasia". *Journal of Oral and Maxillofacial Surgery* 69 (2011): 356-361.
37. Fariña R, et al. "Low condylectomy as the sole treatment for active condylar hyperplasia: facial, occlusal and skeletal changes. An observational study". *International Journal of Oral and Maxillofacial Surgery* 44 (2015): 217-225.
38. Wang Y, et al. "Oxygen sensing and osteogenesis". *Annals of the New York Academy of Sciences* 1117 (2007): 1-11.
39. Liu Y, et al. "Distinct VEGF functions during bone development and homeostasis". *Archivum Immunologiae et Therapiae Experimentalis* 62 (2014): 363-368.
40. Zhang JP, et al. "Expression and identification of recombinant chicken vascular endothelial growth factor in *Pichia pastoris* and its role in the pathogenesis of tibial dyschondroplasia". *Poultry Science* 92 (2013): 3214-3227.
41. Marini M, et al. "Differential expression of vascular endothelial growth factor in human fetal skeletal site-specific tissues: Mandible versus femur". *Acta Histochemica* 117 (2015): 228-234.
42. Hinton RJ, et al. "Genetic Influences on Temporomandibular Joint Development and Growth". *Current Topics in Developmental Biology* 115 (2015): 85-109.
43. Fujita T, et al. "Expression of Sox 9 and type II and X collagens in regenerated condyle". *European Journal of Orthodontics* 32 (2010): 677-680.
44. Papadopoulou AK, et al. "Load application induces changes in the expression levels of Sox-9, FGFR-3 and VEGF in condylar chondrocytes". *FEBS Letter* 15 (2007): 2041-2046.
45. Rabie AB, et al. "Factors regulating mandibular condylar growth". *American Journal of Orthodontics and Dentofacial Orthopedics* 122 (2002): 401-409.
46. Rabie AB, et al. "Cbfa1 couples chondrocytes maturation and endochondral ossification in rat mandibular condylar cartilage". *Archives of Oral Biology* 49 (2004): 109-118.

47. Duan X., *et al.* "VEGF stimulates intramembranous bone formation during craniofacial skeletal development". *Matrix Biology* 52 (2016): 127-140.
48. Aghajanian P and Mohan S. "The art of building bone: emerging role of chondrocyte to osteoblast trans-differentiation in endochondral ossification". *Bone Research* 6 (2018): 19.
49. Kantomaa T. "The shape of the glenoid fossa affects the growth of the mandible". *European Journal of Orthodontics* 10 (1988): 249-254.
50. Sato S. "A treatment approach to malocclusion under the consideration of craniofacial dynamics". Makati, Philippines: Meaw Publishing House (2001).
51. López DF and Ruiz J. "Asymmetry of glenoid fossa as differential diagnosis for hemimandibular elongation". *Revista Mexicana de Ortodoncia* 5 (2017): 221-230.

Volume 3 Issue 1 January 2019

© All rights are reserved by Diego Fernando López.