

Marquette University

e-Publications@Marquette

Biomedical Engineering Faculty Research and Publications

Biomedical Engineering, Department of

10-2016

99mTc-Hexamethylpropyleneamine Oxime Imaging for Early Detection of Acute Lung Injury in Rats Exposed to Hyperoxia or Lipopolysaccharide Treatment

Said H. Audi

Marquette University, said.audi@marquette.edu

Anne V. Clough

Marquette University, anne.clough@marquette.edu

Steven T. Haworth

Medical College of Wisconsin

Meetha Medhora

Medical College of Wisconsin

Mahsa Ranji

University of Wisconsin - Milwaukee

See next page for additional authors

Follow this and additional works at: https://epublications.marquette.edu/bioengin_fac



Part of the [Biomedical Engineering and Bioengineering Commons](#), and the [Mathematics Commons](#)

Recommended Citation

Audi, Said H.; Clough, Anne V.; Haworth, Steven T.; Medhora, Meetha; Ranji, Mahsa; Densmore, John C.; and Jacobs, Elizabeth R., "99mTc-Hexamethylpropyleneamine Oxime Imaging for Early Detection of Acute Lung Injury in Rats Exposed to Hyperoxia or Lipopolysaccharide Treatment" (2016). *Biomedical Engineering Faculty Research and Publications*. 427.

https://epublications.marquette.edu/bioengin_fac/427

Authors

Said H. Audi, Anne V. Clough, Steven T. Haworth, Meetha Medhora, Mahsa Ranji, John C. Densmore, and Elizabeth R. Jacobs

Marquette University

e-Publications@Marquette

Biomedical Engineering Faculty Research and Publications/College of Engineering

This paper is NOT THE PUBLISHED VERSION.

Access the published version at the link in the citation below.

Shock, Vol. 46, No. 4 (October 2016): 420-430. [DOI](#). This article is © Lippincott Williams & Wilkins, Inc. and permission has been granted for this version to appear in [e-Publications@Marquette](#). Lippincott Williams & Wilkins, Inc. does not grant permission for this article to be further copied/distributed or hosted elsewhere without the express permission from Lippincott Williams & Wilkins, Inc.

$^{99\text{M}}\text{Tc}$ -Hexamethylpropyleneamine Oxime Imaging for Early Detection of Acute Lung Injury in Rats Exposed to Hyperoxia or Lipopolysaccharide Treatment

Said H. Audi

Division of Pulmonary and Critical Care Medicine, Medical College of Wisconsin, Milwaukee, Wisconsin
Zablocki V.A. Medical Center, Milwaukee, Wisconsin

Anne V. Clough

Division of Pulmonary and Critical Care Medicine, Medical College of Wisconsin, Milwaukee, Wisconsin
Zablocki V.A. Medical Center, Milwaukee, Wisconsin

Department of Mathematics, Statistics, and Computer Science, Marquette University, Milwaukee, Wisconsin

Steven T. Haworth

Division of Pulmonary and Critical Care Medicine, Medical College of Wisconsin, Milwaukee, Wisconsin

Meetha Medhora

Division of Pulmonary and Critical Care Medicine, Medical College of Wisconsin, Milwaukee, Wisconsin

Mahsa Ranji

Department of Electrical Engineering, University of Wisconsin-Milwaukee, Milwaukee, Wisconsin

John C. Densmore

Department of Surgery, Medical College of Wisconsin, Milwaukee, Wisconsin

Elizabeth R. Jacobs

Division of Pulmonary and Critical Care Medicine, Medical College of Wisconsin, Milwaukee, Wisconsin

Zablocki V.A. Medical Center, Milwaukee, Wisconsin

This work was supported by NIH grants 1R01HL116530 (ERJ, SHA, AVC), 1R15HL129209 (SHA, AVC, ERJ), and 8UL1TR000055 (CTSI) (SHA, AVC), VA Merit Review Award BX001681 (ERJ, SHA, AVC), and the Alvin and Marion Birnschein Foundation (SHA, AVC).

The authors report no conflicts of interest.

Abstract

^{99m}Tc-Hexamethylpropyleneamine oxime (HMPAO) is a clinical single-photon emission computed tomography biomarker of tissue oxidoreductive state. Our objective was to investigate whether HMPAO lung uptake can serve as a preclinical marker of lung injury in two well-established rat models of human acute lung injury (ALI).

Rats were exposed to >95% O₂ (hyperoxia) or treated with intratracheal lipopolysaccharide (LPS), with first endpoints obtained 24 h later. HMPAO was administered intravenously before and after treatment with the glutathione-depleting agent diethyl maleate (DEM), scintigraphy images were acquired, and HMPAO lung uptake was quantified from the images. We also measured breathing rates, heart rates, oxygen saturation, bronchoalveolar lavage (BAL) cell counts and protein, lung homogenate glutathione (GSH) content, and pulmonary vascular endothelial filtration coefficient (K_f).

For hyperoxia rats, HMPAO lung uptake increased after 24 h (134%) and 48 h (172%) of exposure. For LPS-treated rats, HMPAO lung uptake increased (188%) 24 h after injury and fell with resolution of injury. DEM reduced HMPAO uptake in hyperoxia and LPS rats by a greater fraction than in normoxia rats. Both hyperoxia exposure (18%) and LPS treatment (26%) increased lung homogenate GSH content, which correlated strongly with HMPAO uptake. Neither of the treatments had an effect on K_f at 24 h. LPS-treated rats appeared healthy but exhibited mild tachypnea, BAL, and histological evidence of inflammation, and increased wet and dry lung weights. These results suggest the potential utility of HMPAO as a tool for detecting ALI at a phase likely to exhibit minimal clinical evidence of injury.

INTRODUCTION

Acute lung injury (ALI) is characterized by rapidly progressing hypoxic lung failure following a direct or indirect injury to the pulmonary parenchyma or vasculature⁽¹⁾. This condition is one of the most frequent complications encountered in patients admitted to medical intensive care units, and of the approximately one million patients receiving invasive mechanical ventilation per year, 25% who did not

have ALI develop ALI ⁽²⁾. The most serious form of ALI is Acute Respiratory Distress Syndrome (ARDS) which occurs in ~200,000 patients in the United States per year and carries a mortality rate of nearly 40% despite the best supportive care ⁽¹⁾.

Rat exposure to lethal hyperoxia (>95% O₂) or intratracheal endotoxin (lipopolysaccharide [LPS]) comprises two well-established animal models of human ALI/ARDS ⁽³⁻⁵⁾. Both hyperoxia and LPS reproduce the cardinal features of clinical ALI/ARDS, namely bilateral infiltrations on chest roentgenographic studies, decreased lung compliance, parenchymal injury including increased vascular permeability, low-pressure edema, and hypoxemia ^(3, 4).

Crapo et al. ⁽⁴⁾ provide a detailed description of histologic and morphometric changes in lungs of rats exposed to lethal (>95% O₂) hyperoxia. No structural or functional changes are observed in lungs of rats exposed to lethal hyperoxia for up to 40 h. However, by 60 h, there is a 30% loss in capillary endothelial cells and cell surface, infiltration of phagocytic leukocytes, and an increase in the thickness of air–blood barrier. Further loss in endothelial cells and edema, and an increase in the thickness of the air–blood barrier, pleural effusion, severe hypoxemia, and death follow within 72 h.

Previous studies have demonstrated that rat intratracheal (IT) treatment with LPS induces dose-dependent lung functional, histological, and cellular changes consistent with those observed with clinical sepsis ^(5, 6). For low LPS doses (<5 mg/kg), lung injury peaks around 24 h and is reversible ^(5, 6).

Oxidative stress and inflammation are common pathways in the pathogenesis of hyperoxia and LPS-induced ALI ^(3, 7). In particular, endothelial apoptosis ⁽⁷⁻⁹⁾, mitochondrial dysfunction ⁽⁷⁻¹²⁾, and altered lung tissue oxidoreductive state ^(13, 14) are features of both disorders. Furthermore, there is strong evidence that the pulmonary capillary endothelium is a primary and initial site of both hyperoxia- and LPS-induced ALI ^(4, 7, 11). This vulnerability and the large pulmonary capillary endothelium surface area in direct apposition with blood–borne compounds suggest the utility of biomarker imaging for detecting lung endothelial injury following hyperoxia or LPS exposure ^(8, 9, 14).

The single-photon emission computed tomography (SPECT) biomarker technetium-labeled hexamethylpropyleneamine oxime (^{99m}Tc-HMPAO) was originally developed as a brain perfusion agent but its uptake and retention in several tissues serves as a marker of tissue redox state ⁽¹⁵⁾. Uptake from the circulation is dependent on its rate of diffusion across the plasma membrane ⁽¹⁵⁾. Once intracellular, HMPAO can either diffuse back to the interstitial/vascular region, or be reduced to its hydrophilic, non-diffusible form and retained within cells ⁽¹⁵⁾. HMPAO reduction and thus its cellular retention has been shown to be strongly dependent on the oxidoreductive state of the tissue including intracellular glutathione (GSH) content and other factors involving mitochondrial function ⁽¹⁵⁾.

Previously, we demonstrated that the lung uptake of HMPAO is differentially altered in rats preconditioned to induce increased or decreased susceptibility to the otherwise lethal effects of prolonged exposure to lethal hyperoxia ⁽¹⁴⁾. We also used ^{99m}Tc-HMPAO along with ^{99m}Tc-duramycin (DU) an SPECT biomarker of tissue injury sensing cell death via apoptosis and/or necrosis, to identify the different stages of lung O₂ toxicity in rats exposed to sublethal hyperoxia (85% O₂) for 21 days ⁽⁹⁾. The lung uptake of both DU and HMPAO increased during the inflammatory phase (days 3–7). Thereafter, HMPAO lung uptake leveled off and remained elevated during the adaptation phase (>7 days), whereas DU uptake decreased to near control levels by 21 days ⁽⁹⁾.

Roughly 70% of ALI patients are not recognized as such on presentation by bedside providers⁽¹⁶⁾. Experts stress the importance of early detection of ALI (i.e. prior to evidence of clinical respiratory distress) for enhancing the efficacy of existing therapies and improving outcomes of ALI/ARDS patients⁽¹⁶⁾. Thus, our long-term goal is to develop a means for early clinical detection and monitoring of ALI in individual patients. To that end, the main objective of the present study was to determine whether ^{99m}Tc-HMPAO lung uptake can serve as a marker of lung injury at a time point likely to exhibit minimal clinical evidence of injury in two rat models of human ALI/ARDS, namely rat exposure to lethal hyperoxia (>95% O₂) or IT treatment with a low LPS dose (1 mg/kg). Another objective was to evaluate the ability of HMPAO lung uptake to track lung injury progression with sustained exposure to lethal hyperoxia, and reversibility following treatment with LPS.

MATERIALS AND METHODS

Materials

HMPAO (Ceretek) was purchased from GE Healthcare (Arlington Heights, IL), and technetium-labeled macroaggregated albumin (^{99m}Tc-MAA, particle sizes 20–40 μm) was purchased from Cardinal Health (Wauwatosa, Wis). Antibody to myeloperoxidase (MPO) (Abcam # Ab9535) was used with secondary antibody (Abcam #6829 HRP) to identify MPO-positive cells. Diethyl maleate (DEM) and other reagent grade chemicals were purchased from Sigma-Aldrich (St. Louis, MO).

Rat models of ALI

All treatment protocols were approved by the Institutional Animal Care and Use Committees of the Zablocki Veterans Affairs Medical Center, the Medical College of Wisconsin and Marquette University (Milwaukee, Wis).

For normoxia (control) rat studies, adult (68–77 days old) male Sprague-Dawley rats (Charles River; 323 ± 4 (SEM) g, n = 24) were exposed to room air in chambers side by side with those exposed to hyperoxia. For hyperoxia studies, rats within the same weight (341 ± 3 g, n = 55) and age range of normoxia rats were housed in a Plexiglass chamber maintained at >95% O₂ for 24 h (n = 32) or 48 h (n = 23) as described⁽¹⁴⁾.

For LPS and saline (LPS vehicle) studies, rats (336 ± 5 g, n = 56 for LPS; 331 ± 9, n = 29 for saline) were anesthetized with isoflurane (0.5–3%). The vocal cord was then visualized and LPS (1 mg/kg in 0.25 mL sterile saline) or sterile saline (0.25 mL) was introduced into the lungs using a microsyringe (Penn-Century, Philadelphia, PA)⁽¹⁷⁾. The rats recovered from anesthesia and were studied 24 h (n = 41), 3 days (n = 8), or 7 days (n = 7) later.

Breathing rate

Breathing rates were measured in room air via plethysmography as previously published by us⁽¹⁸⁾. Rats were placed in a transparent box connected to a differential pressure transducer. The mean breathing rate in each rat was calculated from a minimum of four steady regions of recording lasting at least 15 s each. Measurements were acquired in 10–15 min, after which time rats in hyperoxia were returned to the high oxygen environment.

Heart rate and oxygen saturation measurements

Heart rate and oxygen saturation were measured in nonanesthetized rats using a veterinary pulse oximeter (Nonin, 8600 V series, Plymouth, Minn) connected to a computer with WinDaq data acquisition and analysis software⁽¹⁸⁾. A probe was positioned over the tail artery in gently restrained rats, and recordings from the oximeter were acquired over several minutes. Steady traces with two to four 10-s stable pulse readings in the physiological range were acquired from each rat and analyzed by an operator blinded to the treatment of the rat.

Chest X-ray images

Representative rats from normoxia, 24-h hyperoxia, 24-h saline, and 24-h LPS groups were anesthetized with pentobarbital (50 mg/kg). Chest X-rays were then acquired using a microfocal X-ray system (Feinfocus FXE 0.20) with 0.25-s exposure time, 70 kVp voltage, and 30 μ A current. Images were compared by a trained investigator masked to the treatment group (STH).

Bronchoalveolar lavage (BAL)

Representative rats from normoxia, 24-h hyperoxia, 24-h saline, and 24-h LPS groups were anesthetized intraperitoneally with Beuthanasia (40–50 mg/kg i.p.). The trachea was surgically exposed and cannulated. The excision was extended caudally to open the chest and the heart and lungs were removed from the thoracic cavity. The lungs were infused through the trachea with a total volume of 3 mL of iced phosphate-buffered saline with no added calcium *ex vivo*⁽¹⁹⁾. The solution was withdrawn and saved for analysis, and the procedure was repeated with a second volume of 3 mL for a total instilled lavage of 6 mL⁽¹⁹⁾.

Cell counts and cytopins

The returned BAL volume was measured, then 1 mL was removed for determination of total cell counts and protein concentration in the cell-free supernatant. The remainder of the sample was used for cytospin preparations. Cell counts were obtained by resuspending the cell pellet from 1 mL after centrifugation at 1,000 g for 10 min in a known volume and counting with a hemocytometer. Cytospins were prepared from the BAL fluid using a standard clinical protocol⁽¹⁹⁾.

Differential counts were obtained from high-resolution JPEG images of Papanicolaou-stained cytospin analyzed by a clinician (ERJ) who was blinded to the identity of each sample. The cytospin image was divided into six sections. A region of interest roughly 0.5 mm \times 0.5 mm within each section was selected at low power. Differential cell distributions were determined at \times 200 power on a minimum of 100 and maximum of 200 cells per BAL sample. Depending on cell density, between three and six of the regions detailed above were analyzed.

Lung wet-to-dry weights

Heart and lungs from a randomly selected subset of each of the groups of rats were isolated and washed free of blood using the isolated perfused lung preparation described below for filtration coefficient measurements. After washing, the lungs were dissected free of the heart, trachea, and mainstem bronchi and total lung wet weight was obtained. The left lung lobe was weighed and dried at 60°C for wet-to-dry weight ratio and the remaining lung lobes were used for glutathione assays or for the histological studies described below.

Isolated perfused lung preparation and pulmonary vascular endothelial filtration coefficient (K_f)

Representative rats from normoxia, 24-h hyperoxia, 48-h hyperoxia, 24-h saline, and 24-h LPS groups were anesthetized with Beuthanasia (40–50 mg/kg i.p.). The trachea was surgically isolated and cannulated, the chest opened, and heparin (0.7 IU/g body wt.) injected into the right ventricle as previously described⁽¹⁴⁾. The pulmonary artery and the pulmonary venous outflow were accessed via cannula. The lung was removed and suspended from a calibrated force displacement transducer (Model FT03; Grass Instruments, Warwick, RI) and lung weight was monitored continuously. The Krebs–Ringer bicarbonate perfusate contained (in mM) 4.7 KCl, 2.51 CaCl₂, 1.19 MgSO₄, 2.5 KH₂PO₄, 118 NaCl, 25 NaHCO₃, 5.5 glucose, and 5% bovine serum albumin. The perfusion system was primed (Masterflex roller pump) with the perfusate maintained at 37°C and equilibrated with 15% O₂, 6% CO₂, balance N₂ gas mixture resulting in perfusate PO₂, PCO₂ and pH of ~105 Torr, 40 Torr, and 7.4, respectively. The lung was ventilated (40 breaths/min) with the above gas mixture with end-inspiratory and end-expiratory pressures of ~6 and 3 mm Hg, respectively. The pulmonary arterial and venous pressures were referenced to atmospheric pressure at the level of the left atrium and monitored continuously during the course of the experiments. Perfusate was pumped (0.03 mL/min/g body weight) through the lung until it was evenly blanched and venous effluent was clear of visible blood before switching from single pass to recirculation mode.

The value of K_f , a measure of vascular permeability, was determined using the approach described by Bongard et al.⁽²⁰⁾. After a 10-min stabilization period with the venous pressure (P_v) set at atmospheric pressure, P_v was raised to 3.7 mm Hg and the lung perfused for 10 min. Then, P_v was raised to 10 mm Hg and perfusion continued for an additional 10 min. K_f was determined by dividing the difference in the rate of lung weight gain measured 10 min after increasing P_v from 3.7 to 10 mm Hg and after increasing P_v from 0 to 3.7 mm Hg by the difference in pulmonary capillary pressure at these P_v values. For each P_v , the capillary pressure was estimated as the average of arterial and venous pressures. K_f was normalized to gram of dry lung weight.

Histological studies

In a randomly selected subset of normoxia, 24-h hyperoxia, 24-h saline-treated, and 24-h LPS-treated rats, lungs were fixed inflated in 10% neutral buffered formalin (Fisher Scientific, Pittsburgh, PA) and embedded in paraffin. Whole-mount sections of lung were cut (4- μ m-thick whole mounts), processed, and stained with Hematoxylin & Eosin (H&E; Richard Allan, Kalamazoo, MI) or myeloperoxidase (MPO; Abcam Ab9535 1:100), the latter after deparaffinization and antigen retrieval.

Using high-resolution jpeg images of the slides, an investigator masked to the treatment groups obtained six representative images from each slide ($\times 10$ for H&E and $\times 20$ for MPO) avoiding large vessels or airways. These images were then scored independently by two investigators blinded to the treatment groups. For grading of H&E, we used a 0–3 scoring system for epithelial, inflammatory, and fibrotic changes⁽²¹⁾: 0 = no inflammation; 1 = mild perivascular or peribronchiolar inflammatory infiltrates; 2 = moderate mixed inflammatory infiltrates throughout the lung; 3 = severe infiltration of mixed inflammatory cells. For MPO studies undertaken to better define inflammatory cell infiltrates, the number of brown (positive) cells per field was counted.

Imaging studies

Rat imaging studies described below were conducted for a randomly selected subset of each of the groups (see results for the number of rats for each group).

^{99m}Tc -HMPAO was constituted and labeled according to kit directions, while ^{99m}Tc -MAA was obtained in its labeled form. Rats were anesthetized with pentobarbital sodium (40–50 mg/kg, i.p.) and a femoral vein was cannulated. The rat was then placed supine on a plexiglass plate (4 mm) positioned directly on the face of a parallel-hole collimator (hole diameter = 2 mm, depth = 25 mm) attached to a modular gamma camera (Radiation Sensors, LLC, Harvest, Ala) for planar imaging^(9, 14). An injection of ^{99m}Tc -HMPAO (37–74 MBq) was administered via the femoral vein catheter. The injected dose was calculated from the difference between the pre- and postinjection activity within the syringe using a dose calibrator. At 15-min postinjection, a 1-min planar image was acquired^(9, 14).

To investigate the role of GSH in the lung retention of ^{99m}Tc -HMPAO, rats were then treated with the GSH-depleting agent DEM (1 g/kg BW i.p.) and after 45 min a second injection of ^{99m}Tc -HMPAO was made and the animal reimaged 15 min later⁽¹⁴⁾. DEM depletes GSH by conjugating with it to form a thioether conjugate via a reaction catalyzed by the enzyme glutathione-S-transferase⁽¹⁴⁾. Again, without relocation of the rat, a third injection, this time of ^{99m}Tc -MAA (37 MBq), was made via the same cannula and the rat re-imaged. The ^{99m}Tc -MAA injection provided a planar image in which the lung boundaries were clearly identified, since >95% of ^{99m}Tc -MAA lodged in the lungs. After imaging, the rats were euthanized with an overdose of pentobarbital sodium. For a subset of these imaged rats, the lungs were removed, fixed inflated with paraformaldehyde, and then following ^{99m}Tc decay, used for histological studies described above.

Image analysis

Images were analyzed using MATLAB-based software developed in-house. The boundaries of the upper portion of the lungs were identified in the high-sensitivity ^{99m}Tc -MAA images and manually outlined to construct a lung region of interest (ROI) free of liver contribution^(9, 14). The ^{99m}Tc -MAA lung ROI mask was then superimposed on the ^{99m}Tc -HMPAO images yielding a lung ^{99m}Tc -HMPAO ROI. No registration was required since the animal was maintained in the same location throughout the imaging study. Background regions in the upper forelimbs were also identified in the ^{99m}Tc -HMPAO images to normalize lung activity for injected ^{99m}Tc -HMPAO specific activity, dose, and decay⁽⁹⁾. Mean counts/sec/pixel/injected dose within both the lung and forelimb-background ROIs were then determined and decay corrected. The ratio of the lung and background ROI signals averaged over the 15 to 20-min time interval, when the ^{99m}Tc -HMPAO signal within the ROIs had reached steady state, was used as the measure of lung steady-state ^{99m}Tc -HMPAO uptake^(9, 14). The ^{99m}Tc -HMPAO images acquired after DEM treatment were analyzed in the same way except that the pre-injection baseline activity level within each ROI was subtracted from the corresponding postinjection activity level to account for residual ^{99m}Tc -HMPAO from the first injection⁽⁹⁾.

Glutathione (GSH) content

Lungs were isolated and washed free of blood using the Krebs–Ringer bicarbonate perfusate described above. Total lung wet weight was obtained and then a fraction of the lung was used for the glutathione assay.

Lung tissue was dissected free from large airways and connective tissue and weighed. The tissue was then placed into 10 volumes (per lung wet weight) of 4°C sulfosalicylic acid (5%), minced, and homogenized. The homogenate was centrifuged (10,000 × g) at 4°C for 20 min, and the supernatant was used to determine reduced (GSH) and oxidized (GSSG) lung glutathione content as previously described ^(14, 20).

STATISTICAL ANALYSIS

Statistical evaluation of data was carried out using SigmaPlot version 12.0 (Systat Software Inc, San Jose, CA). For the imaging studies, sample sizes were chosen to achieve a power >85% using power analysis (ANOVA power; SigmaPlot version 12.0) based on previously published results with ^{99m}Tc-HMPAO ^(9, 14). When several samples from the same rat were obtained (e.g. images of six fields for quantitation of MPO positive cells from a single rat), averages of these values were taken as an “n” of 1 for statistical comparisons. Values from different groups were compared using one-way ANOVA. In some studies as indicated in the text such as comparison of HMPAO before and after DEM, paired *t* test or Wilcoxon Signed Rank was employed. For studies with repeated measurements at more than two time points, one-way repeated-measure ANOVA was used. The level of statistical significance was set at *P* < 0.05. Values for the histological scores of two graders were averaged, then performance of the groups compared by Kruskal–Wallace one-way ANOVA on ranks. Values are mean ± SEM or confidence intervals as indicated in the text unless otherwise indicated.

RESULTS

Body weights, breathing rates, heart rates, oxygen saturation, and chest X-ray
 All rats in each of the treatment groups moved spontaneously about the cage, exhibited good condition of the fur, sought food, and water actively, and had good skin turgor at the time of euthanasia. Posture and skin/mucous membrane color were normal. For rats exposed to hyperoxia, their initial body weight increased by 1.9 ± 0.3% (paired *t* test, *P* < 0.001) after 24 h, but decreased by 2.2 ± 0.5% (Wilcoxon Signed Rank Test, *P* < 0.001) after 48 h (Table 1). For rats treated with IT saline, their initial body weight was unchanged by 24 h (Table 1). On the other hand, rats treated with LPS lost 6.2 ± 0.4% (paired *t* test, *P* < 0.001) of their initial body weight by 24 h accompanied by a decrease in their water (41%) and food (49%) intake. However, by 48 h after LPS treatment, their body weights and oral intake had recovered to baseline (Fig. 1) and continued to rise after that time (Table 1).

Table 1: Body weight pre and post-treatment

Treatment	Prebody wt (g)	Post-body wt (g)
24-h hyperoxic (n=32)	341 ± 5	347 ± 4*
48-h hyperoxic (n=23)	340 ± 5	333 ± 5*
24-h saline (n=29)	331 ± 9	322 ± 9
24-h LPS (n=42)	330 ± 7	309 ± 6*
3-day LPS (n=8)	350 ± 3	348 ± 5
7-day LPS (n=7)	352 ± 4	376 ± 7*

Values are mean ± SE. n is the number of rats. *Significantly different from the corresponding prebody weight (paired *t* test or Wilcoxon Signed Rank Test, *P* < 0.05).

LPS indicates lipopolysaccharide

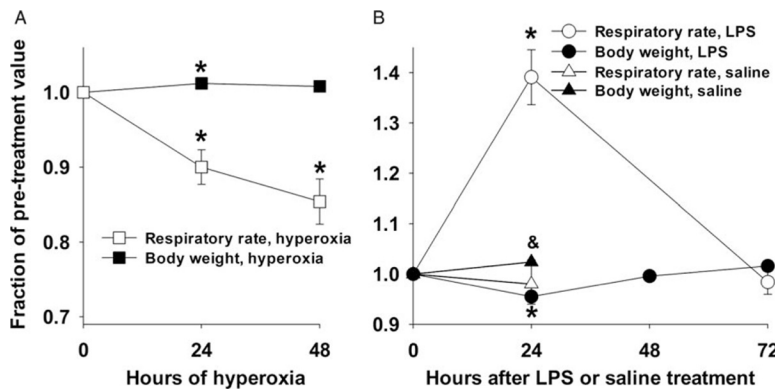

Fig. 1: A, Rat body weights (BW) and respiratory rates (RR) following exposure to hyperoxia (hyper) for 24 or 48 h. Values are mean \pm SEM, $n = 6$ for 24-h hyperoxia and 48-h hyperoxia. For each rat, BW and RR are expressed as a fraction of those just prior to treatment (0 h, $n = 6$). One-way repeated measure ANOVA followed by the Tukey test was used to evaluate differences among the three time points: *significantly different from day 0 ($P < 0.05$). B, Rat BW and RR over a 72-h period following treatment with LPS or saline (day 0). Values are mean \pm SEM, $n = 5$ for LPS-treated rats and $n = 6$ for saline-treated rats. For each rat, BW and RR are expressed as a fraction of those just prior to LPS or saline treatment (0 h). One-way repeated measure ANOVA followed by the Tukey test was used to evaluate differences among the three or four time points for LPS-treated rats: *significantly different from day 0 ($P < 0.001$). Paired t test was used to evaluate differences in BW or RR before and after saline treatment: &saline (24 h) BW significantly different from 0 h ($P < 0.05$). LPS indicates lipopolysaccharide.

Rat exposure to $>95\%$ O_2 for 24 h resulted in $\sim 10\%$ decrease in breathing rate (123 ± 11 bpm at 0 h vs. 110 ± 3 breaths per min (bpm) at 24 h) (one-way repeated measure ANOVA, $P < 0.005$) (Fig. 1). Breathing rates after 48 h of hyperoxia exposure (104 ± 3 bpm) were not different from those after 24 h of exposure (110 ± 3 bpm). Treatment with IT saline had no effect on breathing rates (133 ± 5 ($n = 6$) bpm just before treatment vs. 130 ± 5 bpm 24 h following treatment). Breathing rates increased in rats 24 h following treatment with LPS from 123 ± 2 ($n = 6$) to 172 ± 9 bpm (one-way repeated measure ANOVA, $P < 0.001$). Figure 1 shows that 3 days following treatment with LPS, breathing rates (122 ± 5 bpm) were not different from baseline or saline values.

Blood oxygen saturations 24 h after hyperoxia, IT saline, or IT LPS were not different from those of normoxia rats, consistent with a pulmonary reserve and capacity to compensate in the three treatment groups (Table 2). Rat exposure to hyperoxia for 48 h resulted in a small ($\sim 2\%$) clinically irrelevant, but statistically significant decrease in oxygen saturation. Heart rates 24 h after hyperoxia or IT saline were not different from those of normoxia rats (Table 2). Twenty-four hours after LPS treatment, there was a small ($\sim 13\%$), but statistically significant decrease in heart rate as compared with that of normoxia but not that of IT saline rats (Table 2).

Table 2: Heart rates (HR) and oxygen saturation (pulse Ox)

Treatment	HR (bpm)	Pulse Ox (% saturation)
Normoxia ($n=9$)	394 ± 9	95.5 ± 0.4
24-h hyperoxia ($n=4$)	423 ± 4	94.2 ± 0.7
48-h hyperoxia ($n=4$)	394 ± 5	$93.4 \pm 0.3^*$
24-h saline ($n=3$)	384 ± 37	92.6 ± 0.8
24-h LPS ($n=6$)	$336 \pm 16^*$	94.5 ± 1.0

Values are mean \pm SE. n is the number of rats.

*Different from normoxia (ANOVA, $P < 0.05$).

Based on blinded interpretation, there were no differences in the chest X-rays of rats 24 h after treatment with hyperoxia, saline, or LPS as compared with those of normoxia rats (not shown).

Lung wet/dry weight ratios and filtration coefficients

Rat exposure to hyperoxia for 24 h had no effect on left lobe wet weight/body weight ratio or wet-to-dry weight ratio as compared with those for lungs of normoxia rats (Table 3). In contrast, rat exposure to hyperoxia for 48 h increased left lobe wet weight/body weight ratio by 31% ($P < 0.001$) compared with that of normoxia rats (Table 1). The wet-to-dry weight ratio in this group was not different from that of normoxia rats. For LPS-treated rats, left lobe wet weight/body weight ratio increased by 44% ($P < 0.001$) 24 h later as compared with that of saline-treated rats. However 3 days after LPS treatment, left lobe wet weight/body weight ratio was back to near values of saline-treated rats (Table 3). LPS treatment had no effect on lung wet-to-dry weight ratio (Table 3). The lung vascular endothelial filtration coefficients (K_f) 24 h after hyperoxia, IT saline, or LPS were not different from that for normoxia lungs (Table 3). However, rat exposure to hyperoxia for 48 h increased K_f by more than $\sim 200\%$ as compared with that for normoxia lungs (Table 3)

Table 3: Lung weights and vascular endothelial filtration coefficient (K_f)

	Left lobe wet weight/body weight (mg/g)	Left lobe wet/dry ratio	K_f (mL/min/cmH ₂ O/g dry lung wt)
Normoxia	1.22 \pm 0.03; n = 8	5.22 \pm 0.09; n = 8	0.0275 \pm 0.0024; n = 6
24-h hyperoxia	1.21 \pm 0.04; n = 6	4.77 \pm 0.08; n = 6	0.0241 \pm 0.0068; n = 6
48-h hyperoxia	1.60 \pm 0.08*; n = 16	5.70 \pm 0.15; n = 16	0.0860 \pm 0.0129*; n = 6
24-h saline	1.24 \pm 0.04; n = 5	4.99 \pm 0.15; n = 5	0.0324 \pm 0.0056; n = 5
24-h LPS	1.79 \pm 0.10 [†] ; n = 6	5.14 \pm 0.05; n = 6	0.0192 \pm 0.0021; n = 5
3-day LPS	1.45 \pm 0.10; n = 4	4.86 \pm 0.05; n = 4	NA
7-day LPS	1.44 \pm 0.06; n = 3	5.36 \pm 0.11; n = 3	NA

Values are mean \pm SEM. n is the number of rats. One-way ANOVA on ranks followed by Tukey range test ($P < 0.05$) was used to evaluate differences among means of the groups.

*Significantly different from normoxia.

[†]Different from saline.

Histology and BAL

Figure 2 depicts representative H&E stained lung images of normoxia rats and of rats 24 h after hyperoxia exposure, IT saline, or IT LPS. Images from normoxia rats show the lacey architecture of normal lungs with very thin alveolar capillary membranes to facilitate gas exchange. Scores of inflammation were not different in lungs from normoxia and hyperoxia rats with respect to inflammatory changes (H&E, Fig. 2 and Table 4) or number of MPO positive cells (Fig. 3, Table 5). Lungs from rats treated with LPS exhibited mild inflammatory changes and an increase in the number of MPO positive cells as compared with those of normoxia rats (see Figs. 2, 3 and Tables 4, 5).

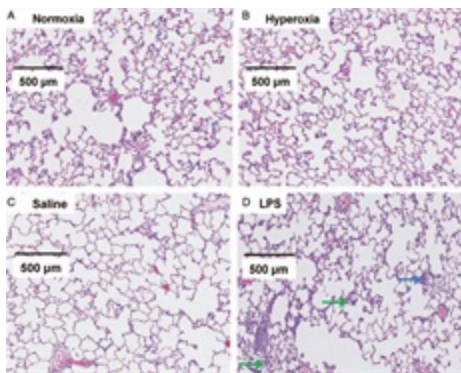

Fig. 2: Representative images of normoxia (A), 24-h hyperoxia (B), 24-h saline (C), and 24-h LPS (D) H&E stained lung slices. No histological differences were evident in sections from hyperoxia rats. In contrast, many, though not all, sections from rats treated with LPS exhibited scattered inflammatory infiltrates in the interstitium (blue arrow) or alveolar spaces (green arrow). H&E indicates Hematoxylin & Eosin; LPS, lipopolysaccharide.

Table 4: H&E inflammation analysis

Group	Median	25%	75%	$P < 0.05$ vs, normoxia	$P < 0.05$ vs. saline
Normoxia (n=5)	0	0	0	-	No
24-h hyperoxia (n=5)	0	0	0	No	No
24-h saline (n=4)	0.3	0.2	0.6	No	-
24-h LPS (n=5)	0.9	0.5	1.4	Yes	No

Inflammatory changes were scored on a 0–3 scale (21): 0 indicates no inflammation; 1, mild perivascular or peribronchiolar inflammatory infiltrates; 2, moderate mixed inflammatory infiltrates throughout the lung; 3, severe infiltration of mixed inflammatory cells. n is the number of rats. Images were scored independently by two investigators blinded to the treatment groups and compared by ANOVA on ranks.

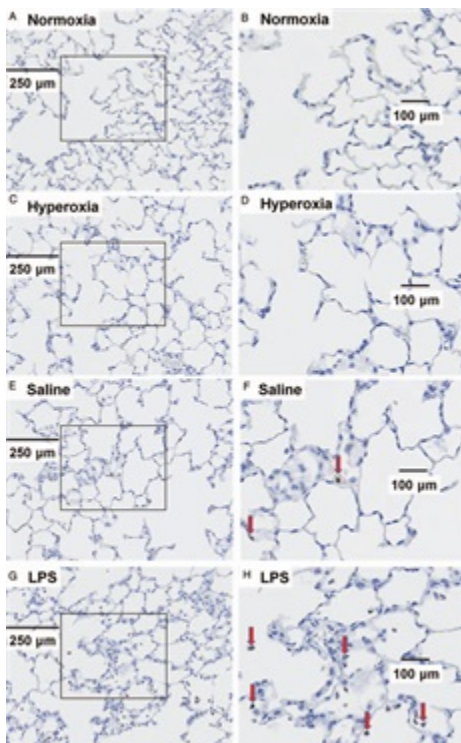

Fig. 3: Representative sections of normoxia (A), 24-h hyperoxia (C), 24-h saline (E), and 24-h LPS (G) lungs stained with myeloperoxidase (MPO) to identify inflammatory cells. (B, D, F, and H) are enlarged images from the areas demarcated by squares in (A, C, E, and F, respectively) to more clearly demonstrate the brown MPO staining in the cytoplasm of inflammatory cells. The red arrows identify MPO-positive cells.

Table 5: Myeloperoxidase (MPO) analysis

Group (n)	Median	25%	75%	<i>P</i> < 0.05 vs. normoxia	<i>P</i> < 0.05 vs. saline
Normoxia (n=5)	0	0	0	-	No
24-h hyperoxia (n=5)	0	0	0	No	No
24-h saline (n=4)	1.9	0.6	4.4	No	-
24-h LPS (n=5)	9.6	3.1	20.0	Yes	No

Numbers of MPO-positive cells per field were counted by reviewers blinded to the treatment group and compared by ANOVA on ranks. n is the number of rats. Images from LPS-treated rats exhibited more MPO cells than normoxia rats, consistent with neutrophil infiltration.

Protein concentrations in BAL from cohorts of rats that received IT saline and 24 h hyperoxia were not different from those of normoxia (Table 6). Protein concentrations in BAL from rats 24 h after LPS treatment were higher than those of the other three groups.

Table 6: BAL protein, cell counts, and cell types

	Normoxia	24-h hyperoxia	24-hs saline	24-h LPS
Protein (mean ± SEM, mg/mL)	0.73 ± 0.04 n = 5	0.68 ± 0.10 n = 5	0.78 ± 0.02 n = 4	1.24 ± 0.09 ^{*,†} ; n = 7
Cell count (×10 ⁴ in collected BAL fluid (mean ± SEM)	99 ± 25; n = 5	90 ± 20; n = 5	334 ± 33 [*] ; n = 4	3301 ± 1178 ^{*,†} ; n = 7
Differential (mean + SEM%)				
Macrophages	80.0 ± 3.6; n = 5	70.2 ± 6.0; n = 5	48.4 ± 7.1 [*] ; n = 4	7.7 ± 2.2 ^{*,†} ; n = 4
Neutrophils	5.3 ± 2.1; n = 5	8.3 ± 1.3; n = 5	37.6 ± 7.9 [*] ; n = 4	89.7 ± 1.4 ^{*,†} ; n=4
Lymphocytes	11.3 ± 5.3; n = 5	15.1 ± 2.3; n = 5	8.1 ± 2.3; n = 4	1.5 ± 0.3 [*] ; n = 4
Others	3.3 ± 1.1; n = 5	6.5 ± 3.2; n = 5	5.9 ± 1.5; n = 4	1.0 ± 0.7 [†] ; n=4

n is the number of rats. One-way ANOVA or one-way ANOVA on ranks followed by Tukey range test (*P* < 0.05) was used to evaluate differences among normoxia, saline, and LPS groups.

*Different from normoxia.

†Different from saline.

Total cell counts in BAL were identical in normoxia and 24-h hyperoxia cohorts (Table 6). IT saline increased the total cell counts over that of normoxia rats by a factor of ~3, whereas the cell counts increased by a factor of ~30 in BAL from rats 24 h after LPS treatment (*P* < 0.05 saline vs. LPS). Differential macrophage, polymorphonuclear neutrophil (PMN), lymphocyte, and other cell counts (mostly epithelial and unidentifiable cells) in normoxia and hyperoxia cohorts were not different. IT saline increased PMN percentages over that of normoxia rats. BAL from 24-h LPS rats had ~90% PMNs with the percentage (but not total numbers) of macrophages commensurately less than those of the other three cohorts.

HMPAO imaging results

Figure 4 shows representative HMPAO images at steady state obtained from a normoxia rat (A), and from rats 24 h after either hyperoxia (B), IT saline (C) or IT LPS (D), where the lung and background ROIs are outlined. Increased HMPAO lung uptake is evident in the lung region of both the hyperoxia and LPS-treated rats.

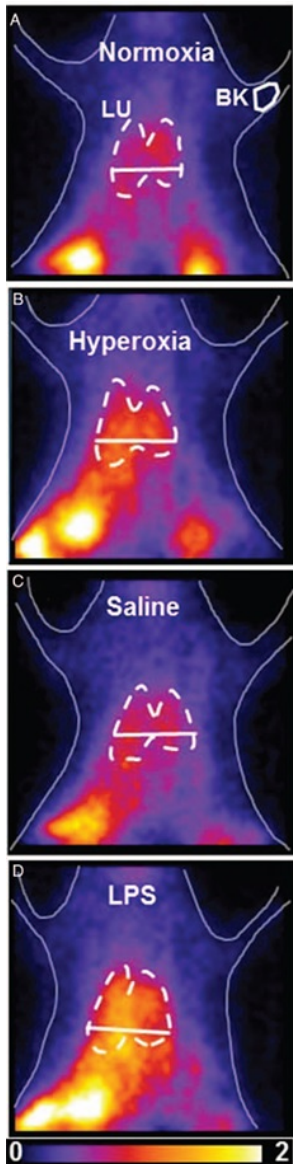

Fig. 4: Planar images of ^{99m}Tc -HMPAO distribution in a normoxia (A), 24-h hyperoxia (B), 24-h saline (C), and 24-h LPS (D) rat 20 min after HMPAO injection (pre-DEM). Lung (LU) ROI is determined from the MAA image with the solid horizontal lower boundary used to avoid liver contribution, and background (BK) ROIs from upper forelimb. DEM indicates diethyl maleate; LPS, lipopolysaccharide; ROI, region of interest.

Figure 5 shows the time course of the lung uptake (the ratio of lung-to-background signal at steady state) of HMPAO for the two injury models. For rats exposed to hyperoxia, HMPAO lung uptake increased by 134% and 172% after 24 and 48 h of exposure, respectively. For LPS-treated rats, HMPAO lung uptake 24 h later was 188% higher than that in IT saline rats. Relative to IT saline, the increase in

HMPAO lung uptake was significantly lower at 3 days (84%) and 7 days (53%) after LPS treatment. In saline-treated rats, HMPAO lung uptake was not different from that in normoxia rats, indicating that the LPS treatment, and not vehicle (saline) or anesthesia during the LPS instillation procedure, was responsible for increased HMPAO lung uptake.

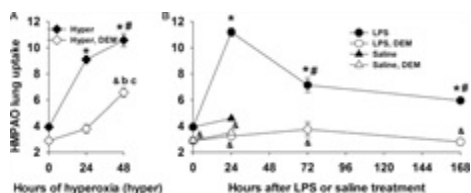

Fig. 5: A, ^{99m}Tc -HMPAO lung uptake in normoxia ($n = 8$), 24-h hyperoxia ($n = 6$), and 48-h hyperoxia ($n = 5$) rats before (closed symbols) and after (open symbols) treatment with DEM. *Different from normoxia pre DEM; #different from 24-h hyperoxia pre DEM; &different from pre DEM for a given group of rats; ^b different from normoxia post DEM; ^c different from 24-h hyperoxia post DEM. B, ^{99m}Tc -HMPAO lung uptake in normoxia ($n = 8$), 24-h saline ($n = 5$) and LPS ($n = 6$), 72-h LPS ($n = 4$), and 168-h LPS ($n = 4$) rats before (closed symbols) and after (open symbols) treatment with DEM. Values are mean \pm SEM. *Different from normoxia pre DEM; #different from 24-h LPS pre DEM; &different from pre DEM for a given group of rats. One-way ANOVA followed by Tukey range test ($P < 0.05$) was used to evaluate differences among the three groups for (A) and among means of the five groups for (B). Paired t test ($P < 0.05$) was used to evaluate difference pre and post DEM for a given group.

We investigated the role of GSH in HMPAO lung uptake by imaging rats before and after treatment with the GSH-depleting agent DEM¹⁴. In all groups, DEM treatment resulted in significantly reduced HMPAO uptake (Fig. 5, open vs. closed symbols) suggesting the role of GSH in the uptake of HMPAO. For rats exposed to hyperoxia for 24 h, the enhanced HMPAO lung uptake was mostly DEM sensitive. On the other hand, for rats exposed to hyperoxia for 48 h, only ~50% of the measured increase in HMPAO lung uptake was DEM sensitive. Almost all of the increase in HMPAO lung uptake in LPS-treated rats at 24 h, 3 days, and 7 days was DEM sensitive.

Table 7 shows the results of the glutathione assays indicating that rat exposure to hyperoxia increased lung tissue GSH content after 24 h (17%) of exposure as compared with lungs of normoxia rats. For LPS-treated rats, lung tissue GSH content increased at 24 h (26%), but not at 7 days after treatment as compared with that in lungs of IT saline alone. Lung GSH content of saline-treated rats was not different from that of normoxia rats, indicating that the LPS treatment, and not vehicle (saline) or anesthesia during the LPS instillation procedure, was responsible for the increase 24 h after treatment. The GSH/GSSG ratios in hyperoxia and LPS lungs were not different from those in normoxia lungs. However, the GSH/GSSG ratios for 24-h LPS lungs were significantly higher than that for IT saline lungs ($P < 0.05$). Figure 6 shows that there is a strong correlation between GSH tissue content measured from lung tissue assay and *in vivo* HMPAO lung uptake determined from imaging.

Table 7: Reduced (GSH) and oxidized (GSSG) glutathione content of lung homogenate

	GSH (fraction of normoxia)	GSH/GSSG
Normoxia ($n = 7$)	1.00	20.0 \pm 3.5
24-h hyperoxia ($n = 6$)	1.17 \pm 0.03*	23.6 \pm 1.9
24-h saline ($n = 4$)	1.04 \pm 0.02	12.7 \pm 1.1

24-h LPS (n = 6)	1.26 ± 0.02 ^{*,†}	36.9 ± 7.4 [†]
7-day LPS (n = 3)	1.00 ± 0.01	10.8 ± 1.1

Values are mean ± SEM. n is the number of rats. One-way ANOVA on ranks followed by Tukey range test (P < 0.05) was used to evaluate differences among means of the five groups.

^{*}Significantly different from normoxia.

[†]Different from saline. GSH concentration for normoxia lungs was 7.81 ± 0.63 (SEM, n = 7) mmol/g dry wt.

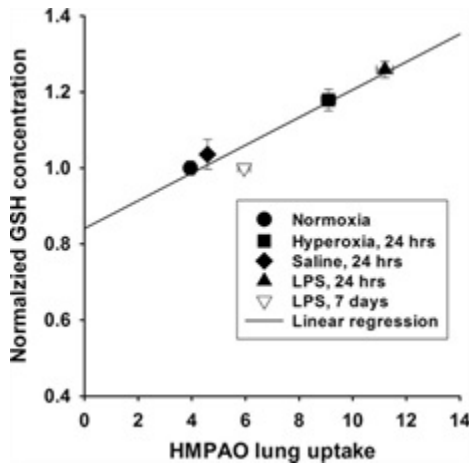

Fig. 6: Correlation between ^{99m}Tc-HMPAO lung uptake (Figure 5) and lung tissue GSH content (as fraction of normoxia, Table 7). Values are mean ± SEM. Solid line is linear model fit ($r^2 = 0.92$, Pearson Product Moment Correlation test, $P = 0.01$). GSH indicates glutathione.

DISCUSSION AND CONCLUSIONS

The results of this study demonstrate for the first time a large increase in ^{99m}Tc-HMPAO lung uptake in the absence of clinically relevant lung injury 24 h after hyperoxia-induced ALI or following treatment with a low dose of LPS (Table 8). Moreover, we demonstrated the ability of HMPAO lung uptake to track the progression of hyperoxia-induced ALI and the reversibility of LPS-induced ALI (Figs. 1 and 5).

Table 8: Summary of changes in clinically relevant indices of lung function and HMPAO lung uptake in rats 24 h after treatment with hyperoxia, saline, or LPS as compared with normoxia rats

	BR	HR	Pulse Ox	Thoracic X-ray	BW	BAL protein	BAL cell count	HMPAO Lung uptake
24-hyperoxia	-10%	NS	NS	NS	+1.9%	NS	NS	+135%
24-h saline	NS	NS	NS	NS	NS	NS	+300%	NS
24-h LPS	+40%	NS	NS	NS	-6.2%	+70%	+3,000%	+188%

% change from normoxia.

BAL indicates bronchoalveolar lavage; HR, heart rate; NS, not significant.

Our choice of injury models and time points was motivated by our long-term goal of developing a means for early clinical detection and monitoring of ALI in individual patients, and by the objectives of this paper which are key first steps toward this goal. Hyperoxia was selected as an injury model because sustained exposure to high fractions of oxygen causes ARDS in and of itself, and it is an

essential therapy for hosts with hypoxemia from any cause ⁽⁴⁾. For rats exposed to hyperoxia for 24 h, the increase in ^{99m}Tc-HMPAO lung uptake occurred well prior to functional, morphometric, or histologic changes known to occur with sustained exposure to hyperoxia based upon heart rate (HR), oxygen saturation, plain films of the chest, BAL protein, cell counts, and differentials (Figs. 1–3, Tables 1–6). A larger increase in HMPAO lung uptake was measured for rats exposed to hyperoxia for 48 h (Fig. 5), consistent with the potential of HMPAO lung uptake to track the severity of lung injury, which for this model is related to the exposure period (Fig. 1, Tables 1 and 3) ⁽⁴⁾.

Previously, we evaluated the lung uptake of HMPAO in rats exposed to sublethal 60% O₂ or 85% O₂^(9, 14). Figure 7 shows HMPAO lung uptake as a function of O₂ concentration. For 60% and 85% O₂, HMPAO uptake was greatest at 7 days of exposure and was 50% and 74% higher than the uptake in normoxia rats, respectively, and significantly lower than the uptake in rats exposed to >95% O₂ for 24 h.

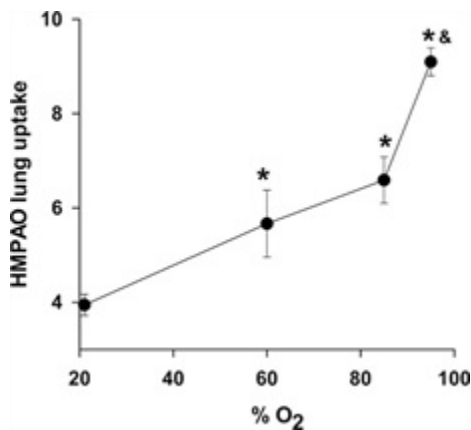

Fig. 7: ^{99m}Tc-HMPAO lung uptake in normoxia rats (n = 8), and in rats exposed to 60% O₂ for 7 days (n = 4) (14), 85% O₂ for 7 days (n = 5) (9), or >95% O₂ for 24 h (n = 6). *Different from normoxia; &different from 7-day 60% O₂ and 7-day 85% O₂ (one-way ANOVA followed by Tukey range test, P <0.05).

Though the pathophysiologic features of clinical sepsis vary depending on underlying conditions and source of infection, we selected a model and time frame to mimic patients presenting with preclinical septic lung dysfunction ⁽²²⁾. In particular, the low 1 mg/kg LPS dose and IT administration were chosen to result in limited and reversible lung injury and minimal systemic manifestations. This model allowed us to evaluate the utility of HMPAO lung uptake not only for preclinical detection of lung injury, but also, as stated above, for tracking the reversibility of the injury (Fig. 5). Common findings of LPS injury include lung influx of neutrophils ^(5, 23, 24), bronchoalveolar lavage fluid with increased protein and neutrophils ^(5, 23), decreased lung compliance ⁽¹²⁾, and decreased oxygenation with high doses of LPS ⁽²⁴⁾, some of which we have corroborated here (Table 6). Several authors reported increased lung wet-to-dry weight ratio 24 h after endotoxin ^(23, 24), which was not the case in the present study (Table 1). The 44% increase in left lobe wet weight/body weight ratio 24 h after LPS treatment may be expected to contribute to decreased compliance and tachypnea. Neutrophil influx (Table 6) and inflammatory changes likely account for much of the increase in lung wet weight and increased MPO we observed at 24 h (Table 5). The fact that we did not see an increase in lung wet-to-dry weight ratio may reflect the low dose or lot of LPS we used, rat strain, or other factors, but is consistent with the absence of increased permeability as quantified by K_f (Table 3). Rats followed beyond 24 h exhibited spontaneous recovery by 3 days in functional endpoints perturbed by LPS which included reversal of body weight

loss, tachypnea, and lung wet weight (Fig. 1, Tables 2 and 3), again consistent with limited data from other investigators on low-dose IT LPS in Sprague Dawley rats and a minimal injury model^(5, 6).

For LPS-treated rats, ^{99m}Tc-HMPAO lung uptake identifies both the injury and recovery phases of this model (Figs. 1 and 5). The lung uptake was highest at 24 h after LPS treatment (injury phase) and decreased toward normoxia levels during the recovery phase (days 3–7). The increase in HMPAO lung uptake at 24 h occurred simultaneously with histological evidence of mild inflammatory changes and increase in lung wet weight consistent with LPS-induced inflammatory cell infiltration, modest and transient tachypnea and decrease in body weight, increase in BAL protein and cell counts, but no clinical evidence of distress (normal heart rate, oxygen saturation, thoracic X-ray, posture, grooming, activity, color, skin turgor) or increase in microvascular permeability (K_f) (Table 1).

We monitored heart rate, oxygen saturation, thoracic X-ray, and respiratory rates (RR) in our rats because they serve as noninvasive indicators of lung function and are routinely measured clinically. Only RR was significantly altered 24 h after LPS (+40%) or hyperoxia (–10%) treatment (Table 8). The ~40% increase in RR observed 24 h after LPS treatment is consistent with the weight loss and decreased food and water intake which reversed in the following 2 days. However, the modest nature of this injury is supported by the relatively limited degree of tachypnea. For comparison with other injuries, rats with radiation pneumonitis after 15 Gy to the thorax increased their respiratory rates to ~200% of baseline⁽¹⁸⁾. Also, in a clinical setting an increase in respiratory rate from 12 to 17 (roughly 40%) may be considered to still fall within the range of normal. Exposure to hyperoxia for 24 h, on the other hand, resulted in a modest, but significant decrease (~10%) in RR. This result is in line with the decrease (29%) in RR reported by Torbati and Reilly⁽²⁵⁾. They speculated that this hyperoxia-induced decrease in RR could be due to modulation in afferent inputs from lung stretch receptors or peripheral/central chemoreceptors⁽²⁵⁾. Table 8 shows that clinically relevant measures of lung function/injury were either not altered or differentially altered early in the development of hyperoxia and LPS-induced lung injury. On the other hand, HMPAO lung uptake was substantially higher early in the development of both hyperoxia and LPS-induced lung injury, suggesting the potential utility of HMPAO for early detection of ALI, i.e., prior to evidence of clinical respiratory distress.

For LPS-treated rats, we found that almost all of the increase in HMPAO lung uptake at 24 h, 3 days, and 7 days was DEM sensitive (Fig. 5), i.e., HMPAO lung uptake following DEM treatment was nearly the same as HMPAO uptake in normoxia and saline-treated rats. For rats exposed to hyperoxia, the enhanced uptake of HMPAO after 24 h of exposure was also DEM sensitive (Fig. 5). However, ~50% of the increase in uptake after 48 h of exposure was DEM insensitive. Since DEM is a known glutathione depletor, there is strong evidence from this study and others⁽¹⁴⁾ that a large portion of the increased lung uptake of HMPAO in these two injury models is GSH dependent. The increase in the reduced (GSH) glutathione content of lung homogenate (+18% for 24-h hyperoxia and +26% for 24-h LPS compared with normoxia) is lower than the ~130% to 190% increase in HMPAO lung uptake measured from the *in vivo* images and the ~600% to 900% increase in the DEM-sensitive portion of the HMPAO lung uptake. One explanation for this difference could be the fact that the GSH content reported in this study is the average GSH content of all lung cells and alveolar fluid. Although the results of this study do not provide information regarding the specific types of lung cells contributing to the lung uptake and retention of HMPAO, previous studies have suggested that its retention is predominantly

attributable to endothelial cells ^(26, 27), which account for ~50% of lung cells and are in direct contact with blood ⁽⁴⁾. Other studies have also demonstrated that different cell types have different GSH content, and oxidant stress has different effects on the GSH content of these cells ^(28, 29). For instance, Deneke et al. ⁽²⁸⁾ demonstrated that exposure of endothelial cells to hyperoxia (85% O₂ for 48 h) increased GSH content by 85%. On the other hand, neutrophil GSH content is not sensitive to oxidant injury ⁽²⁹⁾, an important consideration in our studies given the neutrophilic influx in LPS-evoked injury. Thus, depending on the GSH content of the various lung cells and how the GSH content of these cells changes in response to exposure to hyperoxia or treatment with LPS, the GSH content in lung homogenate measured in this study may overestimate or underestimate the effect of hyperoxia or LPS on the GSH content of pulmonary capillary endothelial cells.

Other factors that could account for the enhanced HMPAO lung uptake in hyperoxia and LPS-treated rats include reduced thioredoxin ⁽³⁰⁾, mitochondrial and/or cytosolic redox status, and/or capillary endothelial permeability ^(14, 31). The pulmonary endothelial filtration coefficient (K_f) did not increase 24 h following treatment with hyperoxia or LPS demonstrating that capillary endothelial permeability was unchanged in either model at that time point (Table 3). Thus, the enhanced HMPAO lung uptake observed with these cohorts of rats cannot be attributed directly to increased diffusion of HMPAO across the capillary endothelial barrier. For 48-h hyperoxia, ~50% of the enhanced HMPAO lung uptake was DEM insensitive. This component of the enhanced HMPAO uptake could be due to the increased capillary endothelial permeability as measured by pulmonary endothelial filtration coefficient (K_f) (Table 3) or altered mitochondrial redox state. Previously, we demonstrated that rat exposure to >95% O₂ for 48 h decreased lung tissue mitochondrial complex I and II activities and altered mitochondrial redox state ⁽³²⁾.

Reduced thioredoxin is an effective reductant of disulfides in proteins and peptides such as GSSG and peroxiredoxins, which catalyze the reduction of H₂O₂ using reduced thioredoxin as the electron donor ⁽³⁰⁾. Thus, reduced thioredoxin could contribute to the DEM-sensitive component of HMPAO lung tissue retention through its effect on GSSG and H₂O₂. As such, an increase in the reduced thioredoxin content could also contribute to the difference between the effect of rat exposure on hyperoxia or treatment with LPS on GSH and the DEM-sensitive fraction of the lung retention of HMPAO discussed above. Additional studies would be needed to evaluate the effect of these insults on the lung thioredoxin system ^(30, 33).

This study suggests the potential utility of ^{99m}Tc-HMPAO, which is in common clinical use, as marker of early ALI under conditions lacking overt clinical evidence of lung injury, and for tracking the progression or reversibility of the injury. Previous studies have reported increased HMPAO lung uptake in subclinical lung injury due to chemotherapy, radiation injury, and inhalation injuries ^(26, 27, 34, 35), but not within the time frame of 24 h. Though much work remains before these observations are ready for clinical application, biomarkers to identify patients at risk of ALI are particularly desirable. These markers could permit identification and intervention in patients at increased risk for ALI or ARDS at a phase in these disorders when interventions are most effective, prior to the development of hypoxemia, tachypnea, or hypotension. Because HMPAO uptake may track disease severity, it could also be useful for following individual patients over time: those with continuously rising HMPAO uptake

might stratify into a group with worsening lung injury whereas those who peak and fall may be on a path to resolution.

Beyond antibiotics, patients at risk for ALI are strong candidates for strategies including limited blood transfusions (to avoid transfusion related lung injury), closer clinical observation (such as in an intermediate care unit), limitation of inhaled oxygen fractions to levels needed to support vital organ function, but not more, and strict attention to intake and output measurements to limit fluid retention and pulmonary edema while preserving vital perfusion to kidneys, brain, and other organs. These interventions are not universally implemented because of risk to benefit ratios in the larger population of persons receiving enhanced fractions of oxygen or who are septic. However with identification of those who have increased probability of disease progression, the risks of the strategies listed above may be acceptable compared with the risks of progressive ARDS and end organ failure.

Acknowledgments

The authors thank Ying Gao for her help with LPS administration and tissue assays and Tracy Gasperetti for measuring the breathing rates, food consumption, and body weights.

REFERENCES

1. Matthay MA, Zemans RL. The acute respiratory distress syndrome: pathogenesis and treatment. *Annu Rev Pathol* 2011; 6:147–163.
2. Gajic O, Dara SI, Mendez JL, Adesanya AO, Festic E, Caples SM, Rana R, St Sauver JL, Lymp JF, Afessa B, et al. Ventilator-associated lung injury in patients without acute lung injury at the onset of mechanical ventilation. *Crit Care Med* 2004; 32:1817–1824.
3. Reiss LK, Uhlig U, Uhlig S. Models and mechanisms of acute lung injury caused by direct insults. *Eur J Cell Biol* 2012; 91:590–601.
4. Crapo JD, Barry BE, Foscue HA, Shelburne J. Structural and biochemical changes in rat lungs occurring during exposures to lethal and adaptive doses of oxygen. *Am Rev Respir Dis* 1980; 122:123–143.
5. van Helden HP, Kuijpers WC, Steenvoorden D, Go C, Bruijnzeel PL, van Eijk M, Haagsman HP. Intratracheal aerosolization of endotoxin (LPS) in the rat: a comprehensive animal model to study adult (acute) respiratory distress syndrome. *Exp Lung Res* 1997; 23:297–316.
6. Liu F, Li W, Pauluhn J, Trubel H, Wang C. Lipopolysaccharide-induced acute lung injury in rats: comparative assessment of intratracheal instillation and aerosol inhalation. *Toxicology* 2013; 304:158–166.
7. Bannerman DD, Goldblum SE. Mechanisms of bacterial lipopolysaccharide-induced endothelial apoptosis. *Am J Physiol Lung Cell Mol Physiol* 2003; 284:L899–914.
8. Audi SH, Jacobs ER, Zhao M, Roerig DL, Haworth ST, Clough AV. In vivo detection of hyperoxia-induced pulmonary endothelial cell death using (99m)Tc-duramycin. *Nucl Med Biol* 2015; 42:46–52.
9. Clough AV, Audi SH, Haworth ST, Roerig DL. Differential lung uptake of 99mTc-hexamethylpropyleneamine oxime and 99mTc-duramycin in the chronic hyperoxia rat model. *J Nucl Med* 2012; 53:1984–1991.

10. Sanders AP, Baylin GJ. A common denominator in the etiology of adult respiratory distress syndrome. *Med Hypotheses* 1980; 6:951–965.
11. Merker MP, Audi SH, Lindemer BJ, Krenz GS, Bongard RD. Role of mitochondrial electron transport complex I in coenzyme Q1 reduction by intact pulmonary arterial endothelial cells and the effect of hyperoxia. *Am J Physiol Lung Cell Mol Physiol* 2007; 293:L809–819.
12. da Cunha MJ, da Cunha AA, Scherer EB, Machado FR, Loureiro SO, Jaenisch RB, Guma F, Lago PD, Wyse AT. Experimental lung injury promotes alterations in energy metabolism and respiratory mechanics in the lungs of rats: prevention by exercise. *Mol Cell Biochem* 2014; 389:229–238.
13. Pacht ER, Timerman AP, Lykens MG, Merola AJ. Deficiency of alveolar fluid glutathione in patients with sepsis and the adult respiratory distress syndrome. *Chest* 1991; 100:1397–1403.
14. Audi SH, Roerig DL, Haworth ST, Clough AV. Role of glutathione in lung retention of 99mTc-hexamethylpropyleneamine oxime in two unique rat Models of hyperoxic lung injury. *J Appl Physiol* 2012; 113:658–665.
15. Neirinckx RD, Burke JF, Harrison RC, Forster AM, Andersen AR, Lassen NA. The retention mechanism of technetium-99m-HM-PAO: intracellular reaction with glutathione. *J Cereb Blood Flow Metab* 1988; 8:S4–12.
16. Herasevich V, Yilmaz M, Khan H, Hubmayr RD, Gajic O. Validation of an electronic surveillance system for acute lung injury. *Intensive Care Med* 2009; 35:1018–1023.
17. Fu PK, Wu CL, Tsai TH, Hsieh CL. Anti-inflammatory and anticoagulative effects of paeonol on LPS-induced acute lung injury in rats. *Evid Based Complement Alternat Med* 2012; 2012:837513–837525.
18. Medhora M, Gao F, Glisch C, Narayanan J, Sharma A, Harmann LM, Lawlor MW, Snyder LA, Fish BL, Down JD, et al. Whole-thorax irradiation induces hypoxic respiratory failure, pleural effusions and cardiac remodeling. *J Radiat Res* 2015; 56:248–260.
19. Szabo S, Ghosh SN, Fish BL, Bodiga S, Tomic R, Kumar G, Morrow NV, Moulder JE, Jacobs ER, Medhora M. Cellular inflammatory infiltrate in pneumonitis induced by a single moderate dose of thoracic x radiation in rats. *Radiat Res* 2010; 173:545–556.
20. Bongard RD, Yan K, Hoffmann RG, Audi SH, Zhang X, Lindemer BJ, Townsley MI, Merker MP. Depleted energy charge and increased pulmonary endothelial permeability induced by mitochondrial complex I inhibition are mitigated by coenzyme Q1 in the isolated perfused rat lung. *Free Radic Biol Med* 2013; 65:1455–1463.
21. Densmore JC, Jeziorczak PM, Clough AV, Pritchard KA Jr, Cummins B, Medhora M, Rao A, Jacobs ER. Rattus model utilizing selective pulmonary ischemia induces bronchiolitis obliterans organizing pneumonia. *Shock* 2013; 39:271–277.
22. Abraham E. Coagulation abnormalities in acute lung injury and sepsis. *Am J Respir Cell Mol Biol* 2000; 22:401–404.
23. Tong L, Bi J, Zhu X, Wang G, Liu J, Rong L, Wang Q, Xu N, Zhong M, Zhu D, et al. Keratinocyte growth factor-2 is protective in lipopolysaccharide-induced acute lung injury in rats. *Respir Physiol Neurobiol* 2014; 201:7–14.
24. Hou S, Ding H, Lv Q, Yin X, Song J, Landen NX, Fan H. Therapeutic effect of intravenous infusion of perfluorocarbon emulsion on LPS-induced acute lung injury in rats. *PLoS One* 2014; 9:e87826.
25. Torbati D, Reilly KJ. Effect of prolonged normobaric hyperoxia on regional cerebral metabolic rate for glucose in conscious rats. *Brain Res* 1988; 459:187–191.

26. Kuo SJ, Yang KT, Chen DR. Objective and noninvasive detection of sub-clinical lung injury in breast cancer patients after radiotherapy. *Eur J Surg Oncol* 2005; 31:954–957.
27. Suga K, Uchisako H, Nishigauchi K, Shimizu K, Kume N, Yamada N, Nakanishi T. Technetium-99m-HMPAO as a marker of chemical and irradiation lung injury: experimental and clinical investigations. *J Nucl Med* 1994; 35:1520–1527.
28. Deneke SM, Steiger V, Fanburg BL. Effect of hyperoxia on glutathione levels and glutamic acid uptake in endothelial cells. *J Appl Physiol* 1987; 63:1966–1971.
29. Durak H, Kilinc O, Ertay T, Ucan ES, Kargi A, Kaya GC, Sis B. Tc-99m-HMPAO uptake by bronchoalveolar cells. *Ann Nucl Med* 2003; 17:107–113.
30. Tipple TE, Welty SE, Nelin LD, Hansen JM, Rogers LK. Alterations of the thioredoxin system by hyperoxia: implications for alveolar development. *Am J Respir Cell Mol Biol* 2009; 41:612–619.
31. Lassen NA, Andersen AR, Friberg L, Paulson OB. The retention of [99mTc]-d,l-HM-PAO in the human brain after intracarotid bolus injection: a kinetic analysis. *J Cereb Blood Flow Metab* 1988; 8:S13–22.
32. Sepehr R, Audi SH, Staniszewski KS, Haworth ST, Jacobs ER, Ranji M. Novel Fluorometric Tool to Assess Mitochondrial Redox State of Isolated Perfused Rat Lungs after Exposure to Hyperoxia. *IEEE J Transl Eng Health Med* 2013; 1:1–24.
33. Sano H, Sata T, Nanri H, Ikeda M, Shigematsu A. Thioredoxin is associated with endotoxin tolerance in mice. *Crit Care Med* 2002; 30:190–194.
34. Hung CJ, Liu FY, Shaiu YC, Kao A, Lin CC, Lee CC. Assessing transient pulmonary injury induced by volatile anesthetics by increased lung uptake of technetium-99m hexamethylpropylene amine oxime. *Lung* 2003; 181:1–7.
35. Liu FY, Shian YC, Huang WT, Kao CH. Usefulness of technetium-99m hexamethylpropylene amine oxime lung scan to detect sub-clinical lung injury of patients with breast cancer after chemotherapy. *Anticancer Res* 2003; 23:3505–3507.

Keywords:

Acute lung injury, endotoxin, hyperoxia, lung imaging, SPECT