



12-2018

Bilateral carotid body tumors: a case report And review

Dr Asma

Bolan Medical Complex Hospital, Quetta

Pari Gul

Bolan Medical Complex Hospital, Quetta

Palwasha Gul

Bolan Medical Complex Hospital, Quetta

Follow this and additional works at: <https://ecommons.aku.edu/pjns>

 Part of the [Neurology Commons](#)

Recommended Citation

Asma, Dr; Gul, Pari; and Gul, Palwasha (2018) "Bilateral carotid body tumors: a case report And review," *Pakistan Journal of Neurological Sciences (PJNS)*: Vol. 13 : Iss. 4 , Article 7.

Available at: <https://ecommons.aku.edu/pjns/vol13/iss4/7>

BILATERAL CAROTID BODY TUMORS: A CASE REPORT AND REVIEW

Dr Asma¹ | Dr Pari Gul² | Dr Palwasha Gul³

¹Lady medical officer, Radiology Deptt: BMCH, Quetta,

²Assistant Professor, Radiology deptt: BMCH, Quetta,

³Senior Registrar, Radiology Deptt: BMCH, Quetta,

Correspondence to: Dr Palwasha Gul, MBBS, FCPS, EDiR, Senior Registrar, Radiology Deptt: BMCH, Quetta, Email: gul_j123@yahoo.com,
Date of submission: August 12, 2018 **Date of revision:** September 22, 2018 **Date of acceptance:** September 25, 2018

Abstract

Carotid body tumors (CBTs) also known as chemodectomas are a type of paragangliomas which originate from the carotid body. Carotid body tumors present as a palpable mass in anterolateral aspect of the neck causing splaying of the external carotid artery (ECA) and internal carotid artery (ICA). Bilateral carotid body tumors are uncommon with a reported incidence of 5 - 10%. CBTs are commonly seen in 4th to 5th decades with female predilection. We report a case of 16 years old boy with bilateral carotid body tumors.

Key Words:

carotid body tumor, paraganglioma, bilateral.

Introduction:

Carotid body tumor is an extra adrenal paraganglioma that may also be termed as chemodectoma. CBT originate from the neural crest tissue in the carotid bifurcation. Usually, CBT is a solitary occurrence. These tumors release catecholamines although less common than with adrenal paraganglioma¹. Carotid body tumors occur frequently in adults averaging 45-50 years of age and are uncommon in young age. The majority of cases are considered to be benign, with only 10-20% demonstrating malignant potential. Familial forms accounts for 10% with bilateral tumors in 32% of cases. In sporadic cases bilateral tumors are detected in only 5% of patient². These are slow growing tumors, presenting as asymptomatic palpable masses in the anterior neck. However untreated cases may surround the ICA and ECA and subsequently involve the cranial nerves, skull base and show intra cranial extension. Functional carotid body tumors are rare.

Case Report:

A 16 years old boy was admitted to the department of ENT of Bolan Medical Complex hospital (BMCH) with bilateral palpable masses in upper neck since two years. There was no history of cardiac arrhythmias, hypertension, tremors or features of lower cranial nerve

paralysis. On examination there was palpable masses of approximately 3cm on right and 3.4cm on left. The masses were near the angle of mandible and were firm, non tender, pulsatile and could be moved from side to side (positive fontaine's sign). No bruit was present over these masses. Tough large in size dysphagia / hoarseness were absent. Vocal cord paralysis was excluded after laryngeal examination. No sign of hypoglossal neuropathy was seen. Few nodular swellings were also palpated in bilateral cervical regions and were suspected as being lymph nodes. Patient was advised Ultrasound neck and FNAC of these masses. Plan was of surgical resection after proper radiological investigations. USG done showed heterogeneously hypoechoic well defined lesion approximately measuring 2.9 x 3.2cm and 3.1 x 3.9 cm on right and left sides respectively. These were seen at the carotid bifurcation causing splaying of the ECA and ICA however no encasement or evidence of infiltration was noted. On color flow imaging these lesions were hypervascular with flow direction being predominately cephalad. Both tumors had low resistance flow. These masses were displacing the external carotid artery anteriorly and internal carotid artery posteriorly (fig 1). The left sided mass was relatively large, however the upper margin was not detected clearly due to the deep location of areas of the lesion. Few mildly enlarged cervical lymph nodes were seen. Based on sonographic findings likely

diagnosis of paraganglioma with differential of lymphoid masses were given.. The histopathologist did FNAC of the right sided enlarged lymph node which revealed chronic nonspecific lymphadenitis. . Contrast CT neck was advised by the ENT specialist. CT was done by primeaquilion 128 slice Toshiba which demonstrated well defined solid masses that showed avid homogeneous enhancement on right side with peripheral enhancement and central non enhancing necrotic areas on left (fig 2). These masses were seen at carotid bifurcation on both sides causing splaying of internal and external carotid artery giving a positive lyre sign (fig 3). Few prominent bilateral cervical lymph nodes were also seen. Final diagnosis of bilateral carotid body tumor was given and patient was further advised workup for multiple endocrine neoplasia (MEN II). ENT department referred the patient to Karachi for multi disciplinary approach and further management by the vascular surgery. 1 month later we got in contact with the vascular surgeon who told us that the patient underwent CE MRI neck in which cranial nerves (namely glossopharyngeal, vagus and hypoglossal nerves) could not be separately demarcated from the CBTs and involvement of these nerves by masses couldnt be commented upon with certainty. The vascular surgeon was of the opinion that treatment of bilateral CBT should focus on preservation of the quality of life rather than on cure of the disease. Patient was given two options either to perform a two staged surgery to remove the tumor however it wasnt possible without sacrificing the vagal nerve. In one step surgery there was risk of bilateral cranial nerve palsies and cerebrovascular complications. Second option was to observe tumor growth with serial imaging studies. Cases has been reported of 5 years of disease free progression. The patient opted for the observation and follow up of the tumors.

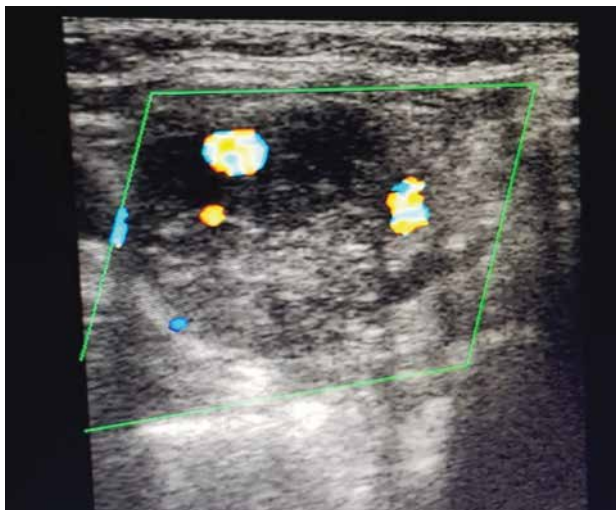

Fig1. Color doppler showing splaying of ICA and ECA

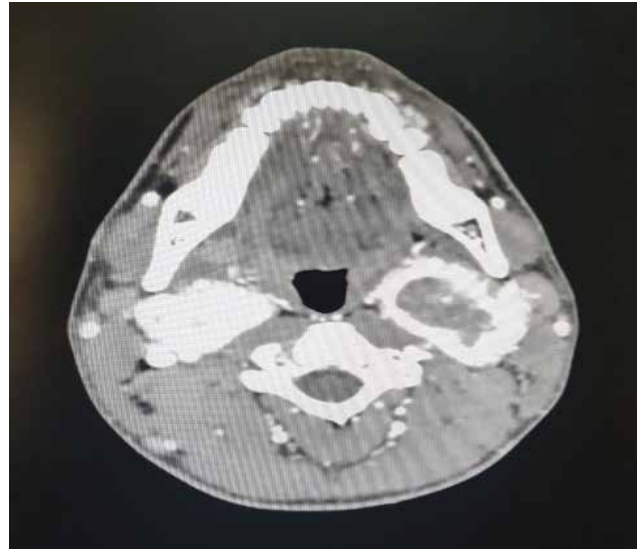

Fig2. axial CE CT showing bilateral carotid body tumors showing avid enhancement with central necrotic area in left sided tumor



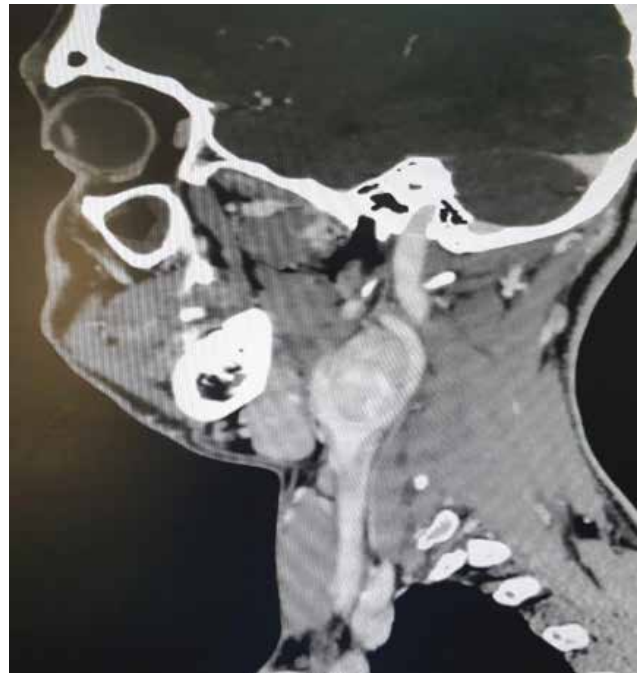

Fig3: CECT showing positive lyre sign

Discussion:

Carotid body tumors are type of extra adrenal paraganglioma. CBT are often diagnosed using the location, clinical symptoms and imaging findings of the tumor. The majority of CBTs are benign, however certain

lesions may demonstrate malignant inclinations.³

Radiological findings are important in diagnosing CBT. Usually conventional grey scale, color doppler ultrasound, CT and computed tomography angiography (CTA), MR and MRA, carotid conventional angiography (CA) are used.⁴ In our case grey scale USG, doppler USG and CT scan were used for the diagnosis of the tumors. An ultrasound is a rapid, convenient and non invasive measure that may be used to detect the margin, vascularity and invasion of a mass, and any regional lymph node⁵. Ultrasounds are more useful for screening familial cases and follow up procedures. The possible diagnosis of CBT may be anticipated when a solid mass is detected at the carotid bifurcation.

A Doppler analysis of the mass is useful to evaluate intratumor blood flow and is valuable in differentiating chemodectomas from other solid non hypervascular masses.² Doppler analysis may reveal the association between the tumors and carotid artery clearly. Doppler imaging is also sufficient for the primary diagnosis of CBT as it may reveal abundant blood flow, which is characterized as intense blush of the tumor⁵. Contrast ultrasonography may also aid the evaluation of the blood supply to the tumor⁶. Therefore ultrasound is a suitable technique for the identification of the CBT. However ultrasound is unable to differentiate whether the CBT is benign or malignant. The possibility of the malignant CBT may only be considered if significant vascular infiltration or regional lymph node invasion or distal metastasis are present. Ultrasound is also limited due to an inability to identify deeply located lesions⁷.

Cross sectional study best reveals the shape, size, margins, enhancement and extension of the tumor in the present case. In our case CE CT was done. MRI was suggested but was not done in BMCH due to the non availability of closed MRI and poor resolution of the open 0.3 T MRI which was the available option in our hospital.

On CT images, a carotid tumor is identified as a well defined solid mass with homogenous enhancement that is located within the carotid sheath. Larger tumors are frequently inhomogenous due to necrotic and hemorrhagic regions⁸. In our case the left sided carotid

body tumor was large in size and showed internal non enhancing necrotic centre however no evidence of any hemorrhagic component was noted on plain CT scan. The ECA is usually displaced anteromedially and the ICA is typically displaced posterolaterally⁹. In our case similar displacement of the ECA and ICA were also noted which strongly suggested bilateral CTB. These features were characteristically identified in the images of the present study however vascular invasion was not identified.

CT demonstrates a well defined solid mass that shows homogenous enhancement on intravenous contrast administration in the regions of carotid bifurcation on both side causing splaying of internal carotid artery (ICA) and external carotid artery (ECA)². The presence of uniform contrast enhancement and large feeding vessels helps it to differentiate it from lymph nodes and schwannomas. It is differentiated from the glomus vagal tumors, which is the paraganglioma of the vagus nerve by its relative location in the neck, with glomus vagal tumors arising slightly more cephalad and presenting as an intensely vascular, enhancing mass on CECT displacing the ICA and ECA anteriorly and internal jugular vein posteriorly. So after ruling out other differentials diagnosis of carotid body tumors was made in our case.

Among 89 patients with CBT, Shamblin et al report only one case in 12 years old child.¹ Shamblin et al mentioned three groups for future surgical cases based on attachment to the carotid vessels. Group one was minimally attached to the carotid vessels. Group 2 was moderately attached whereas group 3 are usually large and incarcerate the vessels. In our case shamblin type 2 was expected on left and shamblin type 1/2 on right. Dickinson et al reported only one case of young 14 years old girl¹⁰, complicated by XII nerve permanent paralysis out of 37 CBTs. Takutz et al found only one 12 years old boy having CBT in a large population of patients younger than 21 years. Regional prominent nodes were noted in the current case which however on FNAC revealed nonspecific lymphadenitis.

In conclusion bilateral carotid body tumors in young age is rare. Radiological investigations are non invasive techniques that may be used to diagnose and evaluate the extent of lesions.

References:

1. Shamblin WR, ReMine WH, Sheps SG, Harrison Jr EG. Carotid body tumor (chemodectoma): clinico-pathologic analysis of ninety cases. *The American Journal of Surgery*. 1971 Dec 1;122(6):732-9.
2. Dhiman DS, Sharma YP, Sarin NK. US and CT in carotid body tumor. *Indian Journal of Radiology and Imaging*. 2000 Jan 1;10(1):39.
3. Pacheco-Ojeda LA, Martínez-Viteri MA. Preoperative imaging diagnosis of carotid body tumors. *International surgery*. 2010;95(3):242-6.
4. Lee KY, Oh YW, Noh HJ, Lee YJ, Yong HS, Kang EY, Kim KA, Lee NJ. Extraadrenal paragangliomas of the body: imaging features. *American Journal of Roentgenology*. 2006 Aug;187(2):492-504.
5. Alkadhi H, Schuknecht B, Stoeckli S, Valavanis A. Evaluation of topography and vascularization of cervical paragangliomas by magnetic resonance imaging and color duplex sonography. *Neuroradiology*. 2002 Jan 1;44(1):83-90.
6. Arya S, Rao V, Juvekar S, Dcruz AK. Carotid body tumors: objective criteria to predict the Shamblin group on MR imaging. *American Journal of Neuroradiology*. 2008 Aug 1;29(7):1349-54.
7. Lustrin ES, Palestro C, Vaheesan K. Radiographic evaluation and assessment of paragangliomas. *Otolaryngologic Clinics of North America*. 2001 Oct 1;34(5):881-906.
8. Tong Y. Role of duplex ultrasound in the diagnosis and assessment of carotid body tumour: a literature review. *Intractable & rare diseases research*. 2012 Aug 31;1(3):129-33.
9. Giannoni MF, Irace L, Vicenzini E, Massa R, Gossetti B, Benedetti-Valentini F. Carotid body tumors: advantages of contrast ultrasound investigation. *Journal of Neuroimaging*. 2009 Oct;19(4):388-90.
10. Georgiadis GS, Lazarides MK, Tsalkidis A, Argyropoulou P, Giatromanolaki A. Carotid body tumor in a 13-year-old child: Case report and review of the literature. *Journal of vascular surgery*. 2008 Apr 1;47(4):874-80.

Conflict of interest: Author declares no conflict of interest.

Funding disclosure: Nil

Author's contribution:

Dr Asma; data collection, data analysis, manuscript writing, manuscript review

Pari Gul; data collection, data analysis, manuscript writing, manuscript review

Palwasha Gul; concept, data collection, data analysis, manuscript writing, manuscript review