



THE AGA KHAN UNIVERSITY

eCommons@AKU

Section of Pulmonary & Critical Care

Department of Medicine

February 2000

Disseminated bipolaris infection in an immunocompetent host: an atypical presentation

J A. Khan

Aga Khan University, javid.khan@aku.edu

S T. Hussain

Aga Khan University

S Hasan

Aga Khan University

P McEvoy

A Sarwari

Follow this and additional works at: https://ecommons.aku.edu/pakistan_fhs_mc_med_pulm_critcare



Part of the [Critical Care Commons](#), and the [Pulmonology Commons](#)

Recommended Citation

Khan, J. A., Hussain, S. T., Hasan, S., McEvoy, P., Sarwari, A. (2000). Disseminated bipolaris infection in an immunocompetent host: an atypical presentation. *Journal of Pakistan Medical Association*, 50(2), 68-71.

Available at: https://ecommons.aku.edu/pakistan_fhs_mc_med_pulm_critcare/85

Disseminated Bipolaris Infection in an Immunocompetent Host: An Atypical Presentation

Javaid A. Khan, Tahir Hussain, Sheema Hasan, Arif Sarwari (Department of Medicine, Aga Khan University Hospital, Karachi.)

Peter McEvoy (Armed Forces Insitutc of Pathology. Washington D.C.)

Introduction

Organisms of the genus *Bipolaris* are found in the soil and plant material. These fungi are known to be plant pathogens^{1,2} and infection may result from either inoculation or inhalation of the organism³⁻⁵. Infections due to this genus are probably more common than previously recognized⁶ and have been increasingly reported in apparently immunocompetent hosts⁷⁻¹⁰. Currently, they should be included in the differential diagnosis of disseminated fungal disease. Genus *Bipolaris* have been associated with central nervous system infections, sinusitis, keratitis, peritonitis associated with continuous ambulatory peritoneal dialysis, orbitopathy⁴ and allergic bronchopulmonary disease⁶. In addition to the ability of this genus to cause invasive as well as 'allergic' disease in humans, it is reported that a mycotoxin produced by *Bipolaris* may induce lung and liver adenomas in mice¹¹. We report a case of disseminated *Bipolaris* infection in a previously healthy and immunocompetent patient with infection including the lungs, liver and lymph nodes.

Case Report

An otherwise healthy 8-year-old girl, developed productive cough fever and weight loss for which she consulted a pulmonologist. Bilateral wheezes on chest examination were noted and laboratory investigations revealed a white blood cell count of $34.8 \times 10^9/L$ (eosinophils at 59%) and an ESR on 85 mm/hr. Filariasis was suspected and Diethyl carbamazine was prescribed, although her blood test for filaria was negative. After noting no improvement in the next few weeks she presented to the Aga Khan Hospital.

On physical examination, the patient was ill looking and cachectic. Her pulse rate was 100/min and blood pressure 110/70 mmHg. General physical examination revealed small discrete cervical lymph nodes which were moderately tender. Her head, eyes, ears, nose and throat were normal on examination. Respiratory examination revealed diffuse bilateral wheezes along with crackles, predominantly in the mid-chest. Abdominal examination revealed a moderately enlarged non-tender liver and palpable spleen. Cardiovascular and nervous system examination were normal.

On laboratory investigation, ESR was 130 mm/hr, hemoglobin 10.1 g/dl and serum glucose 96 mg/dl. The white blood cell count was $19.8 \times 10^9/L$ (neutrophils 48% lymphocytes 14%, Eosinophils 38% and monocytes 1%) and blood culture was negative as was the HIV test. Serum immunoglobulin levels were IgA 2.60 g/L (normal range, 0.6-4.5 g/L), IgG 43.58 g/L (8-18.0 g/L) IgM 0.41/g/L (0.6-2.5 g/L). The result of serum Anti-DNA was 3.3 IU/ml (normal range 0-6 IU/ml). Autoimmune markers like A.N.A., A.S.M.A.A., A.M.A were negative. A chest roentgenogram revealed bilateral pulmonary infiltrates, mostly perihilar in distribution and more significant on the right lung. There was widening of the superior mediastinum with right paratracheal lymphadenopathy (Figure 1).

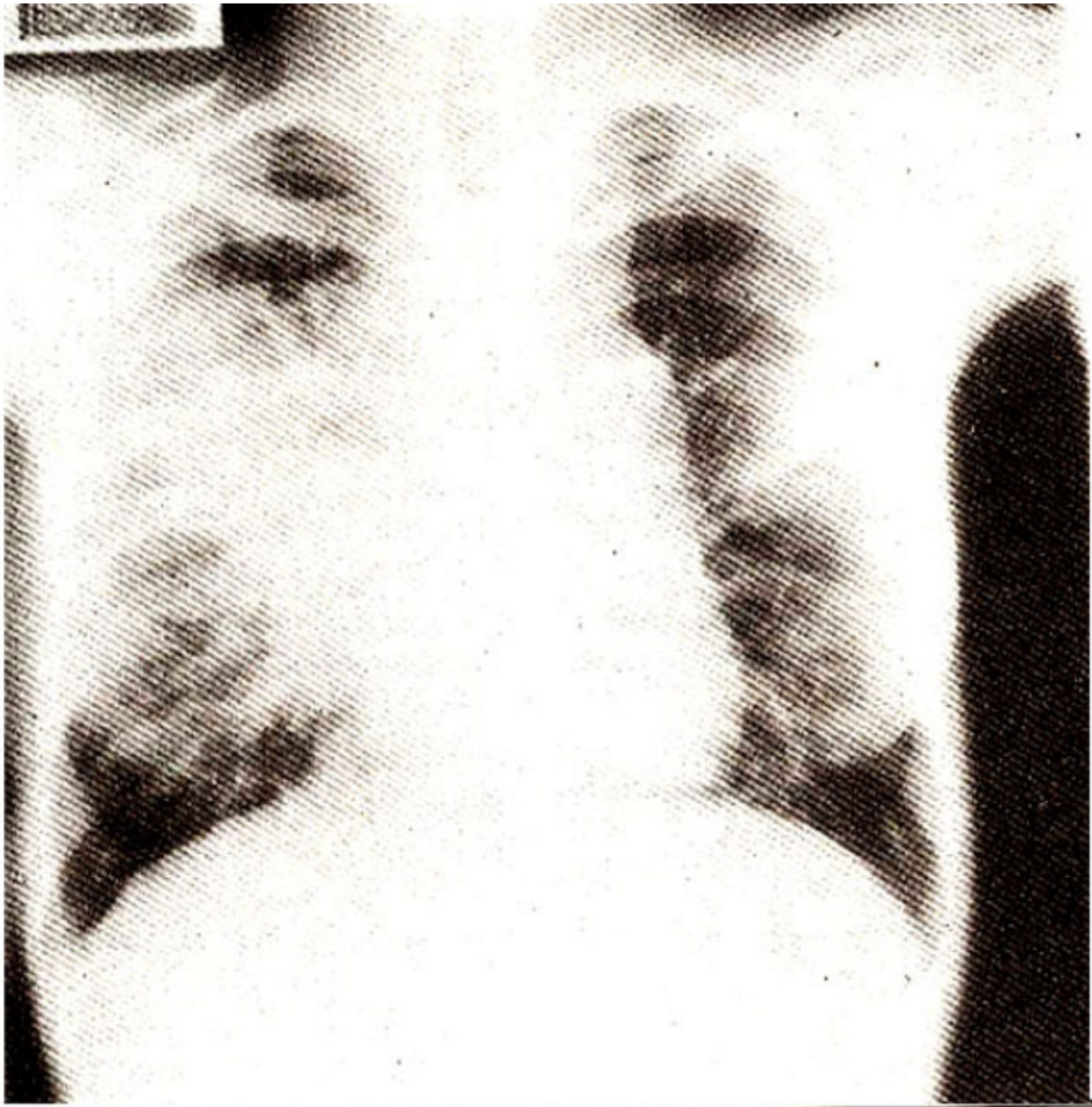

Figure 1 Chest X-ray showing bilateral perihilar infiltrates, more marked are right side along with right paratracheal lymphadenopathy

On abdominal sonography, the liver and spleen were moderately enlarged and numerous lymph nodes were visible near the porta hepatitis.

Sputum smears and cultures for both acid fast bacilli as well as for fungi were reported as negative. A biopsy of the cervical lymph node (specimen analyzed at the Armed Forces Institute of Pathology, Washington D.C.) revealed an exuberant granulomatous response comprising of epithelioid cells, histiocytes, giant cells, and numerous eosinophils, lymphocytes and plasma cells loosely interspersed within a fibrous background, as there was little residual lymphoid tissue present. The fibrosis extended into the perilymphatic fat and the tissue eosinophilia was striking. Easily identified on the haematoxylin and eosin (H and E) stained sections were numerous fungal elements, mostly hyphae. Gomori methenamine silver (GMS) and periodic acid-Schiff (PAS) staining revealed myriad hyphal forms throughout the

inflammation and within essentially at the giant cells (Figure 2).

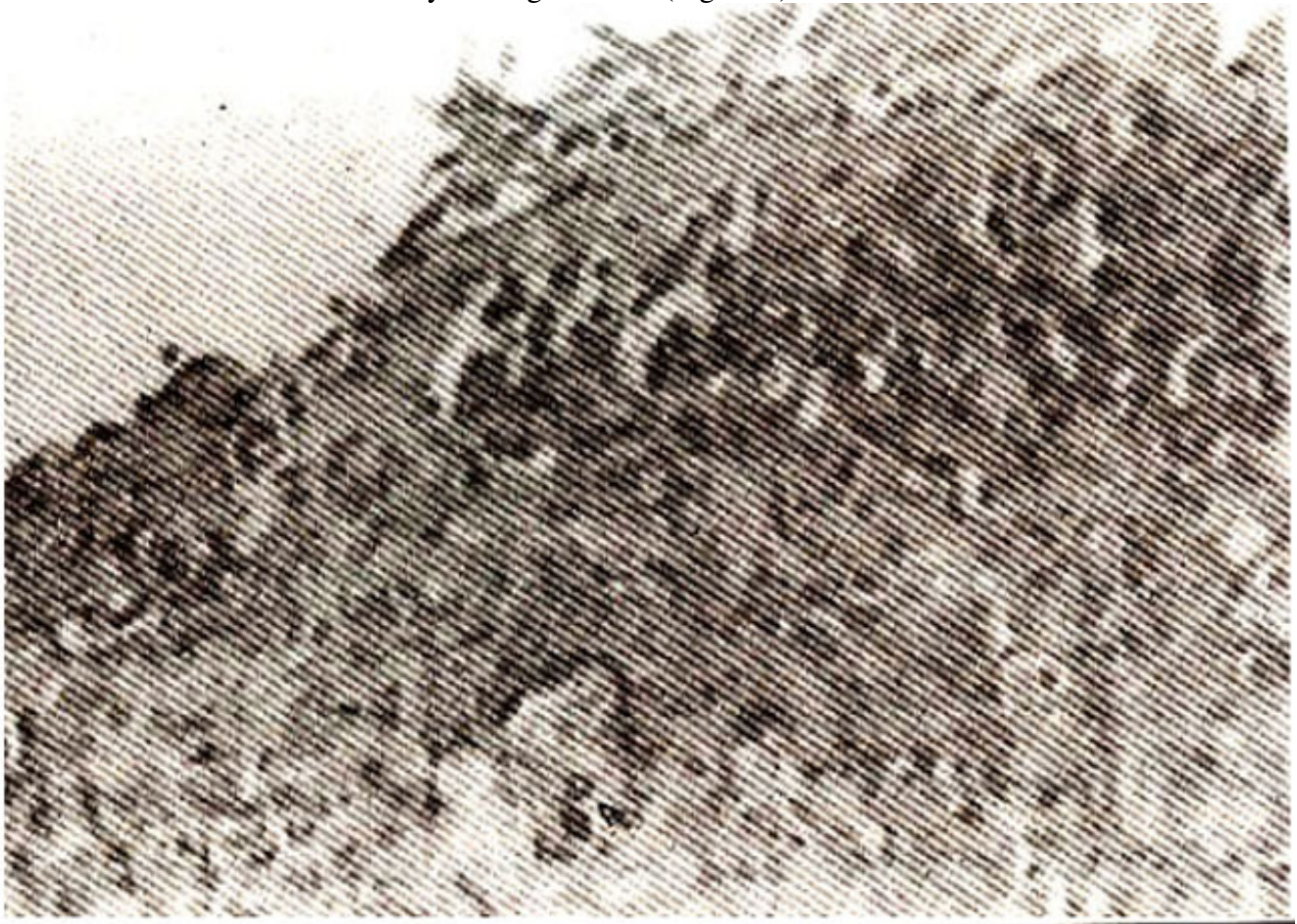

Figure 2. Photomicrographs of lymphnode showing granulomatous inflammation with budding fungal spores (arrow) (PAS stain Mag X 200).

At bronchoscopy, the right intermediate and middle lobe bronchus was found to be edematous and inflamed: Bronchial lavage was negative for acid fast bacilli smear and culture. A biopsy taken from the right middle bronchus showed presence of chronic granulomatous inflammation along with evidence of fungal infection (Figure 3).

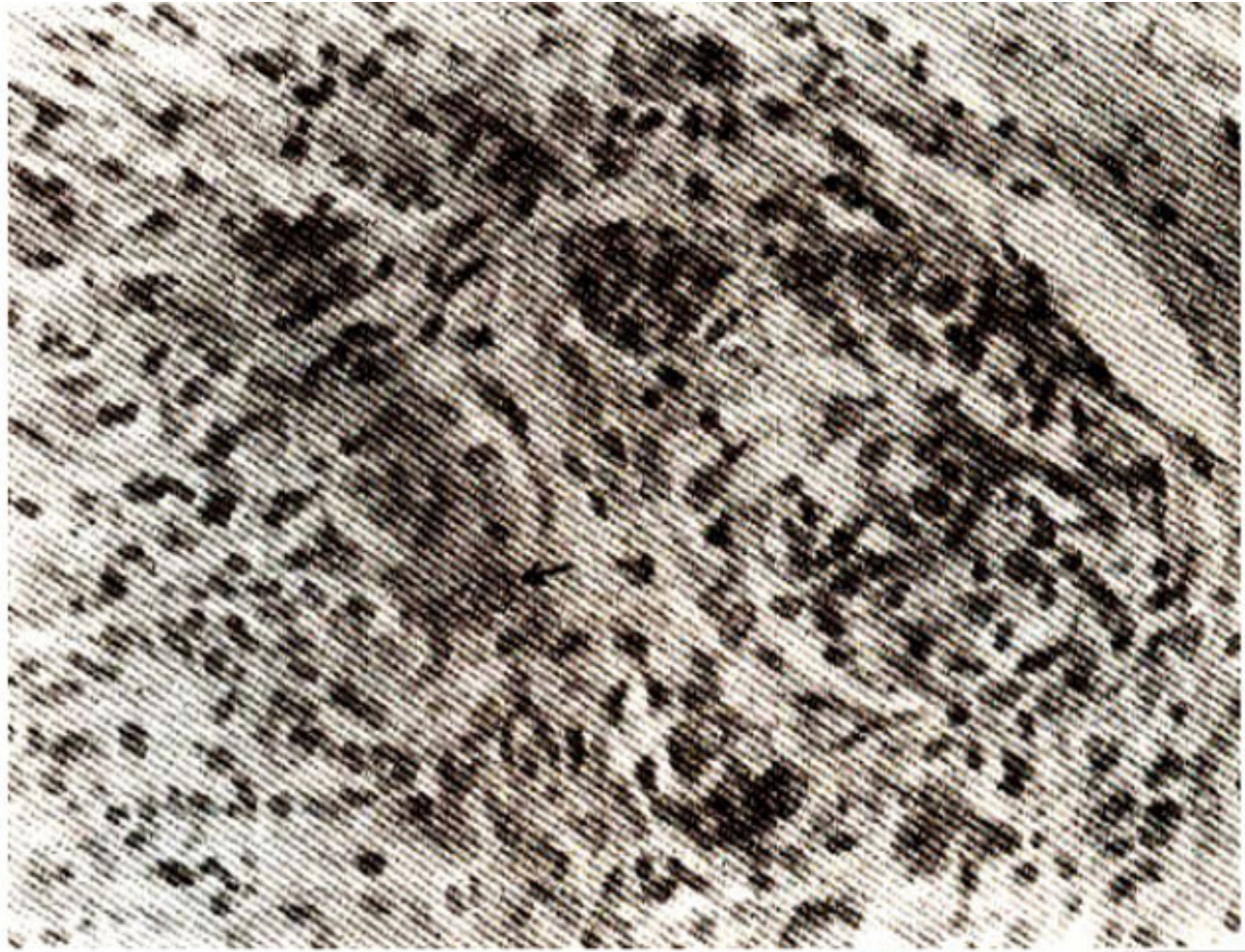

Figure 3. Photomicrograph of bronchial mucous showing fungal spores (arrow) (PAS Mag X 200)

The fungal culture (confirmed at the Mayo Clinics, Minnesota) was positive for *Bipolaris spicifera* species. After reviewing the reports of the lymph node analysis, the patient was started on oral itraconazole 200 mg twice daily. Within a week on starting treatment, the patient's fever began to settle. Her cough decreased and she gained weight. Her white blood cell count decreased to $7.6 \times 10^9/L$ (neutrophils 62%, lymphocytes 33% and eosinophils at 4%). Her ESR dropped to 60 mm/hr and hemoglobin increased to 11.6 g/dl within 3 months of therapy. A repeat chest roentgenogram showed significant improvement. There was minimal residual scarring in the right mid zone (Figure 4).

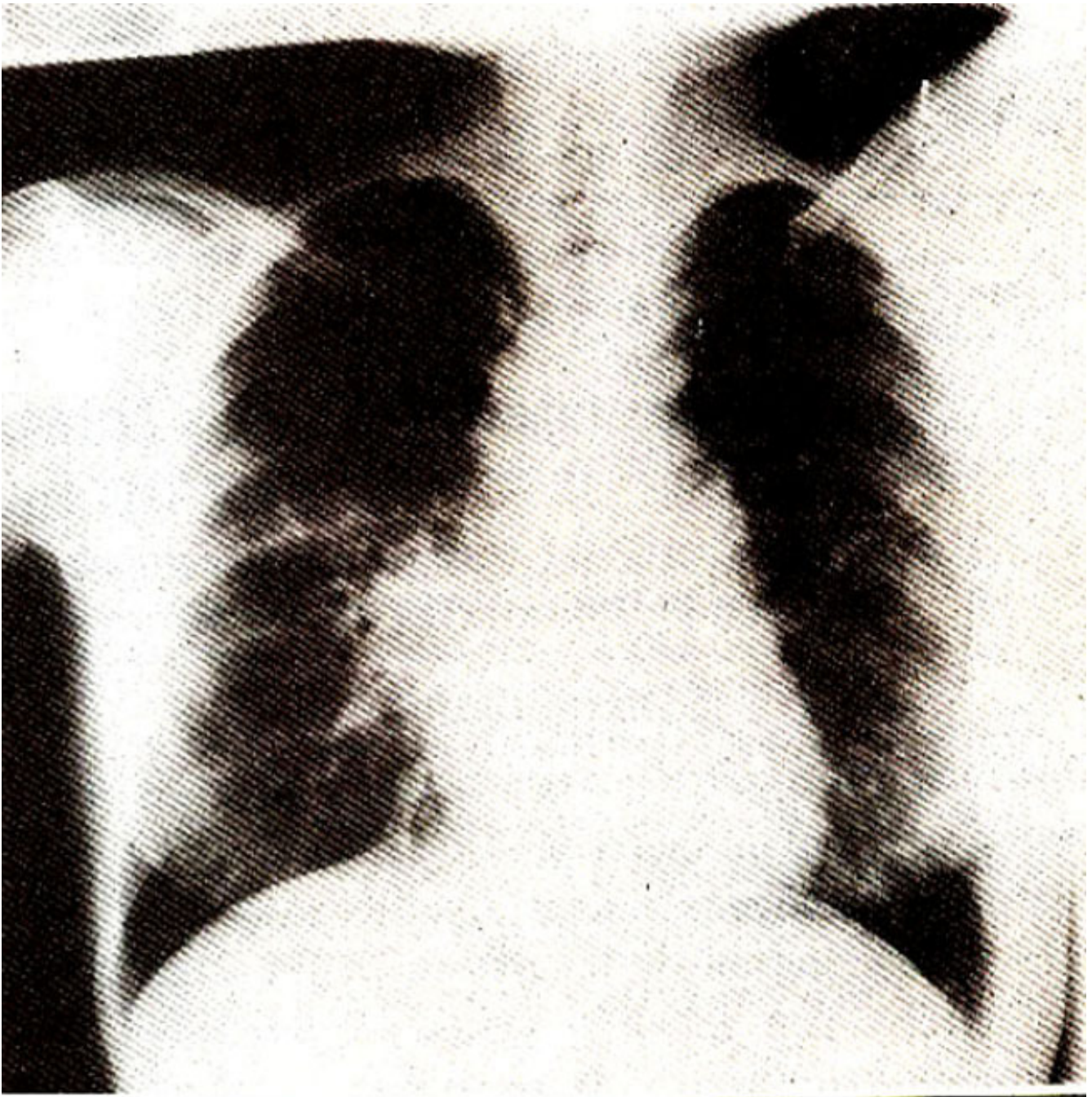

Figure 4. Chest X-ray after 3 months showing significant improvement

In 6 months of treatment, she gained five kilograms of weight and her fever resolved. Her lymphadenopathy subsided completely and the liver and spleen were no longer palpable. After 12 months of Itraconazole at 200 mg twice daily, dose was reduced to 100 mg twice daily and continued for another 6 months. A bone marrow biopsy showed no evidence of granulomas and the aspirate sent for fungal culture was negative. An analysis of her T-cell function showed a reversed T-helper (CD4) to T-suppression ratio (CD8) at 1:2 with CD4 count of around 500/mi. The proportion of Natural Killer Cells was increased. She was asymptomatic 6 months after stopping Itraconazole therapy when reviewed in July 1998.

Discussion

The discovery of *Bipolaris* species and related fungi in cultures in the recent past was initially believed to be contamination and confusion has encompassed the taxonomy of the genera *Bipolaris*, *Dresleria* and *Exserohilum*¹². These fungi are widespread in the environment, especially on commodities for consumption, such as rice¹³ and have remained rare pathogens. The recent increase in reported cases of infection due to these fungi suggests that this infection may¹⁴ have been missed in the community.

Also, in the majority, sinusitis is the initial presentation^{4,6}, particularly in atopic individuals. In our patient, there was no sinusitis and she did not have any history of atopy. Another case of disseminated *Bipolaris* infection was reported from The Aga Khan University Hospital in 1993 in which the patient presented with pneumonia and Addisonian crisis: however, the patient was atopic and an asthmatic on steroids¹⁴. After review of the available literature, we believe this is the 2nd report of an immunocompetent non atopic patient with disseminated *Bipolaris* infection.

Elevation of IgG and IgG specific to *Bipolaris*, *Aspergillus* or *Curvularia*, has been described in several cases of allergic or invasive fungal infection, suggesting a similar pathogenesis^{4,14,15}. In our patient, IgG was elevated. It is important to note that the previously reported case of disseminated *Bipolaris* infection had a history of steroid consumption which has been noted as a significant risk factor for invasive fungal disease¹⁶. However, immunocompetent hosts with no history of corticosteroid use have recently been reported to develop invasive aspergillosis¹⁷. It is unclear if the patients reversed CD4:CD8 ratio was present prior to infection and contributed to her disease. Of interest is the finding of marked peripheral and tissue eosinophilia in our patient. This finding, along with elevated IgE levels has been reported in cases of invasive pulmonary aspergillosis, making it difficult to distinguish this entity from allergic bronchopulmonary aspergillosis¹⁸. Data examined from a review of the literature suggest that hypersensitivity pneumonitis and invasive pulmonary disease encompass a spectrum of pathology¹⁹.

The taxonomy and nomenclature of the pathogenic *Bipolaris* and *Exserohilum* species that cause phaeohyphomycosis (infection due to dematiaceous or darkly pigmented fungi) have been clarified¹². McGinnis²⁰ emphasized that only the genera *Bipolaris* and *Exserohilum* contain well-documented etiologic agents of phaeohyphomycosis and described superficial, cutaneous, corneal, subcutaneous and systemic presentations of the infection. Pathological examination demonstrates granulomas with giant cells, yeast forms and pseudohyphae or hyphae. McGinnis et al.¹² described 52 cases caused by species of *Bipolaris* where involvement of the sinuses, brain, lung as well as subcutaneous tissue was observed. In no case were the liver or spleen affected and there was no mention of heavy tissue eosinophilia as reported in this case.

There have been two previously reported cases of disseminated *Bipolaris* infection involving the lungs which have been successfully treated with Itraconazole²¹. The first patient had asthma and consumed marijuana (*B. specifera*) having tried ketoconazole and failed. The second patient had no predisposing risk factors (*B. hawaiiensis*) but required partial surgical resection of the lungs prior to therapy. Both patients received 200 mg twice daily for at least 4 months prior to improvement and later stabilization. In our patient, similar dosing was adequate enough for successful therapy. As in patients, residual involvement remained on the chest roentgenogram. In the previously mentioned series, successful outcome with Itraconazole was seen in 65% of patients treated, of which 60% had already failed to respond to amphotericin B. Therefore, it may be reasonable to consider Itraconazole as effective if not superior to amphotericin B. Also, oral azole therapy offers significant advantages in lowered toxicity and greater ease of administration than with amphotericin B.

References

1. Ellis MB. Deuteriaceae hyphomycetes. Surgery, England: Commonwealth Mycological Institute, 1971, p. 415.
2. Alcorn JL. Generic concepts in *Drechstera*, *Bipolaris* and *Exserohilum*. *Mycologia*. 1983;17:1-86.
3. Adam RD, Paquin ML, Petersen EA, et al. Phaeohyphomycosis caused by the fungal genera *Bipolaris* and *Exserohilum*. *Medicine*, 1988;65:203-17.
4. Maskin SE, Fetchick RI, Leone CR, et al. *Bipolaris hawaiiensis*-caused phaeohyphomycosis of the orbit. *Ophthalmology*, 1989;96: 75-79.
5. Wasbman RU, Kennedy DW, Begley MG, et al. Chronic fungal sinusitis in apparently normal hosts. *Medicine*. 1988;67:231-47.
6. Adam RI, Paquin ML, Petersen FA, et al. Phaeohyphomycosis caused by the fungal genera *Bipolaris* and *Exserohilum*. A report of cases and review of the literature. *Medicine*, 1986;65:203-17.
7. Brumfiel W, Kurup VP, Harris GJ, et al. Allergic sino-orbital mycosis: a clinical and immunologic study. *JAMA*, 1986;256:3249-53.
8. Ralston K, Hopfinger RL, Larson DL. Infections caused by *Drechstera* species: case report and review of the literature. *Rev. Infect. Dis.*, 1985;7:525-29.
9. Pratt MF, Burnett JR. Fulminant *Drechstera* sinusitis in an immunocompetent host. *Laryngoscope*, 1988;98:1343-47.
10. Fricke L, Kuhls TL, Nina K, et al. Recurrent *Bipolaris* sinusitis following surgical and antifungal therapy. *Pediatr. Infect. Dis. J.*, 1987;6:130-32.
11. Fujii K, Kureta H, Odashima S, et al. Tumor induction by a single subcutaneous injection of stigmatocystin in newborn mice. *Cancer-Res.*, 1976;36:1615-18.
12. McGinnis MR, Rinaldi MU, Winn RE. Emerging agents of phaeohyphomycosis: pathogenic species of *Bipolaris* and *Exserohilum*. *J Clin. Microbiol.*, 1986;24:250-59.
13. Pitt JI, Flocking AD, Bhudhasamai K, et al. The normal mycoflora of commodities from Thailand: Beans, rice, and all grains and others. *Int. J. Food Microbiol.*, 1994;23:35-43.
14. Karim M, Sheikh FI, Alauliyah E, et al. Disseminated *Bipolaris* infection in an asthmatic patient: Case Report. *Clin. Infect. Dis.*, 1993;17:248-53.
15. Kalzstein AL, Sale SR, Greitherger PA. Allergic aspergillus sinusitis: a newly recognized form of sinusitis. *J Allergy Clin Immunol.*, 1983;72:89-93.
16. Pinter LB, Greenberg HE, Schiff MJ. Corticosteroid use as a risk factor for invasive aspergillosis in patients with lung diseases. *Thorax*. 1991;46:15-20.
17. Karam GIL, Griffin FM Jr. Invasive pulmonary aspergillosis in nonimmunocompromised, nonneutropenic hosts. *Rev. Infect. Dis.*, 1986;8: 357-63.
18. Cooper JAD, Weinbaini DL, Aldrich 'I' K, et al. Invasive aspergillosis of the lung and pericardium in a nonimmunocompromised 33 year old man. *Am. Med.*, 1981;71:903-7.
19. Meeker DP, Gephart UN, Cordasco EM Jr., et al. Hypersensitivity pneumonitis versus invasive pulmonary aspergillosis: two cases with unusual pathologic findings and review of the literature. *Am. Rev. Respir. Dis.*, 1991;143:431-36.
20. McGinnis MR. Chromoblastomycosis and phaeohyphomycosis: new concepts, diagnosis and mycology. *Ant. Acad. Dermatol.*, 1983;8:1-16.
21. Sharkey PK, Graybill JR, Rinaldi MU, et al. Itraconazole treatment of phaeohyphomycosis. *J. Am. Acad Dermatol.* 1990;23:577-86.
22. Lim SH, Chew PT, Sim SM, et al. Allergens of *Bipolaris* species. *Asian Pac. J. Allergy Immunol.*, 1995;13:101-5.
23. Flanagan RE, Frye ADM. Disseminated infection due to *Bipolaris australiensis* in a young immunocompetent child: case report and review. *Clin. Infect. Dis.*, 1997;25:311-13.