

2018

A case of acute myeloid leukemia with promyelocytic features characterized by expression of a novel RARG-CPSF6 fusion

Christopher A. Miller

Washington University School of Medicine in St. Louis

Christopher Tricarico

Washington University School of Medicine in St. Louis

Zachary L. Skidmore

Washington University School of Medicine in St. Louis

Geoffrey L. Uy

Washington University School of Medicine in St. Louis

Yi-Shan Lee

Washington University School of Medicine in St. Louis

See next page for additional authors

Follow this and additional works at: https://digitalcommons.wustl.edu/open_access_pubs

Recommended Citation

Miller, Christopher A.; Tricarico, Christopher; Skidmore, Zachary L.; Uy, Geoffrey L.; Lee, Yi-Shan; Hassan, Anjum; O'Laughlin, Michelle D.; Schmidt, Heather; Tian, Ling; Duncavage, Eric J.; Griffith, Malachi; Griffith, Obi L.; Welch, John S.; and Wartman, Lukas D., "A case of acute myeloid leukemia with promyelocytic features characterized by expression of a novel RARG-CPSF6 fusion." *Blood Advances*.2,11. 1295-1299. (2018).
https://digitalcommons.wustl.edu/open_access_pubs/7234

Authors

Christopher A. Miller, Christopher Tricarico, Zachary L. Skidmore, Geoffrey L. Uy, Yi-Shan Lee, Anjum Hassan, Michelle D. O'Laughlin, Heather Schmidt, Ling Tian, Eric J. Duncavage, Malachi Griffith, Obi L. Griffith, John S. Welch, and Lukas D. Wartman

A case of acute myeloid leukemia with promyelocytic features characterized by expression of a novel *RARG-CPSF6* fusion

Christopher A. Miller,^{1,2} Christopher Tricarico,¹ Zachary L. Skidmore,² Geoffrey L. Uy,¹ Yi-Shan Lee,³ Anjum Hassan,³ Michelle D. O'Laughlin,² Heather Schmidt,² Ling Tian,¹ Eric J. Duncavage,³ Malachi Griffith,^{2,4,5} Obi L. Griffith,^{1,2,4,5} John S. Welch,^{1,4} and Lukas D. Wartman^{1,2,5}

¹Department of Medicine, Washington University School of Medicine, St. Louis, MO; ²McDonnell Genome Institute, Washington University, St. Louis, MO; and ³Department of Pathology and Immunology, ⁴Department of Genetics, and ⁵Siteman Cancer Center, Washington University School of Medicine, St. Louis, MO

Key Points

- Novel *RARG-CPSF6* fusion in an AML case with promyelocytic features and no evidence of *PML-RARA* or *X-RARA* fusion.
- Gene fusions involving *RARG* can initiate AML with promyelocytic morphological features.

Introduction

Although almost all cases of acute promyelocytic leukemia (APL) are associated with the t(15;17) (q24;q21) translocation that creates the chimeric promyelocytic leukemia (*PML*)–*RARA* oncogene (present in ~98%–99% of cases), alternative *X-RARA* fusions can initiate acute myeloid leukemia (AML) with promyelocytic features.¹ In both APL driven by *PML-RARA* and the AMLs driven by variant *RARA* translocations, the DNA-binding, retinoid X receptor (RXR)-binding, and ligand-binding domains of retinoic acid receptor (RAR) α (*RARA*) are preserved in the fusion proteins.² RAR β (*RARB*) and RAR γ (*RARG*) are the 2 other RARs. The 3 RARs are highly homologous: they have highly conserved DNA-binding and ligand-binding domains.³ Although uncommon, gene fusions involving *RARB* (*TBL1XR1-RARB*) and *RARG* (*PML-RARG* and *NUP98-RARG*) have been reported in cases of AML with promyelocytic features.^{4–6} As in the *PML-RARA* and *X-RARA* fusions, the *RARB* and *RARG* fusions preserve the DNA-binding and ligand-binding domains of the RARs. We now report a third gene fusion involving *RARG*, a *RARG-CPSF6* fusion, in a patient with AML that appeared to be typical APL by standard histopathology and immunophenotyping.

Case description

We report a patient presenting with AML with promyelocytic features without a detectable *PML-RARA* fusion by routine cytogenetics, standard fluorescence in situ hybridization (FISH), or reverse transcription–polymerase chain reaction (RT-PCR). The patient was a 26-year-old white man with no significant past medical history who presented with a 2-week history of epistaxis, gingival bleeding, and petechiae. His complete blood count showed a white blood cell (WBC) count of $16.4 \times 10^9/L$, hemoglobin of 10.5 g/dL, and platelet count of $52 \times 10^9/L$. Review of the peripheral blood smear revealed numerous circulating promyelocytes (81% of WBCs) and 3% circulating blasts, including many with Auer rods. The patient had a consumptive coagulopathy. The diagnostic bone marrow biopsy aspirate had a differential of 60% blasts, 15% promyelocytes, 6% myelocytes, and 1% metamyelocytes (the core biopsy showed overall cellularity of >90%). By morphology, review of the peripheral blood and bone marrow was consistent with the diagnosis of hypergranular (or “typical”) APL (Figure 1A–B). The promyelocytes had enlarged, convoluted, oval to irregularly shaped (including some bilobed or kidney-shaped) nuclei, dispersed chromatin, inconspicuous nucleoli, and abundant dust-like azurophilic granules. These cells demonstrated strong and diffuse reactivity to myeloperoxidase cytochemical staining, which often masked the nucleus and is characteristic of APL. Flow cytometry performed on the bone marrow aspirate showed blasts comprising 53% of marrow cellularity. The blasts were positive for CD33, CD13, CD64, CD117 (partial), and HLA-DR (weak). The blasts were negative for CD34, CD56, CD19, CD2, CD5, CD123, CD14, CD11b, and terminal deoxynucleotidyl transferase (TdT). Cytogenetic studies revealed an intermediate-risk karyotype of: 45, X, –Y [10]/45, idem, add(6)(q?13) [2]/46, XY[8]. Given the concern for APL, the patient was immediately treated with all-*trans* retinoic acid (ATRA); 7+3 chemotherapy (idarubicin and cytarabine) was started in addition to ATRA on day 2.

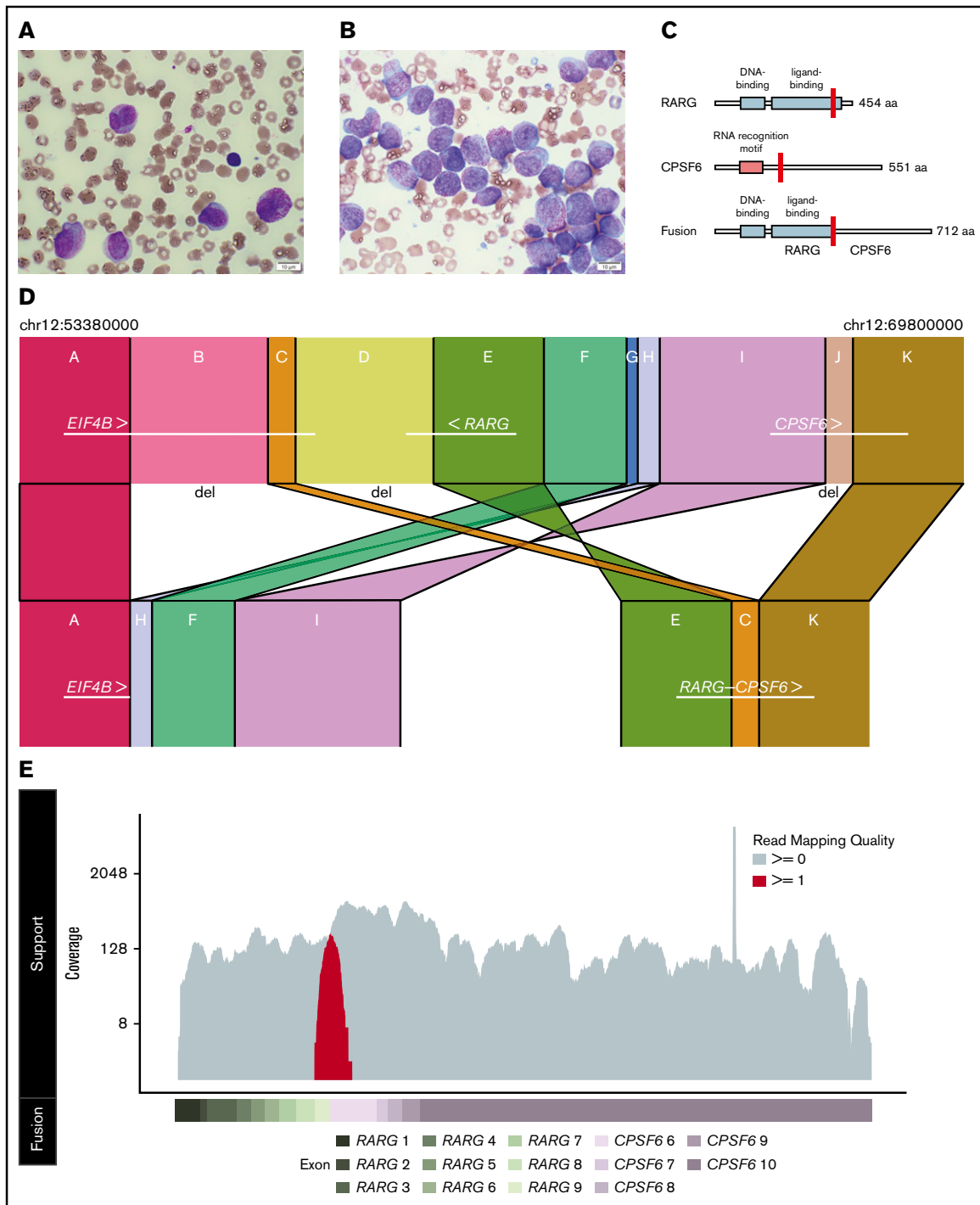

Figure 1. Histopathologic and genomic characterization of a case of AML with promyelocytic features. (A) Wright-Giemsa staining of the peripheral blood smear highlighting promyelocytes (original magnification $\times 100$). (B) Wright-Giemsa staining of the aspirate from the diagnostic bone marrow biopsy highlighting numerous blasts and promyelocytes (original magnification $\times 100$). The images were captured by an Olympus BX53 microscope with an Olympus UPlanSApo 100 \times /1.4 oil objective and an Olympus DP26 digital camera with Olympus cellSens standard software (version 1.16; Tokyo, Japan). (C) Representative schematic of the main protein domains of RARG isoform 1 (top), CPSF6 isoform 2 (middle), and the predicted RARG-CPSF6 fusion (bottom) with the fusion breakpoints highlighted in red (for RARG at amino acid 392 and for CPSF6 at amino acid 231). Isoform choice was based on read support from the RNA-Seq data. (D) Schematic of the highly rearranged region on chromosome 12 where the reciprocal inversion occurred. In panel D, regions A and K bookend regions B-J that were involved in distinct deletions or rearrangement events. The segments are not to scale. (E) RNA-Seq reads based on a pseudo-alignment to the *RARG-CPSF6* predicted fusion transcript. The coverage of reads uniquely aligned to the predicted fusion (spanning the fusion breakpoint) is displayed in red on the top track in relation to the exons for the predicted fusion (bottom track). We observed only three reads supporting wild-type *RARG* expression, which are likely indicative of a small number of contaminating benign cells.

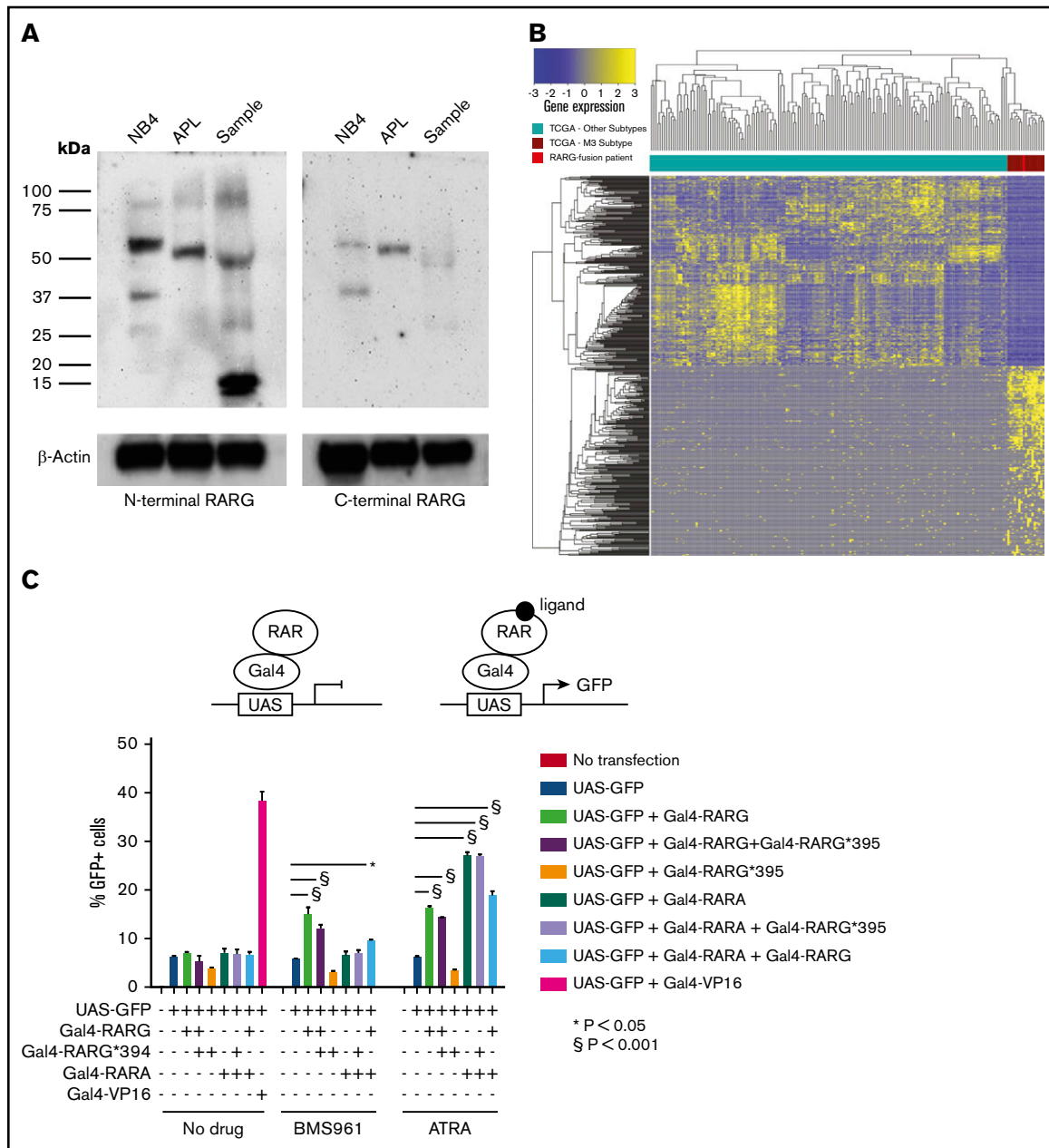

Figure 2. Protein analysis and functional characterization of the *RARG-CPSF6* gene fusion. (A) N-terminal and C-terminal anti-RARG antibodies were used to probe immunoblots prepared from NB4 cells (an APL cell line), a t(15;17) APL sample, and a sample from our patient. Both experiments were repeated independently with similar results. (B) Supervised hierarchical clustering of the top 500 dysregulated genes in t(15;17) APL (compared to all of the other non-t(15;17) AML cases included in the TCGA AML analysis) clusters the case (bright red) with other APLs (dark red). (C) A schematic of the experimental platform (top). The Gal4-RARG*395 truncation did not activate the UAS-GFP reporter when treated with either ATRA or BMS961 (a RARG agonist). Gal4-RARG and Gal4-RARA both activated the UAS-GFP reporter in response to ATRA, and this was not inhibited by coexpression of Gal4-RARG*395, indicating that the truncated RARG did not act as a dominant-negative against RARA or RARG in this assay (* and § *P* values calculated by ANOVA with Bonferroni correction for multiple comparisons). This experiment was repeated independently with similar results.

Standard AML molecular diagnostics were performed, and no other prognostically significant mutations were identified. We performed FISH with a *RARA* break-apart probe to detect *X-RARA* fusions, which was negative. In an effort to identify a cryptic *PML-RARA* fusion, we performed anti-PML immunostaining, which was normal.⁷ Given the absence of evidence of a *RARA* rearrangement, we

hypothesized that an alternative genetic mechanism was driving this AML with promyelocytic features.

Methods

All sequencing runs were completed according to the manufacturer's recommendations (Illumina Inc, San Diego, CA). We used the latest

version of our genome modeling system to complete the analysis (supplemental Methods; supplemental Data Files 1-5).⁸

The *UAS-GFP* and *Gal4* construct cotransduction experiments were done as previously described. We created a truncated *RARG*395* based on whether the *RARG* transcript did not splice into *CPSF6* and translation read through into the intron (the next codons are: g/gt gag tca tga, and tga stops) (see supplemental Methods for the detailed methodology for western blotting, RT-PCR validation, and cotransduction experiments).⁹

Results and discussion

We performed whole-genome sequencing (WGS) and RNA sequencing (RNA-Seq) on DNA and RNA isolated from bulk, cryopreserved cells from the diagnostic bone marrow aspirate. We used DNA isolated from a skin biopsy as the “normal/germ line” comparator for WGS. We identified 9 total nonsilent coding somatic mutations (see supplemental Table 1 and supplemental Figure 1 for copy number events). Mutations in 3 of these genes (*BMPR1A*, *NEAT1*, and *WT1*) are thought to have a role in leukemogenesis.¹⁰⁻¹² Notably, 2 truncating mutations were observed in *WT1* (E340* and S1381*). *WT1* has a complex pathogenic role in AML but is recurrently mutated in 5.5% of AML cases overall and is more common in APL (11%).¹⁰ We did not detect a *PML-RARA* or *X-RARA* fusion. We did identify a highly rearranged region (including multiple deletions, inversions, and intrachromosomal translocations) on chromosome 12 with break points in the *EIF4B*, *RARG*, and *CPSF6* genes. The rearrangement resulted in a fusion of *RARG* (in intron 9) to *EIF4B* (in intron 8) and a deletion after intron 8 of *EIF4B* that then fused into the intron leading into exon 6 of *CPSF6* (Figure 1C-D). This created a novel *RARG-CPSF6* in-frame fusion transcript, which was validated by RNA-Seq read support as well as by RT-PCR followed by Sanger sequencing (Figure 1E; supplemental Figure 2). The *RARG-EIF4B* genomic rearrangement was also confirmed by PCR followed by Sanger sequencing (supplemental Figure 3; supplemental Data File 6). Immunoblotting with an N-terminal anti-*RARG* antibody or an anti-*CPSF6* antibody did not show clear evidence of an expressed *RARG-CPSF6* fusion protein (predicted at 78 kDa) (Figure 2A; supplemental Figure 4). If the *RARG-CPSF6* fusion protein was expressed, it would have a C-terminal breakpoint disrupting the ligand-binding domain of *RARG* rather than the N-terminal breakpoints that occur in the other *X-RAR* fusions that preserve both the DNA- and ligand-binding domains (Figure 1C).³⁻⁶

Using 178 samples from the TCGA AML cohort, we used a Student *t* test to identify genes with significantly different expression in the 16 APL samples, which all harbored t(15;17), compared with the other AML subtypes.¹³ The top 250 up- and downregulated genes were selected to define a 500 gene APL signature. Hierarchical clustering based on this signature grouped this case with the t(15;17) APLs (Figure 2B; supplemental Data File 7). Next, we performed *in vitro* cotransduction/transfection experiments using a *Gal4-RARG*395* truncation construct (the fragment of *RARG* predicted to be expressed in the fusion) and a *UAS-GFP* reporter plasmid (Figure 2C). The *Gal4-RARG*395* truncation did not activate the *UAS-GFP* reporter when cells were treated with either ATRA or BMS961 (a *RARG* agonist), suggesting that our case is ATRA-resistant. To determine whether the *RARG*395* truncation could act as a dominant-negative, we performed a cotransduction/transfection experiment with truncated *RARG* and PPAR response element (PPRE)-luciferase or ApoA1-luciferase reporters in 293T cells. The expression of truncated *RARG*395* neither

augmented nor inhibited the response to ATRA or to the *RARG*-specific ligand BMS961, suggesting a null phenotype rather than a dominant-negative phenotype (data not shown).

RARG has leukemogenic potential when fused to *PML* both *in vitro*¹⁴ and *in vivo*.^{5,15} In addition to *PML-RARG*, a *NUP98-RARG* gene fusion has been reported in AML with APL-like morphologic and immunophenotypic features.^{6,16,17} This is the first report of a case of AML with promyelocytic features characterized by the expression of a *RARG-CPSF6* fusion. *CPSF6* is a subunit of the cleavage and polyadenylation specificity factor (*CPSF*) protein complex that is involved in the processing of the 3' end of messenger RNA (mRNA) precursors.¹⁸ mRNA processing may be important mechanistically in AML with variant *RAR* translocations as *FIP1L1-RARA* fusions have been reported, and *FIP1L1* is also a subunit of the *CPSF* complex.³ *CPSF6* has been found to be a recurrent fusion partner in myeloid/lymphoid neoplasms associated with eosinophilia.^{19,20} In our case, the disruption of neighboring genes around the area of the complex rearrangement event on chromosome 12 and the other somatic mutations present could have contributed to the promyelocytic phenotype. Moreover, we did not detect the presence of an expressed *RARG-CPSF6* fusion protein by immunoblotting. If the *RARG-CPSF6* fusion protein was expressed, the fragment of *RARG* that is part of the fusion may not bind ligand given the truncation of the ligand-binding domain and the results of our cotransduction/transfection experiments. Future studies are needed to define the mechanisms by which the *RARG-CPSF6* gene fusion and/or the loss of endogenous *RARG* expression (we did not detect significant WT *RARG* expression by RNA-Seq or immunoblotting) contribute to leukemogenesis.

Note added in proof

During the revision of this manuscript, 2 studies were published that identified cases of AML with promyelocytic features with *CPSF6-RARG* fusions [Liu T, Wen L, Yuan H, et al. *Blood*. 2018; 131(16):1870-1873 and Qin YZ, Huang XJ, Zhu HH. *Leukemia*. doi:10.1038/s41375-018-0095-z].

Acknowledgments

The authors thank Gayla Hadwigger for technical assistance and L. Jeffrey Medeiros from the Anderson Cancer Center for performing anti-*PML* immunostaining.

This work was supported by private research support from the Division of Oncology and the McDonnell Genome Institute. This work was also supported by the following National Institutes of Health grants: National Heart, Lung, and Blood Institute R01 HL128447 (J.S.W.); National Human Genome Research Institute K99 HG007940 (M.G.); and National Cancer Institute K22 CA188163 (O.L.G.), K08 CA166229 (L.D.W.), and R50 CA211782 (C.A.M.). Flow cytometry was performed in the Siteman Cancer Center Flow Cytometry Core, which is supported in part by National Institutes of Health, National Cancer Institute Cancer Center support grant P30 CA91842.

This work was performed as part of the Washington University School of Medicine Genomics Tumor Board.

Authorship

Contribution: C.A.M. conceived parts of the study, analyzed data, and wrote the manuscript; C.T. analyzed data and wrote the manuscript; Z.L.S., Y.-S.L., and A.H. analyzed data and produced figures; G.L.U. conceived parts of the study, acquired data, and edited the manuscript; M.D.O., H.S., and L.T. performed experiments, acquired

data, and interpreted results; J.S.W. performed experiments, acquired data, interpreted results, and edited the manuscript; E.J.D., M.G., and O.L.G. interpreted results and provided critical review of the manuscript; and L.D.W. conceived and designed the work, analyzed the data, and wrote the manuscript.

Conflict-of-interest disclosure: The authors declare no competing financial interests.

Correspondence: Lukas D. Wartman, Division of Oncology, Washington University School of Medicine, 660 South Euclid Ave, Campus Box 8007, St. Louis, MO 63110; e-mail: lwartman@wustl.edu.

References

1. Adams J, Nassiri M. Acute promyelocytic leukemia: a review and discussion of variant translocations. *Arch Pathol Lab Med.* 2015;139(10):1308-1313.
2. Redner RL. Variations on a theme: the alternate translocations in APL. *Leukemia.* 2002;16(10):1927-1932.
3. di Masi A, Leboffe L, De Marinis E, et al. Retinoic acid receptors: from molecular mechanisms to cancer therapy. *Mol Aspects Med.* 2015;41:1-115.
4. Kato M, Osumi T, Tsujimoto S, et al. RARB translocations in acute promyelocytic leukemia without Rara translocation [abstract]. *Blood.* 2017;130(suppl 1):Abstract 104.
5. Ha JS, Do YR, Ki CS, et al. Identification of a novel PML-RARG fusion in acute promyelocytic leukemia. *Leukemia.* 2017;31(9):1992-1995.
6. Such E, Cervera J, Valencia A, et al. A novel NUP98/RARG gene fusion in acute myeloid leukemia resembling acute promyelocytic leukemia. *Blood.* 2011;117(1):242-245.
7. Alayed KM, Medeiros LJ, Phan D, et al. Immunostaining for rapid diagnosis of acute promyelocytic leukemia with the tetramethylrhodamine-5-isothiocyanate-conjugated anti-promyelocytic leukemia monoclonal antibody PG-M3. *Arch Pathol Lab Med.* 2013;137(11):1669-1673.
8. Griffith M, Griffith OL, Smith SM, et al. Genome modeling system: a knowledge management platform for genomics. *PLOS Comput Biol.* 2015;11(7):e1004274.
9. Niu H, Hadwiger G, Fujiwara H, Welch JS. Pathways of retinoid synthesis in mouse macrophages and bone marrow cells. *J Leukoc Biol.* 2016;99(6):797-810.
10. Krauth MT, Alpermann T, Bacher U, et al. WT1 mutations are secondary events in AML, show varying frequencies and impact on prognosis between genetic subgroups. *Leukemia.* 2015;29(3):660-667.
11. Zeng C, Xu Y, Xu L, et al. Inhibition of long non-coding RNA NEAT1 impairs myeloid differentiation in acute promyelocytic leukemia cells. *BMC Cancer.* 2014;14(1):693.
12. O'Neill HL, Cassidy AP, Harris OB, Cassidy JW. BMP2/BMPRI1A is linked to tumour progression in dedifferentiated liposarcomas. *PeerJ.* 2016;4:e1957.
13. Cancer Genome Atlas Research Network; Ley TJ, Miller C, Ding L, et al. Genomic and epigenomic landscapes of adult de novo acute myeloid leukemia. *N Engl J Med.* 2013;368(22):2059-2074.
14. Marinelli A, Bossi D, Pelicci PG, Minucci S. A redundant oncogenic potential of the retinoic receptor (RAR) α , β and γ isoforms in acute promyelocytic leukemia. *Leukemia.* 2007;21(4):647-650.
15. Marinelli A, Bossi D, Pelicci PG, Minucci S. Redundant function of retinoic acid receptor isoforms in leukemogenesis unravels a prominent function of genome topology and architecture in the selection of mutagenic events in cancer. *Leukemia.* 2009;23(2):417-419.
16. Qiu JJ, Zeisig BB, Li S, et al. Critical role of retinoid/rexinoid signaling in mediating transformation and therapeutic response of NUP98-RARG leukemia. *Leukemia.* 2015;29(5):1153-1162.
17. Such E, Cordon L, Sempere A, et al. In vitro all-trans retinoic acid sensitivity of acute myeloid leukemia blasts with NUP98/RARG fusion gene. *Ann Hematol.* 2014;93(11):1931-1933.
18. Martin G, Gruber AR, Keller W, Zavolan M. Genome-wide analysis of pre-mRNA 3' end processing reveals a decisive role of human cleavage factor I in the regulation of 3' UTR length. *Cell Reports.* 2012;1(6):753-763.
19. Hidalgo-Curtis C, Chase A, Drachenberg M, et al. The t(1;9)(p34;q34) and t(8;12)(p11;q15) fuse pre-mRNA processing proteins SFPQ (PSF) and CPSF6 to ABL and FGFR1. *Genes Chromosomes Cancer.* 2008;47(5):379-385.
20. Naumann N, Schwaab J, Metzgeroth G, et al. Fusion of PDGFRB to MPRIP, CPSF6, and GOLGB1 in three patients with eosinophilia-associated myeloproliferative neoplasms. *Genes Chromosomes Cancer.* 2015;54(12):762-770.