

Review

Targeted therapy in nuclear medicine—current status and future prospects

W. J. G. Oyen^{1,2*}, L. Bodei^{1,3}, F. Giammarile^{1,4}, H. R. Maecke^{1,5}, J. Tennvall^{1,6}, M. Luster^{1,7} & B. Brans^{1,8}

¹Therapy Committee of the European Association of Nuclear Medicine, Hollandstrasse 14 / Mezzanine, A-1020 Vienna, Austria; ²Department of Nuclear Medicine, Radboud University Nijmegen Medical Centre, Nijmegen, The Netherlands; ³Department of Nuclear Medicine, European Institute of Oncology, Milan, Italy; ⁴Hospices Civils de Lyon, Université Claude Bernard, Lyon, France; ⁵Department of Radiology, Division of Radiological Chemistry, University Hospital Basel, Basel, Switzerland; ⁶Department of Oncology, Lund University Hospital, Lund, Sweden; ⁷Department of Nuclear Medicine, University of Würzburg, Würzburg, Germany; ⁸Department of Nuclear Medicine, Academic Hospital Maastricht, Maastricht, The Netherlands

Received 29 January 2007; accepted 22 February 2007

review

In recent years, a number of new developments in targeted therapies using radiolabeled compounds have emerged. New developments and insights in radioiodine treatment of thyroid cancer, treatment of lymphoma and solid tumors with radiolabeled monoclonal antibodies (mAbs), the developments in the application of radiolabeled small receptor-specific molecules such as meta-iodobenzylguanidine and peptides and the position of locoregional treatment in malignant involvement of the liver are reviewed. The introduction of recombinant human thyroid-stimulating hormone and the possibility to enhance iodine uptake with retinoids has changed the radioiodine treatment protocol of patients with thyroid cancer. Introduction of radiolabeled mAbs has provided additional treatment options in patients with malignant lymphoma, while a similar approach proves to be cumbersome in patients with solid tumors. With radiolabeled small molecules that target specific receptors on tumor cells, high radiation doses can be directed to tumors in patients with disseminated disease. Radiolabeled somatostatin derivatives for the treatment of neuroendocrine tumors are the role model for this approach. Locoregional treatment with radiopharmaceuticals of patients with hepatocellular carcinoma or metastases to the liver may be used in inoperable cases, but may also be of benefit in a neo-adjuvant or adjuvant setting. Significant developments in the application of targeted radionuclide therapy have taken place. New treatment modalities have been introduced in the clinic. The concept of combining therapeutic radiopharmaceuticals with other treatment modalities is more extensively explored.

Key words: peptide receptor radionuclide therapy, radioimmunotherapy, radionuclide therapy, radioiodine therapy, radiopharmaceuticals, transarterial radionuclide therapy

Introduction

In recent years, a number of new developments in targeted therapies using radiolabeled compounds have emerged. These vary from new insights in the treatment of thyroid cancer with radioiodine to the application of radiolabeled monoclonal antibodies (mAbs) and designer peptides. In this review, the current status and new developments in targeted radionuclide therapy are addressed.

New developments in radioiodine treatment of thyroid cancer

Radioiodine has been applied in millions of patients with benign and malignant thyroid diseases for >50 years. When

administered systemically, I-131 is concentrated in thyroid tissue, achieving high intrathyroidal radiation doses thereby generating a therapeutic effect due to the emission of charged particles (electrons, β radiation). Due to the limited range, the cervical soft tissues are spared. I-131 accumulates in a given follicle, irradiates integral cellular structures such as cytoplasm and nucleus and may also irradiate neighboring cells and follicles. The aim of postoperative radioiodine therapy in differentiated thyroid cancer (DTC) is the selective irradiation of iodine-avid thyroid remnants and thyroid carcinoma [1–3].

Although DTC is relatively resistant to radiation, radioiodine treatment is an effective method due to the potentially high local dose that can be achieved [4]. Papillary and follicular tumors generally express the sodium iodide symporter (NIS), which is the key cellular feature for specific uptake of radioactive iodine [5, 6].

The target dose to the tissue is the determinant for successful therapy. Patients are commonly treated with standard ablative

*Correspondence to: Dr W. J. G. Oyen, Department of Nuclear Medicine, Radboud University Nijmegen Medical Centre, PO Box 9101, 6500 HB Nijmegen, The Netherlands. Tel: +31-24-3614048; Fax: +31-24-3618942; E-mail: w.oyen@nucmed.umcn.nl

activities in the range of 1.1–3.7 GBq (30–100 mCi) of radioiodine [7]. An alternative approach is based on pretherapeutic individual dosimetry [8]. Dosing concepts were established based on quantitative dosimetry to estimate the activity needed to deliver an effective radiation dose (e.g. 300 Gy). This requires several measurements of the uptake of a tracer activity of radioiodine. Nevertheless, tumor doses exceeding 500 Gy can be achieved by systemic application of I-131, while external irradiation usually leads to <70 Gy [9].

Especially in high-risk patients, extending I-131 therapy to its limits may be beneficial. The indication for repeated 'high-dose' treatments should be considered after individualized risk stratification [10]. The effect of radioiodine treatment correlates inversely with tumor mass and extent. Younger age is predictive of favorable response. Figure 1 shows an example of successful treatment of diffuse pulmonary metastases by repetitive I-131 infusions.

Long-term adverse effects of I-131 therapy include salivary gland dysfunction, (transient) bone marrow depression and possibly hypofertility. There may be an elevated risk of leukemia and other secondary malignancies, but this has not been consistently demonstrated by follow-up studies and is therefore likely to be very small and dependent on other coexisting factors.

Elevated serum levels of thyroid-stimulating hormone (TSH) are a prerequisite for a selective uptake of radioiodine in both normal and cancerous thyroid-derived cells. Until recently, patients were treated with I-131 in a hypothyroid state after withdrawal of thyroid hormone therapy. Recently,

administration of recombinant human TSH (rhTSH) without discontinuation of levothyroxine intake has been shown to be as effective for thyroid remnant ablation as conventional approaches on the basis of the discontinuation of the TSH-suppressive therapy with levothyroxine [11]. rhTSH has also been used in the treatment of distant metastases. However, no prospective, randomized studies have been conducted to date, and the published experience only reports individual cases or case series [12]. The main indications for rhTSH use in metastatic disease were insufficient endogenous TSH production, serious concomitant illnesses or high patient age and generally poor condition. In general, it is believed that a considerable proportion of patients derived some clinical benefit from rhTSH-aided radioiodine treatment, success rates being in the range of 30%–60% including partial remissions and stabilization of the disease [12]. The future role of rhTSH-aided radioiodine treatment of DTC, especially in the curative treatment, such as those with diffuse, miliary lung metastases, needs to be elucidated in further studies.

Up to one-third of metastasized or recurrent thyroid carcinomas may dedifferentiate over time, characterized by a loss of growth-regulating mechanisms mediated by TSH and/or a decline in iodine avidity making them eventually inaccessible to radioiodine therapy [13, 14]. This effect is commonly attributed to a lost or reduced expression of the thyroidal sodium/iodide symporter (NIS). Since a restoration of this essential biological feature would lead to a potential treatment options, various groups have investigated 'redifferentiating' agents such as retinoid acid and its derivatives. *In vitro* and *in vivo* studies showed that retinoids may inhibit proliferation of malignant cells. Retinoids bind to specific DNA sequences and modulate the transcription of retinoic acid responsive genes. Although retinoids showed a number of effects *in vitro*, they have so far failed to translate into a marked clinical effect. Response rates in the order of 20%–30% can be expected [13, 14]. Controlled clinical trials are warranted to establish better criteria for the pretherapeutic selection of patients. A more sophisticated approach may be on the basis of the determination of the individual receptor status.[15].

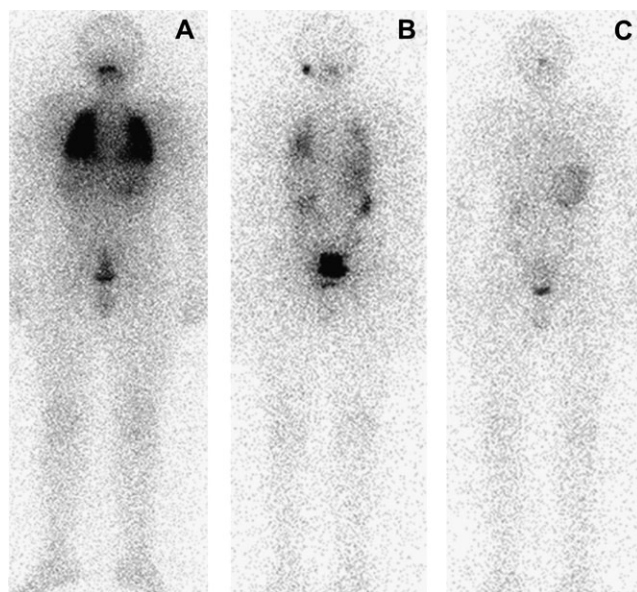

Figure 1. Successful treatment of pulmonary metastases of pT4N1M1 papillary thyroid carcinoma by repetitive high-dose I-131 infusions. (A) I-131 scintigraphy before treatment: diffuse pulmonary uptake of I-131 due to diffuse lung metastases. (B) I-131 scintigraphy after two administrations of I-131: decrease of the pulmonary uptake indicating response of the lung metastases. (C) I-131 scintigraphy after three administrations of I-131: no abnormal pulmonary uptake indicating complete response.

radioimmunotherapy with mAbs

hematological malignancies

Chemotherapy in combination with the anti-CD20 antibody rituximab is considered standard treatment of diffuse large B-cell lymphoma, as well as for follicular lymphoma [16]. Most patients with disseminated B-cell lymphoma are, however, not cured. The need for improvements in the treatment of B-cell lymphoma and the radiosensitivity of the disease provides the rationale for application of systemic radiotherapy in this disease.

Two radiolabeled anti-CD20 antibodies are currently available for radioimmunotherapy (RIT), i.e. Y-90-ibritumomab tiuxetan (Zevalin®, IDEC Pharmaceuticals and Schering AG, Berlin, Germany) and I-131-tositumomab (Bexxar®, Glaxo Smith Kline, Philadelphia PA) [17, 18]. Both radiolabeled mAbs are more efficacious at inducing remissions

compared with the respective unlabeled antibody, including rituximab [19] and also more effective than prior courses of chemotherapy in these patients [17]. A single course of I-131-tositumomab as initial therapy can induce 75% complete remissions (CR) in patients with advanced follicular lymphoma [20]. The authors found that 81% of the patients who had both a CR and molecular response with regard to the BCL2 gene, had a progression-free survival of 5 years, suggesting that this very favorable subset of patients (i.e. initial therapy of follicular B-cell lymphoma) may not benefit from additional or more intensive treatment.

Attempts to optimize the efficacy of RIT of B-cell lymphoma are ongoing for refractory/relapsed indolent and aggressive B-cell lymphomas. Three factors need to be considered: (i) choice of antibody/antigen, (ii) choice of radionuclide, (iii) choice of delivery system/schedule.

(i) The choice of the antibody/antigen: The vast majority of patients whose disease becomes refractory to rituximab still have lymphoma cells that express CD20 antigen, so they remain appropriate targets for anti-CD20-radiolabeled antibodies. Patients with unequivocal expression of the target antigen are reported to show a better response rate than those with a weak expression [21]. Quantitative flow cytometry analysis of the target antigen CD22 has shown to be a useful predictor of the outcome of therapy with epratuzumab, a Y-90-labeled humanized anti-CD22 immunoglobulin G antibody [21]. As the combination of epratuzumab (anti-CD22) with rituximab (anti-CD20) has shown to be well tolerated and having a significant clinical activity in aggressive and indolent B-cell lymphoma [22], a further development to explore could be the combination of different radiolabeled antibodies labeled.

(ii) The choice of the radionuclide: Beta-emitting radionuclides (i.e. Y-90, I-131, Cu-67, Lu-177) are mostly used for B-cell lymphomas in clinical trials. For the treatment of microscopic disease and leukemia, these radionuclides do have the disadvantage that their beta energy results in energy deposition beyond the targeted cell. Another option is the use of targeted alpha particles with radionuclides such as bismuth-213 or actinium-225, which offers both the possibility of selective tumor cell kill with less damage to surrounding normal cells and a higher radiobiological effectiveness [23, 24].

(iii) Choice of the delivery system/schedule: RIT is limited by the absorbed dose to radiosensitive organs (bone marrow, lung, liver and kidney). The bone marrow is the first dose-limiting organ but myeloablation can be circumvented by stem-cell support. To avoid toxicity of the other radiosensitive organs, other strategies must be used as pretargeting (discussed below) or affinity adsorption procedures [25].

In 2000, the long-term follow-up of a phase I–II high-dose myeloablative RIT of 29 patients with B-cell lymphoma was reported [26]. Following the phase I study, patients were treated to a calculated maximal tolerated dose of 25–27 Gy to normal organs to avoid cardiopulmonary toxicity, corresponding to 12 765–29 600 MBq of I-131-tositumomab. Approximately 85% of the patients showed objective responses with 79% CR. After a median follow-up of 42 months, 14 were free of progression. The overall and progression-free survival rates were 68% and 42%, respectively. When the pharmacokinetics of the chimeric I-131-labeled rituximab was

studied, the kidneys were almost exclusively dose limiting [27]. These differences may be due to the significant difference in half-life between the two antibodies, the chimeric and the murine antibodies having plasma half-lives of 88 h and 56 h, respectively. Studies of myeloablative RIT using Y-90-labeled antibodies are ongoing and encouraging results have been reported [28].

A very interesting approach is the application of pretargeted RIT to increase the therapeutic window of RIT. The administration of the nonradioactive antitumor antibody is separated in time from the injection of small, radioactive molecules that can bind to the antibody. Thus, the tumor is targeted by the mAb, which is allowed to clear from circulation and normal organs. The small radioactive molecules which have affinity to bind to the pretargeted antibody have the advantage that they clear very fast from organs and tissues where no antibody is present, thereby reducing radiation-induced toxicity of normal organs, especially the bone marrow. Thus, these strategies provide increased tumor-to-background ratios and the delivery of a higher therapeutic dose. There are two reports on successful treatments of patients with B-cell lymphoma, using different pretargeting strategies [29, 30].

solid tumors

So far the application of radiolabeled antibodies for the treatment of patients with solid tumors has been less successful than in patients with malignant lymphoma. Several reasons can be identified. First, the generally lower radiosensitivity of solid cancers. Furthermore, solid tumors are targeted less efficiently with radiolabeled antibodies than lymphoma due to limited vascularization, elevated interstitial pressure and heterogeneous uptake of the radiolabeled antibody [31]. Due to the combination of these factors, treatment with radiolabeled antibodies results in tumor-absorbed radiation doses that typically do not exceed 15 Gy at dose levels when grade III/IV hematological toxicity is observed. As large tumor size further diminishes tumor uptake of radiolabeled antibodies, minimal residual disease is considered the most favorable condition for treatment with radiolabeled antibodies.

As most patients are studied in phase I/II clinical trials, most data are derived from heavily pretreated patients, mainly with bulky disease. Deriving efficacy data from dose-escalation studies will never yield data on the potential efficacy at the optimal dose in the patient population best suited for this type of treatment.

In colorectal carcinoma (CRC), the most commonly targeted antigen is carcinoembryonic antigen (CEA), as 95% of CRC express this antigen. The largest series of patients who were treated with I-131-labeled murine anti-CEA mAb NP-4 evaluated the antitumor activity of escalating activity doses of I-131-labeled NP-4 in 57 patients with CEA-expressing malignancies, of whom 29 had CRC [32]. Antitumor effects were reported in 12 of 35 patients, including one partial remission, four mixed/minor responses and seven stabilizations of previously progressive disease. Unfortunately, the tumor types of the responding patients were not specified. Because of the immunogenicity of the murine form (development of human anti-mouse antibodies), the antibody was humanized.

In patients with small-volume liver involvement, maximum tolerated dose (MTD) due to grade 4 hematological toxicity after administration of I-131-labeled hMN14 proved to be higher than in patients with bulky disease [33–35]. Seven of nine patients in whom RIT at MTD was administered in an adjuvant setting after resection of liver metastases did not show evidence of recurrence at a median follow-up of 27 months [34]. These favorable results were confirmed in a larger series of 23 patients, in whom a 5-year survival of 51% was reported, being an improvement as compared with historical and contemporaneous controls [36]. Still, these results need to be addressed cautiously as the patient groups are small and the studies lack appropriate controls. Wong et al. [37] evaluated the Y-90-labeled, high-affinity chimeric anti-CEA mAb cT84.66 in patients with CRC. In the study, combining Y-90-cT84.66 and 5-fluorouracil (5-FU), they did not observe responses, but did see stable disease (SD) (less than a 50% reduction and less than a 25% increase in the sum of the products of two perpendicular diameters of all measured lesions and the appearance of no new lesions according to the WHO standard criteria) in patients with previously progressive disease.

Ovarian cancer has been targeted in RIT trials using mainly antibodies directed against the mucin-1 (MUC-1) antigen and a few other tumor-associated glycoproteins, such as TAG-72 and gp-38 [38]. As ovarian cancer tends to stay confined to the peritoneal cavity during the course of the disease, radiolabeled antibodies have been administered intraperitoneally in many trials. Nevertheless, whether or not the intraperitoneal route of administration has significant advantages as compared with intravenous injection is not unequivocally proven. Based on a study by Nicholson et al. [39] who reported significantly better median survival than a matched historical control group and long-term survival (>10 years) after treatment with Y-90-labeled HMFG-1 mAb, a multicenter phase III randomized controlled trial was initiated, comparing the Y-90-HMFG-1 to best supportive care in 447 patients with ovarian cancer with no evidence of disease following cytoreductive surgery and platinum- or taxol-based chemotherapy, as confirmed by diagnostic laparoscopy. Unfortunately, no significant survival benefit was observed [40]. However, some suboptimal choices were made. First, the antibody dose was relatively high, which may have resulted in antigen saturation. Secondly, Y-90 is not the radionuclide of choice in minimal residual disease due to its high beta energy that results in energy deposition largely outside of the small tumor deposits.

Given the prevalence of breast cancer, the availability of several mAbs and its radiosensitivity, many mostly small clinical RIT trials have been conducted in patients with breast cancer with a variety of radiolabeled mAbs, as recently reviewed by DeNardo [41]. Although objective responses were reported, patient numbers are generally too small for more conclusive assessment.

In renal cell cancer, the antigen Carbonic Anhydrase IX is uniformly expressed in the vast majority of cases, which are mainly of the clear cell type. This antigen is very efficiently targeted by the mAb G250. Several clinical trials have been performed. In a phase I/II trial addressing the feasibility and efficacy of repeated high-dose I-131-labeled cG250 [42], no objective responses were recorded. However, four out of

15 assessable patients who received two therapy courses experienced stabilization of previously progressive disease for up to 6 months. When fractionating RIT instead of administering the MTD, again SD was reported in 50% of assessable patients for 2–11 months [43]. Nevertheless, hematological toxicity was again dose limiting and no evidence of bone marrow sparing by fractionation was observed.

Most of the work using pretargeting strategies has been applied in solid tumors. Recently, the methodology using the (strept)avidin-biotin system or bispecific antibodies has been extensively reviewed [44, 45]. Very recently, a survival benefit has been reported in patients with medullary thyroid cancer treated with a bispecific antibody and a small radioiodinated peptide [46]. Furthermore, this approach is highly amendable to further biotechnological improvements, e.g. by creating trivalent antibodies that can target tumors more effectively [47].

radiolabeled MIBG

Uptake of meta-iodobenzylguanidine (mIBG), an arylalkylguanidine norepinephrine analogue, by the various organ systems reflects rich adrenergic innervation and/or catecholamine excretion [48–50]. Thus, radiolabeled mIBG enabled successful imaging of neuroectodermally derived tumors (neuroblastomas, pheochromocytomas, paragangliomas, medullary thyroid carcinomas, carcinoid tumors, Merkel cell tumors of the skin) [51, 52].

The high sensitivity and specificity of mIBG for the detection of primary and secondary tumor sites led to the development of I-131 mIBG treatment of neuroectodermally derived tumors [53, 54].

Neuroblastoma is a high-grade malignancy of childhood, chemo- and radiosensitive but prone to relapse after initial remission induction. Stage 1 and 2 tumors are usually cured by surgery alone. Many stage 3 tumors are rendered operable by neo-adjuvant chemotherapy. Sixty percent of neuroblastomas in young children are stage 4 (undifferentiated and widely disseminated at diagnosis). Many of these have biological markers for poor prognosis, such as MYCN amplification or 1p deletion [55, 56]. I-131 mIBG therapy has been used since the 80s as a palliative agent in relapsed patients [57, 58]. Figure 2 shows an example of a patient with metastatic neuroblastoma who was in remission after two cycles of I-131 mIBG. Later, the radiopharmaceutical was proposed in first-line therapy, as single agent or in combination with chemotherapy [59–61], in combination with myeloablative therapy before bone marrow rescue [62, 63], or in consolidation therapy after induction of a ‘good partial remission’ [64–68]. In second-line therapy after failed induction chemotherapy, I-131 mIBG can be combined with topotecan, a radiosensitizer and stem-cell rescue [69, 70].

In I-131 mIBG therapy, again the bone marrow is the dose-limiting organ [64, 71]. To optimize mIBG therapy, a toxicity-dose relationship for bone marrow suppression has been demonstrated [72]. Thus, pretherapy dosimetry can be used to predict the individual degree of bone marrow toxicity. In patients with neuroblastoma who had received prior intensive chemotherapy, dose-limiting toxicity (DLT) of a single fraction of I-131 mIBG was myelotoxicity at 2.5 Gy whole-body dose.

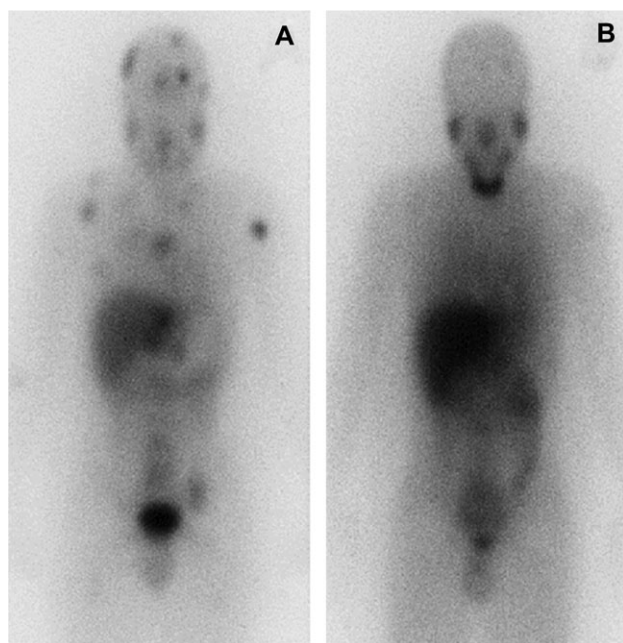

Figure 2. Treatment of metastatic neuroblastoma with I-131-meta-iodobenzylguanidine (mIBG). (A) I-131-mIBG scintigraphy before treatment; extensive bone metastases. (B) I-131-mIBG scintigraphy after two administrations of I-131-mIBG: no evidence of disease activity. Images courtesy of A. McEwan and E. Postema, Cross Cancer Institute, Edmonton AB, Canada.

A total of 4.0 Gy whole-body dose with stem-cell rescue is well tolerated with no other short-term organ DLT [73].

Currently, two major lines for further development of I-131 mIBG treatment are ongoing. Both involve I-131 mIBG dose escalation to further increase the tumor radiation dose. One approach is administration of high activity of I-131 mIBG with stem-cell support. The activity dose was established in toxicity-dose relationship phase I studies [71]. Whole-body (and tumor) doses were calculated after therapy and the dose of a second treatment is on the basis of the correlation of the radiation dose and observed toxicity [72]. Howard et al. [68] reported the feasibility of repetitive I-131 mIBG and achieved a 39% overall disease response in 24 heavily pretreated patients. The European ESIOP I-131 mIBG protocol includes patients with high-risk neuroblastoma who failed to achieve an adequate partial remission after induction chemotherapy. High doses of I-131 mIBG, combined with topotecan are administered [70] to deliver a total combined whole-body dose of 4.0 Gy in two fractions. A stem-cell rescue is required after the second fraction. Relatively simple dosimetry is performed after the first fraction, calculating the activity to be administered in the second fraction. This allows a very homogeneous total activity dose to the patients and better assessment of the relevant parameters, i.e. whole-body and tumor doses. The feasibility of this protocol was recently tested in a phase I study in eight children [69].

Phaeochromocytoma is a rare disease arising from the adrenal gland, mainly occurring in adults [74]. It is usually benign, but early recognition of malignant phaeochromocytoma is critical to avoid significant morbidity

and mortality. In a small study, I-131 mIBG therapy was evaluated in 12 patients with malignant phaeochromocytoma [75]. Three patients were in CR and alive without evidence of disease after a mean follow-up of 45 months. Seven patients were in partial remission (two subsequently died of disease), two had progressive disease (both died of disease). Grade 3 thrombocytopenia was observed after 79% of cases and grade 3 and 4 granulocytopenia in 53% and 19% of cases. All patients had stem cells harvested before therapy, but only one required stem-cell return.

peptide receptor radionuclide therapy

Neuroendocrine tumors, which include pancreatic islet cell tumors, nonfunctioning neuroendocrine pancreatic tumors and carcinoids, are usually slow growing. The overexpression of somatostatin receptors enables treatment of tumor hypersecretion and of primary and metastatic lesion growth due to postreceptor signaling, triggered by the receptor–ligand internalization [76–79]. Treatment with somatostatin analogues yields symptomatic and biochemical responses in 73% and 77% of patients, respectively, but only 3%–5% objective responses are encountered in neuroendocrine tumors.

As a consequence of the scintigraphic localization of neuroendocrine tumors with radiolabeled somatostatin analogues, therapeutic approaches with radiolabeled peptides were developed. Peptide receptor radionuclide therapy (PRRT) can deliver radiation doses to tumors, which are adequate to achieve volume reduction [80]. The biological basis of PRRT is the receptor-mediated internalization and intracellular retention of the radiopeptide. Several clinical trials indicated that PRRT with radiolabeled somatostatin analogues is among the promising newly developed targeted tools in neuroendocrine tumors [81].

Initial studies were performed with the administration of high doses of the radiopeptide [^{111}In -DTPA⁰]-octreotide. Objective responses were rare due to the short range of the emission and therefore the short tissue penetration of the particles (nanometers to micrometers). Among 40 patients treated with cumulative doses of 20–160 GBq, one partial remission, six minor remissions and 14 stabilization of disease were reported. Mild hematological toxicity was observed, but three cases of myelodysplastic syndrome (MDS) or leukemia occurred in the patients treated with high activities (>100 GBq). In another study in 27 patients with gastroenteropancreatic neuroendocrine tumors, partial responses (more than 50% reduction in size) occurred in two of 26 patients with measurable disease. Renal insufficiency was reported in one patient, although possibly not treatment related [82, 83].

The radiopeptide that has been most extensively studied is [^{90}Y -DOTA⁰,Tyr³]-octreotide. Despite differences in clinical phase I–II protocols from different centers, CR and partial remission were observed in 10%–30% of patients, a rate undoubtedly higher than that obtained with [^{111}In -DTPA⁰]-octreotide. Moreover, survival of patients with metastatic gastroenteropancreatic neuroendocrine tumors was longer after [^{90}Y -DOTA⁰,Tyr³]-octreotide than [^{111}In -DTPA⁰]-octreotide [84]. In a first report, 29 patients were treated with a dose-escalating scheme consisting in four or more cycles of

[Y-90-DOTA⁰,Tyr³]-octreotide with cumulative activities. Twenty of these patients showed a disease stabilization, two had partial remission, four minor remission and three progressed [85]. In a subsequent study, 39 patients were treated with four equal intravenous injections, for a total of 7.4 GBq/m² of [Y-90-DOTA⁰,Tyr³]-octreotide [86]. The objective response rate was 23%, with CR in two patients, partial remission in seven and stabilization in 27. Neuroendocrine pancreatic tumors (13 patients) showed a higher objective response rate (38%). A significant reduction of clinical symptoms was recorded. Toxicity was generally mild and involved the kidney and the bone marrow. However, renal insufficiency was reported in five patients not receiving renal protection with amino acids during the therapy, while severe hematological toxicity occurred in those patients treated with high cumulative activities.

Dosimetric and dose-escalating studies with [⁹⁰Y-DOTA⁰,Tyr³]-octreotide, with and without renal protection showed no major acute reactions up to an administered dose of 5.55 GBq per cycle [87]. Reversible grade 3 hematological toxicity was found in 43% of patients injected with 5.18 GBq, which was defined as the MTD per cycle. None of the patients developed acute or delayed kidney toxicity, although follow-up was short. Partial and complete responses (according to the WHO standard criteria) were reported in 28% of 87 patients with neuroendocrine tumors [87]. In a multicenter phase 1 study, 60 patients received escalating doses up to 14.8 GBq/m² in four cycles or up to 9.3 GBq/m² in a single dose, without reaching the maximum tolerated single dose. All patients received renal protection. Three patients had DLT (liver toxicity, grade 4 thrombocytopenia and MDS). Four of 54 patients (8%) treated with the highest dose had partial response and seven patients (13%) had minor responses. The median time to progression (TtP) in the 44 patients with SD, minor or partial response was 30 months. Significant biochemical and symptomatic responses in functioning tumors were recorded [88, 89].

The newer somatostatin analogue [DOTA⁰,Tyr³]-octreotate has a nine-fold higher affinity for the somatostatin receptor subtype 2 compared with [DOTA⁰,Tyr³]-octreotide [76]. In a preliminary report, 35 patients with neuroendocrine gastroenteropancreatic tumors were treated with escalating doses of [Lu-177-DOTA⁰,Tyr³]-octreotate, resulting in complete and partial responses in 38% of patients. No serious side-effects were observed [90]. In a subsequent study, 131 patients with somatostatin receptor-positive tumors were treated with up to a cumulative dose of 22.2–29.6 GBq of [¹⁷⁷Lu-DOTA⁰]-Tyr³-octeotate [91]. CR was observed in three patients (2%), partial remission in 32 (26%), minor response in 24 (19%) and SD in 44 patients (35%), while 22 patients (18%) progressed. Better responses were more frequent in case of high uptake on baseline In-111-DTPA-octreotide scintigraphy and in case of a limited number of liver metastases, while progression was significantly more frequent in patients with a low performance score and extensive disease at enrollment. Median TtP was >36 months, comparing favorably to chemotherapy. One patient developed renal insufficiency and another patient developed hepatorenal syndrome. Severe hematological toxicity occurred after <2% of the

administrations. In addition, [Lu-177-DOTA⁰]-Tyr³-octeotate significantly improved the global health/quality of life and various function and symptom scales in patients with metastatic gastroenteropancreatic tumors [92].

Due to their marked radiosensitivity, the kidneys are the critical organs in PRRT. Proximal tubular reabsorption of the radiopeptide and the subsequent retention in the interstitium results in renal irradiation. Given the high kidney retention of radiopeptides, positively charged molecules, such as L-lysine and/or L-arginine, are used to competitively inhibit the proximal tubular reabsorption of the radiopeptide [93–96]. Despite kidney protection, renal function loss may become clinically evident years after PRRT. A median decline in creatinine clearance of 7.3% per year was reported in patients treated with [Y-90-DOTA⁰,Tyr³]-octreotide and of 3.8% per year in patients treated with [Lu-177-DOTA⁰,Tyr³]-octreotate. Cumulative and per-cycle renal absorbed dose, age, hypertension and diabetes are considered as contributing factors to the decline of renal function after PRRT [97].

Besides renal toxicity, bone marrow involvement must be considered although it appears not to be a principal dose-limiting factor. Acute hematological toxicity grade 3 or 4 is not uncommon, especially after [Y-90-DOTA⁰,Tyr³]-octreotide, and the possibility of a mild, but progressive impoverishment in bone marrow reserves has to be considered in repeated cycles [96]. In addition, MDS or overt leukemia may develop in patients receiving high bone marrow doses, especially in those previously treated with alkylating agents [81].

The majority of the studies with [Y-90-DOTA⁰,Tyr³]-octreotide are designed as phase I–II trials, thus not specifically addressing efficacy. In addition, the rates of tumor remission after [Y-90-DOTA⁰,Tyr³]-octreotide treatment vary due to different administered doses and dosage schemes, as well as inhomogeneous patient characteristics, such as tumor type, tumor load and liver involvement. Uniform pathology-oriented phase II trials are required to assess the potential of peptide receptor radionuclide therapy. [91]. Furthermore, to establish which treatment scheme and which radiolabeled somatostatin analogue or combination is optimal, randomized clinical trials comparing different treatments are needed.

radionuclide therapy of liver tumors and metastases

Liver tumors are a very important cause of morbidity and mortality worldwide. For hepatocellular carcinoma (HCC), resection or liver transplantation is the only curative treatment available in the absence of extrahepatic metastases. However, only 10%–15% of patients are eligible. Systemic chemotherapy is generally no treatment option. In liver metastases of adenocarcinoma, multimodality treatment is employed to increase survival including surgery, systemic chemotherapy and a wide variety of locoregional therapies, such as percutaneous local ablative techniques (radiofrequency ablation, laser coagulation, ethanol injection, cryotherapy, microwave coagulation therapy) and transarterial regional techniques (hepatic artery chemotherapy (HAC), transarterial chemoembolization (TACE), transarterial radionuclide

therapy, vena porta embolization, isolated hepatic chemoperfusion). The big advantage of the locoregional administration of agents is the much higher dose that can be achieved in a single treatment.

Transarterial hepatic radionuclide therapy for HCC and liver metastases dates back to the early 70s, when albumin colloids labeled with Phosphorus-32 were first used. One line of research has been the further development of such micrometer-sized particles. When injected into a hepatic artery, such particles preferentially lodge in the hypervascularity of liver tumors (small arterioles, capillary sinusoids) and internally irradiate the neighboring tumor tissue. By the virtue of the dual blood supply, whereby the hepatic artery mainly perfuses tumors while the normal parenchyma is mainly perfused via the portal vein, a selective irradiation is achieved by the short ranged beta-emitting isotopes attached to the particle. Today, two of these products are commercially available, i.e. resin microspheres (SIR-Spheres[®], Sirtex, Bonn, Germany) and glass spheres (Theraspheres[®], Nordion, Fleurus, Belgium), both labeled with Y-90. Another agent, lipiodol is a fatty acid ester derivative of naturally occurring iodine-rich seed oil which was previously widely used as computed tomography contrast agent. Lipiodol labeled with I-131 is commercially available (Lipiodis[®], Schering S.A., Berlin, Germany). This oily substance is trapped in the tortuous tumor vessels but, contrary to the spheres, is also taken up by tumor cells by endocytosis. Figure 3 shows the accumulation of I-131-lipiodol after intraarterial administration in a patient with HCC.

Important advantages of radionuclide therapy for liver tumors are its favorable toxicity profile and the feasibility of combination with other therapies such as systemic chemotherapy and limited liver resection without major toxicity. Serious side-effects may occur in ~5% (16/319) of patients for I-131-lipiodol. Grade 3 and 4 toxicity occurs in 7% (23/336) of patients for SIR-spheres therapy. Furthermore, treating the whole liver makes it more suitable for multiple tumors as compared with local ablative strategies such as radiofrequency ablation. Especially, microscopic subclinical tumors are also effectively treated with this approach. The feasibility of this has been demonstrated experimentally and clinically [98].

I-131-lipiodol therapy has not been used in recent years for liver metastases after early disappointing results [99]. This may be related to its lower cellular uptake, its lower particle radiation range and subsequently lower cross-fire radiation effects in larger tumors. In HCC, the largest experience has been with I-131-lipiodol as a single agent in palliative treatment of inoperable cases. A collection of publications between 1986 and 2002 included 319 patients [100–103]. Overall, the average radiological response rate of these was 28% (range 13%–100%) and the average 1-year survival 31%. As HCC has a median survival of only a few months, it appears that this treatment can extend survival. However, the effect on survival remains uncertain as only one small study randomized patients in comparison with best medical support. [104]. This study showed a significant difference in survival at 3 and 6 months (71% versus 10% and 48% versus 0%), but there was no survival at 12 months in both groups. However, this may be

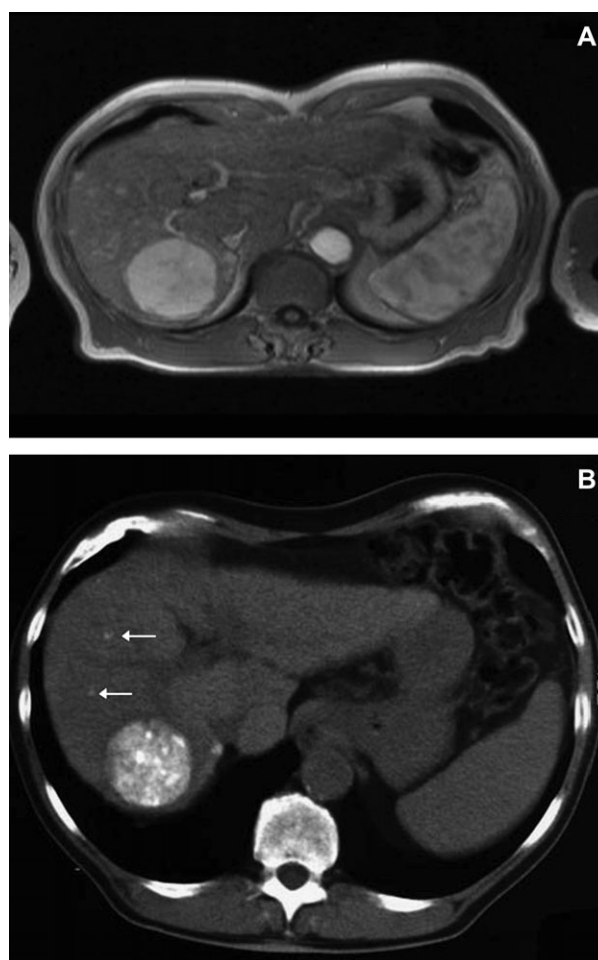

Figure 3. (A) Pretherapeutic T1-weighted magnetic resonance imaging (MRI) following gadolinium contrast in arterial phase showing a large, inoperable hepatocellular carcinoma (HCC) tumor in the right liver lobe. (B) High specific targeting is demonstrated on the computed tomography (CT) scan of the liver performed 7 days after administration of 2.2 GBq (60 mCi) I-131-lipiodol via selective cannulation of the right hepatic artery. In addition, very small, subclinical lesions are also targeted (arrows).

related to the grave prognosis of portal thrombosis, as observed by others [101]. One large prospective randomized study comparing I-131-lipiodol with TACE observed similar response rates and survival, but far better tolerability of I-131-lipiodol (severe side-effects in 3% after I-131-lipiodol versus 29% after TACE; six treatment-related deaths in the TACE group within 15 days after treatment, but no mortality in the I-131-lipiodol group) [105].

More recently, I-131-lipiodol therapy has been used as adjuvant therapy after resection. A pilot study in 43 randomized patients reported 28.5% of recurrences in the treated group versus 59% in the untreated control group with a 3-year survival of 86% and 46%, respectively ($P = 0.04$) [98]. This study was criticized for a premature termination, but subsequently it has been supported by nonrandomized, retrospective studies [106, 107]. Low-range isotopes such as I-131 may be more suitable for these patients with minimal residual disease, as a larger fraction of the radiation energy will

be absorbed within the boundaries of the tumor as compared with long-range isotopes such as Y-90 that may irradiate to a larger fraction beyond such very small tumor cell clusters.

Two studies have piloted the neo-adjuvant use of I-131-lipiodol before liver transplantation [108, 109]. Objective radiological response in the first study was 50%. The second study reported 1- and 3-year recurrence-free survival rates of 91% and 83%, respectively. These figures are very promising, probably also because of the limited disease in these patients. Larger, randomized studies are needed to assess its value. Given the lack of liver donors, the most important role may be in preventing patients to dropout because of tumor progression while on the waiting list for transplantation.

A very interesting product development in lipiodol therapy is the recent use of the isotope Re-188, which yields higher dose rates and is readily available via a generator [110–112]. As no high-energy gamma rays are emitted, there is no need for hospitalization and isolation for radiation protection.

SIR-spheres therapy (SIRT) has been used mainly to treat liver metastases of CRC [113]. Recently, promising preliminary results have also been reported for small groups of patients with breast cancer metastases and HCC [114]. An early study by Gray et al. [115] in patients with CRC liver metastases reported a significant benefit in a phase III randomized trial in 74 patients in favor of HAC plus SIR-spheres, as compared with HAC alone. Objective response was 44% versus 17%, median TtP 15.9 versus 9.7 months and a trend for improved survival (39% versus 29% after 2 years). Given this beneficial effect of combined chemotherapy and radionuclide therapy, SIRT has been studied in combination with standard systemic chemotherapy. In the first study, 21 untreated patients were randomized to 5-FU plus leucovorin alone or combined with one cycle of SIRT. The results of the combined therapy were impressively different: objective response 73% versus 0%, median TtP 18.6 versus 3.6 months, without differences in grade 3/4 toxicity and quality of life [116]. In further studies by the same group, the combination of SIR-spheres with irinotecan or FOLFOX showed similar preliminary results [117, 118]. In the former trial, TtP in the liver was 9.9 months (range 1.5–27+), anywhere 6.0 months (1.5–15+) with the dominant site of progression being the lungs. Median survival in this challenging patient group was 13.6 months (range 2.8–34+), which compared favorably to phase III data from the literature of 6.4–9.4 months.

Another option is the use of SIRT before or after resection of hepatic tumors. Data from 226 tumors in 64 clinical trial patients show a median tumor decrease of 60%, irrespective the size, while >20% clinically disappear, the largest tumor 10 cm in diameter. Downstaging to allow resection was evident in 20% of first-line patients. These seem favorable prerequisites for further development of this indication. The future challenge is the optimal integration of locoregional radionuclide therapy into the increasing number of surgical, chemotherapeutic and targeted treatment options.

conclusions

In recent years, significant developments in the application of targeted radionuclide therapy have taken place, even in the

well-established I-131 treatment of thyroid cancer. New treatment modalities, such as radiolabeled antibodies and peptides, targeting specific antigens or receptors have been introduced in the clinic. Local application of radiopharmaceuticals in liver tumors may become an asset to improve the still limited survival. The concept of combining therapeutic radiopharmaceuticals with other treatment modalities is more extensively explored. A gradual shift from treating patients with bulky disease to patients with minimal residual disease, for which radionuclide-based therapy is most suitable, is continuously considered.

references

- Schlumberger MJ. Papillary and follicular thyroid carcinoma. *N Engl J Med* 1998; 338: 297–306.
- Mazzaferri EL. An overview of the management of papillary and follicular thyroid carcinoma. *Thyroid* 1999; 9: 421–442.
- Sherman SI. Thyroid cancer. *Lancet* 2003; 361: 501–511.
- Bal CS, Kumar A, Pant GS. Radioiodine dose for remnant ablation in differentiated thyroid carcinoma: a randomized clinical trial in 509 patients. *J Clin Endocrinol Metab* 2004; 89: 1666–1673.
- Schmutzler C, Kohrle J. Implications of the molecular characterization of the sodium-iodide symporter (NIS). *Exp Clin Endocrinol Diabetes* 1998; 106 (Suppl 3): 1–10.
- Dohan O, De la Vieja A, Paroder V et al. The sodium/iodide symporter (NIS): characterization, regulation, and medical significance. *Endocr Rev* 2003; 24: 48–77.
- Beierwaltes WH. The treatment of thyroid carcinoma with radioactive iodine. *Semin Nucl Med* 1978; 8: 79–94.
- Maxon HR, Englaro EE, Thomas SR et al. Radioiodine-131 therapy for well differentiated thyroid cancer—a quantitative radiation dosimetric approach: outcome and validation in 85 patients. *J Nucl Med* 1992; 33: 1132–1136.
- De Keizer B, Brans B, Hoekstra A et al. Tumour dosimetry and response in patients with metastatic differentiated thyroid cancer using recombinant human thyrotropin before radioiodine therapy. *Eur J Nucl Med Mol Imaging* 2003; 30: 367–373.
- Rubino C, de Vathaire F, Dottorini ME et al. Second primary malignancies in thyroid cancer patients. *Br J Cancer* 2003; 89: 1638–1644.
- Pacini F, Ladenson PW, Schlumberger M et al. Radioiodine ablation of thyroid remnants after preparation with recombinant human thyrotropin in differentiated thyroid carcinoma: results of an international, randomized, controlled study. *J Clin Endocrinol Metab* 2006; 9: 926–932.
- Luster M, Lippi F, Jarzab B et al. rhTSH-aided radioiodine ablation and treatment of differentiated thyroid carcinoma: a comprehensive review. *Endocr Relat Cancer* 2005; 12: 49–64.
- Simon D, Korber C, Krausch M et al. Clinical impact of retinoids in redifferentiation therapy of advanced thyroid cancer: final results of a pilot study. *Eur J Nucl Med* 2002; 29: 775–782.
- Grüning T, Tiepolt C, Zophel K et al. Retinoic acid for redifferentiation of thyroid cancer—does it hold its promise? *Eur J Endocrinol* 2003; 148: 395–402.
- Haugen BR, Larson LL, Pugazhenthi U et al. Retinoic acid and retinoid X receptors are differentially expressed in thyroid cancer and thyroid carcinoma cell lines and predict response to treatment with retinoids. *J Clin Endocrinol Metab* 2004; 89: 272–280.
- Coiffier B, Lepage E, Briere J et al. CHOP chemotherapy plus rituximab compared with CHOP alone in elderly patients with diffuse large-B-cell lymphoma. *N Engl J Med* 2002; 346: 235–242.
- Kaminski MS, Zelenetz AD, Press OW et al. Pivotal study of iodine I-131 tositumomab for chemotherapy-refractory low-grade or transformed B-cell non-Hodgkin's lymphomas. *J Clin Oncol* 2001; 19: 3918–3928.

18. Witzig TE, Gordon LI, Cabanillas F et al. Randomized controlled trial of yttrium-90-labeled ibritumomab tiuxetan radioimmunotherapy versus rituximab immunotherapy for patients with relapsed or refractory low-grade, follicular, or transformed B-cell non-Hodgkin's lymphoma. *J Clin Oncol* 2002; 20: 2453–2463.
19. Davis TA, Kaminski MS, Leonard JP et al. The radioisotope contributes significantly to the activity of radioimmunotherapy. *Clin Cancer Res* 2004; 10: 7792–7798.
20. Kaminski MS, Tuck M, Estes J et al. 131I-tositumomab therapy as initial treatment for follicular lymphoma. *N Engl J Med* 2005; 352: 441–449.
21. Linden O, Hindorf C, Cavallin-Stahl E et al. Dose-fractionated radioimmunotherapy in non-Hodgkin's lymphoma using DOTA-conjugated, 90Y-radiolabeled, humanized anti-CD22 monoclonal antibody, epratuzumab. *Clin Cancer Res* 2005; 11: 5215–5222.
22. Leonard JP, Coleman M, Ketas J et al. Combination antibody therapy with epratuzumab and rituximab in relapsed or refractory non-Hodgkin's lymphoma. *J Clin Oncol* 2005; 23: 5044–5051.
23. McDevitt MR, Ma D, Lai LT et al. Tumor therapy with targeted atomic nanogenerators. *Science* 2001; 294: 1537–1540.
24. Jurcic JG. Immunotherapy for acute myeloid leukemia. *Curr Oncol Rep* 2005; 7: 339–346.
25. Linden O, Kurkus J, Garkavij M et al. A novel platform for radioimmunotherapy: extracorporeal depletion of biotinylated and 90Y-labeled rituximab in patients with refractory B-cell lymphoma. *Cancer Biother Radiopharm* 2005; 20: 457–466.
26. Johnson TA, Press OW. Therapy of B-cell lymphomas with monoclonal antibodies and radioimmunocjugates: the Seattle experience. *Ann Hematol* 2000; 79: 175–182.
27. Scheidhauer K, Wolf I, Baumgartl HJ et al. Biodistribution and kinetics of (131I)-labelled anti-CD20 MAB IDEC-C2B8(rituximab) in relapsed non-Hodgkin's lymphoma. *Eur J Nucl Med Mol Imaging* 2002; 29: 1276–1282.
28. Nademanee A, Forman S, Molina A et al. A phase 1/2 trial of high-dose yttrium-90-ibritumomab tiuxetan in combination with high-dose etoposide and cyclophosphamide followed by autologous stem cell transplantation in patients with poor-risk or relapsed non-Hodgkin lymphoma. *Blood* 2005; 106: 2896–2902.
29. Weiden PL, Breit HB, Press OW et al. Pretargeted radioimmunotherapy (PRIT) for treatment of non-Hodgkin's lymphoma (NHL): initial phase I/II study results. *Cancer Biother Radiopharm* 2000; 15: 15–29.
30. Forero A, Weiden PL, Vose JM et al. Phase 1 trial of a novel anti-CD20 fusion protein in pretargeted radioimmunotherapy for B-cell non-Hodkin lymphoma. *Blood* 2004; 104: 227–236.
31. Jain RK. Physiological barriers to delivery of monoclonal antibodies and other macromolecules in tumors. *Cancer Res* 1990; 50 (Suppl 3): 814s–819s.
32. Behr TM, Sharkey RM, Juweid ME et al. Phase I/II clinical radioimmunotherapy with an iodine-131-labeled anti-carcinoembryonic antigen murine monoclonal antibody IgG. *J Nucl Med* 1997; 38: 858–870.
33. Behr TM, Salib AL, Liersch T et al. Radioimmunotherapy of small volume disease of colorectal cancer metastatic to the liver: preclinical evaluation in comparison to standard chemotherapy and initial results of a phase I clinical study. *Clin Cancer Res* 1999; 5 (Suppl 10): 3232s–3242s.
34. Behr TM, Liersch T, Greiner-Bechert L et al. Radioimmunotherapy of small-volume disease of metastatic colorectal cancer. *Cancer* 2002; 94: 1373–1381.
35. Hajjar G, Sharkey RM, Burton J et al. Phase I radioimmunotherapy trial with iodine-131-labeled humanized MN-14 anticarcinoembryonic antigen monoclonal antibody in patients with metastatic gastrointestinal and colorectal cancer. *Clin Colorectal Cancer* 2002; 2: 31–42.
36. Liersch T, Meller J, Kulle B et al. Phase II trial of carcinoembryonic antigen radioimmunotherapy with ¹³¹I-labetuzumab after salvage resection of colorectal metastases in the liver: five-year safety and efficacy results. *J Clin Oncol* 2005; 23: 6763–6770.
37. Wong JY, Shibata S, Williams LE et al. A Phase I trial of 90Y-anti-carcinoembryonic antigen chimeric T84.66 radioimmunotherapy with 5-fluorouracil in patients with metastatic colorectal cancer. *Clin Cancer Res* 2003; 9: 5842–5852.
38. Bombardieri E, Ferrari L, Spinelli A et al. Radioimmunotherapy of ovarian cancer with radiolabelled monoclonal antibodies: biological basis, present status and future perspectives. *Anticancer Res* 1997; 17: 1719–1729.
39. Nicholson S, Gooden CS, Hird V et al. Radioimmunotherapy after chemotherapy compared to chemotherapy alone in the treatment of advanced ovarian cancer: a matched analysis. *Oncol Rep* 1998; 5: 223–226.
40. Verheijen RH, Massuger LF, Benigno BB et al. Phase III trial of intraperitoneal therapy with yttrium-90-labeled HMFG1 murine monoclonal antibody in patients with epithelial ovarian cancer after a surgically defined complete remission. *J Clin Oncol* 2006; 24: 571–578.
41. DeNardo SJ. Radioimmunodetection and therapy of breast cancer. *Semin Nucl Med* 2005; 35: 143–151.
42. Brouwers AH, Mulders PF, de Mulder PH et al. Lack of efficacy of two consecutive treatments of radioimmunotherapy with 131I-cG250 in patients with metastasized clear cell renal cell carcinoma. *J Clin Oncol* 2005; 23: 6540–6548.
43. Divgi CR, O'Donoghue JA, Welt S et al. Phase I clinical trial with fractionated radioimmunotherapy using 131I-labeled chimeric G250 in metastatic renal cancer. *J Nucl Med* 2004; 45: 1412–1421.
44. Boerman OC, van Schaijk FG, Oyen WJ et al. Pretargeted radioimmunotherapy of cancer: progress step by step. *J Nucl Med* 2003; 44: 400–411.
45. Goldenberg DM, Sharkey RM, Paganelli G et al. Antibody pretargeting advances cancer radioimmunodetection and radioimmunotherapy. *J Clin Oncol* 2006; 24: 823–834.
46. Chatal JF, Campion L, Kraeber-Bodere F et al. Survival improvement in patients with medullary thyroid carcinoma who undergo pretargeted anti-carcinoembryonic-antigen radioimmunotherapy: a collaborative study with the French Endocrine Tumor Group. *J Clin Oncol* 2006; 24: 1705–1711.
47. Sharkey RM, Cardillo TM, Rossi EA et al. Signal amplification in molecular imaging by pretargeting a multivalent, bispecific antibody. *Nature Med* 2005; 11: 1250–1255.
48. Hattner RS, Huberty JP, Engelstad BL et al. Localization of m-iodo (I-131) benzylguanidine in neuroblastoma. *AJR* 1984; 143: 373–374.
49. Nakajo M, Shapiro B, Copp J et al. The normal and abnormal distribution of the adrenomedullary imaging agent m[¹³¹I]iodobenzylguanidine (I-131 MIBG) in man: evaluation by scintigraphy. *J Nucl Med* 1983; 24: 672–682.
50. Shapiro B, Copp JE, Sisson JC et al. Iodine-131 meta iodobenzylguanidine for the locating of suspected pheochromocytomas: experience in 400 cases. *J Nucl Med* 1985; 26: 576–585.
51. Weiland DM, Wu J, Brown LE et al. Radiolabeled adrenergic neuron-blocking agents: adrenomedullary imaging with 131I meta-iodobenzylguanidine. *J Nucl Med* 1980; 21: 349–353.
52. Khafagi FA, Shapiro B, Gross MD. The adrenal gland. In Maisey MN, Britton KE, Gilday DL (eds): *Clinical Nuclear Medicine*. London, UK: Chapman & Hall 1989; 271–291.
53. Lumbroso JD, Guermazi F, Hartmann O et al. Meta-iodobenzylguanidine (MIBG) scans in neuroblastoma: sensitivity and specificity, a review of 115 scans. *Prog Clin Biol Res* 1988; 271: 689–705.
54. Beierwaltes WH. Treatment of neuroblastoma with 131I-MIBG: dosimetric problems and perspectives. *Med Pediatr Oncol* 1987; 15: 188–191.
55. Kinnier-Wilson LM, Draper GJ. Neuroblastoma, its natural history and prognosis: a study of 487 cases. *Br Med J* 1974; 3: 301–307.
56. Öberg K. Advances in chemotherapy and biotherapy of endocrine tumors. *Curr Opin Oncol* 1998; 10: 58–65.
57. Giammarile F, Lumbroso J, Ricard M et al. Radioiodinated metaiodobenzylguanidine in neuroblastoma: influence of high dose on tumour site detection. *Eur J Nucl Med* 1995; 22: 1180–1183.
58. Lumbroso J, Hartmann O, Schlumberger M. Therapeutic use of [¹³¹I]metaiodobenzyl-guanidine in neuroblastoma: a phase II study in 26 patients. *J Nucl Biol Med* 1991; 35: 220–223.
59. Hoefnagel CA, Voute PA, DeKraker J et al. Radionuclide diagnosis and therapy of neural crest tumors using iodine-131 MIBG. *J Nucl Med* 1987; 28: 308–314.

60. Hoefnagel CA, De Kraker J, Valdes Olmos RA et al. 131 MIBG. as a first-line treatment in high-risk neuroblastoma patients. *Nucl Med Commun* 1994; 15: 712–717.
61. De Kraker J, Hoefnagel CA, Caron H et al. First-line targeted radiotherapy, a new concept in the treatment of advanced stage neuroblastoma. *Eur J Cancer* 1995; 31A: 600–602.
62. Miano M, Garaventa A, Pizitola MR et al. Megatherapy combining 131I-metaiodobenzylguanidine and high-dose chemotherapy with hematopoietic progenitor cell rescue for neuroblastoma. *Bone Marrow Transplant* 2001; 27: 571–574.
63. Goldberg SS, DeSantes K, Huberty JP et al. Engraftment after myeloablative doses of 131I-mIBG followed by autologous bone marrow transplantation for treatment of refractory neuroblastoma. *Med Pediatr Oncol* 1998; 30: 339–346.
64. Matthay KK, DeSantes K, Hasegawa B et al. Phase I dose escalation of 131I-mIBG with autologous bone marrow support in refractory neuroblastoma. *J Clin Oncol* 1998; 16: 229–236.
65. Meller S. Targeted radiotherapy for neuroblastoma. *Arch Dis Child* 1997; 77: 389–391.
66. Mastrangelo S, Tornesello A, Diociaiuti L et al. Treatment of advanced neuroblastoma: feasibility and therapeutic potential of a novel approach combining 131I-mIBG and multiple drug chemotherapy. *Br J Cancer* 2001; 84: 460–464.
67. Yanik GA, Levine JE, Matthay KK et al. Pilot study of iodine-131-metaiodobenzylguanidine in combination with myeloablative chemotherapy and autologous stem-cell support for the treatment of neuroblastoma. *J Clin Oncol* 2002; 20: 2142–2149.
68. Howard JP, Maris JM, Kersun LS et al. Tumor response and toxicity with multiple infusions of high dose 131I-mIBG for refractory neuroblastoma. *Pediatr Blood Cancer* 2005; 44: 232–239.
69. Gaze MN, Chang YC, Flux GD et al. Feasibility of dosimetry-based high-dose 131I-metaiodobenzylguanidine with topotecan as a radiosensitizer in children with metastatic neuroblastoma. *Cancer Biother Radiopharm* 2005; 20: 195–199.
70. McCluskey AG, Boyd M, Ross SC et al. [131I]meta-iodobenzylguanidine and topotecan combination treatment of tumors expressing the noradrenaline transporter. *Clin Cancer Res* 2005; 11: 7929–7937.
71. DuBois SG, Messina J, Maris JM et al. Hematological toxicity of high-dose iodine-131-metaiodobenzylguanidine therapy for advanced neuroblastoma. *J Clin Oncol* 2004; 22: 2452–2460.
72. Lashford LS, Lewis IJ, Fielding SL et al. Phase I/II study of iodine-131 metaiodobenzylguanidine in chemoresistant neuroblastoma: a United Kingdom Children's Cancer Study Group investigation. *J Clin Oncol* 1992; 10: 1889–1896.
73. Matthay KK, Panina C, Huberty J et al. Correlation of tumor and whole-body dosimetry with tumor response and toxicity in refractory neuroblastoma treated with (131I)-mIBG. *J Nucl Med* 2001; 42: 1713–1721.
74. Remine WH, Chong GC, van Heerde JA et al. Current management of pheochromocytoma. *Ann Surg* 1974; 179: 740–748.
75. Rose B, Matthay KK, Price D et al. High-dose 131I-mIBG therapy for 12 patients with malignant pheochromocytoma. *Cancer* 2003; 98: 239–248.
76. Reubi JC, Schar JC, Waser B et al. Affinity profiles for human somatostatin receptor subtypes SST1–SST5 of somatostatin radiotracers selected for scintigraphic and radiotherapeutic use. *Eur J Nucl Med* 2000; 27: 273–282.
77. Reubi JC, Waser B, Schaer JC et al. Somatostatin receptor sst1–sst5 expression in normal and neoplastic human tissues using receptor autoradiography with subtype-selective ligands. *Eur J Nucl Med* 2001; 28: 836–846.
78. Krenning EP, Kwekkeboom DJ, Bakker WH et al. Somatostatin receptor scintigraphy with [111In-DTPA-D-Phe1]- and [123I-Tyr3]-octreotide: the Rotterdam experience with more than 1000 patients. *Eur J Nucl Med* 1993; 20: 716–731.
79. Lamberts SW, van der Lely AJ, de Herder WW et al. Octreotide. *N Engl J Med* 1996; 334: 246–254.
80. Cremonesi M, Ferrari M, Zoboli S et al. Biokinetics and dosimetry in patients administered with (111In-DOTA-Tyr3)-octreotide: implications for internal radiotherapy with (90Y-DOTATOC). *Eur J Nucl Med* 1999; 26: 877–886.
81. Kwekkeboom DJ, Mueller-Brand J, Paganelli G et al. Overview of results of peptide receptor radionuclide therapy with 3 radiolabeled somatostatin analogs. *J Nucl Med* 2005; 46 (Suppl 1): 62S–66S.
82. Valkema R, De Jong M, Bakker WH et al. Phase I study of peptide receptor radionuclide therapy with [111In-DTPA]octreotide: the Rotterdam experience. *Semin Nucl Med* 2002; 32: 110–122.
83. Anthony LB, Woltering EA, Espanan GD et al. Indium-111-pentetreotide prolongs survival in gastroenteropancreatic malignancies. *Semin Nucl Med* 2002; 32: 123–132.
84. Valkema R, Pauwels S, Kvols LK et al. Survival and response after peptide receptor radionuclide therapy with [90Y-DOTA,Tyr3]octreotide in patients with advanced gastroenteropancreatic neuroendocrine tumors. *Semin Nucl Med* 2006; 36: 147–156.
85. Otte A, Herrmann R, Heppeler A et al. Yttrium-90 DOTATOC: first clinical results. *Eur J Nucl Med* 1999; 26: 1439–1447.
86. Waldherr C, Pless M, Maecke HR et al. Tumor response and clinical benefit in neuroendocrine tumors after 7.4 GBq (90Y)-DOTATOC. *J Nucl Med* 2002; 43: 610–616.
87. Chinol M, Bodei L, Cremonesi M et al. Receptor-mediated radiotherapy with 90Y-DOTA-D-Phe1-Tyr3-octreotide: the experience of the European Institute of Oncology group. *Semin Nucl Med* 2002; 32: 141–147.
88. Valkema R, Pauwels S, Kvols L et al. Long-term follow-up of a phase 1 study of peptide receptor radionuclide therapy (PRRT) with [90Y-DOTA,Tyr3]-octreotide in patients with somatostatin receptor positive tumours [abstract]. *Eur J Nucl Med* 2003; 32 (Suppl): S232 (Abstr 394).
89. De Jong M, Valkema R, Jamar F et al. Somatostatin receptor-targeted radionuclide therapy of tumors: preclinical and clinical findings. *Semin Nucl Med* 2002; 32: 133–140.
90. Kwekkeboom DJ, Bakker WH, Kam BL et al. Treatment of patients with gastroenteropancreatic (GEP) tumours with the novel radiolabelled somatostatin analogue [177Lu-DOTA,Tyr3]octreotate. *Eur J Nucl Med* 2003; 30: 417–422.
91. Kwekkeboom DJ, Teunissen JJ, Bakker WH et al. Radiolabeled somatostatin analog [177Lu-DOTA,Tyr3]octreotate in patients with endocrine gastroenteropancreatic tumors. *J Clin Oncol* 2005; 23: 2754–2762.
92. Teunissen JJ, Kwekkeboom DJ, Krenning EP. Quality of life in patients with gastroenteropancreatic tumors treated with [177Lu-DOTA,Tyr3]octreotate. *J Clin Oncol* 2004; 22: 2724–2729.
93. Bernard BF, Krenning EP, Breeman WA et al. D-lysine reduction of indium-111 octreotide and yttrium-90 octreotide renal uptake. *J Nucl Med* 1997; 38: 1929–1933.
94. De Jong M, Krenning EP. New advances in peptide receptor radionuclide therapy. *J Nucl Med* 2002; 43: 617–620.
95. Jamar F, Barone R, Mathieu I et al. (86Y-DOTA0)-D-Phe1-Tyr3-octreotide (SMT487)—a phase 1 clinical study: pharmacokinetics, biodistribution and renal protective effect of different regimens of amino acid co-infusion. *Eur J Nucl Med* 2003; 30: 510–518.
96. Bodei L, Cremonesi M, Grana C et al. Receptor radionuclide therapy with 90Y-[DOTA0]-Tyr3-octreotide (90Y-DOTATOC) in neuroendocrine tumours. *Eur J Nucl Med Mol Imaging* 2004; 31: 1038–1046.
97. Valkema R, Pauwels SA, Kvols LK et al. Long-term follow-up of renal function after peptide receptor radiation therapy with (90Y-DOTA(0),Tyr(3)-octreotide and (177Lu-DOTA(0), Tyr(3)-octreotate. *J Nucl Med* 2005; 46 (Suppl 1): 83S–91S.
98. Lau WY, Leung TWT, Ho SKW et al. Adjuvant intra-arterial iodine-131-labelled lipiodol for respectable hepatocellular carcinoma: a prospective randomised trial. *Lancet* 1999; 353: 797–801.
99. Bretagne JF, Raoul JL, Bourguet P et al. Hepatic artery injection of I-131-labeled lipiodol. Part II. Preliminary results of therapeutic use in patients with hepatocellular carcinoma and liver metastases. *Radiology* 1988; 168: 547–550.
100. Ho S, Lau WY, Leung TWT et al. Internal radiation therapy for patients with primary or metastatic hepatic cancer: a review. *Cancer* 1998; 83: 1894–1907.
101. De Baere T, Taourel P, Tubiana J-M et al. Hepatic intraarterial I-131 iodized oil for treatment of hepatocellular carcinoma in patients with impeded portal venous flow. *Radiology* 1999; 212: 665–668.

102. Risse JH, Grunwald F, Kersjes W et al. Intraarterial HCC therapy with I-131-Lipiodol. *Cancer Biother Radiopharm* 2000; 15: 65–70.
103. Brans B, Van Laere K, Gemmel F et al. Combining iodine-131 lipiodol therapy with low-dose cisplatin as a radiosensitiser: preliminary results in hepatocellular carcinoma. *Eur J Nucl Med* 2002; 29: 928–932.
104. Raoul JL, Guyader D, Bretagne J-F et al. Randomized controlled trial for hepatocellular carcinoma with portal vein thrombosis: intra-arterial iodine-131-iodized oil versus medical support. *J Nucl Med* 1994; 35: 1782–1787.
105. Raoul JL, Guyader D, Bretagne J-F et al. Prospective randomized trial of chemoembolisation versus intra-arterial injection of I131-labeled-iodized oil in the treatment of hepatocellular carcinoma. *Hepatology* 1997; 26: 1156–1161.
106. Partensky C, Sassolas G, Henry L et al. Intra-arterial iodine 131-labeled Lipiodol as adjuvant therapy after curative liver resection for hepatocellular carcinoma: a phase 2 clinical study. *Arch Surg* 2000; 135: 1298–1300.
107. Boucher E, Corbinais S, Rolland Y et al. Adjuvant intra-arterial injection of iodine-131-labeled lipiodol after resection of hepatocellular carcinoma. *Hepatology* 2003; 38: 1237–1241.
108. Brans B, De Winter F, Defreyne L et al. The anti-tumoural activity of neo-adjuvant intra-arterial I131-Lipiodol treatment for hepatocellular carcinoma: a pilot study. *Cancer Biother Radiopharm* 2001; 16: 333–338.
109. Raoul JL, Messner M, Boucher E et al. Preoperative treatment of hepatocellular carcinoma with intra-arterial injection of I131-labelled Lipiodol. *Br J Surg* 2003; 90: 1379–1383.
110. Sundram F, Chau TC, Onkhuudai P et al. Preliminary results of transarterial rhenium-188 HDD Lipiodol in the treatment of inoperable primary hepatocellular carcinoma. *Eur J Nucl Med Mol Imaging* 2004; 31: 250–257.
111. Lambert B, Bacher K, Defreyne L et al. Re-188-HDD/Lipiodol therapy for hepatocellular carcinoma: a phase I clinical trial. *J Nucl Med* 2005; 46: 60–66.
112. Lambert B, Bacher K, Defreyne L et al. (188)Re-HDD/lipiodol therapy for hepatocellular carcinoma: an activity escalation study. *Eur J Nucl Med Mol Imaging* 2006; 33: 344–352.
113. Stubbs S, Wickremesekera SK. Selective internal radiation therapy (SIRT): a new modality for treating patients with colorectal liver metastases. *HPB* 2004; 6: 133–139.
114. Murthy R, Nunez R, Szklaruk J et al. Yttrium-90 microsphere therapy for hepatic malignancy: devices, indications, technical considerations and potential complications. *Radiographics* 2005; 25 (Suppl 1): S41–S55.
115. Gray B, Van Hazel G, Hope M et al. Randomised trial of SIR-spheres plus chemotherapy vs. chemotherapy alone for treating patients with liver metastases for primary large bowel cancer. *Ann Oncol* 2001; 12: 1711–1720.
116. Van Hazel G, Blackwell A, Anderson J et al. Randomized phase 2 trial of SIR-spheres plus fluorouracil/leucovorin chemotherapy versus fluorouracil/leucovorin alone in advanced colorectal cancer. *J Surg Oncol* 2004; 88: 78–85.
117. Goldstein D, Van Hazel G, Pavlakis N, Olver I. Selective Internal Radiation Therapy (SIRT) plus systemic chemotherapy with irinotecan. A phase I dose escalation study. *J Clin Oncol* 2005; 23: 16S (Abstr 3701).
118. Van Hazel G, Price D, Bower G et al. Selective internal radiation therapy (SIRT) for liver metastases with concomitant systemic oxaliplatin, 5-fluorouracil and folinic acid: a phase I/II dose escalation study. *J Clin Oncol* 2005; 23: 16S (Abstr 3657).