

SCIENTIFIC REPORTS



OPEN

Decreased oxygen saturation levels in neonates with transposition of great arteries: Impact on appearance of cerebral veins in susceptibility-weighted imaging

Rajeev Kumar Verma^{1,2}, Desislava Keller¹, Sebastian Grunt³, Sandra Bigi³, Christian Weisstanner¹, Roland Wiest¹, Jan Gralla¹, Damian Hutter⁴ & Bendicht Wagner⁵

Purpose of this study was to investigate a potential correlation between the pattern of cerebral veins (CV) on susceptibility-weighted imaging (SWI) and blood oxygen saturation, as well as preoperative brain injury, in neonates with transposition of the great arteries (TGA). Eleven neonates with TGA underwent MRI preoperatively, including SWI, T1- and T2-weighted scans. Images were retrospectively evaluated and appearance of CV was graded from 0 (normal appearance) to 3 (severe prominent appearance). White matter injuries (WMI) and strokes were analysed. Results were correlated with preductal arterial oxygen saturation. As findings one subject showed a normal CV appearance (grade 0) whereas 10 showed pathological prominent CV (grades 1–3); median 2. Mean oxygen saturation ranged between 67.5% and 89.0% (median 81.0%). CV grade and mean oxygen saturation correlated significantly ($p = 0.011$). WMI were absent in 5 cases, mild in 4, and moderate in 2 cases. We conclude, that SWI has the potential to be used to estimate the current hypoxic burden on brain tissue in TGA newborns by assessing the prominence of the CV.

Severe congenital heart disease (CHD) is a common cause of childhood morbidity with a prevalence of 8 per 1000 live births in Europe¹. Advances in diagnostics, cardiac surgery and intensive care medicine have significantly reduced mortality by enabling early surgical repair of most severe defects^{2,3}. In neonates with transposition of the great arteries (TGA), the neonatal arterial switch operation for correction is widely performed because it has good cardiovascular and survival outcomes. However, neurodevelopmental disabilities have emerged as the most common long-term complication of CHD in the surviving subjects^{4,5}. Neurocognitive impairment affects many functions, e.g. executive function, motor development, memory and attention^{6,7}. More than 50% of neonates with CHD show neurological abnormalities preoperatively⁸. Conventional MRI studies showed that brain injury with white matter lesions and cerebral strokes occurred before surgery in newborns with CHD^{9–14}. A possible cause is preoperative hypoxia^{15–17}. Studies using advanced MRI techniques revealed further abnormalities, e.g. reduced or diminished white matter microstructure in adolescents with CHD, using diffusion tensor imaging (DTI)¹⁸, or elevated lactate in neonates with CHD, using magnetic resonance spectroscopic imaging (MRSI)¹⁹. Susceptibility-weighted imaging (SWI) is a relatively new, but already well-established sequence. It is a high-resolution gradient-echo (GRE) MRI sequence with fully velocity-compensated pulse. Differences in the susceptibility properties of various tissues can be differentiated by post-processing the magnitude images using

¹University Institute of Diagnostic and Interventional Neuroradiology, Inselspital, University of Bern, Bern, Switzerland. ²Institute of Radiology and Neuroradiology, Tiefenau Hospital, Division Stadt, Inselgroup, Bern, Switzerland. ³University Department of Pediatrics, Division of Pediatric Neurology, Development and Rehabilitation, Inselspital, University of Bern, Bern, Switzerland. ⁴University Department of Pediatrics, Division of Pediatric Cardiology, Inselspital, University of Bern, Bern, Switzerland. ⁵University Department of Pediatrics, Division of Pediatric Intensive Care Medicine, Inselspital Bern, University of Bern, Bern, Switzerland. Rajeev Kumar Verma and Desislava Keller contributed equally to this work. Damian Hutter and Bendicht Wagner jointly supervised this work. Correspondence and requests for materials should be addressed to R.K.V. (email: verma@gmx.ch)

a phase mask, thereby emphasizing the magnetic properties of different susceptibility effects. SWI has improved diagnostic accuracy, e.g. through detecting and evaluating intracranial haemorrhage, haemorrhagic transformation of stroke or calcification^{20–22}. In the cerebral veins (CV), decreased oxygen saturation correlates with an increase of de-oxygenated haemoglobin that leads to a prominent appearance of these veins²³. This phenomenon is used for diagnostic purposes. Prominent CV were described in stroke patients in the perfusion-disturbed areas after thromboembolic occlusion^{20–24} and in patients with hemiplegic migraine²⁵ due to hypoperfusion. The opposite effect, with diminished CV, was demonstrated in patients with hyperperfusion in status epilepticus and in hyperventilated patients^{26,27}. A correlation between blood oxygen levels and prominence of CV has been also described^{27,28}. Changes in blood oxygenation levels are well-known to also affect the signal intensity of cerebral veins in SWI²⁹. Kitamura *et al.* introduced at first a scoring system of “prominence of vein” using SWI to assess neonatal hypoxic – ischemic injury. In this study a correlation of patients with “abnormal” “prominence of vein” and abnormal intermediate-term to long-term neurologic outcome was found³⁰. Neonates with TGA suffer from low arterial oxygen saturation. It is assumed that the degree and duration of preoperative hypoxia is a risk factor for later neurocognitive deficits⁸. While white matter lesions in MRI scans reveal chronic brain injury, the prominence of CV in the SWI is a dynamic feature of the current shortage of oxygen supply.

Given these points, the aim of this study was to investigate whether a presumed general prominence of CV could be used diagnostically to estimate the current hypoxic burden on brain tissue. We hypothesized a correlation between the preoperative oxygen saturation in patients suffering from TGA and the prominence of CV in SWI, which reflects the deoxygenated share of haemoglobin. Further, a correlation between preoperative brain injury (amount of white matter lesions) and the grading of prominence of CV was analysed.

Materials and Methods

Patient data. The retrospective study was approved by the local Ethics Committee (Kantonale Ethikkommission Bern, Switzerland) and was carried out according to the Declaration of Helsinki³¹. An informed consent of the patients was not necessary due to the retrospective study design.

Subjects who met the inclusion criteria for this descriptive case study were term neonates with confirmed TGA who underwent routine preoperative MRI, and were hospitalized in our paediatric intensive care unit. Only neonates with TGA were included, because of the quite similar circulation anomaly in these patients, but variable blood oxygen saturation. During the MR examination all patients were sedated with either midazolam i.v. (total dose between 0.1 mg and 3.1 mg) and/or chloral hydrate p.o. (total dose between 60 mg and 300 mg). In individual cases rocuronium i.v. and/or ketamine i.v. was injected (up to 3.2 mg, and up to 3.5 mg, respectively). None of the children received propofol medication, because of the risk for propofol infusion syndrome. Mandatory sequences for this study were SWI, T1- and T2-weighted images. A further inclusion criterion was availability of values for arterial oxygen saturation (measured by means of both arterial blood gas analysis and pulse oximetry) and arterial carbon dioxide (CO₂) (measured by means of arterial blood gas analysis) that had been recorded on the same day that the patient underwent MRI. Concentrations of serum glucose in mmol/L, blood haemoglobin in g/L, blood pH, and heart rate in beats/min were noted. Further, for a higher objectivity three values of preductal peripheral oxygen saturation (SaO₂) during or close to MRI examination were determined: first the blood arterial oxygen saturation (blood gas analysis data closest to SWI acquisition time), second the single peripheral oxygen saturation measurement (pulse oximetry data closest to SWI acquisition time), and third the mean of peripheral oxygen saturation measurements, measured in between 2 h before and after SWI acquisition (pulse oximetry data). Patient data were excluded if image quality was poor, e.g. due to motion artifacts, if MRI data had not been acquired due to cardiovascular instability, or if the patient had a complex form of TGA, e.g. TGA with a single ventricle.

Data acquisition. All imaging studies were performed using 1.5 T Siemens scanners (Magnetom Avanto and Magnetom Aera; Siemens Medical Solutions, Erlangen, Germany) with 12-channel head coils. The MRI protocol included axial SWI, T1 turbo spin echo (TSE) and T2 TSE. The following parameters were used.

Magnetom Avanto. SWI parameters: TR 49 ms, TE 40 ms, FoV read 230 mm, FoV phase 68.8%, voxel size 0.9 mm × 0.7 mm × 1.2 mm, slice thickness 1.2 mm, acquisition time 5:07 min. The SWI and minimum intensity projection (mIP) images were generated automatically by the scanner software. T1 TSE parameters: TR 1000 ms, TE 13 ms, FoV 200 × 200, slice thickness 3 mm, acquisition time 4:51 min. T2 TSE parameters: TR 4260 ms, TE 113 ms, FoV 200 × 200, slice thickness 3 mm, acquisition time 4:43 min. Diffusion-weighted imaging (DWI) parameters: TR 6400 ms, TE 89 ms, FoV 230 × 230, slice thickness 3 mm, acquisition time: 2:54 min.

Magnetom Aera. SWI parameters: TR 49 ms, TE 40 ms, FoV read 230 mm, FoV phase 90.6%, voxel size 0.9 mm × 0.9 mm × 2.0 mm, slice thickness 2.0 mm, acquisition time 3:27 min. The SWI and mIP images were generated automatically by the scanner software. T1 TSE parameters: TR 1380 ms, TE 12 ms, FoV 200 × 200, slice thickness 3 mm, acquisition time 4:47 min. T2 TSE parameters: TR 4380 ms, TE 107 ms, FoV 200 × 200, slice thickness 3 mm, acquisition time 2:50 min. DWI parameters: TR 5700 ms, TE 64 ms, FoV 230 × 230, slice thickness 4 mm, acquisition time: 3:31 min.

Data analysis. MRI sequences for all patients were reviewed independently by two board-certified neuro-radiologists (RKV and DK for SWI, T1-weighted and T2-weighted images; RKV and CW for DWI). Other than knowing that these were TGA cases, they were blinded to the clinical course. MRI scans were assessed on our picture archiving and communication system (PACS) separately, in a standardized order: first SWI, followed by T1-weighted and T2-weighted images. When examining the SWI, both neuroradiologists classified the global prominence of CV according to 4 grades in the minimum intensity projection images (mIP): Grade 0: normal

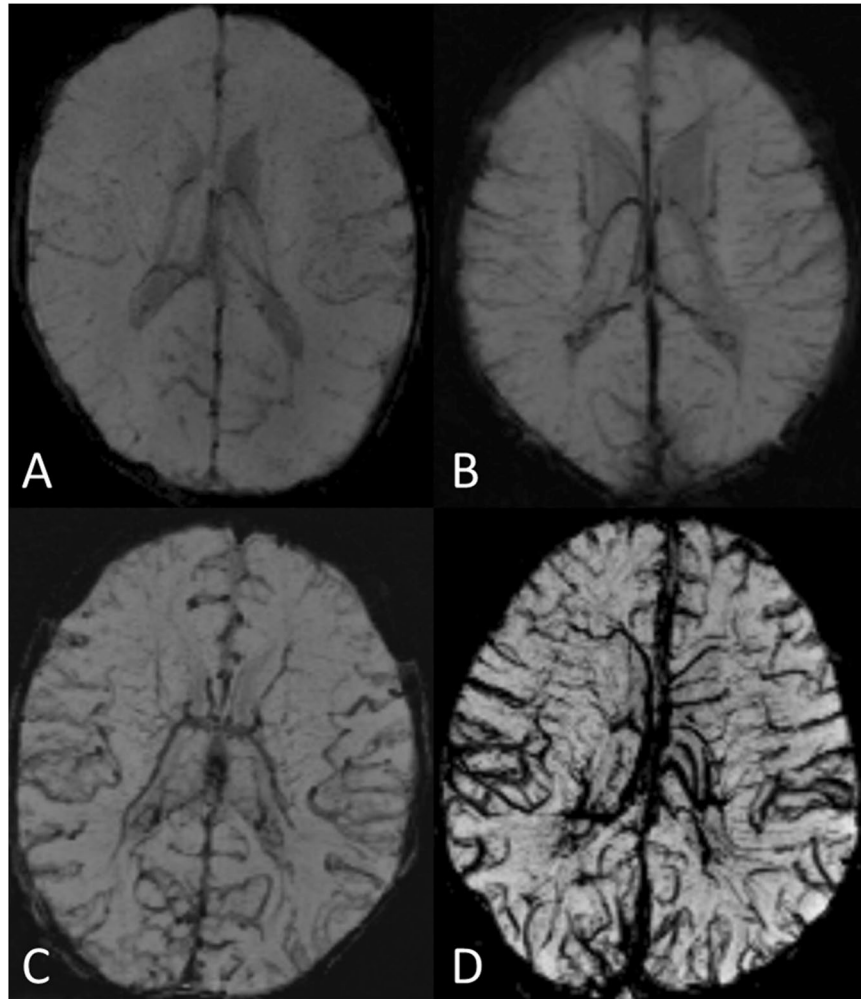

Figure 1. SWI images in minimum intensity projection (miP) as examples of grading of cerebral veins. (A) Grade 0: normal appearance of cerebral veins (images of a 2-day-old healthy subject with normal art. oxygen saturation of 95%); (B) Grade 1: mildly prominent deeper veins and cortical veins (patient No. 5). (C) Grade 2: moderately prominent cortical and deeper veins (patient No. 8). (D) Grade 3: distinctly prominent cortical and deeper veins, prominent veins in the semioval centre bilateral (patient No. 1).

signal intensity, number, and diameter of cortical veins and deep veins (one or more veins up to 0.9 mm and 1.1 mm in diameter, respectively); no visible veins in the semioval centre. Grade I: slightly decreased signal intensity, increased number and diameter of cortical veins and deep veins (one or more veins up to 1.1 mm and 1.3 mm in diameter, respectively); virtually no visible veins in the semioval centre. Grade II: moderately decreased signal intensity, increased number and diameter of cortical veins and deep veins (one or more veins up to 1.4 mm and 1.7 mm in diameter, respectively); slightly to moderately visible veins in the semioval centre. Grade III: distinctly decreased signal intensity, increased number and diameter of hypointense cortical veins and deep veins (one or more veins up to 1.7 mm and 2.4 mm in diameter, respectively); distinctly visible veins in the semioval centre (see Fig. 1). This grading might vary depending on individual anatomical conditions, the strength of the magnetic field or the MR manufacturer, and therefore be imprecise. Hence, we included further typical characteristics of prominent CVA (increased number of cerebral veins, increased signal intensity of cerebral veins, increased diameter of cerebral veins, and visible veins in the semioval centre) for a more objective and differentiated grading. Further, for two reasons we did not exactly use the “prominence of vein” scoring system introduced by Kitamura *et al.*³⁰, but modified it. For evaluation only the deep medullary veins were used in this system. Meanwhile many studies have revealed the usefulness of both cortical and deep veins for evaluation of vein prominence^{22–25}. For a higher sophistication we included these veins in our scoring system. Secondly, in some recently published studies diminished cerebral veins occur in case of a higher cerebral blood flow or increased oxygen supply most likely resulting in higher oxygenated haemoglobin levels^{26–28}. Since TGA patients suffer from low oxygen saturation levels, leading to increased deoxygenated haemoglobin levels, we have not applied Grade 1 of the Kitamura scoring (absent deep medullary veins).

For evaluation of white matter injuries (WMI) and cerebral strokes we used a score previously described by McQuillen *et al.*¹³. In T2- and T1-weighted images, WMI and white matter strokes were analysed and

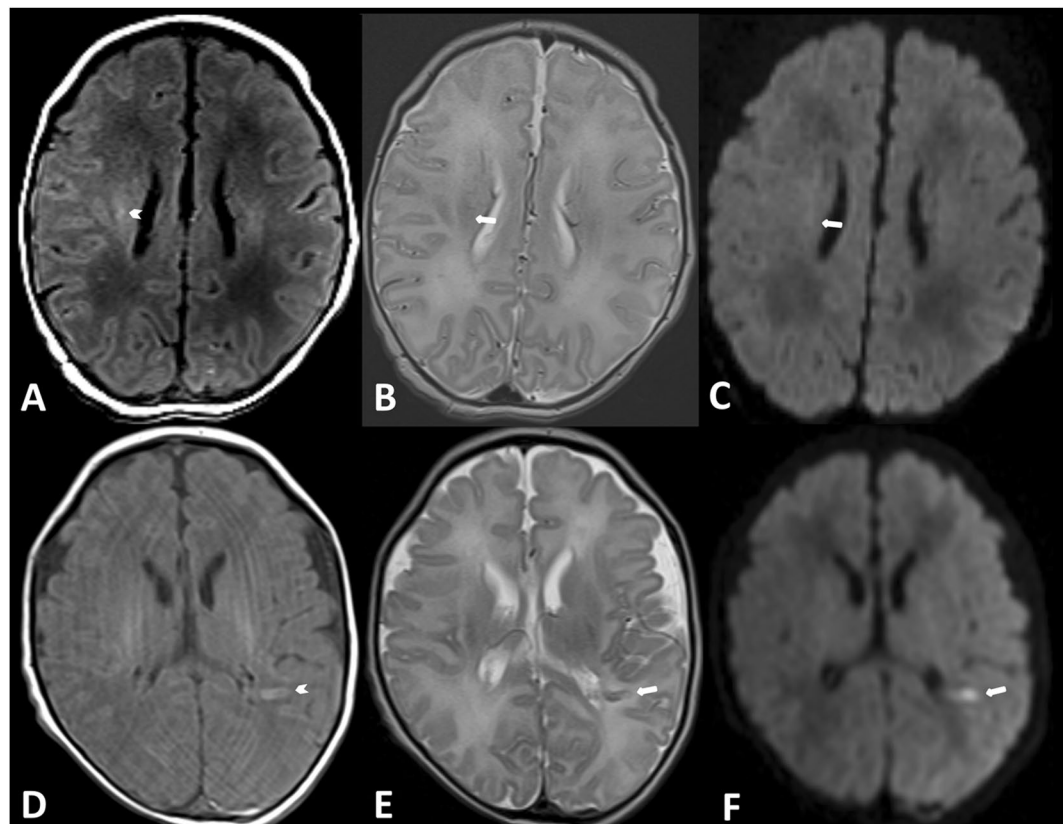

Figure 2. Examples of a WMI (upper row) and a stroke (lower row). A WMI is seen in the right semioval centre with T1w hyperintense signal intensity and no signal changes in T2w and DWI (patient No. 8). An acute stroke is seen in the white matter on the left, with signal changes in T1w and T2w and diffusion restriction in the DWI (patient No. 3).

counted: WMI were defined as lesions measuring <2 mm of abnormal T1-hyperintensity or of low intensity on T1-weighted images in the absence of marked T2-hypointensity^{13,16}. Severity of WMI was classified as absent (0 areas of T1 signal abnormality); mild (≤ 3 areas of T1 signal abnormality measuring <2 mm); moderate (>3 areas of T1 signal abnormality measuring <2 mm or areas of T1 signal abnormality measuring >2 mm but covering $<5\%$ of the cerebral hemisphere); or severe (T1 signal abnormality covering $>5\%$ of the cerebral hemisphere) (see Fig. 2A to C). Cerebral strokes were defined as focal regions of ≥ 3 mm with or without diffusion restriction on DWI¹² (see Fig. 2D to F). In a final session, a consensus reading was performed in cases of disagreement.

Statistical analysis. For statistical analysis the SPSS statistics software package was used (IBM, Armonk, N.Y., USA). A non-parametric, two-sided Kendall rank correlation coefficient test was applied to verify whether the two variables (prominence of CV and arterial blood oxygen levels) were statistically dependent. A p-value of <0.05 was considered significant. Median and total range for all parameters was determined (SWI grade, WMI, white matter strokes, arterial blood oxygen saturation, arterial blood pCO₂, blood glucose, blood haemoglobin, blood pH, single monitored oxygen saturation measurement, and mean monitored oxygen saturation value).

For interrater reliability of findings in SWI, T1w and T2w sequences in MRI scans, a Cohens-Kappa test was performed and the interrater reliability was classified according to Landis and Koch³².

Data availability. The datasets generated during and/or analysed during the current study are not publicly available due to preclusion from dissemination following Swiss Federal Law Regulations, but are available from the corresponding author on reasonable request.

Results

Subjects and clinical data. Between March 2011 and July 2015, 11 patients (8 male and 3 female; mean age 5.7 days at time of MRI acquisition) fulfilled the inclusion criteria.

Arterial blood oxygen saturation ranged between 66.0 and 88.0% (median 75%; $n = 11$) and was low in all subjects (normal range 93–98%). Monitored preductal single oxygen saturation value closest to the time of SWI acquisition ranged between 64.0% and 86.0% (median 84.5; $n = 10$), and monitored mean preductal oxygen saturation values (measured in between 2 h before and after SWI acquisition) ranged between 68.0% and 89.0% (median 82.0%; $n = 10$).

Patient No.	Age (sex)	Diagnosis	SWI grade	WM injuries (total areas)	WM stroke (total areas)	Acute ischemic lesions (total areas)	blood art. O ₂ -saturation (%)	blood art. pCO ₂ mmHg	Glc mmol/L	Hb g/L	pH (normal range)	time between blood-taking and MRI acquisition	closest single SaO ₂ measurement to SWI acquisition (in % monitoring data (time distance in parentheses))	SaO ₂ mean (in %) monitoring data (no. of measurements in brackets)	Heart rate
1	8d (m)	d-TGA	3	1	0	1	66	39	4.9	171	7.45	7 h 57 min	64 (5 min)	70.8 (5)	156
2	3d (m)	d-TGA; low cardiac output syndrome	1	1	0	0	75	41	4.5	137	7.34	3 h 55 min	84 (1h18min)	83 (2)	128
3	7d (m)	d-TGA with restrictive PFO and restrictive PDA	1	10	3 (MCA left)	2	83	36	5.1	153	7.38	8 h 50 min	86 (15 min)	89 (3)	144
4	9d (m)	d-TGA with restrictive ASD	2	1	0	0	71.5	43	5.8	124	7.38	2 h 17 min	75 (30 min)	73.8 (5)	160
5	6d (m)	TGA with interrupted aortic arch type A and distinct VSD, restrictive PFO, and restrictive PDA	1	0	0	1	83	45	6.3	140	7.36	1 h 54 min	85 (15 min)	85.7 (3)	160
6	2d (m)	d-TGA with distinct ASD and PDA	3	0	0	0	75	38	5.2	148	7.37	1 h 36 min	86 (10 min)	75.3 (3)	164
7	13d (m)	d-TGA with restrictive ASD	2	1	0	1	66.7	41	5.7	134	7.37	1 h 22 min	64 (10 min)	67.5 (4)	130
8	4d (f)	d-TGA with VSD, valvular and subvalvular pulmonary stenosis	2	4	0	0	71.7	55	4.7	177	7.35	2 h 58 min	n.a.	n.a.	n.a.
9	4d (f)	d-TGA	2	0	0	0	82	37	5	144	7.45	8 h 47 min	72 (20 min)	79 (4)	144
10	5d (f)	d-TGA, ASD, VSD, aortic coarctation, and low output syndrome	0	0	0	0	88	42	5.4	159	7.42	7 h 42 min	85 (40 min)	86 (2)	182
11	2d (m)	d-TGA, ASD, VSD, aortic coarctation, and low output syndrome	1	0	0	0	78	43	n.a.	142	7.34	1 h 52 min	85 (10 min)	84.5 (2)	150

Table 1. PFO, persisting foramen ovale; PDA, patent ductus arteriosus; ASD, atrial septum defect; VSD, ventricular septum defect; n.a., not available. Values of arterial O₂-saturation in %, arterial pCO₂ in mmHg, Glc in mmol/L, and Hb in g/L were taken from blood. Monitored SaO₂ measurements (single measurement closest to SWI acquisition, and mean \pm 2 hours of SWI acquisition) were pulse oximetry data. HR, heart rate in beats per minute.

Arterial pCO₂ ranged between 36 and 55 mm Hg (median 41 mm Hg; $n = 11$). Blood glucose ranged between 4.5 and 6.3 mmol/L, median 5.2 ($n = 10$). Haemoglobin values were between 124 and 177 g/L, median 144 ($n = 11$). pH ranged between 7.34 and 7.45, median 7.37 ($n = 11$); see Table 1 for details.

Blood CO₂ and blood haemoglobin were in the upper standard value range in 2 subjects. Blood glucose was normal in all patients.

Imaging findings. One subject showed a normal cerebral veins appearance (CVA) (grade 0) while 10 showed prominent CVA (4 patients with grade 1, 4 patients with grade 2, and 2 patients with grade 3); range between grade 0 and 3; median 2. Severity of WMI was graded as absent in 5 cases with no WMI, mild in 4, and moderate in 2 cases. Only one patient showed white matter strokes in the territory of the left middle cerebral artery with 3 lesions >2 mm. Furthermore, in one patient two acute ischaemic areas were found, in 3 patients 1 acute ischaemic area was found and 7 patients had no acute ischaemia (Table 1).

Patient No. 8 underwent follow-up MR imaging postoperatively, with an oxygen saturation of 95% and a normalized CV appearance Grade of 0 (see Fig. 3B).

Statistical analysis. The interrater reliability was high (Kappa = 0.869 [$p < 0.001$]) for the grade of cerebral venous prominence in SWI, as well as for the WMI in T1-weighted and T2-weighted images (Kappa = 0.861 [$p < 0.001$]). Interrater reliability for acute ischaemic findings was high too (Kappa = 0.907 [$p = 0.02$]).

Three values of oxygen saturation were analysed (Fig. 4 for illustration): the blood arterial oxygen saturation (Fig. 4A, blood data closest to SWI acquisition time), single peripheral oxygen saturation measurement (Fig. 4B; pulse oximetry data closest to SWI acquisition time), and mean of peripheral oxygen saturation measurements, measured ± 2 h of SWI acquisition (Fig. 4C; pulse oximetry data). A significant correlation was found for blood

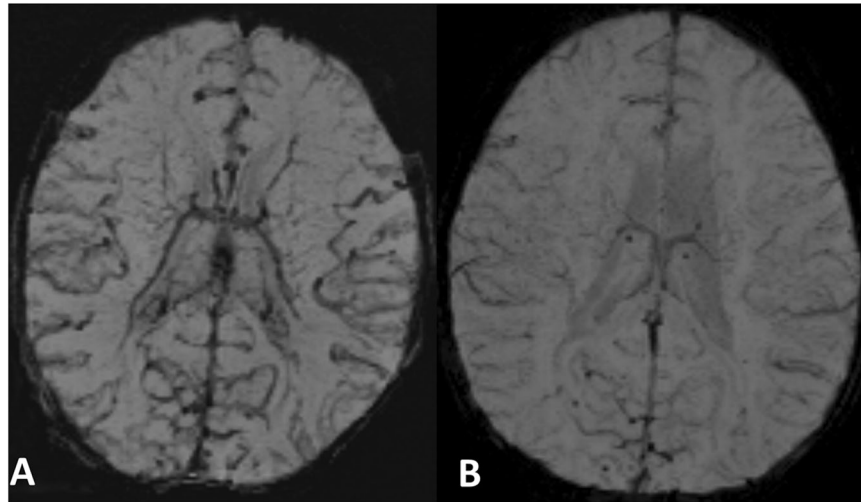

Figure 3. SWI images of a patient (No. 8) as an example before (Fig. 3A) and after surgery (Fig. 3B). After surgery the CV appearance improved distinctly becoming normal. Before surgery oxygen saturation was 72% (CV appearance Grade II), after surgery oxygen saturation was 95% (CV appearance Grade 0).

arterial oxygen saturation ($p = 0.01$, Kendall's tau = -0.657 ; Fig. 4A), and for mean peripheral oxygen saturation ($p = 0.011$, Kendall's tau = -0.680 ; Fig. 4C), but not for single peripheral oxygen saturation, measurement closest to SWI measurement ($p = 0.147$, Kendall's tau = -0.401 ; Fig. 4B) due to a statistical outlier (patient No. 6: SWI grade 3 and 86% SaO₂).

No significant correlation was seen between severity of WMI and prominence of CV in SWI ($p = 0.721$, Kendall's tau = 0.099), nor was any significant correlation found between acute ischaemia in DWI and prominence of CV in SWI ($p = 1.0$, Kendall's tau = 0.0) or between CVA and blood CO₂, blood glucose, blood haemoglobin, and blood pH (p -values between 0.243 and 0.679 , Kendall's tau between -0.302 and 0.194).

Discussion

The main finding of our investigation is a significant correlation between the prominence of CVA and blood oxygen saturation levels. In our study only one newborn showed a normal appearance of the CV, whereas 10 revealed a pathological venous pattern with presumed higher deoxyhaemoglobin levels, significantly correlating with the arterial blood oxygen saturation (blood arterial oxygen saturation and monitored mean oxygen saturation). Only monitored single oxygen saturation measurements showed no significant correlation, because of an outlier value (patient No. 6 with 86% oxygen saturation and prominence of CV of grade 3). To the best of our knowledge this is the first report showing a significant correlation between blood arterial oxygen saturation levels and the extent of prominent CV in SWI of newborns suffering from TGA. However, in a recently published study by Öztoprak on 19 adult patients with pulmonary embolism, a significant correlation between presence of prominent veins on SWI and hypoxemia³³ was found, which is in line with our results. Further, our findings are in accordance with a recently published experimental study by Patzig *et al.*³⁴. In their study 16 healthy adult volunteers underwent MRI under room air conditions, short-term hypoxia (7 minutes before and during the MRI scan), and long-term hypoxia (8.5 hours before and during the MRI scan). The 9 subjects who were finally included in the study showed significantly lower signal intensities of CV in the scans under conditions of hypoxia. However, our study is the first to investigate a patient population with chronically low arterial blood oxygen levels.

Blood CO₂ is another parameter with an influence on CVA. For example, in a recently published study, a correlation between hyperventilation (in which CO₂ is expelled leading to a vasoconstriction with lower cerebral blood flow) and higher signal intensity in CV was demonstrated, indicating a lower venous blood oxygenation level during hyperventilation²⁸. Sedlacik *et al.* revealed a significant correlation between high etCO₂ and cerebral blood flow with weak venous contrast in SWI³⁵ in spontaneously breathing patients sedated with propofol. Since etCO₂ and blood bicarbonate levels show a significant correlation³⁶, blood CO₂ might have influenced the CVA in our study. The difference between etCO₂ and PaCO₂ is stated to be 2–5 mm Hg with higher values for PaCO₂³⁷. Based on the findings of Sedlacik *et al.* etCO₂ should be kept as low as possible to obtain a good venous contrast in SWI. With a maximal etCO₂ value of 30–35 mmHg CBF in sedated children is not artificially elevated^{38,39}. Although in our subjects, blood CO₂ was normal, with a median of 41 mm Hg it might have influenced the CVA, even by subtracting 2–5 mm Hg, since it is still higher than 30–35 mm Hg and might lead to an increase of CBF. However, in case of an elevated blood CO₂ and CBF a weak venous contrast would be expected. In our subjects a stronger venous contrast is observed, therefore we assume the influence of blood CO₂ is presumably low to negligible. Further blood parameters with a potential to lead to bias were in the normal range (median of blood glucose 5.2 mmol/L; median of blood haemoglobin 144 g/L; and median pH of blood, 7.37). These findings indicate that the changes in CVA are most likely caused by the blood oxygen saturation levels, correlating with other investigations^{28,29,33,34}.

Many studies have demonstrated that newborns with complex CHD have abnormal brain development with brain injuries and delayed brain maturation^{9–11}. Preoperatively, neonates with TGA exhibit brain injury which is

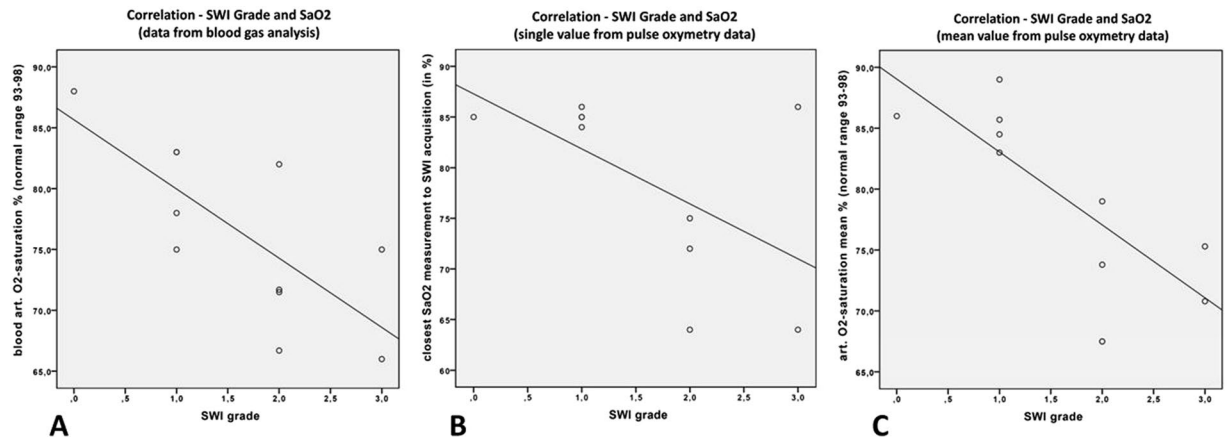

Figure 4. Correlation between oxygen saturation and grade for appearance of cerebral veins in SWI (scatter plots for illustration). For correlation analysis between oxygen saturation and grade for appearance of cerebral veins in SWI, a non-parametric, two-sided Kendall rank correlation coefficient test was used (Fig. 4A–C: scatter plots for illustration with corresponding regression lines). Figure 4A demonstrates a significant correlation between SWI grade and SaO₂ of arterial blood in % ($p = 0.01$, Kendall's tau = -0.657 ; regression line $y = 85.66 - 5.69 \times x$). Figure 4B shows no significant correlation between SWI grade and SaO₂ in % of single peripheral pulse oximetry data, because of an outlier: Pt. No. 6 with SWI grade 3 and 86% SaO₂ ($p = 0.147$; Kendall's tau = -0.401 ; regression line $y = 87.29 - 5.43 \times x$). Figure 4B reveals a significant correlation between SWI grade and SaO₂ in % of mean peripheral pulse oximetry data ($p = 0.011$; Kendall's tau = -0.680 ; regression line $89.03 - 5.98 \times x$).

associated with hypoxia^{15,17}. It can be assumed that if hypoxia improves in TGA patients, the neuroanatomical and developmental outcome improves too⁴⁰. A technique currently used to reveal brain injury is MRI. Using diffusion-weighted T1w and T2w images, WMI and strokes can be detected. A correlation between WMI and neurological abnormalities has been described in neonates with severe CHD before surgery¹⁶. A study using magnetic resonance spectroscopy, which is an advanced neuroimaging technique, revealed an elevated lactate in neonates with TGA, indicating an abnormal brain metabolism¹⁹, even in subjects in whom MRI showed no evidence of preoperative brain injury. Diffusion tensor imaging studies revealed regions of reduced white matter^{9,18}.

Our investigation showed no correlation of WMI, acute or chronic strokes, and SWI findings; e.g. patient No. 3 showed a clear discrepancy with 10 WMI lesions, but a mean oxygen saturation of 89% and a prominence of CV of grade 1. These results were expectable, since both the oxygen saturation measurement and the prominence of the CV provide a “snapshot” reflecting the current hypoxic burden, while WMI or strokes are unique events leading to chronic gliotic tissue damage. Nine of 11 subjects had no WMI, or only one lesion, but 10 of the 11 showed a pathological cerebral venous pattern.

The prominence of CVA in neonates with TGA in SWI is a new finding in this context, indirectly demonstrating an abnormal oxygen supply. Compared to chronic changes such as WMI, SWI has the advantage that it can demonstrate current acute changes in venous haemoglobin composition by CVA (see Fig. 3 as example). Therefore, SWI can potentially be used to estimate insufficient brain oxygen in neonates suffering from TGA, which might be important e.g. in postoperative control MRI to assess whether brain oxygen supply has improved. A relatively new method, for assessing cerebral oxygen saturation in neonates, is near-infrared spectroscopy (NIRS)⁴¹. Both techniques evaluate the “venous weighted” cerebral haemoglobin values. NIRS has some clear advantages. It evaluates the cerebral oxygen saturation, is non-invasive, measures cerebral oxygen saturation continuously, and is as such a valuable bedside tool. However, NIRS has some limitations including a limited penetration depth of the NIR light, i.e. reaching the cerebral cortex only, the instability of NIRS values, and the lack of a direct reference against which to correlate the values⁴². This might lead to a false higher cerebral oxygen saturation values in individual cases. Further, the derived NIRS-signal contains extracerebral “contamination” from bone and skin tissue. SWI has the ability to detect prominent cerebral veins in the whole brain in a standardized manner and therefore provides additional clinically meaningful information, despite the more work-intensive data acquisition. Since a brain MRI in children with congenital heart disease is carried out anyway, SWI in this context can be acquired quite easily.

Our study does however have limitations. Cerebral metabolic rate of oxygen and cerebral blood flow were not measured during MRI acquisition. Although propofol was not applied to our patients, we cannot fully rule out an influence on cerebral metabolism and cerebral blood flow, caused by an anesthetic used in our patients, as described in previous studies for midazolam, chloral hydrate or ketamine^{43–45}. Midazolam can slightly decrease cerebral blood flow⁴³, which might contribute to the prominence of CV, because of higher deoxygenated hemoglobin levels. In contrast, ketamine might lead to a mild increase of cerebral blood flow with no effect on the metabolic rate⁴⁵, which might contribute to lesser prominent CVs. For chloral hydrate both, a decrease of cerebral blood flow (resulting in higher deoxygenated hemoglobin levels) and a decrease of cerebral glucose utilization (resulting in higher oxygenated hemoglobin levels) was described⁴⁴. Hence, an effect on the prominence of CV on SW images is more likely neutralized.

Further, using a retrospective study design we analysed a standard SWI sequence and graded the prominence of CV visually. Although the outcome was in line with our hypothesis, a more objective quantification of venous prominence would be helpful. An example of a relatively new approach is quantitative susceptibility mapping (QSM), using SWI for measuring oxygen saturation; it was introduced by Haacke *et al.*⁴⁶ and has the potential to provide quantitative estimations of oxygen saturation in CV. This technique uses phase images and has been applied to CV in stroke patients for estimation of oxygen saturation in a recent study⁴⁷. Both SWI and QSM are gaining increasing acceptance in clinical practice⁴⁸. In future studies, acquisition of SWI with phase images in neonates with TGA would help to quantify the extent of oxygen shortage in CV.

Another limitation of the present study is the small number of patients. A larger cohort is needed to confirm our results.

In conclusion, the appearance of prominent cerebral veins in SWI is a pathological finding in 10 of 11 newborns with TGA in our study. It indicates an increase of deoxygenated hemoglobin, and thus lack of oxygenated hemoglobin. Our study demonstrated a significant correlation between the appearance of CV in SWI and the arterial blood oxygen levels in neonates with TGA. SWI has the potential to be used to estimate the current hypoxic burden on brain tissue by the effect on the appearance of CV. As a dynamic sequence SWI reflects the oxygen shortage in a “snapshot”, while other conventional sequences e.g. T1w or T2w images show chronic or subacute ischaemic changes. Therefore SWI might be a helpful additional sequence to the MRI protocol for TGA patients, to clarify the possibility and the extent of cerebral hypoxia (e.g. before and after surgery), and rule out other intracranial pathologies, like hemorrhagic transformation of ischemic regions. Further studies with a larger cohort and SWI phase images would be beneficial to test our findings objectively by quantifying the cerebral venous oxygen saturation.

References

1. Samanek, M. Congenital heart malformations: prevalence, severity, survival, and quality of life. *Cardiol. Young* **10**, 179–185 (2000).
2. Mahle, W. T., Spray, T. L., Wernovsky, G., Gaynor, J. W. & Clark, B. J. 3rd Survival after reconstructive surgery for hypoplastic left heart syndrome: a 15-year experience from a single institution. *Circulation* **102**, 136–141 (2000).
3. Weinstein, S. *et al.* Early survival of infants weighing 2.5 kilograms or less undergoing first-stage reconstruction for hypoplastic left heart syndrome. *Circulation* **100**, 167–170 (1999).
4. Donofrio, M. T., Duplessis, A. J. & Limperopoulos, C. Impact of congenital heart disease on fetal brain development and injury. *Curr Opin Pediatr* **23**, 502–511 (2011).
5. Tabbutt, S., Gaynor, J. W. & Newburger, J. W. Neurodevelopmental outcomes after congenital heart surgery and strategies for improvement. *Curr Opin Cardiol* **27**, 82–91 (2012).
6. Bellinger, D. C. *et al.* Developmental and neurological status of children at 4 years of age after heart surgery with hypothermic circulatory arrest or low-flow cardiopulmonary bypass. *Circulation* **100**, 526–532 (1999).
7. Hovels-Gurich, H. H. *et al.* Long term behavioral outcome after neonatal arterial switch operation for transposition of the great arteries. *Arch Dis Child* **87**, 506–510 (2002).
8. Limperopoulos, C. *et al.* Predictors of developmental disabilities after open heart surgery in young children with congenital heart defects. *J Pediatr* **141**, 51–58 (2002).
9. Miller, S. P. *et al.* Abnormal brain development in newborns with congenital heart disease. *N Engl J Med* **357**, 1928–1938 (2007).
10. Licht, D. J. *et al.* Brain maturation is delayed in infants with complex congenital heart defects. *J Thorac Cardiovasc Surg* **137**, 529–536 (2009).
11. Mahle, W. T. *et al.* An MRI study of neurological injury before and after congenital heart surgery. *Circulation* **106**, 109–114 (2002).
12. Block, A. J. *et al.* Clinically silent preoperative brain injuries do not worsen with surgery in neonates with congenital heart disease. *J Thorac Cardiovasc Surg* **140**, 550–557 (2010).
13. McQuillen, P. S. *et al.* Balloon atrial septostomy is associated with preoperative stroke in neonates with transposition of the great arteries. *Circulation* **113**, 280–285 (2006).
14. McQuillen, P. S. *et al.* Temporal and anatomic risk profile of brain injury with neonatal repair of congenital heart defects. *Stroke* **8**, 154–160 (2007).
15. Petit, C. J. *et al.* Preoperative brain injury in transposition of the great arteries is associated with oxygenation and time to surgery, not balloon atrial septostomy. *Circulation* **119**, 709–716 (2009).
16. Bertholdt, S. *et al.* Cerebral lesions on magnetic resonance imaging correlate with preoperative neurological status in neonates undergoing cardiopulmonary bypass surgery. *Eur J Cardio Thorac Surg* **45**, 625–632 (2014).
17. Watanabe, K. *et al.* Impaired neuroanatomic development in infants with congenital heart disease. *J Thorac Cardiovasc Surg* **137**, 146–153 (2008).
18. Rollins, C. K. *et al.* White matter microstructure and cognition in adolescents with congenital heart disease. *J Pediatr* **165**, 936–944 (2014).
19. Miller, S. P. *et al.* Preoperative brain injury in newborns with transposition of the great arteries. *Ann Thorac Surg* **77**, 1698–1706 (2004).
20. Mittal, S., Wu, Z., Neelavalli, J. & Haacke, E. M. Susceptibility-weighted imaging: technical aspects and clinical applications, part 2. *AJNR Am J Neuroradiol* **30**, 232–252 (2009).
21. Santhosh, K. *et al.* Susceptibility weighted imaging: a new tool in magnetic resonance imaging. *Clin Radiol* **64**, 74–83 (2009).
22. Hermier, M. & Nighoghossian, N. Contribution of susceptibility-weighted imaging to acute stroke assessment. *Stroke* **35**, 1989–1994 (2004).
23. Xia, S. *et al.* Decreased oxygen saturation in asymmetrical prominent cortical veins in patients with cerebral ischemic stroke. *Magn Reson Imaging* **32**, 1272–1276 (2014).
24. Verma, R. K. *et al.* Leptomeningeal collateralization in acute ischemic stroke: impact on prominent cortical veins in susceptibility-weighted imaging. *Eur J Rad* **83**, 1448–1454 (2014).
25. Bosemani, T. *et al.* Pediatric hemiplegic migraine: role of multiple MRI techniques in evaluation of reversible hypoperfusion. *Cephalalgia* **34**, 311–315 (2014).
26. Aellen, J. *et al.* Focal hemodynamic patterns of status epilepticus detected by susceptibility weighted imaging (SWI). *Eur Radiol* **11**, 3430–3432 (2014).
27. Chang, K., Barnes, S., Haacke, E. M., Grossman, R. I. & Ge, Y. Imaging the effects of oxygen saturation changes in voluntary apnea and hyperventilation on susceptibility-weighted imaging. *AJNR Am J Neuroradiol* **35**, 1091–1095 (2014).
28. Bosemani, T., Verschuuren, S. I., Poretti, A. & Huisman, T. A. Pitfalls in susceptibility-weighted imaging of the pediatric brain. *J Neuroimaging* **24**, 221–225 (2014).

29. Rauscher, A., Sedlacik, J., Barth, M., Haacke, E. M. & Reichenbach, J. R. Noninvasive assessment of vascular architecture and function during modulated blood oxygenation using susceptibility weighted magnetic resonance imaging. *Magn Reson Med*. **54**(1), 87–95 (2005).
30. Kitamura, G. *et al.* Hypoxic-ischemic injury: utility of susceptibility-weighted imaging. *Pediatr Neurol*. Oct;45(4):220–4 (2011).
31. World Medical Association Declaration of Helsinki Ethical principles for medical research involving human subjects. Available via <http://www.wma.net/en/30publications/10policies/b3/> Accessed 19 Aug 2016 (1964).
32. Landis, J. R. & Koch, G. G. The measurement of observer agreement for categorical data. *Biometrics*. **33**(1), 159–74 (1977).
33. Öztoprak, B. Prominent cerebral veins on susceptibility-weighted imaging (SWI) in pulmonary embolism. *Eur Radiol*. **27**(7), 3004–3012 (2017).
34. Patzig, M. *et al.* Susceptibility-weighted angiography visualizes hypoxia in cerebral veins. *Invest Radiol* **50**, 397–400 (2015).
35. Sedlacik, J. *et al.* Attenuation of cerebral venous contrast in susceptibility-weighted Imaging of spontaneously breathing pediatric patients sedated with propofol. *Am J Neuroradiol* **31**, 901–06 (2010).
36. Taghizadeh, A. Comparison of end-tidal carbon dioxide and arterial blood bicarbonate levels in patients with metabolic acidosis referred to emergency medicine. *J Cardiovasc Thorac Res*. **8**(3), 98–101 (2016).
37. Soleimanpour, H., Gholipouri, C., Golzari, S. E. J., Rahmani, F. & Sabahi, M. Capnography in the Emergency Department. *Emergency Med* **2**, e123, <https://doi.org/10.4172/2165-7548.1000e123> (2012).
38. Karsli, C., Wilson-Smith, E., Luginbuehl, I. & Bissonnette, B. The effect of nitrous oxide on cerebrovascular reactivity to carbon dioxide in children during propofol anesthesia. *Anesth Analg*. **97**(3), 694–8 (2003).
39. Karsli, C., Luginbuehl, I. & Bissonnette, B. The cerebrovascular response to hypocapnia in children receiving propofol. *Anesth Analg*. Oct **99**(4), 1049–52 (2004).
40. Ibuki, K. *et al.* The improvement of hypoxia correlates with neuroanatomic and developmental outcomes: comparison of midterm outcomes in infants with transposition of the great arteries or single-ventricle physiology. *J Thorac Cardiovasc Surg* **143**, 1077–1085 (2012).
41. Dix, L. M., van Bel, F. & Lemmers, P. M. Monitoring Cerebral Oxygenation in neonates: An upgrade. *Front. Pediatr*. **14**, 5:46 (2017).
42. Durandy, Y., Rubatti, M. & Couturier, R. Near Infrared Spectroscopy during pediatric cardiac surgery: errors and pitfalls. *Perfusion*. **26**(5), 441–6 (2011).
43. Veselis, R. A. *et al.* Midazolam changes cerebral blood flow in discrete brain regions: an H2(15)O positron emission tomography study. *Anesthesiology*. **87**, 1106–1117 (1997).
44. Nakao, Y. *et al.* Effects of anesthesia on functional activation of cerebral blood flow and metabolism. *Proc Natl Acad Sci USA* **98**(13), 7593–8 (2001).
45. Langsjo, J. W. *et al.* S-ketamine anesthesia increases cerebral blood flow in excess of the metabolic needs in humans. *Anesthesiology*. **103**, 258–268 (2005).
46. Haacke, E. M., Tang, J., Neelavalli, J. & Cheng, Y. C. Susceptibility mapping as a means to visualize veins and quantify oxygen saturation. *J Magn Reson Imaging* **32**, 663–676 (2010).
47. Hsieh, M. C. *et al.* Quantitative susceptibility mapping-based microscopy of magnetic resonance venography (QSM-mMRV) for *in vivo* morphologically and functionally assessing cerebrovasculature in rat stroke model. *PLoS One* **14**;11(3) (2016).
48. Reichenbach, J. R., Schweser, F., Serres, B. & Deistung, A. Quantitative susceptibility mapping: concepts and applications. *Clin Neuroradiol* **25** (Suppl) **2**, 225–230 (2015).

Acknowledgements

We thank Pietro Ballinari for statistical analysis.

Author Contributions

R.K.V., B.W., D.K., D.H. conceived and designed the study. D.H., C.W., R.K.V. performed the image acquisition. R.K.V., D.H., C.W., J.G., D.H., B.W. analyzed the data. J.G., R.W., B.W., D.H., S.B., S.G. contributed materials, imaging and clinical data, and analysis tools. R.K.V., B.W., D.K., D.H., S.B., S.G. wrote the paper. All authors reviewed the manuscript.

Additional Information

Competing Interests: The authors declare that they have no competing interests.

Publisher's note: Springer Nature remains neutral with regard to jurisdictional claims in published maps and institutional affiliations.



Open Access This article is licensed under a Creative Commons Attribution 4.0 International License, which permits use, sharing, adaptation, distribution and reproduction in any medium or format, as long as you give appropriate credit to the original author(s) and the source, provide a link to the Creative Commons license, and indicate if changes were made. The images or other third party material in this article are included in the article's Creative Commons license, unless indicated otherwise in a credit line to the material. If material is not included in the article's Creative Commons license and your intended use is not permitted by statutory regulation or exceeds the permitted use, you will need to obtain permission directly from the copyright holder. To view a copy of this license, visit <http://creativecommons.org/licenses/by/4.0/>.

© The Author(s) 2017