

DR. DAGMAR SIMON (Orcid ID : 0000-0001-8965-9407)

Article type : Review Article

Eosinophils as putative therapeutic targets in bullous pemphigoid

Dagmar Simon¹, Luca Borradori¹, Hans-Uwe Simon²

¹Department of Dermatology, Inselspital, Bern University Hospital, University of Bern, Bern, Switzerland

²Institute of Pharmacology, University of Bern, Bern, Switzerland

Correspondence:

Dagmar Simon

Department of Dermatology, Inselspital, Bern University Hospital, CH-3010 Bern

Tel: +41 31 632 2278; Fax: +41 31 632 2233; E-mail: Dagmar.simon@insel.ch

Key words

Bullous pemphigoid, BP auto-antibodies, eosinophils, dermal-epidermal separation

Abstract

Bullous pemphigoid (BP) is the most common autoimmune subepidermal blistering skin disease and is characterized by the presence of autoantibodies directed against the hemidesmosomal proteins BP180 and BP230 that can be detected in the skin and serum of BP patients. Histologically, the dermal infiltration of eosinophils is obvious. The objective of this review is to present evidence that eosinophils play a key role in the pathogenesis of BP. Eosinophils, together with cytokines and chemokines regulating their production, recruitment and activation, are abundantly present in lesional skin, in blisters and in peripheral blood of patients with BP.

This article has been accepted for publication and undergone full peer review but has not been through the copyediting, typesetting, pagination and proofreading process, which may lead to differences between this version and the Version of Record. Please cite this article as doi: 10.1111/exd.13416

This article is protected by copyright. All rights reserved.

Recently, using a cryosection model, eosinophils were demonstrated to induce dermal-epidermal separation in the presence of BP antibodies. Thus, eosinophils and their products, as well as mediators regulating their function, present promising targets for the treatment of BP.

Introduction

Bullous pemphigoid (BP) is the most common autoimmune, subepidermal blistering disease of the skin, mainly affecting elderly people. With the present aging demography, the incidence of BP has been increasing (1). In general, BP presents with a symmetrical, often generalized, severely itchy eruption of vesicles and blisters on eczematous and/or urticarial infiltrated lesions associated with severe pruritus (2). The diagnosis should be confirmed by histopathology, direct immunofluorescence analyses and immune serological tests (3). Characteristic for BP is the presence of autoantibodies directed against the hemidesmosomal proteins BP180 (BPAG2, collagen XVII) and BP230 (BPAG1epidermal isoform) that can be detected in the peripheral blood as well as skin of BP patients (3). Specifically, BP180 autoantibodies have been shown to play a crucial pathogenic role as they trigger an inflammatory cascade with subsequent tissue damage, and ultimately, blister formation (4, 5).

The management of BP should be stepwise and comprises topical and systemic corticosteroids, tetracycline with nicotinamide, dapsone, immunosuppressive drugs, e.g. azathioprine, methotrexate, mycophenolate and chlorambucil, as well as rituximab, omalizumab, intravenous immunoglobulins, and immunoadsorption for severe, refractory cases (3). These therapies have been proven to be effective in randomized trials or case series, however, they are often associated with serious adverse effects, in particular in elderly patients. Therefore, a better understanding of the cellular and molecular mechanisms of BP, as well as the development of targeted therapies, should be addressed for the unmet needs of BP patients. Most insights in the pathogenesis of BP have come from animal models, but until the present, little has been reported about the potential role of eosinophils that are prominent skin infiltrating cells in human BP.

Eosinophils: multifaceted immune cells

Despite the fact that the skin is normally devoid of eosinophils, eosinophil infiltration can be found in a broad spectrum of infectious, allergic, autoimmune, and neoplastic skin diseases (6). So far, information about a direct pathogenic role of eosinophils in skin diseases is scarce; indeed most knowledge about eosinophil function has been generated in the context of parasitic infections, bronchial asthma and hypereosinophilic syndromes. Blood eosinophilia derives from either mutations or gene fusions in the genome of the eosinophils (intrinsic eosinophilia) or increased production and release of cytokines affecting eosinophils by inflammatory or tumor cells (extrinsic eosinophilia) (7). Eosinophils are generated in and differentiate in the bone marrow from where they are released into the circulation. In the peripheral blood, they represent 1% to 5% of the leukocytes under physiologic conditions (8). Interleukin (IL)-3, IL-5, and GM-CSF represent eosinophil hematopoietins regulating the production, differentiation, activation, trafficking, and survival of eosinophils (9, 10).

Eosinophils are innate immune cells. Their primary function has been related to host defense, in particular, the protection against helminth parasites (11). By generating extracellular DNA nets associated with toxic granule proteins, the so called eosinophil extracellular traps (EETs), eosinophils have been shown to bind and kill bacteria (12, 13). On the other hand, the toxic granule proteins normally released to defend against infections, also cause tissue damage (11, 14). Although eosinophils expressing MHC class II can serve as antigen presenting cells, they are relatively inefficient when compared to dendritic cells or other professional antigen-presenting cells (15). In addition, eosinophils play an important role in repair and remodeling processes as well as in immunomodulation (16, 17). For instance, eosinophils contribute to tissue fibrosis and remodeling since they express mediators such as fibroblast growth factor (FGF)-2, IL-4, IL-6, IL-11, IL-13, IL-17, IL-25, TGF- β , nerve growth factor (NGF), matrix metalloproteinase (MMP)-9 and vascular endothelial growth factor (VEGF) (18, 19). By producing the proliferation-inducing ligand April, eosinophils support the survival of plasma cells that are the main producers of antibodies (20). Depending on the inflammatory milieu, eosinophils can modulate either T helper (Th) 1 or Th2 immune responses by releasing cytokines

such as IL-2, IL-12, IL-18, and IFN- γ or IL-4, IL-5, IL-13, and IL-25 (16, 21-25). The characterization of the cytokine expression by eosinophils in lesional skin revealed typical patterns distinctive for infectious, allergic, autoimmune and tumor diseases (6). To note, eosinophils that respond to IL-31-mediated chemotaxis and activation may themselves release IL-31 and thus might be contributing to the pruritus associated with BP (26) (Figure 1).

Eosinophils are potent effector cells, equipped with weapons that are stored in cytoplasmic granules: primary and secondary granules, small granules and lipid bodies (27). The cytotoxic cationic proteins that are stored in the secondary granules are formed by a core containing major basic protein (MBP) and a matrix composed of eosinophil cationic protein (ECP), eosinophil peroxidase (EPO) and eosinophil derived neurotoxin (EDN) (28). MBP is highly cytotoxic as it affects the charge of surface membranes resulting in disturbed permeability, disruption and injury to cell membranes (29, 30). Moreover, the toxicity of MBP has been shown to be regulated by aggregation (31). ECP forms pores or transmembrane channels in target cell membranes (32). ECP and EDN have been identified as ribonucleases (33) and possess antiviral activity (34). Eosinophils store abundant amounts of ECP and may release it upon repeated stimulation with the same agonist, implying that mature eosinophils do not require a significant ECP re-synthesis (35). Moreover, they are a source of MMP-9 that is released upon stimulation with IL-5, enabling eosinophil migration through basement membranes (36).

Eosinophil inflammation in BP

Eosinophil infiltration is a prominent feature of BP (Figure 1). Eosinophils are located in the upper dermis, often lining the dermal-epidermal junction. They can also be found in blisters. In hematoxylin & eosin (H&E) stained skin specimens, eosinophils can easily be identified as round cells stuffed with coarse eosinophil granules. Immunofluorescence staining using antibodies directed against ECP or MBP allows a more sensitive detection of eosinophils and extracellular granular protein deposits than just H&E staining. In BP, extracellular granular proteins have been detected either as separate deposits, as a thin coating on collagen bundles, so called flame figures, or associated with EETs (37-40).

Accepted Article

That the presence of eosinophils is useful to distinguish BP from other blistering dermatoses such as dermatitis herpetiformis has long been recognized (41, 42). In skin lesions, mainly hypodense eosinophils were observed suggesting an activated state (43). Such activated eosinophils were located in the basement membrane zone and showed degranulation on keratinocytes (44). Recently, the expression of CD69, reflecting an activation of eosinophils, has been observed in BP (45). Eosinophil degranulation was most prominent in early erythematous and pre-bullous (urticarial) lesions and thus seemed to precede blister formation (34). The accumulation of eosinophils in the skin correlated with the serum levels of BP autoantibodies of the IgE type in the subgroup of patients with IgE to BP230 (45).

A Th2 milieu, and together with it, cytokines and chemokines affecting eosinophil recruitment, activation, and survival, have been found in lesional skin, blister fluids and peripheral blood of patients with BP. In the skin of BP and pemphigoid gestationis patients, a predominance of Th2 cytokines such as IL-4, IL-5 and IL-13 has been observed (46, 47), even though elevated levels of both Th1 and Th2 chemokines were also found in the blood (48, 49). The serum levels of chemokines such as interferon-gamma induced protein (IP)-10, monokine induced by gamma-interferon (MIG), monocyte chemoattractant protein (MCP)-1 and eotaxin significantly correlated with the severity and activity of BP (50). Activated eosinophils were shown to preferentially attach to BP-skin in the presence of IL-5 (46, 47). Moreover, eotaxins, in particular CC chemokine ligands (CCL)11 and CCL26, and CCL17 (TARC) as well as their receptors CCR3 and CCR4, respectively, have been demonstrated in BP lesions (50-52). In addition to epithelial cells, eosinophils themselves expressed Th2 chemokines such as eotaxin and MCP-4, in particular upon stimulation with IL-5 (53).

Blister fluids of BP have been reported to contain eosinophil chemotactic factors (54) and may stimulate eosinophil colony formation and activation (55). Eotaxin that was strongly expressed by the keratinocytes around blisters, was detected at high levels in blister fluids correlating with the number of tissue eosinophils (56). Moreover, blister fluids contain high amounts of Th2 cytokines including IL-5 (57) (Figure 1).

Peripheral blood eosinophilia is a common finding in BP and may range from 5 to 43% (58). In BP patients, the levels of ECP and MPO were increased compared to controls and decreased upon immunosuppressive therapy (59). Elevated levels of IL-5 in serum and blister fluid correlated with ECP levels and disease severity (60, 61). Anti-inflammatory therapies such as interferon-gamma or prednisolone plus intravenous immunoglobulins for patients with severe BP resulted in a decrease of IL-5 levels and blood eosinophil numbers in parallel with the clinical improvement (62, 63). Serum EDN levels strongly correlated with NC16A-specific IgG (64). It has been suggested that by releasing tissue factor (TF), eosinophils might activate the coagulation cascade in BP, subsequently resulting in inflammation, tissue damage, blister formation and possibly thrombotic risk (65).

Eosinophils and tissue damage in BP

Granule proteins have been observed in intact eosinophils as well as in extracellular granule deposits in the tissue of herpes gestationis (66). In addition to granule deposits in the tissue and flame figures, EETs have been detected in BP lesions (40). Interestingly, some of the EETs formed by eosinophils lining the dermal-epidermal junction were directed toward the basement membrane zone (40) (Figure 1).

The 92 kD-gelatinase (MMP-9) was found to be actively expressed by eosinophils in BP lesions and to be present in blister fluids (67) (Figure 1). In vitro experiments showed that 92-kD gelatinase is able to cleave the extracellular, collagenous domain of recombinant 180-kD BP antigen (67). In addition to eosinophils, MMP-9, MMP-2 and MMP-13 were expressed by T cells (68). Gelatinase-deficient mice were resistant to the blistering effect of passively transfected anti-mBP180 antibodies (69). In an ex vivo BP model, the inhibition of leukocyte elastase and MMP-9 resulted in a suppression of blistering (70).

Eosinophils and experimental BP models

Upon injection of blister fluid of BP patients in the skin of a guinea pig, a mixed dermal infiltration containing mainly neutrophils, but also eosinophils, has been reported (71). In SCID mice with engrafted human skin, the subcutaneous injection of an anti-basement membrane zone antibody led to an infiltration of eosinophils and

histologically evident subepidermal blister formation (72). Similarly, a mixed skin infiltrate composed of eosinophils, neutrophils and mast cells was observed in human skin grafted to nu/nu mice upon receiving IgE antibodies isolated from BP sera (73). The importance of neutrophils and neutrophil elastase in inducing subepithelial blister formation has been shown in various models of BP (74-76). The recruitment of neutrophils to the tissue depended on mast cell activation and degranulation following stimulation by macrophages (77-79). The function of anti-mBP180 IgG was mediated by its Fc domain, whereas the F(ab')₂ of IgG had no substantial pathogenic activity (79, 80). Fc gamma receptors II, III and IV have been reported to be involved in BP (81, 82). Complement has been demonstrated to be necessary for blister formation in a mouse model, but was not essential in an ex vivo cryosection model of BP (79, 83). As shown for neutrophils, the generation of reactive oxygen species was a prerequisite for subepithelial blistering (76).

The controversy about eosinophils and IgE in BP

In a subgroup of BP patients, both tissue bound and circulating IgE autoantibodies directed to BP antigens can be detected and their presence correlated with disease severity (84-86). As mentioned above, when an IgE hybridoma to LABD97, a component of the shed ectodomain of bullous pemphigoid antigen 2, or IgE from BP patients were injected in animal BP models, erythema and intense scratching as well as eosinophil infiltration and degranulation of mast cells were observed in histology (72, 73). In humans, IgE anti-BP230 autoantibody levels showed a strong association with local eosinophil accumulation (45). However, it seems unlikely that eosinophils directly interact with IgE, since they lack functionally active high-affinity IgE receptors (FcεRI) (87, 88). In fact, BP antigen-specific degranulation of basophils and/or mast cells rather than eosinophils has been suggested as a mechanism by which IgE may contribute to lesion development (89). Recently, minimal expression of the FcεRI alpha-chain on eosinophils of BP patients has been shown, however, a functionality of the receptor has not been demonstrated (90). Moreover, the same authors reported that IgE to BP antigens did not mediate either eosinophil degranulation or eosinophil localization to the dermal-epidermal junction (65).

Eosinophil-induced DES in a cryosection model

Eosinophilic cells derived from a human myeloid leukemia cell line were shown to localize at the dermal-epidermal junction in the presence of BP serum, but not upon incubation with control serum (64). The attachment to the DEJ was mediated by IgG and complement, whereas IgE had no effect (64). However, under these conditions, a subepithelial blistering could not be observed, presumably owing to a lack of eosinophil degranulation (64). In agreement with these findings, we have recently found that purified human eosinophils added to ex vivo skin sections in the presence of BP sera did not induce any DES while extensive DES was observed when the whole leukocyte fraction or purified neutrophils were used (90). However, eosinophils stimulated with IL-5 caused diffuse tissue damage including focal separation at the DEJ (91). Moreover, in the presence of BP sera, IL-5 activated eosinophils lined up at the DEJ and induced DES of approximately 20% of the DEJ (91). Under these conditions, eosinophil-induced DES depended on adhesion and Fc γ R binding, suggesting that BP autoantibodies directly activate eosinophils and/or attract them to the DEJ (91). Next, de Graauw et al. investigated molecular mechanisms involved in DES induced by IL-5 activated eosinophils in the presence of BP sera. Upon incubation with diphenyleneiodonium (DPI), a NADPH inhibitor, DES was decreased in a concentration-dependent manner (91). The observation that blocking of degranulation significantly reduced eosinophil-induced DES implied that toxic granule proteins directly contribute to blistering. Moreover, a role for EETs was assumed since adding DNase to eosinophils which had been activated by IL-5 and BP sera significantly decreased DES in the cryosection model (91) (Figure 1).

Therapeutic implications

Recognizing eosinophils as major players in the pathogenesis of BP would open new perspectives for a targeted therapy. So far, topical and systemic steroids have been recommended as first line therapy of both localized and generalized BP (3). If steroids are not sufficient, immunosuppressives such as azathioprine, methotrexate, mycophenolate or chlorambucil might be added (3). Recently, rituximab and omalizumab, monoclonal antibodies targeting B cells (CD20) and IgE, respectively, have been shown to be effective in BP (92, 93). The mortality of patients with BP, in particular when treated with systemic steroids and immunosuppressive drugs, is

significantly increased as compared to the general population (94, 95). Thus, there is an urgent need for effective, well-tolerated and safe therapeutic tools for BP patients.

The anti-IL-5 antibodies mepolizumab and reslizumab have demonstrated efficacy and safety in patients with allergic diseases and extrinsic hypereosinophilic syndromes (96). Moreover, blocking the IL-5 receptor led to a reduction of blood, bone marrow, and tissue eosinophilia in asthma patients (9). Based on the knowledge that IL-5 specifically regulates eosinophil production, activation and survival and on the observations that IL-5 is increased in the skin, blister fluids and peripheral blood in BP patients, there is a rationale for investigating the clinical effects of inhibiting IL-5 or its receptor in BP. A clinical trial studying the effect of mepolizumab on BP has been initiated (www.clinicaltrials.gov; NCT01705795).

Since considerable amounts of eotaxins and their receptor CCR3 have been found in lesional BP, the inhibition of eosinophil recruitment by blocking eotaxins or CCR3 would be a further approach to treating BP. A clinical trial with bertilimumab, an anti-eotaxin-1 antibody, in BP is ongoing (www.clinicaltrials.gov; NCT02226146).

Instead of inhibiting cytokines and chemokines regulating eosinophil function, T cells as their main source could be targeted. Current therapies directly (e.g. steroids, immunosuppressives) or indirectly (e.g. rituximab) suppress T cell function. A novel approach to inhibit Th2 cell activation is the application of a GATA-3 specific DNase (98). Prostaglandin D2 (PGD₂) has been reported to mediate activation and recruitment of eosinophils, basophils, and Th2 cells, as well as to promote an enhanced Th2 cytokine production through its receptor chemoattractant receptor-homologous molecule on Th2 cells (CRTH2). Blocking CRTH2 has been shown to be effective in eosinophilic diseases such as asthma and eosinophilic esophagitis (99, 100). So far, studies with CRTH2 inhibitors in BP are lacking. In addition to inflammatory cells, epithelial cells may produce cytokines promoting Th2 reactions including eosinophil activation. In BP, keratinocytes were shown to express TSLP and eotaxin (6, 56). Thus, in addition to inhibiting eotaxin, suppressing TSLP would be worthwhile to study in BP.

Perspective

Over the last decades, increasing evidence for a pathogenic role of eosinophils in BP in mediating tissue damage has been presented. The proof of an active contribution by eosinophils to subepithelial blister formation in BP patients, however, can only be indirectly adduced. Recently, eosinophils have been reported to be able to induce DES in a cryosection model of BP. So far, no animal model for BP showing that eosinophils contribute to blistering has yet been reported, but further evidence for the role of eosinophils in BP can be anticipated from clinical trials investigating targeted anti-eosinophil therapies in humans.

References

1. Brick KE, Weaver CH, Lohse CM, Pittelkow MR, Lehman JS, Camilleri MJ, Al-Hashimi M, Wieland CN. Incidence of bullous pemphigoid and mortality of patients with bullous pemphigoid in Olmsted County, Minnesota, 1960 through 2009. *J Am Acad Dermatol* 2014;71:92-99
2. della Torre R, Combescure C, Cortés B, Marazza G, Beltraminelli H, Naldi L, Borradori L. Clinical presentation and diagnostic delay in bullous pemphigoid: a prospective nationwide cohort. *Br J Dermatol* 2012;167:1111-1117.
3. Feliciani C, Joly P, Jonkman MF, Zambruno G, Zillikens D, Ioannides D, Kowalewski C, Jedlickova H, Kárpáti S, Marinovic B, Mimouni D, Uzun S, Yayli S, Hertl M, Borradori L. Management of bullous pemphigoid: the European Dermatology Forum consensus in collaboration with the European Academy of Dermatology and Venereology. *Br J Dermatol* 2015;172:867-877.
4. Stanley JR. Cell adhesion molecules as targets of autoantibodies in pemphigus and pemphigoid, bullous diseases due to defective epidermal cell adhesion. *Adv Immunol* 1993;53:291-325.
5. Liu Z, Diaz LA, Troy JL et al. A passive transfer model of the organ specific autoimmune disease, bullous pemphigoid, using antibodies generated against the hemidesmosomal antigen, BP180. *J Clin Invest* 1993;92:2480-2488.
6. Roth N, Städler S, Lemann M, Hösli S, Simon HU, Simon D. Distinct eosinophil cytokine expression patterns in skin diseases - the possible

- existence of functionally different eosinophil subpopulations. *Allergy* 2011;66:1477-1486.
7. Simon D, Simon HU. Eosinophilic disorders. *J Allergy Clin Immunol* 2007;119:1291-1300.
 8. Osgood EE, Brownlee IE, Osgood MW, Ellis DM, Cohen W. Total differential and absolute leukocyte counts and sedimentation rates. *Arch Int Med* 1939;64:105-120.
 9. Sanderson CJ. Interleukin-5, eosinophils, and disease. *Blood* 1992;79:3101-3109.
 10. Simon HU, Yousefi S, Schranz C, Schapowal A, Bachert C, Blaser K. Direct demonstration of delayed eosinophil apoptosis as a mechanism causing tissue eosinophilia. *J Immunol* 1997;158:3902-3908.
 11. Klion AD, Nutman TB. The role of eosinophils in host defense against helminth parasites. *J Allergy Clin Immunol* 2004;113:30-37.
 12. Yousefi S, Gold JA, Andina N, Lee JJ, Kelly AM, Kozlowski E, Schmid I, Straumann A, Reichenbach J, Gleich GJ, Simon HU. Catapult-like release of mitochondrial DNA by eosinophils contributes to antibacterial defense. *Nat Med* 2008;14:949-953.
 13. Morshed M, Yousefi S, Stöckle C, Simon HU, Simon D. Thymic stromal lymphopoietin stimulates the formation of eosinophil extracellular traps. *Allergy* 2012;67:1127-1137.
 14. Frigas E, Motojima S, Gleich GJ. The eosinophilic injury to the mucosa of the airways in the pathogenesis of bronchial asthma. *Eur Respir J* 1991;13:123-S135.
 15. Mawhorter SD, Kazura JW, Boom WH. Human eosinophils as antigen-presenting cells: relative efficacy for superantigen- and antigen-induced CD4+ T-cell proliferation. *Immunology* 1994;81:584-591.
 16. Jacobsen EA, Taranova AG, Lee NA, Lee JJ. Eosinophils: singularly destructive effector cells or purveyors of immunoregulation. *J Allergy Clin Immunol* 2007;119:1313-1320.
 17. Straumann A, Simon HU. The physiological and pathophysiological roles of eosinophils in the gastrointestinal tract. *Allergy* 2004;59:15-25.
 18. Kay AB, Phipps S, Robinson DS. A role for eosinophils in airway remodelling in asthma. *Trends Immunol* 2004;25:477-482.

19. Foley SC, Prefontaine D, Hamid Q. Role of eosinophils in airway remodeling. *J Allergy Clin Immunol* 2007;119:1563-1566.
20. Chu VT, Fröhlich A, Steinhauser G, Scheel T, Roch T, Fillatreau S, Lee JJ, Löhning M, Berek C. Eosinophils are required for the maintenance of plasma cells in the bone marrow. *Nat Immunol* 2011;12:151-159.
21. Lamkhioed B, Gounni AS, Aldebert D, Delaporte E, Prin L, Capron A, Capron M. Synthesis of type 1 (IFN gamma) and type 2 (IL-4, IL-5, and IL-10) cytokines by human eosinophils. *Ann N Y Acad Sci* 1996;796:203-208.
22. Ohno I, Nitta Y, Yamauchi K, Hoshi H, Honma M, Woolley K, O'Byrne P, Tamura G, Jordana M, Shirato K. Transforming growth factor beta 1 (TGF beta 1) gene expression by eosinophils in asthmatic airway inflammation. *Am J Respir Cell Mol Biol* 1996;15:404-409.
23. Schmid-Grendelmeier P, Altnauer F, Fischer B, Bizer C, Straumann A, Menz G, Blaser K, Wüthrich B, Simon HU. Eosinophils express functional IL-13 in eosinophilic inflammatory diseases. *J Immunol* 2002;169:1021-1027.
24. Lampinen M, Carlson M, Håkansson LD, Venge P. Cytokine-regulated accumulation of eosinophils in inflammatory disease. *Allergy* 2004;59:793-805.
25. Wang YH, Liu YJ. Thymic stromal lymphopoietin, OX40-ligand, and interleukin-25 in allergic responses. *Clin Exp Allergy* 2009;39:798-806.
26. Kunsleben N, Rüdrieh U, Gehring M, Novak N, Kapp A, Raap U. IL-31 induces chemotaxis, calcium Mobilization, release of reactive oxygen species, and CCL26 in eosinophils, which are capable to release IL-31. *J Invest Dermatol* 2015;135:1908-1911.
27. Kariyawasam HH, Robinson DS. The eosinophil: the cell and its weapons, the cytokines, its locations. *Semin Respir Crit Care Med* 2006;27:117-127.
28. Peters MS, Rodriguez M, Gleich GJ. Localization of human eosinophil granule major basic protein, eosinophil cationic protein, and eosinophil-derived neurotoxin by immunoelectron microscopy. *Lab Invest* 1986;54:656-662.
29. Gleich GJ, Frigas E, Loegering DA, Wassom DL, Steinmuller D. Cytotoxic properties of the eosinophil major basic protein. *J Immunol* 1979;123:2925-2927.
30. Kroegel C, Costabel U, Matthys H. Mechanism of membrane damage mediated by eosinophil major basic protein. *Lancet* 1987;1:1380-1381.

31. Soragni A, Yousefi S, Stoeckle C, Soriaga AB, Sawaya MR, Kozlowski E, Schmid I, Radonjic-Hoesli S, Boutet S, Williams GJ, Messerschmidt M, Seibert MM, Cascio D, Zatsepin NA, Burghammer M, Riekel C, Colletier JP, Riek R, Eisenberg DS, Simon HU. Toxicity of eosinophil MBP is repressed by intracellular crystallization and promoted by extracellular aggregation. *Mol Cell* 2015;57:1011-1021.
32. Young JD, Peterson CG, Venge P, Cohn ZA. Mechanism of membrane damage mediated by human eosinophil cationic protein. *Nature* 1986;321:613-616.
33. Gleich GJ, Loegering DA, Bell MP, Checkel JL, Ackerman SJ, McKean DJ. Biochemical and functional similarities between human eosinophil-derived neurotoxin and eosinophil cationic protein: homology with ribonucleases. *Proc Natl Acad Sci USA* 1986;83:3146-3150.
34. Rosenberg HF, Domachowske JB. Eosinophils, eosinophil ribonucleases, and their role in host defence against respiratory virus pathogens. *J Leukoc Biol* 2001;70:691-698
35. Simon HU, Weber M, Becker E, Zilberman Y, Blaser K, Levi-Schaffer F. Eosinophils maintain their capacity to signal and release eosinophil cationic protein upon repetitive stimulation with the same agonist. *J Immunol* 2000; 165:4069-4075
36. Okada S, Kita H, George TJ, Gleich GJ, Leiferman KM. Migration of eosinophils through basement membrane components in vitro: role of matrix metalloproteinase-9. *Am J Respir Cell Mol Biol* 1997;17:519-528.
37. Borrego L, Maynard B, Peterson EA, George T, Iglesias L, Peters MS, Newman W, Gleich GJ, Leiferman KM. Deposition of eosinophil granule proteins precedes blister formation in bullous pemphigoid. Comparison with neutrophil and mast cell granule proteins. *Am J Pathol* 1996;148:897-909.
38. Beer TW, Langtry JA, Phillips WG, Wojnarowska F. Flame figures in bullous pemphigoid. *Dermatology* 1994;188:310-312.
39. Watanabe H, Sueki H, Kitami A, Kakuchi C, Ikeda Y, Nagata S, Hashimoto T, Iijima M. Flame figures associated with bullous pemphigoid. *J Dermatol* 1998;25:632-636.

40. Simon D, Hoesli S, Roth N, Staedler S, Yousefi S, Simon HU. Eosinophil extracellular DNA traps in skin diseases. *J Allergy Clin Immunol* 2011;127:194-199.
41. Lever WF: Pemphigus: A histopathologic study. *Arch Dermatol* 1951;64:727-753.
42. Eng AM, Moncada B. Bullous pemphigoid and dermatitis herpetiformis. Histopathologic differentiation of bullous pemphigoid and dermatitis herpetiformis. *Arch Dermatol* 1974;110:51-57.
43. Tsuda S, Miyasato M, Iryo K, Nakama T, Kato K, Sasai Y. Eosinophil phenotypes in bullous pemphigoid. *J Dermatol* 1992;19:270-279.
44. Engmann J, Rüdrieh U, Behrens G, Papakonstantinou E, Gehring M, Kapp A, Raap U. Increased Activity and Apoptosis of Eosinophils in Blister Fluids, Skin and Peripheral Blood of Patients with Bullous Pemphigoid. *Acta Derm Venereol* 2017;97:464-471.
45. Ishiura N, Fujimoto M, Watanabe R, Nakashima H, Kuwano Y, Yazawa N, Echigo T, Okochi H, Tamaki K. Serum levels of IgE anti-BP180 and anti-BP230 autoantibodies in patients with bullous pemphigoid. *J Dermatol Sci* 2008;49:153-161.
46. Rico MJ, Benning C, Weingart ES, Streilein RD, Hall RP 3rd. Characterization of skin cytokines in bullous pemphigoid and pemphigus vulgaris. *Br J Dermatol* 1999;140:1079-1086.
47. Fabbri P, Caproni M, Berti S, Bianchi B, Amato L, De Pità O, Frezzolini A. The role of T lymphocytes and cytokines in the pathogenesis of pemphigoid gestationis. *Br J Dermatol* 2003;148:1141-8114.
48. Echigo T, Hasegawa M, Shimada Y, Inaoki M, Takehara K, Sato S. Both Th1 and Th2 chemokines are elevated in sera of patients with autoimmune blistering diseases. *Arch Dermatol Res* 2006;298:38-45.
49. Nakashima H, Fujimoto M, Asashima N, Watanabe R, Kuwano Y, Yazawa N, Maruyama N, Okochi H, Kumanogoh A, Tamaki K. Serum chemokine profile in patients with bullous pemphigoid. *Br J Dermatol* 2007;156:454-459.
50. Frezzolini A, Teofoli P, Cianchini G, Barduagni S, Ruffelli M, Ferranti G, Puddu P, De Pita O. Increased expression of eotaxin and its specific receptor CCR3 in bullous pemphigoid. *Eur J Dermatol* 2002;12:27-31.

51. Kakinuma T, Wakugawa M, Nakamura K, Hino H, Matsushima K, Tamaki K. High level of thymus and activation-regulated chemokine in blister fluid and sera of patients with bullous pemphigoid. *Br J Dermatol* 2003;148:203-210.
52. Günther C, Wozel G, Meurer M, Pfeiffer C. Up-regulation of CCL11 and CCL26 is associated with activated eosinophils in bullous pemphigoid. *Clin Exp Immunol* 2011;166:145-153.
53. Gounni Abdelilah S, Wellemans V, Agouli M, Guenounou M, Hamid Q, Beck LA, Lamkhioued B. Increased expression of Th2-associated chemokines in bullous pemphigoid disease. Role of eosinophils in the production and release of these chemokines. *Clin Immunol* 2006;120:220-231.
54. Dierksmeier U, Frosch PJ, Czarnetzki BM. Eosinophil chemotactic factor (ECF) in blister fluid of dermatological diseases. *Br J Dermatol* 1980;102:43-48.
55. Varigos GA, Morstyn G, Vadas MA. Bullous pemphigoid blister fluid stimulates eosinophil colony formation and activates eosinophils. *Clin Exp Immunol* 1982;50:555-562.
56. Wakugawa M, Nakamura K, Hino H, Toyama K, Hattori N, Okochi H, Yamada H, Hirai K, Tamaki K, Furue M. Elevated levels of eotaxin and interleukin-5 in blister fluid of bullous pemphigoid: correlation with tissue eosinophilia. *Br J Dermatol* 2000;143:112-116.
57. Ameglio F, D'Auria L, Bonifati C, Ferraro C, Mastroianni A, Giacalone B. Cytokine pattern in blister fluid and serum of patients with bullous pemphigoid: relationships with disease intensity. *Br J Dermatol* 1998;138:611-614.
58. Bushkell LL, Jordon RE. Bullous pemphigoid: a cause of peripheral blood eosinophilia. *J Am Acad Dermatol* 1983;8:648-651.
59. Czech W, Schaller J, Schöpf E, Kapp A. Granulocyte activation in bullous diseases: release of granular proteins in bullous pemphigoid and pemphigus vulgaris. *J Am Acad Dermatol* 1993;29:210-215.
60. D'Auria L, Pietravalle M, Mastroianni A, Ferraro C, Mussi A, Bonifati C, Giacalone B, Ameglio F. IL-5 levels in the serum and blister fluid of patients with bullous pemphigoid: correlations with eosinophil cationic protein, RANTES, IgE and disease severity. *Arch Dermatol Res* 1998;290:25-27.

61. Engineer L, Bhol K, Kumari S, Razzaque Ahmed A. Bullous pemphigoid: interaction of interleukin 5, anti-basement membrane zone antibodies and eosinophils. A preliminary observation. *Cytokine* 2001;13:32-38.
62. Nakama T, Ishii N, Ono F, Hamada T, Yasumoto S, Hashimoto T. Efficacy of interferon-gamma in patients with refractory bullous pemphigoid. *J Dermatol* 2007;34:737-745.
63. Yamashita C, Nakamizo S, Honda Y, Dainichi T, Kabashima K. Combination therapy of prednisolone and i.v. immunoglobulin treatment decreases circulating interleukin-5 and eosinophils in a patient with bullous pemphigoid. *J Dermatol* 2017;44:101-102.
64. Messingham KN, Wang JW, Holahan HM, Srikantha R, Aust SC, Fairley JA. Eosinophil localization to the basement membrane zone is autoantibody- and complement-dependent in a human cryosection model of bullous pemphigoid. *Exp Dermatol* 2016;25:50-55.
65. Marzano AV, Tedeschi A, Fanoni D, Bonanni E, Venegoni L, Berti E, Cugno M. Activation of blood coagulation in bullous pemphigoid: role of eosinophils, and local and systemic implications. *Br J Dermatol* 2009;160:266-272.
66. Scheman AJ, Hordinsky MD, Groth DW, Vercellotti GM, Leiferman KM. Evidence for eosinophil degranulation in the pathogenesis of herpes gestationis. *Arch Dermatol* 1989;125:1079-1083.
67. Ståhle-Bäckdahl M, Inoue M, Guidice GJ, Parks WC. 92-kD gelatinase is produced by eosinophils at the site of blister formation in bullous pemphigoid and cleaves the extracellular domain of recombinant 180-kD bullous pemphigoid autoantigen. *J Clin Invest* 1994;93:2022-2030.
68. Niimi Y, Pawankar R, Kawana S. Increased expression of matrix metalloproteinase-2, matrix metalloproteinase-9 and matrix metalloproteinase-13 in lesional skin of bullous pemphigoid. *Int Arch Allergy Immunol* 2006;139:104-113.
69. Liu Z, Shipley JM, Vu TH, Zhou X, Diaz LA, Werb Z, Senior RM. Gelatinase B-deficient mice are resistant to experimental bullous pemphigoid. *J Exp Med* 1998;188:475-482.
70. Shimanovich I, Mihai S, Oostingh GJ, Ilenchuk TT, Bröcker EB, Opdenakker G, Zillikens D, Sitaru C. Granulocyte-derived elastase and gelatinase B are required for dermal-epidermal separation induced by autoantibodies from

- patients with epidermolysis bullosa acquisita and bullous pemphigoid. *J Pathol* 2004;204:519-527.
71. Naito K, Morioka S, Ikeda S, Ogawa H. Experimental bullous pemphigoid in guinea pigs: the role of pemphigoid antibodies, complement, and migrating cells. *J Invest Dermatol* 1984;82:227-230.
72. Zone JJ, Taylor T, Hull C, Schmidt L, Meyer L. IgE basement membrane zone antibodies induce eosinophil infiltration and histological blisters in engrafted human skin on SCID mice. *J Invest Dermatol* 2007;127:1167-174.
73. Fairley JA, Burnett CT, Fu CL, Larson DL, Fleming MG, Giudice GJ. A pathogenic role for IgE in autoimmunity: bullous pemphigoid IgE reproduces the early phase of lesion development in human skin grafted to nu/nu mice. *J Invest Dermatol* 2007;127:2605-2611.
74. Liu Z, Giudice GJ, Zhou X, Swartz SJ, Troy JL, Fairley JA, Till GO, Diaz LA. A major role for neutrophils in experimental bullous pemphigoid. *J Clin Invest* 1997;100:1256-1263.
75. Liu Z, Shapiro SD, Zhou X, Twining SS, Senior RM, Giudice GJ, Fairley JA, Diaz LA. A critical role for neutrophil elastase in experimental bullous pemphigoid. *J Clin Invest* 2000;105:113-123.
76. Chiriac MT, Roesler J, Sindrilaru A, Scharffetter-Kochanek K, Zillikens D, Sitaru C. NADPH oxidase is required for neutrophil-dependent autoantibody-induced tissue damage. *J Pathol* 2007;212:56-65.
77. Chen R, Ning G, Zhao ML, Fleming MG, Diaz LA, Werb Z, Liu Z. Mast cells play a key role in neutrophil recruitment in experimental bullous pemphigoid. *J Clin Invest* 2001;108:1151-1158.
78. Chen R, Fairley JA, Zhao ML, Giudice GJ, Zillikens D, Diaz LA, Liu Z. Macrophages, but not T and B lymphocytes, are critical for subepidermal blister formation in experimental bullous pemphigoid: macrophage-mediated neutrophil infiltration depends on mast cell activation. *J Immunol* 2002;169:3987-3992.
79. Sitaru C, Schmidt E, Petermann S, Munteanu LS, Bröcker EB, Zillikens D. Autoantibodies to bullous pemphigoid antigen 180 induce dermal-epidermal separation in cryosections of human skin. *J Invest Dermatol* 2002;118:664-671.

80. Zhao M, Trimbeger ME, Li N, Diaz LA, Shapiro SD, Liu Z. Role of FcRs in animal model of autoimmune bullous pemphigoid. *J Immunol* 2006;177:3398-3405.
81. Yu X, Holdorf K, Kasper B, Zillikens D, Ludwig RJ, Petersen F. FcγRIIA and FcγRIIIB are required for autoantibody-induced tissue damage in experimental human models of bullous pemphigoid. *J Invest Dermatol* 2010;130:2841-2844.
82. Schulze FS, Beckmann T, Nimmerjahn F, Ishiko A, Collin M, Köhl J, Goletz S, Zillikens D, Ludwig R, Schmidt E. Fcγ receptors III and IV mediate tissue destruction in a novel adult mouse model of bullous pemphigoid. *Am J Pathol* 2014;184:2185-2196.
83. Liu Z, Giudice GJ, Swartz SJ, Fairley JA, Till GO, Troy JL, Diaz LA. The role of complement in experimental bullous pemphigoid. *J Clin Invest* 1995;95:1539-1544.
84. Delaporte E, Dubost-Brama A, Ghohestani R, Nicolas JF, Neyrinck JL, Bergoend H, Janin A, Capron M. IgE autoantibodies directed against the major bullous pemphigoid antigen in patients with a severe form of pemphigoid. *J Immunol* 1996;157:3642-3647.
85. Yayli S, Pelivani N, Beltraminelli H, Wirthmüller U, Belezmay Z, Horn M, Borradori L. Detection of linear IgE deposits in bullous pemphigoid and mucous membrane pemphigoid: a useful clue for diagnosis. *Br J Dermatol* 2011;165:1133-1137.
86. Christophoridis S, Büdinger L, Borradori L, Hunziker T, Merk HF, Hertl M. IgG, IgA and IgE autoantibodies against the ectodomain of BP180 in patients with bullous and cicatricial pemphigoid and linear IgA bullous dermatosis. *Br J Dermatol* 2000;143:349-355.
87. Kita H, Kaneko M, Bartemes KR, Weiler DA, Schimming AW, Reed CE, Gleich GJ. Does IgE bind to and activate eosinophils from patients with allergy? *J Immunol* 1999;162:6901-6911.
88. Seminario MC, Saini SS, MacGlashan DW Jr, Bochner BS. Intracellular expression and release of Fc epsilon RI alpha by human eosinophils. *J Immunol* 1999;162:6893-6900.
89. Dimson OG, Giudice GJ, Fu CL, Van den Bergh F, Warren SJ, Janson MM, et al. Identification of a potential effector function for IgE autoantibodies in the

- organ-specific autoimmune disease bullous pemphigoid. *J Invest Dermatol* 2003;120:784–788.
90. Messingham KN, Holahan HM, Frydman AS, Fullenkamp C, Srikantha R, Fairley JA. Human eosinophils express the high affinity IgE receptor, FcεRI, in bullous pemphigoid. *PLoS One*. 2014;9:e107725.
91. de Graauw E, Sitaru C, Horn M, Borradori L, Yousefi S, Simon HU, Simon D. Evidence for a role of eosinophils in blister formation in bullous pemphigoid. *Allergy* 2017; Epub ahead of print.
92. Kasperkiewicz M, Shimanovich I, Ludwig RJ, Rose C, Zillikens D, Schmidt E. Rituximab for treatment-refractory pemphigus and pemphigoid: a case series of 17 patients. *J Am Acad Dermatol* 2011;65:552-558.
93. Fairley JA, Baum CL, Brandt DS, Messingham KA. Pathogenicity of IgE in autoimmunity: successful treatment of bullous pemphigoid with omalizumab. *J Allergy Clin Immunol* 2009;123:704-705.
94. Cortés B, Marazza G, Naldi L, Combescure C, Borradori L; Autoimmune Bullous Disease Swiss Study Group. Mortality of bullous pemphigoid in Switzerland: a prospective study. *Br J Dermatol* 2011;165:368-374.
95. Joly P, Baricault S, Sparsa A, Bernard P, Bédane C, Duvert-Lehembre S, Courville P, Bravard P, Rémond B, Doffoel-Hantz V, Bénichou J. Incidence and mortality of bullous pemphigoid in France. *J Invest Dermatol* 2012;132:1998-2004.
96. Radonjic-Hoesli S, Valent P, Klion AD, Wechsler ME, Simon HU. Novel targeted therapies for eosinophil-associated diseases and allergy. *Annu Rev Pharmacol Toxicol* 2015;55:633-656.
97. Kolbeck R, Kozhich A, Koike M, Peng L, Andersson CK, et al. MEDI-563, a humanized anti-IL-5 receptor alpha mAb with enhanced antibody-dependent cell-mediated cytotoxicity function. *J Allergy Clin Immunol* 2010;125:1344–1353.
98. Sel S, Wegmann M, Dicke T, Sel S, Henke W, et al. Effective prevention and therapy of experimental allergic asthma using a GATA-3-specific DNase. *J Allergy Clin Immunol* 2008;121:910–916.
99. Barnes N, Pavord I, Chuchalin A, Bell J, Hunter M, et al. A randomized, double-blind, placebo-controlled study of the CRTH2 antagonist OC000459 in moderate persistent asthma. *Clin Exp Allergy* 2012;42:38–48.

100. Straumann A, Hoesli S, Bussmann Ch, Stuck M, Perkins M, et al. Anti-eosinophil activity and clinical efficacy of the CRTH2 antagonist OC000459 in eosinophilic esophagitis. *Allergy* 2013;68:375–385.

Figure legend

Figure 1 A proposal for the role of eosinophils in the pathogenesis of bullous pemphigoid (BP). Eosinophils are produced, recruited and activated by cytokines released by keratinocytes (TSLP, eotaxin) and inflammatory cells, e.g. T cells (IL-5). Via their Fc γ receptor (Fc γ R), eosinophils attach to the hemidesmosomes at the dermal-epidermal junction. Upon activation, eosinophils produce reactive oxygen species (ROS), form eosinophil extracellular traps (EETs) and degranulate, releasing toxic granule proteins (ECP, MBP), metalloproteinase (MMP)-9 and IL-31 and, in this way, cause blister formation and itching.

Acknowledgments

HUS is supported by the Swiss National Science Foundation (grant number 310030_166473). LB is supported by Swiss National Science Foundation (grant number 310030E-171664; for 2497_PEGASUS_TP7)

Authors' contribution

DS, LB and HUS designed and wrote this review article.

Conflict of interest: The authors declare no conflict of interest.

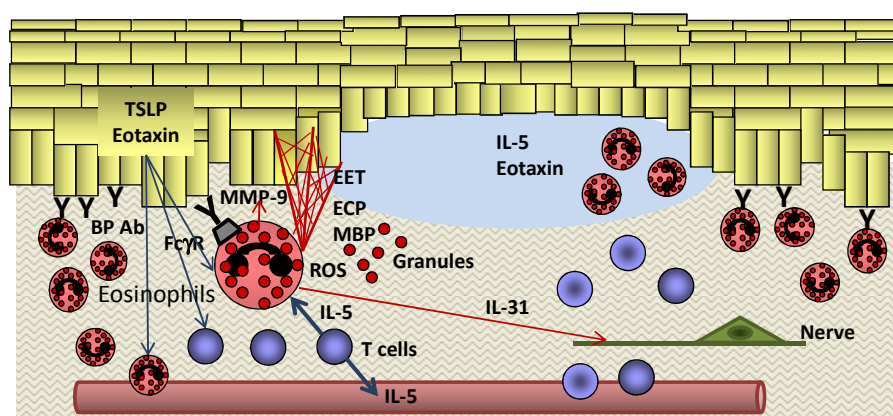

Figure 1