

Archived at the Flinders Academic Commons: http://dspace.flinders.edu.au/dspace/

'This is the peer reviewed version of the following article: Nilsson, Kjell G., et al. "Mid-term migration of a cementless, porous acetabular cup; A 5year Radiostereometric Analysis." Journal of Orthopaedics (2017).

which has been published in final form at http://dx.doi.org/10.1016/j.jor.2017.07.004

© 2017 Elsevier. This manuscript version is made available under the CC-BY-NC-ND 4.0 license http://creativecommons.org/licenses/by-nc-nd/4.0/

Accepted Manuscript

Title: Mid-term migration of a cementless, porous acetabular

cup; A 5 year Radiostereometric

Analysis<!--<RunningTitle>ER: Migration of a cementless

acetabular cup</RunningTitle>->

Authors: Kjell G. Nilsson, Annika Theodoulou, Graham

Mercer, Stephen J. Quinn, Jeganath Krishnan

PII: S0972-978X(17)30232-5

DOI: http://dx.doi.org/doi:10.1016/j.jor.2017.07.004

Reference: JOR 380

To appear in:

Received date: 12-7-2017 Accepted date: 21-7-2017

Please cite this article as: Kjell G.Nilsson, Annika Theodoulou, Graham Mercer, Stephen J.Quinn, Jeganath Krishnan, Mid-term migration of a cementless, porous acetabular cup; A 5year Radiostereometric Analysis (2010), http://dx.doi.org/10.1016/j.jor.2017.07.004

This is a PDF file of an unedited manuscript that has been accepted for publication. As a service to our customers we are providing this early version of the manuscript. The manuscript will undergo copyediting, typesetting, and review of the resulting proof before it is published in its final form. Please note that during the production process errors may be discovered which could affect the content, and all legal disclaimers that apply to the journal pertain.



Mid-term migration of a cementless, porous acetabular cup; A 5 year Radiostereometric Analysis

RUNNING HEADER: Migration of a cementless acetabular cup

Kjell G. Nilsson², Annika Theodoulou^{1, 3} Graham Mercer⁴, Stephen J. Quinn⁵, Jeganath Krishnan^{1, 3}

- 1. The International Musculoskeletal Research Institute Inc., Adelaide, South Australia, Australia.
- 2. Department of Surgical and Perioperative Sciences, Unit of Orthopaedics, Umeå University, Umeå, Sweden
- 3. School of Medicine, Flinders University, Adelaide, Australia.
- 4. Department of Orthopaedic Surgery, Repatriation General Hospital, South Australia, Australia.
- 5. Department of Statistics, Data Science and Epidemiology, Swinburne University of Technology, Melbourne, Australia.

Author Contact Details

Professor Kjell G. Nilsson,

Umeå University Hospital, S-901 85 Umeå, Sweden

Email: kjell.g.nilsson@umu.se

Contribution: Analysis, interpretation and write-up of Radiostereometric analysis findings

Associate Professor Graham Mercer,

Department of Orthopaedic Surgery, Repatriation General Hospital

216 Daws Rd, Daw Park, South Australia 5041, Australia.

Email: grahammercer267@gmail.com

Contribution: Study development and interpretation of clinical findings

Dr Stephen J. Quinn,

Department of Statistics, Data Science and Epidemiology, Swinburne University of

Technology

Hawthorn Victoria 3122 Australia

Email: sjquinn@swin.edu.au

Contribution: Statistical analysis and statistical interpretation and write-up of clinical

outcome measures.

Professor Jeganath Krishnan,

13 Laffers Road, Belair, South Australia, 5052 Australia.

Email: jegan@krishnan.com.au

Contribution: Study development and interpretation of clinical findings

Corresponding Author

Ms Annika Theodoulou,

The International Musculoskeletal Research Institute Inc.,

13 Laffers Road, Belair, South Australia, 5052 Australia.

Department of Orthopaedics, Flinders University, Adelaide, Australia

Telephone: 08 72318452; 61432 873 762

Email: annikatheod@gmail.com, annika.theodoulou@flinders.edu.au,

Annika. Theodoulou@imri.org.au,

Contribution: Literature review, collection of patient data, manuscript write-up.

Abstract

Purpose

The aim of the study was to determine the 5-year migratory and wear patterns, adverse events and clinical outcomes of a cementless, porous acetabular cup.

Methods

RSA imaging of a cohort of 11 patients was retrospective analysed at 5-years post Total Hip Arthroplasty (THA). Changes in pain, function and symptoms of the hip at 5-years post THA were compared to preoperative and 2-year postoperative assessments on the Harris Hip Score (HHS) and Hip Disability and osteoarthritis outcome score (HOOS).

Results

The majority of cup migration occurred up to 6-months and stabilised thereafter (6-months to 5-years, p=0.091–0.866, Wilcoxon Signed Rank test). The direction of rotation around the 3 axes was evenly distributed among the cups between anterior-posterior rotation, internal-external rotation and increased-decreased inclination. The majority of the cups translated proximally, at an average migration of 0.36 mm (± 95%CI 0.17) at 5-years post THA. Following initial bedding in, up to 6-months, there was no detectable polyethylene wear between 6-months and 5-years. At 5-years postoperatively, a statistically significant difference was observed across all HOOS subscales in comparison to preoperative values, with higher means reported at 5-years (p<0.001). The total mean HHS displayed a statistically significant improvement, increasing from 'poor' preoperatively to 'good' at 5-years post THA.

Conclusion

Following initial migration between discharge and 6-months, the cementless porous acetabular cup demonstrated a tendency for stabilisation from 6-months up to 5-years post THA, suggesting good mid-term fixation. Additionally, improvements in clinical outcome measures of pain, function and quality-of-life remained high following THA at 5-years post-surgery.

Key words:

Acetabular Cup; Migration; Radiostereometric Analysis; RSA; Total Hip Arthroplasty; THA

1. Introduction

Cementless acetabular components continue to grow as the fixation of choice for conventional Total Hip Arthroplasty (THA) in Australia.¹

Revision of primary conventional THA was reported at 3.9% in 2014 by the Australian National Joint Replacement Register. Loosening and lysis (28.0%), followed by dislocation (24.2%), continue to identify as major causes of revision and THA failure. At 7 years post-THA, loosening/lysis was identified as the predominant cause for revision. Large and, in particular, continuously, increasing migration implies instability. As such, monitoring the longer term stability of prosthetic devices is imperative.

The R3 acetabular cementless cup (Smith & Nephew, Memphis, TN) is one of the most frequently used acetabular components for conventional THA. From 2011 to 2014, the R3 cup listed as the third most commonly utilised acetabular model in Australia. Given the continual use of this acetabular component, further clinical data is necessary to monitor the performance of this cementless prosthesis. The present study considered the stability of the R3 cup through assessment of Radiostereometric Analysis (RSA).

RSA² is a technique used to accurately measure the true position of an object in three-dimensional space.³ RSA allows the quantitative assessment of in vivo migration of orthopaedic devices. Migratory patterns of orthopaedic prosthetics has been used to predict aseptic loosening and long term stability of the device. Pijls et al.⁴ conducted an RSA meta-analysis concluding a clinically relevant association between early migration of acetabular cups and late revision.

There are currently four acetabular articular surfaces in use in Australia, which include cross-linked Polyethylene (PE), Non Cross-linked PE, ceramic and metal. This R3 system can accommodate 3 bearings (PE, ceramic, metal), with the ceramic and PE currently in use. The present acetabular shell utilises a three-dimensional asymmetric titanium powder coating with 60% porosity (Stik Tite, Smith & Nephew). Porous coatings with high porosity and greater coefficients of friction have demonstrated good biological fixation. 5,6

In 2009, a prospective cohort study commenced to determine the safety and effectiveness of the R3 device. Participants were assessed pre-operatively and at 6 months, 1 year and 2 years post-THA.⁷ Findings at 2 years post-THA were identified as acceptable, yet within the 'at risk' range for early proximal migration (0.2 – 1.0 mm), and recommendations for further investigation were advised.⁷ Current views in studies of fixation suggest that the pattern of migration, rather than that magnitude, is of greater importance, highlighting the need for longer term follow-up.^{8,9} In the present study authors assessed the same participant cohort 5 years post-THA.

The aim of the study was to determine the 5 year migratory and wear patterns, adverse events and clinical outcomes of a R3 acetabular cup.

The primary objective was to evaluate the pattern of acetabular cup migration at 5 years post-THA.

Secondary objectives were to assess changes in pain, function and symptoms of the hip using the patient and clinician reported outcomes measures, the Harris Hip Score (HHS) and Hip Disability and osteoarthritis outcome score (HOOS), 5 years post-THA.

2. Material and Methods

A cohort of 20 participants took part in a prospective cohort study registered on the Australian New Zealand Clinical Trials registry (Registration Number:

A retrospective analysis of prospectively conducted RSA imaging was approved by XXX Human Research Ethics Committee (HREC No. 263.15).

Patients requiring a primary THA due to non-inflammatory degenerative joint disease were invited to participant in the trial. Patients were excluded from participation if they presented with any of the following characteristics: active infection or sepsis; vascular insufficiency, muscular atrophy, or neuromuscular disease severe enough to compromise implant stability or postoperative recovery; females of child-bearing age and not taking contraceptive precautions; inadequate bone stock to support the device; known moderate to severe renal insufficiency; known or suspected metal sensitivity; immunosuppression or receiving high doses of corticosteroids; emotional or neurological condition that would pre-empt their ability or willingness to participate; Body Mass Index (BMI) > 40 kg/m².

Initially, 21 patients consented for participation, however one participant was withdrawn due to a BMI increase of > 40 at the time of surgery (Fig. 1). Patient demographics are listed in Table 1.

2.1 Participant Cohort: At 5 year follow-up

ACTRN12608000234314).

By 2 years post-surgery 4 participants were withdrawn from the study and an additional 2 participants were unable to be included in the 2 year RSA due to unsuitable imaging.

Between the 2 and 5 year study follow-ups a further 2 participants were lost to follow-up due to withdrawal of consent and death, leaving a total of 14 participants available for follow-up at 5 years post-THA (Fig. 1).

2.2 Outcome measures

Patient and clinician reported outcome measures listed below are reported preoperatively, and at 2 years and 5 years post-THA.

2.2.1 Hip Disability and osteoarthritis outcome score 2.0 (HOOS)

The HOOS is a patient-reported outcome measure aimed to evaluate symptoms and functional limitations of the hip.¹⁰ It has been validated for patients with osteoarthritis preand post-THA.¹⁰ The HOOS consists of 40 items, subdivided into 5 subscales; Pain, Symptoms, Activity Limitations – Daily Living, Sports and Recreation Function and Hip Related Quality of Life. Participants' respond to each item on a 5-boxes Likert scale labelled *none, mild, moderate* and *severe,* equating from 0 points to 4 points. Each subscale is then summed and standardised into a total out of 100, providing a 0–100 worst-to-best point scale.¹⁰

2.2.2 The Harris Hip Score (HHS)

The HHS is a clinician-administered outcome measure used for rating pain and functional capacity of the hip.¹¹ It is widely adopted scoring system consisting of 4 domains totalling a maximum score of 0-to-100 points (pain (44), function (47), absence of deformity (5) and range of motion (4)).^{11,12} The higher the HHS score achieved, the less hip dysfunction presented ¹². The total HHS has been categorised as Poor (<70), Fair (70–79), Good (80–89) and Excellent (90–100). ^{13,14} The present paper compared the 5 year HHS to preoperative baseline HHS.

2.3 Operative details

Surgical procedures were performed at a single institution, by 9 orthopaedic surgeons. All participants underwent a posterolateral surgical approach, with the exception of 1 patient whose implant was inserted using a direct lateral approach.

Of the 11 participants analysed at the 5 year follow-up, 6 received the cemented Spectron femoral stem (Smith & Nephew), 4 received the cementless Anthology femoral stem (Smith & Nephew) and 1 received the CPCS cemented femoral stem (Smith & Nephew). Five patients received an oxidised zirconium (Oxinium, Smith & Nephew) femoral head, while 6 received a cobalt-chrome (CoCr) femoral head. A highly cross-linked polyethylene (XLPE) liner was used in 10 patients, however liner type was un-identifiable in 1 case.

2.4 Radiostereometric Analysis technique

Ten tantalum markers (0.8mm diameter; RSA Biomedical, Umea, Sweden) were placed in a standardised formation¹⁵ across the acetabulum whilst six tantalum markers (1.0mm diameter; RSA Biomedical, Umea, Sweden) were placed in the outer rim of the polyethylene liner at the time of surgery.

Baseline RSA examinations were performed at discharge within five days of surgery and again at 6, 12, 24, and 60 months postoperatively. All RSA examinations were taken with patients in a supine position. A ceiling-mounted radiographic tube and a mobile radiographic tube were used simultaneously to take exposures of the hip with a calibration cage (Uniplanar Cage Number 43; RSA Biomedical). Acetabular migration was measured by movement of the acetabular cup relative to the acetabulum, whilst polyliner wear was measured by movement of the femoral head centre relative to the polyliner of the cup, using the UmRSA

software (v6.0; RSA Biomedical). The accuracy of the technique was influenced by the stability and distribution of tantalum markers, determined by the mean error of rigid body fitting and the condition number respectively. A cut-off level of 0.30 mm for the mean error of rigid body fitting and 120 for the condition number were used for exclusion of patients from the analysis. As this paper focused on magnitude and pattern of migration, absolute values for the different parameters were displayed.

2.5 Statistical Analysis

Pijls et al.⁴ proposed that RSA studies of 10 to 60 participants followed for 2 years identified the same unsafe cups as data aggregated from thousands of patients captured at 10 years by joint registries. In consideration of this research, the study sample of 11 participants that remained at 5 years post-THA was anticipated to be sufficient in order to evaluate the migration of the R3 acetabular cup. The present research limited analysis to pre-operative, 2 year and 5 year data as the remaining time-points have been published.⁷

Change in migration between 6 months and 5 years was analysed using the Wilcoxon Signed Rank test. This test was employed as the absolute values of the different migration parameters were not normally distributed.

All remaining analyses were conducted using Stata 14.1 (StataCorp, College Station, Texas). Means scores for the HHS and each HOOS subscale were obtained using separate random effects mixed models. The independent variables in each model were year (treated as a categorical), BMI, age and gender. A subject was entered in the model as a random effect. P-values for differences were obtained using Stata's contrast command. A p-value of less than 0.05 (two-tailed) was deemed to be statistically significant.

3. Results

Of the 20 participants consented, 14 were contacted for follow-up at 5 years post-THA. Of these 14 participants, 3 were loss to follow-up following repeated contact attempts.

Consequently, 11 participants were assessed using the HHS and HOOS questionnaires (Fig. 1).

3.1 Radiostereometric Analysis

Of the 11 participants that underwent RSA imaging at 5 years post-THA, 9 were suitable for analysis. Radiographs of 2 study hips displayed poor marker visibility in the acetabulum, with condition numbers exceeding the acceptable range for inclusion, > 330 and > 175.

3.1.1 Acetabular cup migration

The migration of the cups in the different directions up to 5 years is displayed in Table 2. The majority of the migration occurred up to 6 months, following which the cups stabilised (6 months to 5 years, p = 0.091 - 0.866, Wilcoxon Signed Rank test). The direction of rotation around the 3 axes was evenly distributed among the cups between anterior-posterior rotation, internal-external rotation and increased-decreased inclination. The majority of the cups translated proximally.

3.1.2 Polyethylene wear

After the initial bedding in, up to 6 months, there was no detectable migration between 6 months and 5 years (Table 3). The annual migration (wear) from 6 months to 5 years was 0.002 mm (proximal wear) and 0.007 mm (2D wear).

3.2 Outcomes Measures

3.2.1 HOOS

Mean and 95% Confidence Intervals of each HOOS subscale are reported in Table 4. A statistically significant difference was observed across all subscales at 5 years postoperatively in comparison to preoperative values, with higher means reported at 5 years (p < 0.001). No significant difference in HOOS subscales were present between 2 years and 5 years post-THA (p > 0.05), with the exception of the subscale, *Sports and Recreation Function* which displayed a significant mean increase between 2 and 5 years postoperatively (p < 0.001). Findings are graphically represented in the HOOS profile (Fig. 2).

3.2.2 HHS

The mean preoperative HHS was 46.3 (43.6, 55.0) in comparison to 80.5 (72.9, 88.1) at 5 year post-THA. A statistically significant improvement was observed between 5 years postoperatively and preoperative values (p < 0.001).

3.3 Adverse Events (AE)

Over the 5 year follow-up duration, 2 AE were identified as relating to the study device or operative site. The first related to the study device and involved a fractured calcar of the femur, intraoperatively. A second involved Cellulitis at the operative site, post-THA. A total of 29 AE were reported for 8 participants in this cohort, however the remaining 27 events were classified as not related to the study device, nor the operative site (Appendix: Table 1).

4. Discussion

The aim of the study was to determine the 5 year migratory and wear patterns, adverse events and outcome measures of a R3 acetabular cup. Following initial migration between discharge and 6 months, the R3 acetabular cup demonstrated a tendency for stabilisation from 6 months up to 5 years post-THA.

The present study was primarily concerned with the pattern of migration rather than the magnitude of migration. Current views in RSA studies of fixation express that for cementless implants, the magnitude of migration from the initial postoperative RSA investigation to the following, i.e. 6 months, is not as significant as the pattern of migration from the second investigation onwards.^{8,9} Such views arise as the magnitude of migration is dependent on many factors such as quality of the bone, initial fixation and most importantly, the time interval between surgery and initial RSA imaging. The R3 cup now demonstrates stabilisation over time to 5 years post-THA, suggesting good mid-term success in regards of fixation. Uncemented acetabular cups have demonstrated similar migration patterns in recent literature. Salemyr et al. assessed the migration of another porous, titanium cup, concluding no micromotion following initial migration which plateaued at 6 months. 16 Several XLPE liners are available, however are developed using various manufacturing methods. Variations in manufacturing may include dose of radiation, type of radiation and the addition of vitamin E. Due to differing manufacturing processes it cannot be concluded that all XLPEs behave consistently in regards to wear, and as such are tested using RSA. The low annual wear rate for the XLPE of the R3 liner in the present study suggests that this variety of XLPE (Smith & Nephew) is an improvement compared to conventional polyethylene. As would be expected, the HOOS demonstrated statistically significant improvements in pain, symptoms, function and quality of life 5 years post-THA in comparison to the patient's

preoperative state. This finding is consistent with scores at 2 years,⁷ with the exception of even further improvements in *Sports and Recreation Function* at 5 years post-THA. It is speculated that the greater score may be attributable to increased strength of the gluteal muscle or patient confidence, over time.

Similarly, the total mean HHS increased from a *poor* score preoperatively to a *good* score 5 years postoperatively, as classified by Harris et al.¹¹ and Nilsdotter and Bremander.¹² The two adverse events identified as relating to the study device or operative site were reportedly resolved.

An important limitation of the study is the small sample available for analysis at 5 years post-THA, 9 of the 20 participants were analysed which may have influenced results.

Additionally, given the 5 year follow-up time period, different researchers were required to analyse the 5 year clinical and RSA data. This may have influenced RSA analysis when considering the subjective nature of marker identification. Nevertheless, conclusions drawn from the migration data of the R3 cup at 2 years post-THA⁷ highlighted the need for longitudinal analysis, addressed in this work.

4.1 Conclusion

Following initial migration between discharge and 6 months, the R3 cementless porous acetabular cup demonstrated a tendency for stabilisation from 6 months up to 5 years post-THA, suggesting good mid-term fixation. Additionally, improvements in clinical outcomes measures of pain, function and quality of life remained high following THA at 5 years post-surgery.

Funding

No funding was provided for the 5 year retrospective review.

The prospective cohort from which the present 5 year data was compared was identified from an established study funded and designed by Smith & Nephew, Memphis, TN.

The company had no involvement in the study conduct, data analysis, manuscript preparation or any aspect of the 5 year retrospective review reported in this paper.

Authors do not have any proprietary interests in the materials described in the article.

Acknowledgements:

The authors gratefully acknowledge and thank Mr Pawel Skuza for preliminary statistical advice.

References

- Australian Orthopaedic Association National Joint Registry. Annual Report. Adelaide
 2015.
- 2. Selvik G. Roentgen stereophotogrammetry. A method for the study of the kinematics of the skeletal system. *Acta Orthop Scand Suppl.* 1989;232:1-51.
- Karrholm J, Herberts P, Hultmark P, Malchau H, Nivbrant B, Thanner J.
 Radiostereometry of hip prostheses. Review of methodology and clinical results. *Clin Orthop Relat Res.* 1997(344):94-110.
- 4. Pijls BG, Nieuwenhuijse MJ, Fiocco M, et al. Early proximal migration of cups is associated with late revision in THA: a systematic review and meta-analysis of 26 RSA studies and 49 survivalstudies. *Acta Orthop.* 2012;83(6):583-591.
- 5. Bourne RB, McCalden RW, Naudie D, Charron KD, Yuan X, Holdsworth DW. The next generation of acetabular shell design and bearing surfaces. *Orthopedics*. 2008;31(12 Suppl 2).
- 6. Naudie DD, Somerville L, Korczak A, et al. A randomized trial comparing acetabular component fixation of two porous ingrowth surfaces using RSA. *J Arthroplasty*. 2013;28(8 Suppl):48-52.
- 7. Grosser D, Benveniste SH, Bramwell D, Krishnan J. Early Migration of the R3
 Uncemented Acetabular Component: A Prospective 2 Year Radiostereometric
 Analysis. *J Surgery*. 2013;1(2).
- 8. Callary SA, Campbell DG, Mercer GE, Nilsson KG, Field JR. The 6-year migration characteristics of a hydroxyapatite-coated femoral stem: a radiostereometric analysis study. *J Arthroplasty*. 2012;27(7):1344-1348 e1341.

- 9. Henricson A, Nilsson KG. Trabecular metal tibial knee component still stable at 10 years. *Acta Orthop.* 2016;87(5):504-510.
- Nilsdotter AK, Lohmander LS, Klassbo M, Roos EM. Hip disability and osteoarthritis outcome score (HOOS)--validity and responsiveness in total hip replacement. *BMC Musculoskelet Disord*. 2003;4:10.
- 11. Harris WH. Traumatic arthritis of the hip after dislocation and acetabular fractures: treatment by mold arthroplasty. An end-result study using a new method of result evaluation. *J Bone Joint Surg Am.* 1969;51(4):737-755.
- 12. Nilsdotter A, Bremander A. Measures of hip function and symptoms: Harris Hip Score (HHS), Hip Disability and Osteoarthritis Outcome Score (HOOS), Oxford Hip Score (OHS), Lequesne Index of Severity for Osteoarthritis of the Hip (LISOH), and American Academy of Orthopedic Surgeons (AAOS) Hip and Knee Questionnaire.

 **Arthritis Care Res (Hoboken). 2011;63 Suppl 11:S200-207.
- 13. Kavanagh BF, Fitzgerald RH, Jr. Clinical and roentgenographic assessment of total hip arthroplasty. A new hip score. *Clin Orthop Relat Res.* 1985(193):133-140.
- 14. Marchetti P, Binazzi R, Vaccari V, et al. Long-term results with cementless Fitek (or Fitmore) cups. *J Arthroplasty*. 2005;20(6):730-737.
- 15. Valstar ER, Gill R, Ryd L, Flivik G, Borlin N, Karrholm J. Guidelines for standardization of radiostereometry (RSA) of implants. *Acta Orthop.* 2005;76(4):563-572.
- 16. Salemyr M, Muren O, Eisler T, et al. Porous titanium construct cup compared to porous coated titanium cup in total hip arthroplasty. A randomised controlled trial. *Int Orthop.* 2015;39(5):823-832.

5. Figure Legend

Fig. 1 Recruitment and Follow-up Flow – Chart

Fig. 2 HOOS Profiles: Pre-operatively and at 2 years and 5 years following THA

Footnotes:

ADL: Activities of Daily Living; Sports/Recr.: Sports and Recreation Function; QOL:

Quality of Life

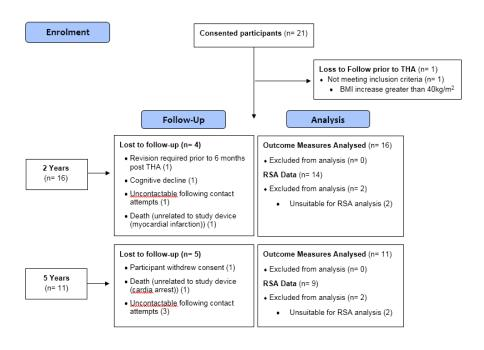

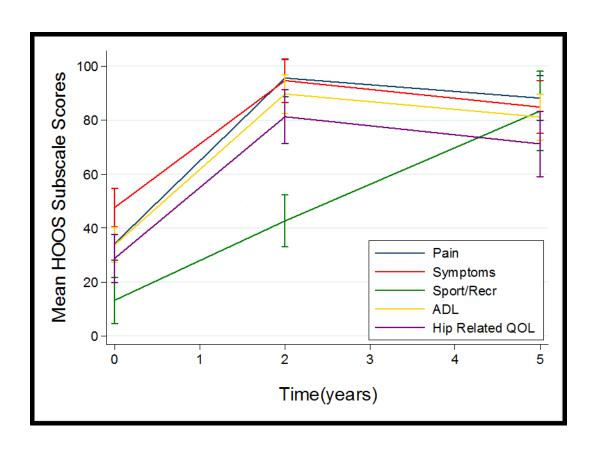

Tables

Table 1. Baseline Participant Demographics	Table 1.	Baseline	Participant	Demographics
---	----------	----------	-------------	--------------

Preoperatively	5 Years Follow – up
(n = 20)	(n = 11)
M: 8 (40.0);	M: 6 (54.5);
F: 12 (60.0)	F: 5 (45.5)
69.5 (53 – 87)	68.6 (57 – 84)
28.47 (5.01)	28.56 (5.20)
Osteoarthritis	Osteoarthritis
	(n = 20) M: 8 (40.0); F: 12 (60.0) 69.5 (53 – 87) 28.47 (5.01)

BMI Units: kg/m2; M: Male, F: Female; Y: Years; SD: Standard Deviation; n: number of participants

Figures are based on demographic data gathered at time of recruitment

	6 months	12 months	24 months	5 years	6 months to 5
					years
Rotations	Mean	Mean	Mean	Mean	P*
	± 95% CI	± 95% CI	± 95% CI	± 95% CI	
X axis	0.98	0.75	0.68	1.05	0.612
(anterior-posterior rotation)	0.57	0.57	0.3	0.58	
Y axis	0.96	0.98	0.99	1.39	0.091
(internal-external rotation)	0.47	0.86	0.52	1.14	
Z axis	0.86	0.76	0.77	0.76	0.345
(increased-decreased inclination)	0.44	0.52	0.51	0.65	

X axis	0.34	0.36	0.36	0.26	0.866
(medial-lateral)	0.15	0.17	0.17	0.26	
Y axis	0.35	0.34	0.39	0.36	0.398
(proximal-distal)	0.16	0.20	0.20	0.17	
Z axis	0.26	0.26	0.35	0.39	0.176
(anterior-posterior)	0.12	0.14	0.17	0.29	

Table 3. Measurement of polyethylene liner wear up to 5 years (measured as femoral head penetration) 6 months 12 months 24 months 5 years mean mean mean mean ± 95% CI ± 95% CI ± 95% CI ± 95% CI Proximal wear (y axis) 0.12 0.12 0.09 0.13 0.15 0.18 0.16 0.17 2D wear (x and y axis) 0.20 0.22 0.20 0.23 0.23 0.19 0.22 0.20 3D wear (x, y, and z axis)0.32 0.33 0.34 0.32 0.18 0.21 0.24 0.21

 Table 4. HOOS Subscale Scores pre-operatively and at 2 years and 5 years following THA

HOOS	Pre-Operative	2 Years	5 Years	P – value	P – Value 2
Subscale	(n = 20)	(n = 16)	(n = 11)	Pre-Op Vs 5	Yrs. Vs.
				Yrs.	5 Yrs.
Pain	34.2	95.6	88.2	<0.001	0.165
	(28.1, 40.3)	(88.8, 102.4)	(79.9, 96.5)	<0.001	
Symptoms	47.6	94.7	84.9	<0.001	0.130
	(40.4, 54.8)	(86.6, 102.7)	(75.1, 94.6)	<0.001	
ADL	33.8	89.7	81.1	<0.001	0.078
	(27.3, 40.3)	(85.5, 96.8)	(72.7, 89.5)	<0.001	
Sports/Recr	13.3	42.6	83.4	<0.001	.0.001
	(4.7, 21.9)	(33.1, 52.2)	(68.7,98.1)	<0.001	<0.001
Hip Related	28.7	81.3	71.2	<0.001	0.178
QOL	(19.8, 37.7)	(71.3, 91.3)	(59.2,83.3)	~0.001	0.170

Mean (Confidence Interval)

ADL: Activities of Daily Living; Sports/Recr.: Sports and Recreation Function; QOL: Quality of Life

6. Appendix

Table 1. Adverse Events

Participant	Adverse Event	Severity	Involves	Relationship
ID			Operative	to study
			Site/Hip	device
001	Intraoperative	Mild	Yes	Definitely
	fractured calcar of			related
	left femur			
	Elective TKA	Mild	No	Not related
	First Seizure	Mild	No	Not related
	Excision of recurrent	Mild	No	Not related
	squamous cell			
	carcinoma in parotid			
	with Level LN			
	clearance and			
	Tonsillectomy			
003	Urinary tract	Mild	No	Not related
	infection			
	Anaemia	Moderate	No	Not related
	Worsening bowel	Moderate	No	Not related
	cancer			

	Moderately	Moderate	No	Not related
	differentiated caecal			
	adenocarcinoma			
	requiring right			
	hemicolectomy			
004	Right Cellulitis post- Right THA	Mild	Yes	Not related
006	Severe left osteoarthritic hip with early changes of osteonecrosis	Mild	No	Not related
008	Left THA - elective Cardiac arrest.	Moderate Severe	No No	Not related Not related
010	THA	Mild	No	Not related
	Right benign obturator lesion	Mild	No	Not related
012	NSTEMI Myocardial Infarction	Severe	No	Not related
013	Left hip pain post-	Mild	No	Not related

	Left hip greater	Mild	No	Not related
	trochanteric bursitis Left THA	Mild	No	Not related
	Left Hip Acetabular Revision (not the	Mild	No	Not related
	study Hip)			
015	Osteoarthritis left hip		No	
017	Mallory Weiss Tear	Mild	No	Not related
	Benign prostatic Hypertrophy	Mild	No	Not related
	Febrile Illness	Mild	No	Not related
019	Osteoarthritis left hip THA	Mild	No	Not related
	Diffuse large B cell lymphoma and follicular lymphoma	Mild	No	Not related
	Palpitations for Investigation	Mild	No	Not related
020	Possible cardiac small vessel	Mild	No	Not related

	ischaemia secondary to T2DM		
	Elective angiogram Mild with PCI	No	Not related
021	Admission to hospital Severe with AF and delirium following slow cognitive decline	No	Not related
TKA: Total K	Anee Arthroplasty; THA: Total Knee Arthroplasty		