




タイトル Title	Surgical outcomes of spinal fusion for osteoporotic thoracolumbar vertebral fractures in patients with Parkinson's disease: what is the impact of Parkinson's disease on surgical outcome?
著者 Author(s)	Watanabe, Kei / Katsumi, Keiichi / Ohashi, Masayuki / Shibuya, Yohei / Izumi, Tomohiro / Hirano, Toru / Endo, Naoto / Kaito, Takashi / Yamashita, Tomoya / Fujiwara, Hiroyasu / Nagamoto, Yukitaka / Matsuoka, Yuji / Suzuki, Hidekazu / Nishimura, Hirosuke / Terai, Hidetomi / Tamai, Koji / Tagami, Atsushi / Yamada, Syuta / Adachi, Shinji / Yoshii, Toshitaka / Ushio, Shuta / Harimaya, Katsumi / Kawaguchi, Kenichi / Yokoyama, Nobuhiko / Oishi, Hidekazu / Doi, Toshiro / Kimura, Atsushi / Inoue, Hirokazu / Inoue, Gen / Miyagi, Masayuki / Saito, Wataru / Nakano, Atsushi / Sakai, Daisuke / Nukaga, Tadashi / Ikegami, Shota / Shimizu, Masayuki / Futatsugi, Toshimasa / Ohtori, Seiji / Furuya, Takeo / Orita, Sumihisa / Imagama, Shiro / Ando, Kei / Kobayashi, Kazuyoshi / Kiyasu, Katsuhito / Murakami, Hideki / Yoshioka, Katsuhito / Seki, Shoji / Hongo, Michio / Kakutani, Kenichiro / Yurube, Takashi / Aoki, Yasuchika / Oshima, Masashi / Takahata, Masahiko / Iwata, Akira / Endo, Hirooki / Abe, Tetsuya / Tsukanishi, Toshinori / Nakanishi, Kazuyoshi / Watanabe, Kota / Hikata, Tomohiro / Suzuki, Satoshi / Isogai, Norihiro / Okada, Eijiro / Funao, Haruki / Ueda, Seiji / Shiono, Yuta / Nojiri, Kenya / Hosogane, Naobumi / Ishii, Ken
掲載誌・巻号・ページ Citation	BMC Musculoskeletal Disorders,20:103
刊行日 Issue date	2019-03-09
資源タイプ Resource Type	Journal Article / 学術雑誌論文
版区分 Resource Version	publisher
権利 Rights	© The Author(s). 2019. This article is distributed under the terms of the Creative Commons Attribution 4.0 International License (http://creativecommons.org/licenses/by/4.0/), which permits unrestricted use, distribution, and reproduction in any medium, provided you give appropriate credit to the original author(s) and the source, provide a link to the Creative Commons license, and indicate if changes were made. The Creative Commons Public Domain Dedication waiver (http://creativecommons.org/publicdomain/zero/1.0/) applies to the data made available in this article, unless otherwise stated.
DOI	10.1186/s12891-019-2473-8
JaLDOI	
URL	http://www.lib.kobe-u.ac.jp/handle_kernel/90006097

RESEARCH ARTICLE

Open Access



Surgical outcomes of spinal fusion for osteoporotic thoracolumbar vertebral fractures in patients with Parkinson's disease: what is the impact of Parkinson's disease on surgical outcome?

Kei Watanabe^{1*} , Keiichi Katsumi¹, Masayuki Ohashi¹, Yohei Shibuya¹, Tomohiro Izumi¹, Toru Hirano¹, Naoto Endo¹, Takashi Kaito², Tomoya Yamashita², Hiroyasu Fujiwara², Yukitaka Nagamoto², Yuji Matsuoka³, Hidekazu Suzuki³, Hirotsuke Nishimura³, Hidetomi Teraï⁴, Koji Tamai⁴, Atsushi Tagami⁵, Syuta Yamada⁵, Shinji Adachi⁵, Toshitaka Yoshi⁶, Shuta Ushio⁶, Katsumi Harimaya⁷, Kenichi Kawaguchi⁷, Nobuhiko Yokoyama⁷, Hidekazu Oishi⁷, Toshiro Doi⁷, Atsushi Kimura⁸, Hirokazu Inoue⁸, Gen Inoue⁹, Masayuki Miyagi⁹, Wataru Saito⁹, Atsushi Nakano¹⁰, Daisuke Sakai¹¹, Tadashi Nukaga¹¹, Shota Ikegami¹², Masayuki Shimizu¹², Toshimasa Futatsugi¹², Seiji Ohtori¹³, Takeo Furuya¹³, Sumihisa Orita¹³, Shiro Imagama¹⁴, Kei Ando¹⁴, Kazuyoshi Kobayashi¹⁴, Katsuhito Kiyasu¹⁵, Hideki Murakami¹⁶, Katsuhito Yoshioka¹⁶, Shoji Seki¹⁷, Michio Hongo¹⁸, Kenichiro Kakutani¹⁹, Takashi Yurube¹⁹, Yasuchika Aoki²⁰, Masashi Oshima²¹, Masahiko Takahata²², Akira Iwata²², Hirooki Endo²³, Tetsuya Abe²⁴, Toshinori Tsukanishi²⁴, Kazuyoshi Nakanishi²⁵, Kota Watanabe²⁷, Tomohiro Hikata²⁷, Satoshi Suzuki²⁷, Norihiro Isogai^{27,28}, Eijiro Okada²⁷, Haruki Funao^{27,28}, Seiji Ueda²⁷, Yuta Shiono²⁷, Kenya Nojiri²⁷, Naobumi Hosogane^{26,27} and Ken Ishii^{27,28}

Abstract

Background: To date, there have been little published data on surgical outcomes for patients with PD with thoracolumbar OVF. We conducted a retrospective multicenter study of registry data to investigate the outcomes of fusion surgery for patients with Parkinson's disease (PD) with osteoporotic vertebral fracture (OVF) in the thoracolumbar junction.

Methods: Retrospectively registered data were collected from 27 universities and their affiliated hospitals in Japan. In total, 26 patients with PD (mean age, 76 years; 3 men and 23 women) with thoracolumbar OVF who underwent spinal fusion with a minimum of 2 years of follow-up were included (PD group). Surgical invasion, perioperative complications, radiographic sagittal alignment, mechanical failure (MF) related to instrumentation, and clinical outcomes were evaluated. A control group of 296 non-PD patients (non-PD group) matched for age, sex, distribution of surgical procedures, number of fused segments, and follow-up period were used for comparison.

(Continued on next page)

* Correspondence: keiwatanabe_39jp@live.jp

¹Department of Orthopedic Surgery, Niigata University Medical and Dental General Hospital, 1-757 Asahimachi Dori, Chuo-ku, Niigata City, Niigata 951-8510, Japan

Full list of author information is available at the end of the article



(Continued from previous page)

Results: The PD group showed higher rates of perioperative complications ($p < 0.01$) and frequency of delirium than the non-PD group ($p < 0.01$). There were no significant differences in the degree of kyphosis correction, frequency of MF, visual analog scale of the symptoms, and improvement according to the Japanese Orthopaedic Association scoring system between the two groups. However, the PD group showed a higher proportion of non-ambulators and dependent ambulators with walkers at the final follow-up ($p < 0.01$).

Conclusions: A similar surgical strategy can be applicable to patients with PD with OVF in the thoracolumbar junction. However, physicians should pay extra attention to intensive perioperative care to prevent various adverse events and implement a rehabilitation regimen to regain walking ability.

Keywords: Parkinson's disease, Osteoporosis, Vertebral fracture, Spinal fusion, Thoracolumbar spine, Visual analogue scale, Japanese orthopedic association score, Outcome, Perioperative complication, Kyphosis,

Background

Parkinson's disease (PD) is an age-related, neurodegenerative disorder with a prevalence that is increasing as the population ages. It is characterized by motor- and various non-motor symptoms, which, in particular, increases the risk of falls and consequent fragility fractures. A large epidemiological study of community dwelling elderly women reported that people with PD were more likely to sustain a fracture than their peers (hazard ratio, 2.2; 95% confidence interval, 1.6–3.1). [1] This has been caused by a higher chance of both falls and reduced bone mineral density (BMD) in patients with PD. [2] Reduced BMD is common, and can be typically diagnosed using dual X-ray absorptiometry imaging. [3] A recent study of 186 patients with PD at the early stage demonstrated that 11.8 and 41.4% of patients were diagnosed as osteoporosis (T-score less than -2.5), and osteopenia (T-score between -1 and -2.5), respectively. [4] In addition, reduced BMD can be caused by immobility, vitamin D deficiency, use of dopaminergic treatments, and reduced nutritional intake in patients with PD.

Osteoporotic vertebral fracture (OVF) is the most common fragility fracture and frequently causes back pain, neurological symptoms, and spinal deformity. Thoracolumbar OVF is a common spinal disorder in elderly patients, [5, 6] and the number of patients with thoracolumbar OVF undergoing spinal fusion has been increasing in our aging society. Consequently, a large variety of surgical fusion techniques have been used to treat OVF including anterior spinal fusion (ASF) [7, 8]; posterior spinal fusion alone (PSF) [9, 10]; combined anterior and posterior spinal fusion (APSF) [11]; posterior 3 column osteotomy (3CO), including shortening osteotomy [12, 13] or vertebral column resection [14]; and vertebroplasty with posterior spinal fusion (VP + PSF) [13, 15–17]. However, there is little published data on surgical outcomes of spinal fusion for patients with PD with thoracolumbar OVF.

We hypothesized that patients with PD with thoracolumbar OVF suffered from poorer surgical outcomes,

including frequency of perioperative complications and quality of life, compared to non-PD patients. To evaluate this hypothesis, we conducted a retrospective review of a multicenter database of patients with OVF in the thoracolumbar spine to clarify the effectiveness and associated problems of fusion surgery for patients with PD.

Methods

This study was reviewed and approved by the institutional review board of all institutions involved. The study was performed by JASA (Japan Association of Spine Surgeons with Ambition) using a retrospective analysis of patients with OVF treated by spinal fusion surgery at 27 university hospitals and their affiliated hospitals. A total of 26 patients with PD (PD group), including 3 men and 22 women, were identified based on the following inclusion criteria: 1) OVF in the thoracolumbar spine (from T10 to L2); 2) existence of neurological impairment, including motor deficit or neuralgia in the lower extremity; 3) underwent instrumented spinal fusion concomitant with autologous bone grafting (excluding stand-alone vertebroplasty and kyphoplasty); and 4) a minimum of 2 years of follow-up after surgery. The diagnosis of PD was based on the United Kingdom Parkinson's Disease Society Brain Bank Criteria. [18] The average age and body mass index (BMI) at the time of surgery were 75.7 years (range, 67–89 years) and 21.8 kg/m² (range, 14.2–34.9 kg/m²), respectively. The collapsed vertebral levels were T11, T12, L1, and L2 in 3, 8, 11, and 4 patients, respectively. The surgical procedures consisted of 4 typical techniques: PSF ($n = 3$), APSF ($n = 2$), 3CO ($n = 9$), and VP + PSF ($n = 12$), and the mean number of fused segments was 4.1 segments (range, 2–8 segments). The mean PD duration was 60.0 \pm 50.6 months (range, 0–168 months), and the Hoehn and Yahr stage [19] was stage 1, 2, 3, and 4 in 2, 6, 13, and 5 patients, respectively. Demographic data are shown in Table 1.

The control group comprised 296 non-PD patients with thoracolumbar OVF (non-PD group) whose data

Table 1 Comparison of demographic data between the 2 groups

	PD group	Non-PD group	<i>p</i> value
N of patients	26	296	–
Age at operation (years) median, [IQR]	76.0 [8.0]	75.0 [10.8]	0.3343
Sex [male/female] (N of patients)	3/23	66/230	0.1999
BMI (kg/m ²) median, [IQR]	22.1 [6.3]	22.5 [4.7]	0.1600
Vertebral level (N of patients)	T11: 3 T12: 8 L1: 11 L2: 4	T10: 16 T11: 25 T12: 116 L1: 103 L2: 36	0.6112
Surgical procedure (N of patients)	APSF: 2 PSF: 3 3CO: 9 VP + PSF: 12	ASF: 19 APSF: 27 PSF: 37 3CO: 84 VP + PSF: 129	0.7176
Number of fused segment (segment) median, [IQR]	4.0 [2.0]	4.0 [2.0]	0.9534
BMD YAM (%) median, [IQR]	73.0 [25.0]	69.0 [19.8]	0.9295
Number of patients with existing vertebral fracture [fx/no fx] (N of patients)	8/18	108/188	0.7338
Number of comorbidity (disease) median, [IQR]	1.0 [0.0]	1.0 [1.0]	< 0.0001
Follow-up period (month) median, [IQR]	37.0 [19.0]	44.0 [28.0]	0.1787

Abbreviation: N number, IQR interquartile range, BMI body mass index, ASF anterior spinal fusion, APSF combined anterior and posterior spinal fusion, PSF posterior spinal fusion, 3CO 3 column osteotomy, VP + PSF vertebroplasty with PSF, BMD bone mineral density, YAM young adult mean, fx fracture

were retrieved from the same database (Table 1); there were no statistically significant differences with respect to age, sex, BMI, distribution of collapsed vertebral levels, distribution of surgical procedures, number of fused segments, and follow-up period between the PD and non-PD groups ($p > 0.05$ for all comparisons). The outcome measures were compared between the 2 study groups.

Surgical procedure

The surgical procedures comprised various instrumentations or bone grafting techniques used in the retrospective multicenter database. The ASF surgical procedure was performed using a rod or plate system with an iliac or rib bone strut graft or metal cage. The APSF surgical procedure was a combination of ASF using an iliac or fibula strut graft and PSF using a pedicle screw and rod system. The PSF surgical procedure was performed using a pedicle screw and rod system, occasionally using laminar hooks in the uppermost or lowermost instrumented vertebra. The 3CO surgical procedure consisted of PSF as described above and vertebral column resection with reconstruction using a metal cage or eggshell shortening osteotomy through the posterior approach only. For VP + PSF, the surgical procedure consisted of PSF as described above and VP using hydroxyapatite blocks or paste performed via a transpedicular approach.

Evaluation

Surgical invasion, radiographic sagittal alignment, mechanical failure (MF), and clinical outcomes were evaluated from medical charts, plain radiographs, and computed tomography images. The evaluation of surgical invasion included the operation time, intraoperative blood loss, and perioperative complications. Radiographic sagittal alignment included the local kyphosis angle on the lateral view of plain radiographs measured between the upper endplate of the uninvolved vertebra above the affected level and the lower endplate of the uninvolved vertebra below the affected level using the Cobb method (Fig. 1). The evaluation of mechanical failure included the presence of pedicle screw pull-out, cage migration, fracture of the uppermost or lowermost instrumented vertebra, hook dislodgement, and rod fracture. Clinical outcomes were evaluated using the visual analog scale (VAS; ranging from 0 [no symptoms] to 100 [worst symptoms]) for lower back pain and lower extremity pain or numbness; the Japanese Orthopaedic Association Scoring system ([JOA score], ranging from 0 [worst condition] to 15 [best condition]) (Additional file 1); walking ability using the following grading system: grade 1, independent walking; 2, dependent walking with a cane; 3, dependent walking with walker; and 4, unable to walk (requiring a wheelchair); and occurrence of subsequent vertebral fracture. The rate of improvement in both

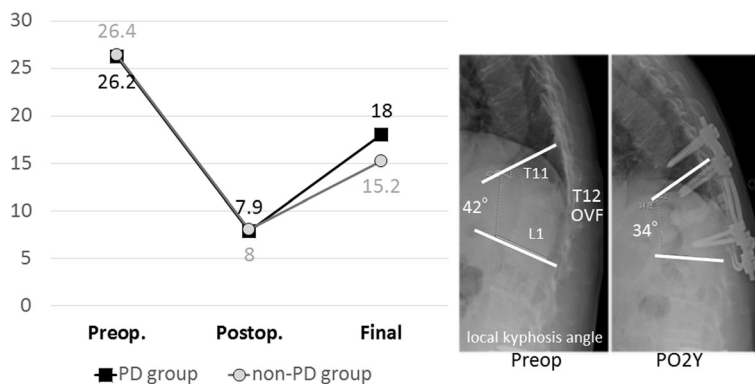

Fig. 1 Line graph showing the change in the mean local kyphosis angle preoperatively, postoperatively, and at final follow-up. Both groups showed significant correction between the before surgery and the final follow-up ($p < 0.05$). PD, Parkinson's disease

lower back pain and lower extremity pain was assessed with the JOA score using Hirabayashi's method [20] as follows: $([\text{postsurgical score} - \text{presurgical score}] / [15 - \text{presurgical score}] \times 100)$.

Statistical analysis

All analyses were performed using StatView-J 5.0 software (Abacus Concepts, Berkeley, CA). The changes in investigated parameters before and after surgery were evaluated using the nonparametric Wilcoxon signed-rank test. The changes in continuous and discrete

variables between the two groups were compared using the nonparametric Mann-Whitney U test and the chi-squared test, respectively. $P < 0.05$ was considered to be statistically significant in all analyses.

Results

The results are summarized in Table 2.

Surgical invasion

There were no significant differences in the operation time and intraoperative blood loss between the 2 groups

Table 2 Comparison of the outcome variables data between the 2 groups

	PD group	Non-PD group	p value
Operation time (min.) median, [IQR]	214.0 [100.0]	237.0 [130.5]	0.4193
Intraoperative blood loss (ml) median, [IQR]	450.0 [627.0]	402.0 [575.5]	0.2761
Perioperative complication [complication/ no complication] (N of patients)	10/16	45/251	0.0063
Local kyphosis angle (°) median, [IQR]			
Preop.	27.0 [21.0]	26.0 [19.0]	0.9965
Postop.	6.0 [18.0]	8.0 [13.4]	0.8072
Final	18.7 [18.0]	14.0 [18.0]	0.3357
Amount of kyphosis correction	10.8 [26.1]	10.0 [16.0]	0.6611
Mechanical failure (%)	26.9	17.9	0.7464
JOA score improvement rate (%) median, [IQR]	50.0 [38.5]	53.8 [39.2]	0.1074
Walking ability (N of patients)			
Preop.	Grade1: 2 Grade 2: 1 Grade 3: 4 Grade 4: 19	Grade1: 16 Grade 2: 44 Grade 3: 86 Grade 4: 150	0.1030
Final	Grade1: 3 Grade 2: 5 Grade 3: 12 Grade 4: 6	Grade1: 114 Grade 2: 92 Grade 3: 70 Grade 4: 19	0.0007
Subsequent vertebral fracture (%)	38.4	35.1	0.7338

Abbreviation: N number, IQR interquartile range, JOA score, Japanese Orthopaedic Association scoring system

($p > 0.05$ for both comparisons). The PD group showed a higher rate of perioperative complications (odds ratio 3.48; 95% CI 1.488–8.168, $p = 0.0060$) and frequency of delirium than the non-PD group (PD group: 23.1%, non-PD group: 3.4%)(odds ratio 8.58; 95% CI 2.83–26.009, $p < 0.0001$) (Table 3).

Radiographic sagittal alignment

Regarding the correction of the local kyphosis angle after surgery, both groups showed significant correction between the before surgery and the final follow-up ($p < 0.05$ for both comparisons) (Fig. 1). There were no significant differences in the degree of kyphosis correction between the groups ($p > 0.05$).

MF

In the PD group, 8 mechanical failures (26.9%) were identified. There were no significant differences in the frequency of mechanical failures between the two groups (Table 4).

Clinical outcome

Regarding the severity of neurological symptoms according to the VAS, both groups demonstrated significant improvement in lower back pain and lower extremity pain at the final follow-up ($p < 0.05$ for all comparisons) (Fig. 2). There were no significant differences in the VAS preoperatively and at the final follow-up between the groups. Both groups demonstrated significant improvement in the JOA score ($p < 0.05$ for all comparisons) (Fig. 3), and there was no significant difference in the

improvement rate between the groups. There were no significant differences in the walking ability grade preoperatively; however, the PD group showed a higher proportion of patients in grades 3 and 4 at the final follow-up (odds ratio 3.788; 95% CI 1.719–8.347, $p = 0.0007$). Overall, 114 patients (35.4%) sustained a subsequent vertebral fracture and there were no significant differences in the incidence between the groups.

Discussion

In the present study, patients with PD unexpectedly demonstrated acceptable and similar clinical outcomes compared to non-PD patients, including surgical invasion, local kyphosis correction, frequency of instrumentation-related MF, severity of symptoms, and JOA score. On the other hand, patients with PD demonstrated a higher rate of perioperative complications and inferior walking ability after surgery due to characteristic physical conditions related to PD itself.

Frequency of perioperative complications

According to a large, national insurance database, PD was significantly associated with an increased risk for major medical complications (adjusted OR, 1.22; 95% CI, 1.11–1.34) including myocardial infarction, acute renal failure, pulmonary embolism, cerebrovascular accidents, and pneumonia following thoracolumbar fusion surgery. [21] According to another large, nationwide in-patient database, PD was a significant predictor of major postoperative complications (OR, 1.74; 95% CI, 1.37–2.22) including surgical site infection, sepsis, pulmonary

Table 3 Details of perioperative complications

Perioperative complication	PD group (N of patients)	Non-PD group (N of patients)
Overall [incidence]	10 [38.5%]	45 [15.2%]
Intraoperative complication		
Surgical site infection	0	7
Neurological deficit	1	6
Dural tear	0	5
Epidural hematoma	0	3
Massive hemorrhage (> 5000 ml)	0	1
Postoperative complication		
Delirium	6	10
Cardiac disease	0	4
Gastrointestinal disease	0	4
Deep venous thrombosis	1	2
Urinary tract infection	1	0
Pneumonia	0	2
Electrolyte abnormality	0	1
Decubitus	1	0

Abbreviation: N number

Table 4 Details of mechanical failures

Mechanical failure	PD group (N of patients)	Non-PD group (N of patients)
Overall [incidence]	7 [26.9%]	53 [17.9%]
Pedicle/vertebral screw pull-out	4	24
Intervertebral cage migration	0	9
Uppermost vertebral fracture	2	11
Lowermost vertebral fracture	1	4
Hook dislodgement	0	3
Rod fracture	0	2

Abbreviation: N number

embolism, respiratory complications, cardiac events, stroke, and renal failure following spine surgery. [22] In addition, postoperative delirium was more common in patients with PD (30.3%) than in the controls (4.3%), [22] which was in agreement with the present study. Postoperative delirium is a common complication of surgical procedures in the elderly, [23] and acute delirium increases morbidity and mortality leading to prolonged hospitalization. [24, 25] Therefore, physicians should be aware of the various adverse events that may occur, especially due to interruption of anti-parkinsonism drugs following spine surgery. Moreover, a noteworthy finding is that despite the relatively higher risk of potentially fatal parkinsonism-hyperpyrexia syndrome, [26] no such cases occurred in the present study. Needless to say, the establishment of a partnership between orthopedic surgeons and neurologists is essential for perioperative care, and early intervention against adverse events is desirable.

Surgical strategy for patients with PD and OVF in the thoracolumbar junction

Thoracolumbar OVF is a common spinal disorder in elderly patients, [5, 6] which frequently causes neurological symptoms including spinal cord or cauda equina impairment. Based on previous reports, a consensus has emerged that delayed neurological impairment following OVF is primarily caused by instability of the fracture site rather than mechanical neural compression by ectopic bony fragments. [9, 10, 15] Based on the previous studies, patients with PD have higher chance of postoperative complications and unintended revision surgeries after spinal fusion. Additionally, surgically treated patients with PD tend to have poorer outcomes and lower fusion rates, especially in patients who undergo multi-level fusion. [27, 28] A consensus has emerged that long-segment corrective fusion surgery tends to be necessary for global sagittal malalignment, owing to the progressively stooped posture as PD progresses, and the risk of unfavorable biomechanics related to a long lever





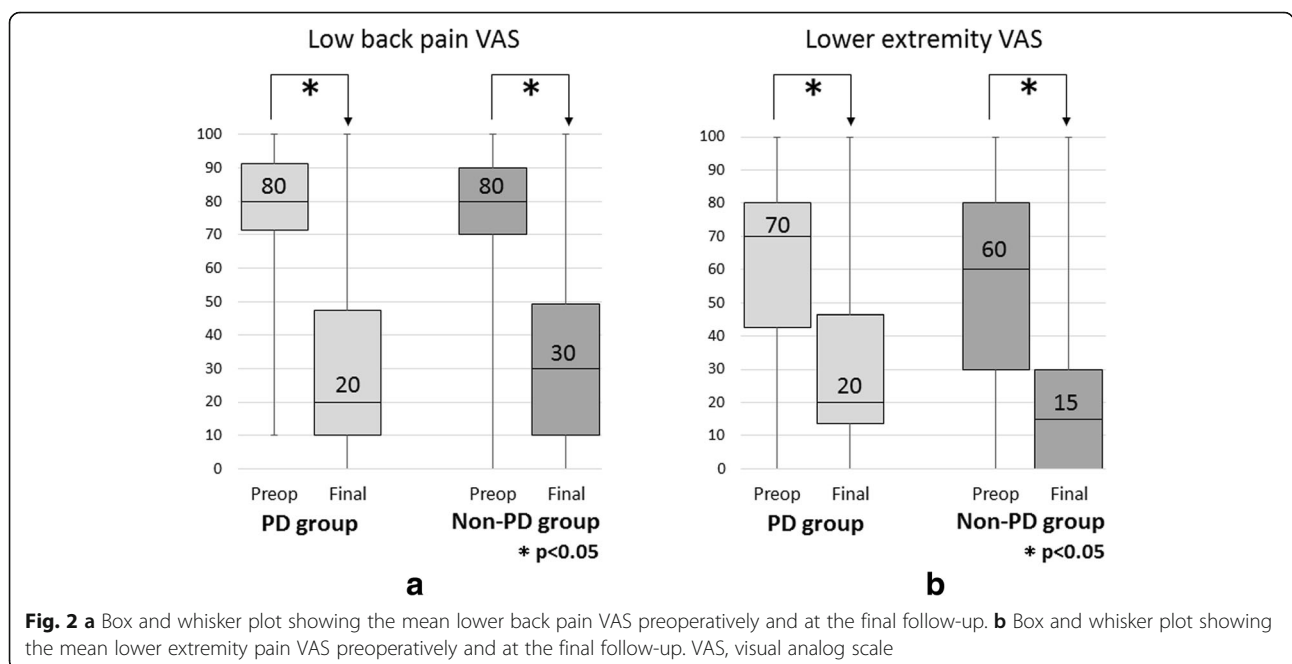

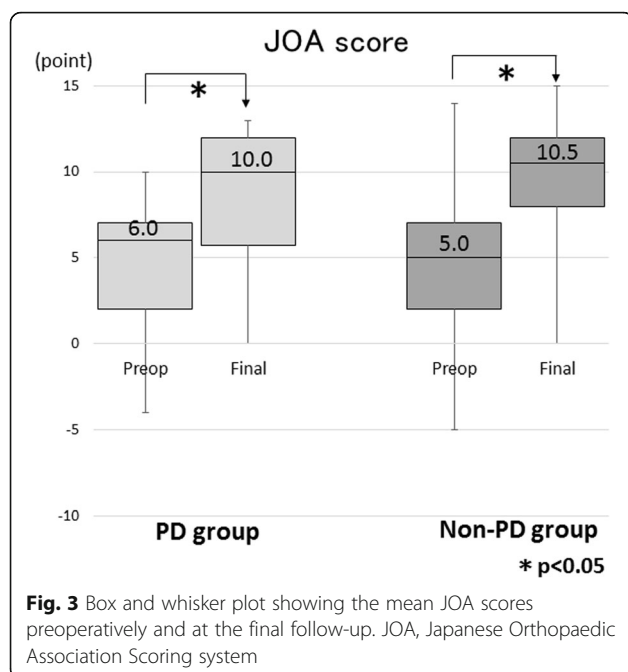

arm at the lumbosacral junction. [29] Although various surgical procedures have provided acceptable outcomes for thoracolumbar OVF, we hypothesized that patients with PD and thoracolumbar OVF may have poorer surgical outcomes. In the present study, they surprisingly showed acceptable outcomes as assessed by several indicators including frequency of perioperative complications, amount of kyphosis correction, and improvement of the VAS and JOA score. With regard to the walking ability, patients with PD had a higher proportion of non-ambulators and dependent ambulators with walkers, which might be caused by the diminished baseline physical capacity due to PD itself. Therefore, the results of the present study can conclude that the same conventionally used surgical indications are applicable to PD patients with OVF in the thoracolumbar junction.

There are some limitations of this study. First, the study design was retrospective, and the study was based on data review, which did not allow us to evaluate the severity of preoperative vertebral collapse, surgical details, such as choice of approach, use of supplemental anchors, and concomitant decompression procedures, and global spinal alignment. Second, selection bias could not be avoided due to different indications for non-PD and PD patients based on the various motor or non-motor symptoms associated with PD. Third, we could evaluate the PD status according to the simple 5-grade classification, but could not evaluate the severity of motor- or non-motor symptoms associated with PD. Therefore, a prospective study with a larger sample size that provides detailed specific symptoms on PD must be conducted to elucidate the effect of PD on surgical

outcomes in patients with OVF. Despite these limitations, this study presents the largest case series evaluating the surgical outcomes in patients with PD and OVF in the thoracolumbar junction; the number of such patients is currently increasing due to unprecedented aging of the population.

Conclusion

Spinal fusion for patients with PD and OVF in the thoracolumbar junction resulted in good radiological and symptomatic improvement, except for frequency of perioperative complications and functional improvement of walking ability, compared to non-PD patients. Moreover, they were similar with regard to prevalence of instrumentation-related MF and subsequent vertebral fracture. The results of this study imply that same conventionally used surgical strategy can be applicable for patients with PD and OVF in the thoracolumbar junction. However, multidisciplinary, intensive perioperative care must be provided by the orthopedic surgeons and neurologists in unison to prevent various adverse events and a rehabilitation regimen implemented to regain the patients' walking status before the OVF-related injury.

Additional file

Additional file 1: The assessment Scale Proposed by the Japanese Orthopaedic Association. The Japanese Orthopaedic Association Scoring system (JOA score) consists of 2 categories (subjective and objective symptoms), ranging from 0 (worst condition) to 15 (best condition). (DOCX 22 kb)

Abbreviations

ASF: anterior spinal fusion; BMD: bone mineral density; JOA: Japanese Orthopaedic Association; OVF: osteoporotic vertebral fracture; PD: Parkinson's disease; PSF: posterior spinal fusion; VAS: Visual Analog Scale

Acknowledgements

The authors thank all supporting members of the Japan Association of Spine Surgeons with Ambition (JASA).

Funding

The research did not receive any specific grant from funding agencies.

Availability of data and materials

All relevant data supporting the conclusions are included within the article and tables. The dataset used and analyzed during the current study are available from the corresponding author on reasonable request.

Authors' contributions

KW1; study design, analyses and interpretation of data, draft of manuscript with tables and figures. NH, KI, TH, NE; substantial contributions to conception and critical revision for important intellectual content. TK, YM, HT, AT, TY, KH, KK2, AK, GI, AN, DS, S11, SO1, TF, S12, KK4, HM, SS, MH, KK5, YA, MO2, MT, HE, TA, KN, KW2, TH; substantial contributions to study design and data acquisition, KK1, MO1, YS, TI, TY, HF, YN, HS, HN, KT, SY, SA, SU, NY, HO, TD, HI, MM, WS, TN, MS, TF, SO2, KA, KK3, KY, TY, AI, TT, SS, NI, EO, HF, SU, YS, KN; data acquisition. All authors read and approved the final manuscript.

Ethics approval and consent to participate

The study was approved by the ethics committee of all institutions involved. Informed consent was waived by the above ethics committee as the

present retrospective cohort study involved already existing data and records at the time of investigation, and did not retain personal identifiers of the gathered information.

The ethical committee, Niigata University School of Medicine; reference number 2015-1385
 The ethical committee, Osaka University School of Medicine; 11360-3
 The ethical committee, Tokyo Medical University; 2605
 The ethical committee, Osaka City University School of Medicine; 3170
 The ethical committee, Nagasaki University School of Medicine; 17032715
 The ethical committee, Tokyo Medical and Dental University; M2016-055
 The ethical committee, Kyushu University School of Medicine; 28-359
 The ethical committee, Jichi Medical University; A13-82
 The ethical committee, Kitasato University School of Medicine; B16-34
 The ethical committee, Osaka Medical College; 2169
 The ethical committee, Tokai University School of Medicine; 16R-033
 The ethical committee, Shinshu University School of Medicine; 3456
 The ethical committee, Chiba University School of Medicine; 2481
 The ethical committee, Nagoya University School of Medicine; 2016-0177
 The ethical committee, Kochi University School of Medicine; 2016-116
 The ethical committee, Kanazawa University School of Medicine; 2015-075
 The ethical committee, University of Toyama School of Medicine; 21-22
 The ethical committee, Akita University School of Medicine; 1879
 The ethical committee, Kobe University School of Medicine; 160004
 The ethical committee, Nihon University Itabashi Hospital; RK-160913-21
 The ethical committee, Hokkaido University School of Medicine; 015-0396
 The ethical committee, Iwate Medical University; H28-88
 The ethical committee, University of Tsukuba School of Medicine; H27-133
 The ethical committee, Hiroshima University School of Medicine; Epi-139
 The ethical committee, Keio University School of Medicine; 20110141

Consent for publication

Not applicable.

Competing interests

The authors declare that they have no competing interests.

Publisher's Note

Springer Nature remains neutral with regard to jurisdictional claims in published maps and institutional affiliations.

Author details

¹Department of Orthopaedic Surgery, Niigata University Medical and Dental General Hospital, 1-757 Asahimachi Dori, Chuo-ku, Niigata City, Niigata 951-8510, Japan. ²Department of Orthopaedic Surgery, Osaka University, 2-2 Yamadaoka, Suita City, Osaka 565-0871, Japan. ³Department of Orthopaedic Surgery, Tokyo Medical University, 6-1-1 Shinjuku, Shinjuku-ku, Tokyo 160-8402, Japan. ⁴Department of Orthopaedic Surgery, Osaka City University, 1-4-3 Asahimachi, Abeno-ku, Osaka 545-8585, Japan. ⁵Department of Orthopaedic Surgery, Nagasaki University, 1-7-1 Sakamoto, Nagasaki City, Nagasaki 852-8501, Japan. ⁶Department of Orthopaedic Surgery, Tokyo Medical and Dental University, 1-5-45 Yushima, Bunkyo-ku, Tokyo 113-8519, Japan. ⁷Department of Orthopaedic Surgery, Kyushu University, 3-1-1 Maidashi, Higashi-ku, Fukuoka City 812-8582, Japan. ⁸Department of Orthopaedic Surgery, Jichi Medical University, 3311-1 Yakushiji, Shimotsuke City, Tochigi 329-0498, Japan. ⁹Department of Orthopaedic Surgery, Kitasato University, 1-15-1 Kitasato, Minami-ku, Sagami-hara City, Kanagawa 252-0374, Japan. ¹⁰Department of Orthopaedic Surgery, Osaka Medical College, 2-7 Daigakumachi, Takatsuki City, Osaka 569-0801, Japan. ¹¹Department of Orthopaedic Surgery, Tokai University, 143 Shimokasuya, Isehara City, Kanagawa 259-1193, Japan. ¹²Department of Orthopaedic Surgery, Shinshu University, 3-1-1, Asahi, Matsumoto City, Nagano 390-8621, Japan. ¹³Department of Orthopaedic Surgery, Chiba University, 1-8-1 Inohana, Chuo-ku, Chiba City, Chiba 260-8670, Japan. ¹⁴Department of Orthopaedic Surgery, Nagoya University, 65 Tsurumai-cho, Showa-ku, Nagoya City, Aichi 466-8560, Japan. ¹⁵Department of Orthopaedic Surgery, Kochi University, Oko-cho Kohasu, Nankoku City, Kochi 783-8505, Japan. ¹⁶Department of Orthopaedic Surgery, Kanazawa University, 13-1 Takaramachi, Kanazawa City, Ishikawa 920-8641, Japan. ¹⁷Department of Orthopaedic Surgery, University of Toyama, 2630 Sugitani, Toyama City, Toyama 930-0194, Japan. ¹⁸Department of Orthopaedic Surgery, Akita University, 1-1-1 Hondo, Akita City, Akita 010-8543, Japan. ¹⁹Department of Orthopaedic Surgery, Kobe

University, 7-5-1 Kusunoki-cho, Chuou-ku, Kobe City, Hyogo 650-0017, Japan.

²⁰Department of Orthopaedic Surgery, Eastern Chiba Medical Center, 3-6-2 Okayamadai, Togane City, Chiba 283-8686, Japan. ²¹Department of Orthopaedic Surgery, Nihon University Itabashi Hospital, 30-1 Oyaguchikamicho, Itabashi-ku, Tokyo 173-8610, Japan. ²²Department of Orthopaedic Surgery, Hokkaido University, North-15, West-7, Kita-ku, Sapporo City, Hokkaido 060-8638, Japan. ²³Department of Orthopaedic Surgery, Iwate Medical University, 19-1 Uchimarui, Morioka City, Iwate 020-8505, Japan. ²⁴Department of Orthopaedic Surgery, University of Tsukuba, 1-1-1 Tennodai, Tsukuba City, Ibaraki 305-8577, Japan. ²⁵Department of Orthopaedic Surgery, Hiroshima University, 1-2-3 Kasumi, Minami-ku, Hiroshima City, Hiroshima 734-8551, Japan. ²⁶Department of Orthopaedic Surgery, National Defense Medical College, 3-2 Namiki, Tokorozawa City, Saitama 359-8513, Japan. ²⁷Department of Orthopaedic Surgery, Keio University School of Medicine, 35 Shinanomachi, Shinjuku-ku, Tokyo 160-8582, Japan. ²⁸Department of Orthopaedic Surgery, International University of Health and Welfare School of Medicine, Mita, Minato-ku, Tokyo 108-8329, Japan.

Received: 2 July 2018 Accepted: 21 February 2019

Published online: 09 March 2019

References

- Dennison EM, Premaor M, Flahive J, Siris ES, Gehlbach SH, Adachi JD, et al. Effect of co-morbidities on fracture risk: findings from the global longitudinal study of osteoporosis in women (GLOW). *Bone*. 2012;50:1288–93.
- Dobson R, Yarnall A, Noyce AJ, Giovannoni G. Bone health in chronic neurological diseases: a focus on multiple sclerosis and parkinsonian syndromes. *Pract Neurol*. 2013;13:70–9.
- Zhao Y, Shen L, Ji HF. Osteoporosis risk and bone mineral density levels in patients with Parkinson's disease: a meta-analysis. *Bone*. 2013;52:498–505.
- van den Bos F, Speelman AD, van Nimwegen M, van der Schouw YT, Backx FJ, Bloem BR, et al. Bone mineral density and vitamin D status in Parkinson's disease patients. *J Neurol*. 2013;260:754–60.
- Frost HM. Clinical management of the symptomatic osteoporotic patient. *Orthop Clin North Am*. 1981;12:671–81.
- Lee YL, Yip KM. The osteoporotic spine. *Clin Orthop Relat Res*. 1996;323:91–7.
- Kaneda K, Asano S, Hashimoto T, Satoh S, Fujiya M. The treatment of osteoporotic-posttraumatic vertebral collapse using the Kaneda device and a bioactive ceramic vertebral prosthesis. *Spine (Phila Pa 1976)*. 1992;17: S295–303.
- Kanayama M, Ishida T, Hashimoto T, Shigenobu K, Togawa D, Oha F, et al. Role of major spine surgery using Kaneda anterior instrumentation for osteoporotic vertebral collapse. *J Spinal Disord Tech*. 2010;23:53–6.
- Ataka H, Tanno T, Yamazaki M. Posterior instrumented fusion without neural decompression for incomplete neurological deficits following vertebral collapse in the osteoporotic thoracolumbar spine. *Eur Spine J*. 2009;18:69–76.
- Nakano A, Ryu C, Baba I, Fujishiro T, Nakaya Y, Neo M. Posterior short fusion without neural decompression using pedicle screws and spinous process plates: a simple and effective treatment for neurological deficits following osteoporotic vertebral collapse. *J Orthop Sci*. 2017;22:622–9.
- Nakashima H, Imagama S, Yukawa Y, Kanemura T, Kamiya M, Deguchi M, et al. Comparative study of 2 surgical procedures for osteoporotic delayed vertebral collapse: anterior and posterior combined surgery versus posterior spinal fusion with vertebroplasty. *Spine (Phila Pa 1976)*. 2015;40:E120–6.
- Saita K, Hoshino Y, Higashi T, Yamamoto K. Posterior spinal shortening for paraparesis following vertebral collapse due to osteoporosis. *Spinal Cord*. 2008;46:16–20.
- Kashii M, Yamazaki R, Yamashita T, Okuda S, Fujimori T, Nagamoto Y, et al. Surgical treatment for osteoporotic vertebral collapse with neurological deficits: retrospective comparative study of three procedures— anterior surgery versus posterior spinal shortening osteotomy versus posterior spinal fusion using vertebroplasty. *Eur Spine J*. 2013;22:1633–42.
- Suzuki T, Abe E, Miyakoshi N, Murai H, Kobayashi T, Abe T, et al. Posterior approach vertebral replacement with rectangular parallelepiped cages (PAVREC) for the treatment of osteoporotic vertebral collapse with neurological deficits. *J Spinal Disord Tech*. 2013;26:E170–6.
- Katsumi K, Hirano T, Watanabe K, Ohashi M, Yamazaki A, Ito T, et al. Surgical treatment for osteoporotic thoracolumbar vertebral collapse using vertebroplasty with posterior spinal fusion: a prospective multicenter study. *Int Orthop*. 2016;40:2309–15.

16. Uchida K, Nakajima H, Yayama T, Miyazaki T, Hirai T, Kobayashi S, et al. Vertebroplasty-augmented short-segment posterior fixation of osteoporotic vertebral collapse with neurological deficit in the thoracolumbar spine: comparisons with posterior surgery without vertebroplasty and anterior surgery. *J Neurosurg Spine*. 2010;13:612–21.
17. Sudo H, Ito M, Kaneda K, Abumi K, Kotani Y, Nagahama K, et al. Anterior decompression and strut graft versus posterior decompression and pedicle screw fixation with vertebroplasty for osteoporotic thoracolumbar vertebral collapse with neurologic deficits. *Spine J*. 2013;13:1726–32.
18. Gibb WR, Lees AJ. The relevance of the Lewy body to the pathogenesis of idiopathic Parkinson's disease. *J Neurol Neurosurg Psychiatry*. 1988;51:745–52.
19. Goetz CG, Poewe W, Rascol O, Sampaio C, Stebbins GT, Counsell C, et al. Movement Disorder Society task force report on the Hoehn and Yahr staging scale: status and recommendations. *Mov Disord*. 2004;19:1020–8.
20. Hirabayashi K, Maruyama T, Wakano K, Ikeda K, Ishii Y. Postoperative lumbar canal stenosis due to anterior spinal fusion. *Keio J Med*. 1981;30:133–9.
21. Puvanarajah V, Jain A, Qureshi R, Carstensen SE, Tyger R, Hassanzadeh H. Elective thoracolumbar spine fusion surgery in patients with Parkinson disease. *World Neurosurg*. 2016;96:267–71.
22. Oichi T, Chikuda H, Ohya J, Ohtomo R, Morita K, Matsui H, et al. Mortality and morbidity after spinal surgery in patients with Parkinson's disease: a retrospective matched-pair cohort study. *Spine J*. 2017;17:531–7.
23. Kobayashi K, Imagama S, Ando K, Ishiguro N, Yamashita M, Eguchi Y, et al. Risk factors for delirium after spine surgery in extremely elderly patients aged 80 years or older and review of the literature: Japan Association of Spine Surgeons with ambition multicenter study. *Global Spine J*. 2017;7:560–6.
24. Rockwood K, Cosway S, Carver D, Jarrett P, Stadnyk K, Fisk J. The risk of dementia and death after delirium. *Age Ageing*. 1999;28:551–6.
25. Leslie DL, Zhang Y, Holford TR, Bogardus ST, Leo-Summers LS, Inouye SK. Premature death associated with delirium at 1-year follow-up. *Arch Intern Med*. 2005;165:1657–62.
26. Newman EJ, Grosset DG, Kennedy PG. The parkinsonism-hyperpyrexia syndrome. *Neurocrit Care*. 2009;10:136–40.
27. Sarkiss CA, Fogg GA, Skovrlj B, Cho SK, Caridi JM. To operate or not?: a literature review of surgical outcomes in 95 patients with Parkinson's disease undergoing spine surgery. *Clin Neurol Neurosurg*. 2015;134:122–5.
28. Bourghli A, Guérin P, Vital JM, Aurouer N, Luc S, Gille O, et al. Posterior spinal fusion from T2 to the sacrum for the management of major deformities in patients with Parkinson disease: a retrospective review with analysis of complications. *J Spinal Disord Tech*. 2012;25:E53–60.
29. Watanabe K, Hirano T, Katsumi K, Ohashi M, Shoji H, Hasegawa K, et al. Characteristics of spinopelvic alignment in Parkinson's disease: comparison with adult spinal deformity. *J Orthop Sci*. 2017;22:16–21.

Ready to submit your research? Choose BMC and benefit from:

- fast, convenient online submission
- thorough peer review by experienced researchers in your field
- rapid publication on acceptance
- support for research data, including large and complex data types
- gold Open Access which fosters wider collaboration and increased citations
- maximum visibility for your research: over 100M website views per year

At BMC, research is always in progress.

Learn more biomedcentral.com/submissions

