

OUTCOMES WITH A FOUR-IMPLANT SUPPORTED MONOLITHIC ZIRCONIA DENTAL PROSTHESIS IN THE MAXILLA

Julie Ann Elpers

A thesis submitted to the faculty at the University of North Carolina at Chapel Hill in partial fulfillment of the requirements for the degree of Master of Science in the School of Dentistry
(Prosthodontics)

Chapel Hill
2014

Approved by:

Lyndon F. Cooper

Glenn J. Reside

Robert F. Wright

©2014
Julie Ann Elpers
ALL RIGHTS RESERVED

ABSTRACT

**Julie Ann Elpers: Outcomes with a Four-Implant Supported Monolithic Zirconia Dental Prosthesis in the Maxilla
(Under the direction of Lyndon F. Cooper)**

A one-arm prospective clinical study undertaken in the spring of 2012 in the Department of Graduate Prosthodontics aimed to document the treatment efficacy, fabrication and maintenance requirements, and change in patient quality of life with a 4-implant supported fixed prostheses for the edentulous maxilla. Four endosseous implants 6-8mm in length allowed patients previously confined to complete dentures or overdentures to enjoy the comfort and confidence of a fixed, esthetic dental prosthesis. The study sought to espouse a consistently minimally-invasive approach to implant therapy and provide patients with a specific CAD/CAM zirconia prosthetic design. The manuscripts that follow represent two distinct objectives and outcomes of this unique healthcare intervention: to describe the biological, technical and clinical complications of this treatment modality, and to assess oral health-related quality of life before and after treatment.

TABLE OF CONTENTS

LIST OF TABLES	V
LIST OF FIGURES	VI
PART I: OUTCOMES WITH A FOUR-IMPLANT SUPPORTED MONOLITHIC ZIRCONIA	
DENTAL PROSTHESIS IN THE MAXILLA: IMPLANT AND PROSTHETIC COMPLICATIONS	1
INTRODUCTION	1
MATERIALS AND METHODS	3
RESULTS	7
DISCUSSION	12
REFERENCES	17
PART II: OUTCOMES WITH A FOUR-IMPLANT SUPPORTED MONOLITHIC ZIRCONIA	
DENTAL PROSTHESIS IN THE MAXILLA: PATIENT-CENTERED OUTCOMES.....	20
INTRODUCTION	20
MATERIALS AND METHODS	22
RESULTS	24
DISCUSSION	31
REFERENCES	35

LIST OF TABLES

PART I: OUTCOMES WITH A FOUR-IMPLANT SUPPORTED MONOLITHIC ZIRCONIA

DENTAL PROsthESIS IN THE MAXILLA: IMPLANT AND PROSTHETIC COMPLICATIONS...	1
TABLE 1.1 DEMOGRAPHIC DATA FOR THE STUDY POPULATION.	8
TABLE 1.2 LOCATION AND DIMENSION OF IMPLANTS PLACED	9
TABLE 1.3 DESCRIPTION OF IMPLANT FAILURES AND COMPLICATIONS	10
TABLE 1.4 DESCRIPTION OF NUMBER AND TYPE OF ABUTMENT USED, BY LOCATION	10
TABLE 1.5. COMPLICATIONS WITH DENTURE CONVERSION PROSTHESES, MILLED INTERIM PROSTHESES, AND TRY-IN RESINS	11

PART II: OUTCOMES WITH A FOUR-IMPLANT SUPPORTED MONOLITHIC ZIRCONIA

DENTAL PROsthESIS IN THE MAXILLA: PATIENT-CENTERED OUTCOMES.....	20
TABLE 2.1 DEMOGRAPHIC DATA FOR THE STUDY POPULATION.	25
TABLE 2.2 BASELINE OHIP-49 SEVERITY AND EXTENT SCORES, BY DESCRIPTIVE GROUP.....	27
TABLE 2.3 POST-TREATMENT OHIP-49 SEVERITY AND EXTENT SCORES, BY DESCRIPTIVE GROUP.	27
TABLE 2.4 BASELINE OHIP-49 SCORES BY DOMAIN.....	29
TABLE 2.5 POST-TREATMENT OHIP-49 SCORES BY DOMAIN	30
TABLE 2.6 UNIVARIATE ANOVA FOR CHANGES IN OHIP-49 SEVERITY AND EXTENT SCORES AMONG DESCRIPTIVE GROUPS.	31

LIST OF FIGURES

PART I: OUTCOMES WITH A FOUR-IMPLANT SUPPORTED MONOLITHIC ZIRCONIA

DENTAL PROSTHESIS IN THE MAXILLA: IMPLANT AND PROSTHETIC COMPLICATIONS	1
FIGURE 1.1 A AND B. DUPLICATED COMPLETE DENTURE PLACED FOR RADIOGRAPHIC/SURGICAL GUIDE.....	4
FIGURE 1.2. EXAMPLE OF PLANNED IMPLANT SITES IN NATIVE BONE.	4
FIGURE 1.3A-C. SURGICAL APPROACH FOR IMPLANT PLACEMENT	5
FIGURE 1.4A-C. FINAL IMPRESSION TECHNIQUE.	6
FIGURE 1.5A-D. PROSTHESIS FABRICATION WORKFLOW	6
FIGURE 1.6A AND B. POSTOPERATIVE PANOREX FOR SINGLE ARCH AND DUAL ARCH CASES	7
FIGURE 1.7A AND B. CHIPPING OF THE VENEERING PORCELAIN	11

PART II: OUTCOMES WITH A FOUR-IMPLANT SUPPORTED MONOLITHIC ZIRCONIA

DENTAL PROSTHESIS IN THE MAXILLA: PATIENT-CENTERED OUTCOMES.....	20
FIGURE 2.1A-C. EXAMPLES OF BASELINE DENTITION FOR INCLUDED PATIENTS.....	23
FIGURE 2.2A AND B. EXAMPLES OF MAXILLARY SINGLE ARCH AND DUAL ARCH MONOLITHIC ZIRCONIA IMPLANT-SUPPORTED FIXED DENTURES.	24

CHAPTER I

OUTCOMES WITH A FOUR-IMPLANT SUPPORTED MONOLITHIC ZIRCONIA DENTAL PROSTHESIS IN THE MAXILLA: IMPLANT AND PROSTHETIC COMPLICATIONS

INTRODUCTION

Edentulism is a chronic disability that interferes with everyday tasks such as eating, speaking, and socializing (Roumanas 2009). Well-constructed, tissue-borne complete dentures remain an economical and relevant treatment option for the edentulous patient (Cooper 2009), yet complete dentures are not without disadvantages and there exist a significant proportion of patients who desire completely fixed prosthetics.

The long-term success (Adell et al 1990, Romeo et al 2004, Jemt et al 2006) and widespread acceptance of dental implants in the edentulous maxilla has made the full-arch fixed prosthesis a choice alternative to conventional tissue-supported complete dentures and implant-retained removable appliances. Surgical protocols for the placement, loading, and restoration of osseointegrated implants in the edentulous maxilla have been described and evaluated in the literature (Lambert et al. 2009).

A multitude of approaches have been successfully used to rehabilitate the edentulous, atrophic maxilla (Toljanic et al 2009, Bidra et al 2012). While six or more implants were commonly advocated (Norton and Ferber 1999, Kinsel and Lamb 2003), four implants have been reported to be sufficient to support full-arch loading in the maxilla provided the anterior-posterior spread allows for cantilevers of less than 10mm anteriorly and posteriorly (Maló et al 2005, Jensen et al 2010). However, continued bone resorption and pneumatization of the sinuses often necessitates a modified approach to implant therapy to ensure sufficient distribution of the four fixtures. Broadly, these approaches may be arranged into three categories, and may be used in combination: 1) augmentation of the edentulous ridge and/or sinus, 2) placement of dental implants into the zygoma or pterygomaxillary region, and 3) use of implants with limited length/height.

The use of “short implants” (defined often as less than 8.5mm in length) as a treatment modality for patients who otherwise would be required to undergo vertical bone augmentation procedures (such as sinus lift,

or vertical augmentation by particulate or block grafting) continues to be an area of research requiring well-designed clinical trials with long-term follow-up (Atieh et al 2012). Preliminary results (Felice et al 2011) from a short-term study comparing 5-8.5mm implants vs. autogenous grafting procedures followed by 11.5mm implant placement suggest a lower rate of postoperative complications with short implants and similar implant success rates. Roughened-surface short implants do not show higher failure rates than implants >10mm, with one meta-analysis reporting implant survival rate in the range of 89.6%-100%, and no correlation between implant length and odds of failure (Sun et al. 2011). Additionally, shorter implants (8-9mm) have been shown to be successful in the long term (10 year) time horizon, and surface, location, prosthetic modality and bone quality do not seem to impact failure rates (Romeo et al 2006, Atieh et al 2012, Metens et al 2012).

Despite implant survival rates of 95-99%, long term data indicate survival rates for screw-retained fixed prostheses in the maxilla to be 82-84%, with complication-free survival as low as 9% (Mertens and Steveling 2011a and 2011b; Fischer and Stenberg 2011). A systematic review of 281 one-piece implant-supported complete dental prostheses (mean exposure time of 9.5 years) determined a rate of prosthetic complication to be 24.6% per 100 restoration-years. The cumulative rates of "prosthesis free of complications" after 5 and 10 years were 29.3% and 8.6%, respectively. The most common technical complication reported in the same systematic review was chipping of the veneering material, occurring 33.3% at 5 years and 66.6% at 10 years (Papaspnyridakos et al 2012). Recent advances in materials and prosthesis design employing monolithic zirconia as well as lithium disilicate (Pozzi et al 2013, Limmer et al 2014) have reported far fewer incidences of chipping of the veneering material over the 1-3 year timeframe.

The cost of an implant-retained or implant-supported prosthesis has been calculated to be between 5 and 12 times more expensive than a conventional denture (MacEntee and Walton 1998). To justify this expense, as well as subsequent maintenance expenses, data must exist to indicate that the implant-supported prosthesis provides benefit to the patient congruent with the added expense. Bassi et al (2013) recently highlighted the paucity of data to support clinical decision making in terms of initial and maintenance costs for prosthodontic care and their bearing on patient perceptions of benefit and satisfaction. To date, immediate full-arch implant-supported rehabilitation in patients who had previously worn tissue-supported dentures has been shown to yield

significant improvement in patient satisfaction and factors related to eating comfort, function and esthetics (Dierens et al 2009, Erkapers et al 2011, Limmer et al 2014).

The primary objectives of this one-arm prospective pilot study are to evaluate the survival of dental implants of limited width/length placed in native bone in the atrophic maxilla, and the long-term prosthetic outcome of fixed implant- supported maxillary complete prosthesis made of monolithic zirconia. The null hypothesis, therefore, can be stated as: a four-implant supported, screw-retained maxillary dental prosthesis made of monolithic zirconia will have implant and prosthetic complication rates comparable to those previously reported for implant-supported reconstructions in the maxilla.

MATERIALS AND METHODS

The details of the proposed study were submitted to the University of North Carolina at Chapel Hill (UNC-CH) Office of Human Research Ethics for IRB review, and the study was approved in March, 2012 (IRB# 12-0447). A total of 65 patients were screened from the patient pool at the UNC-CH School of Dentistry, as well as the community at large who responded to an online posting on the School's website. Twenty patients who met the following inclusion/exclusion criteria were consecutively enrolled between April and October, 2012.

Inclusion Criteria

- between 18-80 at time of enrollment
- good physical health (ASA Class I or II)
- edentulous in the maxilla or have a terminal dentition of eight or fewer teeth
- maxillary vertical bone height of at least 6 mm and width of 4mm in the selected implant sites
- no history of radiotherapy in head and neck region
- willing to give informed consent

Exclusion Criteria

- poor physical health or uncontrolled medical condition (ASA Class III or IV)
- heavy smokers (in excess of 10 cigarettes/day)
- vertical bone height less than 6mm and less than 4mm in width in any of the implant sites
- severe Angle's class II/III jaw relationships
- inadequate vertical space for the definitive prosthesis
- history of radiotherapy in head and neck region
- issues in accepting a removable prosthesis (unwilling to wear dentures, severe gag reflex, etc.)
- known alcohol and/or drug abuse
- patient with unrealistic esthetic expectations
- any other conditions that contraindicate dental implant therapy.

All patients with a terminal dentition were edentulated and allowed to heal for 3 months under an immediate denture. The remaining edentulous patients underwent fabrication of a new maxillary removable complete denture to optimize esthetics and function and aid in treatment planning for the future fixed implant-supported prosthesis. The maxillary denture was duplicated in radioopaque acrylic (BiocrylX, Great Lakes Orthodontics, Tonawanda, NY) to fabricate a radiographic/surgical guide (Figure 1.1a and b). An 8cmx8cm Cone Beam Computed Tomography (CBCT) volume (Sirona Orthophos XG 3D Dental CT Scanner, New York, NY), was obtained. Implant planning software (SimplantPro version 15, Materialise Dental, Waltham, MA) was used to map desired sites having both adequate bone for implant placement (6mm height x 4mm width) and congruence with tooth set-up (Figure 1.2). The surgical guide was marked and drilled by hand.



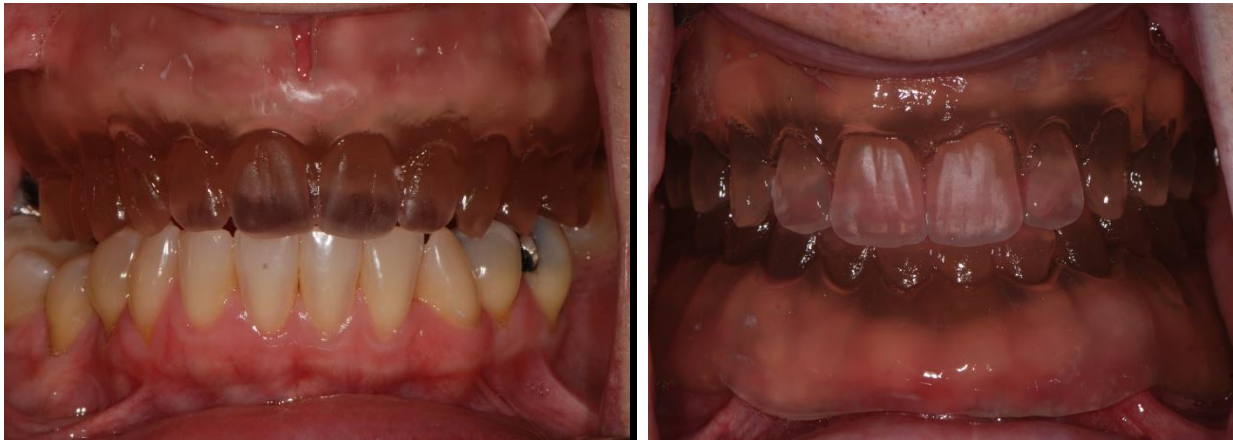

Figure 1.1 a and b. Duplicated maxillary complete denture placed for radiographic/surgical guide in (a) single-arch case opposing natural dentition and (b) dual arch case.

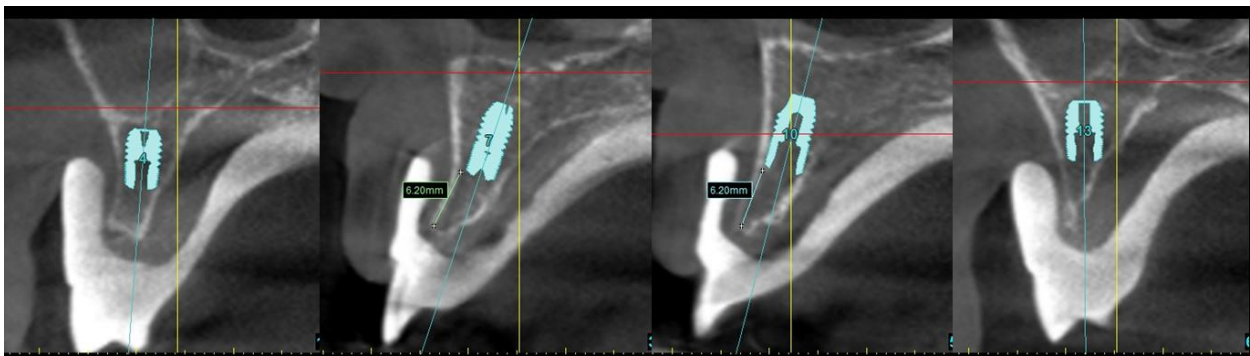

Figure 1.2. Example of planned implant sites in native bone. Implants intruded for both surgical convenience in obtaining adequate ridge width and ideal placement for prosthetic bridge design/tooth set-up.

Under local anesthesia, sites were marked with the surgical guide and a crestal incision made to visualize the maxillary ridge (Figure 1-3a); all necessary alveolectomy was performed using a rongeur and/or e-cutter bur in a straight handpiece under copious irrigation. Four AstraTech Osseospeed™TX implants (Dentsply, Waltham, MA) were placed by standard protocol in planned locations of the maxilla and cover screws placed finger-tight (Figure 1.3b). Should a patient present with inadequate bone volume for implant placement in a particular site at the time of surgery, a plan was made for either a) placement into an alternate site, or b) the implant was placed in the planned site and any resulting dehiscence or fenestration was grafted by means of autogenous bone and bone substitute (Bio-Oss, Geistlich, Princeton, NJ) placed and secured with a collagen membrane (Bio-Gide, Geistlich, Princeton, NJ). Incisions were closed with 4-0 chromic gut suture (Figure 1.3c), the denture relined with soft tissue conditioner (Coe-comfort, GC America, Alsip, IL), and the patient followed up after two weeks to assess healing.

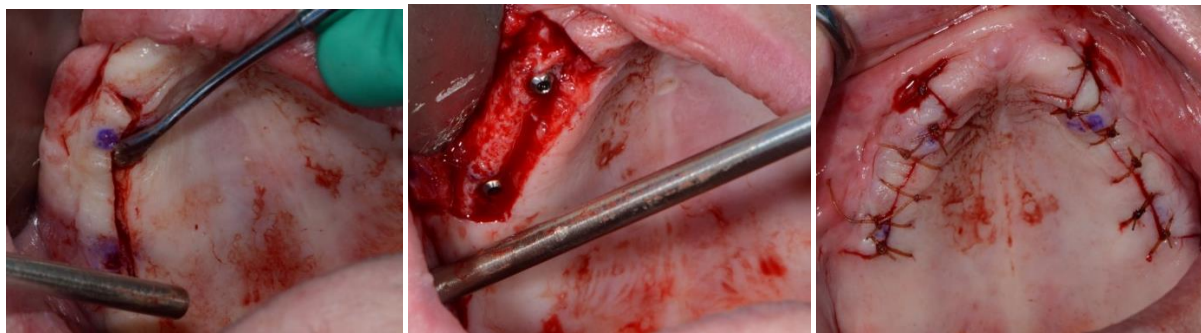

Figure 1.3a-c. Surgical approach for implant placement: (a) crestal incision made following marking of sites with surgical guide, (b) placement of cover screws, (c) incisions closed completely for at least 12 weeks of healing under complete denture.

The dental implants were buried under the oral mucosa for three months following placement to allow for healing and osseointegration, during which time the patient continued to wear the complete maxillary denture. After at least 12 weeks of healing, second-stage surgery was conducted under local anesthesia. The implants were evaluated for stability and the appropriate AstraTech UniAbutment or Angled Abutment (Dentsply, Waltham, MA) was selected and torqued to 20 Ncm. At this point or in the weeks following, an abutment-level impression was made for fabrication of the master cast (Figure 1.4a-c).

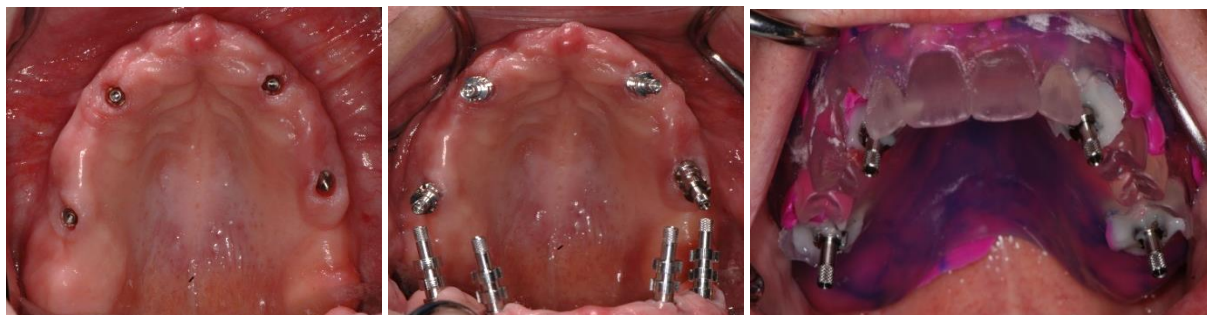

Figure 1.4a-c. Final impression technique. UniAbutments torqued into implants following second-stage surgery (a), abutment-level impression pick-ups placed (b), and pick-ups secured into surgical guide washed with PVS (c).

As a first step in fabrication of the final prosthesis, a conversion prosthesis (Figure 1.5a) was made by picking up UniAbutment temporary cylinders (AstraTech, Dentsply, Waltham, MA) in the maxillary denture with quick-set autopolymerizing acrylic (Pro-Tech PLUS, Boynton Beach, FL). In cases where the denture was thin or the patient requested to remain in a removable prosthesis, this step was omitted. A mock-up of the final tooth set-up on the master cast was sent to the dental laboratory for digital design of the definitive prosthesis (Figure 1.5b). A milled resin prosthesis was fabricated, tried in, and adjusted for optimal phonetics, esthetics, and function (Figure 1.5c). This milled resin prosthesis was returned to the dental laboratory for refinement of the digital design and final fabrication of the monolithic zirconia prosthesis (Microdental, Morrisville, NC or ZirkonZahn GMBH, Gais, Italy). (Figure 1.5d).





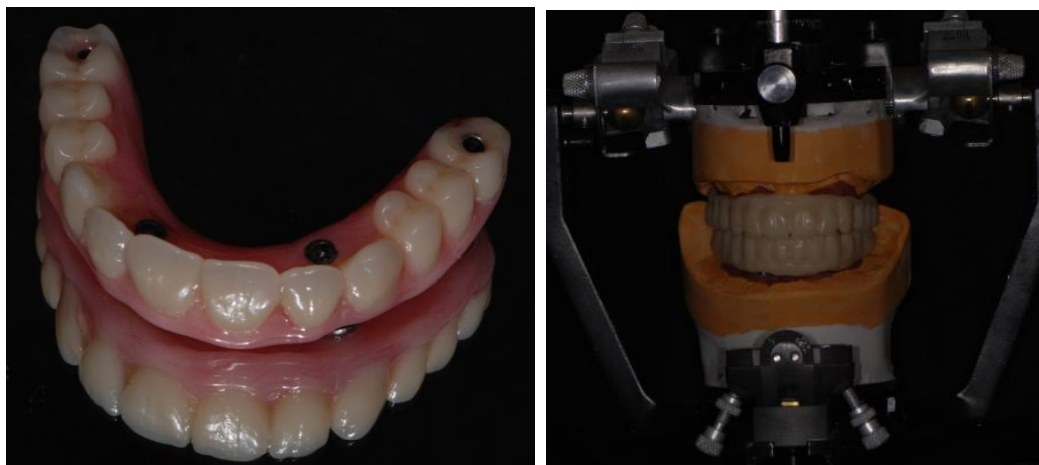

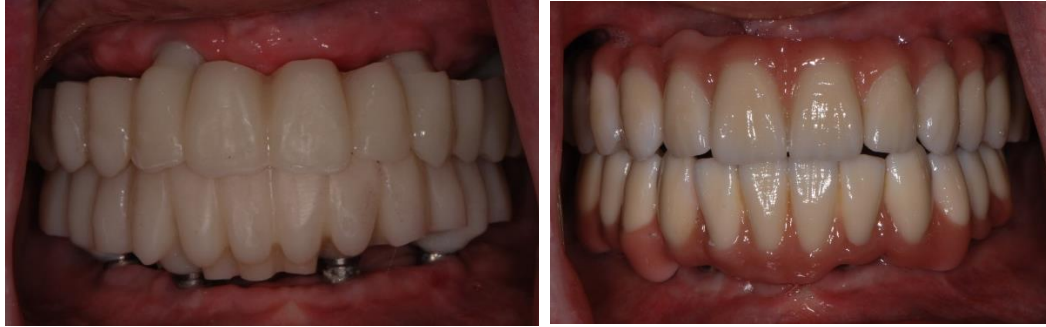

Figure 1.5a-d. Prosthesis fabrication. The conversion prosthesis (a) is fabricated as both an interim restoration and to guide laboratory design of the final prosthesis (b) for this dual-arch case. Resin mock-ups are milled and tried in (c), returned to the laboratory, and the definitive monolithic zirconia prosthesis is milled, stained, sintered, and gingival porcelain applied (d).

At the delivery appointment, passive fit of the definitive prosthesis was evaluated using the one-screw test. All bridge screws were torqued to 15Ncm and access holes covered with cotton pellets and light-cure composite (Filtek, 3M ESPE). Any necessary intraoral occlusal adjustments were carried out sequentially with blue, pink, and grey polishing wheels (Dialite, Brasseler, Savannah, GA). A post-op Panorex was exposed at this point and evaluated (Figure 1.6a and b).



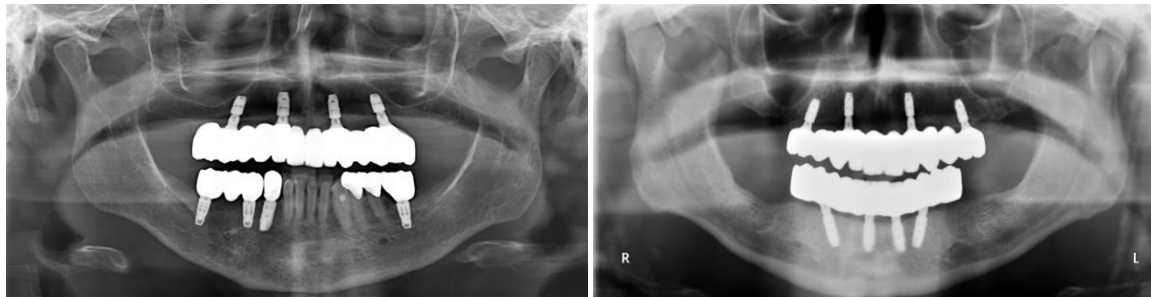

Figure 1.6a and b. Postoperative panorex for single arch (a) and dual arch (b) cases.

A hard acrylic occlusal guard was fabricated (Great Lakes Orthodontics, Tonawanda, NY) and fitted to the patient at a follow-up appointment 2-4 weeks after delivery. A 12-, 24-, and 60-month examination and radiographic follow-up after prosthesis delivery will be completed to evaluate implant and prosthesis survival, complications and patient quality of life.

RESULTS

Sixty-five patients who were edentulous or had terminal dentition in the maxilla were screened. Twenty patients were enrolled: fifteen (75%) were edentulous at baseline, the remaining five had a terminal dentition. Only three terminal dentition patients had more than 5 teeth in the maxilla. Two of the five patients who were

edentulated had severe (>5mm) periodontal attachment loss around most remaining teeth. Eleven patients (55%) had been edentulated more than 2 years prior to enrollment.

The study population (Table 1.1) can be described as mostly white (70%), non-smoking (80%), and non-diabetic (85%). Twelve patients were female. In addition, nine patients had an existing or planned four-implant supported mandibular prosthesis made of monolithic zirconia. The remaining cohort had either entirely natural dentition (n=4), or some combination of implant restorations and natural dentition (n=7).

Table 1.1 Demographic data for the study population.

Demographic variable (n=20)	N	Percent
<i>Age (mean=57.8, σ = 11.9)</i>		
Under 50	4	20.0%
50-65	11	55.0%
>65	5	25.0%
<i>Gender</i>		
Female	12	60.0%
Male	8	40.0%
<i>Race</i>		
White	14	70.0%
Black	5	25.0%
Hispanic	1	5.0%
<i>Maxillary dentition at baseline</i>		
Edentulous	15	75.0%
Terminal (≤ 5 teeth)	2	10.0%
Terminal (> 5 teeth)	3	15.0%
<i>Time since maxillary edentulation</i>		
Within last 2 years	9	45.0%
>2 years ago	11	55.0%
<i>Mandibular dental status</i>		
Edentulous	9	45.0%
Dentate	11	55.0%
<i>Smoker (<10 cigarettes/day)</i>		
Nonsmoker	16	80.0%
Smoker	4	20.0%
<i>Diabetic (controlled, A1c<6.5)</i>		
No	18	90.0%
Yes	2	10.0%

Twenty patients underwent implant therapy in healed ridges using a two-stage approach (total number of AstraTech Osseospeed TX implants placed: 85). Nearly half (48.7%) of implants were 4.0x6mm in dimension; the remaining proportion were predominantly 4.0x8mm. There was no dimensional predilection for anterior/posterior sites (Table 1.2). Almost all (94.1%) of implants were placed in native bone; five implants were placed in previously-augmented sinus grafts with at least 6 months of healing prior to placement. Two patients received a fifth implant in a central incisor site at the time of initial implant placement (to minimize anterior cantilever).

Panoramic radiographs were exposed following implant surgery and following final prosthesis placement. The radiographs were evaluated for change in crestal bone height around implants. Those implants that demonstrated a change in bone height on Panorex of at least 1mm were labeled “at risk” for future complications. These findings are also summarized in Table 1.2.

Table 1.2. Location and dimension of implants placed, as well as location and dimension of implants determined to be “at risk” following loading (defined as bone height change ≥ 1 mm following placement), as assessed by postoperative Panorex.

	Implant Dimensions		
	4x6mm	4x8mm	Total
Anterior sites (#6-11)	19	22	41
<i>Implants at risk</i>	3	2	5
Posterior sites(#3-5, #12-14)	21	20	41
<i>Implants at risk</i>	1	1	2
Total Implants loaded	40	42	82
<i>Total implants at risk</i>	4	3	7

There were two early implant failures (2.4%), discovered at the time of second-stage surgery or shortly thereafter (at the time of final impression). In another patient, implant malposition due to limited bone volume prevented its incorporation into the prosthetic design, and the implant was buried (Table 1.3). Therefore, 82 implants were loaded with fixed, full-arch prostheses. Most implants (87.8%) were loaded prior to final fabrication of monolithic zirconia restoration with an acrylic conversion or interim prosthesis. The average time since implant loading was 9.1 months (range 1.2-14 months).

Table 1.3. Description of implant failures and complications.

Patient	Implant complication	Implant position	Implant dimension	Timing of complication	Rescue procedure	Treatment failure?
3	failure to integrate	#4	4.0x6mm	at time of final impression	implants placed #3, #5	No
10	failure to integrate	#10	4.0x8mm	at second stage surgery	implant placed #11	No
15	improper position	#9	4.0x8mm	at time of prosthesis fabrication	cover screw placed and implant buried	No

For each osseointegrated implant, a 20- or 45-degree Uniabutment, or AstraTech Angled abutment, was used. Twenty-degree UniAbutments of varying heights were placed in 70.7% of implants. Angle corrections were largely required in the anterior sites, while posterior sites more often required use of 45-degree abutments to aid in prosthesis draw (Table 1.4).

Table 1.4. Description of number and type of abutment used, by location.

	20-degree UniAbutment	45-degree UniAbutment	Angled Abutment
Anterior Implant sites <i>n=41</i>	30	0	11
Posterior implant sites <i>n=41</i>	28	10	3
Total	58 (70.7%)	10 (12.2%)	14 (17.1%)

Twelve treatment visits were planned per study protocol, and included both intake and all surgical and prosthetic follow-ups. Table 1.5 enumerates the number of additional visits required between final impression and prosthesis delivery, and complications with conversion prostheses, milled resin interim prostheses, and try-in procedures.

Table 1.5. Complications with denture conversion prostheses, milled interim prostheses, and try-in resins, assessed by number of additional patient appointments outside 12-visit treatment protocol.

	Number of patients	Median number of additional appointments per patient	Total number of additional appointments
Additional try-in of new denture set-up or lab-fabricated resin mock-up	12	1 (range= 1-3)	21
Abutment switch or new final impression	5	1 (range=0-1)	5
Interim prosthesis fracture or complication	6	1 (range=1-5)	14
Post-delivery adjustment	5	1 (range=1-2)	7
<i>Total additional appointments</i>		1.5 (range=0-8)	47

To date, the average time since definitive prosthesis delivery is 3.5 months (range 0.9-7.8 months). There has been one prosthetic complication observed in one patient, which was discovered at the post-insertion visit. The clinician noticed chipping of the porcelain veneering, which had not been noticed by the patient (Figure 1.7a). This patient, a bruxer, was one of three patients who received a monolithic zirconia prosthesis framework with facial porcelain veneering on the anterior 6 teeth.



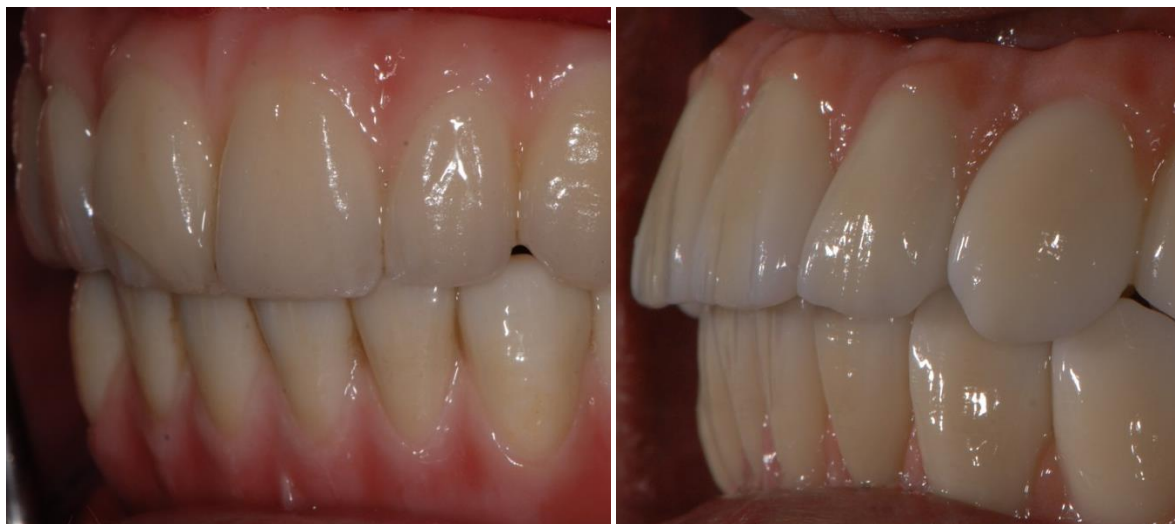

Figure 1.7 a and b. Chipping of the veneering porcelain discovered by clinician at follow-up (a), and a clinical example of an uncomplicated monolithic zirconia prosthesis without veneering (b).

DISCUSSION

The present study found a high level of osseointegration and demonstrated no treatment failures with up to 1.3 years (mean: 9.1 months) of prosthetic loading and up to eight months after definitive monolithic zirconia prosthesis delivery. Surgical revision for patients who experienced dental implant failures was managed by placing an implant into an adjacent site the very day or day following discovery of failed osseointegration. It should further be noted that both of the patients with primary failure of osseointegration of maxillary fixtures had a history of severe periodontitis and implant failure in the mandible.

At the time of definitive prosthesis placement, all 82 implants were soundly integrated and without evidence of peri-implant infection or chronic inflammation around abutments. An initial assessment of bone level changes on Panorex was performed by visually comparing bone level around implants immediately following placement and after final prosthetic loading. Generally, 8-12 months elapsed between these time points and the implants had been loaded for an average of 5.7 months (range: 0-11.8 months) with an interim or conversion prosthesis before delivery of the definitive prosthesis. Implants with bone level height changes of 1mm or more were noted to be “at risk.” This “at risk” description was applied to 7 implants in five patients (8.5% at implant level, 25% at the patient level), and no implant demonstrated more than 2mm of bone adaptation.

Though this data is short term, it is certainly indicative of the possibility that a “minimally invasive” approach to implant therapy for a fixed, full-arch prosthesis may be of value. There are many approaches to placement of dental implants in the atrophic maxilla, irrespective of final prosthetic design. Maló et al (2011) discussed 5-year outcomes of a study cohort who underwent immediate loading in the maxilla on four implants: 25 out of 221 patients lost 41 implants, giving a patient-level survival rate of 88.7% and an implant-specific survival rate of 95.8%. These outcomes are remarkably consistent with implant outcomes in this investigation to date. If we are to operate on the premise that at least four dental implants are necessary for optimal reclamation of a functional dental arch (Maló et al 2005; Jensen and Adams 2009), three approaches to the atrophic maxilla can be broadly defined: bone grafting, employment of the zygoma or trans-sinus implants (Maló et al 2013), and use of implants with limited height/width.

There have been two randomized controlled trials designed to address the use of short implants as opposed to sinus augmentation for longer implants in the edentulous maxilla. Preliminary results from a short-term study comparing the use of 5-8.5mm implants vs. autogenous iliac crest grafting and 11.5mm implants in the edentulous maxilla suggested a lower rate of postoperative complications with short implants and similar implant success rates. (Felice et al 2011). A second RCT used a split-mouth design to compare maxillary sinuses augmented with particulate porcine bone via a lateral window (implants placed simultaneously) with 4x6mm implants in native bone. Of the 20 patients treated, 15 patients preferred short implants, whereas 5 patients treated with maxillary implants described both procedures as equally acceptable (Esposito et al 2012). This was largely attributed to expedited treatment time and minimized surgical intervention.

The rate of early implant failures (2.4%) observed in this study was consistent with previously-reported rates of failure for all types of short dental implants (Atieh et al 2012, Al-Hashedi et al 2014). Both patients who experienced these “early failures” were edentulous in the maxilla for at least two years and exhibited severe periodontal attachment loss around mandibular teeth. Parel and Phillips (2011) enumerated risk factors for dental implant failure for a maxillary immediate-load protocol: opposing natural dentition, male gender, lack of bone density, the distal implant site, and parafunction. While this investigation is insufficiently powered to draw conclusions on risk factors for early implant failures, continued follow-up may reveal predictive factors for patients in whom this implant approach may be more risky.

Zitzmann and Marinello (2000) enumerated three broad prosthetic approaches to implant therapy for the edentulous maxilla: implant-supported fixed partial dentures, the “hybrid” fixed [full-arch] implant restoration, and the removable overdenture. The segmental fixed partial denture concept, applicable in cases of limited bone resorption, is often championed for retrievability and cleansability despite higher treatment costs. The full-arch implant supported fixed denture, broadly defined, is capable of restoring soft and hard tissue deficits in the edentulous maxilla. However, there are two major challenges inherent in this prosthetic approach. The first is the patient’s lip position on animation, lip support, and tonus of the orofacial muscles. The prosthesis must be carefully designed to address these issues and provide optimum dental and facial esthetics. The second major challenge involves the architecture of the prosthesis with respect to the palatal anatomy and implant position. Often, it is desirable to create a fixed prosthesis with a narrow intaglio to allow for access to hygiene around the

implants; however, the contour of the palatal prosthesis as it abuts the tissue is often incongruent with optimal phonetics and alveolar resorption may necessitate palatal positioning of the dental implants. The removable overdenture, therefore, is often cited as a simple means by which to address these two contouring challenges and removes the additional oral hygiene difficulties inherent in fully implant-supported fixed restorations (Fortin et al 2002). An acrylic denture base more readily accommodates soft and hard tissue deficiencies and is generally considered less costly to replace.

This study attempted to address the above challenges in fixed maxillary prostheses and employed a CAD-CAM fabrication process with potential for decreased manufacture costs. In terms of prosthesis design and fabrication, the complexity and variability in conversion, try-in, and number of adjustments for this particular approach cannot be underemphasized. The twelve treatment visits planned per study protocol allowed for a four-appointment complete denture fabrication process and one resin-try-in for the lab-fabricated prosthesis. However, the length of time during which patients were wearing an interim implant supported restoration (often >6 months) necessitated multiple repairs, and in most cases multiple esthetic/phonetic try-ins were necessary. In five cases the abutment selection required revision following CAD and a new final impression was needed. Generally, the reason for delay in prosthesis fabrication was due to the intricacies of converting an “analog” denture design into an esthetic, phonetic, and functional milled resin, and converting the approved resin mock-up into a final esthetic prosthesis acceptable to the patient. A previous study (Limmer et al 2014), assessed the value of a mandibular implant-supported fixed denture made of monolithic zirconia in the mandible. Issues with phonetics, tissue seam morphology, and patient esthetic expectations inherent in maxillary fixed prostheses were not addressed. While this CAD/CAM approach to dental prosthesis fabrication is certainly promising, there exists a certain need for clinical attention to detail in maxillary full-arch prostheses, and additional treatment visits at the try-in phase certainly underscores this issue.

Regarding the choice of dental material selected for this investigation, monolithic zirconia suprastructures were selected based on the potential for good esthetic outcome without veneering, and high strength. Zirconia has a monoclinic crystal structure from room temperature to 1170°C, tetragonal from 1170°C to 2370°C, and cubic at temperatures above 2370°C. Upon cooling, a volume expansion of 3% to 5% is associated with the transition of the tetragonal to monoclinic phase. Oxides (such as magnesia, ceria, yttria and calcium) are added to zirconia to

stabilize the tetragonal phase during cooling: in particular, yttria-stabilized zirconia has been developed specifically for dental purposes. Transformation toughening refers to the transition from stabilized tetragonal to monoclinic phase as a result of stress, surface treatment, or temperature changes (Al-Amleh, 2010). The volume expansion resulting from the transformation can suppress cracks, increase toughness, or induce compressive surface stresses.

While transformation toughening would appear to address concerns with crack propagation and fatigue, an accelerated ageing phenomenon is known as low-temperature degradation (LTD) causes a decrease in physical properties by spontaneous phase transformation of the zirconia crystals from the tetragonal phase to the weaker monoclinic phase in the presence of water (Flinn et al 2012). Conceivably, should a critical proportion of the bulk material transition to the monoclinic phase, this would result in spontaneous catastrophic failure of the material. Much has been made of the possibility of LTD: however, no data exist to demonstrate the frequency or time course over which this may occur, or clinical relevance.

In this study, there were no observed fractures or failure of the monolithic zirconia component of the implant-supported fixed dentures. While seventeen patients received purely monolithic prostheses without veneer, three patients received prostheses with porcelain veneering along the facial of the incisors as means of optimizing esthetics. One of these three patients, a bruxer, exhibited chipping of the veneer after only four weeks in function. This underscores the major issues with veneer porcelain fracture reported in the literature (Guess et al 2012).

Because of the aforementioned limitations with regard to removal and hygiene with implant supported fixed "hybrid" prostheses, it is worthwhile to note that zirconia has been found to be more biocompatible than other ceramics, heat-cured resin, titanium, and metal alloys (Nakamura et al 2010). In vitro studies have demonstrated significantly lower bacterial adhesion to polished zirconia surfaces when compared to titanium (Rimodini et al 2004 and Scarano et al 2010). This is particularly important when the prosthesis is in direct contact with the gingival tissue, as with an implant-supported full-arch maxillary prosthesis. This question has previously been addressed for edentulous resin, metal, and acrylic prostheses. Kanao et al (2013) found that milled titanium was superior to composite resin in terms of plaque adhesion to the intaglio surface of the fixed dental prosthesis and resulted in lower levels of mucosal blood flow (and thereby inflammation). Another recent study (Abi Nader et al 2014) found that acrylic maxillary four-implant supported fixed dentures exhibited an average of 28% of the

tissue-surface area covered with plaque after 6 months despite rigorous oral hygiene instruction. This is certainly of interest in the context of this study, as by and large patients wore an acrylic or resin interim prosthesis for 6 months or more following second-stage surgery. Given the fact that 8.5% of implants experienced some bone loss from placement to definitive prosthesis delivery (up to 12 months), it is not lost on the investigators that the manner in which patients are provisionalized may certainly matter. Anecdotally, a marked decrease in mucosal inflammation and edema was noted between the day of prosthesis placement and follow-up 2-4 weeks later. As clinicians and laboratories seek to improve and optimize the workflow in fabricating CAD/CAM zirconia restorations, this provisionalization phase may be reduced in importance. Yet, for this investigation, it remains to be seen whether the unanticipated complications in prosthesis try-in, design, and long term use of resin and acrylic provisionals will have a significant negative effect on long-term tissue and implant health.

Certainly, this study served to describe a novel treatment approach and the challenges therein. While the approach to implant therapy was indeed conservative with regard to implant number, dimension and loading, design and management of the monolithic zirconia prosthesis proved complicated. All enrolled patients currently have implant-supported full-arch monolithic zirconia prostheses supported by four or five implants delivered and functioning, demonstrating a high level of clinical success in the short term. It is the objective of the accompanying investigation to assess the patient-centered outcomes of this particular treatment modality.

REFERENCES

- Abi Nader S, Eimar H, Momani M, Shang K, Daniel NG, Tamimi F. Plaque Accumulation Beneath Maxillary All-on-4™ Implant-Supported Prostheses. *Clin Implant Dent Relat Res*. 2014 Jan 27
- Adell R, Eriksson B, Lekholm U, Brånemark PI, Jemt T. Long-term follow-up study of osseointegrated implants in the treatment of totally edentulous jaws. *Int J Oral Maxillofac Implants*. 1990 Winter;5(4):347-59.
- Al-Amleh B, Lyons K, Swain M. Clinical trials in zirconia: a systematic review. *J Oral Rehabil*. 2010 Aug;37(8):641-52.
- Al-Hashedi AA, Ali TB, Yunus N. Short dental implants: An emerging concept in implant treatment. *Quintessence Int*. 2014 Mar 7.
- Atieh MA, Zadeh H, Stanford CM, Cooper LF. Survival of short dental implants for treatment of posterior partial edentulism: a systematic review. *Int J Oral Maxillofac Implants*. 2012 Nov-Dec;27(6):1323-31.
- Bassi F, Carr AB, Chang TL, Estafanous EW, Garrett NR, Happonen RP, Koka S, Laine J, Osswald M, Reintsema H, Rieger J, Roumanas E, Salinas TJ, Stanford CM, Wolfaardt J. Economic outcomes in prosthodontics. *Int J Prosthodont*. 2013 Sep-Oct;26(5):465-9. doi: 10.11607/ijp.3405. Review.
- Bidra AS, Agar JR, Parel SM. Management of patients with excessive gingival display for maxillary complete arch fixed implant-supported prostheses. *J Prosthet Dent*. 2012 Nov;108(5):324-31.
- Cooper, L. F. (2009), The Current and Future Treatment of Edentulism. *Journal of Prosthodontics*, 18: 116–122.
- Dierens M, Collaert B, Deschepper E, Browaeys H, Klinge B, De Bruyn H. Patient-centered outcome of immediately loaded implants in the rehabilitation of fully edentulous jaws. *Clin Oral Implants Res*. 2009 Oct;20(10):1070-7. Epub 2009 Aug 30.
- Erkapers M, Ekstrand K, Baer RA, Toljanic JA, Thor A. Patient satisfaction following dental implant treatment with immediate loading in the edentulous atrophic maxilla. *Int J Oral Maxillofac Implants*. 2011 Mar-Apr;26(2):356-64.
- Esposito M, Cannizzaro G, Soardi E, Pistilli R, Piattelli M, Corvino V, Felice P. Posterior atrophic jaws rehabilitated with prostheses supported by 6 mm-long, 4 mm-wide implants or by longer implants in augmented bone. Preliminary results from a pilot randomised controlled trial. *Eur J Oral Implantol*. 2012 Spring;5(1):19-33.
- Felice P, Soardi E, Pellegrino G, Pistilli R, Marchetti C, Gessaroli M, Esposito M. Treatment of the atrophic edentulous maxilla: short implants versus bone augmentation for placing longer implants. Five-month post-loading results of a pilot randomised controlled trial. *Eur J Oral Implantol*. 2011 Autumn;4(3):191-202.
- Fischer K, Stenberg T. Prospective 10-Year Cohort Study Based on a Randomized Controlled Trial (RCT) on Implant-Supported Full-Arch Maxillary Prostheses. Part 1: Sandblasted and Acid-Etched Implants and Mucosal Tissue. *Clin Implant Dent Relat Res*. 2011 Oct 18.
- Fischer K, Stenberg T. Prospective 10-Year Cohort Study Based on a Randomized Controlled Trial (RCT) on Implant-Supported Full-Arch Maxillary Prostheses. Part II: Prosthetic outcomes and maintenance. *Clin Implant Dent Relat Res*. 2011 Aug 11.

Flinn BD, deGroot DA, Mancl LA, Raigrodski AJ. Accelerated aging characteristics of three yttria-stabilized tetragonal zirconia polycrystalline dental materials. *J Prosthet Dent*. 2012 Oct;108(4):223-30. doi: 10.1016/S0022-3913(12)60166-8.

Fortin, Y., Sullivan, R.M., Rangert, B.R. The Marius implant bridge: surgical and prosthetic rehabilitation for the completely edentulous upper jaw with moderate to severe resorption: a 5-year retrospective clinical study. (2002) *Clinical implant dentistry and related research*, 4 (2), pp. 69-77.

Guess PC, Att W, Strub JR. Zirconia in fixed implant prosthodontics. *Clin Implant Dent Relat Res*. 2012 Oct;14(5):633-45.

Jemt T, Johansson J. Implant treatment in the edentulous maxillae: a 15-year follow-up study on 76 consecutive patients provided with fixed prostheses. *Clin Implant Dent Relat Res*. 2006;8(2):61-9.

Jensen OT, Adams MW, Cottam JR, Parel SM, Phillips WR 3rd. The All-on-4 shelf: maxilla. *J Oral Maxillofac Surg*. 2010 Oct;68(10):2520-7.

Jensen OT, Adams MW. The maxillary M-4: a technical and biomechanical note for all-on-4 management of severe maxillary atrophy--report of 3 cases. *J Oral Maxillofac Surg*. 2009 Aug;67(8):1739-44.

Kanao M, Nakamoto T, Kajiura N, Kondo Y, Masaki C, Hosokawa R. Comparison of plaque accumulation and soft-tissue blood flow with the use of full-arch implant-supported fixed prostheses with mucosal surfaces of different materials: a randomized clinical study.

Kinsel RP, Lamb RE. Gingival esthetics for immediately restored dental implants: prosthodontic and surgical procedures. *Int J Oral Maxillofac Implants*. 2003 Sep-Oct;18(5):760-1.

Lambert FE, Weber HP, Susarla SM, Belser UC, Gallucci GO. Descriptive analysis of implant and prosthodontic survival rates with fixed implant-supported rehabilitations in the edentulous maxilla. *J Periodontol*. 2009 Aug;80(8):1220-30. *Clin Oral Implants Res*. 2013 Oct;24(10):1137-43. doi: 10.1111/j.1600-0501.2012.02523.x. Epub 2012 Jul 18.

Limmer B, Sanders AE, Reside G, Cooper LF. Complications and Patient-Centered Outcomes with an Implant-Supported Monolithic Zirconia Fixed Dental Prosthesis: 1 Year Results. *J Prosthodont*. 2014 Jan 6.

MacEntee MI, Walton JN: The economics of complete dentures and implant-related services: a framework for analysis and preliminary outcomes. *J Prosthet Dent* 1998; 79 :24-30

Maló P, Rangert B, Nobre M. All-on-4 immediate-function concept with Brånemark System implants for completely edentulous maxillae: a 1-year retrospective clinical study. *Clin Implant Dent Relat Res*. 2005;7 Suppl 1:S88-94.

Maló P, Nobre Md, Lopes A. The rehabilitation of completely edentulous maxillae with different degrees of resorption with four or more immediately loaded implants: a 5-year retrospective study and a new classification. *Eur J Oral Implantol*. 2011 Autumn;4(3):227-43.

Maló P, Nobre Md, Lopes A. Immediate loading of 'All-on-4' maxillary prostheses using trans-sinus tilted implants without sinus bone grafting: a retrospective study reporting the 3-year outcome. *Eur J Oral Implantol*. 2013 Autumn;6(3):273-83.

Mertens C, Steveling, HG. Implant-supported fixed prostheses in the edentulous maxilla:8-year prospective results. *Clin Oral Impl Res*. 22, 2011; 464-472.

Mertens C, Meyer-Bäumer A, Kappel H, Hoffmann J, Steveling HG. Use of 8-mm and 9-mm implants in atrophic alveolar ridges: 10-year results. *Int J Oral Maxillofac Implants*. 2012 Nov-Dec;27(6):1501-8.

Nakamura K1, Kanno T, Milleding P, Ortengren U. Zirconia as a dental implant abutment material: a systematic review. *Int J Prosthodont*. 2010 Jul-Aug;23(4):299-309.

Norton MR, Ferber C. The nonresilient hybrid removable prosthesis: treatment of choice for the atrophic maxilla. *Int J Periodontics Restorative Dent*. 1999 Apr;19(2):189-97.

Papaspyridakos P, Chen CJ, Chuang SK, Weber HP, Gallucci GO. A systematic review of biologic and technical complications with fixed implant rehabilitations for edentulous patients. *Int J Oral Maxillofac Implants*. 2012 Jan-Feb;27(1):102-10.

Parel SM, Phillips WR. A risk assessment treatment planning protocol for the four implant immediately loaded maxilla: preliminary findings. *J Prosthet Dent*. 2011 Dec;106(6):359-66

Pozzi A, Tallarico M, Barlattani A. Monolithic lithium disilicate full-contour crowns bonded on CAD/CAM zirconia complete-arch implant bridges with 3 to 5 years of follow-up. *J Oral Implantol*. 2013 Nov 4.

Rimondini L, Cerroni L, Carrassi A, Torricelli P. Bacterial colonization of zirconia ceramic surfaces: an in vitro and in vivo study. *Int J Oral Maxillofac Implants*. 2002 Nov-Dec;17(6):793-8.

Romeo E, Ghisolfi M, Rozza R, Chiapasco M, Lops D. Short (8-mm) dental implants in the rehabilitation of partial and complete edentulism: a 3- to 14-year longitudinal study. *Int J Prosthodont*. 2006 Nov-Dec;19(6):586-92.

Romeo E, Lops D, Margutti E, Ghisolfi M, Chiapasco M, Vogel G. Long-term survival and success of oral implants in the treatment of full and partial arches: a 7-year prospective study with the ITI dental implant system. *Int J Oral Maxillofac Implants*. 2004 Mar-Apr;19(2):247-59

Roumanas ED. The Social Solution—Denture Esthetics, Phonetics, and Function. *Journal of Prosthodontics*, 2009 18: 112–115.

Scarano A, Piattelli M, Caputi S, Favero GA, Piattelli A. Bacterial adhesion on commercially pure titanium and zirconium oxide disks: an in vivo human study. *J Periodontol*. 2004 Feb;75(2):292-6.

Sun HL, Huang C, Wu YR, Shi B. Failure rates of short (≤ 10 mm) dental implants and factors influencing their failure: a systematic review. *Int J Oral Maxillofac Implants*. 2011 Jul-Aug;26(4):816-25.

Toljanic JA1, Baer RA, Ekstrand K, Thor A. Implant rehabilitation of the atrophic edentulous maxilla including immediate fixed provisional restoration without the use of bone grafting: a review of 1-year outcome data from a long-term prospective clinical trial. *Int J Oral Maxillofac Implants*. 2009 May-Jun;24(3):518-26.

Zitzmann NU, Marinello CP. Fixed or removable implant-supported restorations in the edentulous maxilla: literature review. *Pract Periodontics Aesthet Dent*. 2000 Aug;12(6):599-608; quiz 609.

CHAPTER II

COMPLICATIONS WITH A FOUR-IMPLANT SUPPORTED MONOLITHIC ZIRCONIA DENTAL PROSTHESIS IN THE MAXILLA: PATIENT-CENTERED OUTCOMES

INTRODUCTION

Due to increased public health initiatives related to oral healthcare, it has previously been observed that edentulism is declining at a rate of about 1% per year in industrialized countries. While this fact may suggest that there will be a decreasing need for treatment interventions for edentulous patients, the average life expectancy and total population are increasing, and therefore the number of edentulous patients is remaining stable or slightly increasing. By 2020, is predicted that there will be approximately 37.9 million edentulous elderly adults in the United States (Douglass 2002). Edentulism is a chronic disability that interferes with everyday tasks such as eating, speaking, and socializing (Roumanas 2009). Well-constructed tissue-borne complete dentures remain an economical and relevant treatment option for the edentulous patient (Cooper 2009), yet complete dentures are not without disadvantages and there exist a significant proportion of patients who desire completely fixed prosthetics.

The cost of an implant-retained or implant-supported prosthesis has been calculated to be between 5 and 12 times more expensive than a conventional denture (MacEntee and Walton 1998). To justify this expense, as well as subsequent maintenance expenses, data must exist to indicate that the implant-supported prosthesis provides benefit to the patient congruent with the added expense. Bassi et al (2013) recently highlighted the paucity of data to support clinical decision-making in terms of initial and maintenance costs for prosthodontic care and their bearing on patient perceptions of benefit and satisfaction. To date, immediate full-arch implant-supported rehabilitation in patients who had previously worn tissue-supported dentures has been shown to yield significant improvement in patient satisfaction and factors related to eating comfort, function and esthetics (Dierens et al 2009, Erkapers et al 2011).

Any healthcare intervention should be systematically evaluated for a measureable improvement to improve the health of an individual or population. To this end, an instrument must be able to describe the nature, direction, and magnitude of change, and experimental studies may be designed to identify predictor of change and control for confounders. On a population scale, benefits include identification of sub-groups within the population requiring care, monitoring of at risk groups, targeting of financial resources and monitoring outcomes of clinical interventions.

Locker (1988) employed an existing model of oral health to define seven function domains and relate them hierarchically: disease can lead to impairment, then functional limitation, and ultimately physical, psychologic, and social disability/discomfort. Based on this, The Oral Health Impact Profile (OHIP-49) was specifically designed to measure the impact of oral health on psychosocial well-being (Slade and Spencer 1994). This questionnaire consists of 49 items that cover seven specific domains: functional limitation, physical pain, psychological discomfort, physical disability, psychological disability, social disability, and handicap. At the present time, measures of oral health-related quality of life have been mainly used in descriptive population studies, predominantly in older adults. These studies have established that the measures are reliable and show good concurrent validity when judged against clinical, subjective and behavioral criteria. A few studies (Awad et al 2000, Allen et al 2006, Brennan et al 2010) have employed versions of OHIP (including the shortened form, OHIP-14) to compare OHR-QoL between treatment groups: for example, conventional dentures vs. two-implant overdentures, or overdentures vs. implant-supported fixed prostheses. A recent review (de Souza et al 2013) highlighted the need for increased attention to patient-centered outcomes in removable prosthodontics trials.

Zitzmann and Marinello (2000) enumerated three broad prosthetic approaches to implant therapy for the edentulous maxilla: implant-supported fixed partial dentures, the “hybrid” fixed [full-arch] implant restoration, and the removable overdenture. Additionally, there are wide variations in approach to implant fixture number, distribution, placement, and loading. Irrespective of the nature of surgical intervention, the patient is provided with a dental prosthesis that may have certain advantages and disadvantages. Because rehabilitation of the edentulous maxilla is often based on a treatment “endpoint” (reestablishment of establish function, phonetics, and esthetics), it is difficult to predict which prosthetic approach will be ideal for a specific patient segment. With one notable exception in the literature (Heydecke et al 2003), within- subject comparison is often impossible.

Therefore, careful assessment and comparison of OHR-QoL pre- and post-treatment is of importance and provides a measure of treatment effectiveness for a given approach. Additionally, an understanding of patient factors as they relate to OHR-QoL pre- and post-treatment may further aid in clinical decision making. This study aims to assess baseline, post-treatment and change in OHR-QoL as measured by OHIP-49 for a specific treatment modality: placement of four dental implants into native bone by two-stage approach, and restoration with a monolithic zirconia implant-supported fixed denture.

MATERIALS AND METHODS

The details of the proposed study were submitted to the University of North Carolina at Chapel Hill (UNC-CH) Office of Human Research Ethics for IRB review, and the study was approved in March, 2012 (IRB# 12-0447). A total of 65 patients were screened from the patient pool at the UNC-CH School of Dentistry, as well as the community at large who responded to an online posting on the School's website. Twenty patients who met the following inclusion/exclusion criteria were consecutively enrolled between April and October, 2012.

Inclusion Criteria

- between 18-80 at time of enrollment,
- good physical health (ASA Class I or II)
- edentulous in the maxilla or have a terminal dentition of eight or fewer teeth
- maxillary vertical bone height of at least 6 mm and width of 4mm in the selected implant sites
- no history of radiotherapy in head and neck region
- willing to give informed consent

Exclusion Criteria

- poor physical health or uncontrolled medical condition (ASA Class III or IV)
- heavy smokers (in excess of 10 cigarettes/day)
- vertical bone height less than 6mm and less than 4mm in width in any of the implant sites
- severe Angle's class II/III jaw relationships
- inadequate vertical space for the definitive prosthesis
- history of radiotherapy in head and neck region
- issues in accepting a removable prosthesis (unwilling to wear dentures, severe gag reflex, etc.)
- pregnant women
- known alcohol and/or drug abuse
- patient with unrealistic esthetic expectations
- any other conditions that contraindicate dental implant therapy.

Each enrolled patient completed an OHIP-49 questionnaire at baseline. All patients with a terminal maxillary dentition (Figure 2.1a) were edentulated and allowed to heal for 3 months in an immediate denture. The

remaining edentulous patients (Figure 2.1b and c) underwent fabrication of a new maxillary removable complete denture to optimize esthetics and function and aid in treatment planning for the future fixed implant-supported prosthesis. A Cone Beam Computed Tomography (CBCT) volume (Sirona Orthophos XG 3D Dental CT Scanner, New York, NY) and implant planning software (SimplantPro version 15, Materialise Dental, Waltham, MA) was used to plan implant sites.



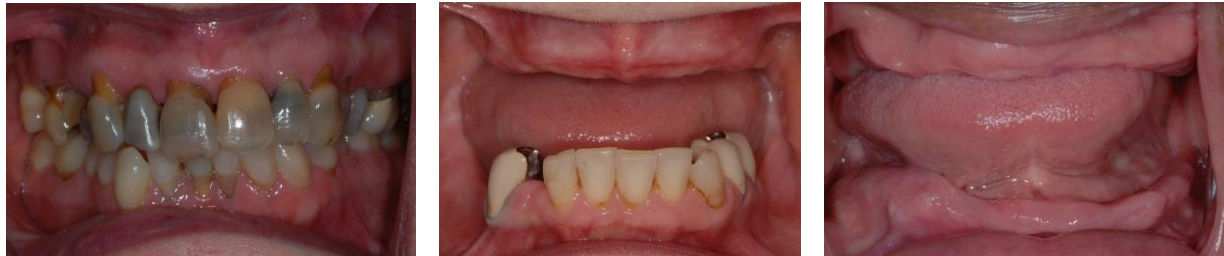

Figure 2.1a-c. Examples of baseline dentition for included patients: (a) natural teeth with terminal dentition in the maxilla, (b) existing maxillary edentulous condition opposing at least 5 natural teeth, (c) existing maxillary and mandibular edentulism.

Four AstraTech Osseospeed™TX implants (Dentsply, Waltham, MA) were placed by standard protocol in planned locations of the maxilla. Incisions were sutured and implants were completely covered for at least 12 weeks of submucosal healing. Postoperatively, the denture was relined with soft tissue conditioner (Coe-comfort, GC America, Alsip, IL), and the patient was seen for two-week follow-up to assess healing.

Following healing, second-stage surgery was conducted under local anesthesia, implants were evaluated for stability, and the appropriate AstraTech UniAbutment or Angled Abutment (Dentsply, Waltham, MA) was selected and torqued to 20 Ncm. An abutment-level impression was made for fabrication of the master cast, and a mock-up of the final tooth set-up on the master cast was sent to the dental laboratory for digital design of the final prosthesis. A milled resin try-in prosthesis was fabricated, tried in, and adjusted for optimal phonetics, esthetics, and function. This milled resin was returned to the dental laboratory for final fabrication of the monolithic zirconia prosthesis (Microdental, Morrisville, NC or ZirkonZahn GMBH, Gais, Italy).

The definitive prosthesis (Figure 2.2a and b) was evaluated for fit and then delivered to the patient. A hard acrylic occlusal guard was fabricated (Great Lakes Orthodontics, Tonawanda, NY) and fitted to the patient at a follow-up appointment 2-4 weeks after delivery. At this time, the follow-up OHIP-49 questionnaire was administered and patients were asked to answer the items based on their current dental status. A 12-, 24-, and 60-

month examination and radiographic follow-up after prosthesis delivery will be completed to evaluate implant and prosthesis survival, complications and patient quality of life.



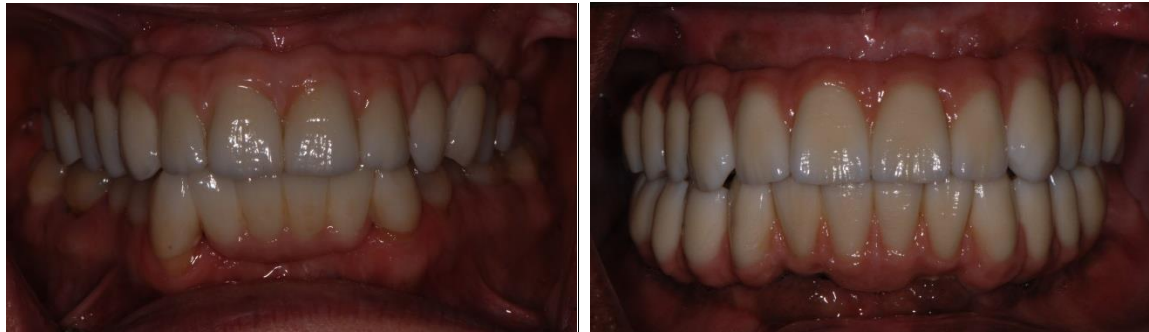

Figure 2.2a and b. Examples of maxillary single arch (a) and dual arch (b) monolithic zirconia implant-supported fixed dentures.

Two methods were used for OHIP-49 scoring: the severity score was calculated as the sum total of responses on an ordinal scale (0-4) for the 49 items. The response “very often” was scored as 4 and “never” was scored as 0, meaning that severity scores range from 0-196 with “0” considered ideal. The extent score was a count of the number of items to which the response “very often” or “fairly often” was given (range 0-49). In addition, items were scored according to functional domain to attempt to identify which parameters of OHR-QoL were most important at baseline and post-treatment. Statistical analysis of OHIP-49 data was carried out using IBM SPSS Statistics for Windows, Version 22.0 (IBM Corp, Armonk, NY). No correction for multiple tests was used as the baseline and post-treatment observations were generally one year apart. Because of the small sample size and highly variable responses, normality in OHIP-49 scores could not be assumed and nonparametric tests were applied when assessing for differences in median OHIP-49 severity and extent scores at the two time points and between demographic groups. Univariate ANOVA was applied, however, when examining variance in the *change* in severity and extent scores at baseline and post-treatment. Significance level was set at 0.05.

RESULTS

Sixty-five patients who were edentulous or had terminal dentition in the maxilla were screened. Twenty patients were enrolled: fifteen (75%) were edentulous in the maxilla at baseline, the remaining five had terminal dentition. Only three patients with terminal dentition had more than 5 teeth in the maxilla. Two of the five

patients who were edentulated had severe (>5mm) periodontal attachment loss around most remaining teeth.

Eleven patients (55%) had been edentulated more than 2 years prior to enrollment.

The study sample (Table 2.1) can be further described as mostly white (70%), non-smoking (80%), and non-diabetic (85%). Twelve patients were female. In addition, nine patients had an existing or planned four-implant supported mandibular prosthesis made of monolithic zirconia. The remaining cohort had either entirely natural dentition (n=4), or some combination of implant restorations and natural dentition (n=7).

Table 2.1 Demographic data for the study population.

Demographic variable (n=20)	N	Percent
<i>Age (mean=57.8, σ = 11.9)</i>		
Under 50	4	20.0%
50-65	11	55.0%
>65	5	25.0%
<i>Gender</i>		
Female	12	60.0%
Male	8	40.0%
<i>Race</i>		
White	14	70.0%
Black	5	25.0%
Hispanic	1	5.0%
<i>Maxillary dentition at baseline</i>		
Edentulous	15	75.0%
Terminal (≤ 5 teeth)	2	10.0%
Terminal (> 5 teeth)	3	15.0%
<i>Time since maxillary edentulation</i>		
Within last 2 years	9	45.0%
>2 years ago	11	55.0%
<i>Mandibular dental status</i>		
Edentulous	9	45.0%
Dentate	11	55.0%
<i>Smoker (<10 cigarettes/day)</i>		
Nonsmoker	16	80.0%
Smoker	4	20.0%
<i>Diabetic (controlled, A1c<6.5)</i>		
No	18	90.0%
Yes	2	10.0%

Twenty patients underwent implant therapy in healed ridges using a two-stage approach (total AstraTech Osseospeed TX implants placed: 85). Almost all (94.1%) of implants were placed in native bone; 5 implants were

placed in two patients with previously-augmented sinus grafts with at least 6 months of healing prior to placement. Two early implant failures (2.4%) were discovered at the time of second-stage surgery or shortly thereafter (at the time of final impression). In another patient, implant malposition due to limited bone volume prevented its incorporation into the prosthetic design and the implant was buried. Therefore, 82 implants were loaded with fixed, full-arch prostheses. Most implants (87.8%) were loaded prior to final fabrication of monolithic zirconia restoration with an acrylic conversion or interim prosthesis. To date, average time since implant loading is 9.1 months (range 1.2-14 months); average time since definitive prosthesis delivery is 3.5 months (range 0.9-7.8 months).

At baseline, the median OHIP-49 severity score was 59 (range: 5-161), and median extent score was 9 (range: 0-38). The median post-treatment severity score was 8 (range: 0-29), median post-treatment extent score was 0 (range: 0-4). Related-samples Wilcoxon signed rank test demonstrated significant differences between baseline and post-treatment OHIP-49 severity and extent scores ($p=0.001$ for both cases, 2-sided test).

Five variables were assessed for differences in severity and extent scores: age group (under 50, 50-65, over 65), gender, edentulous vs. terminal dentition at baseline, time since maxillary edentulation (within last 2 years), and mandibular dental status (Tables 2.2 and 2.3). No statistically significant differences in OHIP-49 severity or extent scores at baseline or post-treatment between groups separated by age group (independent samples Kruskal-Wallis test), gender, edentulous/terminal dentition, or time since edentulation (independent-samples Mann-Whitney U test). At baseline, patients edentulous in the maxilla opposing natural dentition had significantly higher OHIP-49 severity and extent scores when compared to those who had either existing or planned mandibular full-arch implant-supported fixed dentures (independent-samples Mann-Whitney U test). However, there was no significant difference post-treatment between the single-arch and dual-arch cases in terms of OHIP-49 severity or extent.

Table 2.2. Baseline OHIP-49 severity and extent scores, by descriptive group.

		N	Median OHIP-49 severity score	p-value ^a	Median OHIP-49 extent score	p-value ^a
<i>Age</i>						
	under 50	4	83.5 (12-161)	0.747 ^b	15.0 (3-38)	0.486 ^b
	50-65	11	60 (5-132)		10 (0-28)	
	>65	5	58 (11-86)		5 (0-13)	
<i>Gender</i>						
	female	12	69.5 (5-161)	0.057 ^c	11.5 (0-38)	0.082 ^c
	male	8	48.5 (11-86)		4 (0-13)	
<i>Maxillary dentition at baseline</i>						
	Edentulous	15	58 (5-161)	0.866 ^c	8 (0-38)	0.553 ^c
	Terminal dentition	5	60 (50-114)		10 (5-25)	
<i>Time since maxillary edentulation</i>						
	Within last 2 years	9	53 (12-114)	0.331 ^c	8 (0-25)	0.776 ^c
	>2 years ago	11	77 (5-161)		10 (0-38)	
<i>Mandibular dental status</i>						
	Fixed prosthesis	9	53 (5-86)	0.046 ^c	5 (0-13)	0.046 ^c
	Dentate	11	77 (11-161)		13 (0-38)	

^aExact significance (2-sided test)

^bIndependent-Samples Kruskal-Wallis Test

^cIndependent-Samples Mann-Whitney U Test

Table 2.3. Post-treatment OHIP-49 severity and extent scores, by descriptive group.

		N	Median OHIP-49 severity score	p-value ^a	Median OHIP-49 extent score	p-value ^a
<i>Age</i>						
	under 50	4	15 (15-18)	0.347 ^b	0 (0-4)	0.521 ^b
	50-65	11	6 (0-24)		0 (0-2)	
	>65	5	4 (0-29)		0 (0-1)	
<i>Gender</i>						
	female	12	6 (0-29)	0.442 ^c	0 (0-4)	0.657 ^c
	male	8	13.5 (0-27)		0 (0-2)	
<i>Maxillary dentition at baseline</i>						
	Edentulous	15	8 (0-29)	0.530 ^c	0 (0-2)	0.665 ^c
	Terminal dentition	5	10.5 (5-22)		0 (0-4)	
<i>Time since maxillary edentulation</i>						
	Within last 2 years	9	16.5 (5-27)	0.020 ^c	0 (0-4)	0.177 ^c
	>2 years ago	11	3 (0-29)		0 (0-0)	
<i>Mandibular dental status</i>						
	Fixed prosthesis	9	7 (0-24)	0.778 ^c	0 (0-2)	0.0840 ^c
	Dentate	11	9 (0-29)		0 (0-4)	

^aExact significance (2-sided test)

^bIndependent-Samples Kruskal-Wallis Test

^cIndependent-Samples Mann-Whitney U Test

Participants who had been edentulated within the past 2 years had a significantly higher median OHIP-49 severity scores following treatment (Mann-Whitney U, $p=0.02$). There were no other significant differences between OHIP-49 severity and extent scores following treatment between the descriptive groups.

Data were further analyzed for differences in median OHIP-49 across the seven functional domains (Table 2.4 and 2.5). Generally, there were no differences between the descriptive groups at baseline and post-treatment for physical pain, physical disability, psychological disability, social disability, and handicap. However, women and those who had natural dentition in the lower arch had significantly higher scores (Mann-Whitney U, $p=0.02$ and 0.025 , respectively) for the domain Psychological Discomfort. Also, those who had natural dentition in the lower arch had significantly higher scores in the Functional Limitation domain when compared to those with lower implant-supported prostheses (Mann-Whitney U, $p=0.025$). Following treatment, for patients who had been edentulous in the maxilla for less than 2 years, post-treatment OHIP-49 was significantly higher across the Functional Limitation Mann-Whitney U, $p=0.002$ and Physical Disability (Mann-Whitney U, $p=0.02$) domains.

Finally, median change in OHIP-49 severity and score was found to be different for males (33, range=-6-86) and females (62, range=38-146; Mann-Whitney U, $p=0.031$), and median change in OHIP-49 extent score was different among those edentulous in one arch only (13, range=0-38) compared to those with upper and lower ISFDs (3, range -2-13; Mann-Whitney U, $p=0.038$). Univariate ANOVA (Table 2.6) found gender to be significant to explain the variance in OHIP-49 change from baseline to post-treatment for both scoring methods ($p=0.041$, $R^2=0.211$, and $p=0.048$, $R^2=0.200$), respectively. Additionally, post-treatment mandibular dental status was found to be explanatory for mean change in OHIP-49 extent score ($p=0.026$, $R^2=0.246$).

Table 2.4. Baseline OHIP-49 scores for domains with significant differences between descriptive groups.

		OHIP-49 Domain*				
		N	Functional Limitation (0-36)		Psychological discomfort (0-20)	
			Median	p-value ^a	Median	p-value ^a
<i>Age</i>						
	under 50	4	22.5 (4-33)	0.621 ^b	14(0-20)	0.758 ^b
	50-65	11	16 (3-31)		9 (0-20)	
	>65	5	11 (6-23)		11 (0-14)	
<i>Gender</i>						
	female	12	21.5 (3-33)	0.115 ^c	14.5 (0-20)	0.020 ^c
	male	8	14.5 (4-23)		5.5 (0-14)	
<i>Maxillary dentition at baseline</i>						
	Edentulous	15	16 (3-33)	0.800 ^c	11 (0-20)	0.735 ^c
	Terminal dentition	5	16 (13-29)		9 (8-20)	
<i>Time since maxillary edentulation</i>						
	Within last 2 years	9	16 (4-29)	0.456 ^c	8 (0-20)	0.230 ^c
	>2 years ago	11	22 (3-33)		14 (0-20)	
<i>Mandibular dental status</i>						
	Fixed prosthesis	9	16 (3-23)	0.025 ^c	8 (0-14)	0.025 ^c
	Dentate	11	22 (6-33)		15 (0-20)	

*For simplicity, only domains for which significant differences between groups were detected are shown.

^aExact significance (2-sided test)

^bIndependent-Samples Kruskal-Wallis Test

^cIndependent-Samples Mann-Whitney U Test

Table 2.5. Post-treatment OHIP-49 scores for domains with significant differences between descriptive groups.

		OHIP-49 Domain*				
		Functional Limitation (0-36)		Physical Disability (0-36)		
		N	Median	p-value ^a	Median	p-value ^a
<i>Age</i>						
	under 50	4	6 (5-6)	0.206 ^b	3 (2-7)	0.357 ^b
	50-65	11	3 (0-8)		1 (0-7)	
	>65	5	2 (0-10)		2 (0-1)	
<i>Gender</i>						
	female	12	3 (0-6)	0.272 ^c	2 (0-10)	0.351 ^c
	male	8	5 (0-10)		5 (0-7)	
<i>Maxillary dentition at baseline</i>						
	Edentulous	15	2 (0-10)	0.262 ^c	2 (0-10)	0.665 ^c
	Terminal dentition	5	5 (3-6)		2.5 (0-7)	
<i>Time since maxillary edentulation</i>						
	Within last 2 years	9	6 (3-10)	0.002 ^c	5 (0-7)	0.020 ^c
	>2 years ago	11	2 (0-5)		0 (0-10)	
<i>Mandibular dental status</i>						
	Fixed prosthesis	9	3 (0-8)	0.778 ^c	2 (0-7)	0.840 ^c
	Dentate	11	4 (0-10)		2 (0-10)	

*For simplicity, only domains for which significant differences between groups were detected are shown.

^aExact significance (2-sided test)

^bIndependent-Samples Kruskal-Wallis Test

^cIndependent-Samples Mann-Whitney U Test

Table 2.6. Univariate ANOVA for changes in OHIP-49 severity and extent scores among descriptive groups.

	N	Mean change in OHIP-49 severity score	p-value ^a	R- squared	Mean change OHIP-49 extent score	p- value ^a	R- squared
<i>Age</i>							
under 50	4	73.0	0.575	0.063	16.7	0.313	0.128
50-65	11	60.8			10.8		
>65	5	40.6			5.6		
<i>Gender</i>							
female	12	74.9	0.041	0.211	14.5	0.048	0.200
male	8	33.1			5.0		
<i>Maxillary dentition at baseline</i>							
Edentulous	15	58.2	1.000	0.000	10.7	0.981	0.000
Terminal dentition	5	58.2			10.8		
<i>Time since maxillary edentulation</i>							
Within last 2 years	9	42.2	0.163	0.105	8.1	0.340	0.051
>2 years ago	11	71.2			12.8		
<i>Mandibular dental status</i>							
Fixed prosthesis	9	37.8	0.069	0.172	5.0	0.026	0.246
Dentate	11	74.9			15.4		

^aExact significance (2-sided test)

DISCUSSION

In assessing the effectiveness of an oral health intervention, the OHIP-49 can be employed philosophically in a number of ways. It provides descriptive information on OHR-QoL among the study cohort in their current dental state. It can also be employed as means of measuring the impact of a treatment intervention by comparing pre-and post-treatment OHIP-49 scores (Awad et al 2000, Allen et al 2006, Erkapers et al 2011, Limmer et al 2014). Along with the primary objective of describing a novel treatment approach to the edentulous maxilla, this study sought to define, to some extent, a population for which this treatment approach may be most useful. This is based on the premise that a significant decrease in OHIP-49 severity and extent scores is indicative of improved oral-health related quality of life and, by extension, overall quality of life.

This study found that the median OHIP-49 severity score was 59 (range: 5-161) at baseline, and 8 (range: 0-29) post-treatment. The baseline and post-treatment medians were significantly different, and the median change in OHIP-49 score from baseline to post-treatment was 54 points (range: -6-194). This is certainly indicative of an overall increase in OHR-QoL across the study population, but what is perhaps more remarkable is the

heterogeneity in responses. While all but one patient showed a positive change in baseline and post-treatment OHIP-49 severity scores, it is interesting to assess which aspects of OHR-QoL changed significantly over the course of the study, and for which patients the change was most marked.

In the present study, the additive method was used to score the OHIP-49, wherein each item response was coded (0=never, through 4=very often) and the responses summed. This was chosen from among the three most common methods of scoring in the literature: additive, simple count, and weighted score. Simple count assigns a dichotomy to responses and sums the total number of items indicating disability/discomfort/limitation, etc. The weighted score is based on the Thurstone paired-comparison technique and assigns weights to items before summing them (five of the 49 items have a weight >2, with the balance weighted between 1.106-1.925). Allen and Locker (1997) found that additive and weighted scores are highly correlated and distinguish equally well between oral health status variables (edentulous/dentate, dry mouth, <20/≥20 teeth, self-rated oral health, perceived oral health need). The correlations of scores and ability of the simple count method to distinguish between groups were far lower. The authors further concluded that weighting did not substantially improve performance of the OHIP-49.

The extent score is another important aspect to OHR-QoL assessment. At baseline, the median extent score was 9 (range: 0-38), and median post-treatment extent score was 0 (range: 0-4). It is reassuring to the clinician that the study population experienced an overall, consistent decrease in number of OHIP-49 items to which “very often” and “fairly often” were considered responses and by the end of the study only four patients had extent scores greater than zero. This is indicative of the relatively low number of patients with significant OHR-QoL issues in the weeks post-treatment, and is probably to be somewhat expected in the 2 to 4 weeks following prosthesis delivery.

Because of the wide variation in OHIP-49 severity and extent scores, it is important to consider baseline and post-op severity scores as they relate to the five descriptive variables of interest, and not simply the population “delta” over the treatment period. Patients with significantly higher OHIP-49 severity and extent scores are considered to have worse OHR-QoL at the outset of treatment, and it is important to identify these patients. Our analysis indicated significantly higher OHIP-49 scores at baseline for patients edentulous only in the maxilla and having some combination of their own teeth (≥5) and implants restorations in the mandible.

Heterogeneity and the relatively small study sample make it difficult to speculate why this might be the case. When this baseline data was extended to functional domains, this same segment of patients had significantly higher scores for both Functional Limitation and Psychological Discomfort. Additionally, women had significantly higher scores for the domain Psychological Discomfort. This perhaps speaks to a greater treatment need among those edentulous in one arch only, and perhaps the psychological implications related to self-esteem and body image for women who are edentulous in the maxilla.

Post-treatment, however, these differences disappeared and new patterns emerged among the study cohort. Again, this second assessment was conducted 2-4 weeks following insertion of the definitive zirconia prosthesis, which is by most standards to be considered within the post-treatment adjustment period in terms of phonetics, esthetics and function. Following treatment, patients who had been edentulous in the maxilla for less than 2 years had a significantly higher median OHIP-49 severity scores. When separated by domain, post-treatment OHIP-49 was significantly higher for Functional Limitation and Physical Disability for these recently-edentulated patients. Logically, it is to be speculated that patients who had been edentulous for longer periods of time are likely better adapted to their disability.

Finally, by assessing the change between baseline and post-treatment OHIP-49 severity and extent scores, it can be speculated for whom this treatment modality may have the greatest impact on OHR-QoL. Females had greater median change in OHIP-49 severity scores and those edentulous in one arch only had a greater median change in extent scores. Variance in the change in OHIP-49 for both scoring methods was explained by gender, with an effect size of .211 and .200 for severity and extent scores, respectively. The effect size (R-squared) found for single vs. dual arch extent scores was 0.246. Cohen (1988) postulated that for the behavioral sciences, an effect size value of 0.2 should be considered small, 0.4 moderate, and 0.8 and above large. By this, the effect of gender and opposing arch dentition on change in OHIP-49 scores is to be considered small for this study. Still, these findings are not without significance and do indicate for whom this intervention may be most beneficial as measured by change in OHIP-49 severity and extent scores: women, and those edentulous in the maxilla with natural teeth in the lower arch. In all analyses of baseline, post-treatment, and change in OHIP-49 scores, there were no significant differences among age groups, and age was not a predictive factor for change in OHIP-49 score.

By pairing the OHIP-49 with some measure of patient satisfaction, or assessment of patient perception as to the benefit of treatment, the magnitude of change in OHIP-49 severity and extent score required for definitive improvement in OHR-QoL can be identified. This minimal important difference has been defined as the “the smallest difference in score in the domain of interest which patients perceive as beneficial and which would mandate, in the absence of troublesome side effects and excessive cost, a change in the patient's management” (Jaeschke et al 1989). John et al (2009) sought to determine the measured, quantitative change in OHIP-49 that is indicative of a tangible, definitive change in quality of life as assessed by 5-point global assessment: “to what degree did you experience a change in your overall oral health status comparing your situation before treatment was started with the present status?” The median change in severity score for the category “a little better,” was found to be 6 OHIP-49 units lower and for the category “a lot better” as 10 OHIP-49 units lower; for the category “a little worse” the median change was 11 points higher than baseline (though the sample was small). Clearly the median change in OHIP-49 severity scores found in this study are far larger and suggest that overall the study population experienced definite improvement in overall oral health.

Treatment experience and patient choice may certainly have bearing on OHIP scores, as Allen et al (2001b) noted significant improvement in edentulous patients who were treated according to their preferences. Since this was a one-arm study, all patients elected to the same treatment. Still, it is worth bearing in mind that perhaps the differences identified in patient-centered outcomes between descriptive treatment groups in indicative of treatment selection being variable among patients with the same condition. While we seek to optimize interventions for particular conditions (in this case, maxillary edentulism) and monitor patient-centered outcomes, it is certainly worthwhile to acknowledge a shift in paradigm from a single “ideal” treatment modality to identifying “for whom” a treatment may be most beneficial.

REFERENCES

- Allen PF, Thomason JM, Jepson NJ, Nohl F, Smith DG, Ellis J. A randomized controlled trial of implant-retained mandibular overdentures. *J Dent Res*. 2006 Jun;85(6):547-51.
- Allen PF, McMillan AS, Walshaw D. A patient-based assessment of implant-stabilized and conventional complete dentures. *J Prosthet Dent*. 2001 Feb;85(2):141-7.
- Allen PF, McMillan AS, Locker D. An assessment of sensitivity to change of the Oral Health Impact Profile in a clinical trial. *Community Dent Oral Epidemiol*. 2001 Jun;29(3):175-82.
- Allen PF, Locker D. Do item weights matter? An assessment using the oral health impact profile. *Community Dent Health*. 1997 Sep;14(3):133-8.
- Brennan M, Houston F, O'Sullivan M, O'Connell B. Patient satisfaction and oral health-related quality of life outcomes of implant overdentures and fixed complete dentures. *Int J Oral Maxillofac Implants*. 2010 Jul-Aug;25(4):791-800.
- Cohen, J. Statistical Power Analysis for the Behavioral Sciences (2nd Edition). Routledge: 1988.
- Cooper, LF. The Current and Future Treatment of Edentulism. *Journal of Prosthodontics* 2009 18: 116–122.
- de Souza RF, Ahmadi M, Ribeiro AB, Emami E. Focusing on outcomes and methods in removable prosthodontics trials: a systematic review. *Clin Oral Implants Res*. 2013 Sep 8
- Dierens M, Collaert B, Deschepper E, Browaeys H, Klinge B, De Bruyn H. Patient-centered outcome of immediately loaded implants in the rehabilitation of fully edentulous jaws. *Clin Oral Implants Res*. 2009 Oct;20(10):1070-7. Epub 2009 Aug 30.
- Douglass CW, Shih A, Ostry L. Will there be a need for complete dentures in the United States in 2020? *J Prosthet Dent*. 2002 Jan;87(1):5-8.
- Erkapers M, Ekstrand K, Baer RA, Toljanic JA, Thor A. Patient satisfaction following dental implant treatment with immediate loading in the edentulous atrophic maxilla. *Int J Oral Maxillofac Implants*. 2011 Mar-Apr;26(2):356-64
- Heydecke G, Boudrias P, Awad MA, De Albuquerque RF, Lund JP, Feine JS. Within-subject comparisons of maxillary fixed and removable implant prostheses: Patient satisfaction and choice of prosthesis. *Clin Oral Implants Res*. 2003 Feb;14(1):125-30.
- Jaeschke R, Singer J, Guyatt GH: Measurement of health status. Ascertaining the minimal clinically important difference. *Control Clin Trials* 1989;10:407-415
- John MT, Reissmann DR, Szentpétery A, Steele J. An approach to define clinical significance in prosthodontics. *J Prosthodont*. 2009 Jul;18(5):455-60.
- Locker D. Measuring oral health: a conceptual framework. *Community Dent Health*. 1988 Mar;5(1):3-18.
- Roumanas ED. The Social Solution—Denture Esthetics, Phonetics, and Function. *Journal of Prosthodontics*, 2009 18: 112–115.

Slade GD, Spencer AJ. Development and evaluation of the Oral Health Impact Profile. *Community Dent Health*. 1994 Mar;11(1):3-11.