

Case Report

Gall bladder perforation: A rare complication of a common disease

Himansu Roy*, Soma Sarkar **, Purbarun Chakraborty ***, Manideepa SenGupta ****, Dipankar Sarkar*****

*Associate Professor, Deptt. of Surgery, Medical College & Hospital, Kolkata, West Bengal, India

Assistant Professor, ** Prof. & Head, Deptt. of Microbiology, Medical College & Hospital, Kolkata, West Bengal, India.

***Assistant Professor, Deptt. of Surgery, Midnapore Medical College & Hospital, West Bengal, India

*****Head, Deptt. of Critical care medicine, Columbia Asia Hospital, Salt-lake, Kolkata, West Bengal, India

DOI: 10.5455/jrmds.20153213

ABSTRACT

Perforation of the gall bladder is rare in acalculous cholecystitis, more so following infection with *Salmonella typhi*. This is a case report of a 55 year old lady who presented with fever for 3 weeks duration with sudden severe generalized pain abdomen associated with bilious vomiting for 2days. The patient was investigated and in view of signs of generalized peritonitis, exploratory laparotomy was done. Operative finding was gallbladder perforation and she underwent cholecystectomy. Post operative period was uneventful and the patient was discharged on 10th post operative day.

Key words: gallbladder, perforation, peritonitis, typhoid

INTRODUCTION

Gallbladder perforation (GBP) is a relatively rare complication that can occur in a number of situations but usually from acute cholecystitis which carries a relatively high mortality rate [1]. Acute cholecystitis and perforation of gall bladder are rare and dreaded complications of typhoid fever [2]. Surgical complications of typhoid more commonly involve the gut than the gallbladder and occur more frequently than with parathyroid fever [3]. This is a report of a case of biliary peritonitis due to gallbladder perforation as a complication of typhoid fever managed successfully by cholecystectomy and antibiotic therapy.

CASE REPORT

A 55 yrs old non-diabetic, hypertensive lady was admitted in our hospital complaining of pain in upper abdomen for last 2 days along with nausea & bilious vomiting for the same duration. Pain was acute in onset, aching and continuous in nature, gradually spread all over the abdomen and back, was aggravated by body movements and relieved partially on lying down in right lateral position. She had fever for last 3 weeks. She had no history of drug abuse, alcoholism, and jaundice and no history suggestive of cholangitis in the past.

On examination the patient had mild pallor, tachycardia, tachypnoea. Abdominal examination showed mild distension of abdomen with tenderness over right hypochondrium, right epigastrium and right lumbar region with overlying

Figure 1: An erect abdominal radiograph revealed multiple air-fluid levels



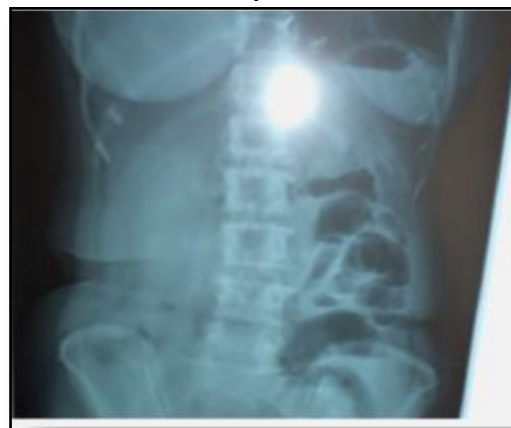

Figure 2: CECT scan of the abdomen showing ascitis, omental thickening, few adhered gut loops at lower abdomen



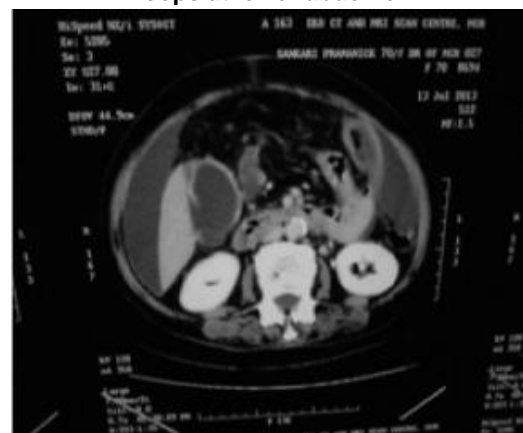

Figure 3: Perforated gall bladder removed after operation



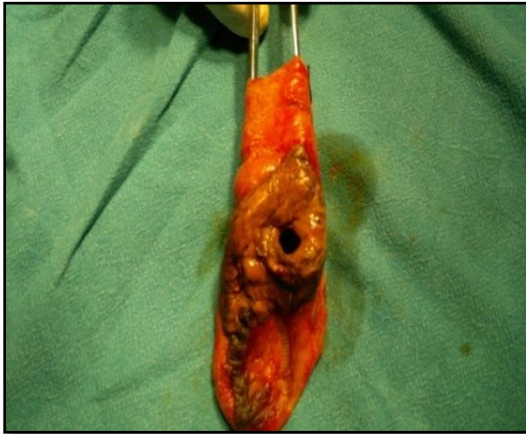

muscle guarding. Leucocyte count was markedly raised (16,700/cu mm; neutrophil 86%), CRP 100 mg/L with normal renal and liver function tests. An erect abdominal radiograph revealed multiple air-fluid levels (Figure 1). A contrast enhanced computerized tomography scan of the abdomen (Figure 2) suggested ascitis, omental thickening, right pleural effusion, few adhered gut loops at lower abdomen. There was no calculus either in the gall bladder or in the common bile duct. Exploratory laparotomy was done and there was 2.5 litres of bilious peritoneal collection. Full evaluation of the gut and other viscera was done to find out the site of perforation. GB perforation was revealed (Figure 3) and cholecystectomy was performed. Abdomen was closed with drain after peritoneal lavage. Post operative period was uneventful except mild serous discharge from wound. Oral feed was given from 2nd post operative day. Drain was removed on 6th post operative day. Intravenous antibiotic (third generation cephalosporin) was given for 7 days followed by oral cephalosporin for another 7 days. Widal test was available which was strongly positive for *S. typhi* O (1:160) and H (1:320). But blood and bile couldn't grow any organism in culture.

Histopathology of the gall bladder revealed focal ulceration with areas of hemorrhagic necrosis along with acute inflammatory infiltration. Patient was discharged on 10th post operative day.

DISCUSSION

Only 5-10% of the patients with acute cholecystitis are associated with acalculous cholecystitis with mortality rate ranging from 6% -67 % [4]. GBP occurs in 2-11% of acute cholecystitis patients [5, 6]. Typhoid complicated by cholecystitis has a reported incidence of 2.8% with 1.7% being acalculous [7]. Peritonitis due to gall bladder

perforation is associated with high mortality rate of 39.1% [8].

Perforations of the gallbladder usually occurs in the presence of gall-stone disease, gallbladder malignancies, risk factors e.g. atherosclerosis, diabetes mellitus, congenital anomalies of the biliary system, gallbladder infections, and pancreatitis [5]. Non-obstructive cholecystitis is unlikely to result in a perforation. Intense inflammation coupled with infection with more virulent organism and existence of an immunocompromised state like patients with organ transplantation lead to thrombosis of the blood vessels. This in turn causes transmural necrosis and perforation [9]. Niemeier (1934) classified gallbladder perforations: generalized peritonitis as acute or type I; pericholecystic abscess and localized peritonitis as subacute or type II and cholecystoenteric fistula as chronic or type III [10]. Fundus, followed by the body, is the most distal part with regards to blood supply and therefore this makes it the most common site for perforation [4][11].

CONCLUSION

Due to high mortality, timely diagnosis and management of perforated gall bladder is highly crucial. The diagnosis of gallbladder perforation requires high index of suspicion, often it is a peroperative diagnosis. Limited success of ultrasonography & CT in detecting GB perforation (GBP) and poor guidance of clinical features requires a strong clinical suspicion about GB perforation. Early surgical intervention decreases the mortality with good outcome.

REFERENCES

1. Shukla RM, Roy D, Mukherjee PP, Saha K, Mukhopadhyay B, Mandal KC et al. Spontaneous gall bladder perforation: a rare condition in the differential diagnosis of acute abdomen in children. *Journal of Pediatric Surgery* 2011; 46(1): 241-3
2. Jaramillo Samaniego JG. Acalculous acute cholecystitis during the course of typhoid fever in children. *Rev Gastroenterol Peru* 2001; 21:36-41.
3. Memon AA. Perforated gallbladder: A case report. *J Surg Pak* 2001; 6:37-8.
4. Alvi AR, Ajmal S, Saleem T. Acute free perforation of gall bladder encountered at initial presentation in a 51 years old man: A case report. *Cases J* 2009;2: 166.
5. Khan SA, Gulfam AW, Arshad Z, Hameed K, Shoaib M. Gall bladder perforation: A rare complication of Acute Cholecystitis. *J Pak Med Assoc* 2010;60:228-9.

6. Derici H, Kara C, Bozdogan AD, Nazli O, Tansug T, Akca E. Diagnosis and treatment of gallbladder perforation. *World J Gastroenterol* 2006;12:7832-6
7. Bhandari RS, Luitel BR, Lakhey PJ, Singh KP: Gall bladder complications of typhoid. *Journal of Institute of Medicine*, 2009;13(2): 44-7.
8. Essenhigh DM: Perforation of the gall-bladder. *British Journal of Surgery*, 1968;55(3):175-178.
9. Kamble AT, Sarda DK, Chaudary N, Hatwar S; Gall bladder perforation in typhoid fever. *Journal of Indian Association of Pediatric Surgery*, 2003; 8: 249-50.
10. Niemeier OW: Acute free perforation of the Gall-Bladder. *Annals of Surgery*, 1934;99(6):922-4.
11. Roslyn JJ, Bussutil RW. Perforation of the gallbladder: A frequently mismanaged condition. *Am J Surg* 1979;137:307-12

Corresponding Author:

Dr. Soma Sarkar
Assistant Professor
Department of Microbiology,
Medical College & Hospital,
88 College Street,
Kolkata 700073, West Bengal, India
E-mail: drdssarkar@gmail.com

Date of Submission: 27/03/2015

Date of Acceptance: 06/04/2015

How to cite this article : Roy H, Sarkar S, Chakraborty P, SenGupta M, Sarkar D. Gall bladder perforation : A rare complication of a common disease. *J Res Med Den Sci* 2015;3(2):152-4.

Source of Support : None

Conflict of Interest : None declared