



Tehran University of Medical
Sciences Publication
<http://tums.ac.ir>

Iran J Parasitol

Open access Journal at
<http://ijpa.tums.ac.ir>



Iranian Society of Parasitology
<http://isp.tums.ac.ir>

Case Report

Toxoplasmic Encephalitis in an AIDS Patient with Normal CD4 Count: A Case Report

Eissa SOLEYMANI¹, *Farhang BABAMAHOODI², Lotfollah DAVOODI², Amirkeivan MAROFI², Peyman NOOSHIRVANPOUR³

1. Student Research Committee, Razi Teaching Hospital, Mazandaran University of Medical Sciences, Sari, Iran
2. Antimicrobial Resistance Research Center, Mazandaran University of Medical Sciences, Sari, Iran
3. Dept. of Pathology, Management of Social Security Mazandaran Province, Qaemshahr, Iran

Received 15 May 2017

Accepted 25 Sep 2017

Keywords:

Toxoplasma gondii,
HIV,
Toxoplasmic encephalitis,
Ring enhancement lesion

***Correspondence Email:**

fbaba1328@gmail.com

Abstract

Toxoplasmic encephalitis is a common presentation of *Toxoplasma gondii* infection of the central nervous system in the late stage in AIDS patients. A 40 yr old female patient was admitted to Razi Hospital of Qaemshahr City in north of Iran, in Nov 2015, with complaint of headache, blurring of vision, dysarthria and acute left-side hemiplegia and right-side ptosis. Magnetic Resonance Imaging (MRI) was performed with intravenous contrast that showed a ring enhancement lesion in the right basal ganglia showing toxoplasmic encephalitis. Anti-*Toxoplasma* IgG was positive. HIV antibody test was positive, as well. She was treated successfully with antiparasitic and Anti-HIV drugs and eventually was discharged from hospital. *T. gondii* infection is commonly detected by serologic tests. Even if in this patient, brain imaging is essential for suitable diagnosis and supervision, its results are not pathognomonic.

Introduction

Toxoplasmic encephalitis (TE) is caused by reactivation of latent infection by the protozoan *Toxoplasma gondii* because of progressive loss of cellular immunity. Approximately 90% of patients with TE have CD4+ T-Lymphocyte count

less than 200 cells/mm³ and 75% have CD4+ T-Lymphocyte count less than 100 cells/mm³ at the time of clinical appearance. The most general signs contain fever, confusion, headache, and lethargy. Seizures develop in up to 30% of patients. 70% have focal neurologic

symptom such as ataxia, sensory deficits, and hemiparesis (1).

HIV effects on the brain can be evident at any level of immune function but might develop more obviously through disease development such as toxoplasmosis. HIV infection is considered in some particular clinical syndromes, laboratory abnormalities and undesired responses to remedial interventions. Cognitive deficiency is quite common and without treatment, a large portion of patients with HIV infection would develop a clinical brain disorder. Space-occupying lesions in the brain are common in advanced the most stage of HIV. Especially primary brain lymphoma and brain abscess are due to reactivation of *T. gondii* (2).

The most finding neuro pathology in brain of TE is multifocal necrotizing encephalitis that progresses to parenchymal abscesses and surrounding inflammation (3). In every high-income settings with high seroprevalence, in the absence of prophylaxis, 30% to 40% of patients with AIDS will progress TE (4). Similarly to most CNS diseases in AIDS patient, diagnosis of TE is often difficult. In clinical practice treatment of TE, generally begins upon presumption based on clinical and radio-

logical features as well as response to treatment (5). About 75% of patients with TE have CD4 count less than 100 cells/mm³ (1) such as report that patient had very low CD4 count (27 cells/ mm³) (6). Here, we present a case of a female Iranian with HIV/AIDS and normal CD4+ count (500 cells/ mm³) who had TE.

Case report

A 40-yr-old female patient was admitted to of Razi Hospital of Qaemshahr City in north of Iran in Nov 2015 with complaint of headache, blurring of vision, dysarthria and acute left-side hemiplegia and right-sided ptosis. Three weeks ago, she had gone to another hospital that after checking she was diagnosed with brain abscess. Magnetic Resonance Imaging (MRI) with intravenous contrast was performed and showed a ring enhancement lesion in the right basal ganglia (Fig.1). Despite the performed MRI and diagnosis of TE, biopsy of brain was done and the biopsy sample sent to pathologist. In pathology slide, tachyzoite of *T. gondii* was seen. Observations of tachyzoites show reactivation of parasites considered as indicator of TE (Fig. 2).

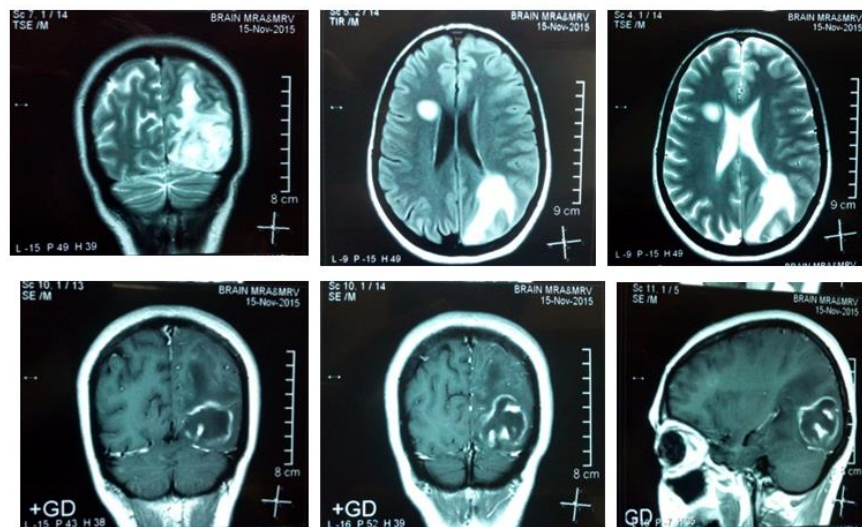

Fig. 1: The T₁-weighted MRI after gadolinium injection shows multiple rings enhancement lesions with surrounding edema in right temporal left parietal lobe of brain a patient with toxoplasmic encephalitis

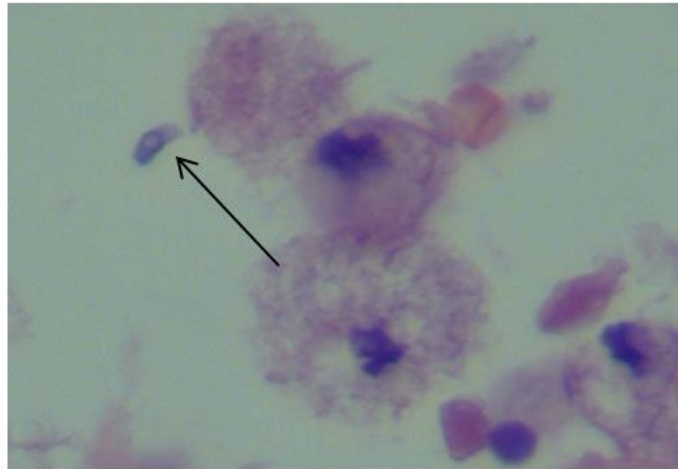

Fig. 2: Tachyzoite in brain section smear (H&E stain, x 400) (Original)

In lab data Anti *Toxoplasma* IgG was positive (other laboratory tests in the below table have been brought) (Table 1). HIV antibody test was requested which revealed positive by ELISA method that Western blot method confirmed it. Her husband was an addict and died a few years ago. Toxoplasmosis treatment was done with pyrimethamine, sulfadiazine, folinic acid, and dexamethasone for six weeks that decreased Anti *Toxoplasma* IgG significantly. Moreover, triple therapy of Anti-HIV drugs (Tenofovir, emtricitabine, and efavirenz) was performed. She was discharged from hospital in relatively good condition. For follow up of this patient, imaging of brain was done in which ring enhancement lesion was eliminated.

Discussion

We present a case of TE in HIV infected patient in Iran through the count of CD4+ in this patient was normal. Her husband was an addict and probably before dying had transmitted HIV virus to her with sexual transmission. Clinical and paraclinical data confirmed reactivation of *T. gondii* in her brain. She lived in southwest of Iran and migrated to rural area of north of Iran and probably infected with this parasite several years ago. This infection has been as latent toxoplasmosis infection that

appears as encephalitis. Typically in Iran, infection of *T. gondii* was occurred by polluted water and soil since in their eating habits undercooked or raw meat is not used nutritional habits (7). North of Iran is endemic to toxoplasmosis and maximum infection level has been reported from there because it has a moderate temperature and high moisture suitable for *T. gondii* (7-9).

TE in AIDS patients with normal CD4 count is rare. Many studies have reported a strong relationship between CD4 cell counts of less than 100/mm³ and the development of TE (10). We found many papers about TE in AIDS patients with normal CD4 count. TE that CD4 was less than 100 cells/ μ l (6, 11, 12). In Cameroon, head CT scan findings, clinical presentation, fatality rate, and median CD4 counts of 97 HIV positive patients caused to TE show that middle CD4 cell counts was 68/mm³ (13). TE is more common in the advanced stage of HIV disease when CD4 count is low (10) while CD4 count of our patient was sufficient. Occurrence of TE among HIV infected patients were determined 14.4% and states of severe immune deficiency with TE infection reveals latent infection of *Toxoplasma gondii* and normally described in ring enhancement lesion found in 81.4% of patients (13).

Table 1: Laboratory Results of a HIV patient with toxoplasma encephalitis

<i>Tests</i>	<i>Results</i>	<i>Unit</i>	<i>Reference value</i>
White Blood Cell	7.9×10 ³	mm ³	4-11×10 ³
Red Blood Cell	4.26×10 ⁶	mm ³	4.2-5.6×10 ⁶
Haemoglobin	12.4	(g/dl)	11-17
Platelets per mm ³	256×10 ³	mm ³	150– 450×10 ³
White cell count Differentials (%)			
Neutrophils	74	(%)	40-80
Lymphocytes	18	(%)	20–40
Eosinophils	7	(%)	1-6
Monocyte	1	(%)	2-10
Erythrocyte sedimentation rate(ESR)	43(High)	(mm/h)	12 – 32
Fasting blood sugar	96	(mg/dl)	70 – 105
Urea	45	(mg/dl)	12-45
Creatinine	0.8	(mg/dl)	0.5-1.3
Lactate dehydrogenase(LDH)	262	IU/I	125-450
Serum Albumin	4.2	g/dl	3.5-5
S.G.O.T	17	IU/I	5-40
S.G.P.T	16	IU/I	5-40
A.PHOSPHATASE(ALP)	158	U/I	64-306
<i>Toxoplasma</i> Ab IgG	82(High)	IU/ml	Negative:<7.2 Equivocal:7.2-8.8 Positive:>8.8
<i>Toxoplasma</i> Ab IgM	< 3	Au/ml	Negative:<6 Equivocal:6-8 Positive:>8
HIV screen (Elisa)	Positive	-	Negative
H.B.S Ag (Elisa)	-	-	Negative
H.C.V Ab (Elisa)	Negative	-	Negative
CD4	500	(%)	500-1500 cells/mm ³
HIV *	Positive	-	Negative

*was confirmed by Western blot method

While the attendance of several ring enhancement lesions with surrounding swelling and a positive serology is extremely indicator of TE, other current central brain lesions in

HIV-infected patients must be considered and these contain progressive multifocal leukoencephalopathy, tuberculosis and primary CNS lymphoma (14).

TE is a common cause of morbidity and mortality among severely immune compromised HIV infected patients. A definitive diagnosis of TE is still difficult in most centers. The fatality rate of TE was 29.9%, 31.6% and 23% in HIV infected patients, respectively (13, 15, 16). Because case fatality rate of TE is high; therefore primary prophylaxis with adequate compliance must be instituted between patients with severe immune incrossation as well as early initiation of antiretroviral therapy in HIV infected patients to avoid severe immune defect especially in endemic area such as north of Iran (17).

Conclusion

T. gondii infection is commonly detected by serologic tests but in TE brain imaging is essential for suitable diagnosis and supervision. Clinical response to treatment usually is good and rapid but has delayed radiology response.

Acknowledgements

The authors would like to appreciate financial support by Researches Committee of Mazandaran University of Medical Sciences (project number: 348).

Conflict of interest

The authors declare that there is no conflict of interest.

References

1. Omar K, Siddiqi and Igor J, Koralnik. Neurologic diseases caused by Human immunodeficiency virus type 1 and opportunistic infections. In: Bennett JE, Dolin R, Blaser MJ: Mandell, Douglas, and Bennett's principles and practice of infectious diseases, 8th ed, Vol 2, New York: Elsevier Saunders; 2015. Chapter 127; P.1578.
2. Rogers G, Anne M, Alan B. Signs and symptoms of chronic HIV disease. HIV, viral hepatitis and STIs. 2008;63-70.
3. Mamidi A, DeSimone JA, Pomerantz RJ. Central nervous system infections in individuals with HIV-1 infection. J Neurovirol. 2002;8(3):158-67.
4. Leport C, Ambroise-Thomas P, Bazin C et al. Risk factors of the occurrence of cerebral toxoplasmosis in patients with HIV infection. Definition of indications of primary prevention. Proposals of the toxoplasmosis and other protozoan infections group. Coordinated action N. 5-1996. Presse Med. 1996; 25(11):519-20.
5. Cohen BA. Neurologic manifestations of toxoplasmosis in AIDS. Semin Neurol. 1999; 19(2):201-11.
6. George SM, Malik AK, Al Hilli F. Cerebral toxoplasmosis in an HIV positive patient: a case report and review of pathogenesis and laboratory diagnosis. Bahrain Med Bull. 2009;31(2):1-5.
7. Assmar M, Amirkhani A, Piazak N, Hovanesian A, Kooloobandi A, Etessami R. Toxoplasmosis in Iran. Résultats d'une étude séroépidémiologique. Bull Soc Pathol Exot. 1997;90(1):19-21.
8. Gharavi M, Rahnema N, Jahani M. Seroepidemiological survey of *Toxoplasma* infections of mentally retarded children. Iran J Public Health. 2005;34(1):19-22.
9. Ertug S, Okyay P, Turkmen M, Yuksel H. Seroprevalence and risk factors for *Toxoplasma* infection among pregnant women in Aydin province, Turkey. BMC Public Health. 2005;5:66.
10. Nascimento LV, Stollar F, Tavares LB, Cavasini CE, Maia IL, Cordeiro JA, Ferreira MU. Risk factors for toxoplasmic encephalitis in HIV-infected patients: a case-control study in Brazil. Ann Trop Med Parasitol. 2001; 95(6):587-93.
11. Baratloo A, Hashemi B, Rouhipour A, Haroutunian P, Mahdlou M. Review of Toxoplasmic Encephalitis in HIV Infection; a Case Study. Arch Neurosci. 2015;2(2).
12. Emeka EU, Ogunrin AO, Olubunmi A. Cerebellar toxoplasmosis in HIV/AIDS: a case report. West Afr J Med. 2010; 29(2):123-6.

13. Luma HN, Tchaleu BC, Mapoure YN, Temfack E, Doualla MS, Halle MP, Joko HA, Koulla-Shiro S. *Toxoplasma* encephalitis in HIV/AIDS patients admitted to the Douala general hospital between 2004 and 2009: a cross sectional study. BMC Res Notes. 2013;(12):6:146.
14. Skiest DJ. Focal neurological disease in patients with acquired immunodeficiency syndrome. Clinical infectious diseases. Clin Infect Dis. 2002;34(1):103-15.
15. Nissapatorn V, Lee C, Quek KF, Leong CL, Mahmud R, Abdullah KA. Toxoplasmosis in HIV/AIDS patients: a current situation. Jpn J Infect Dis. 2004;57(4):160-5.
16. Antinori A, Larussa D, Cingolani A et al. Prevalence, associated factors, and prognostic determinants of AIDS-related toxoplasmic encephalitis in the era of advanced highly active antiretroviral therapy. Clin Infect Dis. 2004; 39(11):1681-91.
17. Babatunde O, Ojo OJ, Atoyebi OA, Ekpo DS, Ogundana AO, Olaniyan TO, Owoade JA. Seven year review of retention in HIV care and treatment in federal medical centre Ido-Ekiti. Pan Afr Med J. 2015; 22:139.