# Acute phenibut withdrawal: A comprehensive literature review and illustrative case report

Matthew I. Hardman, Juraj Sprung, Toby N. Weingarten\*

Department of Anesthesiology and Perioperative Medicine, Mayo Clinic, Rochester, MN, USA

# ABSTRACT

Phenibut is a glutamic acid derivative with activity on the  $\gamma$ -aminobutyric acid (GABA)B, A, and B-phenethylamine receptors. It is prescribed in former Communist Bloc countries for anxiolysis and related psychiatric disorders. It can be easily obtained in Western countries and is thought to have abuse potential. Abrupt discontinuation has been reported to precipitate an abstinence syndrome. A review of the literature identified 22 reported cases, many of which were notable for severe psychomotor agitation and requirements for aggressive pharmacologic treatment. Neurologic and autonomic signs and symptoms may mimic serotonin or neuroleptic malignant syndrome. Patients were typically younger and had coexisting substance abuse disorders to other drugs. Also presented is a case of a 23-year-old male with an acute phenibut abstinence syndrome. This patient exhibited severe psychomotor agitation requiring physical restraints, dexmedetomidine, lorazepam, haloperidol, diphenhydramine, cyproheptadine, melatonin, olanzapine, and baclofen for symptom control.

 KEY WORDS: Phenibut; abstinence syndrome; psychomotor agitation; serotonin syndrome; neuroleptic malignant syndrome; GABA

 DOI: https://doi.org/10.17305/bjbms.2018.4008
 Bosn J Basic Med Sci. 2019;19(2):125-129. © 2019 ABMSFBIH

# INTRODUCTION

Phenibut (4-amino-3-phenyl-butyric acid, PHB; also known as Anvifen, Fenibut, and Noofen) is a glutamic acid derivative with agonistic effects on the  $\gamma$ -aminobutyric acid (GABA)B receptor in the brain, spinal cord, and autonomic nervous systems [1-5]. PHB is a racemic mixture with the R-PHB enantiomer exerting pharmacological activity [2], and is structurally similar to gabapentin and baclofen (Figure 1) [6]. GABAB receptor activation leads to neurotransmitter inhibition, via antagonism of voltage-gated calcium channels, similar to gabapentin and pregabalin [2,5,6]. PHB action on the GABAB receptor is similar but is less potent than baclofen [1,2,6]. Furthermore, although PHB primarily acts as a GABAB agonist, it also affects the GABAA receptor responsible for the action of benzodiazepines, and antagonizes the anxiogenic  $\beta$ -phenethylamine receptor [1,2,4-6].

PHB is prescribed in former Communist Bloc countries to treat anxiety and insomnia, as well as other psychiatric conditions (motor tics, alcohol withdrawal, restless leg syndrome, and post-traumatic stress disorder) [1,7,8]. While PHB

\*Corresponding author: Toby N. Weingarten, Department of Anesthesiology and Perioperative Medicine, Mayo Clinic, 200 First St SW, Rochester, MN 55905, USA. Phone: 507-255-1612; Fax: 507-255-6463. E-mail: weingarten.toby@mayo.edu

Submitted: 28 November 2018/Accepted: 29 November 2018

is unavailable as a prescription in Western countries, it can be obtained via the internet or vitamin and supplement suppliers [9-11]. At this time, it is unclear how widespread the use of PHB is within the United States, and there is no laboratory or blood test to confirm its presence. As a central nervous system (CNS) depressant, PHB can be abused to induce euphoria and anxiolysis. It is also widely used as a nootropic agent [1,7,11-14]. Chronic PHB use results in tolerance, and abrupt discontinuation can lead to abstinence syndromes, some of which have been reported to be severe [3,10,11,13,15-18].

To better understand the presentations and severity of PHB abstinence syndromes as well as therapeutic approaches, we conducted a thorough review of the literature. In addition, we present an illustrative case from our institution of a 23-yearold male who required intensive care to manage withdrawal symptoms associated with acute, severe PHB abstinence.

## REVIEW OF THE LITERATURE

A review of the literature was performed on November 19, 2018, using Embase, Medline/PUBMED, Scopus and Web of Science databases for citations in English and the following terms: "4 amino 3 phenylbutyric acid 216," "phenyl gamma aminobutyric acid," "phenyl-gaba," "amino 3 phenylbutanoic acid," "beta phenyl 4 aminobutyric acid," "beta phenyl gaba," "beta phenyl gamma aminobutyric acid," "fenibut," "fenigam,"

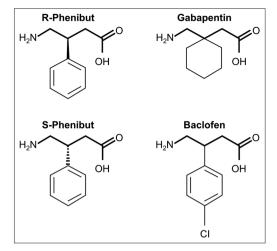

**FIGURE 1.** Chemical structures of R-phenibut, S-phenibut, baclofen, and gabapentin (from Zvejniece L. et al. [6]). R-phenibut binds to the alpha2-delta subunit of voltage-dependent calcium channels and exerts gabapentin-like anti-nociceptive effects.

"fenigama", "phenibut", "phenigam", "phenigama", "phenybut", "phenygam", "phgaba", crossed with "abstinen\*" or "withdraw\*" or "dependen". Bibliographies were reviewed for additional reports. Identified reports were reviewed for relevancy.

Our literature search identified nine reports of 10 cases of PHB withdrawal (Table 1) [3,10,11,13,15-19]. In addition, there were five abstracts presented at meetings reporting 12 additional cases (Table 1) [8,20-23].

## CASE REPORT

A 23-year-old male with an extensive polysubstance abuse history (cannabis, cocaine, opioids, amphetamines, benzodiazepines, and hallucinogens) and anxiety/depression managed with the selective serotonin reuptake inhibitor, sertraline, presented to the emergency department with progressive hallucinations and psychomotor agitation. A year prior, he had completed a drug rehabilitation program, but relapsed after a few months by abusing PHB. At the time of his emergency department presentation, he was using 4000 mg of PHB every six hours. He abruptly discontinued PHB two days prior. He denied other current drug abuse.

His urine toxicology panel (PHB screening was not included) was negative. He was admitted to the psychiatry service with the differential diagnosis of PHB withdrawal and substance-induced psychosis. However, his symptoms were recalcitrant to multiple pharmacological treatments including lorazepam, haloperidol, diphenhydramine, melatonin, and olanzapine. His physical symptoms worsened and he developed tachycardia, increased muscular tone, and inducible clonus. Laboratory evaluation revealed elevated creatine kinase at 867 U/L, though he remained afebrile. He was subsequently transferred to the intensive care unit for worsening agitation. Physical restraints, a dexmedetomidine infusion, and additional doses of lorazepam were required for severe agitation. Out of concern he was developing rhabdomyolysis, baclofen was administered and aggressive intravenous hydration begun; however, his kidney function was not adversely affected (creatinine levels remained between 0.7 mg/dl and 0.8 mg/dl throughout hospital stay). Cyproheptadine, a first-generation antihistamine with anticholinergic and antiserotonergic properties, was administered to empirically treat serotonin syndrome (patient was on sertraline) or neuroleptic malignant syndrome, without improvement.

The patient spent three days in intensive care where the dexmedetomidine infusion was slowly discontinued and gabapentin initiated and titrated. Baclofen and lorazepam were continued as needed for ongoing tremulousness, insomnia, nausea/vomiting, anxiety, and psychomotor agitation. After his acute episode of withdrawal resolved, he was transferred to the psychiatry service for further management of anxiety and insomnia. The patient was discharged from the psychiatry service six days later with scheduled outpatient follow-up.

## DISCUSSION

Our case illustrates the serious nature of PHB withdrawal as well as complex management needed to prevent potentially life-threatening sequelae. In our patient, PHB withdrawal posed substantial management challenges and protracted treatment in the intensive care unit. Further, our case also demonstrates the diagnostic conundrum related to similarity between PHB withdrawal and serotonin syndrome. Only a few cases of PHB withdrawal are available in the literature (Table 1). However, patients were consistently reported to display signs of psychomotor agitation, oftentimes severe [3,10,11,13,15-19,21,23]. Two reports of withdrawal described patients who required such degree of sedation that mechanical ventilation was required [10,23]. In addition, the patient demographics including young to middle age adults and concomitant substance abuse were typically present [10,11,15-19].

### PHB toxicity

Acute PHB intoxication typically results in depressive symptoms including a decreased level of consciousness, muscle tone, and stupor. Physical symptoms of acute intoxication can include depressed respiratory drive, altered consciousness, temperature dysregulation, and alterations in hemodynamics including hyper/hypotension and tachycardia [7,8,10-12,15,16,20,24-27]. Paradoxically, symptoms can include psychomotor agitation, hallucinations, seizures, and delirium [7,8,10-12,15,16,20,24-27]. There are three reports where PHB intoxication was so severe that patients required intravenous sedation to the point where they required tracheal intubation

Age (years), sex, citation	Presentation Other chemical dependency issues	Treatment
Published cases of phenib	ut withdrawal	
21, Male, [19]	Visual hallucinations, anxiety, tremulousness, diaphoresis, and insomnia. Presented after a week-long phenibut and alcohol binge. Alcohol withdrawal excluded.	Chlordiazepoxide, baclofen.
29, Male, [18]	Anxiety, tremor, cravings, myalgias. Opioid addiction in remission treated with buprenorphine.	Phenobarbital.
20, Female, [10]	Agitated delirium the morning after consuming alcohol, marijuana, and phenibut. Concomitant alcohol and marijuana withdrawal.	Required mechanical ventilation for sedation: droperidol, ketamine, midazolam, morphine, propofol infusion.
Mid-20s, Male, [3]	Initially: Dysthymia, myalgias, light/sound sensitivity, palpitation. Day 3: Auditory and visual hallucinations, confusion, pressured speech, tremor.	Haloperidol, olanzapine, promethazine, diazepam, nitrazepam.
32, Male, [16]	Agitation, disorientation, visual hallucinations, aggressive behavior. Tried to climb walls. Concomitant anabolic steroid use.	Antipsychotics, olanzapine, diazepam, baclofen, ramelteon.
21, Male, [13]	Nervousness, shakiness, psychomotor agitation, irritability, fatigue, anxiety, palpitations, nausea, insomnia.	Gradual self-wean.
Case 1-59, Female,[15] Case 2-42, Female, [15]	Case 1 - Agitation, hypertension, tachycardia. Concomitant opioid abuse. Case 2 - Hallucinations, agitation.	Benzodiazepines. Benzodiazepines.
47, Male, [17]	Anxious, tremulous, and CIWA score of 6. Blood pressure 150/94, HR 111. Polysubstance abuse: alcohol, benzodiazepines, kratom.	Lorazepam, chlordiazepoxide, phenobarbital, baclofen.
35, Male, [11]	Anxiety, anger, irritability. Kratom use.	Phenibut taper. Baclofen.
Abstract presentations of	phenibut withdrawal cases	
1 Case, [8]	Not reported.	Not reported.
4 Cases, [20]	Not reported.	Not reported.
2 Cases, [21]	Psychomotor agitation, hypertension, tachycardia, QRS widening, hyperhidrosis, convulsions.	Not reported.
4 Cases, [22]	Presented with acute phenibut intoxication, subsequently developed withdrawal symptoms.	Not reported.
1 Case, [23]	Psychosis, tachycardia.	Sedation, required mechanical ventilation.

<b>TABLE 1.</b> Reported cases of	phenibut withdrawal
-----------------------------------	---------------------

CIWA: Clinical Institute Withdrawal Assessment for Alcohol; HR: Heart rate

and mechanical ventilation [25,27]. Rhabdomyolysis secondary to extreme agitation has also been reported with intoxication [25].

#### Treatment of PHB intoxication

Management of intoxication is largely supportive with focus on respiratory drive, airway protection, and providing sedation if paradoxical agitation, seizures and delirium are present [7,8,10-12,15,16,20,24-27]. PHB is minimally metabolized in the liver and secreted largely unchanged in the urine, according to animal models. Little is known about the potential drug-drug interactions or alterations in metabolism in humans [1].

#### PHB withdrawal

Because chronic use of PHB downregulates GABAB and A receptors, its abrupt discontinuation induces withdrawal symptoms including psychomotor agitation, psychosis, hallucinations, seizures, nausea and vomiting, and tachycardia [3,10,11,13,15-19]. Furthermore, rigidity, hyperreflexia, autonomic instability, fever and myoclonus [3,10,11,13,15-19] may resemble serotonin or neuroleptic malignant syndrome. Our patient manifested with tachycardia, increased muscular tone and rigidity, and inducible clonus. PHB intoxication, as well as withdrawal, can result in rhabdomyolysis leading to acute kidney injury [25]. As seen in our case, despite aggressive and prompt anxiolytic and antipsychotic treatment, the patient developed a moderate increase of serum creatine kinase but did not develop kidney impairment, as assessed from unchanged serum creatinine concentrations. Severe hypertension requires aggressive blood pressure management and agitation and rebound anxiety requires anxiolytic therapy [3,10,11,13,15-19]. In extreme situations, these patients may harm self and/or others [3,16].

#### Treatment of PHB withdrawal

The pharmacologic treatment of PHB withdrawal is largely directed towards the management of withdrawal symptoms (Table 2). In cases of severe agitation, both chemical and physical restraints may be required [25], as well as admission to the intensive care unit. During the acute withdrawal, sedatives including dexmedetomidine, benzodiazepines, olanzapine, phenobarbital and haloperidol have been used; although it remains unclear which agent is optimal [3,10,11,13,15-19]. Once

Extended sedation with intravenous infusions	5
Dexmedetomidine	A2 receptor agonist with sedative, amnestic, and analgesic effects.
Phenobarbital	GABAA receptor agonist resulting in increased chloride channel opening duration and reduced membrane excitability.
Propofol	Potentiates GABAA receptor by increasing the binding affinity of GABAA leading to inhibition of excitatory neurotransmission.
Immediate-acting abortive therapy	
Haloperidol	Dopaminergic antagonist that leads to depression of the reticular activating system.
Diphenhydramine	Antihistamine (histamine H1 receptor) antagonist, anticholinergic, and central nervous system depressant.
Olanzapine	Serotonin (5HT2A) receptor and dopamine D2 receptor antagonist.
Benzodiazepines	GABAA receptor agonist resulting in increased frequency of chloride channel opening and reduced membrane excitability.
Oral transition therapy	
Clonidine	A2 receptor agonist with sedative and antihypertensive properties.
Gabapentin Pregabalin	Voltage-gated calcium channel antagonists leading to decreased excitatory neurotransmitter release.
Baclofen	GABAB receptor antagonist that inhibits neurotransmitter release.
Phenobarbital	GABAA receptor agonist resulting in increased chloride channel opening duration and reduced membrane excitability.

<b>TABLE 2.</b> Mechanisms of action of medications used for phe	henibut withdrawal treatment
--	------------------------------

GABA: γ-aminobutyric acid; A2: α2 adrenergic receptor; 5-HT2A: 5-hydroxytryptamine 2A receptor.

the patient is able to take oral medications, clonidine, gabapentin, baclofen, benzodiazepines, phenobarbital and pregabalin may be used. Gabapentin, baclofen, benzodiazepines, and pregabalin may be particularly useful due to their similar interaction with GABAB and A receptors as PHB [2,6]. Patients who take PHB will often need continued outpatient management of underlying psychiatric and substance abuse issues with the transition to safer medications.

## CONCLUSION

The clinical presentation of our patient suggests that severe PHB withdrawal can be difficult to manage and refractory to multiple standard interventions. Neurologic and autonomic signs and symptoms may mimic serotonin or neuroleptic malignant syndrome. Medical providers must be familiar with the complex mechanisms by which PHB may affect various CNS receptors in order to treat patients with PHB withdrawal.

# DECLARATION OF INTERESTS

Dr. Weingarten serves as a consultant to Medtronic in the role as chairman of the Clinical Endpoint Committee for the Prodigy Trial and has received unrestricted investigator-initiated grants from Merck for research unrelated to the current study. The other authors declare no conflict of interests.

# REFERENCES

- Lapin I. Phenibut (beta-phenyl-GABA): A tranquilizer and nootropic drug. CNS Drug Rev 2001;7(4):471-81. https://doi.org/10.1111/j.1527-3458.2001.tb00211.x.
- [2] Dambrova M, Zvejniece L, Liepinsh E, Cirule H, Zharkova O, Veinberg G, et al. Comparative pharmacological activity of optical

isomers of phenibut. Eur J Pharmacol 2008;583(1):128-34. https://doi.org/10.1016/j.ejphar.2008.01.015.

[3] Hogberg L, Szabo I, Ruusa J. Psychotic symptoms during phenibut (beta-phenyl-gamma-aminobutyric acid) withdrawal. J Subst Use 2013;18(4):335-8.

https://doi.org/10.3109/14659891.2012.668261.

- [4] Watanabe M, Maemura K, Kanbara K, Tamayama T, Hayasaki H. GABA and GABA receptors in the central nervous system and other organs. Int Rev Cytol 2002;213:1-47. https://doi.org/10.1016/S0074-7696(02)13011-7.
- [5] Kaupmann K, Huggel K, Heid J, Flor PJ, Bischoff S, Mickel SJ, et al. Expression cloning of GABA(B) receptors uncovers similarity to metabotropic glutamate receptors. Nature 1997;386(6622):239-46. https://doi.org/10.1038/386239a0.
- [6] Zvejniece L, Vavers E, Svalbe B, Veinberg G, Rizhanova K, Liepins V, et al. R-phenibut binds to the α2-δ subunit of voltage-dependent calcium channels and exerts gabapentin-like anti-nociceptive effects. Pharmacol Biochem Behav 2015;137:23-9. https://doi.org/10.1016/j.pbb.2015.07.014.
- [7] Sankary S, Canino P, Jackson J. Phenibut overdose. Am J Emerg Med 2017;35(3):516.e1-2.
  - https://doi.org/10.1016/j.ajem.2016.08.067. Goertemoeller S, Behrman A, Goetz R, Spiller H. Retrospective
- [8] Goertemoeller S, Behrman A, Goetz R, Spiller H. Retrospective review of phenibut exposures reported to Ohio poison control centers. Clin Toxicol 2015;53(7):764.
- [9] O'Connell CW, Schneir AB, Hwang JQ, Cantrell FL. Phenibut, the appearance of another potentially dangerous product in the United States. Am J Med 2014;127(8):e3-4. https://doi.org/10.1016/j.amjmed.2014.03.029.
- [10] Downes MA, Berling IL, Mostafa A, Grice J, Roberts MS,
- Isbister GK, et al. Acute behavioural disturbance associated with phenibut purchased via an internet supplier. Clin Toxicol (Phila) 2015;53(7):636-8. https://doi.org/10.3109/15563650.2015.1059945.
- [11] Samokhvalov AV, Paton-Gay CL, Balchand K, Rehm J. Phenibut dependence. BMJ Case Rep 2013;2013. https://doi.org/10.1136/bcr-2012-008381.
- [12] Deyo Z, Stuppy S, Breden E, Moran J. Nootropic-induced psychosis: A case report. J Pharm Pract 2010;23(2):185.
- [13] Magsalin RM, Khan AY. Withdrawal symptoms after internet purchase of phenibut (β-phenyl-γ-aminobutyric acid HCl). J Clin Psychopharmacol 2010;30(5):648-9. https://doi.org/10.1097/JCP.ob013e3181f057c8.
- [14] Neumyvakin IP, Krupina TN, Polevoĭ LG, Semeĭkina LA. Principles

for making up pharmaceutical kits to supply cosmonauts with drug packs. Kosm Biol Aviakosm Med 1978;12(3):27-31. [Article in Russian].

- [15] Marraffa J, Nacca N, Stork C, Hodgman M. Phenibut: One poison center's experience. Clin Toxicol 2014;52(7):736-7.
- Joshi YB, Friend SF, Jimenez B, Steiger LR. Dissociative intoxication and prolonged withdrawal associated with phenibut: A case report. J Clin Psychopharmacol 2017;37(4):478-80. https://doi.org/10.1097/JCP.00000000000731.
- [17] Rod W, Kudryk A, Brunetti L, Sun N, Nguyen M. Phenibut withdrawal management in the setting of concomitant kratom and alcohol dependence. Crit Care Med 2018;46 Supplement 1:451. https://doi.org/10.1097/01.ccm.0000528942.37373.7a.
- [18] Brunner E, Levy R. Case report of physiologic phenibut dependence treated with a phenobarbital taper in a patient being treated with buprenorphine. J Addict Med 2017;11(3):239-40. https://doi.org/10.1097/ADM.000000000000303.
- [19] Ahuja T, Mgbako O, Katzman C, Grossman A. Phenibut ( $\beta$ -phenyl- $\gamma$ -aminobutyric acid) dependence and management of withdrawal: Emerging nootropics of abuse. Case Rep Psychiatry 2018;2018:9864285.

https://doi.org/10.1155/2018/9864285.

- [20] Huntington S, Vohra R, Lewis J, Iknoian J, Dougherty B. GABA GABA hey (I wanna be sedated): Phenybut exposures reported to a statewide poison control system. Clin Toxicol 2015;53(7):721-2.
- [21] Koppen A, Van Riel A, Roelen C, De Vries I, Meulenbelt J. Reports of phenibut usage to the Dutch Poisons Information Center (DPIC). Clin Toxicol 2015;53(7):716-7.
- [22] McCabe D, Bangh S, Arens A, Cole J. Phenibut exposures reported to a regional poison center. J Med Toxicol 2018;14(1):16.
- [23] Odujebe OA, Hoffman RS, Nelson LS. Phenibut withdrawal A novel "nutritional supplement". Clin Toxicol 2008;46(7):605.
- [24] Elamin M, Dunn M, Hill S, Thomas S. Convulsions associated with analytically confirmed phenibut ingestion. Clin Toxicol 2016;54(4):448.
- [25] Li W, Madhira B. Phenibut (beta-phenyl-gamma-aminobutyric acid) psychosis. Am J Ther 2017;24(5):e639-40. https://doi.org/10.1097/MJT.0000000000000618.
- [26] Teter C, Varney S, Kruse C. Phenibut: High school vital sign lows, patient woes, and poison center kudos. Clin Toxicol 2017;55(7):845.
- [27] Wong A, Little M, Caldicott D, Easton C, Andres D, Greene S. Multiple intensive care admissions associated with analytically confirmed recreational use of phenibut (beta-phenyl-g-amniobutyric acid) purchased over the internet. Clin Toxicol 2015;53(4):303-4.